ANATOMY & PHYSIOLOGY

for Speech, Language, and Hearing

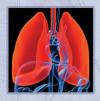



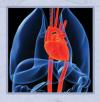

FOURTH EDITION

J. Anthony Seikel

Douglas W. King

David G. Drumright

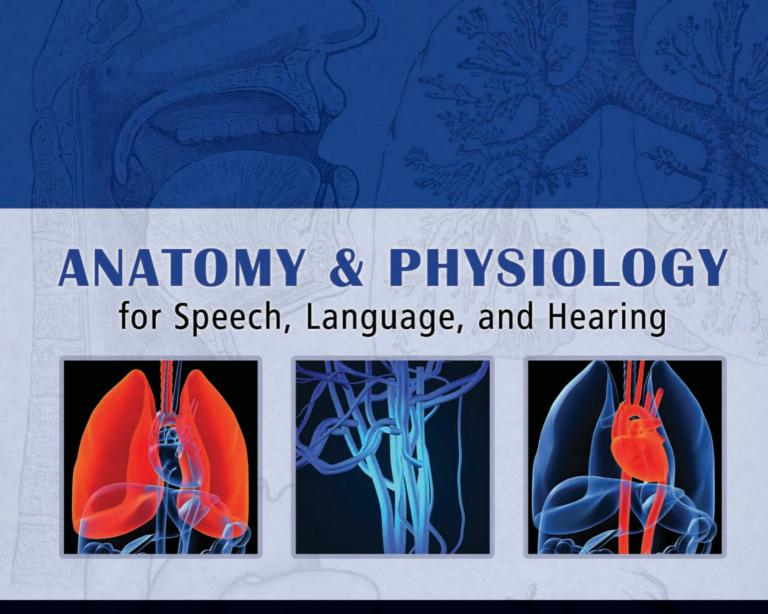

FOURTH EDITION

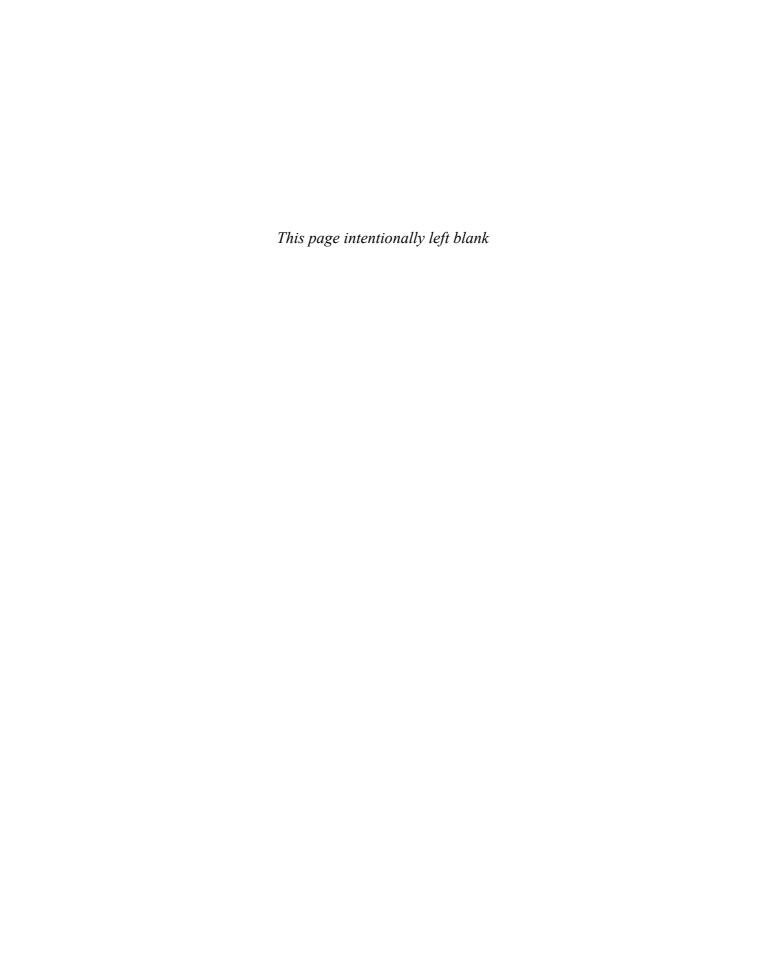

ANATOMY & PHYSIOLOGY

for Speech, Language, and Hearing

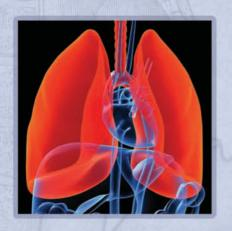



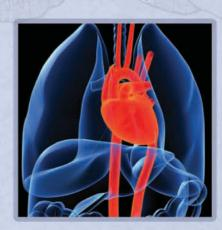

FOURTH EDITION

J. Anthony Seikel, Ph.D., Idaho State University Douglas W. King, Ph. D. David G. Drumright, Computer Programmer

Photography by Sarah Moore and Susan Duncan





Anatomy & Physiology for Speech, Language, and Hearing, 4th edition J. Anthony Seikel, Ph.D., Douglas W. King, Ph.D., David G. Drumright

Vice President, Career and Professional

Editorial: Dave Garza

Director of Learning Solutions:

Matthew Kane

Senior Acquisitions Editor:

Sherry Dickinson

Managing Editor: Marah Bellegarde

Product Manager: Laura J. Wood

Vice President, Career and Professional

Marketing: Jennifer McAvey
Executive Marketing Manager:

Wendy E. Mapstrone

Senior Marketing Manager:

Kristin McNary

Marketing Coordinator: Scott A. Chrysler

Production Director: Carolyn Miller Production Manager: Andrew Crouth

Content Project Manager:

Thomas Heffernan

Senior Art Director: David Arsenault Senior Technology Product Manager:

Mary Colleen Liburdi

Technology Project Manager: Ben Knapp Technology Project Manager: Chris Catalina © 2010, 2005 Delmar, Cengage Learning

ALL RIGHTS RESERVED. No part of this work covered by the copyright herein may be reproduced, transmitted, stored, or used in any form or by any means graphic, electronic, or mechanical, including but not limited to photocopying, recording, scanning, digitizing, taping, Web distribution, information networks, or information storage and retrieval systems, except as permitted under Section 107 or 108 of the 1976 United States Copyright Act, without the prior written permission of the publisher.

For product information and technology assistance, contact us at **Professional & Career Group Customer Support**, 1-800-648-7450

For permission to use material from this text or product, submit all requests online at **cengage.com/permissions**Further permissions questions can be e-mailed to **permissionrequest@cengage.com**

Library of Congress Control Number: 2009924509

ISBN-13: 978-1-4283-1223-4 ISBN-10: 1-4283-1223-4

Delmar

5 Maxwell Drive Clifton Park, NY 12065-2919 USA

Cengage Learning is a leading provider of customized learning solutions with office locations around the globe, including Singapore, the United Kingdom, Australia, Mexico, Brazil, and Japan. Locate your local office at:

international.cengage.com/region

Cengage Learning products are represented in Canada by Nelson Education, Ltd.

For your life long learning solutions, visit delmar.cengage.com

Visit our corporate website at cengage.com

Notice to the Reader

Publisher does not warrant or guarantee any of the products described herein or perform any independent analysis in connection with any of the product information contained herein. Publisher does not assume, and expressly disclaims, any obligation to obtain and include information other than that provided to it by the manufacturer. The reader is expressly warned to consider and adopt all safety precautions that might be indicated by the activities described herein and to avoid all potential hazards. By following the instructions contained herein, the reader willingly assumes all risks in connection with such instructions. The publisher makes no representations or warranties of any kind, including but not limited to, the warranties of fitness for particular purpose or merchantability, nor are any such representations implied with respect to the material set forth herein, and the publisher takes no responsibility with respect to such material. The publisher shall not be liable for any special, consequential, or exemplary damages resulting, in whole or part, from the readers' use of, or reliance upon, this material.

DEDICATION

We wish to dedicate this revision to the memory of our co-author, Douglas King (JAS & DD)

The programmer (DD) dedicates this software to Professor Merle Phillips, who taught him something about audiology and a lot about life.

The narrative author (JAS) wishes to dedicate the text to speech-language pathologists, audiologists, and learners in training for their dedication to the betterment of the lives of their clients.

You represent that which is the best of society.



Contents

Preface to the Fourth Edition xv Acknowledgments xix Introduction to the Learner xxi Using This Text xxiii How to Use Studyware™ xxvii Overview of the Text xxxi

Chapter 1 Basic Elements of Anatomy

Anatomy and Physiology 1

Terminology of Anatomy 4

Parts of the Body 4

Terms of Orientation 4

Building Blocks of Anatomy: Organs, Tissues, and Systems 10

Organs 10

Tissues 11

Body Systems 26

Chapter Summary 28

Study Questions 29

Study Question Answers 31

References 33

Chapter 2 Anatomy of Respiration

The Support Structure of Respiration 38

Overview 38

Vertebral Column 39

Pelvic and Pectoral Girdles 49

Ribs and Rib Cage 55

Soft Tissue of the Thorax and Respiratory Passageway 60

Movement of Air Through the System 75

Muscles of Inspiration 79

Primary Inspiratory Muscle of Thorax 80

Accessory Muscles of Inspiration 86

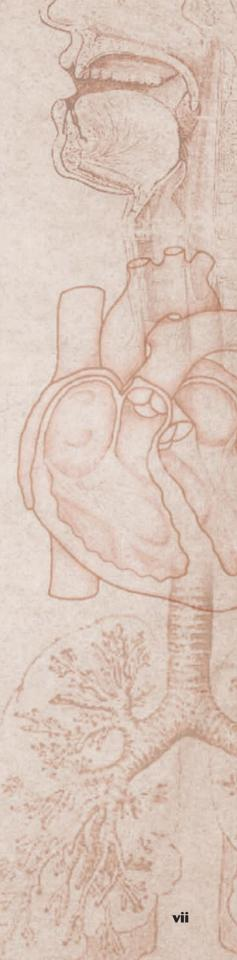

35

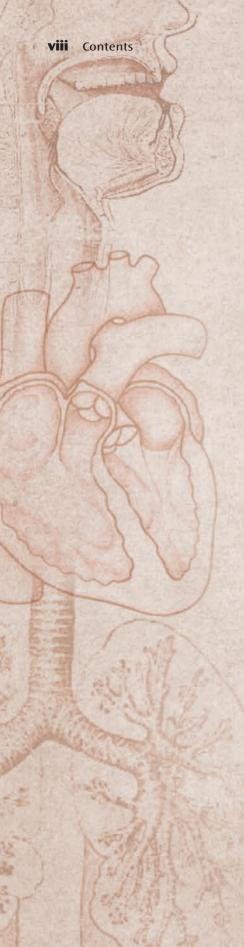

Muscles of Forced Expiration 106

Muscles of Thorax: Anterior/Lateral Thoracic Muscles 108
Abdominal Muscles of Expiration 112

Chapter Summary 119

Study Questions 119

Study Question Answers 126

References 128

Chapter 3 Physiology of Respiration

131

The Measurement of Respiration 133 Respiration for Life 134 Effects of Turbulence on Respiration 135 Respiratory Cycle 135 Developmental Processes in Respiration 136 Volumes and Capacities 138 Volumes 140 Capacities 142 Effect of Age on Volumes 143 Pressures of the Respiratory System 145 Pressures Generated by the Tissue 152 Effects of Posture on Speech 155 Pressures of Speech 157 Chapter Summary 160 Study Questions 161 Study Question Answers 162 References 162

Chapter 4 Anatomy of Phonation

165

A Tour of the Phonatory Mechanism 166
Framework of the Larynx 166
Cavities of the Larynx 174
Structure of the Larynx 179
Laryngeal Musculature 187
Intrinsic Laryngeal Muscles 189
Laryngeal Elevators and Depressors 200
Interaction of Musculature 211
Chapter Summary 211
Study Questions 213
Study Question Answers 219
References 220

Nonspeech Laryngeal Function 223 Laryngeal Function for Speech 227 The Bernoulli Effect 227 Attack 232 Termination 233 Sustained Phonation 234 Vocal Register 235 Frequency, Pitch, and Pitch Change 243 Intensity and Intensity Change 249 Clinical Considerations 253 Linguistic Aspects of Pitch and Intensity 254 Theories of Phonation 256 Chapter Summary 258 End Note: Mechanics of Vibration 259 Study Questions 261 Study Question Answers 262 References 263

Chapter 6 Anatomy of Articulation and Resonation **267**

Source-Filter Theory of Vowel Production 267 The Articulators 271 Bones of the Face and Cranial Skeleton 283 Bones of the Face 283 Bones of the Cranial Skeleton 298 Dentition 307 Dental Development 313 Dental Occlusion 316 Cavities of the Vocal Tract 320 Muscles of the Face and Mouth 327 Muscles of the Face 327 Muscles of the Mouth 336 Chapter Summary 361 Study Questions 363 Study Question Answers 372 References 374

Chapter 7 Physiology of Articulation and Resonation **377**

Speech Function 377 Lips 378 Mandible 379

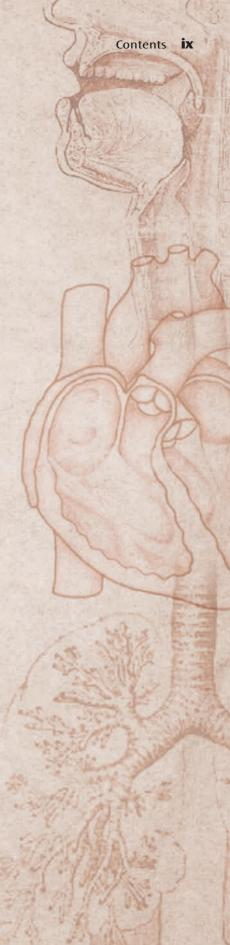

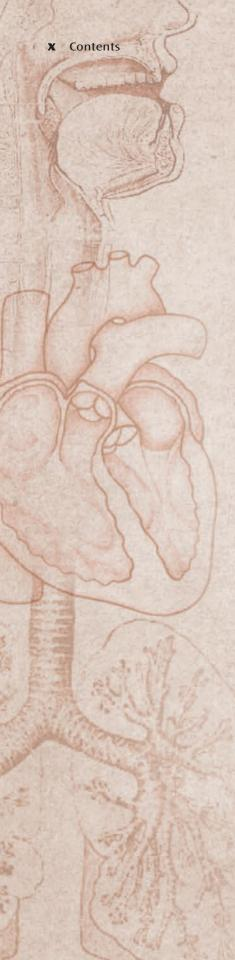

Tongue 380
Velum 383
Development of Articulatory Ability 384
Development of the Vocal Tract 387
Coordinated Articulation 390
The DIVA Model of Speech Production 394
Chapter Summary 398
Study Questions 399
Study Question Answers 400
References 401

Chapter 8 Physiology of Mastication and Deglutition 405

Biological Function 405 Introduction to Mastication and Deglutition 405 Anatomical and Physiological Developmental Issues 406 Organizational Patterns of Mastication and Deglutition 409 Oral Preparatory Stage (Mastication) 410 Oral Stage 412 Pharyngeal Stage 413 Esophageal Phase 417 Pressures of Deglutition 417 **Neurophysiological Underpinnings of Mastication** and Deglutition 418 Sensation Associated with Mastication and Deglutition 418 Salivation Response 429 Reflexive Circuits of Mastication and Deglutition 431 Chewing Reflex 433 Rooting and Sucking Reflexes 433 Uvular (Palatal) Reflex 433 Gag (Pharyngeal) Reflex 434 Retch and Vomit Reflex 434 Cough Reflex 434 Tongue Base Retraction and Elevation 435 Pain Reflex 435 Respiration Reflexes 435 Reexamination of the Patterns for Mastication and Deglutition 436 Chapter Summary 437 Study Questions 439 Study Question Answers 441 References 443

479

521

The Structures of Hearing 447
Outer Ear 448
Middle Ear 453
Ossicles 453
Tympanic Muscles 456
Landmarks of the Middle Ear 458
Inner Ear 461
Osseous Vestibule 461
Osseous Semicircular Canals 464
Osseous Cochlear Labyrinth 465
Membranous Labyrinth 467
Chapter Summary 473
Study Questions 475
Study Question Answers 476
References 477

Chapter 10 Auditory Physiology

Outer Ear 480
Middle Ear Function 481
Inner Ear Function 482
Vestibular Mechanism 482
Auditory Mechanism: Mechanical Events 482
Electrical Events 487
Resting Potentials 489
Neural Responses 491
Auditory Pathway Responses 499
Chapter Summary 514
Study Questions 516
Study Question Answers 517

Chapter 11 Neuroanatomy

References 518

Overview 521
Divisions of the Nervous System 527
Central Nervous System/Peripheral Nervous System 527
Autonomic/Somatic Nervous Systems 528
Development Divisions 529
Anatomy of the CNS and PNS 531
Neurons 531



Contents xi

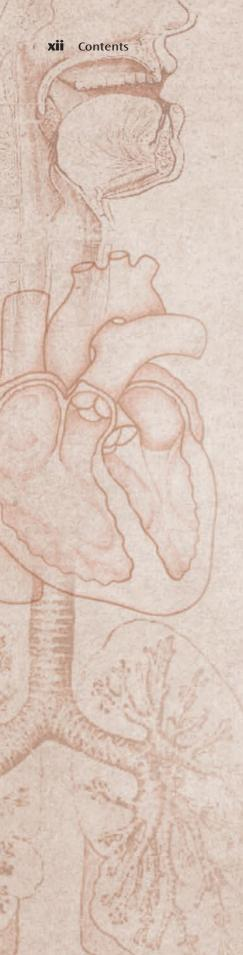

Anatomy of the Cerebrum 540
Meningeal Linings 540
The Ventricles and Cerebrospinal Fluid 546
Anatomy of the Brainstem 582
Cranial Nerves 594
Specific Cranial Nerves 595
Anatomy of the Spinal Cord 616
Chapter Summary 633
Study Questions 636
Study Question Answers 641

Chapter 12 Neurophysiology

References 643

647

The Neuron 648 Neuron Function 648 Muscle Function 657 Muscle Spindle Function 662 Golgi Tendon Organs 667 Other Sensation and Sensors 668 **Higher Functioning** 669 Motor System Lesions 674 Afferent Inputs 678 Association Regions 678 Hemispheric Specialization 681 Lesion Studies 683 Motor Control for Speech 692 Chapter Summary 694 Study Questions 696 Study Question Answers 697 References 698

Appendix A Anatomical Terms 701 Appendix B Useful Combining Forms 703 Appendix C Muscles of Respiration 707

Thoracic Muscles of Inspiration 707
Abdominal Muscles of Expiration 713
Muscles of Upper Limb 714

		Contents xii
Appendix D Muscles of Phonation	715	The same of the sa
Intrinsic Laryngeal Muscles 715 Extrinsic Laryngeal, Infrahyoid, and Suprahyoid Muscles	716	
Appendix E Muscles of Face, Soft Palate, and Pharynx	719	NA C
Facial Muscles 719 Muscles of the Velum 724 Muscles of Pharynx 725		
Appendix F Sensors	727	(V)
General Classes 727 Specific Types 727 Classes of Sensation 727		
Appendix G Cranial Nerves	729	11 11
Classes of Cranial Nerves 729 Cranial Nerves, Sources, and Functions 729		1
Appendix H Pathologies That Affect Speech Production	n 733	Mr.
Glossary	739	W. S
Index	763	
		The state of the s
		一种



Preface to the Fourth Edition

Introduction

This fourth edition of *Anatomy & Physiology for Speech*, *Language*, and *Hearing* reflects the ever-changing nature of speech-language pathology and audiology. We recognize that students in these disciplines are required to be masters of a great deal of information. As speech-language pathologists and audiologists, we not only recognize the great debt that we owe to those who have blazed a trail for us in the profession, but also recognize the awesome responsibility we have toward those within our care. In this text, we have attempted to provide you, the student, with foundational information in this developmental stage of your careers.

This text and its ancillary materials have been designed to serve the upper division undergraduate or graduate student in the fields of speech-language pathology and audiology. We desire to keep the information current and applicable to your future needs, and this desire has led to numerous changes for the fourth edition. We wanted the information to be presented as clearly as possible, so we have significantly redrawn many of the figures and have provided them in color. We have significantly updated the articulation physiology section and have added a great deal of relevant detail to the hearing physiology section, reflecting exciting new discoveries in these areas. We have updated the ANATESSE software, which is an excellent study tool for students. We are very excited about these revisions.

We, the authors of this text, are committed to making learning more than a process of rote memorization. We realize that there *is* memorization involved in the study of anatomy and physiology, but memorization alone will not prepare you to work with your challenging future clients. We are convinced that we learn most what we are able to experience and that learning is not a spectator sport. As instructors, we know that if you are able to manipulate the material under study or view the material using different sensory modalities, you will better be able to integrate that material into your knowledge base. We are committed to making the text and its ancillary materials as useful to twenty-first-century students as possible. This revision not only provides students with a great interactive study tool in the ANATESSE CD-ROM but also makes available the *Instructor Resources to Accompany Anatomy & Physiology of Speech, Language, and Hearing, 4th Edition,* which provides a wealth of instructor resources to facilitate student learning.

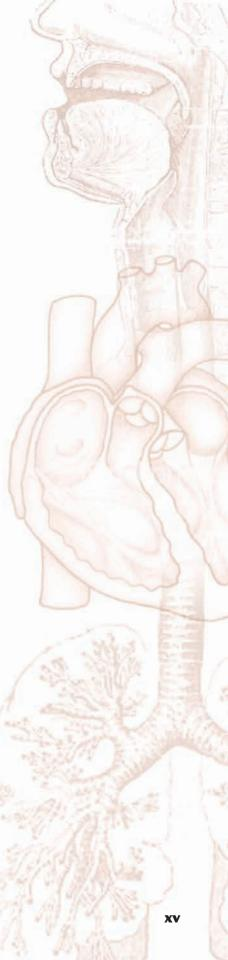

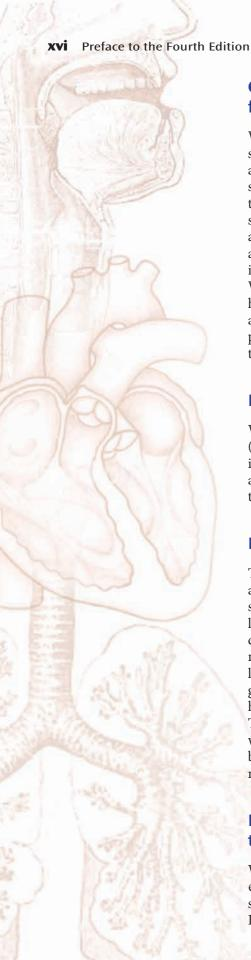

Organization of Anatomy and Physiology for Speech, Language, and Hearing

We continue to organize the text around the classical framework of systems of speech, language, and hearing. We separate out the anatomy and physiology components to facilitate learning. We introduce the student to the terminology of anatomy and physiology and bring those terms to life in the anatomy and physiology chapters of the respiratory system. We then investigate the phonatory system and then the anatomy and physiology of the articulatory/resonatory system. We have included a chapter on the physiology of swallowing as well, reflecting the vital importance of this function in the field of speech-language pathology. We follow this with the auditory system anatomy and physiology. We have greatly increased our discussion of hearing physiology, particularly at the level of the cerebral cortex, and this is reflected in both the hearing physiology and neurophysiology chapters. Anatomy and physiology of the nervous system make up the final chapters of the revised text.

New to the Fourth Edition

With the fourth edition we have introduced full-color images (drawings and photographs) to enhance your ability to integrate the information. We have revised and updated the articulatory, auditory, and neurophysiology sections, and additional glossary terms appear in the margin to clarify information.

How to Use This Text

This text provides a sequential tour of the anatomy and physiology associated with speech, language, and hearing. It was designed with today's students in mind and provides ancillary materials that greatly enhance learning. As you read the text, realize that you will be presented with the details of anatomy first and that it is very important to master them to make these details your own. Use the companion software to support the learning, and you will find that the quizzes and animations it provides will greatly reinforce your learning. We, as teachers of anatomy and physiology, have found that frequent quizzes really help a student learn the material. The software has these same frequent quizzes, and you will find that they will greatly enhance your understanding of the material. We want you to be the best therapist you can be and sincerely hope that these materials move you along the path of your chosen career.

Instructor Supplements Accompanying the Fourth Edition

We continue to offer the *Instructor Resources to Accompany Anatomy* & *Physiology of Speech, Language, and Hearing, 4th Edition.* This set of materials provides the instructor with a searchable Image Library containing high-quality scans of all figures in the text for use

in individualized classroom presentations or testing. We have now included animations that illustrate the process of phonation, respiration, and the process of swallowing, among other processes. In addition, the *Instructor Resources* provides a downloadable and customizable *Instructor's Manual* containing a syllabus with materials and suggested activities for the lecture, and lab guides to facilitate learning outside of the classroom. The *Instructor Resources* offers a *Computerized Test Bank* with 1,000 plus questions and answers, for use in instructor-created quizzes and tests. Lastly, chapter slides created using PowerPoint have been added to provide you with in-class lecture material and handouts for students. The most important feature of all the components in the *Instructor Resources* is that everything is customizable. Just as the syllabus can be downloaded and reworked to meet an individual's personal instructional goals, the instructor can pick and choose the questions in the Computerized Test Bank that best fit the needs of a particular course or group of students. This comprehensive package provides something for all instructors, from those teaching anatomy and physiology for the first time to seasoned instructors who want something new.

Student Supplements Accompanying the Fourth Edition

In addition to the ANATESSE software provided with each edition, the fourth edition includes another type of student practice software called StudyWARE[™] (see the section on "How To Use StudyWARE", for more information). This software offers quizzes, learning activities, and animations to help the student practice topics on his own. This software is provided to the student as an additional resource to prepare for in-class examinations and quizzes. Coupled with ANATESSE, the student supplements of the fourth edition provide every type of learner with the materials necessary to succeed in an often-difficult subject area.

Reviewers

On behalf of the authors, Delmar Cengage Learning would like to thank the following reviewers for their insightful comments and suggestions throughout the development process:

Alfredo Ardila, Ph.D., ABPN Professor, Department of Communication Sciences and Disorders Florida International University Miami, FL

Michael Blomgren, Ph.D., CCC-SLP Associate Professor, Department of Communication Sciences and Disorders The University of Utah Salt Lake City, UT

Stephanie S. Cotton, M.A., CCC-SLP Northern Arizona University Flagstaff, AZ

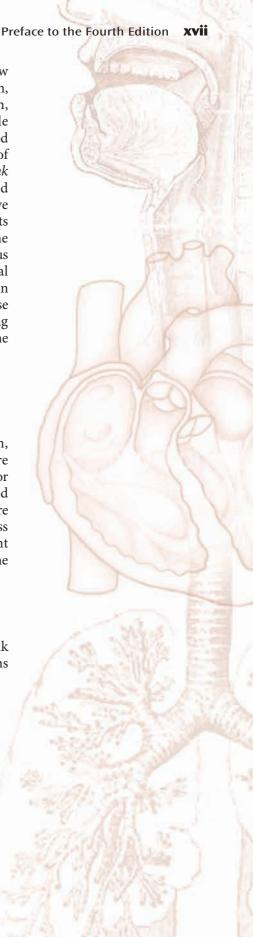

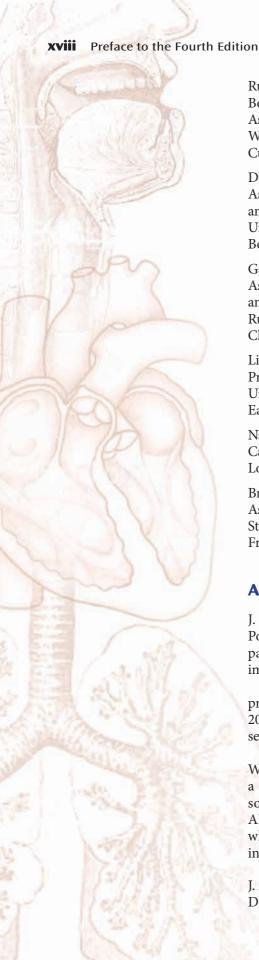

Ruby Drew, Ph.D. Board Certified in Neurologic Communication Disorders Associate Professor Western Carolina University Cullowhee, NC

Donald S. Finan, Ph.D. Assistant Professor, Department of Speech, Language, and Hearing Sciences University of Colorado at Boulder Boulder, CO

Gail B. Kempster, Ph.D., CCC-SLP Associate Professor, Department of Communication Disorders and Sciences Rush University Chicago, IL

Lisa LaSalle, Ph.D.
Professor, Department of Communication Sciences and Disorders
University of Wisconsin at Eau Claire
Eau Claire, WI

Nancy Manasse, Ph.D. California State University, Los Angeles Los Angeles, CA

Bridget Russell, Ph.D., CCC-SLP Associate Professor, Department of Speech Pathology and Audiology State University of New York at Fredonia Fredonia, NY

About the Authors

J. Anthony (Tony) Seikel is on faculty at Idaho State University in Pocatello, Idaho. His research interests center on the relationship of pathology with acoustics and perception, but extend as well to the improvement of pedagogy through technology.

Douglas W. King was a professor within the Basic Medical program at Washington State University until the time of his death in 2001. He was greatly loved by his students and fellow faculty and had set up a scholarship program in anatomy for students with diabetes.

David G. Drumright is a programmer and teacher in Spokane, Washington. He has taught electronics at numerous schools and has a background in speech-language pathology and audiology. His software includes the original ANIMA programs of this text; the ANATESSE application that you see in this fourth edition; AUDIN, which is software for instruction in audiology; and numerous smaller instructional tools.

J. Anthony (Tony) Seikel David G. Drumright

Acknowledgments

e want to express our deepest appreciation to the reviewers and dedicated members of the Delmar Cengage team who were so instrumental in making this 4th edition a reality. We are awed by the effort that reviewers put into their examination of our material, and hope that we have done justice to their work. In the same vein, the changes made to the text with this revision reflect extraordinary efforts by the members of the Delmar Cengage group. It has been a pleasure to work with them on this project.

As authors, we must also acknowledge the source of our inspiration. We have been actively involved in teaching students in speech-language pathology and audiology for some time, and not a semester goes by that we don't realize how very dedicated our students are. There is something special about our fields that attracts not just the brightest, but the most compassionate. You, students, keep us as teachers alive and vital.

Thank you.

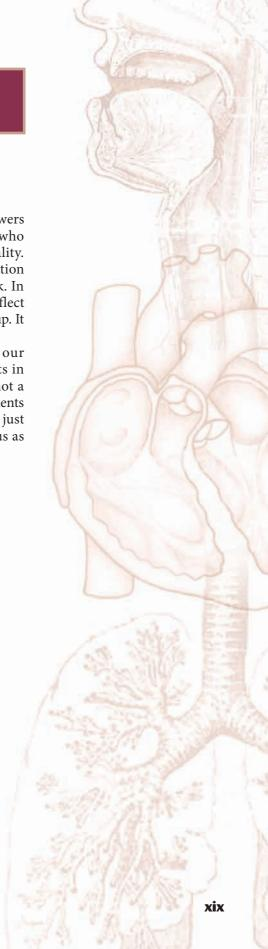



Introduction to the Learner

e continue to be impressed with the complexity and beauty of the systems of human communication. Humans use an extremely complex system for communication, requiring extraordinary coordination and control of an intensely interconnected sensorimotor system. It is our heartfelt desire that the study of the physical system will lead you to an appreciation of the importance of your future work as a speech-language pathologist or audiologist.

We also know that the intensity of your study will work to the benefit of your future clients and that the knowledge you gain through your effort will be applied throughout your career. We appreciate the fact that the study of anatomy is difficult, but we also recognize that the effort you put forth now will provide you with the background for work with the medical community.

A deep understanding of the structure and function of the human body is critical to the individual who is charged with the diagnosis and treatment of speech and language disorders. As beginning clinicians, you are already aware of the awesome responsibility you bear in clinical management. It is our firm belief that knowledge of the human body and how it works will provide you with the background you need to make informed and wise decisions. We welcome you on your journey into the world of anatomy.

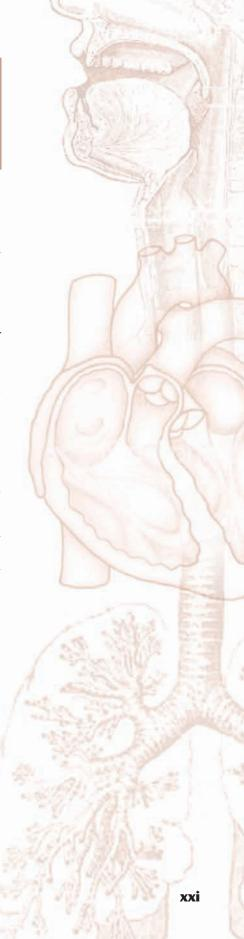



Using This Text

his text provides a sequential tour of the anatomy and physiology associated with speech, language, and hearing. It was designed with today's students in mind and provides ancillary materials that greatly enhance learning. As you read the text, realize that you will be presented with the details of anatomy first and that it is very important to master them to make these details your own. Use the elements found in the text to help guide you as you move along the path of your chosen career.

- Margin notes identify important terminology, root words, and definitions, which are highlighted in color throughout each chapter. Other important terms are boldfaced in text to indicate that a corresponding definition can be found in the Glossary. Use these terms to study and prepare for tests and quizzes.
- Clinical Notes relate a topic directly to clinical experience to emphasize the importance of anatomy in your clinical practice. Gain insight into your chosen profession by using the topics discussed for research papers, to facilitate in-class discussion, and to complete homework assignments.
- Over 100 photographs provide a real-life look at the body parts and functions you are studying. Use these pieces as reference for accuracy in describing body systems, parts, and processes. Allow yourself to be amazed by the intricacies of human anatomy!
- Over 300 illustrations, graphs, and charts provide
- visual examples of the anatomy, processes, and body systems discussed. Refer to the figures as you read the text to enhance your understanding of the specific idea or anatomical component being discussed. When reviewing for quizzes and tests, refer back to the figures for an important visual recap of the topics discussed.

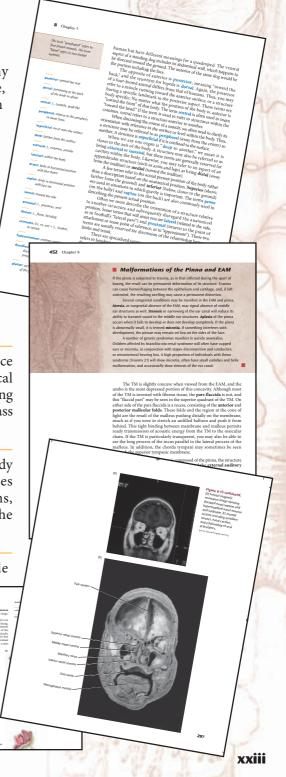

xxiv Using This Text



- Tables highlight the various components, functions, structures, and pathologies of anatomical concepts related to what you might encounter in actual practice. Use these tables for quick reference to study, and learn to relate your new anatomical knowledge to clinical experience.
- **Bulleted summaries** provide a succinct listing of the major topics covered in a chapter or chapter section. These summaries provide a great recap of the general areas that you should focus your time while reviewing for examinations.
- Muscle tables describe the origin, course, insertion, innervation, and function of key muscles and muscle groups. Use these tables to stay organized and keep track of the numerous muscles studied in each chapter.

Appendices C, D, and E provide muscle table listings for the muscles of respiration, phonation, and the face, soft palate, and pharynx. These appendices provide a great quick reference and allow you to review muscle groups for quizzes and tests.

• Chapter summaries provide comprehensive reviews of content. Important terms are boldfaced, and the summary is offset from the running text to make it easily identifiable for quick review.





- Study Questions and Answers can be completed after reading a chapter to help you identify areas you may need to re-read or focus your studying on. Complete the questions again as you review for a midterm or final examination to help keep the content fresh in your memory.
- The comprehensive list of references provided at the end of each chapter offers great sources to start your research for a paper or class project.
- You will find **useful appendices**, including an alphabetical listing of anatomical terms, useful combining forms, and listings of sensors, cranial nerves, and pathologies that affect speech production. You will also find a complete Glossary of all the boldfaced key terms found throughout the text.











How to Use StudyWARE™

StudyWARE™ includes learning activities, quizzes, animations, and an audio library of terminologies to help you study key concepts from the text and test your comprehension. By using this software, you will gain the extra practice and skills needed to master the terminology and processes discussed in the text.

Getting started is easy. Install the software by inserting the CD-ROM into your computer's CD-ROM drive and following the on-screen instructions. When you open the software, enter your first and last name so the software can store your quiz results.

The main menu follows the chapter organization of the text, which makes it easy for you to find your way around. Just click on the button for the chapter you want, then click on the activity you wish to practice.

StudyWARE™ Challenge

Use the StudyWARE™ Challenge sections at the end of each chapter to identify activities, quizzes, and animations contained in the software that are especially important for you to review.

Quizzes

StudyWARE™ acts as your own private tutor by providing you with the ability to quiz yourself for practice. Putting these quizzes to work for you is simple:

- Choose either practice or test mode. You will encounter a series of questions from the chapter. The questions are generated randomly from a bank of over 500 questions so you can practice more than once and receive different questions each time.
- Question styles include multiple choice, matching, ordering/ sorting, and fill-ins.
- Instant feedback in the practice mode tells you whether you are right or wrong and helps you learn quickly by explaining why your answer is right or wrong.

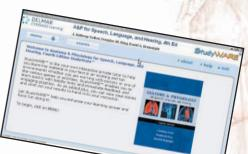



XXVIII How to Use StudyWARE™

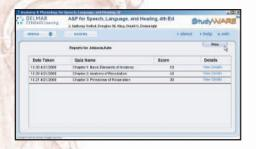

• Your test scores are saved and can be reviewed to determine the areas where extra study may be needed.

Other Learning Activities

There are numerous other terminology-related activities that test your knowledge of the hundreds of anatomical terms, pathological conditions, and communication processes discussed in the text. Use these activities to help you prepare for in-class quizzes and examinations. These activities include:

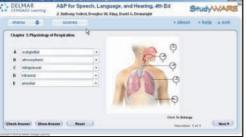

- *Flash Cards*—Instead of handwriting your flash cards, use this electronic version to easily review the terminology contained in each chapter.
- Hang Man—Using the definition as a clue, guess the correct term.
- *Crossword Puzzles*—Using the definition, figure out the correct term to solve the puzzle.

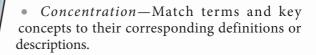

- *Championship Game*—A jeopardy-style quiz game that can be played solo or with a partner.
- Labeling—Test your knowledge of anatomy by matching the label to its correct location on an image.

Animations

Animations are provided to reinforce your comprehension of the concepts discussed within the text. These animations are especially beneficial when you are struggling to understand a particular process or concept. The animations provided to you include:

- Process of hearing
- Process of phonation
- Process of respiration

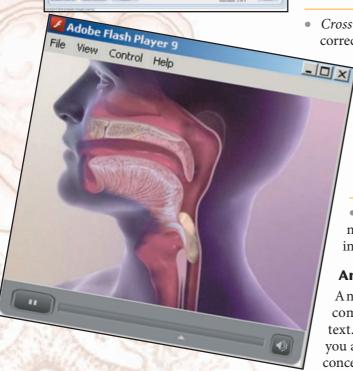

- Process of vision
- Process of neurotransmitter release and binding
- Anatomy of a cell
- Coup/countercoup
- Process of swallowing
- Skin
- Body planes

Medical Terminology Audio Library

This audio library is provided to you as an added bonus to help you become a true master of the content. Use the library to listen to the correct pronunciation of many of the terms described in the text. The library also contains many terms that you may encounter in your clinical experience, especially if you choose to work in a medical setting. The terms are organized by body system, or you can search for a specific term. The library also provides a corresponding definition for each term.

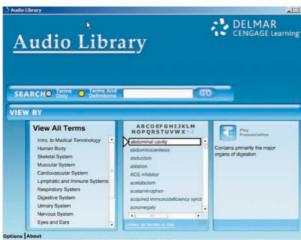

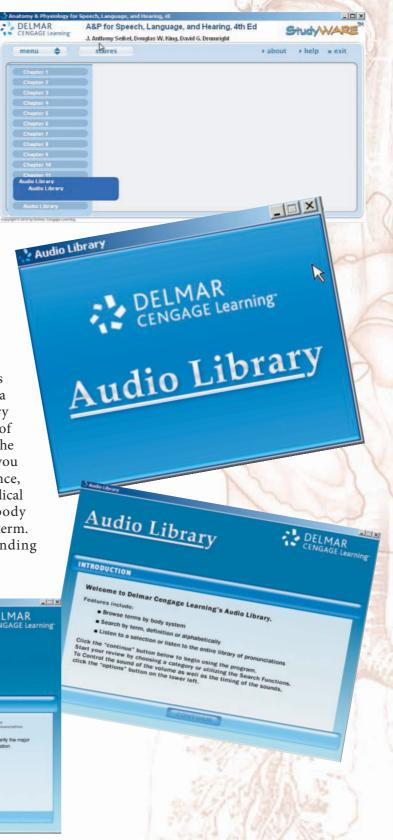



Overview of the Text

e have organized the text around the four "classic" systems of speech: the respiratory, phonatory, articulatory/resonatory, and nervous systems. The respiratory system (involving the lungs) provides the "energy source" for speech, whereas the phonatory system (involving the larynx) provides voicing. The articulatory/resonatory system modifies the acoustic source provided by voicing (or other gestures) to produce the sounds we acknowledge as speech. The articulatory system also serves the mastication (chewing) and deglutition (swallowing) function, an increasingly important area within the field of speech-language pathology. The nervous system lets us control musculature, receive information, and make sense of the information. Finally, the auditory mechanism processes speech and nonspeech acoustic signals received by the listener who is trying to make sense of her or his world.

There are few areas of study where the potential for choking on detail is greater than in the discipline of anatomy. Our desire with this text and the accompanying software lessons is to provide a stable foundation upon which detail may be learned. In the text, we have tried to provide you with an introductory section that sets the stage for the detail to follow, and we try to bring you back to a more global picture with summaries. We have also provided derivations of words where we thought it would help you to remember technical terms.

ANATESSE Software Labs

We have created a series of software labs (ANATESSE CD-ROM) that give you the opportunity to examine structures and functions of the speech mechanism in the more flexible environment of the personal computer. The ANATESSE software is keyed to the text, reinforcing identification of the structures presented during lecture, but more importantly illustrating the function of those structures. We've included an icon in the margin of the text as an indication that you'll find a lesson on the ANATESSE software that supports the topic under discussion.

Whenever you see this icon in the text, you can go to your ANATESSE CD-ROM to examine speech physiology through the interactive manipulation of the structures under study, learning the relationship of the parts and how they function together. The ANATESSE software labs are self-paced, and there are frequent quizzes to help you examine the effectiveness of your study habits. If you spend two or three half-hour sessions per week with the ANATESSE software, you will get

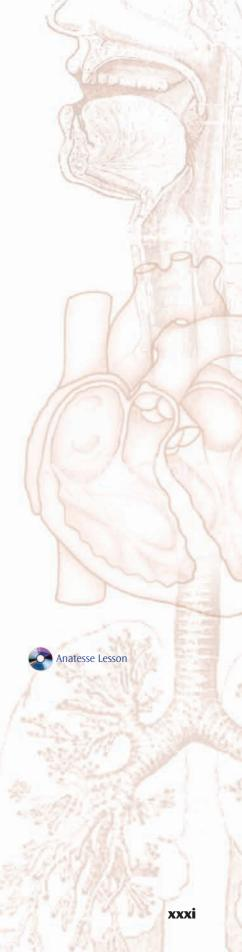

the greatest benefit from your classes and readings. The software will also prove a great refresher in preparing for quizzes and examinations. We continue to fine-tune ANATESSE in response to the very relevant comments from learners, and hope that these materials serve you as well as they have served our students.

How To Use This Instructional Package

We feel that experience is the key to understanding. In the text, we will periodically take you on a guided tour of your own body and its functions. If you take advantage of these "tours," you will get a chance to experience the phenomena under study, setting the stage for a deeper understanding of the processes.

We have found that anatomy is not a "spectator sport"; learning is greatly enhanced through active participation. Your understanding of the anatomy and physiology of speech will be greatly enhanced through the interactive ANATESSE software labs as you solidify the concepts of anatomy and physiology presented through the text.

As clinicians, you want the insight of clinical details, and we have provided Clinical Notes within the text to broaden your appreciation of the importance of anatomy in your clinical practice. We have included tables of relevant pathologies that you will come across in your practice. We have also included an appendix with a sampling of the speech, language, and hearing disorders arising from physical malformation, illness, or trauma to the systems you will be studying. We hope that these elements of the text inspire you to a lifetime study of the organic components of your field.

We have attempted to facilitate your work with terminology. Anatomy has its own vocabulary, and you will make it yours before the course is through. As new terms are presented in text, they are highlighted in boldface type and defined on the same page. The glossary at the end of your text includes a pronunciation guide for some of the more challenging words.

If you supplement your reading with the relevant computer lessons, you will have provided yourself with the best opportunity to gain the insight you are seeking. We hope that this text and the accompanying ANATESSE software serve you well in your career as speech-language pathologists and audiologists.

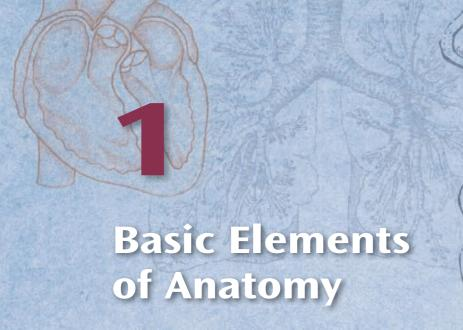

he study of the human body and its parts has a long and rich tradition. Although students of anatomy must still rely on their powers of observation, the task faced by the first anatomists was even more daunting. The modern study of anatomy and physiology is performed with myriad instruments and techniques, but our colleagues from earlier times were not so blessed. If you listen closely, you will hear the echoes of the early anatomists' voices as you, at times, struggle with terminology that seems foreign and confusing. It is then that you should open your medical dictionary to see for yourself the roots of the words that seem confusing. The fact that the terminology remains in our lexicon indicates the accuracy with which our academic ancestors studied their field, despite extraordinarily limited resources.

In this chapter, we will provide some basic elements to prepare you for your study of the anatomy and physiology of speech, language, and hearing. To do this, we will provide a broad picture of the field of anatomy and then introduce you to the basic tissues that make up the human body. When tissues combine to form structures, those structures must bind together to form a functioning body; therefore, we will discuss the means of connecting those parts. We will thus try to set the stage for your understanding of the new and foreign anatomical terminologies.

ANATOMY AND PHYSIOLOGY

The term **anatomy** refers to the study of the structure of an organism. At one time it referred to the actual **dissection** or cutting of parts of the organism, but over time has evolved to encompass a field of

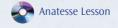

anatomy: Gr., anatome, dissection

dissect: L., dissecare, to cut up

physiology: Gr., physis, nature + logos, study

gross anatomy: study of the body and its parts as visible without the aid of microscopy

microscopic anatomy: study of the structure of the body by means of microscopy

surface anatomy: study of the body and its surface markings as related to underlying structures

developmental anatomy: study of anatomy with reference to growth and development from conception to adulthood

pathological: Gr., pathos, disease + logos, study

pathological anatomy: study of parts of the body with respect to the pathological entity

comparative anatomy: study of homologous structures of different animals

respiratory physiology: the study of function in respiration

cytology: Gr., kytos, cell + logos, study

histology: Gr., histos, web; tissue + logos, study

osteology: Gr., osteon, bone + logos, study

myology: Gr., mys, muscle + logos, study

arthrology: *Gr., arthron, joint* + *logos, study*

angiology: Gr., angio, blood vessels + logos, study

neurology: Gr., neuron, sinew; nerve + logos, study Physiology is the study of the function of the living organism and its parts, as well as the chemical processes involved. As science and technology advanced, subspecializations of both anatomy and physiology arose. Applied anatomy, also known as clinical anatomy, entails the application of anatomical study for the diagnosis and treatment of disease, particularly as it relates to surgical procedures. Descriptive anatomy, also known as systematic anatomy, involves the description of individual parts of the body without reference to disease conditions. Descriptive anatomy views the body as a composite of systems that function together.

Gross anatomy studies structures visible without the aid of microscopy, while **microscopic anatomy** examines structures not visible to the unaided eye. **Surface anatomy** is the study of the form and structure of the surface of the body, especially with reference to the organs beneath the surface. **Developmental anatomy** deals with the development of the organism from conception to adulthood.

When your study turns to the pathological entity, you will have entered the domain of **pathological anatomy**. Quite often in anatomy and physiology comparisons are made across species boundaries, because, among other things, knowledge of similarities and differences across the animal kingdom gives insight into the utility of different animal models of research. This study, **comparative anatomy**, provides that information.

Physiology has undergone a similar change as technology has been refined. Examination of physiological processes may entail the use of a range of methods, from fairly simple methodologies, such as those measuring forces exerted by muscles, to the highly refined **electrophysiological** techniques that measure the electrical activity of single cells or groups of cells, including muscle and nervous system tissues. Indeed, the audiologist will be particularly interested in auditory electrophysiological procedures that measure the electrical activity of the brain caused by auditory stimuli (**evoked auditory potentials**). **Respiratory physiology** is concerned with all processes involved in breathing.

You will sample the fruits of many of these areas during your study of anatomy. We rely heavily on descriptive anatomy to guide our understanding of the physical mechanisms of speech and to aid our discussion of its physiology as well. We will call on pathological anatomy as we deal with the results of conditions that change how systems work. Even as we discuss these changes, we will need to call on microscopic anatomy to reveal the impact of diseases on structures invisible to the unaided eye.

We must also call on knowledge from related fields to support our understanding of anatomy and physiology. **Cytology** is the discipline that examines structure and function of cells; **histology** is the microscopic study of cells and tissues. **Osteology** is the study of structure and function of bones, while **myology** examines muscle form and function. **Arthrology** studies the joints that unite the bones, and **angiology** is the study of blood vessels and the lymphatic system. **Neurology** is the study

Teratogens

A teratogen or teratogenic agent is anything causing teratogenesis, the development of a severely malformed fetus. For an agent to be teratogenic, its effect must occur during prenatal development.

Because the development of the fetus involves the proliferation and differentiation of tissues, the timing of the teratogen is particularly critical. The heart undergoes its most critical period of development from the third embryonic week to the eighth, while the critical period for the palate begins around the fifth week and ends around the twelfth week. The critical period for neural development stretches from the third embryonic week until birth. These critical periods for development mark the points at which the developing human is most susceptible to insult. An agent destined to have an effect on the development of an organ or system will have its greatest impact during that critical period.

Many teratogens have been identified, including organic mercury (which causes cerebral palsy, mental retardation, blindness, cerebral atrophy, and seizures), heroin and morphine (causing neonatal convulsions, tremors, and death), alcohol (fetal alcohol syndrome, mental retardation, microcephaly, joint anomalies, and maxillary anomalies), and tobacco (growth retardation), to name just a few.

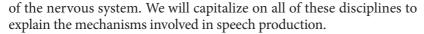

To summarize:

- **Anatomy** is the study of the structure of an organism; **physiology** is the study of function.
- Several subspecializations of anatomy interact to provide the detail required for understanding the anatomy and physiology of speech, language, and hearing.
- **Descriptive anatomy** relates the individual parts of the body to functional systems.
- Pathological anatomy refers to changes in structure as they relate to disease.
- Gross and microscopic anatomy refer to levels of visibility of structures under study.
- Developmental anatomy studies the growth and development of the organism.
- Disciplines such as cytology and histology study cells and tissues, respectively, and myology examines muscle form and function.
- **Arthrology** refers to the study of the joint system for bones, while **osteology** is the study of form and function of bones.
- **Neurology** refers to the study of the nervous system.

TERMINOLOGY OF ANATOMY

We talk about the structures in anatomy through modifying terms. Clarity of terminology lets us accurately represent structures and is of the utmost importance in the study of anatomy. Terminology also links us to the roots of this field of study. To the budding scholar of Latin or Greek, learning the terms of anatomy will be an exciting reminder of our linguistic history. To the rest of us, the terms we are about to discuss may be less easily digested but are nonetheless important.

As you prepare for your study of anatomy, please realize that this body of knowledge is extremely hierarchical. What you learn today will be the basis for what you learn tomorrow. Not only are the terms the bedrock for understanding anatomical structures, mastery of their usage will let you gain the maximum benefit from new material presented.

Parts of the Body

The human body can be defined in terms of specific regions. The **thorax** is the chest region; the **abdomen** is the region represented externally as the anterior abdominal wall. Together, these two components make up the **trunk** or **torso**. The **dorsal trunk** is the region we commonly refer to as the *back*. The area of the hip bones is known as the **pelvis**. Resting atop the trunk is the head or **caput**.

The skull consists of two components: the **cranial portion**, the part of the skull that houses the brain and its components, and the **facial part**, the part of the skull that houses the mouth, pharynx, nasal cavity, and structures related to the upper airway and mastication (chewing).

The upper and lower extremities are appended to the trunk. The **upper extremity** consists of the arm (from the shoulder to the elbow), the forearm, wrist, and hand. The **lower extremity** is made up of the thigh, leg, ankle, and foot.

Within these components of the body are six spaces, or cavities, within which organs reside. Specific neuroanatomical cavities include the cranial cavity, in which the brain resides, and the vertebral canal, within which is found the spinal cord. Within the trunk are found the thoracic cavity (housing lungs and related structures), the pericardial cavity (housing the heart), and the abdominal cavity, within which are found the structures of the digestive system. While these spaces are particularly important because of the structures they house, they may also serve as breeding grounds for infection if the cavities are violated by trauma.

Terms of Orientation

Terminology in anatomy is very important, as it lets us communicate relevant information concerning the location and orientation of various body parts and organs.

thorax: the part of the body between the diaphragm and the seventh cervical vertebra

abdomen: L., belly

In the anatomical position, the body is erect and the palms, arms, and hands face forward, as shown in Figure 1-1. Discussion of terms of direction assumes this position. Intrinsic to this discussion is the concept of axis. The body and brain (and many other structures) are seen to have axes or midlines from which other structures arise. The axial skeleton is the head and trunk, with the spinal column being the axis, while the appendicular skeleton includes the lower and upper limbs. The **neuraxis**, or the axis of the brain, is slightly less straightforward, due to morphological changes of the brain during development. The embryonic nervous system is essentially tubular, but as the cerebral cortex develops, a flexure occurs and the telencephalon (the region that will become the cerebrum) folds forward. As a result, the neuraxis takes a T-formation. The spinal cord and brain stem have dorsal and ventral surfaces corresponding to those of the surface of the body. Because the cerebrum folds forward, the dorsal surface is also the superior surface, and the ventral surface is the inferior surface. Most

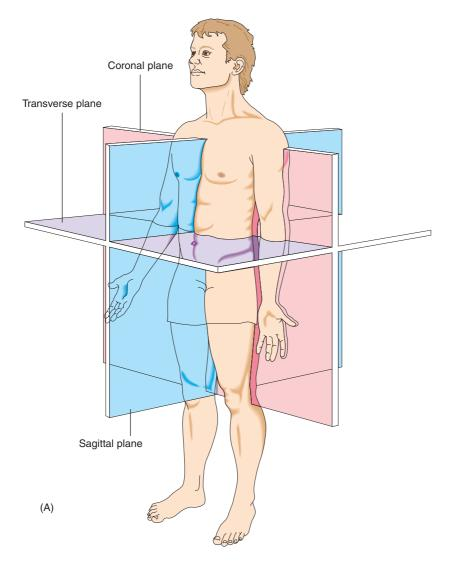

Figure 1-1. Terms of orientation. (A) Planes of orientation. (continues)

Source: Delmar/Cengage Learning

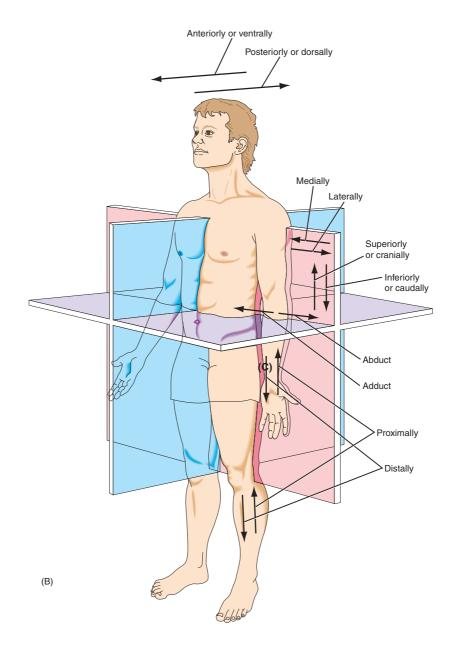

Figure 1-1 continued.
(B) Terms of movement. (continues)
Source: Delmar/Cengage Learning

anatomists avoid this confusing state by referring to the superior and inferior surfaces.

Some terms are sensitive to the physical orientation of the body (such as *vertical* or *horizontal*). Other terms (such as *frontal*, *coronal*, and *longitudinal*) refer to planes or axes of the body and are therefore insensitive to the position of the body.

With the anatomical position in mind, let us turn to planes of reference. You may think of the following planes as referring to sections of a standing body, but they are actually defined relative to imaginary axes of the body. If you were to divide the body into front and back sections, you would have produced a **frontal section** or **frontal view**. (Realize that a frontal view is the product of a frontal section, but in practice, frontal

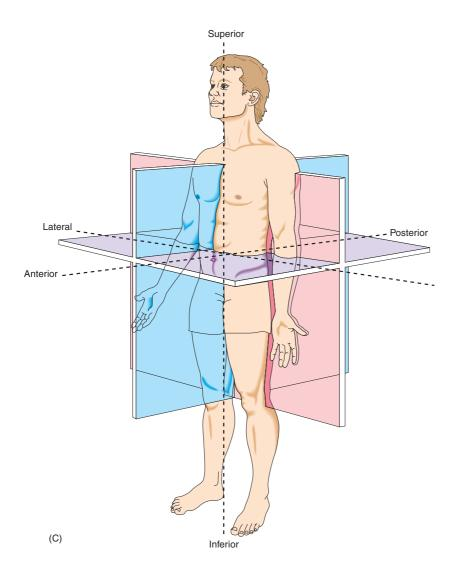

Figure 1-1 continued. (C) Terms of spatial orientation.

Source: Delmar/Cengage Learning

section often refers to the view.) However, if you cut the body into left and right halves, you would have **midsagittal sections**. A **sagittal section** is any cut that divides the body into left and right portions, and the cut is in the sagittal plane. A transverse section produces upper and lower halves of a body. Figure 1-1 illustrates these sections.

A **frontal** or **coronal section** results in front and back portions of a body and is so called because the plane is parallel to the coronal suture of the skull, which roughly divides the body in half along that axis. Recognize that these are midline sections, which provide equal halves, but sections can also be made off midline. Armed with these basic planes of reference, you could rotate a structure in space and still discuss the orientation of its parts.

The term **anterior** refers to the front surface of a body. (Those of you who play cards may remember "ante up," meaning, "put your money up front!" You may remember the term antebellum, meaning "before the war.") Ventral and anterior are synonymous for the standing sagittal: L., sagittalis, arrow-like

sagittal section: divides body or body part into right and left

coronal section: divides body into front and back halves

anterior: L., front

ventral: pertaining to the belly or anterior surface

The term "quadruped" refers to four-footed animals. The term "biped" refers to two-footed animals.

posterior: toward the rear

dorsal: pertaining to the back of the body or distal

rostral: L., rostralis, beak-like

peripheral: relative to the periphery or away from

superficial: on or near the surface

deep: further from the surface

external: L., externus, outside

internal: within the body

prone: body in horizontal position with face down

supine: body in horizontal position with face up

lateral: toward the side

proximal: L., proximus, next

flexion: L., flexio, bending

extension: *Gr., ex, out* + *L., tendere, to stretch*

hyperextension: extreme extension

dorsiflexion: flexion that brings dorsal surfaces into closer proximity (syn., hyperextension)

plantar: pertaining to the sole of the foot

human but have different meanings for a quadruped. The ventral aspect of a standing dog includes its abdominal wall, which happens to be directed toward the ground. The anterior of the same dog would be the portion including the face.

The opposite of anterior is **posterior**, meaning "toward the back," and the synonym for bipeds is **dorsal**. Again, the posterior of a four-footed animal differs from that of humans. Thus, you may refer to a muscle running toward the anterior surface, or a structure having a specific landmark in the posterior aspect. These terms are body specific: No matter what the position of the body is, anterior is "toward the front" of that body. The term **rostral** is often used to mean "toward the head." If the term is used to refer to structures within the cranium, *rostral* refers to a structure anterior to another.

When discussing the course of a muscle, we often need to clarify its orientation with reference to the surface or level within the body. Thus, a structure may be referred to as **peripheral** (away from the center) to another. A structure is **superficial** if it is confined to the surface.

When we say one organ is "deep to another," we mean it is closer to the axis of the body. A structure may also be referred to as being external or internal, but these terms are generally reserved for cavities within the body. Likewise, you may refer to an aspect of an appendicular structure (such as arms and legs) as being distal (away from the midline) or medial (toward the midline).

A few terms refer to the actual present position of the body rather than a description based on the anatomical position. **Superior** (above, farther from the ground) and **inferior** (below, closer to the ground) are used in situations in which gravity is important. The terms **prone** (on the belly) and **supine** (on the back) are also commonly used in describing the present actual position.

Often we must describe the orientation of a structure relative to another structure and subsequently disregard the anatomical position. Some terms that will assist you are **lateral** (related to the side, as in football's "lateral pass") and **proximal** (nearest to the point of attachment or some point of reference, as in "approximate"). These two terms are usually reserved for discussion of the relationship between limbs and trunk.

There are specialized terms associated with movement. **Flexion** refers to bending at a joint, usually toward the ventral surface. That is, flexion usually results in two ventral surfaces coming closer together. Thus, sit-ups would be an act of flexion, because you are bending at the waist. **Extension** is the opposite of flexion, being the act of pulling two ends farther apart. Again, having completed a sit-up, you return to the extended condition. **Hyperextension**, as in arching your back at the end of your sit-up, is sometimes referred to as **dorsiflexion**.

Use of flexion and extension with reference to feet and toes is a little more complex. **Plantar** refers to the sole of the foot, the flexor surface. If you rise on your toes, you are extending your foot, but the gesture is reasonably referred to as **plantar flexion**. A **plantar grasp reflex** would be one in which stimulation of the sole of the foot causes the toes of the feet to "grasp." The term **dorsiflexion** may be used to

denote elevation of the dorsum (upper surface) of the foot. You may turn the sole of your foot inward, termed inversion. A foot turned out is in eversion.

The term **palmar** refers to the palm of the hand, that is, the ventral (flexor) surface. The side opposite the palmar side is the dorsal side. If the hand is rotated so that the palmar surface is directed inferiorly, it is **pronated** (remembering that in the prone position one is lying on his or her stomach or ventral surface). **Supination** refers to rotating the hand so that the palmar surface is directed superiorly. A palmar **grasp reflex** is elicited by lightly stimulating the palm of the hand. The response is to flex the fingers to grasp.

These and other useful terms and their definitions may be found in Appendixes A and B at the end of the book, as well as in the Glossary. A good medical dictionary will be another invaluable aid in the process of sorting out anatomical terminology.

The names of muscles, bones, and other organs were mostly set down at a time in history when medical people spoke Latin and Greek as universal languages. The intention was to name parts unambiguously rather than to make things mysterious. Many of the morphemes left over from Latin and Greek are worth learning separately. When you come across a new term, you will often be able to determine its meaning from these components. For instance, when a text mentions an "ipsilateral" course for a nerve tract, you can see "ipsi" (same) and "lateral" (side) and conclude that the nerve tract is on the same side as something else. Your study of the anatomy and physiology of the human body will be greatly enhanced if it includes memorization of some of the basic word forms found in the appendixes.

While you are studying the nomenclature of the field, do not let the plurals get you down. Fortunately, Latin is a well-organized language with a few general rules that will assist you in sorting through terminology. If a singular word ends in a, the plural will most likely be ae (pleura; pleurae). If a word ends in us (such as locus), the plural will be i. When the singular form ends in um (as in datum or stratum), the plural will have *a* ("data" or "strata").

Often you can feel comfortable using the Anglicized version ("hiatuses," but never "datas"), but do not assume everyone will. Many combined forms involve a possessive form, denoting ownership (the genitive case, in linguistic jargon): "corpus"—body; "corporum" of the body.

The English pronunciation of these forms is unfortunately less predictable; the dictionary often does not agree with the pronunciations common among medical personnel.

In summary:

- The axial skeleton consists of the trunk and head, whereas the appendicular skeleton comprises the upper and lower extremities.
- The **trunk** consists of the abdominal and thoracic regions.
- Anatomical terminology is the specialized set of terms used to define the position and orientation of structures.

inversion: *L., in, in + versio, to turn* eversion: L., ex, from; out + versio, to turn palmar: pertaining to the palm of the hand **pronate:** to place in the prone position

supinate: to place in the supine

position

ipsi: same

- A **frontal section** is one in which there are front and back halves, whereas a **sagittal section** divides the body into right and left halves.
- A **transverse section** divides the body into upper and lower portions.
- **Anterior** and **posterior** refer to the front and back surfaces of a body, respectively, as do **ventral** and **dorsal** for the erect human.
- Superficial refers to the surface of a body, while peripheral and deep, respectively, refer to directions toward and away from the surface.
- **Distal** and **medial** refer to being away from and toward the midline of a free extremity, respectively.
- **Superior** refers to an elevated position, whereas **inferior** is closer to the ground.
- **Prone** and **supine** refer to being on the belly and back, respectively.
- Lateral refers to the side, **proximal** refers to a point near the point of attachment of a free extremity, and distal refers to a point away from the root of the extremity.
- **Flexion** and **extension** refer to bending at a joint. Flexion refers to bringing ventral surfaces closer together and extension is moving them farther apart.
- **Plantar** refers to the sole of the foot, while **palmar** refers to the palm of the hand. Both are ventral surfaces.

In the sections that follow, we will present the building blocks of the physical system you are preparing to study. These blocks include the basic tissues, organs, and structures made up of these tissues and the systems made up of the organs. Let us turn our attention to the basic elements of which all bodies are composed.

BUILDING BLOCKS OF ANATOMY: ORGANS, TISSUES, AND SYSTEMS

Organs

The body is composed of cells, living tissue that contains a nucleus and a variety of cellular material specialized to the particular function of the individual cell. Cells differ based on the type of **tissue** they comprise. Our study of anatomy will focus on muscle cells, nerve cells, and bone cells, as these cells combine to form the structures involved in speech and hearing. Four basic tissues constitute the human body, and variants of these combine to make up the structures of the body. These are epithelial, connective, muscular, and nervous tissue. These tissues have numerous subclasses, as shown in Table 1-1. Let us look at each tissue in turn.

tissue: L., texere, to weave

Table 1-1. Tissue types.

I. Epithelial

A. Simple Epithelium: Single layer of cells

Squamous (pavement) epithelium: Single layer of flat cells; linings of blood vessels, heart, alveoli, lymphatic vessels.

Cuboidal (cubical) epithelium: Cube-shaped; secretory function in some glands, such as thyroid.

Columnar epithelium: Single layer, cylindrical cells; inner lining for stomach, intestines, gall bladder, bile ducts.

Ciliated epithelium: Cylindrical cells with cilia; lining of nasal cavity, larynx, trachea, bronchi.

B. Compound Epithelium: Different layers of cells

Stratified epithelium: Flattened cells on bed of columnar cells; epidermis of skin, lining of mouth, pharynx, esophagus; conjunctiva.

Transitional epithelium: Pear-shaped cells; lining of bladder, etc.

C. Basement Membrane (baseplate)

Made predominantly of collagen; underlies epithelial tissue; serves stabilizing and other functions, including joining epithelial and connective tissues.

II. Connective

- A. Areolar: Elastic; supports organs, between muscles.
- **B.** Adipose: Cells with fat globules; between muscles and organs.
- **C. White Fibrous:** Strong, closely packed; ligaments binding bones; periosteum covering bone; covering of organs; fascia over muscle.
- **D. Yellow Elastic:** Elastic; in areas requiring recoil, such as trachea, cartilage, bronchi, lungs.
- **E. Lymphoid:** Lymphocytes; make up lymphoid tissue of tonsils, adenoids, lymphatic nodes.
- F. Cartilage: Firm and flexible.
 - Hyaline cartilage: Bluish white and smooth; found on articulating surfaces of bones, costal cartilage of ribs, larynx, trachea, and bronchial passageway.
 - 2. Fibrocartilage: Dense, white, flexible fibers; intervertebral disks, between surfaces of knee joints.
 - 3. Yellow (elastic) cartilage: Firm elastic; pinna, epiglottis.
- **G. Blood:** Corpuscles (cells: red, white), platelets, blood plasma.
- H. Bone: Hardest connective tissue.
 - 1. Compact bone: Has haversian canal, lamellar structure.
 - 2. Cancellous (spongy) bone: Spongy appearance, larger haversian canal, red bone marrow producing red and white blood cells and plasma.

III. Muscular

- A. Striated: Skeletal, voluntary.
- **B. Smooth:** Muscle of internal organs, involuntary.
- C. Cardiac: Combination of striated and smooth, involuntary.

IV. Nervous

- A. Neurons: Transfer information; communicating tissue.
- B. Glial Cells: Nutrient transfer; blood-brain barrier.

Tissues

Epithelial Tissue

Epithelial tissue refers to the superficial (outer) layer of mucous membranes and the cells constituting the skin. The hallmark of epithelial tissue is its shortage of intercellular material. This is in contrast to bone, cartilage, and blood, all of which have significant quantities of intercellular matter. The absence of intercellular material lets the epithelial cells form a tightly packed sheet, a protective quality. There may be many layers of epithelium. We are most familiar with the surface covering of the human body, but epithelial tissue lines nearly all of the cavities of the body as well as the tubes that connect them. Some forms of epithelium are secretory (glandular epithelium) and others have cilia or hairlike protrusions that actively beat to remove contaminants from the epithelial surface (beating ciliated epithelia).

Cilia can be found throughout the body on surfaces and are unique in that they are motile, which means that their function involves movement. Cilia are found in the cavities of the respiratory passageway, within the ventricles of the brain, in the lining of the central canal in the spinal cord, as part of the olfactory receptor (sense of smell), and even in portions of the rods and cones of the retina. Ciliated tissues share a common characteristic, which is the beating behavior: They move rapidly in one direction, and more slowly in the opposite or return direction. In this manner they are able to move materials from one location to another during the slow stroke but return to their original position using a rapid stroke. This extraordinary function removes pollutant-laden mucus from the respiratory passageway and moves molecules of materials onto (and off of) the surface of an olfactory sensor. While this may seem at first glance to be an esoteric discussion, realize that the same motile elements that drive cilia to move "gunk" from the lungs also provide the most exciting discovery in the last decade in hearing science, which is the active movement of the outer hair cells of the cochlea in response to sound stimulation!

A **baseplate** or **basement membrane** made predominantly of collagen underlies epithelial tissue, serving a number of functions, depending on the location of the epithelium. Basement membrane may act as a filter (for instance, in the kidneys) or stabilize the epithelial tissue (as in the juncture of connective tissue with epithelium). The basement membrane is important in the process of directing growth patterns for epithelial cells.

The role of epithelial tissue is to provide a barrier to some material. For instance, the surface epithelium we know as "skin" is an amazing barrier to hostile agents in the environment (although it is not impermeable, particularly to modern solvents, many of which can pass quickly through the epithelial barrier). Epithelia can protect skin from dehydration and leakage of fluid. Specialized versions of epithelia can also have a secretory function (such as secreting epithelia that make up glands), or serve as sensory elements, such as the sensory epithelia of the olfactory system (sense of smell).

Connective Tissue

Connective tissue is perhaps the most complex of the categories, being specialized for the purposes of support and protection. Unlike epithelium, connective tissue is composed predominantly of intercellular material, known as the **matrix**, within which the cells of connective tissue are bound. Connective tissue may be solid, liquid, or gel-like. The matrix is the defining property of a specific connective tissue.

Areolar tissue, also referred to as loose connective tissue, is supportive in nature. This elastic material is found between muscles and as a thin, membranous sheet between organs. It fills the interstitial space between organs, and its fibers form a mat or weave of flexible collagen. Adipose tissue is areolar tissue that is highly impregnated with fat cells. **Lymphoid tissue** is specialized connective tissue found in tonsils and adenoids.

Fibrous tissue binds structures together and may contain combinations of fiber types. White fibrous tissue is strong, dense, and highly organized. It is found in ligaments that bind bones together, as well as in the fascia that encases muscle, as will be described shortly. Yellow elastic tissue is found where connective tissue must return to its original shape after being distended, such as in the cartilage of the trachea or bronchial passageway. **Collagenous** and **reticular fibers** provide a flexible structure to fibrous connective tissue, while elastic fibers provide recoil to this tissue where needed.

Cartilage is a particularly important tissue because it has unique properties of strength and elasticity. The tensile strength of cartilage keeps the fibers from being easily separated when pulled, while the **compressive strength** lets it retain its form by being resistant to crushing, compressing forces. Hyaline cartilage is smooth and has a glassy, blue cast. It provides a smooth mating surface for the articulating surfaces of bones, as in the cartilaginous portion of the rib cage, constituting the larynx, trachea, and bronchial passageway. Fibrocartilage contains collagenous fibers, providing the cushion between the vertebrae of the spinal column, as well as the mating surface for the temporomandibular joint between the lower jaw and the skull. Fibrocartilage acts as a shock absorber and provides a relatively smooth surface for gliding. Yellow (elastic) cartilage has less collagen, endowed rather with elastic fibers. It is found in the pinna, nose, and epiglottis.

You might be surprised to know that **blood** is connective tissue. The fluid component of blood is called plasma, and blood cells (including red and white corpuscles) are suspended in this matrix. The blood cells arise from within the marrow of another type of connective tissue, bone.

Bone is the hardest of the connective tissues. The characteristic hardness of bone is a direct function of the inorganic salts that make up a large portion of bone. Bone is generally classified as being compact or spongy. Compact bone is characterized microscopically by its lamellar or sheetlike structure, whereas **spongy** bone looks interstitial: L., interstitium, space or gap in tissue

porous. Spongy bone contains the marrow that produces red and white blood cells as well as the blood plasma matrix.

The protective function of connective tissue is played out by several different classes of cells. **Fibroblasts** are responsible for production of the extracellular matrix, so are able to synthesize and secrete protein. Another important function of fibroblasts is wound repair: Fibroblasts infiltrate a wound site and lay down a matrix, which becomes infiltrated with vascular supply to become granulations. In this manner, the wound area is closed and sealed, and blood supply is restored to the wound region. The matrix will ultimately contract as a result of contractile properties of the fibroblast, at least partially closing the wound area.

Macrophages are another very important class of "healing" connective tissue. They are responsible for collection of waste or necrotic (dead) tissue. Macrophages engulf bacteria and dead tissue, and digest them by secreting soluble proteins. The process of digestion and removal of dead tissue is a critical stage preceding regeneration of tissue. We will return to this topic when we discuss tissue regeneration within the nervous system!

Two other important protective cells types include lymphocytes and mast cells. B-lymphocytes arise from bone marrow and are stimulated to proliferate within lymph tissue by the presence of foreign matter. They ultimately generate and secrete antibodies to defend against the viral attack. T-lymphocytes also arise from bone marrow but end up in the thymus. Their proliferation is stimulated by viruses, and their job is to seek and destroy viral agents. Mast cells are found in loose connective tissues and some organs. They provide the "first response" to irritation, namely inflammation. Apparently the inflammation of connective tissues promotes migration of other cells to the damaged site for protective purposes. This protective function can go awry, as seen in anaphylactic shock, which is a runaway hypersensitive inflammatory reaction.

Muscle Tissue

Muscle is specialized contractile tissue. Although the connective tissues discussed previously have important supportive roles, they have no ability to contract. Muscle fibers are capable of being stimulated to contract.

Muscle is generally classified as being striated, smooth, or cardiac (see Figure 1-2). **Striated** muscle is so called because of its striped appearance on microscopic examination. Striated muscle is known as **skeletal muscle** as well, because it is the muscle used to move skeletal structures. Likewise, it is known as **voluntary** or **somatic muscle**, because it can be moved in response to conscious, voluntary processes. This is in contrast to **smooth** muscle, which includes the muscular tissue of the digestive tract and blood vessels. Smooth muscle is generally sheetlike, with spindle-shaped cells. **Cardiac muscle** is composed of cells that interconnect in a net-like fashion. Smooth and cardiac muscle are generally outside of voluntary control,

Muscle function is described in Chapter 12.

striated: L., stria, striped; streaked

somatic: Gr., soma, body

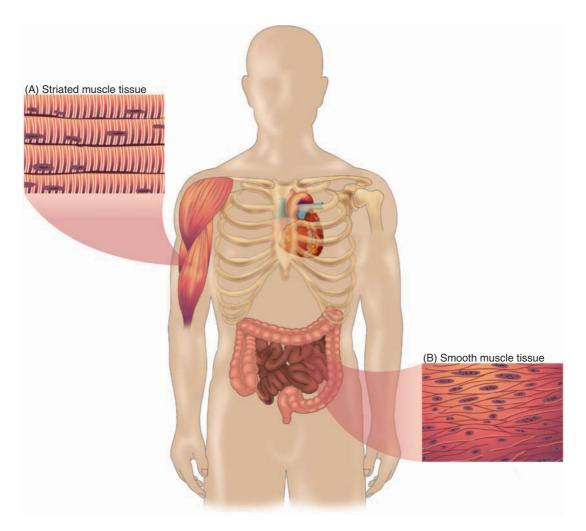

Figure 1-2. Striated (A) and smooth muscle (B). Source: Delmar/Cengage Learning

relegated to the autonomic or involuntary nervous system, which will be discussed in Chapter 12.

Nervous Tissue

Nervous tissue is highly specialized communicative tissue. Nervous tissue consists of **neurons** or nerve cells that take on a variety of forms. The function of nervous tissue is to transmit information from one neuron to another, from neurons to muscles, or from sensory receptors to other neural structures.

To summarize:

- Four basic tissues constitute the human body: epithelial, connective, muscular, and nervous.
- Epithelial tissue includes the surface covering of the body and linings of cavities and passageways.

autonomic: Gr., autos, self + nomos, law; self-regulating

Nervous tissue structure is described in Chapter 11.

- Connective tissue varies as a function of the intercellular material (matrix) surrounding it.
- Areolar connective tissue is loose and thin. Adipose tissue is areolar tissue with significant fat deposits.
- White **fibrous connective** and **yellow elastic tissues** are found in ligaments, tendons, and cartilage.
- Cartilage has both tensile and compressive strength and is elastic (fibers of cartilage resist being torn apart or crushed, and cartilage tends to return to its original shape upon being deformed).
- **Hyaline cartilage** is smooth, while fibrocartilage provides a collagenous cushion between structures.
- Yellow cartilage is highly elastic.
- **Blood** is a fluid connective tissue, whereas **bone** is a highly dense connective tissue.
- Muscle is the third type of tissue, consisting of voluntary (striated), **involuntary** (smooth), and **cardiac** muscle.
- **Nervous tissue** is specialized for communication.

Tissue Aggregates

The basic body tissues (epithelial, connective, muscular, and nervous) are used to form larger structures. For instance, organs are aggregates of tissue with **functional unity**, by which we mean that the tissues of the organ all serve the same general purpose. In the same sense, we speak of **muscles** (such as the diaphragm) as being structures made up of muscular tissue, and the muscles must be attached to bone or cartilage in some fashion. Let us examine some of the larger organizational units.

Fascia. As mentioned in the previous section, *fascia* surrounds organs, being a sheetlike membrane that may be either dense or filmy, thin or thick. Striated muscle is surrounded by **perimysium**, fascia sufficiently thick that the muscle cannot be seen clearly through it.

Ligaments. The term **ligament** refers specifically to "binding." **Visceral** ligaments bind organs together or hold structures in place. Skeletal **ligaments** must withstand great pressure, as they typically bind bone to bone. To achieve this, the connective tissue fibers course in the same direction, giving ligaments great tensile strength. Most ligaments have little stretch, although some (such as the posterior spinal cord ligaments) are endowed with elastic fibers to permit limited stretching. Ligaments that stretch appear yellow, while inelastic ligaments have a white cast.

Tendons. Tendons provide a means of attaching muscle to bone or cartilage (see Figure 1-3). The fibers of tendons are arrayed longitudinally (as opposed to interwoven or matted), giving them great

organs: tissue of the body with functional utility

fascia: L., band

ligament: L., ligamentum, a band

viscera: L., body organs

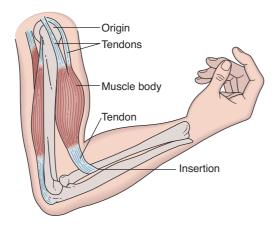

Figure 1-3. Tendon attaching muscle to bone.

Source: Delmar/Cengage Learning

tensile strength but reduced compressive strength. Because tendon is actually part of the muscle, it always binds muscle to another structure (typically bone), attaching to the connective tissue of that skeletal structure. Tendons tend to have the **morphology** (or form) of the muscles they serve. Compact, tubular muscles tend to have long, thin tendons. Flat muscles, such as the diaphragm, will have flat tendons. The microscopic structure of a tendon makes it quite resistant to damage. Because the collagenous fibers intertwine, the forces placed on the tendon are distributed throughout the entire bundle of fibers.

When a tendon is sheetlike, it is called an **aponeurosis**. Aponeuroses greatly resemble fascia, but are much denser. In addition, an aponeurosis will retain the longitudinal orientation of the connective tissue fibers, whereas fascia are made up of matted fibers.

The dense packing of longitudinal fibers makes tendons quite strong. A tendon can withstand pulling of more than 8,000 times the stretching force that a muscle the same diameter can. In fact, the tendon for a given muscle will be able to withstand at least twice the pulling force of the muscle itself. That is to say, a sudden pull on a muscle will damage the muscle itself or the musculo-tendinous junction well before the tendon itself is actually damaged.

Bones. Bones and cartilage have an interesting relationship. Developing bone typically has a portion that is cartilage, and all bone begins as a cartilaginous mass. Many points of **articulation** or joining between bones are comprised of cartilage, because cartilaginous surfaces are smoother and glide across each other more freely than surfaces of bone. Likewise, cartilage will replace bone where elasticity is beneficial. We will see this in the cartilaginous portion of the rib cage (Chapter 2), in the cartilage of the larynx (Chapter 4), and in the nasal cartilages (Chapter 6). As cartilage becomes impregnated with inorganic salts, it begins to harden, ultimately becoming bone.

Bones provide rigid skeletal support and protect organs and soft tissues. Thirty percent of a bone is collagen, providing great tensile strength. The rigidity and compressive strength of bone tissue comes **morphology:** Gr., morphe, form + mys, muscle

aponeurosis: *Gr., apo, from* + *neuron, nerve; tendon*

Cartilage becomes quite important as we discuss the respiratory system (Chapter 2), the phonatory system (Chapter 4), and the articulatory/ resonatory system (Chapter 6).

articulation: the point of union between two structures



Osteoporosis

Osteoporosis is a condition wherein bone becomes increasingly porous due to loss of calcium. The reduction in calcium may be the result of aging or may arise from vitamin D deficiency, as in osteomalacia. Loss of calcium may also arise from disuse, as found in individuals confined to bed during illness. Individuals with osteoporosis are particularly susceptible to bone fractures arising from what would be considered normal application of force. The elderly individual who has fallen and broken a hip may actually have broken the hip prior to the fall. An individual with osteoporosis may break ribs while coughing.

Osteoporosis may be localized, as seen in the bones of the skull in **Paget's disease** (osteitis deformans).

from the even greater proportion of calcium deposited within it. Indeed, bones of the aged become more susceptible to compression as a result of loss of calcium through aging.

Bones are broadly characterized by length (long or short) or shape (flat), or generally as having irregular morphology. The periosteum (fibrous membrane covering of a bone) extends along its entire surface, with the exception of regions endowed with cartilage. This outer periosteum layer is most tightly bound to the bone at the tendinous junctures. Although the outer periosteum layer is tough and fibrous, the inner layer of periosteum contains cells that facilitate bone repair, fibroblasts.

Blood cell production occurs within the cavities of the spongy bone trabeculae (trabeculae are supporting "beams" of a structure). As you can see from Figure 1-4, the cavities within the spongy bone are well protected by the compact bone. Notice the periosteum bound to the compact bone, and the blood supply to the entire bony structure.

Bone growth and development stand as a classic example of "use it or lose it." The density of a bone and its conformation are directly related to the amount of force placed on the bone. Use of muscles actually causes bone to strengthen and become more dense in regions stressed by that activity. Males tend to have greater muscle mass than females, and the bones of males often have more readily identifiable landmarks.

Joints. The union of bones with other bones, or cartilage with other cartilage, is achieved by means of **joints** (see Figure 1-5). Joints take a variety of forms. Generally, joints are classified based on the degree of movement they permit: high mobility (**diarthrodial joints**), limited mobility (**amphiarthrodial**), or no mobility (**synarthrodial**) (see Table 1-2). The joints are classified in parallel form based on the primary component involved in the union between bones. Synarthrodial joints are anatomically classified as **fibrous joints**; while amphiarthrodial joints are **cartilaginous joints**; and diarthrodial joints are **synovial joints**, or joints containing synovial fluid within a joint space.

fibroblast: L., fibra, fibrous + Gr., blastos, germ

joint: L., junctio, a joining

diarthrodial: the class of joints of the skeletal system that permits maximum mobility

amphiarthrodial: the class of joints of the skeletal system that permit limited movement

synarthrodial: the class of joints of the skeletal system that permit no movement

fibrous joints: *joints that are connected by fibrous tissue*

cartilaginous joints: joints in which cartilage serves to connect two bones

synovial joints: a type of diarthrodial joint that has encapsulated fluid as a cushion

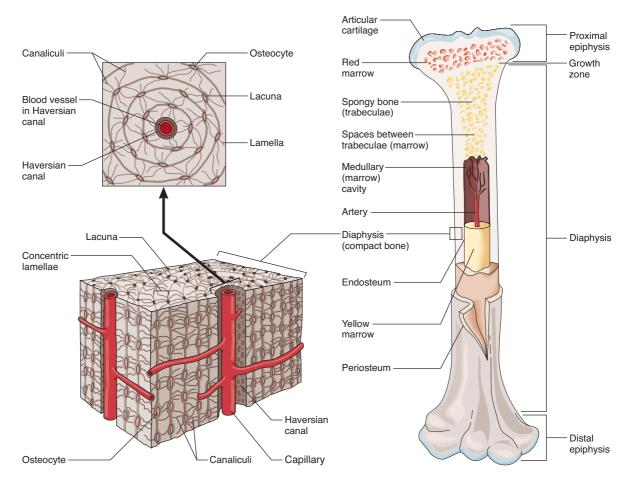

Figure 1-4. Microscopic structure of bone, revealing periosteum, haversian canals, and spongy bone trabeculae. Source: Delmar/Cengage Learning

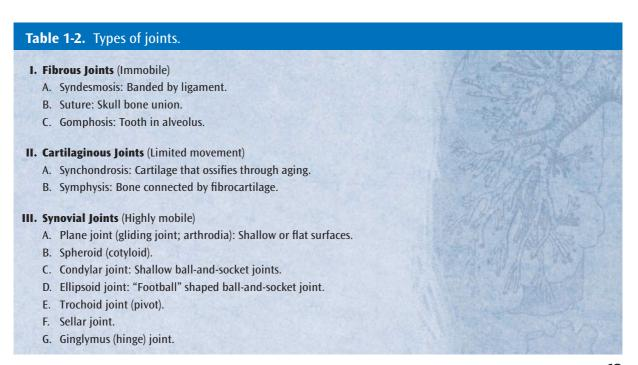

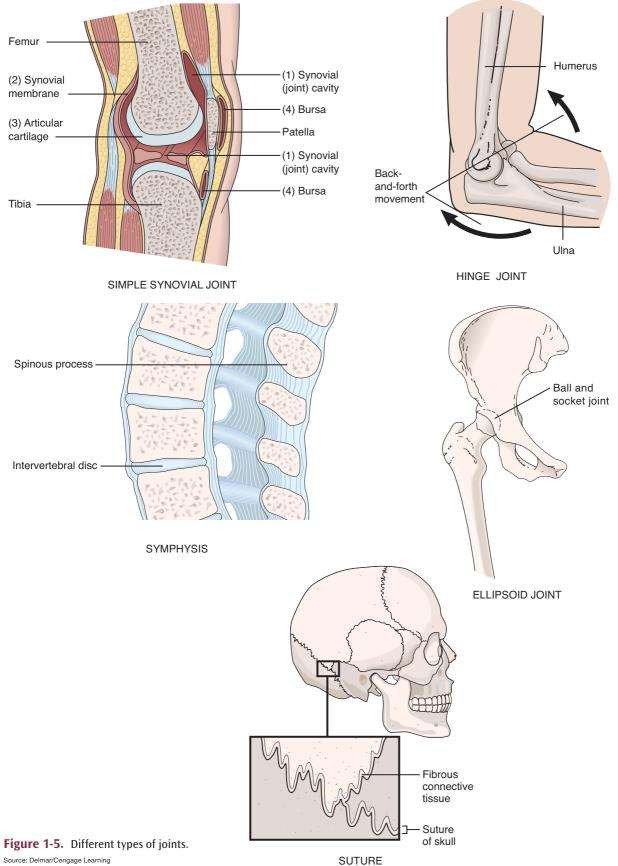

Fibrous Joints. There are two major types of fibrous or synarthrodial joints: syndesmoses and sutures. **Syndesmosis** joints are bound by fibrous ligaments but have little movement. **Sutures** are joints between bones of the skull that are not intended to move at all. The mating surfaces of the bones form a rough and jagged line that enhances the strength of the joint.

Sutures take several forms (see Figure 1-6). A serrate or dentate suture (Figure 1-6B) gains its strength from the jagged (i.e., serrated) edge that mates the two bones together. This is the type of suture found, for instance, between the two parietal bones. A squamous suture (Figure 1-6C) is one in which the two mating bones actually overlap in a "keying" formation, much like current-day joining of wood sheets. A third suture type is a **gomphosis** (Figure 1-6A), which is a hole-and-peg arrangement. A socket (alveolus) and tooth is one such joint. A final joint, the plane joint (Figure 1-6D), is simply the direct union of two edges of bone.

Cartilaginous Joints. As the name implies, cartilaginous or amphiarthrodial joints are those in which cartilage provides the union between two bones. Considering that bone arises from cartilage during development, it makes sense that in some cases cartilage would persist. In synchondrosis, the cartilaginous union is maintained, as in the junction of the manubrium sterni and the corpus sterni, although it ossifies as the individual ages. The second type of cartilaginous joint is a symphysis, as found between the pubic bones (pubic symphysis) or between the disks of the vertebral column.

Synovial Joints. The distinguishing feature of synovial or diarthrodial joints is that they all include some form of joint cavity within which is found **synovial fluid**, a lubricating substance, and around which is an articular capsule. The **articular capsule** is made up of an outer fibrous membrane of collagenous tissue and ligament to which binds the bone and an inner synovial membrane lining. Hyaline cartilage covers the surface of each bone of the joint, providing a smooth, strong mating surface.

Synovial joints are either simple or composite, depending on whether two bone surfaces are being joined or more than two, respectively. Plane synovial joints (gliding joints; arthrodial) are those in which the mating surfaces of the bone are more or less flat. Bones joined in this manner are permitted some gliding movement. Spheroid (or cotyloid) joints are reciprocal in nature (as are all but plane joints), in that one member of the union has a convex portion that mates with a concave portion of the other member. The spheroid joint is a ball-and-socket joint, in which a convex ball or head fits into a cup or cotylica. This joint permits a wide range of movement, including rotation.

Condylar joints are more shallow versions of the ball-andsocket joint, and these joints permit more limited movement. **Ellipsoid joints** capitalize on an elliptical (football-shaped) member. These joints permit a wide range of movements, but obviously not **syndesmosis:** *Gr., syndesmos, ligament* + *osis, condition*

suture: L., sutura, seam

gomphosis: Gr., bolting together

symphysis: Gr., growing together

articular capsule: the fibrous connective tissue covering of a synovial joint

cotyloid: Gr., kotyloeides, cup-shaped

condylar: Gr., kondylos, knuckle

condylar joint: a shallow balland-socket joint with limited mobility

ellipsoid joint: a shallow ball-andsocket joint in which the convex and concave elements are elliptical in shape

Figure 1-6. Sutures are immobile joints between plates of bone. (A) Gomphosis or peg suture, in which a structure such as a tooth is embedded in an alveolus or hole; (B) Dentate (serrated) suture, so called because of the jagged edge; (C) Squamous suture, in which the two plates of bone are "keyed" by means of interlocked, overlapping phalanges; and (D) Plane sutures, which involve simple edge-to-edge union between two bones.

Source: Delmar/Cengage Learning

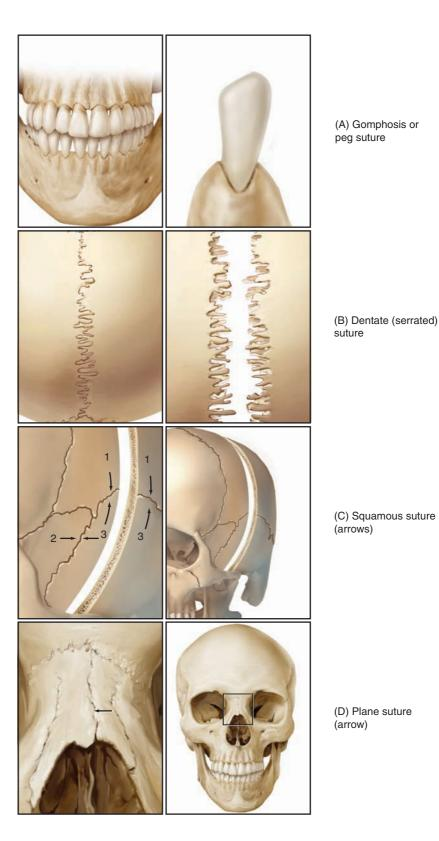

Craniosynostosis

As the infant develops, the sutures of the skull become ossified, a process called synostosis. Complete synostosis normally occurs well into childhood, but in some instances synostosis may occur prenatally. Continued normal growth of the brain, especially during the first postnatal year, places pressure on the skull. The effects of premature synostosis or craniosynostosis on skull development are quite profound. With premature sagittal synostosis, the child's head becomes peaked along the suture and elongated in back. In Apert syndrome, a genetic condition, the affected child's stereotypic "peaked head" is the result of premature closure of the coronal suture, resulting in pronounced bulging along that articulation.



rotation. A **trochoid joint** (**pivot joint**), in contrast, is designed for rotation, and little else. It consists of a bony process protruding into a space. A **saddle joint** (or **sellar joint**) is perhaps the most descriptive of the joint names. One member of the saddle joint is convex, like a saddle, while the other concave member "sits" on the saddle. A **hinge joint** (**ginglymus**) acts like the hinge of a cabinet door: One member rotates on that joint with a limited range, permitting only flexion and extension.

To summarize:

- Tissues combine to form larger structures.
- **Fascia** is a sheet-like membrane surrounding organs.
- **Ligaments** bind organs together or hold bones to bones or cartilage.
- **Tendons** attach muscle to bone or to cartilage; if a tendon is flat, it is referred to as an **aponeurosis**.
- Bones and cartilage provide the structure for the body, articulating by means of joints.
- **Diarthrodial** (synovial) **joints** are highly mobile, **amphiarthrodial** (cartilaginous) **joints** permit limited mobility, and **synarthrodial** (fibrous) **joints** are immobile.
- **Fibrous joints** bind immobile bodies together, **cartilaginous joints** are those in which cartilage serves the primary joining function, and **synovial joints** are those in which lubricating synovial fluid is contained within an articular capsule.
- Among synovial joints are plane (gliding) joints, spheroid, condylar, trochoid, sellar, and ellipsoid joints (all variants of ball-and-socket joints), as well as hinge joints.

Muscles. The combination of muscle fibers into a cohesive unit is both functionally and anatomically defined. Anatomically, muscles are bound groups of muscle fibers with functional unity. A fascia of connective tissue termed the **epimysium** surrounds muscles, and muscles are

trochoid joint: a joint consisting of a process and fossa, permitting only rotation

sellar: L., sella, Turkish saddle

sellar joint: a ball-and-socket joint in which the concave member rests on an elongated convex member (syn., sellar joint)

hinge joint: a joint that acts like a hinge, permitting only flexion and extension

ginglymus: Gr., ginglymos, hinge

epimysium: *Gr., epi, upon; over* + *mys, muscle*

See Chapter 12 for a discussion of neuromuscular function.

agonist: muscle contracted for purpose of a specific motor act (as contrasted to the antagonist)

antagonist: a muscle that opposes the contraction of another muscle (the agonist)

endowed with a tendon to permit attachment to skeletal structure. Muscles have a nerve supply to provide stimulation of the contracting bundle of tissue; muscles also have a vascular supply to meet their nutrient needs. Muscle morphology or form varies widely, depending on function. Fibers of wide, flat muscles tend to radiate from a broad point of origination to a more focused insertion. More cylindrical muscles will have unitary points of attachment on either end. In all cases, the orientation of the muscle fibers defines the region on which force will be applied, because muscle fiber can only actively shorten.

A muscle can contract to approximately one-half its original length, and thus long muscles can contract greater distances than short muscles. The diameter of a muscle is directly related to its strength, because that represents the number of muscle fibers allocated to perform the task.

The work performed by the body is widely varied between extremes of muscular effort (very little to great amounts) and extremes of muscle rate of contraction (very rapid to slow and sustained). Although muscle morphology accounts for much of the variation in function, the physical relationship between muscle and bone provides a great deal of flexibility in muscle use.

Muscles can exert force only by shortening the distance between two points and can contract only in a straight line (with the exception of sphincteric muscles). By convention, the point of attachment of the least mobile element is termed the **origin**, and the point of attachment that moves as a result of muscle contraction is termed the **insertion**. When referring to limbs, the insertion point is more distant from the body. Muscles that move a structure are referred to as agonists or prime movers, whereas those that oppose a given movement are called antagonists. Thus, an agonist for one movement may become an antagonist for the opposite movement. Muscles that stabilize structures are termed synergists.

As you can see in Figure 1-7, the points of muscle attachment have a great deal to do with how much force can be exerted by muscle contraction to achieve work. A muscle attached closer to a joint will



Neuromuscular Diseases

A host of neuromuscular conditions prey on the muscular system and the nerve components that supply it. Amyotrophic lateral sclerosis is a condition in which the motor neuron is destroyed, resulting in loss of muscle function. Myelin destruction occurs in multiple sclerosis, with manifestation of the disease varying by site of lesion. Myasthenia gravis is a condition in which the nerve-muscle junction is destroyed as a result of an immune system response. The result is weakness and loss of muscle range due to inability of the nerve and muscle to communicate.

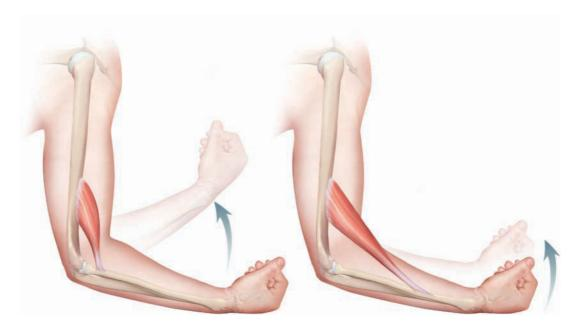

Figure 1-7. Mechanical advantage derived from point of insertion. On the left, the muscle inserts closer to the point of rotation and the movable point will undergo a greater excursion on contraction of the muscle. On the right, the muscle is attached a greater distance from the point of rotation so that the bone will move a smaller distance, but the muscle is capable of exerting greater force in the direction of movement.

Source: Delmar/Cengage Learning

move the bone farther and faster than the one attached farther from the joint. In contrast, the muscle farther from the joint will be able to exert more force through its range, because of the leverage advantage. Thus, the more distally placed muscle will have an advantage for lifting, while the muscle closer to the joint will provide greater range to the bone to which it is attached.

Muscles are **innervated** or supplied by a single nerve. In-nervation can be sensory (generally termed **afferent**) or excitatory (**efferent**) in nature. A **motor unit** consists of one efferent nerve fiber and the muscle fibers to which it attaches. Every muscle fiber will be innervated. In addition, muscles have sensory components providing information to the central nervous system concerning the state of the muscle.

To summarize:

- Muscle is contractile tissue, with muscle bundles capable of shortening to about half their length.
- The point of attachment with the least movement is termed the **origin**, while the **insertion** is the point of attachment of relative mobility.
- Muscles that move a structure are **agonists** and those that oppose movement are called **antagonists**.
- Muscles that stabilize structures are termed **synergists**.

innervation: stimulation by means of a nerve

afferent: *L., ad, to + ferre, carry*

efferent: *L., ex, from* + *ferre, carry*

- Muscles are innervated by a single nerve.
- A **motor unit** is the efferent nerve fiber and muscle fibers it innervates.

Body Systems

In the same way that tissues combine to form organs, organs combine to form functional systems. **Systems** of the body are groups of organs with functional unity. That is, the combination of organs performs a basic function, and failure or deficiency of an organ will result in a change in function of the system. Because systems are functionally defined, organs can belong to more than one system. Similarly, we can define the physical communication systems of the human organism through combinations of organs.

The basic systems of the body are fairly straightforward. The muscular system includes the smooth, striated, and cardiac muscle of the body. The **skeletal system** includes the bones and cartilages that form the structure of the body. The **respiratory system** includes the passageways and tissues involved in gas exchange with the environment, including the oral, nasal, and pharyngeal cavities; the trachea and bronchial passageway; and lungs. The digestive system also includes the oral cavity and pharynx, in addition to the esophagus, liver, intestines, and associated glands. The reproductive system includes the organs involved with reproduction (ovaries; testes), and the **urinary system** includes the kidneys, ureters, bladder, and urethra. The **endocrine system** involves production and dissemination of hormones, so it includes glands, such as the thyroid gland, testes, and ovaries. The **nervous system** includes the nerve tissue and structures of the central and peripheral nervous systems that are responsible for muscle control and sensory function.

Systems of Speech

Speech is an extraordinarily complex process that capitalizes on these systems. The functionally defined systems of speech combine organs and structures in a unique fashion.

A classical categorization of the systems of speech includes respiratory, phonatory, articulatory, resonatory, and nervous systems. The **respiratory system** is a precise match with the anatomical respiratory system, including the respiratory passageway, lungs, trachea, and so forth. The **phonatory system** is involved in the production of voiced sound and utilizes components of the respiratory system (the laryngeal structures and the digestive system). The articulatory system is the combination of structures that are used to alter the characteristics of the sounds of speech, including parts of the anatomically defined digestive and respiratory systems (the tongue, lips, teeth, soft palate, etc.). The **resonatory system** includes the nasal cavity and soft palate and portions of the anatomically defined respiratory and digestive systems. Although some speech scientists view the resonatory system as separate from the articulatory system, we take an alternate view in

system: a functionally defined group of organs

muscular system: the anatomical system that includes smooth, striated, and cardiac muscle

skeletal system: the anatomical system that includes the bones and cartilages that make up the body

respiratory system: the physical system involved in respiration, including the lungs, bronchial passageway, trachea, larynx, pharynx, oral cavity, and nasal cavity

phonatory system: the system including the laryngeal structures through which phonation is achieved

articulatory system: in speech science, the system of structures involved in shaping the oral cavity for production of the sounds of speech

resonatory system: the portion of the vocal tract through which the acoustical product of vocal fold vibration resonates (usually the oral, pharyngeal, and nasal cavities combined: sometimes referring only to the nasal cavities and nasopharynx)

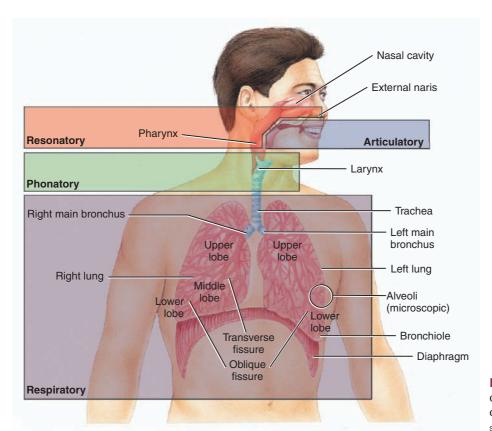

Figure 1-8. Relationship of anatomical systems and overlaid speech systems.

Source: Delmar/Cengage Learning

this text, combining them into the articulatory/resonatory system of speech production.

Our definition of systems of speech is truly a convenience. None of the systems operates in isolation. Speech requires the integrated action of all of the systems, and the level of coordination involved in this task is complicated (see Figure 1-8).

To summarize:

- Organs combine to form functional systems, including the system concerned with muscles (muscular system), with the framework of the body (skeletal system), breathing (respiratory system), digestion (digestive system), reproduction (reproductive system), the urinary and endocrine systems, and nervous system.
- Within the discipline of speech pathology we have functionally defined four systems.
- The **respiratory system** is concerned with respiration, the **phonatory system** is made up of the components of the respiratory and digestive systems associated with production of voiced sounds (the larynx), the **articulatory/resonatory system** (including the structures of the face, mouth, and nose), and the **nervous system** (related to central nervous system's control of speech process).

The logic of combining the articulatory and resonatory systems will become clear in Chapter 6.

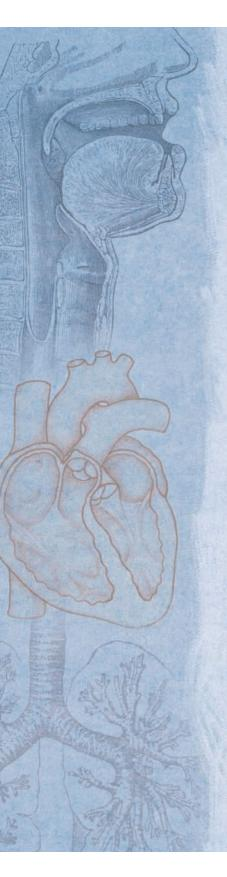

CHAPTER SUMMARY

Anatomy and physiology are the study of structure and function of an organism, respectively. Subspecializations of anatomy interact to provide the detail required for understanding the anatomy and physiology of speech. Descriptive anatomy relates the individual parts of the body to functional systems and pathological anatomy relates to changes in structure from disease. Disciplines such as cytology and histology study cells and tissues, respectively, and myology examines muscle form and function. Arthrology refers to the study of the joint system for bones, while osteology is the study of form and function of bones. Neurology relates to the study of the nervous system.

The axial skeleton is that supporting the trunk and head, and the appendicular skeleton is related to the extremities. Anatomical terminology relates position and orientation of the body and its parts. A **frontal plane** is that involving a cut that produces front and back halves of a body, a **sagittal plane** is produced by a cut dividing the body into left and right halves, and a transverse plane is produced by dividing the body into upper and lower halves. **Anterior** and **posterior** refer to front and back of a body, respectively, as do ventral and dorsal for the human. **Peripheral** refers to a direction toward the surface or superficial region, while deep refers to direction away from the surface. Distal and proximal refer to away from and toward the root of a free extremity, respectively. **Superior** and **inferior** refer to upper and lower regions, respectively. Lateral and medial refer to the side and midline, respectively. Flexion refers to bending ventral surfaces toward each other at a joint, and extension is moving those surfaces farther apart. Plantar and palmar refer to ventral surfaces of the feet and hands, respectively.

The four basic tissues of the human body are **epithelial**, **connective**, **muscular**, and **nervous**. **Epithelial tissue** provides the surface covering of the body and linings of cavities and passageways. **Connective tissue** provides the variety of tissue linking structures together, those comprising **ligaments**, **tendons**, **cartilage**, **bone**, and **blood**. **Muscular tissue** is contractile in nature, comprised of **striated**, **smooth**, and **cardiac**. **Nervous tissue** is specialized for communication.

Tissues combine to form structures and organs. Fascia surrounds organs, ligaments bind bones or cartilage, tendons attach muscle to bone or to cartilage, and bones and cartilage provide the structure for the body. Joints between skeletal components may be diarthrodial (synovial; highly mobile), amphiarthrodial (cartilaginous; slightly mobile), and synarthrodial (fibrous; immobile). Fibrous joints bind immobile bodies together, cartilaginous joints are those in which cartilage serves the primary joining function, and synovial joints are those in which lubricating synovial fluid is contained within an articular capsule.

Muscle bundles are capable of shortening to about half their length. The **origin** is the point of attachment with the least movement,

and the **insertion** is the relatively mobile point of attachment. **Agonists** are muscles that move a structure, **antagonists** oppose movement, and **synergists** stabilize a structure. Muscles are **innervated** by a single nerve, and innervation can be **afferent** or **efferent**. A motor unit is the efferent nerve fiber and muscle fibers it innervates.

Systems of the body include the muscular, skeletal, respiratory, digestive, reproductive, urinary, endocrine, and nervous systems. Systems of speech production include the respiratory, phonatory, articulatory/resonatory, and nervous systems.

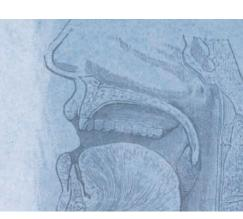

STUDYWARE CHALLENGE

- Watch the animations on Body Planes, Bone Structure, and the Synovial Joint to further your understanding of basic anatomy.
- Study with the flash cards to review the key terms and topics from Chapter 1.
- Watch the animation on Types of Muscle Tissue to enhance your understanding of the differences between smooth, striated, and cardiac muscles.

STUDY QUESTIONS

1.		is the study of the structure of an organism.	
2.		is the study of the function of a living organism and its pa	ırts.
3.		anatomy is anatomical study for diagnosis and treatmen	t of
	disease.		
4.		anatomy is involved in the description of individual part	
	of the body without reference systems that function togeth	e to disease conditions, viewing the body as a composite er.	of
5.		is the study of structure and function of cells.	
6.		is the study of structure and function of bones.	
7.		is the study of form and function of muscle.	
8.		is the study of the nervous system.	
9.	Skin and mucous membrane	are made up oftissue.	
10.		is a particularly important connective tissue because it is	S
	both strong and elastic.		
11.		is contractile tissue.	
12.		bind organs together or hold bones to bone or cartilage.	
13.		is a sheetlike membrane surrounding organs	

14.		attach muscle to bone or to cartilage.
15.	Th	ne relatively immobile point of attachment of a muscle is termed the
16.	Th	ne relatively mobile point of attachment of a muscle is termed the
17.	Ide	entify the systems defined below:
	a.	This system includes smooth, striated, and cardiac muscle of the body.
		This system includes the bones and cartilages that form the structure of the body. This system includes the passageways and tissues
		involved in gas exchange with the environment, including the oral, nasal, and pharyngeal cavities, the trachea and bronchial passageway, and lungs.
	d.	This system includes the esophagus, liver, intestines, and associated glands.
	e.	This system includes the nerve tissue and structures of the central and peripheral nervous system.
18.	Ide	entify the systems of speech defined below:
		This system includes the passageways and tissues involved in gas exchange with the environment, including the oral, nasal, and pharyngeal cavities, the trachea and bronchial passageway, and lungs.
	b.	This system is involved in production of voiced sound and utilizes components of the respiratory system (the laryngeal structures).
	c.	This system is the combination of structures used to alter the characteristics of the sounds of speech, including parts of the anatomically defined digestive and respiratory systems (the tongue, lips, teeth, soft palate, etc.).
	d.	This system includes the nasal cavity and soft palate and portions of the anatomically defined respiratory and digestive systems.
19.	Te	rms of orientation: On the following figure, identify the descriptive terms indicated.
		plane
		plane
		plane
		aspect
	e.	aspect
		(movement away from midline)
		(movement toward midline)
	_	(located away from midline)
		(located near midline)
		(related to the side)
	,	(above)
		(below)

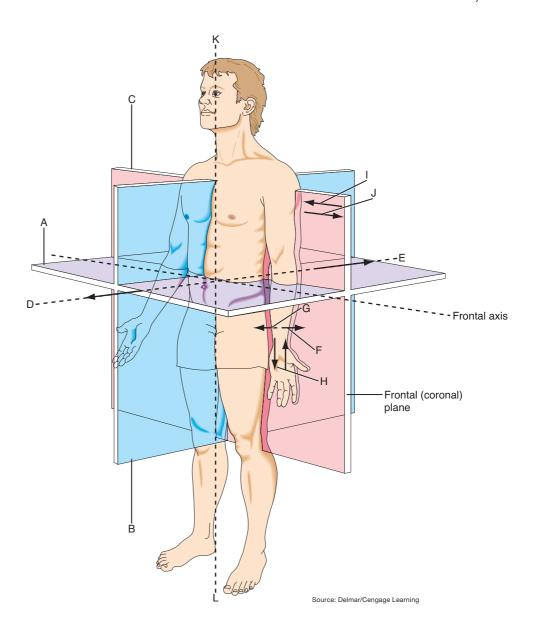

20. As our field has developed, the professionals working with speech and language became known as "speech-language pathologists." Reflecting on the terminology you have just reviewed, to what does the term "pathologist" refer?

STUDY QUESTION ANSWERS

- **1. ANATOMY** is the study of the structure of an organism.
- **2. PHYSIOLOGY** is the study of the function of a living organism and its parts.
- 3. CLINICAL OR APPLIED anatomy is anatomical study for diagnosis and treatment of disease.
- **4. SYSTEMIC ANATOMY** is involved in the description of individual parts of the body without reference to disease conditions, viewing the body as a composite of systems that function together.

- **5. CYTOLOGY** is the study of structure and function of cells.
- **6. OSTEOLOGY** is the study of structure and function of bones.
- 7. MYOLOGY is the study of form and function of muscle.
- **8. NEUROLOGY** is the study of the nervous system.
- 9. Skin and mucous membrane are made up of EPITHELIAL tissue.
- **10. CARTILAGE** is a particularly important connective tissue because it is both strong and elastic.
- **11.** MUSCLE is contractile tissue.
- **12. LIGAMENTS** bind organs together or hold bones to bone or cartilage.
- **13. FASCIA** is a sheetlike membrane surrounding organs.
- 14. TENDONS attach muscle to bone or to cartilage.
- **15.** The relatively immobile point of attachment of a muscle is termed the **ORIGIN**.
- **16.** The relatively mobile point of attachment of a muscle is termed the **INSERTION**.
- **17.** Identify the systems defined below:
 - a. MUSCULAR SYSTEM This system includes smooth, striated, and cardiac muscle of the body.
 - b. **SKELETAL SYSTEM** This system includes the bones and cartilages that form the structure of the
 - c. **RESPIRATORY SYSTEM** This system includes the passageways and tissues involved in gas exchange with the environment, including the oral, nasal, and pharyngeal cavities, the trachea and bronchial passageway, and lungs.
 - d. DIGESTIVE SYSTEM This system includes the esophagus, liver, intestines, and associated glands.
 - e. NERVOUS SYSTEM This system includes the nerve tissue and structures of the central and peripheral nervous system.
- **18.** Identify the systems of speech defined below.
 - a. **RESPIRATORY SYSTEM** This system includes the passageways and tissues involved in gas exchange with the environment, including the oral, nasal, and pharyngeal cavities, the trachea and bronchial passageway, and lungs.
 - b. PHONATORY SYSTEM This system is involved in production of voiced sound and utilizes components of the respiratory system (the laryngeal structures).
 - c. ARTICULATORY SYSTEM This system is the combination of structures used to alter the characteristics of the sounds of speech, including parts of the anatomically defined digestive and respiratory systems (the tongue, lips, teeth, soft palate, etc.).
 - d. RESONATORY SYSTEM This system includes the nasal cavity and soft palate and portions of the anatomically defined respiratory and digestive systems.
- **19.** Terms of orientation: On the figure below, identify the descriptive terms indicated.
 - a. TRANSVERSE plane
 - b. **SAGITTAL** plane
 - c. **CORONAL OR FRONTAL** plane
 - d. ANTERIOR OR VENTRAL aspect
 - e. POSTERIOR OR DORSAL aspect
 - f. ABDUCT (movement away from midline)
 - g. ADDUCT (movement toward midline)
 - h. **DISTAL** (located away from midline)
 - i. MEDIAL (located near midline)
 - j. LATERAL (related to the side)
 - k. **SUPERIOR** (above)
 - l. INFERIOR (below)
- 20. Pathology is the study of diseased tissue. By extension, a speech-language pathologist is one who studies the "pathology" of our field, communication disorders.

REFERENCES

- Barnett, H. L. (1972). Pediatrics. New York: Appleton-Century-Crofts.
- Basmajian, J. V. (1975). *Grant's method of anatomy*. Baltimore: The Williams & Wilkins Company.
- Bateman, H. E. (1977). A clinical approach to speech anatomy and physiology. Springfield, IL: Charles C. Thomas.
- Bateman, H. E., & Mason, R. M. (1984). Applied anatomy and physiology of the speech and hearing mechanism. Springfield, IL: Charles C. Thomas.
- Duffy, J. R. (1995). Motor speech disorders. St. Louis, MO: Mosby.
- Fink, B. R., & Demarest, R. J. (1978). *Laryngeal biomechanics*. Cambridge, MA: Harvard University Press.
- Gosling, J. A., Harris, P. F., Humpherson, J. R., & Whitmore, I., & Willan, P. L. T. (1985). *Atlas of human anatomy*. Philadelphia: J. B. Lippincott.
- Gray, H., Bannister, L. H., Berry, M. M., & Williams, P. L. (Eds.) (1995). *Gray's anatomy*. London: Churchill Livingstone.
- Grobler, N. J. (1977). Textbook of clinical anatomy (Vol. 1). Amsterdam: Elsevier Scientific.
- Kaplan, H. (1960). Anatomy and physiology of speech. New York: McGraw-Hill.
- Kuehn, D. P., Lemme, M. L., & Baumgartner, J. M. (1989). *Neural bases of speech, hearing, and language*. Boston: Little, Brown.
- Moore, K. L., Persaud, T. V. N., & Chabner, D.-E. B. (2003). *The developing human*. Philadelphia: W. B. Saunders.
- Rahn, H., Otis, A., Chadwick, L. E., & Fenn, W. (1946). The pressure-volume diagram of the thorax. *American Journal of Physiology*, 146, 161–178.
- Rohen, J. W., & Yokochi, C. (1993). Color atlas of anatomy. New York: Igaku-Shoin.
- Ross, J. S., & Wilson, K. J. W. (1966). Foundations of anatomy and physiology. Baltimore: Williams & Wilkins.
- Williams, P., & Warrick, R. (1980). *Gray's anatomy* (36th Brit. ed.). Philadelphia: W. B. Saunders.
- Zemlin, W. R. (1998). *Speech and hearing science: Anatomy and physiology* (4th ed.). Needham Heights, MA: Allyn & Bacon.



Anatomy of Respiration

"Breathe!
You are alive!"

– Thich Nhat Hanh, Zen Master

e *must* breathe with great regularity to maintain body systems that are dependent on efficient oxygen exchange. In parallel with performing this process, we, as humans, have hijacked the respiratory system to provide the energy source for oral communication. As you will see in our discussion of respiratory physiology, we exercise a great deal of external control over the respiratory mechanism while still working within the bounds of the biological requirements for life. First, let us discuss respiration as it is needed to sustain life.

Respiration is defined as the exchange of gas between an organism and its environment. We bring oxygen to the cells of the body to sustain life by breathing in, the process of **inspiration**, and eliminate waste products by breathing out, or **expiration**.

Gas exchange happens within the minute air sacs known as the alveoli, only after gas has been drawn into the system. The process of bringing air into the lungs is muscular. It capitalizes on the fact that all forces in nature seek balance and equilibrium. The basic mechanism for inspiration may be likened to that of a hypodermic needle. When the plunger on the hypodermic needle in Figure 2-1 is pulled down, whatever is near the opening will enter the tube and be drawn into the awaiting chamber. If you envision the respiratory system as a syringe, with your mouth or nose as the tip, you will realize that pulling on the plunger (your diaphragm) causes air to enter the chamber (your lungs). If you were to hold your finger over the opening as you pulled back the plunger, you would feel the suction of the device on your finger. This suction is the product of lowering the relative air pressure within the chamber, producing an imbalance in relation to atmospheric pressure. Let us examine the physical principles involved a little more deeply.

inspiration: Gr. Spiro, breath

alveolus: L., small hollow or cavity



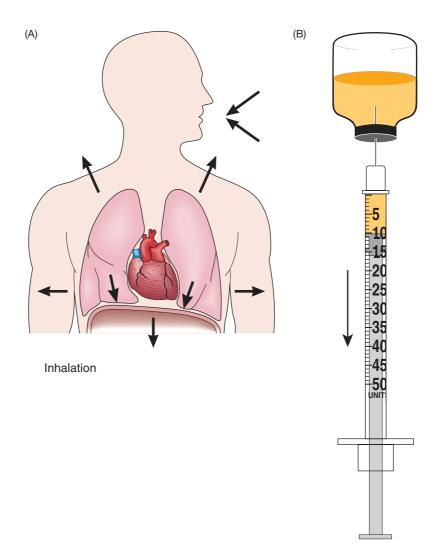

Figure 2-1. Comparison of the action of the diaphragm with that of a plunger on a syringe. As the diaphragm pulls down (A) air enters the lungs, just as it enters the chamber of the syringe when the plunger is pulled down (B).

Source: Delmar/Cengage Learning

air pressure: the force exerted on a surface by air molecules

Before we can talk about the forces driving respiration, you need an intuitive feel for what air pressure really is. **Air pressure** is the force exerted on walls of a chamber by molecules of air. Because of the molecular charge, air molecules tend to keep their distance from other air molecules. If the chamber is opened to the atmosphere, the pressure exerted on the inner walls of the chamber will be the same as that exerted on the outer walls.

The action starts when you close the chamber and change the volume. Making the chamber smaller does not change the forces that keep molecules apart, but rather lets those forces be manifest on the walls of the chamber. Although the forces have not changed, the area on which they exert themselves has (you made it smaller, remember?), and that results in an increase in pressure. That is, **Pressure** is *Force* exerted on Area, or P = F/A. You have just increased pressure by decreasing area.

Boyle's law states that, given a gas of constant temperature, if you increase the volume of the chamber in which the gas is contained,

the pressure will decrease. If you increase the size (volume) of the chamber of a syringe, the air pressure within that chamber will decrease. The opposite is also true: If you decrease the volume of the chamber, the pressure will increase. Once again we see that forces seek stability and equilibrium. When volume increases, pressure decreases, and natural law says that air will flow to equalize that pressure. Thus, air flows into the chamber—in our case, the lungs.

Figure 2-2 shows the same effect graphically. The chamber has 11 molecules in it in both cases. On the left, the volume of the chamber has been reduced, so the 11 molecules are much closer together and the pressure has increased (known as **positive pressure**). Likewise, when you pull the plunger back so the molecules are farther apart than the forces dictate, the pressure decreases, and the pressure is now referred to as **negative pressure**. The beauty of this arrangement is that it provides all the principle we need to discuss respiratory physiology at the macro- or microscopic level. The forces that draw air into the lungs are also responsible for drawing carbon dioxide out.

In summary:

- **Pressure** is defined as force distributed over area.
- Boyle's law tells us that as the volume of a container increases, the air pressure within the container decreases.
- This relatively **negative pressure** will cause air to enter the container until the pressure is equalized.
- If volume is decreased, pressure increases and air flows out until the pressures inside and outside are equal.
- This principle forms the basis for movement of air into and out of the lungs.

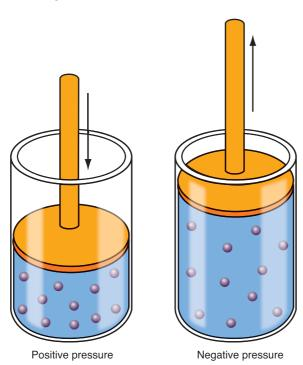

Figure 2-2. The piston on the left has been depressed, compressing the air in the chamber and increasing the air pressure. On the right, the piston has been retracted, increasing the space between the molecules and creating a relatively negative pressure.

Source: Delmar/Cengage Learning

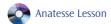

THE SUPPORT STRUCTURE OF RESPIRATION

Overview

The respiratory system consists of a gas-exchanging mechanism supported and protected by a bony cage (see Table 2-1). Gas exchange is carried out by the lungs, while the rib cage performs a protective function.

Let us take a guided tour of the respiratory system. To begin, pay attention to your own breathing. Try the following. Sit up straight and close your eyes while taking 10 quiet breaths through your nose. First, concentrate attention on your nose, feeling the air entering and leaving your nostrils. Then feel your abdominal region stretch out a little with each inspiration, and then become aware that your thorax (rib cage) is expanding a little with each inhalation. Now take a good, deep breath (still through your nose) and feel your whole chest rise and your shoulders straighten out a little.

Besides relaxing you, attending to your breathing has given you a sense of the parts of your body that are activated for inspiration

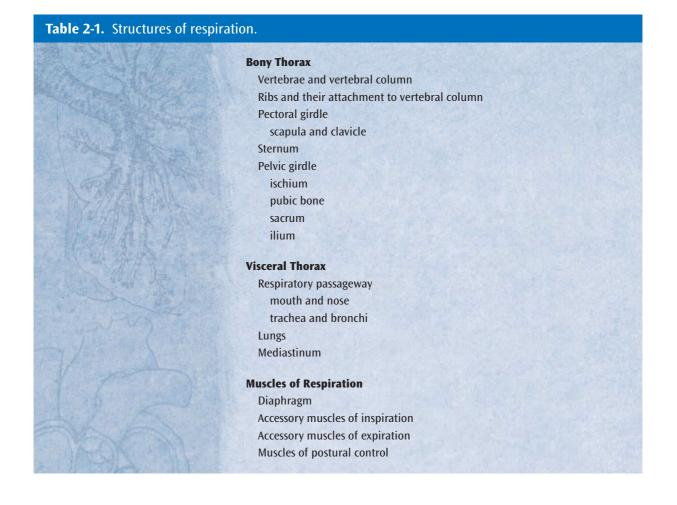

and expiration. At first you directed your attention to your nostrils, the part of the respiratory passageway that warms and moistens air going into the lungs. Then you noticed your abdomen protruding, which is a natural process associated with inspiration, because the diaphragm is pushing against the abdomen when it contracts to bring air in. Then you noticed that your thorax was expanding a little as you breathed in quietly, and then you noted that your thorax expanded markedly as you breathed in deeply. If you missed any of these things happening, take a minute and breathe a little more. This will set the stage for understanding what is going on with the bones and muscles of respiration.

Developing an understanding of respiratory function requires knowledge of the skeletal system. The lungs are housed within the thorax, an area bounded in the superior aspect by the **first rib** and **clavicle**, and in the inferior by the twelfth rib (see Figure 2-3). The lateral and anterior aspects are composed of the **ribs** and **sternum**. The entire thorax is suspended from the **vertebral column** (spinal column), a structure that doubles as the conduit for the **spinal cord**, the nervous system supply for the body and extremities.

Vertebral Column

The functional unit of the vertebral column is the **vertebra** (plural, vertebrae) or vertebral column segment. The vertebral column has five divisions: cervical, thoracic, lumbar, sacral, and coccygeal (see Figure 2-4). The anatomical shorthand associated with the vertebral column and spinal nerves is as follows. The vertebrae are

sternum: L., sternum, breastplate

vertebral column: the bony structure made of vertebrae

spinal cord: the nerve tracks and cell bodies within the spinal column



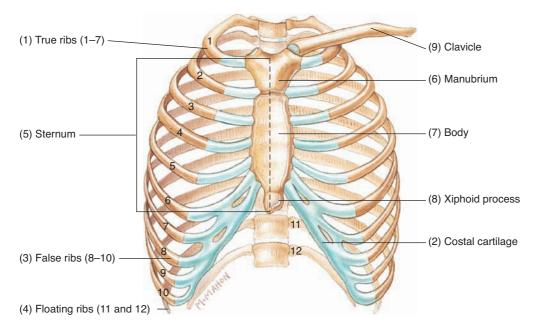

Figure 2-3. Anterior view of the thorax.

Source: Delmar/Cengage Learning



Palpation

Palpation, or the process of examining structures with the hands, can be a very useful tool to understanding anatomy. When you perform an oral peripheral examination as a clinician, you will need to be comfortable with the process of palpating because it is a means of gathering information about your client's physical condition that may help you in your diagnosis and in the remediation of speech problems. For instance, palpation of the temporo mandibular joint, the joint forming the articulation of the mandible and the temporal bone, while your client moves his or her jaw will provide you with insight into the integrity of the joint as well as the degree of muscular control your client is able to exert.

Throughout these chapters we will provide you with palpation activities that you can perform on yourself. Identifying these landmarks will help you understand the structures with which we deal in speech-language pathology.

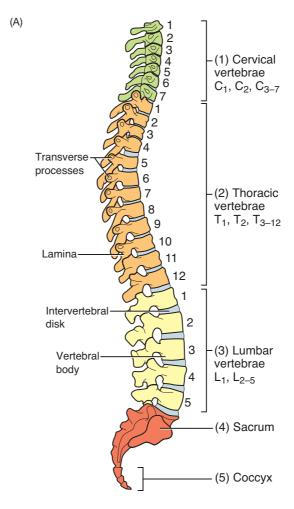

Figure 2-4. (A) Components of the vertebral column. (continues)

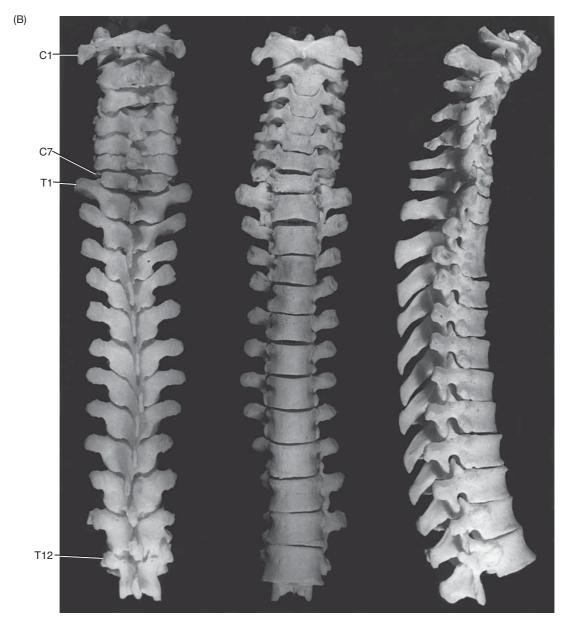

Posterior Anterior Lateral

numbered sequentially from superior to inferior by section, so that the uppermost **cervical vertebra** is C1, the second is C2, and so forth to C7. Likewise, the first **thoracic vertebra** is T1, and the last is T12. **Lumbar vertebrae** include L1 through L5, **sacral vertebrae** include S1 through S5, and the **coccygeal vertebrae** are considered to be a fused unit, known as the **coccyx**.

The vertebral column is composed of 33 segments of bone with a rich set of fossa and protuberances clearly designed for function. Although vertebrae have roughly the same shape, their form and landmarks vary depending on the location and the area they serve, their

Figure 2-4 continued.(B) Articulated cervical and thoracic vertebrae.

foramina, foramen: L., opening

corpus: L., body

attachments (such as ribs), and their neural payload. The area serving the head requires more security for the vertebral artery, so there are protected foramina (or openings) for that purpose. In lower regions, there is a great deal more bone in the **corpus** or body of the vertebra, reflecting the power of the muscles used for lifting.

Cervical Vertebrae

Major landmarks of the vertebrae include a prominent spinous process (the collection of which can be felt by rubbing the spine of your friend's back) and transverse processes on both sides (see Figure 2-5). The corpus of the vertebra makes up the anterior portion, with a prominent hole or **vertebral foramen** just posterior to that. It is through this foramen that the tracts of the spinal cord pass. The spinal nerves must somehow exit and enter the spinal cord; the intervertebral foramina on either side of the vertebra permits this. Vertebral segments ride

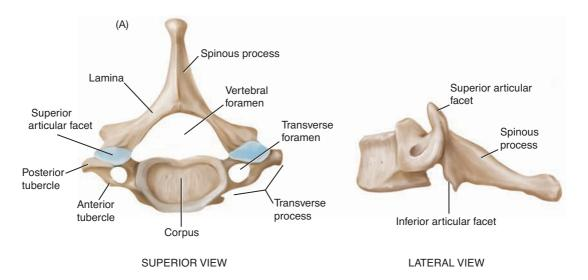

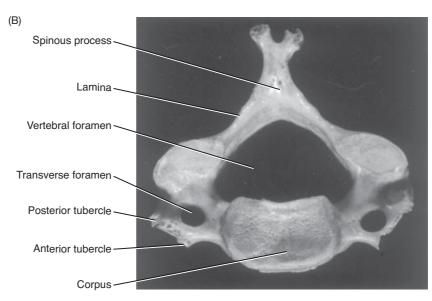

Figure 2-5. Superior and lateral views of cervical vertebra.

one atop another to form the vertebral column. This articulation is completed by means of the **superior** and **inferior articular facets**. These facets provide the mating surfaces for two adjacent vertebrae, limiting movement in the anterior-posterior dimension, thus protecting the spinal cord and allowing limited rotatory and rocking motion. We must be able to move freely, but not *too* freely, considering the importance of the spinal cord within that column.

The uppermost cervical vertebra, C1, is the **atlas**, so named for its singular role in supporting the skull for rotation (after the mythical figure supporting the earth). Articulating with the inferior surface of the atlas is C2, the axis, on which the skull pivots (see Figure 2-6). C1 and C2 differ markedly from C3 through C7. The posterior of C1 has a reduced prominence, here called the **posterior tubercle**. The **superior** articular facet is larger than those of C3 through C7, providing increased surface area for vertebra-skull articulation. Similarly, the vertebral foramen is larger than those in the lower cervical vertebrae, reflecting the transition from spinal cord to brainstem that begins at that level. The **dens process** of the axis (also known as the **odontoid process**) protrudes through it. The relationship between the odontoid process and vertebral foramen is protective, because unchecked movement could result in damage to the spinal cord at this level, which would be life-threatening. You might notice that the axis (C2) has a rudimentary spinous process, although the atlas does not. The articulation of C1 and C2 is shown in Figure 2-6.

tubercle: L., tuberculum, little swelling

facet: Fr., facette, small face

dens: L., tooth

Odontoid Malformations

Odontoid malformations are those in which the odontoid process of C2 fails to develop. In cases such as these the atlas (C1) is free to rotate on the axis (C2), providing the potential for significant spinal cord and medulla oblongata injury during hyperrotation or hyperextension. The individual with undiagnosed odontoid malformation may complain of joint pain or stiffness in the neck, but otherwise may be asymptomatic. It is not until a radiograph of the neck region is performed for other purposes that the absent process is identified. Often the individual will undergo a minor trauma, such as a fall, that has a result that is greater than expected. In the literature on odontoid malformations are cases of wrestlers who suffer repeated syncope (significant reduction in blood pressure that results in light-headedness), transient limb weakness, and even seizure disorder. A more serious malformation is the os odontoideum malformation, in which the anterior tip of the vertebra is separated. In this condition, the tip typically continues to receive vascular supply and often grows into the foramen magnum. The result is that the tip places pressure on the spinal cord and lower brainstem, resulting in muscular weakness, pain, and reduction in motor coordination (ataxia), depending upon the location of the injury. If the tip compresses an artery, there can be further complications due to reduction in vascular supply.



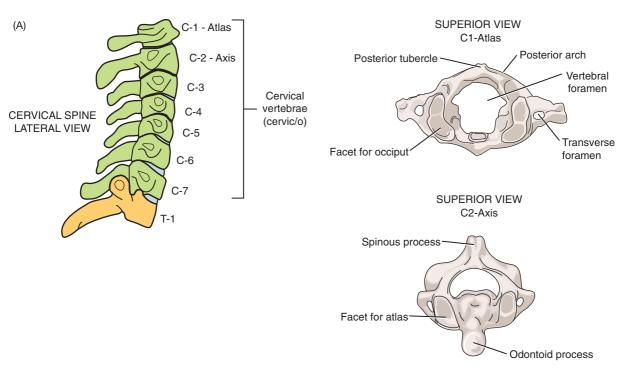

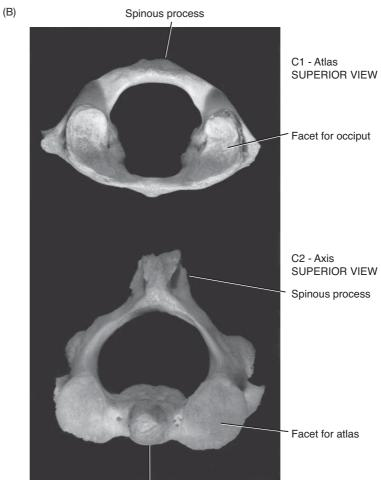

Odontoid process

Figure: 2-6. (A) Cervical vertebrae. On the left are atlas (C1, upper) and axis (C2, lower). On the right are the articulated cervical vertebrae. (B) Superior view of atlas and axis.

As you can see in Figure 2-5, a typical cervical vertebra has a number of landmarks. The corpus and spinous process provide a clue to orientation, because the corpus is in the anterior aspect and the posterior spinous process will slant downward.

Examination of Figure 2-5 also reveals lateral wings known as the **transverse processes**, which are directed in a posterolateral (postero = back; lateral = side) direction. The superior surface is marked by a superior articular facet, which rests atop the pedicle. The inferior surface contains an inferior articular facet. In the articulated vertebral column, these facets mate. The paired transverse foramina shown in Figure 2-5 are found only in the cervical vertebrae and may even be absent in C7. Figure 2-7 shows that the vertebral artery passes through this foramen. You can palpate the seventh cervical vertebra by bending your head forward so that your chin touches your chest. The first prominent spinous process you feel on your neck is C7. You can also palpate the large transverse processes of the atlas, inferior to the mastoid process of the temporal bone.

pedicle: L., pedalis, foot

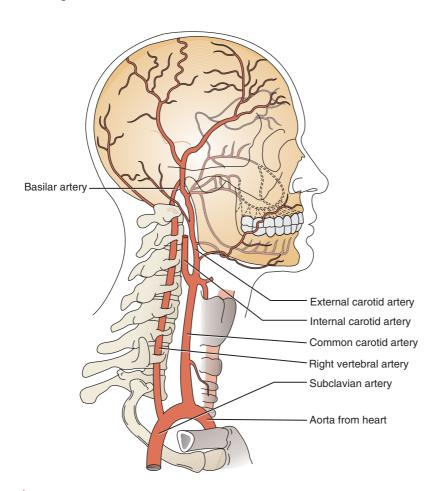

Figure 2-7. Course of vertebral artery through the transverse foramina of cervical vertebrae.

Thoracic Vertebrae

The 12 thoracic vertebrae (T1 to T12) provide the basis for the respiratory framework, because they form the posterior point of attachment for the ribs of the bony thorax. As seen in Figure 2-8, the thoracic vertebrae have larger spinous and transverse processes. Between vertebrae is the **intervertebral foramen**, the product of the inferior and superior **vertebral notches** of articulating vertebrae, through which spinal nerves communicate with the spinal cord. You should pay particular attention to the superior and inferior costal facets, because these are the points of attachment for the ribs, as seen in Figure 2-9.

The articulation of rib and thoracic vertebrae is complicated. Although it would have been simpler for us had the second rib been attached to the second vertebra, had the third rib been attached to the third vertebra, and so forth, only the first rib and the last three ribs (1, 10, 11, 12) have this nice one-to-one arrangement. Each of the remaining ribs (2 through 9) attaches to the transverse process and corpus of the same-numbered vertebra and also attaches to the body of the vertebra above it (e.g., rib 2 attaches to transverse process of T2 and body of T1 and T2). The utility of this articulation will become apparent as we discuss movement of the rib cage for respiration.

Lumbar Vertebrae

The five lumbar vertebrae are quite large in comparison to those of the thoracic or cervical region, reflecting the stress placed on them during lifting and **ambulation** (walking). They provide direct or indirect attachment for a host of back and abdominal muscles, as well as for

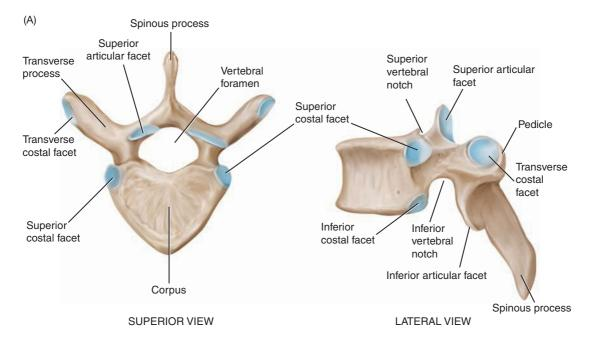

Figure 2-8. (A) Superior and lateral views of thoracic vertebrae. *(continues)*Source: Delmar/Cengage Learning

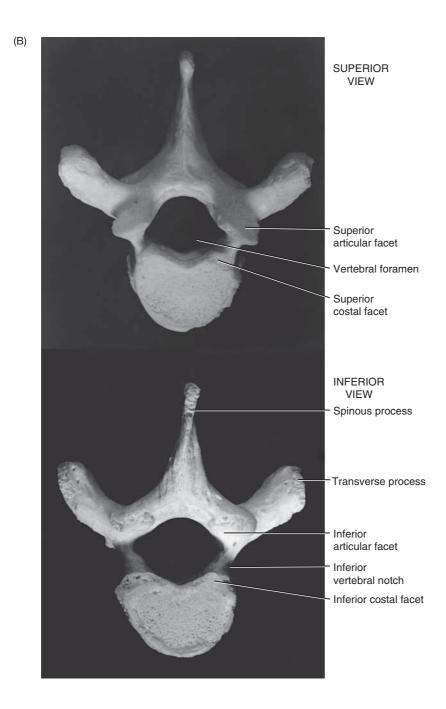

Figure 2-8 continued. (B) Superior (upper) and inferior (lower) view of thoracic vertebra. Source: Delmar/Cengage Learning

the posterior fibers of the diaphragm. The transverse and spinous processes are relatively smaller, and the corpus is much larger than in the thoracic and cervical vertebrae.

Sacrum and Coccyx

The five sacral vertebrae are actually a fused mass known as the **sacrum**. The sacrum and its ossified intervertebral discs retain vestiges of the vertebrae from which they are formed, with remnants of spinous and transverse processes. The sacral foramina perform the function of

sacrum: L., sacralis, sacred

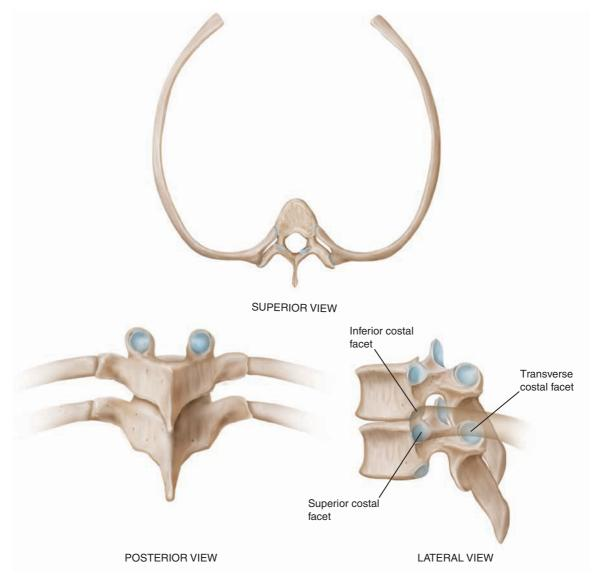

Figure 2-9. Articulation of rib and vertebrae.

coccyx: Gr., kokkus, cuckoo (shaped like a cuckoo's beak)

the intervertebral foramina, providing a passage for the sacral nerves (see Figure 2-10).

The **coccyx** is composed of the fused coccygeal vertebrae. It is so named because of its beaklike appearance, and it articulates with the inferior sacrum by means of a small disc.

To summarize:

- The **vertebral column** is composed of vertebral segments that combine to form a strong but flexible column.
- **Vertebrae** are identified based on their level: C1 to C7 (**cervical**), T1 to T12 (**thoracic**), L1 to L5 (**lumbar**), S1 to S5 (**sacral**).
- The fused **coccygeal** vertebrae are referred to as the *coccyx*.

Spinal Cord Injury

The spinal cord is well protected by the osseous vertebral column, in that the vertebrae fit together in a partial lock-and-key fashion to inhibit motion. The vertebral column is richly bound together by ligaments and surrounded by muscles of the back.

Despite this degree of redundant protection, the spinal cord is frequently traumatized. The most frequent cause of spinal cord injury is vehicle accidents, especially those in which the occupant is not properly restrained. When a person is ejected from a vehicle, the vertebral column can undergo rotatory stresses that can tear the spinal cord, and the impact can compress the vertebral column, resulting in distention of the spinal cord. (Typically the compression occurs in the corpus, implying hyperflexion of the neck.) Significant transverse forces can cause a shearing of the spinal cord as well.

The result of spinal cord injury is frequently the loss of motor and sensory function to the area below the spinal cord injury, with subsequent paraplegia (legs paralyzed) or quadriplegia (both arms and legs paralyzed). For an exhaustive review of spinal cord injury, see Mackay, Chapman, and Morgan (1997).

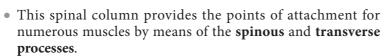

- It also houses the **spinal cord**, with **spinal nerves** emerging and entering the spinal cord through spaces between the vertebrae.
- The ribs of the rib cage articulate with the spinal column in a fashion that permits the rib cage some limited movement for respiration.

Pelvic and Pectoral Girdles

The vertebral column is central to the body, and if we are to interact physically with our environment, we must attach appendages to this column. The lower extremities are attached to this axis by means of the **pelvic girdle**, and the upper extremities are attached through the **pectoral girdle**.

The pelvic girdle is comprised of the ilium, sacrum, pubic bone, and ischium (see Figure 2-11). The combination provides an extremely strong structure capable of bearing a great deal of translated weight from the use of the legs.

The pectoral girdle is the superior counterpart of the pelvic girdle.

Pelvic Girdle

The pelvic girdle provides a strong structure for attaching the legs to the vertebral column (see Figure 2-11). By means of this structure,

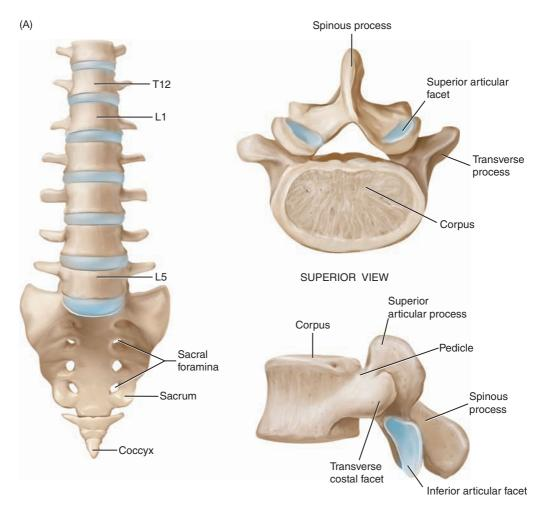

ANTERIOR VIEW

LATERAL VIEW

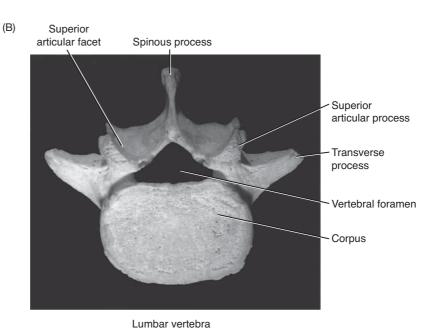

SUPERIOR VIEW

Figure 2-10. (A) Lumbar vertebrae articulated with sacrum and coccyx (left). Upper right shows the superior view of lumbar vertebra, and lower right shows the lateral view. (B) Superior view of lumbar vertebra.

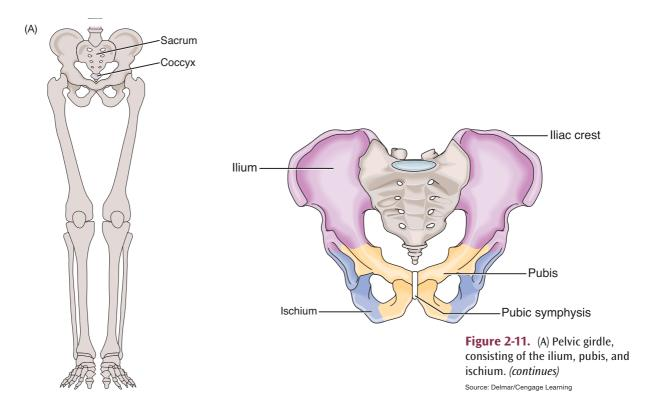

forces generated through movement of the legs are distributed across a mass of bone which, in turn, is attached to the vertebral column.

The pelvic girdle is made up of the ilium, sacrum, pubic bone, and ischium. The **ilium** is a large, winglike bone (similar in this way to the **scapula** or shoulder blade of the upper body) that provides the bulk of the support for the abdominal musculature and the prominent hip bone on which many parents carry their children. The iliac crest of the superior-lateral surface is an important landmark as the superior point of attachment for the inguinal ligament, which runs from the crest of the iliac to the joining of the two pubic bones at the **pubic** symphysis. Deep to this bone is the massive medial structure, the sacrum. As may be seen in Figure 2-11, the sacrum articulates with the fifth lumbar vertebra. The iliac bones articulate with the sacrum laterally, forming the sacroiliac joints. The coccyx is the inferior-most segment of the spinal column, consisting of four fused vertebrae articulating at the inferior aspect of the sacrum. The structure comprised of the iliac, ischium, and pubis bones is referred to as the *innominate* or *hip bone*: innominate means, literally, unnamed.

Pectoral Girdle

The **pectoral** or **shoulder girdle** includes the **scapula** and **clavicle**, bones that support the upper extremities. The clavicle, also known as the collarbone, is attached to the superior sternum, running laterally to join with the winglike scapula. The clavicle provides the anterior

pectoral, pectoralis: L., pertaining to the chest

clavicle: L., clavicula, little key

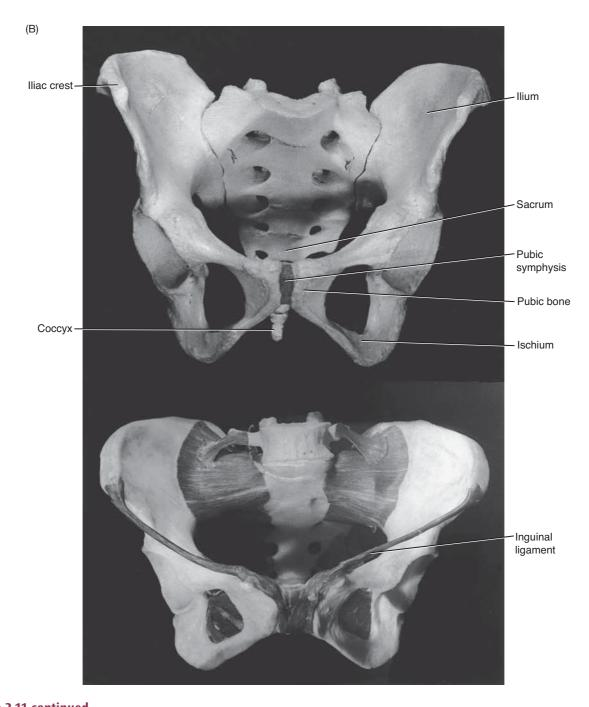

Figure 2-11 continued.(B) Anterior view of pelvis. Lower view shows location of the

inguinal ligament.
Source: Delmar/Cengage Learning

support for the shoulder (see Figure 2-12). The scapula has its only skeletal attachment via the clavicle, which in turn has its only skeletal attachment at the sternum. From the scapula are slung several muscles that hold it in a dynamic tension that facilitates flexible upper body movement without compromising strength. The downside of this precarious arrangement is the vulnerability of the junction of the scapula and clavicle. Disarticulation of these two bones will cause a collapse of the structure so that the shoulder rotates forward and inward.

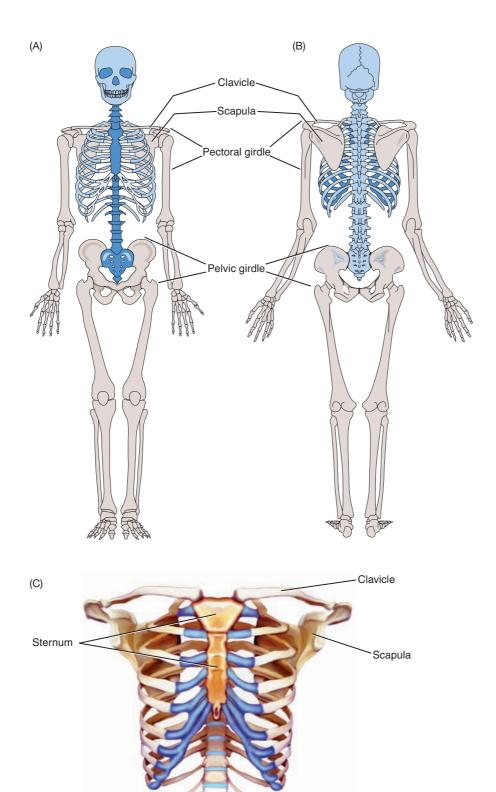

Figure 2-12. (A) Anterior view of skeleton, showing components of pelvic and pectoral girdles. (B) Posterior view. (C) Isolated pectoral girdle. *(continues)*

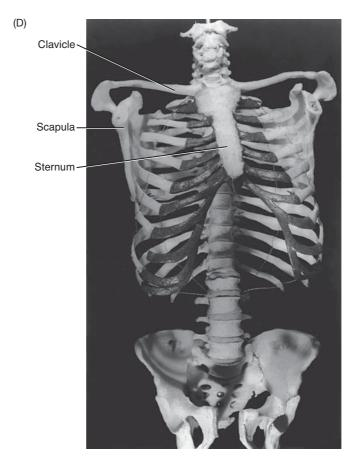

Figure 2-12 continued. (D) Photograph of articulated thorax with pelvic and pectoral girdles.

PELVIC AND PECTORAL GIRDLES

The physical arrangement of the pectoral girdle provides an "A-frame" of support to distribute force through relatively solid articulation at the scapula and through muscular attachment in the form of the massive muscles of the thorax and back.

When taken together, one can view the human skeleton as a tube with two A-frames attached at the ends. The tube provides flexible yet strong support for the trunk, even as the A-frames give that trunk the opportunity to explore its environment by means of the arms and legs. The A-frame design provides maximum strength for these extremities with a minimum of bone mass.

To summarize:

- The bony support structure of the respiratory system is composed of the **rib cage** and **vertebral column**.
- At the base of the vertebral column is the **pelvic girdle**, composed of the ilium, sacrum, pubic bone, and ischium.
- The **pectoral girdle** is comprised of the **scapula** and **clavicle**, which attach to the sternum.
- These structures provide the points of attachment for the lower and upper extremities.

Ribs and Rib Cage

Ribs are capable of a degree of movement so that the rib cage can rock up in front and flare out via lateral rotation, being hinged on the vertebral articulation with the rib cage. The rib cage is made up of 12 ribs, with all but the lowest two attached by means of cartilage to the sternum in the front aspect. Figure 2-13 shows that the sternum provides a focal point for the rib cage, and the sternum turns out to be a significant structure in respiration.

Another thing you might notice in Figure 2-13 is that the rib cage tends to slant down in front. With the mobility of the rib cage granted by the articulation of the vertebrae and ribs, the rib cage is quite capable of elevating during inspiration to increase the size of the thorax.

Ribs

There are 12 pairs of **ribs** in the human **thorax**, with each rib generally consisting of four components; the **head**, **neck**, **shaft**, and **angle** (see Figure 2-14). The head provides the articulating surfaces with the spinal column, and the angle represents the point at which the rib begins the significant curve in its course forward. The barrel shape of the thorax is created by the relatively small superior and inferior ribs as compared to the longer middle ribs. The rib cage provides attachment for numerous muscles that provide strength, rigidity, continuity, and mobility to the rib cage.

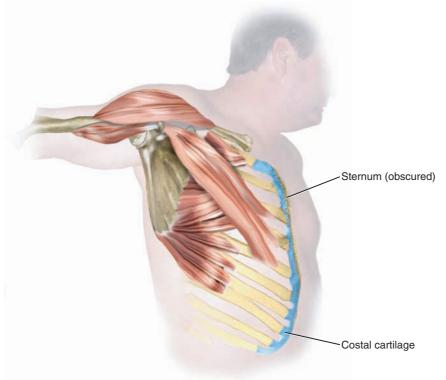



Anatesse Lesson

Figure 2-13. Lateral view of rib cage showing relationship between ribs and sternum. Note that the rib cage slants down in the front.

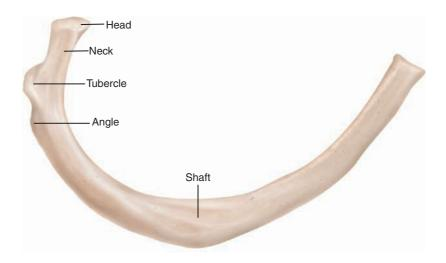

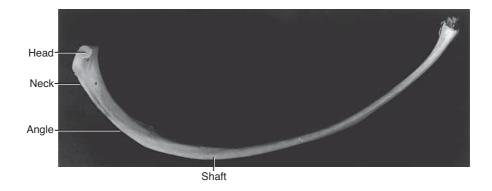

Figure 2-14. Schematic of second rib with landmarks.

chondral: Gr., chondros, cartilaginous

Ribs are of three general classes: true ribs, false ribs, and floating ribs. The true (or vertebrosternal) ribs consist of the upper ribs (1 through 7), all of which form a more or less direct attachment with the sternum. Their actual attachment is by means of a cartilaginous union through the **chondral** (i.e., cartilaginous) portion of the rib (see Figure 2-15). The false, or vertebrochondral, ribs (ribs 8, 9, and 10) are also attached to the sternum through cartilage, although this chondral portion must run superiorly to attach to the sternum. The floating or vertebral ribs (ribs 11 and 12) articulate only with the vertebral column.

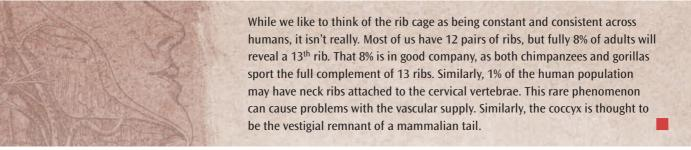

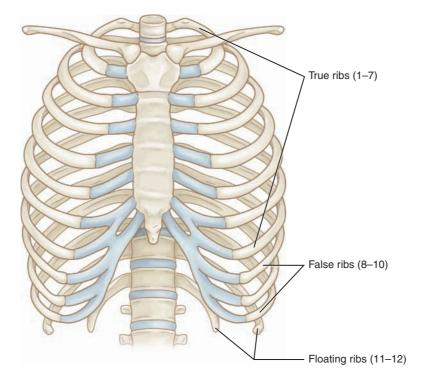

Figure 2-15. Schematic of relationships among true, false, and floating ribs.

The elastic properties of cartilage permit the ribs to be twisted on the long axis (torqued) without breaking. Thus, the rib cage is quite strong (being made up predominantly of bone), but capable of movement (being well-endowed with resilient cartilage).

The rib cage also gives significant protection to the heart and lungs. The rib cage also provides the basis for respiration, and the general structure of the barrel deserves some attention at this juncture.

As you can see in Figure 2-16, the ribs make their posterior attachment along the vertebral column. If a fly were to walk along the superior surface of a rib, starting from the tip of the head and walking to the point of attachment at the sternum, it would start out by walking in a posterolateral direction, but would quickly round a curve that would aim it toward the front. Its hike would be along a great, sweeping arc ending when it reached the cartilaginous portion of the sternal attachment. In short, the rib's course—running posterolateral and then arching around to the anterior aspect of the body—provides the bony structure for most of the posterior, lateral, and anterior aspects of the thorax. In addition, the fly would have hiked downhill, because the ribs slope downward when the rib cage is inactive and at equilibrium. The beauty of the rib cage, the vertebral attachments, and the chondral (cartilaginous) portion of the sternal attachment is that the rib cage can elevate, providing an increase in lung capacity for respiration.

The posterior attachment of the rib is made through a gliding (arthrodial) articulation with the thoracic vertebrae, thus permitting the rib to rock up in both lateral and anterior aspects during inspiration. As mentioned, most of the ribs actually attach to two vertebrae.

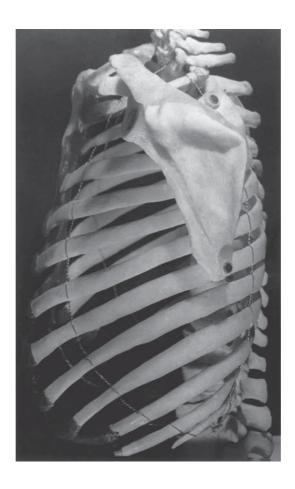

Figure 2-16. Lateral view of the rib cage. The downward tilt of the rib cage in front provides one of the mechanisms for increasing the volume of the thorax during respiration.

manubrium sterni: L., handle of sternum

xiphoid: Gr., sword

ensiform: L., swordlike

Sternum

The sternum has three components: the **manubrium sterni**, the **corpus** (body), and the **xiphoid** or **ensiform process** (see Figure 2-17). The sternum has articular cavities for costal attachment, with the manubrium sterni providing the attachment for the **clavicle** and first rib, and the second rib articulating at the juncture of the manubrium and corpus, known as the **manubrosternal angle**. The corpus provides articulation for five more ribs by means of relatively direct costal cartilage, and the remaining (false) ribs 8, 9, and 10 are attached by means of more indirect costal cartilage.

The sternum provides an excellent opportunity to investigate anatomy with your own hands. As you look at Figure 2-17 of the sternum, you can palpate your own sternal structures. First, find your "Adam's apple" (actually, the thyroid cartilage of the larynx), then bring your finger downward until you reach the significant plateau at about the level of your shoulders. This is the superior surface of the manubrium sterni, and is known as the **suprasternal** or **sternal notch**. Ignoring the tendon which you can feel on either side, palpate the bone that is directed laterally. This is the clavicle. If you can feel the place where the clavicle articulates with the manubrium, you can probably find the articulation of the first rib immediately inferior to it. If you once again find the sternal notch and draw your finger downward

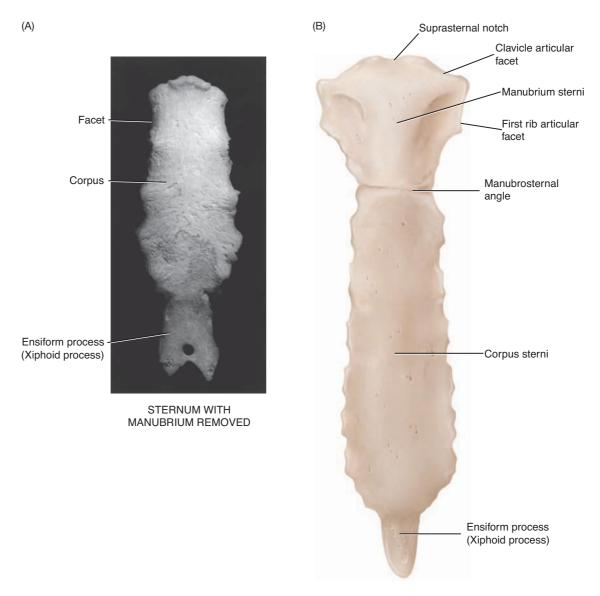

Figure 2-17. Schematic and photo of sternum. Note that the manubrium has been removed from the sternum on the left. Source: Delmar/Cengage Learning

about two inches, you may feel a very prominent bump, which is the manubrosternal angle or junction. Now if you draw your finger downward another four or five inches, you can find the point at which the sternum and xiphoid process articulate, an important landmark for individuals performing cardiopulmonary resuscitation (CPR). You have also found the anterior-most attachment of your diaphragm.

In summary:

- The **rib** cage is composed of 12 ribs (7 true ribs, 3 false ribs, and 2 floating ribs).
- The **cartilaginous attachment** of the ribs to the sternum permits the ribs to rotate slightly during respiration, allowing the rib cage to elevate.



Congenital Thorax Deformities

A number of congenital (present at birth) problems may occur within the thoracic wall. Pectus excavatum is a condition in which the sternum and costal cartilages are depressed relative to the rib cage. This depression may be bilateral or asymmetrical, providing the individual with costal flaring, a broadbut-thin chest and hook-shoulder deformity. The deformity can be repaired surgically but may reoccur, especially during the period of rapid growth in puberty. The opposite deformity, pectus carinatum, involves protrusion of the sternum anteriorly. Surgical repair is typically successful.

Poland's syndrome is a congenital condition in which both the pectoralis major and minor muscles are absent, and the child has fusion of the fingers or toes (syndactyly). The muscles may be partially or completely absent, and the breast is typically involved. In significantly affected individuals, the anterior portions of ribs 2 through 5 and their cartilaginous portions may be absent as well. Although the muscle cannot be restored, surgery can correct the defect of the rib cage to establish thoracic symmetry.

Cleft sternum is a rare congenital deformity that can have devastating consequences. In the simple and more benign case, the sternum has a simple cleft as a result of failure of the sternal bars during gestation. The cleft is covered with skin, and the heart and diaphragm are normal. Ectopia cordis is a life-threatening form of cleft sternum, in which the infant is born with the heart exposed extrathoracically. Repair of this condition is extremely difficult.

You may wish to examine the thorough discussion of these disorders in Schamberger (2000).

- The construction of the rib provides the characteristic curved barrel shape of the rib cage.
- At rest the ribs slope downward, but they elevate during inspiration.

Soft Tissue of the Thorax and Respiratory Passageway

Deep to the rib cage lies the core of respiration. Gas exchange for life occurs within the lungs—spongy, elastic tissue that is richly perfused with vascular supply and air sacs. Healthy, young lungs are pink, whereas older lungs that have undergone the stresses of modern, polluted life are distinctly gray. Communication between the lungs and the external environment is by means of the respiratory passageway, which includes the oral and nasal cavities, larynx, trachea, and bronchial tubes.

The **trachea** is a flexible tube, approximately 11 cm in length and composed of a series of 16 to 20 hyaline cartilage rings that are open in the posterior aspect. This tube runs from the inferior border of the larynx for about 11 cm, where it bifurcates (divides) at a point



trachea: Gr., tracheia, rough

known as the **carina trachea** to become the left and right **mainstem bronchi** (or **bronchial tubes**), which serve the left and right lungs, respectively (see Figure 2-18).

The tracheal rings are 2 to 2.5 cm in diameter, and 0.4 to 0.5 cm wide. They are connected by a continuous mucous membrane lining, which provides both continuity and flexibility. The ring is discontinuous in the posterior aspect, allowing for increase and decrease of the diameter of the ring, an action largely controlled by the trachealis muscle. The gap between the rings is spanned by smooth muscle that is in a steady state of contraction until oxygen needs of an individual increase, at which time the muscle relaxes. That is, the tube is in a state

carina: L., keel of boat

bronchi: Gr., bronchos, windpipe



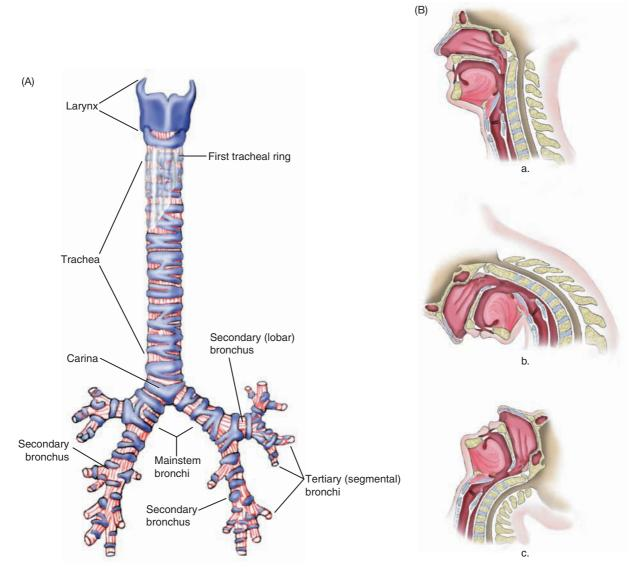

Figure 2-18. (A) Bronchial passageway, including trachea, mainstem bronchi, secondary (lobar) bronchi, and tertiary (segmental) bronchi. (B) Effect of head posture on airway patency (modified from data and view of Moser and Spragg, 1982). *(continues)*

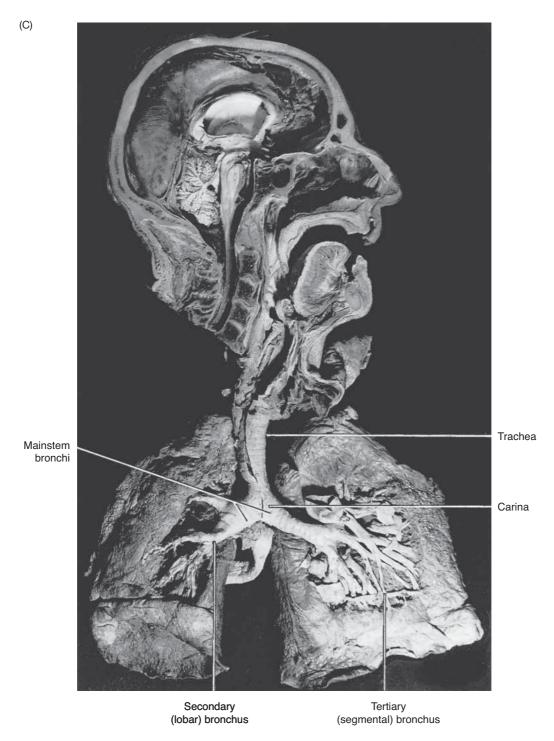

Figure 2.18 continued. (C) Respiratory passageway from oral cavity to segmental bronchi. Note that lungs have been dissected to reveal the bronchi within.

of slight constriction until oxygen needs are sufficiently great that the muscle action is inhibited, at which time the diameter of the trachea increases to improve air delivery to the lungs. The inner mucosal lining of the trachea is infused with submucosal glands that assist in cleaning the trachea.

The cartilaginous rings of the trachea are particularly well suited for the task of air transport. Because the process involves drawing air into the lungs and expelling it, pressures (negative and positive) must be generated to get that gas moving, but pressure tends to collapse or expand tissue that is not reinforced for strength. However, a strictly rigid tube will not permit the degree of flexibility dictated by an active life (i.e., differential head and thorax movement). Thus, the trachea must be both rigid and flexible. In response to this need, the trachea is built of hyaline cartilage rings connected by fibroelastic membrane. The cartilage provides support, while the membrane permits freedom of movement.

Posterior to the trachea is the **esophagus**. The esophagus is a long, collapsed tube running parallel to and behind the trachea, providing a conduit to the digestive system. It retains its collapsed condition except when occupied with a **bolus** of food being propelled by gravity and peristaltic contractions to the waiting stomach.

The trachea bifurcates to form the right and left **mainstem** (or main) bronchi. The right side forms a 20-30° angle relative to the trachea, and the left forms a 45–55° angle. (This explains why the right lung is most often the landing site for the errant peanut that makes it past the protective laryngeal structure!)

The lungs are a composite of blood, arterial and venous network, connective tissue, the respiratory pathway, and tissue specialized for gas exchange.

The **bronchial tree** is characterized by increasingly smaller tubes as one progresses into the depths of the lungs, but the total surface area at any given level of the tree is greater than that of the level before it. There are 14 generations of the bronchial tree in the left lung, and 28 generations in the right lung, beginning with the single trachea. The mainstem bronchi bifurcate off the trachea to serve the left and right lungs, while **lobar** (intermediate) bronchi supply the lobes of the lungs. Further branchings occur, down to the final **terminal respiratory bronchioles**. This division process is shown in Table 2-2 and Figure 2-19. Within the cartilaginous passageway, there are 1 trachea, 5 lobar bronchi, 19 segmental bronchi, and so forth.

The lobar or secondary divisions serve the lobes of the lungs. The right lung is composed of three lobes, separated by fissures. The left lung has only two lobes (see Figure 2-19). Space on the left is taken up by the heart and **mediastinal** or "middle space" structures. The right mainstem bronchus divides to supply the superior, middle, and inferior lobes of the right lung. The left mainstem bronchus bifurcates to serve the superior and inferior lobes of the left lung, although there bolus: L., lump

mediastinum: L., medius, middle



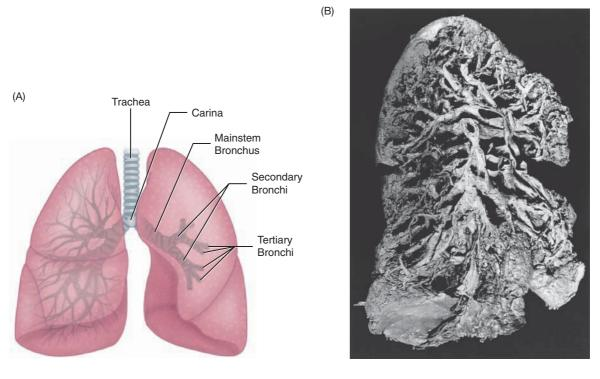

Figure 2-19. (A) Bronchial tree (B) Lung dissected to reveal bronchial passageway.

Nanotechnology and The Body

As technology advances, our susceptibility to design errors increases. Nanotechnology is the field involved in the production of nanoscale devices that include micromotors, molecule-sized robots, and chemical delivery systems. The nanoscale devices are proliferating as production abilities develop, but there remain questions about the body's response to them. The fact that the lungs are not capable of eliminating pollutants that are very small has prompted research into the impact of airborne nanoscale particles on respiration.

Recent evidence indicates that the effects of nanoscale particles may extend to the vascular supply, as well. We know that particulate pollution from automobiles in the 2.5 micrometer (called PM2.5 particles, or 2.5 parts per million) range is related to increases in heart disease. Recent evidence reveals that particles 1/10 the size (PM0.25) cause increases in the buildup of atherosclerotic plaque. These particles enter the lungs as pollution and, because of their minute size, are able to enter the blood stream. There they act like "cement," closing off the arteries of the vascular system. While the causal link has only been proven in mice (Araujo et al., 2008) there remains the distinct probability that what you can't see will hurt you!

On the flip side of the "nano-coin" is use of the technology as filters. Nanoscale materials are being developed that absorb specific toxins within the body. Nanoscale technology has the potential for being an exceptionally powerful societal force in the coming years.



is a vestigial middle lobe (called the *lingula*). The space of the missing lobe is taken up by the heart on the left side (see Figure 2-20).

The third level of branching serves the segments of each lobe. At this third level of division, the bronchi divide repeatedly into smaller

(A)

Right lung		Left lung	
Superior lobe Apical Posterior Anterior	1 2 3	Superior lobe Upper division Apical/Posterior Anterior	1 & 2 3
Middle lobe Lateral Medial	4 5	Lower division (lingular) Superior lingula Inferior lingula	4 5
Inferior lobe Superior Medial basal Anterior basal Lateral basal Posterior basal	6 7 8 9 10	Inferior lobe Superior Anterior medial basal Lateral basal Posterior basal	6 7 & 8 9 10

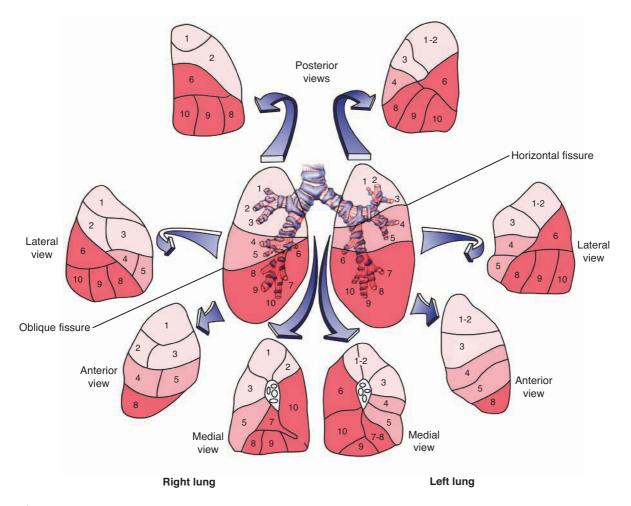

Figure 2-20. (A) Schematic representation of lungs, showing lobes and segments. (continues)

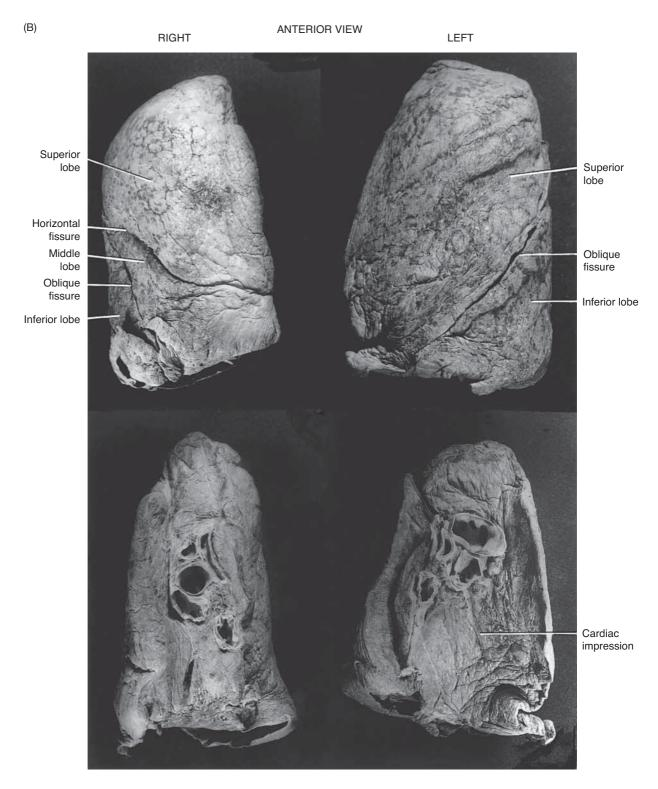

MEDIAL VIEW

Figure 2.20 continued. (B) Anterior and medial view of lungs. *(continues)*Source: Delmar/Cengage Learning

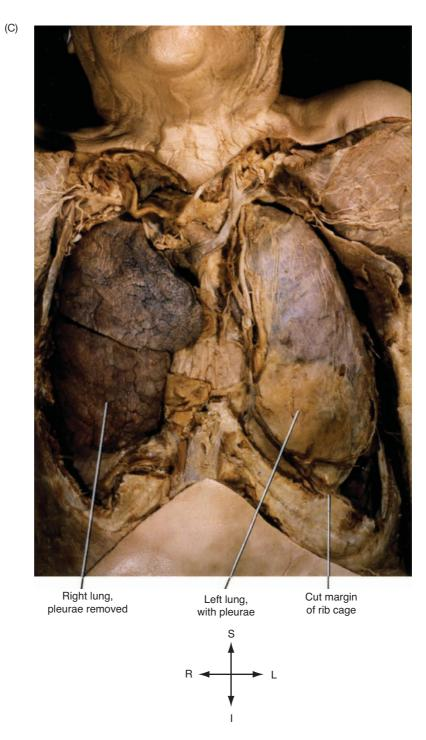

Figure 2.20 continued.
(C) Anterior view of lungs in *situ*.
Note that the pleural lining has been removed from the right lung, while it remains on the left lung.

and smaller cartilaginous tubes, with the final tube being the **terminal** (end) **bronchiole** (see Figure 2-21).

This repeated branching has an important effect on respiratory function. Examination of Table 2-2 reveals that there are 28 generations of subdivisions in the respiratory tree, providing a truly amazing amount of surface area for respiration. Although the cross-sectional

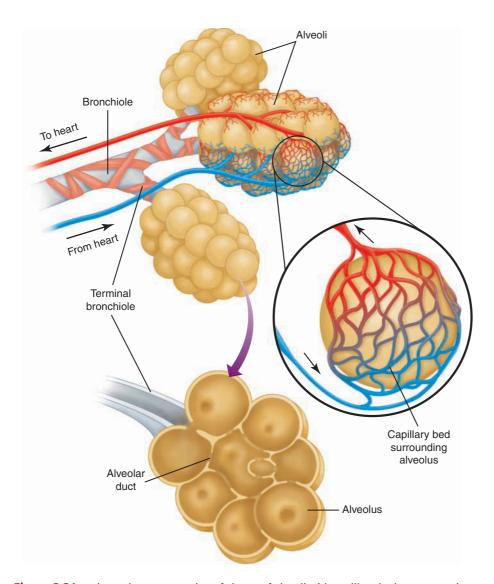

Figure 2-21. Schematic representation of cluster of alveoli with capillary bed. Lower portion shows a cross-section through alveoli and terminal bronchiole.

area of the trachea is about 5 cm² (about the size of a quarter), the cross-sectional area of the 300,000,000 alveoli would equal 70 m², or the area of a throw rug large enough to cover a $10' \times 24'$ room!

The first nine divisions of the bronchial tree are strictly conductive and cartilaginous, being designed only to transport gas between the environment and the lungs. Successive divisions of the noncartilaginous airway reach a minimal diameter of 1 mm. This conducting zone, which includes the conducting regions of both the upper and lower respiratory tracts and terminates with the terminal bronchioles, makes up approximately 150 mL in the adult, a volume known as *dead air* because air that does not descend below the space cannot undergo gas exchange with the blood.

The final seven divisions are actual respiratory zones comprised of the respiratory bronchioles, alveolar ducts, and alveoli. The respiratory bronchioles ("little bronchi") are the terminal bronchioles, serving the alveoli.

The terminal bronchiole is small (about 1 mm in diameter) and at its end becomes the alveolar duct, which in turn communicates with the alveolus. The alveoli are extremely small (approximately 1/4 mm in diameter) but extremely plentiful, with approximately 300 million in the mature lungs.

You might think of the final respiratory exchange region as a series of apartment houses. As you can see in Figure 2-20, the respiratory bronchioles are the entryways for each apartment building, and the alveolar duct is the passageway to the individual "apartment," the alveolus. Each of these alveoli is between 200 and 300 microns in diameter, which is quite small because a micron is one thousandth of a millimeter. Put another way, you could place five alveoli in the space between the millimeter marks on your ruler.

This "apartment house" analogy will serve you as you read about the devastating effects of emphysema on respiration. Among other things, emphysema removes the "walls" within individual "apartments," greatly reducing the surface area available for participation in gas exchange.

The alveoli at this terminal point do the real work of respiration by virtue of their architecture and relationship with the vascular supply (see Figure 2-21). The alveolar lining is made up of two types of cells, Type I and Type II pneumocytes. Type I pneumocytes (membranous pneumocytes) are flat cells that are directly involved in gas exchange. Type II cells (cuboidal cells) are the source of the surfactant, a substance that reduces surface tension, that is released into the alveolus to alter the surface tension to keep the alveoli from



Keeping the Airway Open in Respiratory Emergency

In times of respiratory emergency, it sometimes becomes necessary to ensure that the respiratory pathway remains patent (open). In a conscious patient, the normal head and neck orientation places the mouth at a 90° angle with the airway above the larynx (pharynx). If an unconscious individual's head drops forward (see Figure 2-18B), the airway may become occluded and limit respiration.

In some cases, there may be concern that the vocal folds or airway above the larynx will not remain open, so an emergency tracheostomy will be performed (*tracheo* = trachea; *stoma* = mouth). This medical procedure involves opening an artificial passageway into the trachea, typically 1-3 cm below the cricoid cartilage.

collapsing during respiration. When Type I cells are damaged, Type II cells will proliferate, becoming Type I cells in a regenerative process. The rich investment with alveoli makes the lungs spongy, because the surfactant at that level promotes inflation of the alveoli.

The alveolar wall is extraordinarily thin, ranging from 0.35 to 2.5 microns (by comparison, a red blood cell is 7 microns in diameter), and this quality promotes rapid transfer of gas across the membrane. The capillaries in the lungs are the most dense in the body, being approximately 10 microns long and 7 microns wide. Their extremely small size and prolific presence permit 100 to 300 mL of blood to be spread over 70 square meters of surface. Moser and Spragg (1982) note that this is the equivalent of spreading one teaspoon of blood over a square meter of surface.

Gastroesophageal Reflux

The esophageal orifice is situated in the inferior laryngopharynx and is enveloped by the musculature of the inferior pharyngeal constrictors. The cricopharyngeus muscle, which is actually part of the inferior constrictor, controls the size of the orifice by contracting to constrict the opening.

Gastroesophageal reflux refers to the reintroduction of gastrointestinal contents into the esophagus and respiratory passageway. This condition may be found in the newborn and very young child who has a weak esophageal sphincter or hypersensitivity of the esophageal sphincter, resulting in reflux, inability to retain nourishment, and life-threatening malnutrition. It is not uncommon among children with cerebral palsy, typically resulting in frequent vomiting, loss of nutrition, and aspiration pneumonia (see clinical note on aspiration).

The size of the esophageal opening may be reduced surgically through a procedure known as Nissen fundoplication ("sling"), thereby inhibiting regurgitation of stomach contents. Nissen fundoplication involves surgical narrowing of the esophageal opening by releasing a flap of tissue from the stomach, followed by elevation and suturing of the flap to the esophageal orifice. The child may receive nutrition through a tube run through the nasal cavity into the esophagus (nasogastric tube; naso = nose; gastric = stomach) or through orogastric feeding, (oral feeding a.k.a. "gavage") again via tube.

Surgical placement of a gastronomy tube may be required if reflux cannot be controlled adequately to guarantee nutrition. This procedure, referred to as "gastronomy," results in surgical placement of a feeding tube into the stomach wall. Similarly, "jejunostomy" is the placement of a feeding tube into the small intestine. For a more detailed discussion, see Langley and Lombardino (1991).



Aspiration

Although not directly related to respiratory anatomy or physiology, aspiration is an issue in maintaining respiratory function. Aspiration refers to entry of liquid or solid materials into the lungs. Fluids or solids may enter the lungs as a result of some failure in strength, coordination, sensation, or awareness. Patients who are intubated to support respiration during crisis are also at risk for aspiration because the airway is artificially kept open. Vomitus or reflux from the stomach (logically via the esophageal opening at the level of the larynx) readily enters the unprotected lungs through the larynx. To prevent aspiration of foreign matter into the lungs, the endotracheal tube is surrounded by an inflatable cuff. This cuff completely seals off the airway above the tube. When the cuff is to be removed, the area above the cuff can be suctioned to remove any material that may be lodged in the airway. Aspiration of foreign matter into the lungs is a very real danger in cases of neurological deficit, and an individual who has had a stroke, or who has cerebral palsy or another compromising condition, is particularly vulnerable. The patient may demonstrate diminished or ineffective (nonproductive) cough, as well as reduced muscular strength and control of the muscles of deglutition, and perhaps diminished ability to recognize the threat involved. In children with cerebral palsy, reduction in coordinated movement ability may also arise from the neurological deficit.

Because the client with neurological deficit may not be aware or competent to seek help, it is wise to know the symptoms of aspiration. If the client's voice sounds wet or gurgly, or if the client has a history of respiratory illnesses, the client is at risk for aspiration pneumonia. Likewise, the client may have a weak, breathy vocalization or cry, indicating laryngeal muscle weakness and the potential for lack of adequate protective function.

Each alveolus is richly supplied with blood for gas exchange from more than 2000 capillaries. A little multiplication will reveal that there are more than 600,000,000,000 (600 billion) capillaries involved in gas exchange, reminding us of the amount of vascular tissue in the lungs. The lungs also have an intricate lacework of cartilage, because the bronchial tree is invested with this supportive tissue, and because most of the levels of branching of this tree contain cartilage.

During normal quiet respiration, the blood spends only about half a second in the capillaries, with gas exchange occurring within the first quarter of its transit through the pulmonary system. The **pulmonary artery** branches to follow the bronchial tree, ultimately serving the gas exchange process at the alveolar level. There is a parallel vascular supply to oxygenate the lung tissue (the bronchial arteries). The maintenance of lung tissue via the bronchial arteries requires only about 50 mL of blood per minute, whereas the pulmonary system will process approximately 5000 mL per minute.

The bronchial tree and trachea are obvious conduits for contaminants as well as air. The nasal and oral passageways provide some protection from respiratory contamination, but nature has not caught

pulmonary: L., pulmonarius, pertaining to the lungs

Protection against Trauma

The lungs are obviously important for life function, and are designed with damage control in mind. The two lungs are encased in separate pleural linings, so that if one lung is penetrated by an object (such as happens when a lung is punctured by a broken rib), the other lung will continue to function. Likewise, the segmented nature of lungs is a protective device. If a lung is punctured, the extremely rich vascular bed will cause significant and dangerous bleeding. The segmented nature of the lungs provides some protection against total lung failure: Bleeding in one segment is confined to that segment, at least until the bronchial tree is filled with blood.

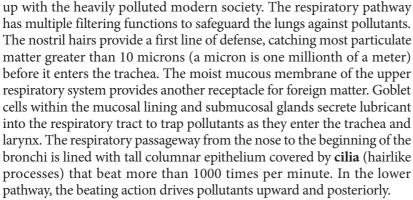

The beating epithelia progressively move the material up the bronchi to the level of the vocal folds in the larynx, at which time the individual feels the stimulation of secretion at the vocal folds and clears the throat. That "ahem" creates just enough force to blow the mucus off the folds (**mucus** is the dense fluid product of mucous membrane tissue), where it can be swallowed without further ado. Unfortunately, these beating epithelia may be damaged by pollutants such as cigarette smoke, resulting in failure of this system. Particles in the 2 to 10 micron range will settle on the walls of the bronchi, where they will be eliminated by these beating epithelia. If a particle is less than 2 microns, it will generally reach the alveolus.

The lymphatic system provides a final cleaning stage for the respiratory tissue. Particles not eliminated by the beating epithelia are removed by means of the lymphatic system, which serves even the minute the terminal bronchiole. Pollutants are suspended in mucus and migrate to the bronchioles through coughing, where they can be eliminated by the lymphatic system.

The respiratory passageway also protects the lungs by warming and humidifying the air as it enters. Cold air reduces the ability of the lungs to exchange gasses, and the lower humidity of cold air dries the delicate alveolar tissue, reducing mobility and making the tissues more susceptible to infection. The mucous membrane is highly vascularized, permitting rapid transfer of heat from blood to air.



Emphysema

Emphysema is generally considered to be a product of a modern society that has not solved its pollution problems. Often the disease results from tobacco smoking, but it may also arise from living in an industrial environment. Its progression is slow and may be arrested to some degree by altering the respiratory environment by, for example, eliminating smoke and other pollutants.

The overwhelming cause of emphysema in modern society is smoking cigarettes, although it is not the only source. Alpha-1 antitrypsin deficiency, an inherited disorder, can result in the absence of an enzyme that regulates lung cleansing. The result is a form of self-destruction wherein the cleansing mechanism destroys the lung tissue. You will recall that the bronchial passageway is lined with ciliated epithelia that beat continuously to remove contaminants from the respiratory tract. This continuous waste removal process is seriously hampered by pollutants that, in the early stages of emphysema, destroy the "cilia". The mechanism for emphysema appears to be as follows.

The absence of "cilia" greatly reduces the cleaning ability of the respiratory system and hampers the removal of waste products, promoting deposition of pollutants within the alveoli. The alveoli undergo a significant morphological (form) change: The walls of the alveoli break down and alveoli recombine so that clusters of alveoli become a single sac. Although this may seem benign, it has a devastating effect in that the surface area for gas exchange is greatly reduced.

A second morphological change arises as a compensation for the first. An individual with emphysema is faced with an continuous shortage of oxygen and is forced to attempt continually deeper inspirations to compensate, and a characteristic "barrel chest." Therefore, results from these efforts. (The thorax must be greatly expanded to accommodate the compromised alveolar surface area.)

This second morphological change causes a third pathological response. You will recall that the lower margin of the rib cage marks the point of attachment of the diaphragm. Because the rib cage is flared out due to emphysema, contraction of the diaphragm (which pulls on the rib cage) causes the rib cage to pull down and in medially, which actually reduces the size of the thorax rather than increasing it.

The final morphological change arising from this triad of tragedies is respiratory failure. The respiratory mechanism is highly compromised, leaving the individual susceptible to respiratory diseases such as pneumonia.

To summarize:

- A critical organ of the respiratory systems is the **lungs**, the right and left lung having three and two **lobes** respectively.
- Communication between the external and internal environments is by means of the trachea and bronchial tree.
- Repeated subdivisions of this bronchial tree end with the alveoli, the site of gas exchange.
- These highly vascularized alveoli provide the mechanism by which oxygen enters and carbon dioxide exits the bloodstream.
- Pollutants entering the respiratory tract are removed through the cleansing action of the beating epithelia that line the bronchial passageway.

MOVEMENT OF AIR THROUGH THE SYSTEM

The lung tissue is particularly prepared to process the gases of life by virtue of its construction. Such great design, however, would be useless without a mechanism for taking air into and out of the lungs.

We have already discussed the mechanics of the system, so you should be familiar with the idea that the lungs expand as a result of enlargement of the structure surrounding them. We contract the diaphragm to enlarge the vertical dimension (superior-inferior dimension), and elevate the rib cage to enlarge the transverse **dimension** (antero-posterior and lateral dimensions). You might be curious about *how* these changes cause the lungs to expand. The key is having a closed system.

You will recall that the cavity holding the lungs is supported by muscle and bone that cover every centimeter of the thoracic wall. Likewise, the bottom of the thoracic cavity is completely sealed by the diaphragm, making the thorax almost impervious to the outside world, were it not for the respiratory passageway. The only way air can enter or leave the lungs is by means of the tubes connected to them (the bronchial tree, continuous with the upper respiratory passageway).

Now comes the tricky part. The lungs are simply placed inside this cavity, not held to the walls by ligaments or cartilage. It is as if you placed a too-small sponge in a too-large bottle, because the thoracic volume is *greater* than that of the lungs at rest.

The lungs and inner thoracic wall are each completely covered with a **pleural lining** (Figure 2-22) that provides a means of smooth contact for rough tissue, as well as a mechanism for translating the force of thorax enlargement into inspiration. The lungs are encased in linings referred to as the **visceral pleurae**, and the thoracic linings are the **parietal pleurae**. The regions of the parietal pleurae are identified by location: mediastinal, pericardial, diaphragmatic, parietal, and apical pleurae. The mediastinal **pleura** covers the mediastinum and the **diaphragmatic pleura** covers the diaphragm. The **costal pleurae** cover the inner surface of the rib cage. The **apical pleurae** cover the superior-most region of the rib cage.

pleural: Gr., pleura, a side

costal: L., costae, coast

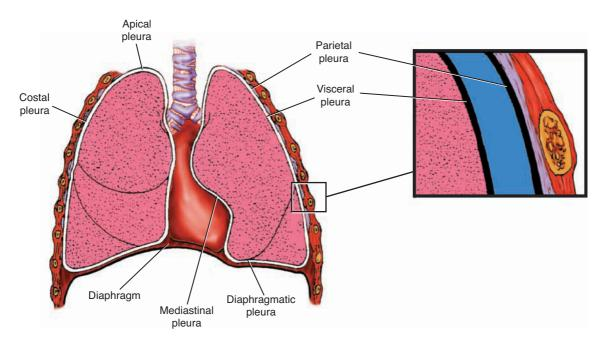

Figure 2-22. Pleural linings of the lungs and thorax. Parietal pleurae include costal, diaphragmatic, mediastinal, and apical pleurae. Visceral pleurae line the surface of the lungs.

Source: Delmar/Cengage Learning

venules: L., venula, tiny veins

The pleural membranes are composed of elastic and fibrous tissue and are endowed with **venules** and lymphocytes. Although it is convenient to think of the pleural linings as being separate entities, the visceral and parietal pleurae are actually continuous with each other. These wrappings completely encase both the lungs and the inner thorax, with the reflection point being the hilum (root of lung, at about the level of T4 or T5). This continuous sheet provides the airtight seal required to permit the lungs to follow the movement of the thorax.

Understanding how these pleura help us breathe will take a little thought. You have probably experienced the difficulty involved in separating two pieces of plastic food wrap, especially if there is fluid between the two sheets. There is a degree of surface tension arising from the presence of fluid and highly conforming surfaces that helps



Pleurisy

Pleurisy is a condition in which the pleural linings of the thoracic cavity are inflamed. When the inflammation results in "dry pleurisy," the patient will experience extreme pain upon breathing as a result of the loss of lubricating quality of the intrapleural fluid. "Adhesions" may result, in which portions of the parietal pleurae adhere to the visceral pleurae. (The patient may experience "breaking up" of these adhesions for quite some time following his or her bout with pleurisy.) Pleurisy may be unilateral or bilateral and may result in excessive fluid (potentially purulent) in the pleural space.

keep the sheets together. Cuboidal cells within the pleural lining produce a mucous solution that is released in the space between the parietal and visceral pleurae. This surfactant reduces the surface tension in the lungs and provides a slippery interface between the lungs and the thoracic wall, permitting easy, low-friction gliding of the lungs within the thorax. The presence of surfactant keeps the two sheets from clinging to each other. The two surfaces conform to each other as a result of the fluid bond between them, and a negative pressure is maintained by lack of contact with the outside atmosphere. (If you puncture a lung, the bond is broken.)

When you contract the **diaphragm**, the pleural lining of the diaphragm maintains its contact with the visceral pleurae of the two lungs above it causing the lungs to expand. Likewise, if you expand the thorax transversely by elevating the rib cage, you will find that the lungs will follow faithfully. In this manner, the lungs are able to follow the action of the muscles without actually being attached to them.

The pleural linings serve another function as well. Because the mating surfaces of the two linings are infused with a serous secretion, the friction of movement of the two linings is greatly reduced, making respiration much more efficient. When this fluid is lost or reduced, as in the disorder known as *dry pleurisy*, the friction is greatly increased and pain results. As a protection, each lung is separately endowed with a pleural lining. If the lining of one lung is damaged through disease or trauma, we still have the other lung in reserve.

We have discussed the lungs and hinted at the second most important muscle of the body (the diaphragm), but have glossed over the fact that the most important muscle of the body (the heart) is located deep within the thorax, in a region known as the **mediastinum**. The heart is encased in the mediastinal pleurae, along with nerves, blood vessels, lymphatic vessels, and the esophagus (see Figure 2-23).

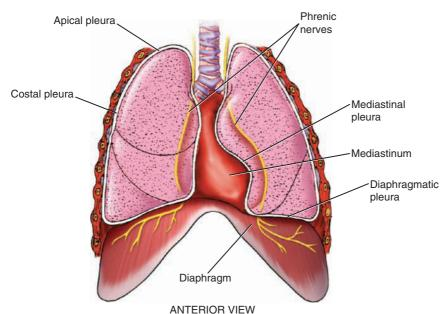

Figure 2-23. Relationship among mediastinum, diaphragm, and lungs. Note the phrenic nerve innervation of the diaphragm.

Source: Delmar/Cengage Learning

The mediastinum is the most protected region of the body. This space is occupied primarily by the heart, as well as by the trachea, the major blood vessels, nerves, the thymus gland, lymph nodes, and the conducting portion of the gastrointestinal tract known as the esophagus.

The mediastinum lies deep to the bony thorax and its muscular coverings and is nestled deep to the lungs. Its central location in the body betrays its importance to all regions, and its critical placement surrounded by lung tissue guarantees efficient transfer of gas to (and from) the blood pumped by the heart.

Because the heart is such an important muscle, it is located deep within several layers of thick muscle and bone. In the posterior are the vertebrae and the massive muscles of the back, and the anterolateral aspect of the thorax is a strong wall of bone and muscle. The heart is well protected against most trauma, with the exception of romantic disappointment!

The organs and structures of the mediastinum are encased by a continuation of the parietal pleurae. This lining provides a low-friction mating surface between the lungs and the middle space. The visceral pleural lining of the lungs adjacent to the mediastinum is termed the mediastinal pleurae.

The left and right phrenic nerves serving the diaphragm pass anterior to the root structures of the lungs, coursing along the lateral surfaces of the pericardium (the membranous sac enclosing the heart) to innervate the diaphragm. The left and right vagus nerves enter the posterior mediastinum to innervate the heart, first passing behind the root structures of the lung, coursing inferiorly to the anterior and posterior surfaces of the esophagus. They descend through the diaphragm adjacent to the esophagus through the esophageal **hiatus** to innervate the abdominal viscera. The vagal pulmonary branches provide a parasympathetic nerve supply for the lungs, with nerve fibers found even in the smallest bronchioles. The vagus mediates the cough reflex and control of the airway diameter.

Movement of the rib cage for inspiration requires muscular effort. Muscles of respiration may be divided into muscles of inspiration and expiration (see Table 2-3). Before delving into these muscles, we should give you a word of caution. The primary muscles of respiration are relatively easy to identify, but we will inevitably make some assumptions about function of secondary muscle groups based on muscle attachment. It is also wise to explain at the start that expiration can be either forced or passive but is much more often a passive process. Thus, the muscles of expiration are not always active and depend on some other forces to help us eliminate carbon dioxide-laden air.

hiatus: L., an opening

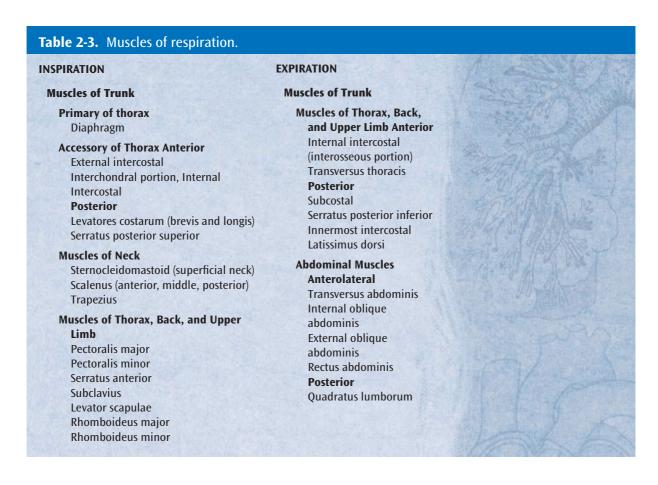

In summary:

- The lungs are covered with **pleural linings** which, in conjunction with the thoracic wall, provide the mechanism for air movement through muscular action.
- When the diaphragm contracts, the lungs are pulled down because of the association between the pleurae and the diaphragm.
- **Diaphragmatic contraction** expands the lungs, drawing air into them through the bronchial passageway.

MUSCLES OF INSPIRATION

As with many voluntary bodily functions, inspiration is a graded activity. Depending on the needs of your body, you are capable of **quiet inspiration**, which requires only one muscle, and **forced inspiration**, which calls on many more muscles. We enlist the help of increasingly larger numbers of muscles as our respiratory needs increase. You may wish to refer to Appendix C for a summary of the muscles of respiration.

If the lungs are to expand and fill with air, the thorax must increase in size as well. As mentioned, there are only two ways this can happen. The first way to expand the thorax is to increase its **vertical** (superiorinferior) dimension, a process that occurs for both quiet and forced



inspiration. First, picture the lungs encased in bone around the barrel-shaped midsection of the rib cage, and bounded above by the clavicle and first rib. Remember that the rib cage is open at the bottom.

A thin but strong muscle placed across the bottom margin of the rib cage, configured like a drum-head, would be an economical means of expanding the size of the rib cage without having to manipulate the bony portion at all. The thorax and abdominal cavity below are separated by one of the most important muscles of the body, the diaphragm.

The diaphragm takes the form of an inverted bowl, with its attachments along the lower margin of the rib cage, sternum, and vertebral column. It forms a complete separation between the upper (thoracic) and lower (abdominal) chambers, and when it contracts, the force of contraction is directed downward toward the abdominal viscera. This contraction results in elongation of the cavity formed by the ribs, so that the lungs expand and air enters through the respiratory passageway.

Primary Inspiratory Muscle of Thorax

Diaphragm

The primary muscle of inspiration is the diaphragm. As seen in Figure 2-24, the diaphragm completely separates the abdominal and thoracic cavities (with the exception of vascular and esophageal hiatuses).

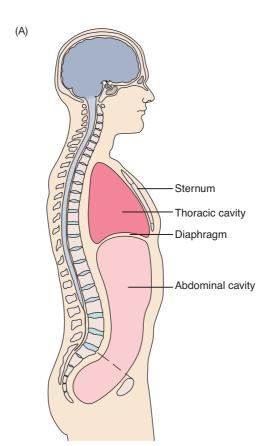



Figure 2-24. (A) Lateral-view schematic of the diaphragm and thorax. Notice that the diaphragm courses markedly down from the sternum to the vertebral attachment, completely separating the thorax from the abdomen. (continues)

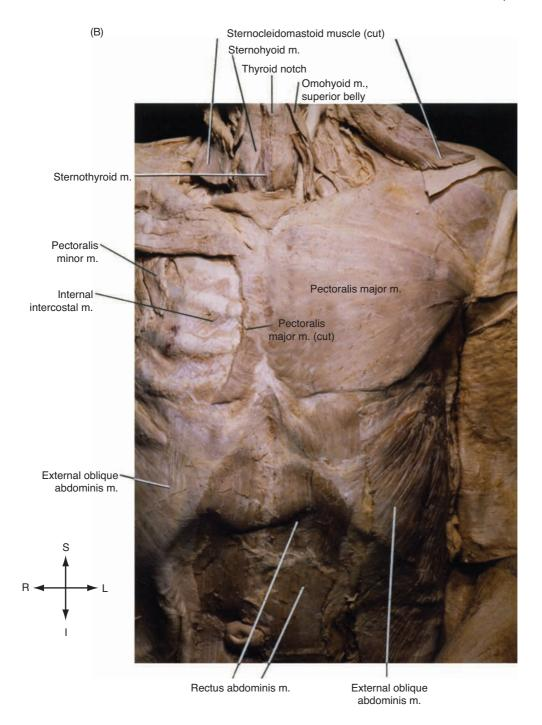

Figure 2-24 continued. (B) Anterior view of rib cage.
Source: Delmar/Cengage Learning

The edges attach along the inferior boundary of the rib cage, to the xiphoid process, and to the vertebral column in the posterior aspect. The intermediate region is made up of a large, leafy aponeurosis called the **central tendon**. When the muscle contracts, muscle fibers shorten

and the diaphragm pulls the central tendon down and forward. Let us look at this extremely important muscle in detail.

The muscle fibers of the diaphragm radiate from the central tendon, forming the sternal, costal, and vertebral attachments. The anterior-most sternal attachment is made at the xiphoid process, with fibers coursing up and back to insert into the anterior central tendon. Lateral to the xiphoid, the fibers of the diaphragm attach to the inner border of ribs 7 through 12 and to the costal cartilages to form the costal attachment. In the posterior aspect, the vertebral diaphragmatic attachment is made with the corpus of L1 through L4 and transverse processes L1.

The fibers from these attachments course upward and inward to insert into the central tendon (see Figure 2-25). The posterior vertebral attachment also provides support for the esophageal hiatus. The vertebral attachment is accomplished by means of two **crura**. The right crus arises from attachment at L1 through L4, wherein the fibers

crura: L., crosses

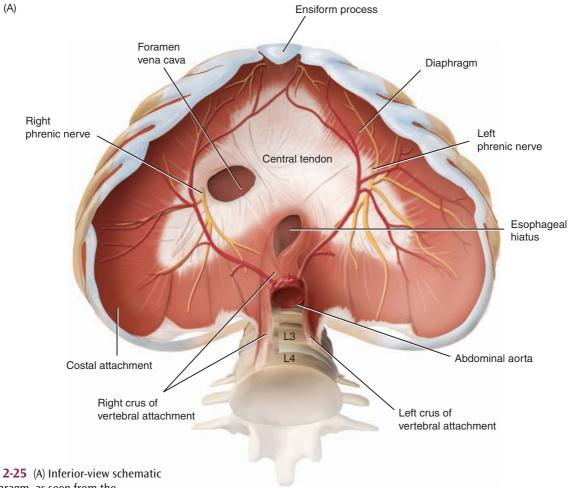

Figure 2-25 (A) Inferior-view schematic of diaphragm, as seen from the abdominal cavity. (continues)

Source: Delmar/Cengage Learning

INFERIOR VIEW

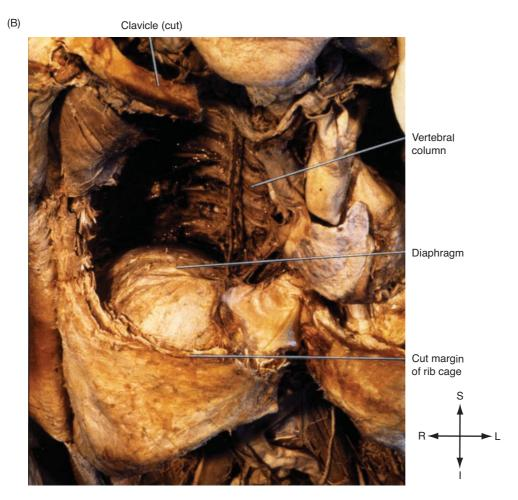

Figure 2-25 continued. (B) Photograph of superior view of diaphragm. Source: Delmar/Cengage Learning

ascend and separate to encircle the esophageal hiatus. Fibers of the left crus support this endeavor by passing to the left of the hiatus.

Although the diaphragm separates the thorax from the abdomen, the need for nutrients dictates that there be communication between the oral cavity and abdominal region. The region below the diaphragm also has vascular needs, and these require supply routes through the diaphragm.

There are three openings (diaphragmatic hiatuses) through which structures pass. As seen in Figure 2-25, the descending abdominal aorta passes through the aortic hiatus located adjacent and lateral to the vertebral column. The esophageal hiatus, through which the esophagus passes, is found immediately anterior to the aortic hiatus, while the inferior vena cava traverses these two cavities by means of the foramen vena cava (which is in the right-central aspect of the diaphragm as viewed from above).

The actual muscle fibers of the diaphragm radiate from the imperfect center formed by the central tendon. Careful examination of the forces of muscular contraction will be most helpful in later discussion of muscular contraction and action. Realize, again, that muscle can perform only one task, and that is to shorten. If a muscle is attached to two points, shortening will tend to bring those two points closer together, or simply tense the muscle if neither point is capable of moving. The diaphragm will stretch your understanding of this basic muscle function somewhat. Movement of the diaphragm will not make a great of sense, although the principles of muscle action and resulting shortening of the muscle still hold, until you realize where the points of attachment really are.

Figure 2-26 is a schematic drawing of the diaphragm and central tendon. First, look at the upper portion of the figure. If you choose some subset of those fibers and shorten them, the end result will be that the central tendon moves toward the point of firm attachment, the origin. But when the diaphragm contracts, all fibers contract together, which means that all fibers will pull equally on the central tendon. Now look at the second part of the figure and trace the same effect. If you contract (shorten) one fiber, the central tendon will move down toward the origin of the fiber. If you contract the entire diaphragm, the net result will be that the diaphragm is pulled down as a unit. Notice that the fibers in the front are longer than those in the back. *Contraction of the diaphragm has the result of pulling the*

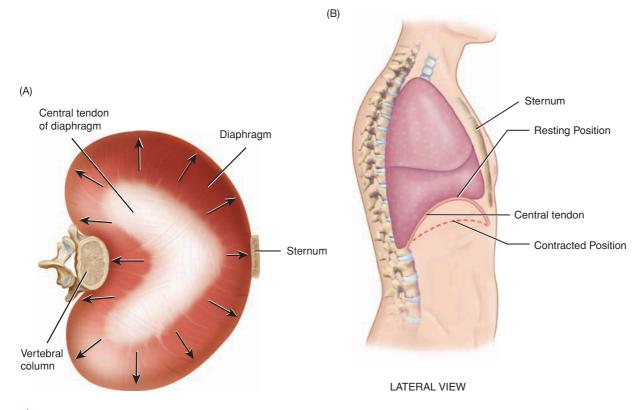

Figure 2-26. (A) Schematic of transverse view of the diaphragm with central tendon. The arrows depict the direction of force upon contraction of the diaphragm. (B) This lateral view of the diaphragm shows that contractions of the diaphragm pull the central tendon down.

central tendon down and forward. It is directly analogous to placing someone in the middle of a blanket while a host of his or her friends pull on all of the corners of the blanket. When the friends pull together, the person in the middle flies up. Because the diaphragm has the shape of an inverted bowl, pulling on the edges (muscular contraction) draws the center down, but (gravity notwithstanding) the analogy holds.

The prominent central tendon is the last element of the diaphragm that we need to consider. Look again at Figure 2-26 and notice that the central tendon is a crescent-shaped aponeurosis that is white and translucent. The tendon tends to conform to the prominence of the vertebral column in the thoracic cavity, so its shape mimics the curvature of the transverse thoracic cavity. It has the flexibility of an aponeurosis, but has no contractile qualities. It depends on the radiating fibers of the diaphragm for movement. Above the central tendon is the heart, and this tendon provides a strong and secure floor for that mediastinal organ.

Innervation of the diaphragm is by means of the **phrenic nerves** (see Figure 2-23). The diaphragm can be placed under voluntary control (you can hold your breath), but it is primarily under the control of the autonomic system (you have no choice but to breathe eventually). Nature has provided bilateral innervation of the diaphragm, supporting the notion that this is an exceptionally important unpaired muscle. The phrenic nerves originate in the **cervical plexus** (a *plexus* is a group of nerves coming together for a common purpose) from spinal nerves C3, C4, and C5 on both sides of the spinal cord.

The phrenic nerve descends deep to the omohyoid and sternocleidomastoid muscles and superficial to the anterior scalenus muscle, into the mediastinal space on the left and right sides of the heart. The fibers descend and divide to innervate the superior surface of the diaphragm. One branch (the left and right phrenicoabdominals) descends deep to innervate the inferior surface. The left branch is longer than the right, because it has a greater distance to travel around the mediastinum. The phrenic nerve mediates both motor and sensory information. The lower intercostal nerve serves the inferior-most boundary of the diaphragm.

One final comment is warranted on the diaphragm and its action. Throughout this description we have ignored the abdominal viscera; beneath the diaphragm are numerous organs that undergo continual cycles of compression during respiration, a fact that will work to the advantage of anyone wishing to forcefully exhale (or perform the Heimlich maneuver, as we shall see).

To summarize:

- The primary muscle of inspiration is the **diaphragm**, the dividing line between the thorax and the abdomen.
- The fibers of the diaphragm pull on the **central tendon**, resulting in the downward motion of the diaphragm during inspiration. This movement expands the lungs in the vertical dimension.

Muscle: Diaphragm, Sternal head Xiphoid process of sternum Origin: Course: Superiorly and medially

Insertion: Central tendon

Innervation: Phrenic nerve arising from cervical plexus of spinal nerves

C3, C4, C5

Function: Depresses central tendon of diaphragm; enlarges vertical

dimension of thorax; distends abdomen

Muscle: Diaphragm, Costal head Origin: Inferior margin of ribs 7–12 Course: Superiorly and medially

Insertion: Central tendon

Innervation: Phrenic nerve arising from cervical plexus of spinal nerves

C3, C4, C5

Function: Depresses central tendon of diaphragm; enlarges vertical

dimension of thorax; distends abdomen

Muscle: Diaphragm, Vertebral head

Origin: Corpus of L1, transverse processes of L1–L5

Course: Superiorly and medially

Insertion: Central tendon

Innervation: Phrenic nerve arising from cervical plexus of spinal nerves

Function: Depresses central tendon of diaphragm; enlarges vertical

dimension of thorax; distends abdomen



Accessory Muscles of Inspiration

Although the diaphragm is the major contributor to inspiration, it needs help to meet the needs of your body for **forced inspiration**. If you take a look at Figure 2-27, you will see the rib cage from the side. Direct your attention first to the way the ribs run: They are directed distinctly downward as they make their path to the front of the skeleton. Next, imagine raising the ribs in front, and realize that when you do that, the front of the rib cage expands. Swinging those ribs up means that they will swing out a bit in both anterior and lateral aspects, thereby increasing the volume of the rib cage.

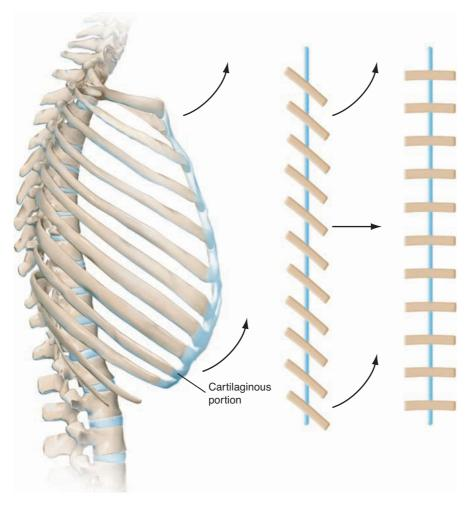

Figure 2-27. Schematic of rib cage from the side. Notice that the ribs slant down as they run forward. During inspiration the rib cage will elevate, as shown by the arrows. On the right side, the "Venetian blinds" shown from the side demonstrate the change in volume achieved by elevation of the rib cage.

Source: Delmar/Cengage Learning

For a demonstration this function in everyday terms, look at Figure 2-27 showing venetian blinds from the side. When they are closed, they are similar to the rib cage at rest, and when they are tilted, so that you can see through them, they are similar to the point of elevation of the ribs. That elevation brings the ribs more nearly horizontal, just like the blinds, which increases the overall front-back dimension.

Because the goal is to raise all of the ribs and all parts of the ribs, we must have muscles attached to broad areas of the ribs to achieve this. The external intercostal muscles (see Figure 2-28) are positioned so that when they contract, the entire rib cage elevates, with most of the distance moved being in the front aspect.

By labeling these muscles as accessory muscles of inspiration we are acknowledging the simple fact that we could perform the respiratory act without them. They provide a significant increase in the amount of air we are able to process, but one is capable of surviving on diaphragmatic support alone, in absence of the accessory muscles. You most likely are using little of the accessory muscles as you quietly read this text, but you would probably invoke them to help you discuss this chapter in front of the class. We will differentiate these based on region of the body: anterior and posterior thoracic muscles, neck muscles, and muscles of the arm and shoulder.

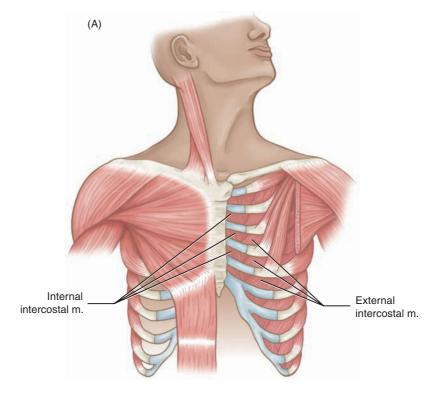

Figure 2-28. (A) Rib cage with external and internal intercostal muscles. Note that on the left rib cage the fascia covering the internal intercostals has been removed. External intercostals are absent near the *sternum*, and thus one can see the deeper internal intercostals within that region. *(continues)*

Source: Delmar/Cengage Learning

Anterior Thoracic Muscles of Inspiration

- External Intercostal
- Interchondral Portion, Internal Intercostal

External Intercostal and Interchondral Portion, Internal Intercostal Muscles. The external intercostal muscles are among the most significant respiratory muscles for speech. They not only provide a significant proportion of the total respiratory capacity, but they also perform functions that are uniquely speech-related.

As you can see in Figure 2-28, the 11 external intercostal muscles reside between the 12 ribs of the thorax, providing the ribs with both unity and mobility. The external intercostal muscles originate in the lower surface of each rib (except rib 12), and course downward and inward to insert into the upper surface of the rib immediately below. These muscles provide a unified surface of diagonally slanting striated muscle on all costal surfaces of the rib cage with the exception of the region near the sternum, because contraction of external intercostal fibers in that region would provide little benefit (and perhaps some negative effect) to the job of increasing cavity size.

The external intercostal muscles are covered with the translucent intercostal membrane that separates them from the internal intercostal muscles.

The internal intercostal muscles (to be discussed) are predominantly muscles of expiration, with the exception of the chondral portion.

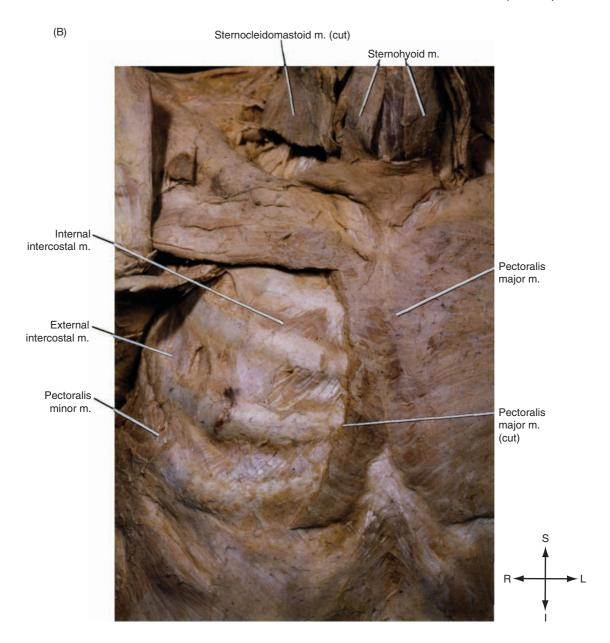

Figure 2-28 continued. (B) Photograph showing some accessory muscles of inspiration and expiration. Source: Delmar/Cengage Learning

The **parasternal** (near the sternum) portion of the internal intercostal muscles encompassing the chondral aspect of the ribs has been shown to be active during forced inspiration. The musculature is quite capable of segmental activation, so that one portion of this muscle can contract while contraction of the rest of the muscle is inhibited. The cross-laced effect of external and internal intercostal muscles forms a strong protective barrier for the lungs and heart and an impervious cavity for the forces of gas exchange.

Functionally, the external intercostal muscles elevate the rib cage. When the rib cage is elevated, the flexible coupling of the costo-sternal attachment permits the chondral portion of the ribs to rotate as they elevate. The net result is that the sternum remains relatively parallel to the vertebral column even as the rib cage expands, increasing the anterior dimension and thus the volume of the lungs (see Figure 2-27).

Innervation of the external intercostal muscles is achieved by the anterior divisions of the 12 pairs of thoracic spinal nerves, identified by the location of the region they innervate. The thoracic intercostal nerves arise from T1 through T6, and the thoracoabdominal intercostal nerves that pass into the abdominal wall arise from T7 through T11. These intercostal nerves supply not only the intercostal muscles but also a number of other muscles of respiration located in the anterior abdominal wall (see Figure 2-29).

Although the external intercostals account for most of the second dimensional change (the anterior-posterior dimension), there are other muscles which, by virtue of their arrangement, are assumed to be of help. Any muscle that attaches to the rib cage or sternum, and could feasibly elevate either, could assist in the process of inspiration.

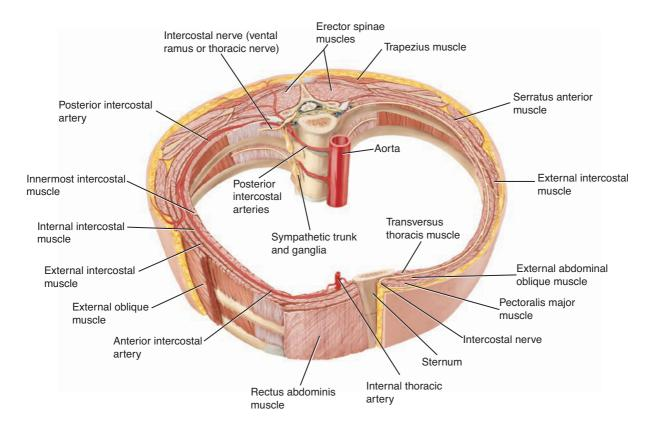

Figure 2-29. Schematic of intercostal nerves as seen from within the thoracic cavity.

Source: Delmar/Cengage Learning, After view and data of Netter, F. (2006). Atlas of Human Anatomy, 4e. Philadelphia, PA: Saunders.

Muscle: External intercostal muscles

Origin: Inferior surface of ribs 1–11

Course: Down and obliquely in

Insertion: Upper surface of rib immediately below

Innervation: Intercostal nerves: thoracic intercostal nerves arising from T1

through T6 and thoracoabdominal intercostal nerves from

T7 through T11

Function: Elevate rib

Muscle: Internal intercostal muscles, interchondral portion

Origin: Inferior margin of ribs 1–11

Course: Down and lateral

Insertion: Superior surface of the rib below

Innervation: Intercostal nerves: thoracic intercostal nerves arising from T2

through T6 and thoracoabdominal intercostal nerves from

T7 through T11

Function: Elevate ribs 1–11

Some other possible assistants in respiration are the **levatores costarum** (brevis and longis) and **serratus posterior superior**, shown in Figure 2-30. They elevate the rib cage on contraction.

Posterior Thoracic Muscles of Inspiration

- Levatores Costarum (Brevis and Longis)
- Serratus Posterior Superior

Levator Costarum (Brevis and Longis). If you examine the course of the levator costarum (elevators of the ribs) shown in Figure 2-30A you will see that shortening these muscles tends to elevate the rib cage. Although these muscles may appear to be muscles of the back, they are considered to be thoracic muscles. The **brevis** (brief) portions of the levator costarum originate on the transverse processes of vertebrae C7 through

Muscle: Levator costarum, brevis

Origin: Transverse processes of vertebrae C7–T11

Course: Obliquely down and out

Insertion: Tubercle of the rib below

Innervation: Dorsal rami (branches) of the intercostal nerves arising from

spinal nerves T2-T12

Function: Elevate ribs cage

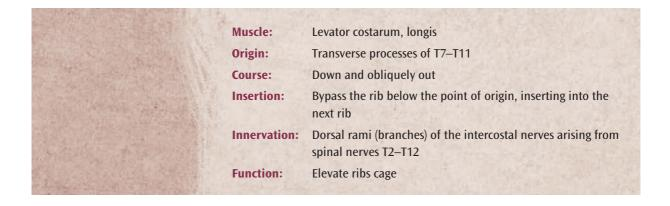

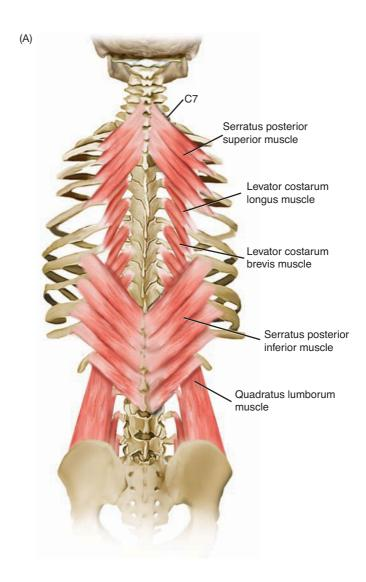

Figure 2-30. (A) Posterior thoracic muscles of inspiration. Note that the levatores costarum are present on all ribs, but in the superior aspect they are deep to the serratus posterior muscles. *(continues)*

Source: Delmar/Cengage Learning

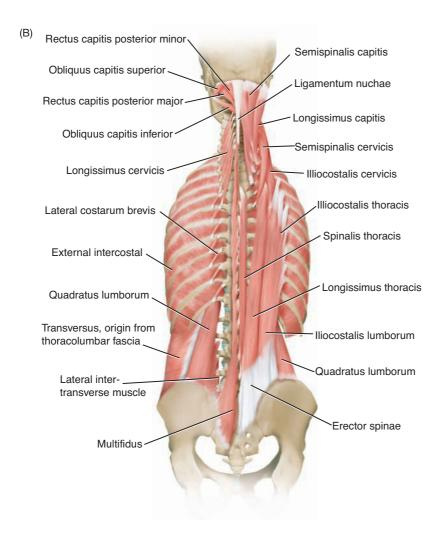

Figure 2-30 continued.

(B) Components of erector spinae muscle group, responsible for the movement and alignment of the vertebral column.

Source: Delmar/Cengage Learning

T11, for a total of 12 levator costarum brevis muscles. Fibers course obliquely down and out to insert into the tubercle of the rib below.

The **longis** portions originate on the transverse processes of T7 through T10, with fibers coursing down and obliquely out. The fibers bypass the rib below the point of origin, inserting rather into the next rib. You can see that the longis portion will have a greater effect on the elevation of the rib cage.

Much like the intercostal muscles, the levatores costarum take their innervation from the dorsal rami (branches) of the intercostal nerves arising from spinal nerves T2 through T12. Upon exiting the spinal column, the dorsal rami course abruptly back, dividing into medial and lateral branches. The lateral branch of the dorsal ramus provides innervation of the levatores costarum.

Serratus Posterior Superior. In Figure 2-30A you can see that, given their course, contraction of the serratus posterior superior muscles could easily contribute to the elevation of the rib cage.

The serratus posterior superior muscles take their origins on the spinous processes of C7 and T1 through T3. Fibers from these **Muscle:** Serratus posterior superior

Origin: Spinous processes of C7 and T1–T3

Course: Down and laterally

Insertion: Just beyond the angles of ribs 2–5

Innervation: Ventral intercostal portion of the spinal nerves T1–T4 or T5

Function: Elevate ribs 2–5

muscles course down and laterally to insert just beyond the angles of ribs 2 through 5. This more lateral insertion provides a significant enhancement of the mechanical advantage afforded this muscle; as compared with the levatores costarum brevis or longis. Innervation of the serratus posterior superior is completed by means of the ventral intercostal portion of the spinal nerves T1 through T4 or T5.

Erector Spinae (Sacrospinal Muscles). The erector spinae (or sacrospinal muscles) are not specifically involved in the process of respiration but rather serve to stabilize the vertebral column and thus the rib cage as well. These muscles are divided into three major types that appear as a single mass on superficial examination. In the lumbar and thoracic regions, the muscle is covered by the thoracolumbar fascia (Figure 2-30B). The erector spinae are deep to the serratus posterior inferior and rhomboids. The erector spinae muscles arise from a tendon attached to the sacral crest, lumbar vertebrae, and 11th and 12th thoracic vertebrae. The muscles arise as a unit from this tendon, and then get subdivided into three bundles: lateral (iliocostocervicalis), intermediate (longissimus), and medial (spinalis). Let us briefly look at each bundle in turn (see Figure 2-30B).

Lateral (Iliocostocervicalis) Bundle. This bundle is subdivided into three muscles: iliocostalis lumborum, iliocostalis thoracis, and iliocostalis cervicis. The iliocostalis lumborum is attached to the angles of the lower seven ribs. Iliocostalis thoracis continues from those ribs (6–12) and courses to insert into ribs 1–6, as well the transverse process of the seventh cervical vertebra. Iliocostalis cervicis arises as a continuation from ribs 3 through 6 to insert into the fourth through sixth cervical vertebrae.

Muscle: Iliocostalis lumborum

Origin: Sacral crest, L1-L5, T11-T12

Course: Up

Insertion: Angles of ribs 6–12

Innervation: Dorsal rami of lower cervical nerves and thoracic and lumbar nerves

Function: Stabilize and move vertebral column

Muscle: Iliocostalis thoracis

Origin: Ribs 6–12

Course: Up

Insertion: Ribs 1–6 and C7 vertebra

Innervation: Dorsal rami of lower cervical nerves and thoracic and

lumbar nerves

Function: Stabilize and move vertebral column

Muscle: Iliocostalis cervicis

Origin: Ribs 3–6

Course: Up

Insertion: C4–C6 vertebrae

Innervation: Dorsal rami of lower cervical nerves and thoracic and

lumbar nerves

Function: Stabilize and move vertebral column

Intermediate (Longissimus) Bundle. This bundle consists of three muscles: longissimus thoracis, longissimus cervicis, and longissimus capitis. The longissimus thoracis arises partially from the transverse processes of the lumbar vertebrae as well as the middle aspect of the thoracolumbar fascia. It inserts into the transverse processes of all of the thoracic vertebrae and the lower 10 ribs. The longissiumus cervicis is the apparent extension of the longissimus thoracis, arising from the upper four or five thoracic vertebrae, and inserting into the transverse processes of the second through sixth cervical vertebrae. The longissimus capitis arises from the transverse processes of the upper 4th and 5th cervical vertebrae, as well as from the articular processes of C3 and C4, to insert into the posterior mastoid process of the temporal bone. Together, these muscles provide great support for the vertebral column and become major players in neck extension during development.

Muscle: Longissimus thoracis

Origin: L1–L5 transverse processes and thoracolumbar fascia

Course: Up

Insertion: T1–T12 vertebrae, transverse processes and ribs 3–12

Innervation: Dorsal rami of lower cervical nerves and thoracic and

lumbar nerves

Function: Stabilize and move vertebral column

Muscle: Longissimus cervicis

Origin: T1-T5 vertebrae

Course: Up

Insertion: C2-C6 vertebrae, transverse processes

Innervation: Dorsal rami of lower cervical nerves and thoracic and lumbar

nerves

Function: Stabilize and move vertebral column

Muscle: Longissimus capitis

Origin: C1-C5 vertebrae

Course: Up

Insertion: Posterior mastoid process of temporal bone

Innervation: Dorsal rami of lower cervical nerves and thoracic and lumbar

nerves

Function: Stabilize and move vertebral column

Medial (Spinalis) Bundle. This bundle consists of three muscles as well: spinalis thoracis, spinalis cervicis, and spinalis capitis. The spinalis thoracis is medial to the longissiumus thoracis, arising from the posterior spines of the 11th –12th thoracic vertebrae and L1–L3. It inserts into the upper fourth-eighth thoracic vertebrae (T4-T8). The muscle spinalis cervicis is often absent, but if it is present it courses from the nuchal ligament and posterior spine of C7 to insert into C2. Spinalis capitis is often indistinct from the semispinalis capitis, which arises from the posterior spine of T1–T6 and C7, as well as the articular processes of C4–C6, by means of a tendonous slip. The muscle inserts into the nuchal line of the skull and aids in neck extension and hyperextension.

Muscle: Spinalis thoracis

Origin: T-11 and T-12, L1-L3 vertebrae

Course: Up Insertion: T1-T8

Dorsal rami of lower cervical nerves and thoracic and lumbar **Innervation:**

nerves

Function: Stabilize and move vertebral column Muscle: Spinalis cervicis

Origin: Nuchal ligament and C7 vertebra

Course: Up

Insertion: C2 vertebra

Innervation: Dorsal rami of lower cervical nerves and thoracic and

lumbar nerves

Function: Stabilize and move vertebral column

Muscle: Spinalis capitis
Origin: T1–T6, C4–C7

Course: Up

Insertion: Nuchal line of skull

Innervation: Dorsal rami of lower cervical nerves and thoracic and

lumbar nerves

Function: Stabilize and move vertebral column

Accessory Muscles of Neck

- Sternocleidomastoid (Sternomastoid)
- Scalenes (Anterior, Middle, Posterior)

Several neck muscles assist in inspiration (see Figure 2-31). The **sternocleidomastoid** (alternately sternomastoid) muscle makes a direct attachment to the sternum and elevates that structure and the rib cage with it. Other potential muscles of inspiration are the **scalenus**

scalenus: L., uneven

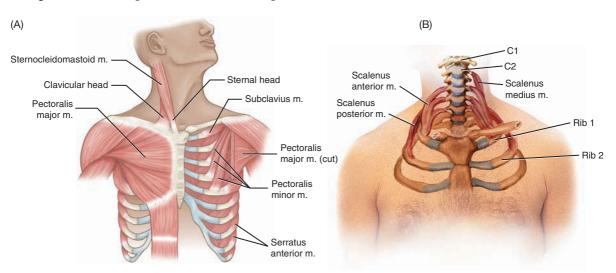

Figure 2-31. (A) Schematic of pectoralis major, pectoralis minor, sternocleidomastoid, subclavius, and serratus anterior muscles. (B) Schematic of scalenus anterior, medius, and posterior muscles.

anterior, medius, and posterior muscles, which are muscles of the neck. When they contract, they elevate the first and second ribs.

As with virtually all anatomical structures involved in speech, the muscles of the neck serve double duty. Although the muscles that will be discussed in this section are important for respiration, they are also sources of stability and control for neck flexion and extension. As an infant develops, it is the early control of neck musculature that marks the shift from the neonatal flexion position to one of balance between flexion and extension. When flexion and extension are balanced, the infant is well on the road toward whole-body stability required for speech.

Sternocleidomastoid. The sternocleidomastoid courses from origin on the mastoid process of the temporal bone to its insertion at the sternum (sterno) and clavicle (cleido) (see Figure 2-31). This muscle is prominent and its outline is easily visible on an individual, especially when the head is turned toward one side. When contracted separately, the sternocleidomastoid will rotate the head toward the side of contraction. When both left and right sternocleidomastoid muscles are simultaneously contracted, the sternum and the anterior rib cage will elevate.

The sternocleidomastoid and trapezius muscles derive their innervation from the 11th cranial nerve, spinal branch (XI) accessory. The spinal portions of the accessory nerves originate from rootlets that arise from the side of the spinal cord in the regions of C2 through C4 or C5. These fibers join to become the spinal root, ascending within the vertebral column behind the denticulate ligament. The spinal root enters the skull via the foramen magnum, where it joins with the cranial root to exit the skull through the jugular foramen. The spinal and cranial branches separate, with the spinal branch coursing to innervate the sternocleidomastoid. This is supported in this by its interconnection with C2 spinal nerve, which also innervates the muscle. This branch continues, descending deep to the trapezius muscle and above the clavicle, finally communicating with C3 and C4 to form a pseudoplexus, subsequently innervating the trapezius. The fibers of the cranial parts of the accessory nerve join the vagi to be distributed among skeletal muscles as vagal fibers.

Muscle: Sternocleidomastoid (sternomastoid) Origin: Mastoid process of temporal bone Course: Down Insertion: Sternal head: superior manubrium sterni Clavicular head: superior surface of clavicle **Innervation:** XI accessory, spinal branch arising from spinal cord in the

regions of C2-C4 or C5

Function: Elevates sternum and, by association, rib cage

Clavicular Breathing

Clavicular breathing is a form of respiration in which thorax expansion arises primarily through the elevation of the rib cage via contraction of the accessory muscles of inspiration, most notably the sternocleidomastoid. Clavicular breathing is often an adaptive response by an individual to some previous or present pathological condition, such as chronic obstructive pulmonary disease, which prohibits use of other means to expand the thorax. Because elevation of the sternum results in only a small increase in thorax size, clavicular breathing is a less-than-perfect solution to the problem of respiration.

Use of accessory muscles of inspiration to augment diminished respiratory support most typically includes the anterior, middle, and posterior scalene muscles (to elevate the first and second ribs) and the sternocleidomastoid (to elevate the sternum and increase the antero-posterior dimension of the rib cage). You may have seen patients with severe respiratory difficulties stretch out their arms and hold onto the back of a chair to breathe: when they do this, they give the pectoralis major muscles something to work against, thus allowing these muscles to increase the antero-posterior dimension. You may have also seen "shrugging" action by these patients, a sure sign that the trapezius muscle is in use to raise the rib cage.

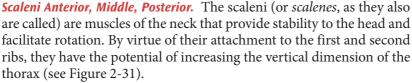

The anterior scaleni originate on the transverse processes of vertebrae C3 through C6, with fibers coursing down to insert into the superior surface of the first rib. The middle scaleni take their origin on transverse processes of vertebrae C2 through C7, also inserting into the first rib. The posterior scaleni insert into the second rib, having coursed from the transverse processes of C5 through C7.

The scaleni anterior are innervated by spinal nerves C4 through C6. The middle scalenes are innervated primarily by the cervical plexus derived from C3 and C4 (although spinal nerves C5 through C8 are also involved in their innervation). Spinal nerves C5 through C8 innervate the posterior scalenes.

Muscle: Scalenus anterior

Origin: Transverse processes of vertebrae C3–C6

Course: Down

Insertion: Superior surface of rib 1

Innervation: C4–C6

Function: Elevates rib 1

Muscle: Scalenus medius

Origin: Transverse processes of vertebrae C2–C7

Course: Down

Insertion: Superior surface of the first rib

Innervation: Cervical plexus derived from C3 and C4 and spinal nerves C5–C8

Function: Elevates rib 1

Muscle: Scalenus posterior

Origin: Transverse processes of C5–C7

Course: Down
Insertion: Second rib

Innervation: Spinal nerves C5–C8

Function: Elevates rib 2

Muscles of Upper Arm and Shoulder

The accessory muscles of the arm may assist the external intercostal in elevation of the thorax by virtue of their attachment to the sternum and ribs. Although not all have been confirmed through physiological study, the action of each of the following muscles has been thought to have the potential to increase the anterior-posterior dimension of the thorax.

- Pectoralis Major
- Pectoralis Minor
- Serratus Anterior
- Subclavius
- Levator Scapulae
- Rhomboideus Major
- Rhomboideus Minor
- Trapezius

Pectoralis Major and Minor. The pectoralis major is a large, fan-shaped muscle that originates from two heads (see Figure 2-31). The sternal head attaches along the length of the sternum at the costal cartilages, while the clavicular head arises from the anterior surface of the clavicle. The pectoralis major runs form the sternal and clavicular origins up and out to insert into the greater tubercle of the humerus. The muscle converges at the crest of the greater tubercle of the humerus. In respiration, the pectoralis major elevates the sternum and thus increases the transverse dimension of the rib cage.

The pectoralis minor originates on the anterior surface of ribs 2 through 5, with fibers coursing up to converge on the coracoid process of the scapula. As with the pectoralis major, respiratory function could involve elevation of the rib cage, although this function has not been verified for either muscle.

Muscle: Pectoralis major

Origin: Sternal head: length of sternum at costal cartilages

Clavicular head: anterior clavicle

Course: Fan out laterally, converging at humerus

Insertion: Greater tubercle of humerus

Innervation: Superior branch of the brachial plexus (spinal nerves C4–C7

and T1)

Function: Elevates sternum, and subsequently increases transverse

dimension of rib cage

Muscle: Pectoralis minor

Origin: Anterior surface of ribs 2–5 near chondral margin

Course: Up and laterally

Insertion: Coracoid process of scapula

Innervation: Superior branch of the brachial plexus (spinal nerves C4–C7

and T1)

Function: Increases transverse dimension of rib cage

Innervation of the pectoralis major and pectoralis minor is by the pectoral nerves arising from the medial and lateral cords of the brachial plexus, a formation of C5 through C8 and T1 spinal nerves (see Figure 2-32).

Serratus Anterior. The sawlike fingers of this muscle give it its name (*serratus* as in *serrated knife*). Fibers of the **serratus anterior** arise from ribs 1 through 9 along the side of the thorax, coursing up to converge on the inner vertebral border of the scapula. Contraction of the muscle may elevate the ribs to which it is attached and subsequently the rib cage (see Figure 2-31).

As with the pectoralis major and minor, the serratus anterior receives innervation from the brachial plexus. The long thoracic nerve arises from C5 through C7 and passes between the middle and posterior scalene neck muscles to descend to the level of the serratus anterior.

serratus: L., serratus, toothed; notched

Muscle: Serratus anterior

Origin: Ribs 1–9, lateral surface of thorax

Course: Up and back

Insertion: Inner vertebral border of scapula

Innervation: Brachial plexus, long thoracic nerve from C5 through C7

Function: Elevates ribs 1–9

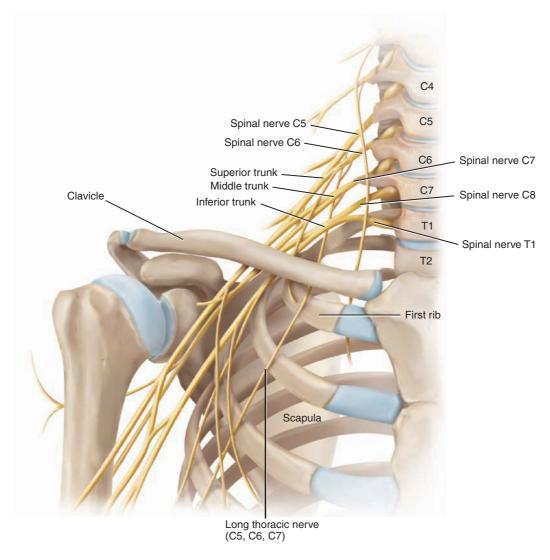

Figure 2-32. Schematic of brachial plexus arising from C5 through C8 and T1 spinal nerves. (Rendered from data and view of Twietmeyer and McCracken, 1992.)

Source: Delmar/Cengage Learning

Subclavius. As the name implies, the subclavius muscle courses under the clavicle, originating from the inferior margin of the clavicle and taking an oblique and medial course to insert into the superior surface of the first rib at the chondral margin. It is a small muscle that may elevate the first rib during inspiration (see Figure 2-31). The subclavius muscle is innervated by branches from the brachial plexus, with fibers originating in the fifth and sixth spinal nerves. The subclavius is not present in all people and is most likely a holdover from the days when our ancestors were quadrupeds.

Levator Scapulae. The levator scapulae provides neck support secondarily as a result of its function as an elevator of the scapula. This muscle originates from the transverse processes of C1 through C4, and courses down to insert into the medial border of the scapula

Muscle: Subclavius

Origin: Inferior surface of clavicle

Course: Oblique and medial

Insertion: Superior surface of rib 1 at chondral margin

Innervation: Brachial plexus, lateral branch, from spinal nerves 5 and 6

Function: Elevates rib 1

Muscle: Levator scapulae

Origin: Transverse processes of C1–C4

Course: Down

Innervation: Medial border of scapula **Innervation:** C3–C5 of cervical plexus

Function: Neck support: elevates scapula

(see Figure 2-33). As with the scaleni anterior, middle, and posterior, the levator scapulae derives its innervation from C3 through C5 of the cervical plexus.

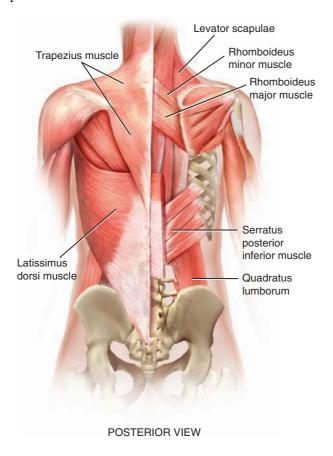

Figure 2-33. Accessory muscles of respiration: trapezius, levator scapulae, rhomboideus minor, rhomboideus major, serratus posterior inferior, latissimus dorsi, and quadratus lumborum.

Source: Delmar/Cengage Learning

rhomboideus: L., rhombus, parallelogram + oid, like

Rhomboideus Major and Minor. The rhomboids (major and minor) lie deep to the trapezius, originating on the spinous processes of T2 through T5 (**rhomboideus** major) and from C7 and T1. The muscle courses down and laterally to insert into the medial border of the scapula. The primary speech function of the rhomboids is the support they provide for the upper body, and especially for the stability of the shoulder girdle.

The rhomboids receive their innervation from the dorsal scapular nerves off the upper roots of the brachial plexus (C5). The dorsal scapular nerves pass through the scaleni medius muscles in their course to the rhomboids.

Trapezius. The trapezius muscle (see Figure 2-33) is a massive muscle making up the superficial upper back and neck, originating along the spinous processes of C2 to T12 by means of fascial connection. (The trapezius is alternately considered a muscle of the arm.) Fibers of this muscle fan laterally to insert into the acromion of the scapula and the superior surface of the clavicle. Contraction of this muscle clearly plays a significant role in elongation of the neck and head control.

For respiration, support is the primary function of the back muscles, although there are distinct respiratory actions, as we shall see. Back muscles provide a dense, multilayered mass of tissue that supports and protects (see Figure 2-33). Perhaps the most important function of these muscles is the maintenance of the delicate balance of upper body mobility in the face of required stability. To experience this firsthand, place both feet firmly on the ground while sitting erect, and then with

Rhomboideus major Muscle:

Spinous processes of T2-T5 Origin:

Course: Down and laterally in

Insertion: Scapula

Innervation: Spinal C5 from the dorsal scapular nerve of upper root of

brachial plexus

Function: Stabilizes shoulder girdle

Muscle: Rhomboideus minor

Origin: Spinous processes of C7 and T1

Down and laterally in Course: Insertion: Medial border of scapula

Innervation: Spinal C5 from the dorsal scapular nerve of upper root of

brachial plexus

Function: Stabilizes shoulder girdle Muscle: Trapezius

Origin: Spinous processes of C2 to T12

Course: Fan laterally

Insertion: Acromion of scapula and superior surface of clavicle

Innervation: XI accessory, spinal branch arising from spinal cord in the

regions of C2-C4 or C5

Function: Elongates neck: controls head

one arm reach straight ahead as if you were about to grasp an object beyond your reach. You will need to overextend when you do this, but if you attend to the musculature of your head, shoulders, and back, you will feel them tighten to support your efforts. Your shoulders rotated while the rest of your trunk remained relatively stable.

In the "big picture" of trunk control, the following back muscles are key players. The trapezius and levator scapulae muscles serve clear roles in neck elongation and head stability. Support for the vertebral column is provided by the trapezius muscle and the rhomboideus major and minor muscles, and this support serves respiration in a stabilizing manner. Finally, the erector spinae, discussed earlier play a vital role in

■ Trunk Stability and Upper Body Mobility

Infant motor development is a process of increasing the control of motor function: Control of speech musculature depends in large part on the development of trunk control. It is truly a "for want of a nail" situation: If the infant fails to develop neck extension, he or she will not develop the ability to balance neck extensors and flexors. Once the normal extension begins development, the back muscles begin to come under control, again becoming dynamically opposed by anterior trunk muscles. Through this interplay of antagonist and agonist trunk muscles, the infant develops the ability to rotate the trunk, stabilize the hips (and, of course, walk), and elevate the head in preparation for speech. Once controlled, the infant can rotate his or her head, differentiate mandible movement from head movement, and tongue from mandible. All the while, the infant is developing the dynamic aspects of laryngeal control that permit the larynx to descend and the tongue to become controlled.

This is a long-winded way of saying that, although the respiratory function of the back muscles is open to question, the absence of controlled use of the back muscles would most certainly result in loss of head control for speech, reduced differentiation of facial muscle control, and lack of laryngeal control due to the tonic imbalance of the torso. The indirect effects of muscle imbalance within the trunk are innumerable.



head, neck, and trunk stability. The clinical note on the development of motor coordination emphasizes the importance of trunk and back muscle development from an oral motor perspective.

In summary:

- The **diaphragm** is an exceptionally important muscle of inspiration, but there are many accessory muscles of inspiration and expiration that also serve respiration.
- Generally, muscles of the thorax and neck that elevate the rib cage serve some accessory function for inspiration.

In the next section we shall see that muscles that compress the abdomen or pull down on the rib cage also assist in expiration.



MUSCLES OF FORCED EXPIRATION

Active expiration requires that musculature act on the lungs indirectly to "squeeze" the air out of them. This is achieved in two ways. Because the rib cage expands in two dimensions, it makes sense that it will contract in two dimensions as well. The front-to-back dimension is expanded by elevating the rib cage, so active expiration should reduce that dimension. The rib cage can be pulled down by the internal intercostal muscles, the innermost intercostal muscles, and the transversus thoracis muscles. The second means of expanding the volume of the thorax is by increasing the vertical dimension through contraction of the diaphragm. If you examine Figure 2-34, you will

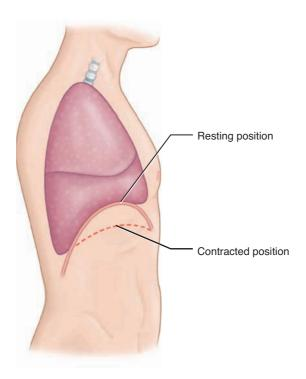

Figure 2-34. Lateral-view schematic of diaphragm showing relative position during inspiration and passive expiration.

LATERAL VIEW

realize that relaxing the diaphragm will return it to its original position, and no farther. If you note the viscera of the abdomen below the diaphragm, you can now see the second means of active expiration. If I could somehow squeeze my abdominal viscera, I will be able to push my diaphragm higher into the thorax and remove more air from my lungs. (If you want to verify this, have one of your friends perform a gentle version of the Heimlich maneuver on you and feel what happens with your respiration. Do you inhale or exhale?)

We can forcefully expire by contracting the muscles of the abdominal region which, in turn, squeeze the abdomen and force the viscera upward, reducing the size of the thorax. This is half of the reason you get "the wind knocked out of you" when someone punches you in the abdomen. See the clinical note for the other half of that story.

If you examine the abdominal muscles of expiration (see Figure 2-35), you will see that they are very much like a cummerbund, wrapping the abdomen into a neat package in the front, side, and back. The major players in the anterior abdomen are the **internal** and **external oblique abdominis**, **transversus abdominis**, and the **rectus abdominis** muscles. In the posterior abdomen, the **quadratus lumborum**, **iliacus**, and **psoas major** and **minor** muscles serve this function. If you look at Figure 2-33, you will see that the **latissimus dorsi** muscles also could support expiratory efforts, although studies on function of this muscle are contradictory.

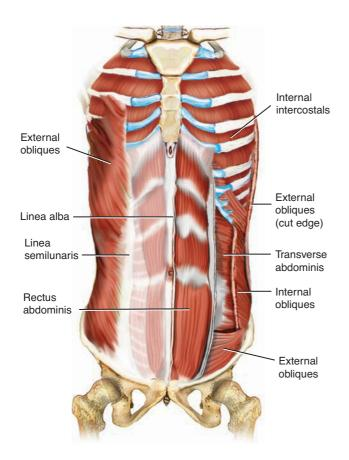

Figure 2-35. Accessory muscles of expiration and landmarks of the abdominal aponeurosis.

The layers of abdominal muscles provide excellent support for the rib cage during lifting and other body gestures. These gestures virtually demand fixing the thorax by inflating the lungs and closing off the vocal folds, and the abdominal muscles help to compress the viscera while simultaneously stabilizing the thorax.

Muscles of Thorax: Anterior/Lateral **Thoracic Muscles**

- Internal Intercostal (Interosseous Portion)
- Transversus Thoracis
- Innermost Intercostals

Internal Intercostal, Interosseous Portion

The interosseous portion of the internal intercostal muscles are significant contributors to forced expiration. As seen earlier in Figure 2-28, the internal intercostal muscles are pervasive in the thorax, originating on the superior margin of each rib (except the first) and running up and medially to insert into the inferior surface of the rib above. They are conspicuously absent in the posterior aspect of the rib cage near the vertebral column. Because the external intercostal muscles run at nearly right angles to the internals, these two sets of muscles provide significant support for the rib cage and protection for the ribs within, as well as maintenance of rib spacing.

The course of the muscle fibers is constant from the front to side to back of the rib cage. That is, while the fibers run up and medially in front, that translates to running up and laterally in the dorsal aspect.

Muscle: Internal intercostal, interosseous portion

Origin: Inferior margin of ribs 1-11

Course: Down and lateral

Superior surface of the rib below Insertion:

Innervation: Intercostal nerves: thoracic intercostal nerves arising from T2

through T6 and thoracoabdominal intercostal nerves from

T7 through T11

Function: Depresses ribs 1-11

"Getting the Wind Knocked Out of You"

Why *does* a blow to the abdomen result in your losing your breath? Logic would dictate that you would lose your breath from being hit in the chest. You will want to take a look at the explanation of reflexive responses in the clinical note entitled "paradoxical respiration," because that will go a long way toward explaining this response as well.

Try to recall what happened the last time you had the wind knocked out of you. First, something hit you in the abdominal region. From what you now know, forced expiration depends in large part on the contraction of the abdominal muscles which, in turn, causes the abdominal viscera to push the diaphragm upward and pull the thorax down. Both of these gestures remove air forcefully from the lungs.

This does not explain the agony you experience trying to regain respiratory control, however. When those muscles are passively moved (stretched), a stretch reflex is triggered which causes the muscle to contract involuntarily. This contraction only serves to increase the effect of being hit in the abdomen, because it is essentially doing the same thing the blunt force did. To cap it all your attempts to contract your diaphragm add a third dimension to the problem, because that will once again stretch the abdominal muscles and promote further reflexive contraction.



Use of Abdominal Muscles for Childbirth and Other Biological Functions

Nature has a way of getting the most use out of structures, and the abdominal muscles are a great example. Clearly, we use the abdominal muscles to force air out of the lungs, but they serve several other worthwhile (even vital) functions. The act of vomiting requires evacuation of the gastric or even intestinal contents, and doing so necessitates forceful action from the abdominal muscles.

A less obvious function has to do with thoracic fixation. For the muscles of the upper body to gain maximum benefit, they need to pull against a relatively rigid structure. The thorax can be made rigid by inhaling and then capturing the respiratory charge by closing off the vocal folds. To demonstrate this process, take a very deep breath and hold it: To do this you must close off the folds.

This thoracic fixing gives leverage for lifting (notice that you "grunt" when you lift because some air is escaping past the vocal folds, having been compressed by your muscular effort), but it also gives leverage for expulsion in the other direction. Defecation requires compression of the abdomen and an increase in abdominal pressure, and that process also demands thoracic fixation for efficiency.

Another not immediately obvious use for abdominal muscle contraction is childbirth. Although you may not have experienced this directly, you are probably familiar with midwives, nurses, or partners whose job it is to remind the mother-to-be to "breathe." It shouldn't surprise you to realize that the mother has not forgotten this basic biological process, but rather she has an overwhelming, deep biological urge to "push." The person who is doing the cheerleading is doing so to keep her from closing the vocal folds (you can't breathe through closed folds), because if she does, she will start pushing the baby to its new home before the time has come.



Besides their support function, the internal intercostal muscles also provide a mechanism for depressing the rib cage. As you can see from the schematic of Figure 2-36, when the interesseous portion of the internal intercostals contracts and shortens, the direction of movement is downward, and the expanded rib cage will become smaller.

Innermost Intercostal (Intercostales Intimi)

The innermost intercostal muscles are the deepest of the intercostal muscles, with fibers coursing between the inner costal surfaces of adjacent ribs. The innermost intercostals have a course parallel to those of the internal intercostal muscles, with fibers originating on the surface of the lower rib and coursing obliquely up to insert into the rib above. As with the external intercostals, the innermost intercostals are absent in the chondral portion of the ribs, becoming apparent first in the lateral aspect of the inner rib cage. The innermost intercostals are absent near the vertebral and sternal borders, are sparse in the upper thorax, and parallel the morphology of the internal intercostals. The innermost intercostals interdigitate with the subcostal muscles (see Figure 2-29).

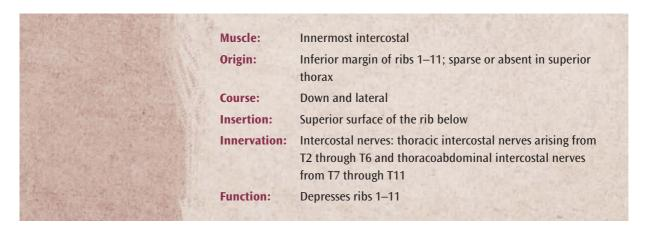

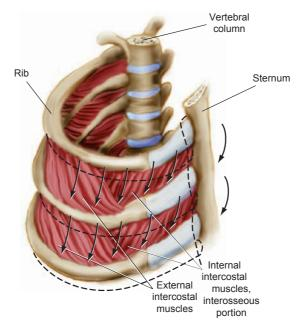

Figure 2-36. Effect of contraction of the interosseous portion of the internal intercostals is the rib cage down, thereby decreasing the volume of the lungs.

Source: Delmar/Cengage Learning

Transversus Thoracis

As the name implies, the transversus thoracis muscles (transverse muscles of the thorax) are found on the inner surface of the rib cage. The muscles originate on the margin of the sternum, with fibers coursing to the inner chondral surface of ribs 2 through 6. As seen in Figure 2-37, contraction of the muscles would tend to resist elevation of the rib cage and decrease the volume of the thoracic cavity.

Considering the proximity of the transversus thoracis to the internal intercostal muscles, it should not be surprising that the transversus thoracis takes its innervation from the same source (the thoracic intercostal nerves), as well as from the thoracoabdominal intercostal nerves and subcostal nerves derived from T2 through T1 spinal nerves.

Muscle: Transversus thoracis

Origin: Inner thoracic lateral margin of sternum

Laterally Course:

Insertion: Inner chondral surface of ribs 2-6

Thoracic intercostal nerves, thoracoabdominal intercostal **Innervation:**

nerves, and subcostal nerves derived from T2 through T12

spinal nerves

Function: Depresses rib cage

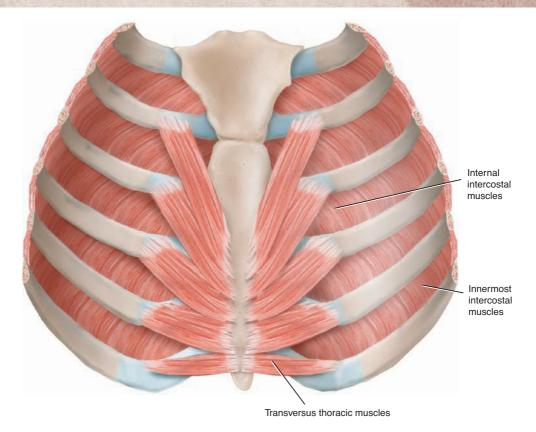

Figure 2-37. Transversus thoracis muscles, as viewed from within the thoracic cavity.

Source: Delmar/Cengage Learning

Posterior Thoracic Muscles

- Subcostals
- Serratus Posterior Inferior

Subcostals. The subcostals are widely variable but generally take a course parallel to the internal intercostals and thus have the potential of aiding expiration. The subcostals are found on the inner posterior wall of the thorax. Unlike the intercostal muscles, the subcostals may span more than one rib. The subcostals are innervated by the intercostal nerves of the thorax, arising from the ventral rami of the spinal nerves.

Serratus Posterior Inferior. The serratus posterior inferior muscles originate on the spinous processes of the T11, T12, and L1 through L3 and course up and laterally to insert into the lower margin of the lower five ribs. Contraction of these muscles would tend to pull the rib cage down, supporting expiratory effort (see Figure 2-33). The serratus posterior inferiors derive their innervation from the intercostal nerves arising from T9 through T11 and the subcostal nerve from T12.

Abdominal Muscles of Expiration

If you examine, once again, the skeleton in Figure 2-3 and imagine placing muscles in the region between the rib cage and the pelvis, you will realize that there are few places from which muscles can originate. Clearly one could attach muscles to the rib cage, vertebral column, and the pelvic girdle to give some structure, but that leaves a great deal of territory to

Muscle: Subcostal Inner posterior thorax; sparse in upper thorax; from inner Origin: surface of rib near angle Down and lateral Course: Insertion: Inner surface of second or third rib below Intercostal nerves of thorax, arising from the ventral rami of **Innervation:** the spinal nerves **Function:** Depresses thorax

> Muscle: Serratus posterior inferior

Origin: Spinous processes of T11, T12, L1-L3

Course: Up and laterally

Insertion: Lower margin of ribs 7-12

Innervation: Intercostal nerves from T9 through T11 and subcostal nerve

Function: Contraction of these muscles tends to pull the rib cage down,

supporting expiratory effort

cover in the anterior aspect. To deal with this, nature has provided a tendinous structure, the abdominal aponeurosis. Let us examine how it is constructed and then attach some muscles to that structure.

Figure 2-38 shows a schematic representation of the abdominal aponeurosis from the front, as well as in transverse section.

The linea alba (white line) runs from the xiphoid process to the pubic symphysis, forming a midline structure for muscular attachment. As the linea alba progresses laterally, it differentiates into two sheets of aponeurosis, between which is placed the rectus abdominis. This aponeurotic wrapping comes back together to form another band of tendon, the linea semilunaris. This tendon once again divides, but this time into three sheets of aponeurosis, which will provide us with a way to attach three more muscles to this structure.

linea alba: L., white line

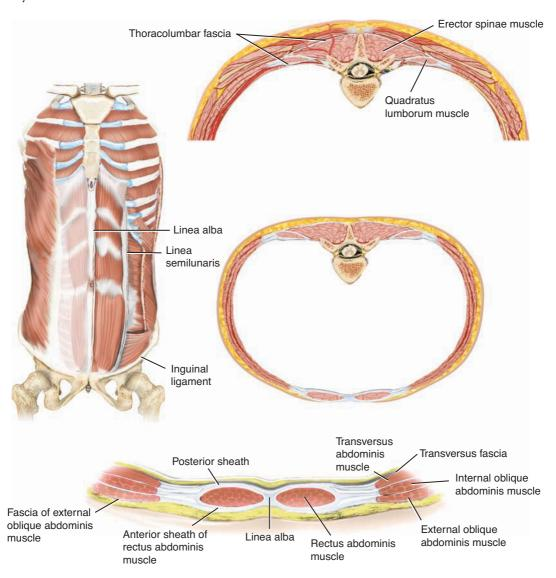

TRANSVERSE VIEW

Figure 2-38. (A) Schematic of abdominal aponeurosis as related to the abdominal muscles of expiration. (continues)

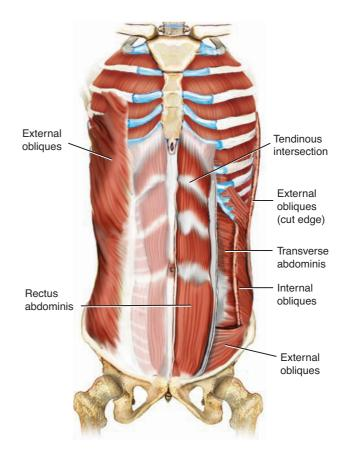

Figure 2-38 continued.

(B) Transversus abdominis, rectus abdominis, external and internal oblique abdominis muscles.

Source: Delmar/Cengage Learning

rectus: L., straight (not crooked)

In the posterior aspect, the fascia of the abdominal muscles join to form the lumbodorsal fascia. This structure provides for the union of three abdominal muscles (transversus abdominis, internal, and **external oblique abdominis**) with the vertebral column.

The external oblique aponeurosis communicates directly with the fascia covering the **rectus abdominis**, forming a continuous layer of connective tissue from the linea alba to the external oblique muscle.

Anterolateral Abdominal Muscles

The abdominal muscles of expiration function by compression of the abdominal viscera. This compression function is not only useful in respiration but also aids in defecation, vomiting, and childbirth (with vocal folds tightly adducted).

- Transversus Abdominis
- Internal Oblique Abdominis
- External Oblique Abdominis
- **Rectus Abdominis**

Transversus Abdominis. Lateral to the rectus abdominis is the transversus abdominis, the deepest of the anterior abdominal muscles (Figure 2-38). The transversus abdominis runs laterally (that is, horizontally; hence

Palpation of the Rib Cage

Although you cannot palpate your diaphragm, you can identify its margins easily enough. First, find your xiphoid process. This point marks part of the origin of the rectus abdominis, but the diaphragm attaches on the inner surface. Place your fingers on the xiphoid process and the muscle below, and breathe deeply in and out once. You can feel the rectus abdominis being stretched during inspiration. Now place the fingers of both hands at the bottom of the rib cage on either side of the sternum so that your fingers press into your abdominal muscles. Breathe out as deeply as you can and hold that posture while you bend slightly forward. Your fingers are marking the margin of the diaphragm, although you are palpating abdominal muscles.

Bring your fingers up to feel your ribs. Place your fingers between the ribs, with your little finger of each hand on the abdominal muscles below the rib cage. Breathe in a couple of times and feel the abdominal muscles first draw in and then tighten up as you reach maximum inspiration. Feel your rib cage elevate as you do this.

the name transversus), originating in the posterior aspect of the vertebral column via the thoracolumbar fascia of the abdominal aponeurosis. Its anterior attachment is to the transversus abdominis aponeurosis, as well as to the inner surface of ribs 6 through 12, interdigitating at that point with the fibers of the diaphragm. Its inferior-most attachment is at the pubis. Contraction of the transversus will significantly reduce the volume of the abdomen.

Innervation of the transversus abdominis is via the thoracic and lumbar nerves, specifically from the lower thoracoabdominal nerves (derived from T7 to T12) and first lumbar nerve, iliohypogastric and ilioinguinal branches.

Transversus abdominis Muscle:

Origin: Posterior abdominal wall at the vertebral column via the

thoracolumbar fascia of the abdominal aponeurosis

Lateral Course:

Insertion: Transversus abdominis aponeurosis and inner surface of

ribs 6–12, interdigitating at that point with the fibers of the

diaphragm; inferior-most attachment is at the pubis

Innervation: Thoracic and lumbar nerves from the lower spinal intercostal

nerves (derived from T7 through T12) and first lumbar nerve,

iliohypogastric and ilioinguinal branches

Function: Compresses abdomen **Internal Oblique Abdominis.** The internal oblique abdominis is located between the external oblique abdominis and the transversus abdominis. As seen in Figure 2-38, this muscle fans out from its origin on the inguinal ligament and iliac crest to the cartilaginous portion of the lower ribs and the portion of the abdominal aponeurosis lateral to the rectus abdominis, and thus, by association, inserts into the linea alba. Contraction of the internal oblique abdominis assists in the rotation of the trunk, if unilaterally contracted, or flexion of the trunk, when bilaterally contracted. The internal oblique abdominis is innervated by the first 8 intercostals nerves, as well as the ilioinguinal and iliohypogastric nerves.

External Oblique Abdominis. The external oblique abdominis are the most superficial of the abdominal muscles, as well as the largest of this group. These muscles originate along the osseous portion of the lower seven ribs, and fan downward to insert into the iliac crest, inguinal ligament, and abdominal aponeurosis (lateral to rectus abdominis). Bilateral contraction of these muscles will flex the vertebral column, while unilateral contraction will result in trunk rotation. This muscle receives innervation from the thoracoabdominal nerve arising from T7 through T11 and the subcostal nerve from T12.

Muscle: Internal oblique abdominis

Origin: Inguinal ligament and iliac crest

Fans medially Course:

Insertion: Cartilaginous portion of lower ribs and the portion of the

abdominal aponeurosis lateral to the rectus abdominis

Innervation: Thoracic and lumbar nerves from the lower spinal intercostal

nerves (derived from T7 through T12) and first lumbar nerve,

iliohypogastric and ilioinguinal branches

Function: Rotates trunk; flexes trunk; compresses abdomen

External oblique abdominis Muscle:

Origin: Osseous portion of the lower seven ribs

Course: Fan downward

Insertion: Iliac crest, inguinal ligament, and abdominal aponeurosis

lateral to rectus abdominis

Innervation: Thoracoabdominal nerve arising from T7 through T11 and

subcostal nerve from T12

Function: Bilateral contraction flexes vertebral column and compresses

abdomen; unilateral contraction results in trunk rotation

Rectus Abdominis. The rectus abdominis muscles are the prominent midline muscles of the abdominal region, which originate at the pubis inferiorly (see Figure 2-35). The superior attachment is at the xiphoid process of sternum and the cartilage of the last true rib (rib 7) and the false ribs.

These "rectangular" (i.e., rectus) muscles are manifest in a series of four or five segments connected (and separated) by tendinous slips known as tendinous intersections. Use of this muscle is a "must" if you are to succeed at your sit-ups, because contraction will draw the chest closer to the knees, and the only way to do this is to bend. Contraction of the rectus abdominis also compresses the abdominal contents.

Innervation is by T7 through T11 intercostal (thoracoabdominal) nerves and the subcostal nerve from T12. This segmented muscle is segmentally innervated as well: T7 supplies the uppermost segment, T8 supplies the next section, and the remaining portions are supplied by T9.

Posterior Abdominal Muscles

Quadratus Lumborum

Quadratus Lumborum. As seen in Figure 2-38A, the quadratus lumborum is located in the dorsal aspect of the abdominal wall. These muscles originate along the iliac crest and fan up and inward to insert

Muscle: Rectus abdominis

Originates as four or five segments at the pubis inferiorly Origin:

Up to segment border Course:

Insertion: Xiphoid process of sternum and the cartilage of ribs 5–7,

lower ribs

T7-T11 intercostal (thoracoabdominal) nerves, subcostal Innervation:

nerve from T12 (T7 supplies upper segment, T8 supplies the

second, T9 supplies remainder)

Function: Flexion of vertebral column

Muscle: **Ouadratus lumborum**

Origin: Iliac crest

Course: Fan up and inward

Insertion: Transverse processes of the lumbar vertebrae and inferior

border of rib 12

Innervation: Thoracic nerve T12 and L1-L4 lumbar nerves

Bilateral contraction fixes abdominal wall in support of **Function:**

abdominal compression

into the transverse processes of the lumbar vertebrae and inferior border of the 12th rib. Unilateral contraction of the quadratus lumborum would assist in lateral movement of the trunk, whereas bilateral contraction would fix the abdominal wall in support of abdominal compression. This muscle is innervated by the lowest thoracic nerve T12 and the first four lumbar nerves.

There are other abdominal muscles supporting abdominal wall fixation. The psoas major and minor muscles and the iliacus may provide abdominal support for forced expiration.

Muscles of the Upper Limb

Latissimus Dorsi

latissimus: L., widest

Latissimus Dorsi. The latissimus dorsi muscle (see Figure 2-33) originates from the lumbar, sacral, and lower thoracic vertebrae, with fibers rising fanlike to insert into the humerus. Its primary role is in assisting the movement of the upper extremity, but it clearly plays a role in chest stability, and perhaps expiration. With the arm immobilized, contraction of the latissimus dorsi would stabilize the posterior abdominal wall, performing a function similar to that of the quadratus lumborum.

Innervation for this muscle arises from the posterior branch of the brachial plexus. Fibers from the regions C6 through C8 of this plexus form the long subscapular nerve to supply the latissimus dorsi.

In summary:

- To inflate the lungs, you need to expand the cavity that holds them so air can rush in.
- To do this, you can either increase the long dimension fairly easily by contracting the **diaphragm**, or you can elevate the rib cage with just a little bit more effort.
- Forced expiration reverses this process by pulling the thorax down and in and by forcing the diaphragm higher into the thorax.
- The next chapter will provide insight into these processes.

Muscle: Latissimus dorsi Lumbar, sacral, and lower thoracic vertebrae Origin: Course: Up fanlike Insertion: Humerus **Innervation:** Brachial plexus, posterior branch; fibers from the regions C6–C8 form the long subscapular nerve **Function:** For respiration, stabilizes posterior abdominal wall for expiration

CHAPTER SUMMARY

Respiration is the process of gas exchange between an organism and its environment. The rib cage, made up of the spinal column and ribs, houses the lungs, which are the primary machinery of respiration. By means of the cartilaginous trachea and bronchial tree, air is brought into the lungs for gas exchange within the minute alveolar sacs. Oxygen enters the blood and carbon dioxide is removed by expiration.

Air is drawn into the lungs through muscular effort. The diaphragm, placed between the thorax and abdomen, contracts during inspiration. The lungs expand when the diaphragm contracts, drawn by **pleurae** linked through surface tension and negative pressure. When lungs expand, the air pressure within the lungs becomes negative with respect to the outside atmosphere, and Boyle's law dictates that air will flow from the region of higher pressure to fill the lungs. Accessory muscles also provide for added expansion of the rib cage for further inspiration.

Expiration may occur passively, through the forces of **torque**, elasticity, and gravity acting on the ribs and rib cage. It may also be **forced**, utilizing muscles of the abdomen and those that depress the rib cage to evacuate the lungs.

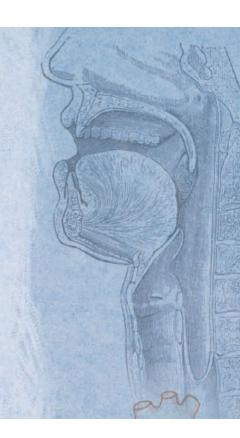

STUDWARE CHALLENGE

- Watch the animation on the process of respiration to help you understand this major topic.
- Complete the Practice Quiz to assess your understanding of the concepts discussed.
- Solve the crossword puzzle for Chapter 2 to reinforce your understanding of the terminology discussed.

STUDY QUESTIONS

1.	is defined as force distributed over area.
2.	pressure causes air to enter a chamber that has expanded until the pressure is equalized.
3.	How many of each of the following vertebrae are there?
	cervical vertebrae
	thoracic vertebrae
	lumbar vertebrae
	sacral vertebrae (fused)

- **4.** On the figure below, identify the landmarks indicated.
 - a. _____process
 - b. _____process
 - c. ____
 - d. _____facet
 - e. _____facet
 - f. _____ facet
 - g. _____foramen

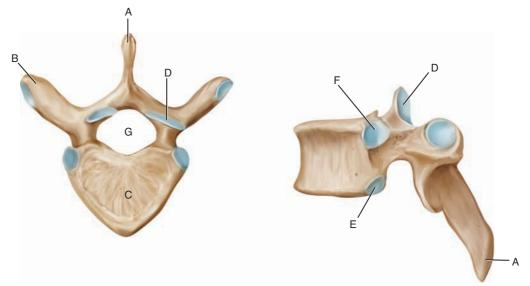

Source: Delmar/Cengage Learning

- **5.** The ______ passes through the vertebral foramen.
- **6.** On the following figures identify the landmarks indicated.
 - a. _____(bone)
 - b. _____(bone)
 - c. _____(bone)
 - 1. _____
 - e. _____
 - f

 - h. _____(bone)
 - i. _____(bone)
 - ;
 - k. _____
 - 1
 - m.

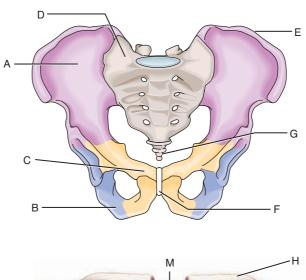

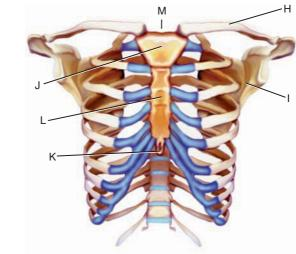

Source: Delmar/Cengage Learning

7. On the figure that follows identify the landmarks indicated.

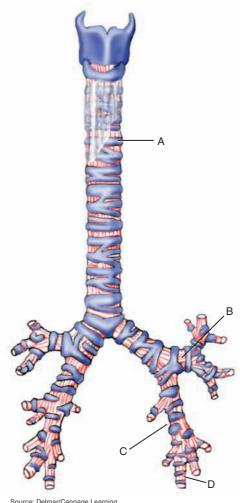

Source: Delmar/Cengage Learning

8.	On the fo	ollowing	figure	identify	the	muscles	and	structures	indicate	d
----	-----------	----------	--------	----------	-----	---------	-----	------------	----------	---

f. _____ligament

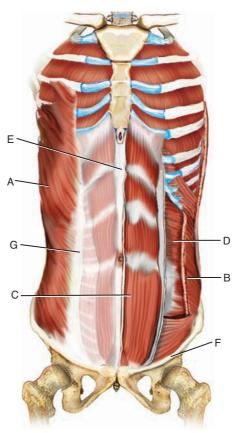

Source: Delmar/Cengage Learning

- **9.** On the following figure identify the muscles indicated.
 - a. _____
 - b
 - C.

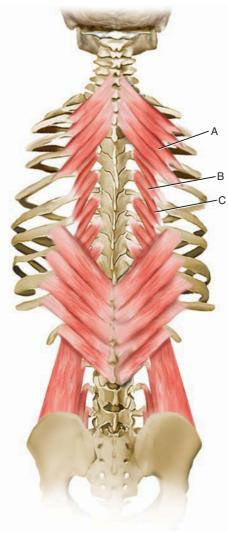

Source: Delmar/Cengage Learning

10.	Identify the muscles	indicated on	the following fi	gure.

1			
h			

C			

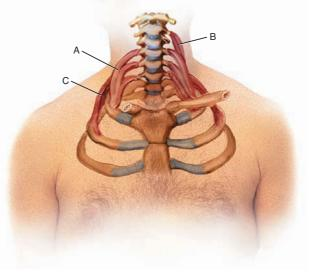

11. Identify the muscles and portions of muscles indicated below.

2			
a.			

1.	1 1
b.	head

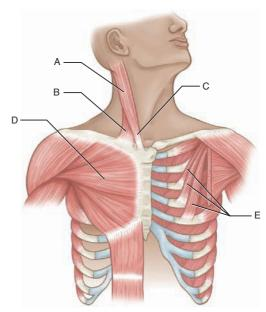

Source: Delmar/Cengage Learning

12.	Contraction of the diaphragm increases the	dimension of
	the thorax.	
13.	Contraction of the accessory muscles of inspiration increases the dimension of the thorax.	
14.	Contraction of the muscles of expiration the thorax.	the volume of

15. Emphysema results in a breakdown of the alveolar wall, resulting in enlargement of alveolar clusters and consequent enlargement of the thorax known as "barrel chest." The result of this is that the diaphragm is pulled down at rest. Discuss the implications of the muscular action of inspiration and expiration on this altered system.

STUDY QUESTION ANSWERS

- 1. PRESSURE is defined as force distributed over area.
- 2. NEGATIVE pressure causes air to enter a chamber that has expanded until the pressure is equalized.
- **3.** How many of each of the following vertebrae are there?
 - 7 cervical vertebrae
 - 12 thoracic vertebrae
 - 5 lumbar vertebrae
 - 5 sacral vertebrae (fused)
- **4.** On the figure below, identify the landmarks indicated.
 - a. SPINOUS process
 - b. TRANSVERSE process
 - c. CORPUS
 - d. SUPERIOR ARTICULAR facet
 - e. INFERIOR COSTAL facet
 - f. SUPERIOR COSTAL facet
 - g. VERTEBRAL foramen
- **5.** The **SPINAL CORD** passes through the vertebral foramen.
- **6.** On the figure below, identify the landmarks indicated.
 - a. ILIUM
 - b. ISCHIUM
 - c. PUBIC BONE
 - d. SACRUM
 - e. ILIAC CREST
 - f. PUBIC SYMPHYSIS
 - g. COCCYX
 - h. **CLAVICLE**
 - i. SCAPULA
 - j. MANUBRIUM STERNI
 - k. XIPHOID or ENSIFORM PROCESS
 - CORPUS STERNI
 - m. STERNAL NOTCH

- 7. On the figure below, identify the landmarks indicated.
 - a. TRACHEA
 - b. MAINSTEM BRONCHUS
 - c. SECONDARY BRONCHUS
 - d. TERTIARY BRONCHUS
- **8.** On the figure below, identify the muscles and structures indicated.
 - a. EXTERNAL OBLIQUE ABDOMINIS
 - b. INTERNAL OBLIQUE ABDOMINIS
 - c. RECTUS ABDOMINIS
 - d. TRANSVERSUS ABDOMINIS
 - e. LINEA ALBA
 - f. INGUINAL LIGAMENT
 - g. LINEA SEMILUNARIS
- 9. On the figure below, identify the muscles indicated.
 - a. SERRATUS POSTERIOR SUPERIOR
 - b. LEVATOR COSTARUM BREVIS
 - c. LEVATOR COSTARUM LONGIS
- 10. Identify the muscles indicated below.
 - a. SCALENUS ANTERIOR
 - b. SCALENUS MEDIUS
 - c. SCALENUS POSTERIOR
- 11. Identify the muscles and portions of muscles indicated below.
 - a. STERNOCLEIDOMASTOID
 - b. **CLAVICULAR** head
 - c. STERNAL head
 - d. PECTORALIS MAJOR
 - e. PECTORALIS MINOR
- **12.** Contraction of the diaphragm increases the **VERTICAL** dimension of the thorax.
- 13. Contraction of the accessory muscles of inspiration increases the TRANSVERSE dimension of the thorax.
- **14.** Contraction of the muscles of expiration **DECREASES** the volume of the thorax.
- 15. In advanced emphysema, the diaphragm is pulled down and stretched relatively flat by the flaring of the rib cage. In normal inspiration, contraction of the diaphragm causes the central tendon to pull down, causing air to enter the lungs (Boyle's law dictates that a drop in alveolar pressure will cause air to flow in). When the diaphragm of an individual with advanced emphysema contracts, it pulls the ribs closer together because they were distended by the "barrel chest." As a result, the alveoli are compressed, causing an increase in alveolar pressure and causing air to leave the lungs. Thus, the inspiratory movement of the diaphragm causes expiration. The single inspiratory avenue left to the individual is to elevate the sternum and clavicle using clavicular breathing.

REFERENCES

- Arnott, W. M. (1973). Disorders of the respiratory system. Oxford, England: Blackwell Scientific Publications.
- Araujo, J. A., Barajas, B., Kleinman, M., Wang, X., Bennett, B. J., Gong, K. W., et al. (2008). Ambient particulate pollutants in the ultrafine range promote early atherosclerosis and systemic oxidative stress. Circulation research. Published online before print, January 17, 2008, doi: 0.1161/CIRCRESAHA.107.164970.
- Baken, R., & Cavallo, S. (1981). Prephonatory chest wall posturing. Folia phoniatrica, 33, 193-202.
- Baken, R. J., & Orlikoff, R. F. (1999). Clinical measurement of speech and voice (2nd ed.). San Diego, CA: Singular Publishing Group.
- Basmajian, J. V. (1975). Grant's method of anatomy. Baltimore: Williams & Wilkins.
- Bateman, H. E., & Mason, R. M. (1984). Applied anatomy and physiology of the speech and hearing mechanism. Springfield, IL: Charles C. Thomas.
- Beck, E. W. (1982). Mosby's atlas of functional human anatomy. St. Louis, MO: C. V. Mosby Company.
- Bergman, R., Thompson, S., & Afifi, A. (1984). A catalog of human variation. Baltimore: Urban & Schwarzenberg.
- Bly, L. (1994). Motor skills acquisition in the first year. Tucson, AZ: Therapy Skill Builders.
- Burrows, B., Knudson, R. J., & Kettel, L. J. (1975). Respiratory insufficiency. Chicago: Year Book Medical Publishers.
- Campbell, E., Agostoni, E., & Davis, J. (1970). The respiratory muscles, mechanics, and neural control. Philadelphia: W. B. Saunders.
- Chusid, J. G. (1985). Correlative neuroanatomy and functional neurology (17th ed.). Los Altos, CA: Lange Medical Publications.
- Des Jardins, T., & Burton, G. G. (2001). Clinical manifestation and assessment of respiratory disease. Chicago: Mosby, Inc.
- W. O., Fenn, & H. O. Rahn, (Eds.). (1964). Handbook of physiology, respiration (Vol. 1, 3, pp. 387–409). Washington, DC: American Physiological Society; Baltimore: Williams & Wilkins.
- Ganong, W. F. (2003). Review of medical physiology (21st ed.). New York: McGraw-Hill/Appleton & Lange.
- Gordon, M. S. (1972). Animal physiology: Principles and adaptations. New York: Macmillan.
- Gosling, J. A., Harris, P. F., Humpherson, J. R., Whitmore, I., & Willan, P. L. T. (1985). Atlas of human anatomy. Philadelphia: J. B. Lippincott.
- Gray, H., Bannister, L. H., M. M. Berry, & P. L. Williams (Eds.). (1995). Gray's anatomy. London: Churchill Livingstone.
- Grobler, N. J. (1977). Textbook of clinical anatomy (Vol. 1). Amsterdam: Elsevier Scientific.
- Hlastala, M. P., & Berger, A. J. (1996). Physiology of respiration. New York: Oxford University Press.
- Kahane, J. (1982). Anatomy and physiology of the organs of the peripheral speech mechanism. In N. Lass, L. McReynolds, J. Northern, & D. Yoder (Eds.), Speech, language, and hearing. Vol. 1: Normal processes (pp. 109–155). Philadelphia: W. B. Saunders.
- Kahane, J. C., & Folkins, J. F. (1984). Atlas of speech and hearing anatomy. Columbus, OH: Charles E. Merrill.
- Kao, F. F. (1972). An introduction to respiratory physiology. Amsterdam: Exerpta Medica. Kaplan, H. (1960). Anatomy and physiology of speech. New York: McGraw-Hill.

- Kent, R. D. (1997). The speech sciences. San Diego, CA: Singular Publishing Group. Kuehn, D. P., Lemme, M. L., & Baumgartner, J. M. (1989). Neural bases of speech, hearing, and language. Boston: Little, Brown.
- Langley, M. B., & Lombardino, L. J. (1991). Neurodevelopmental strategies for managing communication disorders in children with severe motor dysfunction. Austin, TX: Pro-Ed.
- Lee, D. H. K. (1972). Environmental factors in respiratory disease. New York: Academic Press.
- Logemann, J. (1998). Evaluation and treatment of swallowing disorders (2nd ed.). Austin, TX: Pro-Ed.
- MacKay, L. E., Chapman, P. E., & Morgan, A. S. (1997). Maximizing brain injury recovery. Gaithersburg, MD: Aspen Publishers.
- McMinn, R. M. H., Hutchings, R. T., & Logan, B. M. (1994). Color atlas of head and neck anatomy. London: Mosby-Wolfe.
- Miller, A. D., Bianchi, A. L., & Bishop, B. P. (1997). Neural control of the respiratory muscles. Boca Raton, FL: CRC Press.
- Mohr, J. P. (1989). Manual of clinical problems in neurology. Boston: Little, Brown.
- Moser, K. M., & Spragg, R. G. (1982). Respiratory emergencies. St. Louis, MO: C. V. Mosby.
- Murray, J. F. (1976). The normal lung: The basis for diagnosis and treatment of pulmonary disease. Philadelphia: W. B. Saunders.
- Netter, F. H. (1983a). The CIBA collection of medical illustrations. Vol. 1. Nervous system: Part I. Anatomy and physiology. West Caldwell, NJ: CIBA Pharmaceutical Company.
- Netter, F. H. (1983b). The CIBA Collection of medical illustrations. Vol. 1. Nervous system: Part II. Neurologic and neuromuscular disorders. West Caldwell, NJ: CIBA Pharmaceutical Company.
- Netter, F. H. (1997). Atlas of human anatomy. Los Angeles: Icon Learning Systems.
- Pace, W. R. (1970). Pulmonary physiology. Philadelphia: F. A. Davis.
- Peters, R. M. (1969). The mechanical basis of respiration. Boston: Little, Brown.
- Rohen, J. W., Yokochi, C., Lutjen-Drecoll, E., & Romrell, L. J. (2002). Color atlas of anatomy (5th ed.). Philadelphia: Williams & Wilkins.
- Rosse, C., Gaddum-Rosse, P., & Rosse, G. (1997). Hollinshead's textbook of anatomy. Philadelphia: Lippincott-Raven.
- Schamberger, R. C. (2000). Chest wall deformities. In T. W. Shields, J. LoCicero, III, & R. B. Ponn (Eds.). General thoracic surgery (5th ed., pp. 535-569). Philadelphia: Lippincott/Williams & Wilkins.
- Scott, J. R., Disaia, P. J., Hammond, C. B., & Spellacy, W. N. (1994). Danforth's obstetrics and gynecology (7th ed.). Philadelphia: J. B. Lippincott.
- Snell, R. S. (1978). Gross anatomy dissector. Boston: Little, Brown.
- Spector, W. S. (1956). Handbook of biological data. Philadelphia: W. B. Saunders Company.
- Taylor, A. (1960). The contribution of the intercostal muscles to the effort of respiration in man. Journal of Physiology, 151, 390.
- Tokizane, T., Kawamata, K., & Tokizane, H. (1952). Electromyographic studies on the human respiratory muscles. Japan Journal of Physiology, 2, 232.
- Twietmeyer, A., & McCracken, T. D., (1992). Coloring Guide to regional human anatomy (2nd ed.). Philadelphia: Lea & Febiger.
- Williams, P., & Warrick, R. (1980). Gray's anatomy (36th British ed.). Philadelphia: W. B. Saunders.
- Zemlin, W. R. (1988). Speech and hearing science. Anatomy and physiology. Englewood Cliffs, NJ: Prentice-Hall.



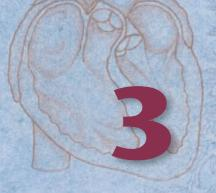

Physiology of Respiration

espiration requires muscular effort, and the degree to which an individual can successfully control that musculature determines, in large part, the efficiency of respiration itself. Respiratory function (physiology) changes as we exercise, age, or suffer setbacks in health. Considering its importance in speech, it is no wonder that as the respiratory system goes, so goes communication.

We are capable of both quiet and forced inspiration. There is a parallel to this in expiration, because we are capable of **passive** and **active expiration**. In passive expiration, we let the forces inherent to the tissues restore the system to a resting position after inspiration. In active expiration, we use muscular effort to push just a little farther. Let us examine these forces.

The process of expiration is one of eliminating the waste products of respiration. Attend to your own respiratory cycle to learn an important aspect of quiet expiration. Close your eyes while you breathe in and out 10 times, quietly and in a relaxed manner. Pay particular attention to the area of your body around your diaphragm, including your rib cage and your abdomen.

What you experienced is the active contraction of the diaphragm, followed by a simple relaxing of the musculature. You actively contract to breathe in, and then simply let nature take its course for expiration. You may liken this to blowing up a balloon. The balloon will expand when you blow and deflate as soon as you let go of the grip. The forces on the balloon that cause it to lose its air are among those that cause your lungs to deflate. The forces we need to talk about are elasticity and gravity.



You will recall that the lungs are highly elastic, porous tissue. They are spongelike and when they are compressed, they will tend to expand as soon as the compression is released. Likewise, if you were to grab a sponge by its edges and stretch it, the sponge would tend to return to its original shape and size when you release it.

You can think of the lungs as small sponges in a large bottle. The lungs truly will not fill up that "bottle" of the chest cavity when they are left to their own devices (i.e., permitted to deflate to their natural resting condition). In the adult body, the lungs are actually stretched beyond their resting position, but this is not so with the infant.

During early development, the lungs completely fill the thorax, so that they are not stretched to fit the relaxed rib cage. As the child develops, the rib cage grows faster than the lungs, and the pleural linings and increased negative intrapleural pressure provide a means for the lungs to be stretched out to fill that space.

The result of this stretching is greatly increased capacity and reserve in adults, but not in infants. Because the thorax and lungs are of the same size in infants, they must breathe two to three times as often as an adult for adequate respiration. The adult's lungs are stretched out and never are completely compressed, so there is always a reserve of air within them that is not at the moment undergoing gas exchange.

Upon increasing the thorax size, the lungs expand just as if you had grabbed them and stretched them out. When the muscles that are expanding the rib cage relax, the lungs tend to return to their original shape and size. In addition, when you inhale and your abdomen protrudes, you are stretching the abdominal muscles. Relaxing the inspiratory process will let those muscles return to their original length. That is, the abdominal muscles will tend to push your abdominal viscera back in and force the diaphragm up.

A second force acting in support of passive expiration is gravity. When standing or sitting erect, gravity acts on the ribs to pull them back after they have been expanded through the effort of the accessory muscles of inspiration. Gravity also works in favor of maximizing your overall capacity, because it pulls the abdominal viscera down, leaving more room for the lungs. We will talk about this more because body position becomes a significant issue in the efficiency of respiration.

There is one final "force" that bears attention. For years, speech scientists acknowledged the triad of "torque, elasticity, and gravity" as the forces driving passive expiration. It was believed that expansion of the rib cage during inspiration twisted the cartilaginous portion of the rib cage, thereby storing a restoring force that would cause the rib cage to return to rest upon relaxation. The reality, as identified by Hixon in his 2006 paper, is that the rib cage is under a negative torque at relaxation (i.e., it is pulled toward the lungs) and that inspiration, which increases the thoracic volume, only serves to move the rib cage to a neutral condition during normal respiration. Only after one has achieved upwards of 60% of vital capacity (i.e., taken a significantly deep inspiration) would the rib cage assist in expiration. It is worth noting that inhalation above 60% does occur, particularly when shouting, so torque could continue to have a role in respiration.

To summarize:

- We are capable of quiet respiration as well as forced inspiration and expiration.
- Expiration may be passive, driven by the forces of **elasticity** and gravity.
- We may also use muscles that reduce the size of the thorax by compressing the abdomen or pulling the rib cage down, and this will force air out of the lungs beyond that which is expired in passive expiration.

THE MEASUREMENT OF RESPIRATION

The quantity of air processed through respiration is dictated primarily by bodily needs, and speech physiology operates within these limits. We will discuss respiration in terms of rate of flow in respiration, volume and lung capacities, and pressure.

Respiratory flow, volumes, and capacities are measured using a **spirometer** (see Figure 3-1). The classical wet spirometer consists of a tube connected to a container opened at the bottom. This container is placed inside another container that is full of water.

To measure lung volume, an individual breathes into the tube, causing a volume of water to be displaced. The amount of water displaced gives an accurate estimate of the air that was required to displace it. (We are ignoring the *pressure* required to raise the container and the effort involved in this process.)

spirometer: device used to measure respiratory volume

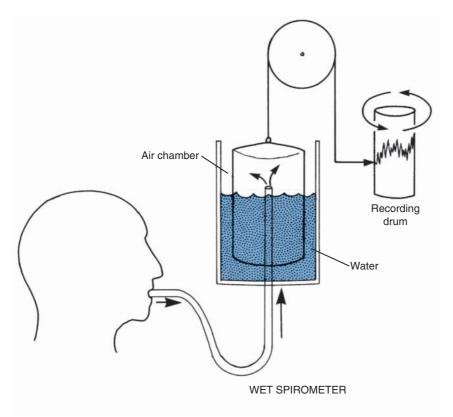

Figure 3-1. Wet spirometer used to measure lung volumes. When the individual exhales into the tube, gas entering the air chamber displaces the water, causing the chamber to rise. These changes are charted on the recording drum.

Source: Delmar/Cengage Learning

manometer: device for measuring air pressure differences

The classic U-tube **manometer** is one means of measuring pressure, as shown in Figure 3-2. A subject is asked to place the tube in his or her mouth and to blow. The force of the subject's expiration is exerted on a column of water that rises as a result. The more force the person uses, the higher the column rises. We can measure the effects of that force in inches or in centimeters of water (barometric pressure is often reported in millimeters of mercury, which refers to how many millimeters of mercury were elevated by the pressure). Because water is considerably less dense than mercury, the same amount of pressure will elevate a column of water much higher than a similar column of mercury. For this reason, we measure the rather small pressures of respiration with the water standard, although mechanical and electronic techniques are eliminating the water-filled tube.

Breathing requires that gas be exchanged on an ongoing basis. The body has specific needs that must be met continually, so we will need to discuss respiration in terms of the **rate of flow** of air in and out of the lungs (measured as cubic centimeters per second or minute). We also need to speak of the quantities or **volumes** that are involved in this gas exchange (measured in liters [L], milliliters [mL], cubic centimeters [cc], or on occasion, cubic inches).

RESPIRATION FOR LIFE

What is obvious is that respiration is vital. If you are a swimmer, you probably remember staying under water a little too long, discovering the limits of your respiratory system and the panic you felt when you reached those limits. Let us examine why those limits are reached and how we work within those limits for speech.

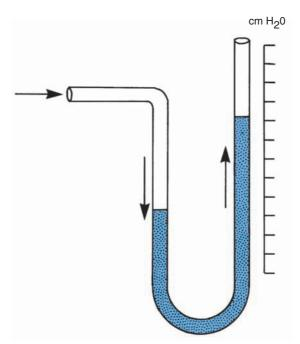

Figure 3-2. U-tube manometer for measurement of respiratory pressure.

Source: Delmar/Cengage Learning

When you breathe in, you are engaged in a simple gesture with very complex results. The goal of respiration, of course, is oxygenation of blood and elimination of carbon dioxide.

The basic process of gas exchange has four stages: ventilation, distribution, perfusion, and diffusion. Ventilation refers to the actual movement of air in the conducting respiratory pathway. This air is distributed to the 300 million alveoli where the oxygen-poor vascular supply from the right pulmonary artery is **perfused** to the 6 billion capillaries that supply those alveoli. The actual gas exchange across the alveolar-capillary membrane is referred to as **diffusion**.

The ventilation process is a direct function of the action of the diaphragm and muscles of respiration. As discussed earlier, contraction of muscles of inspiration causes expansion of the alveoli that results in a negative alveolar pressure and air being drawn into the lungs. Understanding the pressure changes in this process is critical.

Effects of Turbulence on Respiration

When lungs expand, pressure throughout the system drops as a result of expansion of the alveoli. Air courses through the large-diameter conducting bronchi, which, being comprised of cartilage, resist the negative pressure to collapse. In healthy lungs, this results in relatively low resistance and laminar flow of air. Some slight turbulence occurs at bifurcations such as where the trachea splits to become the right and left mainstem bronchi, but generally the flow is unimpeded. This is not a trivial notion, because even a small irregularity in the airway (such as mucus) greatly increases the resistance to airflow and also the difficulty in respiration.

The expiratory act is performed by decreasing the thoracic volume, thus eliminating carbon dioxide. Gas that was previously captive in the blood has migrated across the alveolar-capillary membrane and is expelled into the atmosphere.

Respiratory Cycle

During quiet respiration, adults will complete between 12 and 18 cycles of respiration per minute (see Figure 3-3). A cycle of respiration

ventilation: air inhaled per unit time

perfusion: migration of fluid through a barrier

diffusion: migration or mixing of one material (e.g., liquid) through another

Turbulence and Respiration

The respiratory passageway offers relatively low resistance to airflow, a fact that works in favor of efficient respiration with little effort. As resistance to airflow increases, the effort required to draw air into the lungs increases as well, which causes rapid fatigue. You may remember the exhaustion you felt the last time you had a respiratory infection that caused excessive secretions in your respiratory passageway. Part of the fatigue you felt was the product of the turbulence produced by the mucus within the passageway. The extra drag caused by these elements has to be overcome to keep the body oxygenated, and the muscles of respiration have to work overtime to do the task.



minute volume: the volume of air exchanged by an organism in 1 minute

is defined as one inspiration and one expiration. This quiet breathing pattern, known as quiet tidal respiration (because it can be visualized as a tidal flow of air into and out of the lungs), involves about 500 mL (½ liter) of air with each cycle. (You can visualize this by imagining a 2-liter bottle of soda being one quarter full.) A quick calculation will reveal that we process something on the order of 6000–8000 mL (6–8 liters) of air every minute. (The volume of air involved in 1 minute of respiration is referred to as the **minute volume**.)

Because these values are based on quiet, sedentary breathing, it will not surprise you to learn that they increase during strenuous work. An adult male will increase his oxygen requirements by a factor of 20 on increasing work output. As you can see in Table 3-1, as work increases the ventilation requirements are met by increased respiratory flow.

Developmental Processes in Respiration

There are developmental effects on respiration as well. The lungs undergo a great deal of prenatal development, as seen in Figure 3-4. By the time the infant is born, the cartilaginous conducting airway is complete, although the number of alveoli will increase from about 25 million at birth to more than 300 million by 8 years of age. We retain that number throughout life.

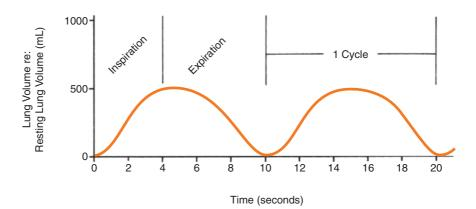

Figure 3-3. Volume display of two cycles of quiet respiration.

Source: Delmar/Cengage Learning

	WORK INTENSITY (Kg m/min)	VENTILATION (mL)
Female	600	3470
	900	5060
Male	900	4190
	1200	5520
	1500	7090

Source: Data from Handbook of Biological Data by W. S. Spector, 1956, p. 352. Philadelphia: W. B. Saunders.

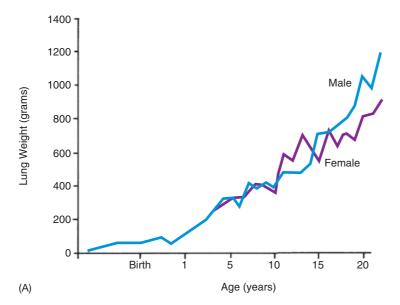

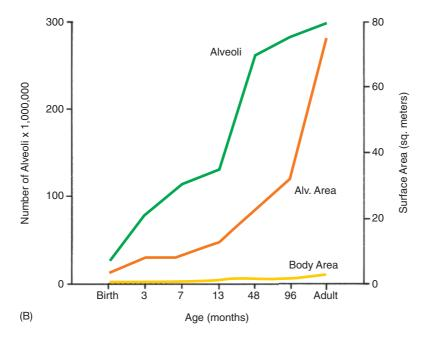

Figure 3-4. (A) Changes in lung weight as a function of age. Notice that males and females are essentially equivalent in lung weight until puberty, at which time the increased thoracic cavity size of the male is reflected in larger lung weight. (B) Changes in lung tissue with age. The number of alveoli increases radically through the fourth year of life, and the total alveolar area stabilizes around puberty when the thorax approximates its volume. (Data from Handbook of Biological Data by W. S. Spector, 1956, pp. 162, 176-180, 353. Philadelphia: W. B. Saunders.)

Source: Delmar/Cengage Learning

The conducting airways will grow steadily in diameter and length until thorax growth is complete, although the thorax will expand to a greater degree than the lungs. As the thorax expands, the lungs are stretched to fill the cavity, a fact that helps to explain two differences between adults and children. As we mentioned earlier, adults breathe between 12 and 18 times per minute while at rest, but the newborn will breathe an average of 40–70 cycles per minute. By 5 years, the

child is down to about 25 breaths per minute (bpm), and this number drops to about 20 bpm at 15 years of age (see Table 3-2). The adult has a considerable volume of air that is never expelled, but the infant does not have this reserve. In essence, the thorax expands during growth and development and stretches the lungs beyond their natural volume.

As a result of this expansion, there is a volume of air in the adult lung that cannot be expelled (residual volume), and this volume helps to account for the reserve capacity of adults relative to infants. Infant lungs have yet to undergo the proliferation of the alveoli seen during childhood, and infants thus must breathe more frequently to meet their metabolic needs.

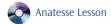

VOLUMES AND CAPACITIES

Respiration is the product of a number of forces and structures, and for us to make sense of them, we need to define some volumes and capacities of the lungs. When we refer to volumes, we are partitioning off the respiratory system so that we may get an accurate estimate of the amount of air each compartment can hold. (For instance, we could conceivably talk about the volume of a single alveolus, which is about 250 microns in diameter, or about 250 millionths of a meter, although this might not produce a very useful number.) We also might speak of **capacities**, which are more functional units. Capacities refer to combinations of volumes that express physiological limits. Volumes are discrete, whereas capacities represent functional combinations of volumes.

Both volumes and capacities are measured in milliliters (mL, which are thousandths of a liter) or cubic centimeters (cc, which is another name for the same thing). To get an idea of what these volumes and capacities really amount to, look at a 2-liter soda bottle for a reference. One liter is 1000 mL, which is also 1000 cc.

There are five volumes that we should consider. Refer to Tables 3-3 and 3-4, as well as Figure 3-5 as we discuss these.

AGE	RESPIRATION RATE (bpm)
Newborn	60
1 year	30
2 years	25
3 years	24
5 years	20
10 years	18
15 years	18
20 years	17

Table 3-3. Respiratory volumes and capacities.

VOLUMES

Tidal Volume (TV): The volume of air exchanged in one cycle of respiration.

Inspiratory Reserve Volume (IRV): The volume of air that can be inhaled after a tidal inspiration.

Expiratory Reserve Volume (ERV): The volume of air that can be expired following passive, tidal expiration. Also known as resting lung volume.

Residual Volume (RV): The volume of air remaining in the lungs after a maximum exhalation.

Dead Air: The volume of air within the conducting passageways that cannot be involved in gas exchange (included as a component of residual volume).

CAPACITIES

Vital Capacity (VC): The volume of air that can be inhaled following a maximal exhalation; includes inspiratory reserve volume, tidal volume, and expiratory reserve volume (VC = IRV + TV + ERV).

Functional Residual Capacity (FRC): The volume of air in the body at the end of passive exhalation; includes expiratory reserve and residual volumes (FRC = ERV + RV).

Inspiratory Capacity (IC): The maximum inspiratory volume possible after tidal expiration (IC = TV + IRV).

Total Lung Capacity (TLC): The sum of inspiratory reserve volume, tidal volume, expiratory reserve volume, and residual volume (TLC = IC + FRC).

Table 3-4. Typical respiratory volumes and capacities in adults.

VOLUME/CAPACITY	MALES (in CC)	FEMALES (in CC)	AVERAGE (in CC)
Resting tidal volume	600	450	525
Inspiratory reserve volume	3000	1950	2475
Expiratory reserve volume	1200	800	1000
Residual volume	1200	1000	1100
Vital capacity	4800	3200	4000
Functional residual capacity	2400	2700	2550
Inspiratory capacity	3600	2400	3000
Total lung capacity	6000	4200	5100

Note: Volumes and capacities vary as a function of body size, gender, age, and body height. These volumes represent approximate values for healthy adults between 20 and 30 years of age. Vital capacity is estimated by accounting for age (in years) and height (in cm):

VC in mL = (27.63 - [0.112 @ age in yrs]) @ height in cm

Females:

VC in mL = (21.78 - [0.101 @ age in yrs]) @ height in cm

Source: Data from Baldwin, Cournand, and Richards (1948) as cited in An Introduction to Respiratory Physiology by F. F. Kao, 1972, p. 39. Amsterdam: Excerpta Medica; and The Mechanical Basis of Respiration by R. M. Peters, 1969, p. 49. Boston: Little, Brown & Co.

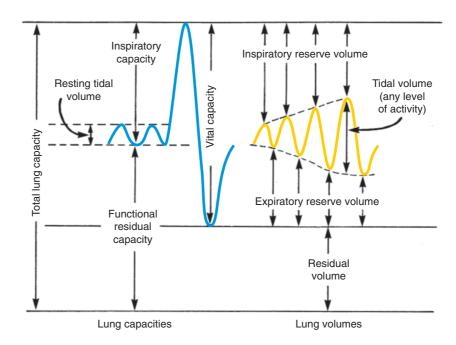

Figure 3-5. Lung volumes and capacities as displayed on a spirogram. (Modified from Pappenheimer et al., 1950.)

Source: Delmar/Cengage Learning

Volumes

Tidal Volume (TV)

The volume of air that we breathe in during a respiratory cycle is referred to as tidal volume. The definition of TV makes precise measurement difficult, because it varies as a function of physical exertion, body size, and age. Quiet tidal volume (TV at rest) has an average for adult males of around 600 cc and for adult females of approximately 450 cc. This works out to an average of 525 cc for adults, or approximately onequarter of the volume of a 2-liter soda bottle every 5 seconds. You will fill up three of these bottles every minute. As shown in Table 3-1, TV increases markedly as effort increases.

quiet tidal volume: the volume of air exchanged during one cycle of quiet respiration

Inspiratory Reserve Volume (IRV)

The second volume of interest is **inspiratory reserve volume** (IRV). IRV is the volume that can be inhaled after a tidal inspiration. It is the volume of air that is in reserve for use beyond the volume you would breathe in tidally.

To help remember the IRV, do the following exercise. Sit quietly and breathe in and out tidally until you become aware of your breath, and tag each breath mentally with the words in and out. After a few outs and ins, stop breathing at the end of one of your inspirations. This is the peak of the tidal inspiration. Instead of breathing out (which is what you want to do), breathe in as deeply as you can. The amount you inspired after you stopped is the IRV, and if you are an average adult, the volume is about 2475 cc (2.475 liters).

inspiratory reserve volume: the volume of air that can be inhaled after a tidal inspiration

Expiratory Reserve Volume (ERV)

The parallel volume for expiration is the **expiratory reserve volume** (ERV). ERV is the amount of air that can be expired following passive, tidal expiration. To experience this, breathe as you did before, but this time stop before you breathe in following expiration. (This point is easier to reach, because you can just relax your muscles and air will flow out without muscular effort.) Expire as completely as you can and you will have experienced ERV: It is the amount of air you could expire after that tidal expiration, amounting to about 1000 cc (1.0 liter). This volume is also referred to as **resting lung volume** (RLV), because it is the volume present in the resting lungs after a passive exhalation.

expiratory reserve volume: the volume of air that can be expired after a tidal expiration

Residual Volume (RV)

A fourth volume of interest is **residual volume** (RV), the volume remaining in the lungs after a maximum exhalation. No matter how forcefully or completely you exhale, there is a volume of air (about 1.1 liters) that cannot be eliminated. This volume exists because the lungs are stretched as a result of the relatively expanded thorax, so it should come as no shock to know that it is not present in the newborn. You might think of it as an acquired space. By the way, this does not mean we do not use that air, but rather simply that it is a volume that is not eliminated during expiration.

residual volume: in respiration, the volume of air remaining after a maximum exhalation

Dead Space Air

We have accommodated the major volumes, but we must deal with the volume that cannot be involved in gas exchange. The air in the conducting passageways cannot be involved in gas exchange because there are no alveoli. You will recall that the conducting passageways of the lungs are constructed largely of cartilage, and the upper respiratory passageway (consisting of the mouth, pharynx, and nose) certainly does not have alveoli. The volume that cannot undergo gas exchange in the lungs is referred to as dead space air and in the adult has a volume of about 150 cc. This varies also with age and weight, but is approximately equal (in cc) to your weight in pounds. The volume associated with dead air is included in RV, because both are volumes associated with air that cannot be expelled.

The concept of dead air (and its importance) may become more vivid if you consider a swimmer using a tube or snorkel to breathe from underwater. This person has additional dead air associated with the tube: The longer the tube is, the greater the volume he or she will have to inhale to pull air from the surface into the lungs. In pathological conditions, the term *dead space* takes on new meaning. In the healthy individual, anatomical dead space (that described previously) and physiological dead space (wasted ventilation) are the same. As you found in the clinical notes of Chapter 2, there are conditions that contribute to increased physiological dead space; that **dead space air:** the air within the conducting passageways that cannot be involved in gas exchange

is, pathological conditions of the respiratory system often result in wastage of respiratory effort and air.

Capacities

The volumes may be combined in a number of ways to characterize physiological needs. The following four capacities are useful combinations of volumes.

Vital Capacity (VC)

Of the capacities, vital capacity (VC) is the most often cited in speech and hearing literature, because it represents the capacity available for speech (see Figure 3-6). Vital capacity is the combination of IRV, ERV, and TV. That is, VC represents the total volume of air that can be inspired after a maximal expiration. Because VC = IRV + ERV + TV, you can quickly see that it is approximately 4000 cc in the average adult.

Functional Residual Capacity (FRC)

Functional residual capacity is the volume of air remaining in the body after a passive exhalation (FRC = ERV + RV). In the average adult, this comes to approximately 2100 mL.

vital capacity: the total volume of air that can be inspired after a maximal expiration

functional residual capacity: the volume of air remaining in the body after a passive exhalation

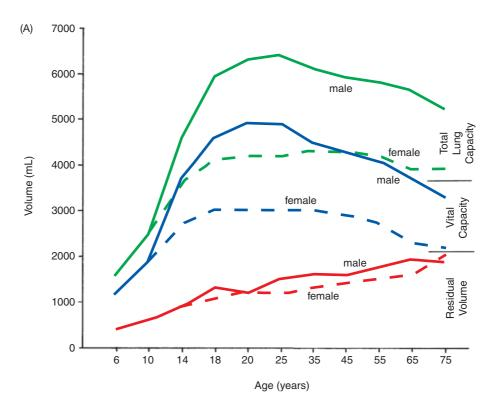

Figure 3-6. (A) Vital capacity, total lung volume, and residual volume as a function of age.

Source: Data from Handbook of Biological Data by W. S. Spector, 1956, p. 267. Philadelphia: W. B. Saunders.

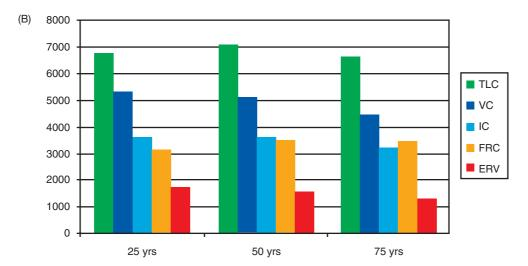

Figure 3-6 continued. (B) Effect of age on selected volumes and capacities in healthy males. Note that the total lung capacity (TLC) remains the same across the adult lifespan, but vital capacity (VC), inspiratory capacity (IC), and expiratory reserve volume (ERV) diminish. Functional residual capacity (FRC) increases as one ages because it reflects the loss of inspiratory capacity of aging.

Source: From data of Hoit, J. D. & Hixon, T. J. (1987). Age and speech breathing. Journal of Speech and Hearing Research, 30, p. 357.

Total Lung Capacity (TLC)

Total lung capacity is the sum of all the volumes (TLC = TV +IRV + ERV + RV), totaling approximately 5100 cc. Note that this is different from VC, which represents the volume of air that is involved in a maximal respiratory cycle, whereas TLC includes RV. RV serves as a buffer in respiration because it is not immediately involved in interaction with the environment. Oxygen-rich air is diluted by mixing with the air of the RV, so that during brief periods of fluctuating air quality relatively constant oxygenation will occur.

total lung capacity: sum of tidal volume, inspiratory reserve volume, expiratory reserve volume, and residual volume

Inspiratory Capacity (IC)

Inspiratory capacity is the maximum inspiratory volume possible after tidal expiration (IC = TV + IRV). This refers to the capacity of the lungs for inspiration and represents a volume of approximately 3000 cc in the adult.

inspiratory capacity: the maximum inspiratory volume possible after tidal expiration

Effect of Age on Volumes

As we age, tissue changes. What may surprise us is how rapidly our body reaches its peak function and how steady the decline is. VC is a function of body weight, age, and height, the relationship for which can be expressed mathematically, as seen in Table 3-4 and graphically in Figure 3-7.

What you can see from Figure 3-7 is that as age increases, VC decreases by about 100 mL per year in adulthood. Figure 3-7 also shows that VC increases steadily with body growth up to about

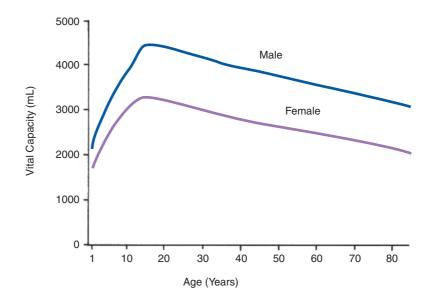

Figure 3-7. Mathematically predicted changes in vital capacity based on age and gender.

Source: Delmar/Cengage Learning

20 years of age, holds constant through about age 25, and then begins a steady decline. Females have smaller VC throughout the life span, as reflected in the height element (males tend to be taller). As you can see in Figure 3-6B, age also has an effect on the other capacities. Hoit and Hixon (1987) showed that TLC remained essentially

Muscle Weakness and Respiratory Function

Many disease processes reduce respiratory function, which can have a remarkable effect on other systems as well. Diseases that produce spasticity can result in paradoxical contraction of the muscles of expiration during inspiration, greatly reducing the VC. Likewise, individuals may have flaccid or hypotonic (low muscle tone) conditions that reduce the degree and strength of muscular contraction. When you think about it, it makes perfect sense that diseases that cause muscular weakness could reduce respiratory capacity.

We have a warning about quickly blaming the muscles of respiration for apparent deficits in vital capacity, inspiratory reserve, and so on. When testing an individual with a compromised motor system, remember that you are testing the whole system. An individual being evaluated in our clinic had weak labial muscles that caused her to have difficulty getting an adequate seal around the mouthpiece of the spirometer. Readings from this instrument thus implied respiratory deficit when, in reality, the problem was with the articulatory system! Likewise, insufficiency of the soft palate, whether due to muscular weakness or inadequate tissue, can result in nasal leakage during respiratory tasks. Again, this can masquerade as an apparent respiratory deficit.

unaltered across the lifespan for healthy Caucasian males. What can be seen, however, is a reflection of the mathematically produced curve of Figure 3-7: VC shows a clear decline with age. In addition, IC and ERC decrease. Notice that residual capacity increased with age. This reflects the fact that individuals retain their functional capacity (TLC) but have a reduction in function! As individuals age, compliance of the lungs decreases, which results in reduced ability to inflate the lungs. The lung volume is constant, but you see a steady growth in the volume that is unavailable for direct gas exchange, residual volume.

To summarize:

- There are several volumes and capacities of importance to your study of respiration.
- The volumes, which indicate arbitrary partitioning of the respiratory system, include **tidal volume** (the volume inspired and expired in a cycle of respiration), inspiratory reserve volume (air inspired beyond tidal inspiration), expiratory reserve volume (air expired beyond tidal expiration), residual **volume** (air that remains in the lungs after maximal expiration), and **dead air** (air that undergo gas exchange).
- **Vital capacity** is the volume of air that can be inspired after a maximal expiration.
- Functional residual capacity is the air that remains in the body after passive exhalation. **Total lung capacity** represents the sum of all lung volumes.
- Inspiratory capacity is the volume that can be inspired from resting lung volume.

PRESSURES OF THE RESPIRATORY SYSTEM

There are five specific pressures for nonspeech and speech function: alveolar pressure, intrapleural pressure, subglottal pressure, intraoral pressure, and atmospheric pressure (see Figure 3-8).

The atmosphere surrounding the earth and within which we live exerts a sizable pressure on the surface of the earth (760 mm Hg; i.e., sufficient pressure to elevate a column of mercury 760 mm against gravity). Atmospheric pressure (P_{atm}) is actually our reference in discussions of the respiratory system, and so we will treat it as a constant zero against which to compare respiratory pressures. Intraoral, or mouth pressure, (P_m) is the pressure that could be measured within the mouth, while **subglottal pressure** (P_s) is the pressure below the vocal folds. During normal respiration with open vocal folds, we may assume that subglottal and intraoral pressures are equal to alveolar pressure. As we progress more deeply into the lungs, we can estimate alveolar or pulmonic pressure (P_a) , the pressure that is present within the individual alveolus. If we were to measure the pressure in the space

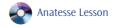

intraoral (mouth) pressure: air pressure measured within the mouth

alveolar (pulmonic) pressure: air pressure measured at the level of the alveolus in the lung

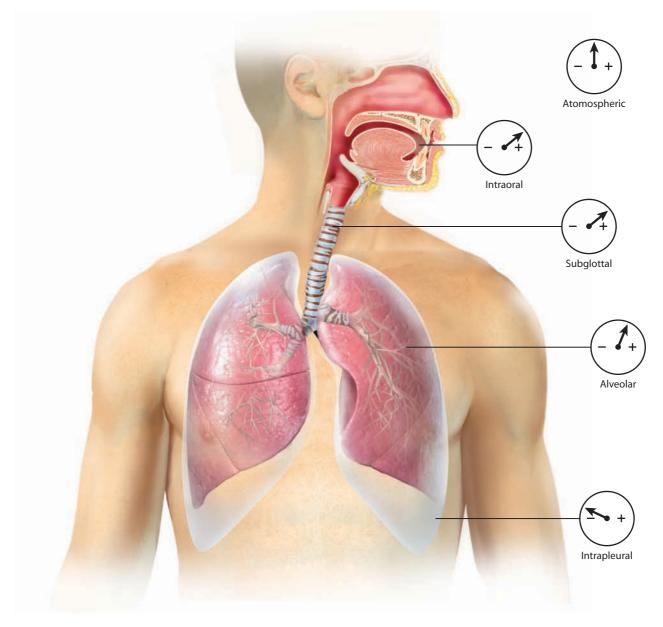

Figure 3-8. Pressures of respiration.

Source: Delmar/Cengage Learning

pleural (intrapleural) pressure:

pressure measured within the pleural linings of the lungs

between parietal and visceral pleurae, we would refer to it as pleural or intrapleural pressure (P_{pl}) . Intrapleural pressure will be negative throughout respiration. Recall that the lungs, inner thorax, and diaphragm are wrapped in a continuous sheet of pleural lining. When one attempts to separate the visceral from parietal pleurae, a negative pressure ensues.

These pressure measurements are all made relative to atmospheric pressure. When we refer to alveolar pressure as being, for instance, + 3 cm H₂O, it means that, through muscular effort, we have generated + 3 cm H₂O pressure above and beyond atmospheric pressure

Pneumothorax

Pneumothorax (pneumo = air) is aggregation of air in the pleural space between the lungs and the chest wall, with subsequent loss of the negative intrapleural pressure. It can arise through one of several means, but the product is always a "collapsed" lung. In "open" pneumothorax, air is introduced into the space through a breach of the thoracic wall, typically by means of a puncture wound (knife wound, automobile accident, etc.). When air is introduced into the intrapleural space, the result is a loss of the constant negative intrapleural pressure. Recall that this pressure maintains the close bond between the visceral pleural lining of the lungs and that of the inner thorax. When that bond is broken by the open wound, the lungs will collapse. This collapse arises from the fact that the lungs are in a state of constant outward distension, arising from the difference between adult thorax size and adult lung size (see detail on lung development).

(if atmospheric pressure is 1033 cm H₂O, then alveolar pressure would be 1036 cm H₂O). Alveolar pressure may be indirectly estimated by having an individual swallow a balloon and breathe. Because the trachea and esophagus are adjacent structures sharing a common wall, the pressure changes within the trachea produce analogous changes in the esophagus, and a pressure sensor in the balloon will permit estimation of air pressure below the level of the vocal folds.

When the diaphragm is pulled down for tidal inspiration, Boyle's law predicts that alveolar pressure will drop (relative to atmospheric pressure). In quiet tidal inspiration, alveolar pressure drops to approximately $-2 \text{ cm H}_2\text{O}$ until equalized with atmospheric pressure by inspiratory flow. Likewise, during expiration the pressure at the alveolar level becomes positive with reference to the atmosphere, increasing to +2 cm H_2O during quiet tidal breathing.

The work of expanding the lungs is one of overcoming resistance within the lungs. Surface active solution (surfactant) is released into the alveoli, and the result is greatly reduced surface tension. This decrease in surface tension reduces the pressure of the alveoli, keeps the alveolar walls from collapsing, and keeps fluid from the capillaries from being drawn into the lungs. Pressure in any network of tubes is greatest at the source of the pressure, which in this case is at the alveolus.

The surfactant protects the alveolus, promotes airflow, and facilitates effort-free respiration. During respiration, oxygen is perfused into the bloodstream across the alveolar-capillary membrane barrier, while carbon dioxide is perfused into the alveolus.

When the thorax is expanded by means of muscular contraction, the lungs will follow faithfully, with the result being expansion of the 300 million alveoli within the lungs. Secreting cells within the visceral pleurae release a lubricating fluid into the potential space between visceral and parietal pleurae, and presence of this fluid lets the lungs and thorax make a slippery, extremely low-friction contact. At the alveolus, oxygen and carbon dioxide diffuse across the alveolus-capillary boundary.

Figure 3-9 is a schematic of the alveolar pressures, intrapleural pressures, and change in lung volume during quiet tidal breathing. This figure shows the alveolar pressure associated with a cycle of respiration and illustrates what we have been talking about. We have placed markers on it so that we can discuss how this whole system of pressures and flows works together.

Figure 3-9. Relationships of pressures, flows, and volumes to diaphragm activity. Contraction of the diaphragm causes a drop in intrapleural pressure, which results in an increase in airflow and lung volume. (Data from Physiology of Respiration by J. H. Comroe, 1965. Chicago: Year Book Medical Publishers.)

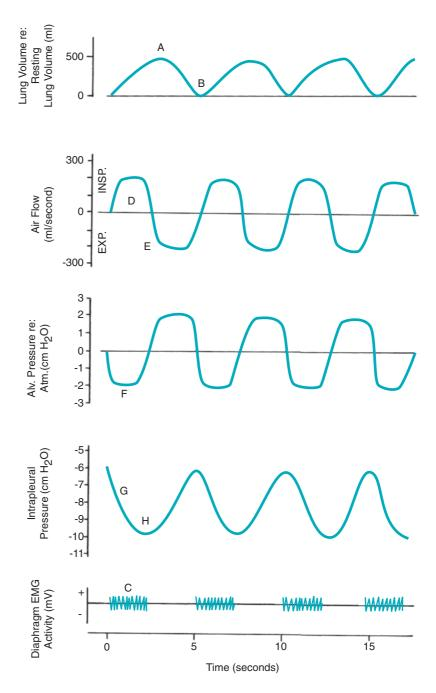

Look at the "volume" portion of the graph and notice the periodic function representing tidal respiration. Point "A" represents the peak of that inspiration, and the lungs have about 500 cc of air in them. Point "B" represents the end of the expiratory cycle, where our subject has relaxed the forces of inspiration and the lungs have passively evacuated down to resting lung volume. The point marked "C" represents the electromyographic activity recorded from the diaphragm as it contracts. Putting these two traces together, you can see that as the diaphragm contracts the volume increases to a maximum, ending at the point where the diaphragmatic contraction is complete.

Let us examine the "flow" component. As the diaphragm contracts, there is a fairly steady flow of air into the lungs (measured in mL/second), indicated by point "D." When the inspiratory effort is completed (represented by termination of the diaphragm activity and the volume peak at "A"), the flow of air into the lungs ends. That is, when the diaphragm stops contracting, air stops flowing. As air leaves the lungs, the airflow becomes negative at point "E" (which simply means that the air is flowing in a different direction). Alveolar pressure goes positive (+2 cm H₂O) during expiration, a change you would predict from what you know about the lungs. To summarize, when the diaphragm contracts, airflow begins and is fairly steady throughout the inspiratory cycle; when the diaphragm stops contracting, the air begins to flow out of the lungs.

This is a good point to examine the pressures driving this process. Recall that contraction of the diaphragm causes the alveolar pressure to drop, and the point marked "F" will make sense: When the diaphragm is active ("C"), pressure deep within the lungs drops. Alveolar pressure reaches its maximum negativity during this tidal respiration (-2 cm H_2 O relative to atmospheric pressure), because the negative pressure is responsible for airflow into the lungs. Looking at "G" will explain why that pressure drops. You will recall that intrapleural pressure is constantly negative relative to atmospheric pressure, arising from the fact that the lungs are in a state of continued expansion within the thoracic cavity. This is reflected in the fact that the highest pressure on the intrapleural plot is negative.

When the diaphragm contracts, the intrapleural pressure becomes even more negative as the diaphragm attempts to pull the diaphragmatic pleurae away from the visceral pleurae. During the entire period of contraction of the diaphragm, the pressure continues to drop: The diaphragm is pulling farther away from its resting point and the pressure between the pleurae increases proportionately. As the diaphragm reaches the end of its contraction, intrapleural pressure reaches a maximum negativity ("H") that reverses upon relaxation of the diaphragm. When the diaphragm contracts, the volume (space) between the two pleural linings increases; Boyle's law dictates that pressure will drop, and it does.

Depression of the diaphragm for quiet tidal inspiration results in an intrapleural pressure of approximately $-10 \text{ cm H}_2\text{O}$, but relaxing the diaphragm during quiet expiration does not return the pressure to atmospheric, but rather returns it to a constant rest pressure of -6 cm H₂O. In the normal, healthy individual, intrapleural pressure remains

negative at all times, becoming increasingly negative as muscles of inspiration act on the lungs.

The fact that this intrapleural pressure remains negative underscores two important notions. First, the lungs are in a state of continual expansion because the thorax is larger than the lungs that fill it. Second, the lungs are never completely deflated under normal circumstances, because of the residual volume discussed earlier.

During inspiration and expiration, two more pressures are of interest to us. Subglottal pressure is the pressure measured beneath the level of the vocal folds (*glottis* refers to the space between the vocal folds). Above the vocal folds, the respiratory pressure measured within the oral cavity is referred to as intraoral pressure. When the vocal folds are open, intraoral pressure, subglottal pressure, and alveolar pressure are the same.

The pressure beneath and above the vocal folds is directly related to what is happening in the lungs, as long as the vocal folds are open for air passage. If the lungs are drawing air in, there will be a negative pressure at both of these locations. If the lungs are in expiration, the pressure will be relatively positive. Things get more complicated when the vocal folds are closed.

When we close vocal folds for phonation (voicing), we place a significant blockage in the flow of air through the upper respiratory pathway. Closing the vocal folds causes an immediate increase in the subglottal air pressure as the lungs continue expiration. At the same time, closing the vocal folds causes the intraoral pressure to drop to near atmospheric, resulting in a large difference in pressure between the supraglottal (above vocal folds) and subglottal regions. If this increased pressure exceeds 3-5 cm H_2O , the vocal folds will be blown open and voicing will begin. This turns out to be a critical pressure in itself, because it marks the minimal requirement of respiration for speech.

The requirements for speech and nonspeech are markedly different. Nonspeech respiration mandates a specific level of gas exchange to meet metabolic requirements. Respiration for speech requires, in addition, maintenance of a relatively steady flow of air at a relatively steady pressure. This is a tall order for a system that is designed for cycling air in and out of a cavity! The vocal folds require a minimum subglottal pressure of 3-5 cm H₂O. Because we are inherently efficient creatures, we will work very hard to avoid working very hard! The most efficient range of respiration in terms of energy outlay is to maintain VC at approximately resting lung volume. Recall that as you inflate your lungs to greater and greater values above RLV, you must use increasingly more muscle activity. This is indicated by the pressure that can be generated by the contraction of the muscles at those extremes. Frankly, we do not like to spend a lot of time in these extremes, because it takes a lot of energy. Instead, we will tend to keep our VC near the RCV regions for conversational speech, ranging from 35% to 60% of VC. Since RLV is 38% of VC, you can see that we work a small bit in VC, and considerably more in IRV, but we stay away from the extremes. Loud speech requires greater inspiration, using lung volumes upward of 80% of VC.

Having drawn these conclusions about volume, what can we say about maintenance of subglottal pressure? Pressure is obviously a direct function of the forces of expiration, which are generally passive above 38% of VC. Because we operate almost exclusively within the region above 38% of VC, generation of subglottal pressure is mostly a function of the forces of expiration, specifically elasticity and gravity. We must use the muscles of inspiration to check that outflow of air, so the muscular effort in speech beyond the initial inspiration is dominated by using the muscles of inspiration again to impede the outflow of air! By delicate manipulation of these muscles, we are able to maintain a constant subglottal pressure that can be used for the fine control of phonation by the larynx.

While we readily manipulate the respiratory mechanism for speech, there is ample evidence that we take specific care to prepare for this act. Hixon, Goldman, and Mead (1979) showed that when an individual prepares for speech, he or she will expand and "set" the thorax to a greater extent than in nonspeech for a given volume of air. The authors hypothesize that this preparatory act provides the optimum thoracic positioning for production of respiratory pulses needed for speech suprasegmental aspects.

You can now view these critical pressures as a system: We are continually playing the respiratory system against the relatively stable atmospheric pressure. Contraction of the diaphragm and muscles of inspiration causes the intrapleural pressure to decrease markedly, which in turn causes the lungs to expand. When the lungs expand, alveolar pressure drops relative to atmospheric pressure, causing air to enter the lungs. Relaxing the muscles of inspiration permits the natural recoil of the lungs and cartilage to draw the chest back to its original position, and the relaxed diaphragm again returns to its relatively elevated position in the thorax. When this happens, intrapleural pressure increases (but still stays negative) and alveolar pressure becomes positive relative to atmospheric pressure. Air leaves the lungs.

In summary:

- Volumes and pressures vary as a direct function of the forces acting on the respiratory system.
- With the vocal folds open, **oral pressure**, **subglottal pressure**, and alveolar pressure are roughly equivalent.
- Intrapleural pressure will remain constantly negative, increasing in negativity during inspiration.
- These pressures are all measured relative to **atmospheric** pressure.
- During inspiration, expansion of the thorax decreases the already negative intrapleural pressure, and the increased lung volume results in a **negative alveolar pressure**.
- Air from outside the body will flow into the lungs as a result of the pressure difference between the lungs and the atmosphere.
- During expiration, this pressure differential is reversed, with air escaping the lungs to equalize the **positive alveolar pressure** with the relatively negative atmospheric pressure.

Pressures Generated by the Tissue

At this point, we should address the forces of expiration in earnest. The process of inspiration is one of exerting force to overcome **gravity**. Inspiration is generally active, requiring muscular action to complete it.

Expiration capitalizes on elasticity and gravity to reclaim some of the energy expended during inspiration. When muscles of inspiration contract, they stretch tissue and distend the abdomen. When these muscles relax during expiration, the stretched tissues tend to return to their original dimension due to their elastic nature and gravity works to depress the rib cage. To breathe in, you have to move all of these muscles and bones, and as you relax, they return to their original positions.

These restoring forces actually generate pressures themselves. Recoil of the chest during exhalation obeys the laws applying to any elastic material: The greater you distend or distort the material, the greater is the force required to hold it in that position and the greater is the force with which it returns to rest.

You can get common-sense validation of this if you recall loading a stapler with staples. As you pull back the spring that holds the staples, you reach a point where the spring almost wins. The force required to hold the spring back is much greater as it gets farther from its point of rest. You know also the force with which your finger can get whacked if you do not get out of the way in time; the farther you have pushed the spring, the more it hurts when it is inadvertently released.

The same elastic forces govern how much effort is required to inhale. Close your eyes and breathe in as deeply as you can and hold it for a few seconds. Feel how much pressure you are fighting to hold your chest in that position. Next, take in a quiet breath and hold it: Do you feel the difference in pressure?

This relationship is described in the curve of Figure 3-10, which shows the result of pressure generated by all that force (remember that pressure is force exerted over an area). The farther the rib cage is expanded, the greater the force that is trying to return the rib cage to rest.

This curve is called the *relaxation pressure curve*, and it was generated by asking people to do what you just did with your eyes closed. The subjects were told to inhale to some percentage of their VC and then to relax their musculature while their intraoral pressure (which approximates both subglottal and alveolar pressures) was measured using a manometer. Repeated measures of this sort at various percentages of VC resulted in the upper positive portion of the curve. It is positive because the tissue is attempting to return to rest. This is a measure of the strength of those physical restoring forces. Note that you are capable of generating some reasonably large forces with this tissue recoil. Pressures on the order of 60 cm H₂O are fairly significant, considering that phonation requires only about 5 cm H_2O .

The bottom half of the curve is produced in much the same way, only this time the subjects were asked to exhale down to a percentage of their VC. The dashed line is the relaxation point, the point where no

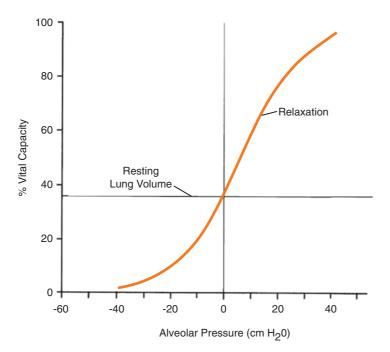

Figure 3-10. Relaxation pressure curve representing pressures generated by the passive forces of the respiratory system.

Source: Delmar/Cengage Learning

pressure is generated, because all parts of the system are at equilibrium. (Breathe out and then do not breathe in again: This "relaxation" point before you inhale a new breath is one of three times during a respiratory cycle when atmospheric pressure equals alveolar pressure.) The relaxation point of zero pressure represents about 38% of VC. When you relax entirely with open airway, the lungs still have 38% of the total exchangeable volume left, and this could be forcefully exhaled. Said another way, from this point you can actively inhale 62% of your VC.

Examine the bottom portion of the curve in Figure 3-10, and you will recognize that the pressures generated are not as great and that they are negative. These negative pressures are predominantly the result of the recoil of the chest wall attempting to return to stasis, whereas the positive pressures are governed by the contribution of lung elasticity arising from the recoil of the muscles and cartilage in bronchi, bronchioles, and blood vessels, as well as elastic tissue throughout the lung. Agostoni and Mead (1964) demonstrated that above about 55% of VC, the chest wall does not add anything to the pressure of the curve; below about 55%, the elasticity of the lungs contributes little to the curve. That is, the lungs compress the air nicely above RLV, while the chest works very hard below RLV to pull air into the system. Likewise, below 55% you start to use the muscles of expiration to maintain constant subglottal pressure.

The relaxation pressures reveal the recoil forces of respiration without considering active muscular contraction. You can generate a similar set of responses by asking people to completely deflate their lungs and then inflate them to a specific percentage of VC, and then have them either exhale or inhale as forcefully as they can. This measures the result of forces that can be generated by actual work associated with muscular contraction.

Look at Figure 3-11 to see that the respiratory system works as you would expect. On the right side is the expiratory pressure. This is the result of trying to breathe out when you have achieved a specific lung volume. The greater your lung volume is, the more force you can generate for exhalation. On the left side, notice that your ability to draw air in is also intimately related to the amount of air in the lungs: The less air there is in your lungs, the greater is the force you can generate to bring air in. What is that curve in the middle? It is the same one we just looked at—the relaxation curve!

Hixon and Weismer (1995) view respiration as a process that involves continuing, graded contraction of musculature. Our earlier concepts of muscular action in respiration were that the muscles of inspiration ceased to function entirely during the expiratory cycle, and expiratory muscles were inactive during inspiration. We now know that all of the respiratory musculature is active throughout the respiratory cycle, with each muscle group being more or less active depending upon the needs of the moment. This permits the muscles of respiration to remain in a tonic preparatory set so that they can be called upon at any instant to contract to meet the instantaneous goal of respiration. We will see this same model arises in articulatory muscles as well, since fine adjustments require this type of preparation.

In summary:

- The process of contracting musculature deforms the cartilage and connective tissue, and recoil forces drive the respiratory system back to equilibrium after inspiration or expiration.
- **Relaxing** the musculature after inspiration results in a **positive alveolar pressure** that decreases as volume approaches RLV.
- When the pressure is measured following forced expiration, a **negative relaxation pressure** is found, increasing to equity at RLV.

Figure 3-11. Pressure-volume relationship for muscular activity by percentage of vital capacity. Pi = Pressure from muscles of inspiration; Pe = Pressure from muscles of expiration; Pr = Pressure from relaxation of muscles of inspiration and expiration. (Based on data from "The Pressure-Volume Diagram of the Thorax" by H. Rahn, A. Otis, L. E. Chadwick, & W. Fenn, 1946, p. 164. American Journal of Physiology, 146, 161-178.)

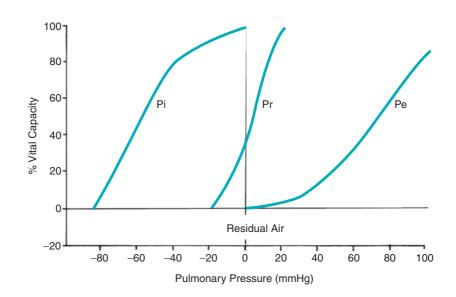

• The negative pressures are a function of the chest wall recoil; the positive pressures arise from the expanded lungs and torqued cartilage.

EFFECTS OF POSTURE ON SPEECH

Body posture is a significant contributor to the efficiency of respiration, and any condition that compromises posture also compromises respiration (see Figure 3-12). As the body is shifted from an erect, sitting posture to supine, the relationship between the physical structures of respiration and gravity changes. In the sitting posture, gravity is pulling the abdominal viscera down (supporting inspiration), as well as pulling the rib cage down (supporting expiration). When the body achieves the supine position, gravity is pulling the abdominal viscera toward the spine. The result of this is spread of the viscera toward the thorax and further distension of the diaphragm into the thoracic cavity. In supine position, gravity supports neither expiration nor inspiration: Muscles of inspiration must elevate both abdomen and rib cage against gravity.

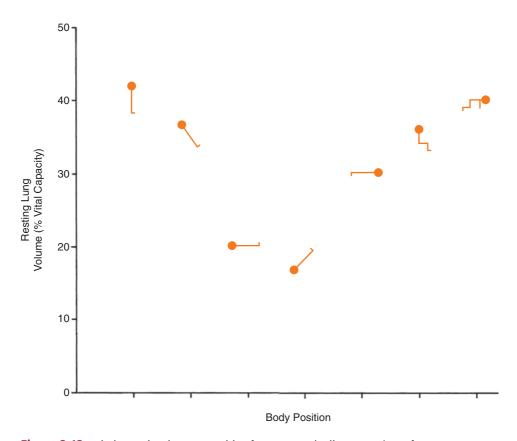

Figure 3-12. Vital capacity changes resulting from postural adjustment. (Data from "Kinematics of the Chest Wall During Speech Production: Volume Displacement of the Rib Cage, Abdomen, and Lung." By T. J. Hixon, M. D. Goldman, & J. Mead, 1973. *Journal of Speech & Hearing Research*, 16, 78–115.)

Although VC is not affected, the ability to completely inflate the lungs is. The RLV is significantly reduced from approximately 38% of VC in sitting position to 20% in supine, arising from the shift in viscera and effects of gravity on the rib cage. The elastic forces that would normally inflate the lungs to that 38% point only inflate them to 20%, leaving muscular effort to account for the additional 18%.

You can demonstrate the effects of posture easily for yourself. First, stand up, take a deep breath, and hold a sustained vowel as long as you can. You will want to keep track of the duration of the vowel. Next, lie on your back (in supine), take a deep breath, and perform the same task. You will notice that you were not able to sustain the vowel for as long. Finally, lie in prone (on your stomach) and sustain the vowel again.

If you did all three of these activities, you found that the most efficient posture for respiration is erect. The reclining positions required more effort for the same gesture and were less efficient for sustained phonation.

You may have already realized the danger this poses to a person whose illness requires that he or she stay in bed for long periods of time. It should not surprise you that pneumonia is a major complication in conditions that immobilize a person.



Muscular Weakness and Respiration

Individuals with diseases that weaken the muscles of inspiration are at significant respiratory risk for a number of reasons. Although gravity is the friend of respiration in a person with normal function, we must realize that inspiration requires muscular effort and that effort is aimed very specifically at overcoming gravity.

Individuals in the later stages of neuromuscular diseases, such as amyotrophic lateral sclerosis (ALS), suffer from extreme muscular weakness as a result of the disease, but are still faced with the oxygenation demands typically met with respiratory work. If the patient is placed in the supine position (on the back), gravity will conspire against the respiratory effort, and this resting position will actually put him or her at risk for respiratory distress. Here's why: When lying in supine, gravity is pushing on the abdominal viscera, forcing them toward the patient's back. When the individual attempts to take a breath in, the abdomen should protrude, but with compromised muscular strength that will require more effort than the person is capable of. When in supine, the abdominal viscera are one more thing to overcome, and it turns out to be one thing too many.

To overcome this, patients in the later stages of ALS often remain in a semi-reclined position to permit rest but capitalize on gravity to assist with respiration. By the way, this might also give you a clue as to why individuals with weakened musculature are more prone to pneumonia than healthy individuals: It takes a great deal of work to clear the lungs and to keep them clear.

To summarize:

- **Posture** and **body position** play an important role in volumes for respiration.
- When the body is placed in a reclining position, the abdominal contents shift rostrally as a result of the forces of gravity.
- Aside from reducing the RLV, the force of **gravity** on the abdomen increases the effort required for inspiration.

PRESSURES OF SPEECH

The respiratory system operates at two levels of pressure virtually simultaneously. The first level is the relatively constant supply of subglottal pressure required to drive the vocal folds, a topic with which you will become familiar in Chapter 4. To produce sustained voicing of a given intensity, this pressure is relatively constant. As we will see, the minimum driving pressure to make the vocal folds move would elevate a column of water between 3 and 5 cm (3–5 cm H₂O), with conversational speech requiring between 7 and 10 cm H₂O. Loud speech requires a concomitant increase in pressure.

The second level of pressure is one requiring micro-control. Even as we maintain the constant pressure needed for phonation, we can rapidly change the pressure for linguistic purposes such as syllable stress. With quick bursts of pressure (and laryngeal adjustments), we can create rapid increases in vocal intensity and vocal pitch. These bursts are small and fast: We will increase subglottal pressure by about 2 cm H₂O to add stress, but we will return to the previous subglottal pressure within one-tenth of a second. We will see that these two modes of control use the same mechanical structures.

The abdominal muscles remain in a state of graded tonic contraction during expiration, which allows two things to happen. First, the abdominal muscles are poised for more rapid contraction to accommodate speech needs. Second, and more importantly, if the abdominal muscles are continually contracted to some degree, they help to restrain the abdominal viscera during pulsed contractions of the thoracic musculature. These pulses are particularly important for suprasegmental aspects of speech, particularly generation of increased vocal intensity (as we shall see in Chapter 4).

To maintain constant pressure for speech, we must first charge the system. During normal respiration, inhalation takes up approximately 40% of the cycle, while expiration takes up about 60%. When you realize that you speak only on expiration, you will realize also that it would not take many minutes of talking like this to drive you (and your communication partner) to distraction! Imagine every 6 seconds of speaking followed by 4 seconds of silence while you inhale, and you will see why we have modified this plan for speech (see Figure 3-13).

In fact, the respiratory cycle for speech is markedly different. You need a long, drawn-out expiration to produce long utterances, and you need a very short inspiration to maintain the smooth flow of communication. When you breathe in for speech, you actually

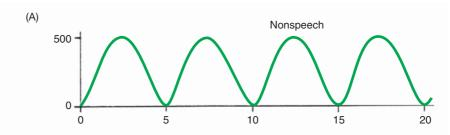

Figure 3-13. Modification of respiratory cycle during speech compared with nonspeech respiratory cycle. (A) This trace represents quiet tidal respiration, with volume related to resting lung volume. (B) This trace is related to total lung capacity. The speaker rapidly inhales a markedly larger volume than during quiet tidal inspiration and then slowly exhales the air during speech. Note that inspiration occurs with the same timing in both speech and nonspeech, but that the expiratory phase is proportionately longer during speech. In the final portion of the trace, the speaker is called on to speak on expiratory reserve volume.

Source: Delmar/Cengage Learning

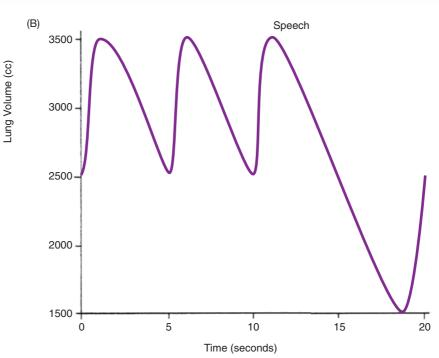

spend only 10% of the respiratory cycle on inspiration and about 90% breathing out.

This does not change the amount of air we breathe in and out. We will still breathe exactly the volume we need for our metabolic processes (too much and we take in too much oxygen, or hyperventilate; too little and we take in too little oxygen and become **hypoxic**). All we need to do is alter how long we spend in either stage of the process.

Earlier we said that we need to hold a reasonably constant subglottal pressure to maintain phonation, but we did not say *how* we achieve it. You already have all the pieces, so let us pose the puzzle to you. If you take in a deep breath as if you were about to speak, but just let the air flow out unimpeded, you run out of air within one or two quick words. That burst of air is not going to work for speech.

Instead of letting the air out through total relaxation, let the air out slowly. As you do this, pay attention to the fact that you are using the muscles to restrain the airflow. If you remember that the lungs are attempting to empty as a result of their being stretched for inspiration, then you might realize that if you were to *hold* that inspiration position, you would impede the outflow of air. This process is called *checking action*. That is, you check (impede) the flow of air out of your inflated

lungs by means of the muscles that got it there in the first place—the muscles of inspiration.

Checking action is extremely important for respiratory control of speech, because it directly addresses a person's ability to restrain the flow of air. When a person has a deficit associated with checking action (as in paralysis), the person is at a tremendous disadvantage, because he or she will be restricted to extremely short bursts of speech.

Checking action permits us to maintain the constant flow of air through the vocal tract, which in turn lets us accurately control the pressure beneath vocal folds that have been closed for phonation. We will see that this is very important when it comes to maintaining constant vocal intensity and frequency of vibration.

There is an expiratory parallel to checking action, and that is the process of speaking on expiratory reserve. Take another look at Figure 3-10 and examine the relaxation pressure curve. Checking action lets us stay within the upper portion of the curve for quite a while, making maximum use of our respiratory charge for speech.

What happens when we get down to that RLV point of 38% during speech? If we have more to say before we inhale, we simply keep talking. Instead of using the muscles of inspiration we used to keep the air from flowing out, we have to enlist the muscles of *expiration* to push beyond that RLV. Using the muscles of expiration, we continue talking beyond the point where we would normally take another breath, letting us control when we break for inspiration so that our speech is fluid and nicely controlled.

A graphic demonstration of how well we perform this feat is fairly simple. Do the following steps and note the times:

Take a maximally deep breath, and time yourself as you hold a sustained vowel as long as you can only using your chest muscles (do not force using your abdominal muscles, but rather just let your inspiratory muscles do all the work).

Take another breath, but this time sustain the vowel just as long as you can by running all the way into the region of expiratory reserve. If you continue your vowel to the point where you are forcing with muscles of expiration, you will find that the duration has increased 40 to 50%. Of course, you do not normally speak as far down on your respiratory charge as that, but your teacher regularly gets into expiratory reserve while lecturing, we guarantee.

It is wise to say, one more time, that the speaker will always take care of business first: The body's needs will be met in a constant fashion in the face of using respiration for communication. The next time your instructor is lecturing, count the number of breaths he or she takes per minute and you will see that it is right around 15. Despite what you may have heard, teaching *is* work, so respiration may be a little faster than the 12 breaths per minute of quiet tidal respiration.

Remember, however, that this checking action and speaking on expiratory reserve do not come without a cost. We have to work to overcome the recoil forces in each case, and the deeper our inhalation or the farther we go below RLV, the greater is the force we have to overcome. If you are a cheerleader, you know exactly what

we mean: Speaking loudly and with continuity requires effort. Look again at that relaxation pressure curve and realize that the effort you must exert in the upper part of the curve to keep the air from rapidly leaving the lungs is directly proportional to the pressure those forces generate. Likewise, it requires a great deal of effort to squeeze the last bit of expiratory reserve air out of the lungs.

If you look back on this discussion, you will find a common thread: Respiration is work. Generating pressure requires muscular activity, and restraining that pressure for speech requires even more effort. Respiration is truly the battery of the speech-production mechanism, and it provides the energy source for our oral communication. Our next task is to see how respiration is used to produce a major component of this speech signal—voicing.

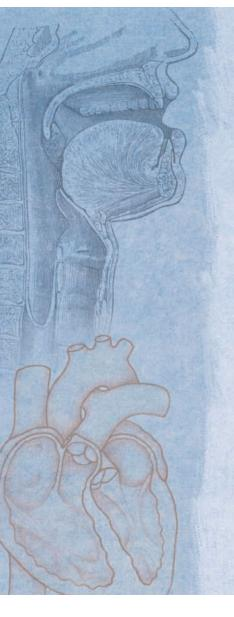

CHAPTER SUMMARY

Respiration requires the balance of pressures. Decreased alveolar **pressure** is the product of expansion of the thorax. When the thorax expands, the pressure between the pleurae decreases as the thorax and diaphragm are pulled away from the lungs. The force of the distended lungs will increase the negative intrapleural pressure, and the expansion will cause a drop in alveolar pressure as well. The relatively lower alveolar pressure represents an imbalance between the pressures of the lungs and the atmosphere, and air will enter the lungs to equalize the imbalance. **Expiration** requires reduction in thorax size that results in a **positive pressure** within the alveoli, with air escaping through the oral cavity. The **intrapleural pressure** becomes less negative during expiration, but never reaches atmospheric pressure.

Several **volumes** and **capacities** may be identified within the respiratory system. **Tidal volume** is the volume inspired and expired in a cycle of respiration, while **inspiratory reserve volume** is the air inspired beyond tidal inspiration. Expiratory reserve volume is air expired beyond tidal expiration, and **residual volume** is air that remains in the lungs after maximal expiration. **Dead space air** is air that cannot undergo gas exchange. Vital capacity is the volume of air that can be inspired after a maximal expiration, and functional residual capacity is the air that remains in the body after passive exhalation. **Inspiratory capacity** is the volume that can be inspired from **resting lung volume**. **Total lung capacity** is the sum of all lung volumes.

For speech, we must work within the confines of pressures and volumes required for life function. We alter the respiratory cycle to capitalize on expiration time and restrain that expiration through checking **action**. We also generate pressure through contraction of the muscles of expiration when the lung volume is less than resting lung volume. With these manipulations, we will maintain a respiratory rate to match our metabolic needs, and even use the accessory muscles of inspiration and expiration to generate small bursts of pressure for syllabic stress.

- Solve the hangman activities for Chapter 3 to improve your knowledge of the terminology discussed.
- Use the flash cards for Chapter 3 to study for quizzes and exams.

1. Passive expiration involves the forces of ______ and

• Play Championship with a classmate to challenge your knowledge of the physiology of respiration.

STUDY QUESTIONS

	a.	volume: The volume of air that we breathe in during
		a respiratory cycle.
	b.	volume: The volume that can be inhaled after a tidal
		inspiration.
	c.	volume: The volume that can be exhaled after a tidal
		expiration.
	d.	volume: The volume remaining in the lungs after a
		maximal exhalation.
	e.	capacity: The combination of inspiratory reserve
		volume, expiratory reserve volume, and tidal volume.
	f.	capacity: The volume of air remaining in the body after
		a passive exhalation.
	-	capacity: The sum of all the volumes.
3.		is the volume of air that cannot undergo gas exchange.
1.	_	pressure is the air pressure measured within the oral cavity.
5.	_	pressure is the air pressure measured below the vocal folds.
5.		pressure is the pressure within the alveolus.
7.		pressure is the pressure between the visceral and parietal
		ural membranes.
8.	W	nen the diaphragm contracts, pressure within the alveolus
		(increases/decreases).
9.		nen air pressure within the lungs is lower than that of the atmosphere, air will (enter/leave) the lungs.
0.		nen the body is placed in a reclining position, the resting lung volume(increases/decreases).
1.		e of the muscles of inspiration to impede the outward flow of air during speech is med
12.	Сс	ordination of muscular activity is largely the responsibility of the cerebellum of the in. An individual with neuropathology involving the cerebellum will have a deficit in

coordination of motor function. What impact would this deficit have on speech function?



- 1. Passive expiration involves the forces of TORQUE ELASTICITY and GRAVITY.
- 2. Identify the indicated volumes and capacities described below.
 - a. TIDAL VOLUME
 - b. **INSPIRATORY RESERVE** volume
 - c. **EXPIRATORY RESERVE** volume
 - d. **RESIDUAL** volume
 - e. VITAL capacity
 - f. FUNCTIONAL RESIDUAL capacity
 - g. TOTAL LUNG capacity
- **3. DEAD SPACE AIR** is the volume of air that cannot undergo gas exchange.
- **4. INTRAORAL** pressure is the air pressure measured within the oral cavity.
- **5. SUBGLOTTAL** pressure is the air pressure measured below the vocal folds.
- **6. ALVEOLAR** or **PULMONIC** pressure is the pressure within the alveolus.
- 7. INTRAPLEURAL or PLEURAL pressure is the pressure between the visceral and parietal pleural membranes.
- **8.** When the diaphragm contracts, pressure within the alveolus **DECREASES**.
- 9. When air pressure within the lungs is lower than that of the atmosphere, air will ENTER the lungs.
- **10.** When the body is placed in a reclining position, the resting lung volume **DECREASES**.
- 11. Use of the muscles of inspiration to impede the outward flow of air during speech is termed CHECKING ACTION.
- 12. Neuromuscular conditions that affect cerebellar function can result in loss of coordination of diaphragm contraction, difficulty maintaining constant subglottal pressure due to a deficit in checking action, and difficulty coordinating the respiratory effort with phonation, among other problems.

REFERENCES

Agostoni, E., & Mead, J. (1964). Statics of the respiratory system. In W. Fenn, & H. Rahn (Eds.), Handbook of physiology, respiration (Vol. 1, Sect. 3). Washington, DC: American Physiological Society. Baltimore: Williams & Wilkins.

Baken, R., & Cavallo, S. (1981). Prephonatory chest wall posturing. Folia phoniatrica, 33, 193-202.

Baken, R., Cavallo, S., & Weissman, K. (1979). Chest Wall movements prior to phonation. Journal of Speech and Hearing Research, 22, 862-872.

Baken, R. J., & Orlikoff, R. F. (1999). Clinical measurement of speech and voice (2nd ed.). San Diego, CA: Singular Publishing Group.

Basmajian, J. V. (1975). Grant's method of anatomy. Baltimore, MD: Williams & Wilkins.

Bateman, H. E., & Mason, R. M. (1984). Applied anatomy and physiology of the speech and hearing mechanism. Springfield, IL: Charles C. Thomas.

Beck, E. W. (1982). Mosby's atlas of functional human anatomy. St. Louis, MO: C. V. Mosby.

Bergman, R., Thompson, S., & Afifi, A. (1984). A catalog of human variation. Baltimore: Urban & Schwarzenberg.

Burrows, B., Knudson, R. J., & Kettel, L. J. (1975). Respiratory insufficiency. Chicago: Year Book Medical

Campbell, E. (1958). An electromyographic examination of the role of the intercostal muscles in breathing in man. Journal of Physiology, 129, 12-26.

Campbell, E., Agostoni, E., & Davis, J. (1970). The respiratory muscles, mechanics and neural control. Philadelphia: W. B. Saunders.

Chusid, J. G. (1985). Correlative neuroanatomy and functional neurology (17th ed.). Los Altos, CA: Lange Medical Publications.

- Comroe, J. H. (1974). Physiology of respiration. Chicago: Year Book Medical Publishers.
- Creasy, R. K. (1997). Management of labor and delivery. Malden, MA: Blackwell Science.
- Des Jardins, T., & Burton, G. G. (2001). *Clinical manifestation and assessment of respiratory disease*. Chicago: Mosby.
- Draper, M., Ladefoged, P., & Whitteridge, D. (1959). Respiratory muscles in speech. *Journal of Speech and Hearing Research*, 2, 16–27.
- Ganong, W. F. (2003). Review of medical physiology (21st ed.). New York: McGraw-Hill/Appleton & Lange.
- Gordon, M. S. (1972). Animal physiology: Principles and adaptations. New York: Macmillan.
- Gosling, J. A., Harris, P. F., Humpherson, J. R., Whitmore, I., & Willan, P. L. T. (1985). *Atlas of human anatomy*. Philadelphia: J. B. Lippincott.
- Gray, H., Bannister, L. H., Berry, M. M., & Williams, P. L. (Eds.). (1995). *Gray's anatomy*. London: Churchill Livingstone.
- Grobler, N. J. (1977). Textbook of clinical anatomy (Vol. 1). Amsterdam: Elsevier Scientific.
- Hixon, T. J. (1973). Respiratory function in speech. In F. D. Minifie, T. J. Hixon, &
 F. Williams (Eds.), *Normal aspects of speech, hearing, and language* (pp. 73–126).
 Englewood Cliffs, NJ: Prentice-Hall.
- Hixon, T. J. (2006). Rib torque does not assist resting tidal expiration or most conversational speech expiration. *Journal of Speech*, *Language and Hearing Research*, 49, 213–214.
- Hixon, T. & Weismer, G. (1995). Perspectives on the Edinburgh study of speech breathing. *Journal of Speech, Language and Hearing Research*, 38, 42–60.
- Hixon, T. J., Goldman, M. D., & Mead, J. (1973). Kinematics of the chest wall during speech production: Volume displacement of the rib cage, abdomen, and lung. *Journal of Speech and Hearing Research*, 16, 78–115.
- Hoit, J. D. & Hixon, T. J. (1987). Age and speech breathing. *Journal of Speech Language, and Hearing Research*, *30*, 351–366.
- Kahane, J. (1982). Anatomy and physiology of the organs of the peripheral speech mechanism. In N. Lass, L. McReynolds, J. Northern, & D. Yoder (Eds.), *Speech, language, and hearing. Vol. 1: Normal processes* (pp. 109–155). Philadelphia: W. B. Saunders.
- Kao, F. F. (1972). An introduction to respiratory physiology. Amsterdam: Exerpta Medica.
- Kaplan, H. (1960). Anatomy and physiology of speech. New York: McGraw-Hill.
- Kent, R. D. (1997). The speech sciences. San Diego, CA: Singular Publishing Group.
- Konno, K., & Mead, J. (1968). Measurement of the separate volume changes of rib cage and abdomen during breathing. *Journal of Applied Physiology*, 22, 407–422.
- Lass, N., McReynolds, L., Northern, J., & Yoder, D. (Eds.). (1982). *Speech, language, and hearing. Vol. I: Normal processes.* Philadelphia: W. B. Saunders.
- Miller, A. D., Bianchi, A. L., & Bishop, B. P. (1997). Neural control of the respiratory muscles. Boca Raton, FL: CRC Press.
- Moser, K. M., & Spragg, R. G. (1982). *Respiratory emergencies*. St. Louis, MO: C. V. Mosby.
- Murray, J. F. (1976). The normal lung. The basis for diagnosis and treatment of pulmonary disease. Philadelphia: W. B. Saunders.
- Netter, F. H. (1997). *Atlas of human anatomy*. Los Angeles, CA: Icon Learning Systems.
- Pace, W. R. (1970). Pulmonary physiology. Philadelphia: F. A. Davis.

- Pappenheimer, J. R., Comroe, J. H., Cournand, A., Ferguson, J. K. W., Filley, G. F., Fowler, W. S., et al. (1950). Standardization of definitions and symbols in respiratory physiology. Federation proceedings, Federation of the American Society for Experimental Biology (pp. 602-605).
- Peters, R. M. (1969). The mechanical basis of respiration. Boston, MA: Little, Brown. Rahn, H., Otis, A., Chadwick, L. E., & Fenn, W. (1946). The pressure-volume diagram of the thorax and lung. American Journal of Physiology, 146, 161-178.
- Rohen, J. W., Yokochi, C., Lutjen-Drecoll, E., & Romrell, L. J. (2002). Color atlas of anatomy (5th ed.). Philadelphia: Williams & Wilkins.
- Rosse, C., Gaddum-Rosse, P., & Rosse, G. (1997). Hollinshead's textbook of anatomy. Philadelphia: Lippincott-Raven.
- Scott, J. R., Disaia, P. J., Hammond, C. B., & Spellacy, W. N. (1994). Danforth's obstetrics and gynecology (7th ed.). Philadelphia: J. B. Lippincott.
- Snell, R. S. (1978). Gross anatomy dissector. Boston: Little, Brown.
- Spector, W. S. (1956). Handbook of biological data. Philadelphia: W. B. Saunders.
- Taylor, A. (1960). The contribution of the intercostal muscles to the effort of respiration in man. Journal of Physiology, 151, 390.
- Tokizane, T., Kawamata, K., & Tokizane, H. (1952). Electromyographic studies on the human respiratory muscles. Japan Journal of Physiology, 2, 232.
- Twietmeyer, A., & McCracken, T. D. (1992). Coloring guide to regional human anatomy (2nd ed.). Philadelphia: Lea & Febiger.
- Zemlin, W. R. (1998). Speech and hearing science: Anatomy and physiology (4th ed.). Needham Heights, MA: Allyn & Bacon.



Anatomy of Phonation

poken communication uses both voiceless and voiced sounds, and this chapter is concerned with that critical distinction. **Voiceless** phonemes or speech sounds are produced without the use of the vocal folds; for example, the /s/ or /f/ sounds. **Voiced** sounds are produced by the action of the vocal folds; for example, the /z/ and /v/ sounds. **Phonation**, or voicing, is the product of vibrating vocal folds, and this occurs within the larynx. Just as we referred to respiration as the source of *energy* for speech, phonation is the source of *voice* for speech. Respiration is the energy source that permits phonation to occur; without respiration there would be no voicing.

The vocal folds are actually five layers of tissue, with the deepest layer being muscle. The space between the vocal folds is called the **glottis** (or **rima glottidis**), and the area below the vocal folds is the **subglottal** region. The vocal folds are located within the course of the airstream at the superior end of the trachea. As the airstream passes between the vocal folds, they may be made to vibrate, much as a flag flaps in the wind. Try this: Place your hand on the side of your neck and hum. You will feel a tickling vibration. This is the mechanical correlate of the sound you hear. If you alternately produce /a/ and /h/, you will feel your vocal folds start vibrating and stop, because /a/ is a voiced sound and /h/ is voiceless sound.



rima glottidis: L., "slit of the glottis"



Biological Functions of the Larynx

Although we capitalize on the larynx for phonation, it has a much more important function in nature. The larynx is an exquisite sphincter in that the vocal folds are capable of a very strong and rapid clamping of the airway in response to the threat of intrusion by foreign objects. As evidence of this function, there are three pairs of laryngeal muscles directly responsible for either approximating or tensing the vocal folds, although there is only one pair of muscles responsible for opening them. The vocal folds are wired to close immediately on stimulation by outside agents, such as food or liquids, a response that is followed quickly by the rapid and forceful exhalation of a cough. This combination of actions is designed to stop intrusion by foreign matter and to rapidly expel them from the opening of the airway.

The larynx has other important functions as well. Because the vocal folds provide an excellent seal to the respiratory system, they permit you to hold your breath, thus capturing a significant respiratory charge for such activities as swimming.

Holding your breath serves other functions. Lifting heavy objects requires you to "fix" your thorax by inspiring and clamping your laryngeal sphincter (vocal folds). This gives the muscles of the upper body a solid framework with which to work. You will also note from the margin notes in Chapter 2 that tightly clamping the vocal folds plays an important part in childbirth and defecation.

When you felt the vibrations of the vocal folds, you might also have noted a very important aspect of phonation. You were able to turn your voice on and off to produce the alternating voiced and voiceless sounds. When you alternated those two sounds, you were actually moving the vocal folds into and out of the airstream to cause them to start and then stop vibrating. The vocal folds are bands of tissue that can be set into vibration. Now we are ready to look at the structure of the vocal mechanism (see Figure 4-1).

A TOUR OF THE PHONATORY MECHANISM

This is a good opportunity to walk you through the vocal mechanism. We will get into details soon enough, but for now let us look at the larger picture.

Framework of the Larynx

The larynx is a musculocartilaginous structure located at the superior (upper) end of the trachea. It is comprised of three unpaired and three paired cartilages bound by ligaments and lined with mucous membrane.

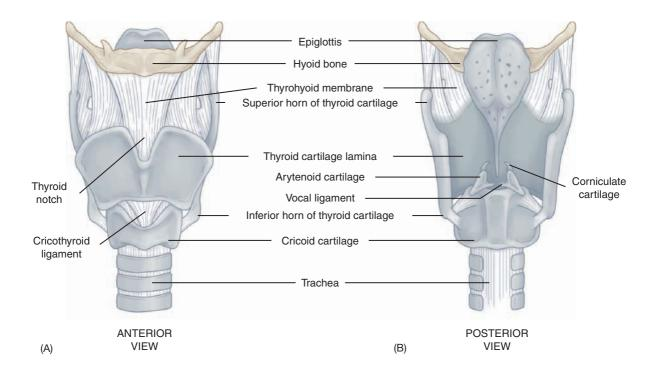

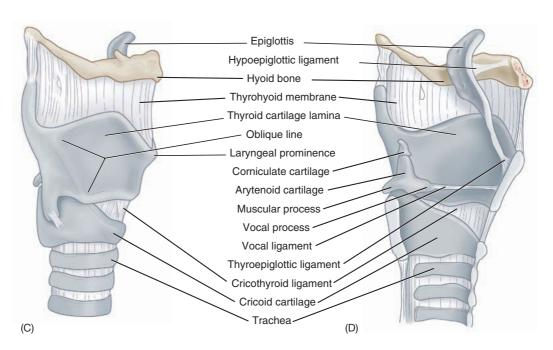

Figure 4-1. Larynx in anterior (A) and posterior (B) views (upper). (C) Lateral view of larynx. (D) View of relationship of cricoid and arytenoids cartilages, as seen in larynx that has been cut sagittally at midline. *(continues)*

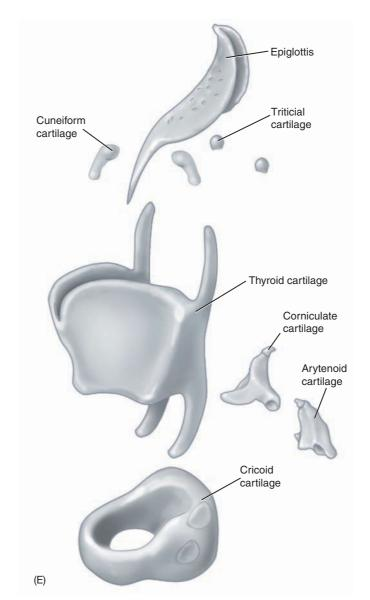

Figure 4-1 continued. (E) Exploded view of disarticulated laryngeal cartilages. Source: Delmar/Cengage Learning

cricoid: Gr., krikos, ring; "ring-form"

If you examine Figure 4-1, you can see the relation between the trachea and larynx. You might recall that the trachea is composed of a series of cartilage rings, connected and separated by a fibroelastic membrane. The larynx sits as an oddly shaped box atop the last ring of the trachea. It is adjacent to cervical vertebrae 4 through 6 in the adult, but the larynx of an infant will be higher. The average length of the larynx in adult males is 44 mm; in females it is 36 mm.

The **cricoid cartilage** is a complete ring resting atop the trachea and is the most inferior of the laryngeal cartilages. From the side, the cricoid cartilage takes on the appearance of a signet ring, with its back arching up relative to the front. The cricoid and thyroid cartilages articulate at the cricothyroid joint. The thyroid cartilage is the largest of the laryngeal cartilages, articulating with the cricoid cartilage below by means of paired processes that let it rock forward and backward

Laryngectomy

Patients who undergo laryngectomy (surgical removal of the larynx) lose the voicing source for speech. The larynx is removed and the oral cavity is sealed off from the trachea and lower respiratory passageway as a safeguard because the protective function of the larynx is also lost. Laryngectomees (individuals who have undergone laryngectomy) must alter their activities because they now breathe through a tracheostoma, an opening placed in the trachea through a surgical procedure known as a tracheostomy.

Loss of the ability to phonate is but one of the difficulties facing the laryngectomee. This patient will have difficulty with expectoration (elimination of phlegm from the respiratory passageway) and coughing, and will no longer be able to enjoy swimming or other activities that would expose the stoma to water or pollutants. The air entering the patient's lungs is no longer humidified or filtered by the upper respiratory passageway, and a filter must be kept over the stoma to prevent introduction of foreign objects. The patient may be restricted from having house pets that shed hair, as the hair can work its way into the unprotected airway. The flavor of foods is greatly reduced, because the patient may no longer breathe through his or her nose, and our perception of food relies heavily on the sense of smell. Depending on pre- and postoperative treatment, patients may experience extreme dryness of oral tissues (xerostomia) arising from damage to the salivary glands from radiation therapy. One result of this dryness may be a swallowing dysfunction (dysphagia). Recognize that since the trachea has been completely separated from the esophagus, the risk of aspiration is reduced after healing occurs, although the stoma will always have to be protected from intrusion of foreign bodies or liquids.

arytenoid: Gr., arytaina, ladle;

at that joint. With this configuration, the paired arytenoid cartilages ride on the high-backed upper surface of the cricoid cartilage, forming the posterior point of attachment for the vocal folds. The corniculate cartilages ride on the superior surface of each arytenoid and are prominent landmarks in the aryepiglottic folds. The cuneiform cartilage, residing within the aryepiglotic folds, provides a degree of rigidity to the folds.

The thyroid cartilage articulates with the **hyoid bone** by means of a pair of superior processes. Medial to the hyoid bone and thyroid cartilage is the **epiglottis**, a leaflike cartilage. The epiglottis is a protective structure in that it will drop to cover the **orifice** of the larynx during swallowing. Although there is debate among physiologists and speech scientists as to whether the epiglottis protects the airway in humans, there is no doubt that it serves this function in animals that walk on four feet.

To summarize:

• The **larynx** is a musculocartilaginous structure located at the upper end of the trachea. It is comprised of the **cricoid**, **thyroid**, and epiglottis cartilages, as well as the paired arytenoid, corniculate, and cuneiform cartilages.

"ladle-form"

corniculate: L., cornu, horn; "little horn"

epiglottis: Gr., epi, over; "over glottis"

An orifice is an opening.

- The thyroid and cricoid cartilages articulate by means of the **cricothyroid joint** that lets the two cartilages come closer together in front.
- The arytenoid and cricoid cartilages also articulate with a joint that permits a wide range of arytenoid motion.
- The corniculate cartilages rest on the upper surface of the arytenoids, while the **cuneiform cartilages** reside within the aryepiglottic folds.

Inner Larynx

When these cartilages are combined with the trachea and the airway above the larynx, the result is a rough tubelike space with a constriction caused by the cartilages. This construction is unique, however, in that it is an *adjustable* constriction. The vocal folds are bands of mucous membrane, connective tissue, and thyrovocalis muscle that are slung between the arytenoid cartilages and the thyroid cartilage so that they may be moved into and out of the airstream. (Alternately, some anatomists consider the vocal folds as the mucous membrane and connective tissue only, excluding the thyrovocalis muscle.) Muscles attached to the arytenoids provide both adductory and abductory functions, with which we control the degree of airflow by means of muscular contraction.

Laryngeal Membranes. The cavity of the larynx is a constricted tube with a smooth and reasonably aerodynamic surface (see Figure 4-2). This tube is created by developing a deep structure of cartilages; connecting those cartilages through sheets and cords of ligaments and membrane; and lining the entire structure with a wet, smooth mucous membrane. Let us work from the inside out to identify these connective structures. The extrinsic ligaments provide attachment





Valleculae and Swallowing

The valleculae are "little valleys," formed by the membrane between the tongue and the epiglottis. During a normal swallow, the larynx elevates and the epiglottis folds down to protect the airway from food and liquid. The food and liquid pass over the back of the tongue, through the valleculae, into the pyriform sinuses, and finally into the esophagus (this will be discussed in detail in Chapter 8). When swallowing is compromised, as in the deficit arising from cerebrovascular accident (see Chapter 12), the larynx may not elevate properly (Jejaeger, Pelemans, Pouette, and Joosten 1997), or the tongue movement may be inadequate, and food can accumulate in the valleculae. From this you can see that malodorous breath in an individual who is neurologically compromised may be a significant indicator of a dangerous swallowing dysfunction, because if the epiglottis is not covering the airway, there is a good chance that the vocal folds are not doing their job in protecting the lungs and that the lungs are being exposed to food and drink.

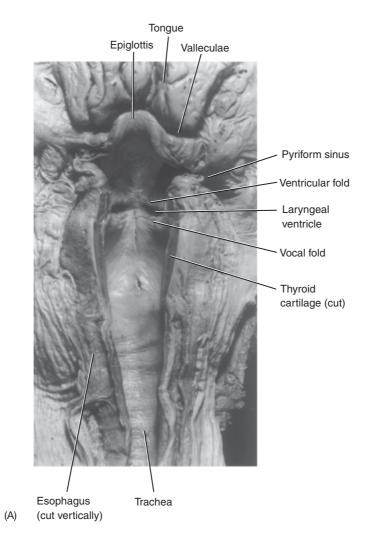

Figure 4-2. (A) Cavity of the larynx with landmarks, as viewed from behind. Note that the laryngeal space has been revealed by a sagittal incision, and the posterior laryngeal wall has been spread for access to the structure. (continues)

between the hyoid or trachea and the cartilage of the larynx. The thyrohyoid membrane stretches across the space between the greater cornu of the hyoid and the lateral thyroid. Posterior to this is the lateral thyrohyoid ligament, which runs from the superior cornu of the thyroid to the posterior tip of the greater cornu hyoid. A small triticeal cartilage may or may not be found here. In front, running from the corpus hyoid to the upper border of the anterior thyroid, is the **median thyrohyoid ligament**. Together, the median thyrohyoid ligament, thyrohyoid membrane, and lateral thyrohyoid ligament connect the larynx and the hyoid bone. There are other extrinsic ligaments. The hyoepiglottic ligament and thyroepiglottic ligament attach the epiglottis to the corpus hyoid and the inner thyroid cartilage, just below the notch, respectively. The epiglottic attachment to the tongue is made by means of the lateral and median glossoepiglottic **ligaments**, and the overlay of the mucous membrane on these ligaments produces the "little valleys" or valleculae between the tongue and the epiglottis. The trachea must attach to the larynx as well, and this is achieved through the cricotracheal ligament.

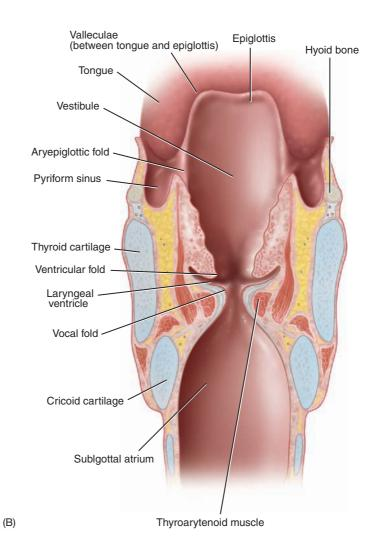

Figure 4-2 continued. (B) Drawing of cavity of landmark with larvnx, as viewed from behind through coronal section.

Source: Delmar/Cengage Learning

quadrangular: L., quadri, four; angulus, right; "right-angled"

conus elasticus: L., elastic cone

The **intrinsic ligaments** connect the cartilages of the larynx and form the support structure for the cavity of the larynx, as well as that of the vocal folds. The **fibroelastic membrane** of the larynx is composed of the upper quadrangular membranes and arvepiglottic folds; the lower conus elasticus; and the vocal ligament, which is actually the upward free extension of the conus elasticus.

The quadrangular membranes are the undergirding layer of connective tissue running from the arytenoids to the epiglottis and thyroid cartilage and forming the false vocal folds. They originate at the inner thyroid angle and sides of the epiglottis and form an upper cone that narrows as it terminates in the free margin of the arytenoid and corniculate cartilages. The aryepiglottic muscles course from the side of the epiglottis to the arytenoid apex, forming the upper margin of the quadrangular membranes and laterally, the aryepiglottic folds. These folds are simply the ridges marking the highest elevation of these membranes and muscles slung from epiglottis to arytenoids. The **pyriform** sinus is the space between the aryepiglottic fold and the

thyroid cartilage, marking an important point of transit for food and liquid during a swallow, as will be discussed in Chapter 8.

To summarize:

- The **cavity** of the **larynx** is a constricted tube with a smooth surface.
- Sheets and cords of ligaments connect the cartilages, while a smooth **mucous membrane** covers the medial-most surface of the larvnx.
- The thyrohyoid membrane, lateral thyrohyoid ligament, and **median thyrohyoid ligament** cover the space between the hyoid bone and the thyroid.
- The **hyoepiglottic** and **thyroepiglottic ligaments** attach the epiglottis to the corpus hyoid and the inner thyroid cartilage, respectively.
- The **valleculae** are found between the tongue and the epiglottis, within folds arising from the lateral and median glossoepiglottic ligaments.
- The **cricotracheal ligament** attaches the trachea to the larynx.
- The **fibroelastic membrane** is composed of the upper quadrangular membranes and aryepiglottic folds; the lower conus elasticus and the vocal ligament, which is actually the upward free extension of the conus elasticus. The **pyriform sinus** is the space between the fold of the aryepiglottic membrane and the thyroid cartilage laterally.
- The **aryepiglottic folds** course from the side of the epiglottis to the arytenoid apex.

Fine Structure of the Vocal Folds. The vocal folds are composed of five layers of tissue, as can be seen in Figure 4-3. The most superficial is a protective layer of squamous epithelium, approximately 0.1 mm thick, with an underlying layer of basement membrane to bind it to the next layer. This epithelial layer gives the vocal folds the glistening white appearance seen during **laryngoscopic** examination (use of a **laryngoscope**, a device typically used by laryngologists or speech-language pathologists to view the larynx). This protective layer aids in keeping the delicate tissues of the vocal folds moist by assisting in fluid retention.

The next layer is the superficial lamina propria (SLP) made up of elastin fibers, so named because of their physical qualities that allow them to be extensively stretched. The fibrous and elastic elements of the SLP cushion the vocal folds. The elastin fibers of the SLP are crosslayered with the intermediate lamina propria (ILP), which is deep to it. The ILP is approximately 1-2 mm thick and is also composed of elastin fibers running in an anterior-posterior direction, making them cross-layered with the SLP. The combination of these two layers provides both elasticity and strength. The deep lamina propria (DLP) is approximately 1–2 mm thick and primarily supportive, being made up of collagen fibers that prohibit extension. The ILP and DLP combine to make up the vocal ligament.

Figure 4-3. (A) Transverse section through the larvnx. revealing the vocal folds. (B) Expanded view of the vocal folds, showing layers. Source: Delmar/Cengage Learning Thyroarytenoid muscle, thyromuscularis part Thyroarytenoid muscle, thyrovocalis part Ventricular fold Laryngeal Squamous ventricle epithelium Vocal fold Superficial lamina propria Intermediate lamina propria Deep lamina propria Vocal ligament (A) (B)

Deep to the lamina propria is the fifth layer of the vocal folds, the thyroarytenoid muscle (thyrovocalis and thyromuscularis). This makes up the bulk of the vocal fold. Because the muscle course is anterior-posterior, the fibers are arranged in this orientation. This combination of tissues provides both active and passive elements. The thyrovocalis is the active element of the vocal folds, while the passive elements consist of the layers of lamina propria that provide strength, cushioning, and elasticity.

The **mucosal lining** of the vocal folds is actually a combination of the epithelial lining and the disorganized first lamina propria layer. The second and third layers (elastin and collagen) constitute the **vocal ligament**, a structure giving a degree of stiffness and support to the vocal folds. Some authors refer alternately to the layers as the **cover** of the vocal folds (superficial epithelium, primary and secondary layers of lamina propria) and the **body** (third layer of lamina propria and thyroarytenoid muscle) of the vocal folds.

Cavities of the Larynx

If you look at the profile of the larynx in Figure 4-4, you will appreciate some of the relationships among the structures. The **aditus laryngis** or **aditus** is the entry to the larynx from the pharynx above. (Some

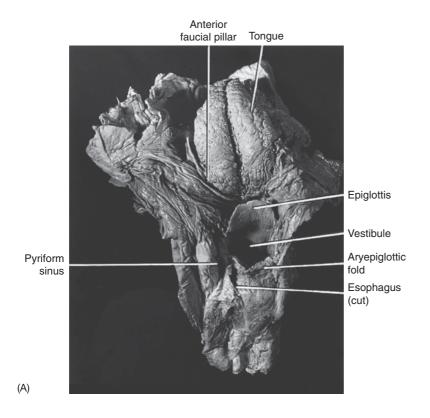

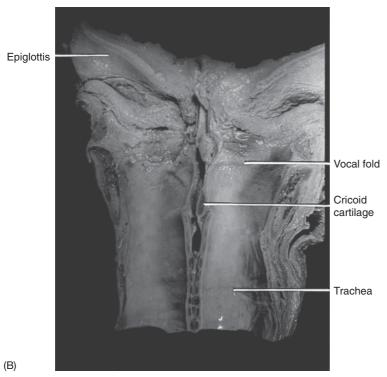

Figure 4-4. (A) Larynx, as seen from behind and above. (B) Larynx that has been cut sagittally with the sides reflected, revealing the two halves of the larynx. *(continues)*

Figure 4-4 continued.

(C) Drawing showing landmarks.

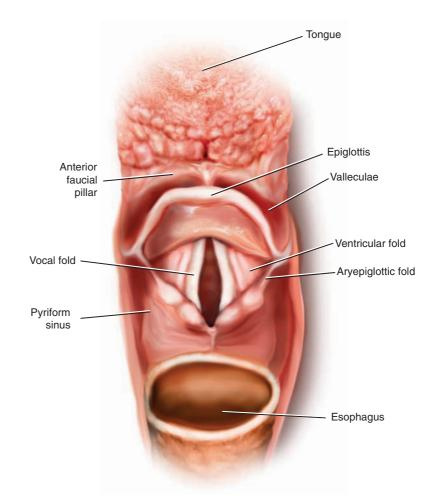

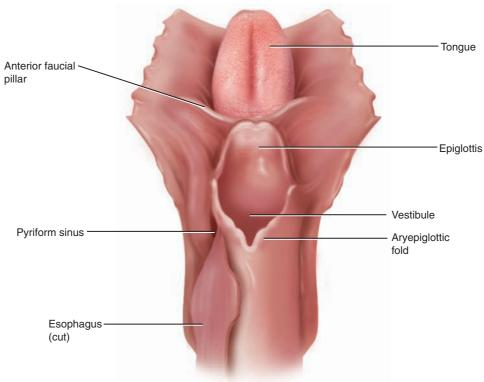

anatomists define the aditus as the first space of the larynx; others view it simply as the entryway to the first cavity—the vestibule—to be discussed.) You may think of the aditus as the door frame through which you would pass when entering a house. The anterior boundary of the "frame" of the aditus is the epiglottis, with the fold of membrane and muscle slung between the epiglottis and the arytenoids (the aryepiglottic **folds**) comprising the lateral margins of the aditus. In Figure 4-5A you can see two "bumps" under the aryepiglottic folds. These are caused by the cuneiform cartilages embedded within the folds. The second set of prominences posterior to the first two are from the corniculate cartilages on the arytenoids.

The first cavity of the larynx is the **vestibule**, or entryway. The vestibule is the space between the entryway or aditus and the ventricular (or vestibular) folds. The ventricular folds are also known as the false vocal folds, because they are not used for phonation except in rare (and clinically significant) cases. The vestibule is wide at the aditus but narrows at the ventricular folds. The lateral walls are comprised of the aryepiglottic folds, and the posterior walls are made up of the membrane covering the arytenoid cartilages, which project superiorly to the false folds. The false vocal folds are made up of a mucous membrane and a fibrous vestibular ligament, but not muscular tissue. The space between the false vocal folds is termed the **rima vestibuli**.

The middle space of the larynx lies between the margins of the false vocal folds and the true vocal folds below. This space is the laryngeal ventricle (or laryngeal sinus), and the anterior extension of aryepiglottic: ary(tenoid) epiglottis

rima vestibuli: L., "slit of the vestibule"

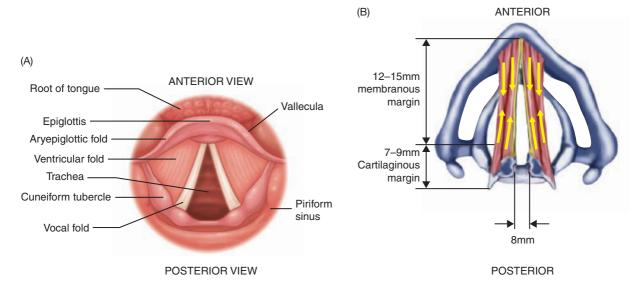

Figure 4-5. (A) Vocal folds as seen from above. Note that true vocal folds appear white upon examination as a result of the superficial layer of squamous epithelial tissue. Seen immediately superior to the true vocal folds are the ventricular or false folds. Note the corniculate and cuneiform tubercles. These prominences arise from the presence of the corniculate and cuneiform cartilages deep in the aryepiglottic folds. (B) Same view of vocal folds, but with the membranous lining and supportive muscle of larynx removed, to reveal only cartilages and the thyroarytenoid muscle (thyrovocalis and thyromuscularis). The membranous margin of the vocal folds is approximately 12-15 mm long in adults, while the cartilaginous margin is approximately 7-9 mm long. The space between the vocal folds (glottis) at rest is approximately 8 mm.

In apes the laryngeal saccules are so well developed that they contribute to the resonance of the voice!

this space is the **laryngeal saccule**. The saccule (or pouch) is endowed with more than 60 mucous glands that secrete lubricating mucus into the laryngeal cavity. These sacs are actually endowed with muscle to squeeze the mucus out for lubrication. The mucus also assists in elimianting errant food particles that enter the airway by encapsulating them, thereby enabling them to be eliminated through coughing.

The glottis is the space between the vocal folds, inferior to the ventricle and superior to the conus elasticus. This is the most important laryngeal space for speech, because it is defined by the *variable sphincter* that permits voicing. The length of the glottis at rest is approximately 20 mm in adults from the **anterior commissure** (anterior-most opening posterior to the angle of the thyroid cartilage) to the **posterior commissure** (between the arytenoid cartilages). The glottis area is variable, dependent upon the moment-by-moment configuration of the vocal folds. At rest the posterior glottis is approximately 8 mm wide, although that dimension will double during times of forced respiration.

The lateral margins of the glottis are the vocal folds and the arytenoid cartilage. The anterior three-fifths of the vocal margin is made up of the soft tissue of the vocal folds. (You will see this referred to as the **membranous glottis**, because some anatomists define the glottis as the entire vocal mechanism.) In adult males, the free margin of the vocal folds is approximately 15 mm in length, and in females it is approximately 12 mm. This free margin of the vocal folds is the vibrating element that provides voice. The posterior two-fifths of the vocal folds is comprised of the cartilage of the arytenoids. (This is often referred to



■ Vocal Fold Hydration

The vocal folds are extremely sensitive to the internal and external environment. Although cigarette smoke and other pollutants are known to cause irritation to the tissues of the vocal folds, the internal environment appears to have an impact as well.

When the vocal folds are subject to abuse, several problems may arise, among them contact ulcers and vocal nodules. Hydration therapy is a frequent prescription to counteract the problems of irritated tissue. Dry tissue does not heal as well as moist tissue, so the client will be told to increase the environmental humidity, drink fluids, or even take medications to promote water retention. This type of therapy makes more than medical sense. Verdolini, Titze, and Fennell (1994) found that the *effort* of phonation increased as individuals became dehydrated, and decreased when they were hydrated beyond normal levels. Indeed, the airflow required to produce the same phonation is greatly increased by a poorly lubricated larynx. In addition, the vocal folds vibrate much more periodically (they have greatly reduced perturbation, or cycle-by-cycle variation) when lubricated (Fukida et al., 1988). When the relative periodicity of the vocal folds decreases, the voice sounds hoarse, a perception that you will agree with if you think of the last time you had laryngitis.

as the **cartilaginous glottis**, because *glottis* is sometimes used to refer to the entire vocal mechanism.) This portion of the vocal folds is between 4 and 8 mm long, depending on gender and body size.

The conus elasticus begins at the margins of the true vocal folds and extends to the inferior border of the cricoid cartilage, widening from the vocal folds to the base of the cricoid.

In summary:

- The **vocal folds** are made up of five layers of tissue.
- Deep to the thin **epithelial layer** is the **lamina propria**, made up of two layers of elastin and one layer of collagen fibers. The thyroarytenoid muscle is the deepest of the layers.
- The **vocal ligament** is made of elastin. The **aditus** is the entryway of the larynx, marking the entry to the **vestibule**.
- The **ventricular** and **vocal folds** are separated by the laryngeal ventricle.
- The glottis is the variable space between the vocal folds.

Structure of the Larynx

Cricoid Cartilage

The unpaired cricoid cartilage can be viewed as an expanded tracheal cartilage (Figure 4-6). As the most inferior cartilage of the larynx, the cricoid cartilage is the approximate diameter of the trachea. It is higher in the back than in the front.

There are several important landmarks on the cricoid. The low, anterior cricoid arch provides clearance for the vocal folds that will pass over that point, while the posterior elevation, the superior surface of the **posterior quadrate lamina**, provides the point of articulation for the arytenoid cartilages. On the lateral surfaces of the cricoid are articular facets or "faces," marking the point of articulation for the inferior horns of the thyroid cartilage. This **cricothyroid joint** is a diarthrodial, pivoting joint that permits the rotation of the two articulating structures.

One more note on the cricoid. The figures and photographs are quite misleading concerning the size of laryngeal structures. For perspective, your cricoid cartilage would fit loosely upon your little finger, which is about the diameter of your trachea. The laryngeal structures are *small*.

Thyroid Cartilage

The unpaired thyroid cartilage is the largest of the laryngeal cartilages. As you can see in Figure 4-7, the thyroid cartilage has a prominent anterior surface made up of two plates called the thyroid laminae, joined at the midline at the **thyroid angle**. At the superior-most point of that angle you will see the **thyroid notch**, which you can palpate if you do the following. Place your finger under your chin and on your throat, and bring it downward to the point you might refer to as your adam's apple (more prominent in males than females, for a good reason).

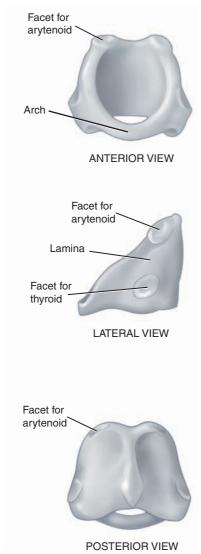

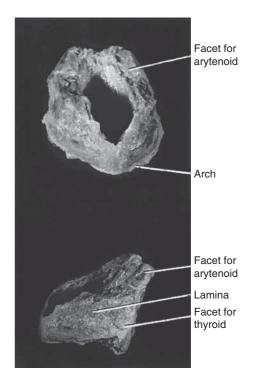

Figure 4-6. Cricoid cartilage and landmarks.

Source: Delmar/Cengage Learning

When you have found the top of that structure, you have identified the thyroid notch. Look at the drawing as you feel the indentation in your own thyroid. Now draw your finger down the midline a little until you feel the angle. If you put your index finger on the angle and your thumb and second finger on the sides, you will have digits on the angle and both laminae. Do take a moment to discover these regions on yourself, because they provide you with a reference that is near and dear to you. Incidentally, when you had your finger on the notch, you were as close as you could be to touching your vocal folds, because they attach to the thyroid cartilage just behind that point.

Drawing your attention back to Figure 4-7, on the lateral superficial aspect of the thyroid laminae you will see the **oblique line**. This marks the point of attachment for two muscles we will talk about shortly.

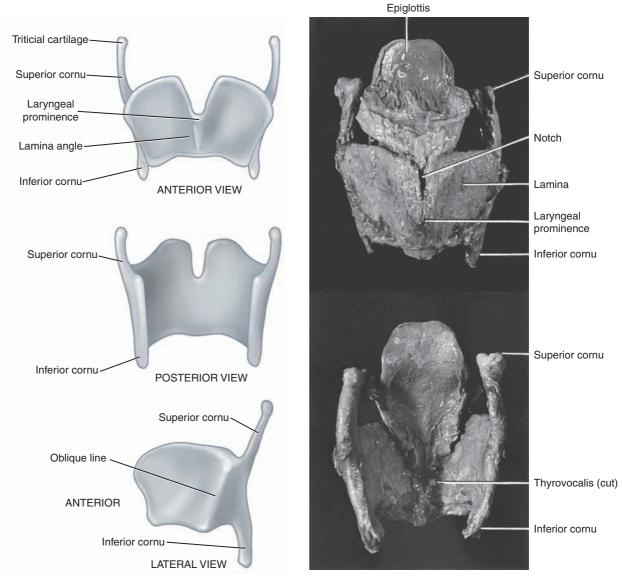

Figure 4-7. Thyroid cartilage and landmarks.

Source: Delmar/Cengage Learning

The posterior aspect of the thyroid is open and is characterized by two prominent sets of **cornu** or horns. The **inferior cornua** project downward to articulate with the cricoid cartilage, while the **superior cornua** project superiorly to articulate with the hyoid. In some individuals a small **triticeal cartilage** (*cartilago triticea*) may be found between the superior cornu of the thyroid cartilage and the hyoid bone.

Arytenoid and Corniculate Cartilages

The paired arytenoid cartilages are among the most important of the larynx. They reside on the superior posterolateral surface of the cricoid cartilage and provide the mechanical structure that permits onset

cornu: L., horn (as in cornucopia, the "horn of plenty")

triticeal: L., triticeus, wheat; "wheat-like"

and offset of voicing. The form of the arytenoid may be likened to a pyramid to aid in visualization (see Figure 4-8). Each cartilage has two processes and four surfaces.

The apex is the truncated superior portion of the pyramidal arytenoid cartilage, and on the superior surfaces of each arytenoid is a **corniculate cartilage**, projecting posteriorly to form the peak of the distorted pyramid. The inferior surface of the cartilage is termed the base, and its concave surface is the point of articulation with the convex arytenoid facet of the cricoid cartilage.

The names of the two processes of the arytenoid give a hint as to their function. The vocal processes project anteriorly toward the

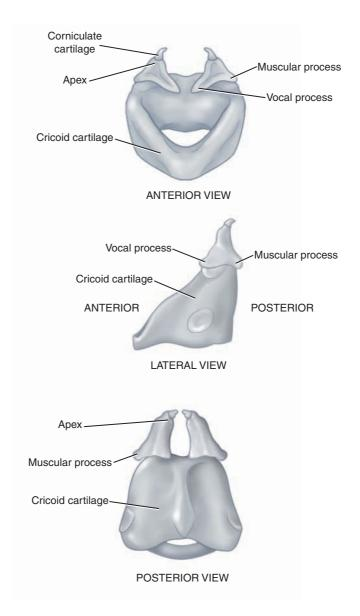

Figure 4-8. Arytenoid cartilages articulated with cricoid cartilage.

thyroid notch, and it is these processes to which the posterior portion of the vocal folds themselves will attach. The **muscular process** forms the lateral outcropping of the arytenoid pyramid and, as its name implies, is the point of attachment for muscles that adduct and abduct the vocal folds.

Epiglottis

The unpaired epiglottis is a leaflike structure that arises from the inner surface of the angle of the thyroid cartilage just below the notch, being attached there by the thyroepiglottic ligament. The sides of the epiglottis are joined with the arytenoid cartilages via the aryepiglottic folds, which are the product of the membranous lining being draped over muscle and connective tissue.

The epiglottis projects upward beyond the larynx and above the hyoid bone and is attached to the root of the tongue by means of the median **glosso-epiglottic fold** and the paired **lateral glosso-epiglottic ligaments**. This juncture produces the valleculae, a landmark which will become important in your study of swallowing and swallowing deficit. During swallowing food passes over the epiglottis and, from there, laterally to the **pyriform** (also piriform) sinuses, which are small fossae or indentations between the aryepiglottic folds medially and the mucous lining of the thyroid cartilage. Together, the pyriform sinuses and valleculae are called the **pharyngeal recesses** (see Figures 4-5).

The epiglottis is attached to the hyoid bone via the **hyoepiglottic ligament**. The surface of the epiglottis is covered with a mucous membrane lining, and beneath this lining on the posterior, concave surface may be found branches of the internal laryngeal nerve of the X **vagus** that conduct sensory information from the larynx.

Cuneiform Cartilages

The **cuneiform** cartilages are small cartilages embedded within the aryepiglottic folds. They are situated above and anterior to the corniculate cartilages and cause a small bulge on the surface of the membrane that looks white under illumination. These cartilages apparently provide support for the membranous laryngeal covering.

Hyoid Bone

Although not a bone of the larynx, the hyoid forms the union between the tongue and the laryngeal structure. This unpaired small bone articulates loosely with the superior cornu of the thyroid cartilage and has the distinction of being the only bone of the body that is not attached to another bone (see Figure 4-9).

As you can see from the view of the hyoid bone from above, this structure is U-shaped, being open in the posterior aspect. There are three major elements of the hyoid bone. The corpus or body of the hyoid is a prominent shieldlike structure forming the front of the bone, and is a structure you can palpate. If you place your finger on your

See Chapter 11 for a discussion of the X vagus nerve.

vagus: L., wandering

cuneiform: L., cuneus, wedge; "wedge-shaped"

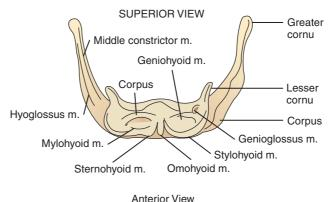

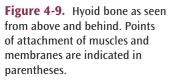

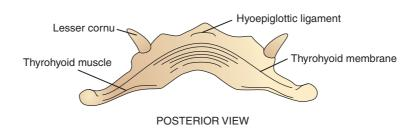

thyroid notch and push *lightly* back toward your vertebral column, you will feel the hard structure of the corpus near your fingernail. As you are doing this, take one more look at Figure 4-1 showing the structures together to become acquainted with the relationship of these structures.

The front of the corpus is convex, and the inner surface is concave. The corpus is the point of attachment for six muscles, no small feat for such a small structure.

The **greater cornu** arises on the lateral surface of the corpus, projecting posteriorly. At the junction of the corpus and greater cornu you can see the **lesser cornu**. Three additional muscles attach to these two structures.

Movement of the Cartilages

The cricothyroid and cricoarytenoid joints are the only functionally mobile points of the larynx, and both of these joints serve extremely important laryngeal functions.

The cricothyroid joint is the junction of the cricoid cartilage and the inferior cornu of the thyroid cartilage, as mentioned earlier. These are synovial (diarthrodial) joints that permit the cricoid and thyroid to rotate and glide relative to each other. As seen in Figure 4-10, rotation at the cricothyroid joint permits the thyroid cartilage to rock down in front, and the joint also permits the thyroid to glide forward and backward slightly, relative to the cricoid. This joint provides the major adjustment for change in vocal pitch.

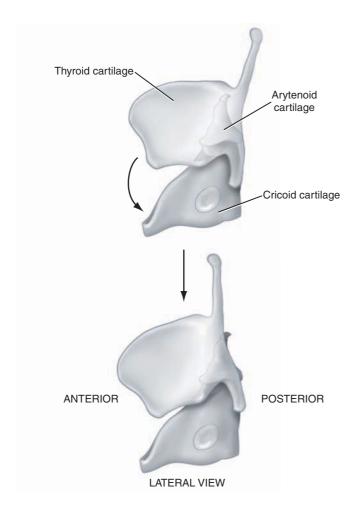

Figure 4-10. Movement of the cricoid and thyroid cartilages about the cricothyroid joint. When the cricoid and thyroid move toward each other in front, the arytenoid cartilage moves farther away from the thyroid cartilage, tensing the vocal folds.

The **cricoarytenoid joint** is the articulation formed between the cricoid and arytenoid cartilages. As you will recall, the base of the arytenoid cartilage is concave, mating with the smooth convex superior surface of the cricoid cartilage. These synovial joints permit rocking, gliding, and perhaps even minimal rotation. The arytenoid facet of the cricoid is a convex, oblong surface, and the axis of motion is around a line projecting back along the superior surface of the arytenoid and converging at a point above the arytenoid (see Figure 4-11). This rocking action brings the two vocal processes toward each other, permitting the vocal folds to **approximate** (make contact). The arytenoids are also capable of gliding on the long axis of the facet, facilitating changes in vocal fold length. The arytenoids may also rotate upon a vertical axis drawn through the apex of the arytenoid, but this motion appears to be limited to extremes of abduction (Fink & Demarest, 1978). The combination of these movements provides the mechanism for vocal fold approximation and abduction.

Your understanding of the movement of these cartilages in relation to one another will provide a valuable backdrop for understanding the laryngeal physiology presented in Chapter 5.

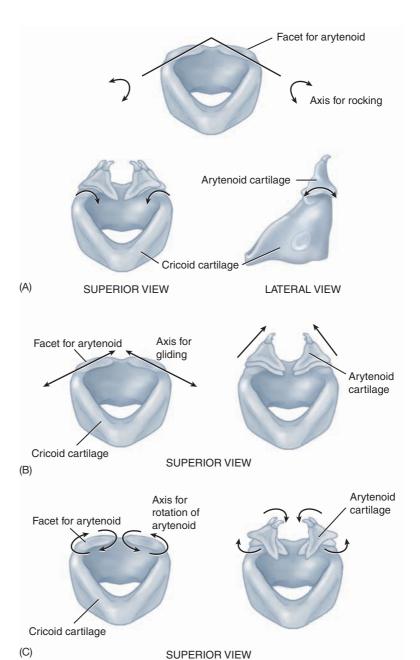



Figure 4-11. The articular facet for the arytenoid cartilage permits rocking, gliding, and rotation. (A) The shape of the articular facet for the arytenoid cartilage promotes inward rocking of the arytenoid cartilage and vocal folds, as shown by the arrows. (B) The long axis of the facet permits limited anterior-posterior gliding. (C) The arytenoids may also rotate as shown, although this does not appear to be a functional movement for adduction. (Based on data of Broad, 1973; Fink & Demarest, 1978; Netter, 1997; Zemlin, 1998.)

To summarize:

- The laryngeal cartilages have a number of important landmarks to which muscles are attached.
- The **cricoid** cartilage is shaped like a signet ring, higher in back.
- The arytenoid cartilages ride on the superior surface of the cricoid, with the cricoarytenoid joint permitting rotation, rocking, and gliding.
- The **muscular** and **vocal processes** provide attachment for the thyromuscularis and thyrovocalis muscles.

Palpation of the Larynx

To palpate the larynx, first identify the prominent thyroid notch or "adam's apple" (see Figure 4-7). Once you have found it, place your index finger on the notch itself, with your thumb and second finger on either side. Your thumb and second finger should feel a fairly flat surface, the thyroid lamina. Now bring your index finger straight down a little bit; you will feel the prominent thyroid angle. Bring your finger back up to the top of the notch; when your finger is on top of the notch, the hard region contacting your fingernail is the corpus of the hyoid bone. In some people this is very hard to differentiate from the thyroid.

Palpate lateral to the notch on the superior surface, and you will feel the superior cornu of the thyroid. With a little discomfort, you may feel the articulation of the hyoid and thyroid. If you draw your finger down the angle again, you can find the lower margin of the thyroid and feel the cricoid beneath. After carefully placing your thumb at the junction of the cricoid and thyroid, you can hum up and down the scale and feel the thyroid and cricoid moving closer together and farther apart as you do this. You will also feel the entire larynx elevate as you reach the upper end of your range. Finally, draw your finger to find the lower margin of the cricoid, marking the beginning of the trachea. Palpate the tracheal rings.

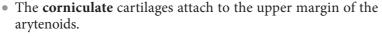

- The **thyroid** cartilage has two prominent laminae, superior and inferior horns, and a prominent thyroid notch.
- The **hyoid bone** attaches to the superior cornu of the thyroid, while the **cricoid** cartilage attaches to the inferior horn via the cricothyroid joint.
- The **epiglottis** attaches to the tongue and thyroid cartilage, dropping down to cover the larynx during swallowing.
- The **cuneiform** cartilages are embedded within the aryepiglottic folds.

LARYNGEAL MUSCULATURE

As summarized in Table 4-1, muscles of the larynx may be conveniently divided into those that have both origin and insertion on laryngeal cartilages (**intrinsic laryngeal muscles**) and those with one attachment on a laryngeal cartilage and the other attachment on a nonlaryngeal structure (**extrinsic laryngeal muscles**). The extrinsic muscles make major adjustments to the larynx, such as elevating or depressing it, while the intrinsic musculature makes fine adjustments to the vocal mechanism itself. Extrinsic muscles tend to work in concert with

Table 4-1. Muscles associated with laryngeal function. **INTRINSIC MUSCLES OF LARYNX Adductors** Lateral cricoarytenoid Transverse arytenoid Oblique arytenoid Abductor Posterior cricoarytenoid **Tensors** Thyrovocalis (medial thyroarytenoid) Cricothyroid, pars recta, and pars oblique Relaxers Thyromuscularis (lateral thyroarytenoid) **Auxiliary Musculature** Thyroepiglotticus* Superior thyroarytenoid **Thyroarytenoid** Aryepiglotticus **EXTRINSIC MUSCLES OF LARYNX (SUPRAHYOID AND INFRAHYOID MUSCLES) Hyoid and Laryngeal Elevators** Stylohyoid Mylohyoid Geniohyoid Genioglossus Hyoglossus Inferior pharyngeal constrictor Digastricus anterior and posterior **Hyoid and Laryngeal Depressors** Sternothyroid Sternohyoid Omohyoid Thyrohyoid

the articulatory motions of the tongue, and many are important in swallowing. Intrinsic muscles assume responsibility for opening, closing, tensing, and relaxing the vocal folds. We will begin with a discussion of the intrinsic muscles. The summary information of Appendix D may be helpful to your studies.

^{*}Note that the thyroepiglottic muscle is included here by virtue of its relevance to the swallowing function.

■ Referral in Voice Therapy

The phonatory mechanism is extremely sensitive, and vocal signs can be indicators for a broad range of problems. We must always refer an individual to a physician when we identify vocal dysfunction, even though we may be fairly certain that the problem is behavioral in nature. When a client comes to us with a hoarse voice, we may find out that the person is abusing his or her phonatory mechanism by spending too much time in loud, smoky settings that require raising the voice when speaking. What we don't know from this information is whether there is a vocal pathology, perhaps secondary to the same behavioral conditions, that is developing on the vocal folds. Although we suspect vocal nodules, the client could also be showing early signs of laryngeal cancer.

In a similar vein, a client who comes to us with a voice that is progressively weaker during the day, and for whom muscular effort of any sort is extremely difficult as the day wears on, will easily merit a referral, although it will be to a neurologist. Myasthenia gravis is a myoneural disease that results in a complex of speech disorders, including progressive weakening of phonation, progressive degeneration of articulatory function, and progressive hypernasality, all arising from the use of the speech mechanism over the course of a day or briefer time. The condition is quite treatable, but often the speech-language pathologist is the individual to first recognize the signs because the client sees it primarily as a speech problem.

Intrinsic Laryngeal Muscles

Adductors

- Lateral cricoarytenoid
- Transverse arytenoid
- Oblique arytenoid

Lateral Cricoarytenoid Muscle. This extremely important muscle is one of the more difficult laryngeal muscles to visualize. The lateral cricoarytenoid muscle attaches to the cricoid and the muscular process of the arytenoid, causing the muscular process to move forward and medially (see Figure 4-12). The origin of the lateral cricoarytenoid muscle is on the superior-lateral surface of the cricoid cartilage. The muscle courses up and back to insert into the muscular process of the arytenoid cartilage. As you can see from this figure, the course of the muscle dictates that the muscular process will be drawn forward, and the motion thus induced will rock the arytenoid inward and downward. This inward-and-downward rocking is the major adjustment associated with the adduction of the vocal folds. In addition, this movement may lengthen the vocal folds (Hirano, Kiyokawa, & Kurita, 1988).

Innervation of all intrinsic muscles of the larynx is by means of the X vagus nerve. The vagus is a large, wandering nerve with multiple responsibilities for sensation and motor function in the thorax, neck, and abdomen. The vagus arises from the nucleus ambiguus of the medulla

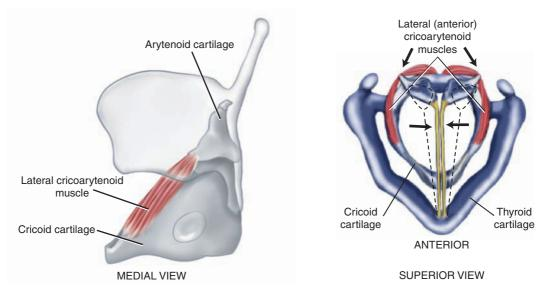

Figure 4-12. Course and effect of lateral cricoarytenoid muscle. The figure on the right shows that contraction of the lateral cricoarytenoid muscle pulls the muscular process forward, adducting the vocal folds (seen from above).

Muscle: Lateral cricoarytenoid Origin: Superior-lateral surface of the cricoid cartilage Up and back Course: Insertion: Muscular process of the arytenoid **Innervation:** X vagus, recurrent laryngeal nerve **Function:** Adducts vocal folds; increases medial compression

> laryngeal nerve (RLN) and the superior laryngeal nerve (SLN). The RLN is so named because of its course. The left RLN "re-courses" beneath the aorta, after which it ascends to innervate the larynx. The right RLN courses under the subclavian artery before ascending to the larynx. (This close association to the vascular supply may cause voice problems arising from vascular disease, because aneurysm or enlargement of the aorta or

subclavian artery may compress the left RLN and cause vocal dysfunction).

oblongata and divides into two major branches, the recurrent (inferior)

aneurysm: Gr., anyeurysma, widening

Transverse Arytenoid Muscle. The transverse arytenoid muscle may also be called the **transverse interarytenoid** muscle. This unpaired muscle is a band of fibers spanning the posterior surface of both the arytenoid cartilages. As you can see from Figure 4-13, it runs from the lateral margin of the posterior surface of one arytenoid to the corresponding surface of the other arytenoid. Its function is to pull the two arytenoids closer together and, by association, to approximate the vocal folds. It provides additional support for tight occlusion or closing of the vocal folds and is an important element of medial compression. **Medial compression** refers

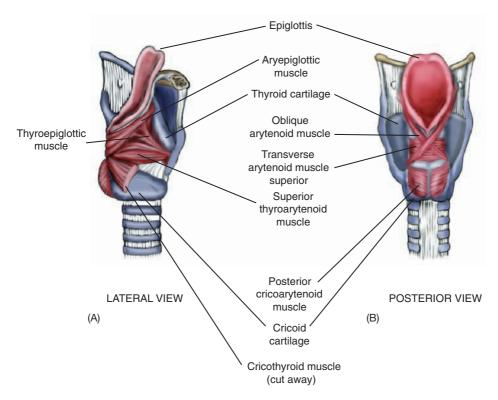

Figure 4-13. (A) Schematic illustrating relationship among posterior cricoarytenoid, superior thyroarytenoid, and aryepiglottic muscles. (B) Schematic of posterior cricoarytenoid muscle and transverse and oblique arytenoid muscles. Contraction of the transverse and oblique arytenoid muscles will pull the arytenoids closer together, thereby supporting adduction. Contraction of the posterior cricoarytenoid muscle pulls the muscular process back, abducting the vocal folds.

Muscle: Transverse arytenoid

Origin: Lateral margin of posterior arytenoid

Course: Laterally

Insertion: Lateral margin of posterior surface, opposite arytenoid

Innervation: X vagus, recurrent laryngeal nerve

Function: Adducts vocal folds

to the degree of force that may be applied by the vocal folds at their point of contact. Increased medial compression is a function of increased force of adduction, and this is a vital element in vocal intensity change, as you shall see. Motor innervation of the transverse arytenoid muscles is by means of the inferior branch of the RLN arising from the X vagus.

Oblique Arytenoid Muscles. The **oblique arytenoid muscles** are also known as the **oblique interarytenoid muscles**. The oblique arytenoid muscles are immediately superficial to the transverse arytenoid muscles and perform a similar function. The paired oblique arytenoid muscles

Muscle: Oblique arytenoid

Origin: Posterior base of the muscular processes

Course: Obliquely up

Insertion: Apex of the opposite arytenoid Innervation: X vagus, recurrent laryngeal nerve

Function: Pulls the apex medially

take their origins at the posterior base of the muscular processes to course obliquely up to the apex of the opposite arytenoid. This course results in a characteristic "X" arrangement of the muscles, as well as in the ability of these muscles to pull the apex medially. This action promotes adduction, enforces medial compression, and rocks the arytenoid (and vocal folds) down and in. Working in concert with the aryepiglottic muscle, the oblique arytenoid muscle aids in pulling the epiglottis to cover the opening to the larynx as it also serves tight adduction. Innervation of the oblique arytenoid muscles is the same as that for the transverse arytenoid muscles.

Abductor

Posterior cricoarytenoid muscle

Posterior Cricoarytenoid Muscle. The posterior cricoarytenoid muscle is the sole abductor of the vocal folds. It is a small but prominent muscle of the posterior larynx. As you can see from Figure 4-13, the posterior cricoarytenoid muscle originates on the posterior cricoid lamina. Fibers project up and out to insert into the posterior aspect of the muscular process of the arytenoid cartilage. By virtue of their attachments to the muscular processes, the posterior cricoarytenoid muscles are direct antagonists to the lateral cricoarytenoids (see Figure 4-14).

Contraction of this muscle pulls the muscular process posteriorly, rocking the arytenoid cartilage out on its axis and abducting the

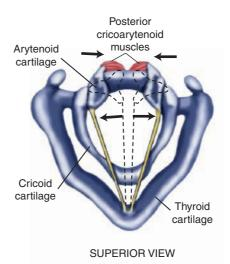

Figure 4-14. Superior view of action of the posterior cricoarytenoid muscle.

Muscle: Posterior cricoarytenoid
Origin: Posterior cricoid lamina
Course: Superiorly

Insertion: Posterior aspect of the arytenoid **Innervation:** X vagus, recurrent laryngeal nerve

Function: Rocks arytenoid cartilage laterally; abducts vocal folds

vocal folds. This muscle is quite active during physical exertion, broadly abducting the vocal folds to permit greater air movement into and out of the lungs. The posterior cricoarytenoid is innervated by the RLN, a branch of the X vagus.

Glottal Tensors

- Cricothyroid muscle
- Thyrovocalis muscle

Cricothyroid Muscle. The primary tensor of the vocal folds achieves its function by rocking the thyroid cartilage forward relative to the cricoid cartilage. The **cricothyroid muscle** is composed of two heads, the pars recta and pars oblique, as seen in Figure 4-15.

The **pars recta** is the medial-most component of the cricothyroid muscle, originating on the anterior surface of the cricoid cartilage immediately beneath the arch. The pars recta courses up and out to insert into the lower surface of the thyroid lamina. The **pars oblique** arises from the cricoid cartilage lateral to the pars recta, coursing obliquely up to insert into the point of juncture between the thyroid laminae and inferior horns.

pars recta: L., part + straight

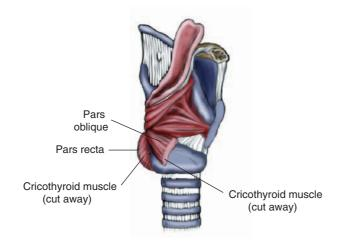

Figure 4-15. Cricothyroid muscle, pars recta, and pars oblique.



Vocal Hyperfunction

We have emphasized the notion that the larynx is a small structure, but we should add that even small muscles are capable of being misused. Vocal hyperfunction refers to using excessive adductory force, often resulting in laryngitis, which is inflammation of the vocal folds. Excessively forceful contraction of the lateral cricoarytenoid and arytenoid muscles is undoubtedly the primary contributor to this problem, although it is also likely that laryngeal tension arising from the contraction of the thyroarytenoid (thyromuscularis and thyrovocalis) and cricothyroid (with support from the posterior cricoarytenoid) are contributors to this extraordinary force. In case you did not notice, that list included virtually all of the significant intrinsic laryngeal musculature, which should emphasize the notion that vocal hyperfunction is the result of general laryngeal tension. Vocal hyperfunction can result in laryngitis, vocal nodules, contact ulcers, vocal polyps, and vocal fatigue, and is usually behavioral in etiology.

Treatment typically requires a significant behavioral change in the client, but this is not without a cost. The voice is an extremely personal entity and is very tightly woven in to an individual's self-concept. Approaching a client to change his or her voice is a delicate and challenging task for a clinician.

The angle of incidence of these two segments speaks of their relative functions. Although both tense the vocal folds, individually these muscles have differing effects on the motion of the thyroid. Let us look at both of them.

By virtue of its more directly superior course, contraction of the pars recta rocks the thyroid cartilage downward, which rotates upon the cricothyroid joint. Due to the flexibility of the loosely joined tracheal cartilages below, the cricoid will also rise to meet the thyroid. This is a good time to remind you that the points of attachment of the vocal folds are the inner margin of the thyroid cartilage and the arytenoid cartilages and that the arytenoid cartilages are attached to the posterior cricoid

Muscle: Cricothyroid Origin: Pars recta: anterior surface of the cricoid cartilage beneath the arch Pars oblique: cricoid cartilage lateral to the pars recta Pars recta: up and out Course: Pars oblique: obliquely up Pars recta: lower surface of the thyroid lamina Insertion: Pars oblique: thyroid cartilage between laminae and inferior horns **Innervation:** External branch of superior laryngeal nerve of X vagus **Function:** Depresses thyroid relative to cricoid; tenses vocal folds

cartilage. The effect of rocking the thyroid cartilage forward is that the vocal folds, slung between the posterior cricoid and anterior thyroid, are stretched. That is, rocking the thyroid and cricoid closer together in front makes the posterior cricoid more distant from the thyroid.

The cricothyroid joint also permits the thyroid to slide forward and backward. The forward sliding motion is a function of the pars oblique, and the result is to tense the vocal folds as well. Together, the pars recta and oblique are responsible for the major laryngeal adjustment associated with pitch change. The cricothyroid is innervated by the external branch of the SLN of the X vagus. This branch courses lateral to the inferior pharyngeal constrictor to terminate on the cricothyroid muscle.

Thyrovocalis Muscle. The **thyrovocalis muscle** is actually the medial muscle of the vocal folds. Many anatomists define a singular muscle coursing from the posterior surface of the thyroid cartilage to the arytenoid cartilages, labeling it as the thyroarytenoid. There is ample *functional* evidence to support the differentiation of the thyroarytenoid into two separate muscles, the thyromuscularis and the thyrovocalis, although its anatomical support is questionable. Although the thyromuscularis is discussed as a glottal relaxer, contraction of the thyrovocalis distinctly tenses the vocal folds, especially when contracted in concert with the cricothyroid muscle.

The thyrovocalis (abbreviated as vocalis) originates from the inner surface of the thyroid cartilage near the thyroid notch. The muscle courses back to insert into the lateral surface of the arytenoid vocal process. Contraction of this muscle draws the thyroid and cricoid cartilages farther apart in front, making this muscle a functional antagonist of the cricothyroid muscle (which draws the anterior cricoid and anterior thyroid closer together). This antagonistic function has earned the thyrovocalis the classification as a glottal tensor, because contraction of the thyrovocalis (balanced by contraction of the cricothyroid muscle) tenses the vocal folds. The thyrovocalis is innervated by the RLN, a branch of the X vagus.

Relaxers

Thyromuscularis

Thyromuscularis Muscle. The paired **thyromuscularis muscles** (or simply, muscularis) are considered to be the muscle masses immediately lateral to each thyrovocalis, and which, with the thyrovocalis, make up

Muscle: Thyrovocalis (medial thyroarytenoid)

Origin: Inner surface, thyroid cartilage near notch

Course: Back

Insertion: Lateral surface of the arytenoid vocal process

Innervation: Recurrent larvngeal nerve, X vagus

Function: Tenses vocal folds

the thyroarytenoid muscle. The **thyromuscularis** or **external** (lateral) thyroarytenoid originates on the inner surface of the thyroid cartilage, near the notch and lateral to the origin of the thyrovocalis. It runs back to insert into the arytenoid cartilage at the muscular process and base.

Although there are questions about whether this muscle is truly differentiated from the vocalis, functional differences are clearly seen. As you can see from Figure 4-16, the forces exerted on the arytenoid from pulling differentially on the vocal or muscular process would produce markedly different effects. Contraction of the thyromuscularis has essentially the same effect on the vocal folds as that of the lateral cricoarytenoid. The vocal folds adduct and lengthen (Hirano, Kiyokawa, & Kurita, 1988).

Contraction of the medial fibers of the thyromuscularis may relax the vocal folds as well. By virtue of their attachment on the anterior surface of the arytenoid, these fibers pull the arytenoids toward the thyroid cartilage without influencing medial rocking. Thus, the thyromuscularis muscle is classically considered to be a laryngeal relaxer. The thyromuscularis is innervated by the RLN.

Auxiliary Musculature

- Thyroepiglottic (thyroepiglotticus) muscle
- Superior thyroarytenoid muscle
- Aryepiglottic muscle

Thyroarytenoid, Thyroepiglotticus, and Aryepiglotticus. As discussed previously, the thyroarytenoid muscle (see Figure 4-16), which consists of the thyrovocalis and thyromuscularis muscles, arises from the lower thyroid angle. The thyroarytenoid courses back to insert into the anterolateral surface of the arytenoid cartilages. The medial fibers of the thyroarytenoid constitute the thyrovocalis muscle, while the superior fibers are continuous with the thyroepiglotticus superiorly. The superior thyroarytenoid is inconsistently present, arising from the inner angle of the thyroid cartilage and coursing to the muscular process

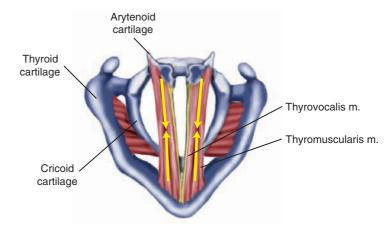

Figure 4-16. The thyromuscularis muscle is the lateral muscular component of the vocal folds; the thyrovocalis is the medial-most muscle of the vocal folds. Together they are often referred to as the thyroarytenoid muscle.

Source: Delmar/Cengage Learning

Muscle: Thyromuscularis (lateral thyroarytenoid)

Origin: Inner surface of thyroid cartilage near the notch

Course: Back

Insertion: Base and muscular process of arytenoid cartilage

Innervation: Recurrent laryngeal nerve, X vagus

Function: Relaxes vocal folds

Muscle: Superior thyroarytenoid

Origin: Inner angle of thyroid cartilage

Course: Back

Insertion: Muscular process of arytenoid **Innervation:** Recurrent laryngeal nerve, X vagus

Function: Perhaps relaxes vocal fold

Muscle: Thyroepiglottic muscle

Origin: Inner surface of thyroid at angle

Course: Back and up
Insertion: Lateral epiglottis

Innervation: Recurrent laryngeal nerve, X vagus

Function: Dilates airway

Muscle: Aryepiglottic muscle

Origin: Continuation of oblique arytenoid muscle from arytenoid apex

Course: Back and up as muscular component of aryepiglottic fold

Insertion: Lateral epiglottis

Innervation: Recurrent laryngeal nerve, X vagus

Function: Constricts laryngeal opening

of the arytenoid. The aryepiglottic muscle (see Figure 4-17) arises from the superior aspect of the oblique arytenoid muscle (i.e., the arytenoid apex) and continues as the muscular component of the aryepiglottic fold as it courses to insert into the lateral epiglottis. The thyroepiglotticus dilates the laryngeal opening, while the aryepiglotticus assists in protecting the airway during swallowing by deflecting the epiglottic cartilage over the laryngeal aditus (Gray et al., 1995). It is assumed that the superior thyroarytenoid serves as a relaxer of the vocal folds, like the thyromuscularis, although this has not been demonstrated.

Figure 4-17.

of abduction.

the cricothyroid

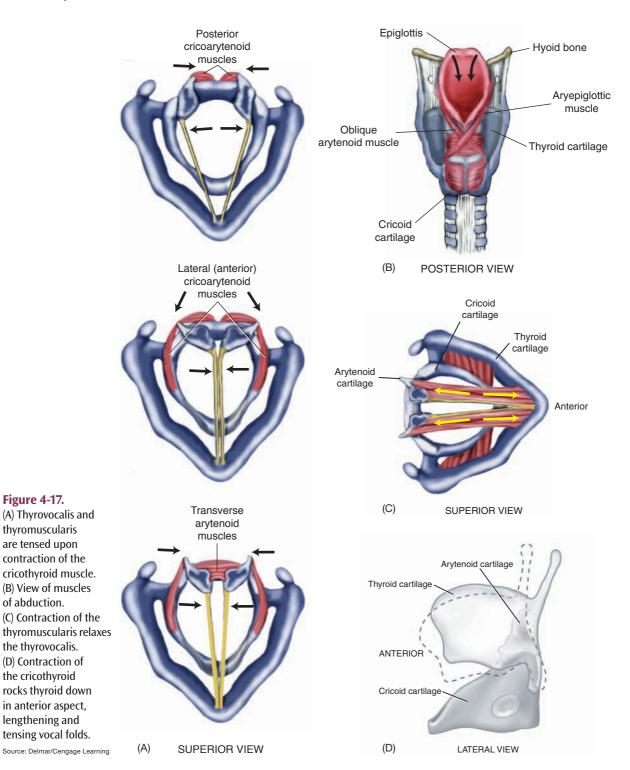

Summary of Intrinsic Muscle Activity

Figure 4-17 will help us proceed with this discussion. Intrinsic muscles of the larynx include the thyrovocalis, thyromuscularis, cricothyroid, lateral and posterior cricoarytenoid, transverse arytenoid and oblique arytenoid, superior thyroarytenoid muscles, thyroepiglotticus, and aryepiglotticus.

"Ain't Misbehavin'"

The range of phonatory misbehavior is broad and deep. The larynx is an exquisite structure made up of delicate tissues designed for use as a protective mechanism. When we use it as a phonatory source, we capitalize on its flexibility. When we overuse the mechanism, we can get into trouble. Here are a few of the problems that can occur from laryngeal misuse.

Vocal nodules arise from excessively loud phonation or excessively forceful adduction. The addition of toxins into your laryngeal environment can cause trouble as well. Alcohol consumption can irritate the vocal folds, as can cigarette and cigar smoke (primary or secondary smoke). Likewise, excessive dry air can irritate the vocal folds, leading to laryngitis. A diet that causes esophageal reflux can cause laryngeal irritation. Gastro esophageal reflux is strongly related to the development of ulcers on the posterior aspect of the vocal folds.

The thyrovocalis and thyromuscularis muscles make up the muscular portion of the vocal folds. The cricothyroid pulls the anterior cricoid and anterior thyroid closer together, thereby stretching the vocal folds. The lateral cricoarytenoid adducts the vocal folds by rocking the arytenoids medially, while the posterior cricoarytenoid muscle abducts the vocal folds. The oblique and transverse arytenoid muscles pull the arytenoids closer together, assisting adduction. The superior thyroarytenoid muscle is variously present, serving to relax the vocal folds. The thyroepiglotticus has no apparent function in speech but is active during the pharyngeal stage of the swallow, as discussed in Chapter 8.

Movement of the vocal folds into and out of approximation (adduction and abduction, respectively) is achieved by the coordinated effort of many of the intrinsic muscles of the larynx. The lateral cricoarytenoid muscle is responsible for rocking the arytenoid cartilage on its axis, causing the vocal folds to tip in and slightly down. This action is directly opposed by the contraction of the posterior cricoarytenoid muscle, which rocks the arytenoid (and vocal folds) out on that same axis. Contraction of the transverse arytenoid muscle draws the posterior surfaces of the two arytenoids closer together, but the transverse arytenoid is most effective as an adductor if the lateral cricoarytenoid muscle is contracted as well. Contraction of the oblique arytenoid helps the vocal folds dip downward as they are adducted.

The thyroepiglotticus and aryepiglotticus are antagonists in that the thyroepiglotticus increases the size of the laryngeal opening while the aryepiglotticus narrows it. These two functions are probably not components of communication but rather assist in deep respiratory effort (thyroepiglotticus) and the protection of the airway (aryepiglotticus).

The fact that the vocal folds rock in and down is not trivial. The force vector associated with this movement improves the ability of the vocal folds to impede outward flow of air, because more force is directed in an inferior direction, this way, than if the arytenoid rotated on a vertical axis.

The muscles of abduction and adduction work in concert to complete their task in one more way. Although you know that the vocal folds must be adducted and abducted, you should start becoming

aware that a full range of laryngeal adjustments is possible, from completely abducted to tightly adducted. We use this full range during phonation, and the bulk of the voice complaints on the caseload of a public school clinician will arise from inadequate control of this musculature (vocal nodules secondary to laryngeal hyperfunction).

Recalling the physical parameters that can be altered to change pitch will help you realize that either mass or tension is a likely candidate. Increasing the tension on the vocal folds will stretch them and thereby reduce the mass per unit length. Stretching the vocal folds does not decrease the mass of the muscle, but does decrease it relative to overall length. Both increased tension and reduced mass per unit length will increase the frequency of vibration of the vocal folds, while relaxing the vocal folds will cause the frequency to drop.

Note that when the cricothyroid is contracted, the thyrovocalis will be stretched. If you also contract the thyrovocalis, the vocal folds will become tenser and the pitch will increase.

Laryngeal Elevators and Depressors

The **extrinsic musculature** consists of muscles with one attachment to a larvngeal cartilage. These muscles include the sternothyroid, thyrohyoid, and thyropharyngeus muscles. A number of muscles attached to the hyoid also move the larynx, and these are described as **infrahyoid muscles**, which run from the hyoid to a structure below, and **suprahyoid muscles**, which attach to a structure above the hyoid. Infrahyoid muscles consist of the sternohyoid and omohyoid muscles, while the suprahyoid muscles consist of the digastricus, stylohyoid, mylohyoid, geniohyoid, genioglossus, and hyoglossus muscles. They are often called the *strap muscles*.

A more functional categorization is based on function relative to the larynx. Muscles that elevate the hyoid and larynx are termed laryngeal elevators (digastricus, stylohyoid, mylohyoid, geniohyoid, genioglossus, hyoglossus, and thyropharyngeus muscles) and those that depress the larynx and hyoid are termed laryngeal depressors (sternohyoid, omohyoid, thyrohyoid, and sternothyroid muscles).

Hyoid and Laryngeal Elevators

- Digastricus anterior and posterior
- Stylohyoid muscle
- Mylohyoid muscle
- Geniohyoid muscle
- Genioglossus muscle
- Hyoglossus muscle
- Thyropharyngeus muscle

Digastricus. As seen in Figure 4-18, the **digastricus muscle** is actually composed of two separate bellies. The anterior and posterior bellies of the digastricus muscle converge at the hyoid bone, and their paired

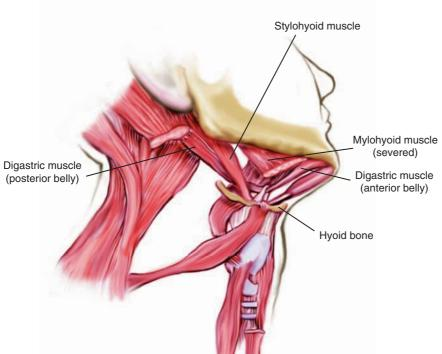

Figure 4-18. Schematic of digastricus, stylohyoid, and mylohyoid muscles.

contraction elevates the hyoid. The **digastricus anterior** originates on the inner surface of the mandible at the digastricus fossa, near the point of fusion of the two halves of the mandible, the symphysis. The muscle courses medially and down to the level of the hyoid, where it joins with the posterior digastricus by means of an intermediate tendon. The posterior digastricus originates on the mastoid process of the temporal bone, behind and beneath the ear. The intermediate tendon passes through and separates the fibers of another muscle, the stylohyoid, as it inserts into the hyoid at the juncture of the hyoid corpus and greater cornu.

The structure and attachment of the digastricus bellies define their function. Contraction of the anterior component results in the hyoid being drawn up and forward, whereas contraction of the posterior belly causes the hyoid to be drawn up and back. Simultaneous contraction results in hyoid elevation without anterior or posterior migration. You will see a great deal of activity in the digastricus during swallowing.

At this point, it is wise to mention that the muscles attached to the mandible, such as the digastricus, may also be depressors of the mandible. That is, the digastricus anterior could help to pull the mandible down if the musculature below the hyoid were to fix it in place. You will want to retain this notion for our discussion of the role of hyoid musculature in oral motor development and control. The anterior belly is innervated by the mandibular branch of the V trigeminal nerve via the mylohyoid branch of the inferior alveolar nerve. This branch courses along the inner surface of the mandible Muscle: Digastricus, anterior and posterior

Origin: Anterior: inner surface of the mandible, near symphysis

Posterior: mastoid process of temporal bone

Course: Medial and down

Insertion: Hyoid, by means of intermediate tendon

Innervation: Anterior: V trigeminal nerve, mandibular branch, via the

> mylohyoid branch of the inferior alveolar nerve Posterior: VII facial nerve, digastric branch

Function: Anterior belly: draws hyoid up and forward

Posterior belly: draws hyoid up and back

Together: elevate hyoid

Muscle: Stylohyoid muscle

Origin: Styloid process of temporal bone

Course: down and anteriorly Insertion: Corpus of hyoid

Innervation: VII Facial

Function: move hyoid posteriorly

in the mylohyoid groove and exits to innervate the mylohyoid (to be discussed) and the anterior digastricus. The posterior belly is supplied by the digastric branch of the VII facial nerve.

Stylohyoid Muscle. The **stylohyoid muscle** originates on the prominent styloid process of the temporal bone, a point medial to the mastoid process (see Figure 4-18). The course of this muscle is medially down, such that it crosses the path of the posterior digastricus (which actually passes through the stylohyoid) and inserts into the corpus of hyoid.

Contraction of the stylohyoid elevates and retracts the hyoid bone. The stylohyoid and posterior digastricus are closely allied in development, function, and innervation. Both the stylohyoid and posterior belly of the digastricus are innervated by the motor branch of the VII facial nerve.

Mylohyoid Muscle. As with the digastricus anterior, the **mylohyoid** muscle originates on the underside of the mandible and courses to the corpus hyoid. Unlike the digastricus, the mylohyoid is fanlike, originating along the lateral aspects of the inner mandible on a prominence known as the mylohyoid line. The anterior fibers converge at the median fibrous raphe (ridge), a structure that runs from the **symphysis mente** (the juncture of the fused paired bones

of the mandible) to the hyoid. The posterior fibers course directly to the hyoid. Taken together, the fibers of the mylohyoid form the floor of the oral cavity. The relationship between the digastricus and the mylohyoid muscles may be seen in Figure 4-19. As may be derived from the examination of its fiber course, the mylohyoid elevates the hyoid and projects it forward, or alternately depresses the mandible, in much the manner of the digastricus anterior. Unlike the digastricus, the mylohyoid muscle is responsible for the elevation of the floor of the mouth during the first stage of deglutition.

The mylohyoid is allied with the anterior belly of the digastricus, through proximity, development, and innervation. As with the anterior digastricus, the mylohyoid is innervated by the alveolar nerve, arising from the V trigeminal nerve, mandibular branch. As stated for the digastricus anterior, this nerve courses within the mylohyoid groove of the inner surface of the mandible, branches, and innervates the mylohyoid.

Geniohyoid Muscle. The **geniohyoid muscle** is superior to the mylohyoid, originating at the **mental spines** projecting in a course parallel to the anterior belly of the digastricus from the inner mandibular surface (see Figure 4-19). Fibers of this narrow muscle course back and down to insert into the hyoid bone at the corpus. When contracted, the

mental spines: Spinous processes on the inner surface of the anterior mandible; these prominences provide a means for muscles to attach to bone.

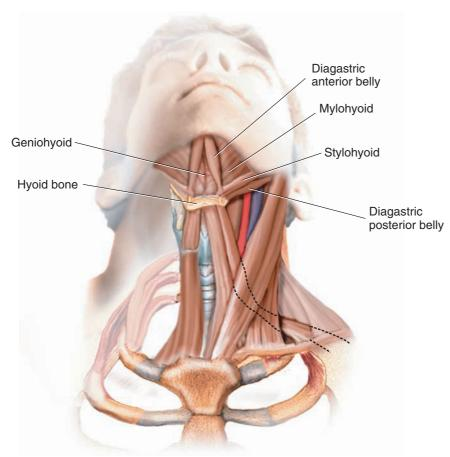

Figure 4-19. Schematic of the relationship among geniohyoid, mylohyoid, digastricus, and stylohyoid muscles.

Source: Delmar/Cengage Learning

Muscle: Mylohyoid

Mylohyoid line, inner surface of mandible Origin: Fanlike to median fibrous raphe and hyoid Course:

Insertion: Corpus of hyoid

Innervation: Alveolar nerve, V trigeminal, mandibular branch

Function: Elevates hyoid or depresses mandible

hypoglossal: L., glossa, tongue; under + tongue

geniohyoid elevates the hyoid and draws it forward. It may also depress the mandible if the hyoid is fixed. The geniohyoid is innervated by the XII **hypoglossal** nerve and C1 spinal curve. Although most of the hypoglossal originates in the hypoglossal nucleus of the medulla oblongata of the brainstem, those fibers innervating the geniohyoid arise from the first cervical spinal nerve.

Hyoglossus Muscle. The **hyoglossus** and genioglossus provide another example of the interrelatedness of musculature. These muscles are also lingual (tongue) depressors (see Figure 6-38), because they have attachments on both of these structures. Speech-language pathologists concerned with oral motor control are painfully aware of these relationships, and studying them will benefit you as well. The **hyoglossus** is a laterally placed muscle. It arises from the entire superior surface of the greater cornu of the hyoid and courses up to insert into the side of the tongue. The point of insertion in the tongue is near that of the styloglossus, a muscle we will discuss in Chapter 6.

hyoglossus: L., hyo, hyoid + glossus, tongue

> Muscle: Geniohyoid

Origin: Mental spines, inner surface of mandible

Course: Back and down Insertion: Corpus, hyoid bone

Innervation: XII hypoglossal nerve and C1 spinal nerve **Function:** Elevates hyoid bone; depresses mandible

Muscle: Hyoglossus

Origin: Hyoid bone, greater cornu, and corpus

Course: Down

Insertion: Sides of tongue

Innervation: Motor branch of the XII hypoglossal **Function:** Elevates hyoid; depresses tongue

The muscle has a quadrilateral appearance and is a lingual depressor or hyoid elevator. The hyoglossus muscle is innervated by the motor branch of the XII hypoglossal.

Genioglossus Muscle. Although the genioglossus muscle is more appropriately considered a muscle of the tongue (see Figure 6-38), it definitely is a hyoid elevator. The genioglossus originates on the inner surface of the mandible at the symphysis and courses up, back, and down to insert into the tongue and anterior surface of the hyoid corpus. We will discuss the lingual function of this muscle in Chapter 6, but the attachment at the hyoid guarantees that this muscle will elevate the hyoid. The genioglossus muscle is innervated by the motor branch of the XII hypoglossal.

Thyropharyngeus Muscle of the Inferior Constrictor. The thyropharyngeus and cricopharyngeus muscles constitute the inferior pharyngeal **constrictor**, to be discussed in detail later. The cricopharyngeus is the sphincter muscle at the orifice of the esophagus. (Note that MU and Sanders [2008] offer evidence that the sphincter function in humans may arise from a newly discovered muscle, the cricothyropharyngeus.) The thyropharyngeus is involved in propelling food through the pharynx. Its attachment to the cricoid and thyroid provides an opportunity for laryngeal elevation (see Figure 6-43).

The thyropharyngeus arises from the thyroid lamina and inferior cornu, coursing up medially to insert into the posterior pharyngeal raphe. Contraction of this muscle promotes elevation of the larynx while See the Clinical Note in Chapter 2 for a discussion of trunk stability and upper body mobility.

Muscle: Genioglossus

Origin: Inner surface of mandible at symphysis

Course: Up, back, and down

Insertion: Tongue and corpus hyoid Innervation: Motor branch of XII hypoglossal

Function: Elevates hyoid

Muscle: Thyropharyngeus of inferior pharyngeal constrictor

Origin: Thyroid lamina and inferior cornu

Course: Up, medially

Insertion: Posterior pharyngeal raphe

X vagus, recurrent laryngeal nerve (external laryngeal **Innervation:**

branch); X vagus, superior laryngeal nerve (pharyngeal

branch)

Function: Constricts pharynx and elevates larynx

constricting the pharynx. The inferior constrictors are innervated by branches from the X vagi, and by the RLN off the vagi.

Hyoid and Laryngeal Depressors

- Sternohyoid muscle
- Omohyoid muscle
- Sternothyroid muscle
- Thyrohyoid muscle

Laryngeal depressors depress and stabilize the larynx via attachment to the hyoid, but also stabilize the tongue by serving as antagonists to the laryngeal elevators. The interconnectedness of the laryngeal and tongue musculature may at first be daunting, but take heart. Mastery of the components will greatly enhance your clinical competency because oral motor control has its foundation in these interactions. We will discuss this in detail in Chapter 5.

Sternohyoid Muscle. As the name implies, the **sternohyoid** runs from sternum to the hyoid. It originates from the posterior-superior region of the manubrium sterni as well as from the medial end of the clavicle. It courses superiorly to insert into the inferior margin of the hyoid corpus.

Contraction of the sternohyoid depresses the hyoid or, if suprahyoid muscles are in contraction, fixes the hyoid and larynx. The lowering function is clearly evident following the pharyngeal stage in swallowing. The sternohyoid is innervated by the ansa cervicalis (ansa = loop; i.e., cervical loop), arising from C1 through C3 spinal nerves.

Omohyoid Muscle. As you can see in Figure 4-20, the **omohyoid** is a muscle with two bellies. The superior belly terminates on the side of the hyoid corpus, while the inferior belly has its origin on the upper border of the scapula. The bellies are joined at an intermediate tendon. As you can see from this figure, the omohyoid passes deep to the sternocleidomastoid, which, along with the deep cervical fascia, restrains the omohyoid muscle to give it its characteristic "dogleg" angle. When contracted, the omohyoid depresses the hyoid bone and larynx. The superior belly is innervated by the superior ramus of the

Muscle: Sternohyoid

Origin: Manubrium sterni and clavicle

Course: Up

Insertion: Inferior margin of hyoid corpus

Innervation: Ansa cervicalis from spinal C1 through C3

Depresses hyoid **Function:**

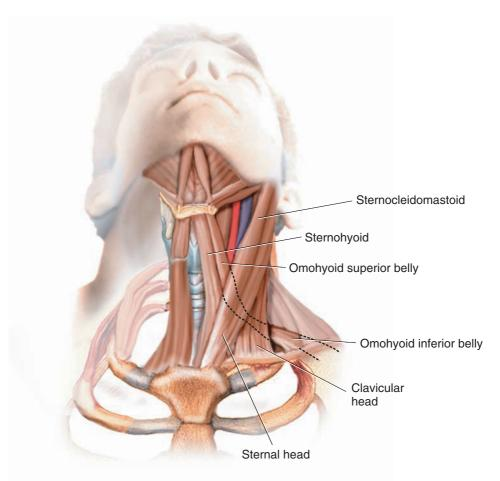

Figure 4-20. Schematic of the relationship among omohyoid, sternocleidomastoid, and sternohyoid muscles.

ansa cervicalis arising from the C1 spinal nerve, whereas the inferior belly is innervated by the main ansa cervicalis, arising from C2 and C3 spinal nerves.

See Chapters 2 and 11 for the discussion of spinal nerves.

Muscle: Omohyoid, superior and inferior heads Origin: Superior: Intermediate tendon Inferior: upper border, scapula Course: Superior: down Inferior: Up and medially **Insertion:** Superior: lower border, hyoid Inferior: intermediate tendon Innervation: Superior belly: superior ramus of ansa cervicalis from C1 Inferior belly: ansa cervicalis, spinal C2-C3 Depresses hyoid **Function:**



Laryngeal Stability

Laryngeal stability is the key to laryngeal control, and this stability is gained through the development of the infra- and suprahyoid musculature. You can think of the larynx as a box connected to a flexible tube at one end (trachea) and loosely bound above. This "box" has liberal movement in the vertical dimension and has some horizontal movement as well, but there must be a great deal of control in the contraction of all of this musculature for this arrangement to work.

The larynx is intimately linked, via the hyoid bone, to the tongue so that movement of the tongue is translated to the larynx. During development an infant begins to gain control of neck musculature as early as four weeks, as seen in the ability to elevate the neck in the prone position. This ability to extend the previously flexed neck heralds the beginning of oral motor control because the ability to balance neck extension with flexion permits the child to control the gross movement of the head. During this stage, the larynx is quite elevated, so much so that you can easily see the superior tip of the epiglottis behind the tongue of a two-year-old. In the early stages, the elevated larynx facilitates the anterior tongue protrusion required in infancy for nursing.

As the child develops, the larynx descends, starting a process of muscular differentiation between the tongue and the larynx. In the "nursing" position of the tongue, laryngeal stability is not as important, but the ability to move semihard and hard food around in the oral cavity is quite important as the child begins to eat solid foods. Now the child will develop the ability to move the tongue and larynx independently, permitting a much wider set of oral movements. With this differentiation comes the control needed for accurate speech production. For information on head and neck control in children with motor dysfunction, you may wish to examine Jones-Owens (1991), and certainly you will want to read the work of Bly (1994) for insight into the development of muscle control.

Sternothyroid Muscle. As shown in Figure 4-21, contraction of the **sternothyroid muscle** depresses the thyroid cartilage. This muscle originates at the manubrium sterni and first costal cartilage, coursing up and out to insert into the oblique line of the thyroid cartilage. It is active during swallowing, drawing the larynx downward following elevation for the pharyngeal stage of deglutition. The sternothyroid is innervated by fibers from the spinal nerves C1 and C2 that pass into the hypoglossal nerve.

Muscle: Sternothyroid

Origin: Manubrium sterni and first costal cartilage

Course: Up and Out

Insertion: Oblique line, thyroid cartilage

Innervation: XII hypoglossal and spinal nerves C1 and C2

Function: Depresses thyroid cartilage

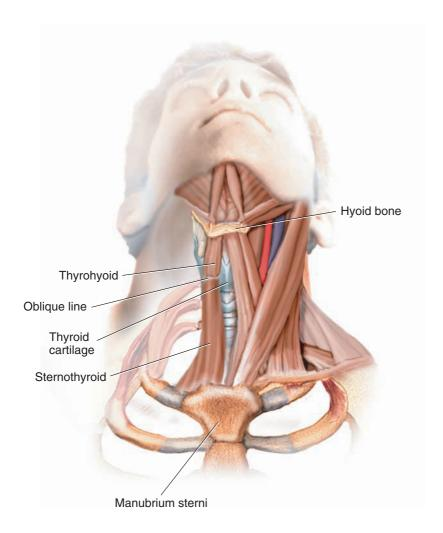

Figure 4-21. The sternothyroid and thyrohyoid muscles.

Thyrohyoid Muscle. This muscle is easily seen as the superior counterpart to the sternothyroid (see Figure 4-21). Coursing from the oblique line of the thyroid cartilage to the inferior margin of the greater cornu of the hyoid bone, the thyrohyoid muscle will either depress the hyoid or raise the larynx. The thyrohyoid is innervated by the fibers from spinal nerve C1 that course along with the hypoglossal nerves.

Muscle: Thyrohyoid

Origin: Oblique line, thyroid cartilage

Course: Up

Insertion: Greater cornu, hyoid

Innervation: XII hypoglossal nerve and fibers from spinal C1

Depresses hyoid or elevates larynx **Function:**

In summary:

- The **extrinsic muscles** of the larynx include the **infrahyoid** and suprahyoid muscles.
- The **digastricus** anterior and posterior elevate the hyoid, whereas the **stylohyoid** retracts it.
- The **mylohyoid** and **hyoglossus** elevate the hyoid, and the **geniohyoid** elevates the hyoid and draws it forward.
- The thyropharyngeus and cricopharyngeus muscles elevate the larynx, and the **sternohyoid**, **sternothyroid**, **thyrohyoid**, and **omohyoid** muscles depress the larynx.



Vocal Fold Paralysis

Paralysis refers to loss of voluntary motor function, whereas paresis refers to weakness. Either can arise from damage to the upper motor neurons, which are neurons that arise from the brain and end in the spinal column or brainstem; or damage to the lower motor neurons, which are neurons that leave the spinal column or brainstem to innervate the muscles involved.

Vocal fold paralysis may take several forms, depending on the nerve damage. If only one side of the recurrent laryngeal nerve (lower motor neuron) is damaged, the result will be unilateral vocal fold paralysis. Bilateral vocal fold paralysis would result from bilateral lower motor neuron damage.

If the result of damage is adductor paralysis, the muscles of adduction are paralyzed and the vocal folds remain in the abducted position. If the damage results in abductor paralysis, the individual will not be able to abduct the vocal folds, and respiration will be compromised (you may want to read the note on "laryngeal stridor" in Chapter 5 to get a notion of what happens). If the superior laryngeal nerve is involved, the individual will suffer loss of the ability to alter vocal pitch, because the cricothyroid is innervated by this branch of the vagus.

In unilateral paralysis, one vocal fold is still capable of motion. Phonation can still occur, but production will be markedly breathy. Bilateral adductor paralysis will result in virtually complete loss of phonation.

There are several causes for vocal fold paralysis, but among the leading causes are damage to the nerve during thyroid surgery and blunt trauma, such as from the steering wheel of an automobile. Cerebrovascular accidents (CVA: hemorrhage or other condition causing loss of blood supply to the brain) may damage the upper or lower motor neurons resulting in paralysis, and a host of neurodegenerative diseases can weaken or paralyze the vocal folds. You should also be aware that paralysis may occur as a result of aneurysm of the aortic arch. An aneurysm is a focal ballooning of a blood vessel caused by a weakness in the wall. When the aneurysm balloons out, it compresses the recurrent laryngeal nerve, causing paresis or paralysis. A phonatory sign (objective evidence of phonatory deficit) is not to be taken lightly.

Interaction of Musculature

The larynx is virtually suspended from a broad sling of muscles that must work in concert to achieve the complex motions required for speech and nonspeech functions. Movement of the larynx and its cartilages requires both gross and fine adjustments. It appears that the gross movements associated with laryngeal elevation and depression provide the background for the fine adjustments of phonatory control. The supra- and infrahyoid muscles raise and lower the larynx, changing the vocal tract length, but the intrinsic laryngeal muscles are responsible for the fine adjustments associated with phonation control.

To say that the musculature works as a unit is clearly an understatement. The simple action of laryngeal elevation must be countered with the controlled antagonistic tone of the laryngeal depressors. Elevation of the tongue will tend to elevate the larynx and increase the tension of the cricothyroid, and this must be countered through intrinsic muscle adjustment to keep the articulatory system from driving the phonatory mechanism. It is time to move to Chapter 5 to see how these components work together.

CHAPTER SUMMARY

The larvnx consists of the cricoid, thyroid, and epiglottis cartilages, as well as the paired arytenoid, corniculate, and cuneiform cartilages. The thyroid and cricoid cartilages articulate by means of the cricothyroid **joint** that lets the two cartilages come closer together in front. The arytenoid and cricoid cartilages also articulate with a joint that permits a wide range of arytenoid motion. The epiglottis is attached to the thyroid cartilage and base of the **tongue**. The corniculate cartilages rest on the upper surface of the arytenoids, while the cuneiform cartilages reside within the **aryepiglottic folds**.

The **cavity** of the larynx is a constricted tube with a smooth surface. Sheets and cords of ligaments connect the cartilages, while a smooth mucous membrane covers the medial-most surface of the larynx. The valleculae are found between the tongue and the epiglottis, within folds arising from the lateral and median glossoepiglottic **ligaments**. The **fibroelastic membrane** is composed of the upper quadrangular membranes and aryepiglottic folds; the lower conus elasticus; and the vocal ligament, which is actually the upward free extension of the conus elasticus.

The **vocal folds** are made up of five layers of tissue, the deepest being the muscle of the vocal folds. The **aditus** is the entryway of the larynx, marking the entry to the **vestibule**. The **ventricular** and vocal **folds** are separated by the laryngeal ventricle. The **glottis** is the variable space between the vocal folds.

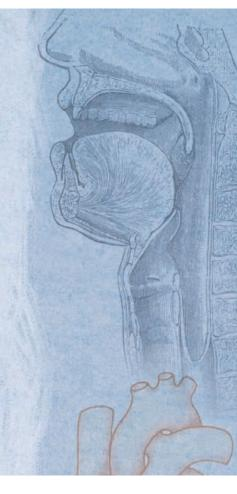

(continues)

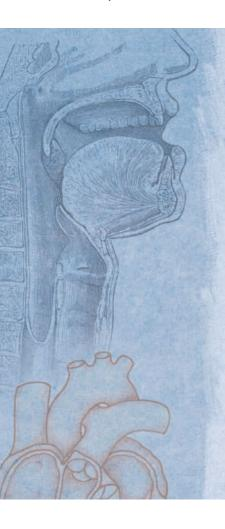

The intrinsic muscles of the larynx include the thyrovocalis, thyromuscularis, cricothyroid, lateral and posterior cricoarytenoid, transverse arytenoid and oblique arytenoid, superior thyroarytenoid, aryepiglotticus, and thyroepiglotticus muscles.

The thyroepiglotticus and aryepiglotticus both serve nonspeech functions. The thyroepiglotticus increases the size of the laryngeal opening for forced inspiration, while the aryepiglotticus protects the airway by narrowing the aditus and vestibule.

Movement of the vocal folds into and out of approximation requires the coordinated effort of the intrinsic muscles of the larynx. The **lateral cricoarytenoid** muscle rocks the arytenoid cartilage on its axis, tipping the vocal folds in and slightly down. The **posterior** cricoarytenoid muscle rocks the arytenoid out. The transverse **arytenoid** muscle draws the posterior surfaces of the arytenoids closer together. The **oblique arytenoid** assists the vocal folds in dipping downward when they are adducted. The thyroepiglotticus has no phonatory function but is involved in the swallowing function. Vocal fundamental frequency is increased by increasing tension, a function of the thyrovocalis and cricothyroid.

Extrinsic muscles of the larynx include the infrahyoid and suprahyoid muscles. The digastricus anterior and posterior elevate the hyoid, while the **stylohyoid** retracts it. The **mylohyoid** and hyoglossus elevate the hyoid, and the geniohyoid elevates the hyoid and draws it forward. The thyropharyngeus and cricopharyngeus muscles elevate the larynx, and the sternohyoid, sternothyroid, and **omohyoid** muscles depress the larynx.

Stud WAR

CHALLENGE

- View the animation on the process of phonation to gain a deeper understanding of this important topic.
- Play Concentration to help you memorize important terms related to phonation.
- Complete the Image Labeling exercises to familiarize yourself with the anatomy discussed in Chapter 4.

STUDY QUESTIONS

1. Identify the indicated structures in the following figure.

a.	cartilage
b.	cartilage
c.	cartilage
d.	cartilage
e.	cartilage
f	bone

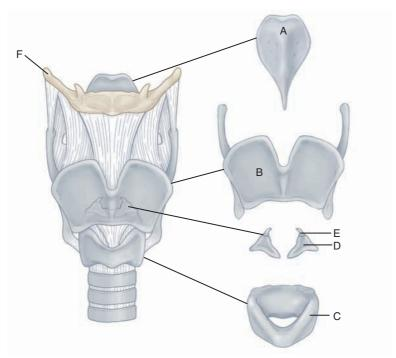

Source: Delmar/Cengage Learning

- **2.** Identify the indicated landmarks in the following figure.
 - a. _____
 - С.
 - d. ____

 - f. ____

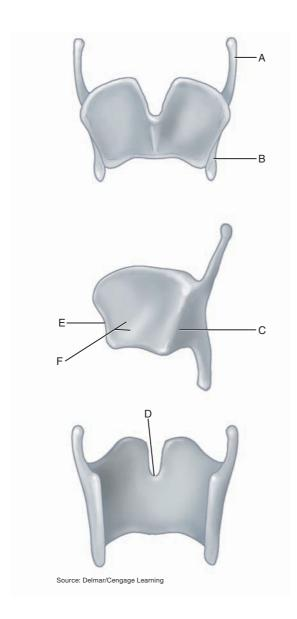

3. Identify the indicated landmarks in the following figure.

a. _____process
b. ____process

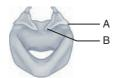

Source: Delmar/Cengage Learning

4. Identify the muscles indicated.

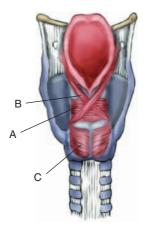

Source: Delmar/Cengage Learning

216 Chapter 4

5. Identify the muscles indicated in the figure.

a.		
1		

- C
- d. ____

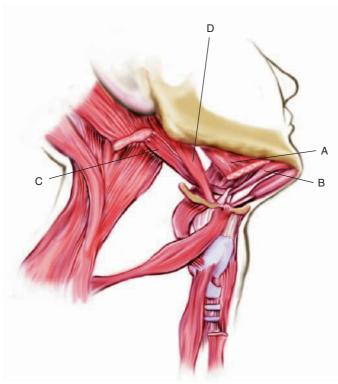

Source: Delmar/Cengage Learning

6.	Identify	y the muscles	indicated in	the follow	ing figure.

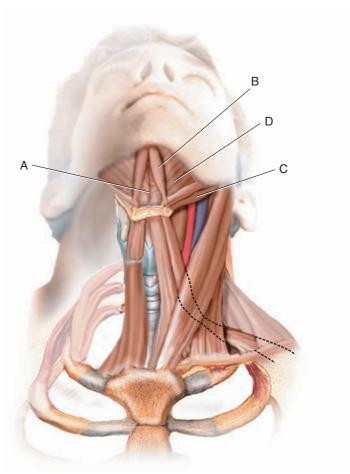

Source: Delmar/Cengage Learning

7. This is a view of the laryngeal opening from above. Identify the structures indicated in the following figure.

a. _____

b. ____

c. ____

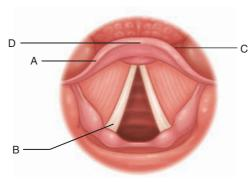

Source: Delmar/Cengage Learning

8. Identify the two muscles indicated in the following figure.

a. ______ b. ____

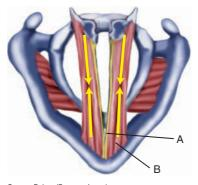

Source: Delmar/Cengage Learning

- **9.** The _____ muscle is the primary muscle responsible for the change of vocal fundamental frequency.
- **10.** The space between the vocal folds is termed the _____.
- 11. Laryngeal cancer sometimes necessitates complete removal of the larynx. Because the respiratory and digestive systems share the pharynx, removal of this protective mechanism poses a problem for accounting for the needs of breathing and swallowing. What surgical changes would permit both processes?

STUDY QUESTION ANSWERS

- 1. Identify the indicated structures on the figure below.
 - a. **EPIGLOTTIS** cartilage
 - b. THYROID cartilage
 - c. **CRICOID** cartilage
 - d. ARYTENOID cartilage
 - e. **CORNICULATE** cartilage
 - f. HYOID bone
- **2.** Identify the indicated landmarks on the figure below.
 - a. GREATER CORNU
 - b. LESSER CORNU
 - c. OBLIQUE LINE
 - d. THYROID NOTCH
 - e. ANGLE OF THYROID
 - f. LAMINA
- **3.** Identify the indicated landmarks on the figure below.
 - a. MUSCULAR process
 - b. VOCAL process
- 4. Identify the muscles indicated below.
 - a. TRANSVERSE ARYTENOID
 - b. OBLIQUE ARYTENOID
 - c. POSTERIOR CRICOARYTENOID
- 5. Identify the muscles indicated below.
 - a. MYLOHYOID
 - b. DIGASTRICUS ANTERIOR
 - c. DIGASTRICUS POSTERIOR
 - d. STYLOHYOID
- **6.** Identify the muscles indicated below.
 - a. **GENIOHYOID**
 - b. DIGASTRICUS ANTERIOR
 - c. DIGASTRICUS POSTERIOR
 - d. MYLOHYOID
- 7. This is a view of the laryngeal opening from above. Identify the structures indicated below.
 - a. ARYEPIGLOTTIC FOLD
 - b. TRUE VOCAL FOLDS
 - c. VALLECULAE
 - d. EPIGLOTTIS
- 8. Identify the two muscles indicated below.
 - a. THYROVOCALIS
 - b. THYROMUSCULARIS
- 9. The CRICOTHYROID muscle is the primary muscle responsible for the change of vocal fundamental frequency.
- **10.** The space between the vocal folds is termed the **GLOTTIS**.
- 11. Removal of the larynx would leave the airway unprotected from intrusion of foreign matter during swallowing. To avoid this danger, the airway is sealed off surgically, and a stoma is surgically opened up through the trachea to permit unhampered respiration.

REFERENCES

- Abrahams, P. H., McMinn, R. M. H., Hutchings, R. T., Sandy, C., & Mark, S. (2003). McMinn's color atlas of human anatomy (5th ed.). Philadelphia: Mosby.
- Aronson, E. A. (1985). Clinical voice disorders. New York: Thieme.
- Baer, T., Sasaki, C., & Harris, K. (1985). Laryngeal function in phonation and respiration. Boston: College-Hill Press.
- Baken, R. J., & Orlikoff, R. F. (1999). Clinical measurement of speech and voice (2nd ed.). San Diego, CA: Singular Publishing Group.
- Bateman, H. E. (1977). A clinical approach to speech anatomy and physiology. Springfield, IL: Charles C. Thomas.
- Beck, E. W., Monson, H., & Groer, M. (1982). Mosby's atlas of functional human anatomy. St. Louis, MO: C. V. Mosby.
- Berkovitz, B. K. B., & Moxham, B. J. (2002). Head and neck anatomy: A clinical reference. London: Martin Dunitz Ltd.
- Bless, D. M., & Abbs, J. H. (1983). Vocal fold physiology. San Diego, CA: College-Hill Press.
- Bly, L. (1994). Motor skills acquisition in the first year. Tucson, AZ: Therapy Skill
- Boone, D. R. (1999). The voice and voice therapy. Englewood Cliffs, NJ: Prentice-Hall. Broad, D. J. (1973). Phonation. In F. D. Minifie, T. J. Hixon, & F. Williams (Eds.), Normal aspects of speech, hearing, and language. Englewood Cliffs, NJ: Prentice-Hall.
- Carrau, R. L., & Murry, T. (1999). Comprehensive management of swallowing disorders. San Diego, CA: Singular Publishing Group.
- Childers, D. G., Hicks, D. M., Moore, G. P., Eskenazi, L., & Lalwani, A. L. (1990). Electroglottography and vocal fold physiology. Journal of Speech and Hearing Research, 33, 245-254.
- Chusid, J. G. (1985). Correlative neuroanatomy and functional neurology (17th ed.). Los Altos, CA: Lange Medical Publications.
- Daniloff, R. G. (1989). Speech science. San Diego, CA: College-Hill Press.
- Dejaeger, E., Pelemans, W., Ponette, E., & Joosten, E. (1997). Mechanisms involved in postdeglutition retention in the elderly. *Dysphagia*, 12(2), 63–67.
- Doyle, P. C., Grantmyre, A., & Myers, C. (1989). Clinical modification of the tracheostoma breathing valve for voice restoration. Journal of Speech and Hearing Disorders, 54, 189-192.
- Durrant, J. D., & Lovrinic, J. H. (1995). Bases of hearing science. Baltimore: Williams & Wilkins.
- Eckel, F., & Boone, D. (1981). The s/z ratio as an indicator of laryngeal pathology. Journal of Speech and Hearing Disorders, 46, 147-149.
- Fink, B. R. (1975). The human larynx. New York: Raven Press.
- Fink, B. R., & Demarest, R. J. (1978). Laryngeal biomechanics. Cambridge, MA: Harvard University Press.
- Frable, M. A. (1961). Computation of motion of the cricoarytenoid joint. Archives of Otolaryngology, 73, 551-556.
- Fucci, D. J., & Lass, N. J. (1999). Fundamentals of speech science. Boston: Allyn & Bacon.
- Fujimura, O. (1988). Vocal fold physiology. Vol. 2. Vocal physiology. New York: Raven
- Fukida, H., Kawaida, M., Tatehara, T., Ling, E., Kita, K., Ohki, K., Kawasaki, Y., & Saito, S. (1988). A new concept of lubricating mechanisms of the larynx. In O. Fujimura (Ed.), Vocal physiology: Voice production, mechanisms and functions (pp. 83-92). New York: Raven Press.

- Ganong, W. F. (2003). Review of medical physiology (21st ed.). New York: McGraw-Hill/ Appleton & Lange.
- Gosling, J. A., Harris, P. F., Humpherson, J. R., Whitmore, I., & Willan, P. L. T. (1985). Atlas of human anatomy. Philadelphia: J. B. Lippincott.
- Gray, H., Bannister, L. H., Berry, M. M., & Williams, P. L. (Eds.). (1995). Gray's anatomy. London: Churchill Livingstone.
- Grobler, N. J. (1977). Textbook of clinical anatomy (Vol. 1). Amsterdam: Elsevier Scientific.
- Hirano, M. (1974). Morphological structure of the vocal cord as a vibrator and its variations. Folia Phoniatrica, 26, 89-94.
- Hirano, M., Kirchner, J. A., & Bless, D. M. (1987). Neurolaryngology. Boston: College-Hill Press.
- Hirano, M., Kiyokawa, K., & Kurita, S. (1988). Laryngeal muscles and glottic shaping. In O. Fujimura (Ed.), Vocal physiology: Voice production, mechanisms and functions (pp. 49-65). New York: Raven Press.
- Jones-Owens, J. L. (1991). Prespeech assessment and treatment strategies. In M. B. Langley, & L. J. Lombardino (Eds.), Neurodevelopmental strategies for managing communication disorders in children with severe motor dysfunction. Austin, TX: Pro-Ed.
- Kaplan, H. M. (1971). Anatomy and physiology of speech. New York: McGraw-Hill.
- Kazarian, A. G., Sarkissian, L. S., & Isaakian, D. G. (1978). Length of the human vocal folds by age. Zhurnal Eksperimentalnoi Klinicheskoi Meditsiny, 18, 105-109.
- Kent, R. D. (1997). The speech sciences. San Diego, CA: Singular Publishing Group.
- Kirchner, J. A., & Suzuki, M. (1968). Laryngeal reflexes and voice production. In M. Krauss (Ed.), Sound Production in Man. Annals of the New York Academy of Sciences, 155, 98-109.
- Kuehn, D. P., Lemme, M. L., & Baumgartner, J. M. (1989). Neural bases of speech, hearing, and language. Boston: Little, Brown.
- Langley, M. B., & Lombardino, L. J. (1991). Neurodevelopmental strategies for managing communication disorders in children with severe motor dysfunction. Austin, TX: Pro-Ed.
- Lieberman, P. (1968). Intonation, perception, and language. Research Monograph No. 38. Cambridge, MA: The M.I.T. Press.
- Lieberman, P. (1977). Speech physiology and acoustic phonetics: An introduction. New York: Macmillan.
- Liebgott, B. (2001). The anatomical basis of dentistry. St. Louis, MO: Mosby.
- McMinn, R. M. H., Hutchings, R. T., & Logan, B. M. (1994). Color atlas of head and neck anatomy. London: Mosby-Wolfe.
- Mu, L., & Sanders, I. (2008). Newly revealed cricothyropharyngeus muscle in the human laryngopharynx. Anatomical Record, June 2.
- Netter, F. H. (1983). The CIBA collection of medical illustrations. Vol. 1. Nervous System. Part I. Anatomy and physiology. West Caldwell, NJ: CIBA Pharmaceutical.
- Netter, F. H. (1983). The CIBA collection of medical illustrations. Vol. 1. Nervous system. Part II. Neurologic and neuromuscular disorders. West Caldwell, NJ: CIBA Pharmaceutical.
- Netter, F. H. (1997). Atlas of human anatomy. Los Angeles: Icon Learning Systems.
- Proctor, D. F. (1968). The physiologic basis of voice training. In M. Krauss (Ed.), Sound Production in Man. Annals of the New York Academy of Sciences, 155, 208-228.
- Rohen, J. W., Yokochi, C., Lutjen-Drecoll, E. L., & Romrell, L. J. (2002). Color atlas of anatomy: A photographic study of the human body (5th ed.). Philadelphia: Lippincott Williams & Wilkins.

- Rosse, C., Gaddum-Rosse, P., & Rosse, G. (1997). Hollinshead's textbook of anatomy. Philadelphia: Lippincott-Raven.
- Shepard, T. H. (1998). Catalog of teratogenic agents (9th ed.). Baltimore: The Johns Hopkins University Press.
- Sonninen, A. (1968). The external frame function in the control of pitch in the human voice. In M. Krauss (Ed.), Sound Production in Man. Annals of the New York Academy of Sciences, 155, 68-89.
- Titze, I. R. (1994). Principles of voice production. Englewood Cliffs, NJ: Prentice-Hall. Van den Berg, J. (1968). Sound production in isolated human larynges. In M. Krauss (Ed.), Sound Production in Man. Annals of the New York Academy of Sciences, 155, 18-27.
- Verdolini, K., Titze, I. R., & Fennell, A. (1994). Dependence of phonatory effort on hydration level. Journal of Speech & Hearing Research, 37, 1001-1007.
- Whillis, J. (1946). Movements of the tongue in swallowing. Journal of anatomy, 80, 115-116.
- Williams, P., & Warrick, R. (1980). Gray's anatomy (36th Brit. ed.). Philadelphia: W. B. Saunders.
- Zemlin, W. R. (1998). Speech and Hearing Science: Anatomy and Physiology (4th ed.). Needham Heights, MA: Allyn & Bacon.

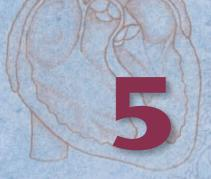

Physiology of Phonation

iscussion of the function of the larynx and vocal folds revolves around the movable components and the results of that movement. We will concentrate on the nonspeech functions initially, which will help as we talk about speech and vocal functions. We use these nonspeech functions in our treatment of voice disorders, and this discussion may serve you well.

NONSPEECH LARYNGEAL FUNCTION

The protective function of the larynx is its most important role, because failure to prohibit the entry of foreign objects into the lungs is life-threatening. This function is fulfilled through coughing and other associated reflexive actions.

Coughing is a response by the tissues of the respiratory passageway to an irritant or foreign object, mediated by the visceral afferent (sensory) portion of the X vagus nerve innervating the bronchial mucosa. Coughing is a violent and broadly predictable behavior, which includes deep inhalation through widely abducted vocal folds, followed by tensing and tight adduction of the vocal folds and elevation of the larynx. The axis of movement of the arytenoids guarantees that as they are rocked for adduction, they also are directed somewhat downward, providing more force in opposition to expiration. Significant positive subglottal pressure for the cough comes from tissue recoil and the muscles of expiration. The high pressure of forced expiration blows the vocal folds apart.



cough: forceful evacuation of the respiratory passageway, including deep inhalation through widely abducted vocal folds, tensing and tight adduction of the vocal folds, and elevation of the larynx, followed by forceful expiration

abdominal fixation: process of impounding air in thorax to stabilize the torso

Abdominal fixation plays an important role in childbirth, defecation, and vomiting. Review the Clinical Notes of Chapter 2 to refresh your memory.

dilate: to open or expand an orifice

The aerodynamic benefit of this is that the person coughing generates a maximal flow of air through the passageway to expel the irritating object. The negative side of the cough is the force required for its production. Chronic irritation of the respiratory system leads to vocal abuse in the form of repeated coughing.

The "near cousin" of the cough is throat clearing. It is not as violent as the full cough, but is nonetheless stressful. If you spend a moment clearing your throat and feeling its effects, you will sense increased respiratory effort that is countered by tightening of the laryngeal musculature. You build pressure in the subglottal region and clamp the vocal folds shut to restrain the pressure. Although this clamping serves a purpose, in that it permits you to clear your respiratory passageway of mucus, it also places the delicate tissues of the vocal folds under a great deal of strain, and the result can be catastrophic to a trained voice.

There is a positive clinical side to this action, as well. If a client cannot approximate the vocal folds because of muscular weakness, the clinician has a means of achieving this closure in the cough. If you can get a client to cough voluntarily, you can very likely get the client to phonate. Both of these actions involve the muscles of adduction: lateral cricoarytenoid, arytenoids, and thyrovocalis. The medial compression generated in the cough is quite large, rivaled only by that required for abdominal fixation.

Abdominal fixation is the process of capturing air within the thorax to provide the muscles with a structure on which to push or pull. The laryngeal movements in this effortful closure is one form of the Valsalva maneuver. The preparatory steps for thorax/abdomen fixation is similar to that for the cough: Take in a large inspiratory charge, followed by a tight adduction of the vocal folds. The effect is for the thorax to become a relatively rigid frame, so that the forces applied for lifting are translated to the legs. If the thorax is not fixed, those forces will act on the thorax instead, causing the rib cage to be depressed.

You may have wondered why you tend to grunt when lifting heavy objects or pushing your car. All of the components are there for phonation. You are using force that would cause expiration, while your vocal folds are adducted. With sufficient effort, some air escapes through the adducted vocal folds, and you grunt.

So far we have dealt primarily with laryngeal functions focused on tight adduction of the vocal folds, but abduction has its place as well. Abduction dilates the larynx, an important function for respiration during physical exertion. You will recall from Chapter 3 that the physical requirements for oxygen increase significantly during work and exertion. During normal, quiet respiration, the vocal folds are abducted to provide a width of about 8 mm in the adult. During forced respiration, the need for air causes you to **dilate** or open the respiratory tract as widely as possible, doubling that width (see Figure 5-1).

Reflexes are involuntary, although respiratory reflexes can come under some voluntary control (e.g., you can hold your breath or stifle a yawn). We *must* eventually breathe, which requires reflexively abducting the vocal folds. In cases of drowning and near-drowning,

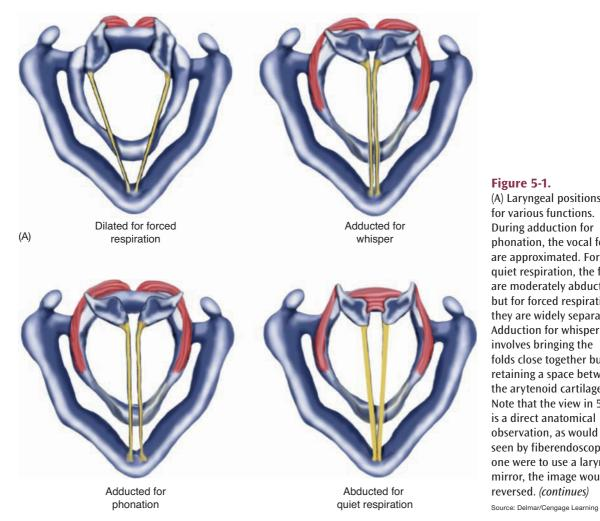

Figure 5-1.

(A) Laryngeal positions for various functions. **During adduction for** phonation, the vocal folds are approximated. For quiet respiration, the folds are moderately abducted, but for forced respiration. they are widely separated. Adduction for whisper involves bringing the folds close together but retaining a space between the arytenoid cartilages. Note that the view in 5-1A is a direct anatomical observation, as would be seen by fiberendoscopy. If one were to use a laryngeal mirror, the image would be reversed. (continues)

the victim may attempt to maintain adducted vocal folds, but must eventually attempt to breathe despite all logic that militates against it. Similarly, individuals rapidly immersed in cold water will reflexively gasp for air; the ability to inhibit this reflex is significantly reduced by alcohol consumption (a fact that explains one of the risks of combining

drinking and boating).

We will discuss the swallowing reflex more thoroughly in Chapter 8, but it warrants mention here. During normal deglutition, a bolus of food will trigger a swallowing reflex as it passes into the region behind the tongue and above the larynx. When the reflex is triggered, the larynx elevates, and the epiglottis (attached to the root of the tongue) drops down to cover the aditus. The aryepiglottic folds tense by the action of the aryepiglottic muscle, and the vocal folds are adducted. Try this: Hold your finger lightly on your thyroid notch and swallow. You may feel your larynx elevate and tense up as you swallow. That finger on the thyroid, by the way, is one component of the clinical swallowing evaluation.

A bolus is a mass of chewed food formed into a ball in preparation for swallowing.

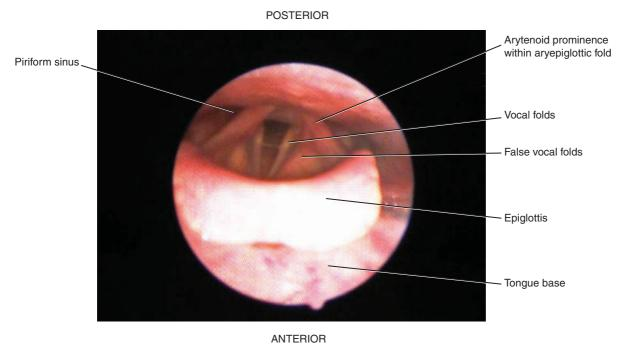

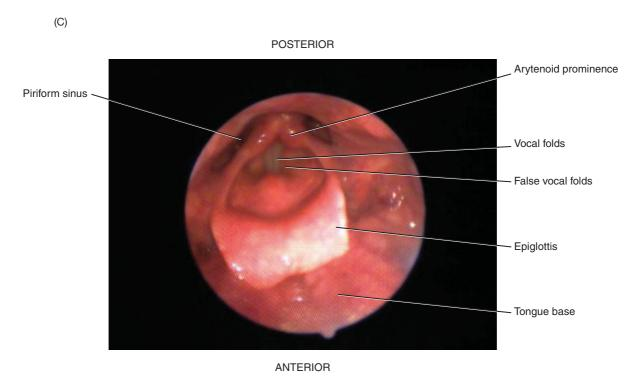

Figure 5-1 continued. (B) Fiberendoscopic view of superior larynx with abducted vocal folds. (C) Fiberendoscopic view of superior larynx with adducted vocal folds.

Source: Delmar/Cengage Learning

In summary:

- We use the larynx and associated structures for many nonspeech functions, including coughing, throat-clearing, and abdominal fixation.
- These functions serve important biological needs and provide us with the background for useful clinical intervention techniques.

LARYNGEAL FUNCTION FOR SPEECH

Before discussing phonation, we must look at the primary physical principle supporting phonation: the Bernoulli effect.

The Bernoulli Effect

Vocal folds are masses that may be set into vibration. The **larynx** is the cartilaginous structure housing the two bands of tissue we call the vocal folds. The paired vocal folds are situated on both sides of the larynx so that they actually intrude into the airstream, as you can see from the schematic in Figure 5-2. This figure is a view from above and a view from behind. From above, you can see that the vocal folds are bands of tissue that are actually visible from a point immediately behind your tongue, looking down toward the lungs. From behind, you can see that the vocal folds are also a constriction in the airway, a critical concept for phonation.

You will remember from our discussion of respiratory physiology that any constriction in the airway greatly increases airway turbulence. If you are a passenger in a car and put your hand out of the window, you will feel the force of the wind dragging against your hand and you will hear the turbulence associated with it. You can rotate your hand so that the turbulence is reduced or increased; as the force on your hand increases, it becomes more difficult to keep your hand in the airstream.

The vocal folds are also a source of turbulence in the vocal tract. Without them, air would pass relatively unimpeded out of the lungs and into the oral cavity. The addition of the vocal folds results in air

See Chapter 3 for a discussion of respiratory physiology.

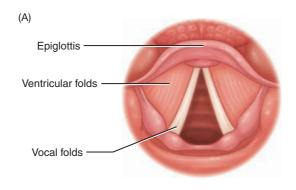

Figure 5-2. (A) Vocal folds from above. (continues) Source: Delmar/Cengage Learning

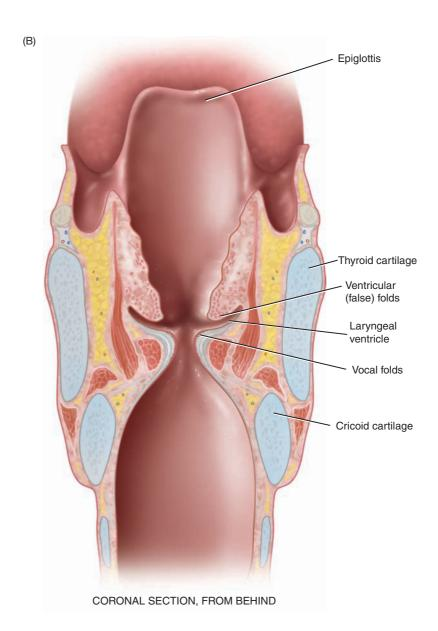

Figure 5-2 continued.(B) Anterior view of larynx, showing constriction in laryngeal space caused by the vocal folds.

Source: Delmar/Cengage Learning

Bernoulli Effect in Baseball

Examples of the Bernoulli effect are apparent throughout daily life. If you are a baseball fan, you will appreciate the amazing curve ball of your favorite pitcher more when you realize that the Bernoulli effect is the driving force behind it. In this case, the pitcher ensures that the ball *begins* its flight with the smooth surface toward the front and that the seam on the ball rotates to the side of the ball sometime during its brief flight. The seam acts as a constriction: The pressure on the seam side is lower than that on the opposite smooth side, and the ball is "sucked" toward the seam.

For an excellent discussion of this effect, see Adair (2002).



having to make a detour around the folds, and the result of that detour invokes a discussion of the Bernoulli effect.

Daniel Bernoulli, a seventeenth-century Swiss scientist, recognized the effects of constricting a tube during fluid flow. The Bernoulli effect states that, given a constant volume flow of air or fluid, at a point of constriction there will be a decrease in pressure perpendicular to the flow and an increase in velocity of the flow. If you put a constriction in a tube, air flows faster as it through the constriction, and the pressure on the wall at the point of constriction will be lower than that of the surrounding area. Let us examine this statement.

Airflow Increase

Figure 5-3 shows a tube with a constriction in it representing the vocal folds. If you have placed your thumb over a garden hose, you know that the rate of water flow increases as a result of that constriction. Likewise, if you have ever been white-water rafting, you will immediately recognize that the white water rapids arise from constrictions in the flow of the river, in the form of boulders. As the water flows through the constriction, the rate of flow increases, giving you a thrill as you speed uncontrollably toward your fate.

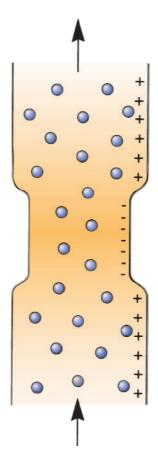

Figure 5-3. Rate of airflow through the tube will increase at the point of constriction, and air pressure will decrease at that point as well.

Source: Delmar/Cengage Learning

See the Introduction of Chapter 2 for a discussion of force, pressure, and area.

Air Pressure Drop

To get an intuitive feel for the pressure drop, you must think about the flow in terms of molecules of air. Look again at Figure 5-3. We have drawn it so that you can count the number of molecules of air in the tube relative to the tube's length. In the unconstricted regions, you can count 10 molecules of air. Where the tube becomes narrower, there will be fewer air molecules because there is less space for them to occupy, and therefore, you count only five in that area. Where the constriction ends, you once again see 10 molecules.

When air is forced into a narrower tube, the same total volume of air has to squeeze through a smaller space. Because each unit mass of air becomes longer and narrower, it covers a longer stretch of the tube's walls. The pressure exerted by this mass, although the same in an overall sense, is now distributed over more of the wall. The result is that each atom of the wall feels less force from the air molecules, and the narrow part of the tube is more likely to collapse. This effect occurs only when the air is forced to move; air without any forced movement will sooner or later equalize its pressure everywhere. If you remember that pressure is force exerted on an area (P = F/A), a drop in pressure makes perfect sense.

These two elements are the heart of the Bernoulli effect and help us to understand vocal fold vibration. Return to the notion of vocal folds being a constriction in a tube, as illustrated in Figure 5-4. You will want to refer to this figure as we discuss the Bernoulli principle applied to phonation.

The vocal folds are soft tissue, made up of muscle and epithelial tissue. Because of this characteristic, the folds are also capable of moving when sufficient force is exerted on them, as in the case of your hand extended out of the moving car window.

By examining panel A in Figure 5-4, you will see that the vocal folds are closed. In the next panel (B), the air pressure generated by the respiratory system is beginning to force the vocal folds open, but there is no transglottal flow because the folds are still making full contact. By panel D the vocal folds have been blown open. Because the vocal folds are elastic, they will tend to return to the point of equilibrium, which is the point of rest. They cannot return to equilibrium, however, as long as the air pressure is so great that they are blown apart. When they are in that position, however, there is a drop in pressure at the point of constriction (the Bernoulli effect), and we already know that if there is a drop in pressure, something is going to move to equalize that pressure.

In the last three panels (E, F, and G) you can see the result of the negative pressure: The vocal folds are being sucked back toward midline (E) as a result of the negative pressure and aided by tissue elasticity. The final panels (F and G) show the folds again making contact, with airflow being completely halted. When the vocal folds are pulled back toward the midline by their tissue-restoring forces, they completely block the flow of air for an instant as they make contact. At this point, the negative pressure related to flow is gone also. Instead, there is the force of respiratory charge beneath the folds ready to blow them apart once again. Incidentally, the minimum subglottal pressure that will blow the vocal folds apart to sustain phonation is approximately 3-5 cm H₂O₂ although much larger subglottal pressures are required for louder speech.

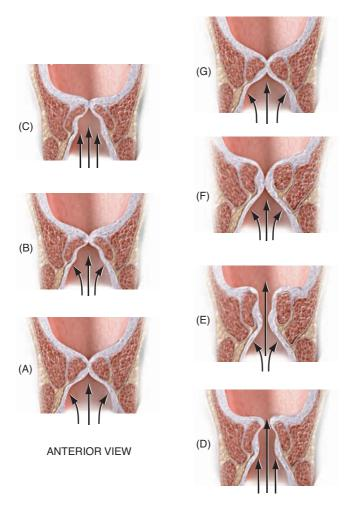

Figure 5-4. One cycle of vocal fold vibration as seen through a frontal section. (A) Air pressure beneath the vocal folds arises from respiratory flow. (B) Air pressure causes the vocal folds to separate in the inferior. (C) The superior aspect of the vocal folds begins to open. (D) The vocal folds are blown open, the flow between the folds increases, and pressure at the folds decreases. (E) Decreased pressure and the elastic quality of vocal folds causes folds to move back toward midline. (F) The vocal folds make contact inferiorly. (G) The cycle of vibration is completed.

Source: Delmar/Cengage Learning

What you hear as voicing is the product of the repeated opening and closing of the vocal folds. The motion of the tissue and the resultant airflow disturb the molecules of air, causing the phenomenon we call sound.

The act of bringing the vocal folds together for phonation is referred to as adduction, and the process of drawing the vocal folds apart to terminate phonation is called abduction. As we shall see, both of these movements are achieved using specific muscles, but the actual vibration of the vocal folds is the product of airflow interacting with the tissue in the absence of repetitive muscular contraction.

If you have followed this introductory discussion of the principles governing vocal fold vibration, you are prepared to examine the structures of the larynx.

In summary:

- Phonation, or voicing, is the product of vibrating vocal folds within the larynx.
- The **vocal folds** vibrate as air flows past them; the Bernoulli phenomenon and tissue elasticity help maintain phonation.

- The **Bernoulli principle** states that, given a constant volume flow of air or fluid, at a point of **constriction** there will be a **decrease** in **pressure** perpendicular to the flow and an **increase** in **velocity** of the flow.
- The interaction of **subglottal pressure**, **tissue elasticity**, and **constriction** within the airflow caused by the vocal folds produces sustained phonation as long as pressure, flow, and vocal fold approximation are maintained.

Attack

Phonation is an extremely important component of the speech signal. To accomplish phonation we must achieve three basic laryngeal adjustments. To *start* phonation, we must adduct the vocal folds, moving them into the airstream, a process referred to as vocal attack. We then hold the vocal folds in a fixed position in the airstream as the aerodynamics of phonation control the actual vibration associated with **sustained phonation**. Finally, we abduct the vocal folds to **terminate** phonation.

When we are *not* phonating, the vocal folds are sufficiently abducted to prohibit air turbulence in the airway from starting audible vibration of the vocal folds. To initiate voicing, we bring the vocal folds close enough together that the forces of turbulence can cause vocal fold vibration. **Attack** is the process of bringing vocal folds together to *begin* phonation, and this requires muscular action. Vocal attack occurs quite frequently in running speech. If you were to say the sentence "Anatomy is not for the faint of heart," you would have brought the vocal folds together and drawn them apart at least six times in two seconds to produce voiced and voiceless phonemes.

There are three basic types of attack. When we initiate phonation using simultaneous vocal attack, we coordinate adduction and onset of respiration so that they occur simultaneously. The vocal folds reach the critical degree of adduction at the same time that the respiratory flow is adequate to support phonation. Chances are you are using simultaneous attack when you say the word zany, because starting the flow of air before voicing would add the unvoiced /s/ to the beginning of the word, whereas adducting the vocal folds before producing the first sound would add a glottal stop to production.

Breathy vocal attack involves starting significant airflow before adducting the vocal folds. This occurs frequently during running speech, because we keep air flowing throughout the production of long strings of words. Say the following sentence while attending to the airflow over your tongue and past your lips: "Harry is my friend." If you did this, you felt the constant airflow which indicates that some of the adductions involved had to be produced with air already flowing.

The third type of attack is **glottal attack**. In this attack, adduction of the vocal folds occurs prior to the airflow, much like a cough. Try this. Bring your vocal folds together (be gentle!) as if to cough, but instead of opening your vocal folds as you push air through the folds, keep them adducted and say /a/. That was a glottal attack. You might have felt a

vocal attack: movement of vocal folds into the airstream for the purpose of initiating phonation

sustained phonation: phonation which continues for long durations as a result of tonic contraction of vocal fold adductors

simultaneous vocal attack: vocal attack in which expiration and vocal fold adduction occur simultaneously

breathy vocal attack: vocal attack in which expiration occurs before the onset of vocal fold adduction

glottal attack: the vocal attack in which expiration occurs after adduction of the vocal folds

little tension or irritation from doing this exercise, a reminder of the delicacy of the vocal mechanism. We use glottal attack when a word begins with a stressed vowel. Say the following sentence and pay close attention to your vocal folds during the production of the first phoneme of the words: Okay, I want the car. If you noticed a buildup of tension and pressure for those words, you were experiencing glottal attack.

All three of these attacks are quite functional in speech and are not at all pathological. Problems occur when an attack is misused. If a glottal attack becomes a hard glottal attack, the speaker may damage the delicate vocal mechanism tissues. If the speaker inadequately adducts the vocal folds, air may escape between them to produce a **breathy phonation**; a much more common phenomenon is breathy voice caused by a physical tissue change that obstructs adduction.

Termination

We bring the vocal folds together to begin phonation, and **termination** of phonation requires that we abduct them. We pull the vocal folds out of the airstream far enough to reduce the turbulence, using muscular action. When the turbulence is sufficiently reduced, the vocal folds stop vibrating. As with attack, we terminate phonation many times during running speech to accommodate voiced and voiceless speech sounds.

Both adduction and abduction occur very rapidly. Muscles controlling these functions can complete contraction within about 9 milliseconds (ms) (9/1000 seconds). In running speech, you may see periods of vibration of the vocal folds as brief as three cycles of vibration (approximately 25 ms) for unstressed vowels, which would bring the total adduction, phonation, and abduction time to only 53/1000 of a second!

Adduction is a constant in all types of attack. The arytenoid cartilages are capable of moving in three dimensions, involving movement such as **rotating**, **rocking**, and **gliding**. It appears that the primary arytenoid movement for adduction is inward rocking. When the arytenoids are pulled medially on the convex arytenoid facet of the cricoid, the arytenoids rock down, with apices approaching each other. (You may wish to review Figure 4-11 in Chapter 4.) Some rotatory movement

Ventricular Phonation

The false or ventricular vocal folds are technically unable to vibrate for voice, but in some instances, clients may use them for this purpose. Boone (1999) cites instances in which clients used ventricular phonation as an adaptive response to severe vocal fold dysfunction, such as growths on the folds. Apparently the client forces the lateral superior walls close together during the adductory movement, permitting the folds to make contact and vibrate.

The ventricular folds are thick, and the phonation heard is deep and often raspy. The false folds may hypertrophy (increase in size), facilitating ventricular phonation.

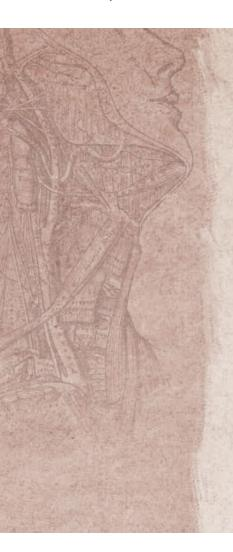

Vocal Fold Nodules

Vocal fold nodules are aggregates of tissue arising from abuse. This condition makes up a large share of the voice disorder cases seen by school clinicians. Common forms of "vocal abuse" (a.k.a. phonotrauma) are yelling, screaming, cheerleading, or "barking" commands (such as a drill sergeant). The result of this abuse is a sequence of events that can lead to a permanent change in the vocal fold tissue. You are probably familiar with laryngitis, which is an inflammation of the larynx. It causes hoarseness, often with loss of voice (aphonia). The laryngeal effect is the swelling (edema) of the delicate vocal fold tissue, so that it is difficult to make the folds vibrate. In fact, they are often bowed so badly that expiratory flow will pass between them, even if you can produce phonation; we refer to this as a breathy voice. Laryngitis may easily be caused by vocal hyperfunction, which is over-adduction of the vocal folds. This is a form of vocal abuse, and you may have experienced it after a particularly thrilling football game.

The soreness is a message from your body to stop doing what made the vocal folds sore in the first place. Continued abuse results in the formation of a protective layer of epithelium that is callous-like and is not a very effective oscillator. If the vocal hyperfunction continues, the hardened tissue will increase in size until a nodule forms on one (unilateral) or both (bilateral) vocal folds. The site of abuse is usually at the juncture of the anterior and middle thirds of the vocal folds, because this is the point of greatest impact during phonation. Although untreated vocal nodules may eventually have to be removed surgically, voice therapy to reverse the vocal behavior driving the phenomenon is always recommended. If the vocal hyperfunction is not eliminated, the vocal nodules will return after surgery; however, surgery may be avoided if therapy is sought in a timely manner.

laryngitis: *inflammation of the larynx*

aphonia: loss of ability to produce voicing for speech

vocal hyperfunction: excessive use of vocal mechanism, for speech or nonspeech function, which has the potential to produce organic pathology

will occur during the movement of the arytenoid, but it appears to be greatest at the extremes of lateral movement (i.e., nearly abducted). These motions are the product of the lateral cricoarytenoid muscle and the lateral portion of the thyromuscularis, facilitated by the oblique and transverse arytenoids. The arytenoid cartilages are also capable of limited gliding in the anterior-posterior dimension, which could alter total vocal fold length. Adduction does not seem to affect the overall length of the glottis, although it tends to lengthen the membranous portion. The combined forces of the cricothyroid and posterior cricoarytenoid cause the entire glottis to lengthen (Hirano, Kiyokawa, & Kurita, 1988).

Sustained Phonation

Sustained phonation is the purpose of adduction and abduction for speech. Let us examine this closely.

Vocal attack requires muscular action, as does termination of phonation. In contrast, sustaining phonation simply requires maintenance of a laryngeal posture through tonic (sustained) contraction

of musculature. This is a very important point. The vibration of the vocal folds is achieved by placing and holding the vocal folds in the airstream in a manner that permits their physical aspects to interact with the airflow, thereby causing vibration. The vocal folds are *held* in place during sustained phonation, and the vibration of the vocal folds is not the product of repeated adduction and abduction of the vocal folds. Muscle spindles embedded within the thyrovocalis and thyromuscularis serve an important function in holding the sustained posture. As you will learn in the neurophysiology section (Chapter 12), muscle spindles are responsible for the maintenance of muscle posture. These sensors provide input to the nervous system about the length of muscle in a resting (or in this case, steady-state) posture, and when that muscle moves away from the chosen posture without voluntary contraction, the muscle spindle is responsible for correcting that "accidental" movement. So, during steadystate phonation the vocal folds are in a steady-state, tonic contraction to control fundamental frequency and to stabilize intensity. The business of vocal fold vibration is purely that of aerodynamic interaction with the elastic characteristics of the vocal folds.

Phonation actually begins a few milliseconds prior to vocal fold approximation. As the vocal folds are brought together during attack, they begin vibrating as the turbulence increases, and this vibration is sustained as long as the folds are approximated and there is sufficient subglottal air pressure. Incidentally, vocal folds need not be touching to vibrate, as you can demonstrate for yourself. Begin the word hairy by stretching out the /h/ sound, and then let that breathiness carry forward into the vowel. The vocal folds very likely are not touching or are making only very light contact if you hear a breathy quality.

Vocal Register

The **mode of vibration** of the vocal folds during sustained phonation refers to the pattern of activity that the vocal folds undergo during a cycle of vibration. Moving from one point in the vibratory pattern to the same point again defines one cycle of vibration, and within one cycle the vocal folds undergo some very significant changes. There are actually a number of modes or vocal registers that have been differentiated perceptually. Narrowly defined for purposes of phonatory discussion, **register** refers to differences in the mode of vibration of vocal folds.

The three registers most commonly referred to are modal register, glottal fry or pulse register, and falsetto. We are also interested in the variant breathy and pressed phonatory modes, as well as whispered speech.

Modal Register

The first register, known as the **modal register** or modal phonation, refers to the pattern of phonation used in daily conversation. This pattern is the most important one for the speech-language pathologist and is the most efficient.

Figure 5-5 shows the vocal folds from the sides and from above, which will let us talk about the vertical and anterior-posterior modes of phonation. In the **vertical mode** of phonation, the vocal folds *open* from

Trained singers refer to combinations of thorax/oral/nasal cavity configurations, laryngeal positions, and muscular "concentrations" to define registers that are perceptually differentiable but about which there are few acoustical or physiological data. See Titze (1994) for a lively discussion of register.

The "mode" is that which occurs most often in a distribution.

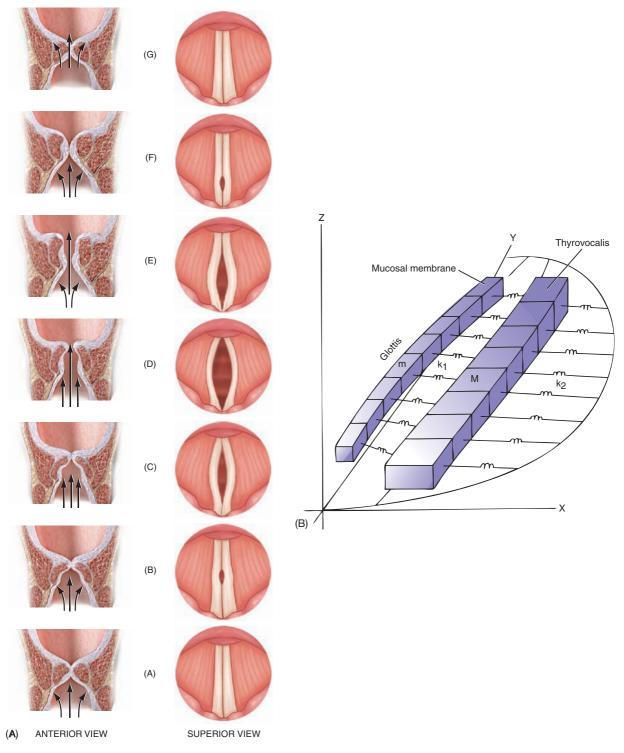

Figure 5-5. (A) Graphic representation of vertical and transverse phase relationships during one glottal cycle. Note that generally the vocal folds open from inferior to superior and also close from inferior to superior. Simultaneously, the glottis grows generally from posterior to anterior, but the vocal folds close from anterior to posterior. (B) The mucoviscoaerodynamic theory of vocal fold vibration (Titze, 1973) holds that vocal fold vibration can best be explained if the mechanism is viewed as a series of masses (m) linked by spring elements (k). (Redrawn by permission, from Titze [1973] "The Human Vocal Cords: A Mathematical Model, Part I." *Phonetica*, 28, 129–170.)

Source: Delmar/Cengage Learning

inferior to superior (bottom to top) and also *close* from inferior to superior. You might suspect that they would open and close like a door swinging on a hinge, but that is not the case. The folds are an undulating wave of tissue, and it is more appropriate to think of air as bubbling through the adducted folds than of the folds opening and closing as if hinged.

You can see from the first panel of Figure 5-5 that the vocal folds are approximated at the beginning of a cycle of vibration. In the second panel, air pressure from beneath is forcing the folds apart in the inferior aspect. (This makes sense, because that is where the pressure is located.) In the third panel, the bubble of air has moved upward so that the superior portion of the folds is now open, and in panel E you can see that they are closing again. Note that they begin closing at the bottom: They open at the bottom first, and they start closing first at the bottom as well. In the final panel the cycle is complete.

Sustained and Maximum Phonation

Physical systems, such as those encompassing the mechanisms of speech, are rarely employed at maximum output and stress. For instance, we generally do not breathe in maximally or speak using our entire vital capacity, although we are capable of doing this. When clinicians wish to examine whether there is a deficit in a system, one useful technique is to ask the client to perform a test of maximal output for a given parameter. In respiration, such tests would be the examination of vital capacity, inspiratory reserve, and expiratory reserve.

This useful concept may be extended to voicing. If you ask a client to sustain a vowel for as long as he or she can, you are testing not only how well the vocal folds function but also the vital capacity and checking action ability of the person under examination. If the respiratory system is intact, on average an adult female in the 17- to 41-year-old range will be able to sustain the /a/ vowel for approximately 15 seconds, and the male will be able to sustain that vowel for 23 seconds. This function changes with age, increasing through the second decade of life. Generally you may expect the phonation time of children to increase from about 10 seconds at 6 years, but you may be interested in looking at the norms by age as summarized by Kent, Kent, and Rosenbek (1987). Incidentally, did you wonder why males are able to phonate a little longer? If you attributed it to larger vital capacity, you were right.

Another phonation-related task involves maximum duration of the sustained sibilants, /s/ and /z/. Boone (1999) states that individuals are able to sustain these phonemes for approximately the same durations, but that the addition of physical change to the vocal folds (such as vocal nodules) will cause a significant reduction in the duration of the voiced /z/. Males again produce longer fricatives, and the duration increases with age. Clinicians calculate the ratio of s:z duration to aid their decisions. If the two durations are the same. the value is 1.0, whereas as the /z/ duration drops, the ratio increases. The decline in /z/ duration arises from reduced phonatory efficiency caused by swelling (edema). Although the ratio undergoes continual examination for its clinical utility, many studies have substantiated the use of this clinical tool.

vocal fundamental frequency:

primary frequency of vibration of the vocal folds

Titze (1994) has demonstrated that this phase difference in the mucosal wave from inferior to superior is a result of the mass and elasticity of the vocal folds, and that these conditions support continued oscillation by the vocal folds (i.e., the tissue continues to vibrate after the energy has been removed). You can change the tension and mass per unit length to arrive at a given, relatively constant laryngeal tone.

The vocal folds have one primary frequency of vibration, called the **vocal fundamental frequency**, but they produce an extremely rich set of harmonics as well, which are whole-number multiples of the fundamental. These harmonics provide important acoustical information for identification of voiced phonemes. If the vocal folds were simple tuning forks without these harmonics, we would not be able to tell one vowel from another. The complex vibrational mode of the vocal folds is extremely important.

The second mode of vibration of the vocal folds is in the **anteriorposterior** dimension. Whereas the vertical phase difference appears to be consistent in modal vibration, the anterior-posterior mode is less stereotypical. Zemlin (1998) reported that the vocal folds tend to open from posterior to anterior, but that closure at the end of a cycle is made by contact of the medial edge of the vocal fold, with the posterior closing last.

Because the vocal folds offer resistance to air flow, the **minimum driving pressure** of the vocal folds in modal phonation is approximately 3–5 cm H₂O subglottal pressure. If pressure is lower than this, the folds will not be blown apart. This is clinically important, because a client who cannot generate 3-5 cm H₂O and sustain it for 5 seconds will not be able to use the vocal folds for speech. (See the Clinical Note on measurement of subglottal pressure and Figure 5-6.)

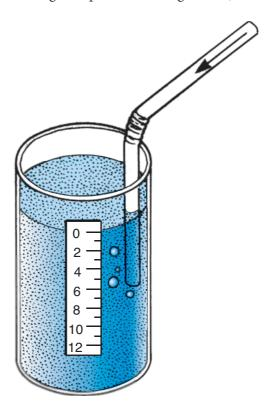

Figure 5-6. A useful clinical tool described by Hixon, Hawley, and Wilson (1982). This portable manometer gives the client feedback concerning respiratory ability and provides the clinician with a measure of function.

Glottal Fry

The second register is known as **glottal fry** but is also known as **pulse** register and Strohbass ("straw bass"). What fry, pulse, and straw bass all allude to is the crackly, "popcorn" quality of this voice. Perceptually, this voice is extremely low in pitch and sounds rough, almost like eggs frying in a pan. Some voice scientists jokingly refer to it as the "I'm sick" voice, as it is the weak, low-pitched voice you might use to explain the reason you cannot come to work today.

Glottal fry is the product of a complex glottal configuration, and it occurs in frequencies ranging from as low as 30 Hz, to 80 or 90 Hz. This mode of vibration requires low subglottal pressure to sustain it (on the order of 2 cm H₂O), and tension of the vocalis is significantly reduced relative to modal vibration, so that the vibrating margin is flaccid and thick. The lateral portion of the vocal folds is tensed, so that there is strong medial compression with short, thick vocal folds and low subglottal pressure. If either vocalis tension or subglottal pressure is increased, the popcornlike perception of this mode of vibration is lost.

In glottal fry the vocal folds take on a secondary, syncopated mode of vibration, such that there is a secondary beat for every cycle of the fundamental frequency. In addition to this syncopation, the vocal folds spend up to 90% of the cycle in approximation. Oscillographic waveforms of modal vibration and glottal fry are shown in Figure 5-7, and the presence of the extra beat may be clearly seen. This should reemphasize the notion that the vocal folds In music, syncopation is the change in accent arising from stressing of a weak beat. In the case of glottal fry, this definition is stretched to accommodate the notion of including a weak beat in the rhythm. Glottal fry appears to include both weak and strong beats.

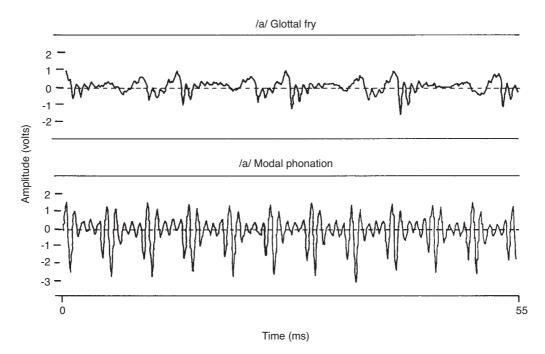

Figure 5-7. Oscillographic comparison of glottal fry (top) and modal phonation for the vowel /a/ (bottom).

Source: Delmar/Cengage Learning

are not simply vibrating at a slower rate than in modal phonation, but are vibrating *differently*.

Falsetto

The third and highest register of phonation, the **falsetto**, also is characterized by a vibratory pattern that varies from modal production. In falsetto, the vocal folds lengthen and become extremely thin and "reedlike." When set into vibration, they tend to vibrate along the tensed, bowed margins, in contrast to the complex pattern seen in other modes of phonation. The vocal folds make contact only briefly, as compared with modal phonation, and the degree of movement (amplitude of excursion) is reduced. The posterior portion of the vocal folds tends to be damped, so that the length of the vibrating surface is decreased to a narrow opening. Contrast this to elevated pitch in modal phonation, which involves *lengthening* the vocal folds.

The perception of falsetto is one of an extremely thin, high-pitched vocal production. The difference between falsetto and modal vibration is not simply one of the frequency of vibration (in the 300 to 600 Hz range). Although it is true that falsetto is the highest register, the modal and falsetto registers overlap.

Whistle Register. There is actually a register above falsetto, known as the whistle register, but it is not apparently a mode of vibration as much as it is the product of turbulence on the edge of the vocal fold. It occurs at frequencies as high as 2500 Hz, typically in females, and sounds very much like a whistle.



Clinical Measurement of Subglottal Air Pressure

Hixon, Hawley, and Wilson (1982) have provided us with an excellent and simple tool to assess the adequacy of subglottal pressure for speech. In their article, the authors recommend marking a cup of water in cm gradations (see Figure 5-6). Place a small pinhole in a flexible soda straw, and put a paper clip over the straw to hold it to the edge of the glass. Fill the glass up to the top centimeter mark.

As you push the straw deeper into the water, it becomes increasingly difficult to blow bubbles in the water through the straw. At the point where the straw is 3 cm below the water line, you must generate 3 cm H₂O of subglottal pressure to make bubbles.

When assessing a client for adequacy of subglottal pressure, you can have the individual begin blowing as you push the straw into the water. The point at which bubbles are no longer is the limit of the individual's pressure ability. This is an excellent therapy tool as well, because it provides a practice device with visual feedback of progress toward respiratory support for speech. Realize that this is a measurement of respiratory ability, which is essential for phonation.

The shift from modal register to glottal fry or falsetto is clearly audible in the untrained voice. If you perform an up-glide of a sung note, reaching up to your highest production, you may hear an audible "break" in the voice as you enter that register. Trained singers learn to smooth that transition so that it is inaudible.

Pressed and Breathy Phonation

There are two variations on modal phonation that we should mention. In **pressed** phonation, medial compression is greatly increased. The product of pressed phonation is an increase in the stridency or harsh quality of the voice, as well as an increase in abuse to the voice. Greater medial compression is translated as stronger, louder phonation, perhaps commanding greater attention. This forceful adduction often results in damage to the vocal fold tissue.

A breathy voice may be the product of the other end of this tension spectrum. If the vocal folds are inadequately approximated, so that the vibrating margins permit excessive airflow between them when in the closed phase, you will hear air escape as a **breathy** phonation. Breathiness is inefficient and causes air wastage, but is not a condition that will damage the phonatory mechanism.

There is a potential danger in the breathy voice, however. The underlying factor keeping the vocal folds from approximating could be any of a number of organic conditions, so that even when the speaker

Puberphonia

During normal development, children undergo a great deal of change during **puberty**, the time in a child's life when he or she becomes capable of reproduction. This occurs between 13 and 15 years of age for boys and between 9 and 16 years of age for girls. Puberty is characterized by rapid muscle development and height and weight gain. The thyroid cartilage and thyroarytenoid are not left out of development. They grow rapidly during this time, although the larynges of boys will grow considerably more than those of girls.

The result of this spurt of laryngeal growth is that the child (typically a boy) will have periods of voice change (mutation) in which his voice breaks down in pitch as he is speaking. This is, of course, a normal result of the changing tissue and the young man's attempt to control it for phonation, but it is nonetheless disturbing. **Puberphonia** refers to the maintenance of the childhood pitch despite having passed through the developmental stage of puberty. It surely represents an attempt to hold something constant during the roller-coaster ride of puberty, but the result is a significant mismatch between the large body of the developing teenaged boy and the high-pitched voice of the prepubescent child. Typically, the young man is speaking in falsetto but is aware of the "lower" voice. Therapy performed over the summer to help the individual alter habitual pitch, in the absence of peer pressures associated with the classroom regimen, is quite effective.

pushes the vocal folds tightly together, air escapes. In this case, a breathy voice may signal the presence of vocal nodules, or even benign or malignant growths such as polyps or laryngeal cancer. In addition, if an individual attempts to overcome the breathy quality caused by nodules or other obstructing pathology, the vocal hyperfunction will result in abuse.

Whispering

Whispering is not really a phonatory mode, because no voicing occurs. This does *not* mean that there are no laryngeal adjustments, but rather that they do not produce vibration in the vocal folds. Prove this to yourself. Exhale forcefully and attend to your larynx, and then on the next forceful exhalation whisper the word Ha! You probably felt the tension in your larynx increased during whispering. In respiration the vocal folds are abducted, but when whispering they must be partially adducted and tensed to develop turbulence in the airstream, and that turbulence is the noise you use to make speech. The arytenoid cartilages are rotated slightly in but are separated posteriorly, so that there is an enlarged "chink" in the cartilaginous larynx. A whisper is *not* voiced, but is strenuous and can cause vocal fatigue. Whispering is not economical, as you can prove to yourself by sustaining production of an /a/ in modal phonation and again in whispered production. You should see quite a difference in maximum duration.

In Chapter 4 we discussed the notion of frequency of vibration. As mentioned earlier in this chapter, the primary frequency of vibration of the vocal folds is called the *fundamental frequency*. This is the number of cycles the vocal folds go through per second, and it is audible. The movement of the vocal folds in air produces an audible disturbance in the medium of air known as **sound**. That sound is transmitted through



Electroglottography

The electroglottograph (EGG) is a useful and nonintrusive instrument for the examination of vocal function. A pair of surface electrodes are placed on the thyroid lamina, typically held in place by an elastic band. An extremely small and imperceptible current is introduced through one electrode, and the impedance (resistance to current flow) is measured at the other electrode. When the vocal folds are approximated during phonation, there is less resistance to flow. The less contact the vocal folds make, the greater the impedance.

This nice arrangement permits researchers to examine at least some aspects of vocal fold function with ease. As you can see from the EGG trace of Figure 5-10, there are marked differences in the duration of vocal fold contact for quiet (A) versus loud (B) speech. For further reading, you may want to review Childers, Hicks, Moore, Eskenazi, and Lalwani (1990).

the air as a wave, with molecules being compressed by movement of the vocal folds.

The interplay of the elasticity and mass of the vocal folds leads them to vibrate in a periodic fashion. However, we have not yet mentioned a final element of phonation, intensity. **Intensity** refers to the relative power or pressure of an acoustic signal, measured in decibels (abbreviated **dB**). In phonation, we may refer to the intensity of voice as **vocal intensity**. Intensity is a direct function of the amount of pressure exerted by the *sound wave* (as opposed to air pressure, as generated by the respiratory system). As molecules vibrate from movement of the vocal folds, the molecular movement exerts an extremely small but measurable force over an area, and that is defined as pressure. The larger the excursion of the vibrating body, the greater the intensity of the signal produced, because air will be displaced with greater force. The next two sections deal with frequency and intensity of vocal fold vibration.

To summarize:

- We must adduct the vocal folds to initiate phonation. This adduction may take several forms, including **breathy**, simultaneous, and glottal attacks.
- Conversational speech naturally encompasses all of these, although overuse of glottal attack in inappropriate contexts may be problematic.
- **Termination** of **phonation** requires abduction of the vocal folds, a process that must occur with the transition of voiced to voiceless speech sounds.
- Sustained phonation may take several forms, depending on the laryngeal configuration.
- Modal phonation will, by definition, characterize most speech.
- Falsetto occupies the upper range of laryngeal function, while **glottal fry** is found in the lower range.
- Vocal fold vibration varies for each of these phonatory modes, and the differences are governed by laryngeal tension, medial compression, and subglottal pressure.
- **Breathy phonation** occurs when there is inadequate medial compression to approximate the vocal folds. Whispering arises from tensing the vocal fold margins while holding the folds in a partially adducted position.

Frequency, Pitch, and Pitch Change

Pitch is the psychological correlate of frequency and is closely related to it: As frequency increases, pitch increases, and as frequency decreases, so does pitch. It is an important element in speech perception. Therefore, we should closely examine the mechanism of pitch change.

intensity: magnitude of sound, expressed as the relationship between two pressures or powers

vocal intensity: sound pressure level associated with a given speech production

pitch: *the psychological (perceptual)* correlate of frequency of vibration

frequency: number of cycles of vibration per second

optimal pitch: the perceptual characteristic representing the ideal or most efficient frequency of vibration of the vocal folds

An octave is a doubling of frequency, so that the octave beginning at 120 Hz will end at 240 Hz, the octave beginning at 203 Hz will end at 406 Hz, and so forth.

The vocal folds are made up of masses and elastic elements that tend to promote oscillation or repeated vibration at a particular frequency. Because of these qualities, the vocal folds will tend to vibrate at the same frequency when mass and elastic elements remain constant. However, the frequency of vibration will change when these characteristics are altered.

There are several important terms with which we should become familiar. Unfortunately, most of these terms refer to perceived pitch when they really should refer to physical **frequency**. Let us take a look at terms optimal and habitual pitch, average fundamental frequency, and range of fundamental frequency.

Optimal Pitch

The term **optimal pitch** is used to refer to the pitch (actually, the frequency) of vocal fold vibration that is optimal or most appropriate for an individual. This frequency of vibration will be the most efficient for a given pair of vocal folds and is a function of the mass and elasticity of the vocal folds. Some voice scientists and clinicians estimate optimal pitch directly from the individual's range of phonation, because it is considered to be approximately one-fourth octave above the lowest frequency of vibration of an individual. Others will estimate it from a cough or throat-clearing, because the frequency of the vibrating vocal folds during throat-clearing will approximate conditions associated with conversational frequency, but without the psychological conditions associated with the use of phonation for communication.

Optimal pitch varies as a function of gender and age. You can expect an adult female to have a fundamental frequency of approximately 212 Hz during a reading task, whereas the optimal fundamental frequency for an adult male will be much lower, around 132 Hz, for the same task. Mean fundamental frequency will tend to be lower for spontaneous speech, and it tends to increase with each decade of life.

The reason for the difference in fundamental frequency between males and females has everything to do with tissue mass and length of the vocal folds. During puberty, males undergo a significant growth of muscles and cartilages, resulting in greater muscle mass in males than in females. The laryngeal product of this growth is the prominent Adam's apple you can see in boys, as well as a significant drop in fundamental frequency arising from the increased mass of the folds (see Figure 5-8). Children will have a fundamental frequency in the vicinity of 300 Hz, but that rapidly changes in both boys and girls during puberty. Take a look at the Clinical Note on puberphonia to see what may occur when the fundamental frequency *does not* change with puberty.

Habitual Pitch

We use the term **habitual pitch** to refer to the frequency of vibration of vocal folds that is habitually used during speech. In the ideal

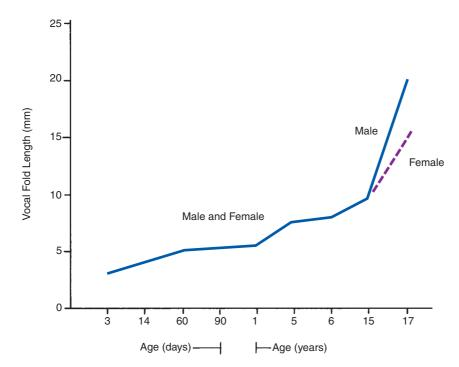

Figure 5-8. Changes in vocal fold length for males and females as a function of age. Note that males and females have essentially the same length of vocal folds until puberty, at which time both genders undergo marked physical development. (Data of Kaplan, 1971.)

Source: Delmar/Cengage Learning

condition, this would be the same as optimal pitch. For some individuals, there are compelling reasons to alter their everyday pitch in speech beyond the range expected for their age, size, or gender. Although the choice to use an abnormally higher or lower fundamental frequency is often not a conscious decision, it will have an effect on phonatory efficiency and effort. When the vocal folds are forced into the extremes of their range of ability, greater effort is required to sustain phonation, and this will result in vocal and physical fatigue. Many different techniques are used to estimate this from a speech sample, including asking the individual to sustain a vowel or sustain a vowel in a spoken word.

Average Fundamental Frequency

The average fundamental frequency of vibration of the vocal folds during phonation may reflect the frequency of vibration of sustained phonation, or some other condition, such as conversational speech. This actually reflects habitual pitch over a longer averaging period, and the use of conversational speech or reading of passages probably more accurately reflects an individual's true average rate of vocal fold vibration than a single vowel sample.

Pitch Range

Pitch range refers to the range of fundamental frequency for an individual and is calculated as the difference between the highest and lowest frequencies. The vocal mechanism is quite flexible and is capable of approximately two octaves of change in fundamental frequency from

the lowest possible frequency to the highest. An individual with a low fundamental frequency of 90 Hz will be able to reach a high of about 360 Hz (octave 1 = 90 Hz to 180 Hz; octave 2 = 180 to 360 Hz). This range is often reduced by laryngeal pathology, such as, for example, vocal nodules. The normal range can be expanded through voice training. Let us examine how we make changes in vocal fundamental frequency, hence in perceived pitch.

Pitch-Changing Mechanism

Fundamental frequency increase comes from stretching and tensing the vocal folds using the cricothyroid and thyrovocalis muscles. Here is the mechanism of this change.

Laryngeal development

In Chapter 8 we will discuss the development of the larynx in the context of swallowing, but let us discuss some specific laryngeal changes that arise from birth to puberty. At birth, the vocal folds are approximately 4 mm long, as opposed to the adult length of between 12 and 15 mm. If you look at Figure 5-8, you can see the steady progression of vocal fold length as the individual develops. If you look now at the data of Kazarian et al. (1978), you can see the lifespan development (Figure 5-9). Pay special attention to changes that occur between 11 and 16 years, when puberty begins. The vocal folds of both males and females increase in length, but that of males become much longer. Take a look at Kent's (1976) plot of the vocal

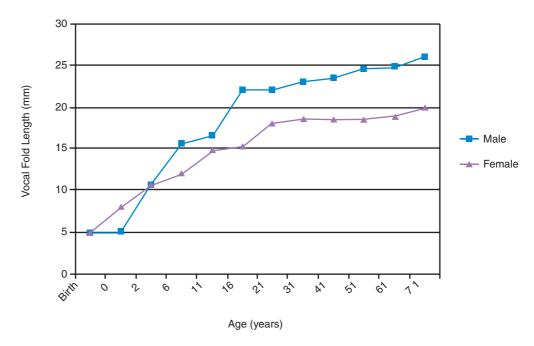

Figure 5-9. Length change of the vocal folds over the lifespan for males and females. (Drawn from the data of Kazarian, A. G., Sarkissian, L. S., & Isaakian, D. G. (1978). Length of the human vocal folds by age. Zhurnal Eksperimentalnoi Klinicheskoi Meditsiny, 18, 105–109.)

fundamental frequency of males and females from birth to adulthood (Figure 5-10), and you can clearly see the effect of this change. The fundamental frequency (denoted as f_0) tends to stabilize in adulthood. As you can see from this figure, when you spread out the adult range, males undergo a gradual increase in f_0 after age 50 or so, while females hold quite steady throughout life. You will also see that the average male f₀ is around 130 Hz at 20 years, increasing to about 140 Hz at 80 years of age. Females, on the other hand, hold steady at around 190 Hz throughout adult life.

In Chapter 4 we discussed the importance of a viable respiratory source for phonation. It should not surprise you, then, to know that as our respiratory function matures our ability to sustain phonation increases as well. Kent (1994) demonstrated that males and females both show a rather steady increase in the ability to sustain phonation. At 3 years of age a child can sustain a vowel for around 7 seconds, but that ability climbs by about 1.4 seconds per year through young adulthood (till around 17 years of age). By 17, an adolescent should be able to sustain a vowel for 26 seconds or so, although the variability in function is quite large at all ranges.

Tension, **Length**, **and Mass**. The changeable elements of the vocal folds are tension, length, and mass. We cannot actually change the mass of the vocal folds, but we can change the mass per unit length by spreading the muscle, mucosa, and ligament out over more distance. We can also change the tension of the vocal folds by stretching them tighter or relaxing them. Both of these changes arise from elongation.

When the cricothyroid muscle is contracted, the thyroid tilts down, lengthening the vocal folds and increasing the fundamental frequency. When the tension on the vocal folds is increased, the natural frequency of vibration will increase.

The thyrovocalis is a tenser of the vocal folds as well, because contraction of this muscle will pull both cricoid and thyroid closer The natural frequency of vibration refers to the frequency at which a body vibrates given the mass, tension, and elastic properties of the body.

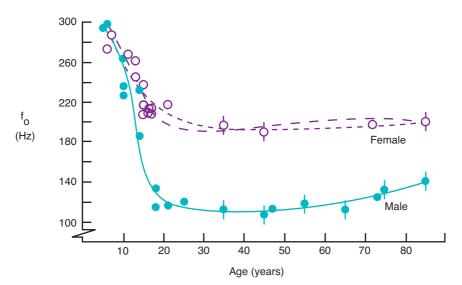

Figure 5-10. Fundamental frequency change over the lifespan for males and females.

Source: Note. Adapted from Reference Manual for Communicative Sciences and Disorders: Speech and Language (p. 160), by R.D. Kent, 1994, Austin, TX: PRO-ED. Copyright 1994 by PRO-ED, Inc. Adapted with permission.

See Chapter 12 for a discussion of the muscle spindle.

together, an action opposed by the simultaneously contracted cricothyroid. This tensing process must be opposed by contraction of the posterior cricoarytenoid, although it is not classified as a tenser of the vocal folds. The posterior cricoarytenoid is invested with **muscle spindles**, structures responsible for monitoring and maintaining tonic muscle length. As the length of this muscle changes, its length may be reflexively controlled to compensate for the stretching force on the vocal folds.

These tensers tend to operate together, but for slightly different functions. It is currently believed that the cricothyroid contracts to approximate the degree of tension required for a given frequency of vibration. The thyrovocalis appears to fine-tune this adjustment. That is, the cricothyroid makes the gross adjustment, and the thyrovocalis causes the fine movement.

We have still not dealt with mass changes. As the mass of a vibrating body decreases, frequency of vibration will increase. The mass of the vocal folds is constant, because to actually increase or decrease mass would require growth of tissue or atrophy, and neither of which occurs quickly. Instead, the mass is rearranged by lengthening. When the vocal folds are stretched by contraction of the tensers, the mass of the folds will be distributed over a greater distance, thus reducing mass per unit length.

The effect of the lengthening and tensing actions is to make vocal folds longer and thinner in appearance. Interestingly, there is evidence that the vocal folds do not lengthen continuously as fundamental frequency increases, but rather that, at some point near or in the falsetto range, the vocal folds again begin to shorten as frequency increases (Nishizawa, Sawashima, & Yonemoto, 1988). Others have found that increased medial compression may effectively shorten the vibrating surface, increasing frequency (Van den Berg & Tan, 1959).

Lowering fundamental frequency requires the opposite manipulation. As mass per unit length increases and tension decreases, fundamental frequency will decrease. We **relax** the vocal folds by shortening them, moving the cricoid and thyroid closer together in front. This process is achieved by contraction of the thyromuscularis. When it contracts, the vocal folds are relaxed and shortened so that they become more massive and less tense. It appears that there is help from some of the suprahyoid musculature that indirectly pulls up on the thyroid cartilage, shortening the vocal folds by distancing the thyroid from the cricoid.

Subglottal Pressure and Fundamental Frequency. There are also changes in subglottal pressure that must be reckoned with. *Increasing pitch* requires increasing the tension of the system, thereby increasing the glottal resistance to airflow. If airflow is to remain constant through the glottis, pressure must increase. It appears, however, that the increases in subglottal pressure are a *response* to the increased tension required for frequency change rather than its *cause*. Subglottal pressure does increase, but by itself has little effect on frequency change. It is a delicate balancing act that we perform.

To summarize:

- **Pitch** is the psychological correlate of frequency of vibration, although the term has come into common usage when referring to phenomena associated with the physical vibration of the vocal folds.
- **Optimal pitch** refers to the frequency of vibration that is most efficient for a given pair of vocal folds, and habitual pitch is the frequency of vibration habitually used by an individual.
- The **pitch range** of an individual will span approximately two octaves, although it will be reduced by pathology and may be increased through vocal training.
- Changes in **vocal fundamental frequency** are governed by the tension of the vocal folds and their mass per unit length.
- Increasing the length of the vocal folds will increase vocal fold tension as well as decrease the mass per unit area. This will increase the fundamental frequency.
- The **respiratory system** will respond to increased vocal fold tension with increased subglottal pressure, so that pitch and subglottal pressure tend to covary.
- Increased subglottal pressure is a response to increased vocal fold tension.

Intensity and Intensity Change

Just as pitch is the psychological correlate of frequency, **loudness** is the psychological correlate of intensity. Intensity (or its correlate, sound pressure level) is the physical measure of power (or pressure) ratios, but loudness is how we perceive power or pressure differences. As with pitch, there is a close relationship between loudness and intensity.

To increase vocal intensity of vibrating vocal folds, one must somehow increase the vigor with which the vocal folds open and close. In sustained phonation, the vocal folds move only as a result of the air pressure beneath them and the flow between them. Subglottal pressure and flow provide the energy for this vocal engine, so to increase the intensity or strength of the phonatory product we will have to increase the energy that drives it. We increase subglottal pressure to increase vocal intensity. To prove this to yourself, do the following. You need to feel what you do to produce loud speech. You may be in a quiet setting right now and you really may not want to yell, but that is fine. Pay attention to your lungs and larynx as you prepare to yell as loudly as you can to someone across the room. Without even yelling, you should have been able to feel your lungs take in a large charge of air, and you should have also felt your vocal folds tighten up. These are the two steps of significance for increasing vocal intensity: increased subglottal pressure and medial compression.

Subglottal pressure and increased medial compression vary together, but the causal relationship is better established for vocal intensity than for the tension-pressure relationship for pitch. For intensity to increase, the energy source must also increase, so subglottal pressure must rise. To explain the effect that medial compression has on vocal intensity requires a return to the discussion of a cycle of vocal fold vibration.

We can break a cycle of vibration into stages, such as an **opening stage**, in which the vocal folds are opening up; a **closing stage**, in which the vocal folds are returning to the point of approximation; and a **closed stage**, in which there is no air escaping between the vocal folds (see Figures 5-11 and 5-12). In modal phonation at conversational intensities, it has been found that the vocal folds spend about 50% of their time in the opening phase, 37% of the time in the closing phase, and 13% of the cycle completely closed. When the vocal folds are tightly adducted for increased vocal intensity, they tend to return to the closed position more quickly and to stay closed for a longer period of time.

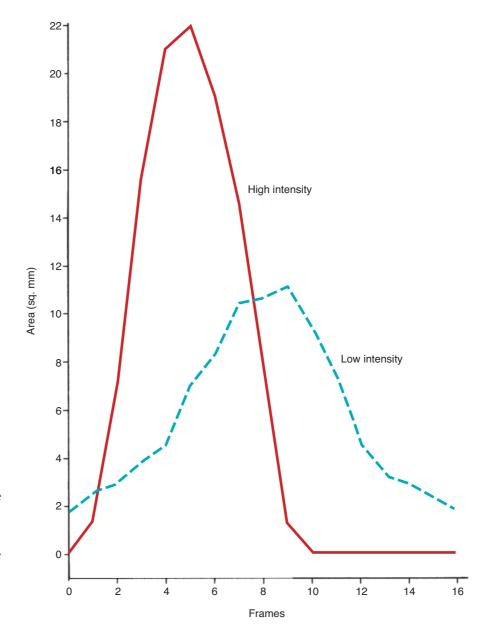

Figure 5-11. Effect of vocal intensity on vocal fold vibration. During low-intensity speech the opening and closing phases occupy most of the vibratory cycle, as revealed in the area of the glottis. During high-intensity speech the opening phase is greatly compressed, as is the closing phase, while the time spent in the closed phase is greatly increased. (Data from Fletcher, 1950.)

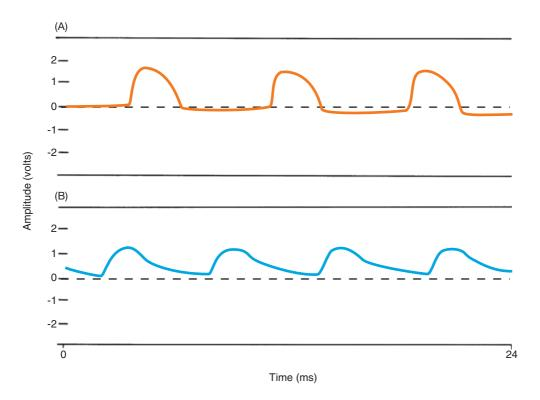

Figure 5-12. Effect of vocal intensity, as shown through electroglottographic trace. The electroglottograph measures impedance across the vocal folds, and the peak represents the closed phase of the glottal cycle. (A) Conversational-level sustained vowel. (B) High-level sustained vowel. Source: Delmar/Cengage Learning

The opening phase reduces to approximately 33%, while the closed phase increases to more than 30%, depending on the intensity increase.

The concept you should retain is this: To increase vocal intensity, the vocal folds are tightly compressed, it takes more force to blow them open, they close more rapidly, and they tend to stay closed because they are tightly compressed. This is the *cause* side of the equation. The effect portion is that, because so much energy is required to hold the folds in compression, the release of the folds from this condition is markedly stronger. Each time the folds open, they do so with vigor, producing an explosive compression of the air medium. The harder that eruption of the vocal folds is, the greater is the amplitude of the cycle of vibration. Remembering that as the amplitude of the signal increases, so does the intensity, you will recognize the increase in intensity between the two panels of Figure 5-13.

The two waveforms in Figure 5-13 are different in intensity, but not in frequency. The time between the cycles is exactly the same, so the frequency must be the same. From this comes a very important point: Intensity and frequency are controlled independently, and you can increase intensity without increasing frequency. Here is the paradox. Increases in intensity and fundamental frequency depend upon the same basic mechanism (tension/compression and subglottal pressure), so it is difficult to increase intensity without increasing pitch,

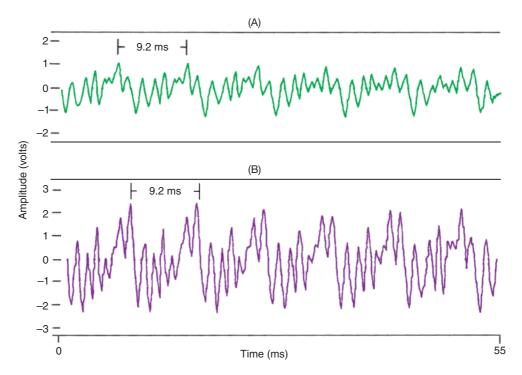

Figure 5-13. Oscillogram of sustained vowel at two vocal intensities. (A) Sustained vowel at conversational level. (B) Sustained vowel at increased vocal intensity. Although the vocal intensity increases, the period of each cycle of vibration remains constant at 9.2 milliseconds.

Source: Delmar/Cengage Learning

but trained or well-controlled speakers can do this. The tendency is for frequency and intensity to increase together, which is a natural process that you can demonstrate to yourself. Find a place where you can shout, and then say a word before shouting it. Your pitch will most certainly go up when you shout, unless you try very hard to avoid it.

The relationship between subglottal pressure and the actual sound pressure level output of the vocal folds depends on the speaker. However, it appears that for every doubling of subglottal pressure, there is an increase of between 8 and 12 decibels in vocal intensity.

In summary:

- Vocal intensity refers to the increase in sound pressure of the speech signal.
- To increase vocal intensity of phonation, a speaker must increase medial compression through the muscles of adduction.
- This increased adductory force requires greater subglottal **pressure** to produce phonation and forces the vocal folds to remain in the closed portion of the phonatory cycle for a longer period of time.
- The increased **laryngeal tension** required for increasing intensity can also increase the vocal fundamental frequency, although the trained voice is quite capable of controlling fundamental frequency and vocal intensity independently.

CLINICAL CONSIDERATIONS

The phonatory mechanism is extraordinarily sensitive to the physical well-being of a speaker. When individuals are ill, their voices often get weak and, in the case of upper respiratory problems, "rough." Diseases that weaken individuals also tend to compromise phonatory effort, so that the voice weakens in intensity, and pitch range is reduced. Increasing muscle tension for pitch and intensity variation requires work, and illness tends to reduce the ability to exert such forces. A number of neuromuscular diseases have been shown to affect phonation, and many methods of measuring phonatory stability and ability have gained clinical acceptance.

Frequency perturbation is a measure of cycle-by-cycle variability in phonation. Perturbation, or vocal jitter, provides an exquisite index of muscle tone and stability but requires instrumentation for measurement. The client is asked to sustain a vowel as steadily as possible while it is recorded on computer. Following this, the computer program measures each cycle of vibration and calculates how closely each cycle corresponds to the next in duration. The computer measures the duration of the first cycle (e.g., 10.2 ms), and subtracts it from that of the next cycle (e.g., 10.4 ms) and stores that number. It performs this for all succeeding cycles of vibration and calculates the average of the (unsigned) differences as compared with the average period of vibration. The resulting **percent of perturbation** (or percent jitter) is an indication of how perfectly this imperfect system is oscillating. The broad rule of thumb is that variation in excess of 1–2% will be perceived as hoarse. This is a good measure of client change over time and a less effective means of comparing between clients.

This measure has been shown to be sensitive to a number of characteristics. Individuals who are more physically fit will have lower perturbation values than those who are not. Individuals with **neuromotor dysfunction** (neurological conditions that affect motor function) will have higher perturbation than healthy individuals. Increased mass (such as vocal nodules) will increase perturbation, while therapy to reduce the mass will result in a decrease in the jitter.

More prosaic measures do not require this degree of instrumentation, but nonetheless provide insight into phonatory function. The process of assessment often requires us to stress the system under examination so that its weakness can be seen with relation to normal abilities. (Kent, Kent, and Rosenbek [1987] provided an excellent overview of methods of stressing the phonatory system.) As mentioned earlier, maximum phonation time refers to the duration an individual is capable of sustaining a phonation. Sustained phonation provides an index of phonatory-plus-respiratory efficiency. You can examine the respiratory system by itself, to determine the ability of your client to sustain expiration in the absence of voicing, and have some confidence that length and steadiness of a sustained vowel are an indicator of laryngeal function.

Another time-honored measure is diadochokinetic rate. Oral diadochokinesis refers to the alternation of articulators (you may vocal jitter: cycle-by-cycle variation in fundamental frequency of vibration

hear it referred to as alternating motor rate as well). Specifically, it is the number of productions of a single or multiple syllables an individual produces per second. This is an excellent tool for assessing the articulators (the topic of Chapters 6 and 7), but also helps the assessment of the coordination of phonatory and articulatory systems.

As mentioned earlier pathological conditions often have an impact on vocal range and vocal intensity. For instance, the presence of vocal nodules may reduce an individual's vocal range from two octaves to one-half octave or less, and the breathy component will have a real impact on vocal intensity. Similarly, physical weakness may limit a client's ability to exert effort for either pitch or vocal intensity change.

The exquisitely sensitive vocal mechanism is an excellent window to the health and well-being of a client, as you will find in your advanced studies of voice.

LINGUISTIC ASPECTS OF PITCH AND INTENSITY

Pitch and intensity play significant roles in the suprasegmental aspects of communication. Suprasegmental elements are the parameters of speech that are above the segment (phonetic) level. This term generally refers to elements of **prosody**, the system of stress used to vary meaning in speech. The prosodic elements include pitch, intonation, loudness, stress, duration, and rhythm; these elements not only convey a great deal of information concerning emotion and intent but also provide information that can disambiguate meaning. Even though it is not

suprasegmental: parameters of speech that include prosody, pitch, and loudness changes for meaning

prosody: the system of stress used to vary the meaning in speech



Prosody and Neuromuscular Disorder

The prosodic element of speech can be a window to speech physiology in neuropathology. *Prosody* is the combination of changes in fundamental frequency, vocal intensity, and duration that produce linguistically relevant intonation and stress characteristics. When the neuromuscular system is compromised, prosody may be affected. When muscle tone increases (hypertonus) due to spasticity, the individual may demonstrate prosody characterized by even and equal stress with inappropriately high vocal intensity on each syllable or word, in combination with a harsh phonatory quality.

When an individual has ataxic signs from cerebellar damage, she will have disrupted prosody from the discoordination of respiratory, phonatory, and articulatory systems. Speech syllable timing will be defective, and the control of phonatory elements will be seriously deficient.

In many of the hyperkinetic dysarthrias, the element of speech control is overridden by movements of speech structures that are involuntary and uncontrollable. In these cases, prosody will be seriously affected, as the articulatory or phonatory is interrupted by spontaneous movements.

the purpose of an anatomy text to delve into these suprasegmental elements, pitch and intensity play such a heavy role that we should at least glance at them.

Intonation refers to the changes in pitch during speech, whereas stress refers to syllable or word emphasis relative to an entire utterance. For example, say the following sentence out loud: "That's a cat." You end it with a falling *intonation* and put more *stress* on "that's" than on "a" or "cat." To a large extent, these elements both arise out of variation in vocal intensity and fundamental frequency. Intonation may be considered the melodic envelope that contains the sentence and may serve to mark the sentence type. Generally, statements tend to have falling intonation at the end; questions tend to have rising intonation. Figure 5-14 shows traces of the fundamental frequency for the productions of "Bev bombed Bob." and "Bev bombed Bob?" If you say these two sentences, you can hear for yourself the changes that are so strong in the second sentence. Hirano, Ohala, and Vennard (1969) used this sentence contrast to show that the lateral cricoarytenoid, thyrovocalis, and cricothyroid were all quite active in making these rapid laryngeal adjustments.

Stress helps punctuate speech, providing emphasis to syllables or words through both intensity and frequency changes. To increase stress, we increase fundamental frequency and intensity by increasing subglottal pressure, medial compression, and laryngeal tension. As you will remember from our earlier discussion, changes in both frequency and intensity involve adjustments of these variables. We capitalize on the fact that both intensity and fundamental frequency vary together, so stressed syllables or words will show changes in both. If you look at the pitch and intensity traces of Figure 5-15, you can see how they vary together.

The musculature involved in stress is not unlike that of intonation, although we must factor in the increase in subglottal **intonation:** the melody of speech, provided by variation of the fundamental frequency during speech

stress: the product of relative increase in fundamental frequency, vocal intensity, and duration

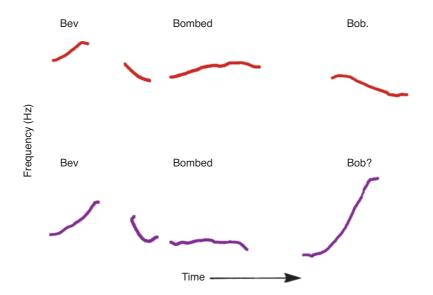

Figure 5-14. Fundamental frequency fluctuation for declarative statement and question form. Note the difference in falling and rising intonation between these two sentence forms.

Source: Delmar/Cengage Learning

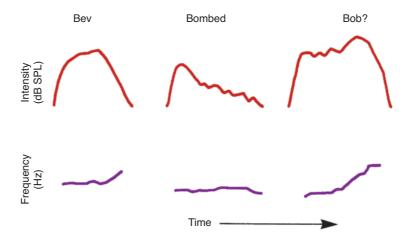

Figure 5-15. Fundamental frequency and intensity changes during production of a question form.

monopitch: without variation in vocal pitch (the perception of frequency)

monoloud: without variation in vocal loudness (the perception of vocal intensity)

pressure. The changes in fundamental frequency will be to the order of 50 Hz (Netsell, 1973), governed by the lateral cricoarytenoid, the thyrovocalis, and the cricothyroid. The changes in subglottal pressure will be small but rapid, or pulsatile (Hixon, 1973). Because they require bursts of increased expiratory force, they will be driven by expiratory muscles.

Although stress and intonation are not essential for communication, they *are* essential for naturalness. Clearly you can speak in a monopitch (unvarying vocal pitch) or monoloud voice (unvarying vocal loudness), but the effect is so distracting that it certainly interferes with communication. You may find individuals with neurological impairments who show both of these characteristics. Treatment directed toward increasing muscular effort at points requiring stress will greatly enhance the naturalness of speech, because increasing vocal effort at these points will inevitably increase both fundamental frequency and vocal intensity.

THEORIES OF PHONATION

The history of theories of vocal fold vibration is long and colorful, leading certainly from Helmholtz of the 1800s to the present. Although it has long been known that the vocal folds are the source of voicing, only recently did we develop an understanding of the mechanism of phonation, and refinements continue. Certainly, the underlying principles discussed in this chapter are broadly accepted, although it has not always been so.

As discussed earlier, the myoelastic-aerodynamic theory of phonation states that vibration of the vocal folds depends on the elements embodied in the name of the theory. The myoelastic element is the elastic component of muscle (myo = muscle) and the associated soft tissues of the larynx, and the aerodynamic component is that of the airflow and pressure through this constricted tube.

Laryngeal Stridor

Laryngeal stridor refers to a harsh sound produced during respiration. The sound is associated with some obstruction in the respiratory passageway and is always a sign of dysfunction. Stridor may arise from a growth in the larynx or trachea causing turbulence during respiration, or it may arise from the vocal folds. If the vocal folds are paralyzed in the adducted position (abductor paralysis), they will not only obstruct the airway but will also vibrate as the air of inspiration passes by them. In this case, the harsh sound will be referred to as inhalatory stridor. You may want to imitate this in yourself so that you will come to recognize this sign of obstruction. Phonate while breathing out, and then, without abducting your vocal folds, force your inspiration through the closed vocal folds. You will notice not only a harsh sound but also the extreme difficulty of inhaling through an obstruction, pressure to produce phonation, and this forces the vocal folds to remain in the closed portion of the phonatory cycle for a longer time. The increased laryngeal tension will increase the vocal fundamental frequency as well, although the fundamental frequency and vocal intensity may be controlled independently.

Van den Berg (1958) recognized that the combination of tissue elasticity, which causes the vocal folds to return to their original position after being distended, and the Bernoulli effect, which helps promote this return by dropping the pressure at the constriction, could account for the sustained vibration shown in even a cadaverous specimen provided with an artificial source of expiratory charge.

Work by Hirano and Kakita (1983) and expanded by Titze (1994) has sought to explain how complex acoustic output can come from a simple oscillator such as the vocal folds. We have long recognized that the vocal folds are not simple oscillators, but rather undulate in the modes discussed earlier. Titze recognized that this complex vibration arises from the loosely bound masses associated with the membranous **cover** of the vocal folds (the epithelium and superficial layer of the lamina propria) and the **body** of the vocal folds (the intermediate and deep layers of lamina propria and thyrovocalis muscle). The loosely bound elastic tissue supports oscillation, and viewing the soft tissue as an infinite (or at least uncountable) number of masses reveals that a very large number of modes of vibration is possible. This discussion in no way does justice to the elegance of this theory, and we recommend that you take time for the exceptionally readable work of Titze.

The phonatory mechanism is an important component of the speaking mechanism, providing the voiced source for speech. It is time for us to see what happens to the voice source after it leaves the larynx. See Chapter 6 for a continuation of this story.

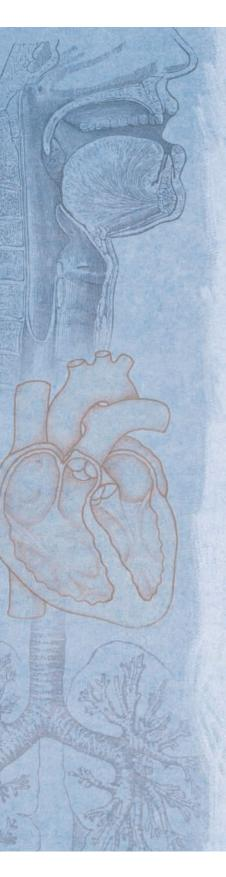

CHAPTER SUMMARY

Phonation is the product of vibrating vocal folds within the **larynx**. The vocal folds vibrate as air flows past them, capitalizing on the Bernoulli phenomenon and tissue elasticity to maintain phonation. The interaction of subglottal pressure, tissue elasticity, and constriction within the airflow caused by the vocal folds produces sustained phonation as long as **pressure**, flow, and **vocal fold approximation** are maintained.

The larynx is an important structure for a number of **nonspeech** functions as well, including coughing, throat-clearing, and abdominal **fixation**. The degree of muscle control during phonation is greatly increased, however, because the successful use of voice requires careful attention to vocal fold tension and length.

Adduction takes several forms, including breathy, simultaneous, and glottal attacks, and termination of phonation requires abduction of the vocal folds. **Sustained phonation** depends on the laryngeal configuration. The **modal pattern** of phonation is most efficient, capitalizing on the optimal combination of muscular tension and respiratory support for the vocal folds. The **falsetto** requires increased vocal fold tension, and glottal fry demands a unique glottal and respiratory configuration. Each of these modes of vocal fold vibration is different, and the variations are governed by laryngeal tension, medial compression, and subglottal pressure. Breathy phonation occurs when there is inadequate medial compression to approximate the vocal folds, and whispering results from tensing the vocal fold margins while holding the folds partially adducted.

Pitch is the psychological correlate of the **frequency** of vibration, and **loudness** is the correlate of **intensity**, although both of the terms pitch and intensity have been used to represent physical phenomena. **Optimal pitch** is the most efficient frequency of vibration for a given pair of vocal folds, and **habitual pitch** is the frequency of vibration used by an individual habitually. The pitch range of an individual will span approximately two octaves but can be reduced by pathology or increased through vocal training.

Vocal fundamental frequency changes are governed by vocal fold tension and mass per unit length. To increase fundamental frequency, we increase the **length** of the vocal folds, which will increase the **tension** of the vocal folds and decrease the **mass per unit length**. To compensate for increased tension, subglottal pressure will increase.

Medial compression is increased to produce an increase in vocal intensity of phonation, and this is performed largely through the muscles of adduction. Increased **adductory force** requires greater subglottal pressure to produce phonation, and this forces the vocal folds to remain in the closed portion of the phonatory cycle for a longer time. The **increased laryngeal tension** will increase the vocal fundamental frequency as well, although the fundamental frequency and vocal intensity may be controlled independently.

END NOTE: MECHANICS OF VIBRATION

You are already familiar with the notion that things are capable of vibrating, because you have undoubtedly set a ruler into vibration on your desktop, or plucked a guitar string. When a physical body is set into vibration, it tends to continue vibrating (that is, oscillating), and that vibration tends to continue at the same rate.

Let us examine why a body tends to oscillate. If you have a guitar, pluck one of the strings. As you listen to the twang of the string, you will notice that it continues vibrating for quite a while before finally quieting down. The tone produced remains at about the same pitch throughout the audible portion of its vibration.

The actual process of vibration is determined by a lawful interplay of the elastic restoring forces of a material, the stiffness of the material, and the inertia, a quality of its mass. Elasticity is that property of a material that causes it to return to its original shape after being displaced. **Stiffness** refers to the *strength* of the forces within a given material that restore it to its original shape on being distended. **Inertia** is the property of mass dictating that a body in motion tends to stay in motion. If we discuss the vibration of the guitar string in detail, the interaction of these elements may become clearer. Look at Figure 5-16 as we discuss this.

In the first panel of Figure 5-16, the guitar string is at its resting point. At this point, all forces are balanced. Next, the string is being displaced by someone's finger. This displacing force is distending the string. In the next panel, the string has been released and is moving toward its starting point. This is a direct result of the restoring forces of

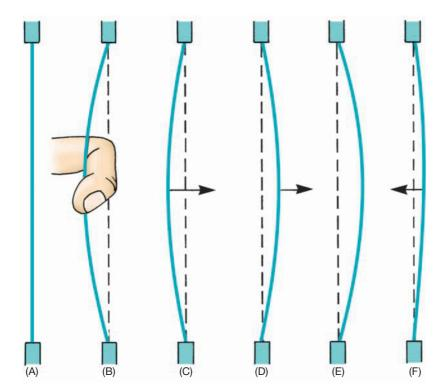

Figure 5-16. A guitar string illustrates oscillation. (A) The string is at rest. (B) A finger forces the string into displacement. (C) The string is released and its elastic elements cause it to return toward the rest position. (D) The string overshoots the rest position because of its inertia. (E) The string reaches the extreme point of its excursion past the rest position. (F) Elastic forces within the string cause the string to return toward the rest position.

the elastic material. The elastic qualities of the material from which the string is made and the stiffness of that material determine the efficiency with which the string returns.

In panel D, when the string reaches the midpoint, it is moving too fast to stop and sails on by that midpoint even though it is the point of equilibrium. This is similar to when you push someone in a swing, the swing does not simply return to the point of rest and stop, but rather overshoots that point. The reason the string travels past the point of rest is that it has mass. It takes energy to move mass and it takes energy to stop it once it has started moving. The string will not only return to its original resting position, due to elastic restoring forces, but will fly past that position due to the inertia associated with moving the mass of the object. In panel E, the string eventually stops moving because it is now being distended in the opposite direction. The energy you expended in the first distension has now been translated into an opposite distortion as a result of inertia. In the final panel, the string may begin its return trip toward the starting point, but it will once again overshoot that point because of inertia.

If you had set a pencil into vibration instead of a string and we had moved a sheet of paper in front of it as it vibrated, it might have drawn a picture something like that shown in Figure 5-17, which depicts the periodic motion of a vibrating body. This picture is a graphic representation of the vibration of that object. The drawing represents a waveform, which is the representation of displacement of a body over time, and displays what the pencil or string was doing as it vibrated.

This waveform is **periodic**. When we say that vibration is periodic, we mean that it repeats itself in a predictable fashion. If it took the ruler 1/100 of a second to move from the first point of distension back to that point again, it will take 1/100 of a second to repeat that cycle if it is vibrating periodically.

Moving from one point in the vibratory pattern to the same point again defines one **cycle** of vibration, and the time it takes to pass through one cycle of vibration is referred to as the **period**. In our example, the

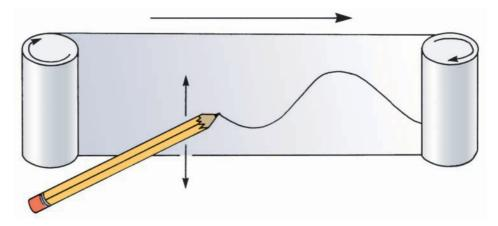

Figure 5-17. Periodic motion of a vibrating body graphically recorded.

period of vibration was 1/100 second, or 0.01 second. Frequency refers to how often something occurs, as in the frequency with which you shop for groceries (e.g., two times per month). The frequency of vibration is how often a cycle of vibration repeats itself, which, in our example, is 100 times per second. Frequency and period are the inverse of each other, and that relationship may be stated as f = 1/T or T = 1/f. That is, frequency (f) equals 1 divided by period (T for "Time"). For our example, frequency = 1/0.01 second. If you will take a moment with your calculator, you will find that this calculation gives a result of 100.

Because frequency refers to the repetition rate of vibration, we speak of it in terms of number of cycles per second. The pencil vibrated with a frequency of 100 cycles per second, but shorthand notation for cycles per second is Hertz (Hz), after Heinrich Hertz. When we set the pencil into vibration, it vibrated with a period of 0.01 seconds and a frequency of 100 Hz.

We said that frequency of vibration in a body was governed by the elasticity, stiffness, and mass. If you had added a large weight to the guitar string, it would have vibrated slower. As mass increases, frequency of vibration decreases.

If you were to make the string stiffer, it would vibrate more rapidly. Increased stiffness would drive the string to return to its point of equilibrium at a faster rate, increasing the frequency of vibration.



CHALLENGE

- Test your knowledge with a game of Concentration.
- Review important terminology using the Flash Cards.
- Take a Practice Quiz to help reinforce major concepts discussed in Chapter 5.

STUDY QUESTIONS

1.	1 is the pr	is the process of capturing air within the thorax to provide	
	the muscles with a structure against w	hich to push or pull.	
2.	2. In attack	, the vocal folds are adducted prior to initiation of	
	expiratory flow.		
3.	3. In attack	, the vocal folds are adducted after the initiation of	
	expiratory flow.		
4.	4. In attack	, the vocal folds are adducted simultaneous with	
	the initiation of expiratory flow.		
5.	During modal phonation, the vocal folds will open from		
	(inferior/superior) to	(inferior/superior). The folds will close	
	from (in	ferior/superior) to	
	(inferior/superior).		

6.	The minimum subglottal driving pressure for speech is cm H_2O .
7.	In the mode of vibration known as, the vocal folds vibrate at a much lower rate than in modal phonation, and the folds exhibit a syncopated vibratory pattern.
8.	In the mode of vibration known as, the vocal folds lengthen and become extremely thin and "reedlike."
9.	Presence of vocal nodules or other space-occupying laryngeal pathology may result in phonation.
10.	To increase vocal intensity, one must (increase/decrease) subglottal pressure and (increase/decrease) medial compression.
11.	To increase vocal fundamental frequency, one must vocal fold tension by (lengthening/shortening) the vocal folds.
12.	refers to the pitch of phonation that is most appropriate for
	an individual.
13.	refers to the vocal pitch that is habitually used during speech.
14.	As vocal intensity increases, the closed phase of the vibratory cycle (increases/decreases).
15.	We had occasion to record the speech of an individual with a maxillary fistula secondary to squamous cell carcinoma. The cancerous condition had required removal of part of her maxilla, which meant that the oral cavity was continuous with the nasal

cavity. While working with the physician who was fitting her for an oral prosthesis, we recorded her speech, only to find that when speech was produced with the open fistula, the fundamental frequency was highly irregular, but became regular again when the oral prosthesis was in place. What could be the link between the vocal folds and the oralnasal communication?

STUDY QUESTION ANSWERS

- 1. ABDOMINAL OR THORACIC FIXATION is the process of capturing air within the thorax to provide the muscles with a structure against which to push or pull.
- **2.** In **GLOTTAL** attack, the vocal folds are adducted prior to initiation of expiratory flow.
- 3. In BREATHY attack, the vocal folds are adducted after the initiation of expiratory flow.
- **4.** In **SIMULTANEOUS** attack, the vocal folds are adducted simultaneous with the initiation of expiratory flow.
- 5. During modal phonation, the vocal folds will open from INFERIOR to SUPERIOR. The folds will close from INFERIOR to SUPERIOR.
- **6.** The minimum subglottal driving pressure for speech is 3-5 cm H_2O .
- 7. In the mode of vibration known as GLOTTAL FRY, the vocal folds vibrate at a much lower rate than in modal phonation, and the folds exhibit a syncopated vibratory pattern.
- 8. In the mode of vibration known as FALSETTO, the vocal folds lengthen and become extremely thin and "reedlike."
- 9. Presence of vocal nodules or other space-occupying laryngeal pathology may result in BREATHY phonation.
- 10. To increase vocal intensity, one must INCREASE subglottal pressure and INCREASE medial compression.



- 11. To increase vocal fundamental frequency, one must INCREASE vocal fold tension by LENGTHENING the vocal folds.
- 12. OPTIMAL PITCH refers to the pitch of phonation that is most appropriate for an individual.
- 13. HABITUAL PITCH refers to the vocal pitch that is habitually used during speech.
- **14.** As vocal intensity increases, the closed phase of the vibratory cycle **INCREASES**.
- **15.** The vocal folds vibrate as a function of the transglottal pressure drop: The subglottal pressure is higher than the supraglottal (oral) pressure, so air flows through the glottis and the vocal folds vibrate. When the fistula was unoccluded, the transglottal pressure drop increased markedly, making control of the vocal folds difficult and causing the aperiodicity we saw. We have seen the same phenomenon in individuals with neurological diseases such as multiple sclerosis. In that case, we saw increased aperiodicity as a function of open vowel position, but the principle still holds.

REFERENCES

Adair, R. K. (1995). The physics of baseball. *Physics Today*, 48 (5), 26–31.

Adair, R. K. (2002). The physics of baseball (3rd ed.). New York: HarperCollins.

Aronson, A. E. (1985). Clinical voice disorders. New York: Thieme.

Baer, T., Sasaki, C., & Harris, K. (1985). Laryngeal function in phonation and respiration. Boston: College-Hill Press.

Baken, R. J., & Orlikoff, R. F. (1999). Clinical measurement of speech and voice (2nd ed.). San Diego, CA: Singular Publishing Group.

Bateman, H. E., & Mason, R. M. (1984). Applied anatomy and physiology of the speech and hearing mechanism. Springfield, IL: Charles C. Thomas.

Bless, D. M., & Abbs, J. H. (1983). Vocal fold physiology. San Diego, CA: College-Hill

Boone, D. R. (1999). The voice and voice therapy. Englewood Cliffs, NJ: Prentice-Hall.

Broad, D. J. (1973). Phonation. In F. D. Minifie, T. J. Hixon, & F. Williams (Eds.), Normal aspects of speech, hearing, and language (pp. 127-168). Englewood Cliffs, NJ: Prentice-Hall.

Childers, D. G., Hicks, D. M., Moore, G. P., Eskenazi, L., & Lalwani, A. L. (1990). Electroglottography and vocal fold physiology. Journal of Speech and Hearing Research, 33, 245-254.

Chusid, J. G. (1985). Correlative neuroanatomy and functional neurology (17th ed.). Los Altos, CA: Lange Medical Publications.

Daniloff, R. G. Speech science. San Diego, CA: College-Hill Press.

Doyle, P. C., Grantmyre, A., & Myers, C. (1989). Clinical modification of the tracheostoma breathing valve for voice restoration. Journal of Speech and Hearing Disorders, 54, 189-192.

Eckel, F., & Boone, D. (1981). The S/Z ratio as an indicator of laryngeal pathology. *Journal of Speech and Hearing Disorders*, 46, 147–149.

Fink, B. R., & Demarest, R. J. (1978). Laryngeal biomechanics. Cambridge, MA: Harvard University Press.

Fletcher, W. W. (1950). A study of internal laryngeal activity in relation to vocal intensity. Doctoral dissertation, Northwestern University, Evanston, IL.

Fucci, D. J., & Lass, N. J. (1999). Fundamentals of speech science. Boston: Allyn &

Fujimura, O. (1988). Vocal fold physiology: Vol. 2. Vocal physiology. New York: Raven Press.

- Fukida, H., Kawaida, M., Tatehara, T., Ling, E., Kita, K., Ohki, K., Kawasaki, Y., & Saito, S. (1988). A new concept of lubricating mechanisms of the larynx. In O. Fujimura (Ed.), Vocal physiology: Voice production, mechanisms and functions (pp. 83-92). New York: Raven Press.
- Ganong, W. F. (2003). Review of medical physiology (21st ed.). New York: McGraw-Hill/Appleton & Lange.
- Gosling, J. A., Harris, P. F., Humpherson, J. R., Whitmore, I., & Willan, P. L. T. (1985). Atlas of human anatomy. Philadelphia: J. B. Lippincott.
- Gray, H., Bannister, L. H., Berry, M. M., & Williams, P. L. (Eds.), (1995). Gray's anatomy. London: Churchill Livingstone.
- Grobler, N. J. (1977). Textbook of clinical anatomy (Vol. 1). Amsterdam: Elsevier Scientific.
- Hirano, M. (1974). Morphological structure of the vocal cord as a vibrator and its variations. Folia Phoniatrica, 26, 89-94.
- Hirano, M., Kiyokawa, K., & Kurita, S. (1988). Laryngeal muscles and glottic shaping. In O. Fujimura (Ed.), Vocal physiology: Voice production, mechanisms, and functions (pp. 49-65). New York: Raven Press.
- Hirano, M., Ohala, J., & Vennard, W. (1969). The function of laryngeal muscles in regulation of fundamental frequency and intensity of phonation. Journal of Speech and Hearing Research, 12, 616-628.
- Hirano M., & Kakita, Y. (1985). Cover-body theory of vocal fold vibration. In R. G. Daniloff (Ed.). Speech science. San Diego, CA: Singular Publishing Group.
- Hixon, T. J. (1973). Respiratory function in speech. In F. D. Minifie, T. J. Hixon, & F. Williams (Eds.), Normal aspects of speech, hearing, and language (pp. 73–126). Englewood Cliffs, NJ: Prentice-Hall.
- Hixon, T. J. (1982). Speech breathing kinematics and mechanism inferences therefrom. In S. Grillner, A. Persson, B. Lindblom & J. Lubker (Eds.), Speech motor control (pp. 75-94). New York: Pergamon Press.
- Hixon, T. J., Hawley, J. L., & Wilson, K. J. (1982). An around-the-house device for the clinical determination of respiratory driving pressure: A note on making simple even simpler. Journal of Speech and Hearing Disorders, 47, 413–415.
- Hollien, H., & Moore, G. P. (1968). Stroboscopic laminography of the larynx during phonation. Acta Otolaryngologica, 65, 209-215.
- Hufnagle, J., & Hufnagle, K. K. (1988). S/Z ratio in dysphonic children with and without vocal cord nodules. Language, Speech, and Hearing Services in Schools, 19, 418-422.
- Husson, R. (1953). Sur la physiologie vocale. Annals of Otolaryngology, 69, 124-137.
- Isshiki, N. (1964). Regulatory mechanisms of voice intensity variation. Journal of Speech and Hearing Research, 7, 17-29.
- Kaplan, H. M. (1971). Anatomy and physiology of speech. New York: McGraw-Hill.
- Kazarian, A. G., Sarkissian, L. S., & Isaakian, D. G. (1978). Length of human vocal cords by age. (Russian). Zhurnal Eksperimentalnoi I Klinicheskoi Meditsiny, 18, 105-109.
- Kent, R. (1976). Anatomical and neuromuscular maturation of the speech mechanism: Evidence from acoustic studies. Journal of Speech and Hearing Research, 19, 421-447.
- Kent, R. D. (1997). The speech sciences. San Diego, CA: Singular Publishing Group. Kent, R. D., Kent, J. F., & Rosenbek, J. C. (1987). Maximum performance tests of
- speech production. Journal of Speech and Hearing Disorders, 52, 367–387.
- Kirchner, J. A., & Suzuki, M. (1968). Laryngeal reflexes and voice production In M. Krauss (Ed.), Sound production in man. Annals of the New York Academy of Sciences, 155, 98-109.
- Kuehn, D. P., Lemme, M. L., & Baumgartner, J. M. (1989). Neural bases of speech, hearing, and language. Boston: Little, Brown.

- Langley, M. B., & Lombardino, L. J. (1991). Neurodevelopmental strategies for managing communication disorders in children with severe motor dysfunction. Austin, TX: Pro-Ed.
- Lieberman, P. (1968a). Intonation, perception, and language. Research monograph No. 38. Cambridge, MA: The M.I.T. Press.
- Lieberman, P. (1968b). Vocal cord motion in man. Annals of the New York Academy of Sciences, 155, 28-38.
- Lieberman, P. (1977). Speech science and acoustic phonetics: An introduction. New York: Macmillan Publishing Co.
- Logemann, J. (1983). Evaluation and treatment of swallowing disorders. Boston: College-Hill Press.
- Netsell, R. (1973). Speech physiology. In F. D. Minifie, T. J. Hixon, & F. Williams (Eds.), Normal aspects of speech, hearing, and language (pp. 134-211). Englewood Cliffs, NJ: Prentice-Hall.
- Netsell, R., & Hixon, T. J. (1978). A noninvasive method for clinically estimating subglottal air pressure. Journal of Speech and Hearing Disorders, 43, 326-330.
- Nishizawa, N., Sawashima, M., & Yonemoto, K. (1988). Vocal fold length in vocal pitch change. In O. Fujimua (Ed.), Vocal physiology: Voice production, mechanisms and functions (pp. 49-65). New York: Raven Press.
- Proctor, D. F. (1968). The physiologic basis of voice training. In M. Krauss (Ed.), Sound production in man. Annals of the New York Academy of Sciences, 155, 208-228.
- Ptacek, P. H., & Sander, E. K. (1963). Maximum duration of phonation. Journal of Speech and Hearing Disorders, 28(2), 171–182.
- Ramig, L. A., & Ringel, R. L. (1983). Effects of physiological aging on selected acoustic characteristics of voice. Journal of Speech and Hearing Research, 26,
- Rastatter, M. P., & Hyman, M. (1982). Maximum phoneme duration of /s/ and /z/ by children with vocal nodules. Language, Speech, and Hearing Services in Schools, 13, 197-199.
- Rosse, C., Gaddum-Rosse, P., & Rosse, G. (1997). Hollinshead's textbook of anatomy. Philadelphia: Lippincott-Raven.
- Sapienza, C. M., & Stathopoulos, E. T. (1994). Respiratory and laryngeal measures of children and women with bilateral vocal fold nodules. Journal of Speech and Hearing Research, 37, 1229-1243.
- Sonninen, A. (1968). The external frame function in the control of pitch in the human voice. In M. Krauss (Ed.), Sound production in man. Annals of the New York Academy of Sciences, 155, 68-89.
- Sorensen, D. N., & Parker, P. A. (1992). The voiced/voiceless phonation time in children with and without laryngeal pathology. Language, Speech, and Hearing Services in Schools, 23, 163-168.
- Tait, N. A., Michel, J. F., & Carpenter, M. A. (1980). Maximum duration of sustained /s/ and /z/ in children. Journal of Speech and Hearing Disorders, 15, 239–246.
- Timcke, R., Von Leden, H., & Moore, G. P. (1958). Laryngeal vibrations: Measurements of the glottic wave I: The normal vibratory cycle. Archives of Otolaryngology, 68, 1–19.
- Titze, I. (1973). The human vocal cords: A mathematical model, Part I. Phonetica, 28, 129 - 170.
- Titze, I. R. (1988). The physics of small amplitude oscillation of the vocal folds. Journal of the Acoustical Society of America, 83(4), 1536–1552.
- Titze, I. R. (1994). Principles of voice production. Englewood Cliffs, NJ: Prentice-Hall.

- Van den Berg, J. W. (1958). Myoelastic-aerodynamic theory of voice production. Journal of Speech and Hearing Research, 1, 227-244.
- Van den Berg, J. W. (1968). Sound production in isolated human larynges. In M. Krauss (Ed.), Sound production in man. Annals of the New York Academy of Sciences, 155, 18-27.
- Van den Berg, J. W., & Tan, T. S. (1959). Results of experiments with human larynxes. Practica Oto-Rhino-Laryngologica, 21, 425-450.
- Verdolini, K., Titze, I. R., & Fennell, A. (1994). Dependence of phonatory effort on hydration level. Journal of Speech and Hearing Research, 37, 1001-1007.
- Whillis, J. (1946). Movements of the tongue in swallowing. Journal of Anatomy, 80, 115-116.
- Zemlin, W. R. (1998). Speech and hearing science. Anatomy and physiology (4th ed.). Needham Heights, MA: Allyn & Bacon.



Anatomy of Articulation and Resonation

hen a layperson thinks of the process of speaking, it is more than likely that he or she is actually thinking about articulation. You, of course, now know that there is much more to speech than moving the lips, tongue, mandible, and so forth. Nonetheless, the articulatory system is an extremely important element in our communication system.

Articulation is the process of joining two elements together, and the **articulatory system** is the system of mobile and immobile articulators brought into contact for the purpose of shaping the sounds of speech. As you will remember from Chapters 4 and 5, laryngeal vibration produces the sound required for voicing in speech. We are capable of rapidly starting and stopping phonation, depending on whether we want voiced or voiceless production. This chapter focuses on what happens after that sound reaches the oral cavity. In this cavity, the undifferentiated buzz produced by the vocal folds is shaped into the sounds we call *phonemes*. Let us present an overview of how the oral cavity is capable of creating phonemes.

SOURCE-FILTER THEORY OF VOWEL PRODUCTION

A widely accepted description of how the oral cavity shapes speech sounds is the **source-filter theory** of vowel production. In general terms, the theory states that a voicing source is generated by the vocal folds and routed through the vocal tract where it is shaped into the sounds of speech. Changes in the shape and configuration of the tongue, mandible,

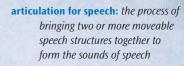

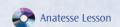

soft palate, and other articulators govern the resonance characteristics of the vocal tract, and the resonances of the tract determine the sound of a given vowel. Here is how that works.

The **vocal tract**, consisting of the mouth (oral cavity), the region behind the mouth (pharynx), and the nasal cavity, may be thought of as a series of linked tubes (see Figure 6-1). From your experience you know that if you blow carefully across the top of a soda bottle, you will hear a tone. If you decrease the volume of the air in the bottle by adding fluid to it, the frequency of vibration of the tone increases. Likewise, if you blow across the top of a bottle with larger volume, the tone decreases in frequency. As the volume of the air in the bottle increases, the frequency of the tone decreases. As the volume decreases, the frequency increases. You are experimenting with the **resonant frequency** of a cavity, which is the frequency of sound to which the cavity most effectively responds. You might think of the bottle as a filter that lets only one frequency of sound through and rejects the other frequencies, much as a coffee filter lets the liquid through but traps the grounds. The airstream blowing across the top of the bottle is actually producing a very broad-spectrum

resonant frequency: frequency of stimulation to which a resonant system responds most vigorously

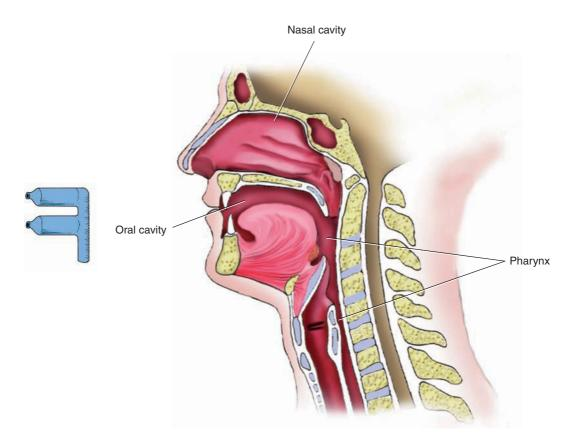

Figure 6-1. Visualization of the oral, nasal, and pharyngeal cavities as a series of linked tubes. This linkage provides the variable resonating cavity that produces speech.

signal, but the bottle selects the frequency components that are at its resonant frequency. The resonant frequency of a cavity is largely governed by its volume and length. Now, if you were somehow able to blow across two bottles (one low-resonant frequency, one highresonant frequency), the two tones would combine.

When you move your tongue around in your mouth, you are changing the shape of your oral cavity, making it smaller or larger, lengthening or shortening it. It is as if you had a series of bottles that you could manipulate in your mouth, changing their shape at will. When you change the shape of the oral cavity, you are changing the resonant frequencies, and therefore you are changing the sound that comes out of the mouth.

This, then, is the source-filter theory view of speech production. The vocal folds produce a quasi-periodic tone (see Chapters 4 and 5), which is passed through the filter of your vocal tract. The vocal tract filter is manipulable, so that you can change its shape and therefore change the sound.

The resonant frequencies govern our perception of vowels. To prove that vocal folds does not govern the nature of a vowel, whisper the words *he* and *who*. Could you tell the difference? The vocal folds were not vibrating, but you excited the oral cavity filter through the turbulence of your whispered production, and the vowels were quite intelligible.

The source-filter theory can be easily expanded to other phonemes as well. The source of the sound may vary. With vowels, the source will always be phonation in normal speech. With consonants, other sources will include the turbulence of frication or combinations of voicing and turbulence. In all cases, you produce a noise source and pass it through the filter of the oral cavity that has been configured to meet your acoustic needs. One example will prove this to you.

Look at Figure 6-2, and notice the difference between production of the /s/ and /ʃ/ phonemes. Sustain an /s/ and realize that when you produce it, your tongue is high, forward, and tense. You pass a compact stream of air over the surface of the tongue, and then between the tongue tip and the upper front teeth. Now produce the /ʃ/ and recognize that the tongue is farther back in your mouth, much as in the figure. The source in both cases is the turbulence associated with the airstream escaping from its course between your tongue and an immobile structure of your mouth (front teeth or roof of your mouth). The turbulence excites the cavity in front of the constriction and you have a recognizable sound. Which of the two phonemes has the larger cavity distal to the constriction? The /J/ has a larger resonant cavity than the /s/, so its resonant frequency will be lower, following our discussion of bottles. Now make the /s/ again, but without stopping, slide your tongue back in your mouth until you reach the /J/ position. As you do this, you will hear the noise drop in frequency because the cavity is increasing in size. The source-filter theory dictates this change.

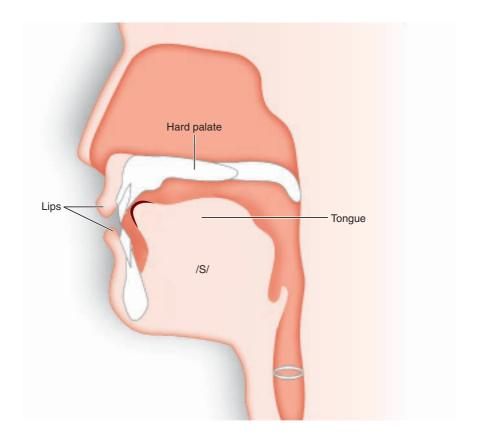

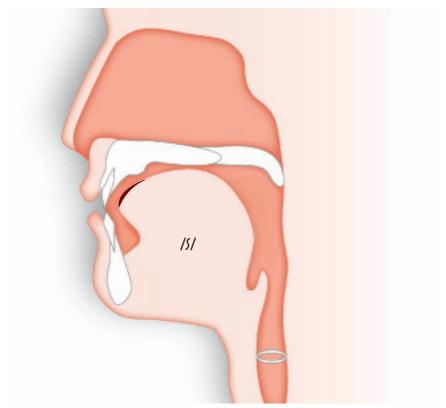

Figure 6-2. Comparison of the articulatory posture used for production of /s/ and /ʃ/. (After the data and view of Shriberg & Kent, 2002.)

SAGITTAL VIEW

To summarize:

- The source-filter theory states that speech is the product of sending an acoustic source, such as the sound produced by the vibrating vocal folds, through the filter of the vocal tract that shapes the output.
- The ever-changing speech signal is the product of moving articulators.
- Sources may be voicing, as in the case of vowels, or the product of turbulence, as in fricatives. Articulators may be moveable (such as the tongue, lips, pharynx, and mandible) or immobile (such as the teeth and hard palate).

Let us now examine the structures of the articulatory system. As with the phonatory system, we must examine the support structures (the skull and bones of the face) and the muscles that move the articulators. Before we begin, we will define the articulators used in speech production.

THE ARTICULATORS

As noted, articulators may be either mobile or immobile. In speech we will often move one articulator to make contact with another, thus positioning a mobile articulator in relation to an immobile articulator.

The largest mobile articulator is the *tongue*, with the lower jaw (mandible) a close second (see Figure 6-3). The velum or soft palate is another mobile articulator, used to differentiate nasal sounds such as /m/ or /n/ from non-nasal sounds. The *lips* are moved to produce different speech sounds, and the *cheeks* play a role in changes of resonance of the cavity. The region behind the oral cavity (the *fauces* and the *pharynx*) may be moved through muscular action, and the *larynx* and *hyoid bone* both change to accommodate different articulatory postures.

There are three immobile articulators. The alveolar ridge of the upper jaw (maxillae) and the hard palate are both significant articulatory surfaces. The *teeth* are used in the production of a variety of speech sounds.

The process of articulation for speech is quite automatic. To get a feel for changes in speech that occur when you alter the function of an articulator, try this. Place a small stack of tongue depressors between your molars on one side of your mouth and bite lightly (this is a bite block). Now say "You wish to know all about my grandfather." Now say the same sentence after placing your tongue between your front teeth, and biting lightly. Finally, say the sentence while pulling your cheeks out with your fingers. There are two important points to this demonstration. First, your speech changed when you altered the articulatory and resonatory characteristics of the vocal tract. You restrained articulators and had to work harder to make yourself understood. Second, you were able to overcome these difficulties. Despite having a bite block or clamped tongue tip, you were able to make yourself understood. In fact, you automatically adjusted your articulation to match the new

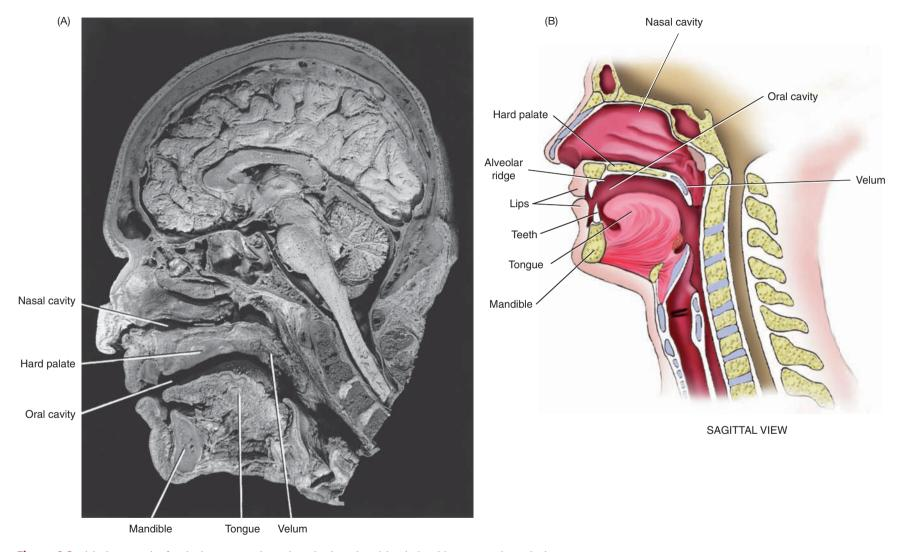

Figure 6-3. (A) Photograph of articulators seen through sagittal section. (B) Relationships among the articulators. Source: Delmar/Cengage Learning.

physical constraints. As a student in speech-language pathology, you should be quite heartened by the extraordinary flexibility of motor planning exhibited in this demonstration, because you can use this feature to your advantage in treatment.

Of these mobile and immobile articulators, the tongue, mandible, teeth, hard palate, and velum are the major players, although all surfaces and cavities within the articulatory/resonatory system are contributors to the production of speech.

You may wish to refer to Figures 6-4 through 6-9 as we begin our discussion of the bones of the facial and cranial skeleton. In addition, Table 6-1 may help you to organize this body of material.

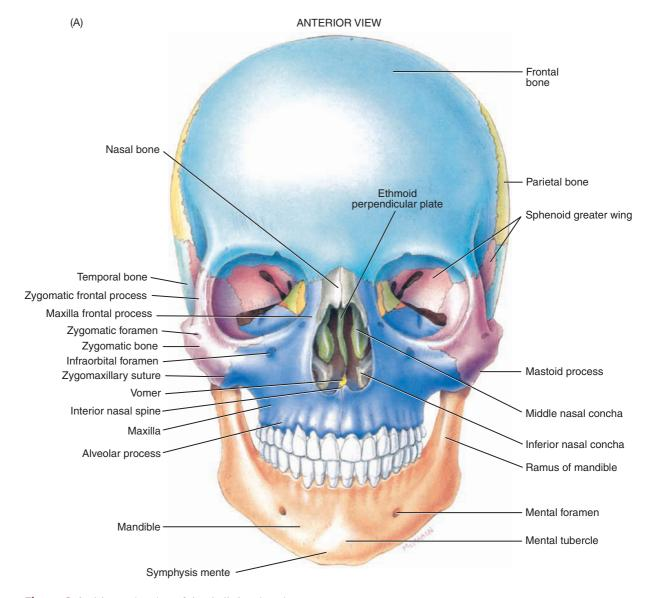

Figure 6-4. (A) Anterior view of the skull. *(continues)*

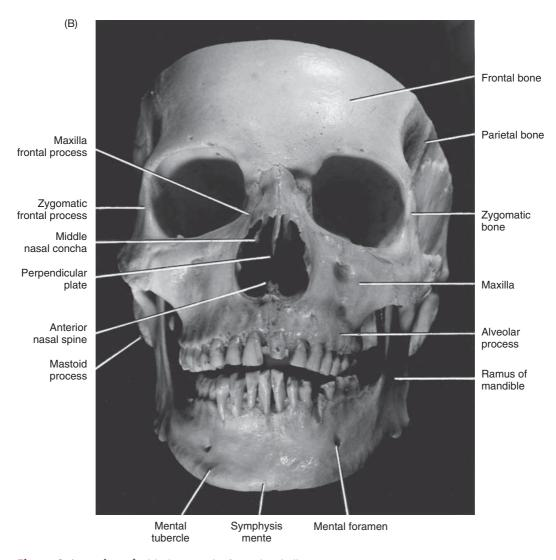

Figure 6-4 continued. (B) Photograph of anterior skull.

(A) LATERAL VIEW

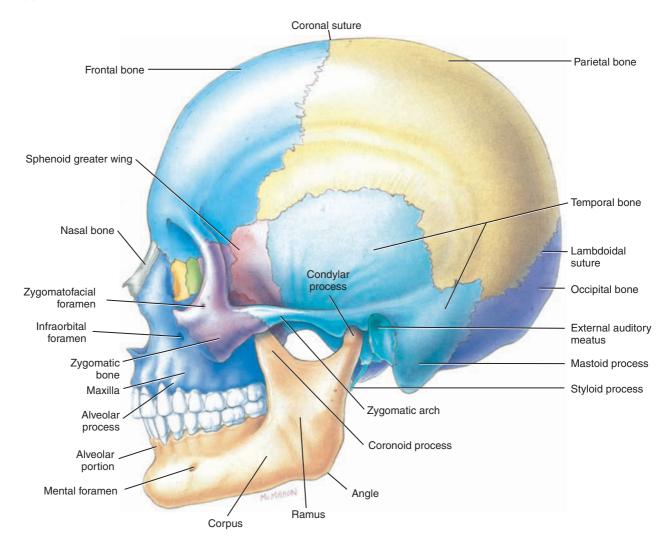

Figure 6-5. (A) Lateral view of the skull. (continues)

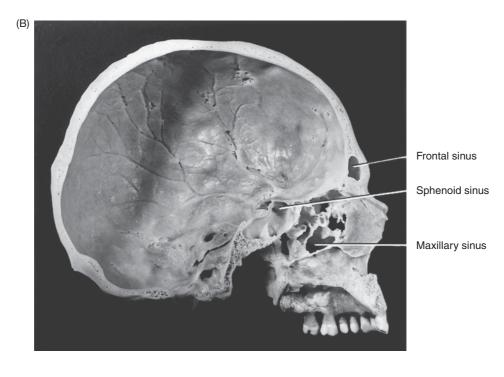

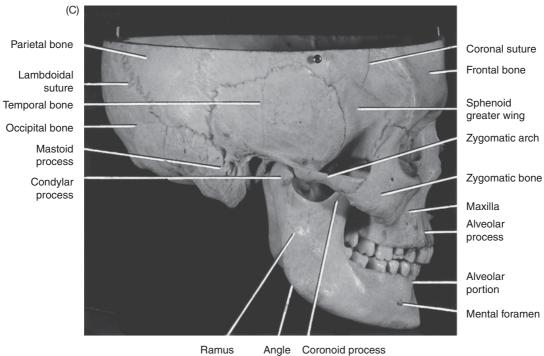

Figure 6-5 continued. (B) Medial surface of the skull. (C) Photo of lateral skull.

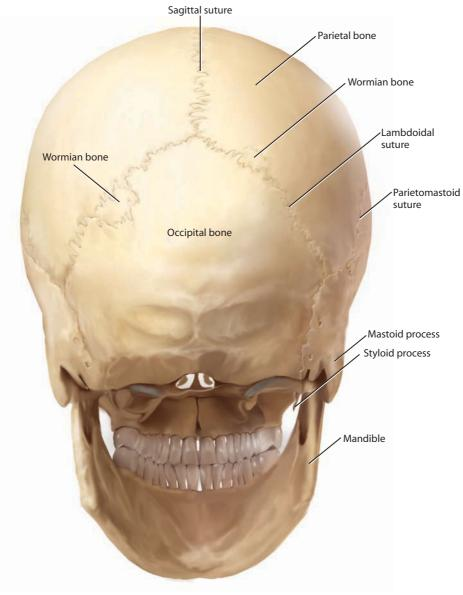

POSTERIOR VIEW

Figure 6-6. Posterior view of skull.

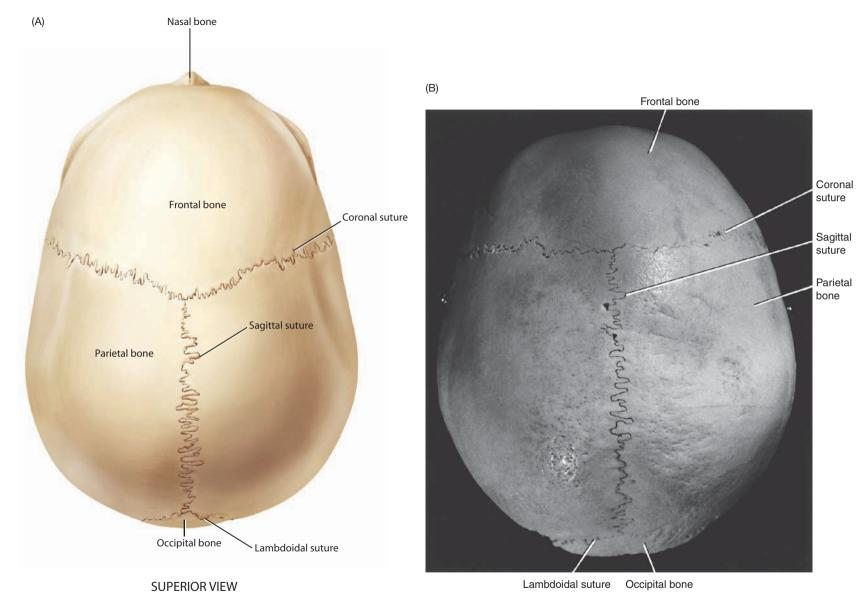

Figure 6-7. (A) Superior view of skull. (B) Superior view photo of skull. Source: Delmar/Cengage Learning.

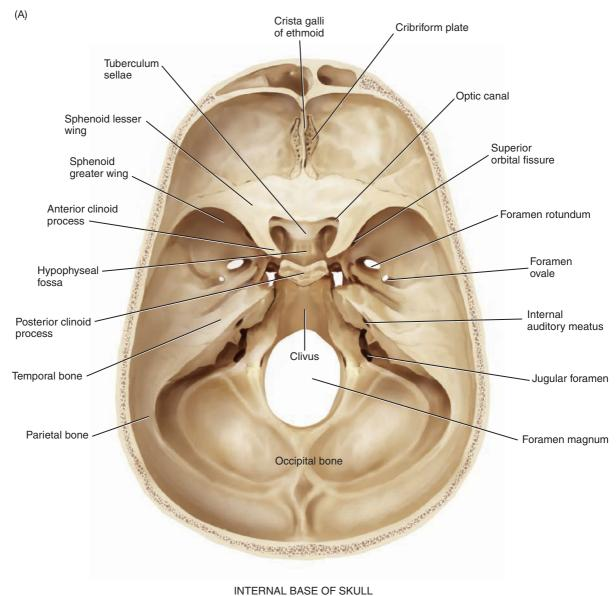

114121114112 57102 01 0

Figure 6-8. (A) Internal view of base of skull. *(continues)*

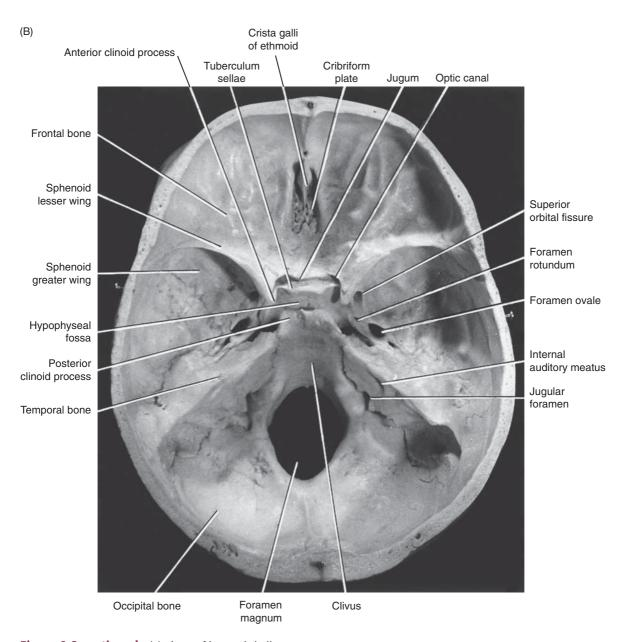

Figure 6-8 continued. (B) Photo of internal skull.

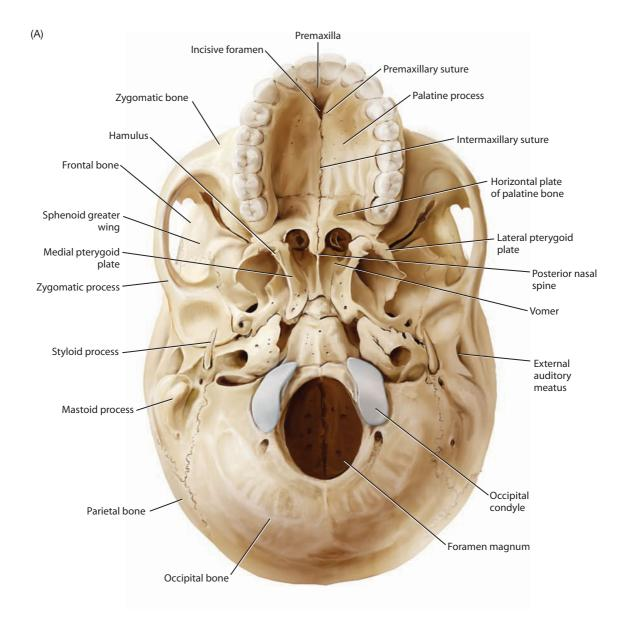

INFERIOR VIEW

Figure 6-9. (A) Inferior view of skull. (continues)

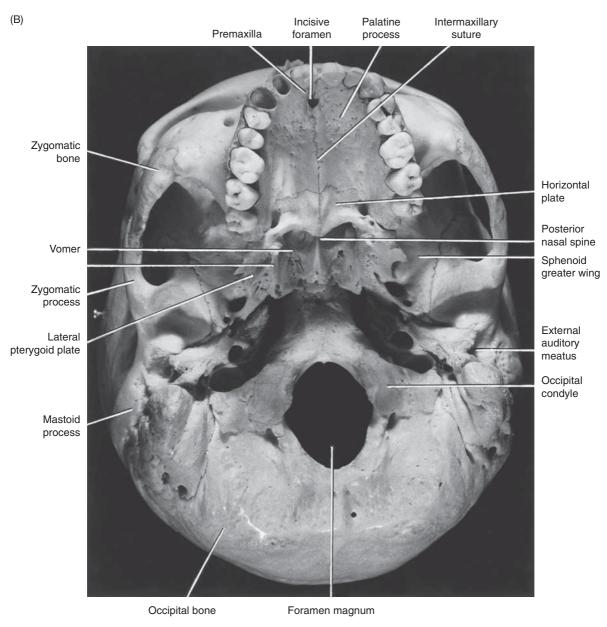

Figure 6-9 continued. (B) Photo of inferior view of skull.

BONES OF THE FACE	BONES OF THE CRANIAL SKELETON	
Mandible	Ethmoid bone	
Maxillae	Sphenoid Bone	
Nasal bone	Frontal bone	
Palatine bone and nasal conchae	Parietal bone	
Vomer	Occipital bone	
Zygomatic bone	Temporal bone	
Lacrimal Bone		and the second second
Hyoid bone		为14年的19月1日

BONES OF THE FACE AND CRANIAL SKELETON

Bones of the Face

- Mandible
- Maxillae
- Nasal bone
- Palatine bone and nasal conchae
- Vomer
- Zygomatic bone
- Lacrimal bone
- Hyoid bone

There are numerous bones of the face with which you should become familiar. As with the respiratory and phonatory systems, learning the landmarks will serve you well as you identify the course and function of the muscles of articulation.

Mandible

The mandible is the massive unpaired bone making up the lower jaw of the face. It begins as a paired bone but fuses at the midline by the child's first birthday. As you can see from Figure 6-10, there are several landmarks of interest on both outer and inner surfaces. The point of fusion of the two halves of the mandible is the **symphysis mente** or **mental symphysis**, marking the midline **mental protuberance** and separating the paired mental tubercles. Lateral to the tubercles on either side is the mental **foramen**, the hole through which the mental nerve of V trigeminal passes in life. The lateral mass of bone is the **corpus** or body, and the point at which the mandible angles upward is the **angle**. The rhomboidal plate rising up from the mandible is the **ramus**. The **condylar** and **coronoid** processes are important landmarks and are separated by the mandibular **notch**. The prominent **head** of the condylar process articulates with the skull, permitting the rotation of the mandible. The **pterygoid fovea** on



mental: L., mentum, chin

symphysis: Gr., growing together

Protuberance: Gr., pro, before + tuber, bulge

tubercle: L., tuberculum, little swelling

foramen: L., a passage, opening, orifice

ramus: L., branch

fovea: L., a pit

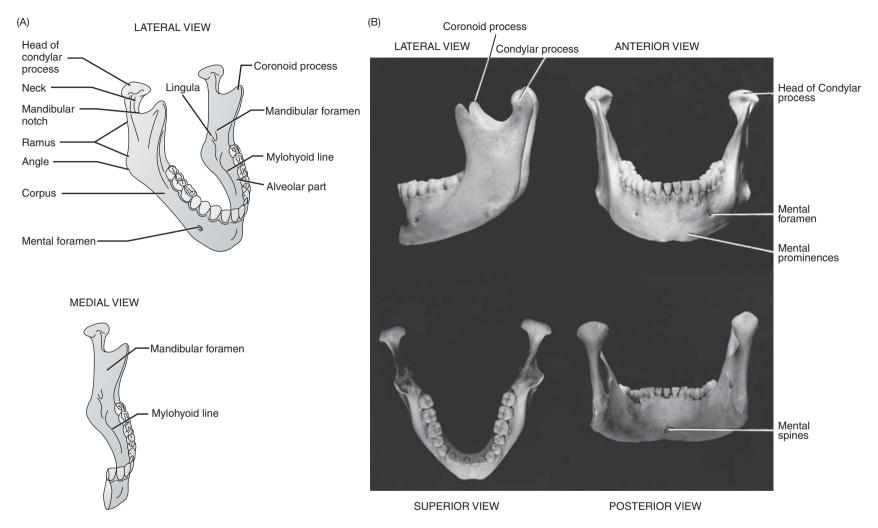

Figure 6-10. (A) Lateral and medial views of mandible. (B) Photo of mandible from lateral, anterior, superior, and posterior aspects. Source: Delmar/Cengage Learning.

On Use of the Bite Block

A bite block is a device used to stabilize the mandible so that other articulators can be evaluated or exercised. Bite blocks come in many shapes, sizes, and textures, ranging from acrylic blocks about 1 cm square to bite blocks that are created from dental impression material. The softer, more pliable dental impression bite block provides a better surface for sustained use and is particularly good for clients who have limited motor control.

A bite block is used when you cannot differentiate the contribution of the mandible from that of the lips or tongue during articulation. For instance, if you say /ta ta ta ta/ repeatedly while lightly holding your mandible, you will feel the mandible move, even though the dominant articulator is the tongue. If you wanted to strengthen the tongue, such as having it push toward the roof of the mouth against a resistance, you could place a bite block between the molars and have your client push up against a tongue depressor.

Needless to say, having your client perform oral motor activities such as the one mentioned here requires that you have a firm understanding of the anatomy and physiology of articulation, as well as a deep knowledge of motor development. Oral motor therapy focuses on remediating muscle imbalance, and inappropriate application of oral motor activities can create even greater problems! For an excellent discussion, see Langley and Lombardino (1991).

the anterior surface of the condylar process marks the point of attachment of the lateral pterygoid muscle, to be discussed. In the healthy mandible, teeth will be found within small **dental alveoli** (sacs) on the upper surface of the **alveolar arch** of the mandible.

On the inner surface of the mandible are prominent midline **superior** and inferior mental spines and the laterally placed mylohyoid line, landmarks that will figure prominently as we attach muscles to this structure. The **mandibular foramen** is the conduit for the inferior alveolar nerve of V trigeminal, providing sensory innervation for the teeth and gums.

Maxillae

The paired maxillae (singular, maxilla) are the bones making up the upper jaw. These bones deserve careful study, for they make up most of the roof of the mouth (hard palate), nose, and upper dental ridge and are involved in clefting of the lip and hard palate. As you study the landmarks of this complex bone, it might help you to realize that the various processes are logically named. For example, the frontal process of maxilla articulates with the *frontal* bone. Thus, learning the names of the larger structures will facilitate learning the processes and attachments.

In Figure 6-11 you can see the significant landmarks of the maxillae. As you can see, the **frontal process** is the superior-most point of this bone. You can palpate this process on yourself by placing your finger on your nose at the nasal side of your eye. You could run your finger down the **infraorbital margin** from there to the lower midpoint Maxilla is the singular of maxillae.

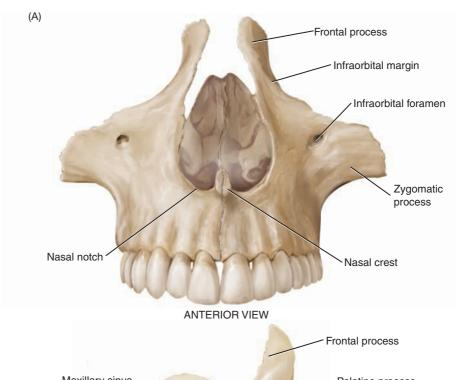

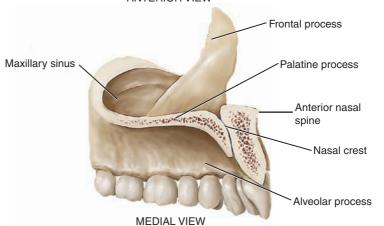

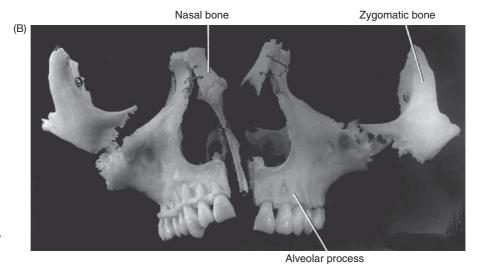

Figure 6-11. (A) Anterior and medial views of maxilla. (B) Anterior view of maxillae, showing relationship with nasal and zygomatic bones.

ANTERIOR VIEW

of your eye. The orbital process projects into the eye socket, providing support for the eye ball. Just below your finger is the **infraorbital foramen**, the conduit for the infraorbital nerve arising from the maxillary nerve of the V trigeminal, providing sensory innervation of the lower eyelid, upper lip, and nasal alae. Lateral to your finger is the **zygomatic process** of the maxilla bone, which articulates with the zygomatic bone.

At the midline you can see the **anterior nasal spine** and **nasal crest**, and lateral to this is the **nasal notch**. The lower tooth-bearing ridge, the alveolar process, contains alveoli that hold teeth in the intact adult maxilla. The region between the **canine eminence** and the **incisive fossa** will become important as we discuss cleft lip.

A medial view requires disarticulation of left and right maxillae. This view reveals the **maxillary sinus**, the **palatine process**, and the important inner margin of the alveolar process.

Figure 6-12 shows an inferior view of the maxillae. As you can see from this view, the two palatine processes of the maxilla articulate at the **intermaxillary suture** (also known as the **median palatine suture**). This suture marks the point of a cleft of the hard palate. The palatine process makes up three-fourths of the hard palate, with the other onefourth being the horizontal plate of the palatine bone, to be discussed.

The **incisive foramen** in the anterior aspect of the hard palate serves as a conduit for the nasopalatine nerve serving the nasal mucosa. Trace the **premaxillary suture** forward from the incisive foramen to the alveolar process and you have identified the borders of the **premaxilla**. The premaxilla is difficult to see on the adult skull but is nonetheless an important topic of discussion. Note that the premaxillary suture neatly separates the lateral incisors from the cuspids. A cleft of the lip will occur at this location and may include lip, alveolar bone, and the region of the premaxillary suture. Cleft lip may be either unilateral or bilateral, but in virtually all cases it will occur at this suture (there is very rarely a midline cleft lip).

Nasal Bones

The nasal bones are small, making up the superior nasal surface. As you can see from Figure 6-4, the nasal bones articulate with the frontal bones superiorly, the maxillae laterally, and the perpendicular plate of the ethmoid bone and the nasal septal cartilage, all to be discussed.

canine: L., caninus, related to dog

fossa: L., furrow or depression

sinus: L., curve or hollow

suture: L., sutura, seam; the fibrous union of skull bones

Mandibular Hypoplasia and Micrognathia

Congenital mandibular hypoplasia is a condition in which there is inadequate development of the mandible. Although some specific genetic syndromes have this as a trait (e.g., Robin syndrome), micrognathia (small jaw) may occur without known mediating condition. The misalignment of the mandibular and maxillary arches may be corrected through surgery to extend the mandible. It is hypothesized that, during development, micrognathia may lead to cleft palate: The mandible may not develop adequately to accommodate the tongue, which, in turn, blocks the extension of the palatine processes of the maxillae.



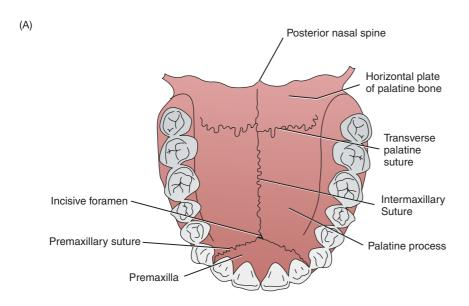

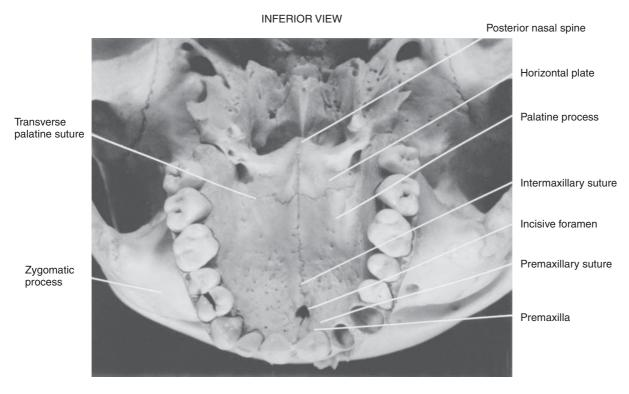

Figure 6-12. (A) Schematic and photo of inferior view of hard palate. *(continues)*

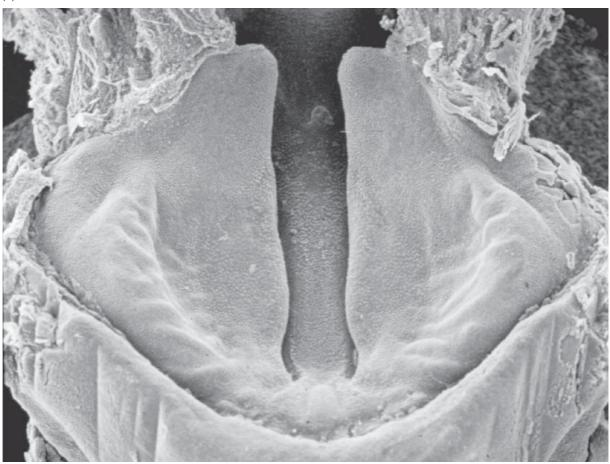

Figure 6-12 continued. (B) Experimentally induced cleft palate in mouse. Source: Delmar/Cengage Learning.

Palatine Bones and Nasal Conchae

You will recall that the posterior one-fourth of the hard palate is made up of the horizontal plate of the palatine bone. Let us now examine this small but complex bone (see Figure 6-13).

When viewed from the front, you can see that the articulated palatine bones echo the nasal cavity defined by the maxillae. The **posterior nasal spine** and **nasal crest** provide midline correlates to the anterior nasal spine and nasal crest of the maxillae, while the **horizontal plate** parallels the palatine process of the maxilla. When viewing from the side, you can note the **perpendicular plate** that makes up the posterior wall of the nasal cavity. The **orbital process** makes up a small portion of the orbit cavity.

The inferior nasal conchae (inferior turbinates) are small, scroll-like bones located on the lateral surface of the nasal cavity (see Figure 6-4). These small but significant bones articulate with the maxilla, palatine, and ethmoid bones. The **middle** and **superior nasal conchae**, processes of the ethmoid bone (to be discussed), are superiorly placed correlates of the inferior conchae, all of which have important function in

turbinate: L., turbo, whirl

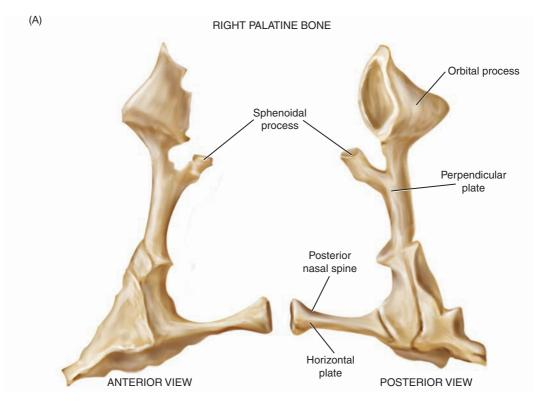

Figure 6-13. (A) Anterior and posterior views of palatine bones. *(continues)*Source: Delmar/Cengage Learning.



Nasoendoscopy

Endoscopy is a visualization technology that utilizes fiber optics. The endoscope is a long, flexible or rigid scope that is passed into a cavity or space that would otherwise not be visible. Nasoendoscopy involves using a flexible scope to enter the nasal passageway, typically passing under the inferior turbinates but sometimes between the middle and superior turbinates. From this vantage the scope can be maneuvered through the opened velopharyngeal port to permit viewing of the laryngeal structures. If the scope is used to examine the lungs and bronchi, it will be termed *bronchoscopy*.

The flexible endoscope is rapidly becoming one of the "tools of the trade" for speech-language pathologists working in practice with otorhinolaryngologists, or in hospital settings. The device can be used to view not only the structures of the nasal, oral, laryngeal, and pharyngeal spaces but can be also used to watch swallow function. The scope is passed through the nasal cavity, typically above the inferior nasal concha. It now serves as a valued adjunct to the radiologic procedure known as the modified barium swallow. This procedure has the added benefit of not exposing a patient to radiation, which means that a clinician can spend much more time examining the structures without fear of damaging tissues through overexposure.

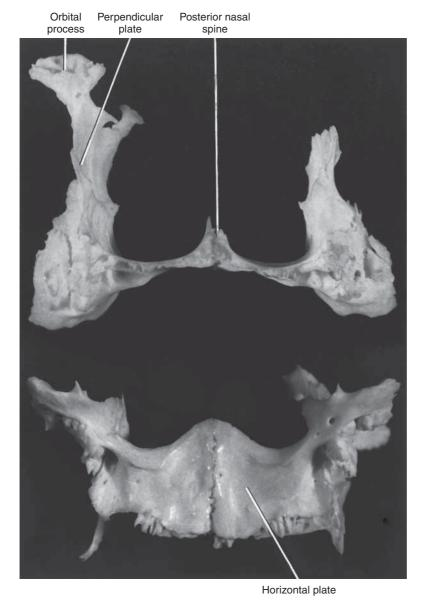

INFERIOR VIEW

Figure 6-13 continued. (B) Articulated palatine bones from front and beneath. Note that the left perpendicular plate is incomplete. (continues) Source: Delmar/Cengage Learning.

mammals. The mucosal lining covering the nasal conchae is the thickest of the nose and is richly endowed with vascular supply. Air passing over the nasal conchae will be warmed and humidified before reaching the delicate tissues of the lower respiratory system. The shape of the conchae greatly increases the surface area available, promoting rapid heat exchange.

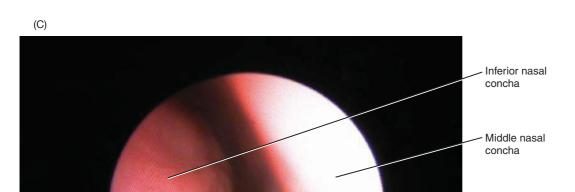



Floor of right

Posterior pharyngeal wall

Velum

Figure 6-13 continued. (C) Nasoendoscopic view of entry to right naris. Note the prominent inferior nasal concha arising from the left side (medial wall of nasal cavity). (D) Nasoendoscopic view of nasopharynx as seen from the right naris, showing superior surface of velum and posterior pharnyngeal wall. *(continues)*

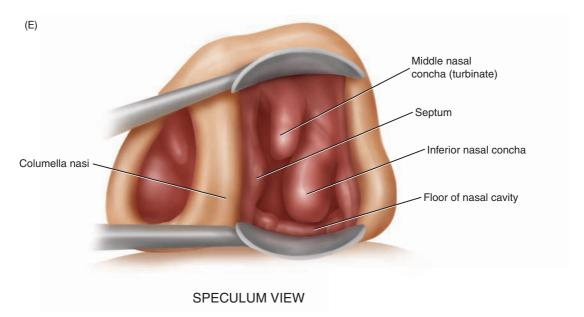

Figure 6-13 continued. (E) View of left nares opened using speculum for visualization, showing inferior and middle conchae.

Vomer

The vomer (see Figure 6-14) is an unpaired, midline bone making up the inferior and posterior **nasal septum**, the dividing plate between the two nasal cavities (see Figure 6-15). The vomer has the appearance of a knife blade or a plowshare, with its point aimed toward the front. It articulates with the sphenoid **rostrum** and perpendicular plate of the ethmoid bone in the posterior-superior margin, and with the maxillae and palatine bones on the inferior margin. The posterior **ala** of the vomer marks the midline terminus of the nasal cavities. As you examine Figure 6-15, attend to the fact that the bony nasal septum is made up of two elements: the vomer and the perpendicular plate of the ethmoid bone. With the addition of the midline **septal cartilage**, the nasal septum is complete.

Zygomatic Bone

The zygomatic bone makes up the prominent structure we identify as cheekbones. As you can see from Figure 6-16, the zygomatic bone articulates with the maxillae, frontal bone, and temporal bone (you cannot see the articulation with the sphenoid bone), and makes up the lateral orbit. Fortunately, the landmarks of the zygomatic bone make intuitive sense.

At the base of the **orbital margin** is the **maxillary process**, the point of articulation of the zygomatic bone and maxilla. The **temporal process** seen in the lateral aspect projects back, forming half of the **zygomatic arch**. (The zygomatic arch consists of the temporal process of the zygomatic bone and the zygomatic process of the temporal bone.) The **frontal process** forms the articulation with the frontal and sphenoid bones.

septum: L., partition

rostrum: L., beak or beaklike

ala: L., wing

orbital: L., orbita, orbit

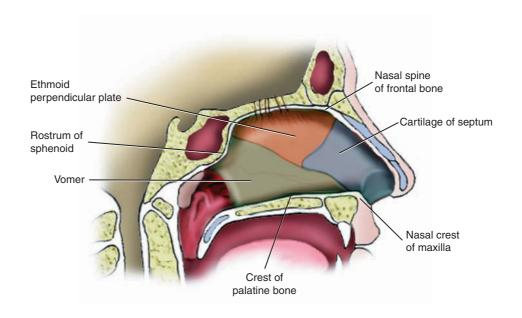

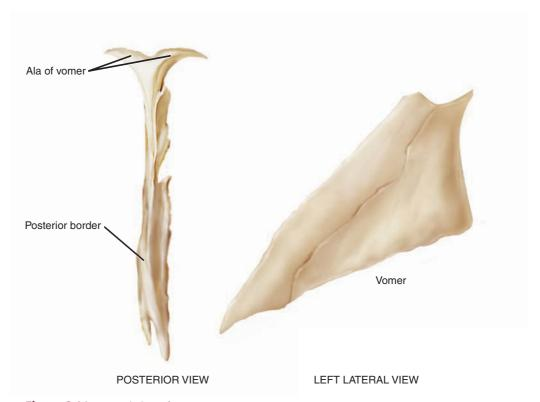

Figure 6-14. Lateral view of vomer.

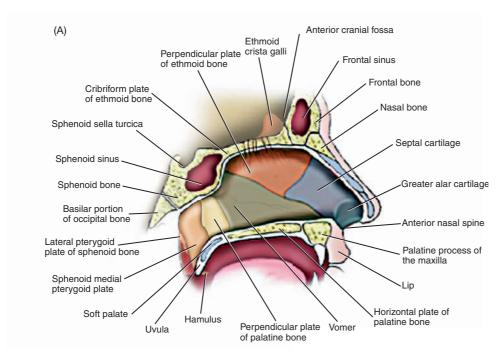

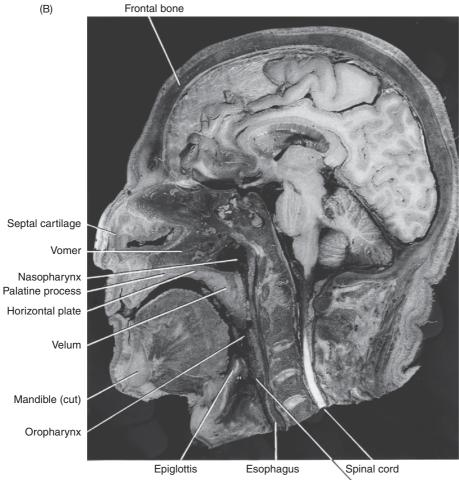

Laryngopharynx

Figure 6-15. (A) Medial view of nasal septum. Note that the septum is composed of the perpendicular plate of the ethmoid, the vomer, and the septal cartilage. (B) Sagittal section through the nasal septum. (continues)

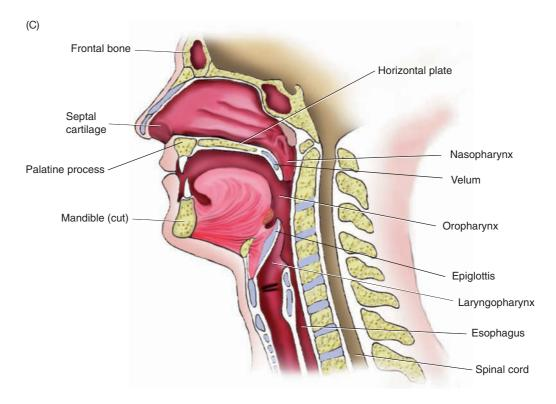

Figure 6-15 continued. (C) Drawing of sagittal section through the nasal septum. *(continues)*Source: Delmar/Cengage Learning.



Cleft Lip and Cleft Palate

Cleft lip and cleft palate arise during early development. Cleft lip may be either unilateral or bilateral, occurring along the premaxillary suture. Cleft lip will almost never be midline, but may involve soft tissue alone, or include a cleft of the maxilla up to the incisive foramen. Cleft palate may involve both hard and soft palates.

Cleft lip appears to result from a failure of embryonic facial and labial tissue to fuse during development. It looks as though tissues migrate and develop normally but, for some reason, either fail to fuse or the fusion of the migrating medial nasal, maxillary, and lateral nasal processes breaks down. Cleft palate apparently arises from some mechanical intervention in development. Prior to the seventh embryonic week the palatine processes of the maxillae have been resting alongside the tongue so that the tongue separates the processes. As the oral cavity and mandible grow, the tongue drops away from the processes, and the processes can extend, make midline contact, and fuse. If something (such as micrognathia), blocks the movement of the tongue the palatine processes will not move in time to make contact. The head grows rapidly, and the plates will have missed their chance to become an intact palate.

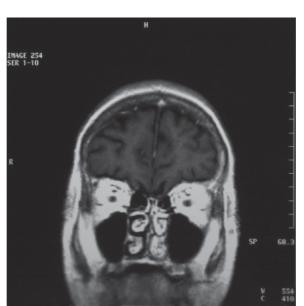

(D)

Figure 6-15 continued.

(D) Frontal magnetic resonance image showing deviated nasal septum and hypertrophied nasal mucosa and turbinate. (E) Frontal section revealing maxillary sinuses, nasal cavities, and relationship of oral articulators.

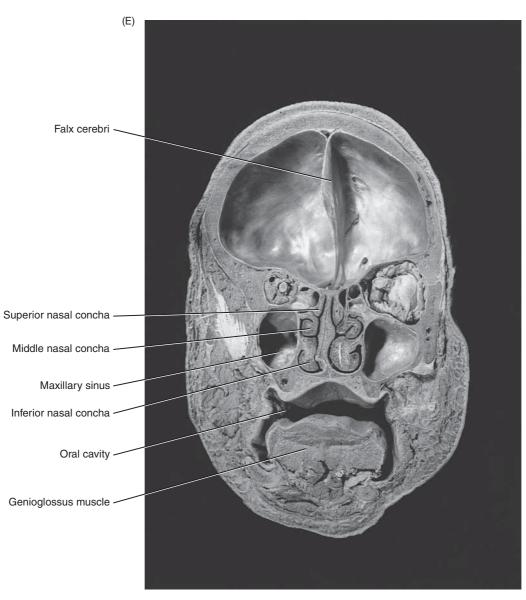

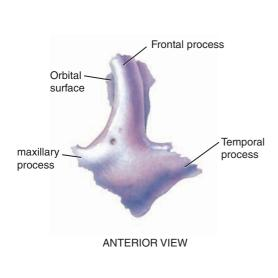

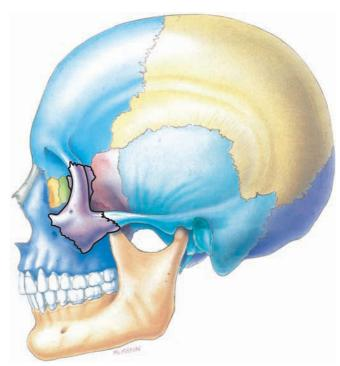

Figure 6-16. Anterior view of zygomatic bone.

lacrimal: L., lacrima, tear

Lacrimal Bones

The small **lacrimal** bones are almost completely hidden in the intact skull. They articulate with the maxillae, frontal bone, nasal bone, and inferior conchae. They constitute a small portion of the lateral nasal wall and form a small portion of the medial orbit as well.

Hyoid Bone

The hyoid bone was discussed in Chapters 4 and 5, but rightfully belongs in this chapter as well. Its presence in this listing should remind you of the interconnectedness of the phonatory and articulatory systems.

Bones of the Cranial Skeleton

- Ethmoid
- Sphenoid
- Frontal
- Parietal
- Occipital
- Temporal

The bones of the cranium include those involved in the creation of the cranial cavity.

Ethmoid Bone

The **ethmoid** bone is a complex, delicate structure with a presence in the cranial, nasal, and orbital spaces. If the cranium and facial skeleton were an apple, the ethmoid would be the core (Figure 6-17).

ethmoid: Gr., ethmos, sieve + eidos,

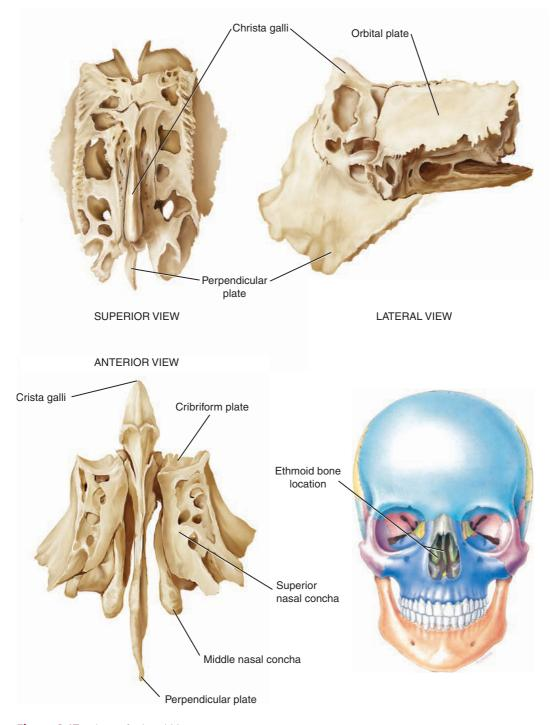

Figure 6-17. Views of ethmoid bone.

crista: L., crest

conchae: Gr., konche, shell

cribriform: L., cribum, sieve + forma, form

sphenoid: Gr., spheno, wedge + eidos, like

sella turcica: L., Turkish saddle

chiasma: Gr., khiasma, cross; an X-shaped crossing

tuberculum: L., little swelling

clivus: L., slope

When viewed from the front, the superior surface is dominated by the **crista galli**, which protrudes into the cranial space. Projecting down is the **perpendicular plate**, making up the superior nasal septum, and lateral to this plate are the **middle** and **superior nasal conchae**. On both sides of the perpendicular plate and perpendicular to it are the **cribriform plates**. The cribriform plates separate the nasal and cranial cavities and provide the conduit for the olfactory nerves as they enter the cranial space. The lateral **orbital plates** articulate with the frontal bone, lacrimal bone, and maxilla to form the medial orbit.

Sphenoid Bone

The **sphenoid** bone is much more complex than the ethmoid bone. A glance at Figure 6-18 will show that the sphenoid is a significant contributor to the cranial structure. The sphenoid consists of a corpus and three pairs of processes, the greater wings, lesser wings, and pterygoid processes. The sphenoid also contains numerous foramina through which nerves and blood vessels pass.

When viewed from above, you can see that the medially placed **corpus** is dominated by the **hypophyseal fossa** (also known as the **sella turcica** or **pituitary fossa**), the indentation holding the pituitary gland (hypophysis) in life. This gland projects down from the hypothalamus and is placed at the point where the optic nerve decussates, the **chiasma**. The anterior portion of the fossa is the **tuberculum sellae**, and the posterior aspect is the **dorsum sellae**. The **anterior clinoid processes** project from the lesser wing of the sphenoid, lateral to the tuberculum sellae. The optic nerve passes under these processes, having passed through the optic foramen anteriorly. The **clivus** forms the union with the foramen magnum of the occipital bone. Within the corpus are the air-filled **sphenoid sinuses**.

The **lesser** and **greater wings** of the sphenoid are striking landmarks, likened to the wings of a bat. The lesser wings arise from the corpus and clinoid process and partially cover the optic canal. The greater wings arise from the posterior corpus, making up a portion of the orbit. The greater wing comprises a portion of the anterolateral skull and articulates with the frontal and temporal bones.

Projecting downward from the greater wing and corpus are the **lateral** and **medial pterygoid plates**. The fossa between the medial and lateral plates will be the point of attachment for one of the muscles of mastication (medial pterygoid muscle), and the tensor veli palatini will attach to the **scaphoid fossa**. A hamulus projects from each medial lamina, and the tendon of the tensor veli palatini passes around this on its course to the velum, as will be discussed.

The openings of the superior sphenoid are particularly significant. For example, the **optic canal** carries the II optic nerve, and the **foramen ovale** provides the conduit for the mandibular nerve of V trigeminal. The maxillary nerve arising from the V trigeminal passes through the **foramen rotundum**, and the **superior orbital fissure** conveys the III oculomotor, IV trochlear, several branches of the ophthalmic nerve of V trigeminal, and VI abducens nerves. The **body** of the sphenoid includes the anteriorly placed **jugum** and the **chiasmatic groove**, which accommodates the optic chiasm.

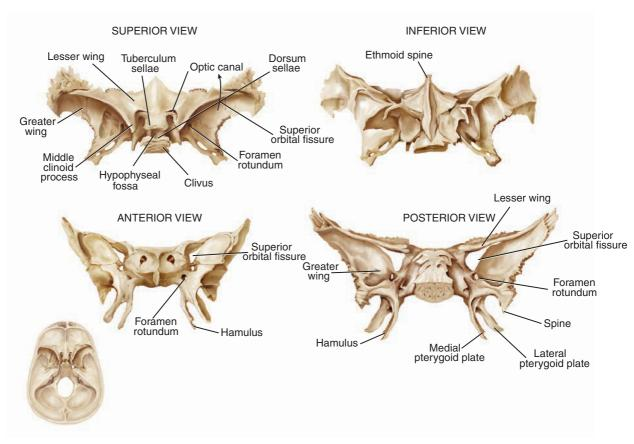

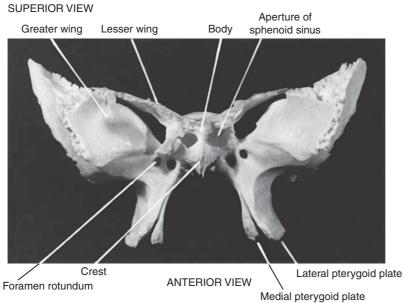

Figure 6-18. Photograph of anterior view of sphenoid bone and schematic drawings of sphenoid from four views. Source: Delmar/Cengage Learning.

lambdoidal: Gr., "L"-like

squamosal: L., scale

wormian: after Olaus Worm, anatomist

Frontal Bone

The unpaired frontal bone shown in Figure 6-19 makes up the bony forehead, anterior cranial case, and supraorbital region. Near the middle of the intact skull, the coronal suture marks the point of articulation of the frontal and parietal bones. The frontal bone articulates with the zygomatic bones via the **zygomatic processes** and with the nasal bones via the **nasal portion**. From beneath, the **orbital portion** provides the superior surface of the eye socket.

Parietal Bones

The paired parietal bones overlie the parietal lobes of the cerebrum and form the middle portion of the braincase (see Figure 6-20). These bones are united at the midline by the sagittal suture, running from the frontal bone in front to the occipital bone in back, separated by the lambdoidal suture. Small, irregular wormian bones may be formed by the bifurcations of the lambdoidal suture. The lateral margin of the parietal bone is marked by the **squamosal suture**, forming the union between parietal and temporal bones.

Occipital Bone

The unpaired occipital bone is deceptively simple in appearance (see Figure 6-21). It overlies the occipital lobe of the brain and makes up the posterior braincase. It articulates with the temporal, parietal, and sphenoid bones. The **external occipital protuberance** is a midline prominence visible from behind. The cerebral and cerebellar fossa of the inner superior surface mark the locations of the occipital lobe and cerebellum, respectively, in the intact braincase.

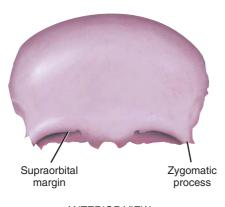

ANTERIOR VIEW

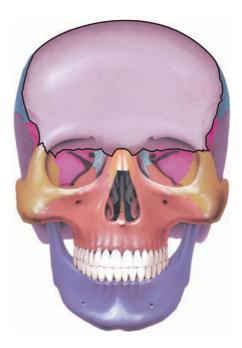

Figure 6-19. Anterior view of frontal bone. Source: Delmar/Cengage Learning.

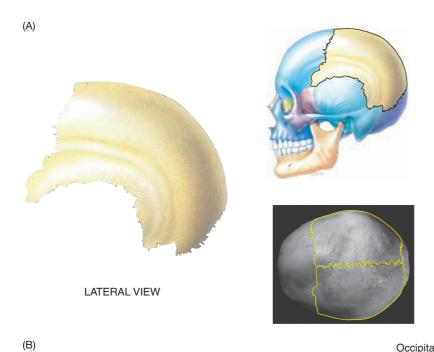

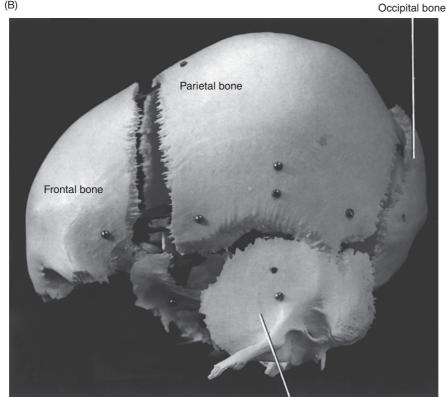

Temporal bone

Figure 6-20. (A) Lateral view of parietal bone. (B) Photo of disarticulated parietal, frontal, temporal, and occipital bones.

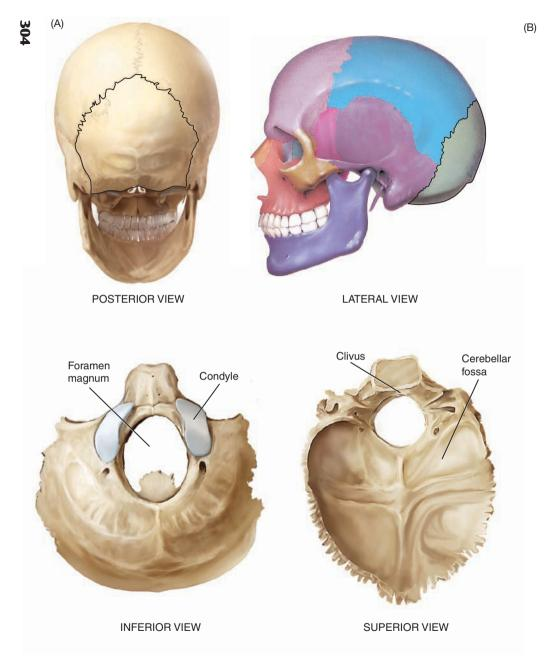

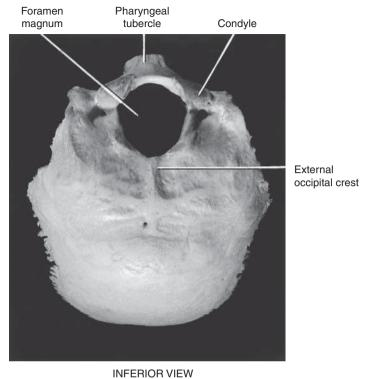

Figure 6-21. (A) Occipital bone seen from inferior and superior aspects. (B) Photo of occipital bone, inferior view.

Synostosis and Craniostenosis

Synostosis refers to the articulation of adjacent bones by means of ossification of a suture. The suture, such as the coronal suture of the skull, undergoes ossification, during which it is converted to bone and the joint is immobilized. Craniostenosis (also known as **craniosynostosis**) is a rare condition affecting 1 out of 2000 live births, that arises from premature ossification or closing of cranial sutures. At birth these sutures are pliable, being made up of sutural membrane, a fibrous connective tissue. The process of ossification occurs well into adulthood, but premature closure (craniosynostosis) apparently begins during prenatal development. The result of premature closure is that the pressure of the developing brain will cause deformation of the skull and, if left uncorrected, damage to the brain. The good news is that surgical procedures have been developed to completely correct the problem if identified in a timely fashion.

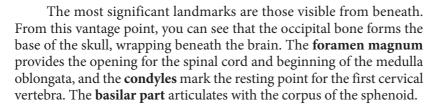

Temporal Bone

The temporal bone is an important structure for students of speech pathology and audiology. On gross examination of the lateral skull, you can see that the temporal bone is separated from the parietal bone by the **squamosal suture** (also known as the *parietomastoid suture*) and from the occipital bone by the **occipitomastoid suture** (see Figure 6-22).

The temporal bone seen from the side is extremely dense and is remarkably rich in important landmarks. This complex bone is divided into four segments: the squamous, tympanic, mastoid, and petrous portions.

The **squamous portion**, which abuts the squamosal suture, is fan-shaped and thin. The lower margin includes the roof of the **external auditory meatus**, the conduit for sound energy to the middle ear. The anteriorly directed **zygomatic process** also arises from the squamous portion, articulating with the temporal process of the zygomatic bone to form the **zygomatic arch** (see Figure 6-5A). Beneath the base of the zygomatic process is the **mandibular fossa** of the temporal bone with which the condyloid process of the mandible articulates to form the temporomandibular joint.

The **tympanic portion** includes the anterior and inferior walls of the external auditory meatus. The prominent **styloid process** protrudes beneath the external auditory meatus and medial to the mastoid process. The **petrous portion** includes the cochlea and semicircular canals in life. The **mastoid portion** makes up the posterior part of the temporal bone. Air cells in the mastoid portion communicate with the **tympanic antrum**.

meatus: L., opening

tympanic antrum: L., drum cavity

External auditory meatus Zygomatic process fossa process process

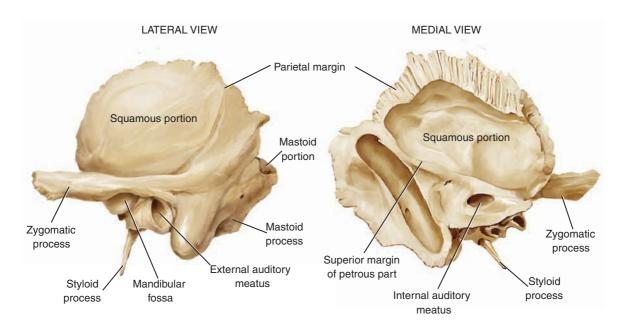

Figure 6-22. Schematic and photo of lateral and medial view of temporal bone. Source: Delmar/Cengage Learning.

Above the antrum is the **tegmen tympani**, a thin plate of bone, and medial to it is the lateral semicircular canal. The **mastoid process**, a structure you can easily palpate by feeling behind your ear, arises from this portion.

The **temporal fossa** is a region including a portion of the temporal, parietal, and occipital bones. The temporal portion is the large region near the parietal and occipital bones. A band including the squamosal suture on the parietal bone and the superior portion of the occipitotemporal suture are included in the temporal fossa as well, with the entire region marking the point of origin of the fan-shaped temporalis muscle (to be discussed). The medial surface of the temporal bone reveals the **internal** auditory meatus through which the VIII cranial nerve will pass on its way to the brainstem.

To summarize, the bones of the **face** and **skull** work together in a complex fashion to produce the structures of **articulation**.

- The **mandible** provides the lower **dental arch** (lower set of teeth), **alveolar region**, and the resting location for the tongue.
- The maxillae provide the hard palate, point of attachment for the soft palate, alveolar ridge, upper dental arch, and dominant structures of the nasal cavities.
- The midline **vomer** articulates with the perpendicular plate of the **ethmoid** and the **cartilaginous septum** to form the **nasal** septum.
- The **zygomatic bone** articulates with the **frontal bone** and maxillae to form the cheekbone. The small nasal bones provide the upper margin of the nasal cavity.
- The **ethmoid bone** serves as the core of the skull and face, with the prominent **crista galli** protruding into the **cranium** and the perpendicular plate dividing the nasal cavities.
- The **frontal**, **parietal**, **temporal**, and **occipital** bones of the skull overlie the lobes of the brain of the same names.
- The **sphenoid bone** has a marked presence within the braincase, with the prominent greater and lesser wings of the sphenoid being found lateral to the **corpus**. The **hypophyseal fossa** houses the pituitary gland. The **clivus** joins the **occipital** bone near the foramen magnum.

DENTITION

The teeth are vital components of the speech mechanism. Housed within the alveoli of the maxillae and mandible, teeth provide the mechanism for mastication, as well as articulatory surfaces for several speech sounds.

Before we discuss the specific teeth, let us begin with an orientation to the dental arch itself. The upper and lower dental arches contain equal numbers of teeth of four types: incisors, cuspids, bicuspids, and molars. It is convenient to think of half-arches, knowing that left and right sides will have equal distribution of teeth (see Figure 6-23).

tegmen tympani: L., drum covering



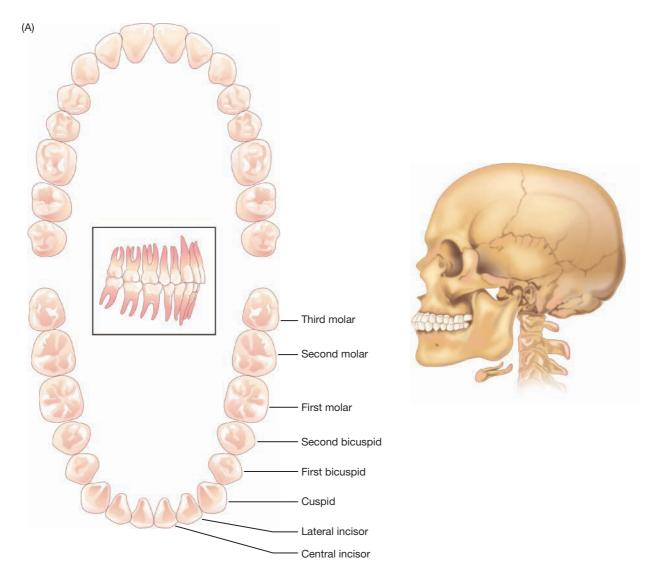

Figure 6-23. (A) Permanent dental arches. *(continues)*

Figure 6-23 continued. (B) Anterior and lateral views of normal adult dental arch. (C) Anterior and lateral views of deciduous dental arch. (D) Dental arch of child with significant oromyofunctional disorder. Note the marked labioversion of the incisors. (E) Deciduous dental arch of child with significant oromyofunctional disorder. Note significant cross-bite, open bite, and malocclusion.

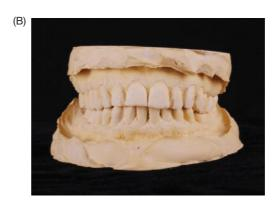

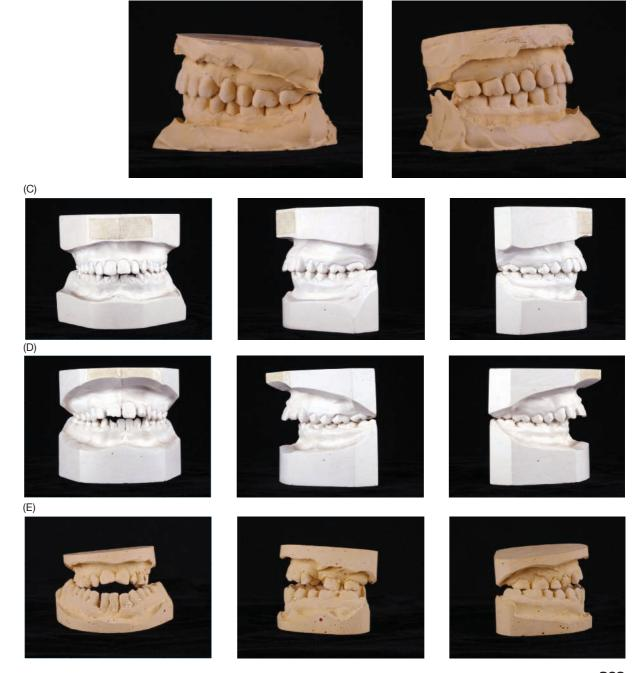

gingival: L., gingiva, gum

dentin: L., dens, tooth

Generally, teeth in the upper arch are larger than those in the lower arch, and the upper arch typically overlaps the lower arch in front. Each tooth has a **root**, hidden beneath the protective **gingival** or gum line (see Figure 6-24). The **crown** is the visible one-third of the tooth, and the juncture of the crown and root is termed the **neck**. The surface of the crown is composed of dental **enamel**, an extremely hard surface that overlies the **dentin**, or ivory, of the tooth. At the heart of the tooth is the **pulp**, in which the nerve supplying the tooth resides. The tooth is held in its socket by **cementum**, which is a thin layer of bone. As teeth shift from pressures (such as the forces accompanying tongue thrust), the cementum will develop to ensure that the tooth remains firmly in its socket.

Five surfaces are important when discussing teeth. To understand the terminology, you need to alter your thinking about the dental arch a bit. Examine Figure 6-25 and you will see that the center of the dental arch is considered to be the point between the two central incisors, in front. Follow the arch around toward the molars in back and you have traced a path distal to those incisors. That is, *medial* refers to movement along the arch toward the midline between the central incisors, whereas *distal* refers to movement along the arch away from that midpoint. From this you can see that the **medial surface** (or **mesial**) of any tooth is the surface looking along the arch toward the midpoint between the central incisors. The **distal surface** is the surface of any tooth that is

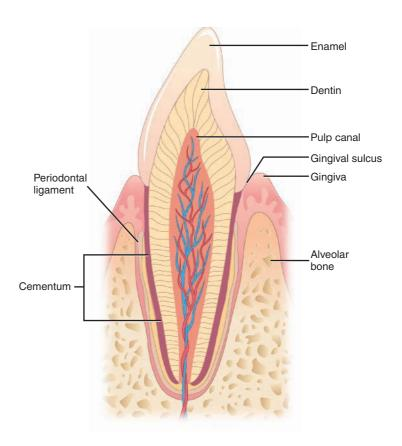

Figure 6-24. Components of a tooth.

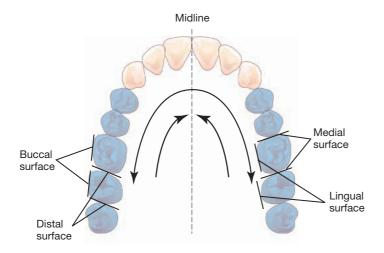

Figure 6-25. Surface referents of teeth and the dental arch.

farthest from that midline point. Every tooth has a medial and a distal surface. Table 6-2 provides descriptions of terms related to dentition.

The **buccal surface** of a tooth is that which could come in contact with the buccal wall (cheek), and the **lingual surface** is the surface facing the tongue. The **occlusal surface** is the contact surface between teeth of the upper and lower arches. Not surprisingly, the thickest enamel overlies the occlusal surface, because it receives the most abrasion. However, a habit of chewing ice can undo this plan of nature causing premature **attrition** or wearing away of the dental enamel.

Incisors clearly are designed for cutting, as their name implies (see Figure 6-26). The **central incisors** of the upper dental arch present a large, spadelike surface with a thin cutting surface. The **lateral incisors** present a smaller but similar surface. If you feel your superior incisors with your tongue, you will feel a prominent ridge or **cingulum**. The lower incisors are markedly smaller than the upper incisors, resting within the upper arch, and you must slightly open and protrude your mandible to make contact between the occlusal surfaces of the incisors.

The **cuspid** (also **canine**; **eye tooth**) is well named. It has a single cusp or point that is used for tearing. In carnivores this tooth is particularly well suited for separating the fibers of muscle to support meat eating. Lateral to the cuspids are the **first** and **second bicuspids** or **premolars**. These teeth have two cusps on the occlusal surface and are absent in the deciduous dental arch.

Molars are large teeth with great occlusal surfaces designed to grind material, and their placement in the posterior arch capitalizes on the significant force available in the muscles of mastication. This mix of cutting teeth (incisors, cuspids, and bicuspids) and grinding teeth (molars) is just right for omnivorous humans: We can eat virtually anything!

There are three molars in each half of the adult dental arch. The medial-most **first molar** is the largest of the group, with the **second** and **third molars** descending in size. The first molar has four cusps, the second molar may have three or four, and the third molar has three. The third molar is sometimes known as the **wisdom tooth**, often erupting well into adulthood. The third molar is very likely a

buccal: L., bucca, cheek

incisor: L., cutter

cingulum: L., girdle

cuspid: L., cuspis, point

molar: L., molaris, grinding

Table 6-2. Terms related to dentition.						
	Surfaces:					
	Medial/mesial	Surface of individual tooth closest to midline point on arch between central incisors.				
	Distal	Surface of individual tooth farthest from midline point on arch between central incisors.				
	Buccal	Surface of a tooth that could come in contact with the buccal wall.				
	Lingual	Surface of a tooth that could come in contact with the tongue.				
	Occlusal	The contact surface between teeth of the upper and lower arches.				
	Development:					
	Intraosseous eruption	Eruption of teeth through the alveolar process.				
	Clinical eruption	Eruption of teeth into the oral cavity.				
N. ASTALLAN	Successional teeth	Teeth that replace deciduous teeth.				
	Superadded teeth	Teeth in the adult arch not present within the deciduous arch.				
THE ANALY DESCRIPTION OF THE PERSON OF THE P	Supernumerary	Teeth in excess of the normal number for an arch.				
	Dental Occlusion:					
A STATE OF THE STA	Overjet	Normal projection of upper incisors beyond lower incisors in transverse plane.				
	Overbite	Normal overlap of upper incisors relative to lower inciso				
	Class I occlusal relationship	Relationship between upper and lower teeth in which the first molar of the mandibular arch is one-half tooth advanced of the maxillary molar.				
1001	Class I malocclusion	Occlusal relationship in which there is normal orientation of the molars, but an abnormal orientation of the incisors.				
	Class II malocclusion	Relationship of upper and lower arches in which the first mandibular molars are retracted at least one tooth from the first maxillary molars.				
	Class III malocclusion	Relationship of upper and lower arches in which the first mandibular molar is advanced more than one tooth beyond the first maxillary molar.				
	Relative micrognathia	Condition in which mandible is small in relation to the maxillae.				
Axial Orientation:						
	Torsiversion	Condition in which individual tooth is rotated or twisted on its long axis.				
	Labioverted	Condition in which individual tooth tilts toward the lips.				
	Linguaverted	Condition in which individual tooth tilts toward the tongue.				
	Buccoversion	Condition in which individual tooth tilts toward cheek.				
	Distoverted	Condition in which individual tooth tilts away from midline of dental arch.				
	Mesioverted	Condition in which individual tooth tilts toward the midline of the dental arch.				
	Infraverted	Condition in which tooth is inadequately erupted.				
	Supraverted	Condition in which a tooth protrudes excessively into the oral cavity, causing inadequate occlusion of other dentition.				
	Persistent open bite	Condition in which the front teeth do not occlude because of excessive eruption of posterior teeth.				
A STATE OF THE STA	Persistent closed bite	Condition in which the posterior teeth do not occlude because of excessive eruption of anterior dentition.				

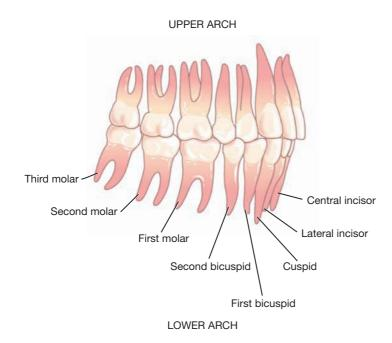

Figure 6-26. Types of teeth. Source: Delmar/Cengage Learning.

safeguard against losing teeth. In days before dental hygiene, it was not uncommon to lose many teeth to **caries**. A late-emerging set of molars, useful for grinding grain and pulverizing fibers, would be just the item to extend the life of our ancestors. Now those wisdom teeth seem less "wise," as they tend to crowd the other teeth and often develop with an orientation that makes them not only useless but also a threat to the healthy teeth.

The roots of the teeth reflect the forces applied to the teeth. The incisors and cuspids have a single long root, with the cuspid, which has a great deal of force on it from tearing, having the longest root. The bicuspids have variously one or two roots, and the molars have two or three roots to help anchor them against the massive forces of grinding.

Dental Development

Dental development clearly parallels that of the individual. Infants develop deciduous or shedding teeth (also known as milk teeth) that give way to the permanent teeth that must last a lifetime. Deciduous teeth actually begin development quite early in prenatal development, but start erupting through the bone (intraosseous eruption) and the gum (clinical eruption) when the child is between six and nine months of age. Tooth buds form when the developing mandible and maxillae are only 1 mm long, but by birth the buds have spread out to match the jaw that is 40 times longer. These teeth are not only much smaller than the adult teeth, matching the size of the arch, but are fewer in number. Generally, central incisors emerge first (lower, then upper), followed by lateral incisors (upper, then lower). The first molars emerge at approximately the same time as the cuspids (between 15 and 20 months), and the second molars will have erupted by the

deciduous: L., deciduus, falling off

child's second birthday. You will notice that there is no third molar, and the first and second bicuspids are conspicuously absent. These teeth are reserved for the adult arch. Each deciduous arch has 10 teeth, whereas the adult arch has 16 (see Figure 6-27 and Table 6-3).

Your first-grade school photograph will remind you of the period during which shedding begins. That gap-toothed grin of the six-year-old child comes from the shedding of the deciduous arch, beginning with the incisors (6 through 9 years), followed by first molars and cuspids (9 to 12 years), and finally second molars (beginning around 10 years of age).

Shedding is not a passive process. If you have an occasion to view a tooth shed by a child, you will see very little of the root. The deciduous tooth is suspended in the socket by means of a **periodontal ligament** that serves as a pressure sensor. As the permanent tooth migrates toward the surface, its proximity stimulates the conversion of the deciduous periodontal ligament into osteoclasts that promote resorption of the root and enamel. Thus, by the time the permanent tooth is ready to erupt, the deciduous tooth has lost its anchor in the alveolus and comes out easily.

periodontal: Gr., peri, around +
 odous, tooth

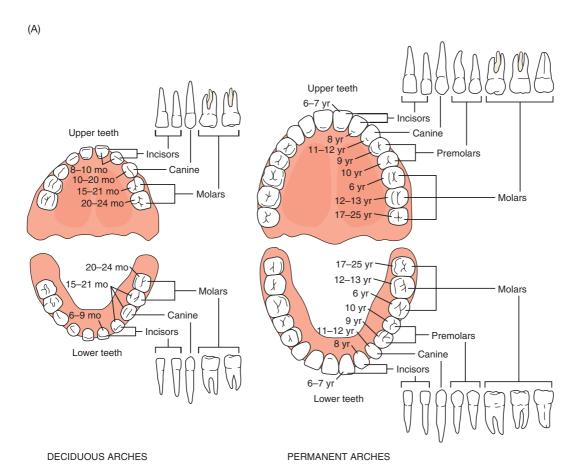

Figure 6-27. (A) Age of eruption of teeth in the permanent and deciduous arches. (continues)

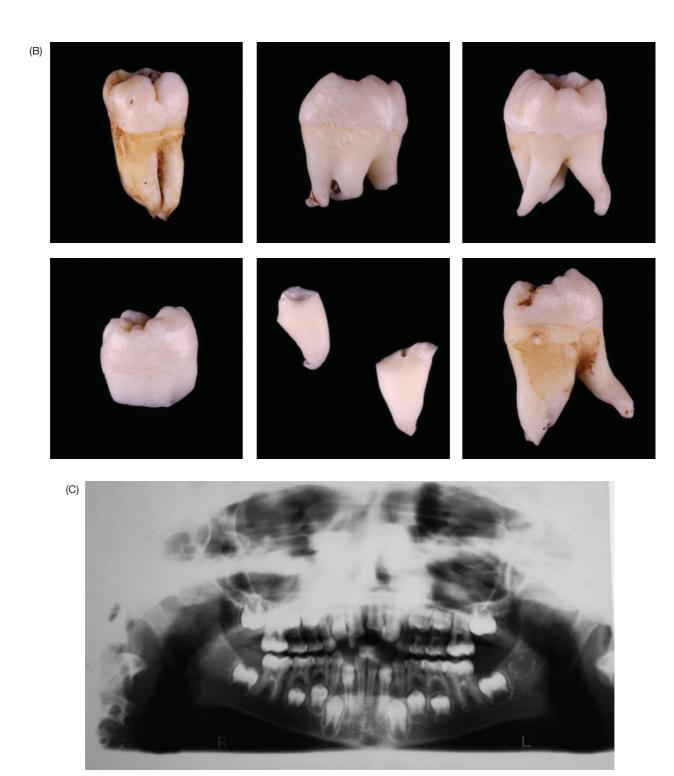

Figure 6-27 continued. (B) Individual deciduous and permanent teeth: Top row: adults 3rd molars; Bottom, left to right: deciduous molar, deciduous cuspids, deciduous molar. (C) Pantomagraph of mixed dentition. Note the presence of unerupted permanent teeth within the maxilla and mandible.

Source: (C) Delmar/Cengage Learning and (D) Photograph courtesy of Dr. P. Chad Ellis, D.D.S.

Table 6-3. Timeline for eruption of mandibular and maxillary dentition.						
	EARLIEST AGE OF EXPECTED ERUPTION	TYPE OF DENTITION	MANDIBULAR DENTITION	MAXILLARY DENTITION		
	5 mo.	Deciduous	Central incisors			
	6 mo.	Deciduous		Central incisors		
公文是实行 多	7 mo.	Deciduous	Lateral incisors			
	8 mo.	Deciduous		Lateral incisors		
	10 mo.	Deciduous	First molars			
	16 mo.	Deciduous	Cuspids	Cuspids		
	20 mo.	Deciduous	Second molars			
一方列和阿尔	36 mo.			Second molars		
1577 A 1611	6 years	Permanent	Central incisors First molars	First molars		
	7 years	Permanent	Lateral incisors	Central incisors		
相手 生	8 years	Permanent		Lateral incisors		
	9 years	Permanent	Cuspids			
	10 years	Permanent	First bicuspids	First bicuspids Second bicuspids		
	11 years	Permanent	Second bicuspids	Cuspids		
	12 years	Permanent	Second molars	Second molars		
	17 years	Permanent	Third molars	Third molars		

Source: Based on data of Behrman, Vaughan, & Nelson, 1987.

The permanent teeth that replace deciduous teeth are called successional teeth. The third molar and bicuspids erupt in addition to the original constellation and thus are referred to as **superadded**.

Dental Occlusion

The primary purpose of dentition is mastication, and this fact makes the orientation of teeth of the utmost importance. **Occlusion** is the



Dental Anomalies

There are numerous developmental dental anomalies. Children may be born with supernumerary teeth (teeth in addition to the normal number), or teeth may be smaller than appropriate for the dental arch (microdontia). Teeth may fuse together at the root or crown. In addition to this, enamel may be extremely thin or even missing from the surface of the tooth (amelogenesis imperfecta), or the enamel may be stained by use of the antibiotic tetracycline or fluoride.

process of bringing the upper and lower teeth into contact, and proper occlusion is essential for successful mastication. Clearly, if the upper molars do not make contact with the lower molars, no grinding will occur. We will discuss the orientation of the upper and lower dental arches, as well as orientation that the individual teeth can take within the arches. These terms of orientation will serve you well as you prepare for your clinical work, because they are central to the oral-peripheral examination of teeth.

To discuss this orientation, first examine your own dental arch relationship. Lightly tap your molars, and then bite down lightly and leave them occluded. This sets the orientation of the arches. With your teeth making contact in this manner, open your lips so that you can see the front teeth while looking at a mirror. If you have a Class I occlusal relationship between your upper and lower teeth, the first molar of the mandibular arch is one-half tooth advanced of the maxillary molar. Your upper incisors project beyond the lower incisors vertically by a few millimeters (termed **overjet**), and the upper incisors naturally hide the lower incisors (termed overbite) so that only a little of the lower teeth will show. This Class I occlusion (also known as **neutroclusion**) (see Figure 6-28) is considered the normal relationship between the molars of the dental arches.

In Class II malocclusion, the first mandibular molars are retracted at least one tooth from the first maxillary molars. This is sometimes the product of relative micrognathia, a condition in which the mandible is small in relation to the maxillae (see Figure 6-29).

A Class III malocclusion is identified if the first mandibular molar is advanced farther than one tooth beyond the first maxillary molar. Thus, in Class II malocclusion the mandible is retracted, whereas in Class III the mandible is protruded. There is a Class I malocclusion, as well. This is defined as an occlusion in which there micrognathia: Gr., micro, small + gnathos, jaw

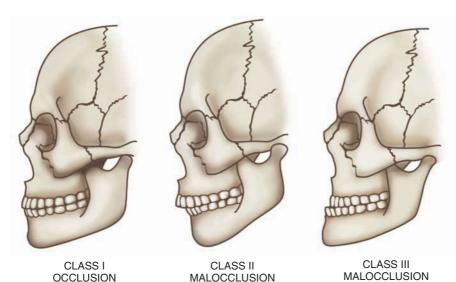

Figure 6-28. Types of malocclusion. Source: Delmar/Cengage Learning.

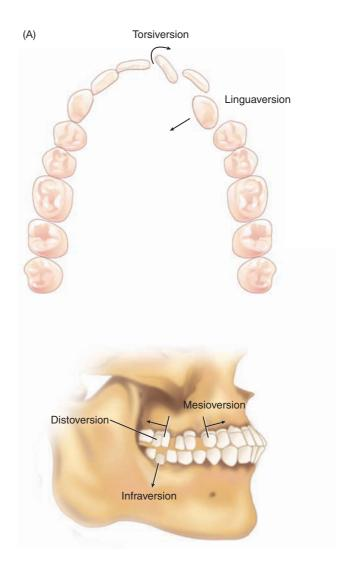

Figure 6-29. (A) Graphic representation of torsiversion, linguaversion, infraversion, distoversion, and mesioversion. (continues)

is normal orientation of the molars, but an abnormal orientation of the incisors.

Individual teeth may be misaligned as well. If a tooth is rotated or twisted on its long axis, it has undergone torsiversion. If it tilts toward the lips, it is referred to as labioverted, whereas tilting toward the tongue is **linguaverted** (see Figure 6-29A). When molars tilt toward the cheeks, it is called buccoversion. A tooth that tilts away from the midline along the arch is said to be **distoverted**, whereas one tilting toward that midline between the two central incisors is **mesioverted**. When a tooth does not erupt sufficiently to make occlusal contact with its pair in the opposite arch, it is said to be infraverted; the tooth that erupts too far is said to be supraverted. In some cases the front teeth may not demonstrate the proper occlusion because teeth in the posterior arch prohibit anterior contact, a condition that is termed **persistent open bite**.

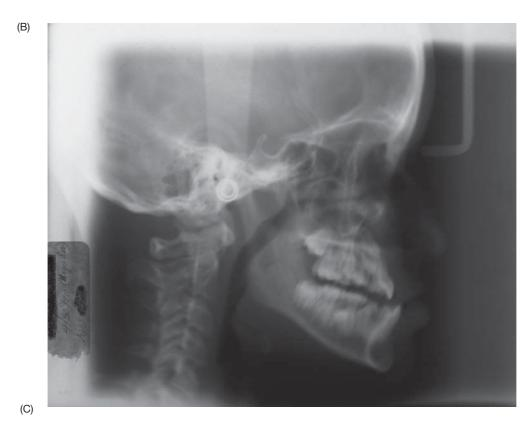

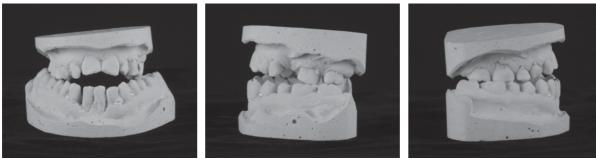

Figure 6-29 continued. (B) Radiograph of prognathic mandible that was later surgically corrected. (C) Dental impression of young adult with significant oromyofunctional disorder, revealing extreme palatal arch, distoversion, torsiversion, linguaversion, and labioversion secondary to tongue thrust. Note evidence of gingival lesion (gum recession) secondary to retained tongue thrust.

If supraversion prohibits the posterior teeth from occlusion, it is called **persistent closed bite**. As you examine the dental orientation of the photographs in Figure 6-29B and 6-29C, attend closely to the variety of misalignments in this dentition. The cast in Figure 6-29C was made from the teeth of a young man with Down syndrome who had the typical congenitally low muscle tone as well as marked and uncorrected tongue thrust.



Supernumerary Teeth

Supernumerary teeth arise from a developmental anomaly in which the embryonic dental lamina produces excessive numbers of tooth buds. When this occurs, the individual will be born with more teeth than predicted, often resulting in "twinning" of incisors. Below is a report from J. M. Harris, D.D.S., of a child he saw in his dental practice in Idaho Falls, Idaho.

An eight-year-old girl was brought to Dr. Harris's clinic with the complaint that one of her deciduous teeth needed to be extracted due to her age. Dr. Harris performed panelipse radiography to verify that the permanent teeth were present prior to the extraction, but the radiograph revealed supernumerary teeth in the left mandibular arch in the bicuspid region.

Extraction of the decayed deciduous tooth revealed a pocket of 15 supernumerary teeth: Some were simply tooth buds, but some had developed small roots and looked like fully formed molars. In an arch built ultimately for 16 teeth, that would be a significant addition!

The cluster was removed, Gelfoam was placed in the cavity, and sutures closed the space. There were no further complications.

In summary:

- The **teeth** are housed within the **alveoli** of the **maxillae** and mandible, and consist of incisors, cuspids, bicuspids, and molars.
- Each tooth has a **root** and **crown**, with the surface of the crown composed of **enamel** overlying **dentin**.
- Each tooth has a **medial**, **distal**, **lingual**, **buccal** (or labial), and occlusal surface; the occlusal surface reflects the function of the teeth in the omnivorous human dental arch.
- Clinical eruption of the deciduous arch begins between six and nine months of age, while the **permanent arch** emerges between six and nine years.
- Class I occlusion refers to normal orientation of mandible and maxillae, while Class II malocclusion refers to a relatively retracted mandible. Class III malocclusion refers to a relatively protruded mandible.
- Individual teeth may have aberrant orientation within the alveolus, including torsiversion, labioversion, linguaversion, distoversion, and mesioversion.
- Inadequately erupted or hypererupted teeth are referred to as infraverted and supraverted.



CAVITIES OF THE VOCAL TRACT

We mentioned that the source-filter theory depends upon cavities to shape the acoustic output. Before we show you the muscles associated with articulation, let us discuss how the cavities are shaped by the movements of those muscles. These are the oral, buccal, nasal, and pharyngeal cavities (see Figure 6-30).

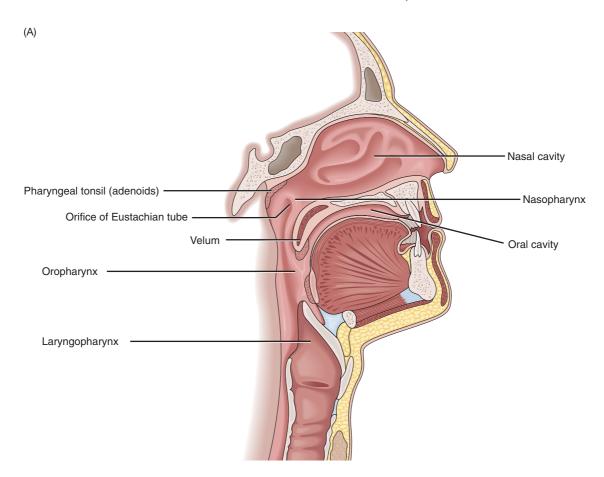

Figure 6-30. (A) Oral, nasal, and pharyngeal cavities. *(continues)* Source: Delmar/Cengage Learning.

The **oral cavity** is the most significant cavity of the speech mechanism, as it undergoes the most change during the speech act. Its shape can be altered by the movement of the tongue or mandible.

The oral cavity extends from the oral opening, or mouth, in front to the faucial pillars in back. The oral opening is strongly involved in articulation, being the point of exit of sound for all orally emitted phonemes (i.e., all sounds except those emitted nasally). The lips of the mouth are quite important for the articulation of a number of consonants and vowels.

This is a good opportunity to take a guided tour of your own mouth (see Figure 6-31). Palpate the roof of your mouth (you can use your tongue to feel this if you wish). The hard roof of your mouth is the **hard palate**. The prominent ridges running laterally are the **rugae**, potentially useful structures in the formation of the bolus of food during deglutition and serving as a landmark in articulation. The **median raphe** divides the hard palate into two equal halves.

As you run your tongue or finger back along the roof of your mouth, you can feel the point at which the hard palate suddenly becomes soft. This is the juncture of the hard and soft palates, and the soft portion is the **soft palate** or **velum**, with the **uvula** marking the terminus of the velum. The velum is the movable muscle mass separating the oral and

rugae: Gr., crease

raphe: L., folds or creases

velum: L., veil

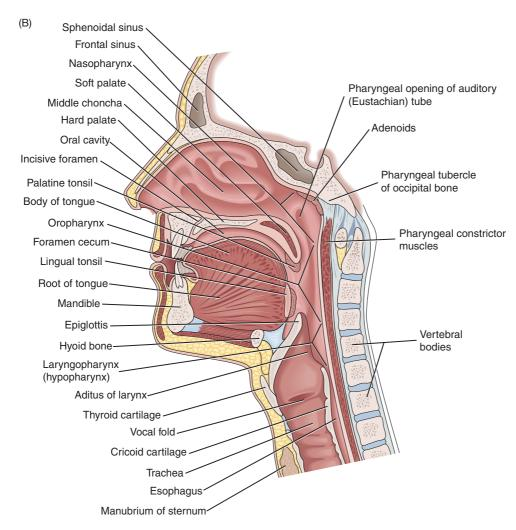

Figure 6-30 continued. (B) Detail of structures and cavities.

nasal cavities (or more technically, the oropharynx and nasopharynx, as you shall see). The velum is attached in front to the palatine bone and is thus a muscular extension of the hard palate.

On either side of the soft palate and continuous with it are two prominent bands of tissue. These are the **anterior** and **posterior faucial pillars**, and they mark the posterior margin of the oral cavity. The teeth and alveolar ridge of the maxillae make up the lateral margins of the oral cavity. The tongue occupies most of the lower mouth.

Between the anterior and posterior faucial pillars you may see the **palatine tonsils**. These masses of lymphoid tissue are situated between the pillars on either side and even invade the lateral undersurface of the soft palate. Medial to these tonsils, on the surface of the tongue, are the lingual tonsils (to be discussed).

The **buccal cavity** lies lateral to the oral cavity, composed of the space between the posterior teeth and the cheeks of the face.

fauces: L., throat

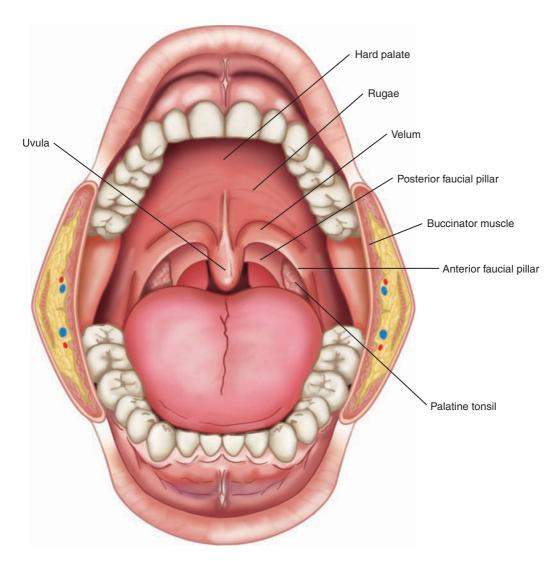

Figure 6-31. Anterior view of the oral cavity.

It is bounded by the cheeks laterally, the lips in front, and the teeth medially. The posterior margin is at the third molar. This space plays a role in oral resonance when the mandible is depressed to expose it, is involved in high-pressure consonant production, and is the source of the distortion heard in the misarticulation known as the lateral /s/.

The **pharyngeal cavity**, or **pharynx**, is broken into three logically named regions. You can envision the pharynx as a tube approximately 12 cm in length, extending from the vocal folds, below, to the region behind the nasal cavities, above. This tube is lined with muscle capable of constricting the size of the tube to facilitate deglutition, and this musculature plays an important role in effecting the closure of the **velopharyngeal port**, the opening between the oropharynx and nasopharynx.

The **oropharynx** is the portion of the pharynx immediately posterior to the fauces, bounded above by the velum. The lower boundary of the oropharynx is the hyoid bone, which marks the upper boundary of the laryngopharynx. The laryngopharynx (or **hypopharynx**) is bounded anteriorly by the epiglottis and inferiorly by the esophagus.

The third pharyngeal space is the **nasopharynx**, the space above the soft palate, bounded posteriorly by the pharyngeal protuberance of the occipital bone and by the nasal choanae in front. The lateral nasopharyngeal wall contains the **orifice** of the **Eustachian tube** (also known as the **auditory tube**; see Figure 6-30).

Although minute, the Eustachian tube serves an extremely important function in that it provides a means of aerating the middle ear cavity. Recognize that the nasopharynx is on a level with the ears, so that the tube connecting the nasopharynx with the middle ear space must course slightly up, back, and out to reach that cavity. The Eustachian tube is actively opened through contraction of the tensor veli palatini muscle, as discussed later in this chapter. The bulge of tissue partially encircling the orifice of the Eustachian tube is the **torus tubarius**, and the ridge of tissue coursing down from the orifice is the salpingopharyngeal fold—actually the salpingopharyngeus muscle covered with mucous membrane.

Also within the nasopharynx is the **pharyngeal tonsil** (also known as adenoids). This mass of lymphoid tissue is typically found to arise from the base of the posterior nasopharynx. By virtue of its proximity to the velopharyngeal port, the tissue of the pharyngeal tonsil may provide support for velar function. Removal of the adenoids from children with short or hypotrophied soft palates may result in persistent hypernasality.

The final cavities of concern to articulation are the nasal cavities (see Figure 6-32). The nasal cavities are produced by the paired maxillae, palatine, and nasal bones, and are divided by the nasal septum, made up of the singular vomer bone, perpendicular plate of the ethmoid, and the cartilaginous septum (as discussed in section the "Bones of the Face and Cranial Skeleton"). The nasal cavities and turbinates are covered with mucous membrane endowed with beating and secreting epithelia, as well as a rich vascular supply. The moisture inherent in the nasal mucosa, combined with the rich vascular supply of the nasal tissue, serves to humidify and warm the air as it enters the passageway. Beating epithelia propel encapsulated pollutants toward the nasopharynx, from whence they slowly work their way toward the esophagus, to be swallowed (a much better fate than being deposited in the lungs).

The nares or nostrils mark the anterior boundaries of the nasal cavities, while the **nasal choanae** are the posterior portals connecting the nasopharynx and nasal cavities. The floor of the nasal cavity is the hard palate of the oral cavity, specifically the palatine processes of the maxillae and horizontal plates of the palatine bones.

salpingopharyngeal: Gr., salpinx, tube + pharynx

choanae: Gr., funnel

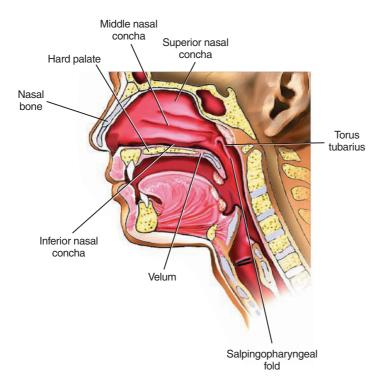

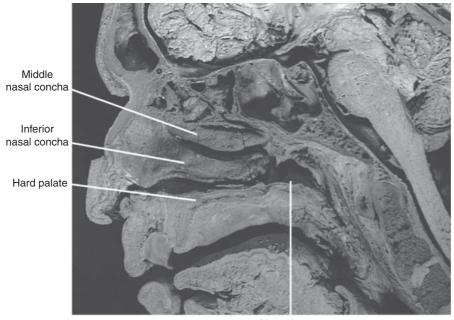

Nasopharynx

Figure 6-32. Nasal cavity and nasopharynx.

Source: Delmar/Cengage Learning.



Palpation of the Oral Cavity

This palpation exercise is best performed with one of your friends and requires aseptic procedures. You will want to perform it under the guidance of your instructor, as this will be a procedure that will carry into the oral peripheral examination in your clinical practice. A flashlight will help you identify structures.

Have your friend open his or her mouth as you look inside. Ensure that your nondominant hand (e.g., left hand if you are right-handed) is the only hand that holds the flashlight, as the other hand is gloved and must not touch anything but your friend. Ask your friend to say ah and watch the velum in back elevate. Look for presence or absence of the palatine tonsils between the faucial pillars. Shine the light on the hard palate and note the median raphe and rugae. Now palpate both of these structures, running your finger back along both sides of the median raphe of the hard palate. Palpate the margin of the hard and soft palate, being sensitive to the fact that this may elicit a gag reflex in some people. As you palpate the hard palate, be sensitive to the potential presence of occult (hidden; submucous) clefts of the hard palate.

Have your friend bite lightly on his or her molars and hold his or her teeth closed but lips open for an /i/ vowel. With the gloved finger, palpate the lateral margins of the teeth and gums. With a tongue depressor, move the cheeks away from the teeth and examine the relationship between the upper and lower teeth for occlusion.

Pull the lower lip down gently and examine the labial frenulum. Ask your friend to open the mouth and elevate the tongue, and examine the lingual frenulum.

To summarize, the **cavities** of the articulatory system can be likened to a series of linked tubes.

- The most posterior of the tubes is the vertically directed pharynx, made up of the laryngopharynx, oropharynx, and nasopharynx.
- The horizontally coursing tube representing the nasal cavities arises from the nasopharynx, with the nasal and nasopharyngeal regions entirely separated from the oral cavity by elevation of the **soft palate**.
- The large tube representing the **oral cavity** is flanked by the small buccal cavities.
- The shape and size of the oral cavity is altered through movements of the tongue and mandible, and the nasal cavity may be coupled with the oral/pharyngeal cavities by means of the **velum**.

Let us examine the muscles involved in the articulatory system. Appendix E may assist you in your study of these muscles.

Eustachian Tube Development

The Eustachian tube is the communicative port between the nasopharynx and middle ear cavity. It is opened during deglutition and yawning and provides a means of aeration of the middle ear cavity. In the adult, the Eustachian tube courses down at an angle of about 45°. In the infant, the tube is more horizontal, with the shift in the angle of descent brought about by head growth. It is felt that this horizontal course in the infant contributes to middle ear disease, with the assumption being that liquids and bacteria have a lowresistance path to the middle ear from the nasopharynx of an infant being bottle-fed in the supine position.



MUSCLES OF THE FACE AND MOUTH

The articulatory system is dominated by three significant structures, the lips, the tongue, and the velum. Movement of the lips for speech is a product of the muscles of the face, while the tongue capitalizes on its own musculature and that of the mandible and hyoid for its movement. The muscles of the velum elevate that structure to completely separate the oral and nasal regions. Table 6-4 may assist you in organizing the muscles of the face and mouth, while Figure 6-33 will help you recognize their functions.



Muscles of the Face

- Orbicularis oris
- Risorius
- Buccinator
- Levator labii superioris
- Zygomatic minor
- Levator labii superioris alaeque nasi
- Levator anguli oris
- Zygomatic major
- Depressor labii inferioris
- Depressor anguli oris
- Mentalis
- Platysma

Orbicularis Oris. The lips form the focus of the facial muscles, as their movement largely determines their function in both facial expression and speech (see Figure 6-33). The lips consist of muscle and mucous membrane that is richly invested with vascular supply, a trait made apparent by the translucent superficial epithelia. Although the lips serve a significant articulatory function, their social, cultural, and aesthetic values as a central feature of the face are quite important. In cases where

	Table 6-4 Muscles of articulation	n
	MUSCLES OF THE FACE	
	Orbicularis oris	Levator anguli oris
	Risorius	Zygomatic major
	Buccinator	Depressor labii inferioris
	Levator labii superioris	Depressor anguli oris
	Zygomatic minor	Mentalis
	Levator labii superioris alaeque nasi	Platysma
A GALLEY OF	INTRINSIC TONGUE MUSCLES	
	Superior longitudinal	
A 1 4	Inferior longitudinal	
	Transverse	
	Vertical	
	EXTRINSIC TONGUE MUSCLES	
	Genioglossus	
	Hyoglossus	
	Styloglossus	
	Chondroglossus	
	Palatoglossus	
	MANDIBULAR ELEVATORS AND DEPRE	ssors
	Masseter	Digastricus muscle
	Temporalis muscle	Mylohyoid muscle
	Medial pterygoid muscle	Geniohyoid muscle
	Lateral pterygoid muscle	Platysma
	MUSCLES OF THE VELUM	
	Levator veli palatini	
	Musculus uvulae	
	Tensor veli palatini	
	Palatoglossus	
	Palatopharyngeus	
	PHARYNGEAL MUSCULATURE	
	Superior pharyngeal constrictor	Thyropharyngeus muscle
	Middle pharyngeal constrictor	Salpingopharyngeus muscle
	Inferior pharyngeal constrictor	Stylopharyngeus muscle
	Cricopharyngeal muscle	

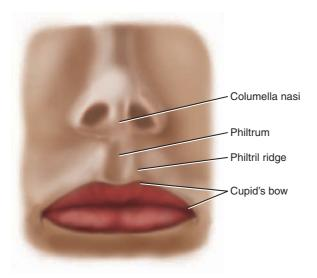

Figure 6-33. Landmarks of the lips.

symmetry and morphology of the lips are compromised, as in clefting of the lip, the plastic surgeon will perform precise examination and measurement of the structure prior to performing exacting procedures to restore aesthetic balance.

To the plastic surgeon, the fine points of the **cupid's bow** are extremely important. The symmetry of this region is judged by the grace of its curve and its relationship to the **columella** and **philtrum**.

The **orbicularis oris** has been characterized as both a single muscle encircling the mouth opening (see Figure 6-34) and paired upper and lower muscles (orbicularis oris superior and orbicularis **oris inferior**). As we shall see in Chapter 7, there is ample evidence for *functional* differentiation of the upper and lower orbicularis oris. The upper and lower orbicularis or is act much like a drawstring to pull the lips closer together and effect a labial seal. The orbicularis oris is innervated by the mandibular marginal and lower buccal branches of the VII facial nerve.

The orbicularis oris serves as the point of insertion for many other muscles and interacts with the muscles of the face to produce the wide variety of facial gestures of which we are capable. The muscles inserting into the orbicularis oris have different effects, based on their columella: L., small column

Muscle: Orbicularis oris inferior and superior

Origin: Corner of lips

Course: Laterally within lips Opposite corner of lips Insertion:

Innervation: VII facial nerve

Function: Constrict oral opening

330 Chapter 6

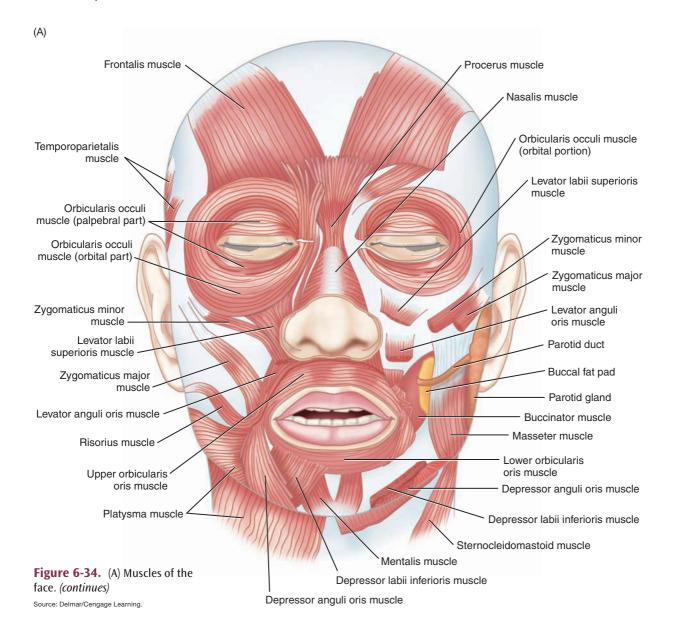

course and point of insertion into the lips. The risorius and buccinator muscles insert into the corners of the mouth and retract the lips. The depressor labii inferioris depresses the lower lip, and the levator labii superioris, zygomatic minor, and levator labii superioris alaeque nasi muscles elevate the upper lip. The zygomatic major muscle elevates and retracts the lips, whereas the depressor anguli oris depresses the corner of the mouth. The levator anguli oris pulls the corner of the mouth up and medially.

Risorius Muscle. It is evident from the course of the buccinator and risorius that they retract the corners of the mouth (see Figure 6-34). The buccinator is the dominant muscle of the cheeks. The **risorius muscle** is the most superficial of the pair, originating from the posterior region of

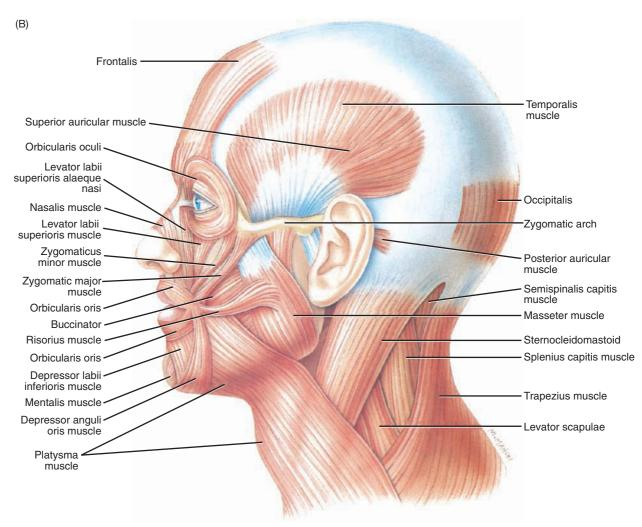

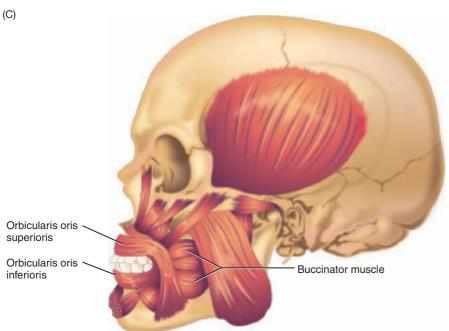

Figure 6-34 continued. (B) lateral view of facial

(B) lateral view of facial muscles. (C) Relationship among facial muscles and pharyngeal constrictor muscles. Note that the orbicularis oris are continuous with the buccinator muscle, and ultimately with the superior pharyngeal constrictor.

Source: Delmar/Cengage Learning.

the face along the fascia of the masseter muscle. The risorius is considerably smaller than the buccinator, coursing forward to insert into the corners of the mouth. The function of the risorius muscles is to retract the lips at the corners, facilitating smiling and grinning. Innervation of the risorius is by means of the buccal branch of the VII facial nerve.

Buccinator Muscle. The **buccinator muscle** ("bugler's muscle") lies deep to the risorius, following a parallel course. It originates at the pterygomandibular ligament, a tendinous slip running from the hamulus of the internal pterygoid plate of the sphenoid to the posterior mylohyoid line of the inner mandible. Fibers of the buccinator also arise from the posterior alveolar portion of the mandible and maxillae, while the posterior fibers appear to be continuous with those of the superior pharyngeal constrictor. The buccinator courses forward to insert into the upper and lower orbicularis oris.

The buccinator, like the risorius, is primarily involved in mastication. The buccinator is used to move food onto the grinding surfaces of the molars, and contraction of this muscle tends to constrict the oropharynx. The buccinator is innervated by the buccal branch of the VII facial nerve.

Levator Labii Superioris, Zygomatic Minor, and Levator Labii Superioris *Alaeque Nasi Muscles.* The levator labii superioris, zygomatic minor, and levator labii superioris alaeque nasi share a common insertion into the mid-lateral region of the upper lip, such that some anatomists refer to them as heads of the same muscle. The three hold the major responsibility for the elevation of the upper lip.

Muscle: Risorius

Origin: Posterior region of the face along the fascia of the masseter

Forward Course:

Insertion: Orbicularis oris at the corners of mouth Innervation: Buccal branch of the VII facial nerve

Function: Retracts lips at the corners

Buccinator Muscle:

Origin: Pterygomandibular ligament

Course: **Forward**

Insertion: Orbicularis oris at the corners of mouth Innervation: Buccal branch of the VII facial nerve

Function: Moves food onto the grinding surfaces of the molars;

constricts oropharynx

The medial-most **levator labii superioris alaeque nasi** courses nearly vertically along the lateral margin of the nose, arising from the frontal process of the maxilla. The intermediate **levator labii superioris** originates from the infraorbital margin of the maxilla, coursing down and in to the upper lip. The **zygomatic minor** begins its downward course from the facial surface of the zygomatic bone.

Together, these three muscles are the dominant forces in lip elevation. Working in conjunction, these muscles readily dilate the oral opening, and fibers from the levator labii superioris alaeque nasi that insert into the wing of the nostril will flare the nasal opening. The levator labii superioris, zygomatic minor, and levator labii superioris alaeque nasi are innervated by the buccal branches of the VII facial nerve.

Levator Anguli Oris. The **levator anguli oris** arises from the canine fossa of the maxilla, coursing to insert into the upper and lower lips. This muscle is obscured by the levator labii superioris. The levator anguli oris draws the corner of the mouth up and medially. The levator anguli oris is innervated by the superior buccal branch of the VII facial nerve.

zygomatic: Gr., zygoma, cheekbone

Muscle: Levator labii superioris

Origin: Infraorbital margin of the maxilla

Course: Down and in to the upper lip

Insertion: Mid-lateral region of the upper lip

Innervation: Buccal branches of the VII facial nerve

Function: Elevates the upper lip

Muscle: Zygomatic minor

Origin: Facial surface of the zygomatic bone

Course: Downward

Insertion: Mid-lateral region of upper lip

Innervation: Buccal branches of the VII facial nerve

Function: Elevates the upper lip

Muscle: Levator labii alaeque nasi superioris

Origin: Frontal process of maxilla

Course: Vertically along the lateral margin of the nose

Insertion: Mid-lateral region of the upper lip
Innervation: Buccal branches of the VII facial nerve

Function: Elevates the upper lip

Muscle: Levator anguli oris
Origin: Canine fossa of maxilla

Course: Down

Insertion: Corners of upper and lower lips

Innervation: Superior buccal branches of VII facial nerve

Function: Draws corner of mouth up and medially

Zygomatic Major. The **zygomatic major muscle** (zygomaticus) arises lateral to the zygomatic minor on the zygomatic bone. It takes a more oblique course than the minor, inserting into the corner of the orbicularis oris. The zygomatic major elevates and retracts the angle of the mouth, as in the gesture of smiling. The zygomatic major muscle is innervated by the buccal branches of the VII facial nerve.

Depressor Labii Inferioris. The **depressor labii inferioris** is the counterpart to the levator triad listed previously. It originates from the mandible at the oblique line, coursing up and in to insert into the lower lip. Contraction of the depressor labii inferioris dilates the orifice of the mouth by pulling the lips down and out. The depressor labii inferioris is innervated by the mandibular marginal branches of the VII facial nerve.

Muscle: Zygomatic major (zygomaticus)

Origin: Lateral to the zygomatic minor on zygomatic bone

Course: Obliquely down

Insertion: Corner of the orbicularis oris

Innervation: Buccal branches of the VII facial nerve **Function:** Elevates and retracts the angle of mouth

Muscle: Depressor labii inferioris

Origin: Mandible at the oblique line

Course: Up and in to the lower lip

Insertion: Lower lip

Innervation: Mandibular marginal branch of the VII facial nerve

Function: Dilates orifice by pulling the lips down and out

Depressor Anguli Oris. The **depressor anguli oris** (triangularis) originates along the lateral margins of the mandible on the oblique line. Its fanlike fibers converge on the orbicularis oris and upper lip at the corner. Contraction of the depressor anguli oris will depress the corners of the mouth and, by virtue of attachment to upper lip, help compress the upper lip against the lower lip, as well as help produce a frown. The depressor anguli oris is innervated by the mandibular marginal branch of the VII facial nerve.

Mentalis Muscle. The mentalis muscle arises from the region of the incisive fossa of the mandible, coursing down to insert into the skin of the chin below. Contraction of the mentalis elevates and wrinkles the chin and pulls the lower lip out, as in pouting. The mentalis receives its innervation via the mandibular marginal branch of the facial nerve.

Platysma. The **platysma** is more typically considered a muscle of the neck, but it is discussed here because of its function as a mandibular depressor. The platysma arises from the fascia overlying the pectoralis major and deltoid, coursing up to insert into the corner of the mouth, the region below the symphysis mente, and the lower margin of the mandible, fanning as well to insert into the skin near the masseter. The platysma is highly variable, but appears to assist in the depression of the mandible. Its proximity to the external jugular vein has led to speculation that it promotes venous drainage. The platysma is innervated by the cervical branch of the VII facial nerve.

platysma: Gr., plate

Muscle: Depressor anguli oris (triangularis)

Origin: Lateral margins of the mandible on the oblique line

Course: Fanlike upward

Insertion: Orbicularis oris and upper lip corner

Innervation: Mandibular branch of the VII facial nerve

Function: Depresses corners of mouth and helps compress the upper

lip against the lower lip

Muscle: Mentalis

Origin: Region of the incisive fossa of mandible

Course: Down

Insertion: Skin of the chin below

Innervation: Mandibular marginal branch of the VII facial nerve **Function:** Elevates and wrinkles chin and pulls the lower lip out

Muscle: Platysma Origin: Fascia overlaying pectoralis major and deltoid Course: Insertion: Corner of the mouth, region below symphysis mente, lower margin of mandible, and skin near masseter Cervical branch of the VII facial nerve **Innervation: Function:** Depresses the mandible

> In summary, the muscles of **facial expression** are important for articulation involving the lips.

- Numerous muscles insert into the **orbicularis oris** inferior and superior muscles, providing a flexible system for lip **protrusion**, closure, retraction, elevation, and depression.
- The **risorius** and **buccinator** muscles assist in the retraction of the lips, as well as supporting entrapment of air within the oral cavity.
- The contraction of the **levator labii superioris**, **zygomatic** minor, and levator labii superioris alaeque nasi elevates the upper lip, and the contraction of the **depressor labii inferioris** depresses the lower lip.
- The contraction of the **zygomatic major** muscle elevates and retracts the angle of the mouth, while the depressor labii **inferioris** pulls the lips down and out.
- The **depressor anguli oris** muscle depresses the corner of the mouth, the **mentalis** muscle elevates and wrinkles chin and pulls the lower lip out, and the **platysma** depresses the mandible.

Muscles of the Mouth

Musculature of the mouth is dominated by intrinsic and extrinsic muscles of the tongue, as well as those responsible for the elevation of the soft palate. Movement of the tongue is an interesting engineering feat, as you shall see.

The Tongue

The tongue is a massive structure occupying the floor of the mouth. If you take a moment to examine Figure 6-35, you can get some notion of the magnitude of this organ. When a child uses the tongue as an expressive instrument, he or she protrudes only a small portion of it, leaving the bulk of the tongue within the mouth. We divide the muscles of the tongue into intrinsic and extrinsic musculature, a division that proves to be both anatomical and functional. The extrinsic muscles tend to move the tongue into the general region desired, while the intrinsic muscles tend to provide the fine, graded control of the articulatory gesture. The tongue is primarily involved in mastication and deglutition, being responsible for movement of food within the oral cavity to position it for chewing and to propel it backward for swallowing.



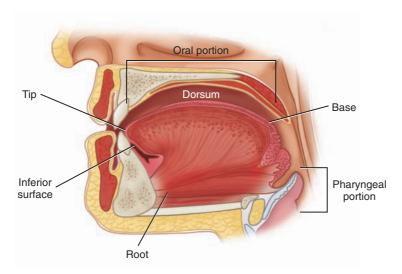

Figure 6-35. Demarcation of regions of the tongue.

Source: Delmar/Cengage Learning.

The tongue is divided longitudinally by the **median fibrous septum**, a dividing wall between right and left halves that serves as the point of origin for the transverse muscle of the tongue (see Figure 6-38). The septum originates at the body of the hyoid bone via the hyoglossal membrane, forming the tongue attachment with the hyoid. The septum courses the length of the tongue.

It is useful to divide the tongue into regions as we discuss its characteristics (see Figure 6-35). The superior surface is referred to as the **dorsum**, and the anterior-most portion is the **tip** or **apex**. The **base** of the tongue is the portion of the tongue that resides in the oropharynx. The portion of the tongue surface within the oral cavity, referred to as the **oral** or **palatine surface**, makes up about two-thirds of the surface of the tongue. The other third of the tongue surface lies within the oropharynx and is referred to as the **pharyngeal surface**.

The mucous membrane covering the tongue dorsum has numerous landmarks (see Figure 6-36). The prominent central or **median sulcus** divides the tongue into left and right sides. The posterior of the tongue is invested with **lingual papillae**, small, irregular prominences on the surface of the tongue. The **terminal sulcus** marks the posterior palatine surface, and the center of this groove is the **foramen cecum**, a deep recess in the tongue.

Beneath the membranous lining of the pharyngeal surface of the tongue are **lingual tonsils**, groups of lymphoid tissue. Working in conjunction with the pharyngeal and palatine tonsils, the lingual tonsils form the final portion of the ring of lymphatic tissue in the oral and pharyngeal cavities. Tonsils tend to atrophy over time. Although the pharyngeal and palatine tonsils may be quite prominent during childhood, they are markedly diminished in size by puberty.

The tongue is invested with taste buds to convey the gustatory sense. The anterior tongue has receptors that are primarily sensitive to both sweet and sour tastes, and the sides of the tongue are primarily sensitive to sour tastes. Bitter tastes are sensed near the terminal sulcus. The sensors, or "taste buds," are located in the various papillae found on the tongue, as will be discussed in detail in Chapter 8.

papillae: L., nipple

cecum: L., caecum, blindness

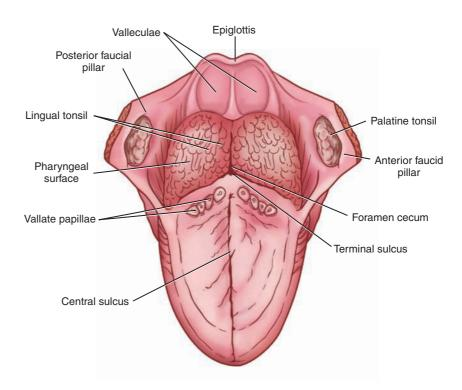

Figure 6-36. Landmarks of the tongue.

If you examine the inferior surface of your tongue in a mirror, you will see three important landmarks (see Figure 6-37). Notice the rich vascular supply on that undersurface: Medications administered under the tongue will be very quickly absorbed into the bloodstream. You

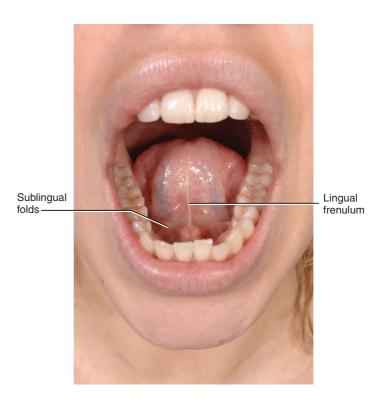

Figure 6-37. Inferior surface of tongue.

Source: Delmar/Cengage Learning.

will see a prominent band of tissue running from the inner mandibular mucosa to the underside of the tongue. The **lingual frenulum** (or **lingual frenum**) joins the inferior tongue and the mandible, perhaps stabilizing the tongue during the movement. Also notice the transverse band of tissue on either side of the tongue (the **sublingual fold**). At this point are the ducts for the sublingual salivary glands. Lateral to the lingual frenulum are the ducts for the submandibular salivary glands that are hidden under the mucosa on the inner surface of the mandible. These salivary glands and their function are discussed in detail in Chapter 8.

Intrinsic Tongue Muscles

The intrinsic muscles of the tongue include two pairs of muscles running longitudinally, as well as muscles coursing transversely and vertically. At the outset we should note that the intrinsic muscles interact in a complex fashion to produce the rapid, delicate articulations needed for speech and nonspeech activities. As we discuss each muscle, we will provide you with the basic function, but will deal thoroughly with the integration of these muscles in Chapter 7. Figure 6-38 will assist you in our discussion of these very important lingual muscles.

- Superior longitudinal
- Inferior longitudinal
- Transverse
- Vertical

Superior Longitudinal Muscle of the Tongue. The **superior longitudinal muscle** courses along the length of the tongue, comprising the upper layer of the tongue. This muscle originates from the fibrous submucous layer near the epiglottis, from the hyoid, and from the median fibrous septum. Its fibers fan forward and outward to insert into the lateral margins of the tongue and region of the apex. By virtue of their course and insertions, fibers of the superior longitudinal muscle tend to elevate the tip of the tongue. If one superior longitudinal muscle is contracted without the other, it will tend to pull the tongue toward the

Tongue Tie

The *lingual frenulum* is a band of tissue connecting the tongue to the floor of the mouth. It appears to assist in stabilizing the tongue during the movement but occasionally may be too short for proper lingual function. This condition, colloquially referred to as **tongue tie**, will result in difficulty elevating the tongue for phonemes requiring palatal or alveolar contact. The tongue may appear heart-shaped when protruded, resulting from the excessive tension on the midline by the short frenulum. A surgical procedure to correct the condition may be useful, although such surgery is not minor.

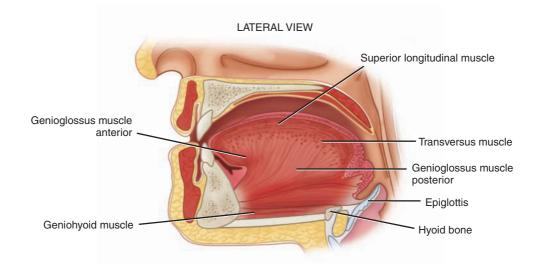

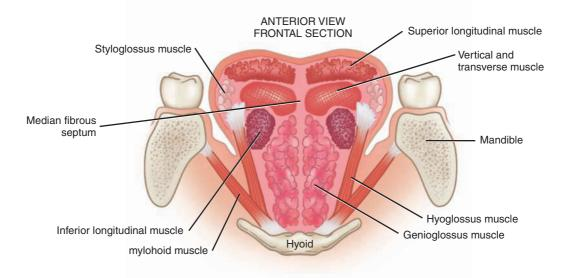

Figure 6-38. Intrinsic muscles of the tongue. (From the data of Netter, 1997.)

Muscle: Superior longitudinal Fibrous submucous layer near the epiglottis, the hyoid, and Origin: the median fibrous septum Fans forward and outward Course: Lateral margins of the tongue and region of apex Insertion: XII hypoglossal nerve **Innervation: Function:** Elevates, assists in retraction, or deviates the tip of the tongue side of contraction. Innervation of all intrinsic muscles of the tongue is by means of the XII hypoglossal nerve.

Inferior Longitudinal Muscle of the Tongue. The inferior longitudinal muscle originates at the root of the tongue and corpus hyoid, with fibers coursing to the apex of the tongue. This muscle occupies the lower sides of the tongue but is absent in the medial tongue base, which is occupied by the extrinsic genioglossus muscle (to be described in a later section). The inferior longitudinal muscle pulls the tip of the tongue downward and assists in the retraction of the tongue if co-contracted with the superior longitudinal. As with the superior longitudinal, unilateral contraction of the inferior longitudinal will cause the tongue to turn toward the contracted side and downward. Innervation of all intrinsic muscles of the tongue is by means of the contralateral XII hypoglossal nerve.

Transverse Muscles of the Tongue. The transverse muscles of the **tongue** provide a mechanism for narrowing the tongue. Fibers of these muscles originate at the median fibrous septum and course laterally to insert into the side of the tongue in the submucous tissue. Some fibers of the transverse muscle continue as the palatopharyngeus muscle, to be described in a later section. The transverse muscle of the tongue pulls the edges of the tongue toward the midline, effectively narrowing the tongue. Innervation of all intrinsic muscles of the tongue is by means of the XII hypoglossal nerve.

Muscle: Inferior longitudinal

Root of the tongue and corpus hyoid Origin:

Course: **Forward**

Insertion: Apex of the tongue **Innervation:** XII hypoglossal nerve

Function: Pulls tip of the tongue downward, assists in retraction, and

deviates the tongue

Muscle: Transverse muscles of the tongue

Origin: Median fibrous septum

Course: Laterally

Side of the tongue in the submucous tissue Insertion:

Innervation: XII hypoglossal nerve

Function: Provide a mechanism for narrowing the tongue

Vertical Muscles of the Tongue. The vertical muscles of the tongue run at right angles to the transverse muscles and flatten the tongue. Fibers of the vertical muscle course from the base of the tongue and insert into the membranous cover. The fibers of the transverse and vertical muscles interweave. Contraction of the vertical muscles pulls the tongue down into the floor of the mouth. Innervation of all intrinsic muscles of the tongue is by means of the XII hypoglossal nerve.

Extrinsic Tongue Muscles

- Genioglossus
- Hyoglossus
- Styloglossus
- Chondroglossus
- Palatoglossus

The intrinsic muscles of the tongue are responsible for precise articulatory performance, and the extrinsic muscles of the tongue tend to move the tongue as a unit. It appears that they set the general posture for articulation, with the intrinsic muscles performing the refined perfection of that action.

Genioglossus Muscle. The **genioglossus** is the prime mover of the tongue, making up most of its deeper bulk. As you can see from Figure 6-39, the genioglossus arises from the inner mandibular surface at the symphysis and fans to insert into the tip and dorsum of the tongue, as well as to the corpus of the hyoid bone.

Muscle: Vertical muscles of the tongue

Origin: Base of the tongue

Course: Vertically

Insertion: Membranous cover Innervation: XII hypoglossal nerve

Function: Pull the tongue down into the floor of the mouth

Muscle: Genioglossus

Origin: Inner mandibular surface at the symphysis

Course: Fans up, back, and forward

Insertion: Tip and dorsum of tongue and corpus hyoid

Innervation: XII hypoglossal nerve

Function: Anterior fibers retract the tongue; posterior fibers protrude

the tongue; together, anterior and posterior fibers depress

the tongue

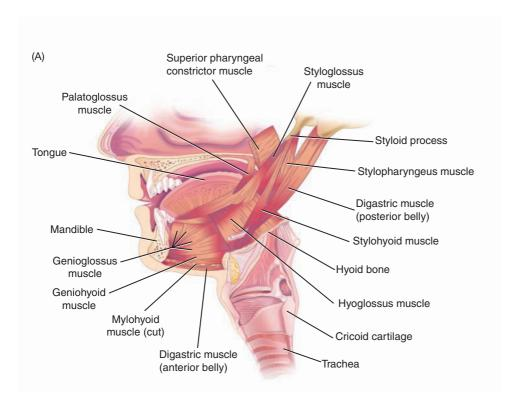

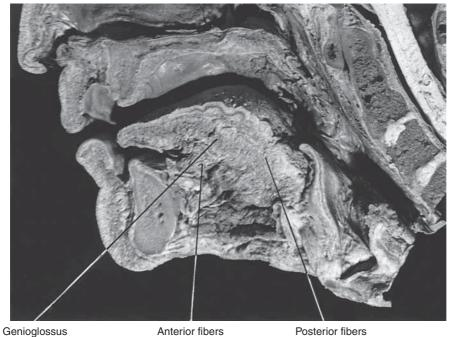

Figure 6-39. (A) Genioglossus and related muscles. *(continues)*Source: Delmar/Cengage Learning.

343

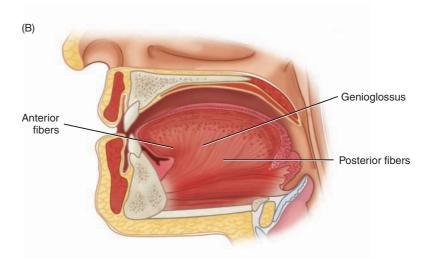

Figure 6-39 continued. (B) Drawing of photo showing landmarks.

The genioglossus muscle occupies a medial position in the tongue, with the inferior longitudinal muscle, hyoglossus, and styloglossus being lateral to it. Fibers of the genioglossus insert into the entire surface of the tongue but are sparse to absent in the tip. Contraction of the anterior fibers of the genioglossus muscle results in the retraction of the tongue, whereas contraction of the posterior fibers draws the tongue forward to aid protrusion of the apex. If both anterior and posterior portions are contracted, the middle portion of the tongue will be drawn down into the floor of the mouth, functionally cupping the tongue along its length. Needless to say, we will return to the interaction of the genioglossus and intrinsic muscles when we discuss deglutition. The genioglossus is innervated by the XII hypoglossal nerve.

Hyoglossus Muscle. As the name implies, the **hyoglossus** arises from the length of the greater cornu and lateral body of the hyoid bone, coursing upward to insert into the sides of the tongue between the styloglossus (to be discussed) and the inferior longitudinal muscles. The hyoglossus pulls the sides of the tongue down, in direct antagonism to the palatoglossus (to be discussed). The hyoglossus is innervated by the XII hypoglossal nerve.

Muscle: Hyoglossus

Origin: Length of greater cornu and lateral body of hyoid

Upward Course:

Insertion: Sides of the tongue between styloglossus and inferior

longitudinal muscles

XII hypoglossal nerve **Innervation:**

Function: Pulls sides of the tongue down **Styloglossus.** If you examine Figure 6-39 again, you will see that the styloglossus originates from the anterolateral margin of the styloid process of the temporal bone, coursing forward and down to insert into the inferior sides of the tongue. It divides into two portions: one interdigitates with the inferior longitudinal muscle, and the other with the fibers of the hyoglossus. As you can guess from the examination of the course and insertion of this muscle, contraction of the paired styloglossi will draw the tongue back and up. The styloglossus is innervated by the XII hypoglossal nerve.

Chondroglossus. The **chondroglossus** muscle is often considered to be part of the hyoglossus muscle. As with the hyoglossus, the chondroglossus arises from the hyoid (lesser cornu), coursing up to interdigitate with the intrinsic muscles of the tongue medial to the point of insertion of the hyoglossus. The chondroglossus is a depressor of the tongue. The chondroglossus is innervated by the XII hypoglossal nerve.

Palatoglossus. The **palatoglossus** may be functionally defined as a muscle of the tongue or of the velum, although it is more closely allied with palatal architecture and origin (see Figures 6-43 and 6-45). It will be described in a later section, but you should realize that it serves the dual purpose of depressing the soft palate or elevating the back of the tongue. The palatoglossus makes up the anterior faucial pillar.

chondroglossus: Gr., chondros, cartilage + glossus, tongue

Muscle: Styloglossus

Origin: Anterolateral margin of styloid process

Course: Forward and down

Insertion: Inferior sides of the tongue

Innervation: XII hypoglossal nerve

Function: Draws the tongue back and up

Muscle: Chondroglossus

Origin: Lesser cornu hyoid

Course: Up

Insertion: Interdigitates with intrinsic muscles of the tongue medial to

the point of insertion of hyoglossus

Innervation: XII hypoglossal nerve **Function:** Depresses the tongue Muscle: Palatoglossus

Origin: Anterolateral palatal aponeurosis

Course: Down

Insertion: Sides of posterior tongue

Innervation: Pharyngeal plexus from the XI accessory and X vagus nerves

Function: Elevates the tongue or depresses the soft palate

To summarize:

- The **tongue** is a massive structure occupying the floor of the mouth. It is divided by a **median fibrous septum** from where the transverse intrinsic muscle of the tongue originates.
- The tongue is divided into **dorsum**, **apex** (tip), and **base**.
- Fine movements of the tongue are produced by the contraction
 of the intrinsic musculature (transverse, vertical, inferior
 longitudinal, and superior longitudinal muscles of the
 tongue).
- Larger adjustments of lingual movement are completed through the use of extrinsic muscles. The genioglossus retracts, protrudes, or depresses the tongue. The hyoglossus and chondroglossus depress the tongue, while the styloglossus and palatoglossus elevate the posterior tongue.

Muscles of Mastication: Mandibular Elevators and Depressors

The process of chewing food, or **mastication**, requires the movement of the mandible so that the molars can make a solid, grinding contact. The muscles of mastication are among the strongest of the body, and the coordinated contraction of these muscles is required for proper food preparation. The muscles of mastication include the mandibular elevators (masseter, temporalis, and medial pterygoid), muscles of protrusion (lateral pterygoid), and depressors (digastricus, mylohyoid, geniohyoid, and platysma).

- Masseter
- Temporalis
- Medial pterygoid
- Lateral pterygoid
- Digastricus
- Mylohyoid
- Geniohyoid
- Platysma

Masseter. As you may see from Figure 6-40, the **masseter** is the most superficial of the muscles of mastication. This massive quadrilateral muscle originates on the lateral, inferior, and medial surfaces of the

mastication: L., masticare, chewing

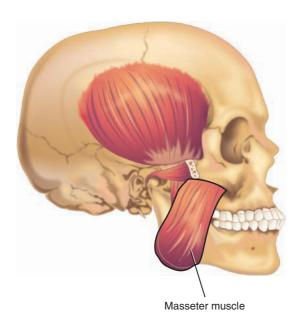

Figure 6-40 Graphic representation of masseter. Source: Delmar/Cengage Learning.

zygomatic arch, coursing down to insert primarily into the ramus of the mandible, but with some of the deeper fibers terminating on the coronoid process. The course and attachments of the masseter make it ideally suited for placing maximum force on the molars. Contraction of this muscle elevates the mandible, and when the teeth are clenched, the prominent muscular belly is clearly visible. The masseter is innervated by the anterior trunk of the mandibular nerve arising from the V trigeminal.

Temporalis Muscle. The **temporalis muscle** is deep to the masseter, arising from a region of the temporal and parietal bones known as the temporal fossa. As you can see in Figure 6-41, it arises from a broad region of the lateral skull, converging as it courses down and forward. The terminal tendon of the temporalis passes deep to the zygomatic arch and inserts into the coronoid process and ramus. The temporalis elevates the mandible and draws it back if protruded. It appears to be capable of more rapid contraction than the masseter. The temporalis is innervated by the temporal branches arising from the mandibular nerve of V trigeminal.

Muscle: Masseter

Origin: Zygomatic arch

Course: Down

Insertion: Ramus of the mandible and coronoid process

Anterior trunk of mandibular nerve arising from Innervation:

the V trigeminal

Function: Elevates the mandible

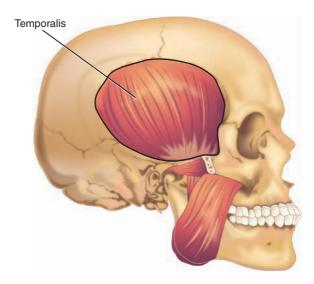

Figure 6-41 Graphic representation of temporalis.

pterygoid: Gr., pterygodes, wing

Source: Delmar/Cengage Learning.

Medial Pterygoid Muscle. The medial pterygoid muscle (also known as the **internal pterygoid muscle**) originates from the medial pterygoid plate and fossa lateral to it (see Figure 6-42). Fibers from the muscle course down and back to insert into the mandibular ramus. The medial pterygoid muscle elevates the mandible, acting in conjunction with the masseter. The medial pterygoid muscle is innervated by the mandibular division of the V trigeminal nerve.

Lateral Pterygoid Muscle. The lateral (or external) pterygoid muscle arises from the sphenoid bone. One head of the lateral pterygoid arises

Muscle: **Temporalis** Origin: Temporal fossa of temporal and parietal bones Course: Converging downward and forward, through the zygomatic arch Insertion: Coronoid process and ramus Innervation: Temporal branches arising from the mandibular nerve of V trigeminal **Function:** Elevates the mandible and draws it back if protruded

> Muscle: Medial pterygoid

Origin: Medial pterygoid plate and fossa

Down and back Course: Insertion: Mandibular ramus

Innervation: Mandibular division of the V trigeminal nerve

Function: Elevates the mandible

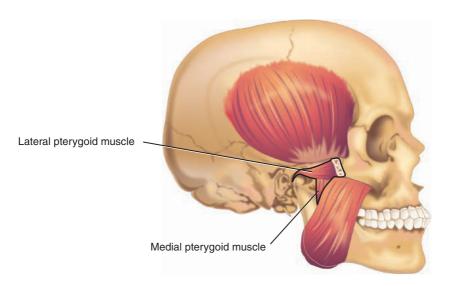

Figure 6-42. Lateral and medial pterygoid muscles.

from the lateral pterygoid plate (hence the name of the muscle); another head attaches to the greater wing of the sphenoid. Fibers course back to insert into the pterygoid fovea of the mandible, the lower inner margin of the condyloid process of the mandible (see Figure 6-42). Contraction of the lateral pterygoid muscle protrudes the mandible, and it works in contrast with the mandibular elevators for grinding action at the molars. The lateral pterygoid muscle is innervated by the mandibular branch of the V trigeminal nerve.

Tongue Thrust

As with other motor functions, swallowing develops from immature to mature forms. The immature swallow capitalizes on the needs of the moment: An infant needs to compress his or her mother's nipple to stimulate release of milk, so the tongue moves forward naturally during this process. As the infant develops teeth, anterior movement of the tongue is blocked even as the need for it diminishes. The child begins eating semisolid and solid food, and chewing becomes more important than sucking. The mature swallow propels a bolus back toward the oropharynx, a maneuver requiring posterior direction of the tongue.

If the child fails to develop the mature swallow, he or she has a condition known as tongue thrust. The anterior direction of the tongue will cause labioversion of the incisors. This child may have flaccid oral musculature, weak masseter action during swallow, and a disorganized approach to generation of the bolus. Considering that we swallow between 400 and 600 times per day, the immature swallow is difficult (but far from impossible) to reorganize into a mature swallow. Many speech-language pathologists specialize in oral myofunctional therapy directed toward remediation of such problems, a rich and rewarding practice that results in (literally) smiling clients (see Zickefoose, 1989). Chapter 9 discusses issues related to tongue thrust.

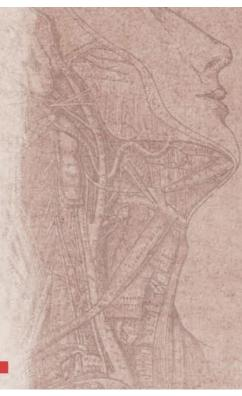

digastric: *L., two* + *belly*

Digastricus. The dual-bellied digastricus was described in Chapter 4, so it is only briefly discussed here. The **digastricus anterior** originates at the inner surface of the mandible at the digastricus fossa, near the symphysis, while the **digastricus posterior** originates at the mastoid process of the temporal bone. The anterior fibers course medially and down to the hyoid, where they join with the posterior digastricus by means of an intermediate tendon that inserts into the hyoid at the juncture of the hyoid corpus and greater cornu. If the hyoid bone is fixed by infrahyoid musculature, contraction of the anterior component will result in the depression of the mandible. The anterior belly is innervated by the mandibular branch of the V trigeminal nerve via the mylohyoid branch of the inferior alveolar nerve. The posterior belly is supplied by the digastric branch of the VII facial nerve.

Muscle: Lateral pterygoid (external pterygoid)

Origin: Lateral pterygoid plate and the greater wing of sphenoid

Course: Back

Insertion: Pterygoid fovea of the mandible

Innervation: Mandibular branch of the V trigeminal nerve

Function: Protrudes the mandible

Muscle: Digastricus anterior

Origin: Inner surface of the mandible at digastricus fossa, near

the symphysis

Course: Medially and down

Insertion: Intermediate tendon to juncture of hyoid corpus and greater

cornu

Innervation: Mandibular branch of V trigeminal nerve via the mylohyoid

branch of the inferior alveolar nerve

Function: Pulls the hyoid forward; depresses the mandible if in

conjunction with digastricus posterior

Muscle: Digastricus posterior

Origin: Mastoid process of temporal bone

Course: Medially and down

Insertion: Intermediate tendon to juncture of hyoid corpus and

greater cornu

Innervation: Digastric branch of the VII facial nerve

Function: Pulls the hyoid back; depresses mandible if in conjunction

with anterior digastricus

Mylohyoid Muscle. This muscle was described in Chapter 4. The **mylohyoid** originates at the underside of the mandible and courses to the corpus hyoid. This fanlike muscle courses from the **mylohyoid line** of the mandible to the median fibrous raphe and inferiorly to the hyoid, forming the floor of the mouth. With the hyoid fixed in position, the mylohyoid will depress the mandible. The mylohyoid is innervated by the alveolar nerve, arising from the V trigeminal nerve, mandibular branch.

Geniohyoid Muscle. Also described in Chapter 4, the **geniohyoid muscle** originates at the mental spines of the mandible and projects parallel to the anterior digastricus from the inner mandibular surface to insert into the corpus hyoid. Contraction of the geniohyoid depresses the mandible if the hyoid is fixed. Innervation of the geniohyoid is by means of the XII hypoglossal nerve.

Platysma. The platysma was discussed in the "Muscles of the Face" section.

To summarize, the muscles of **mastication** include mandibular **elevators** and **depressors**, as well as muscles to **protrude** the mandible.

- Mandibular elevators include the masseter, temporalis, and medial pterygoid muscles, while the lateral pterygoid protrudes the mandible.
- Depression of the mandible is performed by the mylohyoid, geniohyoid, and platysma muscles. The grinding action of the molars requires coordinated and synchronized contraction of the muscles of mastication.

Muscle: Mylohyoid

Origin: Mylohyoid line, inner mandible

Course: Back and down

Insertion: Median fibrous raphe and inferiorly to hyoid

Innervation: Alveolar nerve, arising from the V trigeminal nerve,

mandibular branch

Function: Depresses the mandible

Muscle: Geniohyoid

Origin: Mental spines of the mandible

Course: Medially
Insertion: Corpus hyoid

Innervation: XII hypoglossal nerve **Function:** Depresses the mandible

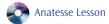

Muscles of the Velum

Only three speech sounds in English require that the soft palate be depressed (/m/, $/\eta/$, and /n/). During most speaking time and swallowing, the soft palate is actively elevated. We will discuss the general configuration of the soft palate and then discuss how we go about elevating and depressing this important structure.

The **soft palate** or **velum** is actually a combination of muscle, aponeurosis, nerves, and blood supply covered by mucous membrane lining. The **palatal aponeurosis** makes up the mid-front portion of the soft palate, being an extension of an aponeurosis arising from the tensor veli palatini (to be described). The palatal aponeurosis divides around the musculus uvulae but serves as the point of insertion for other muscles of the soft palate. The mucous membrane lining is invested with lymph and mucous glands, and the oral side of the lining also has taste buds.

- Levator veli palatini
- Musculus uvulae
- Tensor veli palatini
- Palatoglossus
- Palatopharyngeus

Muscles of the soft palate include elevators (levator veli palatini and musculus uvulae), a Eustachian tube dilator (tensor veli palatini), and depressors (palato-glossus and palatopharyngeus). Although the superior constrictor muscle is a pharyngeal muscle, we should note that it is an important muscle for function of the soft palate. We will discuss the muscles of the pharynx following the discussion of the muscles of the soft palate. Figure 6-43 will assist you in the following discussion.

Levator Veli Palatini Muscle The levator veli palatini (or levator **palati**) is the palatal elevator, making up the bulk of the soft palate (see Figure 6-44). This muscle arises from the apex of the petrous portion of the temporal bone, as well as from the medial wall of the Eustachian tube cartilage. The levator veli palatini courses down and forward to insert into the palatal aponeurosis of the soft palate, lateral to the musculus uvulae. The levator veli palatini is the primary elevator of the soft palate. Contraction elevates and retracts the posterior velum. The levator veli palatini is innervated by the pharyngeal plexus, arising from the XI accessory and X vagus nerves.

levator: L., lifter

Muscle: Levator veli palatini (levator palati)

Origin: Apex of petrous portion of temporal bone and medial wall

of the Eustachian tube cartilage

Course: Down and forward

Insertion: Palatal aponeurosis of the soft palate, lateral to musculus uvulae **Innervation:** Pharyngeal plexus from the XI accessory and X vagus nerves

Function: Elevates and retracts the posterior velum

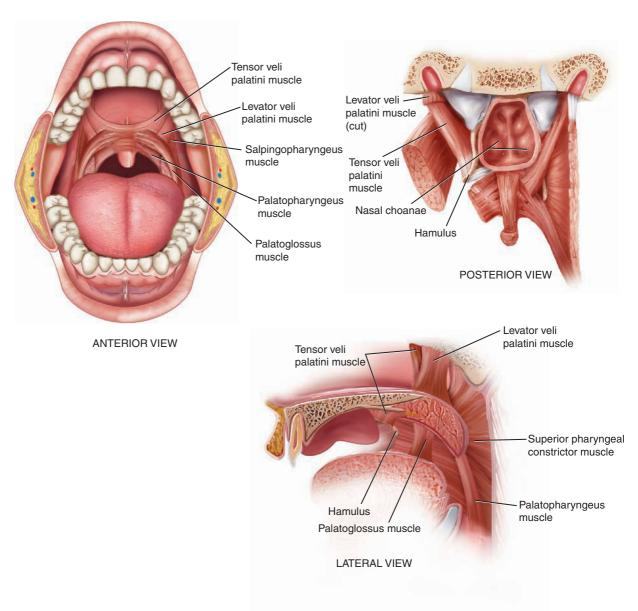

Figure 6-43. Muscles of the soft palate from superior-posterior (*left*), posterior (*right*), and the side (*lower figure*). (From the data of Schprintzen & Bardach, 1995; Langley, Telford, & Christensen, 1969; and Williams & Warrick, 1980.)

Source: Delmar/Cengage Learning.

Musculus Uvulae. A casual examination of the inner workings of your own mouth reveals the structure of the musculus uvulae. The uvula makes up the medial and posterior portions of the soft palate, and the musculus uvulae is the muscle embodied within this structure. This paired muscle arises from the posterior nasal spines of the palatine bones and from the palatal aponeurosis. Fibers run the length of the soft palate on either side of the midline, inserting into the mucous membrane cover of the velum. Contraction of the uvula shortens the soft palate, effectively bunching it up. The musculus uvulae is innervated by the pharyngeal plexus, arising from the XI accessory and X vagus nerves.

uvulae: L., little grapes

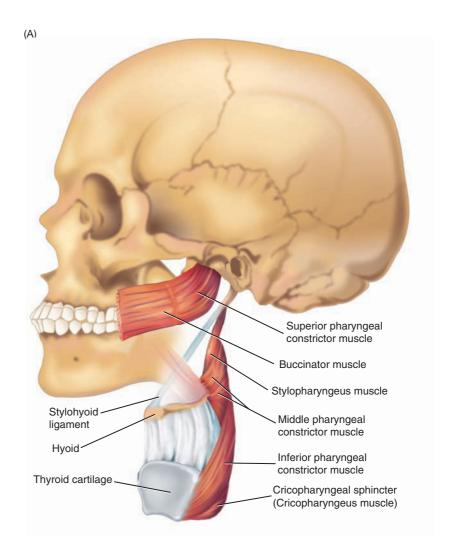

Figure 6-44. (A) Lateral view of pharyngeal constrictor muscles. *(continues)*

Tensor Veli Palatini Muscle. The **tensor veli palatini** (tensor veli palati) has long been viewed as a tensor of the soft palate, as well as the dilator of the Eustachian tube. In reality, the tensor veli palatini appears only to function as a dilator of the Eustachian tube. This muscle arises from the sphenoid bone (scaphoid fossa between lateral and medial pterygoid plates, and sphenoid spine) as well as from the lateral Eustachian

Muscle: Musculus uvulae

Origin: Posterior nasal spines of the palatine bones and palatal aponeurosis

Course: Runs the length of the soft palate
Insertion: Mucous membrane cover of the velum
Innervation: Pharyngeal plexus of XI accessory and X vagus nerves

Function: Shortens the soft palate

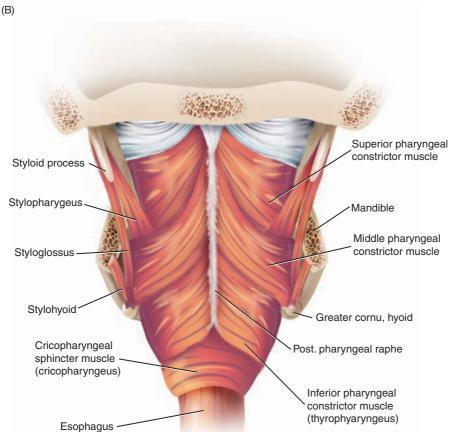

Figure 6-44 continued.(B) Posterior view of pharyngeal constrictor musculature.

tube wall. The fibers converge to course down to terminate in a tendon. The tendon, in turn, passes around the pterygoid hamulus and then is directed medially. This tendon expands to become the palatal aponeurosis in conjunction with the tendon of the opposite side. Contraction of the tensor veli palatini dilates or opens the Eustachian tube, thereby permitting **aeration** (exchange of air) of the middle ear cavity. The tensor veli palatini muscle is the only muscle of the soft palate not innervated by the XI accessory nerve. This muscle receives its innervation by means of the mandibular nerve of the V trigeminal.

Muscle: Tensor veli palatini (tensor veli palati)

Origin: Scaphoid fossa of sphenoid, sphenoid spine, and lateral Eustachian tube wall

Course: Courses down, terminates in tendon that passes around pterygoid hamulus, then is directed medially

Insertion: Palatal aponeurosis

Innervation: Mandibular nerve of V trigeminal

Function: Dilates the Eustachian tube

Palatoglossus Muscle. If you again look into your mouth using a mirror, you will be able to see the structure of the **palatoglossus** (see Figure 6-43). At the posterior of the oral cavity you will see two prominent arches that mark the entry to the pharynx. The arch closest to you is the anterior **faucial pillar**, and the muscle of which it is comprised is the palatoglossus. (While you are in there, take a look at the posterior faucial pillar, just behind it. That is the palatopharyngeus, to be discussed shortly.)

The palatoglossus muscle was discussed briefly as a muscle of the tongue, because it serves a dual purpose. This muscle originates at the anterolateral palatal aponeurosis, coursing down to insert into the sides of the posterior tongue. This muscle will either help to elevate the tongue, as mentioned earlier, or depress the soft palate. The fact that the soft palate, in its relaxed state, is depressed does not mean that we do not actively depress it, especially during speech. The palatoglossus is innervated by the pharyngeal plexus, arising from the XI accessory and X vagus nerves.

Palatopharyngeus Muscle. Although classically considered a pharyngeal muscle, the **palatopharyngeus** is included in this discussion because of its role in velar function (see Figure 6-43). Anterior fibers of the palatopharyngeus originate from the anterior hard palate, and posterior fibers arise from the midline of the soft palate posterior to the fibers of the levator veli palatini, attached to the palatal aponeurosis. Fibers of each muscle course laterally and down, forming the posterior faucial pillar and inserting into the posterior thyroid cartilage. This muscle has wide variability, mingling with fibers of the stylopharyngeus and salpingopharyngeus muscles prior to its ultimate insertion into the posterior margin of the thyroid cartilage. This muscle will assist in narrowing the pharyngeal cavity, as well as lowering the soft palate. It may

Muscle: **Palatoglossus**

Origin: Anterolateral palatal aponeurosis

Course: Down

Insertion: Sides of posterior tongue

Innervation: Pharyngeal plexus from the XI accessory and X vagus nerves

Function: Elevates the tongue or depresses the soft palate

Muscle: **Palatopharyngeus**

Anterior hard palate and midline of the soft palate Origin:

Laterally and down Course:

Insertion: Posterior margin of the thyroid cartilage

Innervation: Pharyngeal plexus from XI accessory and pharyngeal branch

of X vagus nerve

Function: Narrows the pharynx; lowers the soft palate also help to elevate the larynx. The palatopharyngeus is innervated by the pharyngeal plexus, arising from the XI accessory and pharyngeal branch of the X vagus nerve.

Pharyngeal Musculature

- Superior pharyngeal constrictor
- Middle pharyngeal constrictor
- Inferior pharyngeal constrictor
- Cricopharyngeus muscle
- Thyropharyngeus muscle
- Salpingopharyngeus
- Stylopharyngeus muscle

Muscles of the pharynx are closely allied with the tongue, muscles of the face, and laryngeal musculature. It will help if you imagine the pharynx as a vertical tube. This tube is made of muscles wrapping more or less horizontally from the front to a midline point in the back, as well as by muscles and connective tissue running from skull structures. Thus, the pharynx is composed of a complex of muscles that, when contracted, will constrict the pharynx to assist in deglutition.

Pharyngeal Constrictor Muscles. The superior, middle, and inferior **constrictor muscles** are the means by which the pharyngeal space is reduced in diameter. Of these, the superior constrictor is an important muscle of velopharyngeal function (see Figure 6-44).

Superior Pharyngeal Constrictor. Conceptually, the **superior pharyngeal constrictor** forms a tube beginning at the pterygomandibular raphe (the point of attachment of the buccinator). It projects back from this structure on both sides to the **median pharyngeal raphe**, the midline tendinous component of the pharyngeal aponeurosis. This aponeurosis arises from the pharyngeal tubercle of the occipital bone (immediately anterior to the foramen magnum) and forms the superior sleeve of the pharyngeal wall by attaching to the temporal bone (petrous portion), medial pterygoid plate, and Eustachian tube. The median pharyngeal raphe is the midline portion of this structure, descending along the back wall of the pharynx and providing the points of insertion for pharyngeal muscles. The superior constrictor muscle forms the sides

Muscle: Superior pharyngeal constrictor

Origin: Pterygomandibular raphe

Course: **Posteriorly**

Insertion: Median raphe of pharyngeal aponeurosis

Innervation: XI accessory nerve and X vagus via pharyngeal plexus Pulls pharyngeal wall forward; constricts pharyngeal **Function:**

diameter

and back wall of the nasopharynx and part of the back wall of the oropharynx, a function requiring a variety of points of attachment.

The median pterygoid plate gives rise to the uppermost fibers of the muscle, and these fibers are the "landing pad" for the soft palate, known as **Passavant's pad**. When present, this pad of muscle at the posterior pharyngeal wall appears as a ridge at the point of articulation of the soft palate with the wall. Clearly, the addition of tissue at this point can only assist in effecting a seal with the soft palate, and in fact, this pad appears to develop most markedly in individuals with palatal insufficiency, perhaps from compensatory activity.

The fibers from the pterygomandibular raphe are parallel to those of the buccinator, coursing back to insert into the median raphe of the posterior pharynx. Beneath these fibers, another portion of the superior constrictor arises from the mylohyoid line on the inner mandibular surface, while some other fibers arise from the sides of the tongue. Contraction of the superior pharyngeal constrictor muscle pulls the pharyngeal wall forward and constricts the pharyngeal diameter, an especially prominent movement during swallowing. It assists in effecting the velopharyngeal seal and thereby prevents the bolus from entering the nasopharynx. The superior pharyngeal constrictor is innervated by the XI accessory nerve in conjunction with the X vagus, via the pharyngeal plexus.

Middle Pharyngeal Constrictor. The middle pharyngeal constrictor arises from the horns of the hyoid bone, as well as from the **stylohyoid ligament** that runs from the styloid process to the lesser horn of the hyoid. The middle constrictor courses up and back, inserting into the median pharyngeal raphe. The middle constrictor narrows the diameter of the pharynx. The middle pharyngeal constrictor is innervated by the XI accessory nerve in conjunction with the X vagus, via the pharyngeal plexus.

Inferior Pharyngeal Constrictor. The inferior pharyngeal constrictor makes up the inferior pharynx. The portion arising from the sides of the cricoid cartilage forms the cricopharyngeal portion, frequently referred to as a separate muscle, the cricopharyngeal muscle (or **cricopharyngeus**). This portion, which courses back to form the muscular orifice of the esophagus, is an important muscle for swallowing and is the structure set into vibration during esophageal speech. The upper thyropharyngeal portion (or thyropharyngeus muscle) arises from the oblique line of the thyroid lamina, coursing up and back to insert into the median pharyngeal raphe. Contraction of the inferior constrictor reduces

Muscle: Middle pharyngeal constrictor

Horns of the hyoid and stylohyoid ligament Origin:

Course: Up and back

Insertion: Median pharyngeal raphe

XI accessory nerve and X vagus via pharyngeal plexus **Innervation:**

Function: Narrows diameter of the pharynx the diameter of the lower pharynx. The inferior pharyngeal constrictor is innervated by the XI accessory nerve in conjunction with the X vagus, via the pharyngeal plexus.

Salpingopharyngeus. The salpingopharyngeus muscle arises from the lower margin of the Eustachian tube, descending the lateral pharynx to join the palatopharyngeus muscle (see Figure 6-45). The salpingopharyngeal fold is a crease in the lateral nasopharynx formed by the mucosa covering this muscle. The salpingopharyngeus assists in the elevation of the lateral pharyngeal wall. The salpingopharyngeus is innervated by the X vagus and XI spinal accessory nerve via the pharyngeal plexus.

Stylopharyngeus Muscle. As the name implies, the **stylopharyngeus** arises from the styloid process of the temporal bone, coursing down between the superior and middle pharyngeal constrictors (see Figure 6-44). Some fibers insert into the constrictors; others insert into the posterior thyroid cartilage in concert with the palatopharyngeus muscle. The stylopharyngeus elevates and opens the pharynx, particularly during deglutition. The stylopharyngeus muscle is innervated by the muscular branch of the IX glossopharyngeal nerve.

Muscle: Inferior pharyngeal constrictor; cricopharyngeus

Origin: Cricoid cartilage

Course: Back

Insertion: Orifice of the esophagus

Innervation: XI accessory nerve and X vagus, recurrent laryngeal nerve,

via pharyngeal plexus

Function: Constricts superior orifice of esophagus

Muscle: Inferior pharyngeal constrictor; thyropharyngeus

Origin: Oblique line of thyroid lamina

Course: Up and back

Insertion: Median pharyngeal raphe

Innervation: XI accessory nerve and X vagus via pharyngeal plexus

Function: Reduces diameter of the lower pharynx

Muscle: Salpingopharyngeus

Origin: Lower margin of the Eustachian tube

Course: Down

Insertion: Converges with palatopharyngeus muscle

Innervation: X vagus and XI spinal accessory nerve via the pharyngeal

plexus

Function: Elevates the lateral pharyngeal wall

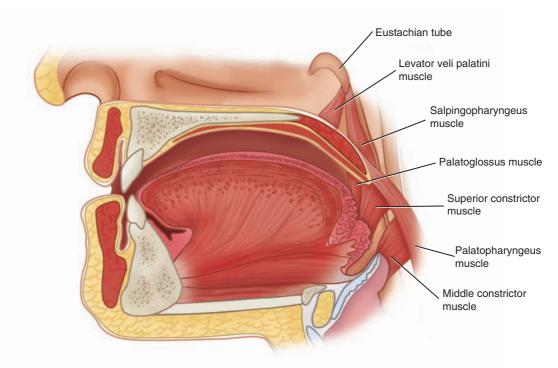

Figure 6-45. Salpingopharyngeus muscle.

To summarize, the **soft palate** is a structure attached to the posterior hard palate and is comprised of muscle and aponeuroses.

- The **levator veli palatini** muscle elevates, and the **musculus uvulae** the soft palate. The **tensor veli palatini** dilates the Eustachian tube.
- The soft palate is depressed by means of the **palatoglossus** and palatopharyngeus.
- The **superior pharyngeal constrictor** assists in gaining velopharyngeal closure, while peristaltic movement of food is facilitated by the **middle** and **inferior pharyngeal constrictors**.
- The **cricopharyngeal muscle**, a component of the inferior constrictor, forms the muscular orifice of the **esophagus**.
- Fibers of the **salpingopharyngeus** intermingle with those of the superior constrictor, providing assistance in elevation of the pharyngeal wall.
- The **stylopharyngeus** assists in elevation of the pharynx.

Muscle: Stylopharyngeus Origin: Styloid process Course: Down Insertion: Into pharyngeal constrictors and posterior thyroid cartilage **Innervation:** Muscular branch of IX glossopharyngeal nerve **Function:** Elevates and opens the pharynx

As you can tell from this chapter, the structures of the articulatory system are extremely complex and mobile. We are capable of myriad movements that are incorporated into nonspeech and speech functions. Let us move on to Chapter 7.

CHAPTER SUMMARY

The **source-filter theory** states that speech is the product of sending an **acoustic source**, such as the sound produced by the vibrating vocal folds, through the **filter of the vocal tract** that shapes the output. Sources may be **voicing**, as in the case of vowels, or the product of **turbulence**, as in fricatives. Articulators may be **movable** (such as the tongue, lips, pharynx, mandible, and velum) or **immobile** (such as the teeth, hard palate, and alveolar ridge).

Facial bones and those of the skull work together in a complex fashion to produce the structures of articulation. The mandible provides the lower dental arch, alveolar regions, and the resting location for the tongue. The maxillae provide the bulk of the hard palate, alveolar ridge, upper dental arch, and dominant structures of the nasal cavities, and the palatine bones provide the rest of the hard palate and the point of attachment for the velum. The midline **vomer** articulates with the perpendicular plate of the **ethmoid** and the cartilaginous septum to form the **nasal septum**. The **zygomatic bone** articulates with the frontal bone and maxillae to form the cheekbone. The small nasal bones form the upper margin of the nasal cavity. The ethmoid bone serves as the core of the skull and face, with the prominent crista galli protruding into the **cranium** and the **perpendicular plate** dividing the nasal cavities. The frontal, parietal, temporal, and occipital bones of the skull overlie the lobes of the brain of the same name. The **sphenoid bone** has a marked presence within the braincase, with the prominent greater and lesser wings of the sphenoid located lateral to the corpus. The **hypophyseal fossa** houses the pituitary gland. The clivus joins the occipital bone near the foramen magnum.

Incisors, cuspids, bicuspids, and molars are housed within the alveoli of the maxillae and mandible. Teeth have roots and crowns, and the exposed tooth surface is covered with enamel. Each tooth has a medial, lateral, lingual, buccal (or labial), and occlusal surface. Clinical eruption of the deciduous arch begins between six and nine months, and eruption of the permanent arch begins at six years. Class I occlusion refers to normal orientation of mandible and maxillae. Class II malocclusion refers to a relatively retracted mandible, and Class III malocclusion refers to a relatively protruded mandible. Individual teeth may have aberrant orientations within the alveolus,

(continues)

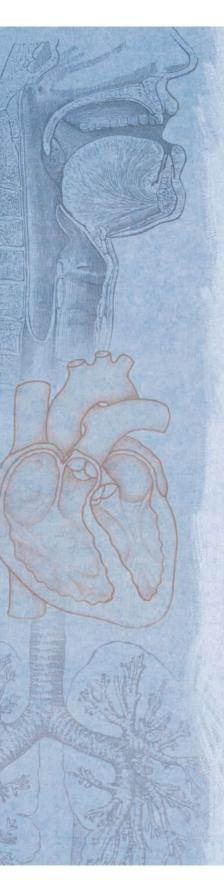

including torsiversion, labioversion, linguaversion, distoversion, and **mesioversion**. Inadequately erupted or hypererupted teeth are referred to as **infraverted** and **supraverted**, respectively.

The cavities of the articulatory and resonatory system can be envisioned as a series of linked tubes. The vertically directed **pharynx** consists of the laryngopharynx, oropharynx, and nasopharynx. The nasal cavities arise from the nasopharynx, with the nasal and nasopharyngeal regions entirely separated from the oral cavity by the **soft** palate or velum. The oral cavity is flanked by the small buccal cavities. The shape and size of the oral cavity are altered through the movements of the tongue and mandible, and the nasal cavity may be coupled with the oral and pharyngeal cavities by means of the soft palate. The shape of the pharyngeal cavity is altered by the **pharyngeal constrictor muscles** but is secondarily changed by the elevation or depression of the larynx.

Facial muscles are important for articulations involving the lips. Numerous muscles insert into the **orbicularis oris** inferior and superior muscles, permitting lip protrusion, closure, retraction, elevation, and depression. The **risorius** and **buccinator** muscles retract the lips and support entrapment of air within the oral cavity, respectively. The levator labii superioris, zygomatic minor, levator labii superioris alaeque nasi, and levator anguli oris elevate the upper lip, and the depressor labii inferioris depresses the lower lip. The zygomatic major muscle elevates and retracts the corner of the mouth. The depressor labii inferioris pulls the lips down and out. The depressor anguli oris muscle depresses the corner of the mouth, and the mentalis muscle pulls the lower lip out. The **platysma** depresses the mandible.

The **tongue**, which occupies the floor of the mouth, is divided into **dorsum**, **apex** (tip), and **base**. Fine movements are the product of the intrinsic musculature (transverse, vertical, inferior longitudinal, and superior longitudinal muscles of the tongue). Larger adjustments of lingual movement require extrinsic muscles. The genioglossus retracts, protrudes, or depresses the tongue, and the hyoglossus and chondroglossus depress the tongue. The styloglossus and palatoglossus elevate the posterior tongue.

Muscles of mastication include mandibular elevators and depressors, as well as muscles to protrude the mandible. The **masseter**, temporalis, and medial pterygoid muscles elevate the mandible, and the lateral pterygoids protrude it. Mandibular depression is achieved by the **mylohyoid**, **geniohyoid**, and **platysma** muscles.

The **velum** or **soft palate** is attached to the posterior hard palate. The **levator veli palatini** muscle elevates and retracts the posterior velum and the musculus uvulae bunches it. The tensor veli palatini dilates the Eustachian tube. The velum is depressed by the palatoglossus and palatopharyngeus. The **superior pharyngeal constrictor** assists in gaining velopharyngeal closure, while peristaltic movement of food is facilitated by the **middle** and inferior pharyngeal constrictors. The cricopharyngeus forms the muscular orifice of the esophagus. The salpingopharyngeus elevates the pharyngeal wall, and the **stylopharyngeus** assists in elevation of the pharynx.



CHALLENGE

- Test your knowledge by taking a Quiz. Save your results to help identify areas of focus for tests and quizzes.
- Complete the Image Labeling exercises to confirm your understanding of the anatomy discussed in Chapter 6.
- Play a game of Championship while studying to keep topics fresh in your memory.

STUDY QUESTIONS

- 1. The _____ theory of vowel production states that the voicing source is routed through the vocal tract, where it is shaped into the sounds of speech by the articulators.
- **2.** In the following figure, identify the bones and landmarks indicated.
 - a. _____(bone)
 - b. _____(bone)
 - c. _____bone

 - e. _____bone
 - f. _____process
 - g. _____process

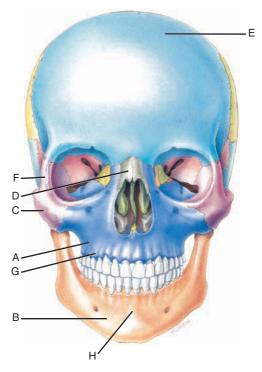

- **3.** In the following figure, identify the bones and landmarks indicated.
 - a. _____(bone)
 - b. ______bone
 - c. _____bone
 - d. _____
 - 0
 - f.

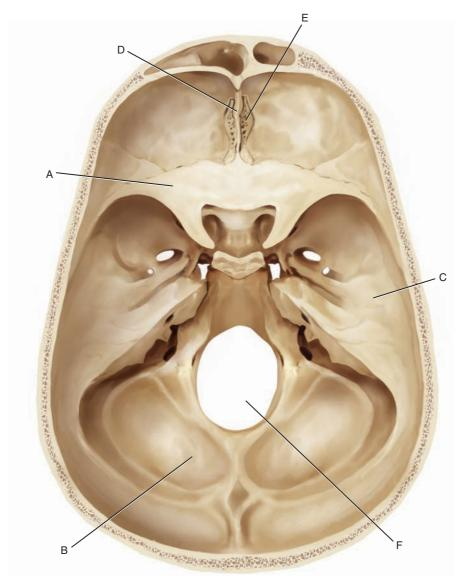

Source: Delmar/Cengage Learning.

4. In the following figure, identify the bones and landmarks indicated.

In the following figure, identify	the bones
a	_ bone
b	bone
c	(bone)
d	(bone)
e	bone
f	bone
g	_ bone
h	bone
i	_
j	_
k	_ process
1	_ process
m	_ process
n	_
0	_ process

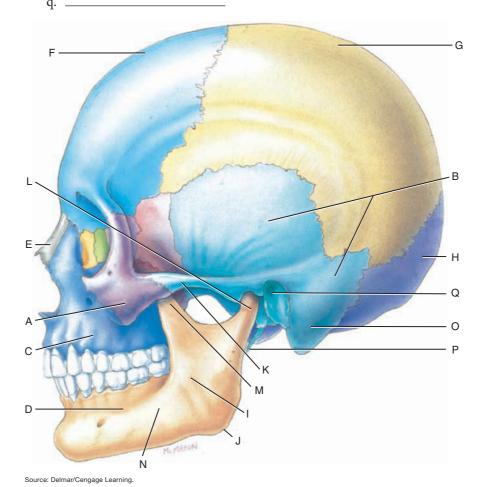

5. In the following figure, identify the structures indicated.

a.	 _ process
b.	 _ (bone)
c.	 _ bone
d.	 _
	 _ foramen
f.	 _ suture

g. _____process

h. _____plate

i. _____plate

j. _____process

k. ____

l. _____

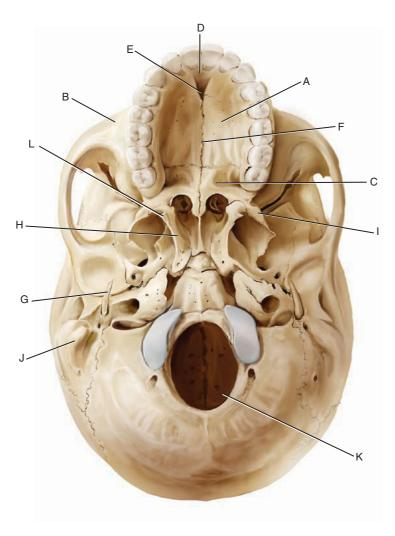

6.	In the	following	figure.	identify	the	muscles	indicated.	
U.	III tile	TOHO WILLS	II guit,	idciitii y	uic	muscics	muicateu.	•

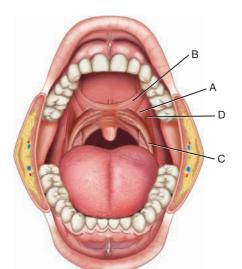

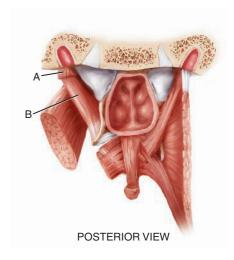

ANTERIOR VIEW

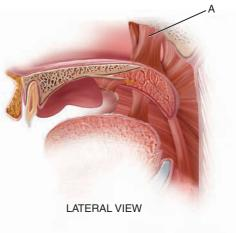

Source: Delmar/Cengage Learning.

- **7.** In the following figure, identify the muscles indicated.
 - a. ____
 - С.
 - d. _____
 - e. _____
 - f. _____
 - g. ____
 - 11.
 - .
 - J. _____
 - k. ____
 - 1. _____

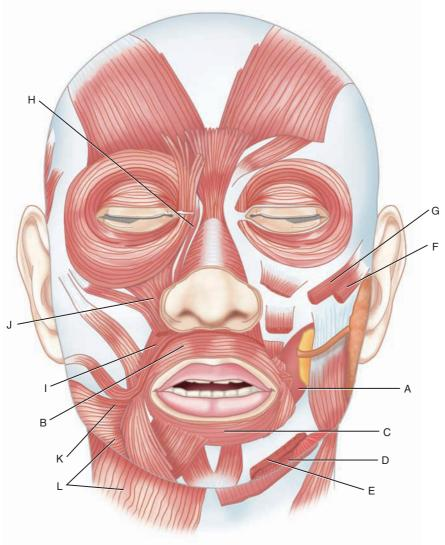

Source: Delmar/Cengage Learning

8.	In the	following	figure,	identify th	e muscles	indicated.
----	--------	-----------	---------	-------------	-----------	------------

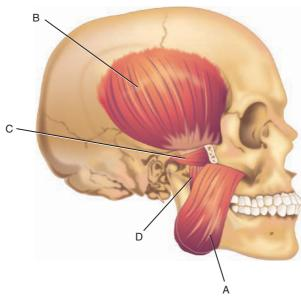

Source: Delmar/Cengage Learning.

370 Chapter 6

9. I	In th	e fo	llowing	figure,	identify	the	muscles	indicated.
-------------	-------	------	---------	---------	----------	-----	---------	------------

a.		
L.		

C. ____

d. _____

e. ____

f. ____

g. ____



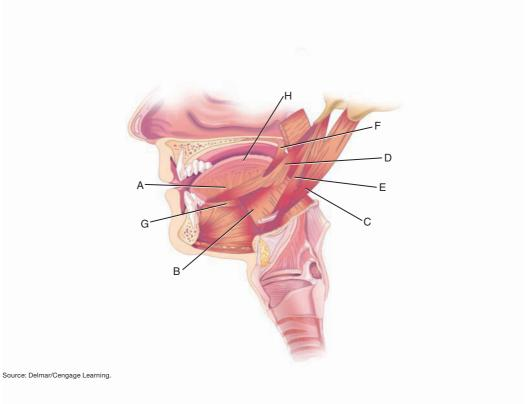

- **10.** In the following figure, identify the structures indicated.
 - ___ (bone)
 - __ process
 - __ plate
 - d. _____plate

 - bone

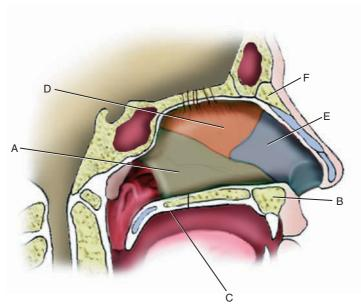

Source: Delmar/Cengage Learning.

11. The soft palate is a diverse structure that typically serves us well, in that it separates the oropharynx and nasopharynx to protect against nasal regurgitation, not to mention keeping non-nasal phonemes from becoming nasalized. In our clinical practice, we have seen that low-back vowels tend to become nasalized more frequently in neurologically compromised clients than other vowels. What could be the cause for this?

STUDY QUESTION ANSWERS

- 1. The SOURCE-FILTER theory of vowel production states that the voicing source is routed through the vocal tract, where it is shaped into the sounds of speech by the articulators.
- 2. On the following figure, identify the bones and landmarks indicated.
 - a. MAXILLA (bone)
 - b. MANDIBLE (bone)
 - c. **ZYGOMATIC** bone
 - d. NASAL bone
 - e. FRONTAL bone
 - f. FRONTAL process
 - g. ALVEOLAR process
 - h. SYMPHYSIS MENTE
- 3. In the following figure, identify the bones and landmarks indicated.
 - a. SPHENOID bone
 - b. **OCCIPITAL** bone
 - c. TEMPORAL bone
 - d. CRISTA GALLI
 - e. CRIBRIFORM PLATE
 - f. FORAMEN MAGNUM
- **4.** In the following figure, identify the bones and landmarks indicated.
 - a. **ZYGOMATIC** bone
 - b. **TEMPORAL** bone
 - c. MAXILLA (bone)
 - d. MANDIBLE (bone)
 - e. NASAL bone
 - f. FRONTAL bone
 - g. PARIETAL bone
 - h. OCCIPITAL bone
 - i. RAMUS
 - j. ANGLE
 - k. **ZYGOMATIC** process
 - 1. **CONDYLAR** process
 - m. **CORONOID** process
 - n. CORPUS
 - o. MASTOID process
 - p. STYLOID process
 - q. EXTERNAL AUDITORY MEATUS
- **5.** In the following figure, identify the structures indicated.
 - a. PALATINE process
 - b. MAXILLA (bone)
 - c. PALATINE bone
 - d. PREMAXILLA
 - e. INCISIVE foramen
 - f. INTERMAXILLARY suture
 - g. STYLOID process
 - h. MEDIAL PTERYGOID plate
 - i. LATERAL PTERYGOID plate

- j. MASTOID process
- k. FORAMEN MAGNUM
- 1. PTERYGOID HAMULUS
- **6.** In the following figure, identify the muscles indicated.
 - a. LEVATOR VELI PALATINI
 - b. TENSOR VELI PALATINI
 - c. PALATOGLOSSUS
 - d. PALATOPHARYNGEUS
- 7. In the following figure, identify the muscles indicated.
 - a. BUCCINATOR
 - b. ORBICULARIS ORIS SUPERIORIS
 - c. ORBICULARIS ORIS INFERIORIS
 - d. DEPRESSOR ANGULI ORIS
 - e. DEPRESSOR LABII INFERIORIS
 - f. ZYGOMATIC MAJOR
 - g. ZYGOMATIC MINOR
 - h. LEVATOR LABII SUPERIORIS ALAEQUE NASI
 - i. LEVATOR ANGULI ORIS
 - i. LEVATOR LABII SUPERIORIS
 - k. RISORIUS
 - PLATYSMA
- **8.** In the following figure, identify the muscles indicated.
 - a. MASSETER
 - b. TEMPORALIS
 - c. LATERAL PTERYGOID
 - d. MEDIAL PTERYGOID
- 9. In the following figure, identify the muscles indicated.
 - a. GENIOGLOSSUS
 - b. HYOGLOSSUS
 - c. DIGASTRICUS POSTERIOR
 - d. STYLOGLOSSUS
 - e. STYLOHYOID
 - f. PALATOGLOSSUS
 - g. INFERIOR LONGITUDINAL
 - h. SUPERIOR LONGITUDINAL
- 10. In the following figure, identify the structures indicated.
 - a. VOMER (bone)
 - b. PALATINE process
 - c. HORIZONTAL plate
 - d. PERPENDICULAR plate
 - e. CARTILAGINOUS SEPTUM
 - f. NASAL bone
- 11. You remember that the palatoglossus (glossopalatine) is a shared muscle of the tongue and of the soft palate. When it contracts, either the soft palate is depressed or the back and sides of the tongue are elevated, depending on whether the tongue is anchored or the soft palate is anchored. In the case of neurological deficit resulting in muscular weakness, when the tongue is depressed for the low-back vowels, the soft palate may be pulled down due to inadequate resistance by the levator veli palatini and tensor veli palatini.

REFERENCES

- Abrahams, P. H., McMinn, R. M. H., Hutchings, R. T., Sandy, C., & Mark, S. (2003). McMinn's color atlas of human anatomy (5th ed.). Philadelphia: Mosby.
- Baken, R. J., & Orlikoff, R. F. (1999). Clinical measurement of speech and voice (2nd ed.). San Diego, CA: Singular Publishing Group.
- Basmajian, J. V. (1975). Grant's method of anatomy. Baltimore: Williams & Wilkins.
- Bateman, H. E. (1977). A clinical approach to speech anatomy and physiology. Springfield, IL: Charles C. Thomas.
- Bateman, H. E., & Mason, R. M. (1984). Applied anatomy and physiology of the speech and hearing mechanism. Springfield, IL: Charles C. Thomas.
- Beck, E. W., Monson, H., & Groer, M. (1982). Mosby's atlas of functional human anatomy. St. Louis, MO: C. V. Mosby.
- Bly, L. (1983). The components of normal movement during the first year of life and abnormal motor movement. Chicago, IL: Neuro-Developmental Treatment Association.
- Bly, L. (1994). Motor skills acquisition in the first year. Tucson, AZ: Therapy Skill Builders.
- Chusid, J. G. (1985). Correlative neuroanatomy and functional neurology (17th ed.). Los Altos, CA: Lange Medical Publications.
- Clark, H. (2005). Clinical decision making and oral motor treatments. ASHA Leader, June 14, 8-9, 34-35.
- Ettema, S. L., & Kuehn, D. P. (1994). A quantitative histologic study of the normal human adult soft palate. *Journal of Speech and Hearing Research*, 37, 303–313.
- Gelb, H. (1985). Clinical management of head, neck and TMJ pain and dysfunction. Philadelphia: W. B. Saunders.
- Gosling, J. A., Harris, P. F., Humpherson, J. R., Whitmore, I., & Willan, P. L. T. (1985). Atlas of human anatomy. Philadelphia: J. B. Lippincott.
- Gray, H., Bannister, L. H., Berry, M. M., & Williams, P. L. (Eds.). (1995). Gray's anatomy. London: Churchill Livingstone.
- Grobler, N. J. (1977). Textbook of clinical anatomy (Vol. 1). Amsterdam: Elsevier Scientific.
- Hauser, G., Daponte, A., & Roberts, M. J. (1989). Palatal rugae. Journal of Anatomy, 124, 237-249.
- Kahane, J. C., & Folkins, J. F. (1984). Atlas of speech and hearing anatomy. Columbus, OH: Charles E. Merrill.
- Kapetansky, D. I. (1987). Cleft lip, nose, and palate reconstruction. Philadelphia: J. B. Lippincott.
- Kaplan, H. (1960). Anatomy and physiology of speech. New York: McGraw-Hill.
- Kent, R. D. (1997). The speech sciences. San Diego, CA: Singular Publishing Group.
- Kuehn, D. P., Lemme, M. L., & Baumgartner, J. M. (1989). Neural bases of speech, hearing, and language. Boston: Little, Brown.
- Kuehn, D. P., Templeton, P. J., & Maynard, J. A. (1990). Muscle spindles in the velopharyngeal musculature of humans. Journal of Speech and Hearing Research, 33, 488-493.
- Langley, L. L., Telford, I. R., & Christensen, J. B. (1969). Dynamic anatomy and physiology. New York: McGraw-Hill.
- Langley, M. B., & Lombardino, L. J. (1991). Neurodevelopmental strategies for managing communication disorders in children with severe motor dysfunction. Austin, TX: Pro-Ed.
- Lieberman, P. (1977). Speech physiology and acoustic phonetics: An introduction. New York: Macmillan.

- Liss, J. M. (1990). Muscle spindles in the human levator veli palatini and palatoglossus muscles. Journal of Speech and Hearing Research, 33, 736-746.
- McMinn, R. M. H., Hutchings, R. T., & Logan, B. M. (1994). Color atlas of head and neck anatomy. London: Mosby-Wolfe.
- Minifie, F. (1973). Speech acoustics. In F. D. Minifie, T. J. Hixon, & F. Williams (Eds.), Normal aspects of speech, hearing, and language (pp. 11-72). Englewood Cliffs, NJ: Prentice-Hall.
- Moore, K. L. (1988). *The developing human*. Philadelphia: W. B. Saunders.
- Netter, F. H. (1983). The CIBA collection of medical illustrations. Vol. 1. Nervous system. Part I. Anatomy and physiology. West Caldwell, NJ: CIBA Pharmaceutical Company.
- Netter, F. H. (1997). Atlas of human anatomy. CIBA-Geigy, Summit.
- Pickett, J. M. (1980). The sounds of speech communication. Baltimore: University Park Press.
- Rohen, J. W., Yokochi, C., Lutjen-Drecoll, E., & Romrell, L. J. (2002). Color atlas of anatomy (5th ed.). Philadelphia: Williams & Wilkins.
- Rosse, C., Gaddum-Rosse, P., & Rosse, G. (1997). Hollinshead's textbook of anatomy. Philadelphia: Lippincott-Raven.
- Sawashima, M., & Cooper, F. S. (1977). Dynamic aspects of speech production. Tokyo: University of Tokyo Press.
- Shprintzen, R. J., & Bardach, J. (1995). Cleft palate speech management: a multidisciplinary approach. St. Louis, Mosby Inc.
- Shriberg, L. D., & Kent, R. D. (2002). Clinical phonetics Upper Saddle River, N.J.: Allyn & Bacon.
- Small, A. M. (1973). Acoustics. In F. D. Minifie, T. J. Hixon, & F. Williams (Eds.), Normal aspects of speech, hearing, and language. Englewood Cliffs, NJ: Prentice-Hall.
- Snell, R. S. (1978). Gross anatomy dissector. Boston: Little, Brown.
- Williams, P. L., & Warrick, R. (1980). Gray's anatomy (36th Edition), Edinburgh: Churchill Livingstone.
- Zemlin, W. R. (1998). Speech and hearing science: Anatomy and physiology (4th ed.). Needham Heights, MA: Allyn & Bacon.
- Zickefoose, W. (1989). Techniques of oral myofunctional therapy. Sacramento, CA: O.M.T. Materials, Inc.



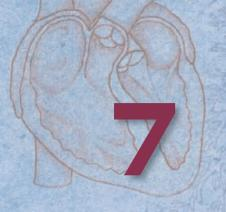

Physiology of Articulation and Resonation

learly, the function of the articulatory system is of paramount importance in speech production. Although a review of acoustic phonetics is beyond the scope of an anatomy text, the source-filter theory of speech production discussed in Chapter 6 nonetheless provides the framework for our discussion. Intrinsic to that explanation of speech production is the notion that the movement of articulators shapes the resonant cavities of the vocal tract, and altered resonances give the acoustic output we call speech. We begin our discussion of the physiology of articulation and resonation by discussing speech function, and we follow in Chapter 8 with our investigation of the biological function associated with swallowing.

SPEECH FUNCTION

Speech production requires execution of an extremely well-organized and integrated sequence of neuromotor events. Say the word *tube* and pay attention to the sequence of articulations. Ignoring respiratory preparation for the moment, your tongue must elevate to the alveolar ridge simultaneously with the elevation and tensing of the velum. Air pressure builds behind your tongue, and then your tongue actively drops to release the pressure and produce the /t/. Even as it releases, your tongue must quickly draw back to produce the /u/, assisted by the rounding of your lips. Your lips must then clamp together to permit the buildup of air pressure for the final /b/. All this happens in less than three-tenth of a second, and quite easily for most of us.

Anatesse Lesson

As you can see, thinking about the interaction of articulators and the articulatory plan can get complex if rushed. Let us begin with function of the individual movable articulators.

Lips

The lips are deceptively simple articulators. As discussed in Chapter 6, the orbicularis is primarily responsible for ensuring a labial seal, but numerous facial muscles insert into it. Those muscles, often in combination with other muscles, are capable of exerting a distinct force on the lips. Contraction of these muscles becomes an exercise in physics and force vectors: The direction of lip movement is the result of adding the directional forces of these muscles.

The lips are deceptive in another sense as well. At first glance, one might assume that the upper and lower lips have very similar qualities. In reality, however, the lower lip achieves a greater velocity and force than the upper lip and seems to do most of the work in lip closure. The extra force is a function of the mentalis muscle, for which there is no parallel in the upper lip, and the doubled velocity is facilitated by the variable movement and placement of the mandible. The lower lip is attached to a movable articulator (the mandible), and it must quickly adapt to being closer or farther from the maxillary upper lip. That is, for sound to be accurately perceived as a chosen phoneme, the lips must make contact within closely timed tolerances. The lower lip is capable of rapidly altering its rate of closure to accommodate a variety of jaw positions, unflinchingly.

The notion of variable mandible position reinforces another fine point of labial function. The lips (as with the other articulators) are amazingly resistant to interference. We can easily adjust to perturbations of our articulators, or to even gross malformation. As an example, you could ask a friend to recite a poem with his or her eyes closed. At an unpredictable point, you could briefly pull down on his or her lip, and he or she would quickly adjust to the distorted articulatory position and continue talking with the new configuration (within limits, of course).

Similarly, you are able to adapt to other restrictions on supportive articulators. Try this. Repeat the syllable *puh* as rapidly as you can, counting the number of syllables you can produce in five seconds. Note that your mandible was helping, and it moved when you closed your lips. Now bite lightly on a pencil using your incisors and perform the same task. Your rate of repetition was probably very similar, despite the fact that your mandible was no longer able to help your lips close.

We are amazingly resistant to interference with the articulatory mechanism. This resistance, by the way, is evidence that the plan for an articulatory movement is not micromanaged by central cortical control, but rather that the details of motor execution are left to be worked out by some type of coordinative structures, as will be discussed. If the neural command, for instance, said simply to elevate the lower lip by 1.3 cm, either of the distortions mentioned previously would have resulted in a faulty articulation.

This does not mean that we do not use the proprioceptive information provided by sensors in our facial muscles to help us note muscle tone and position. Although we do not have spindles in facial muscles to assist in this process, we do have other sensors (such as those for pressure and touch) that provide feedback on the condition of facial muscles. Reflexive contraction of the orbicularis oris occurs with increased intraoral pressure, such as that produced during production of a bilabial stop or plosive. The oral mucosa and lips have sensors for light mechanical stimulation such as would occur during lingua-dental articulation. Although there is little evidence of stretch receptors in the lips, a stretch reflex can be elicited through retraction of the angles of the mouth.

Evidence that you *do* use this type of information to control muscles may be found in the recollection of your last trip to the dentist. You may remember accidentally biting it while chewing or talking, if the dentist's anesthetic deadened your lip. Your unconscious perception of its position generally keeps that from happening. Mechanical stimulation of the lips affects other articulators as well. When the lower lip is stimulated, reflexive excitation in both the masseter and genioglossus can be recorded. The *degree* to which this information is *required* for speech accuracy is still a lively topic of debate.

Mandible

The mandible is something of an unsung hero among articulators. It quietly and ceremoniously does its business, assisting the lips, changing its position for tongue movement, and tightly closing when necessary. It *does* move, however, and you can remind yourself of that movement by placing one finger of your right hand on your upper lip, and another finger on your chin. Close your eyes and count to 20 quickly, paying attention to the degree of movement you feel. You probably felt very little movement, but the mandible *did* move. Now clamp your mandible and count to 20. Were you still intelligible? (Yes.) Now do the opposite: Let your mouth hang absolutely slack-jaw open, and count to 20.

If you really relaxed your jaw and refused to elevate it for your speech, you probably noticed that you were largely unintelligible. The mandible is an extremely important articulator in its supportive role of carrying the lips, tongue, and teeth to their targets in the maxilla (lips, teeth, alveolar ridge, and hard palate), but its adjustments are rather minute in normal speech. For this reason, paralysis of the muscles of mastication can be devastating to speech intelligibility.

The muscles of mandibular elevation (temporalis, masseter, and medial pterygoid) are endowed with muscle spindles, although those of mandibular depression (digastricus, mylohyoid, geniohyoid, and lateral pterygoid) are not. You can easily see the effects of muscle spindles on yourself. Relax your jaw while looking into a mirror. Now apply a firm rubbing pressure on the masseter in a downward-pulling direction. You will see your mandible elevate slightly as you trigger the mandibular reflex. There are also sensors of joint position within the temporomandibular joint that permit extremely accurate positioning of the jaw (within 1 mm). If these sensors are anesthetized, the speaker's accuracy diminishes markedly.

The mandible is, of course, quite important for mastication, and the function of the muscles of mastication is distinctly different for speech and for chewing. It appears that there is a central pattern generator within the brainstem that produces the rhythmic muscular contraction needed for chewing. The mandible must elevate, grind laterally, and depress, requiring coordinated activation of the elevators and depressors in a synergistic, rhythmic fashion. We will discuss this pattern further in Chapter 8.

For speech, in contrast, the mandibular elevators and depressors stay in dynamic balance, so that a slight modification in muscle activation (and inhibition by antagonists) permits a quick adjustment of the mandible (Moore, 1993). Indeed, depression of the mandible seems to be not only a function of the classically defined mandibular depressors (digastricus, mylohyoid, geniohyoid, and lateral pterygoid) but, to a significant extent, of the infrahyoid musculature as well (Westbury, 1988). The hyoid undergoes a great deal of movement during depression of the mandible.

Tongue

Arguably, the tongue is the most important of the articulators. It is involved in the production of the majority of phonemes in English. Let us look at how we achieve the individual movements of the tongue.

As a first approximation, you can think of the tongue as a group of highly organized (intrinsic) muscles being carried on the "shoulders" of the extrinsic muscles. Much as the muscles of the legs and trunk move your upper body to a position where your arms and head can interact with the environment, the extrinsic muscles set the basic posture of the tongue, whereas the intrinsic muscles have a great deal of responsibility for the microstructure of articulation. The two groups of muscles work closely together to achieve the target articulatory motion. Let us examine each of the basic actions required for speech (see Table 7-1).

Tongue Tip Elevation

Elevation of the tongue is the primary responsibility of the superior longitudinal muscles of the tongue. When these fibers are shortened, the tip and lateral margins of the tongue are pulled up.

Unilateral Tongue Weakness

One element of an oral-peripheral examination is the examination for relative tongue strength. When you ask a client to push forcefully with his or her tongue sideways against a resistance, you are interested in identifying whether the client has adequate and symmetrical strength. If there appears to be greater force in one direction than the other, you will consider activities to strengthen the musculature. Improving muscle strength will improve tone and muscle control.



MOVEMENT	MUSCLE
Elevate tongue tip	Superior longitudinal muscles
Depress tongue tip	Inferior longitudinal muscles
Deviate tongue tip	Left and right superior and inferior longitudinal muscles for left and right deviation, respectively
Relax lateral margin	Posterior genioglossus for protrusion; superior longitudinal for tip elevation; transverse intrinsic for pulling sides medially
Narrow tongue	Transverse intrinsic
Deep central groove	Genioglossus for depression of tongue body; vertical intrinsic for depression of central dorsum
Broad central groove	Moderate genioglossus for depression of tongue body; vertical intrinsic for depression of dorsum; superior longitudinal for elevation of margins
Protrude tongue	Posterior genioglossus for advancement of body; vertical muscles to narrow tongue; superior and inferior longitudinal to balance and point tongue
Retract tongue	Anterior genioglossus for retraction of tongue into oral cavity; superior and inferior longitudinal for shortening of tongue; styloglossus for retraction of tongue into pharyngeal cavity
Elevate posterior tongue	Palatoglossus for elevation of sides; transverse intrinsic to bunch tongue
Depress tongue body	Genioglossus for depression of medial tongue; hyoglossus and chondroglossus for depression of sides if hyoid is fixed by infrahyoid muscles

Tongue Tip Depression

Depression of the tongue is the primary responsibility of the inferior longitudinal muscles. Their course along the lateral margins of the lower tongue makes them perfectly suited to pull the tip and sides of the tongue down.

Tongue Tip Deviation, Left and Right

Deviation of the tongue tip to the left requires the simultaneous contraction of the left superior and inferior longitudinal muscles. This asymmetrical contraction will have the desired result, which is asymmetrical movement of the tongue tip.

Lateral Margins Relaxation

The lateral margins of the tongue must be relaxed to produce the /l/ phoneme even as the tongue is protruded into the anterior alveolar ridge and slightly elevated. This complex movement is accomplished by the slight contraction of the posterior genioglossus, which helps to move the tongue forward, and the superior longitudinal, which elevates the tip. Contraction of the transverse intrinsic muscles of the tongue will pull the sides medially away from the lateral gum ridge, opening the lateral sulcus for resonation.

Tongue Narrowing

The transverse fibers coursing from the median fibrous septum to the lateral margins of the tongue are required for this action.

Central Tongue Grooving

The degree of tongue grooving determines the magnitude of muscle involvement in this action. Wholesale depression of the medial tongue is accomplished by the contraction of the entire genioglossus in conjunction with the vertical fibers. A more moderate groove will involve the genioglossus to a lesser degree but will still use the vertical muscles. A broadened groove could be accomplished by the co-contraction of the superior longitudinal muscle, elevating the sides of the tongue as well.

Tongue Protrusion

Tongue protrusion requires the use of the posterior genioglossus, and at least two of the intrinsic muscles. Contraction of the posterior genioglossus will draw the tongue forward but will not let you point your tongue. To make a proper "statement" with your tongue, however, you will need assistance from the vertical and transverse intrinsic muscles, and deviation (up, down, or to the sides) will require the use of superior and inferior longitudinal intrinsics. The genioglossus posterior by itself would leave the tongue hanging down from your opened mouth.

Tongue Retraction

Retraction of the body of the tongue involves both the intrinsic and extrinsic muscles. The anterior genioglossus will draw the protruded tongue into the oral cavity, and co-contraction of the superior and inferior



Tongue Deviation on Protrusion

Tongue musculature is paired, and unilateral weakness will produce asymmetry on protrusion. When the tongue is protruded, the bilateral musculature of the genioglossus must contract with equal force. If the left genioglossus is weak, it will not contribute equally to the protrusion, and the right genioglossus will overcome the left's effort. As a result, left genioglossus weakness will result in deviation toward the left side. Put another way, with lower motor neuron damage the tongue "points toward the lesion."

longitudinal muscles will shorten the tongue. To retract the tongue into the pharyngeal space, as in the swallowing action, the styloglossus must be engaged.

Posterior Tongue Elevation

The palatoglossi insert into the sides of the tongue, and their contraction elevates the sides. Contraction of the transverse muscles in the posterior tongue would assist in bunching the tongue up in that region.

Tongue Body Depression

Contraction of the genioglossus as a unit depresses the medial tongue. The addition of the hyoglossus and chondroglossus will depress the sides of the tongue, assuming that the hyoid is fixed by the infrahyoid muscles.

Although the tongue is capable of generating a great deal of force through contraction, we typically use only about 20% of its potential force for speech activities. The tongue is endowed with muscle spindles, golgi tendon organs, and tactile sensors. Muscle spindles have been found in the tongue muscles, and golgi tendon organs have been found in the transverse intrinsic muscles. Passive movement of the tongue (pulling outward) will result in a reflexive retraction of the tongue, and mechanical stimulation of the tongue dorsum will cause excitation of the genioglossus muscle. Stimulation of the tongue dorsum has an effect on other articulators as well, causing excitation of the masseter and lower orbicularis oris.

The tongue is also remarkably sensitive to touch. We can differentiate two points on the tongue tip separated by only about 1.5 mm. Another extremely sensitive region of the mouth is the periodontal ligament of the dental arch, which can sense movement of particles as slight as 10 microns (if you have ever had a strawberry seed wedged between your teeth, you can verify this sensitivity). It is likely that this sensitivity is used to monitor production of dental consonants.

Velum

Early in the history of speech-language pathology, audiology, and speech and hearing science we found it tempting to treat the velum as a binary element: It was either opened or closed. We have since realized that it is unsafe to deal with such a complex structure in so simple a fashion. The velum is capable of a range of motion and rate of movement that, in the normally endowed individual, matches the needs of rapid speech and nonspeech functions.

The velum generally is closed for non-nasal speech, and this is the result of contraction of the levator veli palatini, a direct antagonist to the palatoglossus muscle. In speech, the opening and closing of the velar port must occur precisely and rapidly, or the result will be hyper- or hyponasality. Failure to open the port will turn a 70 ms nasal phoneme into a voiced stop consonant, an unacceptable result. The soft palate opens and closes in coordination with the other articulators, thus avoiding the effect of nasal resonance on other phonemes which is called **assimilation**. In reality, some nasal assimilation is inevitable; acceptable; and in some geographic regions, dialectically appropriate.

Hypernasality refers to excessive, linguistically inappropriate nasal resonance arising from failure to adequately close the velopharyngeal port during non-nasal speech sound production. In contrast, hyponasality refers to the absence of appropriately nasalized speech sounds, such that the velopharyngeal port is inadequately opened for the /n/, /m/, and /n/ phonemes.

Production of high-pressure consonants (such as fricatives and stops) requires greater velopharyngeal effort. To accomplish this seal, additional help is needed from the superior pharyngeal constrictor and uvular muscles. Even then, the pressures for speech are far less than those for, say, playing a wind instrument. Individuals may have difficulty avoiding nasal air escape when playing in the brass section but otherwise have perfectly normal speech.

The hard and soft palates are richly endowed with receptors that provide feedback concerning pressure, and it appears that these sensors facilitate or inhibit motor lingual activity. Indeed, the tensor veli palatini, palatoglossus, and levator veli palatini muscles have been found to have muscle spindles, and the input from these sensors may be important to the initiation of the pharyngeal swallowing reflex (Kuehn, Templeton, & Maynard, 1990; Liss, 1990). In cats, when the soft palate is stimulated electrically, extrinsic tongue movement is inhibited. In contrast, when the hard palate is stimulated (as it would be by food crushed during oral preparation), the extrinsic lingual muscles are excited, producing a rhythmic movement of the tongue. Stretching the faucial pillars by pulling on the tongue or the pillars themselves also inhibits the activity of the extrinsic tongue muscles. It appears that the interaction of the soft palate, fauces, and tongue is a well-organized and integrated system. Palatal, laryngeal, and pharyngeal stimulation activates protrusion of the tongue, whereas stimulation of the anterior oral region appears to stimulate retraction of the tongue.

To summarize, each of the articulators has both speech and nonspeech functions that do not necessarily share the same patterns.

- The **lower lip** is much faster and stronger than the upper lip and responds reflexively to increases of pressure. This added responsiveness makes it quite effective at overcoming incidental **perturbations** while performing its assigned tasks.
- Movement of the **mandible** for speech is slight when compared with its movement for chewing. In addition, the mandibular posture for speech is one of sustained dynamic tension between antagonists.
- The **tongue** is an extremely versatile organ, with the **extrinsic** muscles providing the major movement of the tongue, and the **intrinsic muscles** providing the shaping of the tongue.
- The **velum** must be maintained in a reasonably elevated position for most speech sounds, although it is capable of a range of movements.

Development of Articulatory Ability

Infants are faced with an enormous task during development. They begin life with no knowledge of the universe and with a motor system in which movement is governed by reflexes that are out of their control. They will spend the next several years (perhaps the rest of their lives!) making sense of the world around them and learning to manipulate

their environment. Fortunately, they are born with an innate "desire" to acquire information and learn about their environment, and it appears that this desire drives the often-painful process of development.

The primitive human motor system is actually an extremely complex network of protective reflexes. Reflexes provide the means for an immature infant to respond to the environment in a stereotyped manner, without volition. This is not to argue that infants have no will, but rather to point out that they cannot express it voluntarily. If a breast touches the lips of an infant, the infant will orient to the breast and start sucking reflexively (you can stimulate this reflex with a stroke of your fingers). The infant does not need to think, "Gee, I'm hungry. I wonder if there is anything to eat around here?" Rather, nature has hard-wired the infant to meet its needs.

This reflexive condition results in what Langley and Lombardino (1991) refer to as "primitive mass patterns of movement." Movements are gross responses to environmental stimuli that help the infant meet its basic needs. Development is a process of gaining cortical control of the motor patterns for volitional purposes, and the development of the articulatory system has its roots in learning to walk.

The most pervasive postnatal experience an infant has is gravity. Always present, gravity provides the ultimate challenge to an infant who wants to experience a universe that is out of reach. Reflexive movement against gravity provides the child with information about the effects of movement. Infants can see their hands as they move them and learn that there is a relationship between the sensation and the hands they see. These are the essential elements of motor development: reflexive

Effects of Neuromuscular Disease on Velopharyngeal Function

A deficit associated with the velopharyngeal port can have significant effects on speech. In neuromuscular disorders, such as amyotrophic lateral sclerosis or multiple sclerosis, muscular weakness arises from damage to the myelin sheath surrounding the axons of motor neurons. When the weakness involves the muscles of the velum, the nasal cavity resonance is added to that of the oral cavity for non-nasal sounds. This "anti-resonance," as it is called, pulls energy out of the speech signal in the 1500 Hz to 2500 Hz range, causing a marked loss of clarity in the speech signal. Speech of the affected individual sounds muffled, monotonous, and low in vocal intensity.

It is not uncommon for the speech-language pathologist to be the first person approached by an individual with early signs of neuromuscular disease. The velopharyngeal port requires constant elevation for non-nasal sounds and is an early indicator of progressive muscular weakness. An individual may come to the clinician with the complaint that people say his or her speech sounds muffled. Your oral-peripheral examination will reveal slow velar activity, and your referral to a physician will be most helpful to the client at that point.

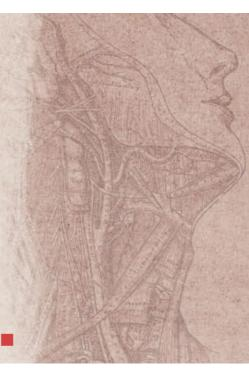

response to environmental stimuli, providing feedback to an intact neuromotor system. Motor development is a process of refining gross movements, and this refinement will occur cephalocaudally (from head to tail) and **proximodistally** (from medial structures to distal structures). Infants will develop gross mandibular movements before developing fine mandibular movements and will have head control before they develop trunk control. They will develop posterior tongue control before developing anterior tongue control. Four vital elements of basic motor control support later-speech development: experience with gravity, flexor-extensor balance, trunk control, and differentiation.

During the reflexive period (roughly birth to six months), the infant's vestibular system is being stimulated by parental handling. Vestibular stimulation causes changes in muscle tone relative to gravity, setting the stage for the tonic activity of the postural muscles.

The baby begins life in a general state of flexion, and the advent of extension heralds an infant's ability to engage actively with his or her environment. When the newborn is placed on his or her stomach, the infant's weight will shift to his or her face. When pulled up from supine, the infant's head will flop back with no control. The three-month-old has a great deal of extensor balance and can now control his or her head when pulled from the supine position. The sitting position is a stable platform from which the infant can now use head rotation to view the environment. Soon the trunk muscles will be under sufficient control that the infant can rotate the trunk and reach for objects in the environment.

The combination of trunk stability and extensor-flexor balance gives the infant the tools for standing and walking—and talking. It is no surprise that the infant's speech begins to develop in concert with his or her locomotor skills. If you remember that the tongue is intimately related to the hyoid and larynx, you will realize that it is unreasonable to expect a child to control the complex, refined movements of the tongue until the trunk and neck muscles are stabilized.

Following stabilization, the infant must develop differential motor control. In the articulatory system, the manifestations of this control are evident in the rapidly increasing complexity of speech production. The simple consonant–vowel (CV) syllable represents the most basic valving of the articulatory system. All the child must do to produce this

Use of a Palatal Lift

A palatal lift prosthesis is a device, typically anchored to the teeth, used to elevate the soft palate to more closely approximate the velum for closure. The device looks like an orthodontic appliance with a projection in the back. This prosthesis is useful for individuals with muscular weakness, perhaps arising as a result of hypoplasia (inadequate muscle development) or a neurogenic condition (deficit arising from neurological cause).

syllable is to begin phonation and open and close the mouth repeatedly. Tongue contact will bring about a velar or alveolar stop, or lip contact will produce a bilabial plosive. In any case, this infant has babbled, much to the delight of his or her parents!

The simple valving gives way to refined control of the tongue. With mandible stability accomplished, a child can begin the process of differentiating the tongue movements from those of the mandible. Following this, the infant differentiates between tongue body and tip movements, as well as lateralization.

This development is hierarchical. The infant must balance muscle tone before being able to sit and must sit before he can establish independent head and neck control. With the control of neck muscles comes the freedom to move the mandible and tongue independently, and with that freedom comes the ability to differentially move the articulators.

Does this mean that a child with deficits of motor development will never develop speech? The answer, fortunately, is "no." The task is doubly difficult, however, and still depends on gaining the voluntary control and differentiation of those muscles. This is where you, the clinician, take your cue.

Development of the Vocal Tract

The vocal tract of an infant is clearly shorter than that of an adult, but the infant is not merely a "small adult." Proportional changes occur during development that have an impact on swallowing and speech function. The nasopharynx of the infant enlarges markedly and becomes more sharply angled relative to the oropharynx, and as the pharyngeal and oral cavities grow, the lock-and-key arrangement of the epiglottis and velum ceases to serve the protective function that it did during the early months. The oral cavity grows, the tongue descends, and the oropharyngeal space increases. As Vorparian et al. (2005) note, the growth of the various oral and pharnyngeal tissues has differing rates, and these differences necessarily cause changes in the relationships of the structures over time. Generally, a child reaches adult oral cavity size between 7 and 18 years (Kent & Vorperian, 1995).

Vocal tract length, from vocal folds to lips, is approximately 6–8 cm at birth, but grows to 15-18 cm in adulthood (see Figure 7-1). As you can see from these two figures, oropharyngeal and nasopharyngeal lengths undergo rapid changes during the first year of life and then continue this development at a slightly slower rate until the seventh year. Vocal tract length is not a trivial measure since this length is a dominant determinant of the first formant in vowel production. This vocal tract increase is attributable mostly to the growth of the pharynx. During the first 24 months of life, the hard palate will increase almost 1 cm in length, while the velum will increase only about 0.5 cm in the same length of time.

The mandible undergoes similar changes during development. The length of the mandible increases from 2 cm to more than 4 cm

Image not available due to copyright restrictions

in the first two years, ultimately reaching a length of 5 cm by seven years of age. The depth of the mandible increases to accommodate the tongue, producing a steady increase in the oral cavity size. As you can see from Figure 7-2, mandible depth and length show a steady growth during the first seven years of life, achieving between 80% and 90% of adult size by that age. The tongue undergoes a similar growth, filling the space created by the expansion of the mandible, and achieving about 75% of adult size by seven years. We see a corresponding rate of descent of the larynx (about 3 cm of drop over the seven-year period), as well as of the hyoid (about 2 cm).

One more thing that you can see by examining Figure 7-2 is the remarkable breakpoints that tend to occur in the 12–24-year period. These breakpoints indicate that the growth from birth to seven years of age is not linear, but rather two different prediction lines must be used to describe the progression. The first line characterizes the rapid growth between birth and 1–2 years of age, while the second line characterizes

Image not available due to copyright restrictions

the more stable development during the subsequent period. The authors note that the variation in breakpoint from structure to structure (e.g., between tongue length and hard palate length) indicates different rates of growth for the various structures. Needless to say, these changes will have a significant impact upon the resonant characteristics of the vocal tract during speech, and (as we shall see in Chapter 8) a real impact on mastication and deglutition.



Phonological Development and Motor Control

The development of a child's phonology is indeed a marvel. It should now be fairly clear that the maturation of the motor speech system governs, in large part, the speech sounds a child is capable of making. The stops (/p,t,k,b,d,g/) are present in the child's repertoire fairly early in development, although mastery will occur later than emergence. The reason for this is apparently motoric. A child of two or three years of age is quite capable of the basic "valving" movement of opening and closing the mouth (/ba/) raising and lowering the tongue on the alveolar ridge (/da/) or near the velum (/ga/). However, controlled production of the stops requires the ability to differentiate labial, mandibular, and lingual movements, and thus, mastery of the stops may occur as late as six years.

As the child develops greater motor control, he or she gains the ability to make graded movements with the tongue so that he or she can sustain one articulator against the other with a constant pressure. The "raspberry" you hear in the preverbal child is very likely the precursor to the fricatives that will develop later. With graded control of lingual pressure comes the ability to make minute adjustments of an articulatory posture, such as those made with the dorsum of the tongue to differentiate /s/ and /ʃ/ through widening of the tongue groove and tongue tip elevation.

To summarize, a neonate depends on reflexive responses for protection and to meet his or her needs.

- These primitive patterns gradually develop with **voluntary** control patterns to facilitate control of the trunk, the neck, and the limbs.
- With this control comes the ability to make graded movements of the mandible and, subsequently, differentiated lingual movements.

Coordinated Articulation

Theories of motor control for speech have undergone a great deal of evolution but are centered generally around the notions of locus of control, the need for consistency for the motor act, and task specification. Speech is arguably the most complex sequential motor task performed by humans. Consider the following hierarchical elements of speech, as implied by MacKay (1982).

Within the initial, **conceptual system**, we must first develop the proposition, or idea to be expressed, and that idea represents the sentence to be spoken. This idea or proposition must be mapped into a syntactical system to establish the language forms acceptable to match the concept, and appropriate words must be selected to match the syntax and to fit the proposition. Thus, if the idea "Tomorrow is Monday" is the chosen proposition, the syntax for that proposition must be selected, and the words chosen to fit the syntax and the proposition.

In the **phonological system**, syllable structure is parsed from the lexical selections. Phonological rules are applied to establish the correct phoneme combinations to meet the needs of the words chosen previously, and the individual features of those phonemes are parsed from the phonological specifications. Thus, at the phonological system level, the selected words ("Tomorrow" "is" "Monday") will be further broken into syllables, selected phonemes, and features for the phonemes. For instance, the /t/ in "tomorrow" will be defined as lingua-alveolar, stop, and voiceless. Note that, throughout all of this, there has been no mention of muscles of articulation.

In the **muscle movement system**, muscles are activated to meet the needs of the feature selection process. The /t/ of the phonological system was broken into features, such as lingua-alveolar, and this is now translated into the movement of the muscles of the tongue that will produce that lingua-alveolar gesture (such as the superior longitudinal and genioglossus muscles).

Subsequent speech proceeds from the assumption that we have developed an idea that we wish to express and that we can somehow map that idea into muscle movements that change the three-dimensional space of the oral cavity. Those changes result in an acoustical output that is an acceptable representation of our goal.

In the early twentieth century, researchers recognized that the learning of sequential acts could be easily explained if one assumed that we linked a series of basic movements, like beads on a string. By this theory, the **associated chain theory**, the production of /t/ required only that the speaker learn all of the motor sequences leading up to elevation of the tongue to the alveolar ridge, and so forth. We could link a series of reflexive movements and entrain them in a sequential activation pattern. Once the motor act was learned, the speaker would forever be prepared to produce a word with /t/ in it. Lashley (1951) argued that the articulatory system is not a set of "sleeping" muscles waiting to be activated but is rather a set of dynamic structures under continuous activation. In addition, the associative chain theories could not begin to account for variability in speech, much less the overlapping effect of one articulatory pattern on another (coarticulation). Future theories would have to account for the fluidity of speech production, the inherent variability of articulation based on context, and the ability of the articulators to achieve their phonetic target despite unpredictable alteration of the context of the production. Two major theoretical frameworks emerged from Lashley's concerns: the central control theory and the dynamic systems perspective.

Central Control Theory

The various forms of central control theory hold that there is a "master control" mechanism that dictates the muscle movements based on the linguistic goal. In the most extreme case, the command system would be oblivious to the state of the articulators at any moment and would administer the muscle commands without regard for the articulator

conditions of the moment. The beauty of such a model is the direct access that the motor system has to the language processor. Individual phonemes would be represented by a burst of neural excitation, so that the plan for a /t/ would be expertly executed with faithful precision. This elegantly addresses to a major problem: The articulatory act for any phoneme requires precise activation of an overwhelming number of neurons and muscle fibers, and the activation must be accurate, timely, and result in correct movement. Thus, simply activating a program that your brain knows will produce a /t/ is much simpler than having to micro-manage your articulatory system.

Clearly, feedback from sensors within the articulators and related structures, as well as from the auditory signal itself, had to be accounted for. Without feedback we would be unable to arrive at a production that was accurate and acceptable by our communicative partners. Fairbanks (1954) posed the earliest and most stringent of the **feedback theories**, holding that the brain commands the articulators to achieve a target, and that a mismatch between the feedback and the ideal results in a correction of the output. Modification of articulation is driven by afferent information on an ongoing basis. In this view, the sensory system plays a dominant role in the production of speech.

The downside of these models is that they fail to account for the flexibility of the articulatory system in response to varying environmental conditions. If you pay attention to your tongue as you say the words *beat* and *toot*, you will note that the tongue is in two very different locations as it moves up for the final /t/, yet you are perfectly able to achieve both goals. Central control theories are forced to establish individual articulatory patterns to represent each allophone to accommodate this need—a very weighty proposition. Although the notions of central control remain robust and promising (e.g., MacKay, 1982), clearly there is a need to explain how we are able to articulate with such precision in the face of continuous variability.

Dynamic or Action Theory Models

As theorists worked to explain accurate and variable articulatory ability, the notion of **articulatory goals** evolved. The end product of muscle activity (and central control) was viewed as being a major determinant in execution. Saltzman (1986) viewed goal-related movement as composed of an **effector system**, a portion of which is the **terminal device**. The effector system would include the entire group of articulators involved in a given action, and the terminal device, or **end-effector** (such as the dorsum of the tongue for the articulation of the phoneme /i/), is that portion of the effector system directly related to the articulatory goal. By differentiating these components, one can account for the problem of having to coordinate large numbers of muscle fibers in concert. From this point, one can view the articulatory effector system in a dynamic fashion. The components of the effector system are assigned the goal of articulation but are free to work within the degrees of freedom inherent in the system to accomplish the task. That is, no two acts are ever produced the same way twice, and yet there are definitely commonalities among motor acts. The dynamic models state that the commonality is that the motor act is accurately achieved within the bounds of variability.

The functional units of activation are groups of **coordinative structures**. Coordinative structures are functionally defined muscle groups which, when activated, contribute to achieving the goal at the terminal effector.

Trajectories, or movement paths, can be seen as targets of movement, and the structures involved in achieving a target are grouped as coordinative structures. If the movement is disturbed during execution, the coordinative structures are capable of altering their degree of activation to compensate for this perturbation without an altered central command. As an example, if you were to pick up a glass of milk, your target would be the accurate movement of the glass rim to your lips. Unknown to you, the glass has a very heavy base. When you lift the glass, you expect it to be lighter than it is, so your muscular effort

Apraxia

Apraxia refers to a deficit in the programming of musculature for voluntary movement with an absence of any muscular weakness or paralysis. There appear to be many types and subtypes of apraxia. **Limb apraxia** is identified as the inability to perform volitional gestures using the limbs. A patient with limb apraxia might reveal deficits in voluntarily using multiple objects to perform a sequence of acts upon request, such as making a sandwich. The act may be fluent, but the object is used inappropriately. The patient's ability to perform the act through imitation would be much less impaired.

A patient with **oral apraxia** might reveal difficulty using the facial and lingual muscles for nonspeech acts. When this individual is asked to blow out a candle, he or she may experience a great deal of effortful groping in an attempt to find the right configuration of his or her lips in coordination with the outward flow of air. Often the oral apractic individual also has a verbal apraxia.

Verbal apraxia refers to a deficit in programming the articulators for speech sound production. The verbally apractic individual will make errors in correct articulation of the sounds of speech, although the errors vary widely from one attempt to another. The individual is aware of the error and will make frequent attempts at production, so that the flow of speech is greatly impeded. This patient will have more difficulty with multisyllabic than monosyllabic words, and semiautomatic speech (such as greetings) may be quite fluent.

By definition, apraxias occur without muscular weakness, although muscular weakness or paralysis may co-occur with the apraxia. Apraxias may arise from lesions to a variety of brain structures. Damage to the left hemisphere premotor region of the cerebral cortex appears to have the greatest probability of producing apraxia. The specific premotor region involved with speech is known as Broca's area. Damage to the supramarginal gyrus of the parietal lobe also may result in verbal apraxia, with the errors being more pure phonemic errors than those seen with damage in Broca's area, which will contain more distortions.

is less than if you had expected a heavier glass. If you depended on a central program to correct your movement, the glass might not reach your lips, and you would probably pour the milk down your shirt. As it is, your effector system adapts its activities to match the trajectory (table to lips), you add extra force, and your thirst is quenched. This ability to compensate is essential for speech production.

The **dynamic models** take into account the physical properties of the systems involved in articulation. Muscles and connective tissue have elastic properties that result in recoil, and dynamic models account for these variables in the equation. These models have more quickly accommodated the role of afferent information concerning the state of the musculature. According to Kelso and Ding (1993), there are many solutions to achieving any trajectory, and the relationship of the coordinative structures simply defines the solution from a given point of trajectory initiation to the point of termination.

Models of speech production must also somehow account for the fact that speech occurs at an extraordinarily rapid rate and that, somehow, the articulatory system is very resistant to perturbation. We can accommodate a wide range of surprises in speech with no trouble at all. Dynamic models account for the dynamic aspects of the physical system required to achieve a specific target within the environment. If the articulatory command specifies an output product rather than a specific movement, the system retains the flexibility to adapt to changes in the environment.

These models attempt to account for many difficulties in articulation theory, not the least of which is **coarticulation** (the overlapping effect of one articulatory gesture on another). During running speech, we will begin movement toward an articulatory posture well in advance of when it is needed if that activation does not interfere with the articulations preceding it. For example, pay attention to your lips when you say the words see and sue. The /s/ in see is made with retracted lips, whereas the /s/ in *sue* is produced with rounded lips, both illustrating preparatory articulation. You will *not* see this effect in the word *booty*, however. Try saying that word with your lips retracted for the /I/, and you will hear an unacceptable vowel production.

We are amazingly resilient in our articulatory abilities, and our resistance to **perturbation** (sudden, unexpected force applied to an articulator) supports the notion of functional synergies or coordinative structures. A functionally defined group of muscles and associated articulators are assigned a task, such as "close the lips", but they have many different ways to accomplish the task. A perturbation or bite block reduces the number of ways available to accomplish the task, but as long as there is a solution, the articulators will find it.

The DIVA Model of Speech Production

Models of speech production must necessarily include some forms of feedback about the accuracy of articulation. This feedback may take the form of auditory information (hearing your own production to determine how accurate your attempt at speech was), tactile and kinesthetic feedback (perceiving how accurately your physical target was achieved in articulation), or even feedback from external sources (the frown on someone's face when he or she does not understand what you have said). Guenther, Hampson, and Johnson (1998) and Callan, Kent, Guenther, and Vorperian (2000) proposed the DIVA (Directions Into Velocities of Articulation) model, which utilizes auditory feedback and feedforward as the dominant inputs. Guenther et al. (2006) propose that a model of speech production must include both a learning component based upon feedback, and a means of allowing the speech system to produce accurate speech without requiring the same level of monitoring that occurs during the learning process. While this model is designed simply to control the output of a speech synthesizer, Guenther and his colleagues have made a solid connection between the model processes and neural processes, as we will discuss shortly.

You may want to refer to Figure 7-3 as we discuss this model. In simple terms, the model is designed to control output commands that represent muscles of speech. The initial input to the system is the auditory model that the articulatory system is supposed to attempt. For instance, the /i/ phoneme may serve as an input to the system, and the job of the system is to replicate the /i/ by means of regulating the control characteristics of a speech synthesizer. The input signal (/i/) activates "sound map cells" in the modeled premotor cortex, which are themselves modeled after mirror neurons that have been found in the frontal and temporal lobes, and which provide a match-to-model

Image not available due to copyright restrictions

feedback mechanism within the real human brain. Upon activating a sound map cell, an "image" of the sound target is sent to the auditory and somatosensory regions responsible for monitoring accuracy of speech production, representing areas of both the cerebellum and cerebral cortex. Note in Figure 7-3 that both the auditory and somatosensory monitoring regions receive input not only from the cerebral cortex premotor (planning) region but also receive real-world input from the auditory mechanism (hearing) and the somatosensory system (tactile and kinesthetic input related to the state of the articulators at a given moment). This input from the auditory and somatosensory "universe" of your body is a reality check for the system itself: If the command coming from the premotor region results in a distorted acoustic production, the auditory error map will compare the ideal that the premotor region "desired" with the reality that the motor system produced and cause a change in the articulator velocity and position maps. This change will result in the muscles being activated differently on the next trial. If the change in muscle function results in the acoustic signal being closer to the target, another change in the same direction will be made, and the production tried again. Each successive attempt at that /i/ phoneme will result in its moving closer and closer to the ideal target, until some close acoustical approximation is reached. If a modification of the articulator velocity and position maps results in the action moving farther from the goal, it will be abandoned and a different modification will be tried.

To this point the model relates nicely to what we know about learning in general, and to other models of speech production. We know from our attempts to learn to drive a car that our parents will first take us out to some country road where the variables we have to contend with are limited. Those early attempts to drive the car between the white lines require a great deal of mental effort and the correction of the steering wheel. The visual feedback (watching the road) and tactile feedback (holding the steering wheel, etc.) both provide us with information about how to control the automobile. Every time we oversteer and the car moves too close to the ditch our visual system gives us input that causes a correction in the opposite direction. Eventually we can keep the car between the lines.

Guenther's model is an elegant expression of this speech production process, and if it stopped there it would be an entirely pleasing model. Remarkably, there is much more that the model provides. First of all, learning is predictably accomplished through the feedback system. Guenther's group notes that this motor learning process, in reality, is rather cumbersome as a direct result of the real-time requirements of the neurophysiology underpinning the feedback. It takes between 75 and 150 ms for auditory information to reach the cerebral cortex and for one to act on that information. That is to say, if we use the auditory error map to control speech, we must wait around 100 ms after production in order to tell whether it was correct (Guenther, 2006). This may seem like a small amount of time, but realize that the unstressed word the in rapid speech is spoken in less than this duration. This significant time delay explains a lot about the slow rate of speech during the learning process, as well as natural dysfluencies that arise during development. Dysfluency models have long

incorporated an auditory feedback component that was either temporarily disruptive (developmental and temporary dysfluency) or permanently disruptive (some basic neurophysiological difference that maintains a feedback disruption). In the DIVA model, motor learning is established through the feedback system of error correction, but significantly, once the target is accurately learned, the feedback system takes the back burner to the feedforward system. That is to say, we no longer use the output of the feedback system to correct our speech continually, but rather we count on our learned accuracy to carry us through the task of talking. We do not stop monitoring our speech, and if we do have some perturbing event (such as oral anesthesia), we can then return to the feedback system to help us correct the errors. Note that when you do have anesthesia, your speech is necessarily a bit slower as you try to speak clearly: This is because you must rely on the feedback system, which is slow. Mithen (2008) examined neural function change throughout the process of learning to sing and found a supportive phenomenon: While learning to sing increased responses in the right hemisphere area 45 and in the planum polare of the temporal lobe, activity in regions related to auditory working memory, spatial attention maintenance, and verbal comprehension declined. This reduction in the auditory working memory areas of the cortex would be predicted by DIVA.

Guenther hypothesizes that mirror neurons in the cerebrum may play an important role in the process. Mirror neurons fire when we perform an action, but which also fire when we see someone else perform the action. They are, in effect, a sort of environmental monitoring system that could be responsible for a number of phenomena, including empathy and motor learning. Guenther's hypothesis is that these neurons may play a role in the match system between the model and the output of the speaker. Indeed, Prather, Peters, Nowicki, and Mooney (2008) have shown that mirror neurons in the swamp sparrow are responsible for identification of species-specific calls, and seem to be critical for "language" learning in sparrows. This adds to a growing list of species (until now, all mammal) with mirror neuron systems.

As if the model's elegance were not enough, Guenther's group has taken three more remarkable steps with it. First, when the model is implemented on a speech synthesizer, dysfluency that is very similar to stuttering can be achieved by disabling the feedforward system and setting a requirement for a more rapid rate of speech output. Essentially, the model demonstrates that one neurophysiological cause of dysfluency may be some inability to disable the feedback systems after speech patterns are learned. This certainly fits with therapies that use slowed rate of speech or highly monitored speech to maintain fluency, as both of these would keep the individual safely within the feedback loop and out of the feedforward system.

A second remarkable achievement by Guenther's group has been to successfully relate the model's input and output systems to neurophysiological systems. That is to say, the group has identified cortical structures that correspond to elements of the DIVA model. They have then compared the effects of perturbations to the model output to similar perturbations presented to listeners undergoing

functional magnetic resonance imaging (fMRI). Remarkably, the model is able to predict the neurophysiological findings of the fMRI, which means that the field may well be on its way to understanding the neurophysiology of speech.

As a result of this groundbreaking development, the group announced that it has begun trials for the therapeutic use of the DIVA model. In collaboration with a neurosurgeon, sensors have been implanted in the model-appropriate regions of the brain of a young man who has "locked-in" syndrome, which resulted from a stroke following traumatic brain injury. This individual is incapable of any voluntary movement for communication beyond an eye blink. The electrodes within the brain allow the model, implemented on computer, to run a speech synthesizer based on the specific phoneme that the young man is thinking of producing. At this time the model-human combination has successfully and consistently produced three vowels, and the researchers are working to expand the ability of the individual to speak through thought, via machine.

To summarize, major theories of motor function approach the task from opposite directions.

- **Central control theories** postulate that a command for muscle movement originates in response to the linguistic needs.
- **Task dynamic theories** posit that the movement arises from the response by coordinated structures to an implicit trajectory.
- **Central control theories** account for the **linguistic dominance** of articulation for speech, while the **dynamic models** account for **variability** and **coarticulatory** effects.
- Both theories account for feedback in speech.

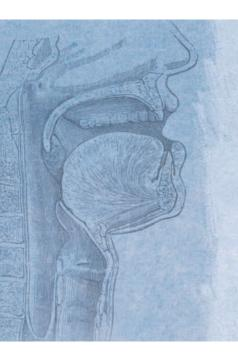

CHAPTER SUMMARY

The **lower lip** is much faster and stronger than the **upper lip**, and responds reflexively to increases in pressure. Movement of the mandible for speech is slight when compared with its movement for chewing. The mandibular posture for speech is one of sustained dynamic tension between antagonists. The **tongue** is versatile, with the extrinsic muscles providing the major movement of the body and the intrinsic muscles providing the shaping of the tongue. The **velum** must be maintained in a reasonably elevated position for most speech sounds, although it is capable of a range of movements.

Development of articulatory function involves gaining control of postural muscles that provide trunk stability and differentiation of muscle group function. **Reflexive responses** are protective and nurturant, and these primitive patterns gradually develop with **voluntary control** patterns to facilitate the control of the trunk, neck, and limbs, and finally differentiation for graded oral movement.

Complex speech production requires the control of many parameters simultaneously. We use sensory feedback to learn articulator function in speech and probably use it for error control as well. Central control theories hold that the motor command for an articulation is driven by an articulatory configuration determined through consideration of linguistic elements. The motor command specifies the characteristics of muscle contraction without respect to the speaking environment, but the theories cannot account for articulatory variability or the nearly infinite variety of speaking environments. Dynamic theories hold that coordinative structures interact to accomplish completion of a trajectory, and the theories accommodate the wide variability and flexibility of the articulatory system in speech.

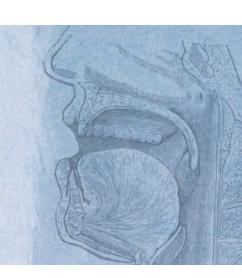

STUDWARE CHALLENGE

- Take a Practice Quiz to test your knowledge of Chapter 7 topics.
- Use the flash cards to review the terminology covered.
- Solve the Hangman activities to improve your retention of the terminology discussed in Chapter 7.

STUDY QUESTIONS

(proximal/distal) to _

I.	muscle that fits the bill.)	s the statement. (In some cases there	is more than one
	a	_ elevates tongue tip	
	b	_ depresses tongue tip	
	C	_ protrudes tongue	
	d	_ retracts tongue	
	e	_ elevates posterior tongue	
	f	_ narrows tongue	
	g	_ flattens tongue	
	h	_ depresses velum	
	i	_ constricts esophageal opening	
	j	_ constricts upper pharynx	
	k	_ elevates velum	
	The(lo	(lower lip/upper lip) is faster and sower lip/upper lip).	stronger than the
3.		ops from (head/tail) and from	
		(11cau/ tall) allu 110111	

(proximal/distal).

4.	The theory of motor control would require the speaker to		
	learn the sequences of motor acts required for articulation and to link these sequences		
	of motor acts to form an articulatory movement.		
5.	is the overlapping effect of one articulatory movement on		
	another.		
6.	theory holds that there is a "master control" mechanism		
	that dictates the muscle movements based up on the linguistic goal.		
7.	theories generally see articulation as a process of achieving		
	a goal through interaction of coordinative structures. Coordinative structures are		
	muscle groups which, when activated, contribute to achievement of the goal at the		
	terminal effector.		
8.	Tongue movement depends on the graceful balance of many muscles. Which of the		
	muscles will be involved in elevation of the back of the tongue? As you think of this,		
	ponder the muscles that must work as antagonists to help structures as well!		

STUDY QUESTION ANSWERS

- 1. Identify the muscle that best fits the statement (In some cases there is more than one muscle that fills the bill.)
 - a. **SUPERIOR LONGITUDINAL INTRINSIC** elevates tongue tip
 - b. INFERIOR LONGITUDINAL INTRINSIC depresses tongue tip
 - c. **GENIOGLOSSUS**, **POSTERIOR PORTION** protrudes tongue
 - d. GENIOGLOSSUS, ANTERIOR PORTION; STYLOGLOSSUS retracts tongue
 - e. PALATOGLOSSUS elevates posterior tongue
 - f. TRANSVERSE INTRINSIC narrows tongue
 - g. VERTICAL INTRINSIC; GENIOGLOSSUS flattens tongue
 - h. PALATOGLOSSUS; PALATOPHARYNGEUS depresses velum
 - i. **CRICOPHARYNGEUS** constricts esophageal opening
 - j. **SUPERIOR PHARYNGEAL CONSTRICTOR** constricts upper pharynx
 - k. LEVATOR VELI PALATINI elevates velum
- **2.** The **LOWER LIP** is faster and stronger than the **UPPER LIP**.
- 3. Motor control in the body develops from HEAD to TAIL and from PROXIMAL to DISTAL.
- 4. The ASSOCIATED CHAIN theory of motor control would require the speaker to learn the sequences of motor acts required for articulation and to link these sequences of motor acts to form an articulatory movement.
- **5. COARTICULATION** is the overlapping effect of one articulatory movement on another.
- 6. CENTRAL CONTROL theory holds that there is a "master control" mechanism that dictates the muscle movements based upon the linguistic goal.
- 7. TASK DYNAMIC theories generally see articulation as a process of achieving a goal through interaction of coordinative structures. Coordinative structures are muscle groups which, when activated, contribute to achievement of the goal at the terminal effector.
- 8. Elevation of the posterior tongue requires active contraction of the palatoglossus, and perhaps the styloglossus, as well as the vertical intrinsic muscle. In addition, realize that the tongue is pulling against the soft palate to achieve elevation, because the palatoglossus is a velar depressor as well. When the palatoglossus contracts to elevate the tongue, the levator veli palatini must contract to keep the soft palate elevated.

REFERENCES

- Abbs, J. H., & Cole, K. J. (1991). Consideration of bulbar and suprabulbar afferent influences upon speech motor coordination and programming. In S. Grillner,
 B. Lindblom, J. Lubker, & A. Persson (Eds.), *Speech motor control* (pp. 159–186). Oxford: Pergamon Press.
- Abrahams, P. H., McMinn, R. M. H., Hutchings, R. T., Sandy, C., & Mark, S. (2003). *McMinn's color atlas of human anatomy* (5th ed.). Philadelphia: Mosby.
- Baken, R. J., & Orlikoff, R. F. (1999). *Clinical measurement of speech and voice* (2nd ed.). San Diego, CA: Singular Publishing Group.
- Barlow, S. M., & Netsell, R. (1986). Differential fine force control of the upper and lower lips. *Journal of Speech and Hearing Research*, 29, 163–169.
- Barlow, S. M., & Rath, E. M. (1985). Maximum voluntary closing forces in the upper and lower lips of humans. *Journal of Speech and Hearing Research*, 28, 373–376.
- Basmajian, J. V. (1975). Grant's method of anatomy. Baltimore: Williams & Wilkins.
- Bateman, H. E., & Mason, R. M. (1984). Applied anatomy and physiology of the speech and hearing mechanism. Springfield, IL: Charles C. Thomas.
- Beck, E. W., Monson, H., & Groer, M. (1982). *Mosby's atlas of functional human anatomy*. St. Louis, MO: C. V. Mosby.
- Bly, L. (1983). The components of normal movement during the first year of life and abnormal motor movement. Chicago: Neuro-Developmental Treatment Association.
- Bly, L. (1994). Motor skills acquisition in the first year. Tucson, AZ: Therapy Skill Builders.
- Bunton, K., & Weismer, G. (1994). Evaluation of a reiterant force-impulse task in the tongue. *Journal of Speech and Hearing Research*, *37*, 1020–1031.
- Callan, D. E., Kent, R. D., Guenther, F. H., & Vorperian, H. K. (2000). An auditory-feedback-based neural network model of speech production that is robust to developmental changes in the size and shape of the articulatory system. *Journal of Speech, Language, and Hearing Research*, 43, 721–736.
- Chusid, J. G. (1985). *Correlative neuroanatomy and functional neurology* (17th ed.). Los Altos, CA: Lange Medical Publications.
- DeNil, L. F., & Abbs, J. H. (1991). Influence of speaking rate on the upper lip, lower lip, and jaw peak velocity sequencing during bilabial closing movements. *Journal of the Acoustical Society of America*, 89(2), 845–849.
- Duffy, J. R. (1995). Motor speech disorders. St. Louis, MO: C. V. Mosby.
- Ettema, S. L., & Kuehn, D. P. (1994). A quantitative histologic study of the normal human adult soft palate. *Journal of Speech and Hearing Research*, *37*, 303–313.
- Fairbanks, G. (1954). A theory of the speech mechanism as a servosystem. *Journal of Speech and Hearing Disorders*, 19, 133–139.
- Flege, J. E. (1988). Anticipatory and carry-over nasal coarticulation in the speech of children and adults. *Journal of Speech and Hearing Research*, *31*, 525–536.
- Folkins, J. W., Linville, R. N., Garrett, J. D., & Brown, C. K. (1988). Interactions in the labial musculature during speech. *Journal of Speech and Hearing Research*, *31*, 253–264.
- Ganong, W. F. (2003). *Review of medical physiology* (21st ed.). New York: McGraw-Hill/Appleton & Lange.
- Garcia-Colera, A., & Semjen, A. (1988). Distributed planning of movement sequences. *Journal of Motor Behavior*, 20(3), 341–367.
- Gelb, H. (1985). Clinical management of head, neck and TMJ pain and dysfunction. Philadelphia: W. B. Saunders.

- Goffman, L., & Smith, A. (1994). Motor unit territories in the human perioral musculature. Journal of Speech and Hearing Research, 37, 975-984.
- Gracco, V. L. (1988). Timing factors in the coordination of speech movements. Journal of Neuroscience, 8(12), 4628-4639.
- Gracco, V. L. (1994). Some organizational characteristics of speech movement control. Journal of Speech and Hearing Research, 37, 4-27.
- Gracco, V. L., & Abbs, J. H. (1989). Sensorimotor characteristics of speech motor sequences. Experimental Brain Research, 75, 586-598.
- Gray, H., Bannister, L. H., Berry, M. M., & Williams, P. L. (Eds.). (1995). Gray's anatomy. London: Churchill Livingstone.
- Groher, M. E. (1984). Dysphagia. Boston: Butterworths.
- Guenther, F. H. (2001). Neural Modeling of Speech Production. Proceedings of the fourth international Nijmegen Speech Motor Conference. Nijmegen, The Netherlands, June 13-16.
- Guenther, F. H. (2002). Neural control of speech movements. In A. Meyer, & N. Schiller, (Eds.), Phonetics and phonology in language comprehension and production: Differences and similarities (pp. 209–240). Berlin: Mouton de Gruyter.
- Guenther, F. H. (2006). Cortical interactions underlying the production of speech sounds. Journal of Communication Disorders, 39, 360–365.
- Guenther, F. H., Nieto-Castanon, A., Tourville, J. A., & Ghosh, S. S. (2001). Effects of categorization training on auditory perception and cortical representations. Proceedings of the Speech Recognition as Pattern Classification (SPRAAC) Workshop, Nijmegen, The Netherlands, July 11–13.
- Guenther, F. H., Castanon-Nieto, A., Ghosh, S. S., & Tourville, J. A. (2004). Representation of categories in auditory cortical maps. Journal of speech, Language and Hearing Research, 47, 46-57.
- Guenther, F. H., Ghosh, S. S., & Tourville, J. A. (2006). Neural modeling and imaging of cortical interactions underlying syllable production. Brain & Language, 96(3), 280 - 30.
- Guenther, F. H., Hampson, M., & Johnson, D. (1998). A theoretical investigation of reference frames for the planning of speech movements. Psychological Review, 105, 611-633.
- Hall, P. K., Hardy, J. C., & LaVelle, W. E. (1990). A child with signs of developmental apraxia of speech with whom a palatal lift prosthesis was used to manage palatal dysfunction. Journal of Speech and Hearing Disorders, 55, 454-460.
- Hellstrand, E. (1981). The neuromuscular system of the tongue. In S. Grillner, B. Lindblom, J. Lubker, & A. Persson (Eds.), Speech motor control (pp. 141–157). Oxford: Pergamon Press.
- Hickock, G., & Poerppel, D. (2007). The cortical organization of speech processing. Nature Reviews Neuroscience, 8, 393-402.
- Horak, M. (1992). The utility of connectionism for motor learning: A reinterpretation of contextual interference in movement schemas. Journal of Motor Behavior, 24(1), 58-66.
- Jordan, M. I. (1990). Motor learning and the degrees of freedom problem. In M. Jeannerod (Ed.), Attention and performance XIII: Motor Representation and control. Hillsdale, NJ: Lawrence Erlbaum.
- Landgren, S., & Olsson, K. A. (1981). Oral mechanoreceptors. In S. Grillner, B. Lindblom, J. Lubker, & A. Persson (Eds.), Speech motor control (pp. 129–139). Oxford: Pergamon Press.
- Kaplan, H. M. (1971). Anatomy and physiology of speech. New York: McGraw-Hill. Katz, W. F., Kripke, C., & Tallal, P. (1991). Anticipatory coarticulation in the speech of adults and young children: acoustic, perceptual, and video data. Journal of Speech and Hearing Research, 34, 1222-1249.

- Kelso, J. A., & Ding, M. (1993). Fluctuations, intermittency, and controllable chaos in biological coordination. In K. M. Newell & D. M. Corcos (Eds.), *Variability and motor control* (pp. 291–316). Champaign, IL: Human Kinetics.
- Kelso, J. A. S., Tuller, B., Vatikiotis-Bateson, E., & Fowler, C. A. (1984). Functionally specific articulatory cooperation following jaw perturbations during speech: Evidence for coordinative structures. *Journal of Experimental Psychology: Perception and Performance*, 19, 812–832.
- Kent, R. D. (1997). The speech sciences. San Diego, CA: Singular Publishing Group.
- Kent, R. D., Kent, J. F., & Rosenbek, J. C. (1987). Maximum performance tests of speech production. *Journal of Speech and Hearing Disorders*, 52, 367–387.
- Kent, R. D., & Vorperian, H. K. (1995). Development of the craniofacial-oral-laryngeal anatomy: A review. San Diego, CA: Singular Publishers.
- Kuehn, D. P., Lemme, M. L., & Baumgartner, J. M. (1989). Neural bases of speech, hearing, and language. Boston: Little, Brown.
- Kuehn, D. P., Templeton, P. J., & Maynard, J. A. (1990). Muscle spindles in the velopharyngeal musculature of humans. *Journal of Speech and Hearing Research*, 33, 488–493.
- Landgren, S., & Olsson, K. A. (1981). Oral mechanoreceptors. In S. Grillner,
 B. Lindblom, J. Lubker, & A. Persson (Eds.), *Speech motor control* (pp. 129–139).
 Oxford: Pergamon Press.
- Langley, M. B., & Lombardino, L. J. (1991). Neurodevelopmental strategies for managing communication disorders in children with severe motor dysfunction. Austin, TX: Pro-Ed.
- Lashley, K. S. (1951). The problem of serial order in behavior. In L. A. Jerrers (Ed.), *Cerebral mechanisms in behavior* (pp. 506–528). New York: John Wiley.
- Lieberman, P. (1977). Speech physiology and acoustic phonetics: An introduction. New York: Macmillan.
- Linvelle, S. E. (2001). Vocal aging. San Diego, CA: Singular Publishing Group.
- Liss, J. M. (1990). Muscle spindles in the human levator veli palatini and palatoglossus muscles. *Journal of Speech and Hearing Research*, *33*, 736–746.
- Logemann, J. (1983). *Evaluation and treatment of swallowing disorders*. Boston: College-Hill Press.
- Love, R. J., Hagerman, E. L., & Taimi, E. G. (1980). Speech performance, dysphagia, and oral reflexes in cerebral palsy. *Journal of Speech and Hearing Disorders*, 45, 59–75.
- MacKay, D. G. (1982). The problem of flexibility, fluency, and speed-accuracy trade-off in skilled behavior. *Psychological Review*, 89, 483–506.
- McClean, M. (1973). Forward coarticulation of velar movement at marked junctural boundaries. *Journal of Speech and Hearing Research*, 16, 286–296.
- McNeil, M. R., Weismer, G., Adams, S., & Mulligan, M. (1990). Oral structure nonspeech motor control in normal, dysarthric, aphasic, and apraxic speakers: isometric force and static position control. *Journal of Speech and Hearing Research*, 33, 255–268.
- Mithen, S. (2008). The diva within. NewScientist, 197 (2644), 38-39.
- Møller, A. R. (2003). Sensory systems: Anatomy and physiology. New York: Academic Press.
- Moore, C. A. (1993). Symmetry of mandibular muscle activity as an index of coordinative strategy. *Journal of Speech and Hearing Research*, 36, 1145–1157.
- Moore, C. A., Smith, A., & Ringel, R. L. (1988). Task-specific organization of activity in human jaw muscles. *Journal of Speech and Hearing Research*, *31*, 670–680.
- Netsell, R. (1973). Speech physiology. In F. D. Minifie, T. J. Hixon, & F. Williams (Eds.), *Normal aspects of speech, hearing, and language*. Englewood Cliffs, NJ: Prentice-Hall.
- Netter, F. H. (1997). Atlas of human anatomy. Los Angeles: Icon Learning Systems.

- Perkell, J. S., Matthies, M. L., Tiede, M., Lane, H., Zandipour, M., Marrone, N., et al. (2004). The distinctness of speaker's /s/-/ʃ/ contrast is related to their auditory discrimination and use of an articulator saturation effect. Journal of Speech, Language, and Hearing Research, 47, 1259-1269.
- Prather J. F., Peters, S., Nowicki, S., & Mooney, R. (2008). Precise auditory-vocal mirroring in neurons for learned vocal communication. Nature, 451, 305-310.
- Rohen, J. W., Yokochi, C., Lutjen-Drecoll, E. L., & Romrell, L. J. (2002). Color atlas of anatomy: A photographic study of the human body (5th ed.). Philadelphia: Williams & Wilkins.
- Rosenbaum, D. A., Kenny, S. B., & Derr, M. A. (1983). Hierarchical control of rapid movement sequences. Journal of Experimental Psychology: Human Perception and Performance, 9(1), 86-102.
- Rosenbek, J. C., Robbins, J., Fishback, B., & Levine, R. L. (1991). Effects of thermal application on dysphagia after stroke. Journal of Speech and Hearing Research, 34, 1257-1268.
- Rosse, C., Gaddum-Rosse, P., & Rosse, G. (1997). Hollinshead's textbook of anatomy. Philadelphia: Lippincott-Raven.
- Saltzman, E. (1986). Task dynamic coordination of the speech articulators: A preliminary model. Experimental brain research (pp. 129-144). Berlin-Heidelberg: Springer-Verlag.
- Schmidt, R. A. (1975). A schema theory of discrete motor skill learning. Psychological Review, 82, 225-260.
- Shaffer, L. H. (1976). Intention and performance. Psychological Review, 33(5), 375-393.
- Shriberg, L. D., & Kent, R. D. (2002). Clinical phonetics (3rd ed.). New York: Allyn & Bacon.
- Small, A. M. (1973). Acoustics. In F. D. Minifie, T. J. Hixon, & F. Williams (Eds.), Normal aspects of speech, hearing, and language. Englewood Cliffs, NJ: Prentice-Hall.
- Smith, A., McFarland, D. H., & Weber, C. M. (1986). Interactions between speech and finger movements: An exploration of the dynamic pattern perspective. Journal of Speech and Hearing Research, 29, 471–480.
- Square-Storer, P., & Roy, E. A. (1989). The apraxias: Commonalities and distinctions. In P. Square-Storer (Ed.), Acquired apraxia of speech in aphasic adults: Theoretical and clinical issues. London: Taylor & Francis.
- Vorparian, H. K., & Kent, R. D. (2005). Vowel acoustic space development in children: A synthesis of acoustic and anatomic data. Journal of Speech, Language, and Hearing Research, 50, 1510-1545.
- Weber, C. M., & Smith, A. (1987). Reflex responses in human jaw, lip, and tongue muscles elicited by mechanical stimulation. Journal of Speech and Hearing Research, 30, 70-79.
- Westbury, J. R. (1988). Mandible and hyoid bone movements during speech. Journal of Speech and Hearing Research, 31, 405-416.
- Wickens, J., Hyland, B., & Anson, G. (1994). Cortical cell assemblies: a possible mechanism for motor programs. Journal of Motor Behavior, 26(2), 66-82.
- Wohlert, A. B. (1993). Event-related brain potentials preceding speech and nonspeech oral movements of varying complexity. Journal of Speech and Hearing Research, 36, 897-905.
- Wohlert, A. B., & Goffman, L. (1994). Human perioral muscle activation patterns. Journal of Speech and Hearing Research, 37, 1032-1040.
- Zemlin, W. R. (1998). Speech and hearing science: Anatomy and physiology (4th ed.). Needham Heights, MA: Allyn & Bacon.
- Zickefoose, W. (1989). Techniques of oral myofunctional therapy. Sacramento, CA: O.M.T. Materials, Inc.



Physiology of Mastication and Deglutition

BIOLOGICAL FUNCTION

In Chapter 1 we introduced you to the concept of the relationship between the biological and speech function in anatomy and physiology. Humans have done a marvelous job of taking the anatomical structures and their physiology and capitalizing on those functions for speech. In many ways, the physiology of **mastication** (the process of preparing food for swallowing) and **deglutition** (the processes of swallowing) provides an exquisite view of those integrated systems we use so effortlessly in speech. As we discuss these very basic and fundamental processes, you will see that we must invoke the respiratory, phonatory, articulatory, and nervous systems. Further, keep an eye on the Clinical Notes we provide in boxes to see just how problematic it can be when the anatomy and physiology of *any one of these systems* is disrupted. As practicing speechlanguage pathologists, you may very likely be deeply involved in these processes, so we hope you will take this information to heart!

Introduction to Mastication and Deglutition

Mastication refers to the processes involved in food preparation, including moving the unchewed food onto the grinding surface of the teeth, chewing it, and mixing it with saliva in preparation for swallowing. Deglutition refers to swallowing. These two biological processes require the integration of lingual, velar, pharyngeal, and facial muscle movement (Chapter 7) with laryngeal adjustments (Chapters 4 and 5) and respiratory control (Chapters 1 and 2). Consider this: During the mature mastication and deglutition process, all muscles inserting into

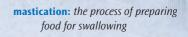

deglutition: the process of swallowing

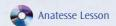

bolus: ball of food or liquid to be swallowed

the orbicularis oris may be called into action to open, close, purse, and retract the lips as food is received. All intrinsic and extrinsic muscles of the tongue will be invoked to move the food into position for chewing and preparation of the **bolus** (either liquid or a mass of food) for swallowing. The velar elevators seal off the nasal cavity to prevent regurgitation, and the pharyngeal constrictors must contract in a highly predictable fashion to move the bolus down the pharynx and into the esophagus. With the addition of laryngeal elevation, we have just invoked more than 55 pairs of muscles whose timing and innervation patterns must be coordinated through the accurate activation of cranial and spinal nerves. All this for a snack!

As you ponder the biological processes associated with deglutition, please do not lose sight of the relationship between feeding and speech. We have long recognized that feeding skills are both preparatory and supportive of the speech act, and inadequate development of feeding reflects directly on speech development. In this chapter, we will first discuss developmental and adult mastication and deglutition patterns as related to the underlying anatomy and physiology, and then we will discuss the neuroanatomical underpinnings of these processes in an attempt to integrate this important function with its control mechanisms.

Anatomical and Physiological Developmental Issues

As we discussed in Chapter 7, maturation of the infant nervous system provides a stable base of trunk, neck, and head upon which mastication and deglutition are developed. The maturation process of the physical and physiological systems sets an important stage for the adult swallowing function.

At birth, the neonate is restricted to reflexive responses. The infant gains nutrition through the **rooting reflex**, which involves orienting toward the direction of tactile contact with the mouth region (perioral region). The full rooting response involves head rotation and mouth opening. Soft tactile contact with the inner margin of the lips will elicit the sucking reflex, which involves piston-like tongue protrusion and retraction in preparation for receiving food from the mother's breast.

Movements at this stage are gross and reflexive. The gross movements of the mandible during sucking will ultimately give way to refined movement of the mandible during speech. Tongue protrusion distal to the mouth during sucking will evolve into a sucking gesture that does not require tongue protrusion, as in sucking on a soda straw. The gross, pistonlike swallow of an infant (to be discussed) gives way to a gracefully orchestrated mature swallow.

Figures 8-1 and 8-2 show the infant oral-pharyngeal structures and those of the adult. If you look closely at these figures, you will realize that there are marked differences between these two systems. The infant's oral cavity is necessarily smaller, but notice also the location of the laryngeal structures and the size of the velum relative to

rooting reflex: reflexive response of infant to tactile stimulation of the cheek or lips; causes the infant to turn toward the stimulus and open his or her mouth

perioral region: region around the mouth

sucking reflex: reflex involving tongue protrusion and retraction in preparation for receipt of liquid; stimulated by contact to the upper lip

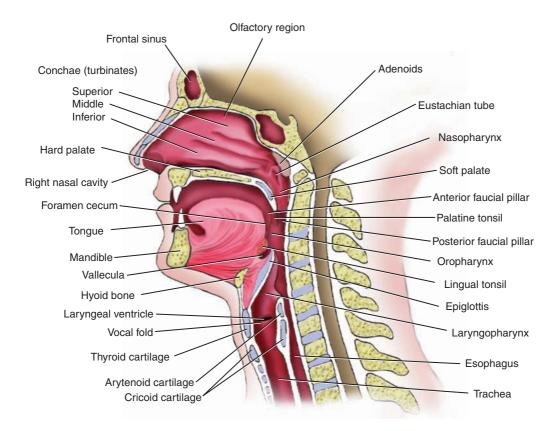

Figure 8-1. Oral, pharyngeal, and laryngeal structure of an adult. (After Netter, 1976.) Source: Delmar/Cengage Learning

Inferior concha Middle concha Sphenoid bone Superior concha Tongue Adenoids Eustachian tube Nasopharynx Hard palate Soft palate (velum) Hyoid bone **Epiglottis** Palatine tonsil Foramen cecum Thyroid cartilage Vocal fold at Arytenoid cartilage glottis of larynx Cricoid cartilage Laryngopharynx Mandible Esophagus Trachea

Figure 8-2. The relationship between oral and velar structures in the neonate. (After Netter, 1976.)

the pharynx. The larynx is markedly elevated at birth but descends over the course of the first four years. The hyoid is elevated and relatively forward as compared with the adult, and there is no dentition in the neonate. The relatively larger velum and elevated larynx play a vital role in respiration and deglutition, as we shall see.

The sucking reflex is a critically important response. This reflex is elicited by the tactile stimulation of the lips and perioral space, as well as through the visual presentation of a food source in older infants. This reflex involves protrusion of the tongue with sufficient force to initiate the flow of milk from the breast. Repeated forward pumping of the tongue-mandible unit results in milk entering the oral cavity. After four or five thrusts of the tongue, a swallow is triggered, with the tongue base lowered to permit the milk bolus to enter the oropharynx during the next forward pumping action of the tongue. This swallow pattern is often referred to as an "immature" swallow pattern, which is perfectly appropriate for an infant.

This swallow pattern of the neonate is precisely supported by the anatomy of the infant. Take a look at Figure 8-3. You can see that the velum of the infant "locks" into the space between the epiglottis and tongue at the location of the valleculae. This configuration seals off the infant's airway so that the bolus cannot enter the respiratory passageway. By means of this arrangement, the infant is capable of swallowing while breathing although the swallow pattern of the infant includes an apneic period, in which respiration ceases.

This larynx-velum relationship is found in most mammals. The pharynx of quadrupeds (four-footed animals) is actually a simple extension of the oral cavity, and for predators the ability to breathe while holding prey with one's mouth is critical to their survival. Further, prey animals are able to monitor their environment for dangers through the sense of smell while grazing (Netter, 1976). In humans, this ability is lost as the oral cavity increases in size and as the hyoid and larynx drop to their adult positions. The adult pharynx serves as a passageway for both the respiratory and gastrointestinal systems, a clear incompatibility. The adult human swallow pattern compensates for this vulnerability by tightly closing and protecting the airway.

Around the sixth month, dentition begins erupting, and the infant is introduced to his or her first relatively solid food. The dentition blocks the anterior protrusion of the tongue and supports retraction of the tongue during swallow. Further, dentition supports chewing and grinding movements, which strengthen the muscles of mastication. The mature swallow (to be described later) requires contraction of the masseter, temporalis, and medial pterygoid muscles to counteract the force of the tongue upon the roof of the mouth as the bolus is propelled backward. The immature swallow does not require this same degree of force, as the tongue does not push against the palate to force the bolus into the pharynx. The force directed onto the palate is critical for proper development of the dental arches and hard palate. If the muscles of mastication are not utilized during the transitional and mature swallow, the maxillary dental arch will collapse medially and a vaulted palate will develop (see Figure 6-29C). A cross-bite will develop, in which the

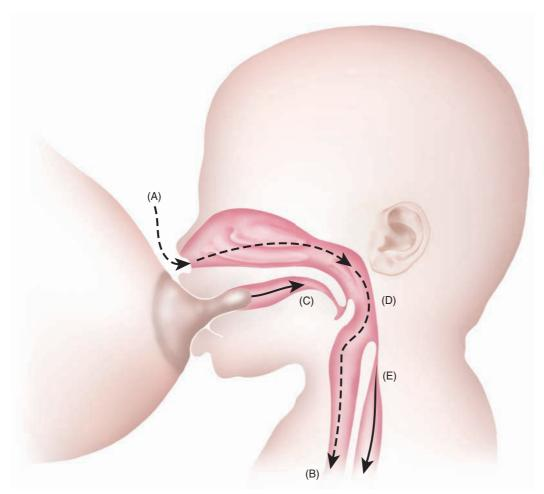

Figure 8-3. Oral, pharyngeal, and laryngeal structures of a neonate during sucking and swallowing. Note that the infant breathes through the nostrils (A), with unimpeded flow of air into the respiratory passageway (B). Milk from nursing flows around the posterior tongue (C) and through the pyriform sinus to the (D) esophagus (E). (After Netter, 1976.)

Source: Delmar/Cengage Learning

upper dentition does not make proper contact with the lower dentition. This oral configuration will also result in an elongated and narrowed maxilla, giving the impression of a long and narrow face, classically referred to as the "mouth breather **facies**," because it is often associated with nasal obstruction that prohibits proper nasal respiration.

ORGANIZATIONAL PATTERNS OF MASTICATION AND DEGLUTITION

Mastication and deglutition in the adult consist of a sequence of four extremely well-orchestrated events or stages. These stages are the **oral preparatory stage** (mastication), **oral stage** (propulsion of bolus), pharyngeal stage (pharyngeal swallow), and **esophageal stage** (esophageal transit). We will discuss these stages in broad behavioral terms before discussing their underlying physiology.

facies: *surface of a structure*

oral preparatory stage: the stage in which food is prepared for swallow

oral stage: the stage of swallow in which the bolus is transmitted to the pharynx

pharyngeal stage: the stage of swallow in which the bolus is transmitted to the esophagus; involves numerous physiological protective responses

esophageal stage: the stage of swallow in which food is transported from the upper esophageal region to the stomach

Oral Preparatory Stage

In this stage, food is prepared for swallowing. To complete this task, a number of processes must occur at virtually the same time (Table 8-1). We should emphasize that although this may be a voluntary process, it can be performed automatically without conscious effort.

First, we introduce food into the mouth and keep it there by tightly occluding the lips. This lip seal demands that we breathe through the nose, so the tongue bunches up in the back and the soft palate is pulled down to keep the food in the oral cavity.

MUSCLE	FUNCTION	INNERVATION (CRANIAL NERVE
Facial Muscles		
Orbicularis oris	Maintains oral seal	VII
Mentalis	Elevates lower lip	VII
Buccinator	Flattens cheeks	VII
Risorius	Flattens cheeks	VII
Mandibular Muscles		
Masseter	Elevates mandible	V
Temporalis	Elevates mandible; retracts and protrudes mandible	V
Medial pterygoid	Elevates mandible; moves mandible laterally;	
	grinds mandible	V
Lateral pterygoid	Protrudes and grinds mandible	V
Tongue Muscles		
Mylohyoid	Elevates floor of mouth	V
Geniohyoid	Elevates hyoid; depresses mandible	XII
Digastric	Elevates hyoid;	
	depresses mandible	V, XII
Superior longitudinal	Elevates tip; deviates tip	XII
Inferior longitudinal	Depresses tip; deviates tip	XII
Vertical	Cups and grooves tongue	XII
Genioglossus	Moves tongue body;	
	cups tongue	XII
Styloglossus	Elevates posterior tongue	XII
Palatoglossus	Elevates posterior tongue	IX, X, XI
Soft Palate Muscles		
Palatoglossus	Depresses velum	IX, X, XI
Palatopharyngeus	Depresses velum	X, XI

The tongue cups in preparation for the input food. The food must be ground up so that it can easily pass through the esophagus for digestion, and this is performed by the coordinated activity of the muscles of mastication as well as the lingual muscles. The tongue is in charge of keeping the food in the oral cavity, and it does so by effecting a seal along the alveolar ridge. As it holds the food in place, it may compress it against the hard palate, partially crushing it in preparation for the teeth. The tongue then begins moving the food onto the grinding surfaces of the teeth, pulling the food back into the oral cavity to be mixed with saliva, and then moving it back to the teeth for more of a work-up. The salivary glands (parotid, submandibular, and sublingual glands) secrete saliva into the oral cavity to help form the mass of food into a bolus for swallowing. The facial muscles of the buccal wall (risorius and buccinator) contract to keep the food from entering the lateral sulcus (between the gums and cheek wall).

This is quite a feat of coordination. To prove this to yourself, take a bite of a cracker and attend to the process. If you count the number of times you chew on the cracker, you will realize that you grind it between 15 and 30 times before you swallow any of it. As you introduce the cracker into your mouth, your tongue may push it up against the anterior hard palate to begin breaking it down. Your tongue then performs the dance of mastication, flicking in between the molars as your mandible lowers, then quickly moving out of the way before the jaw closes forcefully to continue grinding. Your tongue organizes the ground food onto its dorsum, mixes the food with saliva, and moves it back out to the teeth if the bolus does not meet your specification for "ready to swallow." The buccal musculature helps to keep the food out of the buccal cavity during oral preparation.

If you still question the grace of this process, try to remember the last time you bit your tongue, lip, or cheek. A snack of 10 crackers will invoke at least 600 oscillations of the mastication musculature, and a full meal clearly requires thousands of grinding gestures. Despite this, you can scarcely remember the last painful time your tongue and mandible failed the coordination test!

Deficits of the Oral Preparatory Stage

Numerous problems arise when the neuromuscular control of mastication is compromised. Loss of sensation and awareness, coupled with weak buccal musculature, can lead to pocketing of food in the lateral or anterior sulci. Weak muscles of mastication can cause inadequately chewed food; weak lingual muscles will result in poor mixing of saliva with the food, inadequate bolus production, and difficulty compressing the bolus onto the hard palate. If the muscles of the soft palate are compromised, the velum may not be fully depressed and the tongue may not be elevated in the back, permitting food to escape into the pharynx before initiation of the pharyngeal reflexes. This is life-threatening because food entering the pharynx in the absence of the reflexive response may well reach the open airway. Aspiration pneumonia (pneumonia secondary to aspirated matter) is a constant concern for individuals with dysphagia (a disorder of swallowing).



Oral Stage

When the bolus of food is finally ready to swallow, the **oral stage** of swallowing begins (see Table 8-2). When this point is reached, several processes must occur sequentially. The tongue base is elevated at the posterior during mastication, but now it drops down and pulls posteriorly. Mastication stops, and the anterior tongue elevates to the hard palate and squeezes the bolus back toward the faucial pillars. Contact with the fauces, soft palate, or posterior tongue base appears to be the stimulus that triggers the reflexes of the pharyngeal stage. Logemann (1998) noted that this "trigger point" appears to change over the life of the adult, such that the geriatric swallow is triggered at a more posterior location.

oral transit time: time required to move the bolus to the point of initiation of the pharyngeal stage of swallowing

MUSCLE	FUNCTION	INNERVATION (CRANIAL NERVE)
Mandibular Muscles		
Masseter	Elevates mandible	V
Temporalis	Elevates mandible	V
Internal pterygoid	Elevates mandible	V
Tongue Muscles		
Mylohyoid	Elevates tongue and floor of mouth	V
Superior longitudin	al Elevates tongue tip	XII
Vertical	Cups and grooves tongue	XII
Genioglossus	Moves tongue body; cups tongue	XII
Styloglossus	Elevates posterior tongue	XII
Palatoglossus	Elevates posterior tongue	IX, X, XI



Deficits of the Oral Stage

Deficits of the oral stage center around sensory and motor dysfunction. Weakened movements cause reduced oral transit time of the bolus toward the pharynx. With greater motor involvement, food may remain on the tongue or hard palate following transit.

In patients with oral-phase involvement, there is a tendency for the epiglottis to fail to invert over the laryngeal opening and to have limited elevation of the hyoid. Perlman, Grayhack, and Booth (1992) found that individuals with such a deficit showed increased pooling of food or liquid within the valleculae.

Difficulty initiating a reflexive swallow may be the result of sensory deficit. Application of a cold stimulus to the anterior faucial pillars coupled with instructions to attempt to swallow is a time-honored method to assist these individuals in initiating a swallow, although ongoing clinical research is needed to determine its efficacy (Rosenbek, Robbins, Fishback, & Levine, 1991).

Pharyngeal Stage

The **pharyngeal stage** consists of a complex sequence of reflexively controlled events (see Table 8-3 and Figure 8-4). As the bolus reaches the region of the faucial pillars (or, alternatively, the posterior base of the tongue near the valleculae in older individuals [Logemann, 1998]), the pharyngeal swallow response is initiated, beginning with elevation of the soft palate, which had been depressed. The oropharynx is now separated from the nasopharynx.

Respiration ceases reflexively at this point. With the velum elevated, the tongue retracted, and the lips sealed, both the oral and nasal outlets are closed so that air cannot escape or enter for respiration. More importantly, food is entering the pharynx, and the airway must be protected. To accomplish the protective function, the vocal folds tightly adduct, followed by the constriction of the false vocal folds and the depression of the epiglottis via the aryepiglottic muscles and the elevation of the larynx relative to the tongue.

With the airway sealed, the larynx moves up and forward as a unit. The hyoid bone is a palpable indication of laryngeal elevation, because we can feel it elevate and move forward in this stage. The epiglottis now descends to cover the laryngeal aditus, assisted by the aryepiglottic muscles. Simultaneously, the cricopharyngeus muscle of the inferior constrictor relaxes. This relaxation is produced by the inhibition of the portion of the recurrent laryngeal nerve of the vagus that innervates the cricopharyngeus. Note that the cricopharyngeus is in a state of tonic (continuous) contraction, but this contraction is inhibited by the elevation of the larynx. Notably, failure of the larynx to elevate is a very significant problem, as we shall discuss. All these mechanisms permitting, the relaxed cricopharyngeus serves as the sphincter for the superior esophagus and is referred to as the upper esophageal sphincter (UES). During respiration (i.e., when a person is not swallowing), the UES is continually contracted until the swallow is initiated. This tonic contraction of the cricopharyngeus keeps gastric contents from escaping into the laryngopharynx (esophageal reflux). Relaxing this muscle gives the bolus a place to go.

esophageal reflux: esophageal regurgitation into the hypopharynx

nasal regurgitation: loss of food or liquid through the nose

pharyngeal transit time: the time required to move the bolus, measured from the beginning of pharyngeal swallow to the time the bolus enters the esophagus

Deficits of the Pharyngeal Stage

Sensory and motor deficit can be dangerous at this stage of swallowing. Slowed velar elevation may result in nasal regurgitation (loss of food or liquid through the nose), while reduced sensation at the fauces, posterior tongue, pharyngeal wall, or soft palate may result in elevated threshold for the trigger of the swallowing reflex. Reduced function of the pharyngeal constrictors may result in slowed pharyngeal transit time of the bolus, in which case the individual may prematurely reinitiate respiration. Weakened pharyngeal function may result in residue left in the valleculae. Failure of the hyoid and thyroid to elevate may result in the loss of airway protection, so that food will fall into the larynx and be aspirated on reinflation of the lungs.



Table 8-3. Muscles of the pharyngeal stage required to propel the bolus toward the esophagus, elevate the larynx, and close the airway.

			INNERVATION
	MUSCLE	FUNCTION	(CRANIAL NERVE)
	Tongue Muscles		
	Mylohyoid	Elevates hyoid and tongue	V
	Geniohyoid	Elevates hyoid and larynx;	
		depresses mandible	XII
	Digastricus	Elevates hyoid and larynx	V, VII
	Genioglossus	Retracts tongue	XII
	Styloglossus	Elevates posterior tongue	XII
	Palatoglossus	Narrows fauces;	
TEST AND A STATE OF THE STATE O		elevates posterior tongue	IX, X, XI
	Stylohyoid	Elevates hyoid and larynx	VII
	Hyoglossus	Elevates hyoid	XII
	Thyrohyoid	Elevates hyoid	XII
	Superior longitudinal	Elevates tongue	XII
	Inferior longitudinal	Depresses tongue	XII
	Transverse	Flattens tongue	XII
	Vertical	Narrows tongue	XII
	Soft Palate Muscles		
	Levator veli palatini	Elevates soft palate	X, XI
	Tensor veli palatini	Dilates Eustachian tube	V
	Musculus uvulae	Shortens soft palate	X, XI
	Pharyngeal Muscles		
	Palatopharyngeus	Constricts oropharynx	
	, alatophal , ligeus	to channel bolus	X, XI
	Salpingopharyngeus	Elevates pharynx	XI
	Stylopharyngeus	Raises larynx	IX
	Cricopharyngeus	Relaxes esophageal orifice	X, XI
	Middle constrictor	Narrows pharynx	X, XI
	Inferior constrictor	Narrows pharynx	X, XI
	Laryngeal Muscles		
	Lateral cricoarytenoid	Adducts vocal folds	X
	Transverse arytenoid	Adducts vocal folds	X
	Oblique arytenoid	Adducts vocal folds	X
	Aryepiglotticus	Retracts epiglottis;	^
		constricts aditus	X
	Thyroepiglotticus	Dilates airway following swallow	X

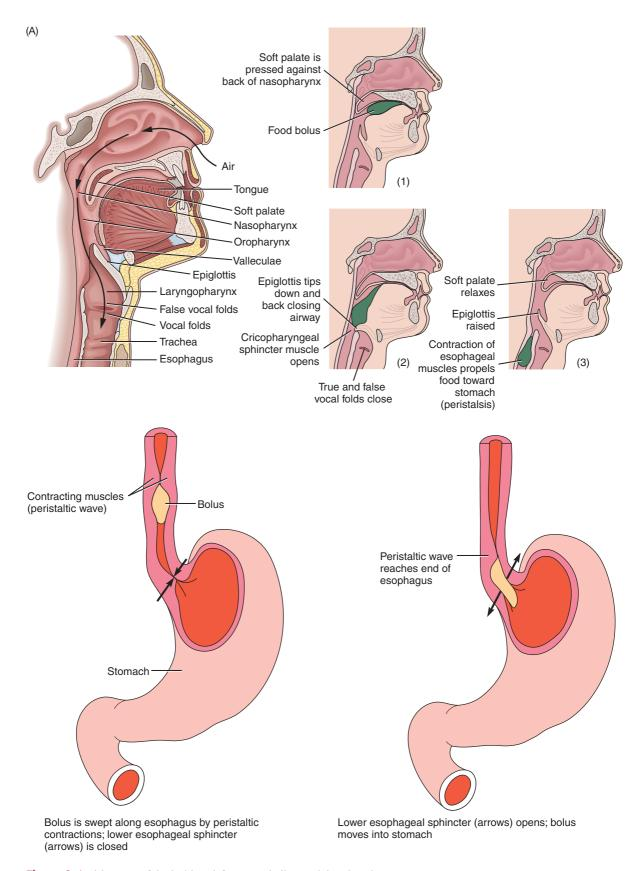

Figure 8-4. (A) Stages of deglutition. (After Campbell, 1990.) (continues)

416 Chapter 8

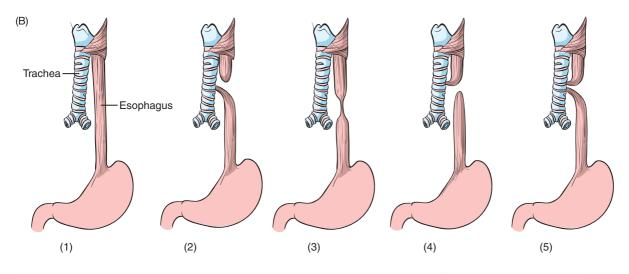

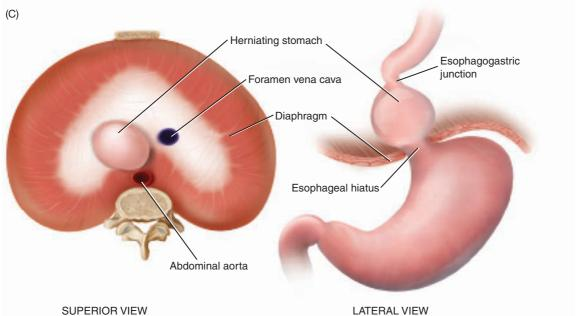

Figure 8-4 continued. (B) Developmental malformations of the esophagus. (B-1) Normal esophagus. (B-2) Esophagus anastomosing with trachea. (B-3) Esophageal stenosis. (B-4) Esophageal discontinuity with tracheal porting. (B-5) Esophageal fusing with trachea, resulting in esophageal porting. (Adapted from Newman and Randolph, 1990.) (C) Herniation of stomach through esophageal hiatus of diaphragm. *Left:* View from above the diaphragm, showing herniation of stomach. *Right:* Lateral view. Note the position of the lower esophageal sphincter (esophagastric junction). (After Healey and Seybold, 1969, and Payne and Ellis, 1984.)

Source: Delmar/Cengage Learning

Food is propelled down the pharynx toward the esophagus by means of sequential contractions of the superior, middle, and inferior pharyngeal constrictors. As food is forced into the oropharynx, the posterior faucial pillars move medially, effectively channeling the bolus downward.

When the bolus reaches the laryngopharynx, it passes over the epiglottis. The bolus is divided into two roughly equal masses, passing to either side of the larynx, through the pyriform sinuses, to recombine at the esophageal entrance.

Esophageal Stage

The **esophageal phase** is purely reflexive and is not within voluntary control. This stage begins when the bolus reaches the orifice of the esophagus. The bolus is transported through the esophagus to the lower esophageal sphincter (LES) by means of segmental and inferiorly directed **peristaltic** (wavelike) contraction and gravity, arriving at the stomach for the process of digestion after 10 to 20 seconds of transit time. When the bolus enters the UES for transit to the stomach, the cricopharyngeus will again contract, the larynx and soft palate will be depressed, and respiration will begin again. In the normal swallow, respiration is suspended for only about a second. Reinitiation of respiration increases pressure in the laryngopharynx, and food at the laryngeal entryway will typically be blown clear and propelled to the pharynx as most individuals exhale after swallowing.

peristaltic: wavelike

Pressures of Deglutition

You can think of the swallowing process as a series of manipulations of a bolus by muscles, but you can also think of swallowing in terms of manipulation of oral, pharyngeal, and esophageal pressures that in turn move the bolus. During the oral preparation stage, the oral and pharyngeal cavity pressures are equalized with atmospheric pressure, because of

Deficits of the Esophageal Stage

Although the disorders of the esophageal stage is not directly treated, a working knowledge of problems associated with this stage is certainly important to the speech-language pathologist. Gastroesophageal reflux disease (GERD) is significant and potentially life-threatening. You may have experienced "heartburn" at one time or another, but that burning feeling may have been the acids from your stomach (i.e., gastric region) being refluxed into your esophagus or pharynx. In some individuals the lower esophageal sphincter relaxes, allowing gastric juices to enter the esophagus. If the upper sphincter is likewise weakened or flaccid, these acids may "reflow" (reflux) into the pyriform sinus, assaulting the delicate pharyngeal tissue. If this occurs during the night while you are supine, the acid may flow into the airway, resulting in aspiration. (We know of one client with oral, pharyngeal, and esophageal dysphagia secondary to irradiation for cancer. Her pharyngeal dysphagia was being well controlled through treatment directed toward improving pharyngeal responses, and her esophageal reflux had been controlled surgically. The surgical procedure to prevent reflux failed and she was hospitalized with aspiration pneumonia.)

The stomach can herniate through the esophageal hiatus (see Figure 8-4C), a condition termed a hiatal hernia. When this occurs, the lower esophageal sphincter may malfunction, allowing reflux into the esophagus. More rarely, a congenital malformation of the esophagus, such as stenosis (see Figure 8-4B), may cause a severe, life-threatening loss of nutrition in a newborn. Rare maldevelopment of the esophagus may even result in the esophageal contents directly entering the trachea.



the open nasal airway. When entering the oral stage of the swallow, the soft palate tightly closes, separating the oropharynx and nasopharynx, and the tongue begins squeezing the bolus posteriorly. The positive pressure created by the movements of the tongue propels the bolus toward the oropharynx. The tongue makes contact with the posterior oropharynx, transferring the bolus into the pharynx with an additional pressure gradient. The pharyngeal walls compress the bolus, increasing the pressure to prompt it toward the esophagus. Elevation of the larynx creates a relatively lower pressure at the esophageal entryway, and relaxation of the cricopharyngeus further increases the superior-inferior pressure gradient. The laryngeal entryway is tightly clamped to avoid confounding the pressures of deglutition with those of respiration, so that the bolus is naturally drawn to the area of lower pressure, the esophageal entrance. The cricopharyngeus contracts most forcefully during inspiration, thereby prohibiting inflation of the esophagus.

In summary, there are four stages of mastication and deglutition:

- In the oral preparation stage, food is introduced into the oral cavity, moved onto the molars for chewing, and mixed with saliva to form a concise bolus between the tongue and the hard palate.
- In the oral stage, the bolus is moved back toward the oropharynx by the tongue.
- The **pharyngeal stage** begins when the bolus reaches the faucial pillars. The soft palate and larynx elevate, and the bolus is propelled through the pharynx to the upper esophageal sphincter, which has relaxed to receive the material. The epiglottis has dropped to partially cover the laryngeal opening, whereas the intrinsic musculature of the larynx has effected a tight seal to protect the airway. Food passes over the epiglottis and through the pyriform sinuses to the esophagus.
- The final, **esophageal stage** involves the peristaltic movement of the bolus through the esophagus.



NEUROPHYSIOLOGICAL UNDERPINNINGS OF MASTICATION AND DEGLUTITION

It is critically important for the experience of eating to be pleasant and behaviorally reinforcing. Natural drives related to hunger bring you to the process of acquiring nutrition, but the food must be palatable for it to be consumed in sufficient quantities to properly nourish you. Further, there must be an adequate neuroanatomical substrate that supports the stages of swallowing. Let us discuss these substrates in turn, and then see how they integrate into the acts of mastication and deglutition.

Sensation Associated with Mastication and Deglutition

Numerous perceptors of stimuli are critical for completion of the chewing, sucking, and swallowing (CSS) elements associated with

mastication and deglutition. (For a thorough review of sensory systems, see Møller, 2003, and Kandel, Schwartz, & Jessell, 2000.) Among these are the gustatory (taste), tactile (touch), temperature (thermal), and pressure senses. Each plays a critical role in successful completion of the CSS routines. We will go into considerable detail in our discussion of these senses, but some of the material may become clear to you only upon studying the underlying neuroanatomy (Chapters 11 and 12).

Gustation

Gustation (taste) is a complex and critical component of CSS. Taste drives the desire to continue eating, which fulfills the nutritional requirements of the body. Taste receptors (taste buds, or taste cells) consist of a class of sensors known as chemoreceptors, in that they respond when specific chemicals come in contact with them. Taste receptors are found interspersed in the epithelia of the tongue within papillae, or prominences (see Figure 8-5). An opening in the epithelium called the taste pore permits the isolation of a sample of the tasted substance, which is held in place by microvilli (small hair-like fibers projecting from the taste cell into the taste pore). There are five basic tastes: sweet, salty, sour, bitter, and umami. We are familiar with the taste buds (cells): chemoreceptors for gestation

chemoreceptors: neural receptors that respond to specific chemical compositions

papillae: prominences

taste pore: opening in the lingual epithelium that houses taste cells

microvilli: small, hairlike fibers projecting from the taste cell into the taste pore

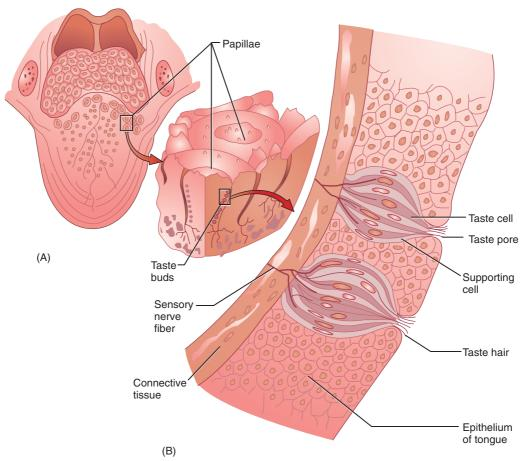

Figure 8-5. Taste sensor. (Adapted from Buck, 2000.)

Source: Delmar/Cengage Learning

first four terms, but you may have never run across umami, though you most certainly have tasted it. Umami is the taste of monosodium glutamate, which tastes "meaty," or protein-like. For over a century, we believed that taste receptors were restricted to zones of the tongue, with sweet tastes being sensed at the tip, salty at the sides in front, and sour at the sides in the back. Bitterness was thought to be sensed on the posterior tongue. The reality is that all the tastes can be sensed all over the tongue, although there is some truth to the localized preponderance of taste sensors. Burbank, Seikel, and Burke (2006) found that umami is perceived most readily on the tip of the tongue and is least likely to be perceived at the velum.

If you examine Figure 6-36, you can see that the tongue is richly invested with papillae of various forms. The filiform papillae are the dominant papillary formation of the tongue. They appear as small threads on the surface of the tongue, are pink or gray in color, and make the dorsum of the tongue look rough. They include not only taste sensors but also mechanoreceptors to provide a fine tactile sensory ability to the tongue, permitting fine discrimination of the bolus characteristics (discussed later). Fungiform papillae are

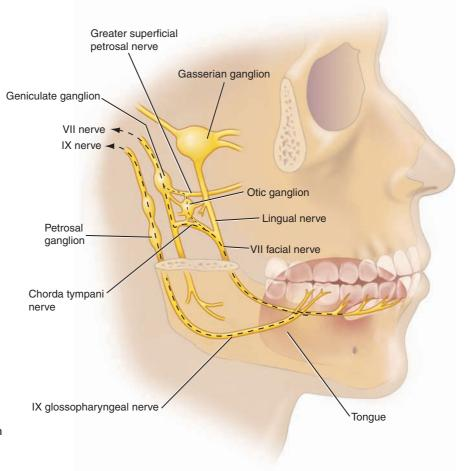

Figure 8-6. Innervation schematic for anterior and posterior tongue. (Adapted from Mountcastle, 1974.) Source: Delmar/Cengage Learning

bright red and are found interspersed with filiform papillae on the tip and sides of the tongue. Vallate papillae are the large V-shaped formation of circles seen in the posterior dorsum of the tongue. There are typically a dozen or so on a tongue, and each has a "moat" surrounding it. Foliate papillae are sparsely present on the lateral margins of the tongue.

Taste is mediated by means of three cranial nerves. The VII facial nerve mediates the sense of taste from the anterior twothirds of the tongue, specifically involving sweet, salty, and sour sensations (see Figure 8-6), whereas the IX glossopharyngeal nerve transmits primarily bitterness information from the posterior onethird of the tongue. Taste receptors of the palate are innervated by the VII facial nerve. Although not shown in Figure 8-6, taste receptors of the epiglottis and esophagus are innervated by the X vagus nerve.

Taste stimulus to the VII facial nerve is relayed through the geniculate ganglion to the solitary tract within the medulla, to terminate at the rostral and lateral aspects of the solitary tract nucleus in the gustatory region of the brainstem. Taste sensation from the IX glossopharyngeal nerve is mediated via the petrosal ganglion, and fibers also terminate in the solitary tract nucleus. Epiglottal and esophageal taste senses are transmitted via the X vagus nerve through the nodose ganglion, likewise to the solitary tract nucleus. This taste information is then relayed to the ventral posterior medial nucleus (VPMN) of the thalamus, which subsequently relays this information ipsilaterally to the anterior portion of the insula of the cerebral cortex. Figure 8-7 illustrates the taste pathways in humans.

Now examine Figure 8-8, which illustrates the relative contribution of each nerve to taste perception. First, notice the relative magnitude of tastes mediated by each of the nerves (VII, IX, and X) in relation to their locations and distribution. This information converges on the nucleus of the solitary tract (NST) and is then sent to the ventral posterior nucleus (VPN) of the thalamus. The sensation is subsequently transmitted to the primary sensory cortex (located in the postcentral gyrus of the cerebrum) and to the insular cortex of the frontal lobe (located in a fold of the cerebral cortex underlying the operculum), as well as the operculum overlying the insula. Taste and smell are probably integrated at the insula (Møller, 2003). Fibers from the insula project into the limbic system and the motor regions of the brainstem.

The NST also projects into the motor cortex, specifically the region serving the tongue (see Figure 11-16B). This is important. Our nutritional needs govern our selection of sweet and umami tastes, as these indicate the presence of carbohydrates (sweet) and protein (umami). Salt is also a necessary mineral, so we "crave" that taste as well. These tastes will elicit salivation, as well as ingestive responses, including tongue protrusion to receive the food, release of insulin, mastication, and deglutition. In contrast, bitter and sour tastes typify poisons, and they will often elicit protective responses that include

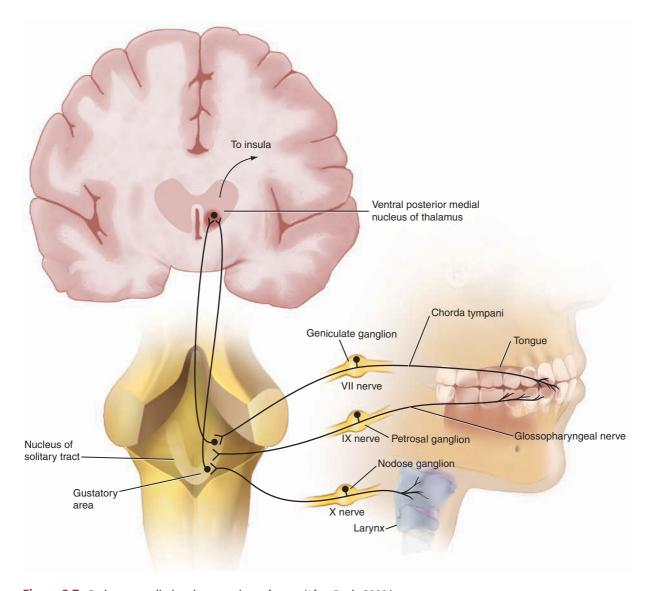

Figure 8-7. Pathways mediating the sensations of taste. (After Buck, 2000.)

Source: Delmar/Cengage Learning

gagging, coughing, apnea, and salivation (salivation in this case encapsulates the material and protects the oral cavity). Admittedly, we do eat sour and bitter foods, but notice next time you encounter a particularly bitter taste how you find it difficult to swallow, or at least become wary of it! This underscores a critically important point. Tastes can elicit motor responses that may or may not be under volitional (or even conscious) control. The gag response is a complex motor act involving elevation of the larynx and clamping of the vocal folds, elevation of the velum, and protrusion of the tongue. Coughing entails tightly closing the vocal folds, compressing the abdomen and thorax and forcefully blowing the vocal folds apart. Now recognize that each of these responses has components of the swallow embedded within it, and you can see that deglutition is made up of

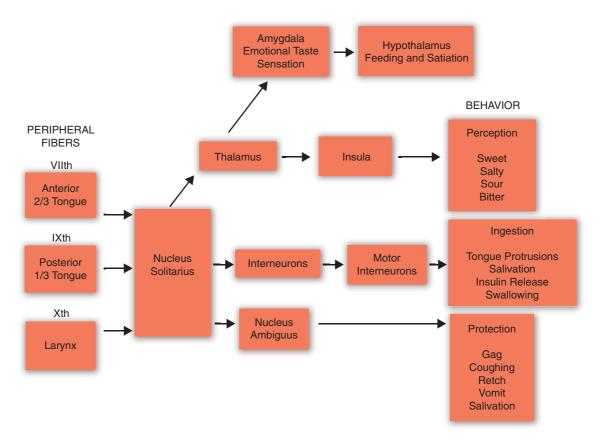

Figure 8-8. Schematic illustration of routing and response to taste within the nervous system. (Modified, after S. A. Simon & S. D. Roper [1993]. Mechanisms of taste transduction. Boca Raton, FL: CRC Press.) Source: Delmar/Cengage Learning

a complex set of motor responses dictated by stimuli in the oral and pharyngeal spaces.

Olfaction

Olfaction (the sense of smell) plays a vital role in appetite and taste. Molecules arising from food pass over olfactory chemoreceptors to increase the magnitude of the taste perception, a fact to which you can relate if you remember how "flat" your favorite food tasted when you had nasal congestion. In fact, if you tightly occlude your nares and blindly take a bite of apple and then a bite of onion, you will not be able to taste the difference!

Olfactory sensors arise from the olfactory bulb and have the distinction of a short life and continual replacement. They last only about 60 days before being replaced by new sensors. Olfactory sensors are found within the epithelial lining of the upper posterior nasal cavity (see Figure 8-9). There are small cilia protruding from the olfactory sensor, similar to the microvilli of the taste cell. These cilia are highly specialized, in that they transduce the molecular stimulant into the perception of smell that is transmitted to the olfactory bulb located within the cranial space. Recent research has revealed that although the basic structure of the odor receptors on the cilia is

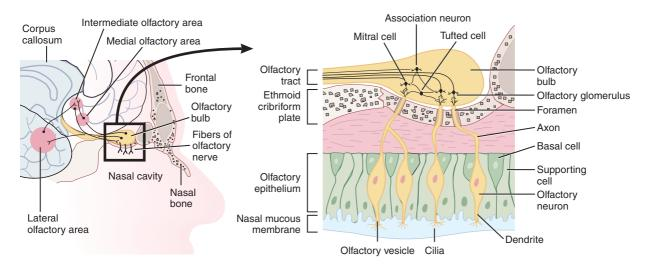

Figure 8-9. Detail of olfactory bulb.

Source: Delmar/Cengage Learning

similar for all olfactory sensors, the specific structure of the receptor varies slightly, so that more than 1,000 different odors are decoded by the olfactory system!

After an odorant stimulates a specific receptor, information that the receptor has been activated is transmitted to the olfactory bulb, which resides within the braincase. More than 1,000 axons of sensory cells converge on a single olfactory interneuron (termed a **glomerulus**) in the olfactory bulb. This information is transmitted by means of the olfactory tract to the olfactory region of the cortex, which includes the amygdala, the anterior olfactory nucleus, the piriform cortex, the olfactory tubercle, and a portion of the entorhinal cortex. Information from some of these brain centers is routed through the thalamus and subsequently relayed to the frontal lobe of the cerebral cortex, orbital region. Olfactory information from the amygdala is transmitted to the hypothalamus, whereas olfactory information from the entorhinal area terminates in the hippocampus within the temporal lobe. The functional implications are that olfaction arrives at the cerebral cortex through multiple pathways, including the thalamus and that the information serves as a stimulus to emotion and motivation (amygdala), physiological responses (hypothalamus), and memory encoding (hippocampus). The information reaching the orbitofrontal region of the cerebral cortex appears to be involved in olfactory discrimination (i.e., conscious, discriminative processing of smell). Again, recognize that motor responses are readily mediated by reception of olfactory stimulation. Salivation may result from pleasant food odors, whereas gagging or even vomiting can be triggered by unpleasant odors.



Tactile Sense

mechanoreceptors: neural receptors designed to sense mechanical forces The sense of touch is mediated by a number of **mechanoreceptors**, which are sensors that are sensitive to physical contact. Generally, sensors differ based on whether the epithelium contains hair or

is hairless (glabrous skin). Glabrous skin of the hands contains "fingerprints" that are, in reality, the overlay for dense collections of mechanoreceptors. Touch receptors are broadly distributed about the body and are differentiated based on the type of stimulus that causes them to respond (see Figure 8-10). Hairy skin receptors are less critical to our discussion of swallowing, as the epithelial linings of the oral and pharyngeal cavities are hairless.

Glabrous (hairless) skin contains Meissner's corpuscles and Merkel disk receptors. Meissner's corpuscles are physically coupled to the papilla in which they reside (similar to taste receptors) and respond to minute mechanical movement. Merkel disk receptors transmit the sense of pressure. Meissner's corpuscles adapt quickly to stimulation (i.e., they stop responding after a brief period of sustained stimulation), whereas Merkel disk receptors respond for longer periods of time to sustained stimulation. Both of these receptors are found within the superficial layer of the lingual epithelium. Both Meissner's corpuscles and Merkel disk receptors are found at the end of the papillary ridge. Deep cutaneous tissues contain Pacinian corpuscles and cells with the **Ruffini ending**. The Pacinian corpuscle is similar to the Meissner's corpuscle and responds to rapid deep pressure to the outer epithelium. glabrous: hairless

Meissner's corpuscles: superficial cutaneous mechanoreceptors for minute movement

Merkel disk receptors: superficial cutaneous mechanoreceptors for light pressure

Pacinian corpuscles: deep cutaneous mechanoreceptors for deep pressure

Ruffini endings: deep cutaneous mechanoreceptors for tissue stretch

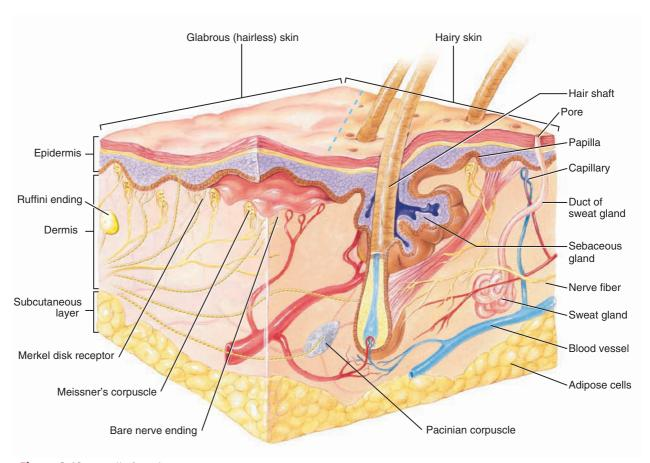

Figure 8-10. Detail of mechanoreceptors.

Source: Delmar/Cengage Learning

Ruffini endings sense stretch within the deep tissues and are critical to our perception of the shape of objects perceived by touch. It is important to note that Meissner's corpuscles and Merkel disk receptors have small receptor fields, which means that their effective sensory area is more limited than those of the deeply embedded Ruffini endings and Pacinian corpuscles, which have larger receptive fields. Deep pressure has the potential to stimulate a larger field and greater array of sensors than light pressure, an issue that is important in the treatment of dysphagia.

Vibration sense is a subclass of tactile sense. Vibration may be considered as either deep or superficial pressure, depending on the amplitude of the vibration. In both cases, vibration is sensed as individual deformation of tactile sensors. Pacinian corpuscles (deep pressure sensors) respond most efficiently to stimulation between 70 Hz and 500 Hz (best frequency is 280 Hz), whereas Meissner's corpuscles respond best to stimulation between 10 Hz and 100 Hz, with a shallow best frequency of 50 Hz. (**Best frequency** refers to the frequency of vibration at which a sensor responds most effectively.) Though both of these receptors are rapidly adapting sensors, Pacinian corpuscles (deep receptors) have a markedly lower threshold to vibration than Meissner's corpuscles (superficial receptors). Rapidly adapting sensors have lower thresholds of stimulation than slowly adapting receptors, meaning that Meissner's and Pacinian corpuscles will respond to lower levels of stimulation than Ruffini endings and Merkel disk receptors.

The classic test for spatial density of receptors is of two-point discrimination, wherein an individual is provided a pressure of calibrated force by means of two probes. The distance between the probes that can be perceived as two versus one stimulus is considered an index of the density of receptors for the structure. That is to say, if the two points are close enough together, they will both stimulate the same single receptor, giving the perception of a single contact point.

Thermal Receptors

Four classes of thermal stimulation are differentiated by human senses: warm, hot, cool, and cold. Thermal receptors are actually the same

Sensory Examination

The clinical or bedside evaluation tests both motor and sensory functions of swallowing. Logemann (1993) provides an excellent discussion of both sensory and motor examinations. In brief the sensory examination is designed to assess the tactile sense (92 point discrimination), thermal sense (cold, hot), and taste sense (sweet, sour, bitter, salty, and umami). As you examine these elements, you must remove visual cues to the stimulus and must remember to test multiple locations within the oral cavity. One way to test the gustatory element is to dip cotton-tipped applicators in water and then into the dry compound (salt, sugar or sugar-free sweetener, bitters, lemon, umami) and then touch a location in the oral cavity, asking what the person tastes.



as pain sensors, in that they are bare nerve endings. Although it is convenient to group pain and thermal sense, the reality is that thermal sensors are functionally different from pain sensors, with different nerve endings responding to these two broad classes of stimulation.

Thermal receptors differ from mechanoreceptors in a critical manner: Mechanoreceptors respond only when stimulated, whereas thermal receptors have a tonic, ongoing discharge. The individual receptors for each of the four classes of temperature have "best temperature" responses to which they respond. Cold sensors will increase their firing response as the temperature of stimulation drops, even as the cool-sensitive sensors drop back to their basal firing rate. Thermal receptors, apparently, are most effective at identifying thermal stimulation that differs markedly from the ambient temperature of the skin. Thus, a slow increase or decrease in stimulus temperature will be more difficult to detect than a rapid change in temperature. At high temperatures, heat sensors cease firing and pain sensors fire instead. Thermal sense requires longer duration of stimulation for the perception of sensation, but the sensation is retained for longer periods of time.

Pain Sense (Nociception)

Pain sense is included in this discussion because of its importance in the development of structural disorders of swallowing. As an example, structural defects such as oral or pharyngeal lesions (e.g., cold sores) can cause pain that can interfere with swallowing responses.

Nociceptors (pain sensors) respond directly to a noxious stimulus (e.g., chemical burn), to noxious molecules released by injured tissue (such as positive potassium ions, serotonin, and acetylcholine), to acidity caused by injury, or to direct contact with a traumatic source. Some nociceptors respond to mechanical trauma, whereas others respond to thermal stimulation. Most nociceptors respond to general destruction of tissue rather than to the specific quality of a stimulus, and the perception arising from the stimulation of these receptors (termed *polymodal nociceptors*) is a burning sensation.

Muscle Stretch and Tension Sense

Muscle stretch is sensed by muscle spindle fibers, which consist of nuclear chain fibers and nuclear bag fibers within muscle tissue itself. Stretch receptors are found predominantly in larger muscles, such as the nociceptors: pain sensors

Nociceptors

Nociceptors produce the perception of pain when they are traumatized, such as in burning. The direct trauma to a nerve ending relays this information to higher centers so that you can withdraw from the painful stimulus. If the nerve ending is destroyed entirely, there will be no perception of pain; this is one indication of the third-degree burn.



antigravity muscles of the legs, but are also found within oral musculature. The mandibular elevators (masseter, temporalis, and lateral and medial pterygoid muscles) are richly endowed with stretch receptors, as are the deep tongue fibers of the genioglossus and the palatoglossus muscles. Facial muscles are notably deficient in stretch receptors.

Muscle spindle fibers return a muscle to its original position following passive stretching. As an example, if you were to pull sharply down on your relaxed mandible, the mandible would quickly elevate thereafter, to the point that your teeth might make contact (depending on how relaxed you are and how low your threshold of stimulation is). This sensor system is designed to maintain a muscle at a preset length, so that the monitored muscle group contracts in response to passive stretching. The spindle function is normally inhibited during active contraction, although damage to the upper motor neuron can cause hyperactive stretch reflexes and spasticity (to be discussed in Chapters 11 and 12).

Muscle tension is sensed by Golgi tendon organs (GTOs), found within the tendons and fascia. These organs respond to the active contraction of muscles and serve to inhibit the muscle spindle fibers.

Muscle tone is regulated partially through the interaction of muscle spindles and GTOs. **Muscle tone** refers to the perception of resistance to the passive movement of stretching. A high tone of spasticity results from an inadequately inhibited response from muscle



Mouth Breathing

Chronic mouth breathing is more than an unpleasant habit; it is at the root of facial malformation and hearing loss. Mouth breathing is often, attributed to hypertrophy of the tonsilar ring, prohibiting adequate nasal respiration. In children with this condition, the adenoids are frequently enlarged, blocking the nasal choanae and also the orifice of the Eustachian tube. Inadequate ventilation of the middle ear cavity may result in otitis media (inflammation of the middle ear cavity). Chronic otitis media is often associated with fluid in the middle ear (serous otitis media), a condition resulting in conductive hearing impairment.

The hypertrophy also makes mouth breathing mandatory. During normal nasal respiration, the tongue maintains fairly constant contact with the upper alveolar ridge and hard palate, but with the mouth open constantly for respiration, the tongue will exert little pressure there. Without that pressure, the dental arch will narrow and the palate will bulge upward to an extreme vault as the facial bones develop. With narrow dental arches, the permanent teeth will not have adequate space, so they become crowded and prone to caries (decay of bone or tooth). The narrowed maxillae will cause the upper lip to pull up, exposing the upper front teeth. The nasal cavity will become narrow, increasing the probability of later nasal obstruction. The look of "adenoid facies" includes an open mouth, narrow mandible, and dental crowding. When coupled with persistent conductive hearing loss, mouth breathing presents a sizable (yet, generally preventable) deficit to the developing child.

spindle sensors, whereas low tone results from inadequate tonic stimulation, either from lower motor neuron disease or cerebellar lesion. Muscular rigidity arises from a basal ganglia lesion and occurs because of the co-contraction of agonists and antagonists. Reflexes may be normally elicited despite abnormally high muscle tone. High muscle tone resulting from muscle spindle disinhibition may result in a clasp-knife response to passive stretching. In this response, there is an initial resistance to a stretch that is released, apparently because of input from cutaneous sensors and nociceptors. Thus, it is possible that cutaneous, thermal, and pain sensors may be used to reduce or inhibit spastic responses in pathological conditions.

Mechanical deformation (touch and pressure), thermal sense, pain sense, and joint and tendon sense of the face and oral cavity are primarily mediated by the V trigeminal nerve, although the IX glossopharyngeal and X vagus also have pathways associated with these sensations (Møller, 2003).

Salivation Response

Related to taste, smell, and noxious stimulation is the salivation response. **Salivation** (the production and release of saliva into the oral cavity) is not a sensory system, but rather a motor response. It is an essential and often overlooked component of mastication and deglutition and deserves attention in this discussion of normal function. Salivation is an essential component of taste, mastication, and deglutition. When saliva mixes with tasteless starch, the combination produces sugars that taste sweet and thus make the food more desirable.

Salivation is the product of three major glands: the parotid, submandibular, and sublingual. In addition, mucus-secreting accessory salivary glands are present throughout the oral cavity, embedded salivation: production and release of saliva into the oral cavity

Disorders of Salivation

Disorders of salivation can occur for numerous reasons. If an individual has reduced salivary output, it is termed xerostomia, or "dry mouth." This can have numerous causes, but the most frequent cause is one of hundreds of medications, such as diuretics, antihypertensive medications, and of course antihistamines. It is also frequently caused by the irradiation of face and neck for cancer treatment, or by chemotherapy agents. Sjogren's disease is an autoimmune disorder wherein the salivary glands and tear ducts are disabled. Finally, peripheral and central nerve damage can result in the loss of salivary function.

If the submandibular and sublingual glands are affected, the person may have difficulty with bolus formation, as these two glands help to make the bolus cohesive. If the parotid gland is affected, the pharyngeal stage swallow may be affected, as the type of saliva secreted is much thinner, facilitating movement of the bolus through the pharynx.



within the mucosa. These glands are activated by the stimulation of taste receptors (the anterior two-thirds of the tongue), mediated by the VII facial nerve via the nucleus solitarius of the dorsal pons (sublingual and submandibular glands) and IX glossopharyngeal nerve (parotid gland). This nucleus projects into the inferior and superior salivatory nuclei of the pons, which excites the salivary glands to secrete saliva.

The submandibular gland is found behind the free margin of the mylohyoid muscle, between the mylohyoid muscle and the submandibular fossa of the inner mandible. It extends as far posteriorly as the second molar and extends forward as the submandibular duct (see Figure 8-11). The duct courses anteriorly and medially, opening into the oral cavity just lateral to the lingual frenulum.

The sublingual gland is above the mylohyoid muscle and medially placed. It is an elongated mass located in the floor of the mouth, with the right and left glands meeting in the front of the oral cavity. The visual manifestation of the gland is a ridge seen to follow the base of the tongue along the floor of the mouth, upon elevation of the tongue. The sublingual gland empties into the mouth through ducts within the sublingual fold. The parotid gland is located posterior to the mandibular ramus and superior to the sternocleidomastoid muscle, and secretions from it empty into the pharynx.

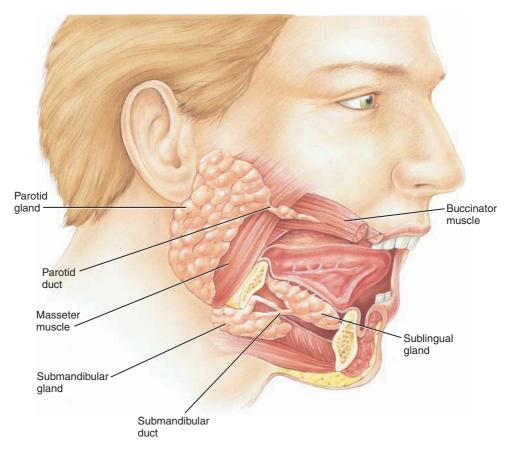

Figure 8-11. Salivary glands and ducts.

Each of these glands has distinctly different secretions. The sublingual gland produces mucus, a high-viscosity (thick), proteinrich secretion that helps in the formation of the bolus of food. Its ropey quality helps encapsulate food particles, permitting tongue action to prepare the food for propulsion to the pharynx.

The submandibular gland produces both serous and mucus secretions. Serous saliva has markedly lower viscosity (i.e., it is thinner in consistency) and serves as a lubricant to the bolus. The posteriorly placed parotid gland produces only serous saliva, which is instrumental in the active and rapid propulsion of the bolus into and through the pharynx.

Salivary flow is stimulated behaviorally by the sight, smell, and taste of food. The salivary glands produce as much as 1.2 liters of saliva per day, although the production is reduced to minute quantities during sleep.

In summary:

- **Gustation** (taste) is mediated by **chemoreceptors** that transmit information to the brain via the IX glossopharyngeal, X vagus, and VII facial nerves. Taste sensors are specialized for sweet, sour, salty, bitter, and umami sense.
- Taste sense determines whether a bolus is ingested or ejected from the oral cavity.
- **Olfaction** (the sense of smell) is mediated by chemoreceptors within the nasal mucosa.
- The sense of touch (tactile sense) is mediated by means of mechanoreceptors that respond to deep or shallow touch.
- Four classes of **thermal stimulation** are differentiated by human senses: warm, hot, cool, and cold.
- Pain sense (nociception) is a response to a noxious stimulus.
- Muscle **stretch** is sensed by muscle spindle fibers, and muscle tension is sensed by Golgi tendon organs (GTOs), found within tendons and fascia.
- Tactile sense, thermal sense, pain sense, and joint and tendon sense of the face and oral cavity are mediated by the V trigeminal, IX glossopharyngeal, and X vagus nerves.
- **Salivation** occurs because of the stimulation of salivary glands.
- The type of saliva varies between glands. The **sublingual gland** produces thick mucus secretions, the submandibular gland produces both thin **serous** and mucus secretions, and the parotid gland secretes only serous saliva.

REFLEXIVE CIRCUITS OF MASTICATION AND DEGLUTITION

The individual reflex circuits associated with mastication and deglutition are the building blocks for the normal processes associated with the intake of food and drink. Recognize that these reflexes are

mucus: thick, high-viscosity saliva

serous: thin, low-viscosity saliva



mediated at the level of the brainstem and do not require cortical involvement. This does not imply that there is no cortical activity associated with CSS, but rather that the cortex is not essential. We have included **expulsive reflexes** here as well (gag, retch) because of their close association with the systems of mastication and deglutition. Most of the reflexes that we will discuss are controlled by circuitry within the phylogenetically old reticular formation of the posterior brainstem (see Figure 8-12).

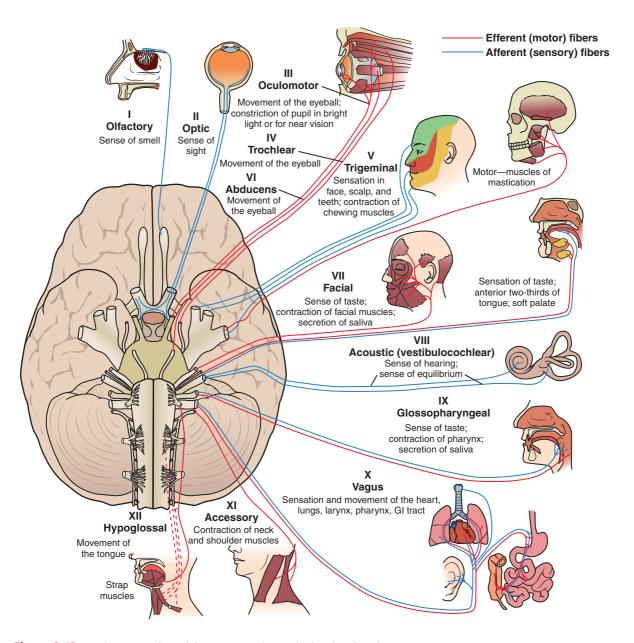

Figure 8-12. Brain stem and cranial nerves coursing to the head and neck.

Chewing Reflex

Chewing is a complex reflex that can be triggered by deep pressure on the roof of the mouth, as when you bite a cracker. It involves alternating left-side and right-side contraction of the muscles of mandibular elevation (masseter and medial pterygoid muscles), such that a rotatory motion of the mandible is produced. The alternating contraction of these mandibular elevators is interspersed with the depression of the mandible, which allows the lingual musculature to move the bolus onto and off the molars. The chewing center is located within the midbrain, near the III oculomotor and IV trochlear nerve nuclei. This center is also involved in the reflexive movements of the tongue for sucking and licking (Duus, 1998).

Rooting and Sucking Reflexes

The **rooting** and **sucking** reflexes—very functional for neonates and infants—rely on tactile stimulation of the perioral region. Lightly stroking the lips or cheek on one side will cause the infant's mouth to open and its head to turn toward the stimulus; this is termed the rooting reflex. Light contact within the inner margin of the lips will initiate a sucking response, which involves generating a labial seal (contraction of the upper and lower orbicularis oris), and alternatively protruding and retracting the tongue. Tactile stimulation of the perioral region is mediated by the V trigeminal nerve, and central mediation of sucking is within the midbrain reticular formation.

Uvular (Palatal) Reflex

Uvular elevation occurs in response to the excitation of IX glossopharyngeal general visceral afferent (GVA) component

Desensitizing the Gag Reflex

A hyperactive gag reflex can be quite problematic. Although the gag reflex for most of us is stimulated by contacting the posterior tongue, or lateral and posterior pharyngeal walls, some people experience a hyperactive gag reflex. In our clinic, we have seen children with gag reflexes that are so sensitive that simply touching the lips triggers a gag response. You may have experienced a little twinge when trying to brush your tongue when brushing your teeth, so you have a notion of how sensitive the gag can be. This points out how important it is to desensitize the gag reflex, as well, because children with hyperactive gag reflex do not enjoy brushing their teeth.

Desensitizing the gag reflex involves slowly and systematically stimulating the oral and perioral regions, so that you never actually trigger the response itself. It is a slow work that requires a lot of trust by the client, but the benefits are great for the client, the parents, and you, the clinician.

(see Appendix G) by irritation. It appears to be mediated in a manner similar to the gag reflex (see next section), involving the palatal muscles innervated by the X vagus.

Gag (Pharyngeal) Reflex

The **gag reflex** is elicited by tactile stimulation of the faucial pillars, posterior pharyngeal wall, or posterior tongue near the lingual tonsils. Tactile stimulation (light or deep touch) of this region is mediated by the IX glossopharyngeal nerve GVA component. Dendrites convey sensation through the petrosal (inferior) and superior ganglia of the IX glossopharyngeal to the solitary nucleus and solitary fasciculus of the medulla oblongata in the brainstem. Connection with the X vagus nerve via interneurons activates the muscles of general visceral efferent (GVE) lineage, including abdominal muscles and muscles of the velum and pharynx, causing the soft palate to elevate and the pharynx to elevate and constrict. Note that, as mentioned earlier, the gag reflex can be elicited by taste, specifically mediated by the IX glossopharyngeal nerve, special visceral afferent (SVA) component.

Retch and Vomit Reflex

Retching is an involuntary attempt at vomiting. **Vomiting** refers to the oral expulsion of gastrointestinal contents. The retching reflex is a complex response mediated by noxious smells (I olfactory), tastes (IX glossopharyngeal), gastrointestinal distress (X vagus), vestibular dysfunction (VIII vestibulocochlear), or even a distressing visual or mental stimulation. Stimulation by one or more of these sensory systems, apparently, activates a retching center located near the swallow center in the reticular formation of the medulla oblongata, near the motor nuclei associated with the complex of responses associated with vomiting. The vomit response includes multiple simultaneous or synchronous reflexes, including occlusion of the airway by vocal fold adduction, extreme contraction of abdominal muscles, relaxation of the upper and lower esophageal sphincters, elevation of the larynx and velum, depression of the epiglottis, elevation of the pharynx, and tongue protrusion.

Cough Reflex

The **cough** reflex is typically initiated by noxious stimulation of the pharynx, larynx, or bronchial passageway. The GVA component of the vagus nerve transmits information concerning this stimulation to the nucleus solitarius of the medulla. Interneurons activate the expiration center of the medullary reticular formation, which causes the abdominal muscles to contract. The nucleus ambiguus, the motor nucleus of the X vagus, causes laryngeal adduction before exhalation,

permitting sufficient subglottal pressure to be generated to dislodge the irritating substance from the airway.

Tongue Base Retraction and Elevation

Retraction of the tongue may be reflexively stimulated by pulling the tongue forward. This reflex is mediated by muscle spindle fibers within the genioglossus that are stretched when the tongue is pulled forward. Elevation of the posterior tongue may be stimulated by pushing down on the posterior tongue, thereby stretching the palatoglossus muscle, which also contains muscle spindles. Both of these reflexive responses are intrinsic, localized responses of the XII hypoglossal (for genioglossus), XI accessory, and X vagus (for the palatoglossus) nerves.

Pain Reflex

Although not technically a reflex associated with mastication or deglutition, the pain withdrawal reflex can have an effect on mastication and swallowing. You may remember the unpleasant sensation of having a lesion on your tongue or oral mucosa. When you masticate, you become very aware of the area and tend to avoid it if possible. This response represents a conscious version of the withdrawal response, a natural response to noxious stimuli. The classic withdrawal reflex involves rapid, total removal of a limb from a noxious stimulus, such as a hot stove. Oral and pharyngeal pain responses include the removal of noxious bolus (spicy or excessively hot food), either by expectoration or by swallowing.

Respiration Reflexes

Respiration occurs reflexively but can be voluntarily controlled to a degree. A sensor system near the carotid sinus (the **carotid body**) responds to the quantity of oxygen and carbon dioxide in the blood, as well as to blood acidity. When oxygen levels decline below a specific criterion level, or when carbon dioxide or acidity increases beyond a specific level, a signal mediated by the IX glossopharyngeal nerve via the nucleus solitarius is relayed to the respiratory center, which increases the respiration rate. There are individual inspiratory and expiratory centers: excitation of inspiration inhibits expiratory musculature, and vice versa. The two respiratory centers are located in the lower medulla (the inspiratory and expiratory controls are separate).

In summary:

- Chewing, sucking, and swallowing are the products of numerous individual reflex patterns executed in a synchronous sequence.
- The chewing reflex involves rotatory movement of the mandible, coordinated with movement of the bolus by the tongue.

- The **rooting reflex** involves orientation to light tactile stimulation of the cheek area, which causes the infant's head to turn toward the stimulus.
- The **sucking reflex** is elicited by soft contact with the inner margin of the lips, causing protrusion and retraction of the tongue, as well as closing of the lips.
- **Uvular elevation** occurs in response to the tactile stimulation of faucial pillars, lingual tonsils, or upper pharynx.
- The **gag reflex** is elicited by the tactile stimulation of faucial pillars, posterior faucial wall, or posterior tongue near the lingual tonsils. It results in the termination of respiration and elevation of the larvnx.
- The **retching** and **vomiting reflexes** are complex responses that are similar to the gag.
- The cough reflex involves laryngeal adduction, abdominal contraction to develop increased subglottal pressure, and forceful exhalation.
- The **pain withdrawal reflex** causes withdrawal from a noxious stimulus.
- **Respiration** occurs because of inadequate oxygenation of or excessive carbon dioxide in the blood or blood acidity.

REEXAMINATION OF THE PATTERNS FOR MASTICATION AND DEGLUTITION

As mentioned earlier, the patterns associated with mastication and deglutition are governed by unconscious, automatic sensorimotor systems (see Figure 8-13). Again, this does not mean that the processes will not reach consciousness or that they cannot be controlled voluntarily (i.e., cortically), but rather that they spring from basic protective and nutritive reflexes. Let us examine the processes of mastication and deglutition from a brainstem-control perspective.

Receipt of food by the tongue appears to have evolved from the basic tongue posture of the neonate. The infant sucking gesture involves three to four pistonlike pumps followed by a protrusive (immature) swallow. During the suck cycles, the liquid is pooled on the tongue in preparation for swallowing, a gesture not unlike the tongue-dishing that occurs as adults and infants receive food into the mouth. Food is moved from the tongue to the molars for chewing, processes that

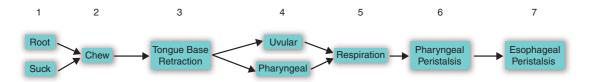

Figure 8-13. Schematic of sequential and simultaneous reflexes involved in mastication and deglutition.

are governed by the chewing response of the midbrain, and is mixed with saliva, production of which is triggered by taste primarily on the anterior two-thirds of the tongue. Tactile sensation within the oral cavity provides feedback concerning the consistency, size, and shape of the bolus. The bolus is retained within the oral cavity with the aid of the buccal musculature and orbicularis oris.

When the consistency of the bolus is sensed to be adequate, the mature swallow is initiated. This process begins with a retraction of the tongue base sufficient to cause the bolus to contact the fauces or soft palate. The palatal reflex is stimulated by the contact of a foreign object with the fauces or pharynx and causes the velum to elevate. The pharyngeal reflex is initiated by similar contact with the fauces, posterior tongue base, or valleculae by the bolus. In reality, the determination of whether these two reflexes result in ingestion or expulsion of the bolus depends on the nature of the stimulus (review Figure 8-7). Both noxious and benevolent stimuli result in the elevation of the larynx and opening of the cricopharyngeus, but only noxious stimuli elicit abdominal contraction related to vomiting or retching. When the bolus is propelled posteriorly, the orbicularis oris, buccinator, risorius, masseter, temporalis, medial pterygoid, and superior constrictor all contract, which in turn pulls the superior constrictor forward by virtue of its attachment. If the bolus is "palatable," the middle and inferior constrictors will assist in ingestion, whereas an unpalatable bolus would stimulate an opposite response.

It is critical to understand that this complex process, which we regard as an ordinary, everyday function, is comprised of motor elements that have their roots in basic reflexive responses. This knowledge will allow you, as a therapist, to approach the therapy of disordered swallow stages with a full view of the systems you are attempting to remediate.

CHAPTER SUMMARY

Mastication and deglutition can be viewed behaviorally or as a system of reflexive responses. The behavioral stages of mastication and deglutition include the oral preparatory, oral, pharyngeal, and esophageal stages. In the oral preparation stage, food is introduced into the oral cavity, moved onto the molars for chewing, and mixed with saliva to form a concise bolus between the tongue and the hard palate. In the oral stage, the bolus is moved back toward the oropharynx by the tongue. The pharyngeal stage begins when the bolus reaches the faucial pillars. The soft palate and larynx elevate, and the bolus is propelled through the pharynx to the upper esophageal sphincter, which has relaxed to receive the material. The epiglottis has dropped to partially cover the laryngeal opening, whereas the intrinsic musculature of the

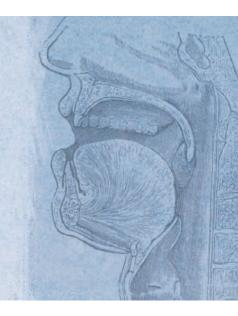

(continues)

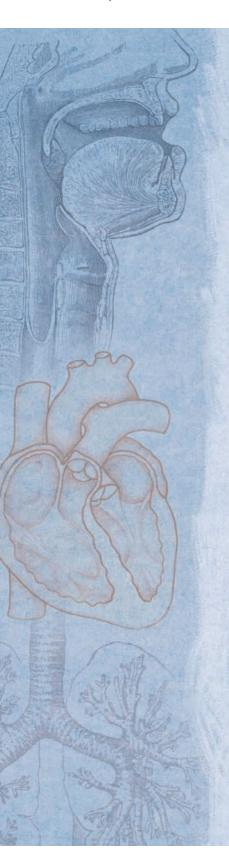

larynx has effected a tight seal to protect the airway. Food passes over the epiglottis and through the pyriform sinuses to the esophagus. The final, esophageal stage involves the peristaltic movement of the bolus through the esophagus.

Sensory elements of mastication and deglutition are critical for the elicitation of the muscular components of chewing and swallowing, as well as the maintenance of the various qualities of these processes. Gustation (taste) is mediated by chemoreceptors that transmit information to the brain via the IX glossopharyngeal and VII facial nerves. Taste sensors are specialized for sweet, sour, salty, bitter, and umami taste senses. Taste sense determines whether a bolus is ingested or removed from the oral cavity. Olfaction (the sense of smell) is mediated by chemoreceptors within the nasal mucosa. The tactile sense (sense of touch) is mediated by mechanoreceptors that respond to deep or shallow touch. Four classes of thermal stimulation are differentiated by human senses: warm, hot, cool, and cold. Pain sense (**nociception**) is a response to a noxious stimulus, and acts as a protective response against the inappropriate entry of foreign objects into the gastrointestinal system. Muscle stretch is sensed by **muscle spindle fibers**, and muscle tension is sensed by Golgi tendon organs, found within tendons and fascia. Tactile sense, thermal sense, pain sense, and joint and tendon sense of the face and oral cavity are mediated by the V trigeminal, IX glossopharyngeal, and X vagus nerves. **Salivation** occurs because of the stimulation of salivary glands. The type of saliva produced varies by gland: the **sublingual gland** produces thick mucus secretions, the **submandibular gland** produces both thin serous and mucus secretions, and the parotid gland secretes only serous saliva.

A neurophysiological view of CSS patterns reveals that chewing, sucking, and swallowing are the products of numerous individual reflex patterns executed in a synchronous sequence. The chewing reflex involves rotatory movement of the mandible, coordinated with the movement of bolus by the tongue. The **rooting reflex** is oriented to light tactile stimulation of the cheek area, which causes the infant's head to turn toward the stimulus. The **sucking reflex** is elicited by soft contact with the inner margin of the lips and causes protrusion and retraction of the tongue, as well as closing of the lips. The uvular elevation of the palatal reflex occurs in response to the tactile stimulation of the faucial pillars, lingual tonsils, or upper pharynx. The gag reflex is elicited by the tactile stimulation of the faucial pillars, posterior faucial wall, or posterior tongue near the lingual tonsils. It results in the termination of respiration and the elevation of the larynx. The **retching** and **vomiting reflexes** are complex responses similar to the gag. The cough reflex involves laryngeal adduction, abdominal contraction to develop increased subglottal pressure, and forceful exhalation. The pain withdrawal reflex causes withdrawal from a noxious stimulus. Respiration occurs because of inadequate oxygenation of or excessive carbon dioxide in the blood or blood acidity.



CHALLENGE

- View the animation on the Process of Swallowing to help you understand this important concept.
- Watch the clip on the Skin to learn more about tactile sense.
- Take the Quiz to confirm that you fully understand the concepts discussed.

1. _____ refers to the process of preparing food for swallowing.

ST	U	D	Y (QI	UE	S	Π	O	NS	

2.	refers to the process of swallowing.
3.	refers to a "ball" of food or drink.
4.	List five of the elements of the oral preparatory stage of mastication and deglutition. a
	b
	c
	d
	e
5	List three of the elements of the oral stage of deglutition.
٥.	a
	b
	C
6	List seven of the critical elements of the pharyngeal stage of deglutition.
0.	a
	b
	C
	d
	e
	f
	g
7.	The reflex involves orienting toward the direction of tactile
	stimulation to the cheek.
8.	refers to "mouth region."
	The reflex is elicited by soft contact with the lower lip and
	results in tongue protrusion and retraction.
10.	List three essential differences between the oral-pharyngeal anatomy and physiology of an infant and that of an adult.
	a
	b
	c

11.	T/F The infant must coordinate respiration and swallowing, as milk and air share the same passageway during deglutition.			
12.	The stage is the stage in which food is prepared for a swallow.			
13.	The stage is the stage of swallow involving the oral transit of the bolus to the pharynx.			
14.	The stage is the stage of swallow involving the transit of the bolus to the esophagus and includes numerous physiological protective responses.			
15.	The stage is the stage of swallow in which food is transported from the upper esophageal region to the stomach.			
16.	refers to wavelike action.			
17.	List three critical elements related to the pressures of deglutition. a b c			
18.	The acronym CSS refers to the words,			
	, and			
19.	refers to the sense of taste.			
20.	is the class of receptors that respond to chemical			
	stimulation.			
21.	Taste from the anterior two-thirds of the tongue is mediated by the cranial nerve (name and number).			
22.	Taste from the posterior one-third of the tongue is mediated by the cranial nerve (name and number).			
23.	Taste from the epiglottis and esophagus is mediated by the cranial nerve (name and number).			
24.	The taste of bitterness is predominantly transmitted by the cranial nerve (name and number).			
25.	The taste of sweetness is predominantly mediated by the cranial nerve (name and number).			
26.	The tastes of sourness and saltiness are predominantly mediated by the cranial nerve (name and number).			
27.	refers to the sense of smell.			
28.	corpuscles respond to minute mechanical movements in			
	the superficial epithelia.			
29.	receptors transmit the sense of pressure within the			
	superficial epithelia.			
30.	respond to rapid deep pressure.			
31.	Cells with endings sense stretch within the deep layers of			
	the epithelium.			

32.	List the four classes of thermal re	eceptors that mediate thermal events.		
	a			
	b			
	c			
	d			
	•	ensors share the same morphology.		
34.	refe	ers to the sense of pain.		
35.	Muscle stretch is sensed by	·		
36.	T/F Facial muscles have muscle s	spindles.		
37.	sen	se muscle tension.		
38.	refers to the production and release of saliva into the oral			
	cavity.	•		
39 .	The parotid glands release	(type of saliva) into the		
	posterior oral cavity and pharyn	х.		
40.	The sublingual glands release	(type of saliva) into the		
	anterior oral cavity.	(/1		
41.	The	reflex involves rotary motion of the muscles of		
	mastication.	,		
42.	The	reflex involves elevation of the soft palate.		
43.	The	reflex involves evacuation of the contents of the		
	stomach.			
44.	The	reflex involves contracting the muscles of adduction		
		n to expel foreign matter from the respiratory passageway.		
45	The	reflex involves retraction of the tongue		

STUDY QUESTION ANSWERS

- 1. MASTICATION refers to the process of preparing food for swallowing.
- **2. DEGLUTITION** refers to the process of swallowing.
- **3. BOLUS** refers to a "ball" of food or drink.
- **4.** List five of the elements of the oral preparatory stage of mastication and deglutition.
 - a. FOOD IS RECEIVED IN MOUTH
 - b. FOOD IS MOVED ONTO MOLARS BY TONGUE
 - c. FOOD IS MIXED WITH SALIVA
 - d. FOOD IS FORMED INTO BOLUS
 - e. FOOD IS REMOVED FROM BUCCAL CAVITY BY TONGUE ACTION
- **5.** List three of the elements of the oral stage of deglutition.
 - a. TONGUE TIP ELEVATES TO ALVEOLAR RIDGE
 - b. BOLUS IS PROPELLED POSTERIORLY BY SQUEEZING ACTION
 - c. BOLUS MAKES CONTACT WITH FAUCIAL PILLARS AND VELUM

- **6.** List seven of the critical elements of the pharyngeal stage of deglutition. Answer could include any of the following:
 - BOLUS ENTERS OROPHARYNX
 - VELUM ELEVATES
 - LARYNX ELEVATES
 - VOCAL FOLDS ADDUCT
 - EPIGLOTTIS INVERTS TO PROTECT AIRWAY
 - TONGUE CONTACTS POSTERIOR PHARYNGEAL WALL
 - UPPER ESOPHAGEAL SPHINCTER OPENS
 - PHARYNX CONTRACTS WITH PERISTALTIC ACTION
- 7. The ROOTING reflex involves orienting toward the direction of tactile stimulation to the cheek.
- 8. PERIORAL refers to "mouth region."
- The SUCKING reflex is elicited by soft contact with the lower lip, and results in tongue protrusion and retraction.
- 10. List three essential differences between the oral-pharyngeal anatomy and physiology of an infant and that of an adult.
 - a. LARYNX IS ELEVATED IN INFANT
 - b. TONGUE FILLS GREATER PROPORTION OF ORAL CAVITY
 - c. INFANT IS MANDATORY MOUTH BREATHER
- 11. F The infant must coordinate respiration and swallowing, as milk and air share the same passageway during deglutition.
- **12.** The **ORAL PREPARATORY** stage is the stage in which food is prepared for a swallow.
- **13.** The **ORAL** stage is the stage of swallow involving the oral transit of the bolus to the pharynx.
- **14.** The PHARYNGEAL stage is the stage of swallow involving the transit of the bolus to the esophagus, and includes numerous physiological protective responses.
- **15.** The **ESOPHAGEAL** stage is the stage of swallow in which food is transported from the upper esophageal region to the stomach.
- **16. PERISTALSIS** refers to wavelike action.
- 17. List three critical elements related to the pressures of deglutition.
 - a. VELUM ELEVATES
 - b. TONGUE AND LIPS FORM ORAL SEAL
 - c. CRICOPHARYNGEUS OPENS AS LARYNX ELEVATES
- **18.** The acronym **CSS** refers to the words **CHEW**, **SUCK**, and **SWALLOW**.
- **19. GUSTATION** refers to the sense of taste.
- **20. CHEMORECEPTOR** is the class of receptors that respond to chemical stimulation.
- **21.** Taste from the anterior two-thirds of the tongue is mediated by the **VII FACIAL** cranial nerve (name and number).
- **22.** Taste from the posterior one-third of the tongue is mediated by the **IX GLOSSOPHARYNGEAL** cranial nerve (name and number).
- 23. Taste from the epiglottis and esophagus is mediated by the X VAGUS cranial nerve (name and number).
- **24.** The taste of bitterness is predominantly transmitted by the **IX GLOSSOPHARYNGEAL** cranial nerve (name and number).
- 25. The taste of sweetness is predominantly mediated by the VII FACIAL cranial nerve (name and number).
- **26.** The tastes of sourness and saltiness are predominantly mediated by the VII FACIAL cranial nerve (name and number).
- **27. OLFACTION** refers to the sense of smell.
- 28. MEISSNER'S corpuscles respond to minute mechanical movements in the superficial epithelia.
- 29. MERKEL DISK receptors transmit the sense of pressure within the superficial epithelia.
- **30.** PACINIAN CORPUSCLES respond to rapid deep pressure.

- **31.** Cells with **RUFFINI** endings sense stretch within the deep layers of the epithelium.
- **32.** List the four classes of thermal receptors that mediate thermal events.
 - a. COOL
 - b. COLD
 - c. WARM
 - d. HOT
- **33.** T Thermal sensors and pain sensors share the same morphology.
- **34. NOCICEPTION** refers to the sense of pain.
- **35.** Muscle stretch is sensed by MUSCLE SPINDLES.
- **36.** F Facial muscles have muscle spindles.
- 37. GOLGI TENDON ORGANS sense muscle tension.
- **38. SALIVATION** refers to the production and release of saliva into the oral cavity.
- **39.** The parotid glands release **SEROUS** (type of saliva) into the posterior oral cavity and pharynx.
- **40.** The sublingual glands release MUCUS (type of saliva) into the anterior oral cavity.
- **41.** The **CHEWING** reflex involves rotary motion of the muscles of mastication.
- **42.** The UVULAR (PALATAL) reflex involves elevation of the soft palate.
- **43.** The **VOMIT** reflex involves evacuation of the contents of the stomach.
- 44. The COUGH reflex involves contracting the muscles of adduction and forcefully blowing them open to expel foreign matter from the respiratory passageway.
- **45.** The **TONGUE BASE RETRACTION** reflex involves retraction of the tongue.

REFERENCES

Arvedson, J. C., & Brodsky, L. (2001). Pediatric Swallowing and Feeding: Assessment and Management. Clifton Park, NY: Delmar Publishers.

Baehr, M., & Frotscher, M. (2005). Topical diagnosis in neurology. New York: Thieme.

Bateman, H. E., & Mason, R. M. (1984). Applied anatomy and physiology of the speech and hearing mechanism. Springfield, IL: Charles C. Thomas.

Beck, E. W., Monson, H., & Groer, M. (1982). Mosby's atlas of functional human anatomy. St. Louis, MO: C. V. Mosby.

Bhatnagar, S. C. (2007). Neuroscience for the study of communicative disorders (3rd ed.). Philadelphia, PA: Lippincott, Williams & Wilkins.

Bly, L. (1983). The components of normal movement during the first year of life and abnormal motor movement. Chicago: Neuro-Developmental Treatment Association.

Bly, L. (1994). Motor skills acquisition in the first year. Tucson, AZ: Therapy Skill Builders.

Bowman, J. P. (1971). The muscle spindle and neural control of the tongue. Springfield, IL: Charles C. Thomas.

Buck, L. B. (2000). Smell and taste: The chemical senses. In E. R. Kandel, J. H. Schwartz, & T. M. Jessell (Eds.), Principles of neural science (4th ed.). New York: McGraw-Hill.

Burbank, E., Seikel, J., & Burke, R. (2006). The perception of umami in non-pathological individuals. Poster presented at the Annual Convention of the American Speech-language Hearing Association.

Campbell, N. A. (1990). Biology. Redwood City, CA: Benjamin/Cummings.

Carpenter, M. B. (1991). Core text of neuroanatomy (4th ed.). Baltimore: Williams & Wilkins.

Chusid, J. G. (1985). Correlative neuroanatomy and functional neurology (17th ed.). Los Altos, CA: Lange Medical Publications.

Corbin-Lewis, K., Liss, J. M., & Sciortino, K. L. (2005). Clinical anatomy & physiology of the swallow mechanism. Clifton Park, NJ: Thomson Delmar Learning.

Cotman, C. W., & McGaugh, J. L. (1980). Behavioral neuroscience. New York: Academic Press.

Ganong, W. F. (2005). Review of medical physiology (22nd ed.). New York: McGraw-Hill/Appleton & Lange.

Gosling, J. A., Harris, P. F., Humpherson, J. R., Whitmore, I., & Willan, P. L. T. (1985). Atlas of human anatomy. Philadelphia: J. B. Lippincott.

- Gray, H., Bannister, L. H., Berry, M. M., & Williams, P. L. (1995). Gray's anatomy. London: Churchill Livingstone.
- Grobler, N. J. (1977). Textbook of clinical anatomy (Vol. 1). Amsterdam: Elsevier Scientific.
- Groher, M. E. (1997). Dysphagia (3rd ed.). St. Louis, MO: Butterworth-Heinemann.
- Healey, J. E., & Seybold, W. D. (1969). A synopsis of clinical anatomy. Philadelphia: W. B. Saunders.
- Kahane, J. C., & Folkins, J. F. (1984). Atlas of speech and hearing anatomy. Columbus, OH: Charles E. Merrill.
- Kandel, E. R., Schwartz, J. H., & Jessell, T. M. (2000). Principles of neural science (4th ed.). New York: McGraw-Hill.
- Kliegman, R. M., Behrman, R. E., Jenson, H. B., & Stanton, B. F. (2007). Nelson textbook of pediatrics. Philadelphia, PA: Saunders.
- Kuehn, D. P., Lemme, M. L., & Baumgartner, J. M. (1991). Neural bases of speech, hearing, and language. Boston: Little, Brown.
- Kuehn, D. P., Templeton, P. J., & Maynard, J. A. (1990). Muscle spindles in the velopharyngeal musculature of humans. Journal of Speech and Hearing Research, 33, 488-493.
- Landgren, S., & Olsson, K. A. (1981). Oral mechanoreceptors. In S. Grillner, B. Lindblom, J. Lubker, & A. Persson (Eds.), Speech motor control (pp. 129–139). Oxford: Pergamon Press.
- Langley, M. B., & Lombardino, L. J. (1991). Neurodevelopmental strategies for managing communication disorders in children with severe motor dysfunction. Austin, TX: Pro-Ed.
- Liss, J. M. (1990). Muscle spindles in the human levator veli palatini and palatoglossus muscles. Journal of Speech and Hearing Research, 33, 736-746.
- Logan, B. M., Hutchings, R. T., & Reynolds, P. (2003). McMinn's color atlas of head and neck anatomy (3rd ed.). Edinburgh, NY: Mosby.
- Logemann, J. (1998). Evaluation and treatment of swallowing disorders (2nd ed.). Austin, TX: Pro-Ed.
- Mackay, D. G. (1982). The problems of flexibility, fluency, and speed-accuracy trade-off in skilled behaviors. Psychological Review, 89, 483-506.
- Møller, A. R. (2003). Sensory systems: Anatomy and physiology. New York: Academic Press.
- Mountcastle, V. B. (1974). Medical physiology. St. Louis, MO: Mosby.
- Netter, F. (1976). Clinical symposia: Development of the upper respiratory system. Summit, NJ: CIBA Pharmaceutical Company.
- Netter, F. H. (1983). The CIBA collection of medical illustrations. Vol. 1. Nervous system. Part I. Anatomy and physiology. West Caldwell, NJ: CIBA Pharmaceutical Company.
- Netter, F. H. (1997). Atlas of human anatomy. Los Angeles: Icon Learning Systems.
- Newman, K. D., & Randolph, J. (1990). Surgical problems of the esophagus in infants and children. In D. C. Sabiston & F. C. Spencer (Eds.), Surgery of the chest (5th ed., pp. 815-839). Philadelphia: W. B. Saunders.
- Nolte, J. (2002). The human brain (5th ed.). St. Louis, MO: Mosby.
- Payne, W. S., & Ellis, F. H., Jr. (1984). Esophagus and ciaphragmatic hernias. In S. I. Schwartz, G. T. Shires, F. C. Spencer, & E. H. Storer (Eds.), Principles of surgery (4th ed., pp. 1063-1112). New York: McGraw-Hill.
- Perlman, A. L., Grayhack, J. P., & Booth, B. M. (1992). The relationship of vallecular residue to oral involvement, reduced hyoid elevation, and epiglottic function. Journal of Speech and Hearing Research, 35, 734-741.

- Perlman, A. L., Luschei, E. S., & Du Mond, C. E. (1989). Electrical activity from the superior pharyngeal constrictor during reflexive and nonreflexive tasks. Journal of Speech and Hearing Research, 32, 749-754.
- Perlman, A. L., & Schulze-Delrieu, K. (1997). Deglutition and its disorders. San Diego, CA: Singular Publishing Group.
- Rademaker, A. W., Pauloski, B. R., Logemann, J. A., & Shanahan, T. K. (1994). Oropharyngeal swallow efficiency as a representative measure of swallowing function. Journal of Speech and Hearing Research, 37, 314-325.
- Reid, J. A., King, P. L., & Kilpatrick, N. M. (2000). Desensitization of the gag reflex in an adult with cerebral palsy: a case report. Special Care in Dentistry, 20(2), 56-60.
- Rohen, J. W., Yokochi, C., & Lutjen-Drecoll, E. (2006). Color atlas of anatomy (6th ed.). Philadelphia: Williams & Wilkins.
- Rosenbek, J. C., Robbins, J., Fishback, B., & Levine, R. L. (1991). Effects of thermal application on dysphagia after stroke. Journal of Speech and Hearing Research, 34, 1257-1268.
- Rosse, C., Gaddum-Rosse, P., & Rosse, G. (1997). Hollinshead's textbook of anatomy. Philadelphia: Lippincott-Raven.
- Sonies, B. C. (1997). Dysphagia. A continuum of care. Gaithersburg, MD: Aspen.
- Weber, C. M., & Smith, A. (1987). Reflex responses in human jaw, lip, and tongue muscles elicited by mechanical stimulation. Journal of Speech and Hearing Research, 30, 70-79.
- Wickens, J., Hyland, B., & Anson, G. (1994). Cortical cell assemblies: A possible mechanism for motor programs. Journal of Motor Behavior, 26 (2), 66-82.
- Winans, S. S., Gilman, S., Manter, J. T., & Gatz, A. J. (2002). Manter and Gatz's essentials of clinical neuroanatomy and neurophysiology (10th ed.). Philadelphia: F. A. Davis.
- Wohlert, A. B., & Goffman, L. (1994). Human perioral muscle activation patterns. Journal of Speech and Hearing Research, 37, 1032-1040.
- Zemlin, W. R. (1998). Speech and hearing science: Anatomy and physiology (4th ed.). Needham Heights, MA: Allyn & Bacon.



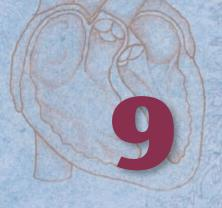

Anatomy of Hearing

t is a recurring theme that communication ability is superimposed on a physical system clearly designed for another function. The auditory system is the only system that has no other function besides communication. One might argue that our distant ancestors were more interested in the sounds that supported survival than those that arose from society, but nonetheless **audition** (the process associated with hearing) is an essential element of verbal communication.

The mechanisms of hearing are extraordinary in scope and complexity. In this chapter we will discuss the structures of hearing. Chapter 10 will be devoted to the reasons these structures exist: the physiology of hearing.

THE STRUCTURES OF HEARING

The physical structures of the ear are deceptively simple, especially in light of their exquisite function. The ear is an energy **transducer**, which means that it converts acoustic energy into electrochemical energy. The details of these structures will set the stage for the discussion of the transduction process in Chapter 10.

We will talk about the ear in terms of the basic elements involved: the outer ear, the middle ear, the inner ear, and, in Chapter 10, the auditory pathways (see Figure 9-1).



transducer: L., trans, across + ducer, to lead

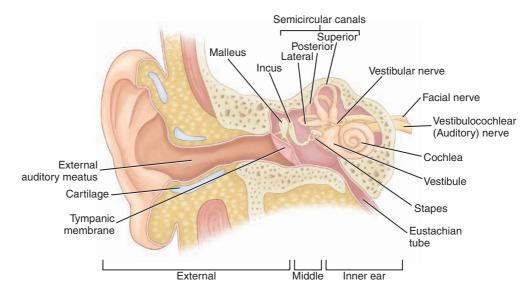

Figure 9-1. Schematic of frontal section revealing outer, middle, and inner ear structures. Source: Delmar/Cengage Learning

OUTER EAR

The outer ear is composed of two basic components with which you are quite familiar (Table 9-1). The **pinna** (or auricle) is the prominence we colloquially refer to as the ear, although it serves primarily as a collector of sound to be processed at deeper levels (e.g., the middle ear and the cochlea). The structure of the pinna is provided by a cartilagenous framework.

The pinna has several important functions, including aiding the localization of sound in space and "capturing" sound energy. Landmarks of the pinna are important for a number of reasons, not the least of which is their diagnostic significance (see Figure 9-2). The **helix** forms the curled margin of the pinna, marking its most distal borders. The superior-posterior bulge on the helix is known as the auricular tubercle (or **Darwin's tubercle**). Immediately anterior to the helix is the **antihelix**, a similar fold of tissue marking the entrance to the concha. Between the helix and antihelix is the **scaphoid fossa**. The antihelix bifurcates superiorly, producing the **crura anthelicis**, and the space between them forms the triangular fossa (fossa triangularis). The cymba conchae is the anterior extension of the helix marking the anterior entrance to the concha, and the **cavum conchae** is the deep portion of the concha. The **concha** (or **concha auriculae**) is the entrance to the ear canal, known as the **external auditory meatus** (abbreviated [EAM]; alternately **meatus** acousticus externus). A flap of epithelium-covered cartilage known as the **tragus** looks as if it could cover the entrance to the meatus (and probably did in an earlier version of the auditory mechanism). Superior to the tragus is the **tuberculum supratragicum**. Posterior and inferior to the tragus is the antitragus (the region between tragus and antitragus is termed the intertragic incisure or incisura intertragica), and below the antitragus is the **lobule** or **lobe**.

pinna: L., feather

helix: Gr., coil

concha: Gr., konche, shell

tragus: Gr., tragos, goat

Table 9-1. Landmarks of the outer ear. Auricle (Pinna) Helix Auricular tubercle (Darwin's tubercle) Antihelix Crura Crura anthelicis Triangular fossa Scaphoid fossa Concha Cymba conchae Cavum conchae **Tragus** Intertragic incisure Antitragus Lobule **External Auditory Meatus** Cartilagenous meatus Osseous meatus Isthmus Tympanic membrane

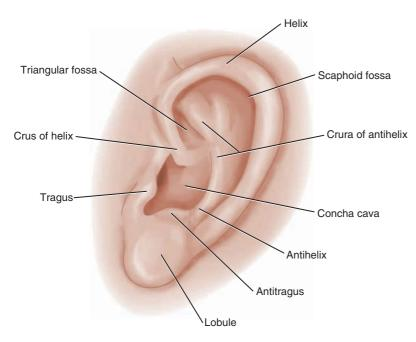

Figure 9-2. Landmarks of the auricle or pinna.

Source: Delmar/Cengage Learning

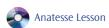

isthmus: Gr., isthmos, passageway

speculum: L., mirror

If you palpate these structures on yourself, you will realize that the lobule is one of the few structures devoid of cartilage. The **auricular cartilage** is a unitary structure closely following the landmarks we have just described and is covered with a layer of epithelial tissue invested with fine hairs that are useful for keeping insects and dirt out of the ear canal.

The **external auditory meatus** is approximately 7 mm in diameter and 2.5 cm long when measured from the depth of the concha, but you would add another 1.5 cm to its length if you chose to measure it from the tragus. This is, in reality, not a trivial matter: The EAM and conchae as resonating cavities, both contribute to hearing, and determination of the resonant frequency depends, in large part, on the length of the cavity, as we shall see in Chapter 10.

The lateral third of the canal is comprised of cartilage and is about 8 mm long; the medial two-thirds is the bony meatus of the temporal bone. The EAM is S-shaped: If you were a fly walking toward the ear drum (tympanic membrane, [TM]), you would start out hiking generally medially, forward, and up. At the juncture of the osseous and cartilaginous EAM, you would take a turn down as you made your approach. During your hike you would see two constrictions: The first marks the end of the cartilaginous portion and the beginning of the osseous EAM. The second constriction, termed the **isthmus**, is about 0.5 cm from the TM itself. At the end of your hike, you would run into the TM, a thin trilaminar sheet of tissue that sits at an oblique angle in the EAM. The epithelial cover of the pinna continues into the EAM and serves as the outer layer of the tympanic membrane, to be discussed.

Because the adult ear canal takes a turn downward, you cannot see the medial end of the canal without some effort. If you were to look into the ear canal (you will have to manipulate the pinna and use a **speculum**, a device used to view cavities of the body), you would see that the outer third of the EAM is lined with hairs, and has **cerumen**, or "ear wax." These are both quite functional additions to the canal, as they trap insects and dirt, protecting the medial-most point of the outer ear, the TM.

The TM marks the boundary between the outer and middle ear. It completely separates the two spaces, being an extremely thin threelayered sheet of tissue. The epithelial lining of the EAM continues as the external layer of the TM, while the lining of the middle ear provides the inner layer. Sandwiched between these two delicate epithelial linings is a layer of fibrous tissue that provides structure for the TM. This intermediate layer really consists of two layers of fibers. The radial and circular fibroelastic connective tissues provide optimal strength and tension to this intermediate layer.

The TM is approximately 55 mm² in area and has a number of important landmarks (see Figure 9-3). If you take the time to view one of your friend's TM (carefully), you will see the **umbo**, which is the most distal point of attachment of the inner TM to one of the bones of the middle ear, the malleus. The TM is particularly taut at this point,

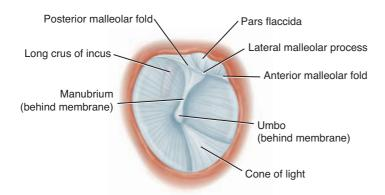

Figure 9-3. Left ear tympanic membrane, as viewed from the external auditory meatus.

Source: Delmar/Cengage Learning

and the location inferior and anterior to this is referred to as the cone of light because it reflects the light of the audiologist's otoscope. You may be able to see the handle (or manubrium) of the malleus behind the TM, appearing as a streak on the membrane; if you are looking at the left TM, the handle of the malleus will look like the hand of a clock pointing to the 1.

Otitis Externa and Cerumen

The epithelial lining of the auricle and EAM is tightly bound to the cartilage and bone of these structures, and this binding accounts for the pain involved in any swelling of the tissue. Otitis externa refers to inflammation of the skin of the external ear. When tissue is inflamed, it responds with edema (swelling). If the epithelium is tightly bound to its underlying structure, as it is in the EAM and pinna, the swelling increases the tension on the epithelium, making it quite painful.

Otitis externa may result from bacterial infection following trauma or abrasion. Failure to clean probe tips and specula could result in the transmission of the infection between clients. Otitis externa may also result from viral infection, including infection with herpes zoster virus. This painful infection may lead to facial paralysis or hearing loss if the facial or vestibulocochlear nerves are involved.

The EAM is invested with cilia and ceruminous glands, largely restricted to the cartilaginous portion of the canal. **Cerumen** (ear wax) is secreted by the glands into the ear canal, trapping insects and dirt that would otherwise threaten the TM. Individuals with overly active ceruminous glands may find that the EAM becomes occluded, and removal of the cerumen may be required. Attempts to remove the cerumen by the individual using cotton swabs often results in cerumen and dirt being packed against the inferior boundary of the TM, as the oblique angle forms a perfect "pocket" to catch the matter.

The interested student and budding audiologist would be well-advised to read the descriptions of these and other conditions provided by Martin and Clark (1995, 2006).





Malformations of the Pinna and EAM

If the pinna is subjected to trauma, as in that inflicted during the sport of boxing, the result can be permanent deformation of its structure. Trauma can cause hemorrhaging between the epithelium and cartilage, and, if left untreated, the resulting swelling may cause a permanent distortion.

Several congenital conditions may be manifest in the EAM and pinna. Atresia, or congenital absence of the EAM, may signal absence of middle ear structures as well. Stenosis or narrowing of the ear canal will reduce its ability to transmit sound to the middle ear structures. Aplasia of the pinna occurs when it fails to develop or does not develop completely. If the pinna is abnormally small, it is termed **microtia**. If something interferes with development, the pinnae may remain set low on the sides of the face.

A number of genetic syndromes manifest in auricle anomalies. Children affected by branchio-oto-renal syndrome will often have cupped ears or microtia, in conjunction with stapes disconnection and conductive or sensorineural hearing loss. A high proportion of individuals with Down syndrome (Trisomy 21) will show microtia, often have small earlobes and helix malformation, and occasionally show stenosis of the ear canal.

The TM is slightly concave when viewed from the EAM, and the umbo is the most depressed portion of this concavity. Although most of the TM is invested with fibrous tissue, the pars flaccida is not, and this "flaccid part" may be seen in the superior quadrant of the TM. On either side of the pars flaccida is a recess, consisting of the **anterior** and **posterior malleolar folds**. These folds and the region at the cone of light are the result of the malleus pushing distally on the membrane, much as if you were to stretch an unfilled balloon and push it from behind. This tight binding between membrane and malleus permits ready transmission of acoustic energy from the TM to the ossicular chain. If the TM is particularly transparent, you may also be able to see the long process of the incus parallel to the lateral process of the malleus. In addition, the chorda tympani may sometimes be seen through the superior tympanic membrane.

In summary, the outer ear is composed of the pinna, the structure that serves primarily as a sound collector, and the **external auditory** meatus or ear canal.

- Landmarks of the pinna include the margin of the auricle, called the **helix**, and the **auricular tubercle** on the helix.
- The **cymba conchae** is the anterior extension of the helix and is the anterior entrance of the concha.
- The EAM has both osseous and cartilaginous parts.
- The distal, cartilaginous portion makes up one-third of the ear canal; the other two-thirds are housed in bone.
- At the terminus of the EAM is the TM, the structure separating the outer and middle ear.

Structure of the Tympanic Membrane

The tympanic membrane is a roughly oval structure, approximately 10 mm in diameter in the superior-inferior dimension. The anterior-posterior dimension is slightly smaller (about 9 mm in diameter), and the entire membrane is placed within the canal at a 55° angle with the floor. The circumference of the membrane is a fibrocartilaginous ring that fits into the tympanic sulcus, a groove in the temporal bone. The sulcus is incomplete in the superior aspect, accommodating the anterior and posterior malleolar folds.

The TM is made up of three layers of tissue: the outer, intermediate, and inner layers. The **outer** (**cuticular**) **layer** is a continuation of the epithelial lining of the EAM and pinna. The intermediate (fibrous) layer is made up of two parts: The superficial layer is composed of fibers that radiate out from the handle of the malleus to the periphery. The deep layer is made up of circular fibers that are found mostly in the periphery of the membrane. The inner (mucous) layer is continuous with the mucosa of the middle ear.



MIDDLE EAR

The middle ear is a small but extremely important space occupied by three of the smallest bones of the body. First, let us examine these bones and their attachments, and then discuss the landmarks of the cavity itself (Table 9-2).

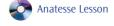

Ossicles

The bones of the ear, known as the **ossicles**, include the malleus, incus, and stapes (see Figures 9-4 through 9-6). This ossicular chain of three articulated bones provides the means for transmission of acoustic energy impinging on the TM to the inner ear. The malleus is the largest of the ossicles, providing the point of attachment with the TM.

As you can see in Figure 9-5, the **handle** or **manubrium** of the malleus is a long process, separated from the **head** by a thin neck. The **anterior** and **lateral processes** provide points of attachment for ligaments, to be discussed. The manubrium attaches to the TM along its length, terminating with the lateral process. This attachment of the lateral process with the TM forms the anterior and posterior malleolar folds and the pars flaccida.

Examination of the malleus will reveal that the bulk of the bone is in the **head** (or **caput**)—not coincidentally the point of articulation with the incus. The head of the malleus protrudes into the epitympanic recess of the middle ear, to be discussed. Although the malleus is the largest of the ossicles, it is only 9 mm long and it weighs a mere 25 mg.

The incus (fancied to be shaped like an anvil) provides the intermediate communicating link of the ossicular chain. The **body** malleus: L., hammer

manubrium: L., handle

incus: L., anvil

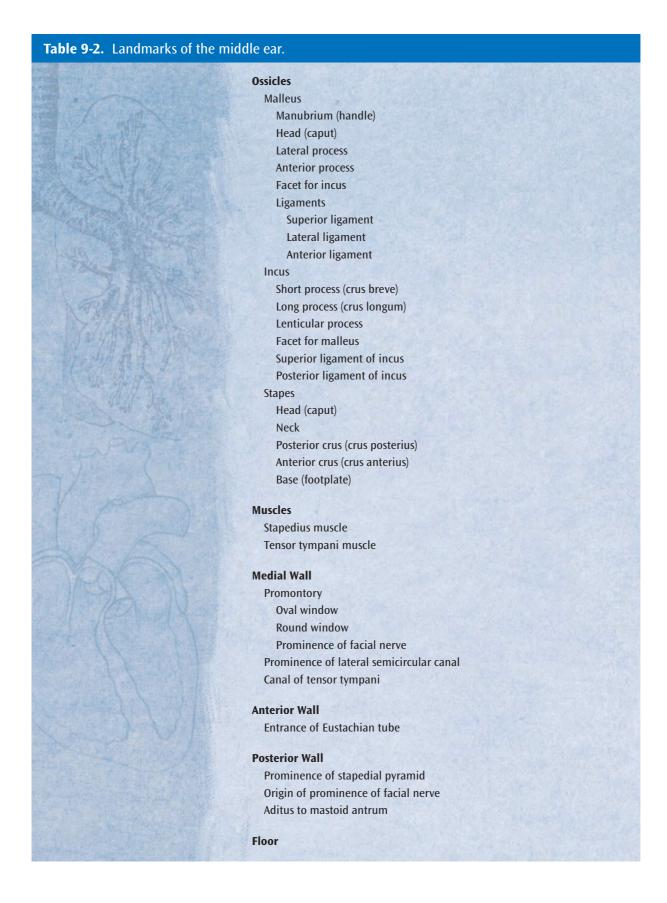

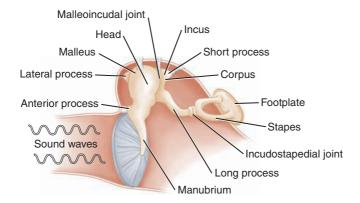

Figure 9-4. Articulated ossicular chain of the right ear in medial view. Clark/Ohlemiller. (2008). Anatomy and Physiology of Hearing for Audiologists. Clifton Park, NY: Thomson Delmar Learning.

Source: Delmar/Cengage Learning

of the incus articulates with the head of the malleus by means of the malleolar facet in such a way that the long process of the incus is nearly parallel with the manubrium of the malleus; the body is nearly entirely within the epitympanic recess. The short process projects posteriorly, while the end of the long process bends medially, forming the lenticular process with which the stapes will articulate. Needless to say, this is not an accidental arrangement of nature, but we will reserve discussion of the benefits of this configuration for Chapter 10.

The incus weighs approximately 30 mg, and its longest process is approximately 7 mm. The malleus and incus articulate by means of a saddle joint, although it appears that the movement at the joint is quite limited. Rather, the malleus and incus appear to move as a unit upon movement of the TM.

The **stapes**, or "stirrup," is the third bone of this chain. The **head** (**caput**) of the stapes articulates with the lenticular process of the incus, and the neck of the stapes bifurcates to become the crura. The arch formed by the **anterior** and **posterior crura** converges on

lenticular: L., lenticularis, lens-like

stapes: L., stirrup

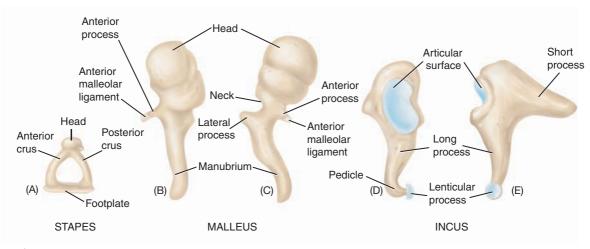

Figure 9-5. Ossicles of the middle ear and their landmarks. (A) Stapes landmarks. (B) Posteromedial view of malleus. (C) Anteromedial view of malleus. (D) Anteromedial view of incus.

Source: Delmar/Cengage Learning



Otitis Media with Effusion

Serous (secretory) otitis media refers to any condition in which fluid accumulates in the middle ear cavity. The typical sequence is as follows: The Eustachian tube stops functioning properly, allowing the middle ear space to become anaerobic as tissue within the space absorbs the available oxygen. Parallel to this, the poorly functioning Eustachian tube may not allow equalization of pressure between the middle ear space and the environment. In either condition, a relatively negative pressure may build in the middle ear space, pulling serous fluid from the blood of the middle ear tissues (termed transudation). The negative air pressure may also stimulate secretion of mucus from the middle ear tissue. This state, termed middle ear effusion, creates a barrier to sound transmission, in that the movement of the tympanic membrane is greatly inhibited.

the **footplate** or **base** of the stapes. The footplate of the stapes rests in the oval window of the temporal bone, held in place by the **annular ligament**. This is the smallest of the ossicles, weighing approximately 4 mg, with the area of the stapes being only about 3.5 mm². The articulation of the incus and the stapes (the **incudostapedial joint**) is of the ball-and-socket type.

The ossicular chain is held in place by a series of strategically placed ligaments that suspend the ossicles from the walls of the middle ear cavity. The **superior ligament of the malleus** holds the head of the malleus within the epitympanic recess. An anterior ligament of the malleus binds the neck of the malleus to the anterior wall of the middle ear, and the lateral ligament of the malleus attaches the head of the malleus to the lateral wall. The **posterior ligament of the incus** suspends the incus by means of its short process, while a poorly formed **superior ligament of the incus** may be seen to bind the incus to the epitympanic recess.

Tympanic Muscles

- Stapedius
- Tensor tympani

Two important muscles of the middle ear are attached to the ossicles. These are the smallest muscles of the human body, appropriately so considering their attachment to the smallest bones (see Figure 9-5).

Stapedius

The **stapedius muscle**, approximately 6 mm long and 5 mm² in crosssectional area, is embedded in the bone of the posterior wall of the middle ear, with only its tendon emerging from the pyramidal eminence in the middle ear space. The muscle inserts into the posterior neck of the stapes, so that when it contracts, the stapes is rotated posteriorly. Muscle spindles have been found in the stapedius muscle. Innervation of the stapedius is by means of the stapedial branch of the VII facial nerve.

Tensor Tympani

The **tensor tympani** is approximately 25 mm in length and nearly 6 mm² in cross-sectional area, arising from the anterior wall of the middle ear space, superior to the orifice of the Eustachian tube. As with the stapedius, only the tendon of the tensor tympani is found in the middle ear space; the muscle itself is housed in bone. The muscle originates from the cartilaginous part of the Eustachian tube, as well as from the greater wing of the sphenoid, coursing through the canal for the tensor tympani in the anterior wall of the middle ear. The tendon for the tensor tympani emerges from the canal, courses around a bony outcropping called the trochleariform process (alternately **cochleariform process**), and inserts into the upper manubrium malli. Contraction of this muscle pulls the malleus anteromedially, thereby reducing the range of movement of the TM by placing indirect tension on it. Indeed, both the tensor tympani and the stapedius muscles stiffen the middle ear transmission system, thereby reducing transmission of acoustical information in the lower frequencies. That is, contraction of these muscles reduces the strength of the signal reaching the cochlea, potentially protecting it from damage due to high signal intensity.

Muscle: **Stapedius**

Origin: Posterior wall of middle ear space of temporal bone

Course: Anteriorly

Insertion: Posterior crus of stapes

Innervation: VII facial nerve

Function: Rotates footplate of stapes posteriorly, thereby stiffening

ossicular chain

Muscle: Tensor tympani

Origin: Cartilaginous portion of Eustachian tube and greater

wing of sphenoid

Course: Posteriorly through canal for tensor tympani and around

trochleariform process

Insertion: Manubrium malli

Innervation: V trigeminal nerve via the otic ganglion

Function: Pulls malleus anteromedially and stiffens ossicular chain



Acoustic Reflex

The acoustic reflex (also known as the stapedial reflex) is a staple of the audiologist's diagnostic toolkit. The stapedius muscle applies a force on the footplate of the stapes that reduces the amplitude of excursion of the footplate, thereby reducing the sound pressure level reaching the cochlea. It is thought that this is a basic protective mechanism for the cochlea, as it is triggered by loud sounds, typically greater than 85 dB SPL. The acoustic reflex may also include response by the tensor tympani muscle.

The neural circuit for the acoustic reflex is such that stimulation of either ear results in response by both ears, although attenuation of the signal by the ipsilateral ear is stronger than the attenuation in the contralateral ear. As outlined by Møller (2006), a stimulus entering the right ear is transduced by the right cochlea, right ventral cochlear nucleus, and right medial superior olive, consecutively. The right medial superior olive communicates with both the right- and left-side nuclei of the VII facial and V trigeminal nerves, so that the appropriate stimulus triggers a response in stapedius muscles on both left and right sides.

Unfortunately, the protective function is compromised, in that the stiffening of the ossicular chain provides little barrier to transmission of the high-frequency sound so dominant in modern industrial societies. Innervation of the tensor tympani is by the V trigeminal nerve via the otic ganglion.

The arrangement of these ligament and muscle attachments is critical to the function of the middle ear. As we shall see in Chapter 10, the attachments of the ossicles provide the precise "tuning" necessary to support vibration while prohibiting continued oscillation.

Landmarks of the Middle Ear

The middle ear space is invested with numerous landmarks of importance in the study of auditory function. Figure 9-6 is a drawing of the right middle ear, to help our discussion.

Medial Wall

Four landmarks related to the cochlea and the vestibular system lie immediately medial to the space. The **oval window** (**fenestra vestibuli**; **fenestra ovalis**), in which the footplate of the stapes is embedded, lies in the superior-posterior aspect, and below that point is the **round** window (fenestra cochlea; fenestra rotunda), an opening sealed by the **secondary tympanic membrane** and marking the entrance into the scala tympani of the cochlea. Between these two is the **promontory**, a bulge created by the basal turn of the cochlea. Immediately above the oval window is the prominence of the **lateral semicircular canal** of the vestibular mechanism, to be discussed. In addition to these landmarks, you can see a portion of the canal within which the tensor tympani is

fenestra: L., window



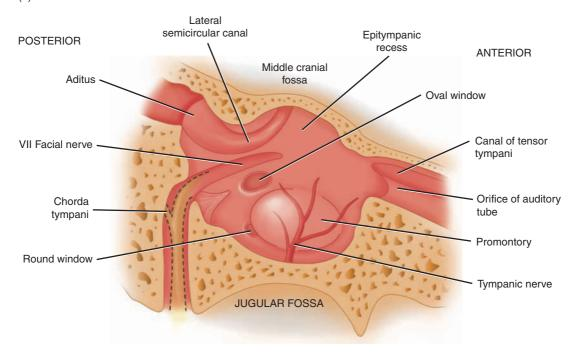

(B)

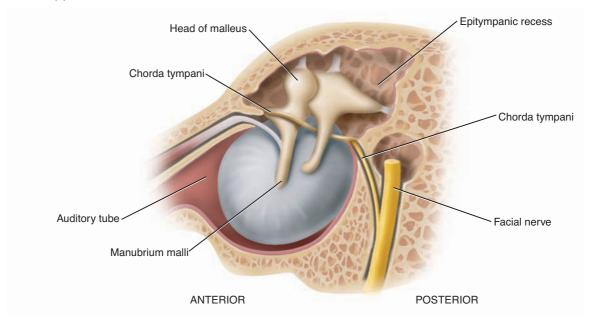

Figure 9-6. (A) Schematic representation of the middle ear cavity of the right ear, as viewed from the external auditory meatus with tympanic membrane and ossicles removed. (B) View of medial surface of tympanic membrane *in situ*, showing the course of the chorda tympani nerve.

Source: Delmar/Cengage Learning

housed, and from which its tendon emerges, as well as the **prominence** of the facial nerve.

Anterior Wall

Examination of the anterior wall reveals the **entrance to the Eustachian tube**, and within that wall the internal carotid artery courses. The canal for the tensor tympani arises from the medialmost aspect of this wall, marked by the trochleariform process, as mentioned previously (see Figure 9-6).

The auditory tube (also known as the pharyngotympanic tube or the **Eustachian tube**) was discussed previously in Chapter 6. This important structure provides the sole means for bringing oxygen to the middle ear space (aeration), a crucial process for maintaining equilibrium between the pressure in middle ear and atmospheric pressure. The auditory tube is about 36 mm in length, coursing anteriorly and medially on its way to the nasopharynx. The bony portion of the auditory tube (approximately 12 mm in length) terminates at the juncture of the petrous and squamous parts of the temporal bone. The cartilaginous auditory tube is twice as long as the bony tube and in cross-section is seen to be incomplete along the entire inferior aspect. That is, the auditory tube is capable of expanding by pulling the inferior margins away from each other, a function performed by the tensor veli palatini, discussed in Chapter 6.

Posterior Wall and Floor

On the posterior wall is the **prominence of the stapedial pyramid** (**pyramidal eminence**) from which the tendon of the stapedius arises before attaching to the neck of the stapes. The aditus to the mastoid **antrum** opens into the epitympanic recess of the mastoid antrum. Within the posterior wall courses the chorda tympani, and the VII facial nerve prominence may be seen to continue on the medial wall.

Beneath the floor of the middle ear cavity lies the jugular bulb. Mastoid air cells comprising much of the mastoid process may extend to the floor of the middle ear cavity. Infection of the middle ear space may result in subsequent infection of the mastoid air cells, sometimes requiring mastoidectomy.



Mastoiditis

The mastoid portion of the temporal bone consists of air cells that drain into the middle ear space. This honeycomb of cells can become infected as a result of otitis media, and may either be a small problem or result in life-threatening illness. If an individual has infection in conjunction with otitis media that is not treated with antibiotics, the chances are that the bone in proximity to the middle ear space will become infected, as well. If left unchecked, this infection can spread to the brain space, resulting in meningitis (infectious inflammation of the linings of the brain) or brain abscess.

In summary, the middle ear cavity houses the important middle ear ossicles and has a number of important landmarks.

- The **malleus** is the largest of the ossicles, providing the point of attachment with the tympanic membrane.
- The **incus** provides the intermediate communicating link for the ossicular chain, and the **stapes** is the third bone of this chain.
- The ossicular chain is held in place by a series of important ligaments: the superior, anterior, and lateral ligaments of the malleus; and the posterior and superior ligaments of the incus.
- The **stapedius muscle** inserts into the posterior neck of the stapes and pulls the stapes posteriorly.
- The **tensor tympani** muscle inserts into the upper manubrium malli and pulls the malleus anteromedially.
- Landmarks of the medial wall of the middle ear cavity include the oval window, the round window, the promontory of the cochlea, and the **prominence of the facial nerve**.
- The anterior wall houses the entrance to the **Eustachian tube**, and the posterior wall houses the **prominence of the stapedial** pyramid.

INNER EAR

The inner ear houses the sensors for balance (the vestibular system) and hearing (the cochlea) (see Table 9-3). The entryway to the cochlea is termed the **vestibule**.

Examination of Figure 9-7 will help in this preliminary discussion of the inner ear. Depicted in this figure is the **osseous** or **bony labyrinth**, representing the cavities (tunnels) within which the inner ear structures (the membranous labyrinth) are housed. The bony labyrinth is embedded within the petrous portion of the temporal bone, which is the densest bone in the body. The epithelial lining of the bony labyrinth secretes per lymph, the fluid that is found in the superficial cavities of the labyrinth.

The osseous labyrinth is made up of the entryway to the labyrinth, the vestibule, the semicircular canals, and the osseous cochlear canal.

Osseous Vestibule

The oval window is within the lateral wall of the **vestibule**, anterior to the semicircular canals and posterior to the cochlea. The vestibule space is continuous with both the vestibular mechanism and the cochlea. The vestibule measures approximately 5 mm in the anteriorposterior dimension by 3 mm in width. The oval window resides in the lateral wall of the vestibule, and the medial wall of the vestibule houses the vestibular aqueduct (see Figure 9-7A). The vestibule is marked by three prominent recesses, the spherical, cochlear, and elliptical recesses. The **spherical recess** of the medial wall contains minute perforations



labyrinth: Gr., labyrinthos, maze

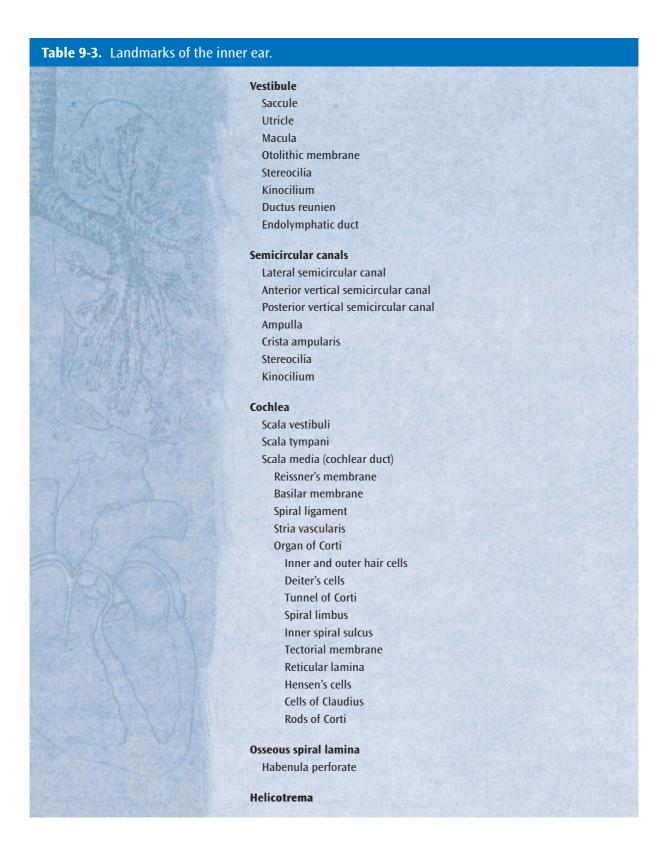

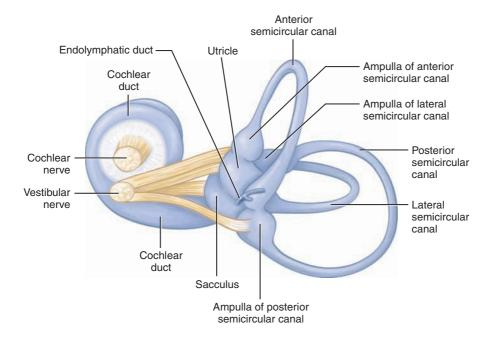

(B)

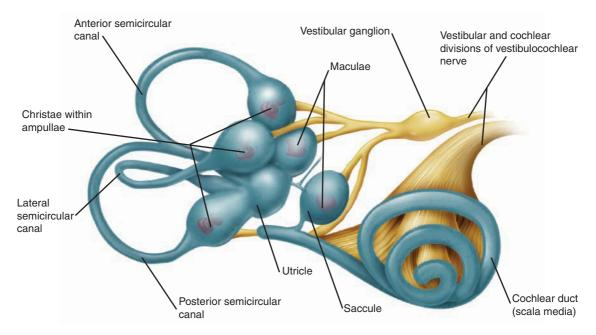

Figure 9-7. (A) Schematic of relationship of vestibule, semicircular canals, and cochlea. (B) The membranous labyrinth, revealing components of the inner ear. *(continues)*

Source: Delmar/Cengage Learning

(C)

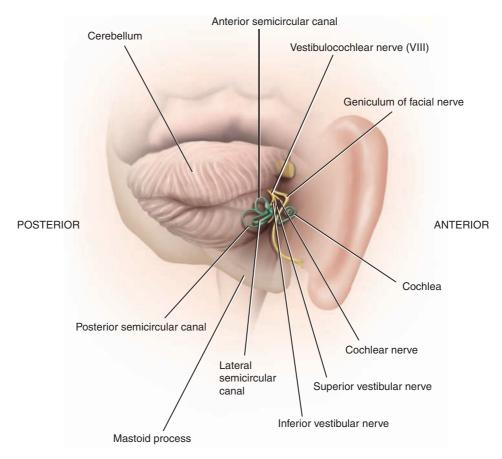

Figure 9-7 continued. (C) Orientation of the semicircular canals in the erect human. Source: Delmar/Cengage Learning

termed the macula cribrosa media, passages through which portions of the vestibular nerve pass to the saccule of the membranous labyrinth. The cochlear recess provides a similar communication between the vestibule and the basal end of the cochlear duct. The elliptical recess is similarly perforated, providing communication between the utricle it houses and the ampullae of the superior and lateral semicircular canals, to be discussed.

Osseous Semicircular Canals

The osseous semicircular canals house the sense organs for the movement of the body in space. These consist of the anterior (anterior vertical; superior), posterior (posterior vertical), and horizontal (lateral) semicircular canals, the names describing the orientation of each canal. You can envision the canals as a series of three rings attached to a ball (the vestibule), and lying behind and above that ball. Each ring is in a plane at right angles to other rings, so that the interaction of the three permits the brain to code three-dimensional space. The semicircular canals all open onto the vestibule by means of apertures, although the vertical canals (anterior and posterior semicircular canals) share an aperture, the **crus commune**. Near the opening to the vestibule in each canal is an enlargement that houses the ampulla, to be discussed.

The anterior vertical canal is oriented so that it senses movement in a plane roughly perpendicular to the long axis of the temporal bone. The anterior end of the canal houses the ampulla; the other end combines with the nonampulated end of the posterior vertical canal at the crus commune.

The posterior vertical semicircular canal is oriented roughly parallel to the long axis of the temporal bone. Its ampulla is housed in the lower crus, entering the vestibule below the oval window.

The horizontal (lateral) semicircular canal senses movement roughly in the transverse plane of the body. Its ampulated end enters the vestibule near that of the anterior semicircular canal, above the level of the oval window.

Binaural orientation of the two semicircular canals is such that the anterior semicircular canal of one ear is parallel to the posterior canal of the other. The horizontal canals lie in the same plane, but the ampullae are in mirror-image locations. This horizontal orientation of the canal helps your brain differentiate rotatory movement toward the left versus right. The anterior semicircular canals sense movements of your head as it moves toward your shoulder, while the posterior semicircular canals sense movement if you move your head to nod "yes." Shaking your head "no" is sensed by the lateral semicircular canals. The utricle and saccule are responsible for mediating the sense of acceleration of your head in space, such as in sudden movement or falling.

Osseous Cochlear Labyrinth

The osseous labyrinth has the appearance of a coiled snail shell. It coils out from its base near the vestibule, wrapping around itself 2% times before reaching its **apex**. The core of the osseous labyrinth, the modiolus, is a finely perforated bone: Fibers of the VIII vestibulocochlear nerve pass through these perforations en route to ganglion cells within the modiolus. The core of the modiolus is continuous with the internal auditory meatus of the temporal bone, through which the vestibulocochlear nerve passes.

The labyrinth is divided into two incomplete chambers, the scala vestibuli and the scala tympani, by an incomplete bony shelf protruding from the modiolus, the **osseous spiral lamina**. This very important structure forms the point of attachment for the scala media, which houses the sensory organ for hearing. The osseous spiral lamina becomes progressively smaller approaching the apex, such that the space between it and the opposite wall of the labyrinth increases. At the apex the two chambers formed by the incomplete lamina become modiolus: L., hub

hooklike (hence the name hamulus), forming the helicotrema, the region through which the scala tympani and scala vestibuli will communicate.

The osseous labyrinth has three prominent openings. The **round** window (foramen rotunde) provides communication between the scala tympani and the middle ear. The oval window, upon which the stapes is placed, permits communication between the scala vestibuli and the middle ear space. The cochlear canaliculus or cochlear **aqueduct** is a minute opening between the scala tympani in the region of the round window and the subarachnoid space of the cranial cavity. It is hypothesized that **perilymph**, the fluid that fills the scala vestibuli and scala tympani, passes through this duct, although this has not been demonstrated. There is about 204 µL of fluid in the entire labyrinth, with only 38 μL of endolymph and about 166 μL of perilymph. The vestibule has only about 7 µL of fluid in it. To get a notion of scale, 1 mL is 1/1000 of a liter, and 1 μ L is 1/1,000,000 of a liter!

Table 9-4. Critical values of the labyrinthine spaces spaces, as indicated by source.	. Volumes and lengths of vestibular and cochlear

Structure or		
Space	Dimension	Source
Volume of inner ear	208.26 μL	Buckingham and Valvassori (2001) Igarashi, Ohashi, and Oshii (1986) Melhem et al. (1998)
Volume of cochlear endolymph	7.7 μL	Igarashi, Ohashi, and Oshii (1986)
Volume of perilymph (vestibular and cochlear)	162.45 μL	Buckingham and Valvassori (2001) Igarashi, Ohashi, and Oshii (1986)
Volume of scala tympani	44.3 μL	Igarashi, Ohashi, and Oshii (1986)
Length of scala tympani	28.46	Thorne et al. (1999)
Volume of scala vestibuli	31.5 μL	Igarashi, Ohashi, and Oshii (1986)
Area of round window	2.22 mm ²	Okuno and Sando (1988)
Length of cochlear aqueduct	6–12 mm	Gopen et al. (1997)
Diameter of cochlear aqueduct	138 μm	Gopen (1997)

Derived from data compiled by A. Salt, Ph.D. of the Cochlear Fluids Research Lab of Washington University.

In summary, the inner ear houses the sensors for balance (the vestibular system) and hearing (the cochlea).

- The entryway to these structures is termed the **vestibule**.
- The **osseous labyrinth** is made up of the entryway to the labyrinth, the vestibule, the semicircular canals, and the osseous cochlear canal.
- The osseous labyrinth has the appearance of a coiled snail shell.
- The labyrinth is divided into two incomplete chambers, the scala vestibuli and the scala tympani, by the osseous spiral lamina, an incomplete bony shelf protruding from the modiolus.
- The **round window** provides communication between the scala tympani and the middle ear space.
- The **oval window** permits communication between the scala vestibuli and the middle ear space.
- The **cochlear aqueduct** connects the upper duct and the subarachnoid space.

Membranous Labyrinth

The structure of the membranous labyrinth parallels that of the bony labyrinth. First, orient yourself to the oval window, recognizing its link to the stapes of the middle ear. Beneath it, but not quite visible, is the round window. The **vestibule** or entryway to the inner ear is a space shared by the sense organ of hearing, the cochlea, and the sense organs of balance, the semicircular canals. The same fluid flows through all of the membranous labyrinth, making balance and hearing intimately related in both function and pathology. Let us examine the sensory components of the inner ear (see Figure 9-8).

Vestibular System

The **membranous labyrinth** can be thought of as a fluid-filled sac that rests within the cavity of the osseous labyrinth. This sac does not completely fill the labyrinth but rather forms an additional space within the already fluid-filled region. The cochlear duct forms only a small portion of the membranous labyrinth and contains fluid of a slightly different composition from that of the region surrounding the duct. This fluid in the cochlear duct is termed **endolymph**.

In the vestibular system, the membranous labyrinth houses the vestibular organ. As you will recall, the **ampulla** is the expanded region of the semicircular canals near one opening to the vestibule. Each ampulla houses a **crista ampularis**, over which a cupola lies. The crista is the receptor organ for movement, being made up of ciliated receptor cells and a supporting membrane. From each of the 6000 receptor cells protrude approximately 50 stereocilia, minute hairs that sense movement in fluid, and one kinocilium. A cupola

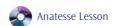

crista: L., crest

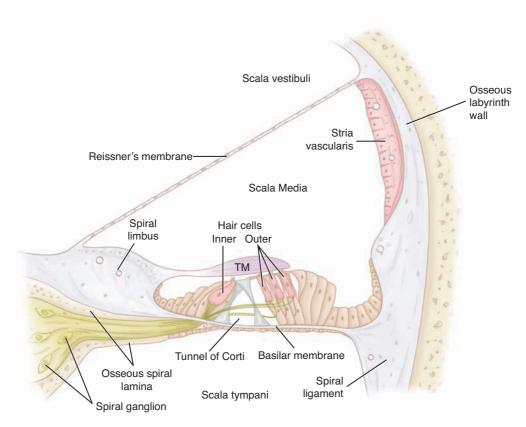

Figure 9-8. Cross-section of the cochlea, revealing scala vestibule; scala media; scala tympani; and TM, tectorial membrane.

Source: Delmar/Cengage Learning

overlays the crista ampularis such that the cilia are embedded within the cupola.

Within the vestibule lie the **utricle** and the **saccule**, housing for the otolithic organs of the vestibular system. The utricular macula is the sensory organ, which is endowed with hair cells and cilia. It is covered by the **otolithic membrane**, which is invested with crystals (otoliths). The saccule lies near the scala vestibuli in the vestibule and is similarly endowed with macula and otolithic membrane. The saccule and utricle communicate by means of the **endolymphatic duct**, which is embedded in the dura mater. The saccule communicates with the cochlea by means of the minute ductus reuniens.

Cochlear Duct

The membranous labyrinth of the cochlea, the cochlear duct, resides between the scala vestibuli and scala tympani, making up the intermediate **scala media**. This structure houses the sensory apparatus for hearing.

A cross-section through the region of the scala media reveals its extraordinary structure, as shown in Figure 9-9. Note first the osseous

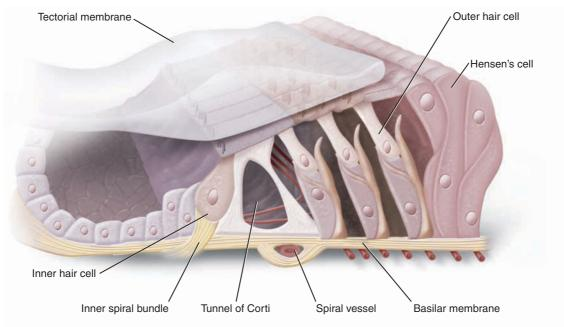

Figure 9-9. Landmarks and structures of the organ of Corti.

Source: Delmar/Cengage Learning

spiral lamina, discussed previously. This shelf courses the extent of the osseous labyrinth, forming the major point of attachment for the cochlear duct. Again, looking at Figure 9-8, you can see Reissner's membrane, an extremely thin separation between the perilymph of the scala vestibuli and the endolymph of the scala media. One end is continuous with the **stria vascularis**, highly vascularized tissue that is firmly attached to the **spiral ligament**.

The basilar membrane forms the "floor" of the scala media. separating the scala media and scala tympani. It is on this membrane that the organ of hearing is found.

The **organ of Corti** is grossly similar to the design of the vestibular organs. There are four rows of hair cells resting on a bed of Deiters' cells for support. The outer three rows of hair cells, known as **outer hair cells**, are separated from the single row of **inner hair cells** by the **tunnel of Corti**, the product of **pillar cells of Corti**. The superior surface of the outer hair cells and the phalangeal processes of Deiters' cells form a matrix termed the reticular lamina, through which the cilia protrude.

On the modiolar side of the cochlear duct is found the spiral **limbus**, from which arises the **tectorial membrane**. The tectorial membrane overlays the hair cells and has functional significance in the processing of acoustic stimuli. The outer hair cells are clearly embedded in this membrane, but the inner hair cells do not make physical contact with the tectorial membrane, although its proximity to the hair cells is an important contributor to hair cell excitation, as will be discussed.

Inner and outer hair cells differ markedly in number. The hair cells on the modiolar side of the tunnel of Corti are termed the inner hair cells (IHC) (see Figure 9-10). The 3500 inner hair cells form a single row stretching from the base to apex. The upper surface of each hair cell is graced with a series of approximately 50 stereocilia forming a slight "U" pattern opened toward the modiolar side. There are three rows of outer hair cells, broadening to four rows in the apical end, numbering approximately 12000. As with the inner cells, the stereocilia protrude from the surface of each outer hair cell, but with a "W" or "V" pattern formed by approximately 150 stereocilia. In both the inner and outer hair cells, the stereocilia for a given cell are graduated in length, so that the longer cilia are distal to the modiolar side. The cilia of a hair cell are all connected by thin, filamentous links. Shorter cilia

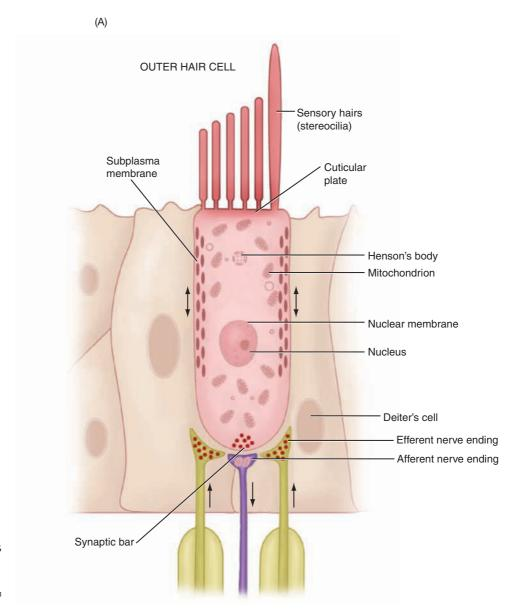

Figure 9-10. Details of hair cells. (A) Outer hair cell. (continues) Source: Delmar/Cengage Learning

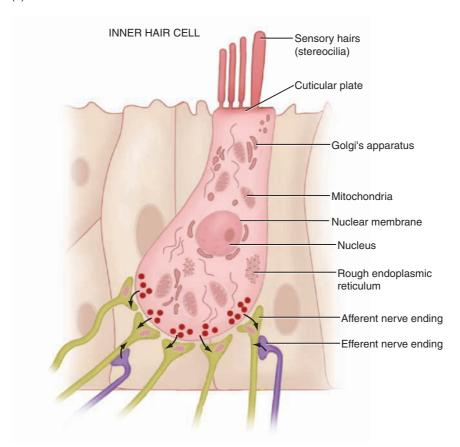

Figure 9-10 continued. (B) Inner hair cell. Note presence of both afferent and efferent fibers innervating both types of sensory cells.

From Stach. (2009). Clinical Audiology: An Introduction, 2nd ed. Clifton Park, NY: Delmar Cengage Learning. Reprinted with permission.

are connected to the taller cilia by "tip links," and cilia are also linked laterally, thus ensuring that movement of one cilia involves disturbance of adjacent cilia on a hair cell. Stereocilia found in the apex are longer than those found in the base.

The morphology of the hair cells differs markedly. The inner hair cells are teardrop or gourd shaped, with a broad base and narrowed neck. The outer hair cells, in contrast, are shaped like a test tube. Inner hair cells are embedded in a matrix of inner phalangeal cells for support, while outer hair cells are nested in outer phalangeal cells of Deiters'. Phalangeal processes apparently replace hair cells lost through acoustic trauma, thereby maintaining the delicate cuticular plate.

Innervation Pattern of the Organ of Corti

The hair cells of the cochlea receive both afferent and efferent innervation, as discussed in Chapter 12. The pattern of innervation is strikingly different between outer and inner hair cells.

Afferent Innervation. As shown in Figure 9-11, each inner hair cell is connected to as many as 10 VIII vestibulocochlear nerve fibers, referred to as *many-to-one* innervation. In contrast, each outer hair cell shares its innervation with 10 other outer hair cells, all being innervated by the same VIII nerve fiber ("one-to-many" innervation).

VIII vestibulocochlear nerve fibers consist of Type I fibers (large, myelinated fibers) and Type II fibers (small, both myelinated and unmyelinated fibers). Type I fibers, making up 95% of the VIII nerve, apparently innervate the inner hair cells, whereas unmyelinated Type II fibers innervate the outer hair cells. Type I fibers innervating hair cells course medially through the habenula perforata, after which point myelin will be found on the fiber. Most of the Type II outer hair cell fibers course medially to the habenula perforata as the inner radial bundle. A small portion of Type II fibers course within the tunnel of Corti apically to join with the outer spiral bundle. The outer spiral bundle fibers innervating the outer hair cells contain both afferent and efferent fibers, to be discussed.

Efferent innervation. As will be discussed in Chapter 11, the efferent innervation of the outer hair cells is inhibitory, reducing the afferent output caused by hair cell stimulation. The pathway and circuitry involved is termed the olivocochlear bundle because it arises from the region of the olivary complex of the brainstem auditory pathway. This bundle of fibers consists of about 1600 neurons, and is divided into crossed and uncrossed pathways. The crossed olivocochlear bundle (COCB) arises from a region near the medial superior olive of the

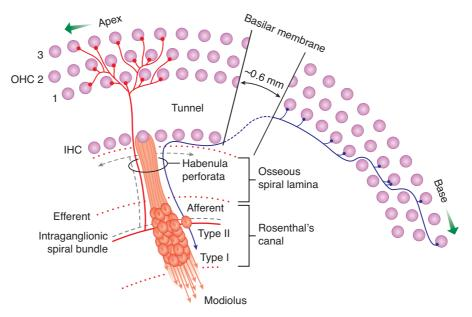

Figure 9-11. Innervation scheme of organ of Corti. Note that many nerve fibers innervate each inner hair cell, while many outer hair cells are innervated by one nerve fiber.

olivary complex, and descends to the fourth ventricle where the majority of the fibers decussate and proceed to innervate the outer hair cells. The uncrossed olivocochlear bundle (UCOB) originates near the lateral superior olive of the olivary complex and courses primarily ipsilaterally to the inner hair cells of the cochlea. Activation of the olivocochlear bundle appears to be controllable through cortical activity and assists in the detection of signal within a background of noise.

In summary:

- The **membranous labyrinth** can be thought of as a fluid-filled sac that rests within the cavity of the osseous labyrinth and is filled with **endolymph**.
- In the vestibular system, the membranous labyrinth houses the vestibular organ.
- The **ampulla** is the expanded region of the semicircular canals containing the crista ampularis. Within the vestibule lie the utricle and the saccule.
- The membranous labvrinth of the cochlea resides between the scala vestibuli and scala tympani, making up the intermediate scala media.
- **Reissner's membrane** forms the upper boundary of the scala media, and the basilar membrane forms the floor.
- The **organ of Corti** has four rows of hair cells resting on a bed of Deiters' cells for support.
- The **outer hair cells** are separated from the **inner hair cell** row by the **tunnel of Corti**.
- The upper surface of each hair cell is graced with a series of stereocilia.
- Each inner hair cell is connected with as many as 10 VIII vestibulocochlear nerve fibers, and each outer hair cell shares its innervation with 10 other outer hair cells, all being innervated by the same VIII nerve fiber.

CHAPTER SUMMARY

The outer ear is composed of the pinna and the external auditory meatus. Landmarks of the pinna include the margin of the auricle, the **helix**, and the **auricular tubercle** on the helix. The EAM has both osseous and cartilaginous parts: The cartilaginous portion makes up one-third of the ear canal, while the other two-thirds are housed in bone. At the terminus of the external auditory meatus is the **tympanic** membrane, the structure separating the outer and middle ear.

The middle ear cavity houses the middle ear ossicles. The malleus is the largest of the ossicles, providing the point of attachment with the TM. The **incus** provides the intermediate communicating link of the

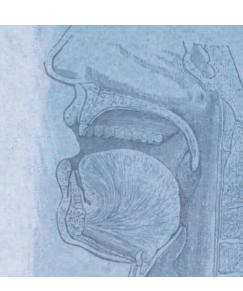

(continues)



ossicular chain, and the **stapes** is the third bone of this chain. The ossicular chain is held in place by a series of important **ligaments**. The **stapedius muscle** inserts into the posterior neck of the stapes and pulls the stapes posteriorly; the **tensor tympani** muscle inserts into the upper manubrium malli, pulling the malleus antero-medially. Landmarks of the medial wall of the middle ear cavity include the **oval window**, the **round window**, the **promontory** of the cochlea, and the **prominence of the facial nerve**. The anterior wall houses the entrance to the **Eustachian tube**, and the posterior wall houses the **prominence of the stapedial pyramid**.

The **inner ear** houses the sense mechanism for balance (the **vestibular system**) and hearing (the **cochlea**). The entryway to these structures is termed the **vestibule**. The **osseous labyrinth** is made up of the entryway to the labyrinth, the **vestibule**, the **semicircular canals**, and the **osseous cochlear canal**. It has the appearance of a coiled snail shell and is divided into two incomplete chambers, the **scala vestibuli** and the **scala tympani**, by the **osseous spiral lamina**, an incomplete bony shelf protruding from the **modiolus**. The **round window** provides communication between the **scala tympani** and the middle ear space. The **oval window** permits communication between the scala vestibuli and the middle ear space. The **cochlear aqueduct** connects the upper duct and the subarachnoid space.

The membranous labyrinth can be thought of as a fluid-filled sac that rests within the cavity of the osseous labyrinth and is filled with **endolymph**. In the vestibular system, the membranous labyrinth houses the vestibular organ. The ampulla is the expanded region of the semicircular canals containing the **crista ampularis**. Within the vestibule lie the utricle and saccule. The membranous labyrinth of the cochlea resides between the scala vestibuli and the scala tympani, making up the intermediate scala media. Reissner's membrane forms the distal boundary of the scala media, and the basilar membrane forms the proximal boundary. The **organ of Corti** has four rows of hair cells resting on a bed of Deiters' cells for support. The **outer hair cells** are separated from the row of inner hair cells by the tunnel of Corti. The upper surface of each hair cell is graced with a series of **stereocilia**. Each inner hair cell is innervated by as many as 10 VIII nerve fibers, while each outer hair cell shares its innervation with 10 other outer hair cells, all being innervated by the same VIII nerve fiber.

STUDYWARE CHALLENGE

- View the animation on the Process of Hearing to familiarize yourself with the anatomical terms discussed in Chapter 9.
- Solve the Crossword Puzzle to review terminology.
- Practice Image Labeling to familiarize yourself with the anatomy discussed in Chapter 9.

STUDY QUESTIONS

	electrochemical energy.				
2.	The	serves the function of sound collection.			
3.	The	meatus is a conduit for sound reaching the	tympanic		
	membrane.				
4.	The	meatus is a conduit for the VIII nerve fiber	rs coursing		
	to the brainstem.				
5.	The tympanic membrane (or layers of tissue.	r eardrum) is made up	of		
6.	The outer layer of the tympanic membrane is continuous with the				
7.	The	layer of the tympanic membrane is made u	ıp primarily		
	of radiating fibers.	,,,,,,,,,,,,,,,,,,,,,,,,,,,,,,,,,,,,,,,	7		
8.	The	is a landmark produced by the most distal	part of the		
	manubrium malli.	- ,	-		
9.	The	is the bone of the middle ear directly attack	hed to the		
	tympanic membrane.				
10.		is the bone of the middle ear directly comr	nunicating		
	with the oval window.				
11.	The	of the malleus attaches to the tympanic me	embrane.		
12.	The	of the stapes articulates with the oval wind	ow.		
13.	The	muscle pulls the stapes posteriorly.			
14.	The	muscle pulls the malleus anteromedially.			
15.	The entryway to the cochlea	and vestibular system is via the space known as	the		
16.		is the system of cavities within bone that h	ouses the		
	membranous labyrinth.				
17.		and scala	_ are		
	incomplete spaces within the	•			
18.	Thetympani and the middle ear.	window provides communication between	the scala		
10			41 1 .		
19.	vestibuli and the middle ear	window permits communication between	tne scaia		
20		is a fluid-filled sac attached to the walls of	the occasiic		
20.	labyrinth and is filled with endolymph.				
21.	•	. membrane separates the scala vestibuli and the	scala		
		membrane separates the scala media			
	scala tympani.	A			
22.	There is/are	row(s) of outer hair cells and			

1. The ear is a ______, in that it converts acoustical energy into

3. The	_ separates the outer and inner hair	cells
---------------	--------------------------------------	-------

- **24.** The hair cells are innervated by the ______ nerve
- **24.** Microsurgery procedures have advanced rapidly in recent years, permitting rearticulation of ossicles that have become disarticulated. Considering how well protected the ossicles are, what could cause them to become disarticulated?

STUDY QUESTION ANSWERS

- 1. The ear is a TRANSDUCER, in that it converts acoustical energy into electrochemical energy.
- **2.** The **OUTER EAR** serves the function of sound collection.
- **3.** The **EXTERNAL AUDITORY** meatus is a conduit for sound reaching the tympanic membrane.
- 4. The INTERNAL AUDITORY meatus is a conduit for the VIII nerve fibers coursing to the brainstem.
- **5.** The tympanic membrane (or eardrum) is made up of **THREE** layers of tissue.
- The outer layer of the tympanic membrane is continuous with the EPITHELIUM OF THE EXTERNAL AUDITORY MEATUS.
- 7. The INTERMEDIATE layer of the tympanic membrane is made up primarily of radiating fibers.
- **8.** The UMBO is a landmark produced by the most distal part of the manubrium malli.
- 9. The MALLEUS is the bone of the middle ear directly attached to the tympanic membrane.
- **10.** The **STAPES** is the bone of the middle ear directly communicating with the oval window.
- 11. The MANUBRIUM of the malleus attaches to the tympanic membrane.
- **12.** The **FOOTPLATE** of the stapes articulates with the oval window.
- **13.** The **STAPEDIUS** muscle pulls the stapes posteriorly.
- 14. The TENSOR TYMPANI muscle pulls the malleus anteromedially.
- **15.** The entryway to the cochlea and vestibular system is via the space known as the **VESTIBULE**.
- **16.** The **OSSEOUS LABYRINTH** is the system of cavities within bone that houses the membranous labyrinth.
- 17. The scala **VESTIBULI** and scala **TYMPANI** are incomplete spaces within the osseous labyrinth.
- **18.** The **ROUND** window provides communication between the scala tympani and the middle ear.
- 19. The OVAL window permits communication between the scala vestibuli and the middle ear space.
- **20.** The MEMBRANOUS LABYRINTH is a fluid-filled sac attached to the walls of the osseous labyrinth and is filled with endolymph.
- **21. REISSNER'S** membrane separates the scala vestibuli and the scala media; the **BASILAR** membrane separates the scala media from the scala tympani.
- **22.** There are **THREE** rows of outer hair cells and **ONE** row of inner hair cells.
- **23.** The **TUNNEL OF CORTI** separates the outer and inner hair cells.
- **24.** The hair cells are innervated by the **VIII VESTIBULOCOCHLEAR** nerve.
- **25.** As with any other body structure, the ossicles are subject to trauma. A frequent cause of disarticulation of the ossicles is head trauma that involves the temporal bone (this may also cause a perilymph fistula, which is a tear in the basilar or Reissner's membrane that allows perilymph and endolymph to mingle). Another cause of disarticulation is noise or high-pressure trauma: The high-pressure forces associated with explosions can easily cause disarticulation.

REFERENCES

- Altschuler, R. A., Bobbin, R. P., & Hoffman, D. W. (1986). Neurology of hearing: The cochlea. New York: Raven Press.
- Anson, B. J., & Donaldson, J. R. (1973). Surgical anatomy of the temporal bone and ear. Philadelphia: W. B. Saunders.
- Beck, E. W., Monson, H., & Groer, M. (1982). Mosby's atlas of functional human anatomy. St. Louis, MO: C. V. Mosby.
- Buckingham, R. A., & Valvassori, G. E. (2001). Inner ear fluid volumes and the resolving power of magnetic resonance imaging: Can it differentiate endolymphatic structures? Annals of Otology, Rhinology, and Laryngology, 110(2), 113-117.
- Carpenter, M. B. (1991). Core text of neuroanatomy (4th ed.). Baltimore: Williams & Wilkins.
- Cazals, Y., Demany, L., & Horner, K. (1991). Auditory physiology and perception. Oxford: Pergamon Press.
- Chusid, J. G. (1985). Correlative neuroanatomy and functional neurology (17th ed.). Los Altos, CA: Lange Medical Publications.
- Cianfrone, G., & Grandori, F. (1985). Cochlear mechanics and otoacoustic emissions. Scandinavian Audiology (suppl. 25).
- Dallos, P. (1973). The auditory periphery. New York: Academic Press.
- Duifhuis, H., Horst, J. W., van Dijk, P., & van Netten, S. M. (1993). Biophysics of hair cell sensory systems. Singapore: World Scientific.
- Durrant, J. D., & Lovrinic, J. H. (1995). Bases of hearing science (3rd ed.). Baltimore: Williams & Wilkins.
- Engstrom, H., Ades, H. W., & Andersson, A. (1966). Structural pattern of the organ of Corti. Baltimore: Williams & Wilkins.
- Gardner, E., Gray, D. J., & O'Rahilly, R. (1986). Anatomy: A regional study of human structure (5th ed.). Philadelphia: W. B. Saunders.
- Gelfand, S. A. (2001). Hearing. New York: Thiene Medical Publishers.
- Gopen, Q., Rosowski, J. J., & Merchant, S. N. (1997). Anatomy of the normal human cochlear aqueduct with functional implications. Hearing Research, 107(1-2), 9-22.
- Gray, H., Bannister, L. H., Berry, M. M., & Williams, P. L. (Eds.). (1995). Gray's anatomy. London: Churchill Livingstone.
- Green, D. (1976). An introduction to hearing. Hillsdale, NJ: Lawrence Erlbaum Associates.
- Gulick, W. L. (1971). Hearing physiology and psychophysics. New York: Oxford University Press.
- Henson, O. W. (1974). Comparative anatomy of the middle ear. In H. Autrum, R. Jung, W. R. Loewenstein, D. M. MacKay, & H. L. Teuber (Eds.), Handbook of sensory physiology (pp. 40-110). New York: Springer-Verlag.
- Igarashi, M., Ohashi, K., & Oshii, M. (1986). Morphometric comparison of endolymphatic and perilymphatic spaces in human temporal bones. Acta Otolaryngolica, 101(3-4), 161-164.
- Kandel, E. R., Schwartz, J. H., & Jessell, T. M. (2000). Principles of neural science (4th ed.). New York: McGraw Hill.
- Kiang, N. Y. S. (1965). Discharge patterns of single fibers in the cat's auditory nerve. Cambridge, MA: The M.I.T. Press.
- Kuehn, D. P., Lemme, M. L., & Baumgartner, J. M. (1991). Neural bases of speech, hearing, and language. Boston: Little, Brown.
- Lewis, E. R., Leverenz, E. L., & Bialek, W. S. (1985). The vertebrate inner ear. Boca Raton, FL: CRC Press.
- Lim, D. J. (1980). Cochlear anatomy related to cochlear micromechanics: A review. *Journal of the Acoustical Society of America*, 67(5), 1686–1695.

- Lim, D. J. (1986). Effects of noise and ototoxic drugs at the cellular level in the cochlea. American Journal of Otolaryngology, 7, 73-99.
- Martin, F., & Clark, J. G. (1995). Hearing Care for Children. Boston, MA: Allyn & Bacon.
- Martin, F., & Clark, J. G. (2006). Elements of Audiology: A learning aid with cases. Boston, MA: Allyn & Bacon.
- Martin, F. N. (1981). Medical audiology. Englewood Cliffs, NJ: Prentice-Hall.
- Melhem, E. R., Shakir, H., Bakthavachalam, S., MacDonald, C. B., Gira, J., Caruthers, S. D., et al. (1998). Inner ear volumetric measurements using high-resolution 3D T2-weighted fast spin-echo MR imaging: initial experience in healthy subjects. American Journal of Neuroradiology, 19(10), 1807–1808.
- Minifie, F. D., Hixon, T. J., & Williams, F. (Eds.). (1992). Normal aspects of speech, hearing, and language. Englewood Cliffs, NJ: Prentice-Hall.
- Møller, A. R. (1973). Basic mechanisms of hearing. New York: Academic Press.
- Møller, A. R. (1983). Auditory physiology. New York: Academic Press.
- Møller, A. R. (2003). Sensory systems: Anatomy and physiology. New York: Academic Press.
- Møller, A. (2006). Neural plasticity and disorders of the nervous system. Boston, MA: Cambridge University Press.
- Netter, F. H. (1997). Atlas of human anatomy. Los Angeles: Icon Learning Systems.
- Okuno, H., & Sando, I. (1988). Anatomy of the round window. A histopathological study with a graphic reconstruction method. Acta Otolaryngologica. 106(1-2), 55-63.
- Parkins, C. W., & Anderson, S. W. (1983). Cochlear prostheses. Annals of the New York Academy of Sciences, 405.
- Pickles, J. O. (1988). An introduction to the physiology of hearing (2nd ed.). London: Academic Press.
- Rohen, J. W., Yokochi, C., Lutjen-Drecoll, E., & Romrell, L. J. (2002). Color atlas of anatomy (5th ed.). Philadelphia: Williams & Wilkins.
- Rosse, C., & Gaddum-Rosse, P. (1997). Hollinshead's textbook of anatomy (5th ed.). Philadelphia: Lippincott-Raven.
- Rossing, T. D. (1990). The science of sound. Reading, MA: Addison-Wesley.
- Spoendlin, H. (1978). The afferent innervation of the cochlea. In R. F. Naunton & C. Fernandez (Eds.). Evoked electrical activity in the auditory nervous system. New York: Academic Press.
- Syka, J., & Masterton, R. B. (1988). Auditory pathway structure and function. New York: Plenum Press.
- Thorne, M., Salt, A. N., DeMott, J. E., Henson, M. M., Henson, O. W. Jr., Gewalt, S. L., et al. (1999). Cochlear fluid space dimensions for six species derived from reconstructions of three-dimensional magnetic resonance images. Laryngoscope, 109(10), 1661-1668.
- Tobias, J. V., & Schubert, E. D. (1983). Hearing research and theory (Vol. 2). New York: Academic Press.
- von Békésy, G. (1960). Experiments in hearing. New York: McGraw-Hill.
- Williams, P. L., Bannister, L. H., Berry, M. M., Collins, P., Dyson, M., Dussek, J. E., et al. (1995). Gray's anatomy (38th ed.). New York: Churchill Livingstone.
- Wilson, J. P., & Kemp, D. T. (1989). Cochlear mechanisms: Structure, function, and models. New York: Plenum Press.
- Yost, W. A. (2000). Fundamentals of hearing: An introduction (4th ed.). New York: Academic Press.
- Zemlin, W. R. (1998). Speech and hearing science: Anatomy and physiology (4th ed.). Needham Heights, MA: Allyn & Bacon.

10

Auditory Physiology

he auditory mechanism is responsible for processing the acoustic signal of speech. Auditory stimuli can arrive at the tympanic membrane in an amazingly wide range of sound pressures, from the whisper of a leaf blowing in the breeze to the pressures associated with painfully loud sound. Likewise, the human auditory mechanism has a frequency range of approximately 10 octaves, spanning 20 to 20,000 Hz. Within these broad requirements of transducing sounds in a range of frequencies are much finer tasks, including differentiating small increments in frequency and intensity. Even beyond these tasks are the everyday requirements of listening to a signal embedded in a background of noise and listening to extremely rapid sequences of sounds. The beauty of the auditory system is that it performs all of these tasks and more with breathtaking ease. This chapter cannot provide a thorough examination of all aspects of auditory physiology, but we hope it will show you why audiologists are so excited by their field.

The field of audiology owes a great deal to the extraordinary scientist Georg von Békésy, whose work earned him a Nobel Prize. Von Békésy (1960) performed exceedingly intricate measurements on the auditory mechanism, and was at times forced to create tools where none existed. We will refer frequently to his work, which defined the basic function of the middle and inner ear, as we discuss the basic physiological principles involved in the translation of an acoustic stimulus into a form that is interpretable by the brain. The organizing principle to keep in mind is this: The outer ear collects sound and "shapes" its frequency components somewhat; the middle ear matches the airborne acoustic signal with the fluid medium of the cochlea; the inner ear performs temporal and spectral analyses on the ongoing

An octave is a doubling in frequency.

See Chapter 4 for a discussion of frequency and periodicity.

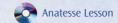

acoustical signal; the auditory pathway conveys and further processes that signal. The cerebral cortex interprets the signal.

OUTER EAR

The outer ear can be seen primarily as a collector of sound. The pinna, with its ridges, grooves, and dished-out regions, is an excellent funnel for sound directed toward the head from the front or side, although less effective for sound arising from behind the head.

Indeed, the crevices and crannies of the pinna are functional. If you have blown across the lip of a soda bottle and produced a tone, you know that cavities have characteristics that make them particularly responsive to specific frequencies. When a tube or bottle is **excited** by an input stimulus, it will tend to select energy at its resonant frequency, while tending to reject energy at frequencies other than the resonant frequency. The result is **selective enhancement** of certain frequencies (see Figure 10-1).

Because the outer ear has no active (moveable) elements, it can have only a passive effect on the input stimulus. The pinna acts as a "sound funnel," focusing acoustic energy into the external auditory meatus (EAM), and the EAM funnels sound to the TM. Both of these structures, however, have shapes that boost the relative strength of the signal through resonance, with the result being relatively enhanced signal intensity between 1500 Hz and 8000 Hz.

As can be seen in Figure 10-1, the components of the pinna contribute a relatively small amount to the overall gain as compared with that of the EAM. Nonetheless, the contribution of the entire system results in a net gain reaching 20 dB at approximately 2000 Hz.

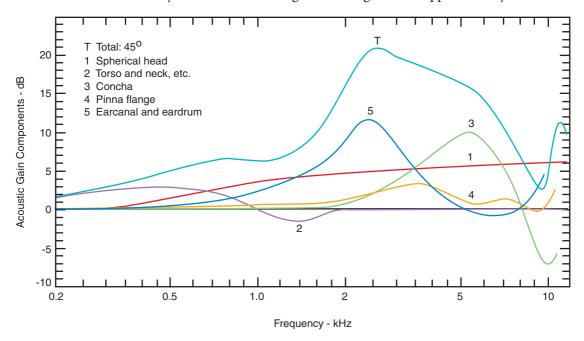

Figure 10-1. Effect of various landmarks of the outer ear upon the input acoustic signal.

MIDDLE EAR FUNCTION

As you remember, the primary structures of the middle ear are the TM, the ossicles, and the entry to the cochlea, the oval window. These are the players in one of the most important evolutionary dramas of the auditory mechanism.

If you can recall a dreamy summer day at a swimming pool, you may also remember that it would have been almost impossible to communicate vocally with someone in that pool if the person was submerged. When you tried to yell at your friend from above the water, nearly all of the sound energy of your speech would have reflected off the surface of the water.

The cochlea is a fluid-filled cavity, and were it not for the presence of the middle ear mechanism, talking to each other would be like trying to talk to someone under water: The sound energy would reflect off the oval window because of the vast differences in the liquid and gaseous media of perilymph and air. Somewhere in our evolution a mechanism arose to improve our plight.

The middle ear mechanism is designed to increase the pressure approaching the cochlea, thereby overcoming the resistance to flow of energy, termed **impedance**. You will recall from Chapter 2 that **pressure** = **force**/**area**. That is, to increase pressure, you must either increase the force or decrease the area over which the force is being exerted. The middle ear mechanism uses the latter as the primary means of matching the impedance of the outer and inner ear. That is, the primary function of the middle ear is to match the impedance of two conductive systems, the outer ear and the cochlea.

The first mechanism of impedance matching is achieved through addressing the area parameter of the TM and the oval window. As mentioned earlier, pressure can be increased by decreasing the area over which force is distributed: A lightweight individual in a spike heel can do much more damage to floor tiles than a piano mover in sneakers. The TM has an effective area of about 55 mm², while the area of the oval window is about 3.2 mm², making the TM 17 times larger, depending on species size. Sound energy reaching the TM is "funneled" to the much smaller area of the oval window, so there is a gain of 17:1, which translates to an increase of about 25 dB.

The second impedance-matching function is achieved by a lever difference. The length of the manubrium is approximately 9 mm, while that of the long process of the stapes is about 7 mm, giving an overall gain of about 1.2. The lever effect arising from this gain is nearly 2 dB.

A third effect arises from the buckling of the TM. As it moves in response to sound, the TM buckles somewhat, such that the arm of the malleus moves a shorter distance than the surface of the TM. This results in a reduction in velocity of displacement of the malleus, with a resulting increase of force that provides a 4 to 6 dB increase in effective signal.

Combined, the area, lever, and buckling effects result in a signal gain of about 31 dB, from the TM to cochlea, depending on the stimulus frequency. Again, were the middle ear removed, a signal entering the EAM would have to be 31 dB more intense to be heard. This middle ear transformer action is very important to audition, and any process that reduces the effectiveness of this function (such as otitis media, otosclerosis, or glomus tumors) can have a serious impact on the conduction of sound to the inner ear.

In summary, the outer and middle ear serve as funneling and impedance-matching devices.

- The pinna funnels acoustical information to the external **auditory meatus** and aids in the **localization** of sound in space.
- The **resonant frequencies** of the pinna and the external auditory meatus are those of the important components of the speech signal, between 1500 and 8000 Hz.
- Resistance to the flow of energy is termed **impedance**.
- The middle ear mechanism is an **impedance-matching device**, increasing the pressure of a signal arriving at the cochlea.
- The **area ratio** between the tympanic membrane and the oval window provides a 25 dB gain.
- The **lever advantage** of the ossicles provides a 2 dB gain.
- The buckling effect provides a 4–6 dB gain.



INNER EAR FUNCTION

Vestibular Mechanism

The semicircular canals are uniquely designed to respond to rotatory movements of the body. By virtue of their orientation, each canal is at right angles to the other canals, so that all movements of the head can be mapped by combinations of outputs of the sensory components, the cristae ampulares. Activation of the sensory element arises from inertia: As your head rotates, the fluid in the semicircular canals tends to lag behind. The result of this is that the cilia are stimulated by relative movement of the fluid during rotation. The utricle and saccule sense acceleration of the head rather than rotation, during body or head tilting. Taken together, the vestibular mechanisms provide the major input to the proprioceptive system serving the sense of one's body in space. This information is integrated with joint sense, muscle spindle afferents, and visual input to form the perception of body position.

Auditory Mechanism: Mechanical Events

One simply must be awed by the cochlea. This structure would neatly fit on the eraser of a pencil, and the fluid within it would be but a drop on your table top. The structures are astoundingly small and delicate, and yet this mechanism, given some reasonable care, can serve a lifetime of hearing without appreciable degeneration. Admittedly, the highimpact noise of modern society takes a rapid toll on such a delicate

mechanism, but that is another story. Let us examine what is arguably the most amazing sensory system of the human body, the cochlea.

As we mentioned in the introduction to this chapter, the inner ear is responsible for performing spectral and temporal acoustic analyses of the incoming acoustical signal. By **spectral analysis**, we refer to the process of extracting or defining the various frequency components of a given signal. You will recall from our discussion in the End Note of Chapter 5 that frequency and intensity of vibration define the psychological correlates of "pitch" and "loudness." The cochlea is specifically designed to sort out the frequency components of an incoming signal, determine their amplitude, and even identify basic temporal aspects of that signal. These processes make up the first level of auditory processing of an acoustic signal. Subsequent processing occurs as the signal works its way rapidly along the auditory pathway, ultimately to the brain. To get a notion of how this happens, we need to consider the input to the cochlea.

As you remember, sound is a disturbance in air. The airborne disturbance causes the TM to move, and that movement is translated to the oval window. When the TM moves inward, the stapes footplate in the oval window also moves in; and when the TM moves out, so does the footplate. This movement is a direct analog to the compressions and rarefactions of sound, so that, for the most part, the complexities of sound are directly translated to the cochlear fluid medial to the stapes footplate.

When the stapes compresses the perilymph of the scala vestibuli, Reissner's membrane is distended toward the scala media, and the basilar membrane is distended toward the scala tympani. That is, a compression in the fluid of the scala vestibuli is translated directly to the basilar membrane. You will remember that the frequency of a sound is determined by the number of oscillations or vibrations per second. In this case, it is the number of oscillations of the TM-ossiclefootplate combination: A 100 Hz signal results in the footplate moving inward and outward 100 times per second, and that periodic vibration is translated to the basilar membrane, where it initiates a wave action known as the **traveling wave**.

Georg von Békésy discovered that the basilar membrane is particularly well designed to support wave action that directly corresponds to the frequency of vibration of the input sound. Specifically, when high-frequency sounds impinge on the inner ear, they cause vibration of the basilar membrane closer to the vestibule, the basal end of the cochlea. Low-frequency sounds result in a long traveling wave that reaches toward the apex, covering a greater distance along the basilar membrane. In this way, the traveling wave separates out the frequency components of complex sounds, because high-frequency sounds are processed in basal regions, whereas lowfrequency sounds are processed nearer the apex. When a sound has both high- and low-frequency components, those components are separated out and processed at their respective portions of the basilar membrane (see Figure 10-2).

Image not available due to copyright restrictions

If you have experienced an ocean beach, you will be familiar with wave action. Waves roll in from the ocean and swell to a large amplitude as they break on the beach. Although the analogy is not perfect, it may help you to recognize the driving force behind differentiating frequency components: The point of maximum amplitude excursion of the traveling wave on the basilar membrane is the primary point of neural excitation of the hair cells within the organ of Corti. Said another way, the traveling wave moves along the basilar membrane, growing and swelling as it travels, until it reaches a point of maximum growth. The wave very quickly damps down after that point, so there is only one truly *strong* point of disturbance from the traveling wave (see Figure 10-3). In this manner, the low-frequency sound discussed earlier will cause the traveling wave to "break" closer to the apex, and that place of maximum disturbance determines the frequency information that is transmitted to the brain.

Our understanding of the mechanism that determines where the point of maximum amplitude excursion occurs is another of von Békésy's legacies. Von Békésy fashioned instruments from exotic materials such as pig bristles to measure the stiffness of the basilar membrane. As stiffness increases, the natural frequency of vibration of a body increases. See the software auditory physiology lessons to test the effects of stiffness on the traveling wave. Von Békésy's pig bristle experiments revealed that the basal end of the basilar membrane is stiffer than the apical end, and that the stiffness decreases in a graded fashion from base to apex. (In fact, the cochlear duct is flaccid at its

Image not available due to copyright restrictions

most apical end, where it is not connected to the bony labyrinth, to form the helicotrema.) In addition, we know that as mass of a structure increases, its resonant frequency decreases. The basilar membrane becomes increasingly massive, from base to apex. Finally, the basilar membrane becomes progressively wider from base to apex. These three components—graded stiffness, graded mass, graded width—combine to make the basilar membrane an excellent frequency analyzer. Verification of the importance of these resonance characteristics is provided by the fact that the traveling wave can be stimulated in the absence of the middle ear mechanism (as in bone conduction testing of an individual without middle ear ossicles). No matter how the traveling wave is initiated, it *always* travels from base to apex, because of the impedance gradient of the basilar membrane.

Excitation of the hair cells occurs as the result of several interacting variables. First, the cilia of the outer hair cells are embedded within the tectorial membrane (see Figure 10-4). As the traveling wave moves along the basilar membrane, the hair cells are displaced relative to the tectorial membrane. This produces a **shearing action** that is, of course, greatest at the point of maximum perturbation of the basilar membrane.

Tonndorf (1958) and later Møller (1973) and Dallos (1973) described another mechanism that helps to explain how the inner hair cells are excited. Recall that the inner hair cells are not embedded in the tectorial membrane, so they are not subjected to the same forces as the outer hair cells. Further, their placement closer to the osseous spiral lamina gives them reduced opportunity to capitilize on shear. Rather, it appears that the inner hair cells depend on fluid movement of the endolymph to excite them. As the traveling wave moves along the basilar membrane, it effectively slides past the fluid molecules. Put another way, the fluid movement, just as grass in a river bed is drawn by the fluid flow. If you invoke the Bernoulli principle studied in Chapter 5, you will see the final stage of excitation. At the point of maximum excursion,

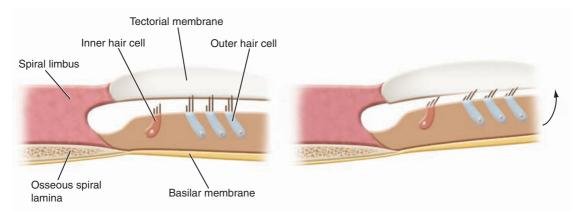

Figure 10-4. Schematic representation of shearing action of basilar membrane-tectorial membrane relationship.

Source: From "Transmission and Transduction in the Cochlea," by H. Davis, 1958, Laryngoscope, 68, pp. 359–382. Copyright John Wiley & Sons. Reprinted with permission

the basilar membrane is "humped" up, essentially protruding into the fluid stream. The Bernoulli principle states that at the constriction, velocity of fluid flow will increase. This disturbance at the point of maximum excitation causes a turbulence, which produces eddies or swirls of fluid molecules. In this way, the fluid is more turbulent at the point of maximum excitation, meaning that the hair cells are more likely to be excited at that point than at other, less turbulent locations.

Stimulation of the hair cell presents a paradox, however. A hair cell is stimulated when the cilia are bent in a direction away from the modiolus, but the traveling wave produces a disturbance that is apically directed along the length of the basilar membrane, at right angles to the pattern that excites the hair cell. This dilemma is easy to resolve, however. Remember that the basilar membrane is anchored to the spiral lamina. When the traveling wave perturbs the basilar membrane, the shearing action on the cilia is produced in the medial-proximal dimension because of the hingelike function of the lamina. Because of the nature of the traveling wave, the primary shear at the peak of the traveling wave is radial, as described, whereas the shear apical to the maximum of the wave is longitudinal, a direction that does not stimulate the hair cell (see Figure 10-5).

The hingelike arrangement of the basilar membrane and spiral limbus place the outer hair cells in a position to be activated by a lowerlevel stimulus than the inner hair cells. Thus, it appears that, at least for intensities less than 40 dB SPL, the outer hair cells are an important mechanism for coding intensity, although the inner hair cells are essential for frequency coding. Loss of outer hair cells does not result in complete loss of hearing, but rather elevation of the threshold of audition.

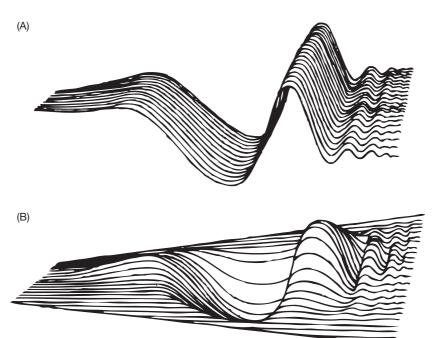

Figure 10-5. Traveling wave patterns. (A) Pattern of oscillation in absence of lateral restraints. (B) Pattern of vibration arising from stimulation, but accounting for lateral attachment of basilar membrane.

Source: Reprinted with permission from "Shearing Motion in Scala Media of Cochlear Models," by J. Tonndorf, 1960, Journal of the Acoustical Society of America, 32(2), p. 241. Copyright 1960 by American Institute of Physics.

Hair Cell Regeneration

Gene therapy is being developed to regenerate hair cells. We have known for a few years that avian hair cells regenerate, but only recently have researchers identified a means for regenerating hair cells in mammals. Izumikawa et al. (2005) genetically modified a cold virus and injected it into guinea pigs. Not only did new hair cells grow, but when the guinea pigs were tested using auditory brainstem responses, it was clear that the hair cells were working.



In summary, the basic cochlear function is awe-inspiring for a number of reasons:

- The inner ear is responsible for performing **spectral** (frequency) and temporal acoustic analyses of the incoming acoustical signal.
- Movement of the tympanic membrane is translated into an analogous movement of the stapes footplate and the fluid in the scala vestibuli.
- Compression of the fluid of the scala vestibuli is translated directly to the basilar membrane, and the disturbance at the basilar membrane initiates the **traveling wave**.
- The cochlea has a **tonotopic arrangement**, with high-frequency sounds resolved at the base and low-frequency sounds processed at the apex.
- The point of **maximum excursion** of the basilar membrane determines the frequency information transmitted to the brain.
- The traveling wave quickly **damps** after reaching its point of maximum excursion.
- The frequency analysis ability of the basilar membrane is determined by its graded **stiffness**, **thickness**, and **width**. The basilar membrane is stiffer, thinner, and narrower at the base than at the apex.
- Excitation of the **outer hair cells** occurs primarily as a result of the **shearing effect** on the cilia.
- Excitation of the **inner hair cells** is produced by the effect of **fluid flow** and **turbulence** of the endolymph.

Electrical Events

The cochlea is both a spectrum analyzer and a transducer. The mechanical properties of the components of the organ of Corti provide spectral analysis, and the stimulation of hair cells permits the mechanical energy arriving at the cochlea in the form of movement of the stapes footplate to be converted into electrochemical energy. As with any other neural component of the nervous system, the hair cells





Noise Pollution

Psychologically, auditory noise is anything that gets in the way of what we want to hear, the signal. Noise is more than a psychological phenomenon, however. Haralabidis et al. (2008) examined the effects of nighttime noise on individuals living near airports in Europe. When a subject heard noise at or above 35 dB HL the systolic blood pressure increased by 6.2 mmHg and diastolic pressure increased by 6.4 mmHg. The authors found that every 10 dB increase in noise during the night raised the likelihood of a person developing high blood pressure (hypertension) by 14%. The authors note that it is not just airplane noise, but even a loudly snoring partner can have the same effect. Considering that hypertension is one of the most significant predictors of stroke, it would do well to sleep in the quiet!

are designed to transmit information. When the basilar membrane is displaced toward the scala vestibuli, the hair cells are activated, whereas when the basilar membrane is displaced toward the scala tympani, electrical activity of the hair cell is inhibited. Stimulation of the hair cells results in four electrical potentials.

So how is it that an electrical event is initiated? The mechanism for initiating a response in the cochlea hinges, quite literally, on the sterocilia. You will recall from Chapter 9 that each hair cell is endowed with stereocilia. These cilia are linked together by means of molecules of fibrin, which provides a rigid connection between cilia. The core of each sterocilia is coated with a plasma membrane, and each cilia tapers down from top to bottom. That is to say, the cilia are markedly thinner near the hair cell, which gives them an ideal mechanism for pivoting. Each hair cell has a rudimentary kinocilum, which is a type of cilia.

In the resting state, about 15% of the ion channels are open at any time. When the cilia are pivoted toward the kinocilium, the hair cell depolarizes; when it is tilted away from the kinoclium, the hair cell is hyperpolarized (cannot fire). This depolarization produces a graded receptor potential that increases as the amplitude of the stimulus increases. Realize that this involves a rather small movement, in reality, because movement of 100 nm provides 90% of its dynamic range, while 0.3 nm worth of deflection is the threshold of hearing. A nanometer is 1 billionth of a meter (the hair on your head is about 10 μm wide, which is 10 millionths of a meter), so virtually the entire range of a hair cell involves movement that is 1/10000 of the width of a human hair. The scale of function in the cochlea is astounding.

Each hair cells has around 100 channels for ion transduction (approximately 1 per cilia): When the cilia are mechanically deflected, the channels are drawn open. The tip links on the cilia act like tiny springs that cause the ion channels to open rapidly. At the base of the hair cell is the active zone: The neurotransmitter glutamate is released here as a result of depolarization of the hair cell, and this is used as a signal to the VIII nerve fiber.

Resting Potentials

The **resting** or **standing potentials** are those voltage potential differences that can be measured from the cochlea at rest. Ions do not travel between the endolymphatic region (scala media) and those of the perilymph (scala tympani and scala vestibuli), and there are cochlear potential differences among those spaces. The scala vestibuli is slightly more positive than the scala tympani (about + 5 mV), but the scala media is considerably more positive (about + 80 mV). That is, the scala media has a constant positive potential (the **endocochlear potential**) relative to the scala tympani and scala vestibuli. There is evidence that the strong positive potential arises from active ion pumping by the stria vascularis (Pickles, 1988), and this notion is supported by evidence that the endocochlear potential is not found in the vestibular system endolymph. Another resting potential, the **intracellular resting potential**, is found within the hair cells. The potential difference between the endolymph and the intercellular potential of the hair cell is -70 mV relative to the endolymph, giving a very large 150 mV difference between the hair cells and the surrounding fluid.

Potentials Arising from Stimulation

Stimulation of the hair cells results in the generation of a number of potentials, although not all of them are thought to be important in auditory processing. The **cochlear microphonic** was once thought to be the "prime mover" of cochlear activity, and for good reason. Wever and Bray (1930) found that the cochlear microphonic recorded from a living cat's cochlea directly followed the speech signal (see Figure 10-6). It was felt that the potential was "microphonic" (like a microphone), directly responding to the input signal. They were correct at first blush: The potential *does* directly follow the movement of the basilar membrane, and it appears to be generated by the outer hair cells or current changes at the reticular lamina in the vicinity of the outer hair cells. Although microelectrode recording of

Image not available due to copyright restrictions

inner hair cell intracellular potentials shows an alternating current (AC) potential, the potential is not large enough to account for the microphonic. In any case, the cochlear microphonic is an AC potential that follows the movement of the input signal as it impinges upon the basilar membrane.

The **summating potential** is a sustained, direct current (DC) shift in the endocochlear potential that occurs upon stimulation of the organ of Corti by sound (see Figure 10-6). The inner hair cells are depolarized when stimulated by sound, and that results in reduced intracellular potential (a less negative potential). This potential difference between the hair cell and the endolymph may produce the summating potential. It is seen as a DC shift in electrical output that is maintained as long as an auditory stimulus is presented to the ear.

The whole-nerve action potential (also known as the compound **action potential**), abbreviated AP, arises directly from stimulation of a large number of hair cells simultaneously, eliciting nearly simultaneous individual action potentials in the VIII nerve, as discussed in Chapter 9. Measured extracochlearly, the whole-nerve action potential represents the sum of action potentials generated by stimulation of the hair cells. It is best elicited using clicks with broad spectral content rather than tones, although tones certainly can be used. The AP has two major negative components, N₁ and N₂, and the amplitude of the AP increases as the sound stimulus intensity increases. The individual action potential arising from stimulation of an individual VIII nerve fiber tells a very important story at the microscopic level. Looking at single-unit (single VIII nerve fiber) responses reveals that the cochlear mechanism has an extraordinarily fine ability to differentiate frequency components (frequency specificity), and by processing data from a large number of individual fibers we can learn a great deal about the coding of simple and complex stimuli by the auditory nervous system.

In summary, when the basilar membrane is displaced toward the scala vestibuli, the hair cells are activated, resulting in **electrical potentials**.

- **Resting** or **standing potentials** are those voltage potential differences that can be measured from the cochlea at rest.
- The scala vestibuli is 5 mV more positive than the scala tympani, but the scala media is 80 mV more positive.
- The **intracellular resting potential** within the hair cell reveals a potential difference between the endolymph and the hair cell of –70 mV, giving a 150 mV difference between the hair cells and the surrounding fluid.
- Stimulus-related potentials include the alternating current cochlear microphonic generated by the outer hair cells; the summating potential, a direct current shift in the endocochlear potential; and the whole-nerve action potential, arising directly from stimulation of a large number of hair cells simultaneously.

Neural Responses

There are two basic types of VIII nerve neurons: **low spontaneous rate** (high-threshold) and **high spontaneous rate** (low-threshold) fibers. High-threshold neurons require a higher level of stimulation to fire, respond to the higher end of our auditory range of signal intensity, and have little or no random background firing noise. Low-threshold fibers, in contrast, respond at very low signal intensities and display random firing even when no stimulus is present. Thus, it appears that the low-threshold neurons may be a mechanism for hearing sound at near-threshold levels, whereas high-threshold fibers may pick up where the low-threshold fibers stop, as the signal increases.

The background "chatter" of random firing poses some problems for examining neuron response, however. The task of neurophysiologists is to identify neuron responses related to a specific stimulus and to separate them from the background noise of random firing. Two basic techniques have evolved to manage that problem, and both have provided important clues to neural function. Let us look at these techniques and the results of their application.

Post-Stimulus Time (PST) Histograms

Histograms are a convenient method of looking at data that occur over time. When you are taking an anatomy exam, you know that the whole class does not finish at the same time. Rather, the first person may finish after 40 minutes, the next one at 43 minutes, then a couple more at 44 minutes, and so on. If you were interested in the modal finishing time for an exam, you could plot the elapsed test-taking time for each person in the form of a bar graph (histogram) and identify the point at which the greatest number of people left at the same time. You can also look at the response time of neurons the same way. Auditory physiologists record bursts of electrical activity of single neurons and plot their response. Because they know when the stimulus was presented (just as your instructor knows when the test started), the researcher can plot the responses relative to the onset of the stimulus—hence, poststimulus time (PST) histogram.

Because neurons are all-or-none devices, every unit response is equal to the next in intensity and duration. Thus, the only way neurons can provide differential response is by having different rates of firing. Single-unit neural information is conveyed in the timing of its response. If you were to record the spike-rate activity of a neuron that is firing randomly, in the absence of a stimulus, there would be no real dominant mode of activity; rather, the neural response would be spread fairly evenly over the entire recording period. If you were to record that activity in response to a tonal stimulus, you would get a response more like that of Figure 10-7. When an VIII nerve fiber responds to tonal stimulation, there is an initial burst of strong activity, followed by a decline to a plateau of discharge over the duration of the tone. When the tone is terminated, the response of the fiber drops to below baseline levels, rising up to the baseline "noise" level after recovery.

Figure 10-7. Schematic representation of post-stimulus time histogram for 3000 Hz, 4000 Hz, and 1000 Hz tones, as recorded from a nerve fiber with a characteristic frequency of 3000 Hz.

Source: Delmar/Cengage Learning

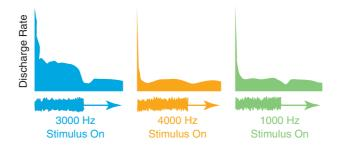

This fairly straightforward PST histogram has provided us with very important verification of the **frequency specificity**, the ability of the cochlea to differentiate different spectral components of a signal. Figure 10-7 displays a hypothetical array of spike rate PST histograms generated for the same neuron under different stimulus conditions. In this case, we have placed an electrode on a fiber serving the area of the cochlea in which 3000 Hz signals are processed. Look at the responses. When we deliver a 3000 Hz signal, the fiber has a strong response shortly after onset, with the characteristic plateau until the tone ends. Now see what happens when we present a 4000 Hz signal. The response is *much* weaker to that stimulation than it is to the 1000 Hz signal. As you know from the traveling wave theory, signals above 3000 Hz will not cause much disturbance on the basilar membrane at the 3000 Hz point. Likewise, the traveling wave must necessarily pass through the region of our electrode on its way to the 1000 Hz point (toward the apex, or low-frequency region), but the traveling wave has not gained much amplitude at that point so there is not much excitation. In other words, if we record the firing rate of a neuron, we can get a fair estimate of its **characteristic** or **best frequency**. The characteristic frequency (CF) of a neuron is the frequency to which it responds best. In the case shown in Figure 10-7, the CF of the neuron we were recording was 3000 Hz.

One goal of auditory physiology is to explain humans' extraordinary ability to discriminate signals in the frequency domain. Researchers who study auditory perceptual abilities as they relate to the physical mechanism (**psychoacousticians**) have found that, in general, humans can discriminate change in frequency of signals of about 1%. (Recognize that this gross generalization ignores differences in signal intensity, variations based on different stimulus frequency, signal duration, etc.) That is, if a 100 Hz tone is presented, you can hear the difference between it and a 102 Hz tone, an increase of 2%. The challenge to physiologists was to identify how the cochlea could produce such fine discriminations.

Figure 10-8 shows a "tuning curve" for a single-unit recording. A tuning curve is basically a composite of the responses of a single fiber at each frequency of presentation. To demonstrate this researchers placed an electrode on a neuron and presented different frequencies of stimulation. They then recorded the stimulus intensity at which the neuron began to fire in response to the stimulus (its threshold) and plotted that intensity. In Figure 10-8, you can see that the fiber was most

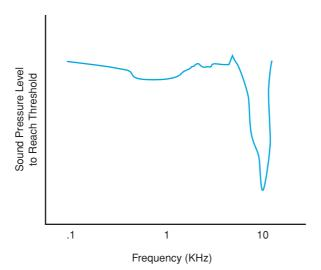

Figure 10-8. Schematic representation of tuning curve for VIII nerve fiber with characteristic frequency of 10000 Hz.

Source: Delmar/Cengage Learning

sensitive to the 10000 Hz signal. As the signal frequency decreased to 8000 Hz, the signal had to be of greater intensity to cause the neuron to fire. The signal at 5000 Hz had to be 60 dB stronger than that at the CF for that neuron, 10000 Hz.

This tuning curve is a measure of neural specificity in one sense, but probably as much a measure of basilar membrane response. The electrode is, in effect, measuring the activity at one point on the basilar membrane (10000 Hz, near the base), and the activity farther up the cochlea toward the apex has less and less effect on the neuron we are recording. *The sharper the tuning curve, the greater the frequency specificity of the basilar membrane*. Indeed, when Khanna and Leonard (1982) compared the tuning curves of the basilar membrane and the auditory nerve, they found that the two curves were quite similar. That is, the basilar membrane is a very finely tuned filter capable of fine differentiation.

What happens when the stimulation to the cochlea is more complex than a simple sinusoid curve? For instance, if a tone complex including 500 Hz, 1000 Hz, 1500 Hz, and 2000 Hz were presented to the ear, how would the cochlea and VIII nerve respond? Essentially, the nerve fibers with characteristic frequencies of the stimulus components (500 Hz, 1000 Hz, etc.) will respond, whereas those fibers with other CFs (i.e., 510 Hz, 511 Hz, 512 Hz, etc.) outside the range of direct stimulation will take much more stimulation to fire. You will notice that we judiciously avoided 505 Hz in our list of off-stimulus CF, because that difference is probably not discriminable. That is, the cochlea generally cannot differentiate a difference smaller than that, so the fibers at 502 Hz would respond the same as those at 500 Hz. To the brain, those two frequencies are indiscriminable.

The PST histogram provides excellent support for the **Place Theory of Hearing**, stating that the frequency resolution of the cochlea occurs as a result of place of stimulation by the traveling wave. The tonotopic array of the cochlea is clearly relayed to the auditory nervous system in the form of individual nerve fiber activation.

Firing rate is also used to encode **intensity of the stimulation** (see Figure 10-9). As the intensity of stimulation increases, the rate of firing increases, up to a point. Because neurons are limited by the refractory period, they typically cannot fire more than once per millisecond. The dynamic range for intensity that can be encoded in rate of firing is in the order of 30 to 40 dB, far too small for encoding of intensity. We are capable of differentiating a much greater range of intensities than this. Recall that different neurons have different thresholds of response (low- and high-threshold neurons). Apparently intensity is coded by using both types of neurons: Low-threshold neurons can process low-intensity signals, while high-threshold neurons carry the load of higher intensity sound. Taken together, they account for the dynamic range of hearing for intensity. Evidence from Kiang, Liberman, Sewell, and Guinan (1986) reveals that outer hair cells (OHCs) augment the function of the inner hair cells in frequency discrimination, as evidenced by a marked loss of tuning curve sharpness when the OHCs are traumatized.

The efferent system of the auditory mechanism has the effect of reducing neural response. When the crossed-olivocochlear and uncrossed-olivocochlear bundles are stimulated, the firing rate of neurons innervated by them is reduced dramatically. This has the effect of reducing response to unwanted information, perhaps permitting the nervous system to "focus" on a desired signal while damping the

Image not available due to copyright restrictions

response to noise. The efferent system also appears to have a role in frequency discrimination.

Interspike Interval (ISI) and Period Histograms

Although rate histograms reveal a great deal about how the cochlea and VIII nerve respond to sound, interspike interval (ISI) histograms provide details of the temporal structure of the VIII nerve response. With ISI histograms, the interval between successive firings of a neuron is measured and recorded. Figures 10-10 and 10-11 show "phase-locking" of a neuron to stimulation. The stimulus is a 812 Hz tone, and the period of vibration associated with a 812 Hz tone is approximately 1.2 ms. If you look closely at the response, you will recognize that the interval between the spikes of the histogram is 1.2 ms, the period of the tone. **Phase-locking** refers to the quality of a neuron wherein it responds to the period of the stimulus, in this case 1.2 ms. Because a neuron requires 1 ms to recover from depolarization, we should not expect to see phase-locking to signals above 1000 Hz (period = 1 ms), but we do see it. Phase-locking is seen in signals up to 5000 Hz, although this does not mean that the basic physiology of neural excitation should be redefined. The VIII nerve fiber responds to the phase of the signal, but not necessarily to every cycle of vibration.



Image not available due to copyright restrictions

As you can see in Figure 10-11, a fiber will respond when it is capable of responding, and it will respond at whole-number multiples of the period of excitation.

One can reorganize the interval histogram data by examining a period histogram. A **period histogram** displays the point in the cycle of vibration at which firing occurs (Figure 10-10). In this manner, the degree of phase-locking is represented in the major peak of the figure. As the signal increases, the histogram becomes more peaked, representing a greater degree of phase-locking.

It is clear from the interval and period histograms that temporal information of the waveform is preserved and potentially transmitted to the brain by the auditory nervous system. It appears that both place and temporal information are used in the coding of acoustical information, extracting important redundancy of information from the acoustical signal.

Frequency Selectivity

Earlier we talked about tuning curves and noted that they reflect specificity of response in the auditory system. The concept is this: If a tuning curve is sufficiently sharp, it will represent a great deal of selectivity on the basilar membrane. Think of a tuning curve as a very sharp pencil making a very thin line. That sharp, precise line is necessary for humans to be able to perceive minute differences between tones. As a matter of fact, we can perceive something in the order of a 1% change in frequency (i.e., we can hear the difference between 1000 Hz and 1010 Hz). The precision of the basilar membrane in frequency selectivity is reflected in the sharpness of the tuning curve.

Perception is actually a logarithm-based phenomenon: we can hear a 1 Hz difference at 100 Hz (1%) or a 10 Hz difference at 1000 Hz (1%) or a 100 Hz difference at 10000 Hz. The differential perception is a constant, but the number of cycles per second (Hz) has increased exponentially up the scale. Take a look at Figure 10-12 for the following discussion.

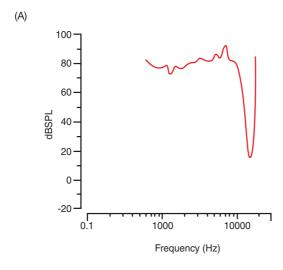

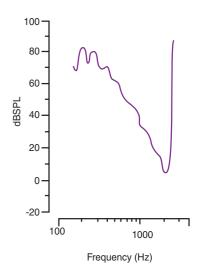

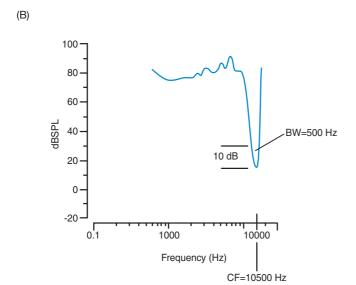

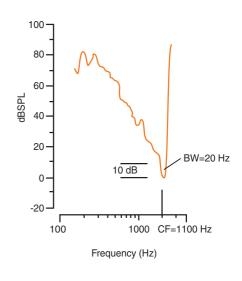

Figure 10-12. Plot of tuning curves from two different VIII nerve fibers, representing characteristic frequencies of 10500 Hz (left) and 1000 Hz (right). Note that the tuning curve on the left looks sharper. Calculation of Q_{10} (lower plots) reveals that the low-frequency fiber is, in reality, markedly more specific (sharper) than the high-frequency fiber, as indicated by the greater Q_{10} value.

Source: Derived from data of "Acoustic Trauma in Cats," by M. C. Liberman and N. Y. S. Kiang, 1978, Otolaryngica, Supplement 358, pp. 1–63. Reprinted with permission.

The top portion of Figure 10-12 shows a tuning curve of an VIII nerve fiber from an area of the basilar membrane that is centered at 11000 Hz. Next to it is a tuning curve that is centered at 1100 Hz. The 11000 Hz plot *looks* sharper than the bottom one, right? Looking at them you would hypothesize that the 11000 Hz plot has greater specificity. In order to actually compare these two, however, we must calculate a value known as Q_{10} , which is the ratio of the center frequency divided by the bandwidth $Q_{10} = cf/bw_{10db}$. Basically, we measure up 10 dB from the tip, and identify how wide the tuning curve is (bandwidth, in Hz). Then, we divide the bandwidth by the center frequency, in Hz. A higher number indicates sharper tuning. Now look at the derivation of Q_{10} for these same plots.

Calculation for the Q_{10} for the 11000 Hz fiber is as follows:

 $Q_{10} = cf/bw$ $Q_{10} = 10500/500$ $Q_{10} = 21$

Calculation of Q_{10} for the 1100 Hz fiber is as follows:

 $Q_{10} = cf/bw$ $Q_{10} = 1100/20$ $Q_{10} = 55$

Clearly, the lower-frequency fiber is sharper than the highfrequency fiber, when you compare its precision using the Q_{10} . There is critical benefit to performing this "normalizing" process when examining tuning curves of fibers or the basilar membrane. The Q_{10} allows us to put all tuning curves on common footing and to compare their sharpness relative to their response region.

In summary, there are two basic types of VIII nerve neurons, and specific techniques have been developed for assessing their function.

- **High-threshold neurons** require a higher intensity and encompass the higher end of our auditory range of signal intensity.
- Low-threshold fibers respond at very low signal levels and display random firing even when no stimulus is present.
- Low-threshold neurons may process near-threshold sounds, whereas high-threshold fibers process higher level sounds.
- **Frequency specificity** is the ability of the cochlea to differentiate the spectral components of a signal.
- Frequency specificity is reflected in the sharpness of the tuning curve. Humans can perceive a change in frequency of approximately 1%.
- Post-stimulus time histograms are plots of neural response relative to the onset of a stimulus.
- The **characteristic** or **best frequency** of a neuron is the frequency to which it responds best.
- A **tuning curve** is a composite of the responses of a single fiber at each frequency of presentation.

- \bullet Q₁₀ is a derived ratio that allows comparison of the sharpness of tuning curves all along the basilar membrane. Higher numbers for Q_{10} indicate sharper tuning curves.
- The sharper the tuning curve, the greater the frequency specificity of the basilar membrane.
- The **tonotopic array** of the cochlea is clearly relayed to the auditory nervous system in the form of individual nerve fiber activation.
- As the intensity of stimulation increases, rate of firing increases.
- When the crossed-olivocochlear and uncrossed-olivocochlear **bundles** are stimulated, the firing rate of neurons innervated by them is reduced dramatically.
- **Interspike interval histograms** record the interval between successive firings of a neuron, revealing phase-locking of neurons to stimulus period.

Auditory Pathway Responses

The cochlea and VIII nerve represent only the first stage of information extraction of an auditory signal. Temporal and tonotopically arrayed information is passed to progressively higher centers for further extraction of information (see Figure 10-13).

Cochlear Nucleus

At the first way station in the auditory pathway, the cochlear nucleus (CN), tonotopic representation is readily observable in tuning curves. There is evidence that significant signal processing occurs at this level of the brainstem.

Pfeiffer (1966) demonstrated at least six different neural responses to auditory stimulation, in contrast to the single-unit response seen at the VIII nerve level (see Figure 10-14). **Primary-like** responses are the firing patterns that most resemble VIII nerve responses. These responses appear to arise from bushy cells in the CN and will have identical rate functions, intensity responses, spontaneous activity, and Q_{10} values as the VIII nerve fibers they reflect. Some neurons exhibit **onset** responses, in which there is an initial response to onset of a stimulus, followed by silence. These responses will have a sharp peak at the onset of a stimulus, and then simply stop firing. They are found throughout the CN and appear to arise from octopus cells. [They have a smaller Q_{10} than other responses] in the cochlear nucleus (wider tuning curves), and this may represent some sort of summative function. Remember, a wider tuning curve reflects <u>less</u> specificity, and in this case that could mean that the fiber being measured is responding to multiple areas of the basilar membrane. **Chopper** responses do not seem to be related to stimulus frequency, but appear to have a periodic, chopped temporal pattern as long as a tone is present. Chopper response is marked by repeated firing when stimulated by a tone. These responses are strongest in the PVCN

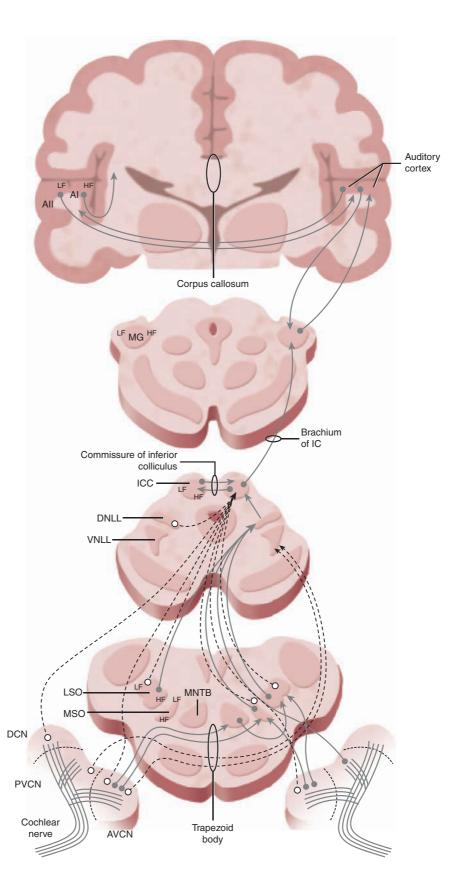

Figure 10-13. Schematic representation of auditory pathway in humans. [After Møller, 2003.] Note the following: DCN = dorsal cochlear nucleus; AVCN = anteroventral cochlear nucleus; PVCN = posteroventral cochlear nucleus; LSO = lateral superior olive; and MSO = medial superior olive.

Source: Delmar/Cengage Learning

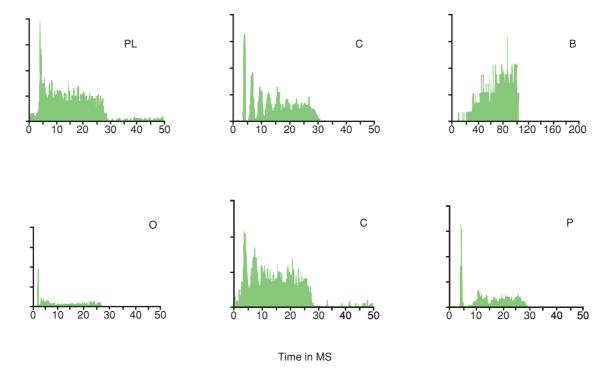

Figure 10-14. Peristimulus time histograms showing response characteristics of cochlear nucleus. Note that PL = Primary Like; O = Onset type; C = Chopper type

Source: From "The Use of Intracellular Techniques in the Study of the Cochlear Nucleus," by W. S. Rhode, 1985, by Journal of the Acoustic Society of America, 78(1), p. 321. Copyright 1985 by Acoustical Society of America. Reprinted with permission.

and DCN, although they can be found throughout the CN. They do not seem to be related to any particular cell type, and their firing rate is not really related to the period of the stimulus. It would appear that these chopper cells most likely have numerous inputs and simply move through a "fire-shutdown-fire" cycle as long as they are stimulated. **Pausers**, found in the dorsal cochlear nucleus, take a little longer to respond than other neurons: If the signal is of higher intensity, the pauser has an initial on-response, is quiet, and then responds with a low-level firing rate throughout stimulation. Pausers are found mostly in the DCN and appear to arise from fusiform cells. They respond to complex stimuli and most likely represent some form of processing of complex acoustic features. **Buildup** neurons slowly increase their firing rate through the initial stages of firing.

These complex responses reflect not only different cell types within the CN but also interactions among neurons. Although all these responses may be seen in different neurons in response to the same tonal stimulus, it would be unwise to assume that they are *simply* responses to stimulation. They are most certainly the result of complex interaction and neural processing.

Complex Interaction Within the Cochlear Nucleus. The basic neuron response types that we have just discussed have another layer of complexity we should mention. There are at least four basic types of

inhibition found within the CN, which is absent in the VIII nerve that feeds it (remember that the VIII nerve does not have inhibition).

In Type II and III inhibitory patterns one sees a rather standard tuning curve configuration in response to stimulation, but there are also inhibitory sidebands above and below the characteristic frequency. Response to a signal presented at CF is greatly sharpened if there is stimulation in the sideband, apparently by damping the off-frequency information. These fibers typically do not have spontaneous activity, so they are strictly stimulus bound.

Type IV and V fibers are almost completely inhibitory, arising from the DCN. That is to say, if they receive stimulation, they terminate output. Generally, there is less inhibition in the AVCN, and the most inhibition is found in the DCN. Indeed, it appears that fibers in the AVCN inhibit responses from the DCN. The AVCN and PVCN provide an exact, unadulterated copy of the VIII nerve response to the olivary complex (to be discussed) for the purpose of localization of sound in space, and it appears that the DCN is responsible for performing complex acoustic analysis and forwarding that information to higher brainstem and cortical centers.

There are some other atypical responses found at the level of the CN. Pausers and buildup neurons show a specifically different response to signals that sweep up in frequency versus those sweeping down. That is to say, frequency modulation is a specific feature detected by these neurons: Some will be highly specific to up-sweep and "blind" to downsweep, while others are specific to down-sweep and do not respond to up-sweep. This response corresponds quite well to characteristics found in the speech signal in transitions from consonants to vowels.

Similarly, some neurons are responsive to minute changes in intensity (as in pulsing intensity), producing very large responses to small changes. Møller posits that this sensitivity to pulsatile changes reflects a means of identifying the envelope of a signal, which is critical for the identification of syllable boundaries.

Superior Olivary Complex

The superior olivary complex (SOC) is the first site of binaural interaction, receiving information from the cochlear nuclei of both ears, and is specialized for localization of sound in space. There are three outputs from the CN and two of these pathways go to the olivary complex. The dorsal stria arises from the DCN and bypasses the olivary complex. The ventral stria is made up of responses from the AVCN and PVCN, and the intermediate stria arises from the PVCN, and both of these are shunted directly to the olivary complex.

The lateral superior olive (LSO) receives high-frequency information from the ipsilateral cochlear nucleus, and the medial superior olive (MSO) receives low-frequency information. When the LSO is provided with ipsilateral (same side) stimulation, the response is entirely excitatory. The tuning curves look like VIII nerve fibers, with thresholds in the 10–20 dB SPL range. When the neurons are stimulated by contralateral (other side) signals, the response is entirely inhibitory, and these fibers are referred to as E-I (excitatory-inhibitory).

In this way, the LSO responds to differences in intensity between the two ears. A difference in intensity between the two ears is heard when one sound has to pass around the head to reach the other ear. When the signals are high in frequency (above about 1500 Hz), there is a "head shadow" because the wavelength is too short to effectively bend around the head. The result is that a signal presented to the left ear will be louder than that presented to the right ear, and your LSO will process that difference as "location in space."

In sharp contrast to the LSO, the medial superior olive (MSO) receives 6 input from the AVCN for both ears. It is worth remembering that the MSO receives a very "clean" copy of the auditory signal from the AVCN, and that copy arrives quickly since there are not any way stations between the CN and the MSO. The MSO responds to low-frequency sounds (below about 1500 Hz), being particularly tuned to timing differences in the waveforms presented to each ear. A difference in timing at low frequencies results in a phase difference between signals from the two ears. Essentially, the cells of the MSO are sensitive to the interaural delay time, which is the time difference between the two ears. That time lag is mapped by the MSO as point in space and allows us to localize sounds quite accurately. In fact, the cells of the MSO have a "characteristic delay," similar to the characteristic frequency seen in other cells. This means that each cell is tuned to a specific time delay between the two ears. Most of the cells of the MSO are excited by signals from either ear (EE, Excitatory–Excitatory). All cells of the MSO are binaural in nature, meaning they respond to sound from either ear. Therefore, it can be seen that two basic responses occur within the SOC. Contralateral stimulation (stimulation of the ear opposite the side of the SOC being studied) by high-frequency information results in excitation of the **lateral superior olive** (LSO, or S-segment) that is directly related to stimulus intensity. These so-called **E-E** (excitatoryexcitatory) responses provide a means of comparing the intensity of a signal on one side of the head with that on the other side. In the **medial superior olive** (MSO), when low-frequency tones are presented, an E-I (excitatory-inhibitory) response occurs, wherein contralateral input excites neurons and ipsilateral stimulation causes inhibition of neurons. Said another way, a low-frequency signal arriving at the left ear causes excitation of the right-side MSO, while inhibiting the left-side MSO. In addition, some cells in the MSO respond to a characteristic delay in arrival time, so that the MSO detects minute changes in arrival time of a sound between the two ears. This **interaural phase (time) difference** is the primary mechanism for localization of low-frequency sounds in space; the **interaural intensity difference** is the primary means of localization of high-frequency sound in space. The neurons responding to specific characteristics or features of the stimulus are termed **feature detectors**. That is, they respond to specific features of the stimulus (e.g., interaural phase differences), extract that information from the signal, and convey the results of analysis to the cerebral cortex. In this way the complex acoustic signal can be broken into some subset of characteristics. Indeed, the different responses at the CN (e.g., pauser and onset-response) most likely represent the second level of feature extraction, the first level being at the cochlea.



Echolocation

Animal sonar systems have been examined extensively for over 40 years, including those in dolphins, whales, and bats. Over 800 species of bats have evolved a means of producing high-frequency (as high as 120 kHz) sounds that bounce off of objects. The reflected sound is received as an auditory echo that is processed by the SOC to determine the spatial location of the object from which the echo was derived. When bats are flying toward an object that is getting closer, the frequency of the reflected sound will shift up (Doppler shift), resulting in a higher-frequency signal being received. This tells the bat that the object of its affection (perhaps a moth) is getting closer and may be available soon for a snack. If the object is moving away from the bat at a faster speed than the bat is flying, the frequency will shift down. Of course moths and other insects have developed countermeasures. Moths that are preyed upon by bats have developed auditory neurons specifically tuned to the frequency of the bat's sonar, so that when they are "pinged" by a bat's echolocation system they will go into a free-fall that foils the bat's predictions. Other moths will flutter their wings chaotically or fly upward in a spiral to defeat the sonar. Ah, nature!

Inferior Colliculus

The inferior colliculus (IC) receives bilateral innervation from the LSO, as well as indirect input from the CN via the lateral lemniscus. A wide range of responses is apparent at the IC, including those of neurons with sharp frequency tuning curves, inhibitory responses, onset and pauser responses, and intensity-sensitive units. Some neurons are sensitive to interaural time and intensity differences, apparently used for a localization function similar to the SOC. It appears that the IC may be the site at which frequency information from the CN discarded through localization processing at the SOC can be recombined with phase and intensity information.

Responses within the IC are wide-ranging. Cells of the IC have characteristic frequencies with tuning curves, but the range of sharpness (Q_{10}) of the tuning curves is dramatic, being between 25 to 40, among the best in the auditory nervous system. There are also broad tuning curves with very wide bandwidths.

Rate responses are also widely varied in the IC. About half of the cells of the IC show a monotonic rate-intensity response, which means that as intensity increases, rate increases in proportion. The other half are nonmonotonic, which is to say that the response is not a linear function of the stimulus. In fact, as intensity increases many of the neurons change from primary-type response to pauser responses, and even to onset responses, ultimately ending in chopper responses. Some of these neurons are also highly responsive to signals sweeping either up in frequency or down in frequency (but not both), similar to those signals found in the frequency transitions of speech. Neurons of the IC are generally responsive to contralateral stimulation and appear to map auditory information based on interaural timing difference, similar to the MSO, but there are also neurons sensitive to intensity differences, similar to the LSO. This implicates the MSO strongly as a mechanism for localization, but it also serves as an area of intersensory interaction.

Medial Geniculate Body

The medial geniculate body (MGB) is a relay point to the thalamus, the final sensory way station of the brainstem. The ventral portion of the MGB projects information directly to the primary auditory reception area of the temporal lobe, the medial portion projects to other regions of the temporal lobe, and the dorsal portion projects information to association regions of the cerebrum. Although a distinct tonotopic arrangement is apparent even at this level, a complex interaction of response types is also apparent. Surprisingly, these include neurons responsive to minute interaural intensity differences, much like the SOC and IC.

The MGB shows sharp tuning curves similar to those of the VIII nerve fibers. Responses of the MGB neurons include onset responses, as well as sustained excitatory responses. Most neurons within the MGB respond to stimuli from both ears and have nonmonotonic rate-intensity functions. Some of the neurons of the MGB respond to intensity differences much as the LSO does, and, in fact, some neurons are so sensitive to interaural intensity difference that they reach 80% of their response rate with as little as 2 dB difference between the ears.

Cerebral Cortex

The cerebral cortex receives input primarily from the contralateral ear via the ipsilateral MGB. A full tonotopic map is found at the primary reception area of the temporal lobe, Heschl's gyrus. In addition, the auditory reception area is organized in columns, with each column having similar CFs, but different tuning curve widths. Further, different neurons within the columns respond to different stimulus parameters, such as frequency up-glides, down-glides, intensity up- and intensity down-glides, and so on. It is clear that the neurons of the cerebral cortex use the ipsilateral and contralateral temporal and spectral information extracted at earlier processing stages for identification of the features of speech. For example, neurons that are sensitive to frequency up-glides would be very useful in encoding information concerning formant frequency transitions, whereas the vocal fundamental frequency would be readily coded from the temporal information arising from the phase-locking at the cochlear level and presented, intact, to the cortex.

The brainstem is clearly responsible for initial coding of the neural signal representing the auditory stimulus, but there remain significant challenges to understanding the true mechanism involved in that coding. Work by Gollisch and Meister (2008) with the visual system revealed that the initial spike latencies of the retinal ganglion cells provided very clear spatial coding, despite the rapidly changing nature of the visual system as a result of saccadic eye movements. This unexpected coding mechanism from bipolar cells, in a system that has the benefit of longer sensory memory (i.e., afterimage), may provide a fruitful research path for the auditory system.

While quite complex and daunting, the auditory pathway is simple when compared with the cerebral cortex. Take a look at Figure 10-15. This is an elaborated illustration of the auditory pathway from Kaas and Hackett (2000), taking into consideration the known direct pathways for audition (we have not mentioned the indirect pathways yet).



The area to focus on in this diagram is the top four or so layers. The lower areas, from the cochlea up through the thalamus, are quite familiar to you by now. The representation of Heschl's gyrus may be new to you, so let's discuss that a bit before we talk about physiology.

Typically, we state that Heschl's gyrus is located in the superior aspect of the temporal lobe, at the Sylvian fissure. Brodmann actually described the superior temporal gyrus (STG) as consisting of four distinct regions, based on cell type: areas 22 (most of the lateral surface of the STG), 41 (typically considered to be Heschl's gyrus), 42 (lateral to Heschl's gyrus, being a higher processing region), and area 52 on the medial and, typically, hidden surface of the STG. As you can see from Figure 10-16, if one pulls the temporal lobe out and rotates it out a bit, areas 41, 42, and 52 are revealed in more detail. Now look at Figure 10.16C. This view is of the temporal lobe from above after the frontal and parietal lobes have been partially sectioned (operculum removed), revealing the true identity of Heschl's gyrus. Note the medial prominence of Heschl's, as well as two other important landmarks: planum temporale and planum polare. Planum temporale is posterior to Heschl's gyrus, while planum polare is anterior to it, representing the temporal pole. We will have more to say about these in a moment.

Kaas and Hackett (2000) have laid to rest the notion that the auditory cortex consists of a simple receptive zone and an adjacent higher-order processing area. Instead, the auditory cortex is seen as consisting of a medially placed core, a more distal belt, and a surrounding parabelt (see Figure 10-15 and 10-16). A great deal of research has elaborated its function in primates, and some research has elucidated its function in humans.

First, look at the elaboration of the receptive region (Figure 10-15B). This receptive region consists of the core, belt, and parabelt.

Core. The core in this figure is represented by areas A1, R, and RT, and makes up most of Heschl's gyrus in humans. The classical notion of auditory reception is represented by A1. Notice that the tonotopic relationship that we have been observing throughout the auditory pathway is retained, by the designation "L-H" for low-high. Low frequency processed on A1 is in the distal or rostral end of the area, while high frequencies are processed more medially (closer to Wernicke's area). To the left of A1 is the Rostral portion of the core (R): Notice that the tonotopic array is reversed for this portion of the core, so that the high frequencies are processed closer to the temporal pole (anterior aspect). Finally, the rostrotemporal (RT) portion of the core appears to have the tonotopic relationship seen in A1. Essentially then, auditory information arises at this core region in one or more of these three locations. All three of them appear to receive input from the MGB.

Belt. The belt is a 2–3 mm region consisting of eight areas surrounding the core. The names simply represent the location of the region. Neurons in the caudomedial region (CM) have some identifiable CFs, but do not really respond well to tones. Note that it also displays a tonotopic processing scheme but is reversed relative to its neighbor, A1. Neurons in the CM respond not only to auditory information but also to somatosenory stimulation of the neck and head. The caudolateral



region (CL, labeled CC in the figure) has the same tonotopic array as the CM, but responds generally better to high-frequency information. It appears to be sensitive to the location of sound in space. The mediolateral region (ML) is also tonotopically arrayed, but parallel to A1. The ML is strongly linked with A1, but only weakly linked with the rostral core (R). The ML projects its output to the area 46 of the frontal lobe, an area involved in visual processing. It receives its input from the MGB, importantly from the pulvinar nucleus, which is involved in language processing. It also receives input from the supergeniculate limitans nucleus of the thalamus. The middle medial region (MM) is not really well defined but appears to represent the A1 portion of the core. Output of the MM is to the rostral parabelt and then to the frontal eye region (8) of the cortex, just as with the ML.

The anterior lateral (AL) region (indicated as RL in this figure) has broadly tuned neurons that respond to tones and has a general tonotopicity. The AL region has a special function: It is responsive to tones, but it is more responsive to complex signals. In fact, it is specifically responsive to species-specific calls. For the macaque monkey, it would be most responsive to macaque calling. For the human it is most responsive to human speech. Significantly, it is not particularly involved in the location of the calls, but their nature. In fact, Petkov et al. (2008) found that this area in macaque monkeys can differentiate different macaque voices. The AL region is densely connected with the R of the core, and less so with A1. The input of this region is from the posteromedial portion of the thalamus, including the nucleus limitans, medial portion of the MGB, and dorsal portion of the MGB. It projects to the visual region (46) and polysensory region (12) of the frontal lobe.

The rostromedial portion of the belt (RM) appears to be important for both identification and localization of a sound. It communicates with the AL and ML of the belt, and has stronger connection with the R of the core than with A1. The RM region also projects to the parabelt region (to be discussed). The rostromedial (RTM) and lateral rostrotemporal regions (LRT) both project to the rostral parabelt (RPB) of the parabelt.

Parabelt. The parabelt region is lateral to the belt and makes up the third level of processing of the input auditory signal at the reception area. The parabelt is closely linked to the belt. It appears that the RPB is most closely interconnected with the rostral belt, and the caudal parabelt (CPB) is most closely connected with the caudal portion of the belt. The parabelt appears to receive its input from disparate regions of the thalamus, including the dorsal and medial portions of the MGB, suprageniculate nucleus, nucleus limitans, and the posteromedial nucleus. The parabelt projects to area 8 of the frontal lobe, responsible for some high-level visual processing, and may assist in directing vision toward an auditory stimulus. It also projects to area 46 of the frontal lobe, which appears to be an important region for visual-spatial memory processing. The RPB also connects with area 10, which is part of the orbital portion of the cortex. This area appears to be important for the integration of visual and auditory information. The RPB is also responsive to species-specific vocalization (i.e., in humans it is responsive to the human voice), so this

region may be involved in identifying the nature of sounds, perhaps helping to define them as linguistic in nature.

It is important to realize that all of the core, belt, and parabelt project to other regions of the temporal lobe. If you once again look at the pathways of Figure 10-15, you will see rich connections running from the core, belt, and parabelt to the rest of the superior temporal gyrus, the superior temporal sulcus, and the temporaparietal region.

Highest-level processing. The highest level of auditory processing occurs throughout the rest of the superior temporal gyrus (STG) and the superior temporal sulcus (STS), as well as the temporo-parieto-occipital association area (the area that includes Wernicke's area in humans). Auditory processing is also performed in the prefrontal and orbital regions of the brain, as well as in the temporal pole (anterior temporal lobe). The middle temporal gyrus, just inferior to the STG, is activated more by the recognition of a stimulus than by its location. In nonhumans, the left auditory cortex is necessary for discriminating species-specific vocalizations.

It appears that A1 and the lateral belt region of humans are sensitive to human voices. Physiological studies reveal that the largest responses to human vocalizations are in the superior temporal sulcus, and the responses are strongest when the speech is true as opposed to scrambled. This implies that it is not simply the acoustic elements that are triggering a response, but rather the acoustic elements of a meaningful stimulus. In macaque monkeys this function is lateralized to the left hemisphere, just as it is in humans. The left hemisphere response to speech by humans is very robust in the left planum temporale, medial to the core.

There are other, noncortical processing sites as well for auditory stimuli. The cerebellum has been implicated as a contributor to the millisecond level timing required for speech processing. We have already discussed the role of the SOC and IC of the brainstem for localization of sound in space, but it appears that an intact cortex is a requirement for adequate localization function. Unilateral lesion of the cerebral cortex will cause severe localization deficit. We already know that the superior colliculus has a very well-defined map of the external visual space it processes, and that map is integrated with auditory information so that an auditory-visual map is developed. Is there such a map in the cerebrum for auditory stimuli? That remains to be seen. It does appear that there are two paths taken by stimuli relative to localization and identification. One stream of information courses from the thalamus to A1, and it seems specialized for identification of a stimulus. A posterior stream appears to process the localization information.

A dual stream model of speech processing posits that auditory information arises bilaterally at the STS and STG, where spectral and temporal information are defined. This information is delivered to the phonological processing center in the middle and posterior STS. At that point the information is sent to the dorsal and ventral streams. The dorsal stream information, which is strongly left-hemisphere dominated, is translated to the left parietal-temporal junction at the Sylvian fissure (corresponding to Wernicke's area of the temporal lobe and the supramarginal gyrus of the parietal lobe), and subsequently to the area around (and including) Broca's area and the anterior insula.

This dorsal stream also projects information to the supplementary motor area. Conceptually, this dorsal stream dominates the motor patterning associated with articulatory production. The ventral stream similarly arises from the STG and STS (and perhaps the middle temporal gyrus) and is also projected bilaterally to the middle and posterior STS. The ventral stream is much more bilateral, projecting to the middle temporal gyrus and anterior portion of the inferior temporal sulcus to lexical processing areas. This allows phonological information to combine with areas related to word meaning bilaterally, and appears to be essential for processing speech (Hickock & Poeppel, 2007). As you can see from Figure 10-17,

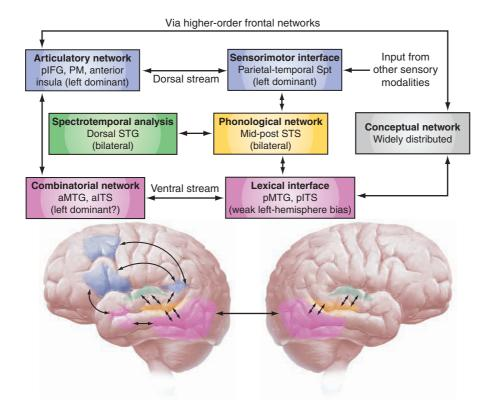

Figure 10-17. Graphic illustration of the proposed pathways of the dual stream model of auditory processing. Hickock and Poeppel propose stages of speech processing as follows. Speech information arises at area 41 (bilateral Heschl's gyrus, superior temporal sulcus, green) where spectral and temporal analysis occurs in both hemispheres. Bilateral phonological processing (yellow, probably dominated by left-hemisphere function) occurs in the superior temporal sulcus (middle and posterior). The flow of processing divides into ventral (pink) and dorsal (blue) streams. The left-hemisphere dorsal stream maps the phonological representations to articulatory processing regions (peri-Broca's region and supplementary motor area, left hemisphere). The ventral pathway maps phonological representations to linguistic or lexical processing regions (region around Spt, the parietal-temporal boundary of the Sylvian fissure, particularly adjacent to and including Wernicke's area and inferior temporal lobes). This area synthesizes sensory and motor information related to language. Based on figure, data, and description of Hickcok and Poeppel (2007). Redrawn by permission. Note: STS = superior temporal sulcus, STG = superior temporal gyrus, aITS = anterior inferior temporal sulcus, aMTG = anterior middle temporal gyrus, pIFG = posterior inferior frontal gyrus, PM = premotor region. Spt = sylvian fissure at parietal-temporal lobe boundary (near Wernicke's area).

the strongly left-hemisphere dorsal stream is involved in translating the speech acoustics into spatial articulatory representations within the frontal lobe, and is involved in a type of auditory-to-motor transformation. Hickcok and Poeppel posit that speech perception is processed by the dorsal stream, but speech <u>recognition</u> involves the ventral system. The dorsal stream (speech perception) is a left-hemisphere function, but the ventral stream is bilaterally represented (speech recognition).

According to this dual-stream model, the auditory cortex first performs a spectral or temporal analysis bilaterally, by means of the core, belt, and parabelt. The middle and posterior aspects of the bilateral superior temporal sulcus is involved in phonological processing and phonological representation. From there the dorsal stream converts the phonological and sensory information into linguistically meaningful units (lexicon). The dorsal stream may or may not be involved in spatial processing of speech information but certainly appears to be important for mapping linguistic information to the motor system.

In summary, the cortical processing of stimuli is complex but becoming more apparent. There are at least three locations that receive direct input from the thalamus, and projections from these regions reach frontal, temporal, and parietal lobes of the cerebrum. The core consists of three regions with their own tonotopic maps. The belt is made up of at least eight regions, all of which have unique response characteristics. The parabelt region is the highest-input processing region, projecting to other levels of the cortex. The belt and parabelt appear to be critical for recognition of species specific calls, as well as for localization of sound in space. They also appear to be important for the identification of the nature of a sound, and perhaps the identification of a sound as speech versus nonspeech. Information is projected to an area of the STS that processes phonological information. A dorsal stream projects to motor planning areas and is involved in speech perception, while a ventral stream projects to lexical regions for speech recognition.

The auditory nervous system is a complex processor of sound that defies simplistic description. The audiologist and speech-language pathologist must recognize that this most astounding of the sensory systems provides the raw material for the development of speech and language.

Temporal and tonotopically arrayed information is passed to progressively higher centers for further extraction of information.

- At the **cochlear nucleus**, tonotopic representation is readily observable in **tuning curves**.
- **Primary-like** responses are the firing patterns that most resemble VIII nerve responses.
- **Onset** responses are those in which there is an initial response to the onset of a stimulus followed by silence.
- **Chopper** responses do not appear related to stimulus frequency but have a periodic, chopped temporal pattern as long as a tone is present.
- **Pausers** take longer to respond than other neurons, having an initial on-response for strong stimuli.

- Q_{10} of neurons in the inferior colliculus (IC) are the highest of the auditory nervous system.
- Rate-intensity functions show both linear and nonlinear responses in the IC.
- Neurons show a wide range of responses to auditory stimuli, including chopper and onset, and some neurons are sensitive to either up-sweep or down-sweep of signals.
- Neurons of the IC are sensitive to interaural intensity and timing differences.
- Neurons in the medial geniculate body (MGB) are responsive to input from both ears, and some are very sensitive to minute differences in interaural intensity.
- Buildup responses slowly increase in firing rate through the initial stages of depolarization.
- The superior olivary complex is the primary site of **localization** of sound in space.
- **Contralateral stimulation** of the SOC by high-frequency information results in excitation related to stimulus intensity.
- Low-frequency stimuli presented binaurally to the SOC are processed in interaural time difference detection.
- A wide array of responses is seen at the **inferior colliculus**, including inhibitory responses, onset and pauser responses, intensity-sensitive units, and interaural time-sensitive and intensity-sensitive responses.
- The **medial geniculate body** is a relay point to the thalamus.
- The cerebral cortex receives input primarily from the contralateral ear via the ipsilateral MGB.
- A full **tonotopic map** on the cortex may be seen at the primary reception area, Heschl's gyrus.
- The auditory reception area is organized in columns, with each column having a similar CF.
- Different neurons within the columns respond to different stimulus parameters, such as frequency up-glides, down-glides, intensity up- and down-glides, and so on.
- The Brodmann map of the superior temporal gyrus includes elaboration of the areas known as Heschl's gyrus.
- The auditory pathway is an elaborate set of connections that allows multiple inputs to the auditory reception area of the cerebral cortex.
- The auditory reception area consists of a three-part core, eightpart belt region, and a two-part parabelt. These areas are richly interconnected and provide the initial cortical level auditory processing.
- The parabelt region projects specifically to other areas of the cerebral cortex, particularly the temporal, frontal, and parietal lobes.

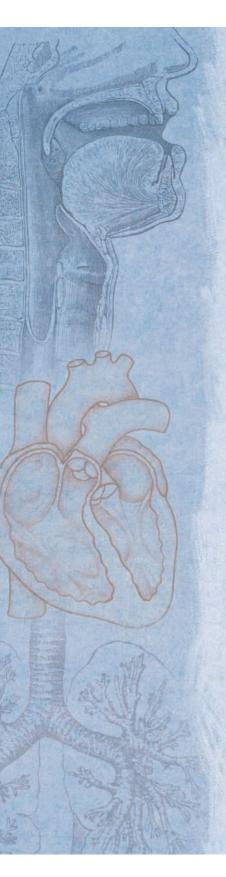

CHAPTER SUMMARY

The outer and middle ears serve as funneling and impedance-matching devices. The pinna funnels acoustical information to the external auditory meatus and aids in localization of sound in space. Resistance to the flow of energy is termed **impedance**. The middle ear plays the role of an **impedance-matching device**, increasing the pressure of a signal arriving at the cochlea. The area ratio between the tympanic membrane and the oval window provides a significant gain in output over input, and the lever advantage of the ossicles provides a smaller gain. The buckling effect grants another 4 to 6 dB gain.

The inner ear is responsible for performing **spectral** (frequency) and temporal acoustic analyses of the incoming acoustical signal. Movement of the tympanic membrane is translated into parallel movement of the stapes footplate and the fluid in the scala vestibuli. Movement of the fluid of the scala vestibuli is translated directly to the basilar membrane, and the disturbance at the basilar membrane causes the initiation of the traveling wave. The cochlea has a tonotopic arrangement, with high-frequency sounds resolved at the base and low-frequency sounds processed toward the apex. The point of maximum displacement of the basilar membrane determines the frequency information transmitted to the brain. The traveling wave quickly damps after reaching its point of maximum displacement. The frequency analysis ability of the basilar membrane is determined by graded **stiffness**, **thickness**, and **width**. The basilar membrane is stiffer, thinner, and narrower at the base than at the apex. Excitation of the outer hair cells occurs primarily as a result of a shearing effect on the cilia. Excitation of the inner hair cells is caused by the effect of fluid flow and turbulence of endolymph.

When the basilar membrane is displaced upward, the hair cells are activated, resulting in electrical potentials. Resting or **standing potentials** are those voltage potential differences that can be measured from the cochlea at rest. The scala vestibuli is 5 mV more positive than the scala tympani, but the scala media is 80 mV more positive. The intracellular resting potential in the hair cells reveals a negative potential difference between the endolymph and the hair cell of 70 mV, giving a 150 mV difference between the hair cells and the surrounding fluid. Stimulus-related potentials include the alternating current cochlear microphonic, generated by the outer hair cells; the summating potential, a direct current shift in the endocochlear potential; and the whole-nerve action potential, arising directly from stimulation of a large number of hair cells simultaneously.

There are two basic types of VIII nerve neurons, and specific techniques have been developed for assessing their function. Highthreshold neurons require a higher intensity for response and encompass the higher end of our auditory range of signal intensity. **Low-threshold** fibers respond at very low signal levels and display random firing even when no stimulus is present. Low-threshold neurons may process near-threshold sounds, whereas high-threshold fibers process higher-level sounds. Frequency specificity is the ability of the cochlea to differentiate the various spectral components of a signal. Post-stimulus time histograms are plots of neural response relative to the onset of a stimulus. The **characteristic** or **best frequency** of a neuron is the frequency to which it responds best. A tuning curve is a composite of the responses of a single fiber at each frequency of presentation. The sharper the tuning curve, the greater the frequency specificity of the basilar membrane. The tonotopic array of the cochlea is clearly maintained within the auditory nervous system in the form of individual nerve fiber activation. As the intensity of stimulation increases, the rate of firing increases. When the crossedolivocochlear and uncrossed-olivocochlear bundles are stimulated, the firing rate of neurons innervated by them is reduced dramatically. Interspike interval histograms record the interval between successive firings of a neuron, revealing phase-locking of neurons to stimulus period.

Temporal and tonotopically arrayed information progresses to higher centers for further extraction of information. The **cochlear nucleus** reveals tonotopic representation, with a wide variety of neuron responses. **Primary-like** responses most resemble VIII nerve firing, **onset** responses show an initial response to the onset of a stimulus followed by silence, and **chopper** responses show a periodic, chopped temporal pattern as long as a tone is present. **Pauser responses** take longer to respond than other neurons. **Buildup responses** slowly increase in firing rate through the initial stages of firing.

The **superior olivary complex** is the primary site of localization of sound in space. Contralateral stimulation of the SOC by highfrequency information results in excitation related to stimulus intensity. Low-frequency stimuli presented binaurally to the SOC result in interaural time difference detection. A wide array of responses is seen at the inferior colliculus, including neuron inhibitory responses, onset and pauser responses, intensity-sensitive units, and interaural time- and intensity-sensitive responses. The medial geniculate body is a relay of the thalamus. The cerebral cortex receives input primarily from the contralateral ear via the ipsilateral MGB. A full tonotopic map on the cortex may be seen at the primary reception area. The auditory reception area is organized in columns, with each column having a similar characteristic frequency. Different neurons within the columns respond to different stimulus parameters, such as frequency up-glides, down-glides, intensity up- and downglides, and so on. Hickok and Poeppel (2007) propose stages of speech processing that are differentiated based on the level of complexity of the stimulus. Sublexical information appears to be bicortically processed in the superior temporal gyrus by a ventral stream, whereas lexical information is processed by a left-hemisphere dorsal stream.

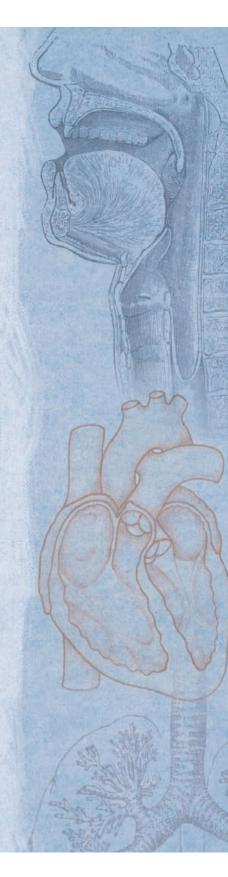

StudyWARE™ CHALLENGE

1. The ___

• Play Concentration to help you match terms to important concepts.

_____ of the outer ear is important for the localization of

• Play Championship with a study partner to review for an exam.

STUDY QUESTIONS

	sound in space.
2.	Resistance to the flow of energy is termed
3.	The area ratio between the tympanic membrane and the oval window provides a dB gain, and the lever advantage gives a dB gain.
4.	The cochlea performs both analysis and analysis.
5.	Compression of the fluid of the scala vestibuli is translated directly to the basilar membrane, and the disturbance at the basilar membrane causes the initiation of a wave.
6.	High-frequency sounds are resolved at the base of the cochlea, with progressively lower-frequency sounds processed at progressively higher positions on the cochlea. This array is termed
7.	The frequency analysis ability of the basilar membrane is determined by graded, and, and
8.	At the apex, the basilar membrane is thinner/thicker (circle one) than at the base.
9.	At the apex, the basilar membrane is wider/narrower (circle one) than at the base.
10.	T/F The cilia of the outer hair cells are embedded in the tectorial membrane.
11.	T/F The cilia of the inner hair cells are embedded in the tectorial membrane.
12.	T/F The scala vestibuli is 5 mV more positive than the scala tympani, but the scala media is 80 mV more positive the scala vestibuli.
13.	The arises directly from the stimulation of a large number of hair cells simultaneously.
14.	neurons require a higher intensity and encompass the higher end of our auditory range of signal intensity, whereas neurons respond at very low signal levels and display random firing even when no stimulus is present
15.	refers to the ability of the cochlea to differentiate the various spectral components of a signal.
16.	The frequency of a neuron is the frequency to which it responds best.
17.	The tuning curves are composites of the responses of a single fiber at each frequency of presentation. The sharper the tuning curve, the greater the of the basilar membrane.

18.	The rate of firing of neurons incr	eases as the	increases.
19.	Stimulation of thebundle reduces the firing rate of ne	bundle and the	
	· ·	·	
20.		those firing patterns that most reser	nble VIII nerve
	responses.		
21.	The	is the primary site of localization of	f sound in space.
22.	you predict when comparing the cultra-high-frequency sound to ecl	asights into function. What changes is cochlea of a human with that of a ma nolocate, such as a fruit bat? What ch comparing an elephant's cochlea wit	ummal that used nanges would you
23.	Thesound in space.	is the primary brainstem location f	or localization of
24.	Theintersensory interaction.	of the brainstem is involved in both	n localization and
25.		of the auditory cortex is responsibled in the divided into three portions.	e for primary
26.	The Planum	is posterior to Heschl's gyr	us.
27.	The Planum	is anterior to Heschl's gyru	IS.
28.	The for auditory reception.	region of the auditory cortex surro	unds the core area
29.	The core of the auditory cortex.	of the thalamus is the primary sour	rce of input to the

STUDY QUESTION ANSWERS

- 1. The PINNA of the outer ear is important for the localization of sound in space.
- **2.** Resistance to the flow of energy is termed **IMPEDANCE**.
- 3. The area ratio between the tympanic membrane and the oval window provides a 25 dB gain, and the lever advantage gives a 2 dB gain.
- 4. The cochlea performs both **SPECTRAL** analysis and **TEMPORAL** analysis.
- 5. Compression of the fluid of the scala vestibuli is translated directly to the basilar membrane, and the disturbance at the basilar membrane causes the initiation of a TRAVELING wave.
- 6. High-frequency sounds are resolved at the base of the cochlea, with progressively lower frequency sounds processed at progressively higher positions on the cochlea. This array is termed TONOTOPIC.
- 7. The frequency analysis ability of the basilar membrane is determined by graded WIDTH, STIFFNESS, and THICKNESS.
- **8.** At the apex, the basilar membrane is **THICKER** than at the base.
- **9.** At the apex, the basilar membrane is **WIDER** than at the base.
- **10.** The cilia of the outer hair cells are embedded in the tectorial membrane.
- 11. F The cilia of the inner hair cells are embedded in the tectorial membrane.
- 12. The scala vestibuli is 5 mV more positive than the scala tympani, but the scala media is 80 mV more positive than the scala vestibuli.
- 13. The WHOLE-NERVE ACTION POTENTIAL arises directly from the stimulation of a large number of hair cells simultaneously.

- 14. HIGH-THRESHOLD neurons require a higher intensity and encompass the higher end of our auditory range of signal intensity, whereas LOW-THRESHOLD neurons respond at very low signal levels and display random firing even when no stimulus is present.
- 15. FREQUENCY SPECIFICITY refers to the ability of the cochlea to differentiate the various spectral components of a signal.
- **16.** The **CHARACTERISTIC** frequency of a neuron is the frequency to which it responds best.
- 17. The tuning curves are composites of the responses of a single fiber at each frequency of presentation. The sharper the tuning curve, the greater the **FREQUENCY SPECIFICITY** of the basilar membrane.
- **18.** The rate of firing of neurons increases as the **INTENSITY** increases.
- 19. Stimulation of the CROSSED-OLIVOCOCHLEAR bundle and the UNCROSSED-OLIVOCOCHLEAR bundle reduces the firing rate of neurons innervated by them.
- **20.** PRIMARY-LIKE are those firing patterns that most resemble VIII nerve responses.
- **21.** The **SUPERIOR OLIVARY COMPLEX** is the primary site of localization of sound in space.
- 22. The fruit bat cochlea is, naturally enough, smaller than that of the human. In addition, the cochlea of the bat is extremely sensitive to ultra-high frequencies (above human range of hearing), because highfrequency sounds are more efficient for echolocation. Elephants, in contrast, have larger cochleas than humans. They process sounds that are lower than those we can hear!
- 23. The SUPERIOR OLIVARY COMPLEX is the primary brainstem location for localization of sound in space.
- **24.** The INFERIOR COLLICULUS of the brainstem is involved in both localization and intersensory interaction.
- **25.** The **CORE** of the auditory cortex is responsible for primary reception of the auditory signal and is divided into three portions.
- **26.** The Planum **TEMPORALE** is posterior to Heschl's gyrus.
- **27.** The Planum **POLARE** is anterior to Heschl's gyrus.
- **28.** The BELT region of the auditory cortex surrounds the core area for auditory reception.
- **29.** The MEDIAL GENICULATE BODY of the thalamus is the primary source of input to the core of the auditory cortex.

REFERENCES

- Altschuler, R. A., Bobbin, R. P., & Hoffman, D. W. (1986). Neurobiology of hearing: The cochlea. New York: Raven Press.
- Anson, B. J., & Donaldson, J. R. (1973). Surgical anatomy of the temporal bone and ear. Philadelphia: W. B. Saunders.
- Békésy, G. (1960). Experiments in hearing. New York: McGraw-Hill.
- Belin, P., & Zatorre, R. J. (2005). Voice processing in human auditory cortex. In R. Konig, P. Heil, E. Budinger, & H. Scheich (Eds.). The auditory cortex (pp. 163–180). Mahwah, NJ: Lawrence Erlbaum Associates, Publishers.
- Bhatnagar, S. C., & Andy, O. J. (2002). Neuroscience for the study of communicative disorders (2nd ed.). Baltimore: Williams & Wilkins.
- Budinger, E. (2005). Introduction: Auditory cortical fields and their functions. In R. Konig, P. Heil, E. Budinger, & H. Scheich (Eds.). The auditory cortex (pp. 3-6). Mahwah, NJ: Lawrence Erlbaum Associates, Publishers.
- Carpenter, M. B. (1991). Core text of neuroanatomy (4th ed.). Baltimore: Williams & Wilkins.
- Cazals, Y., Demany, L., & Horner, K. (1991). Auditory physiology and perception. Oxford: Pergamon Press.
- Chusid, J. G. (1985). Correlative neuroanatomy and functional neurology (17th ed.). Los Altos, CA: Lange Medical Publications.
- Cianfrone, G., & Grandori, F. (1985). Cochlear mechanics and otoacoustic emissions. Scandinavian Audiology (Suppl. 25).

- Clarke, S., Adriani, M., & Tardif, E. (2005). "What" and "Where" in human auditorion: Evidence from anatomical, activation, and lesion studies. In R. Konig, P. Heil, E. Budinger, & H. Scheich (Eds.). *The auditory cortex* (pp. 77–94). Mahwah, NJ: Lawrence Erlbaum Associates, Publishers.
- Dallos, P. (1973). The auditory periphery. New York: Academic Press.
- Dallos, P., Billone, M. C., Durrant, J. D., Wang, C.Y., & Raynor, S. (1972). Cochlear inner and outer hair cells: Functional differences. *Science*, 177, 356–358.
- Davis, H. (1958). Transmission and transduction in the cochlea. *Laryngoscope*, 68, 359–382.
- Duifhuis, H., Horst, J. W., van Dijk, P., & van Netten, S. M. (1993). *Biophysics of hair cell sensory systems*. Singapore: World Scientific.
- Durrant, J. D., & Lovrinic, J. H. (1995). *Bases of hearing science* (3rd ed.). Baltimore: Williams & Wilkins.
- Engstrom, H., Ades, H. W., & Andersson, A. (1966). Structural pattern of the organ of Corti. Baltimore: Williams & Wilkins.
- Gelfand, S. A. (1990). Hearing. New York: Marcel Dekker.
- Gelfand, S. A. (2001). *Essentials of audiology* (2nd ed.). New York: Thieme Medical Publishers.
- Gollisch, T., & Meister, M. (2008). Rapid neural coding in the retina with relative spike latencies. *Science*, *319*, 1108–1111.
- Gray, H., Bannister, L. H., Berry, M. M., & Williams, P. L. (Eds.). (1995). *Gray's anatomy*. London: Churchill Livingstone.
- Green, D. (1976). An introduction to hearing. Hillsdale, NJ: Lawrence Erlbaum Associates.
- Gulick, W. L. (1971). Hearing physiology and psychophysics. New York: Oxford University Press.
- Haralabidis, A. G., Dimakopoulou, K., Vigna-Taglianti, F., Giampaolo, M., Borgini, A., Dudley, M-L., et al. (2008). Acute effects of night-time noise exposure on blood pressure in populations living near airports. *European Heart Journal*, 29(5), 658–664.
- Hickok, G., & Poeppel, D. (2007). The cortical organization of speech processing. *Nature Reviews Neuroscience*, *8*, 393–402.
- Izumikawa, M., Minoda, R., Kawamoto, K., Abrashkin, K. A., Swiderski, D. L., Dolan, D. F., Brough, D. E., & Raphael, Y. (2005). Auditory hair cell replacement and hearing improvement by Atoh1 gene therapy in deaf mammals. *Nature Medicine*, 11, 271–276.
- Javel, E. (1986). Basic response properties of auditory nerve fibers. In R. A. Altschuler, R. P. Bobbin, & D. W. Hoffman (Eds.), *Neurobiology of hearing: The cochlea* (pp. 213–245). New York: Raven Press.
- Kaas, J. H., & Hackett, T. A. (2000). Subdivisions of auditory cortex and processing streams in primates. *Proceedings of the National Academy of Sciences USA*, 97(22), 11793–11799.
- Kaas, J. H., & Hackett, T. A. (2005). Subdivisions and connections of the auditory cortex in primates: A working model. In R. Konig, P. Heil, E. Budinger, & H. Scheich (Eds.). *The auditory cortex* (pp. 7–26). Mahwah, NJ: Lawrence Erlbaum Associates, Publishers.
- Kandel, E. R., Schwartz, J. H., & Jessell, T. M. (2000). Principles of neural science (4th ed.). New York: McGraw-Hill.
- Khanna, S. M., & Leonard, D. G. B. (1982). Basilar membrane tuning in the cochlea. Science, 215, 305–306.
- Kiang, N. Y-S. (1965). *Discharge patterns of single fibers in the cat's auditory nerve*. Cambridge, MA: The M.I.T. Press.
- Kiang, N. Y-S., Liberman, M. C., Sewell, W. F., & Guinan, J. J. (1986). Single unit clues to cochlear mechanisms. *Hearing Research*, 22, 171–182.
- R. Konig, P. Heil, E. Budinger, & H. Scheich (2005). The auditory cortex. Mahwah, NJ: Lawrence Erlbaum Associates, Publishers.

- Kuehn, D. P., Lemme, M. L., & Baumgartner, J. M. (1991). *Neural bases of speech, hearing, and language*. Boston: Little, Brown.
- Lewis, E. R., Leverenz, E. L., & Bialek, W. S. (1985). *The vertebrate inner ear.* Boca Raton, FL: CRC Press, Inc.
- Liberman, M. C., & Kiang, N. Y. S. (1978). Acoustic trauma in cats. *Acta Otolarygnolgica*. *Supplement* 358, 1–63.
- Martin, F. N. (1981). Medical audiology. Englewood Cliffs, NJ: Prentice-Hall.
- Møller, A. R. (1973). Basic mechanisms of hearing. New York: Academic Press.
- Møller, A. R. (1983). Auditory physiology. New York: Academic Press.
- Møller, A. R. (2003). Sensory systems: Anatomy and physiology. New York: Academic Press.
- Moroson, P., Rademacher, J., Palomero-Gallagher, N., & Zilles, K. (2005). Anatomical organization of the human auditory cortex: Cytoarchitecture and transmitter receptors. In R. Konig, P. Heil, E. Budinger, & H. Scheich (Eds.). *The auditory cortex* (pp. 27–50). Mahwah, NJ: Lasrence Erlbaum Associates, Publishers.
- Musiek, F. E., & Baran, J. A. (2006). *The auditory system: Anatomy, physiology, and clinical correlates.* Glenview, IL: Allyn & Bacon.
- Parkins, C. W., & Anderson, S. W. (1983). Cochlear prostheses. Annals of the New York Academy of Sciences, 405.
- Petkov, C. I., Kayser, C., Steudel, T., Whittingstall, K., Augath, M., & Logothetis, N. K. (2008). A voice region in the monkey brain. *Nature Neuroscience* 11, 367–374.
- Pfeiffer, R. R. (1966). Classification of response patterns of spike discharges for units in the cochlear nucleus: Tone-burst stimulation. *Experimental Brain Research*, 1, 220–235.
- Pickles, J. O. (1988). An introduction to the physiology of hearing (2nd ed.). London: Academic Press.
- Rhode, W. W. (1985). The use of intracellular techniques in the study of the cochlear nucleus. *Journal of the Acoustical Society of America*, *78*, 320–327.
- Rossing, T. D. (2001). The science of sound. Reading, MA: Addison-Wesley.
- Ryan, A., & Dallos, P. (1976). Physiology of the inner ear. In J. L. Northern, (Ed.), *Hearing disorders* (pp. 89–101). Boston, MA: Little, Brown.
- Shaw, E. A. G. (1974). The external ear. In W. D. Keidel & W. D. Neff (Eds.), Handbook of sensory physiology (pp. 455–490). New York: Springer-Verlag.
- Syka, J., & Masterton, R. B. (1988). Auditory pathway structure and function. New York: Plenum Press.
- Tobias, J. V., & Schubert, E. D. (1983). *Hearing research and theory* (Vol. 2). New York: Academic Press.
- Tonndorf, J. (1958). The hydrodynamic origin of aural harmonics in the cochlea. *Annals of Otology*, *67*, 754–774.
- Tonndorf, J. (1960). Shearing motion in scala media of cochlear models. *Journal of the Acoustical Society of America*, 32(5), 238–244.
- Wever, E. G., & Bray, C. W. (1930). Action currents in the auditory nerve in response to acoustical stimulation. *Proceedings of the National Academy of Science*, *16*, 344–350.
- Wilson, J. P., & Kemp, D. T. (1989). Cochlear mechanisms: Structure, function, and models. New York: Plenum Press.
- Winans, S. S., Gilman, S., Manter, J. T., & Gatz, A. J. (2002). *Manter and Gatz's essentials of clinical neuroanatomy and neurophysiology* (10th ed.). Philadelphia: F. A. Davis.
- Yost, W. A. (2000). Fundamentals of hearing: An introduction (4th ed.). New York: Academic Press.
- Yost, W. A., & Nielsen, D. W. (1977). Fundamentals of hearing: An introduction. New York: Holt, Rinehart & Winston.
- Zemlin, W. R. (1998). Speech and hearing science: Anatomy and physiology (4th ed.).
 Needham Heights, MA: Allyn & Bacon.

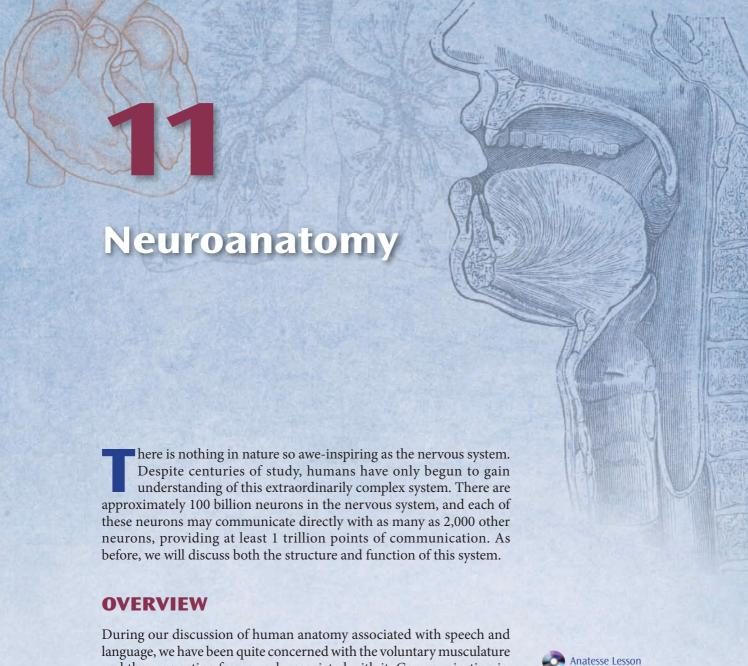

and the supporting framework associated with it. Communication is, by and large, voluntary. Nonetheless, the term *voluntary* takes on new meanings when seen in the context of automaticity and background. **Automaticity** refers to the development of patterns of responses that no longer require highly specific motor control but rather are relegated to automated patterns. Background activity is the muscular contraction that supports action or movement, providing the form against which voluntary movement is placed. Voluntary activities are generally considered to be conscious activities, but they are, in reality, largely automated responses. To prove this to yourself, try washing the dishes and actually thinking about the act of dishwashing. The movements and responses to this act are so automated that you probably feel you do them "without thinking." In fact, your brain receives more than 40,000 signals from body sensors per second (including information about



soap suds and water temperature), but you need not respond to all of it, because your brain will monitor and alert you to dangers. You can think about other things while your hands do the dishes.

Speech capitalizes on similar automaticity, as you can see in your ability to speak easily while riding a bike or while walking. You no more think of every movement of the extraordinary number of muscles contracting for the simple speech act than you do during dishwashing. This changes when the mechanism changes, however. When your mouth is numb from the dentist's anesthesia, you become very aware of your lack of feedback from that system, and inaccurate speech results. When an individual suffers a cerebrovascular accident, the result is often a loss of previously attained automaticity in speech. When a child is born with **developmental apraxia of speech**, a condition that limits the ability of a child to plan articulatory function, achieving automaticity may be a lifelong struggle.

Automatic functions are supported by a background **tonicity**, a partial contraction of musculature to maintain muscle tone. All action occurs within an environment, and the environment of your musculature is the tonic contraction of supporting muscles. As you extend your arm to reach for a coffee cup, the action of your fingers to grasp the object is supported by the rotation of your shoulder and the extension of your arm. Without these background support movements, the act of grasping would not occur in the graceful, fluid manner to which you are accustomed. Your body works as a unit to meet your needs.

Voluntary functions are the domain of the **cerebral cortex** or **cerebrum**, a new structure by evolutionary standards that makes up the bulk of the human brain. It is the seat of consciousness, and sensory information that does not reach the level of the cerebrum does not reach consciousness. The cerebrum is also the source of voluntary movement, although many lower brain centers are involved in the execution of commands initiated by the cerebrum (see Figure 11-1).

Movement requires coordination, and that is one of the responsibilities of the **cerebellum**. Information from peripheral sensors is coordinated with the motor plan of the cerebrum to provide the body with the ability to make finely tuned motor gestures. The output from the cerebrum is modified by the **basal ganglia**, a group of nuclei (cell bodies) with functional unity deeply involved in background movement.

Motor commands are conveyed to the periphery for execution by neural pathways termed **nerves** or **tracts**. Sensory pathways transmit information concerning the status of the body and its environment to the brain for evaluation. This information permits the cerebrum and lower centers to act on changing conditions to protect the systems of the body and to adjust to the body's environment. For instance, information that tells your brain that it is cold outside will be transmitted to the cerebrum and hypothalamus—the result will be shivering and goosebumps as well as a conscious effort to retrieve your ski parka from the car.

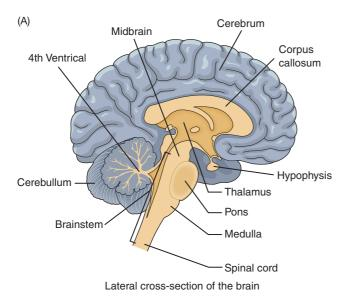

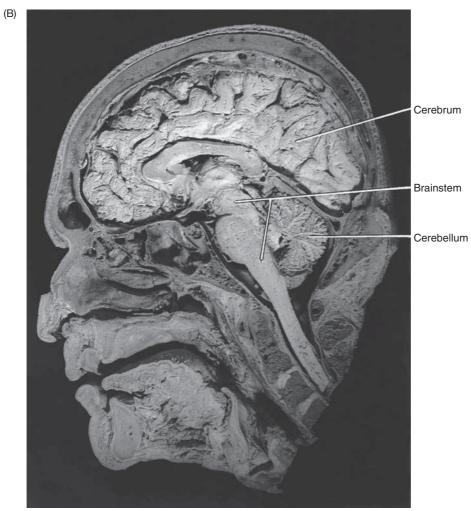

Figure 11-1. (A) Medial view of cerebrum, brainstem, and cerebellum. (B) Sagittal section showing relationship among cerebrum, cerebellum, and brainstem.

Source: Delmar/Cengage Learning

The brain can communicate with its environment only through sensors and effectors (see Tables 11-1 and 11-2). Sensors are the means by which your nervous system translates information concerning the internal and external environment into a form that is usable by the brain, whereas effectors are the means by which your body responds to changing conditions. Broadly speaking, superficial sensation (temperature, pain, touch) is sensation arising from stimulation of the surface of the body. **Deep sensation** includes muscle tension, muscle length, joint position sense, muscle pain, pressure, and vibration. Combined sensation integrates both multiple senses to process stimulation. This involves integration of many pieces of sensory information to determine a quality, such as **stereognosis** (the ability to recognize the form of an object through touch).

Within each of these broad classes are specific types of sensation. Somatic sense is that sensation related to pain, thermal sensation (temperature sense), and mechanical stimulation. Mechanical

Table 11-1. Classes of s	sensation.	
	SUPERFICIAL SENSES	DEEP SENSES
	Temperature	Muscle length and tension
	Pain	Joint
	Touch	Proprioception
		Muscle pain
		Pressure
		Vibration

Table 11-2. Sense, sensor, a	ind stimulation.		
	SENSE	SENSOR TYPE	STIMULUS
	Pain	Nerve ending	Aversive stimulation
	Temperature	Thermosensor	Heat and cold
Pack May	Mechanical stimulation	Pacinian corpuscle	Light and deep pressure
836		Pacinian corpuscle Golgi tendon organ Muscle spindle	Vibration Joint sense Muscle stretch
	Kinesthetic sense	Labyrinthine (vestibular) hair cells	Motion of body
	Vision	Photoreceptors	Light stimulation
	Olfactory	Chemoreceptors	Chemical stimulation
	Audition	Labyrinthine (cochlear) hair cells	Acoustical stimulation
	Gustatory	Chemoreceptors	Chemical stimulation

Coming to Your Senses

We have come to know the "five senses" as stereotypes: touch, taste, vision, hearing, and smell, thanks to Aristotle. The reality is far different, however. Physiologists now state that there are at least 21 senses, and some place the number much higher. Here is how they come to this conclusion.

There are certainly basic senses: vision, hearing, olfaction (smell), gestation (taste), tactile sense (touch), nociception (pain), mechanoreception, thermal sense, and interoception (senses associated with internal, subconscious processes such as blood pressure, CO, in the blood, etc.). That said, each of these basic senses can be further subdivided. For instance, vision can be divided into light and color, but some say it should be divided into light, red sense, green sense, and blue sense. This makes "sense," in that the receptors for these colors are mutually exclusive. You could make the same argument for taste. Taste consists of sweet, salty, bitter, sour, and umami. Smell is smell, right? Wrong. We can sense over 2,000 different and highly specific smells, and there is evidence that the olfactory receptors are highly specialized!

Mechanoreception diversifies in the same way. We have the sense of balance and acceleration (rotational and linear) mediated by the vestibular mechanism, but we also have joint sense (proprioception), body movement sense (kinesthesia), and muscle tension (Golgi tendon organs, GTO), and stretch (muscle spindle) senses.

Finally, there are at least five basic interoceptors, including sensors for blood pressure, arterial pressure, venous pressure, oxygen content, acid balance of cerebrospinal fluid, and stomach distension! So, it looks as if Aristotle needs an update!

stimulation takes the form of light and deep pressure, vibration (which is actually pressure that is perceived to change over time), and changes in joints and muscles, particularly stretch. Kinesthetic sense, or *kinesthesia*, is the sense of the body in motion. **Special senses** are those designed to **transduce** (change one form of energy into another) specific exteroceptive information. For example, in the visual sense, light from external sources is transduced into electrochemical energy by the photoreceptors of the retina; in **hearing**, acoustical disturbances in the air are transduced by the hair cells of the cochlea. Other special senses are **olfaction** (sense of smell), **tactile sense** (sense of touch), and **gustation** (sense of taste).

Sensor types vary by the stimulus to which they respond. Sensors communicate with the nervous system by means of dendritic connection with bipolar first-order sensory neurons. Axons of these first-order neurons synapse or make neurochemical connection within the central nervous system. A graded **generator potential** arises from adequate stimulation of the sensor, and adequate stimulation will cause the generation of an action potential.

Receptors may be mechanoreceptors, chemoreceptors, photoreceptors, or thermoreceptors. Mechanoreceptors respond to



When Sensation Goes Bad

Sensations are processed by the nervous system as a means of relating the real world with our "inner world." These sensations are required for normal function, including motor coordination and protective action. When sensory systems fail, any valuable information required by the nervous system is lost. The most obvious sensory loss for those of us in the fields of speech-language pathology and audiology is those associated with hearing and vestibular function. Prenatal loss of hearing has a significant impact on the development of speech and language, whereas postnatal loss results in significant communication problems. Vestibular dysfunction, as in that seen in Meniere's disease (endolymphatic hydrops), results in significant balance difficulties and vertigo.

One can also have a disruption of sensory systems related to joint perception, which can cause errors in motor execution. Similarly, a deficit in sensory feedback drives the muscle spindle into hyperfunction when upper motor neuron lesion limits the inhibition of that reflexive system. Diseases such as diabetes can cause loss of pain sense, which may result in failure to recognize a wound until it has become seriously infected. Loss of appropriate sensory input to the cerebellum, which coordinates motor function (including correction of the motor plan), will result in cerebellar ataxia, which is reduction of coordinated movement.

physical distortion of tissue. Pressure on the skin, for example, will result in the distension of **Pacinian corpuscles**, whereas hair follicles have mechanoreceptors to let you know that something has disturbed your hair. Muscle spindle and Golgi tendon organs and the labyrinthine **hair receptors** of the inner ear are also mechanoreceptors. In contrast, olfaction (smell) and gustation (taste) are mediated by **chemoreceptors** because they depend on contact with molecules of the target substance. Visual stimulation by light is transduced by highly specialized **photoreceptors**, and temperature sense arises from **thermoreceptors**. Visual and auditory sensors are also termed **teleceptors** because their respective light and sound stimuli arise from a source that does not touch the body (olfactory sense is stimulated directly by molecules of the material being sensed).

Another way to categorize receptors is by the region of the body receiving stimulation. **Interoceptors** monitor events within the body, such as distention of the lungs during inspiration or blood acidity. **Exteroceptors** respond to stimuli outside of the body, such as tactile stimulation, audition, and vision. Contact receptors are exteroceptors that respond to stimuli that touch the body (e.g., tactile, pain, deep and light pressure, temperature). **Proprioceptors** are sensors that monitor change in a body's position or the position of its parts, and these include muscle and joint sensors, such as muscle spindles and GTOs. Vestibular sense falls into this category because it provides information about the body's position in space.

Locked-in Syndrome

Locked-in syndrome is a condition that typically arises because of brainstem stroke or cerebrovascular accident (CVA). The condition results in complete paralysis of all musculature except the ocular muscles for eye movement. The condition typically has no effect on sensory or cognitive function, so the individual is left with intact mental function but no means of communication. A system of eye blinks is typically established with the individual as a means of alternative communication.

Despite our rich communicative ability, we can know our environment only by means of the sensory receptors of our skin, muscles, tendons, eyes, ears, and so forth. Without sensation, a perfectly functioning brain would be worthless as a communicating system. Likewise, communication requires some sort of muscular activity or glandular secretion. The absence of all motor activity would signal the end of communication. Fortunately, the extraordinary number of sensors in the human body permits us to use alternate pathways for receiving communication (e.g., tactile, or touch, communication) or for passing information to another person (e.g., use of eye-blink code). We are rarely completely cut off from communication with others. Let us now examine the components of this system.

DIVISIONS OF THE NERVOUS SYSTEM

The **nervous system** can be viewed and categorized in a number of ways. It is important to develop a framework for the discussion of this system, lest the volume of components become overwhelming. In the overview, we discussed an informal functional view of nervous system organization, assessing the components in terms of their relationship to the systems of communication. We can view the nervous system as being composed of two major components (central nervous system and peripheral nervous system) or as having two major functions (somatic nervous system and autonomic nervous system) (see Table 11-3). We can also view the nervous system in developmental terms, differentiating based on embryonic structures.

Central Nervous System/Peripheral Nervous System

The nervous system may be divided anatomically into central and peripheral nervous systems (see Table 11-3). The **central nervous system** (CNS) includes the brain (cerebrum, cerebellum, subcortical structures, brainstem) and spinal cord. The peripheral nervous system (PNS) consists of the 12 pairs of cranial nerves and 31 pairs of spinal nerves

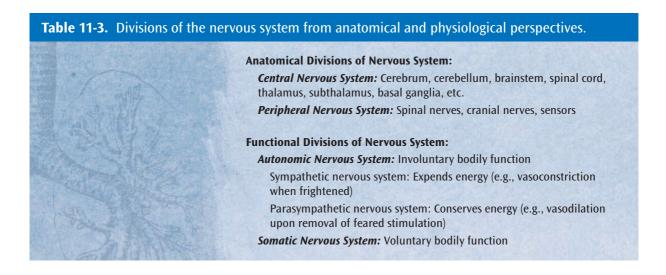

as well as the sensory receptors. All the CNS components are housed within bone (skull or vertebral column), whereas most of the PNS components are outside of bone. We will spend a great deal of time within this organizational structure as we discuss the anatomy of the nervous system.

Autonomic/Somatic Nervous Systems

A functional view of the nervous system categorizes the brain into autonomic and somatic nervous systems (see Table 11-3). The autonomic nervous system (ANS) governs involuntary activities of the visceral muscles or **viscera**, including glandular secretions, heart function, and digestive function. You have little control over what happens to that triple chili cheeseburger once you make the commitment to eat it, although you will admit that occasionally you are aware of the digestive process.

The ANS may be further divided into two subsystems. The subsystem that responds to stimulation through energy expenditure is called the **sympathetic system** or **thoracolumbar system**, and the system that counters these responses is known as the parasympathetic system or **craniosacral system**. You feel the result of the sympathetic system when you have a close call in an automobile or hear a sudden, loud noise. Sympathetic responses include **vasoconstriction** (constriction of blood vessels), increase in blood pressure, dilation of pupils, cardiac acceleration, and goose bumps. If you attend for a few more seconds, you will notice the glandular secretion of sweat under your arms. All these fall into the category of "flight, fight, or fright" responses. Your body dumps the hormone norepinephrine into your system to provide you with a means of responding to danger, although the speed of modern emergencies such as automobile accidents clearly outstrips the rate of sympathetic responses (wear your seatbelt).

You may be less aware of the parasympathetic system response. This system is responsible for counteracting the effects of this preparatory act, because extraordinary muscular activity requires extraordinary energy. Parasympathetic responses include slowing of the heart rate, reduction of blood pressure, and pupillary constriction.

The CNS component of the ANS arises from the prefrontal region of the cerebral cortex, as well as from the hypothalamus, thalamus, hippocampus, brainstem, cerebellum, and spinal cord. The viscera are connected to these loci of control by means of afferent (ascending, typically sensory) and **efferent** (descending, typically motor) tracts.

The PNS components of the ANS include paired **sympathetic trunk ganglia** running parallel and in close proximity to the vertebral column, plexuses (networks of nerves), and ganglia (groups of cell bodies having functional unity and lying outside the CNS).

The **somatic nervous system** (voluntary component) is of major importance to speech pathology. This system involves the aspects of bodily function that are under our conscious and voluntary control, including control of all skeletal or **somatic muscles**. CNS control of muscles arises largely from the precentral region of the cerebral cortex, with neural impulses conveyed through descending motor tracts of the brainstem and spinal cord. Communication with the cranial nerves of the brainstem and with the spinal nerves of the spinal cord permits activation of the periphery of the body. Likewise, the sensory component of the somatic nervous system monitors information about the function of the skeletal muscles, their environment, and other "nonvisceral" activities.

The motor component of the somatic system may be subdivided into pyramidal and extrapyramidal systems, although defining all the anatomical correlates of this functional division is difficult. The pyramidal system arises from pyramidal cells of the motor strip of the cerebral cortex and is largely responsible for the initiation of voluntary motor acts. The extrapyramidal system also arises from the cerebral cortex (mostly from the premotor region of the frontal lobe) but is responsible for the background tone and movement supporting the primary acts. The extrapyramidal system is referred to as the **indirect system**, projecting to the basal ganglia and reticular formation.

There is one more important way of categorizing structures within the nervous system, and it is developmental in nature. The anatomical and developmental organizations overlap, and both sets of terminology are often used together.

Development Divisions

During the fourth week of embryonic development, the brain (encephalon) is composed of the prosencephalon (forebrain), mesencephalon (midbrain), and rhombencephalon (hindbrain). As the encephalon develops, further differentiation results in the **afferent:** L., ad ferre, to carry toward

efferent: L., ex ferre, to carry away from

somatic: Gr., soma, body

Phylogeny refers to the evolution of a species, whereas ontogeny is the development of an individual organism. The statement that "Ontogeny recapitulates phylogeny" refers to the notion that structures that are phylogenetically oldest tend to emerge earliest in the developing organism, whereas later evolutionary additions, such as the cerebral cortex, will emerge later in development.

telencephalon: Gr., telos enkephalos, end or distant brain

rhinencephalon: Gr., rhis enkephalos, nose brain

telencephalon, rhinencephalon, diencephalon, metencephalon, and myelencephalon (see Table 11-4). The telencephalon refers to the "extended" or "telescoped" brain and includes the cerebral hemispheres, the white matter immediately beneath it, the basal ganglia, and the olfactory tract. The **rhinencephalon** refers to structures within the telencephalon. The name arises from the relationship of the structures to olfaction. These are parts of the brain that developed early in our evolution and include the olfactory bulb, tract, and striae; pyriform area; intermediate olfactory area; paraterminal area; hippocampal formation; and fornix. The **diencephalon** is the next descending level and includes the thalamus, hypothalamus, pituitary gland (hypophysis), and optic tract. The mesencephalon is the midbrain of the brainstem, and the **metencephalon** includes the pons and cerebellum. The **myelencephalon** refers to the medulla oblongata, the lowest level of the encephalon. The term **bulb** or **bulbar** refers technically to the pons and medulla but is nearly always used to refer to the entire brainstem, including the midbrain.

Let us examine the nervous system, beginning with the building block of the nervous system. The basic units of the nervous system are neurons, from which all larger structures arise.

ent and elements of the encep	halon.
	DEVELOPMENT OF ENCEPHALON
Prosencephalon	Telencephalon (including rhinencephalon) Diencephalon
Mesencephalon	Mesencephalon
Rhombencephalon	Metencephalon
	Myelencephalon
СОМР	ONENTS OF LEVELS OF THE ENCEPHALON
Telencephalon	Cerebral hemispheres
	Basal ganglia
	Olfactory tract
	Rhinencephalon
	Lateral ventricle, part of third ventricle
Diencephalon	Thalamus
	Hypothalamus
	Pituitary gland (hypophysis)
	Optic tract
	Third ventricle
Mesencephalon	Midbrain
	Cerebral aqueduct
	Cerebral peduncles
	Corpora quadrigemina
Metencephalon	Pons
	Cerebellum
	Portion of fourth ventricle
Myelencephalon	Medulla oblongata
Myciciiccpiiaidii	Portion of fourth ventricle and central can

ANATOMY OF THE CNS AND PNS

Although it is an understatement to say that the CNS is extremely complex, it may be a comfort to realize that there is a common denominator to all the structures of the nervous system: All structures are made up of neurons. Functionally, the smallest organizational unit of the nervous system is also the neuron, followed in complexity by the spinal arc reflex and higher reflexes (see Table 11-5). The brainstem provides the next level of complexity, followed by subcortical structures and the cerebellum, and finally the most complex aggregate of tissue, the cerebral cortex. Let us begin with the discussion of the most basic component of the nervous system, the neuron.

Neurons

Overview

The nervous system is comprised of the communicating elements, **neurons**, and support tissue, **glia** or **glial cells**. Neurons (nerve cells) are the functional building blocks of the nervous system and are unique among tissue types in that they are *communicating* tissue. Their function is to transmit information. Recently, however, the glial

Table 11-5. Hierarch	ical order of complexity for the structures of the
STRUCTURE	FUNCTION
Glial cells	Nutrients to neurons, support, phagocytosis, myelin
Neuron	Communicating tissue
Reflexes	Subconscious response to environmental stimuli
Ganglia/nuclei	Aggregates of cell bodies with functional unity
Tracts	Aggregates of axons that transmit functionally united information; spinal cord
Structures of brainstem	Aggregates of ganglia, nuclei, and tracts that mediate high-level reflexes and mediate the execution of cortical commands
Diencephalon	Aggregates of nuclei and tracts that mediate sensory information arriving at cerebrum and provide basic autonomic responses for body maintenance
Cerebellum	Aggregates of nuclei, specialized neurons, and tracts that integrate somatic and special sensory information with motor planning and command for coordinated movement
Cerebrum	All conscious sensory awareness and conscious motor function, including perception, awareness, motor planning and preparation, cognitive function, attention, decision-making, voluntary motor inhibition, language function, speech function

cell has come under close scrutiny, and it looks as if its original role as a support system for neurons grossly understates its function. Some scientists have demonstrated that without glial cells the neurons would be virtually incapable of storing information in long-term memory. Glial cells are also critical players in the development of synapses. Astrocytes secrete thrombospondin, which supports the development of synapses, so that without astrocytes there would be no communication between neurons.

The general structure of most neurons includes the **soma**, or cell body; a **dendrite**, which transmits information toward the soma; and an axon, which transmits information away from the soma (see Table 11-6 and Figure 11-2).

Neurons respond to stimulation, and the neuron's response is the mechanism for transmitting information through the nervous system. A neuron can have one of two types of responses: excitation or inhibition. **Excitation** refers to stimulation that causes an increase of activity of the tissue stimulated. That is, if a neuron is stimulated, it will increase its activity in response. It is as if you were at a traffic signal in your car, and when the light changed, the person behind you honked. Your response to this stimulation is to take off from the light (excitation). **Inhibition**, in contrast, refers to stimulation of a neuron that reduces the neuron's output. That is, when a neuron is inhibited, it will reduce its activity. Again, using the traffic analogy, if you hear a siren while at the traffic light, you know that there is an emergency vehicle coming. The siren inhibits your activity, and you decide not to move because of that stimulation. That is an inhibitory response. Neurons with excitatory responses give an active output when stimulated, whereas those with inhibitory responses *stop* responding when they are stimulated.

	COMPONENT	FUNCTION
	Dendrite	Receptor region
	Soma	Contains metabolic organelles
	Axon	Transmits information from neuron
	Hillock	Generator site for action potential
	Myelin sheath	Insulator of axon
ALC: NO LICE	Schwann cells	Form myelin in PNS
	Oligodendrocytes	Form myelin in CNS
	Nodes of Ranvier	Permit saltatory conduction
	Telodendria	Processes from axon
	Terminal end boutons	Contain synaptic vesicles
TO ALLEMAN	Neurotransmitter	Substance that facilitates synapse
15·97/2014的以	Synaptic cleft	Region between pre- and postsynaptic neuron

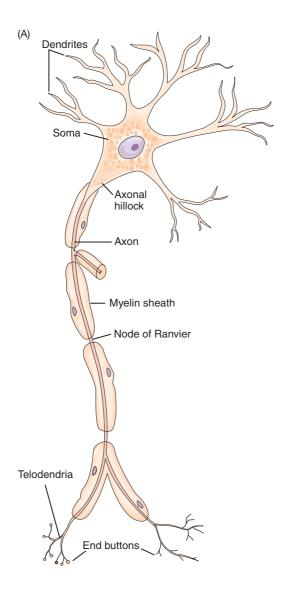

Figure 11-2. (A) Schematic of basic elements of a neuron. *(continues)*

Source: Delmar/Cengage Learning

Morphology Characteristics. There are several important landmarks of the neuron (see Figure 11-3). A neuron may have many dendrites, often referred to as the "dendritic tree" because it looks "bushy," but it will typically have only one axon. The axon hillock is the junction of the axon and the soma. Many axons are covered with a white fatty wrapping called the myelin sheath. Myelin is made up of Schwann cells in the PNS and of oligodendrocytes in the CNS, but in both cases myelin serves a very important function: It speeds up neural conduction. This means that axons (fibers) that have myelin wrapping around them are capable of conducting impulses at a much greater rate than those that do not have myelin. This will be very important when you study diseases that destroy the myelin, such as multiple sclerosis and amyotrophic lateral sclerosis.

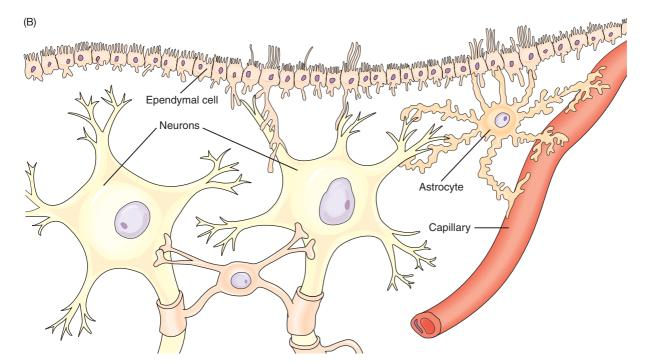

Figure 11-2 continued. (B) The astrocyte is a glial cell that supports transport of nutrients to the neuron while shielding it from toxins via the blood-brain barrier.

Source: Delmar/Cengage Learning

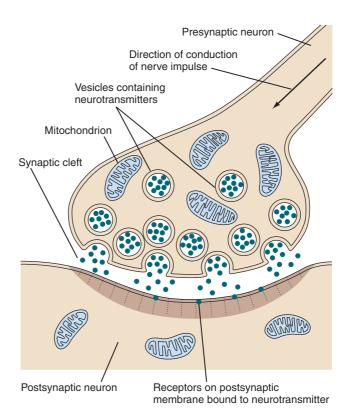

Figure 11-3. Schematic of elements of synapse. Note that the synapse consists of the terminal end bouton, synaptic cleft, and postsynaptic receptor sites.

Source: Delmar/Cengage Learning

Myelin is segmented, so that it resembles a series of hot dog buns linked together. The areas between the myelinated segments are known as **nodes of Ranvier**, and we shall see that these are important in conduction as well. If you follow the axon to its end point, you will see **telodendria**, which are long, thin projections. The telodendria have **terminal (end) boutons** (or **buttons**), and within the boutons are **synaptic vesicles**. Synaptic vesicles contain a special chemical known as neurotransmitter substance (or simply *neurotransmitter*). **Neurotransmitters** are compounds that are responsible for activating the next neuron in a chain of neurons. As we will discuss later on, neurotransmitter is released into the gap between two neurons (the **synaptic cleft**). The boutons also contain **mitochondria**, organelles responsible for energy generation and protein development. Groups of cell bodies appear gray and are referred to as **gray matter**, whereas **white matter** refers to myelin.

The **synapse** deserves special discussion. When a neuron is sufficiently stimulated, the axon discharges neurotransmitter into the synaptic cleft. The neurotransmitter is like the key to your door: The neurotransmitter released into the synaptic cleft is the one to which the adjacent neuron responds. If some other class of neurotransmitter makes its way into that synaptic region, it will have no effect upon the adjacent neuron. This lock-and-key arrangement lets neurons have specific effects on some neurons while not affecting others.

We speak of the neurons in a chain as being either presynaptic or postsynaptic. **Presynaptic neurons** are those "upstream" from the synapse and are the ones that stimulate the **postsynaptic neurons** (the ones following the synapse). This makes sense when you realize that information passes in only one direction from a neuron: Information enters generally at the dendrite and exits at the axon.

Neurotransmitter released into the synaptic cleft stimulates receptor sites on the postsynaptic neuron. When the postsynaptic neuron is stimulated, ion channels in its membrane open up and allow ions to enter, and this leads to a discharge or "firing" of that neuron as well. Dendrites are the typical location for synapse on the receiving neurons, and these synapses are called **axodendritic synapses**. Synapse may also occur on the soma: These are called **axosomatic synapses** and are usually inhibitory. If synapse occurs on the axons of the postsynaptic neuron, it is called an axoaxonic synapse (see Figure 11-4), and these synapses tend to be modulatory in nature. Sometimes an axon stimulates a neuron secondarily on its way to the synapse with another neuron, and this is referred to as **en passant** ("in passing") synapse. Two other less common synapse formations are somatosomatic synapse, in which the soma of a neuron synapses with the soma of another neuron, and dendrodendritic synapse, in which communication is between two dendrites.

Morphological Differences between Neurons. There are several types or *forms* of neurons distributed throughout the nervous system. **Monopolar (unipolar) neurons** are those with a single, bifurcating process arising from the soma (see Figure 11-5). Neurons with two

Synapse is a noun, but is often used as a verb, indicating the action of communication between two neurons.



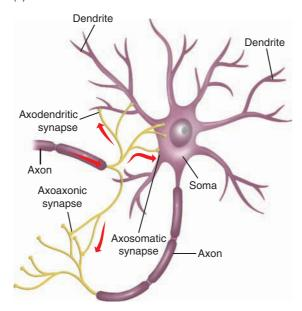

(B)

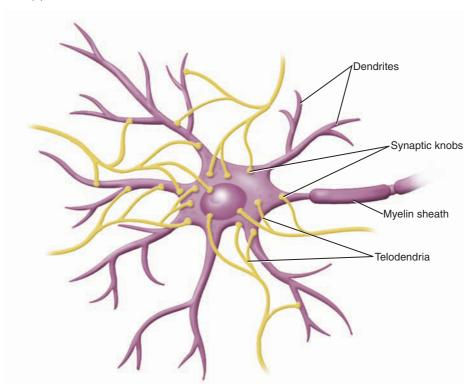

Figure 11-4. (A) Types of synapses, including axodendritic (excitatory), axosomatic (inhibitory), and axoaxonal (modulatory). (B) Illustration of excitatory and inhibitory synapses on a postsynaptic neuron. Note that excitatory axons synapse on the dendrite, while inhibitory axons synapse at the cell body.

Source: Delmar/Cengage Learning

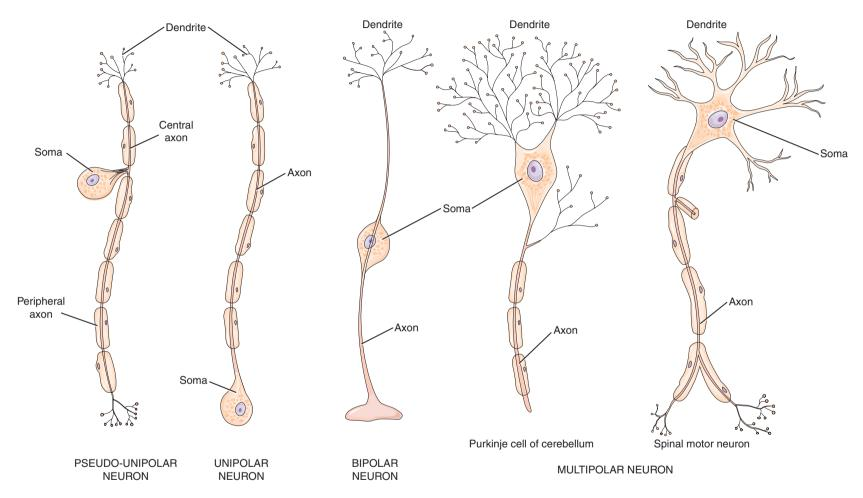

Figure 11-5. Types of neurons. Pseudo-unipolar and unipolar neurons are primarily somatic afferent neurons, whereas bipolar neurons mediate special senses. Multipolar neurons, which are primarily efferent, include pyramidal cells, spinal motor neurons, and Purkinje cells of the cerebellum.

Source: Delmar/Cengage Learning

processes are called **bipolar neurons**, and **multipolar neurons** will have more than two processes. Sensory neurons are generally monopolar or pseudomonopolar. The exception is neurons that transmit information about smell (olfaction), hearing (audition), and vestibular senses: these are bipolar.

Glial cells make up the majority of the brain tissue, providing support and nutrients to the neurons. **Astrocytes** appear to be largely structural, separating neurons from each other and adhering to capillaries. They appear to play a role in supplying nutrients to neurons. **Oligodendrocytes** are glial cells that make up the CNS myelin, and **Schwann cells** are glia constituting the myelin of the PNS. Although technically not neurons, glial cells are an important component of the nervous system tissue. Astrocytes provide the primary support for neurons, aid in the suspension of neurons, and transport nutrients from the capillary supply. They also provide the important **blood-brain barrier**, a membranous filter system that prohibits some toxins from passing from the cerebrovascular system to neurons.

Yet another type of glial cell, **microglia**, performs the housekeeping process known as phagocytosis. Microglia scavenge necrotic tissue formed by a lesion in the nervous system. Astrocytes will assist by forming scarring around necrotic tissue, effectively isolating it from the rest of the brain tissue.

Neuroscience is now taking a very hard look at the role of astrocytes. We have long known that they had an important role in support of neurons, including nutrient delivery, but only recently has evidence emerged to indicate that glial cells are critical to the creation of long-term memory, as well as to the formation of synapses.

Functional Differences between Neurons. There are functional differences between neurons as well. **Interneurons** make up the largest class of neurons in the brain. The job of interneurons is to provide communication between other neurons, and interneurons do not exit the central nervous system. Another type of neuron is the **motor neuron**. Motor neurons are efferent in nature, and they are typically bipolar neurons that activate muscular or glandular response. These neurons usually have long axons that are myelinated. Motor neurons are further differentiated based on size, conduction velocity (how fast they can conduct an impulse), and the degree of myelination. Generally speaking, a neuron with a wider axon and thicker myelin will have more rapid conduction of neural impulses.

Neuronal fibers are classified in terms of conduction velocity as being A, B, or C class fibers. The A and B fibers are myelinated. The A fibers are further broken down, based on conduction velocity, into alpha, beta, gamma, and delta fibers (see Table 11-7). Alpha motor **neurons** have high conduction velocities (between 50 and 120 m/s) and innervate the majority of skeletal muscle, called extrafusal muscle fibers. Slower-velocity gamma motor neurons innervate intrafusal muscle **fibers** within the **muscle spindle**, the sensory apparatus responsible for maintaining muscle length. Thus, alpha motor neurons activate the prime movers of the motor act; gamma motor neurons are responsible for maintaining muscle tone and muscle readiness for the motor act.

FIBER CLASS	VELOCITY (m/s)	MOTOR FUNCTION	SENSORY FUNCTION
A-Alpha	50–120	Large alpha motor neurons innervating extrafusal muscle	
la	120		Primary muscle spindle afferents
Ib	120		Golgi tendon organs; pressure receptors
Beta			
II	70		Muscle spindle secondary afferents; touch and pressure
Gamma	40	Intrafusal muscle of spindle	
Delta			
III	15		Touch, pressure pain, coolness
В	14	Smooth muscle	
C	2	Smooth muscle	
IV	2		Pain and warmth

Data from Winans, Gilman, Manter, & Gatz, 2002.

Sensory alpha fibers are identified by a Roman numeral and a lowercase letter (type Ia, Ib, II, III, or IV fibers), reflecting a different classification scheme. The Ia neurons are the primary afferent fibers from the muscle spindle, whereas the Ib neurons send sensory information generated at the Golgi tendon organs, sensors that respond to the stretching of the tendon. Type II afferent fibers are secondary muscle spindle afferents of the beta class and convey information from touch and pressure receptors. The type III afferent fibers are delta class, conducting pain, pressure, touch, and coolness sensation. Type IV fibers convey pain and warmth sense. Again, some sensory neurons are essential for movement, and these include types Ia, Ib, and II. Types III and IV are important for transmitting other body senses (pain, temperature, pressure) but are not essential to movement.

In summary, the **nervous system** is a complex, hierarchical structure made up of **neurons**.

- Many **motor functions** become automated through practice.
- Voluntary movement, sensory awareness, and cognitive function are the domain of the cerebral cortex, although we are capable of sensation and response without consciousness.
- The communication links of the nervous system are **spinal nerves**, **cranial nerves**, and **tracts** of the **brainstem** and **spinal cord**.

- The nervous system may be divided functionally as **autonomic** and somatic nervous systems serving involuntary and voluntary functions, respectively.
- It may be divided anatomically as **central** and **peripheral nervous systems** as well.
- Developmental divisions separate the brain into **prosencephalon** (which is further divided into telencephalon and diencephalon), the **mesencephalon** or midbrain, and the **rhombencephalon**, which includes the metencephalon and myelencephalon.
- **Neurons** are widely varied in morphology but may be broadly categorized as **monopolor**, **bipolar**, or **multipolar**.
- Neurons communicate through synapse by means of **neurotransmitter** substance, and the response by the postsynaptic neuron may be **excitatory** or **inhibitory**.
- The size and type of axon is related to the conduction of neural impulse.
- Glial cells provide the fatty sheath for myelinated axons, as well as support structure for neurons, and long term memory potentiation.



Anatomy of the Cerebrum

The cerebrum is the mostly highly evolved and organized structure of the human body. This is the largest structure of the nervous system, weighing approximately three pounds and made up of billions of neurons. The cerebrum is divided into grossly similar left and right hemispheres and is wrapped by three meningeal linings that protect and support the massive structure of the brain. We will discuss those meningeal linings first and then introduce you to the most important structure of your body.

The brain remains one of the most complex structures in the known universe. For every cubic millimeter of gray matter, there are 100 billion synapses. Realize that a cubic millimeter is approximately the size of the letter "o" (lower case), if it represented a tiny globe. Similarly, the human cerebral cortex contains as many as 18 billion neurons per cubic millimeter. If you were to place the axonal fibers in a cubic millimeter end-to-end, it would stretch 300 feet. This is some very dense tissue!

Meningeal Linings

The CNS is invested with a triple-layer meningeal lining serving important protective and nutritive functions. There are three meningeal linings covering the brain. The dura mater is a tough bilayered lining, which is the most superficial of the meningeal linings (see Figure 11-6). The dura mater itself is made up of two layers that

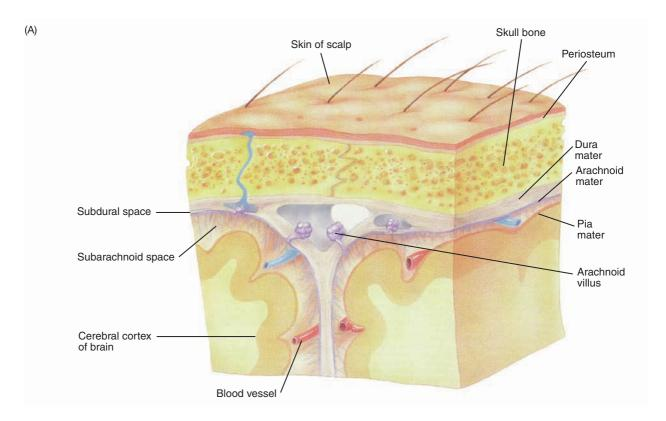

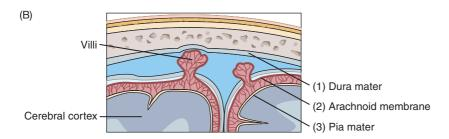

Figure 11-6. (A) Meningeal linings of the brain. (B) Schematic of meningeal linings. Source: Delmar/Cengage Learning

are tightly bound together. The outer layer is more inelastic than the inner layer, and meningeal arteries course through this layer. Whereas the layers making up the dura mater are bound together, the potential space superficial to the dura mater is called the **epidural space**, a term that will gain meaning when discussing vascular lesions that can release blood into the areas of the brain (e.g., *epidural hematoma* is a hemorrhagic release of blood into the space between the two layers of the dura mater).

The **arachnoid mater** is a covering through which many blood vessels for the brain pass. The arachnoid lining is a lacey, spiderlike structure separating the dura mater from the innermost meningeal

arachnoid mater: *L., spider mother; so called because this structure looks like a spiderweb*

pia mater: L., pious mother; so named because of its gentle but faithful attachment to the cerebral cortex

lining, the **pia mater**. The pia mater is a thin, membranous covering that closely follows the contour of the brain. The major arteries and veins serving the surface of the brain course within this layer.

The function of the meningeal linings is to protect the brain, holding structures in place during movement and providing support for those structures. To provide this protection, the linings must conform to the structure of the brain. As part of this support, the dura mater takes on four major infoldings. These infoldings of the dura separate major structures of the brain, providing some isolation. The four infoldings are the falx cerebri, falx cerebelli, tentorium cerebelli, and diaphragma sella. The falx cerebri and falx cerebelli are sagittal dividers, separating left and right structures of the brain, while the tentorium cerebelli and diaphragma sella separate brain structures by means of a transversely posed membrane.

The **falx cerebri** separates the two cerebral hemispheres with a vertical sheath of dura, running from the crista galli of the ethmoid to the tentorium cerebelli. The falx cerebri completely separates the two hemispheres down to the level of the corpus callosum (to be discussed). The **falx cerebelli** performs the same function for the cerebellum, separating the left and right cerebellar hemispheres for protection and isolation (see Figure 11-7).

The **tentorium cerebelli** is a horizontal dural shelf at the base of the skull that divides the cranium into superior (cerebral) and inferior (cerebellar) regions. The **diaphragma sella** forms a boundary between the pituitary gland and the hypothalamus and optic chiasm. The dura mater encircles the cranial nerves as they exit the brainstem. Because of its placement, the tentorium cerebelli supports the cerebrum and keeps its mass from compressing the cerebellum and brainstem, as would most certainly happen if the dural lining was absent. The dural shelves can be liabilities when trauma results in **subdural hematoma**, a release of blood through hemorrhage beneath the dura that can push on the cerebrum, causing the temporal lobe to herniate under the tentorium. Subdural hematoma may also cause a life-threatening herniation of the brainstem into the foramen magnum.

There are meningeal linings of the spinal cord as well, paralleling the structure and function of the cerebral meninges. At the foramen magnum, the meningeal linings are continuous with the spinal **meningeal linings**. The spinal meninges are broadly similar to those of the brain, with some exceptions. The dura of the brain adheres to the bone, but the dura of the spinal cord does not adhere to the vertebrae. As with the brain meninges, cerebrospinal fluid flows through the subarachnoid space. Likewise, the pia mater closely follows the surface of the spinal cord but serves an anchoring function as well. The cord is attached to the dura by means of 22 pairs of **denticulate ligaments** arising from the pia. The dura extends laterally to encapsulate the dorsal root ganglion. At the inferior cord, the pia is continuous with the filum terminale, which is attached to the first segment of the coccyx (see Figure 11-8).

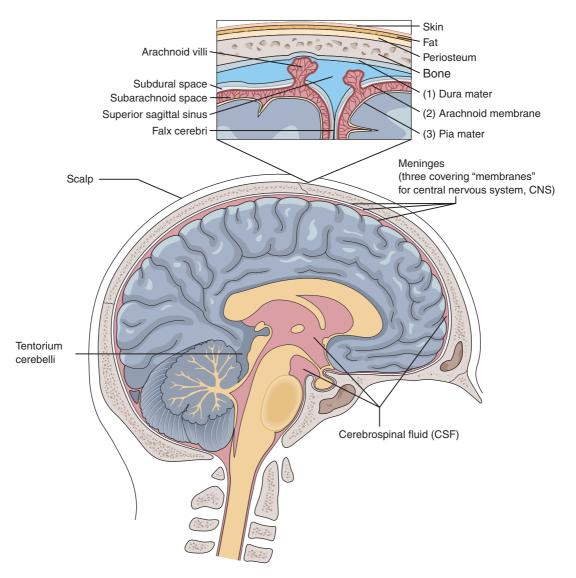

Figure 11-7. The falx cerebri separates the left and right cerebral hemispheres. The tentorium cerebelli separates the cerebellum from the cerebrum. The falx cerebelli (not shown) separates the cerebellar hemispheres.

Source: Delmar/Cengage Learning

Arnold-Chiari Malformation

Arnold-Chiari Malformation (or simply Chiari malformation) is a condition in which the space within the posterior skull is too small for the structures. Essentially, the cerebellum and brainstem can herniate through the foramen magnum, causing a number of signs. Included in the problems associated with Chiari malformation is dizziness, ataxia (gait problems of cerebellar origin), hydrocephaly (increased cerebrospinal fluid pressure from the occlusion of the cerebral aqueduct), and muscular weakness.

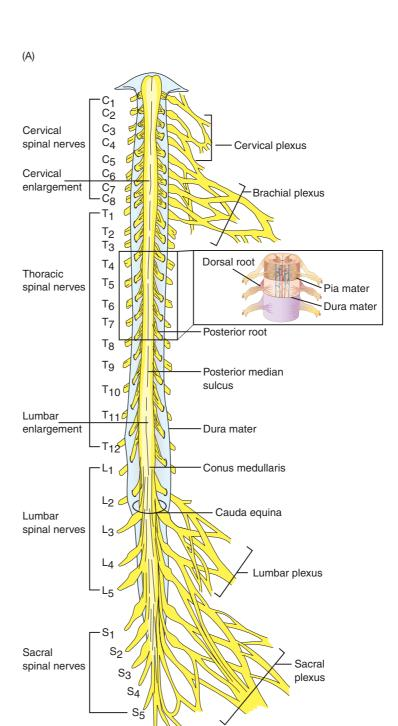

Figure 11-8. (A) Spinal cord and emerging spinal nerves. Note the inset showing the meningeal linings of the spinal cord. *(continues)*

Filum terminale

(B)

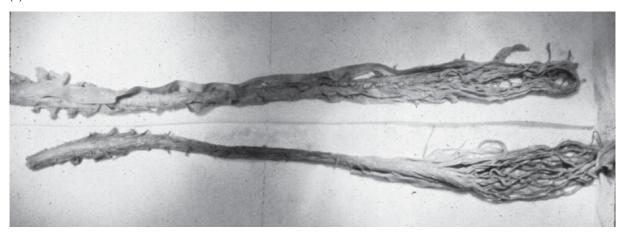

(C)

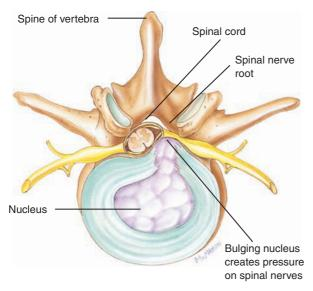

Figure 11-8 continued. (B) Photograph of excised spinal cords. (C) Illustration of herniated vertebral disc and subsequent compression of spinal nerves.



Hematoma

Hematoma is a pooling of blood, typically arising from the breakage of a blood vessel. Subdural hematoma involves intracranial bleeding beneath the dura mater caused by the rupture of cortical arteries or veins, usually because of trauma to the head. Pressure from the pooling blood displaces the brain, shifting and compressing the brainstem, forcing the temporal lobe under the tentorium cerebelli, and compressing cerebral arteries. This critically dangerous condition may not be immediately recognized, because it may take several hours before pooling blood sufficiently compresses the brain to produce symptoms such as reduced consciousness, hemiparesis, pupillary dilation, and other symptoms associated with compressed cranial nerves. Epidural hematoma, hematoma occurring above the dura mater, may result in a patient being initially lucid but displaying progressively decreasing levels of consciousness, reflecting compression of the brain.

Hematomas are characterized by the location of insult. Frontal epidural **hematomas** arise from blows to the frontal bone and may result in personality changes. Posterior fossa epidural hematomas arise from blows to the back of the head, producing visual and coordination deficits.

Together, the meningeal linings provide an excellent means of nurturing and protecting the CNS structures. The dura is a tough structure that provides a barrier between the bone of the skull and the delicate neural tissue, and to which blood vessels can be anchored as they pass to the cerebrum. The delicate pia mater completely envelopes the cerebrum, supporting the blood vessels as they serve the surface of the brain. Between the dura and pia is the arachnoid lining, through which a cushioning fluid, cerebrospinal fluid, flows (to be discussed). A similar network supports the spinal cord within the vertebral column. Thus, the meninges support the brain, separate major structures, and maintain the brain in its fluid suspension. In this manner, the brain is able to overcome many otherwise dangerous shocks from external acceleration, such as those experienced during falls or blunt trauma. You may wish to read the Clinical Note on "An Ounce of Prevention" for a brief discussion of what happens when these protective measures are not enough.

The Ventricles and Cerebrospinal Fluid

The CNS is bathed in **cerebrospinal fluid (CSF)**, which provides a cushion for the delicate and dense neural tissue as well as some nutrient delivery and waste removal. Examining the system of ventricles and canals through which the CSF flows will help you as we describe the cerebral cortex and subcortical structures. You will want to refer to Figure 11-9 for this discussion.

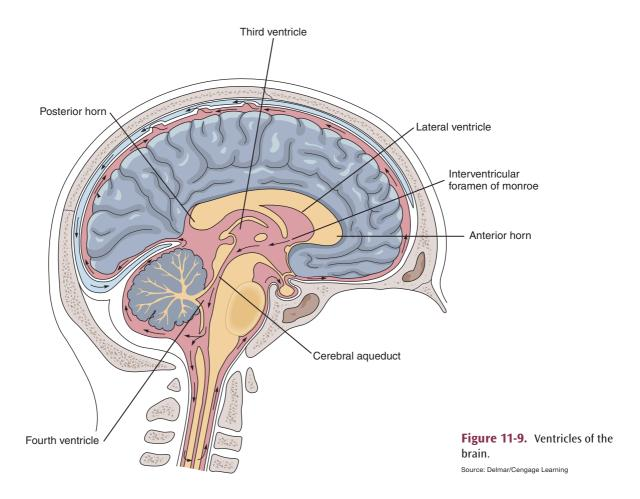

An Ounce of Prevention

Should you choose to work in a trauma center, a significant portion of your caseload will arise from traumatic brain injury (TBI). TBI is one of the leading causes of death in individuals under 24 years of age, with transportation-related brain injury far exceeding all other causes (falls, assaults, sport, firearms). The addition of seat and lap belts to automobiles has resulted in a reduction of death in automobile accidents arising from brain injury by nearly 50%. Unfortunately, use of alcohol is related to reduced seatbelt use and increased death arising from head injury during accidents. Mandatory use of helmets has reduced the frequency of brain injury in motorcycle accidents by 20 to 50% and up to 85% for bicycle riders.

Gunshot wounds to the head result in most deaths attributable to firearms, and handguns are involved in more than 60% of homicides. More than 40,000 people in the United States are killed by firearms annually. Whereas laws that restrict access to firearms are hotly debated as a constitutional issue, the ability to eliminate accidental firearm deaths through trigger lock systems could greatly reduce the carnage that occurs in the United States, a country in which nearly 50% of the households have firearms. You will want to refer to Mackay, Chapman, and Morgan (1997) for a thorough review of the causes and treatment in TBI.

The ventricles of the brain are spaces within the brain through which CSF flows. They are cavities that are, in reality, remnants of the embryonic neural tube. The system of ventricles consists of four cavities: the right lateral ventricle, the left lateral ventricle, the third ventricle, and the fourth ventricle. Within each ventricle is a **choroid plexus**, an aggregate of tissue that produces CSF. Whereas all ventricles produce CSF, the plexuses of the lateral ventricles produce the bulk of the fluid. The cavities are ideally suited to act as buffers for the delicate brain tissue. If you remember the discussion of the meningeal linings, you will recall that the cerebrum is supported by the tough dura and delicate pia and that CSF flows between these two linings within the arachnoid space. That CSF buffers the cerebral hemispheres and structures from sudden movements of the head (accelerations), and the addition of CSF within the brain by means of ventricles further buoys up the brain against trauma.

The paired **lateral ventricles** are the largest of the ventricles, composed of four spaces bounded superiorly by the corpus callosum and extending into each of the lobes of the cerebrum. They are shaped somewhat like horseshoes opened toward the front, but with posterior horns attached. The **anterior horn** projects into the frontal lobe to the genu of the corpus callosum. The medial wall is the septum pellucidum, and the inferior margin is the head of the caudate nucleus. The **central portion**, located within the parietal lobe, includes the region between the interventricular foramen of **Monro** and the splenium, with the superior border being the corpus callosum, the medial boundary being the septum pellucidum, and the inferior being portions of the caudate nucleus. The **posterior** or **occipital horn** extends into the occipital lobe to a tapered termination, with its superior and lateral surfaces being the corpus callosum. The **inferior horn** extends into the temporal lobe, curving down behind the thalamus to terminate blindly behind the temporal pole. The hippocampus marks the lower margin of the inferior horn. The lateral ventricles communicate with the 3rd ventricle via the interventricular foramen of Monro.

The **3rd ventricle** is the unpaired medial cavity between the left and right thalami and hypothalami. The roof of the 3rd ventricle is the tela choroidea, and the ventricle extends inferiorly to the level of the optic chiasm. The prominent **interthalamic adhesion** (massa intermedia or intermediate mass) bridges the ventricle, connecting the two thalami. The CSF of the lateral ventricle passes into the 3rd ventricle by means of left and right interventricular foramina.

The **4th ventricle** is shaped roughly like a diamond, projecting upward from the central canal of the spinal cord and lower medulla. This ventricle is difficult to envision because it is the space between the brainstem and cerebellum. One must remove the cerebellum to see the 4th ventricle. The floor of the 4th ventricle is the junction of the pons and the medulla, and the cerebellum forms the roof and posterior margin. The 4th ventricle has three openings or apertures. The median aperture (foramen of Magendie) and the paired left and

right lateral apertures (foramina of Luschka) permit CSF to flow into the subarachnoid space behind the brainstem and beneath the cerebellum (to be described).

Circulation of CSF. CSF is the clear, fluid product of the choroid plexus in each of the ventricles. It provides an excellent cushion to protect the brain against trauma and also serves a transport function, as mentioned previously. The volume of CSF in the nervous system is approximately 125 ml, which is replenished every seven hours. The fluid is under a constant pressure that changes with body position, and life-threatening conditions can develop should something occlude the pathway for CSF.

Circulation of CSF begins in each of the lateral ventricles, coursing through the interventricular foramina of Monro to the 3rd ventricle. From there, the fluid flows through the minute cerebral aqueduct to the 4th ventricle, where it drains into the subarachnoid space through the foramina of Luschka and Magendie to the cerebellomedullary cistern beneath the cerebellum and freely circulates around the brain and spinal cord. CSF then can course around the cerebellum and cerebrum to exit through the arachnoid granulation in sinuses of the dura mater and be absorbed by the venous system. Alternatively, the CSF will course downward through the foramen magnum and subarachnoid space around the spinal cord.

In summary, the **cerebral cortex** is protected from physical insults by cerebrospinal fluid and the meningeal linings, the dura, pia, and arachnoid mater.

- The meninges provide support for delicate neural and vascular tissue, with the dura dividing into regions that correspond to the regions of the brain supported.
- The **spinal meningeal linings** similarly protect the spinal cord from movement trauma.
- Cerebrospinal fluid originating within the **ventricles** of the brain and circulating around the spinal cord cushions these structures from trauma associated with rapid acceleration.

Cerebrum

Layers of Cerebrum. The cerebrum consists of two cerebral **hemispheres** or roughly equal halves of the brain (see Figure 11-11). The term **cortex** means "bark," referring to the bark or outer surface of a tree, and the cerebral cortex is the outer surface of the brain. The cortex is between 2 and 4 mm thick, being comprised of six cell layers.

The layers of the cerebrum consist of two basic cell types: pyramidal and nonpyramidal cells (see Figure 11-10). Pyramidal cells are large, pyramid-shaped cells that are involved in motor function. Pyramidal cells are oriented so that the apex of the pyramid is directed toward the surface of the cortex, with the base directed medially. A single apical dendrite projects through cortex layers toward the surface, whereas multiple basal dendrites course

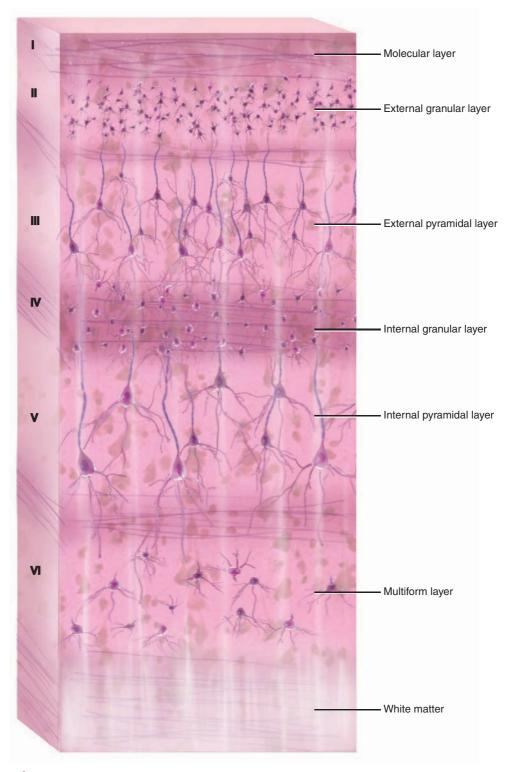

Figure 11-10. Cellular layers of the cerebral cortex. Layer I is termed the molecular layer, consisting of glial cells and axons from neurons. Layer II is the external granular layer, made up of small pyramidal cells. Layer III is the external pyramidal layer, made up of large pyramidal cells. Layer IV is the internal granular layer, which receives sensory input from the thalamus. Layer V is the internal pyramidal layer, and the cells from this layer project to distant motor sites. Layer VI is the multiform layer, consists of pyramidal cells that project to the basal ganglia, brainstem, and spinal cord.

laterally through the layer in which the cell body resides. Axons of pyramidal cells typically project to the white matter beneath the cortex or beyond, although they will have branches within the cortex itself.

Nonpyramidal cells are small and often stellate (star shaped) and are involved in sensory function or intercommunication between brain regions. Their axons typically project only a short distance, either within a cortex layer or adjacent layers. Functionally, these nonpyramidal cells connect local regions, whereas pyramidal cells project to more distant regions, as will be discussed later.

The outermost layer of the cerebral cortex consists mostly of glial cells and axons from neurons of succeeding layers. The second and third layers consist of small and large pyramidal cells, respectively, and are thus highly involved in motor function. The fourth layer receives sensory input from the thalamus and consists of nonpyramidal cells, whereas the fifth layer is made up of large pyramidal cells that project to motor centers beyond the cerebrum (basal ganglia, brainstem, spinal cord). The sixth layer also consists of pyramidal cells, although these project to the thalamus.

The layers have varying densities within the cerebrum, corresponding to the dominant function for a specific region. For instance, the pyramidal layers will be thickest in the areas of the cortex responsible for motor function, whereas the granular layers will be most richly represented in the areas of the brain that process predominantly sensory input. For example, the region of primary motor output (the motor strip, to be discussed) has extremely rich representation of the fifth layer, with a very thin fourth layer, while the primary sensory areas have a rich layer fourth with few cells in the pyramidal layers. Areas involved in the association of sensory and motor functions will have representation of both sensory and motor layers.

Much of our early knowledge concerning the cell structure of the cortical layers arose from the work of Korbinian Brodmann in the early part of the twentieth century (Kandel, 1991). His microscopic examination of the cerebral cortex revealed the dominant cell types of the cortical layers, and his keen analysis showed that the localized areas of the brain were dominated by specific cell types, as discussed. From his work came what has become known as the "Brodmann map" of the cerebrum (see Figure 11-12), a tool that remains a mainstay for navigating the regions of the cerebrum. Brodmann's observations proved to be quite important, and his notation has served many decades of neuroscience study. You will want to refer to this figure as we discuss landmarks of the superficial cortex.

Landmarks of Cerebrum. The **cerebral longitudinal fissure** (also known as the **superior longitudinal fissure** and the **interhemispheric fissure**) separates the left and right cerebral hemispheres, as can be seen in Figure 11-11 and the photograph in Figure 11-13. You will remember from our discussion of the meningeal linings that the falx cerebri runs between the two hemispheres through this space. The cerebral longitudinal fissure completely separates the hemispheres

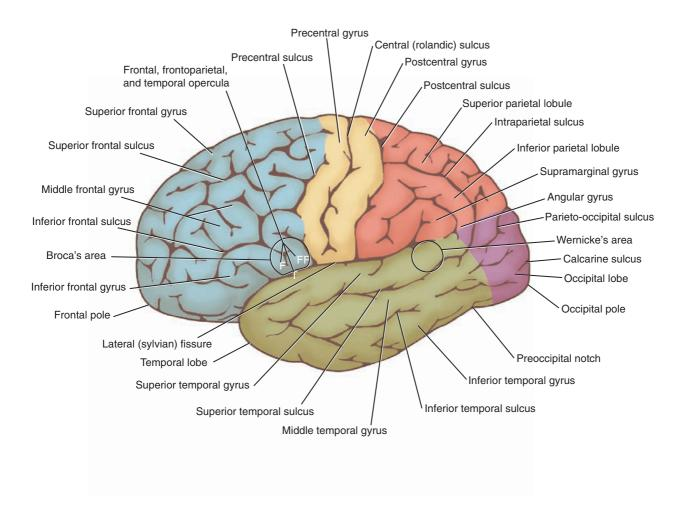

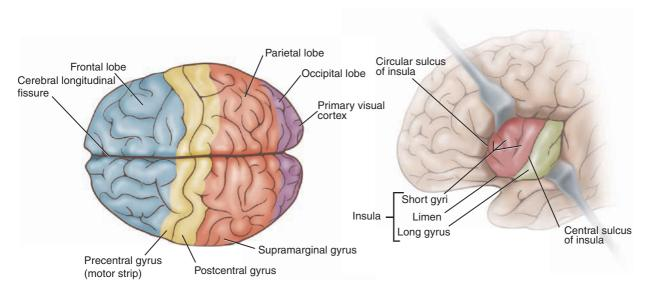

Figure 11-11. Major landmarks of the cerebrum as seen from above and from the side. Note that the insular cortex (insula, bottom left) is typically hidden from view.

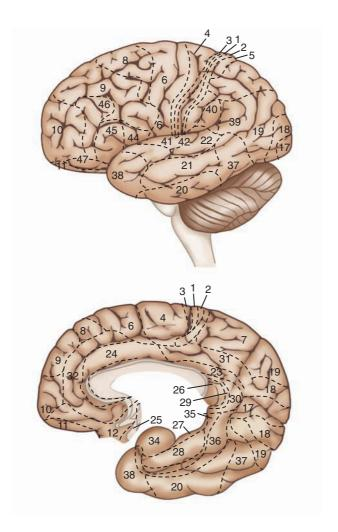

Figure 11-12. Brodmann map of lateral and medial cerebrum.

down to the level of the corpus callosum, a major group of fibers providing communication between the two hemispheres, as will be discussed. Within the cerebral longitudinal fissure reside the anterior cerebral artery and its collaterals (to be discussed).

As you can also see in the photograph of Figure 11-13, the surface of the brain is quite convoluted. Early in development, the cerebral cortex has few of these furrows and bulges, but as the brain growth outstrips the skull growth, the cerebral cortex doubles in on itself. The result of this is greatly increased surface area, translating into more "neural horsepower." You can think of the surface as a topographical map with mountains and valleys. The mountains (**convolutions**) in this case are called **gyri** (singular, **gyrus**) and the infolding valleys that separate the gyri are called **sulci** (singular, **sulcus**). If the groove is deeper and more pronounced, it is termed a **fissure**. These sulci, fissures, and gyri provide the major landmarks for navigating the cerebral cortex.

We divide the cerebral cortex into five lobes. Four of them are reasonably easy to see and are named after the bones with which they are associated (see Figures 11-13 and 11-14), but one of these lobes

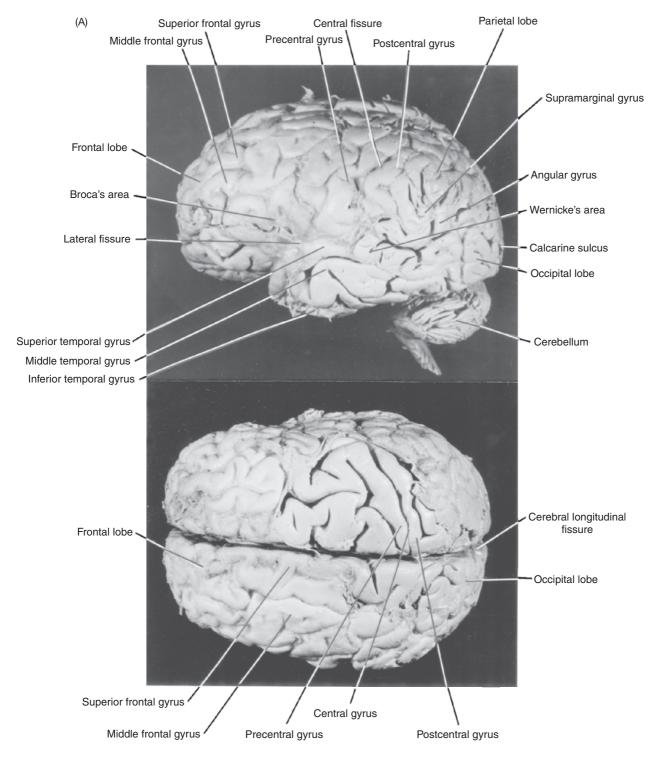

Figure 11-13. (A) Lateral (upper) and superior (lower) views of cerebral cortex. Note that the pia mater may be seen in portions of both photographs. *(continues)*

(B)

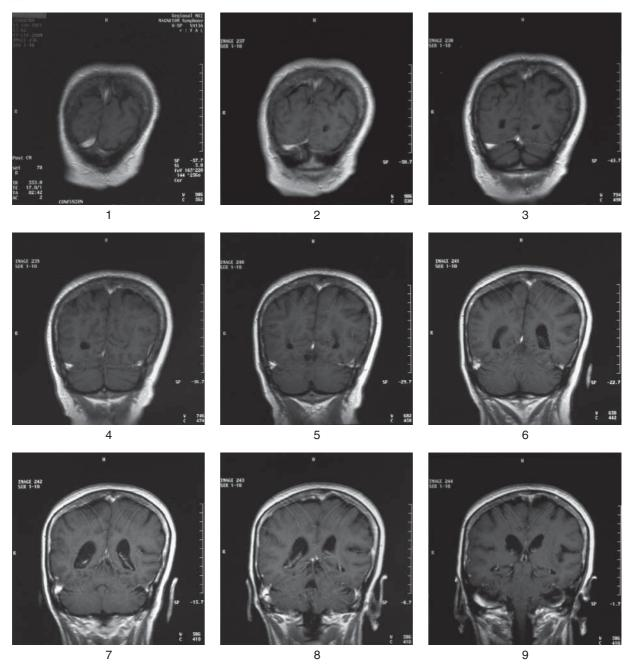

Figure 11-13 continued. (B) Magnetic resonance image of head, revealing brain structures. Note that a tumor emerges in the 12th slice, appearing lighter (denser) than the surrounding tissue. *(continues)*

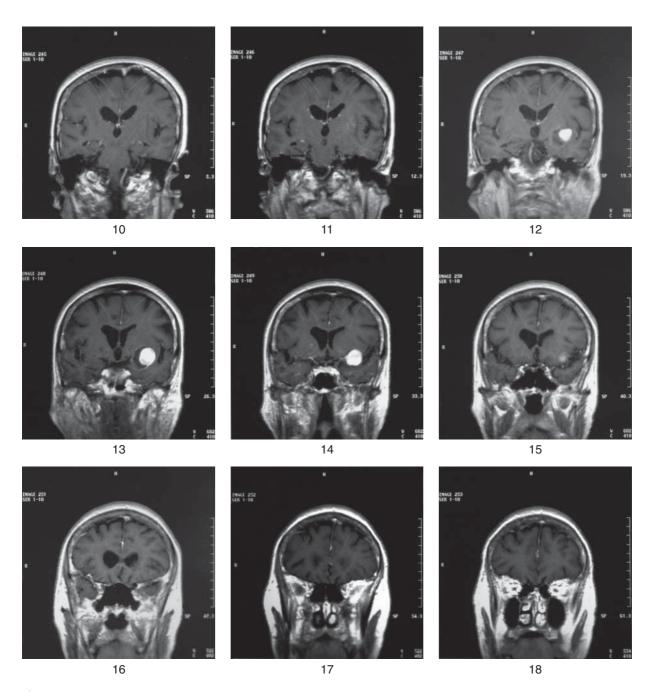

Figure 11-13. (B) (continued)
Source: Delmar/Cengage Learning



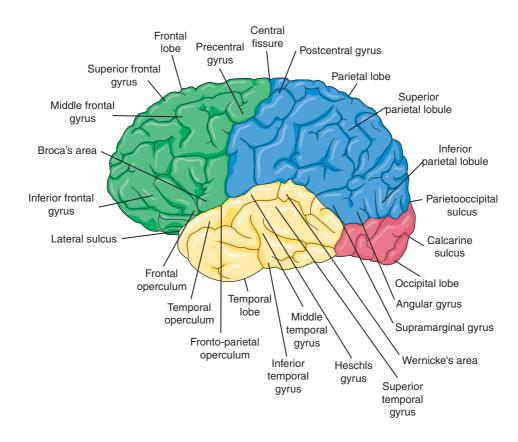

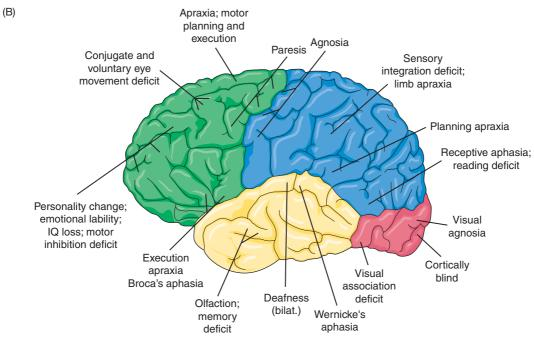

Figure 11-14. (A) Landmarks of the left cerebral hemisphere. (B) Effects upon function of lesion at different cerebral locations.

(insular) requires some thought and imagination. The five lobes are the frontal, parietal, occipital, temporal, and insular lobes.

Before differentiating the lobes of the brain, it will help to identify some major landmarks. Two prominent sulci serve as benchmarks in our study of the cerebral cortex. The lateral sulcus (also known as the **Sylvian fissure**) divides the temporal lobe from the frontal and anterior parietal lobes. The **central sulcus** (also known as the **Rolandic sulcus** or **Rolandic fissure**) separates the frontal and parietal lobes entirely. The central sulcus is the very prominent vertical groove running from the cerebral longitudinal fissure to the lateral sulcus, terminating in the inferior parietal lobe. As you can see in the sagittal section of Figure 11-15, this sulcus does not extend far down the medial surface.

Frontal Lobe. The frontal lobe is the largest of the lobes, making up one-third of the cortex (see Figure 11-14). This lobe predominates in planning, initiation, and inhibition of voluntary motion, as well as cognitive function, as we shall see in Chapter 12. The frontal lobe is the anterior-most portion of the cortex and is bounded posteriorly by the central sulcus. The inferior boundary is the lateral sulcus, and the medial boundary is the longitudinal fissure.

Three gyri run parallel to the longitudinal fissure in the frontal lobe. The **superior frontal gyrus** borders the longitudinal fissure and is

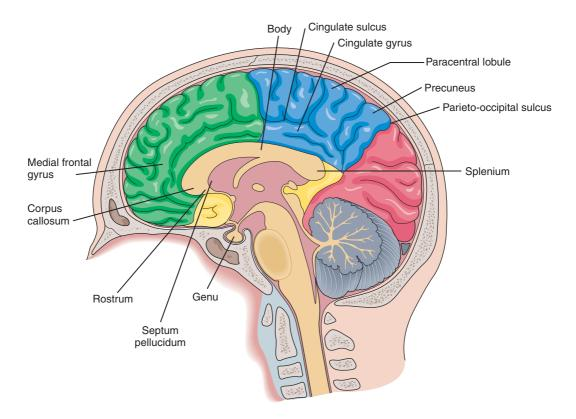

Figure 11-15. Medial surface of the cerebral cortex.

separated from the **middle frontal gyrus** by the **superior frontal sulcus**. The **inferior frontal gyrus** includes an extremely important region known as the **pars opercularis** or simply the **frontal operculum** (see Figure 11-14). This area overlies one of the "hidden lobes," the insular cortex. The frontal operculum is more commonly referred to as **Broca's area**, an extremely important region for speech motor planning within the dominant hemisphere, as will be discussed in Chapter 12. Another important region of the inferior frontal gyrus is the **pars orbitale** or **orbital region**, the region of the inferior frontal gyrus overlying the eyes. The pars orbitale and anterior regions of the upper frontal lobe are associated with memory, emotion, motor inhibition, and intellect.

Another important landmark of the frontal lobe is the **precentral gyrus** or **motor strip**. It is anterior to the central sulcus (thus the name "pre-central") and is the site of initiation of voluntary motor movement. Anterior to the motor strip is the premotor region, generally involved in motor planning. This region includes portions of the superior, middle, and inferior frontal lobes but is indicated functionally as area 6 on the Brodmann map. The upper and medial portions of area 6 are called the **supplementary motor area (SMA)**. Axons from the motor strip and the SMAs give rise to the corticospinal and corticobulbar tracts, the major motor tracts of voluntary movement on the side of the body opposite to the area of the cortex giving the command. That is, a command arising from the left hemisphere to move the little finger will cause the finger of the right hand to twitch. We will discuss the mechanism for this **contralateral innervation** when we discuss the pathways of the brain.

The areas of the motor strip serving regions of the body have been well mapped. As you can see from Figure 11-16, different regions of the motor strip serve different regions of the body. The face, head, and laryngeal regions are on the far lateral edge, whereas the leg, thigh, and thorax are represented on the more medial surface of the superior cortex. If you compare this with the location of Broca's area on the side view of the hemisphere in Figure 11-14, you will see that these two regions are in close proximity. That is to say, you should begin to recognize that the area for motor function for the speech mechanisms (larynx, lips, facial muscles, muscles of mastication) is immediately adjacent to Broca's area, the region responsible for planning the motor act for speech. We will say more about the organization of this region in Chapter 12.

Parietal Lobe. Look at the parietal lobe in Figure 11-14. The parietal lobe is the primary reception site for somatic (body) sense. That is, all senses that reach consciousness terminate within the parietal lobe. The anterior boundary of the parietal lobe is the central sulcus, and the inferior boundary is the lateral sulcus. To define the posterior boundary, one must identify the **parieto-occipital sulcus** and draw an imaginary line to the **preoccipital notch**.

The **postcentral gyrus** is the sensory counterpart to the motor strip. The motor strip is the site of motor output, and the postcentral gyrus is the primary site of sensory input. This area receives somatic

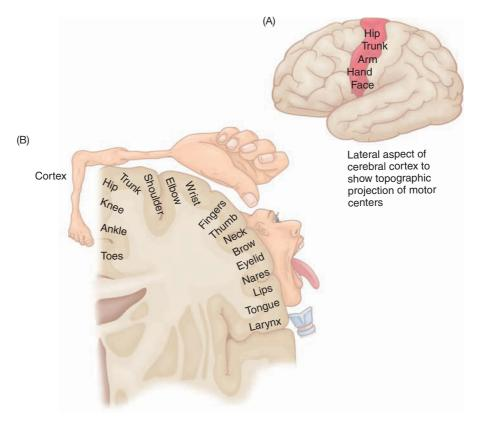

Figure 11-16. (A) Right hemisphere, displaying regions of motor strip governing activation of specific muscle groups. (B) Homunculus revealing areas of representation on the motor strip. Note that this represents a frontal section through the cerebral cortex. Size of structure drawn represents the degree of neural representation of the given structure (i.e., neural density).

homunculus: L., little man

sensation from various body regions. Remember that motor function is spatially arrayed along the motor strip: The same is true for the postcentral gyrus. The distribution of sensory function by body region is quite close to that of the motor strip. Virtually all somesthetic sensation that reaches consciousness will terminate in this region, although the sensation from the left part of the body is projected to the right hemisphere.

Posterior to the postcentral gyrus is the **postcentral sulcus**, providing the anterior margin for the superior and inferior parietal **lobules**, separated by the **intraparietal sulcus**. The inferior parietal lobule is an important cortical association area, integrating information related to vision (from the occipital lobe), audition (from the temporal lobe), and somatic sense (from the parietal lobe). This inferior lobule is also quite important. It is divided into the supramarginal and angular gyri. The angular gyrus is particularly important in (but not solely responsible for) the comprehension of written material. The supramarginal gyrus is involved in motor planning for speech.

■ Bigger Is Better?

Size is not everything. We like to think that human brains are large, and they are in relation to, for instance, a chimpanzee. The human brain is about 1600 grams, whereas that of a chimp is about 500 grams. Unfortunately, a bottlenose dolphin also has a 1600 gram brain, and the sperm whale has an 8000 gram brain. So, does size matter? Clearly, size of the brain is directly related to body size. Human brains are, remarkably, three times larger than our body size would predict, which does place us in a class of our own. Unfortunately, knowledge does not always imply wisdom, and the human brain seems capable of calculating ways to get in trouble that far outweigh the three-to-one advantage we have!

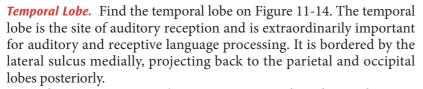

The superior temporal gyrus runs posteriorly to the angular gyrus of the parietal lobe and is separated from the middle temporal gyrus by the superior temporal sulcus. The superior temporal gyrus is of profound importance in both speech-language pathology and audiology. If you look at the upper surface of the superior temporal lobe (area 41), you will see Heschl's gyrus, the location of the brain to which all auditory information is projected. The region actually includes a portion of the medial surface of the temporal lobe, as described in detail in Chapters 7 and 8. Lateral to Heschl's gyrus is area 42, a higher-order processing region for auditory stimulation. The posterior portion of the superior temporal gyrus is the functionally defined region known as Wernicke's area. Damage to this area of the dominant hemisphere results in disturbances in spoken language decoding, often profound. The middle temporal gyrus and inferior temporal gyrus are regions of higher-level processing. The inferior temporal gyrus lies within the middle fossa of the skull.

Occipital Lobe. Identify the occipital lobe on Figure 11-14. The occipital lobe is the posterior limit of the brain. The occipital lobe is the region responsible for receiving visual stimulation, as well as some of the higher-level visual processing. The occipital lobe rests on the tentorium cerebelli discussed previously, with its anterior margin being the parieto-occipital sulcus. The regions surrounding the calcarine sulcus are the primary reception areas for visual information. The calcarine sulcus and parieto-occipital sulcus mark the boundaries of the wedge-shaped cuneus. Lateral to the calcarine sulcus is the lingual gyrus.

Insula. Find the insular cortex on Figure 11-11. The insular cortex, or **island of Reil**, is located deep to a region of the cerebrum known as the operculum. The operculum consists of regions of the temporal

cuneus: L., wedge

insula: L., island

lobe (medial areas 38, 41, 42), parietal lobe (inferior areas 1, 2, 3, and 40), and frontal lobes (areas 44, 45, and inferior 6) along the lateral sulcus. These regions, which overlie the insular cortex, are known as the temporal operculum, fronto-parietal operculum, and frontal operculum.

To see the insular cortex, you would have to pull the temporal lobe laterally and lift up the frontal and parietal opercula. Upon doing that, you would see the **circular sulcus** that surrounds the insula, deep in the lateral sulcus. The central sulcus of the insula divides the insula into anterior short gyri and a single posterior long gyrus.

Limbic system. The limbic system is not an anatomically distinct region, but one arising from functional relationships associated with motivation, sex drive, emotional behavior, and affect. The limbic system includes the uncus (formed by the amygdala), parahippocampal gyrus, cingulate gyrus, and olfactory bulb and tract, as well as the hippocampal formation and the dentate gyrus, structures we shall discuss again (see Figure 11-17).

To summarize, the **cerebrum** is divided into two grossly similar, mirror-image **hemispheres** that are connected by means of the massive corpus callosum.

- The gyri and sulci of the hemispheres provide important landmarks for lobes and other regions of the cerebrum.
- The **temporal lobe** is the site of **auditory reception** and Wernicke's area.
- The temporal lobe is the prominent lateral lobe separated from the parietal and frontal lobes by the **lateral fissure**.

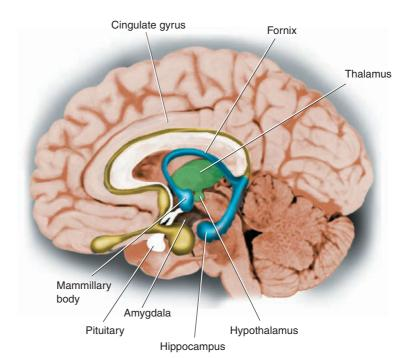

Figure 11-17. Schematic of components of the limbic system. (Modified from Carpenter, 1991.)

- The anterior-most region is the **frontal lobe**, the site of most voluntary **motor activation** and the important speech region known as **Broca's area**.
- Adjacent to the frontal lobe is the parietal lobe, the region of somatic sensory reception.
- The **occipital lobe** is the most posterior of the regions, the site of **visual input** to the cerebrum.
- The **insular lobe** is revealed by deflecting the temporal lobe and lies deep in the **lateral sulcus**.
- The **operculum** overlies the insula, and the functionally defined **limbic lobe** includes the **cingulate gyrus**, **uncus**, **parahippocampal gyrus**, and other deep structures.

Medial Surface of Cerebral Cortex

Viewing a sagittal section of the brain reveals a number of extremely important landmarks. As you can see from Figure 11-15, the **corpus callosum** is the large, dominating structure immediately inferior to the cerebral gray matter. It is the "information superhighway" of the brain. It provides communication concerning sensation and memory among the diverse regions of the two hemispheres by means of myelinated fibers. That is to say, any information arising in the left postcentral gyrus will be potentially shared by the right postcentral gyrus, so that each hemisphere "knows" what the other one knows.

The corpus callosum makes up the roof of the lateral ventricles and the floor of the cerebral longitudinal fissure. The corpus callosum is divided into four major regions: rostrum, genu, body, and splenium. Fibers that course from one hemisphere to the other through the **genu** serve the anterior frontal lobes. Fibers of the posterior frontal lobes and parietal lobes course through the **body** (or **trunk**) of the corpus callosum. Information from the temporal and occipital lobes passes from one hemisphere to the other by means of the **splenium**.

Now look at the paracentral lobule in Figure 11-15. The **paracentral lobule** is in the superior aspect of the medial cortex. This landmark is the reflected union of the precentral and postcentral gyri of the frontal and parietal lobes, respectively. Posterior to the paracentral lobule is the **precuneus**, which is separated from the **cuneus** by the **parieto-occipital sulcus**. The **cingulate gyrus**, a major structure of the limbic system, dominates the region immediately superior to the corpus callosum.

Inferior Surface of Cerebral Cortex

Figure 11-18 shows the inferior cerebral cortex. The anterior portion is the **orbital surface** of the frontal lobe, so called because it is above the eyes and optic pathways. You can also see the inferior surface of the temporal lobe. In the posterior aspect is the inferior surface of the occipital lobe. Let us look at some of the landmarks of that region.

The **olfactory sulcus** is superior to the olfactory tract and bulb. As we will discuss, the olfactory mechanisms relay information concerning smell from the sensors within the nasal mucosa to the brain.

corpus callosum: L., large (or hard) body

genu: L., knee

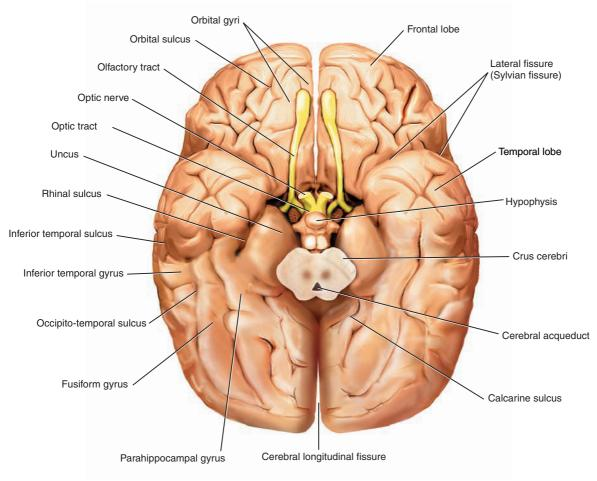

Figure 11-18. Inferior surface of the cerebral cortex.

The parahippocampal gyrus is the medial-most portion of the cerebral cortex. This gyrus and the prominence known as the **uncus** combine with the lateral olfactory stria to make up the primary olfactory cortex, also known as the **pyriform lobe**. Within the parahippocampal gyrus is the important hippocampus, a structure deeply involved in memory.

From this view, you can also see the undersurface of the inferior temporal gyrus and the calcarine sulcus of the occipital lobe. Visible also is the splenium of the corpus callosum, as well as the cerebral aqueduct (discussed with ventricles). Note also the pituitary gland or **hypophysis**, an important structure for autonomic regulation mediated by the hypothalamus.

Myelinated Fibers

The gray matter of the cortex is predominantly made up of neuron bodies, whereas the **white matter** of the brain represents myelinated axon fibers. These fibers make up the communication link between the neurons, and without them there would be no neural function.

In diseases that cause **demyelination** of the fibers, dysfunction of the areas served is virtually guaranteed.

There are three basic types of fibers: projection fibers, association fibers, and commissural fibers.

Projection Fibers. The tracts running to and from the cortex to the brainstem and the spinal cord are made up of **projection fibers**. Projection fibers connect the cortex with distant locations. The **corona** radiata is a mass of projection fibers running from and to the cortex (see Figure 11-19). It condenses as it courses down, forming an "L" shape as it reaches a location known as the internal capsule. The anterior limb of the internal capsule separates the caudate nucleus and the putamen of the basal ganglia and serves the frontal lobe. The **posterior limb** includes the **optic radiation**, which is a group of fibers projecting to the calcarine sulcus for vision. Nearly all the *afferent* fibers within the corona radiata arise from the thalamus, the major sensory relay of the brain. The point of juncture of the anterior and posterior limbs is called the **genu**. *Efferent* fibers from the cortex make up the motor tracts. We will discuss these tracts shortly.

Association Fibers. The second group of fibers consists of **association fibers**. Association fibers provide communication between regions of the same hemisphere. For example, they may connect the superior temporal gyrus with the middle temporal gyrus within the left hemisphere.

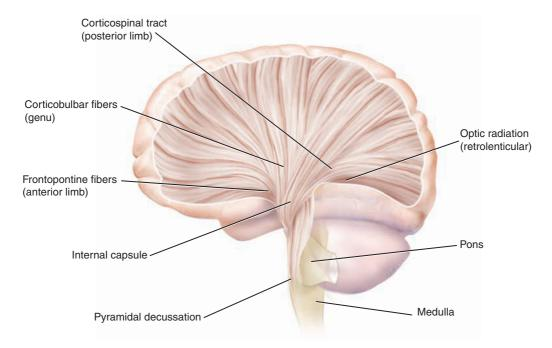

Figure 11-19. Corona radiata as it passes through the internal capsule. Note that the anterior limb of the internal capsule includes fibers from the frontal lobe, and the genu of the internal capsule includes fibers of the corticobulbar tract. The corticospinal tract passes through the posterior limb of the internal capsule.

There are both long and short association fibers. **Short association fibers** connect neurons of one gyrus to the next, traversing the sulcus. The **long association fibers** interconnect the lobes of the brain within the same hemisphere. The **uncinate fasciculus** connects the orbital portion, inferior, and middle frontal gyri with the anterior temporal lobe. The extremely important arcuate fasciculus permits the superior and middle frontal gyri to communicate with the temporal, parietal, and occipital lobes. The arcuate fasciculus has long been held to be the dominant pathway between Broca's and Wernicke's areas. We now know that the inferior parietal lobule connects the two portions of the arcuate fasciculus, apparently within the supramarginal gyrus (Ffytche, 2005). A lesion of the arcuate fasciculus can result in **conduction aphasia**, in which expressive language and receptive language remain essentially intact but the individual remains unable to repeat information presented auditorily. The **cingulum**, the white matter of the **cingulate gyrus**, connects the frontal and parietal lobes with the parahippocampal gyrus and temporal lobe. At birth only a small number of axons are myelinated. Myelination begins in earnest after birth, and is completed around 30 years of age. It correlates well with the development of cognitive and motor functions in various parts of the brain, beginning in the posterior brain and working forward as you grow. Thus, the occipital and parietal lobes will have completed myelin before the frontal lobes, which are the final lobes to become myelinated. It has been hypothesized that this slow myelination process is responsible for the poor judgment shown by teenagers at times.

Commissural Fibers. The third group of fibers is the **commissural fibers**. The corpus callosum is the major group of commissural fibers. Commissural fibers run from one location on a hemisphere to the corresponding location on the other hemisphere, such as from the supramarginal gyrus of the left parietal lobe to that of the right parietal lobe. We have already discussed one of the groups of commissural



Multiple Sclerosis

There are a number of demyelinating diseases, conditions that cause degeneration of the brain myelin. Multiples sclerosis (MS) is a disease in which an individual's immune system attacks the myelin of the brain. As the name indicates, multiple areas of the brain myelin are affected, causing diffuse symptoms. The myelin is damaged or destroyed, and replaced with a scarlike plaque (sclerotic plaque), which greatly inhibits neural conduction. Early signs are often vestibular or balance dysfunction and optic neuritis (inflammation of the optic nerve). A subtype of MS is relapsing-remitting, in which an individual undergoes periods of disease activity followed by periods of remission in which signs and symptoms are not apparent.

fibers, the corpus callosum. Another important group of fibers makes up the **anterior commissure**. The anterior commissure crosses between hemispheres to connect the right and left olfactory areas as well as portions of the inferior and middle temporal gyri.

Anatomy of the Subcortex

Basal Ganglia. The basal ganglia (or basal nuclei) are a group of cell bodies intimately related to the control of background movement and initiation of movement patterns. The ganglia included under the broader term of basal ganglia include the **caudate nucleus** (including head, body, and tail), the **putamen**, and the **globus pallidus**. Some consider the **amygdaloid body** (or **amygdala**) to be part of the basal ganglia, but it is generally included within the limbic system. Functionally, the **subthalamic nuclei** and **substantia nigra** may be included as well, because of their central role in basal ganglia activity.

Visualizing the basal ganglia is a challenge. The relationship of the parts may be seen in Figure 11-20. The **head of the caudate nucleus** is anteriorly placed, the **body** courses up and back, and the **tail** curves down. The **amygdaloid body** is adjacent to the tail but does not fuse with it. The **globus pallidus** and **putamen** attach to and reflect back on the caudate body.

The combination of globus pallidus and putamen is referred to as the **lentiform** or **lenticular nucleus** because their combined nuclei are lens shaped. The putamen and caudate nucleus together are referred to

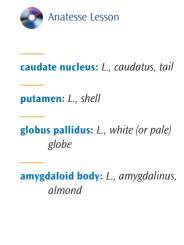

lentiform nucleus: L., lentis, lens

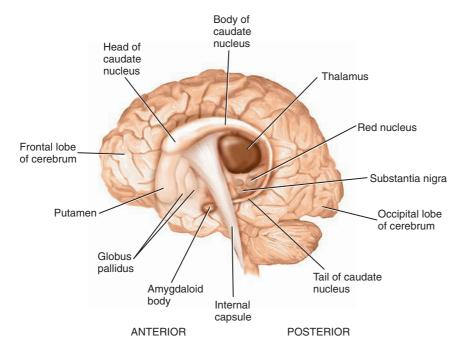

Figure 11-20. The basal ganglia consist of the caudate nucleus, amygdala, globus pallidus, and putamen. The basal ganglia are shown in relation to the other subcortical structures, including the diencephalic thalamus and hypothalamus, as well as the red nucleus and substantia nigra.

corpus striatum: L., striped body

as the **striatum**. The **corpus striatum** includes the striatum (putamen and caudate) and globus pallidus. (The corona radiata forming the internal capsule perforates the caudate and putamen, giving a striped appearance—hence the term "striated body.")

Within the brain, the lentiform nucleus (globus pallidus and putamen) is lateral to the internal capsule, and the caudate is medial to the internal capsule. The head of the caudate protrudes into the anterior horn of the lateral ventricle. The body makes up a portion of the floor of the lateral ventricle and is lateral to the superior thalamus. The amygdaloid body lies in the roof of the inferior horn of the lateral ventricle. Lesions to the basal ganglia result in extrapyramidal dysfunction, including hyperkinetic and hypokinetic dysarthrias.

Hippocampal Formation. The hippocampal formation is strongly implicated in memory function and is part of the rhinencephalon. It communicates with the hypothalamus, which is related to visceral function and emotion, and to portions of the temporal lobe associated with memory function. As you can see from Figure 11-21, the hippocampal formation includes the parahippocampal gyrus and

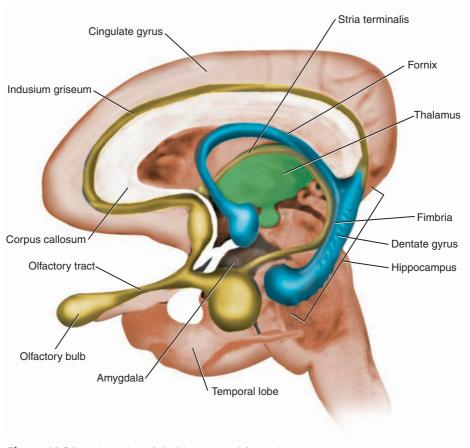

Figure 11-21. Orientation of the hippocampal formation.

makes up a portion of the floor of the inferior horn of the lateral ventricle. Just lateral to the parahippocampal gyrus is the fusiform gyrus, also known as the fusiform face area. It appears to be specialized to recognize faces of individuals (Tsao, Feriwald, Tootell & Livingstone, 2006).

Figure 11-22 shows a cross section through the hippocampus. The hippocampal formation is a functionally related group of nuclei, including the hippocampus, dentate gyrus, entorhinal cortex, subiculum, presubiculum, and parasubiculum. There are three major subdivisions of the hippocampus: CA3, CA2, and CA1. The entorhinal cortex is, for the most part, the input gateway for the hippocampus, receiving input from subcortical (olfactory) and cortical (cingulated gyrus, insula, orbitofrontal cortex, and superior temporal gyrus) regions. Axons from the entorhinal cortex project to the dentate gyrus via the perforant pathway. Unlike most cortical areas, this projection is a one-way street. Most cortical regions have reciprocal connections: If the precentral gyrus projects to the postcentral gyrus, the postcentral gyrus will also project to the same area of the precentral gyrus. This unidirectional input is a unique feature of the hippocampal formation. In the same way, mossy fibers from the dentate nucleus project in oneway fashion to the pyramidal cells in CA3 of the hippocampus. The pyramidal cells then project to CA1, which projects to the subiculum. It is not until the level of CA1 that there is reciprocal projection back to the entorhinal cortex. The hippocampus is made up of 6 cell layers, much as the cerebral cortex.

The **pes hippocampus** ("foot of the hippocampus") is the anterior projection of the hippocampus, and the fimbria of hippocampus is a medial layer of white fibers that are continuous with the fornix. The **fornix** is a near-circle of myelinated fibers terminating in the mammillary body and provides most of the communication pes hippocampus: L., foot of hippocampus

fimbria: L., fringe

fornix: L., arch

mammillary body: L., mamillia, nipple

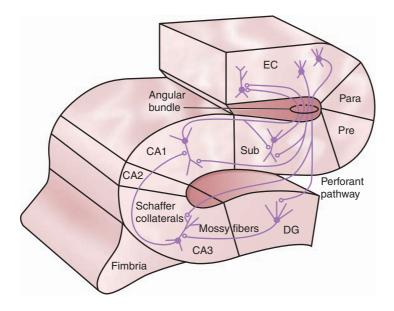

Figure 11-22. Cross section through the hippocampus. Note the following: CA1, (Cornu Ammonis) area 1; CA2, (Cornu Ammonis) area 2; CA3, (Cornu Ammonis) area 3; Para, Parasubiculum; Pre, Presubiculum; Sub, Subiculum; EC, Entorhinal cortex; and DG, Dentate gyrus.

Based on Source: From view of Amaral & Lavenex, 2007.

dentate: L., referring to tooth; notched; toothlike

between the hippocampus and the hypothalamus. It contains commissural fibers that permit communication with the opposite hippocampus.

The **dentate gyrus** (dentate fascia) lies between the fimbria of the hippocampus and the parahippocampal gyrus and continues as the indusium griseum. The **indusium griseum** is a layer of cell bodies that overlies the corpus callosum and becomes continuous with the cingulate gyrus.

Diencephalic Structures. The diencephalon is composed of the thalamus, epithalamus, hypothalamus, and subthalamus. This is a small and compact region.

Thalamus. The paired thalami are the largest structures of the diencephalon and are the final, common relay for sensory information directed toward the cerebral cortex. All sensation, with the exception of olfaction, passes through the thalamus, making it an exceedingly important region of the brain. Of those sensations, only pain (and possibly temperature) sense is consciously perceived at the thalamus, but pain cannot be localized without cortical function.

The **reticular activating system** that arises from the thalamus is the functional system responsible for arousing the cortex and perhaps for focusing cortical regions to heightened awareness. In addition, the thalamus is the primary bridge for information from the cerebellum and globus pallidus to the motor portion of the cerebral cortex. Each of the nuclei that communicate with a cortical region also receives efferent, corticothalamic projections from the same region.

The thalami form a portion of the lateral walls of the 3rd ventricle and are separated from the globus pallidus and putamen by the internal capsule. Fibers from the thalamus project to the cortex via the internal capsule and corona radiata. The thalamus is composed of 26 nuclei in three regions defined by the internal medullary lamina.

Thalamic nuclei may be organized into functional categories (see Figure 11-23). **Specific thalamic nuclei** communicate with specific regions of the cerebral cortex. **Association nuclei** communicate with association areas of the cortex. Subcortical nuclei have no direct communication with the cerebral cortex. There are some critically important nuclei for those of us in speech-language pathology and audiology. The pulvinar is a critically important nucleus related to language function, and damage to this nucleus can result in aphasia, an acquired language deficit. The lateral geniculate body is a visual relay, whereas the medial geniculate body is the last auditory relay of the auditory pathway before reaching the cerebral cortex.

Epithalamus. The most prominent structures of the epithalamus include the pineal body, which is a gland involved in the development of gonads, the **habenular nuclei** and **habenular commissure**, the **striae medularis**, and the **posterior commissure**. The habenular nuclei receive input from the septum, hypothalamus, brainstem, raphe nuclei,

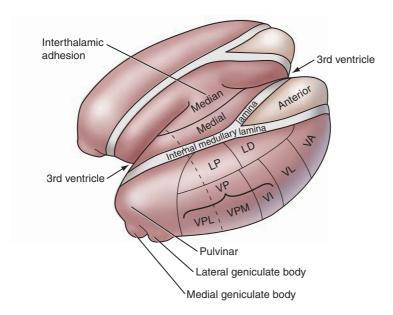

Figure 11-23. Major nuclei of the thalamus. Critical nuclei for speech-language pathology and audiology include the medial geniculate body (input to the core of the auditory cortex), lateral geniculate body (input to visual cortex), pulvinar (language function), ventral posteriomedial nucleus (input to anterolateral belt auditory cortex), and lateral dorsal nucleus (input to the parabelt of the auditory cortex). Note the following: LD, lateral dorsal nucleus; LP, lateral posterior nucleus; VA, ventral anterior nucleus; VI, ventral intermedial nucleus; VP, ventral lateral nucleus; VP, ventral posterior nucleus; and VPM, Ventral posteromedial nucleus.

Based on Source: After view of Netter, 1988

and ventral tegmental area via the habenulopeduncular tract and stria medullaris. Connections with the thalamus, hypothalamus, and septal area from the habenular nuclei are via the habenulopeduncular tract (fasciculus retroflexus), terminating in the interpeduncular nucleus, which projects to those structures. The posterior commissure consists of decussating fibers of the superior colliculi, nuclei associated with visual reflexes.

Subthalamus. The major landmark of the subthalamus is the **subthalamic nucleus**, a lentiform structure on the inner surface of the internal capsule. Many fibers project through the subthalamus en route to the thalamus. The subthalamus receives input from the globus pallidus and the motor cortex and is involved in the control of striated muscle. Lesions to it have been known to produce the violent, uncontrolled flailing movements of arms and legs known as **ballism**. Unilateral lesion produces **hemiballism** of the contralateral side.

Hypothalamus. The hypothalamus makes up the floor of the 3rd ventricle. Although it is comprised of numerous nuclei, it is generally divided into preoptic, mammillary, and tuberal regions (see Figure 11-24).

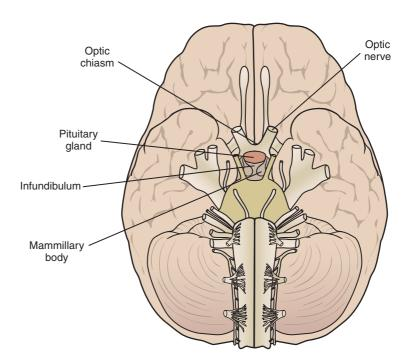

Figure 11-24. Structures of the hypothalamus visible from an inferior view.

The hypothalamus provides the organizational structure for the **limbic system.** Through interaction with the other components of this system (cingulate gyrus, septal area, parahippocampal gyrus, amygdala, and hippocampal formation), the hypothalamus regulates reproductive behavior and physiology, desire or perception of need for food and water, perception of satiation, control of digestive processes, and metabolic functions (including maintenance of water balance and body temperature). Damage to the hypothalamus can result in the loss of appropriate autonomic responses, such as heart-rate acceleration and sweating, shivering when cold, or even moving to a warmer environment when cold. Damage to the satiety center will result in voracious eating, whereas damage to the feeding center will result in starvation and dehydration. This structure is involved in the behavioral manifestations associated with emotion (tearing, heart-rate acceleration, sweating, gooseflesh, flushing, mouth dryness), although it is assumed that cortical function is an important intermediary in normal emotional response.

In summary, the structures underlying the cerebral cortex are vital to the modification of information arriving at or leaving the cerebral cortex.

- The **basal ganglia** are subcortical structures involved in the control of movement, whereas the hippocampal formation of the inferior temporal lobe is deeply implicated in **memory** function.
- The **thalamus** of the **diencephalon** is the final relay for somatic sensation directed toward the cerebrum and for other diencephalic structures.

- The **subthalamus** interacts with the globus pallidus to control movement, and the hypothalamus controls many bodily functions and desires.
- The regions of the cerebral cortex are interconnected by means of a complex network of projection fibers, connecting the cortex with other structures; association fibers, which connect regions of the same hemisphere; and **commissural fibers**, which provide communication between corresponding regions of the two hemispheres.

Cerebrovascular System

Although the brain makes up only 2% of the body weight, it consumes an enormous 20% of the oxygen transported by the vascular system to meet the high metabolic requirements of nervous tissue. The vascular system of the brain (the cerebrovascular **system**) maintains the constant circulation required by the nervous system. Disruption of this supply for even a few seconds will begin cellular changes in neurons, and longer vascular deprivation results in devastating effects.

The vascular supply of the brain arises from the carotid and vertebral branches, both of which originate from the aorta. The carotid division arises from left and right internal carotid arteries, which enter the brain lateral to the optic chiasm. The internal carotid arteries give rise to the **anterior** and **middle cerebral arteries**.

The anterior cerebral artery courses along the superior surface of the corpus callosum within the medial longitudinal fissure (see Figure 11-25). It branches to supply the medial surface of the frontal and parietal lobes, corpus callosum, basal ganglia, and the anterior limb of the internal capsule.

The middle cerebral artery courses laterally along the inferior surface of the brain and through the lateral (Sylvian) fissure. It provides blood to the lateral surface of the hemispheres, including the temporal lobe, motor strip, Broca's area, Wernicke's area, sensory reception regions, and association areas. One branch of the middle cerebral artery serves the basal ganglia and internal capsule.

The **vertebral division** arises from the vertebral arteries that ascend on the anterior surface of the medulla oblongata. The vertebral artery branches, forming the descending **anterior** and **posterior spinal arteries**. The left and right vertebral arteries continue to ascend the ventral surface of the brainstem, joining at the superior medulla to form the **basilar artery**. The **superior cerebellar** and **anterior inferior** cerebellar arteries branch from the basilar artery to serve those locations of the cerebellum. (The **posterior inferior cerebellar artery** arises from the vertebral artery before this branching.) At the superior ventral pons, the basilar artery divides to become the left and right posterior cerebral arteries.

The posterior cerebral artery serves the inferior temporal and occipital lobes, the medial occipital lobe and primary visual cortex, upper midbrain, diencephalon, and cerebellum.

Figure 11-25. Major vascular supply of the cerebral cortex.

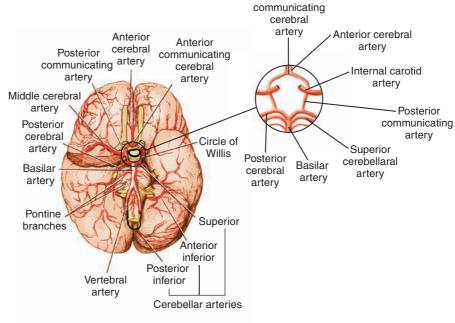

Anterior

LATERAL VIEW

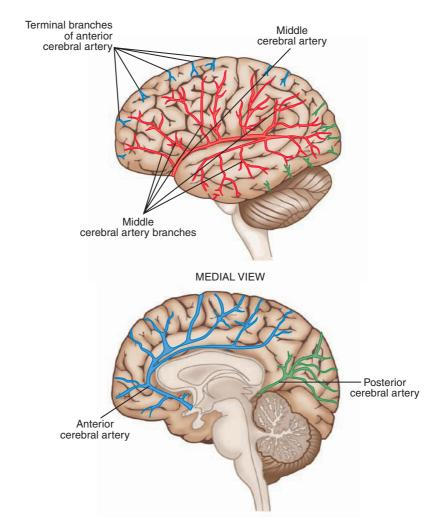

Circle of Willis. The cerebrovascular system of the brain contains many redundancies to ensure constant blood supply to the brain. The most prominent of these is the **circle of Willis**, a series of **anastomoses** (points of communication between arteries) that completely encircles the optic chiasm. If you will look again at Figure 11-25, you can see that the anterior cerebral arteries are connected by means of the **anterior communicating artery**, and the **posterior communicating artery** connects the middle cerebral artery with the posterior cerebral artery. This connects the vertebral and carotid systems, helps equalize locally high or low blood pressure, and promotes equal distribution of blood.

The anterior and posterior spinal arteries supply the spinal cord. The single anterior spinal artery descends in the anterior medial fissure of the spinal cord, giving off **radicular arteries** that serve the anterior spinal cord and anterior funiculus. The left and right posterior spinal arteries descend in similar fashion, also giving off radicular arteries. Blood from the posterior spinal arteries serves the posterior funiculi and posterior horns, whereas blood from the anterior spinal artery serves the anterior spinal cord. Radicular arteries from anterior and posterior arteries serve spinal nerves. Anastomoses with the vertebral, posterior intercostal, lumbar, and sacral arteries provide a safeguard against vascular accident.

Venous Drainage. The blood supply for the brain requires a return route for blood that has circulated and exchanged its nutrients. The **venous system** is the system of blood vessels called *veins* that provide the means of draining carbon-dioxide–laden blood to the lungs for reoxygenation.

Venous drainage is accomplished by means of a series of superficial and deep cisterns. Superficial drainage empties into the superior sagittal sinus and transverse sinus. Deep drainage is by means of the inferior sagittal sinus, the straight sinus, transverse sinuses, and the sigmoid sinus. Blood returns to the general bloodstream by means of the jugular veins, and spinal cord drainage is by means of radicular veins.

Obstruction of the cerebrovascular supply typically occurs in one of two ways. A **thrombus** is a foreign body (such as a blood clot or bubble of air) that obstructs a blood vessel, and such obstruction is called a **thrombosis**. If the thrombus breaks loose from its site of formation and floats through the bloodstream, it becomes an **embolus**, or floating clot. An **embolism** is an obstruction of a blood vessel by that foreign body brought to the point of occlusion by blood flow. **Aneurysm** is a dilation or ballooning of a blood vessel because of weak walls. When an intracranial aneurysm ruptures, the blood is released into the space surrounding the brain, in most cases, because most aneurysms occur in arteries rather than capillaries. The pressure associated with both development of the ballooning aneurysm and the sudden release of blood into the cranial cavity is life-threatening, with sites of neural damage being related to the location of the rupture.

Occlusion of the anterior cerebral artery is infrequent, but may result in hemiplegia, loss of some sensory function, and personality change. Occlusion of the middle cerebral artery is the most common and can result in severe disability because of the critical nature of the areas served. In addition to severe unilateral or bilateral motor and sensory deficit, left-hemisphere damage to Broca's area, Wernicke's area, and association areas may produce profound aphasia. Posterior cerebral artery occlusion produces variable deficit that may include memory dysfunction.

In summary, the **cerebrovascular system** is the literal lifeblood of the brain.

- The **anterior cerebral arteries** serve the medial surfaces of the brain, whereas the middle cerebral artery serves the lateral cortex, including the temporal lobe, motor strip, Wernicke's area, and much of the parietal lobe.
- The vertebral arteries branch to form the anterior and posterior spinal arteries, with ascending components serving the ventral brainstem.
- The basilar artery gives rise to the superior and anterior inferior cerebellar arteries to serve the cerebellum, whereas the posterior inferior cerebellar artery arises from the vertebral artery.
- The basilar artery divides to become the **posterior cerebral** arteries, serving the inferior temporal and occipital lobes, upper midbrain, and diencephalon.
- The circle of Willis is a series of communicating arteries that provides redundant pathways for blood flow to regions of the cerebral cortex, equalizing pressure and flow of blood.
- Obstruction of the blood supply is always critical. A foreign body within the blood vessel (thrombus) creates an obstruction to blood flow (thrombosis) or becomes an embolus when released into the bloodstream.
- An **aneurysm** is a ballooning of a blood vessel, and rupture of an aneurysm results in blood being released into the region of the brain.
- The **middle cerebral artery** is the most common site of occlusion; the result may be significant language and speech deficit if the occlusion involves the dominant cerebral hemisphere.

Cerebellum

The cerebellum is the largest component of the hindbrain, resting within the posterior cranial fossa, immediately inferior to the posterior cerebral cortex. The cerebellum is responsible for coordinating motor commands with sensory inputs to control movement, and it communicates with the brainstem, spinal cord, and cerebral cortex by means of superior, middle, and inferior cerebellar peduncles. The cerebellum also plays a significant role as memory for motor function

and even cognitive processing. It has connections with the limbic system, reticular activating system, and cortical association areas, and clinical studies of individuals with cerebellar lesions confirm its role in cognitive executive function and memory.

From behind, one can see that the cerebellum is composed of two hemispheres and is prominently invested with horizontal grooves. As you can see from the posterior view of Figure 11-26, the primary fissure separates the cerebellar cortex into two lobes (by the way, you now

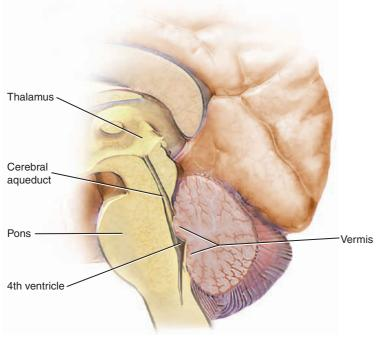

LATERAL VIEW

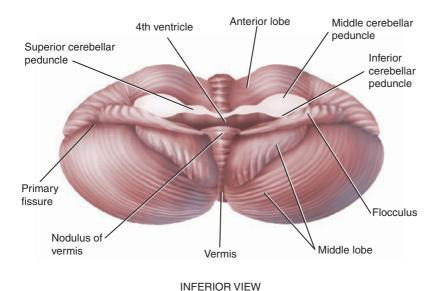

Figure 11-26. Cerebellum as seen in sagittal section and from beneath.

vermis: L., worm

paleocerebellun: Gr., paleo, old cerehellum

neocerebellum: Gr., neo, new cerebellum

realize that the term "cortex" is not specific to the cerebral cortex). The anterior lobe is often referred to as the superior lobe, and the **middle lobe** is known also as the *inferior lobe*. The **vermis** separates the two hemispheres and aids in defining the **intermediate** and **lateral** cerebellar regions of the posterior surface.

To view the cerebellum from the front, you must remove it from the brainstem. The anterior surface reveals the third lobe of the cerebellum, the flocculonodular lobe, made up of the right and left flocculi and central nodulus. The prominent middle cerebellar **peduncle** is between the **superior** and **inferior cerebellar peduncles**.

The cerebellum may be divided functionally into three regions. The flocculonodular lobe is functionally referred to as the vestibulocerebellum (or archicerebellum), whereas the spinocerebellum (or paleocerebellum) is the anterior lobe and the portion of the posterior lobe associated with the arm and leg. The posterior lobes and the intermediate vermis make up the neocerebellum (or **pontocerebellum**).

The inner cerebellum is faintly reminiscent of the cerebral cortex. The outer cortex is a dense array of neurons, and beneath this is a mass of white communicating axons. At the center of the white fibers is a series of nuclei serving as relays between the cerebellum and the communicating regions of the body.

The cerebellar cortex is composed of three layers, the outer molecular layer, the intermediate Purkinje layer, and the deep **granular layer** (see Figure 11-27). The outer molecular layer contains Golgi, basket, and stellate cells, and the intermediate layer contains

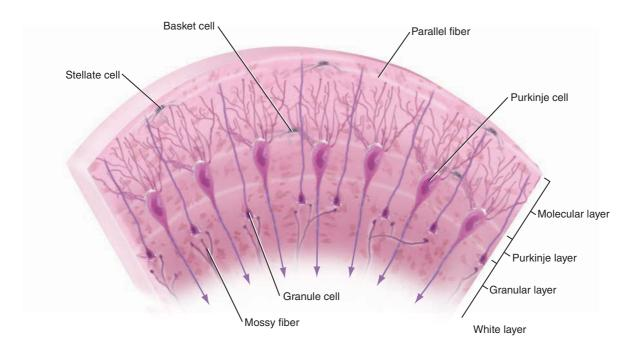

Figure 11-27. Cellular layers of the cerebellar cortex.

Purkinje cells. Purkinje cells are large neurons forming the boundary between the molecular and granular layers of the cortex. Axons of the 15 million Purkinje cells project to the central cerebellar nuclei. Excitation of a Purkinje cell causes inhibition of the nucleus with which it communicates. Golgi cells project their dendrites into the molecular layer and their axons into the granular layer. Their soma receive input from both climbing fibers and Purkinje cells, and the axons synapse with granule cell dendrites. Basket cells and stellate cells arborize to communicate with Purkinje cells.

Climbing fibers arising from the inferior olivary nuclei pass through the inner granular layer to communicate with the Purkinje cells. These fibers are strongly excitatory to Purkinje cells. Granule cells within this inner layer project axons to the outer layer where they divide into a "T" form. The branches course at roughly right angles to the base of the axon, synapsing with the dendritic arborization of the Purkinje cells. Activation of these granule cells excites basket and stellate cells but inhibits Purkinje cells. Projections from noncerebellar regions (spinal cord, brainstem, cerebral cortex) terminate in mossy fibers.

There are four pairs of nuclei within the cerebellum, all of which receive input from the Purkinje cells of the cortex (see Figure 11-28). The **dentate nucleus** has the appearance of a serrated sac, opening

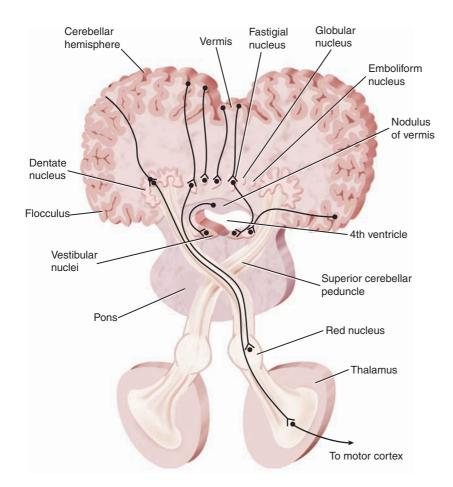

Figure 11-28. Schematic of cerebellar nuclei and interaction between cerebellum and cerebral cortex.

Based on Source: After view of Poritsky, 1992.

medially. Projections from this nucleus route through the superior cerebellar peduncle to synapse in the ventrolateral nucleus of the thalamus and from there ascend to the cerebral cortex by means of thalamocortical fibers. The **emboliform** and **globose nuclei** (collectively referred to as the **nucleus interpositus**) project to the red nucleus, providing input to the rubrospinal tract. The **fastigial nucleus** communicates with the vestibular nuclei of the brainstem, the reticular formation of the pons and medulla, and the inferior olive.

Tracts of the Cerebellum. The dorsal spinocerebellar tract communicates sensation of temperature, proprioception (muscle spindle), and touch from the lower body and legs to the ipsilateral cerebellum. Afferents arise from the nucleus dorsalis (Clarke's column) in the spinal cord and project to both the anterior and posterior lobes of the cerebellum. The cuneocerebellar tract serves the same function for the arms and upper trunk, originating in the external cuneate nucleus of the cervical region and entering the cerebellum through the inferior cerebellar peduncle.

The **ventral spinocerebellar tract** transmits proprioception information (GTOs) and pain sense from the legs and lower trunk to the ipsilateral cerebellar cortex. Fibers decussate within the spinal cord, ascend, enter through the superior cerebellar peduncle, and then decussate again to project to the cortex. The rostral spinocerebellar **tract** is the cervical parallel of the ventral spinocerebellar tract, serving the upper trunk and arm region.

Pontocerebellar fibers from the pontine nuclei provide the greatest input to the cerebellum as they cross midline and ascend as the middle cerebellar peduncle to terminate as mossy fibers. Olivocerebellar fibers from the inferior olivary and medial accessory olivary nucleus of the medulla project to the contralateral cerebellum, terminating as climbing fibers. The olive receives input from the spinal cord, cerebral cortex, and red nucleus, as well as visual information. All other tracts of the cerebellum terminate on mossy fibers. The **vestibulocerebellar** tract provides input from the vestibular nuclei to the flocculonodular lobe via the inferior peduncles.

The **corticopontine** projection is an important feedback system for the control of voluntary movement. Projections from parietal, occipital, temporal, and frontal lobes (including the motor cortex) synapse on the pontine nuclei, projecting via pontocerebellar fibers to the opposite cerebellar cortex. The mossy fiber terminations synapse with granule cells, the branches of which synapse with Purkinje cell dendrites. The Purkinje cells synapse with the dentate nucleus, which projects back to the cerebellar cortex as well as to the motor cortex of the cerebrum via the superior cerebellar peduncle and thalamus. In this way, the command for voluntary movement can be modified relative to body position, muscle tension, muscle movement, and so on.

Cerebellar Peduncles. The superior cerebellar peduncle (brachium conjunctivum) arises in the anterior cerebellar hemisphere, coursing through the lateral wall of the 4th ventricle to decussate within the pons at the level of the inferior colliculi. Many tracts are served by this peduncle. **Dentatothalamic** fibers arise from the dentate nucleus and synapse in the opposite red nucleus and thalamus. The ventral spinocerebellar tract ascends within this peduncle, and fibers from the fastigial nucleus descend in conjunction with this peduncle as they course to the lateral vestibular nucleus. The middle cerebellar peduncle (brachium pontis) is made up of fibers projecting from the contralateral pontine nuclei. The inferior cerebellar peduncle (restiform body) communicates input from the spinocerebellar tracts to the cerebellum, exiting the brainstem at the upper medulla.

Cerebellar Control Function. Cerebellar control function may be reasonably partitioned according to the portions of the cerebellum. The flocculonodular lobe (archicerebellum) is the oldest component and is responsible for the orientation of the body in space. It receives input from the vestibular nuclei of the brainstem. Damage to this portion of the cerebellum will result in trunk ataxia, staggering, and generally reduced response to motion (as in reduced vestibular responses or motion sickness).

The newer anterior (superior) lobe (the paleocerebellum) exerts moderating control over antigravity muscles. Damage can result in increased stretch reflexes of support musculature. The "young" posterior (inferior) lobe (neocerebellum) is responsible for stopping or damping movements, especially those of the hands. Damage to this lobe will result in problems with fine movements, dysmetria (inability to control the range of movement), tremor associated with voluntary movement, and trouble with performing alternating movement tasks (such as oral diadochokinetic tasks). One can see gait deficits and hypotonia as well. Cognitive function appears to involve the neocerebellum, whereas emotion control is affected by lesions to the vermis (Akshoomoff & Courchesne, 1992; Marien et al., 2008).

The cerebellum is a vital "silent partner" in the integration of body movement with the internal and external environment of the body. Although it is incapable of initiating movement, it is intimately related to the control of the rate and range of movement, as well as the force with which that movement is executed.

To summarize, the **cerebellum** is responsible for **coordinating** motor commands with sensory inputs, communicating with the brainstem, cerebrum, and spinal cord.

- The cerebellum is divided into anterior, middle, and flocculonodular lobes and communicates with the rest of the nervous system via the superior, middle, and inferior cerebral peduncles.
- The **flocculonodular** lobe coordinates position in space via the vestibular nuclei.
- The anterior lobe coordinates postural adjustment against gravity, and the posterior lobe mediates fine motor adjustments.

- The **cerebellar cortex** consists of an **outer molecular layer**, a **Purkinje layer**, and a deep **granular layer**.
- The Golgi, basket, stellate, and Purkinje cells are responsible for coordinating input received from the nervous system.

Four pairs of nuclei are found in the cerebellum.

- The sacklike **dentate nucleus** projects output through the superior cerebellar peduncle to the red nucleus, thalamus, and ultimately the **cerebral cortex**.
- The **emboliform** and **globose nuclei** project to the **inferior olive** via the **red nucleus**, with information ultimately reaching the **contralateral cerebellar hemisphere**.
- The **fastigial nucleus** communicates with the **vestibular nuclei**.

Several tracts provide conduit to and from the cerebellum.

- The dorsal spinocerebellar and cuneocerebellar tracts communicate proprioception (muscle spindle), temperature, and touch sense from the lower and upper body to the cerebellum.
- The ventral spinocerebellar and rostral spinocerebellar tracts mediate ipsilateral proprioceptive information (GTO) and pain sense from the lower and upper body.
- The **olivocerebellar tract** mediates information received at the olivary complex from the spinal cord, cerebral cortex, red nucleus, and visual and cutaneous senses and provides communication between cerebellar hemispheres.
- The **superior cerebellar peduncle** enters the pons at the level of the inferior colliculi, serving the dentate nucleus, red nucleus, and thalamus.
- The **middle cerebellar peduncle** consists of projections from the pontine nuclei, and the inferior cerebellar peduncle receives input from the spinocerebellar tracts, exiting at the upper medulla.

Anatomy of the Brainstem

The brainstem consists of the medulla oblongata, pons, and midbrain. The brainstem reflects an intermediate stage of organization, between the simple reflexive responses seen at the level of the spinal cord and the exquisitely complex responses generated by the cerebral cortex. Cranial nerves and their nuclei arise from the brainstem, and basic bodily functions for life are maintained here. We will work from the superficial to deep structures of the brainstem. It will be helpful to refer to Figures 11-29 through 11-31 as we do this.

Superficial Brainstem Landmarks

Viewing the brainstem "from the outside" provides useful hints as to the structures housed within it. This is a good time to take a tour of the external form of this amazing part of the brain, before examining the



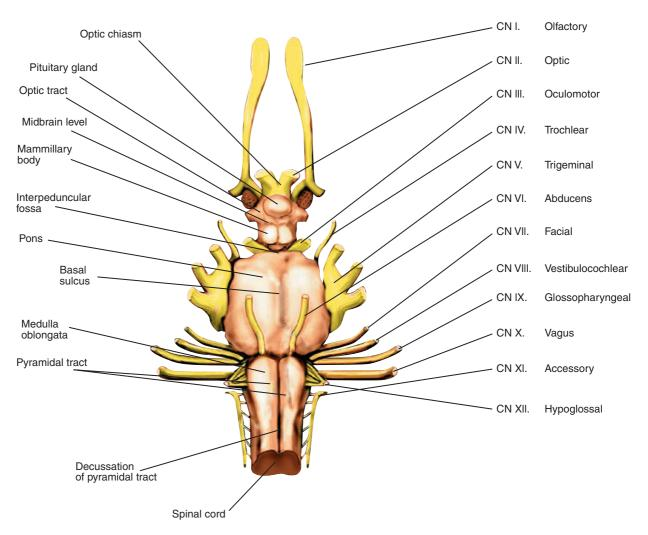

Figure 11-29. Anterior view of brainstem.

internal structures. To do this, let us work from the lower reaches of the brainstem (medulla oblongata) to the upper portion (midbrain).

Superficial Medulla Oblongata. The **medulla oblongata**, or medulla, is the inferior-most segment of the brainstem. It looks like an enlargement of the upper spinal cord and is about 2.5 cm long and 1 cm in diameter. This is a small but mighty structure: Damage to the medulla is imminently life-threatening.

Take a look at Figure 11-29 as we begin our discussion of the medulla. The **anterior (ventral) median fissure** of the spinal cord (to be discussed) continues through the medulla. There is an interruption in it, however, that marks a very important point for us. If you can find the **pyramidal decussation**, you will see the point within the medulla at which fibers of the corticospinal tract cross from one side to the other. That is, most of the axons carrying motor commands from

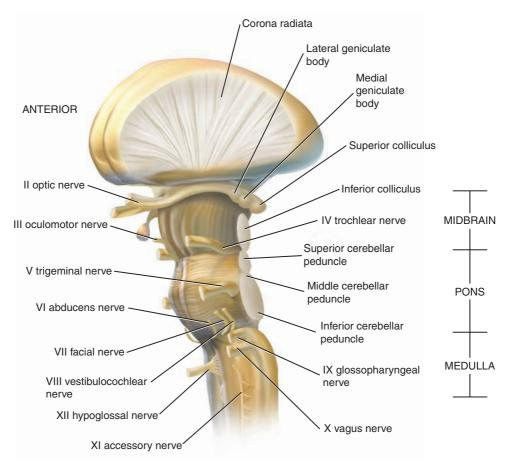

Figure 11-30. Lateral view of brainstem.

the left hemisphere cross to the right side of the medulla to continue down through the spinal cord on the right side, and this is where that happens. The significance of this will not be lost on you if you remember meeting an individual with left-hemisphere stroke who had right-side hemiparesis. That is, unilateral paralysis signals a neuropathology on the side opposite the lesion. The point of decussation marks the lower border of the medulla, roughly at the level of the foramen magnum.

Now look at Figure 11-30 for a side view of the medulla. This is a good time to remind you that we are just looking at the external brainstem and that there are myriad structures within it that have a great impact on function. For instance, the sides of the medulla are marked by two prominent sulci. The **ventrolateral sulcus** marks the lateral margin of the pyramid and is also the groove from which the XII hypoglossal nerve exits the medulla to innervate the muscles of the tongue (to be discussed). The **dorsolateral sulcus** is the groove from which the **XI accessory**, X vagus, and IX glossopharyngeal nerves exit. You can see from Figure 11-30 the spinal portion of the XI accessory nerve arising from the C2 through C5 spinal segments. If you recall the discussion of the auditory pathway in Chapter 7, you may remember the inferior olivary complex.

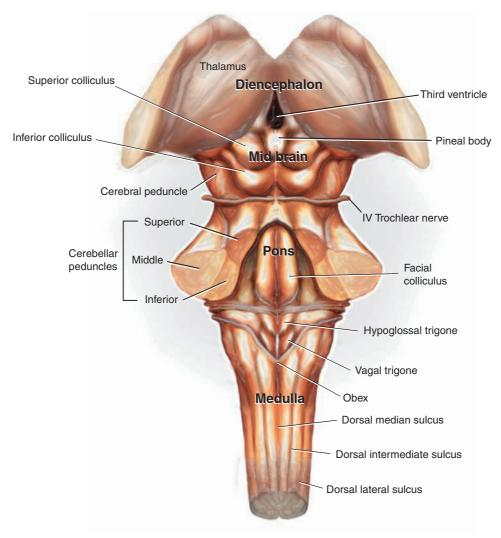

Figure 11-31. Posterior view of brainstem.

The **olive** is the bulge between the ventrolateral and dorsolateral sulci, caused by the **inferior olivary nuclear complex**, which consists of nuclei serving to localize sound in space.

Now let us look at the posterior surface of the medulla. In Figure 11-31, the cerebellum has been removed, revealing the 4th ventricle. As you recall, the ventricles provide a means for CSF to be produced and to circulate through the CNS, and the 4th ventricle is the last of the series of ventricles. The 4th ventricle is the space between the cerebellum and brainstem, and by removing the cerebellum, we can see several structures on the ventricle (dorsal) side of the brainstem that are otherwise hidden from view.

On Figure 11-31 you can see that the inferior-most point on the ventricle is the **obex**. The obex is a point that marks the beginning of a region known as the **calamus scriptorius**, so named because it looks like the point of a calligraphy pen. Lateral to the obex is the **clava** or

obex: L., band

calamus scriptorius: L., reed cane (calligraphy) pen

gracilis tubercle, a bulge caused by the **nucleus gracilis**. As you shall see, one of the important afferent pathways is the fasciculus gracilis, and it terminates in the brainstem at the nucleus gracilis. To the side and a little above the clava is the **cuneate tubercle**, which is the prominence that marks the end point of the fasciculus cuneatus (to be discussed). Information concerning touch pressure, vibration, muscle stretch, and tension from the upper and lower extremities terminates at these two locations in the brainstem. As you can well imagine, focal damage to this region would affect sensation for the entire body.

The calamus scriptorius includes the **vagal trigone**, a bulge marking the dorsal vagal nucleus of the X vagus nerve, as well as the **hypoglossal trigone**, a prominence caused by the XII hypoglossal nucleus. You will remember the importance of the vagus nerve for phonation, because this is the nerve responsible for adducting, abducting, tensing, and relaxing the vocal folds (and so much more). You will also remember that the hypoglossal nerve activates the tongue muscles. A little reflection is all that is needed to realize the importance of the medulla for speech!

Superficial Pons. The pons is above the medulla, serving as the "bridge" between medulla and midbrain, as well as to the cerebellum. The significant anterior bulge of the pons is an obvious landmark for this structure. The pons is the site of four cranial nerve nuclei and is the origin of the middle and superior cerebellar peduncles, as we mentioned earlier. These peduncles serve as "superhighways" for communication with the cerebellum. At the junction of the medulla and the pons, the inferior cerebellar peduncle has expanded in diameter to its maximum and is entering the cerebellum.

Look once again at Figure 11-29. The anterior pons is marked by a prominent band of transverse fibers that provide communication between the cerebellum and the pons, the **pontocerebellar tract**. The basal sulcus is a prominent anterior landmark, because it marks the course of the vital basilar artery. The VI abducens nerve exits at the inferior border of the pons, from the inferior pontine sulcus. As you will learn, this nerve is important for rotating the eye outward, and a deficit in that ability serves as an indication to neurologists of the location of a lesion of the brainstem.

Now let us look at the lateral surface of the pons (Figure 11-30). You can see the middle **cerebellar peduncle** (**brachia pontis**), which is the intermediate communicating attachment of the pons to the cerebellum. You may remember from your audiology coursework that one of the important functions of an audiologist is to help diagnose cerebellopontine angle tumors. The **cerebellopontine angle** is the space created by the cerebellum, the middle cerebellar peduncle, and the medulla oblongata. The VII facial and VIII vestibulocochlear nerves emerge from the cerebellopontine angle, so tumors at this location will cause sensorineural hearing loss as well as facial paralysis. Also you will notice that the V trigeminal nerve exits the pons from the middle cerebellar peduncle of the lateral pons. You will recall that the trigeminal nerve is responsible for facial sensation and the activation of the muscles of mastication.

The surface of the posterior pons marks the upper limit of the 4th ventricle. As can be seen in Figure 11-31, the **superior cerebellar** peduncles (brachia conjunctiva) form the upper lateral surface of the 4th ventricle, and the superior and inferior medullary veli and cerebellum provide the superior border. On either side of the median sulcus is a paired **facial colliculus**. The facial colliculus represents the location of the nucleus of the VI abducens nerve as well as the place where the fibers of the VII cross that nucleus.

colliculi: L., mounds

Superficial Midbrain. The superior-most structure of the brainstem is the midbrain. As you can see in Figure 11-29, the lower anterior surface of the midbrain is dominated by the prominent paired **crus cerebri**. These crura represent the **cerebral peduncles**, which house the communicating pathways leading to and from the cerebrum. Again, if you stop and think about it, a lesion to a small area in the midbrain could have devastating effects on the function of the entire body, because all the motor fibers must pass through this crus.

Between the cerebral peduncles is an indentation known as the **interpeduncular fossa**. The III oculomotor nerve exits from this fossa, at the juncture between the pons and midbrain. The optic tracts, an extension of the optic nerve, course around the crus cerebri following the decussation at the optic chiasm. Once again, problems in visual function following stroke provide vital information to the neurologist about the site of a lesion, as we will discuss shortly.

Now turn your attention to the posterior midbrain (Figure 11-31). The posterior midbrain is the **tectum**. The tectum is behind the cerebral aqueduct, which is the upper extension of the 4th ventricle. There are four important landmarks on the tectum, known as the corpora quadrigemina. The corpora quadrigemina (literally "four bodies") are made up of the **superior** and **inferior colliculi**. As shown in this figure, the IV trochlear nerve emerges near the inferior colliculus and courses around the crus cerebri.

Deep Structure of Brainstem

An examination of the deep structure of the brainstem requires some patience and a good imagination. Similar to the spinal cord, the brainstem is organized vertically. It is made up of columnar nuclei and tracts that serve the periphery, spinal cord, cerebral, cerebellar, and subcortical structures. Referring to Figure 11-32 may help you with orientation as we discuss the brainstem. We will once again take you from the medulla to the level of the midbrain, this time looking at the deep structures of the brainstem.

Deep Structures of Medulla Oblongata. The deep structure of the medulla represents an expansion on the developments that started in the spinal cord (see Figure 11-33). At the lowest regions of the medulla, the central canal makes a good reference point. This canal expands in the upper medulla to become the lower part of the 4th ventricle. Surrounding this canal is a zone of **central gray matter** containing nuclei, which expands to the reticular formation. The reticular corpora quadrigemina: L., body of four parts

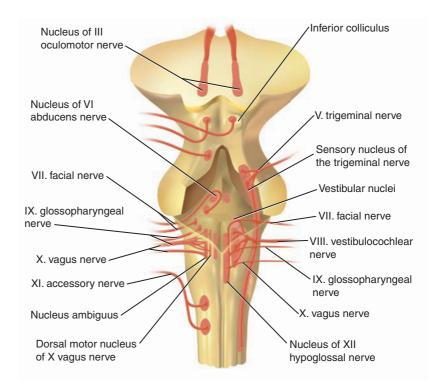

Figure 11-32. Posterior view of brainstem revealing orientation of major nuclei and cranial nerves supplied by those nuclei.

Based on Source: From views of Carpenter, 1991.

formation is an important mass of nuclei that spans the medulla, pons, and midbrain. It is a composite of brainstem nuclei, forming the "oldest" part of the brainstem and representing our first evolutionary effort at complex processing. This formation begins above the level of the decussation of the pyramids and makes up the central structure of the brainstem. The reticular formation is extraordinarily important for life function, as it contains nuclei associated with respiration and the maintenance of blood pressure.

At this lower level, you can also see the **decussation of the** pyramids. As mentioned earlier, the pyramids represent the bundle of fibers that forms the corticospinal tracts. You will remember that the corticospinal tract is responsible for the activation of skeletal muscle of the extremities and commands to move those muscles arise from the cerebrum. Look again at Figure 11-28 to remind yourself that the pyramidal decussation is a visible blur on the anterior surface of the medulla. At the decussation, the fibers divide into lateral and **anterior corticospinal tracts**: The lateral tract forms after the fibers cross the midline, and the much smaller anterior tract is made up of uncrossed nerve fibers. This is also a good time to remember that motor commands originating in the left cerebrum activate muscles on the right side of the body. This decussation is the manifestation of that.

Looking again at Figure 11-33, you can see that the prominent fasciculus gracilis and cuneatus and their nuclei are in the posterior medulla. Information concerning kinesthetic sense, muscle stretch, and proprioceptive sense arrives from the lower body to the **accessory** cuneate nucleus. That information is relayed to the cerebellum by means of the cuneocerebellar tract passing through the inferior

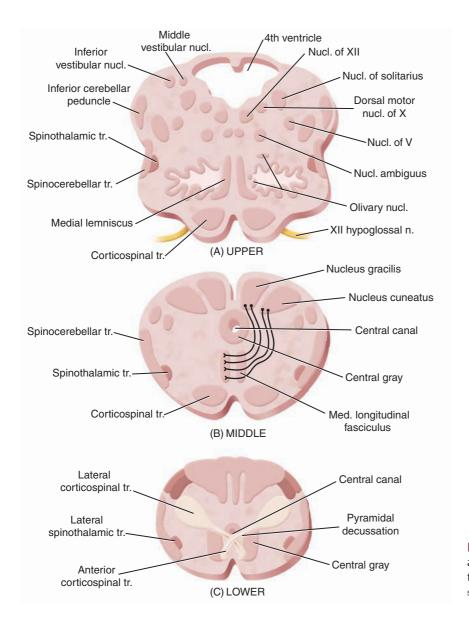

Figure 11-33. Low, mid, and upper medulla levels in a transverse schematic view.

Source: Delmar/Cengage Learning

cerebellar peduncle. Also in the posterior portion of the medulla are the trigeminal nerve nucleus and the spinal tract of the trigeminal.

The complexity of the upper medulla reflects the importance of this region (upper portion of Figure 11-33). The corticospinal tract arising from the cerebrum has yet to divide into anterior and lateral components, so it appears as a single pathway. The central canal has now expanded to become the 4th ventricle. Lateral to the hypoglossal and dorsal vagal nuclei is the **nucleus solitarius**, an important nucleus of the X vagus nerve. The **hypoglossal nucleus** gives rise to the XII hypoglossal nerve, and the IX glossopharyngeal, X vagus, and XI accessory nerves arise from the **nucleus ambiguus**, dorsal vagal nucleus, and solitary tract nucleus. We will discuss these cranial nerves in detail.

You can quickly find the **inferior olivary complex** in the anterolateral aspect of the medulla as a structure looking like an

intestine doubled over on itself. A number of fibers from this complex decussate and enter the cerebellum via the inferior cerebellar peduncle. Parts of this structure appears like a bag with a drawstring (the **principal inferior olivary nucleus**), and axons from the nuclei within the complex decussate at the **median raphe** to ascend to the cerebellum as the major component of the inferior cerebellar peduncle. The lateral medulla is dominated by the inferior cerebellar peduncle, with the trigeminal spinal tract and nucleus medial to it. The nucleus ambiguus may be seen in the anterolateral medulla, marking the anterior boundary of the reticular formation.

Look closely at the posterior margin of the upper medulla, and you can see the **medial** and **inferior vestibular nuclei**. You may remember these from your audiology course, because they are important nuclei associated with knowing and maintaining one's position in space (vestibular sense). Projections from the vestibular portion of the VIII vestibulocochlear nerve reach these nuclei. If you can locate the lateral spinothalamic tracts, you can identify the region that carries pain and touch information from the spine to the thalamus.

Clearly, a lesion to the medulla would have devastating impact on all motor and sensory function. We have just mentioned the nuclei associated with balance, motor function for the larynx, respiration, cardiac function, movement of the tongue and muscles of mastication, as well as pathways mediating the vestibular sense, all motor function in the periphery, and all sensations that reach the cerebrum or cerebellum. Take just an instant to realize that all these extraordinarily important functions and processes are housed within an area about the size of the first joint of your thumb. Once again, ponder the danger associated with a lesion to this region, and we promise to tell you a story with a surprisingly happy ending related to a brainstem stroke.

Deep Structures of the Pons. The pons is classically divided into two parts: the posterior **tegmentum** and the anterior **basilar portion**. Look at Figures 11-34 and 11-35 as we discuss the pons.

First, let us examine the basilar (anterior) portion of the pons. Orient yourself by finding the corticospinal and corticobulbar tracts. At the level of the lower pons, the tracts are beginning to become organized for their medulla decussation and course through the spine. At higher levels of the pons, you would see that the tracts are less well defined and more diffusely distributed. Near these tracts are the **pontine nuclei**. The pontine nuclei are important because they receive input from the cerebrum and spinal cord, with that information being relayed to the cerebellum by means of the axons of the pontine nuclei that make up the pontocerebellar tract. This tract ascends to the cerebellum as the middle cerebellar peduncle. The transmission of information from the cerebrum to the pontine nuclei and pontocerebellar tract is an extremely important conduit between the cerebrum and cerebellum.

Locate the **medial lemniscus** on Figure 11-34. The lemniscal pathway begins to coalesce within the medulla, becoming the medial lemniscus within the pons. This is an important pathway for somatic (body) sense.

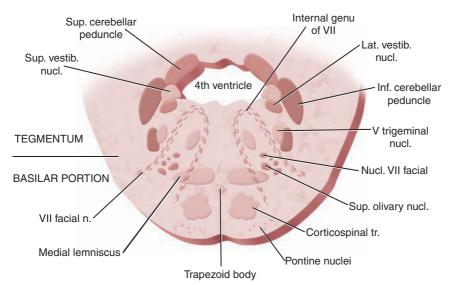

Figure 11-34. Schematic of a transverse section through the pons.

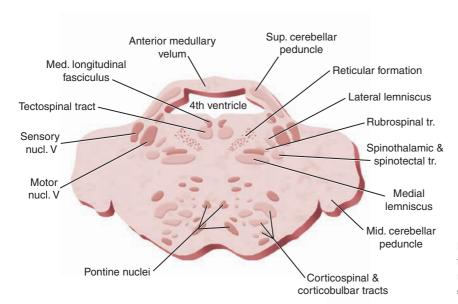

Figure 11-35. Schematic of a transverse section through the middle pons.

Source: Delmar/Cengage Learning

In the section on spinal cord anatomy, we will discuss the medial longitudinal fasciculus (MLF), which is responsible for the maintenance of flexor tone. Most of the ascending fibers of the MLF shown in Figure 11-35 arise from the vestibular nuclei and project to muscles of the eye for the regulation of eye movement with relation to head position in space. Note the relationship between the vestibular nuclei (Figure 11-34) and the MLF (Figure 11-35) and you will see the important interaction between the vestibular system and ocular tracking: Without the vital information from the vestibular system, the eyes would interpret every movement as external to the body. As it is, the vestibular system can notify the visual system of how the head is moving (for instance, bumping up and down on a country road) so that the ocular muscles can adjust for these changes in head position.

You will also certainly remember that we discussed the vestibular nuclei as being part of the medulla. In reality, only the inferior vestibular nucleus is within the medulla. The lateral and superior vestibular nuclei are shown in Figure 11-34, although the medial vestibular nucleus is not visible in this view. Another center of the auditory system, the **trapezoid body**, is a mass of small nuclei and fibers seen at this level. The trapezoid body is a relay within the auditory pathway. Lateral and posterior to the trapezoid body is the **superior olivary complex**, containing auditory relays associated with the localization of sound in space, as well as with the efferent component of the auditory pathway. We discuss this further in Chapter 12.

The posterior **pontine tegmentum** is actually a continuation of the reticular formation of the medulla. Projections from the reticular formation ascend to the thalamus and hypothalamus. As you can see from Figure 11-34, the tegmentum houses nuclei for cranial nerves V, VI, VII, as well as relays of the VIII. To remind you, within this small space are the control centers for mastication, ocular abduction, facial musculature, and portions of the auditory pathway. The ventral pons is made up largely of fibers of the corticospinal, corticobulbar, and corticopontine tracts. At this level, those fibers are less compactly bundled than they are at the level of the medulla. Notice that the motor nucleus of the VII facial nerve is found near the superior olive. Axons from the facial nucleus course around the nucleus of the VI abducens nerve at the **internal genu** before exiting the brainstem.

If you examine the basilar portion of the pons in Figure 11-35, you can see that the corticospinal tract is broken into small bundles, as mentioned previously. Fibers of the **corticopontine tract** (not shown) course with the corticospinal tract but synapse with the pontine nuclei, which surround the corticospinal tract. Axons of these nuclei decussate to make up the middle cerebellar peduncle. The superior cerebellar peduncle of the tegmental region is dorsal to the nuclei of the trigeminal nerve. The superior cerebellar peduncle forms the lateral margin of the 4th ventricle, and the anterior medullary velum forms the roof of the ventricle, as mentioned earlier.

Deep Structures of Midbrain. Look at Figure 11-36 as we discuss the midbrain. The midbrain may be divided into three areas: the posterior **tectum** (also known as the *quadrigeminal plate*); the medial **tegmentum**, which is a continuation of the pontine tegmentum; and the **crus cerebri**, the prominent anterior structure.

In the posterior midbrain, the tectum is dominated by the inferior colliculus, an important auditory relay. This nucleus receives input from the lateral lemniscus and those fibers encapsulate it. Within the tegmentum you can see the decussation of the superior cerebellar peduncle (tegmental decussation). Remember that the crus cerebri are the efferent pathways from the cerebrum serving the body. Included within the crus cerebri are the corticobulbar and corticospinal tracts, and the **frontopontine** fibers that will terminate in the pons. Between the crus cerebri and tegmentum is the **substantia nigra**, a dark brown mass of cells that manufactures dopamine, a neurotransmitter essential for normal movement. Destruction of this substance results in Parkinson's disease, a debilitating neuromuscular disease.

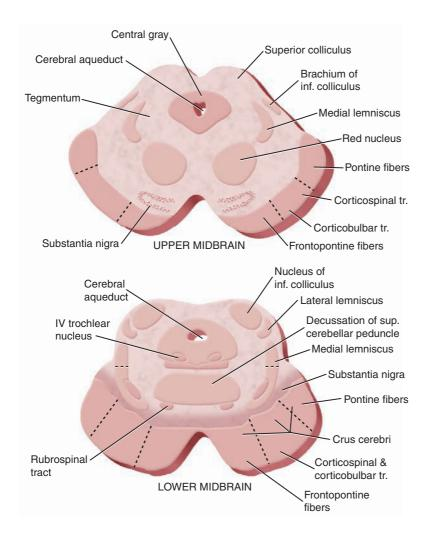

Figure 11-36. Transverse section through upper and lower midbrain.

The **cerebral aqueduct** is an extremely narrow tube connecting the 4th ventricle with the 3rd ventricle, as previously discussed. Surrounding it is a mass of cells known as the **periaqueductal** or **central gray**, where the nucleus of the IV trochlear nerve can be found.

The **superior colliculus** can be found in the superior midbrain within the tectum. This nucleus receives input from the cerebral cortex, optic tract, inferior colliculus, and the spinal cord and appears to be responsible for eye and head movements relative to visual stimuli. Perhaps because of the inferior colliculus connection, it may also serve as a point of integration of auditory localization and visual orientation.

Also within the tegmentum lies the massive **red nucleus**. The red nucleus receives input from the cerebral cortex and cerebellum and gives rise to the **rubrospinal tract**. Input from the red nucleus is from the cerebellum and cerebral cortex, and it is an important component of flexor control. Near the red nucleus is the **Edinger-Westphal nucleus**, controlling accommodation of the eye to light by the iris. Also medially placed is the III oculomotor nerve nucleus. The dorsolaterally placed **medial geniculate body** is actually a nucleus of the thalamus and is the final subcortical relay of the auditory pathway.

In summary:

- The **brainstem** is divided into **medulla**, **pons**, and **midbrain**. It is more highly organized than the spinal cord, mediating higher-level body function such as vestibular responses.
- The **medulla** contains the important **pyramidal decussation**, the point at which the motor commands originating in one hemisphere of the cerebral cortex cross to serve the opposite side of the body. The IX, X, XI, and XII cranial nerves emerge at the level of the medulla, and the **inferior cerebellar peduncle** arises there. The **4th ventricle enlargement** is a prominent brainstem landmark in cross section. The **pons** contains the **superior** and **middle cerebellar peduncles**, as well as four cranial nerve nuclei, the V, VI, VII, and VIII nerves.
- The **midbrain** contains the important **cerebral peduncles** and gives rise to the III and IV cranial nerves.
- The deep structure of the brainstem reflects the level of the brainstem's phylogenetic development.
- At the decussation of the pyramids, the descending **corticospinal tract** has condensed from the less-structured form at higher levels to a well-organized tract.
- The **reticular formation** is a phylogenetically old set of nuclei essential for life function.
- In the rostral medulla, the expansion to accommodate the **4th ventricle** is apparent, marking a clear divergence from the minute central canal of the spinal cord and lower medulla.
- The levels of the pons and midbrain set the stage for communication with the higher levels of the brain, including the cerebellum and cerebrum.
- This communication link permits not only complex motor acts, but also consciousness, awareness, and volitional acts.

Cranial Nerves

Working knowledge of the cranial nerves is vital to the speech-language pathologist or audiologist. You may wish to refer to Appendixes F and G as we discuss them. Although not all cranial nerves are involved with speech or hearing, knowledge of cranial nerves is of great assistance in assessment.

Cranial Nerve Classification

Cranial nerves are referred to by name, number, or both. By convention, roman numerals are used when discussing cranial nerves, and the number represents inverse height in the brainstem. Cranial nerves I through IV are found at the level of the midbrain, V through VIII are pons-level cranials, and IX through XII are found in the medulla. When we discussed the spinal cord, we pointed out that the nuclei of sensory neurons resided in dorsal root ganglia and that their axons entered the spinal cord for synapse. This pattern is followed in the brainstem as well, in which axons of sensory nuclei enter the brainstem for synapse and motor nuclei are within the brainstem.

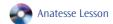

Unlike spinal nerves, cranial nerves are differentiated based upon seven defining characteristics or categories. Cranial nerve functions are divided into *general* and *special*, with areas of service being *somatic* and *visceral*. Nerves can be efferent, afferent, or mixed efferent/afferent as well. Thus, you will see the notation *general somatic afferent* for one component of the V trigeminal nerve that combines all three functional categories.

General somatic afferent (GSA) nerves are sensory nerves involved in communicating the sensory information from skin, muscles, and joints, including pain, temperature, mechanical stimulation of skin, length and tension of muscle, and movement and position of joints. That is, GSA nerves provide general information about body function, and this information usually reaches consciousness (although the fact that this information reaches the level of consciousness does not necessarily mean that you attend to it). Special somatic afferent (SSA) nerves, in contrast, serve the special body senses such as vision and hearing. General visceral afferent (GVA) nerves transmit sensory information from receptors in visceral structures, such as the digestive tract; this information only infrequently reaches conscious levels. Special visceral afferent (SVA) nerves provide information from the special visceral senses of taste and smell.

Efferent nerves follow parallel form. General visceral efferent (GVE) nerves are the autonomic efferent fibers serving viscera and glands. General somatic efferent (GSE) nerves provide the innervation of skeletal muscle and are quite important for speech production. The "wild cards" in this mixture are the special visceral efferent (SVE) nerves, which are involved with the innervation of striated muscle of branchial arch origin, including the larynx, pharynx, soft palate, face, and muscles of mastication.

Specific Cranial Nerves

I Olfactory Nerve (SVA)

The olfactory nerve is not a true cranial nerve because it reaches the brain without passing through the thalamus first. This *special visceral afferent* nerve mediates the sense of smell (olfaction), which developed quite early in our phylogenetic development. The olfactory sensors are embedded in the epithelium of the nasal cavity, including the superior conchae and the septum.

Damage to the I Olfactory Nerve

Trauma to the nasal region can result in the loss of CSF through the nose (cerebrospinal fluid rhinorrhea), which alternatively becomes a route for meningeal infection (infection of the meningeal linings of the brain). The most common trauma resulting in anosmia (loss of sense of smell and taste) is an injury involving frontal impact, probably because of damage to the sensory apparatus itself, especially because of shearing forces applied to the nerve at the cribriform plate.

Dendrites of the bipolar cells that make up this nerve pass superiorly through the cribriform plate of the ethmoid bone to enter one of the paired **olfactory bulbs**, the nuclei of the nerve that resides within the cranium, at the base of the brain (see Figure 11-37). The olfactory nerve divides into medial and lateral branches. The lateral branches communicate with the olfactory cortex, which is made up of the pyriform lobe and hippocampal formation.

II Optic Nerve (SSA)

Although not technically related to speech, hearing, or language, the optic nerve provides valuable clinical insight into the extent of damage arising from cerebrovascular accident. The optic nerve is the *special somatic afferent* component associated with the visual system. Motor function of the eye is accommodated through other nerves.

The retinal cells receive stimulation from light, and output from the rod and cone cells of the retina (first-order neurons) is relayed to bipolar cells and modified by horizontal interneuron cells (second-order neurons). The output of these cells is transmitted by alterations of membrane potential, but in the absence of an action potential. The result of this complex process of inhibition and excitation is transmitted to the dendrite of the bipolar ganglion cells of the optic nerve (third-order neurons) whose cell bodies lie in the **lateral geniculate body (LGB)**, a nucleus of the thalamus.

Visual information can take three different paths following synapse at the LGB (Mackay, Chapman, & Morgan, 1997). Eighty percent of information passes from the retina to the lateral geniculate body, and then to the calcarine sulcus. It is thought that this pathway is involved in spatial discrimination and form analysis. Information used for motor response passes from the retina to the thalamus and subsequently to the cerebrum, whereas the final pathway passes to the brainstem to mediate reflexes associated with vision, such as the pupillary responses to light. See the Clinical Note on this cranial nerve for an interesting insight into

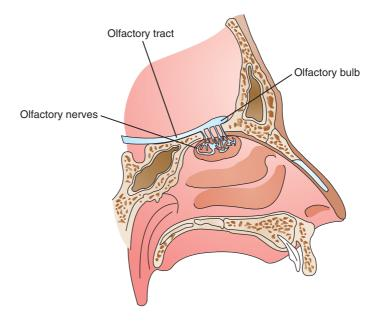

Figure 11-37. Olfactory bulb, nerves, and tract.

the different responses that can be manifested because of damage to one component of this pathway.

The paired optic nerves converge on the **optic chiasm**. Information from the medial half of the retina decussates there, whereas information from the lateral half of each retina remains uncrossed (see Figure 11-38). Crossed and uncrossed information passes through the **optic tract** to the LGB.

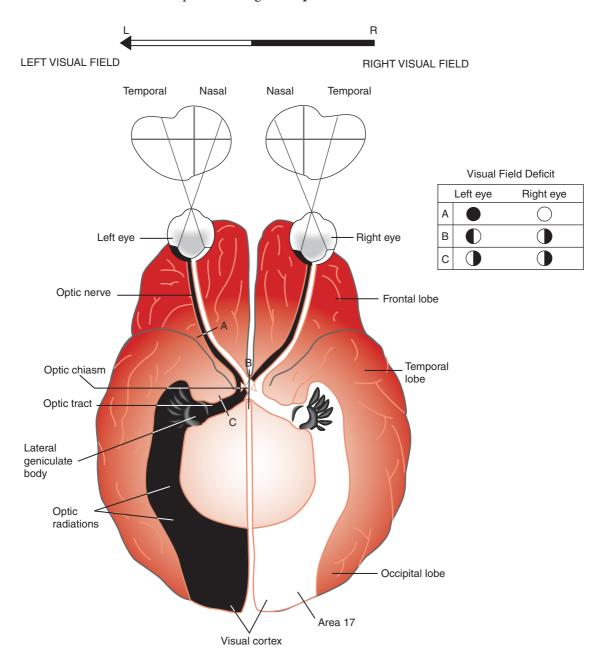

Figure 11-38. Representation of the visual pathway and effect of site of lesion. A cut in the optic nerve at point A would eliminate both left and right visual fields of the left eye. A lesion at point B would cause loss of information from the right and left temporal fields (heteronymous bitemporal hemianopsia). A lesion at point C on the optic tract will result in loss of information from the right visual field of both eyes (homonymous hemianopsia).

Dendrites of fourth-order neurons synapse and course via the **optic** radiation (geniculostriate projection) to the occipital lobe (Brodmann's area 17), the primary receptive area of the cerebral cortex. Branches from the LGB course to the **superior colliculus** of the midbrain, an apparent point of interaction between visual and auditory information received at the inferior colliculus and the relay involved in orienting to visual stimuli. The image from the retina is neurally projected onto the occipital lobe, inverted from the real-world object it represents.



Lesions of the II Optic Nerve and Tract

Function provides a window on the site of a lesion. In the visual system, the degree of visual **cut** or loss will give clues about the location of damage to the nerve or tract. Figure 11-38 illustrates the pathway, with reference to a visual image presented to the eyes. The image will reverse as it passes through the lens, so that it is inverted both vertically and horizontally when projected upon the retina.

Information is sensed and transduced such that light reaching the medial portion of the retina (area nearest the nose) crosses at the chiasm, whereas that on the lateral portion of the retina (near the temples) remains ipsilateral. Thus, light from the left visual field strikes the left medial and right lateral retinae, combining in the right hemisphere of the brain. Likewise, information from the right visual field strikes the right medial and left lateral retinae and courses to the left cerebral hemisphere. In this manner, left visual field enters the right hemisphere, and right visual field enters the left hemisphere.

Difficulties occur when part of the pathway is damaged. Definition of an individual's visual impairment is always with reference to the damage to the visual field. If a lesion to the optic tract occurs behind the optic chiasm, the result will be loss of vision of the opposite field. Right optic tract damage will result in loss of left visual field, as in point C on the figure. This is referred to as left **homonymous** ("having the same name," or more appropriately, same side) **hemianopia** (blindness in half of the field of vision).

A lesion arising at the chiasm (point B), such as a tumor compressing the nerve, will result the in loss of decussating information. In this case, the right eye will lose right visual field and the left eye will lose the left visual field. This is termed heteronymous (different side) bitemporal (affecting both temporal regions) hemianopia. A patient with a chiasm lesion may also lose olfaction, because of the close proximity of the olfactory nerve.

Traumatic injury to the optic nerve and tract can have devastating and seemingly paradoxical effects. A blow to the region of the eyebrow frequently results in unilateral optic neuropathy by compressing the optic nerve at the optic canal. Visual impairment resulting from trauma may also arise from occipital lobe damage, resulting in cortical blindness or inability to process higher-level visual information. Because of the separate pathways mediating visuo-spatial information and movement, cortical blindness arising from trauma or cerebrovascular accident may leave the individual responsive to moving visual stimulation because of sparing of the retinal-thalamic-cortical pathway associated with oculomotor function (see Mackay, Chapman, & Morgan, 1997).

III Oculomotor Nerve (GSE, GVE)

The III oculomotor is comprised of two components. The general somatic efferent component serves the extrinsic ocular muscles ipsilaterally, including the superior levator palpebrae; superior, medial, and inferior rectus muscles; and inferior oblique muscle. The only ocular muscles not innervated by the III oculomotor nerves are the superior oblique and lateral rectus muscles (see Figure 11-39).

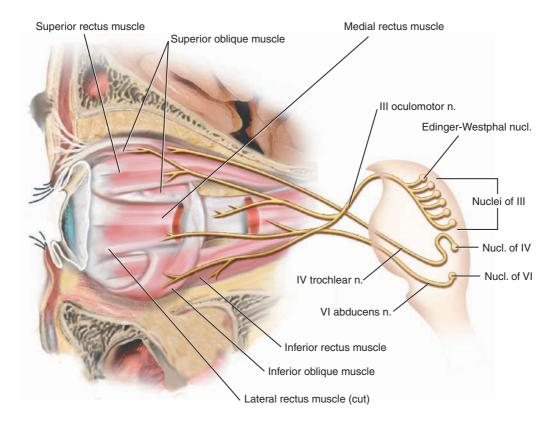

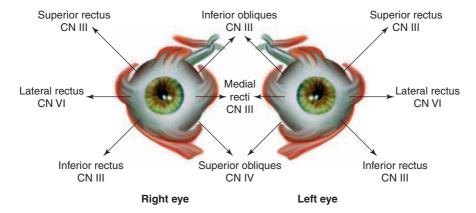

Figure 11-39. Schematic of III oculomotor, IV trochlear, and VI abducens nerve and muscle innervated.

The oculomotor nuclei are found within the midbrain at the level of the superior colliculus, an important relay for the visual system. Axons from the nuclei course through the red nucleus and medial to the cerebral peduncles, exiting the brainstem to differentiate into inferior and superior branches. Activation of muscles served by the oculomotor nucleus results in the eye being turned up and out (temporally), inward (nasally), or down and out.

The general visceral efferent component arising from the Edinger-Westphal (accessory oculomotor) nucleus provides light and accommodation reflexes associated with pupil constriction and focus.



Lesion to the III Oculomotor, IV Trochlear, and VI Abducens Nerves

These three nerves provide motor control of the eye, eyelid, and iris. The III oculomotor nerve passes near the circle of Willis and is subject to compression from tumors, aneurysms, or hemorrhage. It serves the muscles responsible for adducting the eye (superior rectus, medial rectus, inferior rectus, and inferior oblique muscles), for elevating the eyelid (levator palpebrae), and for pupil constriction. A left motor neuron (LMN) lesion of one of the oculomotor nerves will result in ipsilateral paralysis, because decussation occurs before this level. Because of the unopposed activity of the lateral rectus (which rotates the eye out) oculomotor paralysis will result in abduction (outward deviation, or divergent strabismus) of the eye and inability to turn the eye in, ptosis (drooping of the eyelid), and mydriasis (abnormal dilation of the pupil). Control of the III nerve arises predominantly from area 8 of the frontal lobe, with a projection to the superior colliculus, and from there to the contralateral pontine reticular formation and nuclei for the III, IV, and VI nerves. Because of the extreme coordination of movements of the two eyes for **convergence** (bringing the eyes together) and conjugate movement (moving the eyes together to look toward the same side), hemispheric damage affecting ocular movements will result in contralateral involvement. That is, right hemisphere damage results in an inability to turn the eyes to the left side, because the right hemisphere controls movements of the eyes to the left. In other words, the patient with upper motor neuron (UMN) lesion will "look at the lesion."

LMN lesion of the IV trochlear nerve affects the superior oblique muscle. When an eye rotates medially, the superior oblique is able to pull the eye down, and paralysis will result in loss of this ability. The VI abducens nerve controls the lateral rectus, which rotates the eye out. An LMN lesion to this nerve results in internal strabismus (eye is rotated in). The concomitant inability to fuse the visual images from both eyes is called **diplopia**, or double vision.

Traumatic injury to the IV trochlear and VI abducens is more frequent than damage to the III oculomotor nerve. Surgical intervention to remedy the diplopia is typically attempted after nine months, giving the nerves an opportunity to recover function and stabilize. Surgery is performed to eliminate double vision in the reading position (see Mackay, Chapman, & Morgan, 1997). The nuclei reside ventral to the cerebral aqueduct, emerge medial to the cerebral peduncle, and pass into the orbit via the superior orbital fissure.

IV Trochlear Nerve (GSE)

The IV trochlear is broadly classed as a *general somatic efferent* nerve. It arises from the trochlear nucleus of the midbrain and innervates the ipsilateral superior oblique muscle of the eye, which turns the eye down and slightly out. Fibers of the trochlear nerve course around the cerebral peduncles and enter the orbit.

V Trigeminal Nerve (GSA, SVE)

The V trigeminal nerve is an extremely important mixed nerve for speech production, as it provides motor supply to the muscles of mastication and transmits sensory information from the face. As Figure 11-40 indicates, the nerve arises from the motor trigeminal nucleus and sensory nucleus of the trigeminal within the upper pons, emerging from the pons at the level of the superior margin of the temporal bone. An enlargement in the nerve indicates the trigeminal ganglion containing pseudounipolar cells, and there the nerve divides into three components: the ophthalmic, maxillary, and mandibular nerves.

The **ophthalmic** is the small, superior nerve of the trigeminal, and is entirely sensory. The general somatic afferent component of the ophthalmic branch transmits general sensory information from the skin of the upper face, forehead, scalp, cornea, iris, upper eyelid, conjunctiva, nasal cavity mucous membrane, and lacrimal gland.

The maxillary nerve is only sensory, being general somatic afferent in nature (see Figure 11-41). It transmits information from the lower eyelid, skin on the sides of the nose, upper jaw, teeth, lip, mucosal lining of buccal and nasal cavities, maxillary sinuses, and nasopharynx.

The mandibular branch is both general somatic afferent and special visceral efferent. This largest branch of the trigeminal nerve exits the skull via the foramen ovale of the sphenoid and gives rise to a

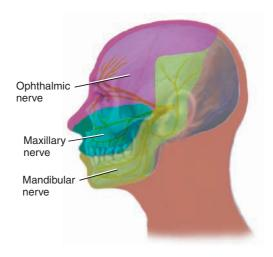

Figure 11-40. Areas served by the nerves arising from the V trigeminal nerve.

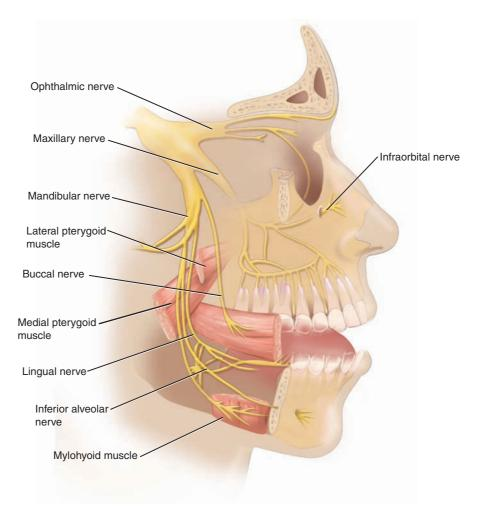

Figure 11-41. Ophthalmic, maxillary, and mandibular branches of the V trigeminal nerve. Source: Delmar/Cengage Learning

number of branching nerves. The afferent component conducts general somatic afferent information from a region roughly encompassing the mandible, including the skin, lower teeth, gums, and lip; a portion of the skin and mucosal lining of the cheek; the external auditory meatus and auricle; the temporomandibular joint; and the region of the temporal bone, as well as kinesthetic and proprioceptive sense of muscles of mastication. The **lingual nerve** conducts somatic sensation from the anterior two-thirds of the mucous membrane of the tongue and floor of the mouth.

The special visceral efferent component arises from the trigeminal motor nucleus of the pons, innervates the muscles of mastication (masseter, medial and lateral pterygoids, temporalis), the tensor tympani, the mylohyoid, the anterior digastricus, and the tensor veli palatini muscles. Note that taste is *not* mediated by the trigeminal, but the pain from biting the tip of your tongue is.

Lesions of the V Trigeminal Nerve

The V trigeminal nerve has both motor and sensory components, and all have the potential to be affected by lesions. UMN damage to the V trigeminal will result in minimal motor deficit because of strong bilateral innervation by each hemisphere. With UMN lesion, you may see increased jaw jerk reflex (elicited by pulling down on the passively opened mandible). LMN damage will result in atrophy (wasting) and weakness on the affected side. When your patient closes his or her mouth, the jaw will deviate toward the side of the lesion because of the action of the intact internal pterygoid muscle. The jaw will hang open with bilateral LMN damage, which has an extreme effect on speech. The tensor veli palatini is also innervated by the trigeminal, and weakness or paralysis may result in hypernasality because of the role of this muscle in maintaining the velopharyngeal sphincter.

Damage to the sensory component of the V cranial nerve will result in loss of tactile sensation for the anterior two-thirds of the tongue, loss of the corneal blink reflex elicited by touching the cornea with cotton, and alteration of sensation at the orifice of the Eustachian tube, external auditory meatus, tympanic membrane, teeth, and gums. Sensation of the forehead, upper face, and nose region will be lost with ophthalmic branch lesion, and the sensation to the skin region roughly lateral to the zygomatic arch and over the maxilla will be lost with maxillary branch lesion. Damage to the mandibular branch will affect sensation from the side of the face down to the mandible. Trigeminal neuralgia (tic douloureux) may also arise from damage to the V cranial nerve. The result of this is severe and sharp shooting pain along the course of the nerve, which may be restricted to areas served by only one of the branches.

VI Abducens Nerve (GSE)

As the name implies, the **VI abducens** (or **abducent**) is an abductor, providing general somatic efferent innervation to the lateral rectus ocular muscle. It arises from the abducens nucleus of the pons, which is embedded in the wall of the 4th ventricle and emerges from the brain stem at the junction of the pons and medulla. The abducens enters the orbit via the superior orbital fissure to innervate the lateral rectus.

VII Facial Nerve (SVE, SVA, GVE)

The facial nerve is quite important to any discussion of speech musculature. This nerve supplies efferent innervation to the facial muscles of expression and tear glands, as well as sense of taste for a portion of the tongue. It communicates with the X vagus, V trigeminal, VIII vestibulocochlear, and IX glossopharyngeal nerves.

The special visceral efferent component arises from the motor nucleus of the facial nerve within the reticular formation of the inferior pons. As you may see in Figure 11-42, fibers from both hemispheres of the cerebral cortex terminate on this nucleus. The motor nucleus is

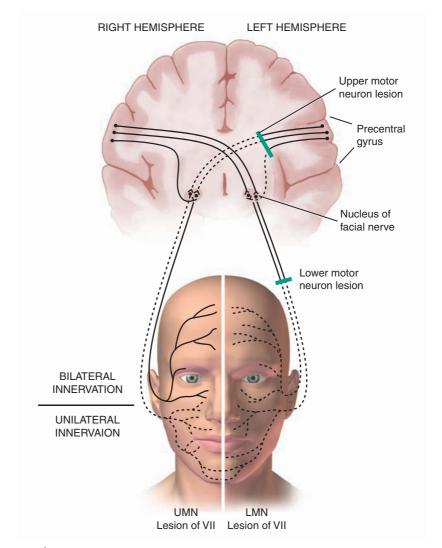

Figure 11-42. Effects of upper and lower motor neuron lesion of the VII facial nerve on facial muscle function.

Based on Source: After view of Gilman & Winans, 1992

divided, so that not all muscles are innervated bilaterally. The upper facial muscles receive bilateral cortical input, whereas those of the lower face receive only contralateral innervation. Unilateral damage to the cerebral cortex will produce contralateral deficit in the lower facial muscles, but no noticeable deficit of the upper muscles, because those receive innervation from both cerebral hemispheres. That is, left hemisphere damage could result in right facial paralysis of the oral mus-cles, but spare the ability to wrinkle the forehead, close the eye, and so forth.

The nerve exits the pons at the cerebellopontine angle to enter the internal auditory meatus (see Figure 11-43), coursing laterally through the facial canal of the temporal bone. At the geniculate ganglion, the nerve turns to continue as a medial prominence in the middle ear cavity. A twig of the facial nerve, the **chorda tympani**, enters the

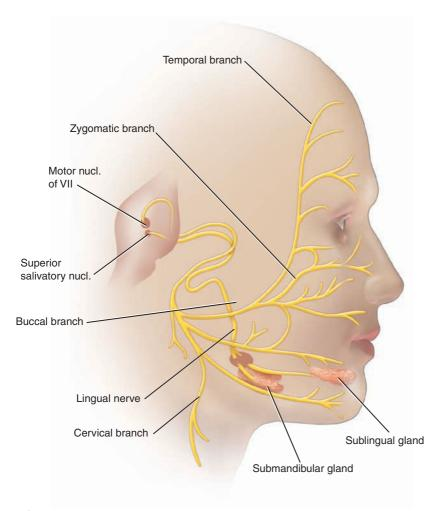

Figure 11-43. General course of the VII facial nerve.

cavity and passes medial to the malleus and tympanic membrane. It ultimately joins the lingual nerve of the V trigeminal.

The facial nerve exits at the stylomastoid foramen of the temporal bone, coursing between and innervating the stylohyoid and posterior digastricus muscles. The nerve branches into cervicofacial and **temporofacial** divisions. The cervicofacial division further gives off the buccal, lingual, marginal mandibular, and cervical branches, whereas the temporofacial division gives rise to the temporal and zygomatic branches.

The general visceral efferent component of the facial nerve arises from the salivatory nucleus of the pons, forming the nervus intermedius. Fibers from the nervus intermedius innervate the lacrimal **gland** (for tearing), the **sublingual gland** beneath the tongue, and the submandibular gland.

The *special visceral afferent* sense of taste (**gustation**) arising from the anterior two-thirds of the tongue is mediated by the facial nerve. Information is transmitted via the chorda tympani to the nervus intermedius, and ultimately to the **solitary tract nucleus**.



Lesions of the VII Facial Nerve

Lesions of the facial nerve may significantly affect articulatory function. Because the upper motor neuron supply to the upper face is bilateral, unilateral UMN damage will not result in upper face paralysis. It may, however, paralyze all facial muscles below the eyes. Even then, muscles of facial expression (mimetic muscles) may be contracted involuntarily in response to emotional stimuli, because these motor gestures are initiated at regions of the brain that differ from those of speech.

LMN damage will cause upper- and lower-face paralysis on the side of the lesion. This may involve the inability to close the eyelid and will result in muscle sagging, loss of tone, and reduction in wrinkling around the lip, nose, and forehead. When the individual attempts to smile, the affected corners of the mouth will be drawn toward the unaffected side. Your patient may drool because of loss of the ability to impound saliva with the lips, and the cheeks may puff out during expiration because of a flaccid buccinator.

Bell's palsy (palsy means "paralysis") may result from any compression of the VII nerve, or even from cold weather. It results in the paralysis of facial musculature, which remits in most cases within a few months.

Damage to the facial nerve following penetrating facial or cranial trauma is quite common. Damage to the middle ear or skull fractures involving the temporal bone will both result in facial nerve damage. Most fractures of the temporal bone occur along the long axis of the temporal bone, although facial paralysis is much more likely if the fracture is transverse (see Mackay, Chapman, & Morgan, 1997).

VIII Vestibulocochlear Nerve (SSA)

This nerve, also known as the **auditory nerve**, is extremely important for both the speech-language pathologist and the audiologist because it mediates both auditory information and sense of movement in space. The nerve consists of both afferent and efferent components. The *special* somatic afferent portion mediates information concerning hearing and balance, whereas the efferent component appears to assist in selectively damping the output of hair cells (see Figures 11-44 and 10-13).

Acoustic Branch. Information concerning acoustic stimulation at the **cochlea** is transmitted via short dendrites to the spiral ganglion within the modiolus of the bony labyrinth. The spiral ganglion consists of bodies of bipolar cells whose axons project through the internal auditory meatus, where the nerve joins with the vestibular branch of the VIII nerve. The nerve enters the medulla oblongata at the junction with the pons to synapse with the **dorsal cochlear nucleus (DCN)** and the **ventral cochlear nucleus (VCN)**, lateral to the inferior cerebellar peduncle.

Vestibular Branch. The vestibular branch of the VIII cranial nerve transmits information concerning acceleration and position in space to

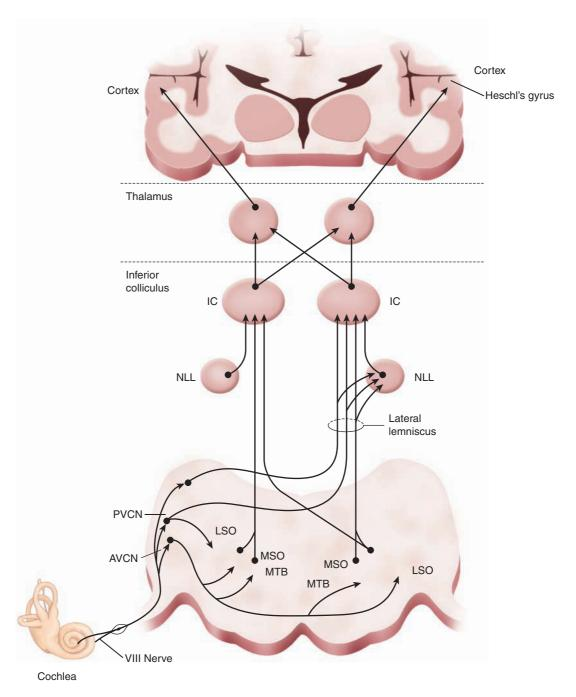

Figure 11-44. The auditory pathway, showing the nuclei of the brainstem involved in audition. Note the following: AVCN, Anteroventral Cochlear Nucleus; PVCN, Posteroventral Cochlear Nucleus; DCN, Dorsal Cochlear Nucleus; LSO, Lateral Superior Olive; MSO, Medial Superior Olive; MTB, Medial Nucleus of Trapezoid Body; NLL, Nucleus of Lateral Lemniscus; IC, Inferior Colliculus; MGB, Medial Geniculate Body.

Based on Source: Pickles, J.O. (1982). Introduction to the physiology of hearing. New York: Academic Press.



Lesions of the VIII Vestibulocochlear Nerve

Clearly, damage to the VIII nerve will result in ipsilateral hearing loss, reflecting the degree of trauma. Damage to the VIII nerve may arise from a number of causes, including physical trauma (skull fracture), tumor growth compressing the nerve (benign but life-threatening tumors of the myelin sheath will result in slow-onset unilateral hearing loss and other symptoms as compression of the brainstem increases), or vascular incident. Damage to the vestibular component of the VIII nerve may result in disturbances of equilibrium arising from the loss of information concerning position in space.

Traumatic injury to the VIII vestibulocochlear nerve usually arises from fracture of the temporal bone or penetrating injury, such as that from gunshot wounds. A fracture along the long axis of the temporal bone will often result in sensorineural loss and vertigo without VIII nerve compression or apparent damage to the labyrinth. If the fracture is in the transverse dimension, the VII and VIII nerves may well be sheared or compressed. Vertigo and nystagmus in head injury often occur when the head position is changed (as in turning the head, looking up or down, or turning a corner when walking): In the absence of evidence of physical damage to the labyrinth, it is hypothesized that the vertigo and nystagmus arise from the disturbance of calcium particles used within the sensory mechanisms of the vestibular system. Fortunately, most traumainduced vertigo remits over time (see Mackay, Chapman, & Morgan, 1997).

the bipolar cells of the **vestibular ganglion** within the internal auditory meatus. From within the pons, fibers branch to synapse in the nuclei of the pons and medulla, as well as directly to the flocculonodular lobe of the cerebellum. Within the pons and medulla, the vestibular branch communicates with the superior, medial, lateral, and inferior vestibular nuclei. Vestibular nuclei project to the spinal cord, cerebellum, thalamus, and cerebral cortex.

Efferent Component. Although considered to be a sensory device, the cochlea is served by efferent fibers of the **olivocochlear bundle**. Although this pathway has only about 1,600 fibers (compared with the 30,000 fibers of the afferent VIII), activation of the bundle has a significant attenuating effect on the output of the hair cells with which they communicate.

The **crossed olivocochlear bundle (COCB)** arises from a region near the **medial superior olive (MSO)** of the olivary complex. Fibers descend, and most of them decussate near the 4th ventricle and communicate with outer hair cells. The uncrossed olivocochlear bundle (UCOB) originates near the lateral superior olive of the olivary complex, with most of the fibers projecting ipsilaterally to the inner hair cells of the cochlea. It is believed that the olivocochlear bundle can be controlled through cortical activity and may be active in signal detection within noise.

Auditory Pathway. The auditory pathway to the cerebral cortex is illustrated in Figure 11-44 (see also Chapter 10, Figure 10-13 and 11-15): Dendrites of VIII nerve fibers synapsing on cochlear hair cells become depolarized following adequate mechanical stimulation via the cochlear traveling wave. Axons of the bipolar cells of the VIII vestibulocochlear nerve project to the cochlear nucleus, which is functionally divided into the dorsal cochlear nucleus (DCN), anteroventral cochlear nucleus (AVCN), and posteroventral cochlear nucleus (PVCN) of the pons. (Some anatomists distinguish only two nuclei, the DCN and the ventral cochlear nucleus.) Projections from the VIII nerve are arrayed tonotopically within the cochlear nucleus, reflecting the organization of the cochlear partition. That is, there is an orderly array of fibers representing the information processed within the cochlea, from low to high frequency. This order is maintained throughout the auditory nervous system.

Projections from the cochlear nucleus take the form of **acoustic** striae. The dorsal acoustic stria arises from the DCN, coursing around the inferior cerebellar peduncle. It decussates, bypasses the superior olivary complex (SOC) and lateral lemniscus, and makes synapse at the inferior colliculus (IC). Fibers of the **ventral acoustic stria** course anterior to the inferior cerebellar peduncle and terminate in the contralateral superior olivary nuclei. The **intermediate acoustic stria** arises from the PVCN and terminates at the ipsilateral superior olivary complex.

The medial superior olive (MSO) and lateral superior olive (LSO, also known as the **s-segment**) are major auditory nuclei of the superior olivary complex within the pons. Localization of sound in the environment is processed primarily at this level. High-frequency information at the LSO provides the binaural intensity cue for the location of sound in space, whereas low-frequency information projected to the MSO provides the interaural phase (frequency) cue for localization. In addition, the crossed and uncrossed olivocochlear bundles arise from cells peripheral to the MSO and LSO nuclei.

As you can see from the schematic of the auditory pathway, fibers from the SOC ascend to the lateral lemniscus and inferior colliculus, structures apparently involved in localization of sound. You may also notice that there are ample decussations throughout the pathway, following cochlear nucleus synapse. Indeed, the auditory pathway is primarily crossed, although a small ipsilateral component is retained. Unilateral deafness will result from cochlea or VIII nerve damage, but not from unilateral damage to the auditory pathway above the level of the auditory nerve. Although much hearing function will be retained because of the redundant pathway, interaction of the two ears is essential for localization of sound in space, and damage to the brainstem nuclei will result in loss of discrimination function. Of course, complete bilateral sectioning of the pathway would result in complete loss of auditory function.

The **medial geniculate body** (MGB), a thalamic nucleus, is the final auditory relay. The auditory radiation (also known as the **geniculotemporal radiation**) projects from the MGB to **Heschl's gyrus** (area 41) of the temporal lobe. This segment of the dorsal surface of the superior temporal convolution is partially hidden in the Sylvian fissure, and projections to the auditory cortex retain tonotopic organization.

The adjacent area 42 is an auditory association area, which projects to other areas of the brain, as well as to the contralateral auditory cortex via the corpus callosum (see Chapter 10 for a discussion of the architecture of the auditory reception region.)

IX Glossopharyngeal Nerve (GSA, GVA, SVA, GVE, SVE)

The IX glossopharyngeal nerve serves both sensory and motor functions (see Figure 11-45). The motor component arises from the nucleus ambiguus and inferior salivatory nucleus of the medulla, whereas axons of the sensory component terminate in the medulla at the **solitary tract nucleus** and **spinal tract nucleus** of the V trigeminal. The rootlets emerge in the ventrolateral aspect of the medulla, converge, and exit the skull through the jugular foramen of the temporal bone. The nerve courses deep to the styloid process of the temporal bone and beside the stylopharyngeus muscle. It enters the base of the tongue after penetrating the superior constrictor muscle. The nerve has **superior** and inferior (petrosal) ganglia.

The *special visceral afferent* function of the nerve mediates sensation from taste receptors of the posterior one-third of the tongue and a portion of the soft palate, with this information delivered to the solitary tract nucleus. Impulses from baroreceptors within the carotid sinus convey information concerning arterial pressure within the common carotid artery to the same nucleus. The general visceral

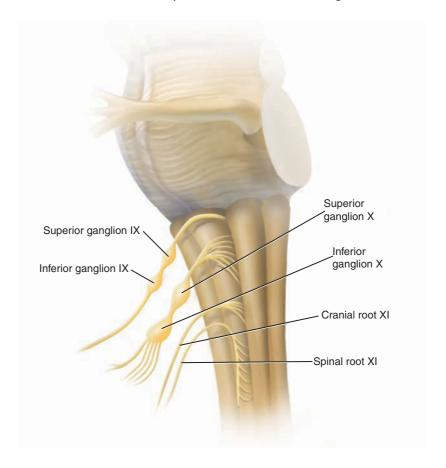

Figure 11-45. Relation of glossopharyngeal nerve to vagus and accessory nerves.

Lesions of the IX Glossopharyngeal Nerve

The IX glossopharyngeal nerve works in concert with the X vagus, making its independent function difficult to determine. Damage to the IX nerve will result in paralysis of the stylopharyngeus muscle and may result in the loss of general sensation (anesthesia) for the posterior one-third of the tongue and pharynx, although the vagus may support these functions as well. The cooperative innervation with the vagus results in little effect on the pharyngeal constrictors, although reduced sensation of the auricle and middle ear may indicate IX nerve damage. IX nerve damage may also cause reduced or absent gag reflex, although absence of the reflex does not guarantee that a lesion exists.

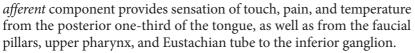

General somatic afferent information from the region behind the auricle and external auditory meatus is transmitted by the superior branch of the IX glossopharyngeal to the nucleus of the spinal trigeminal via the superior ganglion.

Efferent innervation by the IX glossopharyngeal includes special visceral efferent activation of the stylopharyngeus and superior constrictor muscles by means of the nucleus ambiguus. General visceral efferent innervation of the parotid gland for salivation arises from the inferior salivatory nucleus via the otic ganglion.

X Vagus Nerve (GSA, GVA, SVA, GVE, SVE)

The vagus nerve is both complex and important. Let us examine both motor and sensory components of this nerve. The vagus arises from the lateral medulla oblongata and exits from the skull through the jugular foramen along with the IX glossopharyngeal and XI accessory nerves (see Figure 11-46).

The vagus is served by several nuclei and ganglia. The dorsal vagal nucleus (dorsal motor nucleus) gives rise to visceral efferent fibers for parasympathetic innervation and receives information from the inferior vagal ganglion. The solitarius tract and nucleus serve taste, whereas the nucleus ambiguus provides motor innervation to laryngeal musculature and mucosa. As with the glossopharyngeal nerve, the vagus has inferior (nodose) and superior ganglia.

The *general visceral efferent* component of the vagus arises from the dorsal motor nucleus of the X vagus, providing parasympathetic motor innervation of intestines, pancreas, stomach, esophagus, trachea, and bronchial smooth muscle and mucosal glands, kidneys, liver, and the heart. This branch is responsible for inhibiting heart rate. The striated muscles of the larynx, as well as most pharyngeal and palatal muscles, are innervated by the special visceral efferent portion of the vagus, served by the nucleus ambiguus.

Figure 11-46. Spinal accessory nerve origins.

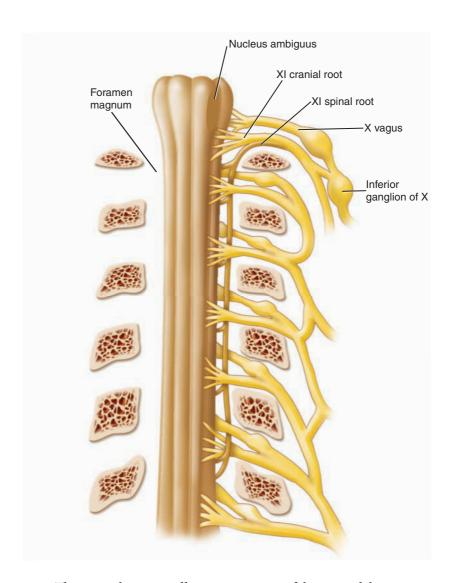

The *general somatic afferent* component of the vagus delivers pain, touch, and temperature sense from the skin covering the ear drum, posterior auricle, and external auditory meatus to the superior vagal ganglion, and subsequently to the spinal nucleus of the V trigeminal. It is this innervation that triggers nausea or vomiting when the ear drum is touched by external stimuli.

Pain sense from the mucosal lining of the lower pharynx, larynx, thoracic and abdominal viscera, esophagus, and bronchi is conveyed by means of the *general visceral afferent* component, with soma in the inferior ganglion, and with axons terminating in the caudal nucleus solitarius and dorsal vagal nucleus. Sensations of nausea and hunger are mediated by the vagus. This GVA component supports the maintenance of heartbeat, blood pressure (via baroreceptors), respiration (stretch receptors in the lung signal fully distended tissue to terminate inspiration), and digestion.

Taste sense from the epiglottis and valleculae is mediated by the *special visceral afferent* component of the vagus, with soma of these

afferent fibers residing in the inferior ganglion (Gilman & Winans, 1992). Axons from this component terminate in the caudal nucleus solitarius.

These functions are served through four important branches of the vagus. The auricular branch arises from the superior ganglion, whereas the pharyngeal, recurrent laryngeal, and superior laryngeal branches arise from the inferior ganglion.

The right recurrent laryngeal nerve courses under and behind the subclavian artery and ascends between the trachea and the esophagus. The left recurrent laryngeal nerve loops under the aortic arch to ascend between the trachea and esophagus. After entering the larynx between the cricoid and thyroid cartilages, tracheal and esophageal branches provide GVA innervation to the laryngeal mucosa beneath the vocal folds, and SVE innervation serves the intrinsic muscles of the larynx and the inferior pharvngeal constrictor. The auricular branch conveys sensory information from the tympanic membrane and external auditory meatus.

Lesions of the X Vagus Nerve

The X vagus is the most extensive of the cranial nerves, presenting an important constellation of clinical manifestations. Damage to the pharyngeal branch will result in deficit in swallowing, potential loss of gag through interaction with the IX glossopharyngeal nerve, and hypernasality arising from weakness of the velopharyngeal sphincter (all velopharyngeal muscles are innervated by the vagus, with the exception of the tensor veli palatini, which is innervated by the trigeminal). Unilateral pharyngeal branch damage will result in failure to elevate the soft palate on the involved side (asymmetrical elevation), producing hypernasality. Bilateral lesion will produce absent or reduced (but symmetrical) movement of the soft palate, causing hypernasality, nasal regurgitation (loss of food and liquid through the nose), dysphagia, and paralysis of the pharyngeal musculature.

Lesions of the superior laryngeal nerve may result in loss of sensation of the upper larynx mucous membrane and stretch receptors, as well as paralysis of the cricothyroid muscle. Recurrent laryngeal nerve damage will alter sensation below the level of the vocal folds and stretch receptor information from the intrinsic muscles. Unilateral recurrent laryngeal nerve lesion typically results in a flaccid vocal fold on the side of the lesion, accompanied by hoarse and breathy voice. In bilateral lesion, the vocal folds may rarely be paralyzed in the adducted position, which is life-threatening because of airway occlusion. More commonly, the vocal folds are paralyzed in the paramedian position, compromising the airway by risk of aspiration. Paralysis in the adducted position will result in laryngeal stridor (harsh, distressing phonation upon inspiration and expiration). Paralysis in the paramedian position may permit limited breathy and hoarse phonation with limited pitch range arising from loss of tensing ability of the vocalis. Vocal intensity range will be extremely limited by the loss of adductory ability.



The **pharyngeal branch** of the vagus mediates the SVA taste sense and GVA sensation from the base of the tongue and upper pharynx. It also mediates SVE innervation of the upper and middle pharyngeal constrictors, palatopharyngeus, palatoglossus, salpingopharyngeus, levator veli palatini, and musculus uvulae. The only soft-palate muscle not innervated by the vagus is the tensor veli palatini.

The **superior laryngeal nerve** has both internal and external branches. The internal branch enters the larynx through the thyrohyoid membrane, receiving GVA information from the laryngeal region above the vocal folds. The external branch provides SVE innervation of the cricothyroid muscle.

XI Accessory Nerve (SVE)

The XI accessory nerve consists of both cranial and spinal components. It provides *special visceral efferent* innervation directly to the sternocleidomastoid and trapezius muscles and works in conjunction with the vagus to innervate the intrinsic muscles of the larynx, pharynx, and soft palate. The exceptions to this are the tensor veli palatini, which is innervated by the V trigeminal, and the cricothyroid muscles, which are innervated by the superior laryngeal nerve of the vagus (Figure 11-45).

The cranial root arises from the caudal portion of the nucleus ambiguus, where it is joined by the spinal root, to exit through the jugular foramen with the vagus. On exiting the skull, the internal branch of the accessory nerve joins the inferior ganglion of the vagus. The accessory nerve serves both recurrent laryngeal and pharyngeal nerves of the vagus.

The spinal root emerges from the first five spinal segments between the dorsal and ventral rootlets, ascends to enter the skull through the foramen magnum, and joins the cranial accessory nerve before exiting the skull (see Figure 11-45). The spinal root makes up the external root of the accessory nerve and innervates the sternocleidomastoid and trapezius muscles.

XII Hypoglossal Nerve (GSE)

As the name implies, this nerve provides the innervation to motor function of the tongue. This general somatic efferent nerve arises from the hypoglossal nucleus of the medulla, exits the skull through the hypoglossal canal, and courses with the vagus. The hypoglossal



Lesions of the XI Accessory Nerve

Lesion to the XI accessory nerve may have an effect on the trapezius and sternocleidomastoid muscles. Unilateral lesion affecting the sternocleidomastoid will result in the patient being unable to turn his or her head away from the side of the lesion. (The left sternocleidomastoid rotates the head toward the right side when contracted.) Lesions resulting in the paralysis of trapezius will result in restricted ability to elevate the arm and a drooping shoulder on the side of the lesion.

Lesions of the XII Hypoglossal Nerve

Lesions affecting the XII hypoglossal will have a profound impact on articulation function and speech intelligibility. This nerve provides efferent innervation of intrinsic and extrinsic muscles of the tongue, as well as afferent proprioceptive supply. Unilateral LMN lesion will result in loss of movement on the side of the lesion. Muscular weakness and atrophy on the affected side will result in deviation of the tongue toward the side of the lesion (function of the normal contralateral genioglossus will cause this). Fasciculations, or abnormal involuntary twitching or movement of muscle fibers, may occur before atrophy, arising from damage to the cell body. At rest the tongue may deviate toward the unaffected side before because of the tonic pull of the normal styloglossus muscle. Upper motor lesion may result in muscle weakness and impaired volitional movements with accompanying spasticity.



Each hypoglossal nucleus is served primarily by the contralateral corticobulbar tract, which means that left UMN damage will result in *right* tongue weakness. Damage to the lower motor neurons (LMNs) will result in ipsilateral deficit, because the fibers of the corticobulbar tract decussate before reaching the hypoglossal nucleus. Thus, left UMN damage or right LMN damage will affect muscles of the right side of the tongue. When the tongue is protruded, it will point to the side of the paralyzed muscles, because contraction of the posterior genioglossus is bilaterally unequal.

Cranial Nerve 0: The Terminal Nerve

The final nerve we wish to discuss is also the first one. The terminal nerve (cranial nerve 0) was first discovered in sharks in the early twentieth century and is known to mediate pheromones that are used for sexual-partner selection and identification. Recent discussion reveals that it may be functional in humans. Cranial nerve 0 terminates in the vomeronasal organ, located on either side of the nasal septum. It is clearly evident in sharks and other animals, but the field is divided on whether it exists *functionally* in humans. Fuller and Burger (1990) found positive evidence of the terminal nerve in adult humans, and recent studies indicate that, indeed, humans may use this nerve as a subconscious but very real means of mate selection. Although many feel that it is most likely vestigial, it is found in almost half of humans, dependent upon the study. An article by Fields (2007) shows strong evidence that not only is the terminal nerve present in humans, but we use that information for mate selection.

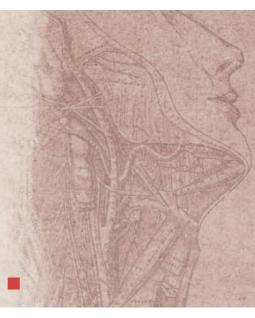

In summary, **cranial nerves** are extremely important to the speech-language pathologist.

- Cranial nerves may be **sensory**, **motor**, or **mixed sensory**motor and are categorized based on their function as being general or specialized and as serving visceral or somatic organs or structures.
- The **I olfactory nerve** serves the sense of smell, and the **II optic nerve** communicates visual information to the brain.
- The III oculomotor, IV trochlear, and VI abducens nerves provide innervation for eye movements.
- The V trigeminal nerve innervates muscles of mastication and the **tensor veli palatini** and communicates sensation from the face, mouth, teeth, mucosal lining, and tongue.
- The **VII facial nerve** innervates muscles of **facial expression**, and the sensory component serves taste of the anterior twothirds of the tongue.
- The VIII vestibulocochlear nerve mediates auditory and vestibular sensation.
- The **IX** glossopharyngeal nerve serves the posterior tongue taste receptors, as well as somatic sense from the tongue, fauces, pharynx, and Eustachian tube.
- The stylopharyngeus and superior pharyngeal constrictor muscles receive motor innervation via this nerve.
- The **X vagus nerve** is extremely important for autonomic function as well as somatic motor innervation.
- Somatic sensation of **pain**, **touch**, and **temperature** from the region of the ear drum is mediated by the vagus, as well as pain sense from **pharynx**, **larynx**, **esophagus**, and many other regions.
- The recurrent laryngeal nerve and superior laryngeal **nerves** supply motor innervation for the intrinsic muscles of the larynx.
- The **XI accessory nerve** innervates the **sternocleidomastoid** and **trapezius** muscles and collaborates with the vagus in the activation of palatal, laryngeal, and pharyngeal muscles.
- The XII hypoglossal nerve innervates the muscles of the **tongue** with the exception of the **palatoglossus**.

Anatomy of the Spinal Cord

The spinal cord is the information lifeline to and from the periphery of the body. Movement of axial skeletal muscles occurs by means of information passed through this structure, and sensory information from the periphery must pass through it as well. The spinal cord is a long mass of neurons, with both cell bodies and projections from (and to) those neurons. If you can imagine taking many long lengths of rope, stretching them out and banding them together so it made a long cable, you will have the basic concept of the spinal cord. The spinal cord is the aggregation



of many single-nerve fibers into bundles (called **tracts**) of fibers. These bundles provide communication between the peripheral body and the brain, and each bundle has unique properties. Because of this, the spinal cord can be viewed in its length (vertical anatomy) and in cross section (transverse anatomy). Both of these views are important, because discussion of the spinal cord provides an understanding of how the brain communicates with the rest of the body. Without that communication, there would be no reason to have a brain!

Vertical Anatomy

The spinal cord is a longitudinal mass of columns. The columns consist of neurons: Gray portions are neuron cell bodies within the spinal cord, whereas white portions are the myelinated fibers of tracts that communicate information to and from the brain. The spinal cord is wrapped in **meningeal linings** (meninges), which are thin coverings that were discussed earlier in this chapter (see Figure 11-8).

The spinal cord begins at the foramen magnum of the skull (the superior margin of the atlas or C1) and courses about 46 cm through the vertebral canal produced by the vertebral column (you may want to refresh your memory of the vertebral column by reviewing Figure 2-4). You can think of the spinal cord as being safely contained within a long tube made up of connective tissue (the meningeal linings). The spinal cord is suspended within the tube by means of **denticulate ligaments** that pass through the meningeal linings and attach the spinal cord to the vertebral column. The lower portion of the spinal cord ends in a cone-shaped projection known as the **conus medullaris**, so that the spinal cord is present down to the level of the first lumbar vertebra. There is a fibrous projection from the conus medullaris called the **filum** terminale ("end filament"), and this joins with the toughest part of the tube surrounding the spinal cord (the **dural tube**) and then becomes the **coccygeal ligament** (see Figure 11-8). The coccygeal ligament attaches to the posterior coccyx. Thus, the spinal cord is wrapped in meningeal linings, is attached to the vertebral column laterally by denticulate ligaments, and is firmly attached to the coccyx by means of the coccygeal ligament.

What you can also see from Figure 11-8 is that there are nerves arising at regular intervals along the cord. The 31 pairs of spinal nerves arise from regions related to each vertebra, with the first (spinal nerve C1) arising from the spinal cord on the superior surface of the atlas (C1 vertebra). Thus, there are 8 pairs of cervical spinal nerves instead of 7 (the number of cervical vertebrae), 12 pairs of thoracic nerves, 5 pairs of lumbar and sacral nerves, and 1 pair of coccygeal nerves. The spinal nerves are referred to in the abbreviated manner of vertebrae, with the first thoracic spinal nerve being T1, and so forth.

During embryonic development, the spinal cord is of the same length as the vertebral column, but as the brain and body develop, the spinal cord moves up in the canal so that the adult spinal nerves course downward before exiting the vertebral column. (We have seen this same developmental configuration in the relationship between the thorax and the lungs, as you will recall.) When a child is born,

the conus medullaris is at the L3 vertebral level, but it will be at the L1 level by adulthood. This changing size relationship is reflected in the relationship between the location of spinal cord segment (the functional unit representing the spinal nerve) and vertebra as well. The vertebrae will have a higher number than the cord segment at that vertebral level, as you can see in Figure 11-47. This becomes most marked in the caudal end, where the segment from which the L5 nerve

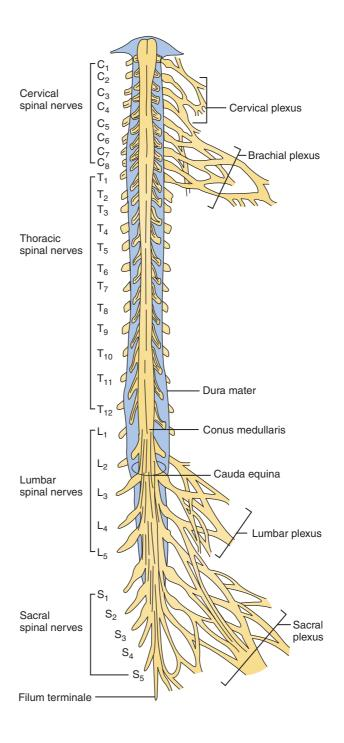

Figure 11-47. Arrangement of spinal nerves relative to vertebral segment.

arises corresponds to the L1 vertebra. This relationship gives rise also to a rather descriptive term for the lowermost nerves. The cauda equina ("horse's tail") is the tail-like region beneath the filum terminale in which no spinal cord segments will be found. This is, by the way, the region chosen for a lumbar puncture to sample cerebrospinal fluid for medical testing.

Spinal nerves have both sensory (afferent) and motor (efferent) components. The distribution of sensory function is generally related to segment level, such that upper nerves serve upper body regions, and so forth. A mapping of regions served by spinal nerve afferents reveals a fairly consistent pattern of innervation, with each region served by a nerve being functionally referred to as a **dermatome**. There is overlap of innervation, one of the safeguards of nature against complete loss of sensation. This relationship, shown in Figure 11-48, is not as clearcut for motor function, which is mediated by cooperatives of nerves, referred to as plexuses. A **plexus** is a network of nerves that physically communicate with other nerves.

If you think again of the spinal cord as a series of ropes lashed together, then each of these ropes is a columnar tract, which is a collection

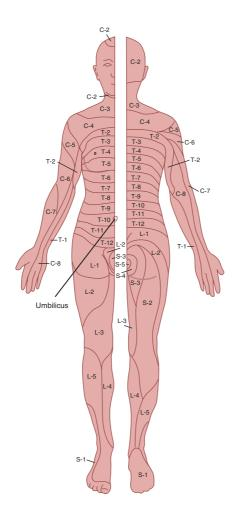

Figure 11-48. Dermatomes reflecting sensory innervation by spinal afferents.

Source: Delmar/Cengage Learning

of nerve fibers with functional unity (see Figure 11-49). If you were to cut the spinal cord transversely, you might see a segment that looked like that in Figure 11-49. In the center of the transverse section, you would see a gray "H" shape, with white matter surrounding the gray matter. The peripheral white segment is made up of myelinated ascending and descending pathways. The central matter is gray because of the concentration of neuron bodies there. Thus, the tracts that we referred to are within the white matter, whereas the gray matter consists of neuron cell bodies that provide input to the afferent tracts or receive input from efferent tracts.

Transverse Anatomy

Several important landmarks of the sectioned spinal cord are shown in Figure 11-49. At the center of the cell mass is the **central canal**. This central canal is continuous with the 4th ventricle, a space we discussed when we talked about the cerebrum. The anterior surface of the spinal cord has a deep longitudinal **anterior median fissure** that continues through the medulla. Lateral to that is the **anterior lateral sulcus**. In the dorsal aspect you can see the **posterior median sulcus**. Lateral to the posterior median sulcus at the cervical and upper thoracic levels is the **posterior intermediate sulcus**.

The internal spinal cord itself can be divided into gross regions. The **posterior gray column** (or **horn**) is a mass of nuclei directed posteriorly. The **anterior gray column** makes up the anterior portion of the gray matter. The white matter is divided into funiculi, which are further divided into fasciculi, as will be discussed.

Sensory information enters the spinal cord by means of the afferent neurons, the **dorsal root fibers**. The cell bodies of these sensory neurons combine into the **dorsal root ganglia**, which lie outside the spinal cord (Figures 11-49 and 11-50). Motor information leaves the

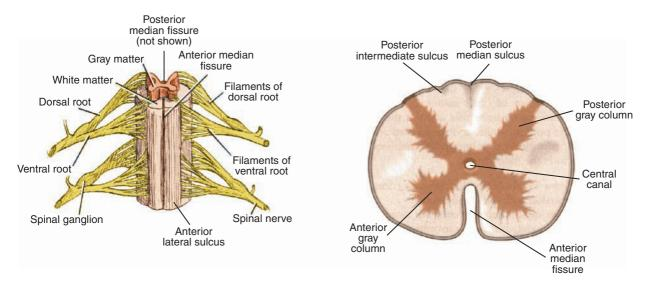

Figure 11-49. Transverse section through spinal cord, with landmarks.

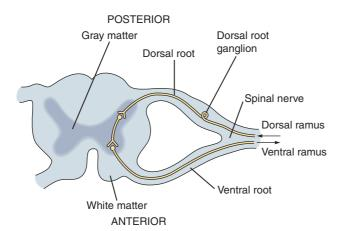

Figure 11-50. Transverse section through spinal cord and vertebral segment. Note the dorsal root ganglion and ventral root.

spinal cord through the ventral root, but there are no "ventral root ganglia" because the cell bodies of motor neurons are housed within the spinal cord instead of outside of the cord. The dorsal and ventral roots combine to form the spinal nerve, so that each spinal nerve has both a sensory and a motor component. The spinal nerves divide into posterior and anterior parts (**dorsal** and **ventral rami**) to serve posterior and anterior portions of the body, respectively. Branches of the ventral rami course anteriorly to communicate with the sympathetic ganglia, nuclei of the autonomic nervous system. Efferent neurons of the dorsal and ventral rami communicate with muscle by means of a motor **endplate**. The motor endplate is analogous to the synapse seen as the communication between two neurons. Afferent fibers that enter the spinal cord receive their stimulation from sensors that are peripheral to the spinal cord. We now have all the elements in place for the most basic unit of interaction with the environment, the single-segment reflex arc.

The Reflex Arc. The **segmental spinal reflex arc** is the simplest stimulusresponse system of the nervous system and is the most basic means that the nervous system has of responding to its environment (see Figure 11-51). Although we use the term *basic* to imply simplicity, it is not too early to let you know that many speech-language pathologists involved in oral motor therapy recognize that this "basic" response is an essential element of their therapy, because it is a critical component of adequate muscle tone.

Muscle length and tension must be continually monitored by the nervous system. Your brain needs to know where its muscles are in space and what degree of tone the muscle has. As importantly, a muscle that is supposed to hold a static or stable posture for long periods of time needs to have a system that keeps its length constant. The nervous system has a means of monitoring length and tension that fulfills both of these important functions. The muscle spindle unit senses muscle length and that information is transmitted to the brain for the purposes of programming movement. The muscle spindle also provides a way to monitor muscle length without having to bother the brain with that piece of detail.

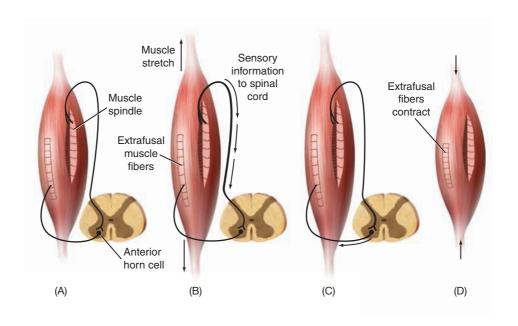

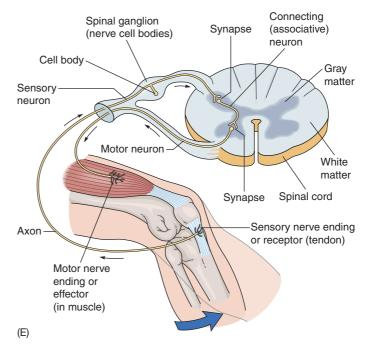

Figure 11-51. Schematic of segmental spinal reflex arc. (A) The muscle is in a stable state. (B) The muscle has been passively stretched. Information from the muscle spindle concerning muscle length is transmitted to the spinal cord via the dorsal root ganglion. (C) Synapse with motor neuron causes efferent activation of muscle fiber. (D) Extrafusal muscle contracts, shortening the muscle to its original length. (E) Patellar tendon reflex.

Look at Figure 11-51. Sensory information concerning the length of the muscle is transmitted by means of dorsal root fibers to the spinal cord. The dorsal root fibers synapse with the motor neuron in the ventral cord, and the motor fiber exits the cord to innervate muscle fibers that are being sensed by the muscle spindle. Therefore, if the muscle spindle senses that a muscle has been passively stretched, that information causes the muscle that became longer passively to contract to its original length. The purpose of this reflex is to maintain the length of a muscle fiber that is not being actively contracted, typically for maintenance of posture. If, for instance, you are standing and lean forward slightly, the muscles that are stretched by your leaning will be reflexively contracted until they return to their original length. In this way, you can maintain tonic posture without voluntary effort. This is not a trivial or academic detail, because we have muscle spindles in some of the speech musculature, and that makes a very big difference in neuropathology. Let us examine the sequence of the reflex arc in detail.

As you can see in Figure 11-51, at rest the muscle is not being stretched and the reflex arc is quiet. In Figure 11-51E, the muscle is being stretched, and a highly specialized sensor, the muscle spindle, senses that stretching process. This information is passed along the neuron to the cell body in the dorsal root ganglion. The information is then passed to a synapse within the anterior horn cells of the spinal cord. The axon synapses with the cell body of a motor neuron in the dorsal gray area of the spinal cord, and that causes the muscle it innervates to contract. Thus, when a muscle is passively stretched, it contracts to return to its original length.

To make this muscle contract, an efferent neuron had to be excited. This neuron within the gray matter of the ventral gray matter is known as the **final common pathway** or **LMN**, a very functional unit to remember (see Figure 11-52). The LMN consists of the dendrites and soma within the spinal cord as well as the axon and components that communicate with the muscle fiber. In contrast, **UMNs** are efferent fibers descending from upper brain levels. UMNs bring commands from the upper brain levels that activate or inhibit muscle function by synapsing with LMNs.

Damage to LMNs results in muscle weakness or complete paralysis, just as if you cut the power line leading to your radio. Damage to the UMNs will cause muscle weakness or paralysis because the information from the brain to the LMN is lost, but this UMN damage will leave reflexes intact because the spinal arc reflex is a LMN process. This has great clinical significance, which will become clearer in Chapter 12 when we examine function.

These reflexive responses are certainly important and provide a basic response to the environment. For instance, you reflexively withdraw your hand upon touching the hot burner on a stove. However, for you to make *decisions* about the information, it must reach the cerebral cortex, the seat of conscious thought. You might recall that when you touched the burner on that stove, you retracted your hand well before you felt the heat and pain. This is the hallmark of interaction between the cerebrum and the reflex. Reflexes "put out the brush fire," but neural circuitry also lets the cerebrum know that something has happened so that other action may be taken (such as

Figure 11-52. Schematic representation of UMN arising from precentral gyrus of cerebral cortex and projecting through corticospinal tract.

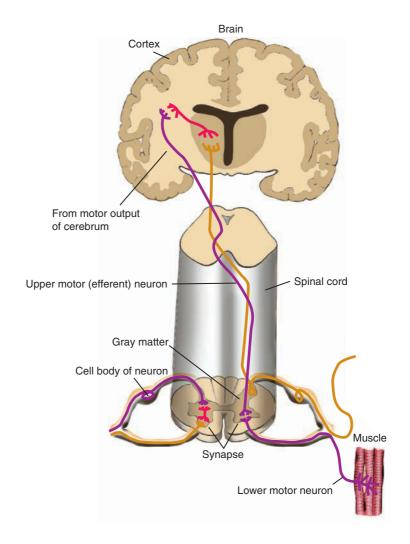

putting ice on the burn). The time lag between retracting your hand and feeling the burn is an important reminder that reflexes provide nearly instant, automated response well before the cortex could ever respond. On the other hand, the simple reflex is never going to win you the Nobel Prize. These neurons will not produce conscious thought or mediate cognitive processes.

There must be a system of pathways for information to reach the higher centers or to come from those centers. Within the CNS, such pathways are referred to as **tracts**. Tracts are groups of axons with a functional and anatomical unity (i.e., they transmit generally the same information to generally the same locations).

Pathways of the Spinal Cord

The spinal cord is a conduit of information, and the channels are built along the longitudinal axis. The spinal cord is compartmentalized, so that it is actually subdivided into functionally and anatomically distinct areas. The gray matter of the spinal cord is divided into nine **laminae** or regions, based on cell-type differences. These laminar

regions correspond well with the nuclei and regions identified anatomically within the spinal gray.

As you can see from Figure 11-53, a transverse section of the spinal cord is divided into dorsal, lateral, and ventral funiculi (a funiculus is a large column), which are subdivided into fasciculi or tracts of white matter. The size and presence of a tract depend on the level of the spinal cord. Tracts that must serve the muscles of the entire body, for instance, will certainly be larger in the upper spinal cord than in the lower cord. Similarly, the gray matter of the cord will be wider in regions serving more muscles, specifically in the cervical (segments C3 to T2) and thoracic segments (segments T9 to T12). Those regions have more cell bodies to serve the extremities. Tracts of white matter are widest in the cervical region because all descending and ascending fibers must pass through those segments. Sensory pathways tend to be in the posterior portion of the spinal cord, and motor pathways tend toward the anterior aspect, reflecting the dorsal and ventral orientation of the spinal roots (see Table 11-8).

Ascending Pathways. The major ascending sensory pathways include the fasciculus gracilis, fasciculus cuneatus, anterior and lateral spinothalamic tracts, and the anterior and posterior spinocerebellar tracts (see Figure 11-54). Neurons are referred to as first-order, second-order, and so on to indicate the number of neurons in a chain. Thus, the afferent neuron transmitting information from the sensor will be the first-order neuron, the next neuron in the chain following synapse will be the second-order neuron, and so forth up to the terminal point in the neural chain.

Posterior Funiculus. The fasciculus gracilis and fasciculus cuneatus are separated by the posterior intermediate septum of the posterior funiculus. These tracts convey information concerning touch pressure and kinesthetic sense (sense of movement), as well as vibration sense, which is actually a temporal form of touch pressure. These columns

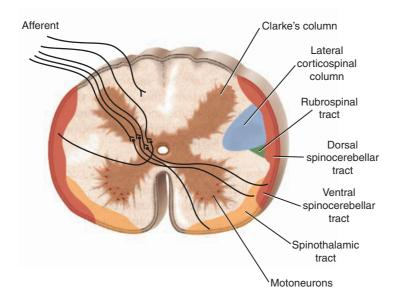

Figure 11-53. Transverse section of a spinal cord segment revealing dorsal, lateral, and anterior funiculi and major ascending tracts.

Source: Delmar/Cengage Learning

Table 11-8. Major ascending and descending pathways. **AFFERENT PATHWAYS ORIGIN TERMINATION FUNCTION TRACT** Fasciculus gracilis **Posterior** Nuc. gracilis Touch pressure, vibration, (lemniscal funiculus kinesthetic sense, muscle stretch (spindles), muscle pathway) tension (GTOs), proprioceptionfor lower extremities Fasciculus cuneatus Nuc. cuneatus Posterior Touch pressure, vibration, (lemniscal funiculus kinesthetic sense, muscle pathway) stretch (spindles), muscle tension (GTOs), proprioception for upper extremities Anterior Anterior Ventral Light touch funiculus spinothalamic posterolateral (anterior white nucleus of commissure and thalamus medial lemniscus) Lateral Anterior Ventral Pain, thermal sense spinothalamic funiculus posterolateral nucleus of thalamus Anterior Lateral Vermis of Muscle tension spinocerebellar funiculus cerebellum fromGolgi tendon organ **Posterior** Lateral Vermis of Muscle tension from spinocerebellar funiculus cerebellum Golgi tendon organ **EFFERENT PATHWAYS ORIGIN TRACT TERMINATION FUNCTION** Corticospinal Frontal lobe, Activation of skeletal Spinal cord cerebrum muscle of extremities Corticobulbar Frontal lobe, **Brainstem** Activation of muscles cerebrum served by cranial nerves **Tectospinal** Superior C1-C4 spinal Orienting reflex to visual colliculus, cord input midbrain Rubrospinal Red nucleus, Spinal cord Flexor tone midbrain Vestibulospinal Lateral Spinal cord Extensor tone, spinal vestibular reflexes nuclei, pons, and medulla **Pontine** Medial Spinal cord Voluntary movement reticulospinal tegmentum, pons Medullary Medulla Spinal cord Voluntary movement reticulospinal oblongata

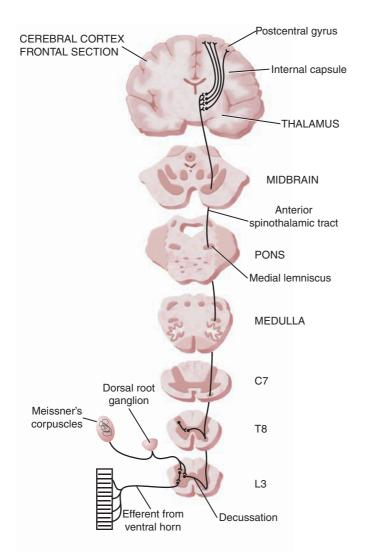

Figure 11-54. Anterior spinothalamic tract, transmitting information concerning sense of light touch.

convey information from group la muscle spindle sensors and GTOs as well. The Ia spindle fibers convey information about rate of muscle stretch, whereas the GTOs appear to respond to stretch of the tendon.

Information concerning sensation in the periphery is conducted by the unipolar, first-order neuron of the dorsal root ganglion to the spinal cord. The axons of those neurons ascend on the same side of entry, so that the information is conveyed toward the brain. (The same information remains at the level of entry to form the spinal reflex.) The fasciculus gracilis serves the lower extremities, whereas the fasciculus cuneatus arises from the cervical regions.

The fibers of these tracts ascend **ipsilaterally** (on the same side they entered the cord) until they reach the level of the medulla oblongata of the brainstem to synapse with the **nucleus gracilis** and **nucleus cuneatus**. The axons of the second-order neuron arising from those nuclei combine and **decussate** (cross the midline) to ascend **contralaterally** (on the other side) as the **medial lemniscus** to the **thalamus**, and from the thalamus to the precentral gyrus, which is the major sensory relay of the brain (for this reason, the pathway is also referred to as the **lemniscal pathway**).

Spatiotopic information (information about the specific region of the body stimulated) is maintained throughout the process.

Damage to these pathways will cause problems in touch discrimination, especially in the hands and feet. Patients may lose **proprioceptive sense** (sense of body position in space), which can greatly impair gait.

Anterior Funiculus. The **anterior spinothalamic tract** conveys information concerning light touch, such as the sense of being stroked by a feather, conveyed from the *spine* to the *thalamus* (see Figure 11-55). Afferent axons of the first-order neuron synapse with anterior spinothalamic tract neurons, the axons of which decussate in the anterior white commissure at the level of entry, or perhaps two or three segments higher. The second-order tract neurons ascend to the pons of the brainstem, where fibers enter the **medial lemniscus** to terminate at the ventral posterolateral (VPL) nucleus of the thalamus.

Lateral Funiculus. The last time you stubbed your toe, the information concerning that pain traveled through the lateral spinothalamic tract. This important tract transmits information concerning pain and thermal sense. Dorsal root fibers synapse with second-order interneurons that subsequently synapse with third-order tract neurons. These decussate in the anterior white commissure to ascend to the VPL of the thalamus and **reticular formation**. If the spinal cord is cut unilaterally, the result will be *contralateral* loss of pain and thermal sense beginning one segment below the level of the trauma.

Anterior and Posterior Spinocerebellar Tracts. These important tracts convey information concerning muscle tension to the cerebellum. The posterior spinocerebellar tract is an uncrossed tract, meaning that information from one side of the body remains on that side during its ascent through the pathway. Afferent information from GTOs and muscle spindle stretch receptors enters the spinal cord via the dorsal root ganglion where axons of these neurons synapse with the

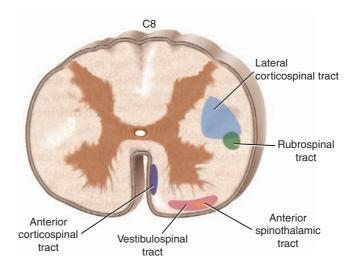

Figure 11-55. Major efferent tracts of the spinal cord as seen in a transverse segment of the cervical spinal cord.

second-order tract fibers. Branches of these first-order neurons ascend and descend, so that synapse occurs at points above and below the site of entry as well. The second-order neurons arise from the dorsal nucleus of Clarke, located in the posterior gray of the cord. Upon reaching the medulla oblongata, the second-order neurons enter the inferior **cerebellar peduncle**, the lower pathway to the cerebellum. These axons terminate in the rostral and caudal **vermis** of the cerebellum.

None of the information transmitted by this tract reaches consciousness, although the result of damage to the pathway would. Information from muscles concerning length, rate of stretch, degree of muscle and tendon stretch, and some pressure and touch sense would all be impaired, causing deficit in movement and posture.

The **anterior spinocerebellar tract** is a crossed pathway. Information from Ib afferent fibers serving the Golgi apparatus enters the spinal cord via the dorsal root, where it synapses with the secondorder tract neurons. Tract fibers decussate at the same level and ascend through the anterolateral portion of the spinal cord. The tract enters the **superior cerebellar peduncle**, the superior pathway to the cerebellum from the brainstem. Most of the fibers cross to enter the cerebellum on the opposite side of the tract (but the same side as initial stimulation), with the information presumably serving the same function as that of the posterior spinocerebellar tract.

Descending Pathways. Descending motor pathways are the conduits of information commanding muscle contraction that will result in voluntary movement, modification of reflexes, and visceral activation. The most important of these arise from the cerebral cortex, although there are tracts originating in the brainstem as well. The major pathways include the **pyramidal pathways** (the corticospinal and corticobulbar tracts), and the tectospinal, rubrospinal, vestibulospinal, pontine reticulospinal, and medullary reticulospinal tracts (see Figure 11-56).

Corticospinal Tract. As the name implies, this extraordinarily important tract runs from the cortex to the *spine*, providing innervation of skeletal muscle (see Figure 11-57). Myelination of the axons of these fibers occurs after birth and is normally complete by a child's second birthday. The corticospinal tract is made up of more than 1 million fibers, about half of which arise from cells in each frontal lobe of the cerebral cortex (Brodmann areas 4 and 6, areas known as the motor strip and premotor region, to be discussed). The remainder of the neurons supplying the corticospinal tract arise from the region anterior to the motor strip, the premotor region, and from the supplementary motor area on the superior and medial surface of the cerebrum. In addition, some fibers from the parietal sensory cortex (areas 1, 2, and 3) project through the corticospinal tract, generally terminating on the dorsal horn cells of the spinal cord. The fibers from the cortex descend as the **corona radiata**, through the internal capsule and crus cerebri at the level of the midbrain.

At the medulla oblongata, the fibers enter the **pyramids** (so called because of the pyramidal column shape), where they undergo the important **pyramidal decussation**. Seventy-five to ninety percent rubrospinal: L., ruber spina, red thorn

Figure 11-56. Corticospinal pathway as traced from cerebral cortex to spinal cord.

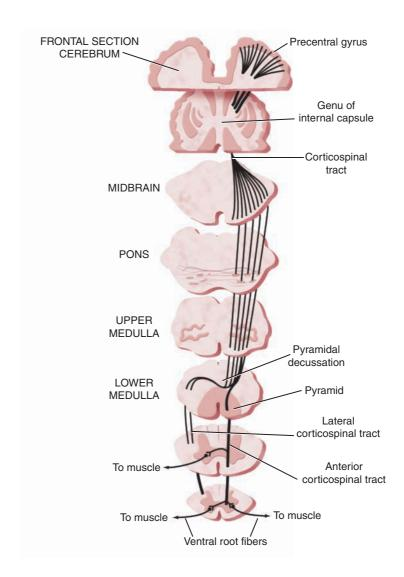

of corticospinal tract fibers cross to descend as the lateral corticospinal tract in the lateral funiculus. This tract becomes increasingly smaller as it descends through the cord to serve skeletal muscles.

The fibers that do not decussate at the pyramids descend uncrossed as the **anterior corticospinal tract**. On reaching the point of innervation, the axons decussate to synapse with LMNs. This arrangement of partial decussation is a safeguard. Incomplete damage to this pathway may result in the retention of voluntary motor function.

The corticospinal tract is responsible not only for the activation of muscles but also for the inhibition of the reflexes. Corticospinal tract lesions (UMN lesion) result in muscle weakness, loss of voluntary use of musculature, and initial loss of muscle tone. Reduced muscle tone will return to the antigravity muscles and hyperactive tendon reflexes will be seen. The **Babinski reflex** will be elicitable in many individuals with UMN lesion. When the sole of a relaxed foot is stroked, a positive Babinski sign would be extension of the great toe and spreading of the outer toes. This reflex is normally present in infants but diminishes through cortical control arising from progressive myelination of the corticospinal tract.

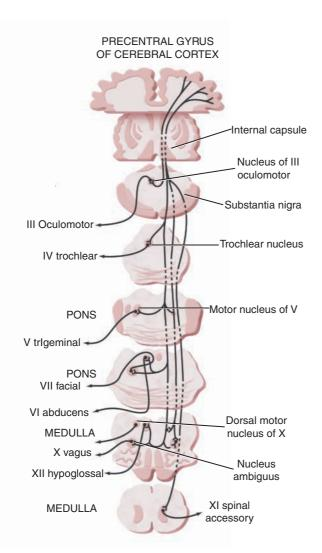

Figure 11-57. Corticobulbar tract as traced from cerebral cortex to cranial nerve nuclei.

Corticobulbar Tract. Although the corticobulbar tract is not a tract of the spinal cord, it is included here because it is extraordinarily important for speech production, paralleling the importance of the corticospinal tract for muscles of the trunk and extremities (see Figure 11-57). The corticobulbar tract acts also on sensory information, both facilitating and inhibiting its transmission to the thalamus.

The corticobulbar tract arises from cortical cells in the lateral aspects of the precentral gyrus of the frontal lobe, in the region of the motor strip serving the head, face, neck, and larynx. It arises also from the premotor and **somesthetic** (body sense) regions of the parietal lobe of the cortex. Fibers from these areas follow a descent pattern similar to those of the corticospinal tract, passing through the corona radiata and genu of the internal capsule, and entering the brainstem.

These axons branch and decussate at various levels of the brainstem, synapsing with nuclei of cranial nerves to provide bilateral innervation to many muscles of the face, neck, pharynx, and larynx.

Other Descending Pathways. The **tectospinal tract** arises in the superior colliculus ("little hill") of the midbrain, crosses midline in the dorsal tegmental decussation, and descends to the first four cervical



Terms of Paralysis

Paralysis refers to temporary or permanent loss of motor function. Paralysis is spastic in nature if the lesion causing it is of an UMN. In this type of paralysis, voluntary control is lost through the lesion, but hyperactive reflexes will remain, producing seemingly paradoxical hyperreflexia (brisk and overly active reflex responses) and hypertonia (muscle tone greater than appropriate) coupled with muscular weakness. Flaccid paralysis arises from lesion to the LMN, and results in hypotonia (reduced muscle tone) and hyporeflexia (reduced or absent reflex response), with co-occurring muscle weakness.

Paralysis of the lower portion of the body, including legs, is termed paraplegia. Quadriplegia refers to the paralysis of all four limbs, usually arising from damage to the spinal cord above C5 or C6. Spinal cord cut above C3 causes death. If lesions produce paralysis of the same part on both sides of the body, it is referred to as diplegia, whereas triplegia involves three limbs. Monoplegia refers to paralysis of only one limb or group of muscles. Hemiplegia arises from UMN damage, resulting in loss of function in one side of the body.

spinal cord segments. Because the superior colliculus is a visual relay, it is assumed that this efferent pathway is associated with reflexive postural control arising from visual stimulation, perhaps orienting to the source of visual stimulation.

The rubrospinal tract arises from the red nucleus of the midbrain tegmentum. Fibers of this tract cross in the ventral tegmental decussation of the midbrain and descend with the **medial longitudinal fasciculus (MLF)** of the spinal cord (see Figures 11-52 and 11-55). Most fibers from this tract serve the cervical region, although they descend the length of the spinal cord. The red nucleus receives input from the cerebral cortex and the cerebellum and appears to be responsible for the maintenance of tone in flexor muscles.

The **vestibulospinal tract** arises from the lateral vestibular nucleus of the pons and medulla and descends ipsilaterally the length of the spinal cord. Fibers of this tract facilitate spinal reflexes and promote muscle tone in extensor musculature.

The **pontine reticulospinal tract** arises from nuclei in the medial tegmentum of the pons and descends, primarily ipsilaterally, near the MLF in the spinal cord. The **medullary reticulospinal tract** is formed in the medulla oblongata near the inferior olivary complex and descends in the lateral funiculus. Activity of these neurons have both facilitating and inhibiting effects on motor neurons and hence on voluntary movement.

In summary, the **spinal cord** is comprised of tracts and nuclei.

- The 31 pairs of **spinal nerves** arise from spinal segments, serving sensory and voluntary motor function for the limbs and trunk.
- Sensory nerves have their cell bodies within the dorsal root ganglia, whereas **motor neuron** bodies lie within the gray matter of the spinal cord.

- The **spinal reflex arc** is the simplest motor function, providing an efferent response to a basic change in muscle length.
- Several landmarks of the transverse cord assist in identifying the **funiculi** and **fasciculi** of the spinal cord.
- Upper motor neurons have their cell bodies rostral to the segment at which the spinal nerve originates, whereas lower **motor neurons** are the final neurons in the efferent chain.
- Efferent tracts, such as the corticospinal tract, transmit information from the brain to the spinal nerves.
- Afferent tracts, such as the spinothalamic tract, transmit information concerning the physical state of the limbs and trunk to higher brain centers.
- The corticobulbar tract is of particular interest to speechlanguage pathologists because it serves the motor cranial **nerves** for speech.

CHAPTER SUMMARY

The **nervous system** is a complex, hierarchical structure. Voluntary movement, sensory awareness, and cognitive function are the domain of the **cerebral cortex**. The communication links of the nervous system are spinal nerves, cranial nerves, and tracts of the brainstem and spinal cord. Several organizational schemes characterize the nervous system. The autonomic and somatic nervous systems control involuntary and voluntary functions. We may divide the nervous system into central and peripheral nervous systems. Developmental characterization separates the brain into prosencephalon (telencephalon and diencephalon), the mesencephalon (midbrain), and the rhombencephalon (metencephalon and myelencephalon). Monopolar, bipolar, or multipolar neurons communicate through synapse by means of neurotransmitter substance. Responses may be excitatory or inhibitory. Glial cells provide the fatty sheath for myelinated axons, as well as support structure for neurons.

The **cerebral cortex** is protected from physical insult by cerebrospinal fluid and the meningeal linings, the dura, pia, and arachnoid mater. Cerebrospinal fluid originating within the ventricles of the brain and circulating around the spinal cord cushions these structures from trauma associated with rapid acceleration. The **cerebrum** is divided into two **hemispheres** connected by the **corpus** callosum. The gyri and sulci of the hemisphere provide important landmarks for lobes and other regions of the cerebrum. The temporal **lobe** is the site of auditory reception; the **frontal lobe** is responsible for most voluntary motor activation and use of the important speech region known as **Broca's area**. The **parietal lobe** is the region of somatic sensory reception. The **occipital lobe** is the site of visual input to the cerebrum. The **insular lobe** is revealed by deflecting the temporal lobe and lies deep in the lateral sulcus. The **operculum** overlies the insula.

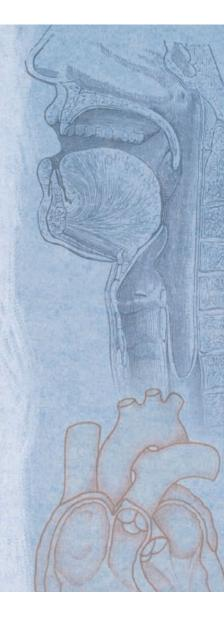

(continues)

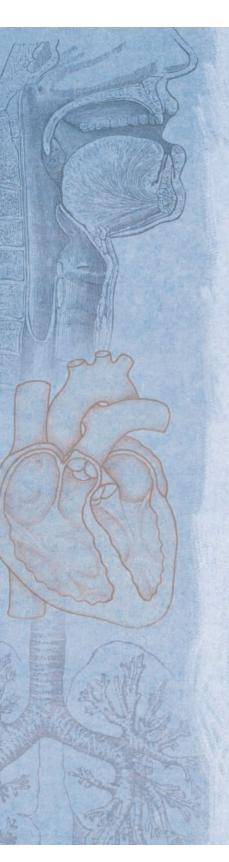

The functionally defined **limbic lobe** includes the cingulate gyrus, uncus, parahippocampal gyrus, and other deep structures.

The basal ganglia are subcortical structures involved in the control of movement, and the hippocampal formation of the inferior temporal lobe is deeply implicated in memory function. The **thalamus** of the diencephalon is the final relay for somatic sensation directed toward the cerebrum and other diencephalic structures. The subthalamus interacts with the globus pallidus to control movement, and the **hypothalamus** controls many bodily functions and desires. The regions of the cerebral cortex are interconnected by means of a complex network of **projection fibers** that link the cortex with other structures; association fibers, which connect regions of the same hemisphere; and **commissural fibers**, which provide communication between corresponding regions of the two hemispheres.

The anterior cerebral arteries serve the medial surfaces of the brain, and the **middle cerebral artery** serves the lateral cortex, including the temporal lobe, motor strip, Wernicke's area, and much of the parietal lobe. The vertebral arteries branch to form the anterior and posterior spinal arteries, with ascending components serving the ventral brainstem. The basilar artery gives rise to the superior and anterior inferior cerebellar arteries to serve the cerebellum, whereas the **posterior inferior cerebellar artery** arises from the vertebral artery. The basilar artery divides to become the posterior cerebral arteries, serving the inferior temporal and occipital lobes, upper midbrain, and diencephalon. The circle of Willis is a series of communicating arteries that provide redundant pathways for blood flow to regions of the cerebral cortex, equalizing pressure and flow of blood.

The **cerebellum** coordinates motor and sensory information, communicating with the brainstem, cerebrum, and spinal cord. It is divided into anterior, middle, and flocculonodular lobes and communicates with the rest of the nervous system via the superior, middle, and inferior cerebral peduncles. Position in space is coordinated via the flocculonodular lobe, and adjustment against gravity is mediated by the anterior lobe. The posterior lobe mediates fine motor adjustments. The superior cerebellar peduncle enters the pons and serves the dentate nucleus, red nucleus, and thalamus. The middle cerebellar peduncle communicates with the pontine nuclei, whereas the inferior cerebellar peduncle receives input from the spinocerebellar tracts.

The **brainstem** is divided into **medulla**, **pons**, and **midbrain**. It is more highly organized than the spinal cord and mediates higherlevel body functions such as vestibular responses. The pyramidal **decussation** of the medulla is the point at which the motor commands originating in one hemisphere of the cerebral cortex cross to serve the opposite side of the body. The IX, X, XI, and XII cranial nerves emerge at the level of the **medulla**. The **pons** contains four cranial nerve nuclei, the V, VI, VII, and VIII nerves. The **midbrain** contains the important cerebral peduncles and gives rise to the III and IV cranial nerves. The **reticular formation** is a phylogenetically old set of nuclei essential for life function. The pons and midbrain set the stage for communication with the higher levels of the brain, including the cerebellum and cerebrum. This communication link permits not only **complex motor** acts, but **consciousness**, **awareness**, and **volitional** acts.

Cranial nerves are extremely important to the speech-language pathologist. Cranial nerves may be sensory, motor, or mixed sensorymotor and are categorized based on their function as being general or specialized, and as serving visceral or somatic organs or structures. The V trigeminal innervates muscles of mastication and the tensor veli palatini, and communicates sensation from the face, mouth, teeth, mucosal lining, and tongue. The VII facial nerve innervates muscles of facial expression, and the sensory component serves taste of the anterior two-thirds of the tongue. The VIII vestibulocochlear nerve mediates auditory and vestibular sensation. The IX glossopharyngeal nerve serves the posterior tongue taste receptors, as well as somatic sense from the tongue, fauces, pharynx, and Eustachian tube. The stylopharyngeus and superior pharyngeal constrictor muscles receive motor innervation via this nerve. The X vagus serves autonomic and somatic functions, mediating pain, touch, and temperature from the ear drum and pain sense from the pharynx, larynx, and esophagus. The recurrent laryngeal nerve and superior laryngeal nerves supply motor innervation for the intrinsic muscles of the larynx. The XI accessory nerve innervates the sternocleidomastoid and trapezius muscles and collaborates with the vagus in the activation of palatal, laryngeal, and pharyngeal muscles. The XII hypoglossal nerve innervates the muscles of the tongue with the exception of the palatoglossus.

The **spinal cord** is comprised of **tracts** and **nuclei**. The 31 pairs of **spinal nerves** serve the limbs and trunk. **Sensory nerves** have cell bodies in **dorsal root ganglia** and **motor neuron** bodies lie within the spinal cord. **Upper motor neurons** have their cell bodies above the segment at which the spinal nerve originates. **Lower motor neurons** are the final neurons in the efferent chain. **Efferent tracts**, such as the corticospinal tract, transmit information from the brain to the spinal nerves. Afferent tracts, such as the **spinothalamic tract**, transmit information concerning the physical state of the limbs and trunk to higher brain centers. The **corticobulbar tract** is of particular interest to speech-language pathologists because it serves **motor cranial nerves** for speech.

This overview of neuroanatomy should give you some feel for the complexity of this system. The interaction of these systems provides us with the smooth motor function required for speech, as well as the cognitive and linguistic processes required for the comprehension of the spoken word and formulation of a response. Chapter 12 examines some of those processes.

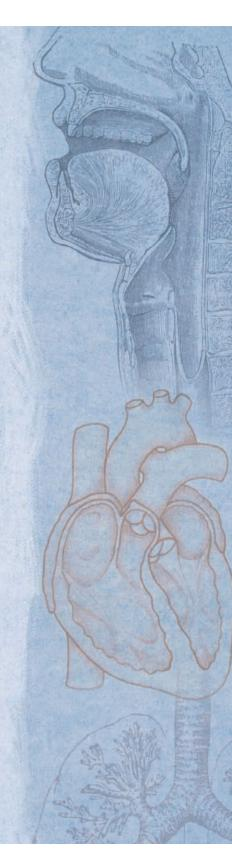



- Watch the animation on the Firing of Neurotransmitters to enhance your understanding of the nervous system.
- View the animation on the Process of Vision.
- Practice identifying important parts of anatomy with the Image Labeling exercises.

STUDY QUESTIONS

1.	Ine	_ governs voluntary actions.	
2.	The	_ is responsible for coordinating movement.	
3.	is	the sense of muscle and joint position.	
4.	ar	e groups of cell bodies in the PNS with function	onal unity.
5.	se	nse is the sense of the body in motion.	
		-, -	>
	, an	nd	
7.	Thestructures, brainstem, and spina	_ system includes the cerebrum, cerebellum, al cord.	subcortical
8.	The of spinal nerves, as well as the s	_ consists of the 12 pairs of cranial nerves and ensory receptors.	d 31 pairs
9.	The	governs involuntary activities of involuntar	y muscles.
10.	The	governs voluntary activities.	
11.		e brain is termed orain is termed	whereas
12.	Developmental divisions: Ident	ify the division referred to by each statement.	
		refers to the "extended" or "telescoped" brain oheres, the white matter immediately beneath act.	
		refers to the olfactory bulb, tract, and striae; area; hippocampal formation; and fornix.	pyriform
	c(hypophysis), and optic trac	_ includes the thalamus, hypothalamus, pituita t.	ıry gland
	d		
	f	-	

13.	On the figure	below, i	dentify	the r	parts of	the neuron	indicated.
13.	On the figure	DEIOW, I	ueniny	uic L	ar is or	tile lieuron	mulcateu

a.			
1			



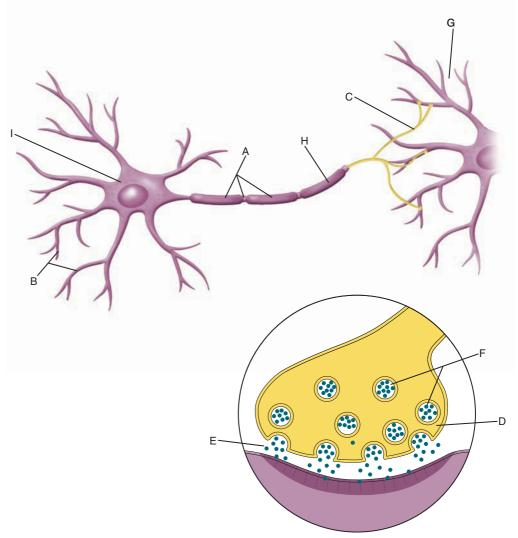

14. On the figure below, identify the parts of the cerebrum indicated.

sulcus

	•	•	-
a.			_ lobe
b.			_lobe
c.			_ lobe
d.			_lobe
e.			_ gyrus
f.			_ gyrus



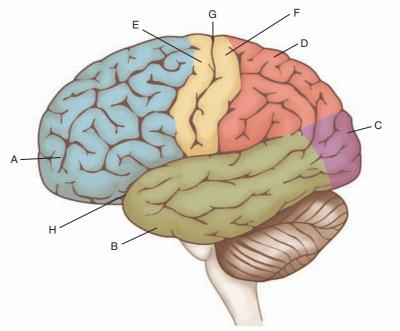

Source: Delmar/Cengage Learning

15. On the figure below, identify the parts of the surface of the cerebrum.

gyrus

a.	 gyrus
b.	
c.	 gyrus
d.	area
e.	area
f.	 area

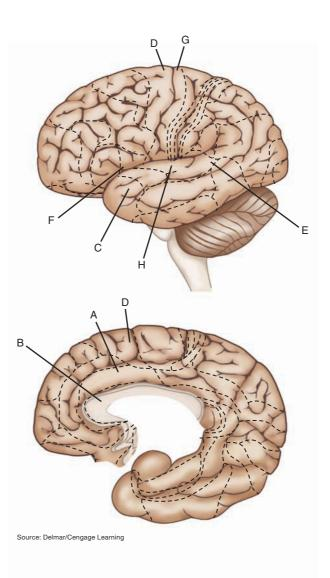

640 Chapter 11

16. On the figure below, identify the components of the ventricle system indicated.

a. _____

c. ____

d.

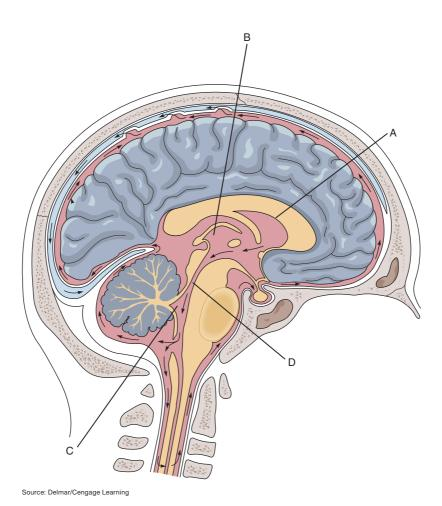

17. On the figure below, identify the arteries and the structure indicated.



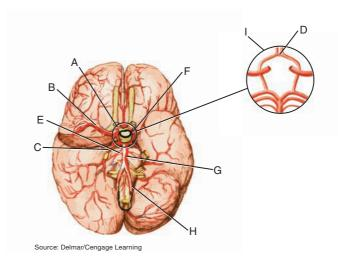

18. Redundancy is nature's safety net. Identify as many redundant systems as you can within the nervous system.

STUDY QUESTION ANSWERS

- 1. The **CEREBRUM** governs voluntary actions.
- **2.** The **CEREBELLUM** is responsible for coordinating movement.
- **3. PROPRIOCEPTION** is the sense of muscle and joint position.
- **4. GANGLIA** are groups of cell bodies in the PNS with functional unity.
- **5. KINESTHETIC** sense is the sense of the body in motion.
- 6. Special senses include OLFACTION, VISION, GUSTATION, and AUDITION.
- 7. The CENTRAL NERVOUS SYSTEM includes the cerebrum, cerebellum, subcortical structures, brainstem, and spinal cord.
- 8. The PERIPHERAL NERVOUS SYSTEM consists of the 12 pairs of cranial nerves and 31 pairs of spinal nerves, as well as the sensory receptors.
- **9.** The **AUTONOMIC NERVOUS SYSTEM** governs involuntary activities of involuntary muscles.
- **10.** The **SOMATIC NERVOUS SYSTEM** governs voluntary activities.
- 11. Information directed toward the brain is termed AFFERENT whereas information directed from the brain is termed **EFFERENT**.

- **12.** Developmental divisions: Identify the division referred to by each statement.
 - a. TELENCEPHALON refers to the "extended" or "telescoped" brain, and includes the cerebral hemispheres, the white matter immediately beneath it, the basal ganglia, and the olfactory tract.
 - b. RHINENCEPHALON refers to the olfactory bulb, tract, and striae; pyriform area; intermediate olfactory area; hippocampal formation; and fornix.
 - c. DIENCEPHALON includes the thalamus, hypothalamus, pituitary gland (hypophysis), and optic tract.
 - d. MESENCEPHALON refers to the midbrain.
 - e. METENCEPHALON includes the pons and cerebellum.
 - f. MYELENCEPHALON refers to the medulla.
- **13.** On the figure below, identify the parts of the neuron indicated.
 - a. AXON
 - b. **DENDRITE**
 - c. TELODENDRIA
 - d. TERMINAL END BOUTON
 - e. SYNAPTIC CLEFT
 - f. SYNAPTIC VESICLES
 - POSTSYNAPTIC NEURON
 - h. MYELIN SHEATH
 - SOMA i.
- **14.** On the figure below, identify the parts of the cerebrum indicated.
 - a. FRONTAL lobe
 - b. TEMPORAL lobe
 - c. OCCIPITAL lobe
 - d. PARIETAL lobe
 - e. PRECENTRAL gyrus
 - f. **POSTCENTRAL** gyrus
 - **CENTRAL** sulcus
 - h. LATERAL sulcus
- **15.** On the figure below, identify the parts of the surface of the cerebrum.
 - a. **CINGULATE** gyrus
 - b. CORPUS CALLOSUM
 - c. **SUPERIOR TEMPORAL** gyrus
 - d. SUPPLEMENTARY MOTOR area
 - e. WERNICKE'S area
 - f. BROCA'S area
 - **PRECENTRAL** gyrus
 - h. HESCHL'S gyrus
- **16.** On the figure below, identify the components of the ventricle system indicated.
 - a. LATERAL VENTRICLE
 - b. THIRD VENTRICLE
 - c. FOURTH VENTRICLE
 - d. CEREBRAL AQUEDUCT



- 17. On the figure below, identify the arteries and the structure indicated.
 - a. ANTERIOR CEREBRAL artery
 - b. **MIDDLE CEREBRAL** artery
 - c. POSTERIOR CEREBRAL artery
 - d. ANTERIOR COMMUNICATING artery
 - e. **SUPERIOR CEREBELLAR** artery
 - f. INTERNAL CAROTID artery
 - g. BASILAR artery
 - h. VERTEBRAL artery
 - i. CIRCLE OF WILLIS
- 18. Redundancy takes many forms within the nervous system. One of the most obvious is the presence of two cerebral hemispheres, although they are not functionally equal, as we will see in Chapter 13. The fact that the corticospinal tract divides into anterior and lateral corticospinal tracts indicates some safety in spreading the "risk" around. Likewise, the circle of Willis within the cerebrovascular system is an important safety valve. What about the fact there are identical nuclei within each half of the brainstem? How about the fact that the upper face is bilaterally innervated? Can you think of any other redundancies?

REFERENCES

- Adams, R. D., Victor, M., & Ropper, A. H. (1997). *Principles of neurology* (6th ed.). New York: McGraw-Hill.
- Akshoomoff, N. A., & Courchesne, E. (1992). A new role for the cerebellum in cognitive operations. *Behavioral Neuroscience*, 106(5), 731–738.
- Albom, M. (1997). Tuesdays with Morrie. New York: Broadway Books.
- Amaral, D., & Lavenex, P. (2007). Hippocampal anatomy. In P. Andersen, R. Morris, D. Amaral, T. Bliss, & J. O'Keefe, (Eds.) *The hippocampus book* (37–114). New York: Oxford University Press.
- Andersen, P., Morris, R., Amaral, D., Bliss, T., & O'Keefe, J. (2007). The hippocampal formation. In P. Anderson, R. Morris, D. Amaral, T. Bliss, & J. O'Keefe. (Eds.) *The hippocampus book* (3–6). New York: Oxford University Press.
- Aronson, A. E. (2000). *Aronson's neurosciences pocket lectures*. San Diego, CA: Singular Publishing Group.
- Bateman, H. E., & Mason, R. M. (1984). Applied anatomy and physiology of the speech and hearing mechanism. Springfield, IL: Charles C. Thomas.
- Bear, M. F., Connors, B. W., & Paradiso, M. A. (1996). *Neuroscience: Exploring the brain*. Baltimore: Williams & Wilkins.
- Berkovitz, B. K. B., & Moxham, B. J. (2002). *Head and neck anatomy*. United Kingdom: Martin Dunitz Ltd.
- Bhatnagar, S. C., & Andy, O. J. (2002). *Neuroscience for the study of communicative disorders* (2nd ed.). Baltimore: Williams & Wilkins.
- Bly, L. (1994). *Motor skills acquisition in the first year*. Tucson, AZ: Therapy Skill Builders.
- Bowman, J. P. (1971). The muscle spindle and neural control of the tongue. Springfield, IL: Charles C. Thomas.
- Carpenter, M. B. (1991). *Core text of neuroanatomy* (4th ed.). Baltimore: Williams & Wilkins.
- Chusid, J. G. (1985). Correlative neuroanatomy and functional neurology (17th ed.). Los Altos, CA: Lange Medical Publications.

- Cotman, C. W., & McGaugh, J. L. (1980). Behavioral neuroscience. New York: Academic Press.
- Darley, F. L., Aronson, A. E., & Brown, J. R. (1975). Motor speech disorders. Philadelphia: W. B. Saunders.
- Edvinsson, L., & Krause, D. N. (2002). Cerebral blood flow and metabolism. Philadelphia: Lippincott/Williams & Wilkins.
- Ffytch, D. H. (2005). Perisylvian language networks of the human brain. Annals of Neurology, 57, 8-16.
- Fields, D. (2004, April). The other half of the brain. *Scientific American*, 53–61.
- Fields, R. D. (2007). Sex and the Secret Nerve. Scientific American Mind, 18: 20-27.
- Filskov, S. B., & Boll, T. J. (1981). *Handbook of clinical neuropsychology*. New York: John Wiley & Sons.
- Fiorentino, M. R. (1973). Reflex testing methods for evaluating CNS development. Springfield, IL: Charles C. Thomas.
- Fuller, G. N., & Burger, P. C. (1990). Nervus terminalis (cranial nerve zero) in the adult human. Clinical Neuropathology, 9(6), 279-283.
- Ganong, W. F. (1981). Review of medical physiology. Los Altos, CA: Lange Medical Publications.
- Gelfand, S. A. (1990). Hearing. New York: Marcel Dekker.
- Gelfand, S. A. (2001). Essentials of audiology (2nd ed.). New York: Thieme Medical Publishers.
- Gilman, S., & Winans, S. S. (1992). Manter and Gatz's essentials of clinical neuroanatomy and neurophysiology. Philadelphia: F. A. Davis.
- Gilroy, J. (2000). Basic neurology (3rd ed.). New York: McGraw-Hill.
- Gray, H., Bannister, L. H., Berry, M. M., & Williams, P. L. (Eds.). (1995). Gray's anatomy. London: Churchill Livingstone.
- Kandel, E. R. (1991). Brain and behavior. In E. R. Kandell, J. R. Schwartz, & T. M. Jessell (Eds.), Principles of neural science (3rd ed., pp. 9-48). Norwalk, CT: Appleton & Lange.
- Kandel, E. R., Schwartz, J. H., & Jessell, T. M. (1991). Principles of neural science. Norwalk, CT: Appleton & Lange.
- Kandel, E. R., Schwartz, J. H., & Jessell, T. M. (2000). Principles of neural science (4th ed.). New York: McGraw Hill.
- Kanwisher, N., McDermott, J., & Chun, M. M. (1997). The fusiform face area: A module in human extrastriate cortex specialized for face perception. *The journal of neuroscience, 17*(11), 4302–4311.
- Kaufman, D. M. (2000). Clinical neurology for psychiatrists (5th ed.). Philadelphia: W. B. Saunders.
- Kuehn, D. P., Lemme, M. L., & Baumgartner, J. M. (1989). Neural bases of speech, hearing, and language. Boston: College-Hill Press.
- Mackay, L. E., Chapman, P. E., & Morgan, A. S. (1997). Maximizing brain injury recovery. Gaithersburg, MD: Aspen Publishers.
- Mariën, P., Baillieux, H., De Smet, H. J., Engelborghs, S., Wilssens, I., Paquier, P., & De Deyn, P. P. (2009). Cognitive, linguistic and affective disturbances following a right superior cerebellar artery infarction: A case study. Cortex 45(4):527-36.
- McMinn, R. M. H., Hutchings, R. T., & Logan, B. M. (1994). Color atlas of head and neck anatomy. London: Mosby-Wolfe.
- Mcller, A. R. (2003). Sensory systems: Anatomy and physiology. New York: Academic Press.
- Moore, K. L. (1988). The developing human. Philadelphia: W. B. Saunders.
- Netsell, R. (1986). A neurobiologic view of speech production and the dysarthrias. San Diego, CA: College-Hill Press.

- Netter, F. H. (1983a). The CIBA collection of medical illustrations. Vol. 1. Nervous system. Part I. Anatomy and physiology. West Caldwell, NJ: CIBA Pharmaceutical.
- Netter, F. H. (1983b). The CIBA collection of medical illustrations. Vol. 1. Nervous system. Part II. Neurologic and neuromuscular disorders. West Caldwell, NJ: CIBA Pharmaceutical.
- Netter, F. H. (1997). Atlas of human anatomy. Los Angeles: Icon Learning Systems.
- Noback, C. R., Demarest, R. J., & Strominger, N. L. (1991). The nervous system: Introduction and review. Philadelphia: Williams & Wilkins.
- Nolte, J. (2002). The human brain (5th ed.). St. Louis, MO: Mosby Year Book.
- Parker, J., Mitchell. A., Kalpakidou, A., Walshe, M., Jung, H. Y., Nosarti, C., Santosh, P., Rifkin, L., Wyatt, J., Murray, R.M., Allin, M. (2008). Cerebellar growth and behavioural and neuropsychological outcome in preterm adolescents. Brain, 131(5), 1344-1351.
- Poritsky, R. (1992). Neuroanatomy: A functional atlas of parts and pathways. St. Louis, MO: Mosby Year Book.
- Rohen, J. W., & Yokochi, C. (1993). Color atlas of anatomy. New York: Igaku-Shoin.
- Tsao, D. Y., Freiwald, W. A., Tootell, R. B. H. & Livingstone, M. S. (2006). A cortical region consisting entirely of face-selective cells. Science, 311, 670-674.
- Twietmayer, A., & McCracken, T. (1992). Coloring guide to regional human anatomy. Philadelphia: Lea & Febiger.
- Webster, D. B. (1999). Neuroscience of Communication (2nd ed.) San Diego, CA: Singular Publishing Group.
- Whitlock, K. E. (2004). Development of the nervus terminalis: Origin and migration. *Microscopic Research Techniques*, 65(1-2), 2-12.
- Williams, P., & Warrick, R. (1980). Gray's anatomy (36th Brit. ed.). Philadelphia: W. B. Saunders.
- Winans, S. S., Gilman, S., Manter, J. T., & Gatz, A. J. (2002). Manter and Gatz's essentials of clinical neuroanatomy and neurophysiology (10th ed.). Philadelphia: F. A. Davis.
- Wood, P. J., & Criss, W. R. (1975). Normal and abnormal development of the human nervous system. Hagerstown, MD: Harper & Row.
- Yost, W. A. (2000). Fundamentals of hearing: An introduction (4th ed.). New York: Academic Press.
- Zemlin, W. R. (1998). Speech and hearing science: Anatomy and physiology (4th ed.). Needham Heights, MA: Allyn & Bacon.



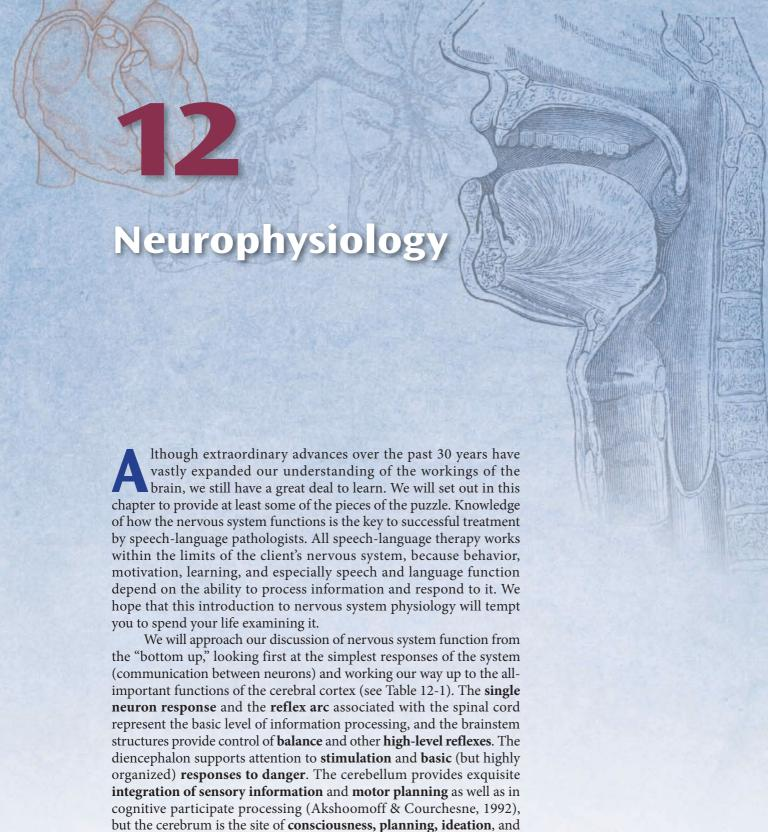

cognition. When you are caught off guard by a loud noise, your lower neural processes will register the noise, cause you to orient to it, cause you to flinch, and even possibly cause you to move away from it. Only your cerebrum evaluates the input to determine the nature and meaning

Table 12-1. Structures of nervous system and general functions.				
	STRUCTURE	GENERAL FUNCTION		
	Spinal arc reflexes	Subconscious response to environmental stimuli		
	Tracts	Transmission of information to cerebrum or periphery		
1/2010年	Brainstem	Mediation of high-level reflexes and maintenance of life function; activation of cranial nerves		
	Diencephalon	Mediation of sensory information arriving at cerebrum and provision of basic autonomic responses for body maintenance		
	Cerebellum	Integration of somatic and special sensory information with motor planning and command for coordinated movement		
MAN	Cerebrum	Processing of conscious sensory information, planning and executing voluntary motor act, analyzing stimuli, performing cognitive functions, decoding and encoding linguistic information		

of the noise. Your eyes can receive light reflected off of the Mona Lisa; your brainstem visual pathways can process information concerning shapes, forms, textures, and colors—but it takes your cerebrum to wonder why she is smiling.

THE NEURON

Neuron Function

The nervous system is composed of billions of neurons with trillions of synapses whose singular function is to communicate. The communication between neurons occurs at the synapse, the point of union of two neurons. The synapse consists of the end bouton and the synaptic vesicles, the synaptic cleft, and the region of the postsynaptic neuron that contains the ion channels. You will recall from Chapter 11 that when a neurotransmitter is released into the synaptic cleft, the postsynaptic neuron (the neuron after the synapse) will either be inhibited from acting or excited to act. Let us examine the transmission of information at the neuronal level. To do that, we must address energy gradients, electrical charge, and membrane permeability.

Gradients

The analogy of a water tower will help explain gradients. Engineers build water towers to hold water so that you can turn on your tap for a drink or a shower. Water is pumped up into the tower using electrical energy, and the energy expended to do that is stored in the elevated water. Because the energy has the **potential** of being expended, it is referred to as *potential energy*. There is a **gradient** of pressure between the tank and your faucet, and the water will flow from the point of higher pressure to the point of lower pressure. You know that water will not naturally flow up the pipe to the tower, but it will flow quite freely if you break a pipe in your house. That sets the stage for discussing the passage of ions through the membranous wall of a neuron. Gradients are established between the inside and outside of the cell, and ions have a tendency to flow to equalize that "pressure." We have pumps that move ions to increase that gradient, and we have faucets that we turn on to let those ions flood in. There are two basic forms of gradient that drive ion transport: electrochemical and concentration gradients.

Electrochemical Gradient. In neurons, a gradient is established using electrical charge and molecule density rather than gravity, but the analogy with the water tower holds. You may remember from playing with magnets that the positive poles of two magnets repel each other, but opposite poles attract. **Ions** are atoms that have either lost or gained an **electron** (negative particle), causing them to acquire either a positive or negative charge, much like your magnet. Just as with your magnets, positive ions will be repelled by other positive ions but will be attracted to negative ions.

Concentration Gradient. A second type of gradient is derived from the concentration of ions. If there is a high concentration of molecules on one side of a membrane (a high **concentration gradient**), the molecules will tend to migrate until there are equal numbers of molecules on either side of the membrane. When charged particles move, the movement produces an electrical current. That is to say, if ions move across a membrane to enter or leave a cell, the very act of moving creates an electrical current. This is important for several reasons. First, current is a prime mover in activating the cell membrane, in that it activates ion channels, which open to promote more movement, as will be discussed. Second, this is the electrical activity that physicians record when they perform electroencephalography: Electroencephalographic (EEG) traces are the sum of much neural activity within the brain, produced by "generators." More importantly, for our field, the electrical activity of neurons is recorded by the audiologists when they perform auditory brainstem response (ABR) testing. This permits the audiologists to determine whether the auditory pathway is intact by measuring EEG emanations that have been time-locked to a stimulus such as a pure-tone source or a click. While you will learn more of this in your study of audiologic procedures, you must know for now that the ABR and similar measures of brain function are extremely important tools used by audiologists.

Ions cannot pass through membranous walls unless those walls are **permeable**. **Permeability** is the property of a membrane that determines the ease with which ions may pass through a membrane. Given appropriate circumstances, the wall of a neuron is considered to be semipermeable, meaning that *some* ions may pass through it. Ions may pass into or out of a healthy neuron wall through two mechanisms: passive and active transport.

Passive Transport. Ions in higher concentrations are held back from crossing the neural membrane by special proteins that serve as gatekeepers. Voltage-sensitive proteins are those gatekeepers that open when they receive adequate electrical stimulation. There also are channel proteins that allow specific ions to pass through the membrane. Essentially, these proteins prohibit ions from passing across the membrane until specific circumstances occur. When the circumstances of transport are met, these proteins will let specific ions pass through the membrane wall. The movement is considered to be passive transport because no energy is expended to move the ions across the barrier; rather, the gradient established by the inequalities between the two sides of the membrane causes ion movement.

Active Transport. The second mechanism for moving ions (ion **transport**) is active pumping. You will recall that in the water tank analogy, something had to pump water up into the tank. To do so required an *active* process that used energy. There are ion pumps to move sodium (Na) and potassium (K) ions against the gradient (i.e., pump them "uphill"). The energy used by these sodium-potassium **pump** proteins is in the form of adenosine triphosphate, or ATP, a product of the mitochondria of the cell. The pumps operate continually, moving three sodium ions out for every two potassium ions moved in. Active transport is required to readjust the balance of ions across the membrane so that there is a gradient between the outside and inside of a neuron. Ions move passively across a membrane as a result of a gradient, but when that gradient is eliminated, active transport is responsible for reestablishing it. We now have the pieces to fire a neuron.

Figure 12-1 shows a neuron at rest. The minus signs inside the neuron indicate a negative charge, arising from the relatively smaller number of positive ions within the intracellular space (the space within individual cells) than outside in the **interstitial space** (the space between cells). At rest, there is a potential difference of 270 mV, a gradient that will promote ion movement if a channel opens to permit that movement. This charge is referred to as the **resting membrane potential** (RMP). At rest, there are 30 times as many K⁺ ions inside as outside, and 10 times as many Na ions outside as inside. K is continually leaking out of the cell and is continually being pumped back in by the sodium-potassium pumps. If the membrane were to permit free ion flow, the chemical gradient would drive Na⁺ into the cell and K⁺ out of the cell. The smaller number of charged particles within the cell would drive the potential difference to -70 mV.

An **action potential (AP)** is a change in electrical potential that occurs when the cell membrane is stimulated adequately to permit ion exchange between intra- and extracellular spaces. When a critical threshold of stimulation is reached, the Na⁺ ion gates open up, causing the large number of ions to flood the intracellular space and thus raising the intracellular potential to +50 mV over the course of about 1 ms (this is a net change of about 120 mV). This equalization of the ion gradient is called **depolarization**. For about 0.5 ms, no amount of stimulation of that region of the membrane will cause it to depolarize again.

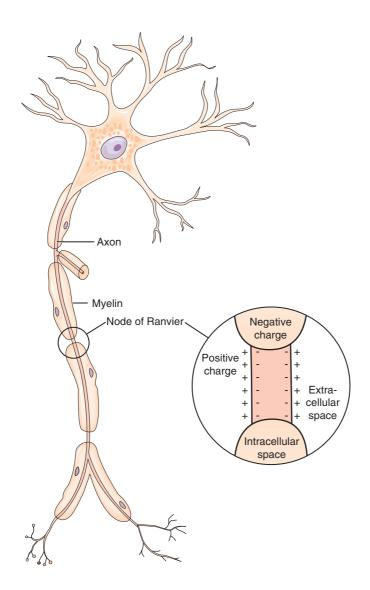

Figure 12-1. A quiescent neuron, showing equilibrium of membrane potential.

This phase of depolarization is termed the **absolute refractory period**. The absolute refractory period is the time during which the cell membrane cannot be stimulated to depolarize. During the absolute refractory period, the K^+ channels open up and K^+ ions flow out of the intracellular space. The sodium gates will spontaneously close and become inactivated (**sodium inactivation**), and the sodium-potassium pump removes most of the Na $^+$ ions while increasing the intracellular concentration of K^+ ions. Potassium channels are slower than sodium channels, and the outflow of K^+ ions actually promotes restoration of the RMP, because it increases the relative positivity of the extracellular fluid and, thus, the negativity of the intracellular fluid.

There is a period after the absolute refractory period during which the membrane may be stimulated, but stimulation will have to be much greater than that required to depolarize it initially. The **relative refractory period** is a period during which the membrane may be stimulated to excitation again, but only with greater than typical stimulation. This period follows the absolute refractory period. The relative refractory period lasts from 5 to 10 ms.

For APs to be generated, the membrane channels must break down. Portions of the cell membrane may be depolarized, but other parts of the membrane will not be depolarized until a critical threshold has been reached. The **critical limit** at which the membrane channels break down is approximately -50 mV. That is, portions of cell membrane may be depolarized, but an AP is not generated until ion movement is sufficient to elevate the membrane potential from −70 to −50 mV. If the membrane receives sufficient stimulation to cause the potential difference to drop to -50 mV, an AP will be generated, causing a cascade of ion movement and total depolarization of the neuron. If stimulation does not result in sufficient ion transfer to reach this level, an AP will not be triggered and the RMP will be restored by the ongoing action of the ion pump. This is an important modulating function of neurons, as we will see: It keeps neurons from firing until there is an adequate stimulus.

This whole cycle from RMP to AP and back to RMP takes about 1 ms in most neurons, and this is a defining time period. This means that a neuron may respond every 1/1000 of a second, or 1000 times per second. Even if it is stimulated 2000 times per second, it will not be able to respond more often.

Propagation. An AP would do no good at all if it did not propagate, because no information would be passed to the next neuron or to a muscle fiber. **Propagation** refers to the spreading effect of wave action, much as the ripple generated by throwing a rock in a pond spreads out from the stone's point of contact with the water. The AP is propagated in a wave of depolarization. When the membrane undergoing the local polarization reaches the critical limit, ions flow rapidly across the membrane, as we discussed. Because the adjacent membrane contains voltage-sensitive protein channels, the current flow stimulates those regions to depolarize as well. In this manner the depolarization spreads along the membrane, ultimately reaching the terminal of the axon. This regeneration of the AP along the entire length of the axon will produce precisely the same voltage difference.

The neuron responds in an **all-or-nothing manner**. That is, it either depolarizes or it does not. If it fails to depolarize, no AP is generated and no information is conveyed. If the critical threshold for depolarization is reached, an AP will be produced and information will be transmitted. The neuron acts like a light switch in this sense, and the only variation in information is caused by the frequency with which the neuron is "turned on," referred to as spike rate or rate of discharge.

Propagation of the AP is facilitated by axon diameter and the presence of myelin. Fibers with larger diameters propagate at a much higher rate than those with smaller diameters, and myelin further

speeds up propagation. Figure 12-2 shows that myelin is laid down on the axon in "donuts" with nodes of exposed membrane between them, called the nodes of Ranvier. Voltage-sensitive channels are found within the membrane of the **nodes of Ranvier** but generally are absent in the myelinated regions. The myelin insulates the fiber so that even if there were channels they would serve no function, because ions cannot pass through them. The nodes of Ranvier are precisely spaced, based upon the diameter of the axon, to promote maximum conduction time.

Thus, the membrane becomes depolarized at one node, and the effect of that depolarization is felt at the next node where the membrane depolarizes as well. The propagating action potential is "passed" from node to node, and this jumping is referred to as **saltatory conduction**. Clearly, in long fibers, many precious milliseconds can be saved by skipping from node to node.

The node of Ranvier is described in Chapter 11.

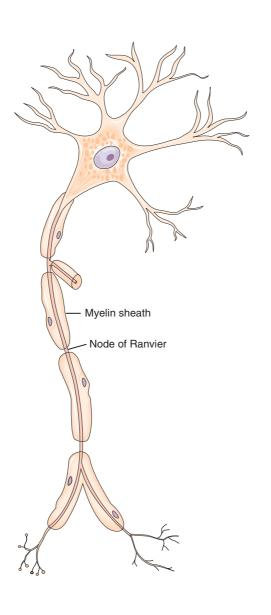

Figure 12-2. Myelin sheath and nodes of Ranvier.

Source: Delmar/Cengage Learning

When the impulse reaches the terminal point on an axon, a highly specialized process begins. The synaptic vesicles within the terminal end boutons release a neurotransmitter substance that will permit communication between two neurons. A neurotransmitter is a substance that causes either the excitation or inhibition of another neuron or the excitation of a muscle fiber. When the AP reaches the terminal point, the vesicles are stimulated to migrate to the membrane wall, where they will dump their neurotransmitter through the membrane into the synaptic cleft (see Figure 12-3 and Table 12-2).

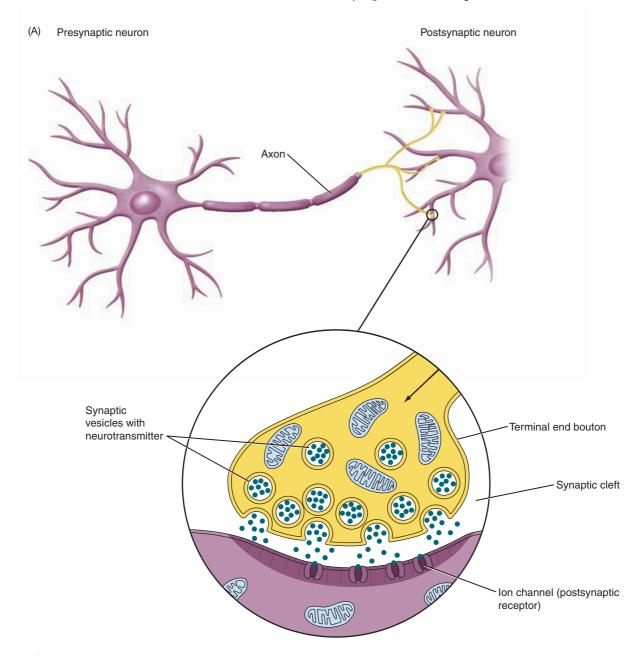

Figure 12-3. (A) Expanded view of synapse between two neurons. (continues)

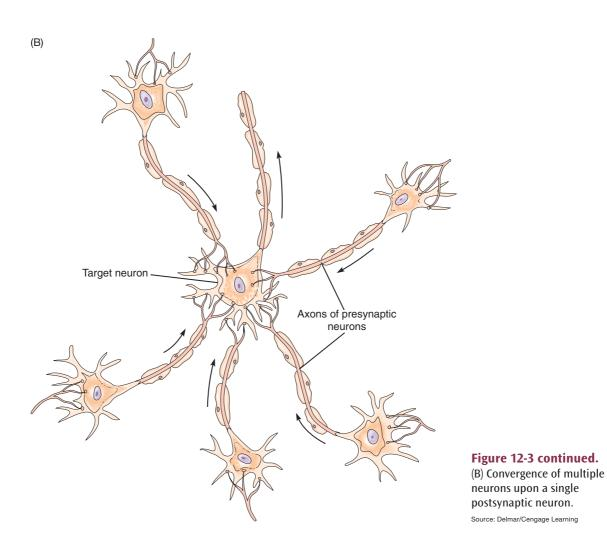

NEUROTRANSMITTER	SITE	SPECIFIC REGION (FUNCTION)
Acetylcholine	PNS	Myoneural junction (excitatory)
	CNS	Forebrain, brainstem (modulatory), basal ganglia (inhibitory)
Dopamine	CNS	Limbic system (modulatory), basal ganglia (excitatory)
Norepinephrine	CNS	Brainstem reticular formation (regulatory)
Serotonin	CNS	Brainstem, limbic system (regulatory)
Gamma-aminobutyric acid (GABA)	CNS	Basal ganglia, other CNS structures (inhibitory)
Endorphins	CNS	Throughout CNS (pain regulation)

See Bhatnagar, 2007 and Cotman & McGaugh, 1980, for further discussion.

The neurotransmitter travels across the cleft very quickly (100 microseconds [µs]) and is emptied into the cleft to activate receptor proteins on the **postsynaptic neuron**. The presence of neurotransmitters in the cleft triggers ion channels to open. Neurotransmitters fit into specific ion channels, and if a given neurotransmitter does not match a receptor channel protein, the postsynaptic neuron will not fire. That is, the neurotransmitter is a "key" and the receptor is a "lock:" If the key does not fit, the gate will not open.

The neurotransmitter may have either an excitatory or an inhibitory effect on the neuron. Excitatory effects increase the probability that a neuron will depolarize, whereas **inhibition** decreases that probability. An excitatory stimulation generates an **excitatory** postsynaptic potential (EPSP), whereas inhibitory stimulus produces an **inhibitory postsynaptic potential (IPSP)**. Excitation causes depolarization, whereas inhibition causes hyperpolarization, greatly elevating the threshold of firing. Generally, inhibitory synapses are found on the soma. Synapses on the dendrites are usually excitatory. Synapses on the axon tend to reduce the amount of neurotransmitter substance released into the synaptic cleft, thereby modulating neurotransmitter flow.

The EPSP actually begins as a micropotential or miniature **postsynaptic potential (MPSP)**, depolarizing the membrane by only about 3 mV. If there is a sufficient number of MPSP depolarizations, the sum of their depolarization will reach the critical threshold and an AP will be generated, as before. You may think of this as voting by neurons. Hundreds or even thousands of neurons form synapses on a given neuron, and that means that the output of that single neuron reflects the "conventional wisdom" of all those neurons. If sufficient numbers of those synapses are activated, the majority wins in an election that you cannot see: Each neuron casts its "votes" in favor of (or against) activation, in the form of activation of a small portion of the receptive membrane. If there are sufficient numbers of depolarizations, there will be an AP. This is called spatial summation. **Spatial summation** refers to the phenomenon of many near-simultaneous synaptic activations, representing many points of contact arrayed over the surface of the neuron. Likewise, there can be **temporal summation**, in which a smaller number of regions depolarize virtually simultaneously. To stretch our voting analogy to fit temporal summation, votes would have to be cast at approximately the same time to be counted (late-arriving mail-in ballots would not help make the decision).

Single neurons may take input from thousands of other neurons to produce a single response, a process called **convergence**. In this configuration, a volume of information is distilled into a single response. In contrast, **divergence** occurs when the axon of one neuron makes synapse with many thousands of other neurons. Its single piece of information is transmitted to a vast array of other neurons.

The neurotransmitter substance released into the synaptic cleft does not go to waste. As soon as it is released, enzymes specific to it break it down for its resynthesis within the neuron.

Myasthenia Gravis

Myasthenia gravis is a neuromuscular disease; its primary effect is on the neuromuscular junction. It appears that an affected individual's autoimmune system develops an immune response to the neurotransmitter receptor of the neuromuscular junction, building antibodies that block the receptor. Blocked receptors are unable to respond to neurotransmitter substances, so that, as the disease progresses, greater numbers of receptors become blocked and increasingly fewer ion channels can be utilized to activate a muscle. The result is a progressive loss of strength in the muscle that is activated by the myoneural junction.

An individual with myasthenia gravis will complain of extreme fatigue as the day progresses: He or she may feel reasonably well in the morning but become exhausted by noon. Speech-language pathologists are quite often the first to suspect myasthenia gravis because they notice when speech has become more difficult and when people are having difficulty understanding what they say. Reduced velar function is often an early sign, producing hypernasal speech with reduced intelligibility.



- Communication between neurons of the nervous system occurs at the **synapse**.
- Neurotransmitters passing through the synaptic cleft will either **excite** or **inhibit** the postsynaptic neuron.
- If a neuron is excited sufficiently, an action potential will be generated.
- Stimulation of a neuron membrane to **depolarize** the neuron causes exchange of ions between the extracellular and intracellular spaces, and the ion movement results in a large and predictable change in voltage across the membrane.
- The **resting membrane potential** is the electrical potential measurable prior to excitation.
- The **absolute refractory period** after excitation is an interval during which the neuron cannot be excited to fire, whereas it may fire during the **relative refractory period**, given adequate stimulation.
- Because an **action potential** always results in the same neural response, the neuron is capable of representing differences in input only through its rate of response.
- Myelinated fibers conduct the wave of depolarization more rapidly than demyelinated fibers, primarily because of **saltatory** conduction.

Muscle Function

A similar process occurs at the **neuromuscular junction**, the point where a nerve and muscle communicate. In this case, the product of the communication will be a muscle twitch rather than an AP. The basic unit of skeletal muscle control is the **motor unit**, consisting of the motor neuron, its axon, and the muscle fibers it innervates.

Figure 12-4 shows a neuromuscular junction, which looks very much like a synapse. In this case, however, there is a **terminal endplate** on the axon, with a synaptic cleft as before. The neurotransmitter **acetylcholine** is released into the active zone, and a **miniature end plate potential (MEPP)** will be generated. If there are sufficient numbers of MEPPs, a muscle action potential will be generated. This is directly analogous to that of a synapse, in that it takes many activated regions to excite a muscle fiber. In addition, we will see that we have to activate many muscle fibers to actually move a muscle and do work.

You know that movement requires muscular effort, and that muscles can only contract, shortening the distance between two points. This is a good opportunity to examine that function at a microscopic level.

If you were to look at a cotton rope, you would see that the rope is actually made up of smaller ropes, wrapped in a spiral. If you were to look closer, you could see that those smaller spiral ropes are made up of individual strings, and your microscope would show you that those strings were made of cotton fibers that had been spun into thread. There are successively smaller elements from which the rope is made, and they all have a similar orientation and structure. The same is true for the muscle.

As you can see from Figure 12-5, the skeletal (striated) muscle is a long ropelike structure made up of strands of muscle fiber, each running the length of the muscle and having many nuclei. Each muscle

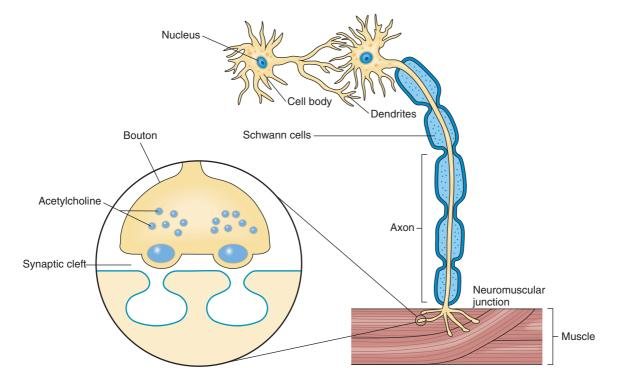

Figure 12-4. Neuromuscular junction between neuron and muscle fiber.

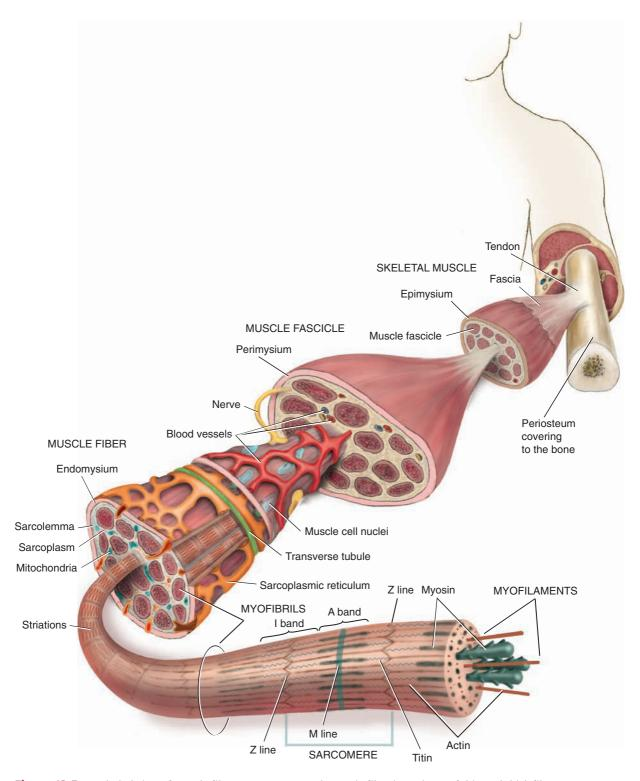

Figure 12-5. Exploded view of muscle fiber components. Each muscle fiber is made up of thin and thick filaments. Source: Delmar/Cengage Learning

fiber is made up of long **myofibrils**, and myofibrils are composed of either thin or thick myofilaments.

Thin myofilaments are composed of a pair of actin protein strands coiled around each other to form a spiral or helix. Double strands of **tropomyosin** that are laced with molecules of **troponin** wrap around this helix. Thick filaments are composed of myosin molecules arranged in a staggered formation. These two components (actin and myosin) are key players in movement: The actin and myosin filaments slide past each other during muscle contraction, with **bridging arms** reaching from the myosin to the actin. The tropomyosin and troponin facilitate the bridging arms, as you shall see.

When the myofilaments group together to form muscle myofibrils, a characteristic striated appearance is seen. This is the product of alternating dark and light myofilaments. Each of these combined units is known as a **sarcomere**. The sarcomere is the building block of striated muscle. An area known as the **Z line** marks the margin of the sarcomere, and the thin filaments are bound at this point. The thick filaments are centered within the sarcomere, much like overlapping bricks in a wall. The **A band** is the region of overlap between thin and thick fibers at rest, and the **H** zone in the center of the sarcomere is a region with only thick filaments. The two myofilaments slide across each other as the muscle shortens, bringing the centers of the thin and thick filaments closer together. Here is how that happens.

When the muscle is at rest, the regulatory proteins of tropomyosin on the thin filaments block the binding sites, prohibiting the formation of cross-bridges. The regulatory proteins are guards that prohibit the myosin and actin from interacting. For a cross-bridge to form, the tropomyosin must be moved out of the way to free up the binding sites, and that function is performed by calcium. When calcium is present in the environment, it changes the configuration of the proteins, revealing the binding site on the thin filaments and facilitating the development of cross-bridges. Calcium has the "password" that causes the tropomyosin "guards" to move away from the binding sites and to permit cross-bridges to form. What causes the calcium to enter the environment, though?

Calcium is found within the **sarcoplasmic reticulum** of the muscle cytoplasm. (Sarcoplasmic reticulum is a form of the cellular endoplasmic reticulum.) An AP generated at the neuromuscular junction is conveyed deep into the muscle cell by a series of transverse tubules that are in contact with the sarcoplasmic reticulum. The AP depolarizes the membrane of the sarcoplasmic reticulum, permitting calcium ions to be released. Tropomyosin and troponin are critical to the formation of bridges that causes the muscle fibril to shorten in length. When the tropomyosin and tropinin are activated by calcium they change shape, which reveals the binding site for myosin. This, in turn, allows myosin to form a bridge with the thin filaments. Adenosine triphosphate (ATP) provides the energy to the bridging arm (that is the same energy that you run out of when you become fatigued from overwork), which reaches across to a binding site on the thin filaments, pulls, and releases even as other arms are pulling and releasing. When the AP terminates, calcium is taken back up into the sarcoplasmic reticulum, the binding site is once again hidden, and contraction ceases. That is, an AP at the neuromuscular junction causes the release of calcium into the environment of actin and myosin. Calcium causes the binding sites to be revealed so that cross-bridges can be formed between the two molecules—at that point, muscle contraction begins.

It seems like a lot of work to contract a muscle, and it is. Work requires energy, and ATP supplies it. The actual contraction is much like pulling yourself up a mountainside using a rope. You grab the rope (cross-bridge) and pull, hand-over-hand, drawing yourself upward. Your arms are like the myosin arms, the rope is like the thin filament of actin, and you are the thick filament. This is the **sliding filament model** of muscle contraction.

In this process, the center of the sarcomere (the H zone) will disappear as the sarcomere shortens. There are about 350 heads on each thick filament that can bridge across to the thin filaments, and each bridge can perform its "hand-over-hand" act five times per second. If you remember that it takes many myofilaments to make up one muscle fiber, and that a muscle bundle is made up of many muscle fibers, you will begin to realize the magnitude of activity involved in moving your little finger!

Muscle Control

This still does not tell us how a muscle does its job. When the AP is generated and the sarcoplasmic reticulum releases calcium, there is an all-or-none response, and the muscle twitches. From your study, you already know that muscles come in all sizes, from the massive to the minute. In addition, muscles must perform vastly different functions, ranging from gross, slow movement to quick, precise action. How do we manage this?

The answer lies largely in the allocation of resources. For fine movement, only a limited number of muscle fibers need be recruited, because you are not trying to move as much mass. In contrast, heavy lifting requires the recruitment of many muscle fibers. This makes sense if you consider the effort involved in moving objects. It takes only one person to move a chair, but it might take four or five individuals to lift a piano.

Neuromotor innervation accounts for much of the allocation of resources: Each muscle fiber is innervated by one motor neuron, but each motor neuron may innervate a large number of muscle fibers. The more motor neurons that are activated, the greater the number of fibers that will contract. The use of many motor nerves to activate a muscle is called **multiple motor unit summation**.

Another mechanism of control comes from a functional difference between how various muscles act. There are two basic types of muscle fibers: slow twitch fibers and fast twitch fibers. As their name implies, slow twitch fibers take a longer time to move, whereas fast twitch fibers are capable of much more rapid movement. Slow twitch muscle fibers remain contracted five times longer than do fast twitch fibers, perhaps because calcium remains in the cytoplasm for longer periods. Slow twitch fibers are typically found in muscles that must contract for long periods of time, such as those used to support your body against gravity. Fast twitch muscles, in contrast, are used to meet rapid contraction requirements. Now remember our discussion of the tongue anatomy and physiology: Recall that the tongue tip moves much more rapidly than the massive dorsum, but it is not *only* the mass of the musculature that determines the speed of response. The rapidly moving tongue tip is supplied with fast twitch fibers, but the slowmoving deep tongue muscles have *slow twitch fibers*.

There is another significant difference between slow and fast twitch fibers. One neuron may innervate thousands of slow twitch fibers, but neurons serving fast twitch fibers may innervate only 10 or 20 muscle fibers. With this difference in innervation ratio you can get extremely fine control: If you need to tense the vocal folds quickly for pitch change, you want to be able to control precisely the fraction of a millimeter required to keep your voice from going sharp while singing. This control comes from being able to activate progressively more motor units in fine steps. In contrast, maintaining an erect posture requires less precision and more stamina.

To summarize:

- Activation of a muscle fiber causes the release of calcium into the environment of **thick myofilaments**, revealing the binding sites on the **thin filaments** that permit **cross-bridging** from the thick filaments.
- The action of the bridging causes the myofilaments to slide past each other, thereby shortening the muscle.
- **Slow twitch** muscle fibers remain contracted longer than fast twitch fibers, with the former being involved in the maintenance of posture and the latter in fine and rapid motor functions.

Muscle Spindle Function

We touched upon the activities of the muscle spindle in Chapter 11, but let us discuss its function more thoroughly. If you examine Figure 12-6, you will see the major players in posture and motor control in general. It is sobering to realize that the lowest level of motor response (the stretch reflex) is intimately related to the highest levels of motor response requiring extraordinary skill and dexterity, such as the fine motor control of the fingers. Discussion of the muscle spindle will provide the background necessary to talk about higher-level motor control.

The role of the muscle spindle is to provide feedback to the neuromotor system about muscle length and thus information about motion and position. Before we explain that function, let us examine the structure of this important sensory element.

There are two basic types of striated muscle fibers with which we must be concerned. Extrafusal muscle fibers make up the bulk of the muscles discussed over the past several chapters. Deep within the structure of the muscle is another set of muscle fibers, referred to

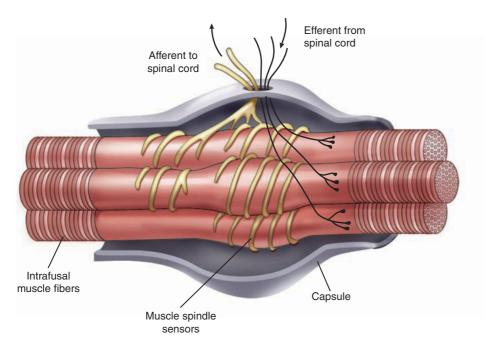

Figure 12-6. Schematic representation of a muscle spindle.

Source: Delmar/Cengage Learning

as **intrafusal muscle** fibers. These fibers have a parallel course to the extrafusal fibers and would not really be obvious on gross examination of a muscle. Close examination would reveal short intrafusal fibers that attach to the muscle and are capable of sensing changes in the length of the muscle. At or near the **equatorial region** of the intrafusal muscle fiber are the stretch sensors themselves, with the combination of muscle and sensor known as the **muscle spindle**, so named because of its spindle shape.

The intrafusal fibers may be classified as being either **thin** or thick. Thick muscle fibers are typically outfitted with a capsule that contains nuclear bag fibers, and thin muscle fibers house nuclear chain fibers. Nuclear bag fibers are groups of stretch receptors collected in a cluster at the equatorial region of the intrafusal muscle fiber. Nuclear **chain fibers**, in contrast, are a row of stretch sensors in the equatorial region. These two configurations serve different functions, as we shall see. The placement of the capsules in the equatorial region is important, because that portion of these fibers is noncontractile.

The muscle spindle has both afferent and efferent innervations. The afferent component conveys the sensation of muscle length change to the central nervous system (CNS), while the efferent system conveys nerve impulses that cause the intrafusal fibers to contract. The innervation pattern is important. Nuclear bag fibers send information to the CNS by means of **Group Ia primary** afferent fibers, which wrap around the capsule in a spiral formation. Group Ia fibers are large, and when a muscle is stretched, the nuclear bag changes shape. That distortion causes the nerve to fire, sending information to the spinal cord. Bags surrounding nuclear chain fibers may have either primary Ia The term nuclear bag fiber refers to the portion of the muscle spindle that is formed by a cluster of stretch sensors situated on the equatorial region of the muscle fiber.

or Group II secondary afferent fibers. These are smaller fibers conveying a functionally different response, although they also respond to stretching of the muscle.

Extrafusal (general skeletal muscle) and intrafusal (muscle spindle) muscle fibers have distinctly different innervation. The extrafusal muscle is innervated by **alpha** motor fibers, which are larger in diameter than the gamma (or fusimotor) efferent fibers of the intrafusal muscle.

As you can see, there is a great deal of physical differentiation going on with this sensorimotor system. There are two types of sensors, two types of afferent fibers delivering information to the CNS, and a specialized efferent system (gamma efferents) that can cause the intrafusal muscle to contract.

The muscle spindle responds to both phasic and tonic muscle lengthening. **Phasic lengthening** refers to the process of *change* in a muscle length. This information is transduced by the nuclear bag fibers and conveyed via Group Ia afferents to the CNS. **Tonic lengthening** refers to activity of maintaining a muscle in a lengthened condition, and this information is conveyed via the nuclear chain fibers by means of either type of afferent. It turns out that both pieces of information are essential for motor control.

Figure 12-7 will help you discuss how this system helps you control your muscles. A useful way to describe how the spindle works is to think of posture control. If you were to pay close attention to your body as you stand in line at the post office, you would notice that you sway ever so slightly. That slight movement you feel is a trigger for the intrafusal system.

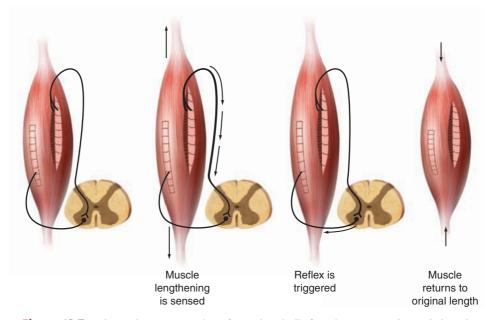

Figure 12-7. Schematic representation of muscle spindle function to control muscle length.

Source: Delmar/Cengage Learning

When you lean a little, some of your leg muscles stretch. When they do so, the spindle sends notice to the motor neuron within the spinal column that the muscle has changed position. The motor neuron with which it synapses immediately activates the extrafusal muscle mass, causing it to contract, thereby counteracting that "accidental" stretching that occurred in response to gravity. Notice that you passively stretched the muscle spindle fibers and then the muscles of your leg with which those spindles are associated contracted to return the muscle to its original length.

One more thing to note in Figure 12-7 is that this afferent synapses with another neuron. In the figure, the spindle within the flexor is sending its information centrally. The afferent makes an **inhibitory** synapse with extensors associated with the same joint, so that you are not only actively contracting flexors but also actively inhibiting the contraction of extensors.

There are hosts of reflexive responses, mediated by the spinal cord and brainstem, and even through cortical response. While it is clearly beyond the scope of this review to discuss those, you may wish to examine Table 12-3 for a sampling of some of those reflexes.

Lesions and the Gamma Efferent System

To appreciate the effects of lesions to the extrapyramidal system, it might help to do a quick exercise. Do this: Reach across the desktop to pick up a pencil. As you do this, pay attention to what your muscles are doing. Even as you reach for the pencil, your elbow rotates to accommodate the needs of your arm and hand to make contact with the object. As you get close to the target, your fingers start to close and the rate of movement of your arm slows down. For all of this to happen, your brain must know how fast your muscles are changing length, as well as where the target is located in space relative to your hand and body. Contraction of extensors obviously is important, but your brain must also contract flexors to help control extensor contraction, lest the movement be ballistic.

Damage to the cerebellum will reduce activation of the fusimotor system. Because this system maintains muscle tone through mild, constant muscle contraction, muscles in a patient with lesions to the cerebellum will lose tone and become flaccid. In contrast, loss of the moderating control by the cerebrum through lesions will cause hypertonia in antigravity musculature and extensors, because the stretch reflexes are unrestrained. In this condition, the alpha system is either disabled or not well coordinated with the gamma system due to the lesion, and spasticity results.

Lesions or conditions of the basal ganglia will have various effects, one among them being the rigidity of Parkinson's disease. In this condition, intrafusal systems for both extensors and flexors are unrestrained, resulting in the simultaneous contraction of antagonists and rigidity. Other basal ganglia lesions will result in general hypertonicity.



Table 12-3. A sample of reflexes mediated by the spinal cord and the brainstem. Note that several variations have been eliminated for brevity, as have specific stimulus conditions.

SPINAL REFLEXES	
Palmar grasp refle	x Placing object on ventral surface of fingers causes fingers to flex (up to 3 to 4 months).
Sucking reflex	Stroking lips laterally causes sucking action (ends at 6 months to 1 year).
Knee-jerk tendon	Rapid stretching of patellar tendon by tapping on knee at tendon causes extension of leg (present after 6 months).
Flexor withdrawal	In supine position, head in mid position; leg flexes when sole of foot is stimulated (ends at 2 months).
Extensor thrust	In supine position with head in mid position, one leg extended and one leg flexed; leg remains flexed when sole is stimulated (ends at 2 months).
Crossed extension	In supine position with head in mid position, one leg extended and one leg flexed; when extended leg is flexed, the opposite leg will extend (before 2 months) or remain flexed (after 2 months).
Crossed extension	In supine position with head in mid position and legs extended; stimulation of medial leg surface causes adduction (ends at 2 months).
BRAINSTEM REFLE	EXES
Asymmetrical tonic neck reflex (ATNR)	In supine position with arms and legs extended and head in mid position; if head is turned, arm on face side extends, arm on opposite side flexes (ends 4–6 months).
Symmetrical tonic neck reflex	In quadrupeds, on tester's knee; ventroflex (toward belly), no change in arm/leg tone (before 6 months) or arms flex or increase tone and legs extend or increase tone (after 6 months).
Tonic labyrinthine supine reflex	In supine position with arms and legs extended; passive flexing of arms and legs does not increase tone (before 6 months) or does increase tone (after 6 months).
Tonic labyrinthine prone reflex	In prone position with head in mid position; no increase in flexor tone (before 4 months) or cannot dorsiflex head, retract shoulders, or extend arms and legs (after 4 months).
Associated	In supine position, have individual squeeze object; increases tone in opposite arm and hand (before 6 months) or produces no change in opposite-side tone (after 6 months).
Positive supporting reactions	
Neck righting refle	
Body righting; acting on the body	rotates as a whole (before 6 months), or head turns, then shoulders, and finally pelvis (after 6 months).
	(continues)

Labyrinthine	Blindfolded and suspended in prone; head does not rise	
righting; acting	(before 2 months) or rises with face vertical and mouth	ALL TENEDROPHICS
on the head	horizontal (after 1 month).	
Optical righting	Held in space in prone, head does not rise (before	- Carried to the said
	2 months) or rises to face vertical and mouth horizontal (after 2 months).	TALLANT
Moro reflex	In semireclined position, drop head backward; arms	
	extend, arms rotate, fingers extend and abduct (under 4 months).	初出版新
Landau reflex	Held in space supported at thorax in prone; raise head and spine, and legs extend and remain in flexed position (from	CARLANTA NET
	6 months).	了42位。例如为图12层。
Positive extensor	In prone position with arms extended overhead, suspended	第在12件图书第三
thrust (parachute	in space by pelvis; move suddenly downward; arms	
reaction)	extend, fingers abduct and extend to protect head (after 6 months).	2011年
Rooting reflex	Stroke the side of the mouth at the corner of the lips	
and sucking reflex	laterally; the infant will orient toward the fingers with a sucking motion of the lips (before 6 months).	A PURINCIPAL OF THE PROPERTY O
Jaw reflex	Pull down on the mandible briskly, or draw down on the masseter with deep pressure and the mandible will snap to close (before 6 months).	

For a thorough review of reflexes, elicitation procedures, and normal and pathological responses, see Bly (1994) and Fiorentino (1973).

What if you move your legs purposefully? How do the muscle spindles oppose *that* movement? When a new posture is reached, the intrafusal muscle contracts to adjust the tension on the spindle, accommodating the new posture. Likewise, the muscle spindle afferent information is delivered to the cerebral cortex and cerebellum. When voluntary movement is initiated, both alpha and gamma systems are activated. There is speculation that the gamma system receives information from the cortex concerning the desired or *target* muscle length, and thus the gamma system provides feedback to the cortex when this length has been achieved. Thus, the gamma system may be a regulatory mechanism for voluntary movement: Damage to this system has devastating effects.

Golgi Tendon Organs

Another type of sensor, which is less well understood, is the Golgi tendon organ (GTO), a sensor located at the tendon and sensitive to the degree of tension on the muscle. If the muscle is passively stretched, it takes a great deal to excite a GTO. However, if a muscle is contracted, the GTO is quite sensitive to the tension placed on it.

The GTO probably works in close conjunction with the muscle spindle. The muscle spindle is active any time a muscle is lengthened,

while the GTO is sensitive to the tension placed on the muscle. If a muscle is tensed the isometrically, the lengthening will be minimal but the GTO will react to the tension placed on it by contraction. Likewise, if a muscle is passively stretched, the muscle spindle will respond but the tendon organ will not.

Other Sensation and Sensors

There are a host of other receptors, as we discussed in Chapters 8 and 11. Sensory receptors are nerve endings that have become specialized to **transduce** (change) energy from one form to another.

When one of these sensors is stimulated, it sends information concerning that stimulation to the CNS for processing. You will not be aware of stimulation unless a threshold of stimulation is reached. This **threshold** varies from sensor to sensor, and even from individual to individual. A stimulus capable of eliciting a response from a given receptor is termed the **adequate stimulus**. The receptor converts the excitatory energy (e.g., tactile pressure) into electrochemical energy by the creation of a receptor potential that stimulates a dendrite. The magnitude of the potential is related to that of the stimulus and will typically be constant until the stimulus is removed.

Sensors vary in morphology and function, but fall into the general classes of encapsulated and nonencapsulated. Encapsulated sensors tend to be pressure sensitive, transducing pressure applied to the skin into electrochemical energy sensed by the nervous system. Some sensors are **rapidly adapting**, in that they respond only to change in stimulation. These sensors are particularly well suited for transduction of vibration, whereas **slowly adapting** sensors respond better to longduration stimulation. Pain, temperature, and some mechanoreceptors are simply unshielded nerve endings that respond when stimulated by one or several different stimuli. The sensation of joint position in space apparently is the product of many of these encapsulated and nonencapsulated sensors.

To summarize:

- Muscle spindles provide feedback to the neuromotor system about muscle length, tension, motion, and position.
- Muscle spindles running parallel to the intrafusal muscle fibers sense lengthening of muscle, whereas Golgi tendon organs sense muscle tension.
- Nuclear bag fibers convey information concerning acceleration, whereas the **nuclear chain fibers** are responsive to sustained lengthening.
- When a muscle is passively stretched, a **segmental reflex** is triggered; this in turn activates the extrafusal muscles paralleling the muscle spindles, thereby shortening the muscle.
- Golgi tendon organs apparently respond to the tension of musculature during active contraction.

- There are many other receptor types, but the common thread is that they all transduce internal or external environment information into electrochemical impulses.
- When a sensor is stimulated beyond its threshold for response, it sends information concerning that stimulation to the CNS for processing.

HIGHER FUNCTIONING

We have been discussing responses that occur at the lowest levels of the nervous system and often do not even reach consciousness. Although it is essential for your brain to know what your tongue muscles are doing, it is obvious that there is more to speech than the movement of muscles.

A lively debate concerning localization of function within the brain has been going on for well over 100 years. Localizationists, on the one hand, (or "materialists" as they were called in the 1860s) held that, given sufficiently sensitive tools, specific functions could be localized to specific brain regions. The opposing view, held by "spiritualists," was that it was degrading to think that the human body (much less the brain) could be so mechanically dissected, and that functions such as language or mathematics could not be isolated to a single brain region. Perhaps the first localizationist was Joseph Gall, who also proposed that a properly knowledgeable individual could identify specific cognitive traits of an individual by reading the bumps on that person's head (phrenology) (Kandel, Schwartz, & Jessell, 2000).

While phrenology did not retain many followers, one admirer of Gall, Paul Broca, was the first to identify the region for expressive language within the dominant hemisphere of the brain (Kandel, Schwartz, & Jessel, 2000; Schuell, Jenkins, & Jiménez-Pabon, 1964). Others provided counterevidence, including patients whose acquired language deficit clearly arose from another region distal from the area identified by Broca. Such notables as Sigmund Freud refuted the notion of localization of function, saying that although some specific locations for basic processes might be found, that still did not explain complex cognitive function (Schuell, Jenkins, & Jiménez-Pabon, 1964).

Carl Wernicke entered the battle, clearly identifying a language center within the temporal lobe, distinct from that identified by Broca. Indeed, as the twentieth century dawned, localization of function was demonstrated through ablation studies of the occipital and temporal lobes of dogs, which eliminated visual and auditory recognition, respectively. Researchers found that they could stimulate specific locales of a dog's cerebrum and cause single, replicable movements of the limbs (Schuell, Jenkins, & Jimenez-Pabon, 1964).

Although such notable researchers as Karl Lashley countered the growing body of evidence, research that examined brain-damaged soldiers during the First and Second World wars revealed a great deal of "regional" consistency of symptoms, and these findings led us into the study and treatment of acquired language disorders (Kandel, Schwartz, & Jessell, 2000).

Parallel work by microbiologists such as Nobel laureates David Hubel and Torsten Wiesel, dealing with monkeys (Hubel, 1979), and Colin Blakemore and Grahame Cooper (1970), studying cats, revealed a degree of specificity in the nervous system that must have surpassed even Broca's dreams. Researchers have found neurons within the nervous system that respond to exactly one form of stimulation (e.g., vertical lines presented to the visual system) and no other stimulation. These findings revealed extremes of localization of function.



Synaptic Pruning

A normal and natural process, called synaptic pruning, involves elimination of synapses that are no longer needed. This pruning, which results in a massive loss of synapses, axons, and neurons, occurs at three significant points in a person's life: prenatally, during childhood, and at puberty. All of these prunings occur as a direct result of experience. You may have heard the statement "use it or lose it." This is the starkest manifestation of it, because literally if you do not use a synapse, you will lose it. This is not bad, mind you, because if you never pruned back on connections in your brain, your thought processes would be overwhelmed by the noise of those residual connections. As it is, the process of learning (experiencing stimuli) causes synapses to increase in strength, and the process of deprivation (not experiencing stimuli) causes synapses to die off. This is an elegant process that supports memory and learning, and keeps our brain from becoming overwhelmed.

Neuroscience has long held that the blood-brain barrier, arising from the protective function of astrocytes, kept the immune system from operating within the brain. Research by Chun and Schatz (1999) has shown that not only are there identity markers for neural tissues (major histocompatibility complex [MHC] markers) within the brain, but it now appears that these MHC markers team up with a molecule (C1q) secreted by neurons to prune synapses that are not needed. Astrocytes secrete thrombospondin to support development of synapses. The C1q marks the synapses as "junk," and macrophages collect and dispose of them.

This synaptic pruning poses some interesting and intriguing questions about neurogenic disorders. It is possible that aberrant C1q function is at the root of demyelinating diseases such as amyotrophic lateral sclerosis or multiple sclerosis. Indeed, individuals who have early signs of Alzheimer's dementia have already lost over half of their synapses, and the C1g molecule is present in overwhelming numbers. Similarly, it is hypothesized that children with autism may have excessive numbers of synapses, as demonstrated by increased cerebral volume. One research group (Belmonte et al., 2004) posited that maternal infection during prenatal development may trigger an immune dysfunction in the brain of the fetus that may later result in inadequate synaptic pruning. One of the long-held observations about autism is the extraordinary response of the individual to sensory overload, and this would be supported by the pruning hypothesis.

That having been said, there appears no end to the complexity of the nervous system. As an example, the fusiform gyrus is just lateral to the parahippocampal gyrus. It is also known as the fusiform face area and appears to be specialized in recognizing faces of individuals (Tsao, Feirwald, Tootell, & Livingstone, 2006). Indeed, there is mounting evidence that *single neurons* within this area are dedicated to specific faces of people. That is to say, there are neurons that recognize, for instance, your grandmother (indeed, they have been called "grandmother neurons"). They recognize the canonical version of your grandmother, however, and not just a single picture of her. For instance, if you were to see a picture of your grandmother that you had never seen before, the same neuron would fire in response to it. Evidence of this emerged from physiological, single neuron studies of individuals undergoing craniotomy (open skull surgery) for epileptic seizures. In this treatment, individuals are fitted with a grid of electrodes that are placed on the surface of the brain and that record electrical discharge. Patients must be hospitalized as they wait for a seizure to be recorded. Since many epileptic seizures focus upon the temporal lobe, researchers recognized that this population would be ideal for studying the facesensitive neurons. These face-sensitive neurons are the localizationist's dream because they represent the type of specificity that defines that model of neural processing.

We will take a regional approach to review of the function of the cerebral cortex. Although it is clear that regions of the cerebral cortex, such as the motor strip, are highly specialized for specific functions, other regions of the cortex are less well defined. To further confound things is the fact that the developing brain is **plastic**. The brains of infants who receive trauma are more likely to overcome damage to function than those of adults receiving the same trauma. This and other evidence have led to theories of **equipotentiality**, which state that the brain functions as a whole. One could strike a balance with the notion of regional equipotentiality. According to this theory there seems to be a functional unity by regions, but the degree of functional loss to an individual receiving trauma also is related to the total volume of damaged tissue. Our discussion will focus on the functional regions and association pathways of the brain, and on the interconnections among regions.

Lead Exposure

We have known for many years that lead exposure is bad for children. Excessive exposure to lead causes permanent brain damage, resulting in mental retardation, learning disability, attention deficit, and memory problems. Recently, however, researchers have found an even more insidious route for lead effects. Basha et al. (2005) found that when infant monkeys were given milk with low levels of lead, at 23 years of age they developed the plaques associated with Alzheimer's disease. If the monkeys had the genetic markers for Alzheimer's susceptibility they were twice as likely to develop the plaques.

The cortex appears to be organized around regions of **primary** activity for a given area, such as the primary receptive area for somatic sense, primary motor area, primary auditory cortex, and primary region of visual reception (see Figure 12-8). Adjacent to these are **higher-order areas of processing.** That is, there are secondary, tertiary, and even quaternary areas of higher-order processing adjacent to the primary receptive areas for sensation. There are also higher-order areas of processing for motor function, as we shall see. Beyond the higherorder areas of processing are **association areas** in which the highest form of human thought occurs. That is, we receive information from our senses at primary reception areas and we extract the information received and put it together with other information associated with the modality at higher-order areas of processing. This information is passed to association areas for the highest level of cognitive processing.

The **primary reception area for vision (VI)** is located within the calcarine fissure of the occipital lobe (area 17). At that location, precise maps of information received at the retinae are projected. The **secondary visual processing region** is considered to be area 18 of the occipital lobe, with even higher-level processing regions found in

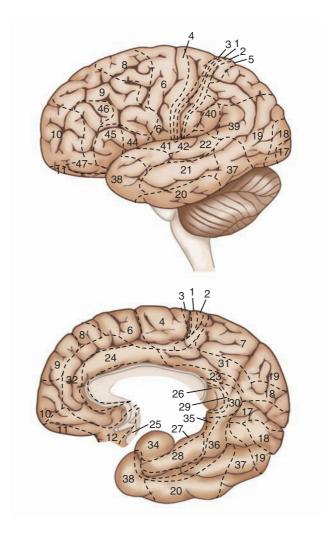

Figure 12-8. Brodmann's area map of lateral and medial cerebrum.

the temporal lobe (areas 20 and 21) and the occipital lobe (area 19 and the region anterior to it). Area 7 of the parietal lobe performs higherlevel processing of visual information. Because higher-level processing sites seem to be concerned with feature extraction, the precise visual field map projected onto the primary cortex is generally not found at those higher-level processing sites.

Somatic sense is received by the parietal lobe, with the primary reception area (SI) being the postcentral gyrus (areas 1, 2, and 3). Again, studies have repeatedly demonstrated that body sense is projected somatotopically along this strip, but this projection is much less apparent at the secondary sites. The opercular portion of the parietal lobe is considered to be the higher-order processing region, as is area 5 of the parietal lobe (Kupferman, 1991).

Auditory information is tonotopically projected at Heschl's gyrus (area 41) of the temporal lobe (AI), whereas the superior temporal gyrus (area 22) performs higher-level processing of the auditory input. There is some retention of the tonotopic nature of the received signal at the higher-level processing region. You may want to refer to our discussion of higher-level auditory processing at the end of Chapter 10 to gain some insight into these processes.

Three regions of the brain play central roles in **motor function**, but to discuss these areas we must clarify the three phases of the voluntary motor act. First, to perform a voluntary motor task, you must identify a target, such as making the tongue tip contact the alveolar ridge. Next, you must develop a plan to achieve the target behavior. Finally, you must execute the plan, a process requiring the movement of muscles with accurate timing, force, and rate.

These three functions appear to be governed by three different regions of the cerebral cortex. First, the identification of a target is a function of the posterior parietal lobe. The posterior parietal lobe (areas 5, 7, 39, and 40) processes information about somatic sensation related to spatial orientation, including the integration of information about the position of body parts in space and visual information. Inputs to these parietal regions arise from the thalamus: The venteroposterolateral thalamic nucleus (VPLo) projects body sense information from distant receptors; the caudal ventrolateral thalamic nucleus (VLc) and VPLo project cerebellar information to the posterior parietal regions; and the VLc and ventral anterior nucleus (VA) project information from the basal ganglia to the posterior parietal lobe. In this way, the posterior parietal lobe receives a complete "body map" of the location and condition of all body parts, including the speech articulators.

The second area, the **premotor region** (area 6), anterior to the motor strip, appears to be involved in action planning. The premotor region takes information from the parietal lobe (areas 1, 2, and 3) concerning the immediate location of muscles and joints and integrates that information with as action plan. In addition, the **supplementary** motor area (SMA; superior and medial portions of area 6) is involved in even more complex acts, including speech initiation. The SMA is strongly involved in the preparatory speech act, as well as in the decision The cochlea and the brainstem nuclei serving it have a tonotopic array, which is the correlate of the spatiotopic array seen in the motor strip. High-frequency sounds are resolved at the basal end of the cochlea, whereas lowfrequency sounds are resolved at the cochlea apex. Frequency is spread out in an orderly, sequential array along the basilar membrane of the cochlea, and this tonotopic arrangement is seen in the projections at nearly all levels of the auditory pathway.

to initiate the act. If an individual is told only to mentally rehearse, the SMA will be activated without the premotor region becoming involved.

Finally, the precentral gyrus or **motor strip** (MI) found in area 4 is responsible for the execution of voluntary movement. The motor strip neurons make up half of the pyramidal tract, the major motor pathway. Commands to muscles from the motor strip include information concerning the degree of force and timing of contraction.

Motor System Lesions

Damage to specific regions of the brain have been used repeatedly to infer the function of those regions. Clearly, if a portion of the brain is damaged and a specific dysfunction can be consistently identified, that portion of the brain can be assumed to be intimately involved in the lost function. That having been said, specific regions of function for higher cognitive processes are difficult to specify, precisely because the processes involved are so complex and require multiple subsystems to function. In the same vein, removing the knob of a radio may make it impossible to receive a radio signal, but that does not mean that the knob was the *only* component involved in receiving a signal. It is important to realize that speech, language, and cognitive processes are exceedingly complex, and our understanding of localized function is revised continuously. Nonetheless, it is fruitful to examine the information we have gleaned from years of observing the results of brain damage.

A lesion in the motor strip will result in muscular weakness and loss of motor function on the side of the body opposite the lesion. **Dysarthria** is a speech disorder arising from paralysis, muscular weakness, and dyscoordination of speech musculature. The type of dysarthria is broadly defined by the site of the lesion.

Flaccid dysarthria arises from damage to lower motor neurons (LMNs) or their cell bodies. Thus, flaccid dysarthria generally reflects damage to the cranial nerves serving speech muscles. As we discussed in Chapter 11, focal lesions to the cranial nerves have focal effects on the musculature they serve, and this is manifested in the various subtypes of flaccid dysarthria that one sees clinically. For instance, damage to the VII facial nerve will result in facial paralysis, whereas damage to the V trigeminal will produce paralysis of the muscles of mastication. Damage to the recurrent laryngeal nerve of the X vagus will result in flaccid dysphonia. In all cases, the result will be a flaccid paralysis, manifested as a muscular weakness and hypotonia (low muscle tone). If the cell body is involved in the lesion, there may also be **fasciculations** or twitching movements of the affected articulator. In addition, because the damage occurs distal to the interneurons serving the reflex arc (which is a central phenomenon within the brainstem or spinal cord), reflexive responses mediated by the nerve are either reduced or absent. You can normally elicit a jaw jerk reflex by pulling down on a slack jaw, but this reflex may be reduced or absent in patients with flaccid dysarthria if the V trigeminal is involved.

Specific cranial nerve functions and disorders are discussed in Chapter 11.

Sleep Apnea

Sleep apnea comes in two major forms. Obstructive sleep apnea is a condition in which individuals stop breathing during deep sleep because some structure, such as the posterior pharyngeal wall, occludes the airway. The condition can be life-threatening, as it induces significant cardiac stress. It has been linked to significant sleep deprivation, as it never allows a person to gain full, deep sleep.

The second type of apnea is termed central apnea. It may be the cause of death for individuals who die in their sleep (McKay, Janczewski, & Feldman, 2005). It was found in rats that when cells within the brainstem known as preBotzinger-complex neurons are damaged, as could happen in neurodegenerative disease. They stop breathing entirely during REM (rapid eye movement sleep).

Spastic dysarthria arises from bilateral damage to the upper motor neurons (UMNs) of the pyramidal (direct) and extrapyramidal (indirect) motor pathways. The direct pathway is generally excitatory, being involved in the execution of skilled motor acts. The indirect pathway is generally inhibitory, controlling background activities such as maintenance of muscle tone, posture, and agonist contraction to control the trajectory for movement.

Bilateral UMN damage results in an inability to execute skilled movements (paralysis) and muscle weakness. Damage to the extrapyramidal system results in the loss of inhibition of reflexes, or hyperreflexia, as well as increased muscle tone, or hypertonia. Thus, the jaw jerk reflex mentioned in the discussion of flaccid dysarthria would now be very easily triggered, to the point that the individual can not control the response.

The person with spastic dysarthria demonstrates reduced force of contraction of muscles due to the pyramidal lesion, and this condition is further confounded by easily elicited reflexive contractions arising from attempting to use the articulators. That is, attempts by the affected individual to lower his or her jaw will result in the reflexive contraction of the muscles that elevate the jaw, thereby foiling the attempt. Therapy obviously will be directed toward regaining control over those reflexes!

When a unilateral lesion occurs in the region of facial muscle control, the result is **unilateral upper motor neuron** (UUMN) dysarthria (Duffy, 2005). The effects of UUMN dysarthria are less devastating than those of a bilateral lesion. UUMN results in spastic signs on the side contralateral to the lesion for the tongue and lower facial muscles, because they have unilateral (contralateral) innervation, whereas other articulatory muscles are bilaterally innervated.

Ataxic dysarthria arises from damage to the cerebellum or to the brainstem vestibular nuclei, or both. Because the cerebellum is responsible for coordination of motor activity, ataxic dysarthria is characterized by loss of coordination; deficits in achieving an articulatory target; and problems in coordinating rate, range, and

force of movement. Speech in ataxic dysarthria will be distorted because irregular articulation results from **overshoot** (moving an articulator beyond its target) and undershoot (moving an articulator insufficiently to reach the target). **Dysdiadochokinesia**, a deficit in the ability to make repetitive movements, is a dominant characteristic, as is **dysprosody**, or deficit in the maintenance of the intonation and linguistic stress of speech.

Hyperkinetic and hypokinetic dysarthria are the result of damage to different regions of the extrapyramidal system. Hyperkinetic dysarthria is characterized by extraneous, involuntary movement of speech musculature in addition to the movement produced voluntarily. That is, in hyperkinetic dysarthria, articulators move without voluntary muscular contraction, and this is overlaid on the speech act. Hyperkinesias are seen primarily in instances of damage to the basal ganglia circuitry, especially that responsible for inhibiting movement.

Damage to the subthalamic nucleus, which inhibits the globus pallidus, results in uncontrolled flailing known as **ballism**. If damage to the basal ganglia results in a decrease in the neurotransmitter acetylcholine (ACh) or an increase in dopamine (DA), extraneous **choreiform** movements (involuntary twitching and movement of muscles) will result, such as those seen in Huntington's disease. Hyperkinesias take a number of forms, ranging from tics (rapid movement of small groups of muscle fibers) and **tremors** (rhythmic contractions) to **athetosis** (slow, writhing movements) and **dystonia** (involuntary movement to a posture, with the posture being held briefly).

Hypokinetic dysarthria is characterized by a paucity of movement, most often seen in Parkinson's disease. The disease arises from damage to the substantia nigra, the cell mass responsible for the production of DA. DA is used by the basal ganglia to balance ACh, and a shortage of DA results in inhibited initiation of motor function, reduction in range of movements, co-contraction of agonists and antagonists (resulting in rigidity), and a characteristic pill-rolling tremor of the hands. Speech in Parkinson's disease will be rushed, with reduced duration of speech sounds, reduced vocal intensity, and reduced fluctuation in fundamental frequency.

Mixed dysarthrias arise from damage to more than one of the controlling systems. Mixed spastic-flaccid dysarthria is found in amyotrophic lateral sclerosis, a disease that attacks the myelin of the UMN and LMN fibers. Mixed spastic-ataxic dysarthria results from damage to the UMN and cerebellar control circuitry, as often seen in multiple sclerosis. Mixed hypokinetic-ataxic-spastic dysarthria occurs with the degeneration of Wilson's disease (hepatolenticular degeneration). Generally, one may see any combination of dysarthrias, based on the systems involved in the disease process (Duffy, 2005).

The dysarthrias are all characterized by some degree of loss of motor function accompanied by muscular weakness and dyscontrol. In contrast, **dyspraxia** is a dysfunction of motor planning in the absence of muscular weakness or muscular dysfunction.

Damage to the premotor region results in gross dyspraxia of the motor function mediated by the area broadly served by the adjacent

Parkinson's Disease

Parkinson's disease is a neuromuscular disease that results in tremors, muscular rigidity, difficulty initiating movement, and dementia. The physical cause of the disease is known to be the loss of cells in the substantia nigra, the "black substance" within the cerebral peduncles of the midbrain. While researchers are comfortable with the cause of the disease, the cause of the damage to the substantia nigra is elusive. It has long been felt that some sort of environmental etiology was at work, but evidence is emerging to show that Parkinson's is caused through pesticides. In a five-country study of Parkinson's patients, Betarbet et al. (2000) found that the use of pesticides was strongly related to a later development of Parkinson's disease.

There is good news regarding Parkinson's disease, however, in that the injection of glial line neurotrophic factor (GDNF) into the brain tissue of Parkinson's patients resulted in significant and long-term gains in motor function. All patients injected showed remarkable benefits in motor and cognitive functions. Unfortunately, the company that owns the patent for GDNF removed the drug from clinical trials because of fears concerning safety. Prior treatments using neural tissue transplants have also been quite successful but remain experimental because of ethical dilemmas concerning the source of the tissue (aborted fetuses).

Deep brain stimulation has been beneficial in the treatment of Parkinson's disease, reducing tremor and increasing motor function for speech, ambulation, and swallowing.

motor strip neurons. With damage to the SMA, an individual will have difficulty initiating speech, and the effect is bilateral. Verbal dyspraxia appears to be directly related to damage of the precentral region of the dominant insular cortex. This region is deep to Broca's area, an area intimately involved in expressive language function. Verbal dyspraxia is characterized by significant loss of fluency and groping behavior associated with even the simplest articulations. Dyspraxia occurs in the absence of the muscular weakness typical of an individual with motor strip damage, but the ability to contract the musculature voluntarily is impaired. One may also experience oral apraxia, which is a deficit in the ability to perform nonspeech oral gestures, such as imitatively puffing up the cheeks or blowing out a candle. A word of caution is due, however: Lesions are rarely so focal; it is much more often the case that frontal lobe damage that causes dyspraxia will be of a magnitude to also include regions of the motor strip. That is, dyspraxia and dysarthria very often co-occur.

If an individual has damage to the posterior parietal cortex, the result will be difficulty focusing on the target of an action. This individual will have difficulty locating objects in space and may even ignore or neglect the side of the body served by the damaged parietal lobe tissue, because he or she cannot use that information. In addition, damage to the region of the supramarginal gyrus will result in verbal dyspraxia affecting long and complex sequences, as compared with damage to the speech premotor region, which results in deficits of simple articulatory gestures.

Afferent Inputs

The motor strip is populated by giant Betz cells, and this area receives input from the thalamus, sensory cortex, and premotor area. Regions involved in fine motor control (such as those activating facial regions or the fingers) are very richly represented. There is heavy sensory input to this motor region, underscoring the notion that the control of movement is strongly influenced by information about the ongoing state and position of the musculature. Some muscle spindle afferents terminate in the motor strip, and spinal reflexes are modified and controlled, at least in part, by activity from this region. The portion of the motor strip serving a particular part of the body will receive tactile and proprioceptive information from the same body region, providing an effective path for modification of the motor plan even as it is being executed.

The premotor region appears to be involved in the preparation for movement, anticipation of movement, and organization of skilled movement. It receives somatic sensory information from the parietal lobe, as well as sensory information from the thalamus, and projects its output to the motor strip. Afferent parietal information to the supplementary motor area also supports its involvement in the active planning and rehearsal of the motor act, as well as decision making about movement. Broca's area (regions 44 and 45 of the frontal lobe) uses parietal lobe information to perform a high-level planning function for the movement of the speech articulators for speech function, as will be discussed.

Association Regions

Association areas are considered to provide the highest order of information processing of the cerebral cortex. It appears that higherorder integration areas extract detailed information from the signal input to the primary areas, whereas association areas permit that information to flow among the various processing sites, effectively connecting modalities. These regions are involved in intellect, cognitive functions, memory, and language.

There are three major association areas of interest: the temporaloccipital-parietal (TOP) association cortex, the limbic association cortex, and the prefrontal association cortex.

The **TOP region** is of the utmost importance to speech-language pathologists, because it includes the areas associated with language in humans. This region includes portions of the temporal, parietal, and occipital lobes (areas 39 and 40; and portions of 19, 21, 22, and 37). It receives input from the auditory, visual, and somatosensory regions, permitting the integration of this information into language function.

The Amygdala and Limbic Function

The amygdala has fascinating responsibilities. It is involved in the processing of fearful stimuli, such as fearful faces. When you see a fearful face (such as that of a grizzly bear during your hike), your limbic system properly engages to help you recognize the danger (fear) and make a quick exit. If a person has a damaged amygdala, he or she may not recognize the fearful stimulus. If that person has a hypertrophied (large) amygdala, on the other hand, he or she may have an exceptionally large rage response (Whittle et al., 2008), particularly if the person is an adolescent. The amygdala interacts with the cerebral cortex by means of the cingulate gyrus. Whittle et al. found that not only were amygdalas bigger in aggressive adolescents, but their connection with the cerebral cortex was smaller, as was the cortical region to which it would connect. The cerebral cortex and limbic system work together to monitor emotion-laden information and to moderate it. The limbic system is responsible for quickly screening stimuli for their emotional content (fear, joy, etc.) and formulating a basic response (running, fighting, etc.). At the same time the cerebral cortex, particularly the orbitofrontal cortex, is also charged with assessing the information. The frontal lobe can perform higher cognitive processing of the stimulus and can modulate the output of the limbic system, so an initial fear response (grizzly bear head) might be modulated to simple interest (grizzly bear in a cage at a zoo) based upon cognitive processes not available directly to the limbic system.

The **limbic association area** (regions 23, 24, 38, 28, and 11) includes regions of the parahippocampal gyrus and temporal pole (temporal lobe), cingulate gyri (parietal and frontal lobes), and orbital surfaces (inferior frontal lobe). The limbic system is involved with motivation, emotion, and memory, making it an ideal association area. Clearly, memory function is served by the reception of information from diverse sensory inputs.

The **prefrontal association area** (anterior to area 6) is involved with the integration of information in preparation for the motor act, as well as higher-level cognitive processes. The premotor regions, consisting of the premotor gyrus and supplemental motor area, appear to be vital to the initiation of motor activity, whereas the prefrontal region anterior to these regions is involved in the motor plan. According to Kupferman (1991), the premotor region receives input from the primary sensory reception areas or low-order processing regions, whereas the prefrontal regions derive their input from the higher-order regions. Both premotor and prefrontal regions project to the motor strip, permitting both loworder and abstract sensory perceptions to influence the motor act. Broca's area (regions 44 and 45), the frontal operculum, and the insula are also involved in motor programming. These regions share qualities of both the prefrontal association region and the premotor gyrus, because damage to them results in both motor-planning and higherlevel language deficits, including word retrieval problems.



Alcohol and the Brain

Alcohol is a toxin to neural tissue, hence the name intoxication. Alcohol use is widespread throughout the world and in all cultures, as are the effects of alcohol on the brain. Acute alcohol intoxication results in the disabling of the hippocampus, which effectively removes the ability to learn or memorize, including the ability to learn from aversive responses. Thus, attempting to discuss meaningful information with an intoxicated person is a futile activity. Chronic alcohol use has a more sinister effect. The frontal lobes of individuals who chronically abuse alcohol deteriorate, reducing the patients' ability to make cognitive judgments and process information. Alcohol consumption over time results in liver damage (sclerosis of the liver) that causes the body to be unable to metabolize vitamin B (thiamin). A vitamin B deficiency results in reduced neural function of neurons and glial cells, as well as the inability to process iron, which in turn results in the reduced oxygen carrying capacity of blood. The result is permanent brain damage due to the chronic anemic condition. Finally, individuals who chronically abuse alcohol and who are genetically predisposed to Alzheimer's develop the disease at twice the rate of the average population. Finally, thiamine deficiency ultimately results in Wernicke-Korsakoff syndrome, a permanent dementia characterized by confusion, confabulation, memory loss, inability to encode new memory, and various motor signs such as nystagmus and ataxia.



Meditation and Brain Change

Meditation has been practiced for thousands of years, and it now appears that those practitioners were onto something. Zen Buddhist monks have been shown to have strong synchronization of gamma brain waves (Lutz et al., 2004). Unlike only slightly trained meditators, the monks showed extreme synchronization of brain waves, indicative of highly coordinated neural structures. Disease states such as schizophrenia show highly disorganized (asynchronous) brain wave activity, and some neuroscientists feel that this type of a synchrony is the hallmark of consciousness.

Tibetan monks and Catholic nuns also show increased blood flow to the frontal lobes, most likely due to the concentration involved in meditation. They both revealed reduced blood flow to the parietal lobe. Meditators experience differences not only in function but also in structure. Apparently meditation increases the density of neurons within the right insular lobe, as well as in the frontal lobe (Lazar et al., 2005; Treadway et al., 2005). Interestingly, the right insula was also recently implicated in addiction: Lesion in this area caused long-term smokers to have no interest in cigarettes! See Navqui et al. (2007) for the story on that.

In addition to this, the orbitofrontal region (the region on the underbelly of the cerebrum that overlies the orbit region) is involved in the limbic system function, as well as in the motor planning memory associated with delayed execution.

To summarize, the complexity of higher functions of the brain is reflected in the inability to assign precise locations for specific functions.

- General regions can be assigned broad functions, and this view facilitates the examination of brain function and dysfunction.
- A broad view of brain function classifies regions of the cerebrum as primary, higher-order, and association regions.
- Primary sensory and motor regions include the primary reception area for somatic sense, primary motor area, primary auditory cortex, and primary region of visual reception.
- Adjacent to these are the higher-order areas of processing, apparently responsible for extracting features of the stimulus.
- Association areas are the regions of highest cognitive processing, where sensory information is integrated with memory.
- The **prefrontal area** appears to be involved in a higher function related to motor output (such as inhibition of motor function and the ability to change motor responses), whereas the **temporal-occipital-parietal association area** is involved in the language function.
- The limbic association area integrates information related to affect motivation, emotion, and memory.
- Flaccid dysarthria results from damage to the LMNs, whereas UMN lesions result in **spastic dysarthria**.
- **Ataxic dysarthria** arises from cerebellar damage.
- **Hyperkinetic dysarthria** is the result of damage to inhibitory processes of the extrapyramidal system, whereas hypokinetic dysarthria results from lesions to areas modulating the excitatory mechanisms.
- Apraxia arises from lesions to the regions associated with preparation and planning for a motor act: specifically the supramarginal gyrus of the parietal lobe, Broca's area, insula, and the SMA.

Hemispheric Specialization

Despite the gross similarities between the two cerebral hemispheres, the brain is essentially asymmetrical, and the functional and anatomic asymmetries underlie basic processing differences of extreme importance to speech-language pathologists. When researchers have examined large numbers of brains, they have found that the lateral decussate: L., decussare, to make an X; to decussate means to cross over

fissure is slightly longer on the left hemisphere than on the right. The area of primary auditory reception (the planum temporale, or Heschl's gyrus) is larger on this side as well. This anatomical asymmetry supports an extremely rich body of functional asymmetry between the two hemispheres.

If you write with your right hand, you may count yourself among the broad majority of individuals who exhibit functional dominance for language and speech in the left hemisphere. Motor pathways decussate as they descend, and auditory pathways decussate in ascension, with the result being that your right hand (and right ear) are dominated by activities of the left hemisphere.

The two hemispheres continually work in concert with each other, being anatomically connected via the corpus callosum. Virtually all right-handed individuals show language function in the left hemisphere, whereas 30% of left-handers either have their language function within the right hemisphere or have it shared between the two hemispheres. Thus, one will speak of the "dominant hemisphere" for language as being, typically, the left hemisphere, knowing full well that there is a group for whom the reverse is true. With that in mind, let us examine some of the hemispheric differences that have been found.

A great deal of the information we have gained concerning hemispheric specialization has come from the treatment of seizure disorders. These disorders often involve the temporal lobe, which, as you shall soon see, is intimately involved with language function. When surgical procedures are planned to alleviate seizures, the neurosurgeon does everything possible to spare the speech and language regions. To learn where these regions are, he or she may electrically stimulate regions of the brain to determine their location prior to removing a portion of the cortex, in a procedure known as **brain mapping**. The physician may also inject the carotid artery of one or the other of the hemispheres with amytal sodium, a barbiturate, thereby incapacitating the hemisphere. In this way the surgeon can determine which hemisphere is dominant for language function. Among the surgical procedures used to terminate seizures is severing of the communication link between the two cortices, the corpus callosum.

Individuals in whom the corpus callosum has been severed have provided a great deal of the evidence concerning hemispheric specialization. Auditory information presented to the right ear is processed predominantly by the left hemisphere, and left-ear information is received by the right hemisphere. By careful examination of responses, researchers have found that short-duration acoustic information (such as consonants, transitions, and stop consonant bursts) is processed most efficiently by the left hemisphere in righthanded individuals. The left hemisphere seems to be specialized for the process of analysis, favoring discrete, sequential, rapidly changing information. Spoken and written language perception and production are clearly favored by this hemisphere, whereas the nondominant right hemisphere favors more spatial and holistic elements, such as

face recognition, speech intonation, melody, and perception of form. This is not to say that the right hemisphere has nothing to say. It has been demonstrated that the right hemisphere has a reasonably large vocabulary (dominated by nouns), but rudimentary grammar. Although expressive abilities are quite limited, the right hemisphere can follow commands and demonstrate knowledge of verbal information through gesture and pointing using the left hand.

Thus, in the majority of individuals, language processing is lateralized to the left hemisphere, and speech production is controlled by the same hemisphere. Interpretation of the speaker's intention, as presented through intonation and facial expression, is processed by the right hemisphere. As you shall soon see, damage to the two hemispheres produces markedly different deficits.

Lesion Studies

Damage to the nervous system can arise from many sources. Cerebrovascular accident (CVA) refers to lesions that cause cessation of blood flow (ischemia) to neural tissue, either through hemorrhaging (rupturing of a blood vessel), thrombosis (closure of a blood vessel by means of a foreign object, such as a blood clot), or embolism (closure of a blood vessel by a floating clot). Hemorrhage can occur when an aneurysm (ballooning of a blood vessel due to a weak wall) is subjected to increased blood pressure (hypertension). Aneurysms can be repaired if discovered prior to hemorrhaging (see Figure 12-9). Chronic high blood pressure can lead to lacunar (hypertensive) strokes, which are

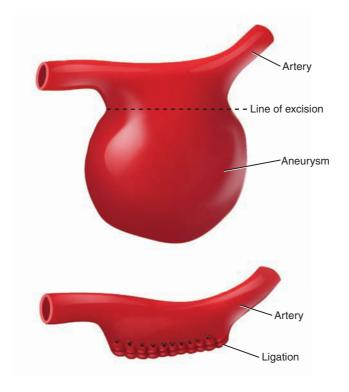

Figure 12-9. Repair of an aneurysm to prevent hemorrhage. Source: Delmar/Cengage Learning



CVA and Micropollutants

Certainly there is a significant relationship between lifestyle and cerebrovascular (CVA) accident. We already know that accumulation of plagues within the vascular system can cause CVA. Now it has been found that the small particles present in pollutants may also trigger stroke. Particles of smoke in pollution measuring 2.5 microns or less apparently become "cement-like," forming plaques within arteries. These particles are found near highways in large cities.

insidious in onset but which can further lead to aphasia, dysarthria, and dementia.

Damage can also occur from traumatic brain injury (TBI). Injuries depend on the type of trauma (see Figure 12-10). Open injury occurs from trauma that fractures the skull, including gunshot wounds. Closed head injury (CHI) can be translational (front-back or side-side) or angular (rotatory). Translational injuries occur when an object strikes the skull, or more likely, when the skull strikes an object. Being thrown from a car as a result of a motor vehicle accident (MVA) often damages the frontal lobe (Figure 12-10A), while rotational injury causes diffuse axonal damage (Figure 12-10C).

CVA is the most frequent cause of aphasia, and TBI is the most frequent cause of acquired cognitive deficit. That having been said, either class of disorder can cause a wide spectrum of language and cognitive dysfunction.

Aphasia

A primary source of information concerning function of the cerebral cortex in humans is lesion studies. Researchers have examined the behavioral outcome of accidental or surgical lesions in individuals, thus contributing to our understanding of cortical function.

Of particular interest to our field are the regions associated with speech and language. We have long known that damage to Wernicke's area (posterior area 22) typically results in a disruption of language known as receptive or fluent aphasia. Similarly, we have come to recognize that damage to Broca's area (areas 44 and 45) severely disrupts the oral manifestation of language (speech). Through cortical mapping and precise lesion studies, researchers have described these conditions and the sites of lesions more precisely, providing us with some insight into how the cerebral cortex functions.

As you know, Heschl's gyrus of the temporal lobe has the primary responsibility of auditory reception; the region adjacent to it in the superior temporal gyrus is a higher-order processing region; and the hippocampus is involved with memory. Portions of the inferior and middle temporal gyri are regions of higher-level integration of visual information. Wernicke's area is posterior to this,

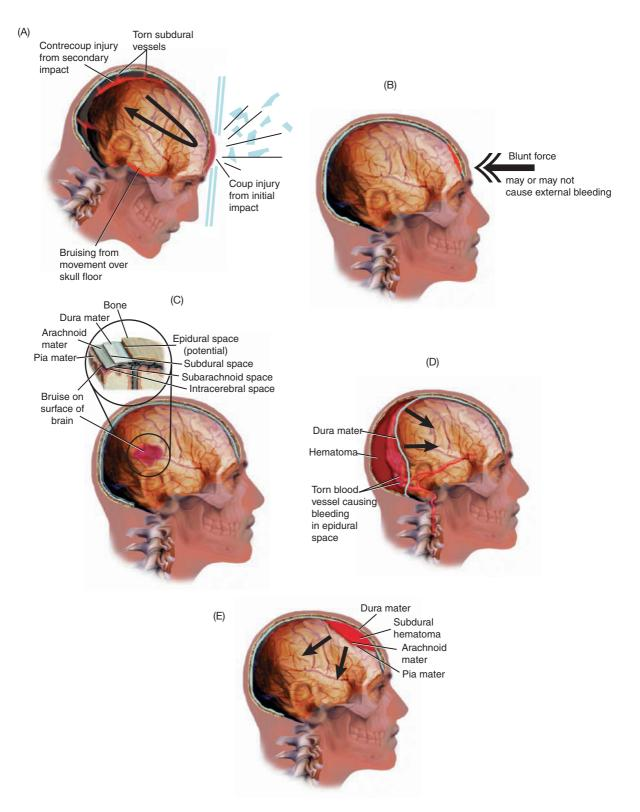

Figure 12-10. Effects of trauma on the cerebrum and related structures. (A) Closed head injury (CHI) producing a direct effect (coup) on frontal region and a rebound effect (contracoup) in the occipital region. (B) Blunt force trauma to the frontal region causing neural damage, but which may not manifest as external damage. (C) Cerebral contusion (bruising of the brain). (D) Subdural hematoma arising from broken blood vessels deep to the dura mater. (E) Epidural hematoma, arising from broken blood vessels superficial to the dura mater.



A Story with a Happy Ending

We promised that we would tell you a story of aneurysm and hemorrhage with a happy ending. While at a public event one Saturday, a dear friend developed a debilitating headache. When her headache did not improve after an hour of nursing it in the cab of her truck, her husband began the long drive home. Her husband wisely decided that a stop by the local hospital was in order, and the emergency physician suggested magnetic resonance imaging (MRI) to help determine the source of the pain. As the MRI was activated, she became unconscious.

As we later learned, she had a history of aneurysms in her family and had been examined frequently and repeatedly to ensure that there were no surprises in her future. Despite these precautions, an aneurysm had developed at the base of her brain and hemorrhaged as the MRI was activated. Life-flight took her to a metropolitan center that specialized in the management of hemorrhage, and friends and family watched anxiously as she slowly became aware of her surroundings. To everyone's great joy and relief, her recovery was remarkably complete, and she was able to return to her life and work unencumbered. The quick action of the emergency room medical team and the stroke unit at the receiving hospital gave her the chance to be called the "miracle woman" by all who know her.

technically comprised of the posterior superior gyrus of the temporal lobe, but we know that language function involves a markedly larger area, generally including the temporal-occipital-parietal association areas.

Damage to Heschl's gyrus may result in cortical deafness, the inability to hear information that has passed through the lower auditory nervous system. Lesions of the higher-order processing region adjacent to AI will produce a deficit in processing complex auditory information, and if the lesion involves the inferior temporal lobe (area 28), the individual may experience a memory deficit associated with visual information. You may wish to review the information in Chapter 10 on the auditory pathway and higher cortical functioning related to auditory stimuli.

With the notion of the auditory and visual input function of the temporal lobe in mind, let us examine lesions involving Wernicke's area. Wernicke's aphasia is referred to as a fluent aphasia, because individuals with this condition have relatively normal flow of speech. Their expressive language may have relatively normal syntactic structure, but the content of their productions will be markedly reduced. They will often substitute words (verbal paraphasias) or create entirely new words (**neologisms**). If you think of the proximity of Wernicke's area to the auditory reception areas and the discussion

of auditory integration, you will not be surprised to learn that the individual with Wernicke's aphasia will have a great deal of difficulty understanding what he or she hears and will not be able to accurately repeat the speech of others.

The condition known as Broca's aphasia is a stark contrast to Wernicke's aphasia. Broca's aphasia arises not only from lesions to Broca's area (areas 44 and 45) but also from lesions to the operculum of the frontal and parietal regions, the insula, and the supramarginal gyrus of the parietal lobe. Broca's area is involved with the planning of speech, and the aphasia associated with it makes speech far from fluent. Although the individual with Broca's aphasia generally demonstrates comprehension of auditory or visual input, the patient's expressive abilities may be severely impaired. Length and complexity of utterances will be markedly reduced, and speech may require extreme effort.

Wernicke's and Broca's areas communicate directly with each other by means of the arcuate fasciculus, providing a very strong link between the receptive component of language and its expressive component. When these fibers or the supramarginal gyrus of the parietal lobe have been damaged, a patient will show signs of **conduction aphasia**. This individual will have a good comprehension of speech or written material and relatively fluent spontaneous speech, but have an impaired ability to repeat utterances heard. There will also be phoneme substitutions (**literal paraphasias**).

If damage to the brain includes Wernicke's and Broca's areas and areas below the cortex, the result may be **global aphasia**. In this condition, both expressive and receptive abilities are severely impaired. Speech is halting and nonfluent at best, with a poverty of grammatical structures and significant comprehension deficit. Gestures and facial expressions may be the primary means of communication for this individual.

You can see how these areas of deficit fit together. Damage to regions of the temporal lobe tends to cause receptive language problems, depending on the location of the lesion, whereas damage to the frontal speech regions may leave receptive abilities intact but cause a deficit in the expression of language (speech).

We have been conveniently ignoring the fact that the cerebral cortex is firmly attached to subcortical structures, including the basal ganglia and thalamus. Improvement in brain imaging techniques has revealed that damage to many of these areas results in language impairment, although these reports emphasize the importance of not assuming a strict localizationist stance. Damage to the thalamus may have a significant impact on attention, but also has resulted in a type of aphasia that includes difficulty in naming objects (anomia), in the generation of novel words (neologisms), and the condition of word or sound substitutions. Damage to the basal ganglia has resulted in nonfluent aphasia as well if there is damage to the putamen or caudate nucleus. It is likely that the hierarchical nature of the brain involves using these phylogenetically older structures



Impact of Aphasia

The life of an individual with aphasia is significantly changed by a cerebrovascular event. With the brain lesion comes an instant change in how the individual can interact with his or her environment, how readily linguistic information can be used to process information and to communicate, and how easily cognitive processes can be performed.

The individual with a left-hemisphere stroke of the frontal lobe faces difficulty in output that leaves her or him dysfluent and very aware of the jumble of verbal output. If the lesion is in the posterior regions, speech will be more fluent, but may be "empty" of content, and the person may have difficulty with comprehension, not realizing that his or her speech is not doing what was intended.

It is extremely important to enlist the help of your client's spouse or close friend very early in the process. This "significant other" will be most able to extend your therapy into every aspect of the client's life, and will become the client's most valuable communication partner. Including a partner early on will give you the opportunity to move your client back into the world of communication.

to integrate information necessary for expression and reception, and that the disruption of these pathways always results in some deficit.

Although damage to the posterior language area (TOP) always results in receptive deficit, any individual with aphasia will have some degree of receptive impairment. Similarly, word-finding problems are universal in individuals experiencing aphasia. Both of these deficits should remind you that strict localization of function is not always demonstrable.

Dyspraxia

Sometimes lesions can result in primary oral or primary verbal dyspraxia, a deficit in the ability to program the articulators for nonspeech (oral dysapraxia) or speech production (verbal dyspraxia) in the absence of muscular weakness or paralysis. Dyspraxia often co-occurs with aphasia and is viewed by many to be a component of Broca's aphasia. Errors in dyspraxia tend to be phoneme substitution errors, although they are much less predictable than articulation errors arising from other causes. Because the person with dyspraxia often has good comprehension, he or she may be quite aware of the errors and will struggle to correct them. This struggle will result in the loss of speech fluency (and a great deal of frustration for the speaker). As the desired articulatory configuration becomes more complex (as in producing consonant clusters instead of singletons), the client's speech difficulty will increase.

At least two regions are involved in dyspraxia. If damage is restricted to the frontal lobe in the insular cortex (Dronkers, 1996), the individual will have difficulty producing even the simplest movements with the articulators (referred to as **executive dyspraxia**). Damage to the supramarginal gyrus of the parietal lobe results in difficulty sequencing more complex articulatory movements (planning dyspraxia).

Other Deficits

Not all lesions affect language directly. Left-frontal lobe lesions often result in deficits in cognitive functions. Cognition can be defined as the ways in which we perceive and process information: Cognitive processes include such diverse functions as memory, attention, and perception. The frontal lobe appears to be the primary site for cognitive functions, as well as the locus of the executive functions with which we exercise control over cognitive processes. Executive functions include the ability to set goals, sequence motor behaviors, and self-monitor behavior. Through the interplay of cognitive processes and the control of the executive functions, we are able to perceive information that is projected from myriad areas of the body and cerebrum, compare it with our stored memories or with previous analyses, evaluate those stimuli, and plan an appropriate response. In the same vein, our executive functions help us to control those responses so that we do not impulsively say or do something inappropriate.

Although individuals experiencing CVAs may demonstrate a loss of cognitive functions, the fact that these functions appear to be localized predominantly to the prefrontal region explains why clients who have suffered TBI more often have deficits in these areas. Because most TBI arises from vehicle accidents, the most frequently injured region is the frontal lobe. TBI frequently results in impaired decision-making ability and difficulty changing strategies in problem solving. There is often a loss of response inhibition, and the ability to evaluate the context of communication, which results in the loss of social communication ability, also known as a deficit in pragmatics or use of language. Control of emotion may be compromised by frontal lobe lesions, resulting in emotional lability (excessive and uncontrollable emotional response not necessarily related to the stimulus) or reduced emotion. Personality characteristics are often altered by frontal lobe lesion.

If the parahippocampal region of the cerebral cortex is involved, the client may have difficulty learning complex tasks and remembering information received through sensory modalities. Penfield and Roberts (1959) found that the removal of both hippocampi produced profound long-term memory deficit, whereas much milder problems arose from unilateral lesion. Removal of



When Memory Fails

Memory is one of the most important of the cognitive processes, as it serves as the critical element in most executive functioning. We know that the hippocampus is essential for the processing of short term memory into long term storage, but nowhere has it been more dramatically shown than in the case of H. M.

H.M. had suffered seizures since childhood, and no treatment had succeeded in reducing this problem. When he was 27 years old, in 1953, he underwent bilateral temporal lobectomy, wherein the anterior 8 cm of both medial-temporal lobes were removed, including the amygdale and the anterior 2/3 of the hippocampus.

The seizures were finally controlled, but at a terrible cost. H.M. suffered little or no executive function deficit as a result of the lobectomy, and his language function was intact. The startling outcome of the surgery, however, was the H.M. forever remained in the day of his surgery. Up until the day he died in December, 2008, he was unable to remember anything that happened to him after the surgery, although his memory of events leading up to it are unaffected. This means that, to H.M., the president is still Dwight Eisenhower, and the Korean War has not reached a cease fire. H.M. can remember new information for a few minutes, but this memory trace quickly fades. He is faintly aware that something is amiss, but cannot really relate the nature of his problem. For fascinating reading, examine Memory's ghost by Phillip Hilts. A recent technical report on H.M. can be found in Corkin (2002).

the left hippocampus results in difficulty remembering verbal information.

Although right-hemisphere lesions generally do not result in aphasia, they do have linguistic and social significance. Lesions in this hemisphere may result in a deficit in the ability to process information contained in the intonation of speech, so that nuance is lost. Communication of emotion, intent, and humor may be impaired in this individual. Individuals with right-hemisphere lesions often make linguistically inappropriate responses, most likely arising from the inability to process these pragmatic functions. Because the right hemisphere appears to be responsible for getting the "big picture," individuals who have suffered right-hemisphere damage lose some of their ability to get the gist of information and to recognize that they need to provide background contextual information during conversation ("given-new" violation), and have difficulty interpreting emotional and paralinguistic information. They often have difficulty making inferences from details (such as interpreting the many parts of a picture by inferring the relation

of the parts). The left hemisphere tends to be the residence of canonical or "dictionary" meanings, while the right hemisphere has the alternative or less-frequently used meanings for words. Thus, the left hemisphere can quickly access the stereotypical meaning of a word, but if that does not match the context, it can poll the right hemisphere for a word that might better suit the intent. For instance, if someone says "The fan is running," the left hemisphere will picture a device for moving air through a room. If, on the other hand, the television picture shows a football field with police trying to catch someone on the field who should not be there, the sentence "The fan is running" takes on a different meaning, and the right hemisphere will be called upon to disambiguate the sentence and context. With right hemisphere dysfunction (RHD) an individual may only have very concrete representations and may not be able to appropriately disambiguate sentences such as there discussed earlier. Indeed, the person with RHD may not recognize that there is any problem with his or her interpretation, since the concreteness includes a lack of recognition of contextual mismatch. Similarly, the concreteness of RHD makes idioms (e.g., "do not beat around the bush") seem irrelevant or even irritatingly unimportant. Alternative meanings are intrinsic to humor, so the concreteness of RHD can lead to a loss of the ability to see the humor in cartoons or jokes. (For an excellent review of right-hemisphere dysfunction, see Myers [1999].)

To summarize:

- The **hemispheres** of the brain display clear functional differences.
- The **left hemisphere** in most individuals is dominant for language and speech, processes brief-duration stimuli, and performs detailed analysis.
- The **right hemisphere**, in contrast, appears to process information in a more holistic fashion, preferring spatial and tonal information.
- **Face recognition** appears to be a right-hemisphere function.
- Lesion studies have shown that damage to Wernicke's area in the dominant hemisphere usually results in a receptive language deficit with relatively intact speech fluency, whereas damage to Broca's area results in the loss of speech fluency manifested as Broca's aphasia.
- Damage to the **arcuate fasciculus** connecting these two regions will result in **conduction aphasia**, and damage to all of these regions will produce **global deficit**.
- Verbal dyspraxia may result from damage to Broca's area, but has also been seen with lesions to the supramarginal gyrus, supplementary motor area, frontal operculum, and insula.
- Nondominant hemisphere lesions often result in a deficit in the **pragmatics**, especially related to monitoring the facial

- responses of communication partners, information carried in the intonation of speech, and communicative nuance.
- Frontal lobe lesions may result in deficits in judgment and in response inhibition, whereas damage to the **hippocampus** will affect short-term memory, especially as it relates to auditory information.

Motor Control for Speech

The production of speech is an extraordinarily complex process. We tend to view area 4 as the "prime mover," but it would be more accurate to view it as the location where the very complex planning, programming, and preparation reach fruition. Movement is initiated at the motor strip, but only after it has been conceived, and after the steps involved for muscle activity have been prepared. To further confound things, control of speech musculature must be precisely coordinated, a process involving afferent input from the muscles. You will want to refer to our discussion of the DIVA model in Chapter 7.

Input to the motor strip arises from the premotor regions that are involved in the preparation of the motor act. The premotor gyrus and supplemental motor area receive input concerning the state of the musculature from the postcentral gyrus, and it appears that the knowledge of articulator position in space is established here. In addition, Broca's area (areas 44 and 45) communicates with the TOP by means of the arcuate fasciculus and is intimately involved in articulatory planning. The supramarginal gyrus of the parietal lobe appears to be involved in early, linguistically based planning of the articulatory movements. The prefrontal association area receives input from diffuse sensory integration regions of the cerebrum, and this information is used to make decisions concerning execution of the motor act (such as inhibiting a response). Prefrontal and premotor regions project to the precentral gyrus, as does Broca's area, so that both immediate planning and cognitive strategies associated with speech influence the output.

The primary motor cortex (MI) receives information concerning the state of muscles, tendons, and tissue through several means. The sensory cortex (SI) receives this information in a well-organized fashion. Area 3 receives muscle afferent information from Group Ia fibers terminating in the thalamus and from mechanoreceptors of the skin that are apparently very important for the speech muscles of the face. Area 1 receives mechanoreceptor input as well, and area 2 receives joint sense. This information is all directed to the MI, either directly or via other SI areas, apparently to modulate the motor command based on current status.

This sensory information obviously is not the only information processed by the MI. The premotor region (lateral area 6) is involved in organization of the motor act for skilled, voluntary movement, and its output is directly routed to the MI in both hemispheres. It receives somatic and visual information and apparently integrates

this into its motor plan. The SMA (which is located in superior and medial area 6) appears to be involved in the programming of speech and other sequential movements, as well as in the control of some reflexes. The SMA receives information concerning tactile, auditory, and visual senses. It should be remembered that information from the cerebellum and basal ganglia is exchanged with the MI, SMA, and premotor region as well. Indeed, lesions of the SMA or basal ganglia can result in akinesia (loss of the ability to initiate movement), and lesions of the premotor cortex may result in apraxia (dysfunction in the ability to program movement). Loss of regions of the MI will result in paralysis or weakness of involved muscle groups, reduction in fine motor control, and spasticity arising from the unmodulated reflexes.

Thus, the motor impulse that is initiated by the MI is really the end product of planning and programming (Broca's area, SMA, and premotor area 6), with the strategic formulations arising from areas 8, 9, and 10 of the frontal lobe. The motor areas are influenced by the current state of the musculature of the body via somatosensory afferents to the SI, thalamus, and cerebellum. The afferent information concerning the tissues being acted on will help the MI area modify its output to accommodate fine motor control.

In this way, the motor impulse initiated by the motor strip is the end product of planning and programming, with the strategic formulations arising from the prefrontal region. Remember the executive function of the prefrontal region, and you may think twice about blurting an answer out before it is well formed—and inhibit the response. The motor areas are influenced by the current state of the musculature of the body. Likewise, the executor will carefully examine the propriety of the verbal output in terms of the situation, and may be instrumental in revising the content and form to meet specific needs (e.g., your response to your minister's question at church is markedly different from the same question posed by your best friend while at the drive-in).

Clearly, the execution of speech involves extensive interaction of the areas of the brain in a rapidly coordinated fashion. Studies have revealed that we are amazingly versatile at overcoming obstacles to speech production (this is good news for the budding speechlanguage pathologist). Try this: Say "Sammy is a friend of mine." Now place your pencil between your molars on the side of your mouth, bite down lightly, and say it again a few times. Were you able to produce intelligible speech? Although the pencil interfered with some dental or labial productions, on the whole you were not only intelligible, but accurate. If the program for the individual articulators were "written in stone," you would not have been able to tolerate this aberration (use of a bite block), and your speech would have been unintelligible. Through this sort of examination, we realize that you probably develop an internal standard of what you want your speech to sound like, and then do whatever is necessary to match that standard. Thus, your role as a speech-language pathologist could well include helping your client develop that internal standard. Conditions that alter the internal model will inevitably alter the output.

A bite block is a device used to stabilize the mandible. Often made of hard acrylic or dental impression material, the bite block is used to eliminate the contribution of the mandible to tongue movement for diagnostic and therapeutic purposes. For an excellent discussion on preparation and use of the bite block, see Dworkin (1994).

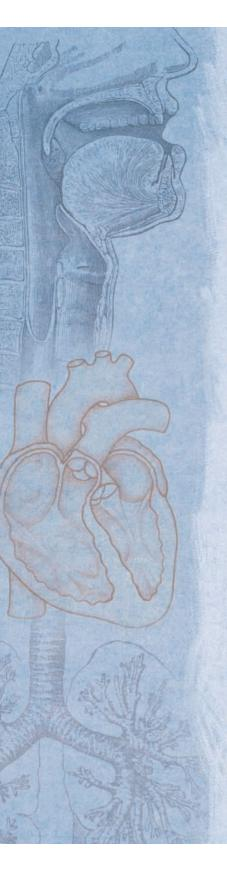

CHAPTER SUMMARY

Communication between neurons of the nervous system occurs at the synapse, and neurotransmitters passing through the synaptic **cleft** will either excite or inhibit the postsynaptic neuron. When the neuron is sufficiently stimulated, an action potential will be generated, causing membrane depolarization and exchange of ions between the extracellular and intracellular spaces. Ion movement results in a large and predictable change in voltage across the membrane. Resting membrane potential is the relatively stable state of the neuron at rest. The **absolutely refractory period**, after excitation, is an interval during which the neuron cannot be excited to fire. During the **relative** refractory period, a neuron may be stimulated to fire, given increased stimulation. Neurons are capable of representing differences in input only through their rate of response. Myelinated fibers conduct the wave of depolarization more rapidly than demyelinated fibers, primarily because of saltatory conduction.

Muscle consists of thick and thin myofilaments that slide across each other during contraction. **Activation** of a muscle fiber causes the release of calcium into the environment of thick myofilaments, revealing the binding sites on the **thin filaments** that permit cross-bridging with the thick filaments. **Muscle shortening** is the product of repeated contraction of the cross-bridges. Slow twitch muscle fibers remain contracted longer than fast twitch fibers, with the former being involved in maintenance of posture and the latter in fine and rapid motor function.

Muscle spindles provide feedback to the neuromotor system about muscle length, tension, motion, and position. Muscle spindles running parallel to the intrafusal muscle fibers are sensors for muscle length, whereas Golgi tendon organs sense muscle tension. Nuclear bag fibers convey information concerning acceleration, and nuclear chain fibers respond to sustained lengthening. When a muscle is passively stretched, a segmental reflex is triggered. Extrafusal muscles paralleling the muscle spindles are activated and the muscle is shortened. Golgi tendon organs apparently respond to the tension of musculature during active contraction.

Higher function of the brain defies a strict localization approach to functional organization. General regions, such as Wernicke's area, can be ascribed broad function, and this view facilitates the examination of brain function and dysfunction. Brain function may be classified into regions of primary, higher-order, and association regions. Primary sensory and motor regions include the primary reception area for somatic sense, primary motor area, primary auditory cortex, and primary region of visual reception. Higher-order areas of processing are apparently responsible for extracting features of the stimulus. Association areas are the regions of highest cognitive processing, integrating sensory information with memory. The **prefrontal area** appears to be involved in higher function related to motor output, while the **temporal-occipital-parietal association**

area is involved in spoken and written language function. The **limbic association area** integrates information relating to affect, motivation, emotion, and memory.

Dysarthria is a speech disorder resulting from damage to the motor execution system of the central nervous system; it causes muscular weakness and reduction in motor control. Flaccid dysarthria results from damage to LMNs, whereas UMN lesions result in spastic dysarthria. Ataxic dysarthria arises from cerebellar damage. Hyperkinetic dysarthria is the result of damage to the inhibitory processes of the extrapyramidal system, whereas hypokinetic dysarthria results from lesions to excitatory mechanisms. Apraxia arises from lesions to the regions associated with preparation and planning of the motor act, specifically the supramarginal gyrus of the parietal lobe, Broca's area, and the SMA. Apraxia is a deficit in motor planning, existing without muscular weakness or paralysis.

The hemispheres of the brain display clear functional differences. Language and speech, brief-duration stimuli, and detailed information are processed in the **left hemisphere** in most individuals. The **right hemisphere** appears to process information in a more holistic fashion, preferring spatial and tonal information. Lesions in Wernicke's area in the dominant hemisphere result in a receptive language deficit with relatively intact speech fluency, whereas damage to Broca's area results in the loss of speech fluency. Damage to the arcuate fasciculus connecting these two regions will result in conduction aphasia, and damage to all of these regions will produce global deficit. Verbal dyspraxia may result from damage to Broca's area, the supramarginal gyrus, the supplementary motor area, the frontal operculum, and the insula. **Right-hemisphere lesions** often result in deficit in pragmatics, misinterpretation of information carried in the speech intonation, and loss of communicative nuance. Frontal lobe lesions often result in impaired judgment and failure to inhibit responses, whereas damage to the **hippocampus** will affect short-term memory.

Movement is initiated at the **motor strip**, but a great deal of planning occurs prior to that point. The **premotor regions**, including Broca's area, are involved in planning for the motor act, and project that plan to the motor strip. The **prefrontal association area** also provides input to the motor strip concerning the higher cognitive elements of the speech act, and the lowest levels of information (information about muscle stretch and tension) are also fed to the motor strip.



STUDYWARE CHALLENGE

- View the animation on Coup/Contra-Coup to understand how trauma affects the brain.
- Use the flash cards to help review important terminology from Chapter 12.
- Solve a crossword puzzle to help familiarize yourself with terminology from Chapter 12.

STUDY QUESTIONS

1.	is a change in electrical potential that occurs when a cell
	membrane is stimulated adequately to permit ion exchange between the intra- and extracellular spaces.
2.	The is the time during which the cell membrane cannot be stimulated to depolarize.
3.	The is a period during which the membrane may be stimulated to excitation again, but only with greater than typical stimulation.
4.	The of the axon myelin promote saltatory conduction.
5.	The substance known as is discharged into the synaptic cleft, stimulating the postsynaptic neuron.
6.	Activation of a muscle fiber causes the release of calcium into the environment of myofilaments.
7.	twitch muscle fibers remain contracted longer than twitch fibers.
8.	provide feedback to the neuromotor system about muscle length, tension, motion, and position.
9.	Higher cognitive processing occurs generally in areas.
10.	The area is involved in language function.
	dysarthria results from damage to LMNs, whereas UMN lesions result in spastic dysarthria.
12.	dysarthria is the result of damage to the inhibitory processes of the extrapyramidal system.
13.	arises from cerebellar damage.
14.	arises from lesions in the regions associated with preparation and planning of the motor act, specifically the regions of the supramarginal gyrus of the parietal lobe, Broca's area, and the SMA.
15.	The area of the cerebrum appears to be involved in higher function related to motor output (such as inhibition of motor function and the ability to change motor responses), whereas the TOP association area is involved in language function.
16.	The area integrates information related to motivation, emotion, and memory.
17.	The hemisphere in most individuals is dominant for language and speech, processes brief-duration stimuli, and performs detailed analysis.
18.	The hemisphere appears to process information in a more holistic fashion, preferring spatial and tonal information.
	Damage to area in the dominant hemisphere usually results in a receptive language deficit with relatively intact speech fluency.
20.	Damage to area in the dominant hemisphere often results in loss of speech fluency manifested as Broca's aphasia.

- **21.** Damage to the _ fasciculus will result in conduction aphasia.
- 22. A client of yours had a stroke, and reveals some muscular weakness on the left side of her body. Her speech is precisely articulated but the intonation is flat. She complains that, despite her lack of physical problems, she has noticed that her friends don't call any more. Where is the site of lesion, and where should therapy be directed?

STUDY QUESTION ANSWERS

- 1. ACTION POTENTIAL is a change in electrical potential that occurs when a cell membrane is stimulated adequately to permit ion exchange between the intra- and extracellular spaces.
- 2. The ABSOLUTE REFRACTORY PERIOD is the time during which the cell membrane cannot be stimulated to depolarize.
- 3. The **RELATIVE REFRACTORY PERIOD** is a period during which the membrane may be stimulated to excitation again, but only with greater than typical stimulation.
- **4.** The **NODES OF RANVIER** of the axon myelin promote saltatory conduction.
- 5. The substance known as **NEUROTRANSMITTER** is discharged into the synaptic cleft, stimulating the postsynaptic neuron.
- **6.** Activation of a muscle fiber causes the release of calcium into the environment of **THICK** myofilaments.
- 7. SLOW twitch muscle fibers remain contracted longer than FAST twitch fibers.
- 8. MUSCLE SPINDLES provide feedback to the neuromotor system about muscle length, tension, motion, and position.
- **9.** Higher cognitive processing occurs generally in **ASSOCIATION** areas.
- 10. The TEMPORO-OCCIPITAL-PARIETAL ASSOCIATION area is involved in language function.
- 11. FLACCID dysarthria results from damage to LMNs, whereas UMN lesions result in spastic dysarthria.
- 12. HYPERKINETIC dysarthria is the result of damage to the inhibitory processes of the extrapyramidal system.
- **13. ATAXIC DYSARTHRIA** arises from cerebellar damage.
- 14. APRAXIA arises from lesions to the regions associated with preparation and planning of the motor act, specifically the regions of the supramarginal gyrus of the parietal lobe, Broca's area, and the SMA.
- 15. The PREFRONTAL area of the cerebrum appears to be involved in higher function related to motor output (such as inhibition of motor function and the ability to change motor responses), whereas the TOP association area is involved in language function.
- **16.** The **LIMBIC ASSOCIATION** area integrates information related to affect, motivation, and emotion.
- 17. The LEFT hemisphere in most individuals is dominant for language and speech, processes briefduration stimuli, and performs detailed analysis.
- 18. The RIGHT hemisphere appears to process information in a more holistic fashion, preferring spatial and tonal information.
- 19. Damage to WERNICKE'S area in the dominant hemisphere usually results in a receptive language deficit with relatively intact speech fluency.
- 20. Damage to BROCA'S area in the dominant hemisphere often results in loss of speech fluency manifested as Broca's aphasia.
- **21.** Damage to the **ARCUATE** fasciculus will result in conduction aphasia.
- 22. This individual suffered frontal lobe damage of the right hemisphere. Speech was unaffected because the left hemisphere dominates speech and many language functions. Nonetheless, she has a reduction in the ability to examine the context of communication (right hemisphere) and may be insensitive to cues that her friends are giving her that would otherwise cause her to change some communication strategy. An important goal of therapy would be to increase her awareness of the pragmatic cues and to develop strategies to increase her sensitivity to context.

REFERENCES

- Adams, R. D., Victor, M., & Ropper, A. H. (1997). *Principles of neurology* (6th ed.). New York: McGraw-Hill.
- Akshoomoff, N.A., & Courchesne, E. (1992). A new role for the cerebellum in cognitive operations. *Behavioral Neuroscience*, 106(5), 731–738.
- Albom, M. (1997). Tuesdays with Morrie. New York: Broadway Books.
- Aronson, A. E. (2000). *Aronson's neurosciences pocket lectures*. San Diego, CA: Singular Publishing Group.
- Bear, M. F., Connors, B. W., & Paradiso, M. A. (1996). *Neuroscience: Exploring the brain*. Baltimore: Williams & Wilkins.
- Bechera, A., Tranel, D., Damasio, H., Adolphs, R., Rockland, C., & Damasio, A. R. (1995). Double dissociation of conditioning and declarative knowledge relative to the amygdala and hippocampus in humans. *Science*, 269, 1115–1118.
- Belmonte, M. K., Allen, G., Beckel-Mitchener, A., Boulanger, L. M., Carper, R. A., & Webb, S. J. (2004). Autism and abnormal development of brain connectivity. *Journal of Neuroscience*, 24(42), 9228–9231.
- Berkovitz, B. K. B., & Moxham, B. J. (2002). *Head and neck anatomy*. United Kingdom: Martin Dunitz Ltd.
- Betarbet, R., Sherer, T. B., MacKenzie, G., Garcia-Osuna, G., Panov, A. V., & Greenamyre, J. T. (2000). Systemic pesticide exposure reproduces features of Parkinson's disease. *Nature Neuroscience*, *3*, 1301–1306.
- Bhatnagar, S. C. (2007). Neuroscience for the study of communicative disorders (3rd ed.) Baltimore: Williams & Wilkins.
- Blakemore, C., & Cooper, G. F. (1970). Development of brain depends on the visual environment. *Nature*, 228, 477–478.
- Bly, L. (1994). *Motor skills acquisition in the first year*. Tucson, AZ: Therapy Skill Builders. Bowman, J. P. (1971). *The muscle spindle and neural control of the tongue*. Springfield, IL: Charles C. Thomas.
- Campbell, N. A. (1987). Biology. Menlo Park, CA: Cumming.
- Carpenter, M. B. (1978). Core text of neuroanatomy (2nd ed.). Baltimore: Williams & Wilkins.
- Chun, J., & Schatz, D. G. (1999). Developmental neurobiology: Alternative ends for a familiar story? *Current biology*, 9(7), R251–253.
- Chusid, J. G. (1979). *Correlative neuroanatomy and functional neurology* (17th ed.). Los Altos, CA: Lange Medical Publications.
- Collins, M. J. (1989). Differential diagnosis of aphasic syndromes and apraxia of speech. In Square-Storer (Ed.), *Acquired apraxia of speech in aphasic adults* (pp. 87–114). London: Taylor and Francis.
- Corkin, S. (2002). What's new with the amnesic patient H.M.? *Nature Reviews Neuroscience*, 3(2), 153–160.
- Cotman, C. W., & McGaugh, J. L. (1980). Behavioral neuroscience. New York: Academic Press.
- Crary, M. A. (1993). *Developmental motor speech disorders*. San Diego, CA: Singular Publishing Group.
- Darley, F. L., Aronson, A. E., & Brown, J. R. (1975). *Motor speech disorders*. Philadelphia: W. B. Saunders.
- Dronkers, N. F. (1996). A new brain region for coordinating speech articulation. *Nature*, *384*, 159–161.
- Duffy, J. R. (2005). Motor speech disorders (2nd ed.). St. Louis, MO: Mosby.
- Dworkin, J. P. (1994). *Motor speech disorders: A treatment guide*. St. Louis, MO: C. V. Mosby.

- Edvinsson, L., & Krause, D. N. (2002). Cerebral blood flow and metabolism. Philadelphia: Lippincott/Williams & Wilkins.
- Filskov, S. B., & Boll, T. J. (1981). Handbook of clinical neuropsychology. New York: John Wiley & Sons.
- Fiorentino, M. R. (1973). Reflex testing methods for evaluating CNS development. Springfield, IL; Charles Thomas Publishers.
- Ganong, W. F. (1981). Review of medical physiology. Los Altos, CA: Lange Medical Publications.
- Gelfand, S. A. (1990). Hearing. New York: Marcel Dekker.
- Gelfand, S. A. (2001). Essentials of audiology (2nd ed.). New York: Thieme Medical Publishers.
- Ghez, C. (1991). Voluntary movement. In E. R. Kandel, J. H. Schwartz, & T. M. Jessell (Eds.), Principles of neural science (3rd ed., pp. 609-625). Norwalk, CT: Appleton & Lange.
- Gilman, S., & Winans, S. S. (1982). Manter and Gatz's essentials of clinical neuroanatomy and neurophysiology. Philadelphia: F. A. Davis.
- Gilroy, J. (2000). Basic neurology (3rd ed.). New York: McGraw-Hill.
- Gray, H., Bannister, L. H., Berry, M. M., & Williams, P. L. (Eds.). (1995). Gray's anatomy. London: Churchill Livingstone.
- Hubel, D. H. (1979). The visual cortex of normal and deprived monkeys. Scientific American, 67, 532-543.
- Kandel, E. R. (1991). Brain and behavior. In E. R. Kandel, J. H. Schwartz, & T. M. Jessell (Eds.), *Principles of neural science* (3rd ed., pp. 5–17). Norfolk, CT: Appleton & Lange.
- Kandel, E. R., Schwartz, J. H., & Jessell, T. M. (2000). Principles of neural science (4th ed.). New York: McGraw-Hill.
- Kandel, E. R., Siegelbaum, S. A., & Schwartz, J. H. (1991). Synaptic transmission. In E. R. Kandel, J. H. Schwartz, & T. M. Jessell (Eds.), Principles of neural science (3rd ed., pp. 1-1135). Norwalk, CT: Appleton & Lange.
- Kanwisher, N., McDermott, J., & Chun, M. M. (1997). The fusiform face area: A module in human extrastriate cortex specialized for face perception. Journal of Neuroscience, 17(11), 4302-4311.
- Kaufman, D. M. (2000). Clinical neurology for psychiatrists (5th ed.). Philadelphia: W. B. Saunders.
- Kelly, J. P. (1991). The neural basis of perception and movement. In E. R. Kandel, J. H. Schwartz, & T. M. Jessell (Eds.), Principles of neural science (3rd ed., pp. 792-803). Norwalk, CT: Appleton & Lange.
- Kuehn, D. P., Lemme, M. L., & Baumgartner, J. M. (1989). Neural bases of speech, hearing, and language. Boston: College-Hill Press.
- Kupferman, I. (1991). Localization of higher cognitive and affective functions: The association cortices. In E. R. Kandel, J. H. Schwartz, & T. M. Jessell (Eds.), Principles of neural science (3rd ed., pp. 823-838). Norwalk, CT: Appleton &
- Lutz, A., Greischar, L. L., Rawlings, N. B., Ricard, M., & Davidson, R. J. (2004). Long term meditators self-induce high amplitude gamma synchrony during practice. Proceedings of the National Academy of Science, 101(46), 16369-16373.
- Mackay, L. E., Chapman, P. E., & Morgan, A. S. (1997). Maximizing brain injury recovery. Gaithersburg, MD: Aspen Publishers.
- Mayeux, R., & Kandel, E. R. (1991). Disorders of language: The aphasias. In E. R. Kandel, J. H. Schwartz, & T. M. Jessell (Eds.), Principles of neural science (3rd ed., pp. 839-851). Norwalk, CT: Appleton & Lange.

- McKay, L. C., Janczewski, W. A., & Feldman, J. L. (2005). Sleep-disordered breathing after targeted ablation of preBotzinger complex neurons. Nature Neuroscience, 8, 1142-1144.
- Møller, A. R. (2003). Sensory systems: Anatomy and physiology. New York: Academic Press.
- Myers, P. (1999). Right hemisphere damage. San Diego, CA: Singular Publishing Group. Naqvi N. H., Rudrauf, D., Damasio, H., & Bechara, A. (2007). Damage to the insula disrupts addiction to cigarette smoking. Science, 315(5811), 531-534.
- Netter, F. H. (1983). The CIBA collection of medical illustrations. Vol. 1. Nervous system. Part I. Anatomy and physiology. West Caldwell, NJ: CIBA Pharmaceutical.
- Netter, F. H. (1983). The CIBA collection of medical illustrations. Vol. 1. Nervous system. Part II. Neurologic and neuromuscular disorders. West Caldwell, NJ: CIBA Pharmaceutical Company.
- Noback, C. R., Demarest, R. J., & Strominger, N. L. (1991). The human nervous system. Philadelphia: Lea & Febiger.
- Noback, C. R., Demarest, R. J., & Strominger, N. L. (1991). The nervous system: Introduction and review. Philadelphia: Williams & Wilkins.
- Nolte, J. (1993). The human brain. St. Louis, MO: Mosby Year Book.
- Penfield, W., & Roberts, L. (1959). Speech and brain-mechanisms. Princeton, NJ: Princeton University Press.
- Poritsky, R. (1992). Neuroanatomy: A functional atlas of parts and pathways. St. Louis, MO: Mosby Year Book.
- Raymond, J. L., Lisberger, S. G., & Mauk, M. D. (1996). The cerebellum: A neuronal learning machine. Science. 272, 1126-1131,
- Schuell, H., Jenkins, J., & Jiménes-Pabon, E. (1964). Aphasia in adults: Diagnosis, prognosis, and therapy. New York: Hoeber.
- Square-Storer, P., & Roy, E. A. (1989). The apraxias: Commonalities and distinctions. In P. Square-Storer (Ed.), Acquired apraxia of speech in aphasic adults (pp. 20-63). London: Taylor and Francis.
- Treadway, M. T., McGarvey, M., Quinn, B. T., Dusek, J. A., Benson, H., Rauch, S. L., et al. (2005). Meditation experience is associated with increased cortical thickness. NeuroReport, 16(17), 1893-1897.
- Tsao, D. Y., Freiwald, W. A., Tootell, R. B. H., & Livingstone, M. S. (2006). A cortical region consisting entirely of face-selective cells. Science, 311, 670-674.
- Twietmeyer, A., & McCracken, T. (1992). Coloring guide to regional human anatomy. Philadelphia: Lea & Febiger.
- Webster, D. B. (1999). Neuroscience of communication (2nd ed.). San Diego, CA: Singular Publishing Group.
- Whittle, S., Yap, M. B., Yücel, M., Fornito, A., Simmons, J. G., Barrett, A., et al. (2008). Prefrontal and amygdala volumes are related to adolescents' affective behaviors during parent-adolescent interactions. Proceedings of the National Academy of Science USA, 105(9), 3652-3657.
- Williams, P., & Warrick, R. (1980). Gray's anatomy (36th British ed.). Philadelphia: W. B. Saunders.
- Winans, S. S., Gilman, S., Manter, J. T., & Gatz, A. J. (2002). Manter and Gatz's essentials of clinical neuroanatomy and neurophysiology (10th ed.). Philadelphia: F. A. Davis.
- Wood, P. J., & Criss, W. R. (1975). Normal and abnormal development of the human nervous system. Hagerstown, MD: Harper & Row.
- Yost, W. A., & Nielsen, D. W. (1977). Fundamentals of hearing. New York: Holt, Rinehart, and Winston.
- Zemlin, W. R. (1998). Speech and hearing science: Anatomy and physiology (4th ed.) Needham Heights, MA: Allyn & Bacon.

Appendix A Anatomical Terms



Anatomical position: Upright, palms forward, eyes directly ahead, feet together

Anterior: Toward the front of the body or subpart

Asthenia: Weakness

Bifurcation: A fork; split into two parts
Caudal: Toward the tail or coccyx

Central: Relative to the center of a structure

Cranial: Toward the head

Deep: Away from the surface

Distal: Further from the trunk or thorax; further from the attached end

Dorsal: Pertaining to the back of the body or the posterior surface

Extension: Straightening or moving out of the flexed position

External: Toward the exterior of a body

Flexion: The act of bending

Frontal plane: Divides the body into anterior and posterior halves

Horizontal plane: Divides the body or body part into upper and lower halves

Inferior:The lower point; nearer the feetInsertion:Distal attachment of a muscleInternal:Enclosed or on the interior

Lateral: Away from the midline of the body or subpart

Medial/mesial: Toward the midline of the body or subpart

Origin: Proximal attachment of a muscle
Palmar: Pertaining to the palm of the hand

Peripheral: Relative to the periphery or away from the center

Plantar: Pertaining to the sole of the foot

Posterior: Toward the back of the body or subpart **Prone:** Body in horizontal position with face down

Proximal: Closer to the trunk or thorax; nearer to the attached end

Radial: Pertaining to the radius bone

Sagittal plane: Divides the body or body part into right and left halves

Superficial: Near the surface

Superior: The upper point; nearer the head

Supine: Body in horizontal position with face up Ventral: Pertaining to the belly or anterior surface



Appendix BUseful Combining Forms

-a
abAway from

Toward
-algia
Pain

amphi- On both sides
an- Without; lack of

ana Up

angio- Blood vessels

Before anteantero-Before Away from apoarthr-A joint bi-Two blast-Germ brachy-Short brady-Slow

capit- Head, or toward the head end

-carpal Wrist -cele Tumor

cephalo- Head, or toward the head end

circum Around

-cle Implies something very small

com- With or together with With or together with

contra-Oppositecor-Heartcorp-Body

crus- Cross; leglike part Cross; leglike part

cryo- Cold

-cule Implies something very small
 -culum Diminutive form of a noun
 -culus Diminutive form of a noun

-cyte Cell

704 Appendix B

de-dextro-Right-dyniaPain

dys- Bad; with difficulty

e- Out from Out of

ecto- On the outer side; toward the surface

-ectomy Excision-emia Blood

endoentoToward the interior; within
Toward the interior; within
Upon or above something else
Upon or above something else

etio- Cause or origin

ex- Out of, toward the surface

extero- Aimed outward or nearer to the surface

extra-gen Producing
-genic Producing
hemiHalf

hypo- Above; increased, or too much of something Below; decreased, or too little of something

idio- Peculiar

-ilos Diminutive form of a noun

infra- Below inter- Between

intero- Aimed inward or farther from the surface

intra-Withinintro-Intoipsi-Sameiso-Equal

-itis Inflammation or irritation
-ium Diminutive form of a noun

Side latero-Thick lepto-White leuco-Left levomacro-Large medio-Middle megalo-Large meso-Middle

meta- After; mounted or built upon

micro- Small

mono-Single morph-Form

Pertaining to muscle mymyelo-Pertaining to spinal cord Pertaining to muscle myo-

naso-Nose neo-New Nerve neurooculo-Eye

Morbid condition of a part, often a tumor -oma

oro-Mouth ortho-Straight -osis Condition

A hardened or bony part, but not strictly osseo-

osteo-Bone Thick pachypalato-Palate

para Beside; partial

patho-Abnormal in some way

-pathy Disease Child pedped-Foot -penia Poverty

Through; passing through; before per

peri Around -phage **Eating** -phagia Eating

-pher-Bearing or carrying

-plasia Growth

-plastic Capable of being molded

-plasty Molding, forming

-poiesis Making poly-Many

After; behind postpostero-Behind

Before; in front of prepro-Before; in front of proto-Primitive; simple form

quadra-Four quadri-Four

-raphy Suturing or stitching re-Back or again; curved back retro-Backward, toward the rear

706 Appendix B

-rrhea A flowing
scirrhoscleroHard
-sclerosis Hardening
scolioCurved
semiHalf
sinistroLeft

somasomatoPertaining to the body
Pertaining to the body

steno-Narrowstrepto-Swiftsub-Under

sup-Under; moderatelysuper-Above; excessivelysupra-Above, uponsym-With or togethersyn-With or together

tachy--tarsal Swift; fast Ankle

telo- Far from, toward the extreme

tetra- Four -tomy Cutting

trans- Beyond or on the other side

tri- Three

-trophic Related to nourishment

-trophy Growth, usually by expanding

-tropy Implies seeking or heading for something

uni- One

Appendix C Muscles of Respiration

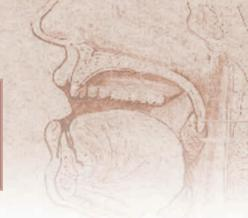

THORACIC MUSCLES OF INSPIRATION

Primary Inspiratory Muscle

Muscle: Diaphragm (sternal head, costal head, and vertebral head)

Origin: Xiphoid process of the sternum, the inferior margin of the rib cage (ribs 7

through 12), the corpus of L1, and the transverse processes of L1 through L5

Course: Up and medially

Insertion: Central tendon of diaphragm

Innervation: Phrenic nerve arising from cervical plexus of spinal nerves C3, C4, C5

Function: Depresses central tendon of diaphragm, enlarges vertical dimension of thorax,

distends abdomen

Accessory Thoracic Muscles of Inspiration

Muscle: External intercostal

Origin: Inferior surface of ribs 1 through 11

Course: Down and obliquely in

Insertion: Upper surface of rib immediately below

Innervation: Intercostal nerves: thoracic intercostal nerves arising from T1 through T6

and thoracoabdominal intercostal nerves from T7 through T11

Function: Elevates rib

Muscle: Internal Intercostal

Origin: Inferior margin of ribs 1 through 11

Course: Down and lateral

Insertion: Superior surface of the rib below

Innervation: Intercostal nerves: thoracic intercostal nerves arising from T2 through T6 and

thoracoabdominal intercostal nerves from T7 through T11

Function: Elevate ribs 1 through 11

708 Appendix C

Muscle: Levator costarum, brevis

Origin: Transverse processes of vertebrae C7 through T11

Course: Obliquely down and out Insertion: Tubercle of the rib below

Innervation: Dorsal rami (branches) of the intercostal nerves arising from spinal nerves

T2 through T12

Function: Elevates rib cage

Muscle: Levator costarum, longis

Origin: Transverse processes of T7 through T11

Course: Down and obliquely out

Insertion: Bypasses the rib below the point of origin, inserting instead into the next rib **Innervation:** Dorsal rami (branches) of the intercostal nerves arising from spinal nerves

T2 through T12

Function: Elevates rib cage

Muscle: Serratus posterior superior

Origin: Spinous processes of C7 and T1 through T3

Course: Down and laterally

Insertion: Just beyond the angles of ribs 2 through 5

Innervation: Ventral intercostal portion of spinal nerves T1 through T4 or T5

Function: Elevates ribs 2 through 5

Erector spinae (sacrospinal muscles). Consists of 3 major types: lateral (iliocostocervicalis), intermediate (longissimus), and medial (spinalis). Each of these heads is further subdivided.

Lateral (iliocostocervicalis) bundle: Subdivided into Iliocostalis lumborum, iliocostalis thoracis, and iliocostalis cervicis.

Muscle: Iliocostalis lumborum of the lateral (iliocostocervicalis) bundle

Origin: Sacral crest, L1 through L5, T11 through T12

Course: Up

Insertion: Angles of ribs 6 through 12

Innervation: Dorsal rami of lower cervical nerves and thoracic and lumbar nerves

Function: Stabilizes and moves vertebral column

Muscle: Iliocostalis thoracis of the lateral (iliocostocervicalis) bundle

Origin: Ribs 6 through 12

Course: Up

Insertion: Ribs 1 through 6 and C7 vertebra

Innervation: Dorsal rami of lower cervical nerves and thoracic and lumbar nerves

Function: Stabilizes and moves vertebral column

Muscle: Iliocostalis cervicis of the lateral (iliocostocervicalis) bundle

Origin: Ribs 3 through 6

Course: Up

Insertion: C4 through C6 vertebrae

Dorsal rami of lower cervical nerves and thoracic and lumbar nerves **Innervation:**

Function: Stabilizes and moves vertebral column

Intermediate (longissiumus) bundle: Subdivided into longissimus thoracis, longissimus cervicis, and longissimus capitis.

Muscle: Longissimus thoracis of the intermediate (longissiumus) bundle

Origin: L1 through L5 transverse processes and thoracolumbar fascia

Course: Up

Insertion: T1 through T12 vertebrae, transverse processes and ribs 3 through 12 Innervation: Dorsal rami of lower cervical nerves and thoracic and lumbar nerves

Function: Stabilizes and moves vertebral column

Muscle: Longissimus cervicis of the intermediate (longissiumus) bundle

T1 through T5 vertebrae Origin:

Course: Up

Insertion: C2 through C6 vertebrae, transverse processes

Innervation: Dorsal rami of lower cervical nerves and thoracic and lumbar nerves.

Function: Stabilizes and moves vertebral column

Muscle: Longissimus capitis of the intermediate (longissiumus) bundle

Origin: C1 through C5 vertebrae

Course: Up

Insertion: Posterior mastoid process of temporal bone

Innervation: Dorsal rami of lower cervical nerves and thoracic and lumbar nerves

Function: Stabilizes and moves vertebral column

Medial (spinalis) bundle: Subdivided into three muscles: Spinalis thoracis, spinalis cervicis, and spinalis capitis.

Muscle: Spinalis thoracis of the medial (spinalis) bundle

Origin: T11 and T12, L1 through L3 vertebrae

Course: Up

Insertion: T1 through T8

Innervation: Dorsal rami of lower cervical nerves and thoracic and lumbar nerves

Function: Stabilizes and moves vertebral column

710 Appendix C

Muscle: Spinalis cervicis of the medial (spinalis) bundle

Origin: Nuchal ligament and C7 vertebra

Course: Up

Insertion: C2 vertebra

Innervation: Dorsal rami of lower cervical nerves and thoracic and lumbar nerves

Function: Stabilizes and moves vertebral column

Muscle: Spinalis capitis of the medial (spinalis) bundle

Origin: T1 through T6, C4 through C7

Course: Up

Insertion: Nuchal line of skull

Innervation: Dorsal rami of lower cervical nerves and thoracic and lumbar nerves

Function: Stabilizes and moves vertebral column

Accessory Muscles of Neck

Muscle: Sternocleidomastoid

Origin: Mastoid process of the temporal bone

Course: Down

Insertion: Superior manubrium sterni; clavicle

Innervation: XI accessory, spinal branch arising from spinal cord in the regions of C2

through C4 or C5

Function: Elevates sternum and, by association, rib cage

Muscle: Scalenus anterior

Origin: Transverse processes of vertebrae C3 through C6

Course: Down

Insertion: Superior surface of rib 1

Innervation: C4 through C6 **Function:** Elevates rib 1

Muscle: Scalenus medius

Origin: Transverse processes of vertebrae C2 through C7

Course: Down

Insertion: Superior surface of the first rib

Innervation: Cervical plexus derived from C3 and C4 and spinal nerves C5 through C8

Function: Elevates rib 1

Muscle: Scalenus posterior

Origin: Transverse processes of C5 through C7

Course: Down Insertion: Second rib

Innervation: Spinal nerves C5 through C8

Function: Elevates rib 2

Muscles of Upper Arm and Shoulder

Muscle: **Pectoralis maior**

Origin: Sternal head: length of the sternum at costal cartilages; clavicular head:

anterior clavicle

Course: Fans laterally, converging at humerus

Insertion: Greater tubercle of humerus

Innervation: Superior branch brachial plexus (spinal nerves C5 through C8 and T1)

Function: Elevates sternum, and subsequently increases transverse dimension of rib cage

Muscle: **Pectoralis minor**

Origin: Anterior surface of ribs 2 through 5 near the chondral margin

Course: Up and laterally

Insertion: Coracoid process of scapula

Innervation: Superior branch of the brachial plexus (spinal nerves C4 through C7 and T1)

Function: Increases transverse dimension of rib cage

Muscle: **Serratus anterior**

Origin: Ribs 1 through 9, lateral surface of the thorax

Course: Up and back

Insertion: Inner vertebral border of scapula

Innervation: Brachial plexus, long thoracic nerve from C5 through C7

Function: Elevates ribs 1 through 9

Muscle: Subclavius

Origin: Inferior surface of the clavicle

Course: Oblique and medial

Insertion: Superior surface of rib 1 at chondral margin

Innervation: Brachial plexus, lateral branch, from fifth and sixth spinal nerves

Function: Elevates rib 1

Muscle: **Levator scapulae**

Origin: Transverse processes of C1 through C4

Course: Down

Insertion: Medial border of scapula

Innervation: C3 through C5 of cervical plexus **Function:** Neck support, elevates scapula

Muscle: **Rhomboideus major**

Origin: Spinous processes of T2 through T5

Course: Down and laterally in

Insertion: Scapula

Innervation: Spinal C5 from the dorsal scapular nerve of upper root of brachial plexus

Function: Stabilizes shoulder girdle

712 Appendix C

Muscle: Rhomboideus minor

Origin: Spinous processes of C7 and T1

Course: Down and laterally in Insertion: Medial border of scapula

Innervation: Spinal C5 from the dorsal scapular nerve of upper root of brachial plexus

Function: Stabilizes shoulder girdle

Muscle: Trapezius

Origin: Spinous processes of C2 to T12

Course: Fans laterally

Insertion: Acromion of scapula and superior surface of clavicle

Innervation: XI accessory, spinal branch arising from spinal cord in the regions

of C2 through C4 or C5

Function: Elongates neck, controls head

Thoracic Muscles of Expiration

Muscle: Internal intercostal

Origin: Inferior margin of ribs 1 through 11

Course: Down and laterally

Insertion: Superior surface of rib below

Innervation: Intercostal nerves: thoracic intercostal nerves arising from T2 through T6

and thoracoabdominal intercostal nerves from T7 through T11

Function: Depresses ribs 1 through 11

Muscle: Innermost intercostal

Origin: Superior margin of ribs 1 through 11; sparse or absent in superior thorax

Course: Down and laterally

Insertion: Superior surface of rib below

Innervation: Intercostal nerves: thoracic intercostal nerves arising from T2 through T6

and thoracoabdominal intercostal nerves from T7 through T11

Function: Depresses ribs 1 through 11

Muscle: Transversus thoracis

Origin: Inner thoracic lateral margin of the sternum

Course: Laterally

Insertion: Inner chondral surface of ribs 2 through 6

Innervation: Thoracic intercostal nerves and thoracoabdominal intercostal nerves and

subcostal nerves derived from T2 through T6 spinal nerves

Function: Depresses rib cage

Posterior Thoracic Muscles

Muscle: Subcostal

Origin: Inner posterior thorax; sparse in the upper thorax; from inner surface of rib

near angle

Course: Down and lateral

Insertion: Inner surface of second or third rib below

Innervation: Intercostal nerves of thorax, arising from the ventral rami of the spinal nerves

Function: Depresses thorax

Muscle: Serratus posterior inferior

Origin: Spinous processes of T11, T12, L1 through L3

Course: Up and lateral

Insertion: Lower margin of ribs 7 through 12

Innervation: Intercostal nerves from T9 through T11 and subcostal nerve from T12 **Function:** Contraction tends to pull rib cage down, supporting expiratory effort

ABDOMINAL MUSCLES OF EXPIRATION

Anterolateral Abdominal Muscles

Transversus abdominis Muscle:

Posterior abdominal wall at the vertebral column via the thoracolumbar fascia Origin:

of the abdominal aponeurosis

Course: Lateral

Insertion: Transversus abdominis aponeurosis and inner surface of ribs 6 through 12,

interdigitating at that point with the fibers of the diaphragm; inferior-most

attachment is at the pubis

Innervation: Thoracic and lumbar nerves from the lower spinal intercostal nerves (derived

from T7 to T12) and first lumbar nerve, iliohypogastric and ilioinguinal

branches

Function: Compresses abdomen

Muscle: **Internal oblique abdominis** Inguinal ligament and iliac crest **Origin:**

Course: Fans medially

Insertion: Cartilaginous portion of lower ribs and the portion of the abdominal

aponeurosis lateral to the rectus abdominis

Innervation: Thoracic and lumbar nerves from the lower spinal intercostal nerves (derived

from T7 to T12) and first lumbar nerve, iliohypogastric and ilioinguinal

branches

Function: Rotates trunk, flexes trunk, compresses abdomen

714 Appendix C

Muscle: External oblique abdominis

Origin: Osseous portion of the lower seven ribs

Course: Fans downward

Insertion: Iliac crest, inguinal ligament, and abdominal aponeurosis lateral to rectus

abdominis

Innervation: Thoracoabdominal nerve arising from T7 through T11 and subcostal nerve

from T12

Function: Bilateral contraction flexes vertebral column and compresses abdomen;

unilateral contraction results in trunk rotation

Muscle: Rectus abdominis

Origin: Originates as four or five segments at pubis inferiorly

Course: Up to segment border

Insertion: Xiphoid process of sternum and the cartilage of ribs 5 through 7, lower ribs
Innervation: T7 through T11 intercostal nerves (thoracoabdominal) subcostal nerve

from T12 (T7 supplies upper segment, T8 supplies the second, T9 supplies

remainder)

Function: Flexion of vertebral column

Posterior Abdominal Muscles

Muscle: Ouadratus lumborum

Origin: Iliac crest
Course: Fans up and in

Insertion: Transverse processes of the lumbar vertebrae and inferior border of rib 12

Innervation: Thoracic nerve T12 and L1 through L4 lumbar nerves

Function: Bilateral contraction fixes the abdominal wall in support of abdominal

compression

MUSCLES OF UPPER LIMB

Muscle: Latissimus dorsi

Origin: Lumbar, sacral, and lower thoracic vertebrae

Course: Fans up Insertion: Humerus

Innervation: Brachial plexus, posterior branch; fibers from the regions C6 through C8 form

the long subscapular nerve

Function: For respiration, stabilizes posterior abdominal wall for expiration

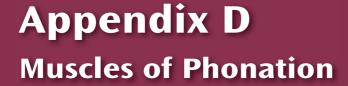

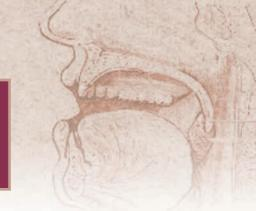

INTRINSIC LARYNGEAL MUSCLES

Muscle: Aryepiglotticus muscle

Origin: Continuation of the oblique arytenoid muscle from the arytenoid apex

Course: Back and up as muscular component of aryepiglottic fold

Insertion: Lateral epiglottis

Innervation:X vagus recurrent laryngeal nerveFunction:Constricts laryngeal opening

Muscle: Lateral cricoarytenoid

Origin: Superior-lateral surface of the cricoid cartilage

Course: Up and back

Insertion:Muscular process of the arytenoidInnervation:X vagus, recurrent laryngeal nerve

Function: Adducts vocal folds, increases medial compression

Muscle: Transverse arytenoid

Origin: Lateral margin of the posterior arytenoid

Course: Laterally

Insertion: Lateral margin of posterior surface, opposite arytenoid

Innervation: X vagus, recurrent laryngeal nerve

Function: Adducts vocal folds

Muscle: Oblique arytenoid

Origin: Posterior base of the muscular processes

Course: Obliquely up

Insertion:Apex of the opposite arytenoidInnervation:X vagus, recurrent laryngeal nerve

Function: Pulls the apex medially

Muscle: Posterior cricoarytenoid
Origin: Posterior cricoid lamina

Course: Superiorly

Insertion: Posterior aspect of the muscular process of arytenoid cartilage

Innervation: X vagus, recurrent laryngeal nerve

Function: Abducts vocal folds

716 Appendix D

Muscle: Cricothyroid

Origin: Pars recta: anterior surface of the cricoid cartilage beneath the arch; Pars

oblique: cricoid cartilage lateral to the pars recta

Course: Pars recta: up and out; Pars oblique: obliquely up Insertion: Pars recta: lower surface of the thyroid lamina

Pars oblique: thyroid cartilage between laminae and inferior horns

Innervation: External branch of superior laryngeal nerve of X vagus **Function:** Depresses thyroid relative to cricoid, tenses vocal folds

Muscle: Thyrovocalis (medial thyroarytenoid)
Origin: Inner surface of thyroid cartilage near notch

Course: Back

Insertion: Lateral surface of the arytenoid vocal process

Innervation: X vagus, recurrent laryngeal nerve

Function: Tenses vocal folds

Muscle: Thyromuscularis (lateral thyroarytenoid)

Origin: Inner surface of the thyroid cartilage near the notch

Course: Back

Insertion: Base of arytenoid cartilage and muscular process

Innervation: X vagus, recurrent laryngeal nerve

Function: Relaxes vocal folds

Muscle: Superior thyroarytenoid

Origin: Inner surface of the thyroid cartilage near the angle

Course: Back

Insertion: Muscular process of arytenoid
Innervation: X vagus, recurrent laryngeal nerve

Function: Relaxes vocal folds

EXTRINSIC LARYNGEAL, INFRAHYOID, AND SUPRAHYOID MUSCLES

Hyoid and Laryngeal Elevators

Muscle: Digastricus, anterior and posterior

Origin: Anterior: inner surface of the mandible, near symphysis; Posterior: mastoid

process of the temporal bone

Course: Medial and down

Insertion: Hyoid, by means of intermediate tendon

Innervation: Anterior: V trigeminal nerve, mandibular branch, via the mylohyoid branch of

the inferior alveolar nerve; Posterior: VII, digastric branch

Function: Anterior belly: draws hyoid up and forward; Posterior belly: draws hyoid up

and back; together: elevate hyoid

Muscle: Stylohyoid

Origin: Styloid process of the temporal bone

Course: Medially down **Insertion:** Corpus hyoid

Innervation: Motor branch of the VII facial nerve **Function:** Elevates and retracts hyoid bone

Muscle: Mylohyoid

Origin: Mylohyoid line, inner surface of the mandible Course: Fanlike to median fibrous raphe and hyoid

Insertion: Corpus of hyoid

Innervation: Alveolar nerve, V trigeminal, mandibular branch

Function: Elevates hyoid or depresses mandible

Muscle: Geniohyoid

Origin: Mental spines, inner surface of the mandible

Course: Back and down **Insertion:** Corpus, hyoid bone

Innervation: XII hypoglossal nerve and C1 spinal nerve **Function:** Elevates hyoid bone, depresses mandible

Muscle: Hyoglossus

Origin: Hyoid bone, greater cornu, and corpus

Course: Down

Insertion: Side of tongue

Innervation: Motor branch of the XII hypoglossal **Function:** Elevates hyoid; depresses tongue

Muscle: Genioglossus

Origin: Mental spines, inner surface of mandible

Course: Up, back, and down **Insertion:** Tongue and corpus hyoid

Innervation: Motor branch of XII hypoglossal

Function: Elevates hyoid

Muscle: Thyropharyngeus of inferior pharyngeal constrictor

Origin: Thyroid lamina and inferior cornu

Course: Up and medially

Insertion: Posterior pharyngeal raphe

Innervation: X vagus, recurrent laryngeal nerve (external laryngeal branch) and superior

laryngeal nerve (pharyngeal branch), and XI accessory

Function: Constricts pharynx; elevates larynx

Hyoid and Laryngeal Depressors

Muscle: Sternohyoid

Origin: Manubrium sterni and clavicle

Course: Up

Insertion: Inferior margin of hyoid corpus

Innervation: Ansa cervicalis from spinal C1 through C3

Function: Depresses hyoid

Muscle: Sternothyroid

Origin: Manubrium sterni and first costal cartilage

Course: Up and out

Insertion: Oblique line, thyroid cartilage

Innervation: XII hypoglossal and spinal nerves C1 and C2

Function: Depresses thyroid cartilage

Muscle: Thyrohyoid

Origin: Oblique line, thyroid cartilage

Course: Up

Insertion: Greater cornu, hyoid

Innervation: XII hypoglossal nerve and fibers from spinal C1

Function: Depresses hyoid or elevates larynx

Muscle: Omohyoid, superior and inferior heads

Origin: Superior: intermediate tendon; Inferior: upper border, scapula

Course: Superior: down; Inferior: up and medially

Insertion: Superior: lower border, hyoid; Inferior: intermediate tendon

Innervation: Superior belly: superior ramus of ansa cervicalis from C1; Inferior belly: ansa

cervicalis, spinal C2 and C3

Function: Depresses hyoid

Appendix EMuscles of Face, Soft Palate, and Pharynx

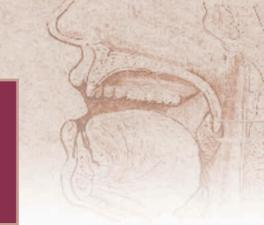

FACIAL MUSCLES

Muscle: Risorius

Origin: Posterior region of the face along the fascia of the masseter

Course: Forward

Insertion:Orbicularis oris at corners of mouthInnervation:Buccal branch of the VII facial nerve

Function: Retracts lips at the corners

Muscle: Buccinator

Origin: Pterygomandibular ligament

Course: Forward

Insertion: Orbicularis oris at corners of mouth Innervation: Buccal branch of the VII facial nerve

Function: Moves food onto the grinding surfaces of the molars; constricts oropharynx

Muscle: Levator labii superioris

Origin: Infraorbital margin of the maxilla
Course: Down and in to the upper lip
Insertion: Mid-lateral region of the upper lip
Innervation: Buccal branches of the VII facial nerve

Function: Elevates upper lip

Muscle: Levator anguli oris
Origin: Canine fossa of maxilla

Course: Down

Insertion: Corners of upper and lower lips

Innervation: Superior buccal branches of VII facial nerve Function: Draws corner of mouth up and medially

720 Appendix E

Muscle: Zygomatic minor

Origin: Facial surface of the zygomatic bone

Course: Downward

Insertion: Mid-lateral region of upper lip

Innervation: Buccal branches of the VII facial nerve

Function: Elevates upper lip

Muscle: Levator labii alaeque nasi superioris

Origin: Frontal process of the maxilla

Course: Vertically along the lateral margin of the nose

Insertion: Mid-lateral region of the upper lip
Innervation: Buccal branches of the VII facial nerve

Function: Elevates upper lip

Muscle: Zygomatic major (zygomaticus)

Origin: Lateral to the zygomatic minor on the zygomatic bone

Course: Obliquely down

Insertion: Corner of the orbicularis oris

Innervation: Buccal branches of the VII facial nerve **Function:** Elevates and retracts angle of mouth

Muscle: Depressor labii inferioris
Origin: Mandible at the oblique line

Course: Up and in Insertion: Lower lip

Innervation: Mandibular marginal branch of facial nerve **Function:** Dilates orifice by pulling lip down and out

Muscle: Depressor anguli oris (triangularis)

Origin: Lateral margins of mandible on the oblique line

Course: Fans up

Insertion: Orbicularis oris and upper lip at corner

Innervation: Mandibular marginal branch of the facial nerve

Function: Depresses corners of mouth and helps to compress upper lip against lower lip

Muscle: Mentalis

Origin: Region of the incisive fossa of the mandible

Course: Down

Insertion: Skin of the chin below

Innervation: Mandibular marginal branch of the facial nerveFunction: Elevates and wrinkles chin and pulls lower lip out

Muscle: **Orbicularis oris inferior and superior**

Origin: Corner of lips Course: Laterally within lips **Insertion:** Opposite corner of lips

Innervation: VII facial nerve

Function: Constricts oral opening

Muscle: **Platysma**

Origin: Fascia overlaying pectoralis major and deltoid

Course: Up

Insertion: Corner of the mouth, region below the symphysis mente, lower margin

of the mandible, and skin near the masseter

Innervation: Cervical branch of the VII facial nerve

Function: Depresses mandible

Intrinsic Tongue Muscles

Muscle: Superior longitudinal

Origin: Fibrous submucous layer near the epiglottis, the hyoid, and from the median

fibrous septum

Course: Fans forward and outward

Insertion: Lateral margins of the tongue and region of apex

Innervation: XII hypoglossal nerve

Function: Elevates, assists in retraction of, or deviates tip of tongue

Muscle: **Inferior longitudinal**

Origin: Root of the tongue and corpus hyoid

Course: Forward

Insertion: Apex of the tongue **Innervation:** XII hypoglossal nerve

Function: Pulls tip of the tongue downward, assists in retraction, deviates tongue

Muscle: **Transverse**

Origin: Median fibrous septum

Course: Laterally

Insertion: Side of the tongue in the submucous tissue

Innervation: XII hypoglossal nerve **Function:** Narrows tongue

Muscle: Vertical

Origin: Base of the tongue

Course: Vertically

Insertion: Membranous cover Innervation: XII hypoglossal nerve

Function: Pulls tongue down into floor of mouth

Extrinsic Tongue Muscles

Muscle: Genioglossus

Origin: Inner mandibular surface at the symphysis

Course: Fans up, back, and forward

Insertion: Tip and dorsum of tongue and corpus hyoid

Innervation: XII hypoglossal nerve

Function: Anterior fibers retract tongue; posterior fibers protrude tongue;

together, anterior and posterior fibers depress tongue

Muscle: Hyoglossus

Origin: Length of the greater cornu and lateral body of hyoid

Course: Upward

Insertion: Sides of tongue between styloglossus and inferior

longitudinal muscles

Innervation: XII hypoglossal nerve
Function: Pulls sides of tongue down

Muscle: Styloglossus

Origin: Anterolateral margin of the styloid process

Course: Forward and down

Insertion:Inferior sides of the tongueInnervation:XII hypoglossal nerveFunction:Draws tongue back and up

Muscle: Chondroglossus

Origin: Lesser cornu hyoid and corpus

Course: Up

Insertion: Interdigitates with intrinsic muscles of the tongue medial to the point

of insertion of hyoglossus

Innervation:XII hypoglossal nerveFunction:Depresses tongue

Muscle: Palatoglossus (glossopalatine)
Origin: Anterolateral palatal aponeurosis

Course: Down

Insertion: Sides of posterior tongue

Innervation: Pharyngeal plexus form the XI accessory

and X vagus nerves

Function: Elevates tongue or depresses soft palate

Mandibular Elevators and Depressors

Muscle: Masseter Origin: Zygomatic arch

Course: Down

Insertion: Ramus of the mandible and coronoid process

Innervation: Anterior trunk of mandibular nerve arising from the V trigeminal

Function: Elevates mandible

Muscle: **Temporalis**

Origin: Temporal fossa of the temporal and parietal bones

Course: Converging downward and forward, through the zygomatic arch

Insertion: Coronoid process and ramus

Innervation: Temporal branches arising from the mandibular nerve of V trigeminal

Function: Elevates mandible and draws it back if protruded

Muscle: Medial pterygoid (internal pterygoid)

Origin: Medial pterygoid plate and fossa

Course: Down and back Insertion: Mandibular ramus

Innervation: Mandibular division of the V trigeminal nerve

Function: Elevates mandible

Muscle: Lateral pterygoid (external pterygoid)

Origin: Lateral pterygoid plate and greater wing of sphenoid

Course: Back

Insertion: Pterygoid fovea of the mandible

Innervation: Mandibular branch of the V trigeminal nerve

Function: Protrudes mandible

Muscle: Digastricus, anterior belly

Origin: Inner surface of mandible at the digastricus fossa, near the symphysis

Course: Medially and down

Insertion: Intermediate tendon to juncture of hyoid corpus and greater cornu Innervation: Mandibular branch of V trigeminal nerve via the mylohyoid branch

of the inferior alveolar nerve

Function: Pulls hyoid forward; depresses mandible if in conjunction with digastricus

posterior

Muscle: Digastricus, posterior belly

Origin: Mastoid process of the temporal bone

Course: Medially and down

Insertion: Intermediate tendon to juncture of hyoid corpus and greater cornu

Innervation: Digastric branch of the VII facial nerve

Function: Pulls hyoid back; depresses mandible if in conjunction with anterior digastricus

724 Appendix E

Muscle: Mylohyoid

Origin: Mylohyoid line, inner mandible

Course: Back and down

Insertion: Median fibrous raphe inferior to hyoid

Innervation: Alveolar nerve, arising from the V trigeminal nerve, mandibular branch

Function: Depresses mandible

Muscle: Geniohyoid

Origin: Mental spines of the mandible

Course: Medially Insertion: Corpus hyoid

Innervation: XII hypoglossal nerve and C1 spinal nerve

Function: Depresses mandible

MUSCLES OF THE VELUM

Muscle: Levator veli palatini (levator palati)

Origin: Apex of the petrous portion of temporal bone and medial wall

of the Eustachian tube cartilage

Course: Down and forward

Insertion: Palatal aponeurosis of soft palate, lateral to musculus uvulae **Innervation:** Pharyngeal plexus from XI accessory and X vagus nerves

Function: Elevates and retracts posterior velum

Muscle: Musculus uvulae

Origin: Posterior nasal spines of the palatine bones and palatal aponeurosis

Course: Runs the length of soft palate

Insertion: Mucous membrane cover of the velum

Innervation: Pharyngeal plexus of XI accessory and X vagus nerves

Function: Shortens soft palate

Muscle: Tensor veli palatini (tensor veli palati)

Origin: Scaphoid fossa of sphenoid, sphenoid spine, and lateral Eustachian tube wall Course:

Down, terminates in tendon that passes around pterygoid hamulus, then

is directed medially

Insertion: Palatal aponeurosis

Innervation: Mandibular nerve of V trigeminal

Function: Dilates Eustachian tube

Muscle: **Palatoglossus**

Origin: Anterolateral palatal aponeurosis

Course: Down

Insertion: Sides of posterior tongue

Innervation: Pharyngeal plexus from XI accessory and X vagus nerves

Function: Elevates tongue or depresses soft palate Muscle: **Palatopharyngeus**

Origin: Anterior hard palate midline of the soft palate

Course: Laterally and down

Insertion: Posterior margin of thyroid cartilage

Innervation: Pharyngeal plexus from XI accessory and pharyngeal branch of X vagus nerve

Function: Narrows pharynx; lowers soft palate

MUSCLES OF PHARYNX

Muscle: Superior pharyngeal constrictor

Origin: Pterygomandibular raphe

Course: Posteriorly

Insertion: Median raphe of pharyngeal aponeurosis

Innervation: XI accessory nerve and X vagus via pharyngeal plexus

Function: Pulls pharyngeal wall forward and constricts pharyngeal diameter

Muscle: Middle pharyngeal constrictor

Origin: Horns of the hyoid and stylohyoid ligament

Course: Up and back

Insertion: Median pharyngeal raphe

Innervation: XI accessory nerve and X vagus via pharyngeal plexus

Function: Narrows diameter of pharynx

Muscle: Inferior pharyngeal constrictor: cricopharyngeus

Origin: Cricoid cartilage

Course: Back

Insertion: Orifice of esophagus

Innervation: XI accessory nerve and X vagus, recurrent laryngeal nerve,

via pharyngeal plexus

Function: Constricts superior orifice of esophagus

Muscle: Inferior pharyngeal constrictor: thyropharyngeus muscle

Origin: Oblique line of the thyroid lamina

Course: Up and back

Insertion: Median pharyngeal raphe

Innervation: XI accessory nerve and X vagus via pharyngeal plexus

Function: Reduces diameter of lower pharynx

Muscle: Salpingopharyngeus

Origin: Lower margin of the Eustachian tube

Course: Down

Insertion: Converges with palatopharyngeus

Innervation: X vagus and XI spinal accessory nerve via the pharyngeal plexus

Function: Elevates lateral pharyngeal wall

726 Appendix E

Muscle:StylopharyngeusOrigin:Styloid process

Course: Down

Insertion: Pharyngeal constrictors and posterior thyroid cartilage

Innervation: Muscular branch of IX glossophyarngeal nerve

Function: Elevates and opens pharynx

Appendix F Sensors

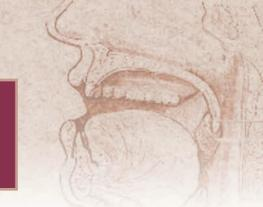

GENERAL CLASSES

Interoceptors: Monitor events within the body (e.g., distention of stomach, blood pH)

Exteroceptors: Respond to stimuli outside the body (touch, hearing, vision)

Proprioceptors: Monitor change in body position or position of its parts (body position sense)

(e.g., muscle and joint sensors, vestibular sensation)

SPECIFIC TYPES

Teloreceptors: Respond to intangible stimuli (hearing, vision)

Contact receptors: Respond to tangible stimuli (e.g., tactile, pain, deep and light pressure,

temperature)

Chemoreceptors: Respond to chemical change (smell, taste, pH, etc.)

Photoreceptors: Respond to light changes (vision)

Thermoreceptors: Respond to heat

Mechanoreceptors: Respond to mechanical force (touch, muscle length and tension, auditory,

vestibular receptors, etc.)

Nociceptors: Pain sensors

CLASSES OF SENSATION

Somatic sense: Related to pain, temperature, mechanical stimulation of somatic structures

(skin, muscles, joints)

Kinesthesia: Sense of motion

Special senses: Senses mediating specific exteroceptive information such as vision,

audition, olfaction



Appendix G Cranial Nerves

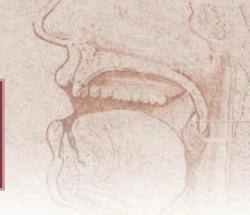

CLASSES OF CRANIAL NERVES

GSA General Somatic Afferent: Related to pain, temperature, mechanical stimulation of somatic

structures (skin, muscles, joints)

GSE General Somatic Efferent: Innervates skeletal (striated) muscles

GVA General Visceral Afferent: From receptors in visceral structures (e.g., digestive tract)

GVE General Visceral Efferent: Autonomic efferent fibers

SSA Special Somatic Afferent: Special senses—sight, hearing, equilibrium

SVA Special Visceral Afferent: Special senses of smell, taste

SVE Special Visceral Efferent: Innervation of muscle of branchial arch origin: larynx, pharynx, face

CRANIAL NERVES, SOURCES, AND FUNCTIONS

I. Olfactory

SVA: Sense of smell

Source: Mitral cells of olfactory bulb

II. Optic

SSA: Vision

Source: Rod and cone receptor cells synapse with bipolar interneurons that synapse with the multipolar ganglionic neuron; optic nerve is axon of multipolar ganglionic neurons; nerve becomes myelinated after exiting eye socket and entering cranium; left and right nerves decussate at chiasma and project as optic tract to lateral geniculate body; projects to occipital cortex via optic radiations; left nasal nerve portion and right temporal nerve portion join after chiasma; left temporal nerve portion and right nasal aspect of nerve join after chiasma; visual field result is that left nasal and right temporal visual fields (right portion of image) project to left cerebral cortex; left temporal and right nasal visual fields (left portion of image) project to right cerebral cortex

III. Oculomotor

GSE: All extrinsic ocular muscles except superior oblique and lateral rectus

Source: Oculomotor nucleus

GVE: Light and accommodation reflexes **Source**: Edinger-Westphal nucleus

IV. Trochlear

GSE: Superior oblique muscle of eye (turns eye down when eye is adducted)

Source: Trochlear nuclei

V. Trigeminal

GSA: Exteroceptive afferent for pain, thermal, and tactile stimuli from face, forehead, mucous membrane of mouth and nose, teeth cranial dura; proprioceptive (deep pressure, kinesthesis) from teeth, gums, temporomandibular joint, stretch receptors of mastication

Source: Sensory nucleus of trigeminal

SVE: To muscles of mastication, tensor tympani, tensor veli palatini

Source: Motor nucleus of trigeminal

Components of V Trigeminal:

Ophthalmic branch: Sensory only

GSA: From cornea, iris, upper eyelid, front of scalp

Maxillary branch: Sensory only

GSA: From lower eyelid, nose, palate, upper jaw

Mandibular branch: Sensory and motor

GSA: From lower jaw and teeth, mucosa, cheeks, temporomandibular joint, anterior two-thirds

of tongue

SVE: To muscles of mastication (internal and external pterygoid, temporalis, masseter), tensor

tympani

VI. Abducens

GSE: Lateral rectus muscle for ocular abduction

Source: Abducens nucleus

VII. Facial

SVE: To facial muscles of expression: platysma, buccinator

Source: Motor nucleus of VII

SVA: Taste, anterior two-thirds of tongue

Source: Solitary nucleus

GSA: Cutaneous sense of EAM and skin of ear

Source: Trigeminal nuclei

GVE: Lacrimal gland (tears); mucous membrane of mouth and nose

Source: Superior salivatory and lacrimal nuclei

VIII. Vestibulocochlear

SSA: Vestibular and cochlear sensation

Cochlear (auditory) portion: Sensors are hair cells; cell bodies are in spiral ganglion; axons are of VIII nerve, in auditory portion; low-frequency (apical) fibers terminate at ventral cochlear nucleus (VCN) and high-frequency fibers (basal) terminate at dorsal cochlear nucleus (DCN); transfer of auditory sensation to central nervous system

Source: Spiral ganglion

Vestibular portion: From semicircular canals, utricle, saccule; project to vestibular nuclei of medulla and subsequently to all levels of brainstem, spinal cord, cerebellum, thalamus, and cerebral cortex; maintenance of extensor tone, antigravity responses, balance, sense of position in space; coordinated eye/head movement through projection to III oculomotor, IV trochlear, VI abducens cranial nerves

Source: Vestibular ganglion

IX. Glossopharyngeal

GVA: Somatic (tactile, thermal, pain sense) from posterior one-third of tongue, tonsils, upper

pharynx, Eustachian tube, mastoid cells

Source: Solitary nucleus

SVA: Taste, posterior one-third of tongue

Source: Inferior salivatory nucleus

GSA: Somatic sense of EAM and skin of ear

Source: Trigeminal nuclei

SVE: Innervation of stylopharyngeus, superior pharyngeal constrictor

Source: Inferior salivatory nucleus

GVE: Parotid gland

Source: Inferior salivatory nucleus

X. Vagus

GSA: Cutaneous sense from EAM

Source: Trigeminal nuclei

GVA: Sensory from pharynx, larynx, trachea, esophagus, viscera of thorax, abdomen

Source: Solitary nucleus

SVA: Taste buds near epiglottis and valleculae

Source: Solitary nucleus

GVE: To parasympathetic ganglia, thorax, abdomen

Source: Dorsal motor nucleus of X

SVE: Striated muscles of larynx and pharynx

Source: Nucleus ambiguus

XI. Accessory

SVE, **cranial portion**: Joins with X vagus to form recurrent laryngeal nerve to innervate intrinsic muscles of larynx

SVE, **spinal portion**: Innervates sternocleidomastoid and trapezius

Source: Cranial portion: nucleus ambiguus of medulla; spinal portion: anterior horn of C1 through C5 spinal nerves; unite and ascend; enter skull via foramen magnum; exit with vagus at jugular foramen

XII. Hypoglossal

GSE: Muscles of tongue

Source: Nucleus of hypoglossal nerve

Clinical Note: Lesion of LMN produces ipsilateral damage (tongue deviates toward side

of damage)

Appendix H Pathologies That Affect Speech Production

Respiratory insufficiency

causing ventilator

dependency:

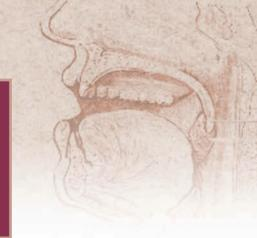

The following list is far from exhaustive but is rather a sampler of the many speech, language, and hearing problems that can arise from physical sources.

R	Respiration Subsystem	Impact
E	mphysema:	Reduced volumes and capacities and increased respiratory effort result in lower subglottal pressure, reduced phrase length, and reduced vocal intensity.
S	pastic paralytic conditions:	Cerebral palsy, acquired spastic paralysis; results in increased tone of muscles of respiration and reduced range of motion, causing reduction in capacities, paradoxical respiratory effort; result is reduced ability to generate high subglottal pressures, reduced phrase length, impaired prosody secondary to inability to generate microbursts of pressure.
A	ataxic conditions:	Ataxic dysarthria affecting respiration results in loss of coordination between subsystems, reduction of coordinated effort for inspiration and expiration; result may be inappropriate timing of inspiration and expiration and explosive expiratory bursts.
0	Auscular dystrophy and other flaccid paralytic onditions:	Loss of ability to generate high subglottal pressure, reduction in capacities, and reduced range of motion of muscles of respiration result in reduced phrase length, impaired prosody, low vocal intensity.
a	luntington's disease, thetosis, and other syperkinetic conditions:	Uncontrollable motion overlaid upon voluntary contraction produces unpredictable inspiration and expiration; speech impairment may include explosive bursts, inappropriate termination or pausing of inspiration or expiration, loss of control of vocal intensity, and disrupted prosody.
0	Parkinson's disease and other conditions resulting n hypokinesias:	The muscular rigidity results in loss of capacities and range of motion; speech result is of extremely low vocal intensity, including loss of subglottal pressure adequate to sustain phonation.

for some clients.

Many diseases result in a dependence on mechanical ventilation, and the

result is loss of phonation because the phonatory mechanism is bypassed

via tracheostomy. Valving technology exists to circumvent this difficulty

Phonatory Subsystem

Vocal fold paralysis: Arises from damage to the X vagus nerve; arises from surgical

procedures (surgery on thyroid), or trauma (vehicular accident); results typically in paralysis of adduction if lesion is extracranial, or of abductors if lesion is intracranial. Abductor paralysis results in phonation on both inhalation and exhalation (stridor), whereas adductor paralysis results in

loss of ability to adduct vocal folds for phonation.

Space-occupying lesions: Include papilloma, carcinoma, polyps. Lesions that occupy space

can cause asymmetrical vibration of the vocal folds (resulting in diplophonia), reduction in fundamental frequency and range of phonation, harsh and hoarse phonation, "popping" sound on inhalation or exhalation but with little other phonatory impact (pedunculated

polyps), aphonia, and reduction in vocal intensity.

Spastic paralytic conditions: Include spasmodic dysphonia and spasticity arising from cerebrovascular

accident or other disease conditions. Speech result is strained and harsh phonation, reduced range of intensity and fundamental frequency, dysprosody secondary to excessive and equal syllabic stress, and sometimes excessively high vocal intensity. In spasmodic dysphonia, the spasticity may cause uncontrollable abduction or adduction of the vocal

folds, causing loss of phonation and harsh phonatory onset.

Hormone treatment: Use of male hormones to treat some carcinomas can result in irreversible

lowering of fundamental frequency.

Vocal hyperfunction: Functional abuse of vocal mechanism, such as that resulting from

excessively loud speech, can cause vocal nodules.

Laryngectomy: Removal of larynx because of carcinoma results in complete loss of

phonation.

Flaccid paralytic conditions: Lower motor neuron damage can result in flaccid paralysis of vocal

apparatus. Direct damage to recurrent laryngeal nerve or superior laryngeal nerve results in vocal fold paralysis (as seen earlier). More generalized conditions such as muscular dystrophy result in weakened adductory force, reduced ability to abduct vocal folds, reduced range of fundamental frequency, and reduced vocal intensity. Myasthenia gravis (a disease of the myoneural junction) presents a unique constellation of phonatory signs, in that the flaccid condition progresses as a result of exertion, with phonatory ability returning to near-baseline levels

following adequate rest.

Ataxic conditions: Conditions causing damage to the cerebellum or pontine nuclei of the

brainstem result in discoordination of the phonatory act. Adduction and abduction will be poorly timed, with discoordination of phonation with other subsystems (respiration, articulation), explosive bursts of phonation, inappropriate terminations of phonation, and inadequate

control of vocal intensity and fundamental frequency.

Hypokinetic conditions: Predominantly, Parkinson's disease results in muscular rigidity. The

phonatory mechanism shows a marked reduction in vocal intensity, as well as a reduced range of vocal intensity and fundamental frequency.

Hyperkinetic conditions:

Huntington's disease, athetosis, dystonia, and other hyperkinesias result in unpredictable muscular contraction overlaid upon voluntary movements. In the case of the phonatory mechanism, hyperkinesias result in uncontrollable increases and decreases in vocal intensity, fluctuations in fundamental frequency, and loss of voicing during normally phonated segments.

Dyspraxic conditions:

Dyspraxia is reduction in the ability to voluntarily contract musculature in the absence of muscular weakness or paralysis, and typically with retained involuntary function. Frequent etiology is cerebrovascular accident (CVA), and the result is difficulty initiating phonation voluntarily, but with retained ability to phonate in over-learned situations, as well as normal cough and throat-clearing.

Mixed dysarthria:

Diseases such as amyotrophic lateral sclerosis or Wilson's disease result in mixed dysarthrias. The impact on phonation depends on the type of dysarthria (spastic, flaccid, ataxic, unilateral upper motor neuron, hypokinetic, hyperkinetic).

Cleft palate:

Although cleft palate does not typically directly involve the phonatory mechanism, there is very often an impact on phonation. The child with inadequate mechanical separation of the oral and nasal cavities may resort to vocal hyperfunction, perhaps in an attempt to increase vocal intensity or the high-frequency energy in the acoustic phonatory source (see hyperfunction, mentioned earlier). In addition, the child may resort to vocal hyperfunction in an attempt to increase laryngeal control, as loss of adequate supraglottal (oral) pressure results in excessive transglottal pressure and poor laryngeal control.

Laryngeal web:

Congenital laryngeal web consists of connective tissue above, below, or at the level of the vocal folds. Webs may be life-threatening and will compromise phonation.

Articulatory Subsystem

Cleft lip and cleft palate:

Congenital defect of lip and palate that results in inadequate closure of bony or muscular palate in cleft palate, and in alveolar, lip, and premaxillary suture in cleft lip. The impact on speech will be primarily on high-pressure consonants (fricatives, stops, affricates), often resulting in phonological deficiencies arising from compensatory articulations.

Submucous cleft:

Presence of a fistula or cleft of the bony palate that is covered by epithelium so that it is hidden ("occult") to casual examination. The cleft will have a bluish cast to it and will move during palpation. Speech will have a nasal quality despite no apparent communication between the oral and nasal cavities, arising from the acoustical coupling provided by the epithelial lining separating the two cavities.

Palatal insufficiency:

Insufficient muscular tissue of soft palate, or inadequate movement of soft palate arising from muscular weakness, can result in hypernasality or assimilated nasality (nasalization of phonemes that occur before or after nasal sounds).

Maxillary carcinoma: Surgical removal of the maxilla results in communication between

the oral and nasal cavities that must be instrumentally corrected for

production of non-nasal speech.

Flaccid paralytic conditions: Any condition (e.g., muscular dystrophy and myasthenia gravis) that

results in muscular weakness to the oral or velar muscles will result in articulatory distortion. Flaccid paralysis may result in loss of accuracy in articulatory contact, weak plosion, weak fricatives or even conversion

of fricatives to plosives, hypernasality secondary to inadequate

velopharyngeal valving, but with relatively normal diadochokinetic rates.

Spastic paralytic conditions: Conditions that produce spasticity (e.g., cerebrovascular accident) will

> result in increased resistance to movement of the articulators. Speech accuracy and rate of speaking are reduced, and signs of spasticity characterized as "gaglike" sounds during articulation can be noted during

palatal and velar articulations.

Ataxic dysarthria: Damage to the cerebellum or nuclei and pathways serving the cerebellum

can result in discoordination of the articulatory muscles, as well as loss of intersystem coordination with respiration and phonation. Articulatory inaccuracies will be characterized as inconsistent distortions, explosive articulations, errors in rate, range, and force of motion. Diadochokinesis

will be defective.

Hyperkinetic conditions: Addition of involuntary movements arising from disease states such

as Huntington's disease, dystonia, or athetosis will result in inaccurate

articulations characterized by distortions.

Hypokinetic conditions: Primarily arising from Parkinson's disease, the result of progressive

> muscular rigidity is increasingly reduced range of motion, weak and inadequate articulations, and (paradoxically) rapid diadochokinetic rate

resulting from reduced range of motion.

Mixed dysarthrias: Arising from disease states such as hepatolenticular degeneration,

amyotrophic lateral sclerosis, or multiple sclerosis, the impact on speech

will be determined by the type of dysarthria involved.

Dental anomalies: Absent dentition or teeth that are off-axis can cause distortion of

fricatives and other articulatory inaccuracies.

Oral myofunctional "Tongue thrust" disorder involves loss of balance of oral/pharyngeal disorders:

musculature, loss of tone of muscles of mastication and lingual

musculature, and increased or decreased tone of labial musculature. The individual with tongue thrust may develop a low-tone, open-mouthed posture that, if uncorrected, may result in a permanently vaulted hard palate and long, narrow face. The uncorrected tongue thrust swallow includes inadequate bolus preparation and propulsion. Speech in tongue thrust is most often characterized by distorted lingual fricatives secondary to the weakened lingual musculature. Speech remediation is frequently inconsequential until the underlying oral myofunctional

deficits have been remediated.

Relative macroglossia:

When the tongue is excessively large relative to the oral cavity, it is termed macroglossia. This condition is often seen in individuals with hypotonic conditions (Down syndrome). Distorted articulation may be due to the relatively large tongue or the flaccid condition.

Tongue tie:

A short lingual frenum results in the inability to make alveolar, palatal, and velar articulations. Surgical release of the frenum can improve speech in cases where frenum is demonstrated to be short.

Hypertrophied adenoids:

Hypertrophied adenoidal tissue may result in difficulty breathing through the nose, increased upper respiratory disease, inadequate ventilation of the middle ear by means of the Eustachian tube, habitual mouth breathing, and hyponasal speech. Depending on the individual, the result may be facial dysmorphia (mouth breathing), chronic otitis media and hearing loss (Eustachian tube dysfunction), and substitution of non-nasal consonants for nasals.

Auditory Mechanism

Inflammatory conditions of the external ear:

Otitis media externa is the painful inflammation of the outer ear, especially of the external auditory meatus. Pain is particularly acute due to the tight bonding of the epithelial lining to ear cartilage.

Congenital deficiencies of the outer ear:

A number of congenital conditions exist that have an impact on external ear structures. The pinna may be congenitally absent (congenital atresia) or dysmorphic. The external auditory meatus may be congenitally absent (atresia) or narrowed (stenosis). Preauricular pits and ear tags are of no clinical significance but signal the potential presence of genetic conditions such as branchio-oto-renal syndrome. Low-set auricles are characteristics for a number of genetic syndromes (e.g., Apert syndrome), and posteriorly rotated auricles are one component of fetal alcohol syndrome.

Inflammatory middle ear disease:

Chronic otitis media frequently arises from inadequate ventilation of the middle ear space or from bacterial infection. The result is conductive hearing loss that appears to have a significant impact on speech and language development.

Trauma to middle ear:

Disarticulation of the ossicles can occur as a result of temporal bone trauma or from high-intensity acoustic shock, such as that experienced during explosions. Fracture of the temporal bone can occur as a result of head trauma and can result in cerebrospinal fluid otorrhea (drainage of cerebrospinal fluid from the cranial space into the middle ear space), which, of course, can be a life-threatening condition considering the potential for bacterial infection of the meninges.

Neoplasm of middle ear:

Glomus jugulare tumors can be mistaken for a host of otologic conditions. If the tumor contacts the tympanic membrane, it will provide objective, pulsatile movement of the ear drum; if it contacts the ossicles, it can cause what appears to be otosclerosis. The degree of hearing impairment is typically related to the degree to which structures of the middle ear conduction mechanism are involved.

Otosclerosis:

This disease condition involves fixation of the stapes in the oval window, resulting in a conductive hearing loss.

Diseases of inner ear:

Viral or bacterial infection may cause labyrinthitis, an inflammation of the inner ear. The effects of labyrinthitis include dizziness, balance problems, and tinnitus, potentially remitting at the end of the infection course. Other problems include perilymph fistula, in which one of the cochlear membranes (typically Reissner's) is torn so that perilymph and endolymph mix, producing a relatively localized sensorineural loss. Endolymphatic hydrops is a disease characterized by increased endolymph and perilymph pressure, resulting in permanent damage to vestibular and cochlear sensing mechanisms, with symptoms ranging from tinnitus to vestibular disturbances. Head trauma can fracture the temporal bone, causing sensorineural hearing loss.

Neurological Conditions

Cerebrovascular accident:

Cerebrovascular accidents include conditions in which obstruction of blood flow results in damage to neuronal tissue. Because of the centrality of the brain to speech function, the impact on speech can range from none to complete loss of motor, cognitive, and linguistic function.

Degenerative conditions:

A number of disease conditions result in the degeneration of nervous tissue. Cerebellar degeneration arises from a number of conditions but results in the loss of coordination of motor function. Frontal lobe degeneration in Huntington's disease results in the loss of cognitive function, while substantia nigra degeneration in Parkinson's disease results in loss of the ability to initiate movement. Generally, the focal nature of a given lesion will define the nature of the deficit experienced, with diseases having a broader impact (e.g., multiple sclerosis) showing more diverse symptomatology.

Trauma:

Head trauma can have a widespread impact on speech, language, and cognitive functions. The degree and type of impairment depend in large part on the location of the trauma, the magnitude and type of trauma, and the speed with which treatment was implemented. Frontal lobe damage is common in vehicular trauma and may result in memory, cognitive, motor, and expressive language deficits. Missile trauma (e.g., gunshot wounds and shrapnel) may affect any portion of the brain but will have more focal effects. Rotatory trauma can produce devastating damage to the brainstem and projection fibers of the tracts of the brain.

-a- Without; lack of -ab- Away from

Abdomen /'æbdəmən/ Region of the body between the thorax and pelvis

Abdominal fixation Process of impounding air within the lungs through inhalation and forceful

vocal fold adduction that results in increased intra-abdominal pressure

Abdominal viscera /æb'damənl 'vɪsə•ə/ Organs of the abdominal region /æb'dʌk∫ən/ To draw a structure away from midline

Absolute Period following depolarization of a cell membrane during which stimulation

refractory period will not result in further depolarization

Acetylcholine /ə'sitlkolin/ Neurotransmitter involved in communication among several

classes of neurons and between nerve and muscle

Actin One of two muscle proteins

Action potential Electrical potential arising from depolarization of a cell membrane

ad- Combining form meaning toward

Adduct /æ'dʌkt/ To draw two structures closer together or to move toward midline

Adduction Process of drawing two structures closer together or moving a structure

toward midline

Adenoids /'ædnɔɪdz/ Lymphoid tissue within the nasopharynx

Adequate stimulus Stimulation of sufficient intensity or frequency to cause a response

Adipose /'ædəpos/ Connective tissue impregnated with fat cells

Aditus of mastoid/ /æ'ditəs Av 'mæstəid 'æntram/ Entryway to the tympanic antrum

tympanic antrum

Aeration /ɛrēɪ∫ɔn/ The process of introducing air into a space or cavity

Afferent Carrying toward a central location; generally, sensory nerve impulses

Agonists Muscle contracted for the purpose of a specific motor act (as contrasted to the

antagonist)

Ala /ēɪlə/ Winglike structure
-algia Combining form meaning pain

Alpha motor neurons Motor neurons involved in activation of the majority of skeletal musculature

Alveolar pressure /æl 'vilə-/ Air pressure measured at the level of the alveolus in the lung /ælvi 'oləs/ Small cavity; as in alveolus of lung, the air sac wherein gas

exchange occurs

Ambulation Walking
Amphi- On both sides

Amphiarthrodial /æmfiar 'θrodiəl/ Bony articulation in which bones are connected by

cartilage

Ampulla / 'æmpulə/ Dilation of structure

an- Without; lack of

Ana Up

Anastomoses /ænæstə'mosəs/ Communication between two vessels or structures

Anatomical Space within the conducting passageway of the respiratory system that is not

dead space involved in exchange of gasses

Anatomical position Erect body, with palms, arms, and hands facing forward

Anatomy The study of structure of an organism

Aneurysm /'ænjæɪzm/ Abnormal dilation or ballooning of a blood vessel (typically an

artery)

angio- /'ændʒio/ Blood vessels

Angiology /ændʒi'alədʒi/ Science dealing with blood vessels and the lymphatic system

Annular / 'ænjulæ/ Ringlike

Anomia /ə'nomiə/ Inability to remember names of objects

Ansa /ænsə/ Structure that forms a loop or arc

Antagonist A muscle that opposes the contraction of another muscle (the agonist)

ante- Before

Anterior In front of; before

Anterior process of /mə'nubriəm/ Anterior prominence of manubrium, providing point of

manubrium attachment for anterior ligament of malleus

antero- Before

Antitragus /ænt'ıreɪgəs/ Region posterior and inferior to the tragus

Antrum / 'æntrəm/ An incompletely closed cavity

Apex Peak; extremity

Aphasia /ə'fē13ə/ Acquired language disorder, typically arising from cerebrovascular

accident

Apical Referring to the apex of a structure

apo- Away from

Aponeurosis /ˈæpanjə·osəs/ Sheetlike tendon

Applied anatomy

/'æpəndɪkjulə/ The skeleton including upper and lower extremities

The subdiscipline of anatomy concerned with diagnosis, treatment, and

surgical intervention

Approximate To bring closer together

Areolar /eri 'olar/ Loose connective tissue

Arm The upper extremity including the region from the elbow to the shoulder

arthr- A joint

Arthrology /ar' θ ralodzi/ The study of joints

Articulation The point of union between two structures

Articulators In speech production, the moveable and immobile structures used to produce

the sounds of speech

Articulatory system In speech science, the system of structures involved in shaping the oral cavity

for production of the sounds of speech

Ascending pathways Sensory pathways of the nervous system

Association fibers Neurons that transmit information between two regions of the same cerebral

hemisphere

/əs'θinjə/ Weakness **Asthenia**

Astrocytes /'æstrosats/ A form of neuroglial cell

Ataxia Deficit in motor coordination **Atlas** The first cervical vertebra

Atmospheric pressure Pressure of the atmosphere generated by its weight; approximately 760 mm

Attrition /ə'trı∫ən/ Wearing away

Audition Hearing

Auditory evoked potentials

Electrical potentials arising from auditory stimulation

Auditory tube Eustachian tube; aerating tube connecting nasopharynx and middle ear

Auricular tubercle /o'rıkjulə 'tubəkl/ Bulge on superior-posterior aspect of helix

Autonomic Independently functioning

Autonomic Portion of nervous system controlling involuntary bodily functions

nervous system

Axial skeleton Portion of the skeleton including the trunk, head, and neck

Axis Imaginary line representing the point around which a body pivots

Axoaxonic synapses /'æksoæk 'sanık/ Synapses between two axons

Axodendritic synapses

/'æksoden'dritik/ Synapses involving axon and dendrite

The process of a neuron that conducts information away from the soma or body Axon

Babinski reflex /bə'bɪnskı/ Dorsiflexion of the great toe and spreading of other toes upon

stimulation of the ventral surface of the foot

Baroreceptors Pressure sensors

Basal ganglia Nuclei deep within the cerebral hemispheres, involved in movement initiation

and termination, and including the caudate nucleus, lentiform nucleus,

amygdala, and claustrum

Base The lower or supporting portion of a structure

Basilar membrane Portion of cochlear duct upon which organ of Corti is attached

Bellies The fleshy portions of a muscle

Bernoulli effect /ba/nuli/ The effect dictating that, given a constant volume flow of air or

fluid, at a point of constriction there will be a decrease in air or fluid pressure

perpendicular to the flow and an increase in velocity of the flow

Best frequency Frequency of sound stimulation to which a neuron responds most vigorously

hi-Two

Bifurcate /'baif keit/ Two-forked; to split into two parts or channels

Bite block A structure used experimentally or clinically to eliminate movement of the

mandible during articulatory tasks

blast- Germ

Bolus / bolos/ A ball or lump of masticated food ready to swallow

Boyle's law The law stating that, given a gas of constant temperature, an increase in the

volume of the chamber in which the gas is contained will cause a decrease in

air pressure

brachy- Short Slow

Brain mapping Procedure of identifying functional regions of the cerebral cortex by electrical

stimulation during speech, reading, or other tasks

Brevis /'brevəs/ Short; brief

Broca's aphasia Aphasia characterized by loss of fluency and paucity of vocabulary, usually

arising from lesion to Brodmann areas 44 and 45 of the dominant cerebral

hemisphere (Broca's area)

Broca's area Brodmann areas 44 and 45 of the dominant cerebral hemisphere, responsible

for motor planning for speech and components of expressive language

Brodmann areas Regions of the cerebral hemisphere, identified by numeric characterization

based upon functional and anatomical organization

Bronchi / 'brank\overline{\overline{\pi}} The two major branches from the trachea leading to right and left

lungs

Bronchial tree / brankijl/ Network of bronchi and bronchial tubes

Bronchial tube Divisions of the respiratory tree below the level of the mainstem bronchi

Bronchioles / brankijlz/ Small divisions of the bronchial tree

Buccal /'bʌkl/ Pertaining to the cheek

Buccal cavity Cavity lateral to the teeth, bounded by the cheek

Buildup responseNeural responses characterized by slow increase in firing rate during the

initial stages of firing

Bulb Pertaining to the brainstem

Bulbar / 'bəlbar/ Pertaining to the brainstem

Capillary Minute blood vessel

capit- /'kæpət/ Combining form meaning head, or toward the head end

Caput /'kæpət/ The head

Caries /'kɛriz/ Decay of soft or bony tissue
-carpal Combining form meaning wrist

Cartilage Connective tissue embedded in matrix, capable of withstanding significant

compressive and tensile forces

Cartilaginous Constructed of cartilage

Cartilaginous joints Joint in which cartilage serves to connect two bones

Caudal / 'kɔdl/ Toward the tail or coccyx

Cavum conchae / kævəm kankei/ Deep portion of the concha

-cele Combining form meaning tumor

Cementum /sə'mɛntəm/ Thin layer of bone joining tooth and alveolus

Central Relative to the center of a structure
Central nervous system Brain and spinal cord components

cephalo- /'sɛfəlo/ Combining form meaning head, or toward the head end
Cerebrospinal fluid /sə'ribro'spall'fluəd/ Fluid originating in the choroid plexuses of the

ventricles, and providing a cushion to brain structures

Cerebrovascular system Vascular system serving the nervous system

Cerumen /sə'rumən/ The waxy secretion within the external auditory meatus

Channel proteins Specialized proteins in cell membrane that allow specific ions to pass through

the membrane

Characteristic frequency Frequency of sound stimulation to which a neuron responds most vigorously

Checking action The use of muscles of inspiration to impede the outward flow of air during

respiration for speech

Chemoreceptors /'kimori'sept&z/ Sensory organ that is sensitive to properties of specific

chemicals

Chondral / kandrl/ Pertaining to cartilage

Chopper response Neural responses characterized by periodic, chopped temporal pattern that is

present throughout stimulation

Cilia / sıliə/ Hairlike processes

Circum /'sækəm/ Around

Class I malocclusion Malocclusion in which there is normal orientation of the molars, but an

abnormal orientation of the incisors

Class I occlusion Relationship between upper and lower dental arches in which the first molar of

the mandibular arch is one-half tooth advanced beyond the maxillary molar

Class II malocclusion Relationship between upper and lower dental arches in which the first

mandibular molars are retracted at least one tooth from the first maxillary

molars

Class III malocclusion Relationship between upper and lower dental arches in which the first

mandibular molar is advanced farther than one tooth beyond the first

maxillary molar

-cle Combining form that implies something very small

Clinical eruption Eruption of the teeth into the oral cavity

Clinker A mass of noncombustible material identified by a master engineer

cm Centimeter

Coarticulation The overlapping effect of one sound upon another

Cochlear aqueduct /'kokliæ'akwədəkt/ Small opening between the scala vestibuli and the

subarachnoid space of the cranial cavity

Cochlear duct The membranous cochlear labyrinth, housing the sensory organs of the

inner ear

Cochlear microphonic Stimulus-related auditory potential, being a direct electrical analog of the

stimulus

Cochlear nucleus Initial brainstem nucleus of the auditory pathway, found within the pons, and

subdivided into anteroventral, posteroventral, and dorsal cochlear nuclei

com- Combining form meaning with or together with

Commissural fibers /'kamiʃəl'faībəz/ Neural fibers that run from one location on a

hemisphere to the corresponding location on the other hemisphere

Comparative anatomy Study of homologous structures of different animals

Compressive strength The ability to withstand crushing forces

con-Combining form meaning with or together with

Concha /'kankə/ Entrance to the ear canal

Conduction aphasia Aphasia due to lesion of the arcuate fasciculus **Conduction velocity** Rate of conduction of impulse through a neuron Condyle /'kandail/ Rounded prominence of a bone

Cone of light Bright region of tympanic membrane on inferior-anterior aspect, arising from

tautness of the membrane

Combining form meaning opposite contra-**Contracture** Permanent contraction of a muscle **Contralateral** Originating on the opposite side

Convergence Coming together toward a common point

Convolutions Turns; infoldings

Combining form meaning heart cor-

/kor 'nu/ Horn Cornu

Coronal section A section dividing the body into front and back halves

Combining form meaning body corp-

Corpus /'korpəs/ Body **Cortex** Outer covering

Cough Forceful evacuation through the respiratory passageway, entailing deep

> inhalation through widely abducted vocal folds, tensing and tight adduction of the vocal folds, and elevation of the larynx, followed by forceful expiration

Cranial Toward the head

Cranial nerves The 12 pairs of nerves arising from the brain

Craniostosis /krenio'stosəs/ Premature ossification of cranial sutures **Cranium** /'krenɪəm/ The portion of the skull containing the brain

Crista ampularis /'kristə æmpjə'lerəs/ Thickened region of semicircular canal lining

containing sensory cells

Crossed olivocochlear

/alivo'kokliæ/ Portion of efferent auditory pathway, apparently integral to the bundle processing of a signal in noise

Crown The highest point of a structure

crur-, crus Combining form meaning cross; leglike part

Crura anthelicis /ˈkrə-ə æntɛ'lɪkəs/ Auricle landmark produced by bifurcation of the antihelix

Crux /krus/ Cross

cryo-Combining form meaning cold

-cule Combining form that implies something very small -culum, -culus Combining form that gives diminutive form of a noun

Cycle of respiration Completion of both inspiration and expiration phases of respiration Cycle of vibration Point in a vibratory cycle at which the function begins to repeat itself

-cyte Combining form meaning cell Cytology /saī 'talodʒi/ Science dealing with structure of cells

de- Away from

Dead space air The air within the conducting passageways that cannot be involved in gas

exchange

Decibel The logarithmic expression of the ratio of two sound pressures or powers to

express acoustic level

Deciduous /də'sıdjuəs/ Shedding

Deciduous dental arch The dental arch containing the 10 temporary teeth

Decussate /'dɛkəseɪt/ To cross over

Deep Farther from the surface

Defecation /'defəkeīʃən/ Evacuation of bowels

Deglutition /di'glutɪʃən/ Swallowing

Dendrite The process of a neuron that transmits information to the cell body

Dendrodendritic Synapse between two dendrites

synapse

Dentate /'denteit/ Referring to tooth; notched; toothlike

Dentin /'dɛnt ɪn/ Osseous portion of the tooth

Depolarization Neutralizing of polarity difference between two structures

Dermatome /'də⋅mətom/ Region of body innervated by a given spinal nerve

Descending pathways Motor pathways of the central nervous system

Developmental Study of anatomy with reference to growth and development from birth

anatomy

dextro- Right

Diffusion Migration or mixing of one material (e.g., liquid) through another

Digestive system The system of organs and glands involved in digestion of food and liquids

Dilate /'daīleīt/ To open or expand an orifice

Dissection The process of separating tissues of a cadaveric specimen

Distoverted /'distovatad/ Tilted away from midline

Divergence /dai'vadans/ To become progressively farther apart

Dorsal /'dorsl/ Pertaining to the back of the body or distal

Dorsum / 'dorsəm/ Posterior side of a structure

-dynia Pain

dys- Bad; with difficulty

Dysmetria /dɪs'metriə/ Deficit in control of the range of movement of a structure, such

as a limb or the tongue

e- Out from

Ear drum The membranous separation between the outer and middle ear, responsible

for initiating the mechanical impedance-matching process of the middle ear

ec- Out of

ecto- On the outer side; toward the surface

-ectomy Excision

Efferent /'efərənt/ Carrying away from a central point

Elasticity The quality of a material that causes it to return to its original position after

being distended

Electrophysiology The study of electrical phenomena associated with cellular physiology

Ellipsoid /i 'lipsɔ̄ɪd/ Shaped like a spindle

Embolism /'ɛmbəlizm/ The obstruction of a blood vessel by an object or clot
Embolus /'ɛmbələs/ An object within a blood vessel that has been carried by the

bloodstream

Embryonic

In humans, the stage between the second and eighth weeks of gestation

development

-emia Referring to blood
En passant /an pə'san/ In passing

Enamel The hard outer surface of the tooth

Encephalon /ɛn'sɛfəlɑn/ The brain
endo- Toward the interior; within

Endocochlear /endo'kokliæ/ The constant positive potential difference between the scala

potential media and the peripheral scalae vestibuli and tympani

Endolymph The fluid found in the scala media

Endolymphatic duct Duct arising from the saccule of the vestibule, terminating blindly in the

petrous portion of the temporal bone

ento
ep-, epi
/'ɛnsɪform/ Swordlike
Toward the interior; within
Upon or above something else

Epimysium /ɛpə'mɪziəm/ Sheath of connective tissue around skeletal muscle

Equilibrium A condition of balance

Equipotentiality Having equal electrical charge

Esophageal reflux /ɛ'safədʒil/ Introduction of gastric juices into the pharyngeal region through

the esophagus

etio- Pertaining to cause or origin

Eustachian tube /'justeī∫ən/ Also known as the auditory tube, coursing from the middle ear

space to the nasopharynx; responsible for aeration of the middle ear

Eversion /i'və·ʒən/ Turning outward ex- Out of, toward the surface

Expiration Process of evacuating air from the lungs during respiration

Extension Straightening or moving out of the flexed position

External Toward the exterior of a body

External auditory

External ear canal, terminating at the tympanic membrane

meatus

extero- Aimed outward or nearer to exteroceptors

extra- Outside
Eye tooth Cuspid

Facet A small surface

Fasciculus /fə'sıkjuləs/ A small bundle

Feature detectors Neurons that respond to specific characteristics of a stimulus

Fibroblasts Germinal cell of connective tissue

Final common pathway The lower motor neuron serving a muscle or a muscle bundle

Fissure /'fɪʃə/ A relatively deep groove

Flexion /'flek ʃən/ The act of bending, often upon the ventral surfaces

Foramen /'foreimən/ An opening or passageway
Fossa /'fasə/ A depression, groove, or furrow

Fovea /'foviə/ A pit

Frenum /'frinəm/ A small band of tissue connecting two structures, one of which

is mobile

Frenulum / frenjuləm/ A small frenum; often synonymous with frenum

Frequency Number of cycles of vibration per second

Frontal Anterior; pertaining to the front

Frontal plane Divides body into anterior and posterior

Function The process or action of a structure

Functional unity Structures that demonstrate similarities in function

Fundamental frequency The lowest frequency of vibration of the vocal folds or of a harmonic series

Funiculus /fə'nık juləs/ Small, cordlike structure

Ganglion /'gængliən/ Mass of nerve cell bodies lying outside of the central nervous

system

-gen Producing

General somatic afferent Sensory nerves that communicate sensory information, such as pain,

temperature, mechanical stimulation of skin, length and tension of muscle, and movement and position of joints, from skin, muscles, and joints

General somatic efferent Nerves providing innervation of skeletal muscle

General visceral afferent Nerves that transmit sensory information from receptors in visceral

structures, such as the digestive tract

General visceral efferent The autonomic efferent fibers serving viscera and glands

-genic Producing

Genu /'dʒeɪnu/ Knee

Glia /'dʒɪndʒɪvə/ Gum tissue
Glia Support tissue of the brain
Glottal Referring to the glottis

Glottal fry Phonatory mode characterized by low fundamental frequency and syncopated

beat

Glottis /'glatəs/ The space between the true vocal folds

Gooseflesh, goosebumps Autonomic skin response resulting in erection of skin papillae

Gray matter Cell bodies and dendrites of neurons

Gross anatomy Study of the body and its parts as visible without the aid of microscopy

Gustation /gəst \overline{e} I \int ən/ Sense of taste

Gyrus Outfolding of tissue in cerebral cortex

specialization

Habitual pitch The perceptual correlate of vocal fundamental frequency habitually used by

an individual

Hamulus /'hæmjuləs/ Hook

Hard palate The bony portion of the roof of the mouth, made up of the palatal processes

of the maxillae and the horizontal plates of the palatine bones

Head Proximal portion of a bone

Helicotrema //helikotrimə/ Hooklike region of the cochlea, forming the minute union of

the scala vestibuli and scala tympani

hemi- Half

Hemiballism /hemi'balızm/ Hyperkinetic condition involving involuntary and

uncontrollable flailing of extremities of the right or left half of the body

Hemispheric The concept that one cerebral hemisphere is more highly specialized for a

given task or function (e.g., language) than the other hemisphere

Hertz Cycles per second

Heschl's gyrus / he slz 'da area 41 of the temporal lobe; the primary reception area

for auditory sense

Hg Mercury

Hiatus /'haīeītəs/ Opening

High spontaneous rate Auditory nerve fibers demonstrating a high rate of spontaneous discharge and

low threshold of stimulation

Histogram Display of data arrayed with reference to its frequency of occurrence

Histology Study of tissue through microscopy

Homunculus /ho 'mʌnk juləs/ Literally, "little man"; referring to the spatiotopic array of

fiber distribution along the central sulcus, representing body parts served by

the cortical region

Horizontal plane Divides body or part into upper and lower portions

Hyaline cartilage //hūsəlɪn/ Smooth cartilage covering the ends of bones at articulations

hyper- Above; increased, or too much of something

Hyperextension Extreme extension

Hyperpolarization The condition wherein the threshold for depolarization is elevated, requiring

increased stimulation to discharge

hypo- Below; decreased, or too little of something

Hypotonia /haipo'toniə/ Low muscle tone Hypoxic /ha'paksık/ Oxygen deficiency

idio- Peculiar

-ilos Diminutive form of a noun

Impedance Resistance to flow of energy
Incisors Anterior four teeth of dental arch

Incudostapedial joint /Inkjudostapidijal/ Point of union of incus and stapes

Incus Middle bone of ossicular chain of middle ear

Indirect system Extrapyramidal system of central nervous system, responsible for control of

background movement, equilibrium, and muscle tone

Inertia /I'na [a/ The tendency for a body at rest to remain at rest, and for a body in

motion to remain in motion

Inferior The lower point; nearer the feet

Inferior colliculus /in'firia ko'likjulas/ Nuclear relay of brainstem apparently involved in

localization of sound in space

infra-Below

Infraverted /in'frəvətd/ In dentition, an inadequately erupted tooth

Inhibition In nervous system function, the process of reducing the ability of a neuron to

discharge through synaptic action

Inner hair cells The inner row of hair cells of the cochlea, numbering approximately 3500,

maintaining the primary role of auditory signal transduction

Innervation Stimulation by means of a nerve

Insertion The relatively mobile point of attachment of a muscle **Inspiration** Inhalation; drawing air into the respiratory system

Inspiratory capacity The maximum inspiratory volume possible after tidal expiration **Inspiratory reserve** The volume of air that can be inhaled after a tidal inspiration

volume

Intensity Magnitude of sound, expressed as the relationship between two pressures

or powers

inter-Between

Interaural intensity The difference between signal intensity arriving at left and right ears of

difference a listener

Interaural phase The difference in arrival time of an auditory signal arriving at left and right

difference ears of a listener

Interchondral /Intə 'kandrl/ The region between the cartilaginous portions of the anterior

rib cage

Intercostal Between the ribs Internal Within the body

intero-Aimed inward or farther from the surface

Interoceptor /Intao'septa/ Sensory receptor activated by stimuli from within the body

(as opposed to exteroceptor)

Interspike interval

Neural response histogram providing detail of the timing between individual histogram

responses of nerve fibers

Interstitial /Inta'stifal/ Space between cells or organs

Intertragic incisure /Intə/treidzik in'saizə/ Region between tragus and antitragus

Intonation The melody of speech, provided by variation of fundamental frequency

during speech

intra-Within

Intracellular Within the cell

Intracellular resting Negative electrical potential difference between the endolymph and the

potential surrounding fluid

Intrafusal muscle fibers /Intrə'fuzl/ Muscle to which the muscle spindle is attached

Intraoral /intrə'orl/ Within the mouth

Intraosseous eruption Eruption of tooth through bone

Intrapleural pressure /Intrə'plə-əl/ Pressure measured within the pleural linings of the lungs

intro-

A particle carrying positive or negative charge Ion

Same ipsi-Same side **Ipsilateral** iso-Equal

Isthmus /'Ismas/ A narrow passageway between cavities

-itis Inflammation or irritation -ium Diminutive form of a noun

loint Articulation

Kinesthesia /kines'θiʒə/ Including sense of range, direction, and weight

Kinocilium /kaino'siliəm/ Unitary cilium found on each hair cell of vestibular

mechanism

Labioverted /'leībiov&td/ Tilted toward the lip Lamina /'læmənə/ A flat membrane or layer

Laryngologist /lerin'galodzist/ Specialist in the study of vocal pathology

/le'ringoskop/ Instrument of visualization of the larynx and associated Laryngoscope

structures

Toward the side Lateral

Lateral process of /mə'nubriəm/ Superior process of manubrium to which tympanic membrane manubrium

is attached, forming the anterior and posterior malleolar folds and the pars

flaccida of the tympanic membrane

Lateral semicircular

canal

The more horizontally placed semicircular canal, which senses movement in

the transverse plane of the body

Lateral superior olive Nuclear aggregate of superior olivary complex involved in processing

interaural intensity differences

Side latero-

1. The lower anatomical extremity, particularly the region between the knee Leg

> and ankle. 2. A device used for raising grain from ground level to the top of a bin, consisting of a continuous flexible belt with a series of metal buckets or

scoops.

lepto-Thick

Lesion /'liʒən/ A region of damaged tissue or a wound

leuco-White

Lever advantage The benefit derived through reduction of the length of the long process of

stapes relative to the manubrium malli

levo-Left

Ligaments Fibrous connective tissue connecting bones or cartilage

Limbic system The central nervous system structures responsible for mediation of

motivation and arousal, including the hippocampus, amygdala, dentate gyrus,

cingulate gyrus, and fornix

Lingual Referring to the tongue

Linguaverted /'lingwəvətd/ Tilted toward the tongue **Lobe** A well-defined region of a structure

Localization The process of identification of a sound source presented in free field

Loudness The psychological correlate of sound intensity

Low spontaneous rate Auditory nerve fibers with low rate of spontaneous discharge and relatively

high threshold of stimulation

Lower motor neuron The final common neurological pathway leading to the muscle, including the

anterior horn cell of the spinal cord, nerve roots, and nerves

Lumbar puncture Insertion of aspiration needle into subarachnoid region of spinal cord, usually

below L4

Lymphoid tissue /'lɪmfɔɪd/ Tissue comprising lymphatic organs, including tonsils and

adenoids

macro- Large

Macula /'mækjələ/ Sensory organ of saccule and utricle
Malleus /'mæliəs/ Initial bone of the ossicular chain
Manometer Device for measuring air pressure differences

Manubrium /mə'nubriəm/ Process of malleus forming the major attachment to the

tympanic membrane

Mass The characteristic of matter that gives it inertia

Mastication Chewing

Maximum The duration in seconds that an individual is capable of sustaining phonation for

phonation time

Meatus /mi'ētəs/ Passageway

Mechanoreceptors Sensory receptors sensitive to mechanical stimulation such as pressure upon

the skin

Medial Toward the midline of the body or subpart (syn. mesial)

Medial compression The degree of force that may be applied by the vocal folds at their point of

contact

Medial geniculate body /'midiəl dʒə'nıkjəlıt/ Final brainstem nucleus of auditory pathway

Medial superior olive Nuclear aggregate of superior olivary complex involved in processing

interaural time (phase) differences

Median Middle

Mediastinal /midi'ə staın / Referring to the middle space; in respiration, referring to the

organs separating the lungs

medio-, medius Middle megalo- Large

Membranous glottis /mem'breinəs 'qlatəs/ The anterior three-fifths of the vocal fold margin;

the soft tissue of the vocal folds (note that the term *glottis* is loosely used here,

because glottis is actually the space between the vocal folds)

Membranous labyrinth /mem'breines 'læbirinθ/ Membranous sac housed within bony labyrinth of

inner ear, holding the receptor organs of hearing and vestibular sense

Meningeal infection /mə'nındʒiəl/ Infection of the meningeal linings of the brain and spinal cord

Meninges /mə'nındʒiz/ The membranous linings of the brain and spinal cord

Mesencephalon /mesen'sefəlan/ The midbrain

Mesial / mi ziəl/ Toward the midline of the body or subpart (syn. medial)

Mesioverted /misio'vatd/ Tilted toward the midline

meso- Middle

meta- After; mounted or built upon

Metencephalon /meten'sefəlan/ Embyronic portion of brain from which cerebellum and

pons originate

micro- Small

MicronOne-thousandth of a millimeter; one-millionth of a meterMicroscopic anatomyStudy of structure of the body by means of microscopyMinute volumeThe volume of air exchanged by an organism in one minute

Mitochondria /maɪto'kandriə/ Microscopic cellular structures that provide the energy

source for a cell

ml Milliliters; one-thousandth of a liter, equal to one centimeter

mm Millimeter; one-thousandth of a meter

Modal register /'modl/ The vocal register used during normal conversation (i.e., that vocal

register used most frequently)

Modiolus /mo'daɪoləs/ The structure of the bony labyrinth forming the central core of

the cochlea

Molars /'molarz/ The posterior three teeth of the mature dental arch, used for

grinding

mono- Single

Monoloud Without variation in vocal loudness (the perception of vocal intensity)

Monopitch Without variation in vocal pitch (the perception of frequency)

morph- Form

Morphology /mor'falədʒi/ Study of the form of a structure without regard to function

Motor endplate Point of contact between motor neuron and muscle fiber

Motor neurons Neurons that innervate muscle

Motor strip The precentral gyrus of the frontal lobe; the point at which execution of

voluntary motor acts is initiated

Motor unit The lower motor neuron and muscle fibers it innervates

Mucous /'mjukəs/ Tissue that secretes mucus

Mucus / mjukəs/ Viscous fluid secreted by mucous tissue and glands

Multipolar neurons Neurons possessing more than two processes

Muscle An aggregation of muscle fibers with functional unity

my- Pertaining to muscle

Myelencephalon / maislensefəlan/ Portion of embryonic brain giving rise to the medulla

oblongata

Myelin Fatty sheath surrounding axons of some nerves

myeloPertaining to spinal cord
Pertaining to muscle

Myoelastic- /maioə'læstık-erodaı'næmık/ Theory of vocal fold function that accounts

aerodynamic theory for phonation through the lawful interplay of tissue mass, elasticity, and

aerodynamic principles

Myology /maialədʒi/ The study of muscles and their parts

Naris /'neris/ Nostril (plural, nares)

naso- Nose

Nasopharynx /nezo'fɛrɪŋks/ The region of the pharynx posterior to the nasal cavity and

superior to the velum

Neck Constricted portion of a structure

neo- New

Neologism /ni 'olədʒızm/ New word; in pathology, novel word coined by individual, but

without meaning shared with listener

Nerve Bundle of nerve fibers outside the central nervous system that has functional

unity

Neuraxis /næ'æksɪs/ The axis of the nervous system, representing the embryonic brain

axis

neuro- Nerve

Neurology Study of the nervous system

Neuromotor Dysfunction in motor ability arising from lesion within the nervous system or

dysfunction the neuromotor junction

Neuromuscular junction The point of contact between a muscle fiber and the nerve innervating it

Neuron A nerve cell

Neurotransmitters

Substance that is released into synaptic cleft upon excitation of a neuron

Neutroclusion

/'nutrokluʒən/ Normal molar relationship between upper and lower dental

arches

Nodes of Ranvier /'nodz Av 'ranvieı'/ Regions of myelinated fibers in which there is no

myelin

Nucleus /'nukliəs/ An aggregate of neuron cell bodies within the central nervous

system

Oblique Diagonal

Occlusal surface /ə'kluzl/ The surfaces of teeth within opposing dental arches that make

contact

Occlusion State of being closed

oculo- Eye

Olfaction The sense of smell

Olivocochlear bundle /alı vo'koklia/ Collective term for crossed and uncrossed olivocochlear

bundles, the efferent auditory nerve fibers involved in processing auditory

signal in noise

-oma Morbid condition of a part, often a tumor

Onset response Neural response in which there is an initial burst of activity related to the onset

of a stimulus, followed by silence

Optimal pitch The perceptual characteristic representing the ideal or most efficient frequency

of vibration of the vocal folds

Oral cavity The region extending from the orifice of the mouth in the anterior, and

bounded laterally by the dental arches and posteriorly by the fauces

Oral diadochokinesis /'daīədokoki 'nisis/ A task involving repetition of movements requiring

alternating contraction of antagonist muscles associated with speech (lips,

mandible, tongue)

Organ of Corti Sensory organ of hearing within inner ear

Organelles Specialized structures of a cell (e.g., mitochondria)

Organs Tissue of the body with functional unity

Origin Proximal attachment of a muscle; point of attachment of a muscle with

relatively little movement

oro- Mouth

Oropharynx /oro'ferinks/ The region of the pharynx bounded posteriorly by the faucial

pillars, superiorly by the velum, and inferiorly by the epiglottis

ortho Straight

Oscillation /asi'leifən/ Predictably repetitive movement

-osis Condition

OSSEO- A hardened or bony part

osseous labyrinth /asiəs/ The bony cavities of the inner ear

Osseous serial lamina Bony plate along the surface of the modiolus, forming the separation of the

scalae vestibuli and tympani

Ossicular chain /a'sıkjulə/ Collective term for malleus, incus, and stapes

Ossified The process of tissue turning into bone

osteo- Bone

Osteology Study of the structure and function of bones

Otolithic membrane /oto'lıθık/ Membranous covering over the utricular macula

Outer hair cells Outer three rows of hair cells of the organ of Corti, numbering approximately

12000

Oval window The opening into the scala vestibuli to which the footplate of stapes is attached
Overbite The vertical overlap of maxillary incisors over the mandibular incisors when

molars are occluded

Overjet Vertical overlap of maxillary incisors over mandibular incisors

pachy- Thick

Palatine tonsils /pælətaɪn/ Lymphoid tissue between the fauces

palato- Palate

Palmar / 'palmar/ Pertaining to the palm of the hand

Palpate /'pælpeīt/ To examine by touch

Para Beside; partial

Pars Part

Pars flaccida / 'parz 'flæsɪdə/ A flaccid portion of the tympanic membrane in the superior

region

patho- Abnormal in some way

Pathological anatomy Study of parts of the body with respect to the pathological entity

-pathy Disease

Pauser response //pazæ/ Nerve response characterized by an initial on-response followed by

silence, and subsequent low-level firing rate throughout stimulation

ped--peniaFoot; childPoverty

Per Through; passing through; before Perfusion Migration of fluid through a barrier

Peri Around

Pericardium /pɛrə'kardiəm/ The membranous sac surrounding the heart
Perilymph /'pɛrəlɪmf/ Fluid of the scala vestibuli and scala tympani
Perimysium /pɛrə'misiəm/ The sheath surrounding muscle bundles

Period The time required to complete one cycle of vibration or movement

Periodic Having predictable repetition

Peripheral Relative to the periphery or away from

Peripheral nervous

system

space

That portion of the nervous system including spinal and cranial nerves

Permeability /pa·miə'biləti/ The quality of penetrability

Persistent closed bite The condition wherein supraversion of the anterior dental arch prohibits the

posterior teeth from occlusion

Persistent open bite The condition wherein the incisors of upper and lower dental arches show a

vertical gap due to malocclusion of the posterior arch that prohibits anterior

contact

Pes A footlike structure

-phage, phagia Eating

Pharyngeal tonsil /fe'rındʒɪəl/ The mass of lymphatic tissue within the nasopharynx; aka

adenoids

Pharynx /'ferinks/ The respiratory passageway from the larynx to the oral and nasal

cavities

Phase-locking The tendency of a neuron to respond to a particular phase of an acoustic signal

-pher- Bearing or carrying

Phonation The voiced tone produced by the vibrating vocal folds

Phonatory system The system including the laryngeal structures through which phonation is

achieved

Photoreceptors Sensory receptors for visual stimulation

Physiological dead In respiration, ventilatory capacity that is wasted; in nonpathological

conditions, physiological dead space is the same as anatomical dead space

Physiology /fızi'alədʒı/ The study of function of the body and its components

Pillar cells of Corti Supportive cells of the organ of Corti

Pinna /pɪnə/ Auricle, making up the readily visible portion of the outer ear

Pitch The psychological (perceptual) correlate of frequency of vibration

Pitch range The perceptual correlate of the range of fundamental frequency variation

possible for an individual

Place Theory of

Hearing

Theory of hearing stating that frequency processing of the cochlea arises primarily through differential displacement of locations along the basilar membrane and, subsequently, stimulation of the hair cells of the stimulated

regions

Plantar / 'plæntæ/ Pertaining to the sole of the foot

Plantar grasp reflex Grasping by the toes upon light stimulation of the sole of the foot

-plasia Growth

-plastic Capable of being molded

-plasty Molding, forming

Pleural /'plʒ¹/ Pertaining to the pleurae of the lungs

Pleurisy /pl3+9s1/ Inflammation of the pleural linings of the lungs

Plexus /'pleksəs/ A network of nerves

poly- Many

post- After; behind

Postsynaptic neuron The neuron receiving input

Posterior Toward the rear

postero- Behind

Potential energy Energy that may be expended

pre- Before; in front of

Premotor area The region of the cerebral cortex anterior to the precentral gyrus (area 6)

Pressure The derived measure representing force expended over an area

Primary oral apraxia /ə'præksiə/ Deficit in planning the nonspeech act, resulting in difficulty with

imitating or producing voluntary nonspeech oral gestures, but in the absence

of muscular weakness or paralysis

Primary verbal apraxia /ə'præksiə/ Deficit in planning the speech act, resulting in inconsistent

phonemic distortions and substitutions with oral groping behaviors for voluntary verbal motor acts, but in the absence of muscular weakness or

paralysis

Primary-like response Neural response patterns of brainstem fibers that have characteristics similar

to those of the auditory nerve

pro- Before; in front of

Process A prominence of an anatomical structure

Projection fibers Neural tracts running to and from the cerebral cortex connecting it with

distant locations

Pronate /'proneit/ To place in the prone position

Prone /'pron/ Body in horizontal position with face down

Proprioception /proprio'sεp∫ən/ The awareness of weight, posture, movement, and position

in space

Prosencephalon /prasen'sefəlan/ In embryology, the forebrain, from which the telencephalon

and diencephalon will arise

proto- Primitive; simple form

Protuberance /protuberans/ A bulge or prominence above a structure's surface

Proximal /'praksəml/ Closer to the trunk or thorax; nearer to the pubic bone

Psychoacousticians Researchers involved in study of the psychological correlate of auditory

stimulus parameters

Pulse register Glottal fry; the vocal register characterized by low fundamental frequency,

with syncopated vibration of vocal folds

quadra-, quadri Four

Quiet tidal volume The volume of air exchanged during one cycle of quiet respiration

Radial Pertaining to the radius bone
Ramus /'reīməs/ A branch or division

-raphy Suturing or stitching

Rate of discharge Of a neuron, the rate at which the neuron depolarizes

re- Back or again; curved back

Reciprocal Interchangeable

Reflex Motor acts that are involuntary responses to stimulation

Reissner's membrane/'raizn τ z/ Membranous separation between scala vestibuli and scala mediaRelative micrognathia/maikr τ næθi τ / næθi τ he hypoplasia of the mandible relative to the maxillaResidual volumeIn respiration, the volume of air remaining after a maximum exhalation

Resonant frequency Frequency of stimulation to which a resonant system responds most vigorously

The portion of the vocal tract through which the acoustical product of vocal

The portion of the vocal tract through which the acoustical product of vocal fold vibration resonates (usually the oral, pharyngeal, and nasal cavities combined; sometimes referring only to the nasal cavities and nasopharynx)

Respiration The process of exchange of gas between an organism and its environment

Respiratory physiology The study of function in respiration

Respiratory system The physical system involved in respiration, including the lungs, bronchial

passageway, trachea, larynx, pharynx, and oral and nasal cavities

Resting lung volume The volume of air remaining within the lungs after quiet tidal expiration

(aka expiratory reserve volume)

Resting potential Voltage potential differences that can be measured from the cochlea at rest

retro- Backward, toward the rear

Rhinorrhea /rainə'riə/ Liquid discharge from the nose

Rhombencephalon /rambən'sɛfəlan/ Embryonic division of the brain from which the pons,

cerebellum, and medulla oblongata ultimately arise

Rima glottidis / raīmə gla'tidis/ Space between the vocal folds; glottis

Rima vestibuli /ˈramə vɛ'stɪbjuli/ The space between the false (ventricular) vocal folds

Root The part of an organ hidden within other tissues

Rostrum / rastrəm/ A beaked or hooked structure

Round window The opening between the scala tympani of the inner ear and the middle ear

space

-rrhea A flowing

Ruga, rugae /'rugə//rugeī/ Folds or creases of tissue

Saccule The smaller of the vestibular sensory mechanisms housed within the vestibule

of the inner ear

Sagittal plane /'sædʒɪtəl/ Divides body or body part into right and left

Scala media /'skeīlə/ The middle space of the cochlea created by the membranous

labyrinth, containing the sensory organ of hearing

Scala tympani /'timpani/ The peripheral cavity of the cochlea that communicates with the

middle ear via the round window

Scala vestibuli /'skeɪlə vɛ'stɪbjulı/ The peripheral cavity of the cochlea that communicates

with the middle ear via the vestibule and oval window

Scaphoid fossa /'skæfoid 'fasə/ The region between the helix and antihelix

scirrho-, sclero Hard

-sclerosis /sklə/osis/ Hardening

scolio- Curved

Segmental Divided into segments

Selective enhancement Relative benefit of auditory signal arising from resonance of the auditory

mechanism

Sellar /'sɛlə/ Saddlelike

semi- Half

Semicircular canals Canals of the vestibular system, responsible for sensation of movement of the

head in space

Sensation Awareness of body conditions

Septum /'septəm/ A divider

Shearing action The bending action of the hair cells arising from the relative movement of the

basilar membrane and tectorial membrane during auditory stimulation

Short association fibers Neurons of the cerebrum connecting regions within the same hemisphere

sinistro- Left

Sinus A cavity or passageway
Skeletal muscle Striated or voluntary muscle

Slow twitch Muscle fibers displaying a slow modal response

Smooth muscle Visceral muscle

Soft palate The musculotendinous structure separating the oropharynx and nasopharynx;

aka *velum*

Soma A cell body

Somatic muscle Skeletal muscle: striated muscle

somato- Pertaining to the body

Somesthetic /soməs'θəεtik/ Pertaining to awareness of body sensation

Sound wave The acoustical manifestation of physical disturbance in a medium

Spatiotopic /speīsio'tapīk/ The physical array of many of the regions of the cerebral

cortex that defines the specific region of the body represented (e.g., the pre-

and postcentral gyri)

Special senses Olfaction, audition, and vision

Special somatic afferent Cranial nerves that serve the special body senses such as vision and hearing

Special visceral afferent Cranial nerves that provide information from the special visceral senses of

taste and smell

Special visceral efferent Cranial nerves that innervate striated muscle of branchial arch

origin, including the larynx, pharynx, soft palate, face, and muscles of

mastication

Spectral analysis Analysis of an acoustical signal to determine the relative contribution of

individual frequency components

Speculum /'spɛkjuləm/ Instrument used to examine orifices and canals

Spheroid /'sfiroid/ Shaped like a sphere Rate of discharge of a neuron Spike rate

Spinal column The vertebral column

Spinal cord The nerve tracts and cell bodies within the spinal column

Spinal cord segment A segment of the spinal cord corresponding to a vertebral region

Spinal nerves Nerves arising from the spinal cord

Spiral ligament Region of scala media to which stria vascularis is attached **Spiral limbus** Region of scala media from which the tectorial membrane arises **Spirometer** /spair'amətə/ Device used to measure respiratory volume **Stapedius** /stə'pidiəs/ Muscle of middle ear that acts on the stapes

/'steipiz/ The final bone of the ossicular chain **Stapes**

Narrow steno-

Stereocilia /sterio'sıliə/ Minute cilia protruding from the surface of hair cells **Stereognosis** /'steriagnosəs/ Ability to recognize objects through tactile sensation

strepto-Swift

Stress In speech, the product of relative increase in fundamental frequency, vocal

intensity, and duration

Stria vascularis 'striə væskju'lerıs/ Vascularized tissue arising from the spiral ligament of

the scala media

Striated Striped

Strohbass Glottal fry; pulse register

sub-Under

Subglottal /sʌb'glatl/ Beneath the glottis

Subglottal pressure Air pressure generated by the respiratory system beneath the level of the vocal

folds

Sulcus /'sʌlkəs/ A groove

Summating potential A sustained, direct current (DC) shift in the endocochlear potential that

occurs when the organ of Corti is stimulated by sound

sup-Under; moderately super-Above; excessively **Superficial** Near the surface

Superior The upper point; nearer the head

Superior olivary Brainstem nuclear complex primarily responsible for localization of sound in

complex

Supination /supi'nei∫ən/ Placement in the supine position **Supine** /'suparn/ Body in horizontal position with face up

Above, upon supra-

Supraverted /suprə 'vət ɪd/ Turning up

Surface anatomy Study of the body and its surface markings, as related to underlying structures

760 Glossary

Surfactant /sə/fæktənt/ A chemical agent that reduces surface tension

Suture /'sut [3/] The demarcation of union between two structures through immobile

articulation

sym- With or together

Symphysis /sɪmfɪsɪs/ A type of union of two structures that were separated in early

development, resulting in an immobile articulation

syn- With or together

Synapse /'sɪnæps/ The junction between two communicating neurons

Synaptic cleft The region between two communicating neurons into which neurotransmitter

is released

Synaptic vesicles /sɪ'næptɪk 'vɛsəklz/ The saccules within the end bouton of an axon,

containing neurotransmitter substance

Synergist /'sɪnə·dʒɪst/ A muscle in conjuction with another muscle to facilitate

movement

Synovial fluid /sɪnoviəl/ The fluid within a synovial joint
System A functionally defined group of organs

Systematic anatomy Descriptive anatomy

tachy- Swift; fast

Tactile Referring to the sense of touch

-tarsal Ankle

Tectorial membrane /tɛk'toriəl/ The membranous structure overlying the hair cells of the cochlea

Teleceptors /'tɛlɛsɛpt♂z/ Sensory receptors responsive to stimuli originating outside

the body

Telencephalon /tɛlɛn'sɛfəlan/ Embryonic structure from which cerebral hemispheres and

rhinencephalon develop

telo- Far from, toward the extreme

Telodendria /teloden'driə/ The terminal arborization of an axon

Tendon /'tendən/ Connective tissue attaching muscle to bone or cartilage

Tensile strength The quality of a material that provides resistance to destructive pulling forces

Tensor tympani /'tɛnsər 'tɪmpənɪ/ Middle ear muscle acting on the malleus

Teratogen /te'rætodʒən/ An agent that causes abnormal embryonic development

tetra- Four

Thermoreceptors Sensors responsive to temperature

Thorax The part of the body between the diaphragm and the seventh cervical vertebra

Thrombosis /θram'bosis/ Formation of a blood clot in the vascular system

Thrombus / 'θrambəs/ An obstructing blood clot

Tidal volume The volume inspired and expired during normal, quiet respiration

Tissue recoil The property of tissue that causes it to return to its original form after

distention and release

-tomy Cutting

Tonic Pertaining to muscular contraction

Tonotopic arrangement /tonə'tapık/ The arrangement of auditory nerve fibers such that fibers

innervating the apex process low-frequency information, while fibers in the

basal region process high-frequency information

Torque Rotary twisting

Torsiversion /torsə'vəzən/ Rotating a tooth about its long axis

Torso The trunk of the body

Total lung capacity Sum of tidal volume, inspiratory reserve volume, expiratory reserve volume,

and residual volume

Tracts A bundle of nerve fibers in the central nervous system

Tragus /'treiges/ Flaplike landmark of auricle approximating the concha

trans-Beyond or on the other side

Transduce To change from one form of energy to another

Transducer Mechanism for converting energy from one form to another

Transverse At right angles to the long axis

Traveling wave The wavelike action of the basilar membrane arising from stimulation of the

perilymph of the vestibule

Tremor Minute, involuntary repetitive movements

tri-Three

Triangular fossa /'traiængjulæ fasə/ Region between the crura anthelicis

Trifurcate /'traif&keit/ To divide into three parts

Trochleariform process /trakli'arəform 'prases/ Bony outcropping of middle ear from which the

tendon for the tensor tympani arises

-trophic Related to nourishment

-trophy Growth, usually by expanding

-tropy Implies seeking or heading for something Trunk The body excluding head and limbs

Tubercle /'tub&kl/ A small rounded prominence on bone

Tunnel of Corti Region of the organ of Corti produced by articulation of the rods of Corti

Turbulence Disturbance within fluid or gas caused by irregularity in its passage

Tympanic membrane The membranous separation between the outer and middle ear, responsible for

initiating the mechanical impedance-matching process of the middle ear

Umbo /'Ambo/ The most distal point of attachment of the inner tympanic membrane

to the malleus

uni-One

Upper extremity The arm, the forearm, wrist, and hand

Utricle /'jutrikl/ Regions of vestibule housing the otolithic organs of the vestibular

system

Vascularized /'væskjulæaīzd/ To become vascular

Vasoconstriction /væso'kənstrık[ən/ Decrease in diameter of blood vessel

Velum /'viləm/ Soft palate Ventilation Air inhaled per unit time

Ventral Pertaining to the belly or anterior surface

762 Glossary

Ventricular system /ven'trɪkjulə/ System of cavities and passageways of the brain and spinal

cord through which cerebrospinal fluid passes

Venules /'vɛnulz/ A minute vein Vestibule /'vɛstəbjul/ Entryway

Viscera /'visə-ə/ Internal organs within a cavity
Visceral /'visə-əl/ Pertaining to internal organs

Vital capacity The total volume of air that can be inspired after a maximal expiration

Vocal fundamental

frequency

Primary frequency of vibration of the vocal folds

Vocal intensitySound pressure level associated with a given speech productionVocal jitterCycle-by-cycle variation in fundamental frequency of vibration

Voiced Speech produced using the vibrating vocal folds **Voiceless phonemes** Phonemes produced without the use of vocal folds

WaveformGraphic depiction of change in amplitude of vibration over timeWet spirometer/spair'amətə/ Device used for measurement of respiratory volumes

Index

function for speech; Lips; Mandible; Pharynx; Tongue; Velum or soft palate skull, views of, 273-282 source-filter theory of vowel production, 267-271, 377 See also Cavities of the vocal tract; Cranial skeleton, bones of: Dentition: Face, bones of: Muscles of the face: Muscles of the mouth Articulation and resonation, physiology of, 377-404 coordinated articulation, 390-398 central control theories, 391–392 dynamic or action theory models, 392-393 hierarchical elements of speech, 390-391 development of articulatory ability, 384-385 lips, 378-379 mandible, 379-380 speech function, 378-379 tongue, 380-383 central tongue grooving, 382 muscles of tongue movement, 381 posterior tongue elevation, 383 relaxation of lateral margins, 382 tongue body depression, 383 tongue narrowing, 382 tongue protrusion, 382 tongue retraction, 382–383 tongue tip depression, 381 tongue tip deviation, left and right, tongue tip elevation, 380 unilateral tongue weakness, 380 velum, 383-384 Articulatory goals, 392 Articulatory system, definition, 26, 267 Aryepiglottic folds (arytenoids), 169, 172, Aryepiglottic muscles, 172, 192, 196 Arytenoid cartilages, 169, 181-183, 185 Aspiration, 72 Aspiration pneumonia, 72, 411, 417 Assimilation, 383 Association regions (association areas), 672, 678-681 limbic association area, 678, 679 prefrontal association area, 679 temporal-occipital-parietal region, 678 Astrocytes, 532, 538 Athetosis, 676 Atmospheric pressure (P_{atm}), 145, 151 Atrophy, definition, 603

A band, 660 Abdomen, definition, 4 Abdominal aponeurosis, 107, 113, 115-116 Abdominal fixation, 224 Abdominal muscles of expiration. See Muscles of forced expiration Abductor paralysis, 210, 257 Absolutely refractory period (absolute refractory period), 651 Accessory cuneate nucleus, 588 Accessory muscles of inspiration. See Muscles of inspiration Accessory muscles of neck, 97-100 See also Muscles of inspiration Accessory muscles of upper arm and shoulder, 100-106 See also under Muscles of inspiration Acetylcholine, 655, 658, 676 Acoustic reflex (stapedial reflex), 458 Actin protein, 660 Action potential (AP), 650 Active transport, 650–652 Adductor paralysis, 210 Adenosine triphosphate (ATP), 650, 660,661 Adhesions, 76 Adipose tissue, 11, 13 Aditus laryngis, 174 Aditus to the mastoid antrum, 460 Afferent, definition, 25, 529 Age, effects of changes in oral and velar structures, 406-407 changes in pitch and vocal fold length, 244 increase in alveoli numbers with age, 137-138 lungs, age-related changes, 136-138 phonological development, 390 respiration rates as a function of age, 136-138 respiratory volumes and capacities, 143-145 vocal tract development, 387-389 Air, movement through the respiratory system, 75-79 Air pressure, definition and properties, 36 Airway, effect of position on patency, 61 Ala, 293 Alcohol intoxication, 680 Alpha motor neurons, 538, 664

Alveolar (pulmonic) pressure (Pal),

Alveolar ridge, 271, 322, 390, 428

143-144, 145

Alveoli, 35, 69-73, 137-138

Ambulation, 46 Amelogenesis imperfecta, 316 Amphiarthrodial joints, 18, 21 See also Cartilaginous joints Ampulla, 464-465, 467 Amygdala, 679 Amygdaloid body (or amygdala), 567 Amyotrophic lateral sclerosis (ALS), 24, 156, 385, 533 Anastomoses, 575 Anatomical dead space, 141 Anatomical position, 5 Anatomical terms, 701 (app) Anatomy, basic elements, 1-33 definition, 1, 3 terminology, 4-10 Aneurysm, 190, 210, 575, 683, 686 Angiology, definition, 2 Angular gyrus, 560 Anosmia, 595 Anterior (anterior vertical, superior) semicircular canals, 464 Anterior, definition, 7 Anterior and middle cerebral arteries, 573 Anterior and posterior malleolar folds, Anterior and posterior spinal arteries, 573 Anterior communicating artery, 575 Anterior funiculus, 625 Anterior-posterior mode of phonation, 238 Anterior spinocerebellar tract, 625 Anterior spinothalamic tract, 625 Antihelix, 448 Antitragus, 448 Apert syndrome, 23 Aphasia, 684-688 Aphonia, 234 Apical pleurae, 75-76 Apnea, 675 Aponeuroses, 17, 107, 113, 115-116, 357 Appendicular skeleton, 5 Applied (clinical) anatomy, definition, 2 Approximation, 185 Apraxia, 393 Arachnoid mater, 541, 546 Arcuate fasciculus, 566, 687 Arnold-Chiari malformation, 543 Arthrology, definition, 2, 3 Articulation, muscles of, 328 definition, 17, 267 Articulation and resonation, anatomy of, 267-376 articulators, 271-283. See Alveolar

ridge; Hard palate; Teeth

Fauces; Hyoid bone; Laryngeal

moveable articulators. See Cheeks;

Attack, 232 **763**

Audition	caudate nucleus, 567–568	C
neurons and, 538	corpus striatum, 568	
definition, 447	globus pallidus, 567	Calamus scriptorius, 585-586
Auditory brainstem response (ABR)	Basal sulcus, 586 Baseplate or basement membrane, 11	Calcarine sulcus, 561
testing, 649 Auditory mechanism, 479, 482–487	Basilar artery, 573	Canine, definition, 287
Auditory pathway responses, 499–513	Basilar membrane	Capacity, definition, 138
auditory pathway responses, 455 515	hair cell stimulation, 486–490	Cardiopulmonary resuscitation (CPR), 59
representation, 500	resonance, 480	Caries, 313
cerebral cortex, 505–513	shearing action of traveling wave,	Carina trachea, 61
cochlear nucleus (CN), 499-503	485–486	Cartilage, 11, 13, 16
buildup neurons, 501	spectral analysis, 483	bone articulation and, 17
chopper responses, 499	structure, 469	bone development and, 17
onset responses, 499	vibratory pattern, 484	hyaline cartilage, 11, 13, 16, 60
pausers, 501	Basilar portion, 590	ribs and, 55 yellow (elastic) cartilage, 11, 13, 16
primary-like responses, 499	Basket cells, 578	Cartilaginous joints, 18, 19, 21
inferior colliculus (IC), 504	Bell's palsy, 606	Cartilaginous structure, 166
medial superior olive (MSO), 608	Belt, auditory pathway responses and, 507	Cauda equina, 617
superior olivary complex (SOC),	Bernoulli effect, 227, 257	Caudate nucleus, 567
502–503	Bipolar neurons, 538	Cavities of the vocal tract, 320–327
characteristic delay, 503 contralateral stimulation, 503	Bite blocks, 271, 285, 693 Bitter taste, 419	See also Buccal cavity; Nasal cavity;
E-E (excitatory-excitatory) responses,	Blood, as connective tissue, 11, 13	Oral cavity; Pharynx (pharyngeal
503	Blood-brain barrier, 534, 538	cavity)
E-I (excitatory-inhibitory) response,	synaptic pruning, 670	Cavum conchae, 448
503	Body regions, terminology, 4	Central nervous system (CNS), 527–528
ipsilateral stimulation, 503	Body systems, 26–29	anatomy of, 531–633
lateral superior olive (LSO, or	Bolus, definition, 63, 225, 406	neurons and, 531–540
S-segment), 502-503	Bone, types, 11, 13	cerebrospinal fluid (CSF) and, 546–549
medial superior olive (MSO), 502-503	Bones, 17, 21	hierarchical order of complexity for
Auditory physiology, 479-520	Boyle's law, 36, 119, 147, 149	structures, 531 See also Brainstem; Cerebrum;
inner ear, 482–513	Brachial plexus, 101, 104, 118	Cranial nerves; Nervous system;
auditory mechanism, mechanical	Brain mapping, 682	Neuroanatomy; Neurons,
events, 479, 482–487	Brainstem, 582–594	anatomy of; Spinal cord
auditory pathway responses, 499–513	anterior view, 583	Central sulcus (Rolandic sulcus, Rolandic
electrical events, 487–488	deep structure, 587–594 function, 531	fissure), 558
neural responses, 491–499 resting potentials, 489–490	lateral view, 584	Cerebellar cortex, 576-580
traveling waves, 483–487	medial view and sagittal section, 523	basket cells, 578
vestibular mechanism, 482	medulla oblongata (medulla), 583,	cellular layer, 578
middle ear, 481–482	587–588	Golgi cells, 578
outer ear, 480-481	midbrain, 587, 592-594	granular layer, 578
See also Hearing, anatomy of	pons, 586-587, 590-592	molecular layer, 578
Auditory pollution, 488	posterior view, 585, 588	Purkinje cells, 537, 579, 580 Purkinje layer, 578
Auricular cartilage, 450	reflexes mediated by brainstem,	stellate cells, 578
Auricular tubercle (Darwin's tubercle),	665–666	Cerebellar function, 531, 581
448	superficial landmarks, 582–587	Cerebellar nuclei
Automaticity, 521	Breathy phonation, 233, 241	dentate nucleus, 579-580
Autonomic, definition, 15	Breathy vocal attack, 232	emboliform nucleus, 580
Autonomic nervous system (ANS), 528–529	Breathy voice, 233, 234, 241 Broca, Paul, 669–670	fastigial nucleus, 580
Auxiliary laryngeal musculature, 196	Broca's aphasia, 687	globose nucleus, 580
Axial skeleton, 5	Broca's area	nucleus interpositus, 580
Axodendritic (excitory) synapses, 535	apraxia and, 393	Cerebellar peduncle (brachia pontis), 586
Axon hillocks, 533	in cerebral cortex, 559	Cerebellar peduncles
Axons, 532-533	speech motor functions and, 559	dentatothalamic fibers, 581
Axosomatic (inhibitory) synapses, 535	Brodmann, Korbinian, 551	inferior cerebellar peduncle (restiform body), 578, 581
	Brodmann map of cerebrum, 551, 559, 598, 629, 672	middle cerebellar peduncle (brachium
_	Bronchi	pontis), 578, 581
В	bronchial tree, 63-64, 69, 72-75	superior cerebellar peduncle (brachium
	lobar or secondary bronchi, 63	conjunctivum), 578, 580, 587 Cerebellopontine angle, 586
Babinski reflex, 630	mainstem bronchi (bronchial tubes),	Cerebellum, 576–582
Background activity, definition, 521	61-63	anterior lobe (superior lobe), 578
Background tonicity, 522	terminal respiratory bronchioles, 63	cerebellar cortex, 576–580
Ballism, 571	Bronchoscopy, 290	cerebellar function, 531, 581
Ballism and hemiballism, 676	Buccal cavity, 322–323 Buccinator muscle, 323, 330, 332	cerebellar nuclei, 580
Basal ganglia, 567–568	Buccinator muscle, 323, 330, 332 Bulb or bulbar, 530	cerebellar peduncles, 580-581
background movement and, 522	Date of Dateat, 550	coordination and, 522

coordination and, 522

falx cerebelli, 542 vertebral division Chiari malformation, 543 flocculi, 578 anterior and posterior spinal arteries, Chiasma, 300 flocculonodular lobe, 578 Chondroglossus muscle, 345 basilar artery, 573 intermediate and lateral cerebellar Choreiform movements, 676 regions, 578 posterior cerebral arteries, 573 Cilia, 11, 73 medial view and sagittal section, 523 posterior inferior cerebellar artery, Cingulate gyrus, 536, 566 middle lobe (inferior lobe), 578 Cingulum, 566 neocerebellum (pontocerebellum), 578 superior and anterior inferior Circle of Willis, 575 nodulus of vermis, 577 cerebellar arteries, 573 Clava or gracilis tubercle, 585-586 primary fissure, 577 Cerebrum, 549-563 Clavicle, 51 spinocerebellum (paleocerebellum), 578 amygdaloid body (or amygdala), 567 Clavicular breathing, 99 tracts of the cerebellum, 580 anatomy, 540 Cleft lip, 296 vermis, 578 basal ganglia, 567-568 Cleft palate, 287, 296 Brodmann map of cerebrum, 551, 559, Clivus, 300, 361 vestibulocerebellum (archicerebellum), 598, 629, 672 Coarticulation, 391 Cerebral aqueduct, 547, 587, 593 cerebral hemispheres, 549, 558-560, Coccygeal ligament, 617 Cerebral cortex, 505-513, 549-550 681-683, 691 Coccyx (coccygeal vertebrae), 41, 48, 51 arcuate fasciculus, 566, 687 cerebral longitudinal fissure, 551, 558 Cochlear canaliculus or cochlear association areas, 672 convolutions or gyri (singular, gyrus), aqueduct, 466 auditory pathway responses, 505-513 553, 558 Cochlear duct (scala media), 468-471 basilar membrane, 469, 484 central sulcus (Rolandic sulcus, diencephalon, 570 Rolandic fissure), 558 epithalamus, 570-571 endocochlear potential, 489 cingulum, 566 fissures, 553 inner hair cells (IHC), 469-473, convolutions or gyri (singular, gyrus), function, 531 490-494 553, 558 hippocampal formation, 568-570 organ of Corti, 469-473, 484, 490 corona radiata, 565 hypothalamus, 571–572 outer hair cells, 469-473, 485-489 fissures, 553 inferior surface, 5 Reissner's membrane, 469 frontal lobe, 558-559 landmarks, 551-558 spiral ligament, 469 lateral sulcus (Sylvian fissure), 558 higher-order areas of processing, 672 stereocilia, 470 stria vascularis, 469 homunculus representing cerebral lavers of, 549-551 structure, 468-471 cortex, 560 lesions of, 557 inferior surface, 563-564 medial view and sagittal section, 523, tonotopic array, 493, 673 insular lobe (insula, or island of Reil), vestibular system, 467-468 558, 561-562, 680, 689 meningeal linings, 540 Cochlear labyrinth. See Membranous internal capsule, 565 nonpyramidal cells, 551 labyrinth; Osseous cochlear lateral and superior views, 554 putamen, 567 labyrinth lateral sulcus (Sylvian fissure), 558 pyramidal cells, 529, 537, 549 Cochlear microphonic, 489 limbic lobe, 563 size of, 561 Cochlear nucleus (CN) limbic system, 562 striatum, 568 auditory pathway responses, 499-513 lobes of, 553-562 subcortex, anatomy of, 567-573 buildup neurons, 501 medial surface, 563 subdural hematoma, 542 chopper responses, 499 medial view and sagittal section, 558 subthalamic nuclei and substantia onset responses, 499 myelinated fibers, 564-565 nigra, 567 pausers, 499 occipital lobe, 558, 561 subthalamus, 571 primary-like responses, 499 sulci (singular, sulcus), 553, 558 operculum, 562 buildup neurons, 501 optic radiation, 565, 598 superior surface, 5 chopper responses, 499 parietal lobe, 558, 559-560 voluntary activities and, 522 inhibitory patterns, 501–502 regions of primary activity, 672 See also Cerebral cortex; onset responses, 499 temporal lobe, 558, 561 Cerebrovascular system pausers, 501 uncinate fasciculus, 566 Cerumen, 450, 451 primary-like responses, 499 Cerebral hemispheres, 549, 558-560, Cervical plexus, 85 tonotopic arrangement, 499, 609, 673 681-683, 691 Cervical vertebrae (C1-C7), 42-46 Cognition, 689 Cerebral longitudinal fissure, 551, 553, 558 atlas (C1), 43 memory, 690 Columella, 329 Cerebrospinal fluid (CSF), 546-549 axis (C2), 43 Cerebrospinal fluid rhinorrhea, 595 dens process (odontoid process), 43 Combined sensations, 524 Cerebrovascular accidents (CVA), 210, inferior articular facet, 43, 45 Combining forms, 703-706 (app) pedicle, 45 683-684, 689 Compact bone, 11, 13 Cerebrovascular system, 573-576 posterior tubercle, 43 Comparative anatomy, definition, 2 carotid division superior articular facet, 43, 45 Compressive strength, 13 anterior and middle cerebral arteries, transverse processes, 45 Concentration gradients, 649 Conceptual system, 390 vertebral foramina, 43 internal carotid arteries, 573 Channel proteins, 650 Concha (concha auriculae), 448 circle of Willis Characteristic delay, 503 Conduction aphasia, 566, 687 anastomoses, 575 Checking action, 158-159 Conduction velocity, 538 Cheeks, 271, 322-323, 330 anterior communicating artery, 575 Condylar and coronoid processes of radicular arteries, 575 See also Buccal cavity mandible, 283 Chemoreceptors, 419, 525 major vascular supply of cerebral Condylar joints, 21 cortex, 573 Chewing. See Mastication and deglutition, Cone of light, 451, 452

neurophysiology of

Congenital mandibular hypoplasia, 287

venous system, 575-576

Connective tissue, 11, 13-14 X vagus nerve, 611-613 caries, 313 Contact ulcers, 194 cough reflex and, 78, 223, 434 dental arches, 307-310 Contralateral innervation of frontal lobe, in larynx, 183, 189, 191 dental development, 313-316 pharyngeal branch, 613, 614 age of eruption of teeth, 313, 316 Conus elasticus, 172 recurrent laryngeal nerve, 613 clinical eruption, 313 superior laryngeal nerve, 614 Conus medullaris, 617 deciduous or shedding teeth (milk Convergence, 655, 656 teeth), 313-316 XI accessory nerve, 98, 614 Convolutions or gyri (singular, gyrus), XII hypoglossal nerve, 204, 614-615 intraosseous eruption, 313 Cranial skeleton, bones of, 298-307 periodontal ligament, 314 553, 558 Coordinative structures, 393 frontal bone, 302 permanent teeth, 313-316 Core, auditory pathway responses occipital bone, 302, 307 successional teeth, 316 parietal bones, 302 and, 507 superadded teeth, 316 Corniculate cartilages, 169, 181-183 sphenoid bone, 300 dental occlusion, 316-320 temporal bone, 302. Corona radiata, 565 Class I malocclusion, 317–318 Class I occlusal relationship Coronal sections, 6 See also Skull Corpora quadrigemina, 587 Craniosacral system or parasympathetic (neutroclusion), 317 Corpus or body of the vertebra, 42 system, 528 Class II malocclusion, 317 Corpus striatum, 568 Craniostenosis, 305 Class III malocclusion, 317 Craniosynostosis, 23 Corticobulbar tract, 631 distoversion, 318 Corticopontine projection, 580 Cranium. See Cranial skeleton, bones of infraversion, 318 Cribriform plates (ethmoid bone), 300 Corticopontine tract, 592 labioversion, 318 Corticospinal tract, 629-630 Cricoarytenoid joint, 185 linguaversion, 318 Costal pleurae, 75-76 Cricoid cartilage, 168, 179, 181, 185 mesioversion, 318 Cotylica, 21 Cricopharyngeus muscle of inferior occlusion, definition, 316-317 Coughing, 78, 223 pharyngeal constrictor, 205, 413 overbite, 317 CPR (cardiopulmonary resuscitation), 59 Cricothyroid joint, 168-169, 184-185, 194 overiet, 317 Cranial nerves, 595-616, 729-732 (app) Cricothyroid muscle, 193 persistent closed bite, 319 classification Cricotracheal ligament, 171 persistent open bite, 318 general somatic afferent nerves Crista ampularis, 467 relative micrognathia and, 317 Crista galli (ethmoid bone), 300 (GSA), 595, 601-602, 610-611 supraversion, 318 general somatic efferent nerves Critical limit of membrane channels, 652 torsiversion, 318 (GSE), 595, 599-601, 603 Crura anthelicis, 448 fused teeth, 316 general visceral efferent nerves Crus cerebri, 587, 592 gingival or gum line, 310 (GVE), 595, 599-601, 603-605, Crus commune, 465 microdontia, 316 CSS (chewing, sucking, and swallowing), supernumerary teeth, 316, 320 418-419, 432 teeth, description, 307-313 special somatic afferent nerves (SSA), See also Mastication and deglutition 596-598, 606-610 bicuspids or premolars, 311 special visceral afferent nerves Cuneate tubercle, 586 buccal surface, 311 Cuneiform cartilage, 170, 183 cingulum, 311 (SVA), 595-596, 603-605, 610-611 special visceral efferent nerves (SVE), Cuneocerebellar tract, 580, 588 components, 310 595, 601-605, 610-611 Cuneus, 561, 563 crown, 310 I olfactory nerve, 595-596 cuspid (canine; eye tooth), 311 Cupid's bow and, 329 II optic nerve, 596-598 Cupola (cochlear duct), 467 dentin, or ivory, 310 III oculomotor nerve, 599-601 Cycles per second, 261 distal surface, 310 Cymba conchae, 448 IV trochlear nerve, 601 enamel, 310 IX glossopharyngeal nerve, 420-422, Cytology, definition, 2, 3 incisors, 311 610-611 lingual surface, 311 lesions of cranial nerves, 598-615 medial surface (or mesial), 310 V trigeminal nerve, 201, 601-602 molars, 313 D VI abducens nerve, 603 neck, 310 VII facial nerve, 420-422, 603-605 occlusal surface, 311 cervicofacial division, 605 roots, 313 Dead air (dead space air), 69, 139, 141 chorda tympani, 604 surface referents, 311 Decussation, definition, 682 geniculate ganglion, 604 types of teeth, 311 Decussation of the pyramids, 588 prominence in middle ear, 460 terms and definitions, 312 Deep, definition, 8, 10 temporofacial division, 605 Depolarization, 650 Deep sensations, 524 VIII vestibulocochlear nerve (auditory Depressor anguli oris (triangularis) Deglutition (swallowing). See Mastication nerve), 606-610 muscle, 330, 335 and deglutition, neurophysiology acoustic branch, 606 Depressor labii inferioris muscle, 330, 334 of; Mastication and deglutition, auditory pathway, 499, 609 Dermatomes, 619 physiology of efferent component, 608 Descending abdominal aorta, 83 Dendrites, 532 high spontaneous rate (low-Descriptive (systematic) anatomy, Dendrodendritic synapses, 535 threshold) fibers, 490 definition, 2, 3 Dental arches, 307-310 Developmental anatomy, definition, 2, 3 low spontaneous rate (high-Dentate gyrus, 570 Developmental apraxia of speech, 522 threshold) fibers, 490 Dentate nucleus, 579-580 neural responses, 490 Diadochokinesis, 253-254 Dentatothalamic fibers, 581 Diaphragm organ of Corti, 469-473 Denticulate ligaments, 542, 617 vestibular branch, 606-607 central tendon, 81, 82-86 Dentition, 307-320 whole-nerve action potential, 490 crura, 82

amelogenesis imperfecta, 316

1: 1	El . 1 1 (ECC) 242	F (C 1 1 C1 520 622
diaphragmatic hiatuses, 83	Electroglottograph (EGG), 242	Extrafusal muscle fibers, 538, 622,
phrenic nerves and, 77–78, 85–86	Electrophysiological techniques, 2	662–665
position during inspiration and passive	Ellipsoid joints, 21	Extrapyramidal system (indirect system),
expiration, 106–107	Emboliform nucleus, 580	529, 665, 675–676
role in inspiration, 35, 77, 80–86	Embolus, 575	Extrinsic laryngeal muscles, 187, 200,
Diaphragm activity, 149, 151	Emotional lability, 689	716–718 (app)
Diaphragma sella, 542	Emphysema, effects on alveoli, 74	Extrinsic tongue muscles, 342–346
	- •	
Diaphragmatic pleura, 75–76	En passant synapses, 535	chondroglossus muscle, 345
Diarthrodial joints, 18, 21	End-effectors, 392	genioglossus muscle, 205, 342–344
See also Synovial joints	Endocochlear potential, 489	hyoglossus muscle, 344
Diencephalon, 530, 531, 570	Endocrine system, 26	palatoglossus muscle, 345
Digastricus muscle, 200–201, 350	Endolymph, 466, 467	styloglossus muscle, 345
Digestive system, 26	Endolymphatic duct, 468	
Dilate, definition, 224	Endoscopes, 290	
Diplopia, 600	Endoscopy, 290	
Directions Into Velocities of Articulation	Epidural space, 541	F
		•
model (DIVA model), 394–398	Epiglottis, 169, 183	
Dissection, 1	Epimysium, 23	Face, bones of, 283-307
Distal, definition, 9, 10	Epithalamus, 570–571	hyoid bone, 169, 183, 271, 298, 324
Distoversion, 318	Epithelial tissue, 10, 11, 15	lacrimal bones, 298
DIVA model of speech production, 394–398	Equipotentiality, 671	mandible, 283-285, 379-380
Divergence, 656	Erector spinae (sacrospinal) muscles, 94	maxillae, 285–287
Dopamine, 592, 655, 676	Esophageal hiatus, 78, 83	nasal bones, 285, 287
Dorsal, definition, 5, 8	Esophagus, 63	
	developmental malformations,	nasal conchae, 289–293, 300, 324
Dorsal spinocerebellar tract, 580	-	palatine bones, 289–293, 295
Dorsal trunk, definition, 4	416, 417	vomer, 293
Dorsiflexion, definition, 8	esophageal reflux, 199, 413	zygomatic bone, 293
Dorsolateral sulcus, 584	esophageal stenosis, 416, 417	Face, muscles of. See Muscles of the face
Down syndrome, 452	gastroesophageal reflux, 71, 417	Facets, definition, 179
Dry mouth, 429	lower esophageal sphincter (LES), 417	Facial colliculus, 587
Dry pleurisy, 76	upper esophageal sphincter (UES), 413	Facies, 409
Ductus reuniens, 468	Ethmoid bone, 299–300	False (vertebrochondral) ribs, 56
Dura mater, 540, 546	Eustachian tubes	
Dural tube, 617	_	False vocal folds, 177, 233
_	aeration function, 324, 327, 355, 460	Falsetto, 240
Dysarthria	development, 327	Falx cerebelli, 542
definition, 674	entrance, 324	Falx cerebri, 542–543
dysdiadochokinesia, 676	muscles affecting, 324, 350–353	Fascia, 13, 16, 23
dysprosody, 676	structure, 460	Fasciculations, 674
flaccid dysarthria, 674	Eversion, definition, 9	Fasciculi, 625
hyperkinetic dysarthria, 254, 568, 676	Evoked auditory potentials, definition, 2	Fasciculus cuneatus, 625
hypokinetic dysarthria, 568, 676	Excitation (neurons), 532, 656	Fasciculus gracilis, 625
mixed dysarthrias, 676	Excitatory postsynaptic potential (EPSP),	. ~
spastic dysarthria, 675	656	Fast twitch fibers, 661–662
unilateral upper motor neuron	Expectoration, definition, 169	Fastigial nucleus, 580
	-	Fauces, 271, 322, 437
dysarthria (UUMN), 675	Expiration	Feedback theories, 392
Dysdiadochokinesia, 676	active expiration, 106, 131	Feeding center of hypothalamus, 572
Dysphagia, 169, 411, 417, 426, 613	definition, 35	Fibroblasts, 14, 18
Dyspraxia, 676, 688–689	gravity and, 119, 152	Fibrocartilage, 11, 13
Dysprosody, 676	passive expiration, 106, 131-133	Fibroelastic membrane of larynx, 172
Dystonia, 676	torque and, 132	Fibrous joints, 18, 19, 21
•	See also Muscles of forced expiration	Fibrous tissue, 11, 13
	Expiratory reserve volume (ERV) or	Filiform papillae, 420
	resting lung volume, 139, 141, 158	
E	Extension, definition, 8, 10	Filum terminale, 617
L	External, definition, 8	Fimbria of hippocampus, 569
		Fissures, 553
Ear canal. See External auditory meatus	External auditory meatus (EAM) or ear	Flaccid dysarthria, 674
(EAM) or ear canal	canal, 305, 448–451, 480	Flaccid paralysis, 632
Ears. See Auditory physiology; Hearing,	atresia, 452	Flexion, definition, 8, 10
anatomy of; Inner ear; Middle ear;	auditory function, 480	Floating ribs, 56
Outer ear	cerumen, 450–451, 451	Flocculi, 578
Echolocation, 504	isthmus, 450	
	otitis externa, 451	Foliate papillae, 421
Ectopia cordis, 60	stenosis, 452	Foramen, definition, 283
Edema, 451		Foramina, 42, 45
Edinger-Westphal nucleus, 593	tympanic membrane (TM) and,	Fornix, 569
Effector systems, 392	450–453	Fossa, definition, 287
Efferent, definition, 25, 529	External intercostal muscles, 87–91	Fovea, definition, 283
Elastic fibers, 11, 13	External oblique abdominis muscle, 107,	Frequency, pitch, and pitch change,
Elasticity, 259	114, 116	243–249
Electrochemical gradients, 649	Exteroceptors, 526	age-related changes, 244, 245

Globus pallidus, 567

average fundamental frequency 245	Classary 730, 762 (app)	oval window (for outre westibuli
average fundamental frequency, 245	Glossary, 739–762 (app)	oval window (fenestra vestibuli;
frequency, definition, 244, 261, 479	Glosso-epiglottic fold, 183 Glottal attack, 232	fenestra ovalis), 458, 461, 465
frequency perturbation, 253 frequency selectivity, 496–498		prominence of the stapedial pyramid
habitual pitch, 244–245	Glottal fry, pulse register, or Strohbass, 239	(pyramidal eminence), 460 prominence of the VII facial nerve,
Hertz (Hz), definition, 261	Glottal tensors, 193–195	460
optimal pitch, 244	Glottis (rima glottidis), definition, 150,	promontory, 458
pitch, definition, 243	165, 211	round window (fenestra cochlea;
pitch range, 245	Golgi cells, 578	fenestra rotunda), 458
pitch-changing mechanism, 246–248	Golgi tendon organs (GTOs), 428, 526,	secondary tympanic membrane, 458
resonant frequency, 268	539, 667–668	tympanic muscles, 456–458
subglottal pressure and fundamental	Gomphoses, 21	outer ear, 448–453
frequency, 248	Gradients, 648–650	external auditory meatus (EAM) or
vocal fundamental frequency, 200, 238,	Gravity	ear canal, 305, 448–451
242	expiration and, 119, 152	pinna (auricle), 448–453
vocal jitter, 253	inspiration and, 151	See also Auditory physiology
Frequency perturbation, 253	Gray matter, definition, 535, 563	Hearing, sense of, 525
Freud, Sigmund, 669	Gross anatomy, definition, 2, 3	Heart, 63, 77–78
Frontal bone, 302	Gustation (taste), 419-423	Heimlich maneuver, 85, 107
Frontal epidural hematomas, 546	IX glossopharyngeal nerve, 420-422	Helicotrema, 466, 485
Frontal lobe, 558–559	motor reflexes and, 422-424	Hematoma, 546
contralateral innervation, 559	nerve pathways for taste, 421-424	Hemianopia, 598
inferior frontal gyrus, 559	nucleus of the solitary tract (NST), 421	Hemiballism, 571
middle frontal gyrus, 559	papillae, 419-421	Hemiplegia, 632
motor strip regions and associated	routing and response to taste within the	Hemispheric specialization, 681-683, 691
muscle groups, 559	nervous system, 423	Herniated vertebral discs, 545
pars opercularis (Broca's area, frontal	sense of, 525, 603	Hertz (Hz), definition, 261
operculum), 559	taste buds (taste receptors, taste cells),	Hiatal hernia, 417
pars orbitale (orbital region), 559	337, 419	Higher functioning, 669–693
precentral gyrus (motor strip), 559, 673,	taste pores, 419	afferent inputs, 678
677–680	taste receptors, 421	association regions (association areas),
superior frontal gyrus, 558	ventral posterior medial nucleus	678-681
supplementary motor area (SMA), 559	(VPMN), 421	auditory processing, 673
Frontal sections or frontal view of the	ventral posterior nucleus (VPN), 421	equipotentiality, 671
body, 6, 10	VII facial nerve, 420–422, 603–605	hemispheric specialization, 681–683
Frontopontine fibers, 592	GVA (IX glossopharyngeal general	higher-order areas of processing, 672
Functional residual capacity (FRC),	visceral afferent) component, 433,	lesion studies, 683–692
139, 142	434, 610–611	motor control for speech, 692–693
Functional unity, 16		motor function, 673
Fungiform papillae, 420		motor system lesions, 674–678
Fused teeth, 316	LI CONTRACTOR OF THE CONTRACTO	premotor region, 673, 677
Fusiform face area, 671	Н	primary activity, regions of, 672
Fusiform gyrus, 569, 671		regional equipotentiality, 671
	H zone, 660	somatic sense, 524, 673
	Habenular nuclei and habenular	supplementary motor area (SMA), 673
G	commissure, 570	vision, primary reception area for, 672
U	Hair cell regeneration, 487	visual processing region, secondary, 672 Hinge joints (ginglymus joints), 23
C II I	Hamulus	Hippocampal formation, 568–570
Gall, Joseph, 669	osseous cochlear labyrinth, 465–467	dentate gyrus, 570
Gamma motor neurons (gamma or	sphenoid bone, 300, 332, 354	fimbria of hippocampus, 569
fusimotor efferents), 538, 664, 665	Hard glottal attack, 233	fornix, 569
Ganglia, 529	Hard palate, 271, 285, 287, 321	indusium griseum, 570
Gastroesophageal reflux, 71, 199, 417	Hearing, anatomy of, 447–478	mammillary body, 569
Gastroesophageal reflux disease (GERD), 417	inner ear, 461–476	pes hippocampus, 569
	membranous labyrinth, 461, 464,	Hippocampus, 564
Generator potentials, 525 Geniculate ganglion, 604	467–473 osseous cochlear labyrinth, 461,	Histograms, 491–495
Genioglossus muscle, 200, 205, 342–344	465–467	interspike interval (ISI) histograms,
Geniohyoid muscle, 203, 351	osseous labyrinth, 461–467	495–496
Genu, 563	osseous semicircular canals,	period histogram, 495–496
Gingival or gum line, 310	464–465	post-stimulus time (PST) histograms,
Glabrous skin, 425	osseous vestibule, 461–464	491–495
Glial cells or glia, 11, 531–532, 538, 551	vestibular system, 467–468	Histology, definition, 3
astrocytes, 532, 538	middle ear, 453–461	Horizontal (lateral) semicircular canals,
microglia, 538	aditus to the mastoid antrum, 460	458, 464
oligodendrocytes, 533, 538	cavity, 453	Hyaline cartilage, 11, 16
Schwann cells, 533, 538	mastoid air cells and, 460	Hyoepiglottic ligament, 171, 183
Globose nucleus, 580	ossicles, 453–456	Hyoglossus muscle, 204, 344
Globus pallidus, 567	otitis media, 428, 456	Hyoid bone, 169, 183, 271, 298, 324

otitis media, 428, 456

Hyoid depressors, 206–209 Hyoid elevators, 200–206	effect of signal intensity upon firing rate, 494	Internal oblique abdominis muscle, 107, 114, 116
Hyperextension, definition, 8	interspike interval (ISI) histograms,	Interneurons, 424, 538, 596
Hyperkinetic dysarthria, 254, 568, 676	495–496	Interoceptors, 526
Hypernasality, 189, 324, 383, 603, 613	post-stimulus time (PST)	Interosseous portion, internal intercostal
Hyperpolarization, 656 Hyperreflexia, 632, 675	histograms, 491–495 osseous cochlear labyrinth, 465–467	muscles, 108–110 Interpeduncular fossa, 587
Hypertonia, 632	apex, 465	Interspike interval (ISI) histograms,
Hypertrophy, definition, 233	cochlear canaliculus or cochlear	495–496
Hypoglossal nucleus, 589	aqueduct, 466	Interstitial space, 13, 650
Hypoglossal trigone, 586	helicotrema, 466, 485	Intertragic incisure or incisura
Hypokinetic dysarthria, 568, 676 Hypoplasia, 386	modiolus, 465 osseous spiral lamina, 465, 485	intertragica, 448 Interventricular foramen of Monroe,
Hyporeflexia, 632	perilymph, 466	548
Hypothalamus, 571–572	round window (foramen rotunde),	Intervertebral foramina, 42
Hypotonia, 674	466	Intonation, 255
Hyppocampus, subdivisions of, 569	scala media, 465, 468	Intoxication, 680
	scala tympani, 465, 468	Intracellular resting potential, 489
	scala vestibuli, 465, 468	Intracellular space, 650
I	osseous labyrinth, 461–467 osseous semicircular canals, 464–465	Intrafusal muscle fibers, 538, 663–665 Intraoral (mouth) pressure (P _m), 145
•	ampulla, 464–465, 467	Intraparietal sulcus, 560
Iliacus muscle, 107	anterior (anterior vertical, superior)	Intrinsic laryngeal muscles, 187, 189–200,
Ilium, 49, 51	semicircular canals, 464	715–716 (app)
Impedance, 481	crus commune, 465	Intrinsic ligaments, 172
Incus, 453–456	horizontal (lateral) semicircular canals, 458, 464	Intrinsic tongue muscles, 339–342
definition, 453	posterior (posterior vertical)	Inversion, definition, 9 Ion channels in membrane, 535, 649, 650,
Indirect nervous system (extrapyramidal system), 529, 665, 675–676	semicircular canals, 464	656
Indusium griseum, 570	osseous vestibule, 461–464	Ion transport, 650
Inertia, 259	resting or standing potentials, 489-490	Ipsi, definition, 9
Inferior, definition, 8, 10	cochlear microphonic, 489	Ischium, 49, 51
Inferior cerebellar peduncle (restiform	endocochlear potential, 489	IX glossopharyngeal general visceral
body), 578, 581	spectral analysis of sounds, 483, 487 summating potential, 490	afferent (GVA) component, 433, 434, 610–611
Inferior colliculus (IC), 504, 592 Inferior cornua, 181	temporal analysis of sounds, 483	13 1, 010 011
Inferior frontal gyrus, 559	vestibular system, 467-468	
Inferior longitudinal muscle (tongue), 341	whole-nerve action potential	
Inferior mental spines of mandible, 285	(compound action potential), 490	J
Inferior olivary nuclear complex, 585, 589	Inner hair cells (IHC), 469–473, 490–494 Innermost intercostal muscles, 106, 108,	T 1 0 00
Inferior pharyngeal constrictor, 205, 358–359	111	Jaw jerk reflex, 603 Joints, 18–23
Inferior pontine sulcus, 586	Innervation, definition, 25	amphiarthrodial joints, 18, 21
Inferior vena cava, 83	Innominate or hip bone, 51	cartilaginous joints, 18, 19, 21
Infrahyoid muscles, 188, 200,	Inspiration	condylar joints, 21
716–718 (app)	definition, 35	diarthrodial joints, 18, 21
Infraversion, 318	forced inspiration, 79, 86, 89 quiet inspiration, 79	ellipsoid joints, 21
Inguinal ligament, 51 Inhalatory stridor, 257	See also Muscles of inspiration	fibrous joints, 18, 19, 21
Inhibition (neurons), 532, 656	Inspiratory capacity (IC), 139, 143	gomphoses, 21 hinge joints (ginglymus joints), 23
Inhibitory postsynaptic potential (IPSP),	Inspiratory reserve volume (IRV),	plane synovial joints, 21
656	139, 140	reciprocal joints, 21
Inner ear, 461–476	Insular lobe (insula, or island of Reil), 558, 561–562, 680, 689	saddle joints (sellar joints), 23
auditory pathway responses, 499–513	Intensity and intensity change, 249–252	spheroid (or cotyloid) joints, 21
auditory pathway, schematic representation, 500	definition, 243	sutures, 21 symphysis, 21
cerebral cortex, 505–513	linguistic aspects of pitch and intensity,	synarthrodial joints, 18, 23
cochlear nucleus (CN), 499-513	254–256	synchondrosis, 21
inferior colliculus (IC), 504	Interactions of musculature, 211	syndesmosis joints, 21
superior olivary complex (SOC),	Interaural intensity difference, 503 Interaural phase (time) difference, 503	synostosis, 23
502–503	Intercostal nerves, 85, 87–94, 108, 110	synovial joints, 18, 19, 21
intracellular resting potential, 489 membranous labyrinth, 461, 464,	Interhemispheric fissure, 551	trochoid joints (pivot joints), 23
467–473	Intermediate (longissimus) bundle, 95	
cochlear duct, 468–471	Intermediate tendon, 201	
organ of Corti, 469-473, 484, 490	Internal, definition, 8	K
structure, 468	Internal capsule of cerebral cortex, 565	
vestibular system, 467–468	Internal carotid arteries, 573 Internal laryngeal nerve, 183	Kinesthetic sense, 525, 625
neural responses, 491-499	111011111111111111111111111111111111111	Kinocilium, 467

laryngeal stability, 208

lateral and median glossoepiglottic lateral cricoarytenoid muscle, 189 mylohyoid muscle, 202, 351 ligaments, 171 oblique arytenoid muscles, 191 lateral glosso-epiglottic ligaments, 183 Labioversion, 318 oblique interarytenoid muscles, 191 lateral thyrohyoid ligament, 171 Lacrimal bones, 298 omohyoid muscle, 206 median thyrohyoid ligament, 171 Lacrimal gland, 605 pars oblique, 193 movement of cartilages, 184 Lambdoidal suture, 302 muscular process (arytenoid cartilage), pars recta, 193 Lamina propria, 173 posterior cricoarytenoid muscle, 192 Laryngeal cancer, 189 relaxers, 195 orifice of the larynx, 169 Laryngeal depressors, 200, 206-209 sternohyoid muscle, 206 palpation, 187 Laryngeal development, 246 stylohyoid muscle, 201, 202 pyriform sinus, 172, 183 Laryngeal elevators, 200-206 superior thyroarytenoid muscle, 196 quadrangular membranes, 172 Laryngeal function for speech, 227–252 suprahyoid muscles, 188, 200, rima vestibuli, 177 Bernoulli effect, 227 716-718 (app) superior cornua, 181 frequency, pitch, and pitch change, thyroepiglotticus muscle, 196 thyroepiglottic ligament, 171 243-249 thyrohyoid muscle, 209 thyrohyoid membrane, 171 intensity and intensity change, 249-252 thyromuscularis muscles (muscularis), thyroid angle, 172, 179, 187 as moveable articulator, 271 thyroid cartilage or "Adam's apple," 58, sustained phonation, 234, 237 thyropharyngeus muscle of inferior 168, 179-181, 185 termination, 233 pharyngeal constrictor, 205 thyroid notch, 179, 187 vertical mode, 235-236 triticial cartilage, 171, 181 thyrovocalis muscle (vocalis), 195, 224, vocal attack, 232 valleculae and, 170, 171, 183 vocal register, 235-243 transverse arytenoid muscle, 190 ventricular (or vestibular) folds, 177, anterior-posterior mode of transverse interarytenoid muscle, 190 233 phonation, 238 vestibular ligament, 177 vocal fold paralysis, 210 breathy phonation, 233, 241 See also Larynx, structure and vestibule, 177 breathy voice, 233, 234, 241 mechanism vocal folds, fine structure of, 173 falsetto, 240 Laryngeal saccule, 178 vocal ligament, 172, 174 glottal fry, pulse register, or Laryngeal stability, 208 vocal processes (arytenoid cartilage), Strohbass, 239 Laryngeal stridor, 257, 613 182. See also Laryngeal modal register, 235-238 Laryngeal ventricle (laryngeal sinus), 177 musculature; Vocal folds pressed phonation, 241 Laryngectomees, definition, 169 Lashley, Karl, 669 vertical mode of phonation, 235-236 Laryngectomy, 169 Lateral (external) pterygoid muscle, vocal fundamental frequency, 200, Laryngitis, 178, 194, 199, 234 348 - 349238, 242 Lateral (iliocostocervicalis) bundle, 94 Laryngologists, 173 whispering, 242 Laryngopharynx (hypopharynx), 324 Lateral, definition, 8, 10 whistle register, 240 Laryngoscope, 173 Lateral and anterior corticospinal tracts, Laryngeal function, nonspeech, 223-227 Larynx, structure and mechanism, Laryngeal irritation by toxins, 199 166-187, 223 Lateral and median glossoepiglottic Laryngeal membranes, 170 aditus laryngis, 174 ligaments, 171 Laryngeal musculature, 187-211, aryepiglottic folds (arytenoids), 169, Lateral and superior vestibular nuclei, 592 715-718 (app) 172, 177, 183 Lateral cricoarytenoid muscle, 189 abductor, 192 aryepiglottic muscles, 172 Lateral funiculus, 625 abductor paralysis, 210, 257 arytenoid cartilages, 169, 181-183, 185 Lateral geniculate body (LGB), 570-571, adductor paralysis, 210 biological functions, 166 adductors, 189-192 cartilaginous structure, 166 Lateral glosso-epiglottic ligaments, 183 aryepiglottic muscle, 192, 196 cavities of, 174-179 Lateral spinothalamic tract, 625 auxiliary musculature, 196 conus elasticus, 172 Lateral sulcus (Sylvian fissure), 558 cricopharyngeus muscle of inferior Lateral thyrohyoid ligament, 171 corniculate cartilages, 169, 181-183 pharyngeal constrictor, 205, 413 Latissimus dorsi muscle, 118 cricoarytenoid joint, 185 cricothyroid muscle, 193 cricoid cartilage, 168, 179, 181, 185 Lead exposure, 671 digastricus muscle, 200-201, 350 cricothyroid joint, 168-169, 184-185, 194 Lesions and lesion studies, 683-692 extrinsic laryngeal muscles, 187, 200, cricotracheal ligament, 171 cerebrum, 557 716-718 (app) cuneiform cartilage, 170, 183 cranial nerves, 598-615 genioglossus muscle, 200, 205 epiglottis, 169, 183 dysphagia and X vagus nerves lesions, geniohyoid muscle, 203, 351 false vocal folds, 177, 233 glottal tensors, 193-195 fibroelastic membrane, 172 gamma efferent system, 665 hyoglossus muscle, 204 framework, 166-174 lower motor neurons (LMN), 429, 623 hyoid depressors, 206-209 glosso-epiglottic fold, 183 corticospinal tract, 630 hyoid elevators, 200-206 hyoepiglottic ligament, 171, 183 flaccid dysarthria, 674 inferior pharyngeal constrictor, 205 hyoid bone, 183, 169 tongue deviation on protrusion, 382 infrahyoid muscles, 188, 200, inferior cornua, 181 VII facial nerve, 604, 606 716-718 (app) inner larynx, 170 vocal fold paralysis, 210 interactions of musculature, 211 intrinsic ligaments, 172 upper motor neurons (UMN), 428, 623 intermediate tendon, 201 laryngeal membranes, 170 corticospinal tract, 630 intrinsic laryngeal muscles, 187, laryngeal saccule, 178 spastic dysarthria, 675 189–200, 715–716 (app) laryngeal ventricle (laryngeal sinus), VII facial nerve, 604, 606 laryngeal depressors, 200, 206-209 vocal fold paralysis, 210 laryngeal elevators, 200-206

laryngectomy, 169

Levator anguli oris muscle, 330, 333

Levator labii superioris alaeque nasi	depressors, 201	uvular (palatal) reflex, 433–434
muscle, 331, 332–333	development, 387–388	salivation, 429–431
Levator labii superioris muscle, 330, 332–333	mandibular foramen, 285 mandibular hypoplasia, 287	mucus-secreting accessory salivary glands, 429
Levator scapulae muscle, 100, 102	mandibular notch, 283	parotid gland, 429–431
Levator veli palatini (levator palati)	mental foramen, 283	serous saliva, 431
muscle, 352	micrognathia, 287	sublingual gland, 339, 429–431, 605
Levatores costarum (brevis and longis) muscles, 91–94	as moveable articulator, 271 pterygoid fovea, 283	submandibular gland, 339, 429–431, 605
Ligaments, 16, 23	ramus, 283	taste and, 421, 424
Limb apraxia, 393	speech function, 379-380	sensations associated with mastication
Limbic lobe, 563	superior mental spines, 285	and deglutition, 418-429
Limbic system, 562, 678, 679	symphysis mente or mental symphysis,	tactile sense, 424–426
Linea alba (white line), 113 Lingual frenulum (lingual frenum), 339	202, 205, 283 See also Dentition	in glabrous skin, 425 Meissner's corpuscles, 425–426
Lingual gyrus, 561	Mandibular branch of V trigeminal nerve,	Merkel disk receptors, 425–426
Lingual nerve, 602	601–602	Pacinian corpuscles, 425-426
Linguaversion, 318	Mandibular foramen, 285	Ruffini endings, 425–426
Linguistic aspects of pitch and intensity, 254–256	Mandibular hypoplasia, 287 Mandibular notch, 283	vibration sense, 426 thermal receptors, 426–427
234-236 Lips	Manometers, 134, 238	See also Mastication and deglutition,
as central feature of face, 327	Manubrium sterni, 58	physiology of; Neurophysiology
columella and, 329	Manubrosternal angle, 58	Mastication and deglutition, physiology of
cupid's bow and, 329	Masseter muscle, 346–347	405–446
as moveable articulators, 271, 321	Mastication, definition, 405	biological function, 405–409
philtrum and, 329 speech function, 378–379	Mastication and deglutition, neurophysiology of, 418-431	definitions and general information, 405–406
See also Muscles of the face	gustation (taste), 419–423	developmental issues, 406–409, 436
Lobule or lobe (outer ear), 448	IX glossopharyngeal nerve, 420–422	esophageal stage (esophageal transit),
Localizationists (materialists), 669	motor reflexes and, 422-424	409, 417
Locked-in syndrome, 527	nerve pathways for taste, 421–424	oral preparatory stage (mastication),
Loudness, 249	nucleus of the solitary tract (NST), 421	409, 410–411 oral stage (propulsion of bolus), 409,
Lower extremity, definition, 4 Lower motor neurons (LMN)	papillae, 419–421	412
definition, 210, 623	routing and response to taste within	organizational patterns, 409-418
injuries and lesions, 429, 623	the nervous system, 423	pharyngeal stage (pharyngeal swallow)
corticospinal tract, 630	taste buds (taste receptors, taste	409, 413–416
flaccid dysarthria, 674	cells), 336, 419	pressures of deglutition, 417–418
tongue deviation on protrusion, 382 VII facial nerve, 604, 606	taste pores, 419 taste receptors, 421	stages of deglutition, 409–418 See also Mastication and deglutition,
vocal fold paralysis, 210	ventral nucleus (VPN), 421	neurophysiology of
Lumbar vertebrae (L1-L5), 41, 46, 48	ventral posterior medial nucleus	Mastoiditis, 460
Lungs, 60-79	(VPMN), 421	Matrix, 13
age-related changes, 136–138	VII facial nerve, 420–422, 603–605	Maxillae (singular, maxilla), 285–287
lobes, 63 mediastinal (middle space) structures,	muscle stretch and tension sense, 427–429	alveolar process, 285 anterior nasal spine, 287
63	nociceptors (pain sensors), 427	canine eminence, 287
pleurae, 68, 73	olfaction (sense of smell), 423–424,	cleft palate, 287, 296
protection against trauma, 73	525, 595	frontal process, 285
pulmonary artery, 72	I olfactory nerve, 595–596	hard palate, 285, 287, 321
Lymphatic system, cleaning of respiratory tissue, 73	olfactory bulb, 423–424, 596 olfactory interneurons (glomeruli),	incisive fossa, 287 infraorbital foramen, 287
Lymphoid tissue, 11, 13	424	infraorbital margin, 285
, 1	olfactory sensors, 423-424	intermaxillary suture (median palatine
	pain sense, 427	suture), 287
RAI	reflexive circuits, 431–436	maxillary sinus, 287
M	chewing reflex, 433 cough reflex, 78, 223, 422, 434	nasal crest, 287 nasal notch, 287
Macula cribrosa media, 464	expulsive reflexes, 432	orbital process, 287
Major vascular supply of cerebral cortex,	gag reflex, 326, 422, 433, 434	palatine process, 287
573	pain reflex (pain withdrawal reflex),	premaxilla, 287
Malleus, 450-457	435	zygomatic process, 287
definition, 453	reflex centers in brainstem, 432 respiration reflexes, 224, 435	See also Dentition Maxillary perve 601
Malocclusion, 317 Mammillary body, 569	retch and vomit reflex, 434	Maxillary nerve, 601 Meatus, definition, 305
Mammillary body, 569 Mandible, 283–285	rooting reflex, 406, 433	Meatus acousticus externus. See External
angle, 283	sucking reflex, 385, 406, 433	auditory meatus (EAM) or ear
condylar and coronoid processes, 283	tongue base retraction and elevation,	canal
corpus, 283	435	Mechanics of vibration, 259–261

corpus, 283

Mechanoreceptors, 525-526	vestibular system, 467–468	oval window (fenestra vestibuli;
Golgi tendon organs, 428, 526, 667-668	structure, 468	fenestra ovalis), 458, 461, 465
labyrinthine hair receptors, 526	vestibular system, 467-468	prominence of the stapedial pyramid
muscle spindle organs, 525, 526	Memory, 690	(pyramidal eminence), 460
Pacinian corpuscles, 526	Meningeal infection, 595	prominence of the VII facial nerve, 460
Medial (spinalis) bundle, 96	Meningeal linings, 540–546	promontory, 458
Medial, definition, 8, 10	arachnoid mater, 541, 546	round window (fenestra cochlea;
Medial and inferior vestibular nuclei, 590	dura mater, 540, 546	fenestra rotunda), 458
Medial compression, definition, 190		
	epidural space, 541	secondary tympanic membrane, 458
Medial geniculate body (MGB), 505,	falx cerebri, 542–543	tympanic muscles, 456–458
570-571	pia mater, 541, 542, 546, 554	Middle frontal gyrus, 559
Medial lemniscus, 590	spinal meningeal linings, 542, 617	Middle pharyngeal constrictor, 358
Medial longitudinal fasciculus (MLF),	Mental foramen, 283	Middle temporal gyrus, 561
591, 632	Mental protuberance of mandible, 283	Midsagittal sections, 7
Medial pterygoid (internal pterygoid)	Mental tubercles of mandible, 283	Miniature end plate potential (MEPP), 658
muscle, 348	Mentalis muscle, 330, 335	Mitochondria, 535, 650
Medial superior olive (MSO), 608	Merkel disk receptors, 425-426	Modal register, 235-238
Median raphe, 590	Mesencephalon (midbrain), 529	Modiolus, 465
Median thyrohyoid ligament, 171	Mesioversion, 318	Monoloud, 256
Mediastinal pleurae, 75–76, 77, 78	Microdontia, 316	Monopitch, 256
Mediastinum, 63, 77–78	_	*.
	Microglia, 538	Monoplegia, 632
Meditation, 680	Micrognathia, 287	Monopolar (unipolar) neurons, 535, 538
Medulla oblongata (medulla), 583–586,	Micropollutants, cerebrovascular	Morphology, 17
587–590	accidents and, 684	Motor function, theories of
accessory cuneate nucleus, 588	Micropotential, 656	central control theories, 391–392
calamus scriptorius, 585–586	Microscopic anatomy, definition, 2, 3	dynamic or action theory models,
central gray matter, 587	Microtia, 452	392-393
clava or gracilis tubercle, 585-586	Microvilli, 419	hierarchical elements of speech,
cuneate tubercle, 586	Midbrain, 587, 592-594	390-391
cuneocerebellar tract, 588	corpora quadrigemina, 587	Motor neurons, 538
decussation of the pyramids, 588	crus cerebri, 587, 592	Motor strip regions and associated muscle
dorsolateral sulcus, 584	Edinger-Westphal nucleus, 593	groups, 559
hypoglossal nucleus, 589	frontopontine fibers, 592	Motor unit, 658
hypoglossal trigone, 586	inferior colliculus, 592	Mouth
inferior olivary nuclear complex, 585,		dry mouth, 429
• -	interpeduncular fossa, 587	•
589	medial geniculate body, 593	mouth breathing, 428
lateral and anterior corticospinal	optic chiasm, 587, 597	See also Muscles of the mouth; Oral
tracts, 588	optic tract, 587, 597	cavity
medial and inferior vestibular nuclei,	periaqueductal or central gray, 593	Mucus
590	posterior tectum (quadrigeminal plate),	definition, 73, 431
median raphe, 590	592	laryngeal saccule, 178
nucleus ambiguus, 589	red nucleus, 567, 593, 632	respiration and, 135
nucleus gracilis, 586	rubrospinal tract, 593, 632	Mucus-secreting accessory salivary
nucleus solitarius, 589	substantia nigra, 567, 592, 676, 677	glands, 429
obex, 585	superior and inferior colliculi, 587	Multiple motor unit summation, 661
olive, 585	superior colliculus, 593, 598	Multiples sclerosis (MS), 24, 566
principal inferior olivary nucleus, 590	tectum, 587	Multipolar neurons, 538
pyramidal decussation, 583, 629	tegmentum, 592	Muscle function, 657–662
reticular formation, 587–588	Middle and superior nasal conchae	actin protein, 660
	* · · · · · · · · · · · · · · · · · · ·	
schematic view, 589	(ethmoid bone), 300	action potential, 658, 660
superior and inferior medullary veli,	Middle cerebellar peduncle (brachium	A band, 660
587	pontis), 578, 581	bridging arms, 660
vagal trigone, 586	Middle ear, 453–461	fast twitch fibers, 661–662
ventrolateral sulcus, 584	aditus to the mastoid antrum, 460	H zone, 660
Medullary reticulospinal tract, 632	auditory physiology, 481–482	miniature end plate potential (MEPP),
Meissner's corpuscles, 425-426	cavity, 453	658
Membranous labyrinth, 461, 464, 467-473	Eustachian tubes	motor unit, 658
cochlear duct (scala media), 468-471	aeration function, 324, 327, 355, 460	multiple motor unit summation, 661
basilar membrane, 469, 484	development, 327	muscle control, 661–662
endocochlear potential, 489	entrance, 324	neuromuscular junction, 658
inner hair cells (IHC), 469–473,	muscles affecting, 324, 350–353	sarcomeres, 660
490-494	structure, 460	sliding filament model of muscle
organ of Corti, 469–473, 484, 490		C
	impedance matching, 481–482	contraction, 661
outer hair cells, 469–473, 485–489	mastoid air cells and, 460	slow twitch fibers, 661–662
Reissner's membrane, 469	ossicles, 453–456	terminal endplate, 658
spiral ligament, 469	incus, 453–456	thick myofilaments, 660
stereocilia, 470	malleus, 450–457	thin myofilaments, 660
stria vascularis, 469	stapes, 452–458	Z line, 660
structure, 468	otitis media, 428, 456	Muscle movement system, 391

Muscle spindles, 662-667 definition, 662-663 effects of, 379 Group Ia primary afferent fibers, 663 Group II secondary afferent fibers, 664 in inner ear, 526 intrafusal muscle fibers, 538, 663-665 muscle stretch, 427-429, 621 nuclear bag fibers, 663 in the soft palate, 384 structure, 662 in the tongue, 383 Muscle tissue, 11, 14 Muscles, 16, 23-26 agonists, 24 antagonists, 24 cardiac muscle, 11, 14 extrafusal muscle fibers, 538, 622, 662-665 intrafusal muscle fibers, 538, 663-665 muscle fiber components, 658-660 muscle function, 657-662 actin protein, 660 action potential, 658, 660 A band, 660 bridging arms, 660 fast twitch fibers, 661-662 H zone, 660 miniature end plate potential (MEPP), 658 motor unit, 658 multiple motor unit summation, 661 muscle control, 661-662 neuromuscular junction, 658 sarcomeres, 660 sliding filament model of muscle contraction, 661 slow twitch fibers, 661-662 terminal endplate, 658 thick myofilaments, 660 thin myofilaments, 660 Z line, 660 muscle stretch and tension, 427-429, 621 muscle tone, 428-429 muscle weakness, 24, 144, 156, 385 myofibrils, 660 neuromuscular function, 24, 657-662 origin, 24 phasic lengthening, 664 smooth muscle, 11, 14 somatic muscle, 14 striated muscle, 11, 14 synergists, 24 thin and thick myofilaments, 660 tonic lengthening, 664 voluntary muscle, 14 Muscles of forced expiration, 78, 106-118, 713-714 (app) abdominal muscles of expiration abdominal aponeurosis and, 113 external oblique abdominis muscle, 107, 114, 116 iliacus muscle, 107 internal oblique abdominis muscle, 107, 114, 116 psoas major and minor muscles, 107, 118

quadratus lumborum muscle, 107, rectus abdominis muscle, 107, 114, 117 transversus abdominis muscle, 107. use for childbirth and other functions, 109, 114 anterior/lateral thoracic muscles innermost intercostal muscles, 106, 108, 111 interosseous portion, internal intercostal muscles, 108-110 transversus thoracis muscles, 106, getting the wind knocked out of you, 109 latissimus dorsi muscle, 118 posterior thoracic muscles serratus posterior inferior muscles, subcostal muscles, 110, 112 Muscles of inspiration, 78, 79–106, 707-713 (app) accessory muscles of inspiration erector spinae muscles, 94 external intercostal muscles, 87-91 interchondral portion, internal intercostal muscles, 88 intermediate (longissimus) bundle, lateral (iliocostocervicalis) bundle, 94 levator scapulae muscle, 100, 102 levatores costarum (brevis and longis) muscles, 91-94 medial (spinalis) bundle, 96 neck muscles, 97-100 pectoralis major muscle, 97, 100-101 pectoralis minor muscle, 97, 100-101 rhomboid muscles (rhomboideus major and minor), 100, 104 scalenus (anterior, medius, and posterior) muscles, 85, 97-99 serratus anterior muscle, 100, 101 serratus posterior superior muscle, 91 - 94sternocleidomastoid muscle, 85, subclavius muscle, 100, 102 trapezius muscle, 100, 104 upper arm and shoulder muscles, 100-106 diaphragm, 35, 77, 80-86 Muscles of mastication, 410, 412, 414 digastricus muscle, 200-201, 350 geniohyoid muscle, 203, 351 lateral (external) pterygoid muscle, 348-349 masseter muscle, 346-347 medial pterygoid (internal pterygoid) muscle, 348 mylohyoid muscle, 202, 351 platysma, 330, 335, 351 temporalis muscle, 347 Muscles of mastication (mandibular elevators and depressors), 346-351 Muscles of phonation. See Laryngeal musculature

Muscles of respiration, 78, 79-118 Muscles of the face, 327-336, 719-724 (app) buccinator muscle, 323, 330, 332 depressor anguli oris (triangularis) muscle, 330, 335 depressor labii inferioris muscle, 330, levator anguli oris muscle, 330, 333 levator labii superioris alaeque nasi muscle, 331, 332-333 levator labii superioris muscle, 330, 332-333 mentalis muscle, 330, 335 mimetic muscles, 606 orbicularis oris (superior and inferior) muscle, 327-330 platysma muscle, 330, 335 risorius muscle, 327, 330-332 zygomatic major muscle, 330, 334 zygomatic minor muscle, 330, 332-333 Muscles of the mouth, 336-361 extrinsic tongue muscles, 342-346 chondroglossus muscle, 345 genioglossus muscle, 205, 342-344 hyoglossus muscle, 344 palatoglossus muscle, 345 styloglossus muscle, 345 intrinsic tongue muscles, 339-342 inferior longitudinal muscle, 341 superior longitudinal muscle, 339 transverse muscles of the tongue, 341 vertical muscles of the tongue, 342 muscles of mastication digastricus muscle, 200-201, 350 geniohyoid muscle, 203, 351 lateral (external) pterygoid muscle, 348-349 masseter muscle, 346-347 medial pterygoid (internal pterygoid) muscle, 348 mylohyoid muscle, 202, 351 platysma, 330, 335, 351 temporalis muscle, 347 muscles of mastication (mandibular elevators and depressors), 346-351 muscles of the pharynx, 357-360, 725-726 (app) inferior pharyngeal constrictor, 358-359 middle pharyngeal constrictor, 358 salpingopharyngeus muscle, 359 stylopharyngeus muscle, 359 superior pharyngeal constrictor, 357-358 muscles of the velum, 352-357, 724-726 (app) levator veli palatini (levator palati) muscle, 352 musculus uvulae, 353 palatoglossus muscle, 356 palatopharyngeus muscle, 356-357 tensor veli palatini (tensor veli palati) muscle, 354-355 Muscles of the pharynx, 357-360, 725-726 (app) inferior pharyngeal constrictor, 358-359 middle pharyngeal constrictor, 358

movement, 522

salpingopharyngeus muscle, 359	central nervous system (CNS), 527–528	prosencephalon (forebrain), 529
stylopharyngeus muscle, 359	divisions of, 527–530	rhinencephalon, 530
superior pharyngeal constrictor, 357–358	peripheral nervous system (PNS), 527–528	rhombencephalon (hindbrain), 529 telencephalon, 530
Muscles of the velum, 352–357, 724–726 (app)	rapidly adapting sensors, 668 receptor potentials, 668	divisions of the nervous system, 527–530
levator veli palatini (levator palati)	sensations, 524–527	peripheral nervous system (PNS),
muscle, 352	classes of, 524	overview, 527–528
musculus uvulae, 353	combined, 524	sensations, 524–527
palatoglossus muscle, 356	deep, 524	classes of, 524
palatopharyngeus muscle, 356-357	superficial, 524	combined, 524
tensor veli palatini (tensor veli palati)	senses, 524–525	deep, 524
muscle, 354–355	gustation, 525, 603	superficial, 524
Muscles of upper limb, 714 (app)	hearing, 525	senses, 524–525
Muscular process (arytenoid cartilage),	kinesthetic sense, 525, 625	gustation, 525, 603
183	muscle stretch and tension, 427–429,	hearing, 525
Musculus uvulae, 353	621	kinesthetic sense, 525, 625
Myasthenia gravis, 24, 189, 657 Mydriasis, 600	olfaction, 423–424, 525, 595 pain sense, 427	muscle stretch and tension, 427–429, 621
Myelencephalon, 530	somatic sense, 524, 673	olfaction, 423–424, 525, 595
Myelin	special senses, 525	pain sense, 427
oligodendrocytes, 533, 538	tactile sense, 424–426	somatic sense, 524, 673
Schwann cells, 533, 538	vibration sense, 426	special senses, 525
Myelin sheath, 535	visual sense, 525	tactile sense, 424-426
amyotrophic lateral sclerosis and, 24,	sensors, 524-527, 668, 727 (app)	vibration sense, 426
385, 533	chemoreceptors, 525	visual sense, 525
morphology, 533	exteroceptors, 526	sensors, 524–527, 668, 727 (app)
multiple sclerosis and, 24, 385	generator potentials, 525	adequate stimulus, 668
neuron function and, 653	interoceptors, 526	chemoreceptors, 525
nodes of Ranvier, 653 Myelinated fibers	mechanoreceptors, 525–526 olfactory sensors, 423–424	exteroceptors, 526 generator potentials, 525
association fibers, 565–566	photoreceptors, 526	interoceptors, 526
commissural fibers, 566–567	proprioceptors, 526	mechanoreceptors, 525–526
projection fibers, 564–565	teleceptors, 526	olfactory sensors, 423–424
Mylohyoid muscle, 202, 351	thermoreceptors, 526	photoreceptors, 526
Myoelastic-aerodynamic theory of	slowly adapting sensors, 668	proprioceptors, 526
phonation, 256	somatic nervous system (voluntary	rapidly adapting sensors, 668
Myology, definition, 2, 3	component), 528–529	receptor potentials, 668
	threshold of stimulation, 668	slowly adapting sensors, 668
	voluntary activities, 521	teleceptors, 526
N	See also Central nervous system (CNS) Nervous tissue, 11, 15	thermoreceptors, 526 threshold of stimulation, 668
IN .	See also Glial cells or glia; Neurons	somatic nervous system (voluntary
Nanoscala particles 65	Neural function	component), 528–529
Nanoscale particles, 65 Nanotechnology, 65	alcohol intoxication, 680	extrapyramidal system (indirect
Nares, 324	meditation, 680	system), 529, 665, 675–676
Nasal bones, 285, 287	Neuraxis, or axis of the brain, 5	pyramidal system, 529
Nasal cavity, 321, 323	Neuroanatomy, 521-465	somatic (skeletal) muscles and, 529
Nasal choanae, 324	automatic functions, 522	voluntary activities, 521-522
Nasal conchae, 289-293, 300, 325	automaticity, 521	See also Brainstem; Central nervous
Nasal regurgitation, 413	autonomic nervous system (ANS),	system and peripheral nervous
Nasal septum, 293	528–529	system anatomy; Cerebrum;
See also Vomer	parasympathetic system or craniosacral system, 528	Cranial nerves; Neurons; Spinal cord
Nasoendoscopy, 290	plexuses, 529	Neurology, definition, 2, 3
Nasopharynx, 324 Negative pressure, 37	sympathetic system or	Neuromotor dysfunction, 253
Neocerebellum (pontocerebellum), 578	thoracolumbar system, 528	Neuromuscular diseases, 24
Nervous system, 26	sympathetic trunk ganglia, 529	amyotrophic lateral sclerosis, 24, 156,
adequate stimulus, 668	background activity, definition, 521	385, 533
anatomy. See Central nervous system	background tonicity, 522	effect on velopharyngeal function, 385
(CNS); Neuroanatomy	basal ganglia and background	multiple sclerosis, 24
automatic functions, 522	movement, 522	myasthenia gravis, 24, 189, 657
automaticity, 521	central nervous system (CNS) overview,	prosody and, 254
autonomic nervous system (ANS),	527–528 development divisions, 529–530	Neuromuscular junction, 658 Neurons, anatomy of, 531–540
528–529	bulb or bulbar, 530	alpha motor neurons, 538, 664
background activity, definition, 521 background tonicity, 522	diencephalon, 530	axodendritic (excitory) synapses, 535
basal ganglia and background	mesencephalon (midbrain), 529	axon hillocks, 533
movement, 522	myelencephalon, 530	axons, 532–533

Osseous cochlear labyrinth, 465-467

apex, 465

axosomatic (inhibitory) synapses, 535 ion channels in membrane, 535, 649, secondary visual processing region, 672 basic components, 532 650,656 Occlusion (dental), 316-320 bipolar neurons, 538 myelin sheaths and, 653 Class I malocclusion, 317-318 conduction velocity, 538 neurotransmitters, 535, 654 Class I occlusal relationship passive transport, 650 (neutroclusion), 317 dendrites, 532 dendrodendritic synapses, 535 propagation of action potential, Class II malocclusion, 317 en passant synapses, 535 652-656 Class III malocclusion, 317 excitation, 532 relatively refractory period, 652 distoversion, 318 infraversion, 318 gamma motor neurons (gamma or resting membrane potential (RMP), fusimotor efferents), 538, 664, 665 labioversion, 318 glial cells and, 531-532, 538 saltatory conduction, 653 linguaversion, 318 inhibition, 532 sodium inactivation, 651 mesioversion, 318 interneurons, 424, 538, 596 spatial summation, 656 occlusion, definition, 316-317 monopolar (unipolar) neurons, 535, 538 spike rate or rate of discharge, 652 overbite, 317 morphological differences between synapses, 535, 648, 654 overjet, 317 neurons, 535 synaptic cleft, 654 persistent closed bite, 319 persistent open bite, 318 morphology characteristics, 533-535 See also Muscle spindles; Neurons, motor neurons, 538 anatomy of; Neurophysiology relative micrognathia and, 317 Neurophysiology, 647-700 multipolar neurons, 538 supraversion, 318 myelin sheath, 535 afferent inputs, 678 torsiversion, 318 Octave, definition, 479 neurotransmitters, 535 association regions, 678-681 nodes of Ranvier, 535, 653 Golgi tendon organs, 428, 526, 667-668 Odontoid process, odontoid postsynaptic neurons, 535 hemispheric specialization, 681–683 malformations and, 43 presynaptic neurons, 535 higher functioning, 669-693 Olfaction (sense of smell), 423-424, 525 receptor sites, 535 lesion studies, 683-692 neurons and, 538 sensory alpha fibers, 538 motor control for speech, 692-693 olfactory bulb, 423-424, 596 soma or cell body, 532 motor system lesions, 674-678 olfactory interneurons (glomeruli), 424 somatosomatic synapses, 535 muscle function, 657-662 olfactory sensors, 423-424 synapses, 535, 648 muscle spindle function, 662-667 Olfactory bulb, 423-424, 596 synaptic cleft, 535 neuron function, 648-657 Olfactory interneurons (glomeruli), 424 synaptic vesicles, 535 See also Mastication and deglutition, Olfactory sensors, 423-424 telodendria, 535 neurophysiology of; Neurons, Olfactory sulcus, 563 terminal (end) boutons (or buttons), 535 physiology of Oligodendrocytes, 533, 538 Neurophysiology of mastication and terminal endplate, 658 Olive, 585 Neurons, physiology of, 647-700 deglutition. See Mastication and Olivocerebellar fibers, 580 Group Ia primary afferent fibers, 663 deglutition, neurophysiology of Omohyoid muscle, 206 Neurotransmitters, 535, 654 Group II secondary afferent fibers, 664 Operculum, 561-562 motor unit, 658 acetylcholine, 655, 658, 676 Ophthalmic nerve, 601-602 multiple motor unit summation, 661 dopamine, 592, 655, 676 Optic chiasm, 587, 597 muscle control, 661-662 Nociceptors (pain sensors), 427 Optic radiation, 565, 598 muscle function, 657-662 Nodes of Ranvier, 535, 653 Optic tract, 587, 597 actin protein, 660 Nodulus of vermis, 577 Oral apraxia, 677 action potential, 658, 660 Noise pollution, 488 Oral cavity, 321 A band, 660 Nonpyramidal cells, 551 anterior and posterior faucial pillars, bridging arms, 660 Nucleus ambiguus, 589 322 fast twitch fibers, 661-662 Nucleus gracilis, 586 anterior view, 323 H zone, 660 Nucleus interpositus, 580 hard palate, 321 miniature end plate potential Nucleus of the solitary tract (NST), 421 median raphe, 321, 326 palatine tonsils, 322, 337 (MEPP), 658 Nucleus solitarius, 589 neuromuscular junction, 658 palpation, 326 neuron function, 648-657 rugae, 321 absolutely refractory period (absolute uvula, 321, 353 refractory period), 651 velum or soft palate, 321 action potential (AP), 650 Oral-peripheral examination, 380 active transport, 650-652 Oral transit time, 412 Obex, 585 concentration gradient, 648-650 Orbicularis oris (superior and inferior) Oblique arytenoid muscles, 191 muscle, 327-330 convergence, 655, 656 Oblique interarytenoid muscles, 191 critical limit of membrane channels, Orbital plates (ethmoid bone), 300 Occipital bone, 302, 302-305 Orbital surface of frontal lobe, 563 basilar part, 305 depolarization, 650 Organ of Corti, 469-473, 484, 490 cerebral and cerebellar fossa, 302 Organs, 10, 16, 27 divergence, 656 condyles, 305 electrochemical gradient, 649 See also Tissues external occipital protuberance, 302 excitatory effects, 656 Orientation, terminology, 4-10 foramen magnum, 305 excitatory postsynaptic potential Orifice of the larynx, 169 Occipital lobe, 558, 561 (EPSP), 656 Oropharynx, 324 calcarine sulcus, 561 Os odontoid malformations, 43 hyperpolarization, 656 cuneus, 561 inhibition, 656 Oscillation, 259 lingual gyrus, 561

primary reception area for vision (VI),

inhibitory postsynaptic potential

(IPSP), 656

480

cochlear canaliculus or cochlear	Outer hair cells, 469-473, 485-489	Pes hippocampus, 569
aqueduct, 466	Oval window (fenestra vestibuli; fenestra	Pharyngeal aponeurosis, 357
helicotrema, 466, 485	ovalis), 458, 461, 465	Pharyngeal recesses, 183
modiolus, 465	Overbite, 317	Pharyngeal tonsil (adenoids), 324, 337
osseous spiral lamina, 465, 486	Overjet, 317	Pharyngeal transit time, 413
perilymph, 466	Overshoot, 676	Pharynx (pharyngeal cavity), 323
1 7 1	Overshoot, 070	disorders of, 413
round window (foramen rotunde), 466		
scala media, 465, 468		Eustachian tubes, 324, 327
scala tympani, 465, 468	D.	laryngopharynx (hypopharynx), 324
scala vestibuli, 465, 468	P	median pharyngeal raphe, 357
Osseous labyrinth, 461–467		as moveable articulator, 271
endolymph and perilymph volumes, 466	Pacinian corpuscles, 425–426	nasopharynx, 324
Osseous semicircular canals, 464–465	Pain sense, 427	oropharynx, 324
ampulla, 464–465, 467	Palatal lift prosthesis, 386	pharyngeal aponeurosis, 357
anterior (anterior vertical, superior)	Palatine bones, 289–293, 295	pharyngeal tonsil (adenoids), 324, 337
semicircular canals, 464	Palatoglossus muscle, 345, 356	salpingopharyngeal fold, 324
crus commune, 465		torus tubarius, 324
horizontal (lateral) semicircular canals,	Palatopharyngeus muscle, 356–357	velopharyngeal port, 323, 384, 385
	Palmar, definition, 9	
460, 464	Palmar grasp reflex, 9	Phase-locking, 495–496
posterior (posterior vertical)	Palpation, 40, 58	Phasic muscle lengthening, 664
semicircular canals, 464	Papillae, 337, 419–421	Philtrum, 329
Osseous spiral lamina, 465, 486	Parabelt, auditory pathway responses and,	Phonation, anatomy of, 165-222
Osseous vestibule, 461–464	507	See also Laryngeal musculature;
Ossicles (middle ear), 453–456	Paradoxical respiration, 109, 144	Larynx, structure and
incus, 453–456	Parahippocampal gyrus, 564, 671	mechanism; Vocal folds
malleus, 450-457	Paralysis, definition, 210, 632	Phonation, definition, 165
stapes, 452-458	Paraplegia, 632	Phonation, physiology of, 223-266
Osteology, definition, 2, 3	Parasternal, definition, 89	clinical considerations, 253
Osteoporosis, 18	Parasympathetic system or craniosacral	linguistic aspects of pitch and intensity,
Otitis externa, 451		254–256
Otitis media, 428, 456	system, 528	maximum phonation time, 253
mastoiditis, 460	Paresis, definition, 210	mechanics of vibration, 259–261
Otolithic membrane, 468	Parietal bones, 302	
	Parietal lobe, 558, 559–560	nonspeech laryngeal function, 223–227
Outer ear, 448–453	Parietal pleurae, 75–76, 78	theories of phonation, 256
auditory physiology, 480–481	Parieto-occipital sulcus, 559	See also Laryngeal function for speech
external auditory meatus (EAM) or ear	Parkinson's disease, 592, 665, 676, 677	Phonatory signs, 210
canal, 305, 448–451, 480	Parotid gland, 429–431	Phonatory system, 26, 165–266
atresia, 452	Pars flaccida, 452	Phonemes
auditory function, 480	Pars oblique, 193	production in vocal tract, 267
cerumen, 450-451	Pars opercularis (Broca's area, frontal	voiced, 165
isthmus, 450	operculum), 559	voiceless, 165
otitis externa, 451	Pars orbitale (orbital region), 559	Phonological system, 391
stenosis, 452	Pars recta, 193	Phonology, development of, 390
tympanic membrane (TM) and,	Passive transport, 650	Photoreceptors, 526
450-453	Pathological anatomy, definition, 2, 3	Phrenic nerves, 78, 85–86
pinna (auricle), 448–453, 480		Phylogeny, 529
antihelix, 448	Pathologies, 733–738 (app)	Physiological dead space, 141
	Pectoral girdle, 49, 51–54	
antitragus, 448	Pectoralis major muscle, 97, 100–101	Physiology, definition, 2
aplasia, 452	Pectoralis minor muscle, 97, 100–101	Pia mater, 541, 542, 546, 554
auditory function, 480	Pectus carinatum, 60	Pierre Robin syndrome, 287
auricular cartilage, 450	Pectus excavatum, 60	Pineal body, 570
auricular tubercle (Darwin's	Pelvic girdle, 49, 54	Pinna (auricle), 448–453, 480
tubercle), 448	Pelvis, definition, 4	antihelix, 448
cavum conchae, 448	Periaqueductal or central gray, 593	antitragus, 448
concha (concha auriculae), 448	Perilymph, 466	aplasia, 452
crura anthelicis, 448	Perimysium, 16	auditory function, 480
cymba conchae, 448	Period, vibrations and, 260	auricular cartilage, 450
helix, 448	Period histogram, 495–496	auricular tubercle (Darwin's tubercle),
intertragic incisure or incisura	Periodic vibrations, 260	448
intertragica, 448		cavum conchae, 448
lobule or lobe, 448	Perioral region, 406	concha (concha auriculae), 448
	Periosteum, 18	
malformations, 452	Peripheral, definition, 8, 10	crura anthelicis, 448
microtia, 452	Peripheral nervous system (PNS). See	cymba conchae, 448
scaphoid fossa, 448	central nervous system (CNS)	helix, 448
triangular fossa (fossa triangularis),	Peristaltic, definition, 417	intertragic incisure or incisura
448	Permeability, 649	intertragica, 448
tuberculum supratragicum, 448	Perpendicular plate (ethmoid bone), 300	lobule or lobe, 448
selective enhancement of frequencies.	Persistent closed hite 319	malformations, 452

Persistent open bite, 318

microtia, 452

checking action, 158-159

diffusion, 135

developmental processes, 136-138

scaphoid fossa, 448 Posterior spinocerebellar tract, 625 R triangular fossa (fossa triangularis), 448 Posterior tectum (quadrigeminal plate), tuberculum supratragicum, 448 Radicular arteries, 575 Pitch and pitch change Post-stimulus time (PST) histograms, Ramus, definition, 283 491-495 linguistic aspects of pitch and intensity, Ramus of mandible, 283 254-256 Postsynaptic neurons, 535 Rapidly adapting sensors, 668 pitch, definition, 243 Posture, effects on speech, 155-157 Reciprocal joints, 21 pitch-changing mechanism, 246-248 Precentral gyrus (motor strip), 559, 673, 678 Rectus abdominis muscle, 107, 114, 117 pitch range, 245 Prefrontal association area, 679 Recurrent (internal) laryngeal nerve See also Frequency, pitch, and pitch Premature sagittal synostosis, 23 (RLN), 190, 195 change Premotor region, 673, 678 Red nucleus, 567, 593, 632 Pituitary gland (hypophysis), 300, 564 Preoccipital notch, 559 Referral in voice therapy, 189 Place Theory of Hearing, 493 Pressed phonation, 241 Reflexes, 224, 385-386 Plane synovial joints, 21 Pressures generated by tissue, 152-155 acoustic reflex (stapedial reflex), 458 Plantar, definition, 8, 10 Pressures of deglutition, 417-418 Babinski reflex, 630 Plantar flexion, definition, 8 Pressures of speech, 157-160 brainstem-mediated, 665-666 Pressures of the respiratory system, Plantar grasp reflex, 8 chewing reflex, 433 Platysma, 330, 335, 351 145-155 cough reflex, 78, 223, 422, 434 Platysma muscle, 330, 335 alveolar (pulmonic) pressure (P.,), 145 gag reflex, 326, 422, 433, 434 Pleural linings, 68, 73, 75-77 atmospheric pressure (P_{atm}), 145, 151 diaphragm activity and, 149, 151 jaw jerk reflex, 603 Pleural or intrapleural pressure (P_{nl}), 146, mastication and deglutition, reflexive 149 intraoral (mouth) pressure (P_,), 145 circuits of, 431-436 Plexuses, 529 pleural or intrapleural pressure (P_n), motor reflexes, effect of taste, 422 definition, 619 146, 149 pain reflex (pain withdrawal reflex), pressures generated by tissue, 152-155 Plurals, Latin endings, 9 Pneumocytes, 70 relaxation pressure curve, 152 palmar grasp reflex, 9 Pneumothorax, 147 subglottal pressure (P_s), 145, 151, 240, paradoxical respiration and, 109, 144 Poland's syndrome, 60 248 plantar grasp reflex, 8 Pollution Presynaptic neurons, 535 reflex centers in brainstem, 432 micropollutants, cerebrovascular Primary activity, regions of, 672 respiratory reflexes, 224, 435 accidents and, 684 Primary afferent fibers, 539 retch and vomit reflex, 434 nanoscale particles and, 65 Primary olfactory cortex (pyriform lobe), rooting reflex, 406, 433 noise pollution, 488 segmental spinal reflex arc, 621-623 Pons, 586-587, 590-592 Principal inferior olivary nucleus, 590 spinal cord-mediated, 665-666 basal sulcus, 586 Prominence of the stapedial pyramid stapedial reflex (acoustic reflex), 458 basilar portion, 590 (pyramidal eminence), 460 stretch reflex, 109, 379, 581, 662, 665 cerebellar peduncle (brachia pontis), 586 Prominence of the VII facial nerve, 460 sucking reflex, 385, 406, 433 cerebellopontine angle, 586 Pronate, definition, 9 swallowing reflex, 225, 384 corticopontine tract, 592 Prone, definition, 8, 10 tongue base retraction and elevation, facial colliculus, 587 Propagation of action potential, 652-656 inferior pontine sulcus, 586 Proprioceptors, 526 uvular (palatal) reflex, 433-434 lateral and superior vestibular nuclei, 592 Prosencephalon (forebrain), 529 Regional equipotentiality, 671 medial lemniscus, 590 Prosody, 254 Reissner's membrane, 469 Protuberance, definition, 283 medial longitudinal fasciculus (MLF), Relative micrognathia, 317 Proximal, definition, 8, 10 591 Relatively refractory period, 652 pontine nuclei, 590 Psoas major and minor muscles, 107, 118 Relaxation pressure curve, 152 pontocerebellar tract, 586 Pterygoid fovea, 283 Reproductive system, 26 salivatory nucleus, 605 Ptosis, 600 Residual volume (RV), 138, 139, 140 schematic of traverse section, 591 Puberphonia, 241 Resonant frequency, 268 superior olivary complex, 592 Pubic symphysis, 21, 51 Resonation, anatomy of. See Articulation tegmentum, 590, 592 Pubis, 51 and resonation, anatomy of trapezoid body, 592 Pulse register, 239 Resonation, physiology of. See Pontine nuclei, 590 Purkinje cells, 537, 579, 580 Articulation and resonation, Pontine reticulospinal tract, 632 Purkinje layer, 578 physiology of Pontocerebellar fibers, 580 Putamen, 567 Resonatory system, 26 Pontocerebellar tract, 586 Pyramidal cells, 529, 537, 549 Respiration, anatomy of, 35-129 Pyramidal decussation, 583, 629 Positive pressure, 37 See also Muscles of forced expiration; Postcentral gyrus, 559 Pyramidal system, 529 Muscles of inspiration; Postcentral sulcus, 560 Pyriform sinus, 172, 183 Respiration, support structures of Posterior, definition, 8, 10 Respiration, definition, 35 Posterior (posterior vertical) semicircular Respiration, measurement, 133-134 canals, 464 Respiration, muscles of. See Muscles of Posterior cerebral arteries, 573 forced expiration; Muscles of Posterior commissure, 570 inspiration Posterior cricoarytenoid muscle, 192 Quadrangular membranes, 172 Respiration, physiology of, 131–164 Posterior fossa epidural hematomas, 546 Quadratus lumborum muscle, 107, age-related changes, 136-138, 143-145 Posterior funiculi, 625-628 117-118

Quadriplegia, 632

Quiet tidal respiration, 136

Posterior inferior cerebellar artery, 573

Posterior quadrate lamina, 179

distribution of air, 135 See also Respiration, physiology of Sarcomeres, 660 gas exchange, stages of, 135 Resting membrane potential (RMP), 650 Satiety center of hypothalamus, 572 measurement of respiration, 133-134 Resting or standing potentials, 489-490 Scala media, 465, 468 muscle weakness and, 144, 156 cochlear microphonic, 489 Scala tympani, 465, 468 perfusion, 135 endocochlear potential, 489 Scala vestibuli, 465, 468 pneumothorax, 147 intracellular resting potential, 489 Scalenus (anterior, medius, and posterior) posture, effects on speech, 155-157 summating potential, 490 muscles, 85, 97-99 pressures of speech, 157-160 whole-nerve action potential Scaphoid fossa, 448 pressures of the respiratory system, (compound action potential), 490 Scapula or shoulder blade, 51 145-155 Reticular fibers, 16 Schwann cells, 533, 538 alveolar (pulmonic) pressure (Pal), Reticular formation, 587-588 Secondary tympanic membrane, 458 Rhinencephalon, 530 Segmental spinal reflex arc, 621-623 atmospheric pressure (Parm), 145, 151 Rhombencephalon (hindbrain), 529 Semicircular canals. See Osseous Rhomboid muscles (rhomboideus major diaphragm activity and, 149, 151 semicircular canals intraoral (mouth) pressure (P_,), 145 and minor), 100, 104 Sensations, 524-527 pleural or intrapleural pressure (Pn), Ribs and rib cage, 55-60 classes of, 524 accessory muscles of inspiration and, combined, 524 146, 149 pressures generated by tissue, 86-106 deep, 524 152-155 articulation with thoracic vertebrae superficial, 524 relaxation pressure curve, 152 (T1-T12), 46, 55 Senses, 524-525 gustation, 525, 603 subglottal pressure (P_s), 145, 151, chondral (cartilaginous) portion of the 240, 248 hearing, 525 respiration for life, 134-138 components of ribs, 55 kinesthetic sense, 525, 625 respiratory cycle, 135-158 palpation, 115 muscle stretch and tension, 427-429, 621 turbulence, effects of, 135 sternum, 39, 55-60 olfaction, 423-424, 525, 595 as support structures of respiration, 38 ventilation, 135 pain sense, 427 See also Respiratory volumes and types of ribs, 56 somatic sense, 524, 673 capacities Rima vestibuli, 177 special senses, 525 Risorius muscle, 327, 330-332 tactile sense, 424-426 Respiration, support structures of, 38-75 See also Pectoral girdle; Pelvic girdle; Rostral, definition, 8 vibration sense, 426 Ribs and rib cage; Soft tissue Rostral spinocerebellar tract, 580 visual sense, 525 of thorax and respiratory Rostrum, 293 Sensors, 524-527, 668, 727 (app) passageway; Thorax; Vertebral Round window (fenestra cochlea; fenestra adequate stimulus, 668 column rotunda), 458 chemoreceptors, 525 Respiratory capacities. See Respiratory Round window (foramen rotunde), 466 exteroceptors, 526 volumes and capacities Rubrospinal tract, 593, 632 generator potentials, 525, 668 interoceptors, 526 Respiratory cycle, 135-158 Ruffini endings, 425-426 Respiratory function. See Respiration, Rugae, 321 mechanoreceptors, 525-526 physiology of Golgi tendon organs, 428, 526, Respiratory passageway, soft tissue of, 667-668 labyrinthine hair receptors, 526 60 - 75muscle spindle organs, 525 airway, effect of position on patency, 61 alveoli, 39, 69-73, 137-138 Pacinian corpuscles, 526 bronchial tree, 63-64, 69, 72-75 olfactory sensors, 423-424 Saccule, 467 carina trachea, 61 photoreceptors, 526 Sacral vertebrae or sacrum (S1-S5), 41, contamination, protection from, 72-73 proprioceptors, 526 47, 48 trachea, 60 rapidly adapting sensors, 668 Saddle joints (sellar joints), 23 tracheal rings, 61 receptor potentials, 668 Sagittal sections, 7, 10 See also Bronchi; Lungs slowly adapting sensors, 668 Salivary glands Respiratory physiology, 2 sublingual salivary glands, 339, teleceptors, 526 Respiratory system, 26, 35-129 thermoreceptors, 526 429-431, 605 Respiratory volumes and capacities, threshold of stimulation, 668 submandibular salivary glands, 339, 138-145, 140-143 Sensory alpha fibers, 538-539 429-431, 605 anatomical dead space, 141 Sensory examination, 426 Salivation, 429-431 capacity, definition, 138 Sensory feedback, 392 defined, 429 dead air (dead space air), 69, 139, 141 Septal cartilage, 293 disorders of, 429 effect of age, 143-145 Septum, 293 mucus-secreting accessory salivary effects of posture, 156 Serous saliva, 431 glands, 429 expiratory reserve volume (ERV) or Serratus anterior muscle, 100, 101 parotid gland, 429-431 resting lung volume, 139, 141, 158 Serratus posterior inferior muscles, 112 serous saliva, 431 functional residual capacity (FRC), Serratus posterior superior muscle, 91-94 sublingual gland, 339, 429-431, 605 139, 142 Simultaneous vocal attack, 232 submandibular gland, 339, 429-431, inspiratory capacity (IC), 139, 143 Sinus, definition, 287 inspiratory reserve volume (IRV), 139, Skeletal ligaments, 16 taste and, 421, 424 140 Skeletal system, 26 Salivatory nucleus, 605 physiological dead space, 141 Skeleton Salpingopharyngeal fold, 324 residual volume (RV), 138, 139, 141 anterior and posterior views, 53 Salpingopharyngeus muscle, 359 tidal volume (TV), 139, 140 appendicular, 5, 9 Saltatory conduction, 653 axial. 9 vital capacity (VC), 132, 139, 142-145

Salty taste, 419

Superior temporal gyrus (STG), 507, 561

Skull lesser and greater wings, 300 Strabismus, 600 anterior view, 273 optic canal, 300 Strap muscles, 200 inferior view, 281 scaphoid fossa, 300 Stress, 255 internal view of base of skull, 279 sphenoid sinuses, 300 Stria vascularis, 469 lateral view, 275 superior orbital fissure, 300 Striae medularis, 570 medial surfaces, 276 tuberculum sellae, 300 Striatum, 568 posterior view, 277 Sphenoid rostrum, 293 Stridor, 257, 613 sagittal section, 272 Spheroid (or cotyloid) joints, 21 Strohbass, 239 superior view, 278 Spike rate or rate of discharge, 652 Styloglossus muscle, 345 See also Cranial skeleton, bones of Spinal cord, 542, 616-633 Stylohyoid muscle, 202 Sleep apnea, 675 anterior (ventral) median fissure, 583 Stylopharyngeus muscle, 359 Sliding filament model of muscle ascending pathways, 625, 626 Subclavius muscle, 100, 102 contraction, 661 anterior funiculus, 625 Subcortex, anatomy of, 567-573 Slow twitch fibers, 661-662 anterior spinocerebellar tract, 625 Subcostal muscles, 110, 112 Slowly adapting sensors, 668 anterior spinothalamic tract, 625 Subdural hematoma, 542, 546 Sodium inactivation, 651 fasciculi, 625 Subglottal pressure (P_s), 145, 151, 240, 248 fasciculus cuneatus, 625 Sodium-potassium pump proteins, 650 Sublingual gland, 339, 429-431, 605 Soft palate. See Velum or soft palate fasciculus gracilis, 625 Submandibular gland, 339, 429-431, 605 Soft tissue of thorax and respiratory lateral funiculus, 625 Substantia nigra, 567, 592, 676, 677 passageway, 60-75 lateral spinothalamic tract, 625 Subthalamic nuclei and substantia nigra, Somatic muscles (skeletal muscles), 529 posterior funiculi, 625-628 Somatic nervous system (voluntary posterior spinocerebellar tract, 625 Subthalamus, 571 component), 528-529 definition, 39, 616 ballism and, 571, 676 extrapyramidal system (indirect descending pathways, 626, 629 hemiballism and, 571 system), 529, 665, 675-676 corticobulbar tract, 631 Sulci (singular, sulcus), 553, 558 pyramidal system, 529 Summating potential, 490 corticospinal tract, 629-630 somatic (skeletal) muscles and, 529 medial longitudinal fasciculus Superficial, definition, 8, 10 Somatic sense, 524, 673 (MLF), 632 Superficial sensations, 524 medullary reticulospinal tract, 632 Somatosomatic synapses, 535 Superior, definition, 9, 10 Somesthetic (body sense) regions, 631 pontine reticulospinal tract, 632 Superior and anterior inferior cerebellar rubrospinal tract, 632 Sound, properties, 243, 483 arteries, 573 See also Frequency, pitch, and pitch vestibulospinal tract, 632 Superior and inferior articular facets, 43 injuries, 49 Superior and inferior colliculi, 587 change Superior and inferior medullary veli, 587 Sour taste, 419 medial longitudinal fasciculus (MLF), Superior and inferior parietal lobules, 560 Source-filter theory of vowel production, 267-271, 377 pathways, 624-632 Superior cerebellar peduncle (brachium conjunctivum), 578, 580, 587 Spastic dysarthria, 675 reflex arc, 621-623 Spastic paralysis, 606 reflexes mediated by spinal cord, Superior colliculus, 593, 598 Superior cornua, 181 Spatial summation, 656 665-666 Special senses, 525 vertical anatomy, 617-633 Superior frontal gyrus, 558 Spectral analysis of sounds, 483, 487 cauda equina, 617 Superior laryngeal nerve (SLN), 190 Speculum, 450 coccygeal ligament, 617 Superior longitudinal fissure, 551, 558 Speech conus medullaris, 617 Superior longitudinal muscle (tongue), 339 checking action and, 158-159 denticulate ligaments, 617 Superior mental spines of mandible, 285 dural tube, 617 motor control for speech, 692-693 Superior olivary complex (SOC), 502-503, posture effects on, 155-157 filum terminale, 617 pressures of, 157-160 plexus, 619 auditory pathway responses, 502-503 See also Articulation and resonation, Spinal meningeal linings, 542, 617 characteristic delay, 503 physiology of; Laryngeal function Spinal nerves, 544, 617-619 contralateral stimulation, 503 for speech Spinocerebellum (paleocerebellum), 578 E-E (excitatory-excitatory) responses, Speech pathologies, 733-738 (app) Spinous processes, 42 Speech systems Spiral ligament, 469 E-I (excitatory-inhibitory) response, articulatory system, 26, 267 Spiritualists, 669 nervous system, 26 Spirometers, 131 ipsilateral stimulation, 503 phonatory system, 26, 165-266 Spongy bone, 11, 13 lateral superior olive (LSO, or resonatory system, 26 Squamosal suture, 302 S-segment), 502-503 respiratory system, 26, 35-129 Stapedial reflex (acoustic reflex), 458 medial superior olive (MSO), Sphenoid bone, 300 Stapedius muscle, 456-457 502-503 chiasmatic groove, 300 Stapes, 452-458 characteristic delay, 503 clinoid processes, 300 definition, 455 contralateral stimulation, 503 clivus, 300, 361 Stellate cells, 578 E-E (excitatory-excitatory) responses, corpus, 300 Stereocilia, 467, 470 dorsum sellae, 300 Stereognosis, 524 E-I (excitatory-inhibitory) response, 503 foramen rotundum, 300 Sternocleidomastoid muscle, 85, 97-99 ipsilateral stimulation, 503 hamulus, 300, 332, 354 Sternohyoid muscle, 206 lateral superior olive (LSO, or Sternum, 39, 55-60 S-segment), 502-503 hypophyseal fossa (sella turcica or pituitary fossa), 300 medial superior olive (MSO), 502-503 Stiffness, 259 Stoma, 169 Superior pharyngeal constrictor, 357-358

Stops (/p,t,k,b,d,g/), 390

lateral and medial pterygoid plates, 300

Teeth, 307-313

Superior temporal sulcus (STS), 507	age of eruption, 313, 316	Termination, 233
Superior thyroarytenoid muscle, 196	clinical eruption, 313	Thalamus
Supernumerary teeth, 316, 320	components, 310	association nuclei, 570
Supinate, definition, 9, 10	cingulum, 311	caudal ventrolateral thalamic nucleus
Supine, definition, 8, 10	crown, 310	(VLC), 673
Supplementary motor area (SMA), 559, 673	dentin, or ivory, 310	lateral geniculate body (LGB), 596
Support structures of respiration. See	enamel, 310	reticular activating system, 570
Respiration, support structures of	neck, 310	specific thalamic nuclei, 570
Suprahyoid muscles, 188, 200, 716–718 (app)	roots, 313	subcortical nuclei, 570
Supramarginal gyrus, 560, 566	deciduous or shedding teeth (milk	venteroposterolateral thalamic nucleus
Suprasegmental elements of	teeth), 313–316	(VPLO), 673
communication, 250–251	fused teeth, 316	Thermal receptors, 426–427
Suprayarsian 318	as immobile articulators, 271	sensory examination, 426
Supraversion, 318 Surface anatomy, definition, 2	intraosseous eruption, 313 periodontal ligament, 314	Thermoreceptors, 526 Thick myofilaments, 660
Surfactants, 70, 77, 147	permanent teeth, 313–316	Thin myofilaments, 660
Sustained phonation, 234, 237	successional teeth, 316	Thoracic vertebrae (T1–T12), 41, 46
Sutures, 21, 287	superadded teeth, 316	articulation of ribs and, 46, 55
Swallowing	supernumerary teeth, 316, 320	intervertebral foramen, 46
immature swallowing pattern of	surface referents, 311	vertebral notches, 46
infants, 406–408, 436	buccal surface, 311	Thoracolumbar system or sympathetic
mature swallowing pattern, 405-406,	distal surface, 310	system, 528
409-418	lingual surface, 311	Thorax
sensory examination, 426	medial surface (or mesial), 310	anterior view, 39
swallowing reflex, 225, 384	occlusal surface, 311	congenital thorax abnormalities, 60
tongue thrust, 349	types of teeth, 311	definition, 4
See also Mastication and deglutition,	bicuspids or premolars, 311	transverse dimension, 75
neurophysiology of; Mastication	cuspid (canine; eye tooth), 311	vertical dimension, 75
and deglutition, physiology of	incisors, 311	Throat clearing, 73, 224, 244
Sweet taste, 419	molars, 313	Thrombosis, 575
Sympathetic system or thoracolumbar	Tegmentum, 590, 592	Thrombus, 575
system, 528	Teleceptors, 526	Thyroepiglottic ligament, 171
Sympathetic trunk ganglia, 529	Telencephalon, 5, 530	Thyroepiglotticus muscle, 196
Symphysis definition 21 202 283	Telodendria, 535	Thyrohyoid membrane, 171
definition, 21, 202, 283	Temporal bone, 302, 305–307	Thyrohyoid muscle, 209 Thyroid angle, 172, 179, 187
pubic symphysis, 21, 51 symphysis mente or mental symphysis	external auditory meatus, 305 internal auditory meatus, 307, 465	Thyroid angle, 172, 179, 167 Thyroid cartilage or "Adam's apple," 58,
(in mandible), 202, 205, 283	mandibular fossa, 305	168, 179–181, 185
Synapses, 535, 648, 654	mastoid air cells, 305, 460	Thyroid notch, 179, 187
Synaptic cleft, 535, 654	mastoid portion, 305	Thyromuscularis muscles (muscularis), 195
Synaptic pruning, 670	mastoid process, 305, 307	Thyropharyngeus muscle of inferior
Synarthrodial joints, 18, 23	petrous portion, 305	pharyngeal constrictor, 205
Synchondrosis, 21	squamosal suture (parietomastoid	Thyrovocalis muscle (vocalis), 195, 224,
Syndesmosis joints, 21	suture), 305	235–236
Synostosis, 23, 305	squamous portion, 305	Tic douloureux (trigeminal neuralgia), 603
Synovial joints, 18, 19, 21	styloid process, 305	Tics, 676
condylar joints, 21	temporal fossa, 307	Tidal volume (TV), 139, 140
ellipsoid joints, 21	tympanic portion, 305	Tissue aggregates, 16–26
hinge joints (ginglymus joints), 23	tympanic sulcus, 453	aponeuroses, 17
plane synovial joints, 21	zygomatic arch, 305	bones, 17
spheroid (or cotyloid) joints, 21	zygomatic process, 305	fascia, 16, 23
trochoid joints (pivot joints), 23	Temporal lobe, 558, 561	joints, 18–23
Systems of speech, 26	Heschl's gyrus, 505, 673, 682 middle temporal gyrus, 561	ligaments, 16, 23 muscles, 16, 23–26
	superior temporal gyrus, 561	perimysium, 16
	Wernicke's area and spoken language	skeletal ligaments, 16
Т	decoding, 561	tendons, 16, 23
•	Temporalis muscle, 347	visceral ligaments, 16
Tactile sense, 424–426	Temporal-occipital-parietal region, 678	Tissues, 10–16
sensory examination, 426	Temporo mandibular joint, palpation, 40	connective tissue, 11, 13-14, 16
Taste, sensory examination and, 426	Tendons, 16, 23	epithelial tissue, 10, 11, 15
See also Gustation	See also Abdominal aponeurosis	muscle tissue, 11, 14
Taste buds (taste receptors, taste cells),	Tensile strength, 13	nervous tissue, 11, 15
337, 419	Tensor tympani, 457–458	Tongue, 336-346
Taste pores, 419	Tensor veli palatini (tensor veli palati)	cleft palate and, 296
Taste receptors, 421	muscle, 354–355	development, 388
Tectospinal tract, 631	Tentorium cerebelli, 542–543	dorsum, 337
Tectum, 587	Teratogens or teratogenic agents, 3	foramen cecum, 337
Teeth, 307-313	Terminal endplate, 658	landmarks, 337, 338

laryngeal stability and, 208 Trapezius muscle, 100, 104 Valleculae, larynx and, 170, 171, 183 lingual frenulum (lingual frenum), 339 Trapezoid body, 592 Vasoconstriction, 528 lingual papillae, 337, 419-421 Traumatic brain injury (TBI), 547, 684, 689 Velopharyngeal port, 323, 383, 385 lingual tonsils, 337 Traveling waves, 483-487 Velum or soft palate median fibrous septum, 337 as moveable articulator, 271 Tremors, 676 median sulcus, 337 oral cavity and, 321 Triangular fossa (fossa triangularis), 448 Trigeminal neuralgia (tic douloureux), 603 as moveable articulator, 271 Passavant's pad, 358 muscles. See Extrinsic tongue muscles; Triticial cartilage, 171, 181 speech function, 383-384 Trochoid joints (pivot joints), 23 Intrinsic tongue muscles speech sounds requiring velum oral cavity size and shape and, 267, 321 True ribs, 56 depression, 352 oral or palatine surface, 337 Trunk, definition, 4, 9 Ventral, definition, 7, 10 Ventral posterior medial nucleus (VPMN) pharyngeal surface, 337 Trunk stability and upper body mobility, regions, 337 of the thalamus, 421 Tubercle, definition, 283 speech function Ventral posterior nucleus (VPN) of the central tongue grooving, 382 Tuberculum supratragicum, 448 thalamus, 421 muscles of tongue movement, 381 Turbinates, 289, 293, 324 Ventral spinocerebellar tract, 580 Turbulence, 135 Ventricles, 546-582 posterior tongue elevation, 383 relaxation of lateral margins, 382 See also Bernoulli effect 3rd ventricle, 548 4th ventricle, 548, 585 tongue body depression, 383 Tympanic antrum, 305 tongue narrowing, 382 Tympanic membrane (TM), 450-453 lateral apertures (foramina of tongue protrusion, 382 anterior and posterior malleolar folds, Luschka), 549 tongue retraction, 382-383 median aperture (foramen of tongue tip depression, 381 cone of light, 452 Magendie), 548 tongue tip deviation, left and right, inner (mucous) layer, 450, 453 cerebral aqueduct and, 547, 587, 593 intermediate (fibrous) layer, 450, 453 cerebrospinal fluid (CSF) and, 546-549 tongue tip elevation, 380 malleus and, 450-456 choroid plexuses, 548 unilateral tongue weakness, 380 outer (cuticular) layer, 450, 453 lateral ventricles, 548 structure, 336-339 pars flaccida, 452 anterior horn, 548 sublingual fold, 339 structure, 450, 453 central portion, 548 taste buds, 337, 419 umbo, 450-452 inferior horn, 548 terminal sulcus, 337 Tympanic muscles, 456–458 interventricular foramen of Monroe, tip or apex, 337 stapedial reflex (acoustic reflex), 458 tongue tie, 339 stapedius muscle, 456-457 posterior or occipital horn, 548 tensor tympani, 457-458 unilateral tongue weakness, 380 Ventricular (or vestibular) folds, 177, 233 Tongue thrust, 310, 319, 349 Ventrolateral sulcus, 584 Tonic muscle lengthening, 664 Venules, 76 Tonicity, 522 Verbal apraxia, 393 Tonotopic arrangement Vermis, 578 lesions to, 581 cochlea, 499, 673 cochlear nucleus, 499, 609, 673 Vertebrae Umami taste, 419-420 Heschl's gyrus (temporal lobe), 505, 673 coccyx (coccygeal vertebrae), 41, 48, 51 Umbo, 450-452 corpus or body, 42 Uncinate fasciculus, 566 lingual tonsils, 337 foramina, 42 Uncus, 564 palatine tonsils, 322, 337 intervertebral foramina, 42 Undershoot, 676 pharyngeal tonsil (adenoids), 324, 337 lumbar vertebrae (L1-L5), 41, 46, 48 Unilateral upper motor neuron dysarthria Torque, 119, 132 palpation, 45 (UUMN), 675 Torsiversion, 318 sacral vertebrae or sacrum (S1-S5), 41, Upper body mobility and trunk stability, Torso, definition, 4 47, 48 105 Torus tubarius, 324 spinous processes, 42 Upper extremity, definition, 4 Total lung capacity (TLC), 139, 143 superior and inferior articular facets, 43 Upper motor neurons (UMN) Trachea, 60 transverse processes, 42 definition, 210, 623 Tracheal rings, 61 vertebral foramina, 42 injuries and lesions, 428, 623 Tracheostomy, 70, 169 vertebral notches, 46 corticospinal tract, 630 Tragus, 448 See also Cervical vertebrae (C1-C7): spastic dysarthria, 675 Trajectories, 393 Spinal cord; Thoracic vertebrae VII facial nerve, 604, 606 Transduction, 525, 668 (T1-T12)vocal fold paralysis, 210 Transverse anatomy, of spinal cord, 617, Vertebral artery, 42, 45 schematic representation, 624 620-624 Vertebral column, 39-49 Urinary system, 26 Transverse arytenoid muscle, 190 See also Spinal cord Utricle, 468 Transverse dimension of thorax, 75 Vertebral foramina, 42 Utricular macula, 468 Transverse interarytenoid muscle, 190 Vertical dimension of thorax, 75 Uvula, 321, 353 Transverse muscles of the tongue, 341 Vertical mode of phonation, 235-236 Transverse processes, 42 Vertical muscles of the tongue, 342 Transverse section through pons, 591 Vestibular ligament, 177 Transverse section through spinal cord, Vestibular system, 467-468 617, 620-621 Vestibule, 177 Vestibulocerebellar tract, 580 Transverse sections, 7, 10 V trigeminal nerve, 201 Transversus abdominis muscle, 107, 114-115 Vestibulocerebellum (archicerebellum), 578 Vagal trigone, 586 Transversus thoracis muscles, 106, 108, 111 Vestibulospinal tract, 632 Vallate papillae, 421

782 INDEX

Vibration
mechanics of, 259-261
periodic, 260
vibration sense, 426
Visceral ligaments, 16
Visceral pleurae, 75, 75–76
Vision, primary reception area for, 672
Visual pathway, 597–598
Visual processing region, secondary, 672
Visual sense, 525
Vital capacity (VC), 132, 139, 142–145
Vocal abuse, 224, 234
Vocal attack, 232
Vocal fold paralysis, 210
Vocal folds
abduction to terminate phonation, 232, 233
adduction during childbirth and
defecation, 109, 114, 166
adduction during phonation (vocal
attack), 232
adduction during phonation (vocal
attack), 232
anatomy and function, 165-166, 223
anterior commissure, 178
average fundamental frequency,
245–246
body, 174, 257
cartilaginous glottis, 179
clamping during childbirth and
defecation, 109
clearing mucus from, 73
contact ulcers, 199
cover, 174, 257
false vocal folds, 177, 233
fine structure of, 173
glottis (rima glottidis), definition, 150,
165, 211
hydration, 178
lamina propria, 173
membranous glottis, 178
modes of vibration. See Vocal register
mucosal lining, 174
nodules, 199, 234, 253
optimal pitch, 244
paralysis, 210
pitch-changing mechanism, 246–248
1 00

posterior commissure, 178 respiratory pressure and, 150, 157 structure, 172-173 thoracic fixation and, 108, 109 thyrovocalis muscle, 174 vibration cycle, 230-231 vocal fundamental frequency, 200, 238, vocal ligament, 172, 174 See also Laryngeal musculature; Larynx, structure and mechanism Vocal fundamental frequency, 200, 238, Vocal hyperfunction, 194, 234, 242 Vocal intensity, definition, 243 Vocal jitter, 253 Vocal ligament, 172, 174 Vocal nodules (vocal fold nodules), 199, 234, 253 Vocal processes (arytenoid cartilage), 182 Vocal register, 235-243 anterior-posterior mode of phonation, breathy phonation, 233, 241 breathy voice, 233, 234, 241 falsetto, 240 glottal fry (pulse register or Strohbass), 239, 240 modal register, 235-238 pressed phonation, 241 vertical mode of phonation, 235-236 vocal fundamental frequency, 200, 238, 242 whispering, 242 whistle register, 240 Vocal tract, 268 cavities, 320-327 development, 387-389 Voiced sounds larynx and, 27 phonatory system and, 26 vocal attack and, 232 vocal folds and, 165, 238 voiced phonemes, 165 See also Nasal cavity; Pharynx

Voiceless speech sounds vocal attack and, 232

vocal folds and, 165 voiceless phonemes, 165 Voltage-sensitive proteins, 650 Vomer, 293, 294 See also Nasal septum Von Békésy, Georg, 479, 483, 484



Wernicke, Carl, 669
Wernicke's aphasia, 686
Wernicke's area, 686
Whispering, 242
Whistle register, 240
White fibrous tissue, 11, 13
White matter, 535, 564
See also Myelin
Whole-nerve action potential (compound action potential), 490
Wormian bones, 302



Xerostomia, 429 Xiphoid or ensiform process, 58



Yellow (elastic) cartilage, 11, 13

Z

Z line, 660 Zygomatic arch, 293 Zygomatic bone, 293 Zygomatic major muscle, 330, 334 Zygomatic minor muscle, 330, 332–333 IMPORTANT: READ CAREFULLY: This End User License Agreement ("Agreement") sets forth the conditions by which Delmar Cengage Learning will make electronic access to the Delmar Cengage Learning-owned licensed content and associated media, software, documentation, printed materials, and electronic documentation contained in this package and/or made available to you with "End User"). BY CLICKING THE "IACCEPT" BUTTON AND/OR OPENING THIS PACKAGE, YOU ACKNOWLEDGE THAT YOU HAVE READ ALL OF THE TERMS AND CONDITIONS, AND THAT YOU AGREE TO BE BOUND BY ITS TERMS, CONDITIONS, AND ALL APPLICABLE LAWS AND REGULATIONS GOVERNING THE USE OF THE LICENSED CONTENT.

1.0 SCOPE OF LICENSE

- 1.1 Licensed Content. The Licensed Content may contain portions of modifiable content ("Modifiable Content") and content which may not be modified or otherwise altered by the End User ("Non-Modifiable Content"). For purposes of this Agreement, Modifiable Content and Non-Modifiable Content may be collectively referred to herein as the "Licensed Content." All Licensed Content shall be considered Non-Modifiable Content, unless such Licensed Content is presented to the End User in a modifiable format and it is clearly indicated that modification of the Licensed Content is permitted.
- 1.2 Subject to the End User's compliance with the terms and conditions of this Agreement, Delmar Cengage Learning hereby grants the End User, a nontransferable, nonexclusive, limited right to access and view a single copy of the Licensed Content on a single personal computer system for noncommercial, internal, personal use only. The End User shall not (i) reproduce, copy, modify (except in the case of Modifiable Content), distribute, display, transfer, sublicense, prepare derivative work(s) based on, sell, exchange, barter or transfer, rent, lease, loan, resell, or in any other manner exploit the Licensed Content; (ii) remove, obscure, or alter any notice of Delmar Cengage Learning's intellectual property rights present on or in the Licensed Content, including, but not limited to, copyright, trademark, and/or patent notices; or (iii) disassemble, decompile, translate, reverse engineer, or otherwise reduce the Licensed Content.

2.0 TERMINATION

2.1 Delmar Cengage Learning may at any time (without prejudice to its other rights or remedies) immediately terminate this Agreement and/or suspend access to some or all of the Licensed Content, in the event that the End User does not comply with any of the terms and conditions of this Agreement. In the event of such termination by Delmar Cengage Learning, the End User shall immediately return any and all copies of the Licensed Content to Delmar Cengage Learning.

3.0 PROPRIETARY RIGHTS

- 3.1 The End User acknowledges that Delmar Cengage Learning owns all rights, title and interest, including, but not limited to all copyright rights therein, in and to the Licensed Content, and that the End User shall not take any action inconsistent with such ownership. The Licensed Content is protected by U.S., Canadian and other applicable copyright laws and by international treaties, including the Berne Convention and the Universal Copyright Convention. Nothing contained in this Agreement shall be construed as granting the End User any ownership rights in or to the Licensed Content.
- 3.2 Delmar Cengage Learning reserves the right at any time to withdraw from the Licensed Content any item or part of an item for which it no longer retains the right to publish, or which it has reasonable grounds to believe infringes copyright or is defamatory, unlawful, or otherwise objectionable.

4.0 PROTECTION AND SECURITY

4.1 The End User shall use its best efforts and take all reasonable steps to safeguard its copy of the Licensed Content to ensure that no unauthorized reproduction, publication, distribution of the Licensed Content, in whole or in part, is made. To the extent that the End User becomes aware of any such unauthorized use of the Licensed Content, the End User shall immediately notify Delmar Cengage Learning. Notification of such violations may be made by sending an e-mail to delmarhelp@cengage.com.

5.0 MISUSE OF THE LICENSED PRODUCT

5.1 In the event that the End User uses the Licensed Content in violation of this Agreement, Delmar Cengage Learning shall have the option of electing liquidated damages, which shall include all profits generated by the End User's use of the Licensed Content plus interest computed at the maximum rate permitted by law and all legal fees and other expenses incurred by Delmar Cengage Learning in enforcing its rights, plus penalties.

6.0 FEDERAL GOVERNMENT CLIENTS

6.1 Except as expressly authorized by Delmar Cengage Learning, Federal Government clients obtain only the rights specified in this Agreement and no other rights. The Government acknowledges that (i) all software and related documentation incorporated in the Licensed Content is existing commercial computer software within the meaning of FAR 27.405(b)(2); and (2) all other data delivered in whatever form, is limited rights data within the meaning of FAR 27.401. The restrictions in this section are acceptable as consistent with the Government's need for software and other data under this Agreement.

7.0 DISCLAIMER OF WARRANTIES AND LIABILITIES

7.1 Although Delmar Cengage Learning believes the Licensed Content to be reliable, Delmar Cengage Learning does not guarantee or warrant (i) any information or materials contained in or produced by the Licensed Content, (ii) the accuracy, completeness or reliability of the Licensed Content, or (iii) that the Licensed Content is free from errors or other material defects. THE LICENSED PRODUCT IS PROVIDED "AS IS," WITHOUT ANY WARRANTY OF ANY KIND AND DELMAR CENGAGE LEARNING DISCLAIMS ANY AND ALL WARRANTIES, EXPRESSED OR IMPLIED, INCLUDING, WITHOUT LIMITATION, WARRANTIES, EXPRESSED OR IMPLIED, INCLUDING, WITHOUT LIMITATION, WARRANTIES, DEMERCHANTABILITY OR FITNESS FOR A PARTICULAR PURPOSE. IN NO EVENT SHALL DELMAR CENGAGE LEARNING BE LIABLE FOR: INDIRECT, SPECIAL, PUNITIVE OR CONSEQUENTIAL DAMAGES INCLUDING FOR LOST PROFITS, LOST DATA, OR OTHERWISE. IN NO EVENT SHALL DELMAR CENGAGE LEARNING'S AGGREGATE LIABILITY HEREUNDER, WHETHER ARISING IN CONTRACT, TORT, STRICT LIABILITY OR OTHERWISE, EXCEED THE AMOUNT OF FEES PAID BY THE END USER HEREUNDER FOR THE LICENSED CONTENT.

8.0 GENERAL

- 8.1 Entire Agreement. This Agreement shall constitute the entire Agreement between the Parties and supercedes all prior Agreements and understandings oral or written relating to the subject matter hereof.
- 8.2 Enhancements/Modifications of Licensed Content. From time to time, and in Delmar Cengage Learning's sole discretion, Delmar Cengage Learning may advise the End User of updates, upgrades, enhancements and/or improvements to the Licensed Content, and may permit the End User to access and use, subject to the terms and conditions of this Agreement, such modifications, upon payment of prices as may be established by Delmar Cengage Learning.
- 8.3 No Export. The End User shall use the Licensed Content solely in the United States and shall not transfer or export, directly or indirectly, the Licensed Content outside the United States.
- 8.4 Severability. If any provision of this Agreement is invalid, illegal, or unenforceable under any applicable statute or rule of law, the provision shall be deemed omitted to the extent that it is invalid, illegal, or unenforceable. In such a case, the remainder of the Agreement shall be construed in a manner as to give greatest effect to the original intention of the parties hereto.
- 8.5 Waiver. The waiver of any right or failure of either party to exercise in any respect any right provided in this Agreement in any instance shall not be deemed to be a waiver of such right in the future or a waiver of any other right under this Agreement.
- 8.6 Choice of Law/Venue. This Agreement shall be interpreted, construed, and governed by and in accordance with the laws of the State of New York, applicable to contracts executed and to be wholly preformed therein, without regard to its principles governing conflicts of law. Each party agrees that any proceeding arising out of or relating to this Agreement or the breach or threatened breach of this Agreement may be commenced and prosecuted in a court in the State and County of New York. Each party consents and submits to the nonexclusive personal jurisdiction of any court in the State and County of New York in respect of any such proceeding.
- 8.7 Acknowledgment. By opening this package and/or by accessing the Licensed Content on this Web site, THE END USER ACKNOWLEDGES THAT IT HAS READ THIS AGREEMENT, UNDERSTANDS IT, AND AGREES TO BE BOUND BY ITS TERMS AND CONDITIONS, IF YOU DO NOT ACCEPT THESE TERMS AND CONDITIONS, YOU MUST NOT ACCESS THE LICENSED CONTENT AND RETURN THE LICENSED PRODUCT TO DELMAR CENGAGE LEARNING (WITHIN 30 CALENDAR DAYS OF THE END USER'S PURCHASE) WITH PROOF OF PAYMENT ACCEPTABLE TO DELMAR CENGAGE LEARNING, FOR A CREDIT OR A REFUND. Should the End User have any questions/ comments regarding this Agreement, please contact Delmar Cengage Learning at delmar. help@cengage.com.