Intervertebral Disc Disease in Dogs

Brigitte A. Brisson, DMV, DVSc

Intervertebral disc (IVD) herniation is a common cause of neurologic dysfunction in dogs. During the last 60 years, IVD herniation has been the focus of significant research aiming to describe and understand this debilitating condition and to improve imaging and therapeutic options for clinical patients. This article is a summary of the clinically relevant literature that aims to guide clinicians in their decision making when diagnosing and treating canine IVD disease.

PATHOPHYSIOLOGY
Anatomy of the IVD

The IVDs are interposed between each vertebral body except the first and second cervical vertebrae (C1-C2) and each of the fused sacral vertebrae.[1,2] In a craniocaudal view, the cervical discs are nearly circular in shape, the thoracic discs are more oval, and the lumbar discs are bean shaped.[1] Thoracic discs are narrower than cervical and lumbar discs.[1,3] The caudal cervical discs (C4-C5 and C5-C6) along with the L2 to L3 disc space are the widest, whereas C2 to C3 and L4 to L5 are the narrowest.[4] Dachshunds are reported to have wider IVDs than other breeds.[4] The IVD is composed of an outer fibrous ring, the annulus fibrosus (AF), which surrounds an eccentric amorphous gelatinous center, the nucleus pulposus (NP).[1] Each disc is bound cranially and caudally by hyaline cartilaginous vertebral end plates,[1–3] and dorsally and ventrally by dorsal and ventral longitudinal ligaments.[1] The intercapital (conjugal) ligaments connect the rib heads from T2 to T10 crossing over each IVD and course between the AF and the dorsal longitudinal ligament.[1,2] This additional dorsal constraint is believed to reduce the rate of disc herniations between T2 to T3 and T10 to T11.[3,5–7] In contrast to King's findings,[1] Hansen[3] reported that the intercapital ligament at T10 is thin or nonexistent.

The AF is 1.5 to 2.8 times thicker ventrally than it is dorsally (**Figs. 1** and **2**), which results in the eccentric localization of the NP within the IVD and is believed to increase the risk for extrusion or herniation dorsally toward the vertebral canal.[1,2] Histologically,

Department of Clinical Studies, Ontario Veterinary College, University of Guelph, Guelph, Ontario N1G 2W1, Canada
*E-mail address:* bbrisson@uoguelph.ca

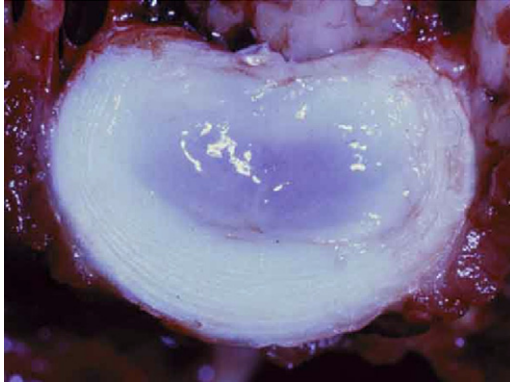

Fig. 1. Transverse section of a normal IVD. The AF bands surround the globoid and gelatinous NP. The ventral annulus is significantly thicker than the dorsal AF.

the AF is composed of an outer layer of densely packed collagen fibers in a fibrous matrix with a narrow inner layer of fibrocartilage located adjacent to the NP.[3,8] Seventy percent of the AF dry weight is from collagen.[9]

The NP is a remnant of the notochord that forms the central region of the IVD. Young, healthy discs contain a NP that is globoid and gelatinous with a high water content, allowing the disc to function as a hydroelastic cushion that maintains its width during loading (see **Fig. 1**).[9] Histologically, the NP is separated from the AF by a transitional or perinuclear zone (TZ).[3,8] Nonchondrodystrophic dogs have a narrow TZ, which consists of fibrocartilage, whereas the TZ of beagles and dachshunds is 3 to 4 times wider than that of greyhounds, is disorganized, and occupies the major portion of the AF.[3,8]

Only the outer layers of the AF are supplied by blood vessels.[3,10] The remainder of the AF and the NP are believed to receive their nutrition by diffusion through the cartilaginous end plates.[3,11,12] The peripheral third of the AF may be sparsely innervated,
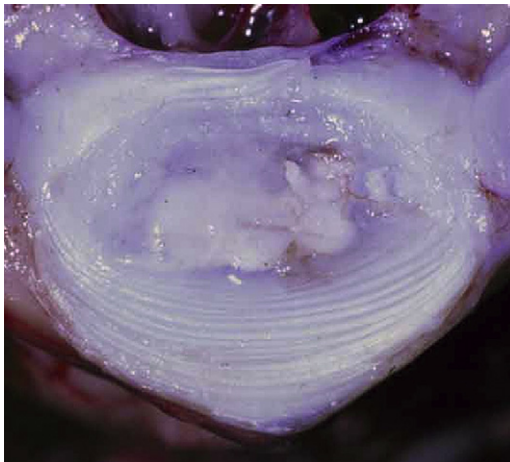

Fig. 2. Transverse section of a degenerate IVD from a chondrodystrophic dog. The gelatinous NP has been replaced by mineralized and chondroid material.

whereas the inner layers of the AF and NP are not innervated.[3,10] The dorsal longitudinal ligament overlying the IVD is extensively innervated and stretching and tearing of the outer AF and dorsal longitudinal ligament are proposed as a cause of discogenic pain in dogs.[10]

IVD Degeneration

IVD degeneration is a normal process that occurs with aging.[5,13] Degenerative changes in chondrodystrophic and nonchondrodystrophic IVD are generally referred to as chondroid metaplasia and fibrous metaplasia, respectively.[3,5,14]

Chondroid metaplasia is characterized by a loss of glycosaminoglycans, an increase in collagen content, and a decrease in water content, resulting in a general loss of the hydroelastic properties of the disc and its ability to withstand pressure.[9,14] The progressive transformation of the gelatinous NP to hyaline cartilage can begin as early as 2 months of age in dachshunds and involves the replacement of mesenchymal cells of the NP with chondrocyte-type cells.[3] The process begins in the TZ but eventually spreads to most of the NP and inner AF.[3,8] Grossly, the transparent gelatinous NP is transformed to a gray-white to yellow fibrocartilaginous tissue (see **Fig. 2**).[1,3] Chondrodystrophic dogs have 75% to 90% of their gelatinous NP transformed to a more hyaline and cartilaginous tissue by 1 year of age, whereas nonchondrodystrophic greyhound discs maintain high noncollagenous protein levels into old age.[3,9,14–17] Chondroid metaplasia occurs along the entire vertebral column. A total of 24% to 90% of dachshunds develop mineralization of one or more IVD, with a mean of 2.3 calcified discs per dog.[3,14,18–20] Calcifications have been reported in all discs,[3,18–20] but the discs of the thoracic region, especially between T10 and T13, are most frequently calcified radiographically.[18–21]

Fibrous metaplasia is an age-related degenerative process that occurs independently of breed but is documented more commonly in nonchondrodystrophic dogs 7 years and older.[3,5,14] It is characterized by a fibrous collagenization of the NP with concurrent degeneration of the AF and can occur anywhere along the vertebral column.[3,14] This degenerative process leads to bulging of the NP within the weakened AF and ultimately dorsal IVD protrusion.[3,14] Unlike its chondroid counterpart, fibrous metaplasia affects only a small number of discs and mineralization is infrequent.[3] A total of 40% to 60% of dogs aged 7 years or older show biochemical evidence of NP degeneration and 10% to 30% exhibit macroscopic IVD protrusion.[14]

IVD Extrusion and Protrusion

IVD extrusion (also known as Hansen type I) is typically associated with chondroid degeneration and involves the herniation of nuclear material through all layers of the ruptured AF into the vertebral canal.[3,5] The abnormal forces generated by the degenerate and mineralized NP cause tears to develop within the AF; as each break aligns, they form a channel through which the abnormal NP can eventually extrude.[3,5] Extruded disc material can be dispersed, showing no clear association with the parent disc space (sometimes classified as Funkquist type III), or nondispersed and located in close proximity to the affected disc space (Hansen type I).[22–24] Gross descriptions of Hansen type I IVD extrusion suggest that the rupture can be through, or lateral to, the dorsal longitudinal ligament[3,5,14,25] and that it may extrude in an irregular, flat, raised, circular, or conical pattern.[25] On gross sagittal section, the remaining NP appears yellow and is often mineralized.[3] Occasionally, tracts from this material through the inner and outer AF are seen at post mortem but they are rarely straight and are generally difficult to follow.[3,25] The extruded disc material is irregular, brittle, grainy, sometimes plasterlike, and varies from white-yellow to gray-yellow or even gray-red if blood

from a damaged venous sinus mixes with it.[3,26] In chronic extrusions, the nuclear material may adhere fibrinously or fibrously to the dura mater or it can be resorbed.[3,25,26] The chemical composition of acute Hansen type I extradural material and of the remaining intervertebral NP are identical, confirming the migration of the NP through the AF.[25] With time, fibrous tissue develops at the edge of the extruded NP and can become interspersed with collagen fibers from the dorsal longitudinal ligament.[25] The cytologic and histopathologic appearance of extruded degenerate disc material was recently compared to determine if cytology was a reliable intraoperative tool to differentiate between degenerate disc material and a neoplastic process.[27] The variability in cytologic findings and frequent presence of dysplastic spindloid cells displaying cytologic criteria of malignancy suggest that impression smears from extruded disc material are cytologically indistinguishable from a mesenchymal neoplasm.[27]

IVD protrusion (also known as Hansen type II) is typically associated with fibroid degeneration and is characterized by a shift of the NP secondary to a partial rupture and weakening of the AF, causing a focal extension of the AF and NP into the vertebral canal either ventral or ventrolateral to the dorsal longitudinal ligament.[3,5,14,25] Protrusions are usually smooth, firm, and round and are rarely adhered to the dura mater.[3,25] On transverse section, the outer AF and the dorsal longitudinal ligament are intact, there is no evidence of hemorrhage, and nuclear mineralization is rare.[3,25]

Although Hansen's[3,5,14] postmortem studies suggested that type I extrusions occur more commonly in chondrodystrophic breeds and that type II protrusions occur more commonly in nonchondrodystrophic breeds,[3,5,14] more recent studies have shown that 62% to 92% of nonchondrodystrophic dogs weighing more than 20 kg with thoracolumbar (TL) IVD herniation experience nuclear extrusion as opposed to annular protrusion.[28,29] Chondrodystrophic dogs can also develop Hansen type II annular protrusions but do so less commonly.[14,24,30]

Incidence and Patient Predisposition

The overall prevalence of disc herniation in the dog has been reported as 2%.[31] A total of 19% to 24% of dachshunds (up to 62% within certain lineages)[32,33] are expected to display clinical signs relating to IVD herniation in their lifetime and account for 45% to 73% of all cases of acute disc extrusion in dogs.[3,6,32–38] Dachshunds are 12.6 times more likely to develop IVD herniation than other breeds[34] followed by the Pekingese, beagle and cocker spaniel, which are reportedly 10.3, 6.4, and 2.6 times more likely to develop IVD herniation, respectively, than other breeds.[34] Beagles reportedly have a 10-times-higher incidence of cervical disc herniation than TL herniation.[6] A few studies[39,40] reported the beagle as the breed most commonly treated for cervical IVD herniation, but dachshunds still predominate in most studies.[6,41–44]

Chondrodystrophic canine breeds include the dachshund, Pekingese, French bulldog, and beagle.[5,8] The American cocker spaniel is often included in the chondrodystrophic classification because of its predisposition for IVD herniation but this has not been confirmed.[14,26,34] Other small breeds reported to be at increased risk of developing IVD herniation include the Lhasa apso, Jack Russell terrier, bichon frisé, Maltese, miniature poodle, and shih tzu.[33–36,45,46] The most common large-breed dogs reported to develop type I IVD are mixed breeds, German shepherd dogs, Labrador retrievers, rottweilers, dalmatians, and Doberman pinschers.[28,29,42] Hansen type II IVD protrusion develops most commonly in German shepherd dogs.[29]

IVD herniation is rare before 2 years of age; it peaks between 3 and 7 years of age in chondrodystrophic patients and generally develops in nonchondrodystrophic patients at a mean of 6 to 8 years of age.[6,28,29,35,37] Older dogs reportedly have a higher incidence of cervical disc disease.[6] A strong sex predilection has not been reported[5,6,26,37]

although some reports found that males and spayed females were at higher risk of developing IVD herniation than females.[33,35,40,47] The risk of extrusion is not related to parameters such as body weight, condition score, or activity level.[26,30,48,49]

DIAGNOSTIC TECHNIQUES FOR IVD HERNIATION
Survey Radiography

Lateral and ventrodorsal survey radiography should be performed under general anesthesia to decrease motion and to ensure proper positioning.[50] Radiographic evidence of IVD mineralization is supportive of degeneration but not disc herniation.[18–21] Calcification of the affected IVD space is rarely noted at the time of diagnosis.[51] An increased prevalence of disc mineralization exists in dachshunds, with an average of 2.3 mineralized discs per dog.[20] Disc calcification was a significant predictor of disc herniation[21] and also a risk factor for recurrent herniation following surgery.[52,53] Radiographic mineralization of thoracic discs has been reported to disappear without signs of extrusion and is believed to result from progressive disc degeneration rather than disc regeneration.[18,19,21]

Other radiographic changes supportive of IVD herniation include narrowing or wedging of the IVD space, narrowing of the articular facets, narrowing or increased opacity of the intervertebral foramen, presence of mineralized disc material within the vertebral canal, and vacuum phenomenon.[50,54,55] Narrowing of the IVD space is considered to be the most useful radiographic sign but it has only a moderate sensitivity and predictive value, whereas the vacuum phenomenon is rare but accurate in identifying the herniated disc.[54] Survey radiographs have a reported accuracy of 51% to 94.7% for the correct identification of the herniated disc space for surgical decompression.[35,54,56–61] Despite the high reported sensitivity of radiography for localizing the lesion in some studies, this modality cannot be used alone for diagnosing IVD herniation because it does not provide information on lateralization of the extrusion, extent, and degree of spinal cord compression and presence of other lesions.[61] Although spondylosis deformans is not associated with Hansen type I IVD herniation, an association between radiographically visible spondylosis deformans and Hansen type II IVD herniation may exist.[62]

Myelography

Myelography has been the standard imaging modality for diagnosing IVD extrusion in dogs. The reported accuracy of myelography for lesion localization ranges from 72% to 97% and its accuracy for lateralization of the lesion ranges from 53% to 100%.[46,55,57–61,63–69]

Lumbar myelography is more technically demanding than cervical myelography but it is more likely to show TL lesions because the injection can be performed under pressure with a reduced risk of seizure.[58] Punctures up to T13 to L1 can reportedly produce a diagnostic myelogram, with no side effects.[64] However, injections cranial to L5 to L6 lead to a canalogram in 4.4% to 20% of cases, potentially worsening the neurologic deficits.[57,64] Fluoroscopy can be used to direct needle placement, confirm subarachnoid contrast flow, and localize the site of herniation during injection. Ventrodorsal and lateral radiographic projections of the area of concern are obtained immediately after contrast injection.[55,57] Attenuation, thinning, or deviation of the contrast column suggesting an extradural compression is considered diagnostic for IVD herniation but axial deviation of the contrast column in the ventrodorsal or oblique projections is required to determine lateralization of the lesion and guide the surgical approach (**Fig. 3**).[46,55,57,64] Eight ventrodorsal myelographic contrast patterns have

been reported in small-breed dogs with confirmed TL IVD extrusion.[46] Six of the 8 patterns were consistent with a lateralized or ventrolateral extrusion, whereas 2 were consistent with ventrally located disc extrusions.[46] The reported overall accuracy of the ventrodorsal projection in this study was 89%.[46] In 83% of dogs with unequal gaps in the contrast column, disc material was found on the side with the shorter gap; this phenomenon was termed paradoxic contrast obstruction.[46] Oblique myelographic projections are reportedly of greater benefit than the ventrodorsal projection for circumferential localization and have been recommended for all cases.[55,57,69] Combined oblique and ventrodorsal projections are considered more useful than either projection alone.[69]

Loss of the myelographic contrast in an area 5 times the length of the second lumbar vertebra has been associated with a negative outcome in dogs with TL IVD extrusion that have lost deep pain perception (DPP).[70] In this study, dogs with spinal cord swelling/L2 ratios less than 5.0 had a recovery rate of 61%, whereas dogs with a ratio greater than or equal to 5.0 had a recovery rate of 26%.[70] In contrast, the extent of spinal cord swelling determined by myelography was not found to be a useful prognostic indicator in another study.[71]

The reported incidence of postmyelographic seizures following iohexol myelography ranges from 0% to 10% and has been associated with patient weight (larger

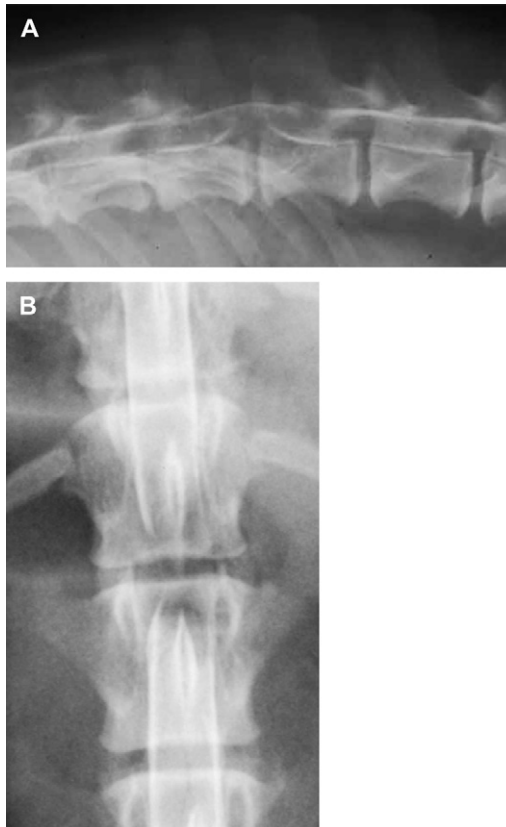

Fig. 3. Lateral (*A*) and ventrodorsal (*B*) myelographic projections showing deviation of the contrast column at T13 to L1 on the right side.

patients), volume of contrast injected (higher volumes), cerebellomedullary injection, lesion location (cervical more likely), sex (higher risk in males), and breed (higher risk in Doberman pinschers).[58,68,72–76] Injection at L5 to L6 and myelography in dogs lighter than 20 kg are associated with lower rates of postmyelographic seizures.[68,73] Supporting this finding, a recent study found a 1.61% and 9.29% rate of postmyelographic seizure in dogs weighing 9 to 20 kg and more than 20 kg, respectively, with an overall rate of 2.98%.[76] Although it has been suggested that surgical intervention and prolonged anesthesia may be protective after iohexol myelography,[72,74] surgery did not independently lower the prevalence of seizures in a more recent study.[73]

Cerebrospinal Fluid Analysis

Cerebrospinal fluid (CSF) is sometimes collected before myelography. Based on previously published results, it is recommended to collect the fluid caudal to the suspected lesion to maximize the yield of diagnostic information from CSF analysis.[77] A recent report on lumbar CSF analysis in dogs with type I IVD revealed pleocytosis in 51% of dogs, including 23% with cervical lesions and 61% with TL lesions.[78] Increase in protein concentration was more common in dogs with cervical (60%) than TL (16%) IVD extrusion, and a predominance of lymphocytes was significantly more common in dogs examined more than 7 days from the onset of signs, which might suggest an immune-mediated response to chronically herniated disc material.[78]

Computed Tomography Imaging

Computed tomography (CT) is a sensitive and noninvasive diagnostic tool that can be used as an adjunct to myelography or as the sole diagnostic procedure to avoid the potential side effects of myelography.[79] CT is quick, has no known side effects (other than exposure to radiation), provides information about lesion lateralization, and has the potential for the images to be reformatted into other imaging planes and three-dimensional images to improve their diagnostic value.[61,68,79,80] Median examination times for myelography, CT, and helical CT were 32 minutes, 8 minutes, and 4 minutes, respectively, in one study, making CT an attractive imaging method.[61] Failure to include the entire spine and inability to identify transitional TL vertebra on the lateral CT scout view can limit the ability to determine accurate vertebral anatomy and complicate lesion localization at surgery.[61] CT generates high-quality bone imaging but is not considered the modality of choice to image soft tissues. A recent study comparing CT and myelography revealed similar diagnostic sensitivities (83.6% and 81.8%, respectively) for localizing the site of disc herniation; however, CT was more sensitive than myelography (80% vs 38%) in detecting chronic lesions because of disc mineralization, and myelography was more sensitive in dogs weighing less than 5 kg (100% vs 50%).[68] Similarly, another study reported that the agreement of myelography, CT, and helical CT with surgical findings was 94.7%, 100%, and 94.7%, respectively, for lesion localization and 78.9%, 87.4%, and 85.3%, respectively, for lesion localization and lateralization.[61] The accuracy of CT and myelography to determine lateralization of the lesion were also comparable at 95.6% and 91.7%, respectively, in an earlier study.[63] Olby and colleagues[79] reported that extruded disc material can be visualized as a heterogeneous hyperattenuating extradural mass using CT without contrast enhancement; these findings are supported by those of Israel and colleagues.[68] In this study, it was possible to differentiate hemorrhage from extruded disc and the spinal cord.[79] Attenuation also increased as mineralization of the IVD material increased, allowing differentiation between acute and chronic extrusions (**Fig. 4**A, B).[79] Intrathecal contrast injection (**Fig. 4**C) has been recommended if the
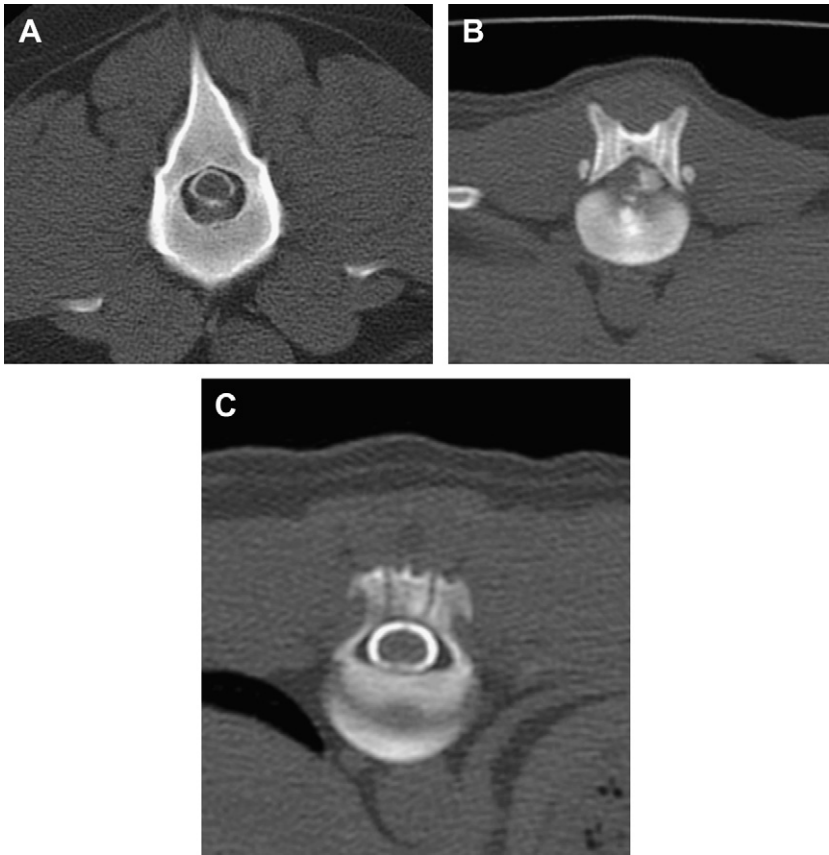

Fig. 4. CT image of a soft (nonmineralized) disc extrusion (*A*), mineralized disc extrusion (*B*), and a normal CT myelogram (*C*).

scan is not definitive but some investigators recommend that it be performed in all cases because contrast enhancement can delineate lesions that were not visible before contrast injection.[68,81] A 3% to 11% increase in certainty score for correct diagnoses was reported when surgeons read multiplanar (MPR) CT images compared with two-dimensional CT images to diagnose TL IVD extrusions in dogs.[80] In addition, the MPR CT images subjectively required less time to interpret.[80] The oblique transverse and curved dorsal MPR views were considered most helpful.[80]

Magnetic Resonance Imaging

Magnetic resonance imaging (MRI) is considered the best diagnostic method for early detection of disc degeneration in dogs[82] and for imaging the cervical spinal cord, discs, and associated structures (**Fig. 5**).[83] Complete agreement between MRI and surgical findings was reported with regard to the affected TL IVD and lesion lateralization in 2 studies.[23,84] Besalti and colleagues[23] reported complete agreement between dispersion pattern predicted on MRI and the surgical findings, whereas Naude and colleagues[84] found complete agreement with regard to craniocaudal distribution in 69% of cases. A study comparing consecutive MRI and myelography in 24 small-breed dogs admitted for first-time TL IVD extrusion confirmed that MRI is consistently
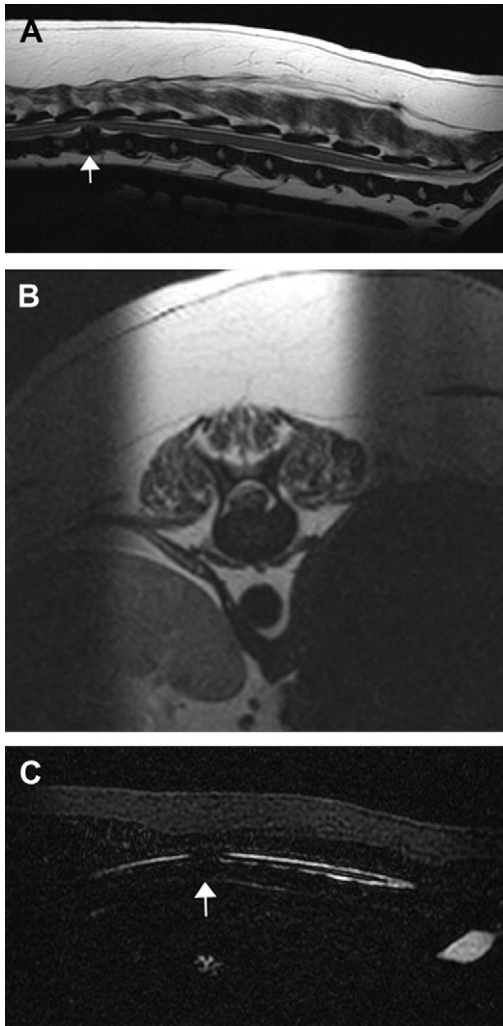

Fig. 5. Sagittal (*A*) and transverse (*B*) T2-weighted MR images of an extruded disc at T12 to T13 (*arrow*) with evidence of disc degeneration at T10 to T11, T11 to T12, T12 to T13 and T13 to L1. Heavily weighted T2 sequence (MR myelogram) showing the absence of CSF signal ventrally and dorsally at T12 to T13 (*arrow*) (*C*).

more accurate than myelography for determining the site and side of the lesion.[51] Compared with T1-weighted and short time inversion recovery images, T2-weighted images are reportedly more accurate and precise, and therefore potentially more reliable for determining the length of extruded disc material.[84] Overall, MRI is considered a good tool to guide surgical decision making with regard to the size and location of TL laminectomy but because MR images tend to underestimate the size of the extruded material, a slightly larger surgical window than that indicated on MRI is recommended to ensure that all extruded disc material is removed.[23,84]

Although dispersed extruded IVD material is believed to be associated with more concussive lesions than nondispersed extrusions, an association was not found between the MRI dispersion pattern and the preoperative and postoperative

neurologic status or outcome and should therefore not be used to make treatment or prognostic recommendations.[23] Increased MRI signal intensity in the TL spinal cord has been associated with a poor prognosis for recovery in paraplegic dogs.[23,38,85] Successful recovery of dogs with no DPP that had a hyperintense lesion on T2-weighted images was only 31%.[85] In contrast, the absence of hyperintensity within the spinal cord on T2-weighted images was associated with a successful recovery for all paraplegic dogs regardless of DPP.[85] Similar to what has been reported with myelography,[86] the degree of spinal cord compression seen on MRI in dogs with IVD extrusion was not associated with the rate of onset, duration of clinical signs, or postoperative outcome.[87,88] Although the degree of spinal cord compression noted on MRI was not associated with the severity of neurologic signs at presentation for TL lesions,[87] it was for cervical lesions.[88]

Although MRI is considered superior to myelography for diagnosing unilateral single compressions, in an older study, myelography was the modality of choice to accurately determine the active lesion in 12 of 53 human patients with multilevel disease.[89] MRI is considered superior to myelography for diagnosing extradural compressions caused by hemorrhage.[90,91] Vertebral sinus hemorrhage can result in a filling defect that extends over several vertebral bodies and cannot be differentiated from an extensive extradural compression or spinal cord swelling on myelography.[29,79,90,91] By identifying varying signal intensities, MRI sequences such as the gradient-echo sequence can enable the differentiation between disc material and hemorrhage.[90,91]

CERVICAL IVD DISEASE
Clinical Presentation

Cervical disc herniation is reported in 12.9% to 25.4% of dogs with IVD herniation.[5,6,34] A total of 15% to 61% of cervical IVD herniation cases present with signs of cervical hyperpathia, guarding of the neck, and muscle fasciculations without neurologic deficits.[40,88,92–94] The lower rate of neurologic deficits compared with patients with TL IVD herniation is believed to be related to the large vertebral canal/spinal cord ratio of the cervical vertebral column. Thus, larger disc extrusions can occur without severely compromising the spinal cord. Unilateral or bilateral lameness caused by lower cervical nerve root compression (nerve root signature) has been reported in 15% to 50% of cases.[41,88,92,93] Results of a recent study suggest that the withdrawal reflex in dogs with cervical disc herniation is not reliable for differentiating C1 to C5 or C6 to T2 lesions because a decreased withdrawal reflex does not always indicate a lesion from C6 to T2.[95] Although infrequent, ataxia with tetraparesis or even tetraplegia can develop and has been reported in 9.1% to 17.6% of patients undergoing surgery for cervical disc disease.[39,40,42,44,96] Nonambulatory tetraparesis is reported less frequently in dachshunds than in other breeds.[96] Loss of DPP and respiratory difficulty is possible in extreme cases but is rarely reported.[44] Small-breed dogs, especially dachshunds and beagles, are most commonly affected, but recent studies show that 24% to 50% of cases involve nonchondrodystrophic, large breeds, with Labrador retrievers and rottweilers being most commonly affected.[39,40,42–44,88,92,93] The mean age at the time of diagnosis is 6 to 8 years.[42–44,88,92,93]

Diagnosis

Although both Hansen type I and II disc herniations occur in the cervical region, Hansen type I extrusions are most common in both small- and large-breed dogs.[42] C2 to C3 is the most commonly affected disc space in the cervical spine of small-breed

dogs,[6,42,88,92,93] whereas C6 to C7 is the most commonly affected disc space in large-breed dogs.[42] Recent studies have reported C5 to C6[44] and C6 to C7[88] as the most commonly affected disc spaces among all dog breeds presenting for cervical IVD herniation.

Diagnosis of cervical disc herniation is based on lesion localization from the neurologic examination, radiography, and myelography ± CT or MRI. Disc calcification and narrowing of the affected disc space are commonly noted on survey radiography and are generally believed to correlate with the myelographic findings.[93,97] However, a study evaluating the accuracy of localization of cervical IVD herniation using survey radiographs alone found an overall accuracy of only 35%.[98] In cases in which multiple sites of extrusion were confirmed myelographically, the active lesion was incorrectly identified in 16% to 31% of cases using survey radiographs alone.[98] Of 50 dogs with neck pain but with no evidence of neurologic deficits, 94% showed a deviation of the ventral contrast column at myelography, with 60% of 50 dogs having a moderate to severe deviation of the spinal cord.[93] Based on these findings, it has been recommended that all dogs presenting with neck pain and a suspicion of cervical IVD herniation undergo diagnostic imaging regardless of their neurologic status.[93] Most studies report a single cervical disc herniation on myelography.[92–94] Nondiagnostic myelography has been reported in dogs with lateral or intraforaminal cervical disc extrusions.[97] For this reason, oblique radiographic views should be performed in all patients with clinical signs supportive of cervical IVD that do not have a compressive lesion on lateral and ventrodorsal myelographic projections.[97] Oblique projections allow the visualization of mineralized disc material within the affected foramina.[97] MRI would also allow its visualization and would represent the only diagnostic tool capable of identifying nonmineralized foraminal or lateral extrusions.[83,99] MRI findings of cervical IVD herniation include narrowing of the IVD, displacement or loss of the epidural fat, and a change in the shape of the spinal cord.[83] A recent MRI study found that the degree of cervical spinal cord compression was significantly associated with the presurgical neurologic status but not with speed of onset, duration of signs, postoperative neurologic status, or outcome.[88] A moderate agreement was found between lateralization of cervical lesions from clinical signs and MRI findings, with 9 of 33 cases having lateralization noted on MRI but not clinically.[88]

Conservative Treatment

Conservative treatment focuses on exercise restriction, typically confining the patient to a small cage for 2 to 6 weeks to reduce the risk of continued extrusion while the ruptured AF heals.[43,100] Physical therapy, administration of analgesics, muscle relaxants, and antiinflammatory drugs have also been advocated but are of unknown benefit. The use of a harness instead of a neck collar and leash is important.

Of 32 clinical cases treated conservatively with various medications and acupuncture, 69% were assessed as having recovered in one study, but 37% of cases developed signs of recurrence.[101] A more recent study[43] retrospectively assessed 88 dogs with presumptive cervical disease and reported that 48.9% of dogs were managed successfully, 33% had recurrence, and 18.1% were deemed to have failed conservative treatment. Of the dogs included in this study, 97% were ambulatory at the time of presentation.[43] Less severe neurologic status and administration of a nonsteroidal antiinflammatory drug (NSAID) were associated with a successful outcome but steroid use and the duration of cage rest were not.[43] These results are in agreement with an older study that reported a 36.3% recurrence rate in dogs treated conservatively, which is higher than the 5.6% recurrence rate noted in surgically treated dogs.[39]

Most clinicians agree that medical management of cervical IVD herniation is best suited for mildly affected patients with an acute history.[39,43,92]

Surgical Treatment

Surgical treatment of cervical IVD herniation is typically recommended in dogs that display severe neck pain, neurologic deficits, or recurrence or deterioration of clinical signs after medical management or dogs that have a chronic history at the time of presentation.[42,44,92] Although fenestration alone has been reported to yield acceptable recovery rates,[40] it does not provide spinal cord decompression and is not considered a satisfactory therapeutic modality for cervical IVD extrusion.[92] A study of 111 ambulatory dogs with cervical IVD herniation revealed that ventral decompression was significantly superior to cervical fenestration with regard to improved neurologic status (87% vs 73%) and speed of recovery.[41] Decompressive procedures currently used to treat cervical IVD herniation include ventral slot decompression and less commonly dorsal laminectomy or hemilaminectomy.[92,94,97,102,103] Lateral approaches to the midcervical spine (C3-C6) have also been described to address lateralized or foraminal lesions.[97,104,105] A retrospective study showed no difference in outcome after ventral or dorsal cervical decompression techniques used in small- and large-breed dogs.[42]

The ventral slot procedure is performed through a ventral approach to the cervical spine and provides access for removal of ventrally located disc material but does not allow significant spinal cord decompression or removal of lateralized or dorsally located IVD material. Identification of the IVD space of interest is based on palpation of landmarks such as the ventral process of C1 and the large transverse processes of C6. A bony slot of approximately one-third the width and one-third the length of the vertebrae has been recommended to prevent postoperative instability.[106] Slots of excessive dimensions, especially in the caudal cervical spine, can lead to subluxation and postoperative neurologic deterioration.[92,107] If intact, the dorsal longitudinal ligament must be excised to access the vertebral canal for removal of the extruded disc material.[108] Prophylactic fenestration of adjacent discs can be accomplished through the ventral approach if deemed appropriate, but prophylactic fenestration of the cervical discs is currently less in favor. Resection of the cranial aspect of the manubrium to facilitate ventral access to the C7 to T1 disc space was recently described in one dog without complication.[109]

The dorsal laminectomy procedure does not allow the removal of ventrally located herniated disc material but achieves spinal cord decompression by removing the roof of the vertebral canal.[94] Some investigators believe that this approach is advantageous in small dogs, in which adequate ventral slot size may be difficult to achieve.[94] Cervical hemilaminectomy is more technically demanding and results in more tissue trauma but is reportedly the only approach that allows removal of foraminal or lateral disc extrusions.[97]

Complications associated with surgical procedures used to treat cervical IVD include worsening of the neurologic status,[41] persistent neck pain,[40] hemorrhage,[41,92,97,110] respiratory acidosis and cardiac arrhythmias,[41] hypotension and bradycardia resulting in death,[110] vertebral instability and subluxation,[92,107] and recurrence of IVD extrusion.[39,40,96] In a study evaluating intra- and postoperative mortality, an overall death rate of 8% was reported but was significantly higher in dogs treated with dorsal decompression (12%) than with ventral decompression (5%).[110] Deaths were related to intraoperative hemorrhage, respiratory arrest 3 to 10 hours postoperatively, and cardiovascular decompensation.[110] Postoperative cervical instability and subluxation are presumably related to the dimensions of the ventral slot (slot/vertebral body ratio of 0.5 or greater in most cases) and seems to affect most commonly the

caudal cervical spine (C4-C7) of small-breed dogs.[107] Modifications of the ventral slot have been reported in an attempt to reduce the potential for cervical instability and subluxation.[103]

Prognosis for Surgically Managed Cervical IVD Herniation

Prognosis for dogs that present with neck pain alone or mild neurologic deficits and that retain an ambulatory status is good.[42,43,92] Ambulatory dogs undergoing surgical decompression typically remain ambulatory postoperatively.[42,92] A recent retrospective evaluation of 144 small-breed dogs and 46 medium- to large-breed dogs with confirmed cervical IVD extrusion documented resolution of signs in 99% of cases that underwent surgical decompression; only 22% of dogs in this study were nonambulatory before surgery.[42] All dogs that were nonambulatory with DPP before surgery regained the ability to walk within a mean of 6 days postoperatively in one study,[42] whereas studies focused on nonambulatory tetraparetic dogs report full recovery rates of 58% to 62%.[44,96] Of patients undergoing dorsal laminectomy with various neurologic grades, 67% recovered normal ambulation 2 weeks postoperatively and 100% were ambulatory at final recheck 5 to 44 months postoperatively.[94] Similar results were reported with ventral slot decompression, all cases of which were eventually reported to have an excellent outcome regardless of neurologic status before surgery.[92] Dogs with peracute histories had more severe neurologic dysfunction before surgery in one study[88] and took longer to return to function in another[92] but their overall neurologic status improved more as a result of surgery compared with dogs with slower clinical progression.[88] Small-breed dogs regained ambulatory status sooner than large-breed dogs (4.5 vs 7 days) in one report[42] and were as much as 5 times more likely to recover than large-breed dogs in another.[44] Dogs that regained the ability to walk within 96 hours after surgery were more than 6 times more likely to have complete recovery, compared with dogs that remained nonambulatory at 96 hours postoperatively.[44,96] Although a previous study[96] suggested that lesion localization (cranial cervical better than caudal cervical) and neurologic status were prognostic indicators of outcome, larger and more recent studies do not support these findings.[42,44] One study recently reported an 83% recovery rate for patients presenting with tetraplegia.[44] Residual deficits are reported in 17% of dogs presenting with nonambulatory tetraparesis.[96] Recurrence of cervical hyperpathia and/or tetraparesis was reported in 0% to 17% of cases after surgical decompression.[42,44,92]

TL IVD DISEASE

TL IVD herniation is reported in 66% to 87% of dogs with IVD herniation.[5,6,34] The discs located between T12 and L3 have been shown to be at higher risk of herniation but the most commonly affected disc spaces in chondrodystrophic dogs are T12 to T13 and T13 to L1.[3,6,26,35,37,38,45,55,56,111–113] Although chondrodystrophic breeds, especially the dachshund, are affected most frequently, large-breed dogs such as the German shepherd dog also develop acute Hansen type I TL IVD extrusions.[28] In large-breed dogs, L1 to L2[28,29] and T13 to L1[29] followed by L2 to L3[28,29] are most frequently affected. Although rare, IVD herniation does occur in the upper thoracic region. T9 to T10 IVD herniation has been reported in dachshunds,[7] and a recent report documented IVD herniation at T2 to T3 in 3 German shepherd dogs.[114]

Clinical Presentation

TL disc herniation can cause varying degrees of back pain and neurologic deficits that range from mild paraparesis to paraplegia with or without loss of DPP. Upper motor

neuron (UMN) signs are associated with most IVD extrusions but lower motor neuron (LMN) signs are possible and indicate a lower lumbar lesion. Large-breed dogs with annular protrusions tend to be significantly older and have a significantly more chronic onset of neurologic signs and milder neurologic dysfunction than large-breed dogs with nuclear extrusions.[29]

Diagnosis

Diagnosis of TL IVD and lesion localization is based on the results of the neurologic examination, radiography, myelography, CT or MRI. Although 24% to 80% of dogs with TL IVD herniation reportedly present with clinical signs that are lateralized to the right or left side, [35,46,55,56,58–60] clinical lateralization is reported as the least reliable factor in determining the side on which to perform surgery.[60] Asymmetrical clinical signs contralateral to the myelographic or surgically confirmed lesion occur frequently in dogs with type I IVD extrusion,[35,59,60,115] with 2 studies reporting that surgical lateralization corresponded to the neurologic lateralization in only 48.1% and 61% of cases.[35,59] In a study that specifically examined lateralization, 35% of dogs presenting acutely had a myelographic lesion contralateral to their clinical lateralization compared with only 11% of chronic cases.[115] Other studies report that 14% to 25% of cases had myelographic and surgical lateralization contralateral to the clinical lateralization, respectively.[46,55,60] The discrepancy between the clinical, diagnostic, and surgical findings may result from a ventral or bilateral disc extrusion that causes asymmetric clinical signs in which disc material could be retrieved from either side of the vertebral canal, from an asymmetrical extrusion that leads to more spinal cord trauma on the opposite site as a result of compression of the spinal cord against the vertebral canal (contrecoup injury), or because of contralateral inflammation, hemorrhage, or spinal cord swelling.[46,58,60] The absence of clinical lateralization does not negate the possibility of myelographic lateralization.[55,60]

Reported correlation between myelographic localization and surgical findings ranges greatly and depends on the quality of the myelogram and whether there is any evidence of myelographic lateralization on the ventrodorsal or oblique projections. The results of recent studies indicate that the side of spinal cord decompression corresponds with the myelographic findings in all dogs showing myelographic lateralization.[46,69] Similarly, correlation between MRI and surgical findings is reportedly 100% for lesion localization and lateralization.[23,84] A recent study of 24 dogs receiving consecutive MRI and myelography showed that MRI was consistently superior to myelography for determining lesion localization and lateralization.[51] Although small-breed dogs with a history of several episodes of back pain tend to have a single lesion on myelography,[35] 47% of large-breed dogs with Hansen type II protrusions had multiple annular protrusions at myelography.[29] MR myelography or conventional myelography may be superior to conventional MRI sequences (eg, T2 weighted) in identifying the active lesion in dogs with multiple TL disc herniations.[51,57,89]

A total of 15.8% and 30.5% of dogs were reported to have anatomic vertebral variations such as TL transitional vertebrae, abnormal ribs, or transverse processes that could complicate surgical localization and warrant preoperative radiographs to guide surgery.[57,61] Radiographs and myelography (97.9%) were more accurate than CT (87.4%) or helical CT (88.4%) to determine vertebral numbers and anatomic variations in 19 chondrodystrophic dogs.[61]

Conservative Treatment

Conservative management of TL IVD herniation typically consists of strict confined rest, antiinflammatory drugs, muscle relaxants, analgesics, and physical

therapy.[116–118] Although cage rest is the most important aspect of conservative management to prevent continued nuclear extrusion through the ruptured AF and to reduce the risk of self-trauma as a result of incoordination,[116,117] a retrospective evaluation revealed that the duration of cage rest did not affect the success of medical therapy.[117] Although conservative therapy was reportedly successful in 100% of dogs presenting with hyperpathia ± mild neurologic deficits, 50% of patients showed signs consistent with a recurrence 1 to 36 months after the first episode.[118] Other studies have reported success rates of approximately 50% in dogs suspected of TL IVD herniation, with recurrence rates of approximately 30%.[117,119] A 13% rate of residual ataxia was reported for conservatively managed dogs.[119]

A study of 78 dogs suspected of TL IVD extrusion showed that dogs treated with an NSAID or methylprednisolone had lower recurrence rates than dogs treated with other corticosteroids.[118] However, the use of corticosteroids for treating TL IVD remains controversial. Corticosteroid administration has been associated with lower quality of life score and decreased odds of successful outcome in conservatively managed patients.[117] In this study, dogs with suspected TL IVD that received an NSAID were more likely to have higher quality of life scores compared with dogs that did not receive an NSAID.[117] Electroacupuncture used in conjunction with Western medical treatments such as corticosteroids and rest was recently reported to increase neurologic recovery from 58.3% to 88.5% and to reduce the time to recovery of ambulation and DPP.[120] It is well accepted that conservative management is not appropriate for dogs that have lost DPP.[119]

Surgical Treatment

IVD fenestration was initially described as a treatment modality for disc extrusion,[121–123] but its therapeutic efficacy was later questioned because it does not provide spinal cord decompression.[124,125] Furthermore, patients presenting with neurologic deficits that were treated with fenestration alone reportedly had prolonged recovery times similar to those of patients treated conservatively[125,126] and were less likely to recover than if treated with decompressive surgery.[123,126] A more recent study described a technique for partial percutaneous discectomy and reported an 88.8% recovery rate for patients that still had DPP with a mean time for first improvement of 8.3 days.[127] Poor success was reported for dogs without DPP that were treated with percutaneous discectomy.[127] Similarly, other studies do not recommend disc fenestration alone for dogs with paralysis or loss of DPP.[126,128]

Surgical decompression with removal of extruded disc material is a well-accepted treatment modality for patients with severe or progressive neurologic deficits[22,35,56,124,129–136] and has also been recommended for patients with minimal neurologic deficits or back pain alone.[86,118,124] Positive clinical outcome has been associated with complete removal of the offending disc material rather than simple vertebral canal decompression.[56,137] Early decompression using atraumatic surgical technique is optimal for functional recovery to occur. Decompression without removal of extruded disc material does not restore normal arterial and venous hemodynamics and is not considered adequate.[56,137] Although delays before surgery did not seem to affect outcome in dogs with mild to severe neurologic deficits in some studies,[71,85,86,113,138] they are believed to be detrimental in patients with rapidly progressing neurologic dysfunction,[35,71,138] and have been shown to significantly affect the rate of recovery in dogs that have lost DPP.[70,71,111,113]

Traditional surgical decompression of TL IVD extrusion can be accomplished by dorsal laminectomy[130,131,139] and hemilaminectomy.[124] Procedures such as the pediculectomy, minihemilaminectomy, extended pediculectomy, and partial

pediculectomy have aimed to achieve spinal cord decompression through less invasive approaches and by removing less vertebral bone. [65,66,135,140,141] These procedures are reportedly quicker, they provide access to the ventral and lateral aspects of the vertebral canal for removal of the extruded disc material, create less tissue trauma and less vertebral instability, and lead to a more rapid postoperative recovery.[66,133,140–142] The corpectomy procedure is described as a less invasive approach to treat chronic Hansen type I or type II disc herniations because it limits manipulation of the spinal cord during disc removal and avoids the temporary clinical worsening noted with other procedures.[143]

Hemilaminectomy is the most popular approach to the TL spinal cord. It was associated with a more satisfactory decompression by removal of disc material,[144] significantly higher rate of postoperative neurologic improvement,[145] decreased risk of laminectomy membrane formation,[144] and less postoperative biomechanical instability[146] compared with dorsal laminectomy. This procedure provides direct access to the lateral and ventral aspects of the vertebral canal, facilitating removal of the extruded material for complete spinal cord decompression and providing access to the disc space for fenestration.[144] However, it has an increased risk of venous sinus hemorrhage compared with the dorsal laminectomy procedure.[144] The dorsal approach to the spine for hemilaminectomy allows access to the contralateral side without repositioning the patient in cases in which a bilateral procedure is necessary. The hemilaminectomy procedure involves the removal of the articular facets and may therefore lead to some degree of vertebral instability. Although bilateral hemilaminectomy did not result in clinical evidence of vertebral instability in normal dogs,[147] the additional instability resulting from disc herniation may warrant some form of vertebral stabilization for bilateral or extensively long approaches. Delayed recovery or clinical deterioration noted 1 to 10 days postoperatively was recently reported in 5.8% of patients undergoing hemilaminectomy and was most commonly associated with residual spinal cord compression caused by an incorrect surgical approach, failure to remove all the extruded disc material, or recurrent disc extrusion.[148]

The window provided by the pediculectomy or minihemilaminectomy is adequate for visualizing the ventrolateral aspect of the vertebral canal and provides excellent access for retrieval of ventral or lateralized disc material, yet limiting intraoperative spinal cord manipulation.[135] Preservation of the articular facets reduces postoperative vertebral instability compared with the hemilaminectomy procedure.[142] The approach used for pediculectomy or minihemilaminectomy also allows direct access to the IVD for fenestration.[135,141] Like the hemilaminectomy procedure, the pediculectomy window is performed close to the vertebral sinus and foraminal structures, requiring care to prevent hemorrhage and nerve root damage. The partial pediculectomy may provide too small a window to decompress extensive lesions or ensure that all the extruded disc material is removed and has the added disadvantage that it requires blind probing of the vertebral canal, which can increase the risk of venous sinus bleeding.[141] A pediculectomy can easily be converted into a hemilaminectomy or be extended over several adjacent vertebrae if required. I have performed continuous pediculectomies over as many as 5 contiguous vertebrae without complication. Because the pediculectomy does not invade the articular facets, it can also be performed bilaterally without causing vertebral instability, assuming that a portion of the pedicle remains intact cranial and/or caudal to the pediculectomy window to prevent disconnecting the dorsal lamina from the vertebral body. A recent report has documented dorsal laminar subluxation in a dog following bilateral minihemilaminectomy and fenestration of T12 to T13 and bilateral pediculectomy at T13.[149]

The corpectomy procedure has been recommended for Hansen type II IVD protrusions and for chronic cases of type I IVD extrusions in which removal of disc material is likely to be incomplete or result in significant worsening of the neurologic status because of disc encapsulation and adhesion to the spinal cord, nerve root, and venous sinuses.[143] This technique is performed through a lateral approach to the spine and involves the removal of a portion of the adjacent vertebral bodies on either side of the affected disc.[143] This ventral access to the vertebral canal allows removal of disc material and avoids trauma to the overlying spinal cord.[143] An initial report of 15 small- and large-breed clinical cases treated by corpectomy revealed excellent results, with none of the cases showing a worsening of their clinical signs and all dogs improving neurologically after the procedure.[143]

Durotomy is no longer recommended as a therapeutic procedure for spinal cord trauma but it retains some value as a diagnostic tool for myelomalacia and as a possible prognostic indicator in patients that have lost DPP.[70,71,112,150,151] Although the potential for durotomy to cause significant morbidity has been raised,[152] it did not significantly affect postoperative recovery in cases presenting without DPP that underwent hemilaminectomy with durotomy compared with those that underwent hemilaminectomy alone.[151] The presence of extensive myelomalacia is typically associated with a poor prognosis but focal myelomalacia does not preclude neurologic recovery.[70,151] Moreover, the absence of visual evidence of myelomalacia does not ensure neurologic recovery.[70,151] A diffuse and progressive form of myelomalacia called ascending-descending myelomalacia has been reported to occur in 1% to 3.2% of patients admitted for IVD herniation,[119,153] and in 10.9% to 32.6% of those presenting without DPP.[26,70,71,138,154–156] This generalized form of myelomalacia progresses cranially and caudally within the spinal cord parenchyma within hours to days, leading to respiratory paralysis within 5 to 10 days.[119] Ascending-descending myelomalacia has been associated with Funkquist type III disc extrusions.[22,155]

Prophylactic IVD Fenestration and Recurrent Disc Herniation

IVD fenestration typically involves the mechanical removal of the NP through a window created in the lateral AF using an air drill and burr (power-assisted fenestration) or a scalpel blade (blade fenestration) (**Fig. 6**).[106,157] The effectiveness of fenestration is governed by the amount of NP removed.[158] A study comparing blade and power-assisted fenestration revealed that power-assisted fenestration removed on average 65% of the NP compared with approximately 41% of the NP being removed with blade fenestration.[157] I believe that either technique can remove large amounts of disc material as long as the surgeon is comfortable with the technique chosen. Another study determined that using the lateral approach for IVD fenestration may increase the efficiency of the procedure compared with the dorsal or dorsolateral surgical approaches by providing a better angle and working depth for fenestration.[159] Other reported techniques for prophylactic ablation of the IVD include percutaneous laser fenestration[160] and chemonucleolysis.[161]

In 1970, Funkquist[131] reported that recurrent disc herniation was at least as frequent in patients that had undergone a laminectomy alone as in patients that had been treated conservatively. Fenestration of the herniated disc space has since been encouraged to prevent further extrusion of disc material through the ruptured AF in the early postoperative period.[112,131,162] A recent study[162] that performed repeat MRI immediately and 6 weeks postoperatively confirmed recurrent disc herniation in 6 of 10 patients that did not undergo fenestration of the affected disc space at the time of surgical decompression. Three of these 6 patients displayed clinical signs (pain and/or paresis) compatible with the recurrent herniation noted on MRI.[162] Early
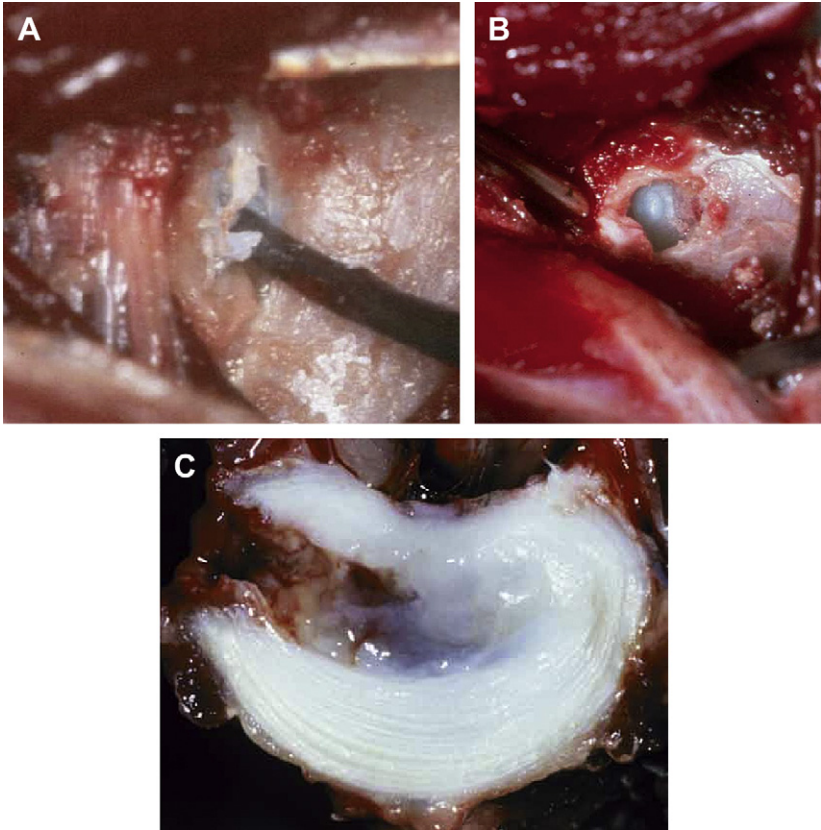

Fig. 6. Disc space during (*A*) and after (*B*) surgical fenestration through a dorsolateral approach to the spine. Transverse section of a disc space after fenestration was performed (*C*).

recurrences reportedly occur within 4 to 6 weeks of surgery and are generally related to nuclear extrusion at the site of initial IVD extrusion. [45,162,163]

All IVDs are subject to degeneration and chondrodystrophic breeds have been reported to develop on average 2.5 IVD herniations per dog.[3,5] Fenestration of IVD spaces adjacent to the surgical lesion has been advocated as a prophylactic measure to future disc herniation.[65,119,121,122,124–126,131–133,164] Recurrence rates of 0% to 24.4% with prophylactic fenestration[65,119,125,126,128,164] and 2.67% to 41.7% without prophylactic fenestration[35,112,119,131,134,163–165] have been reported. The most recent retrospective studies report unconfirmed recurrence rates of 19.2% without prophylactic fenestration[52] and confirmed recurrence rates of 4.4% in a population of dogs that frequently underwent prophylactic fenestration.[45] The latter study also revealed that 15.8% of dog owners reached by telephone follow-up reported their dog developed signs compatible with recurrent IVD herniation and that 44% of these dogs were euthanized elsewhere for suspected recurrence.[45] A recent prospective study randomized 207 small-breed dogs undergoing surgical decompression for TL IVD extrusion to either receive single-site fenestration at the site of decompression (n = 103) or multiple-site prophylactic fenestration of all disc spaces between T11 and L4 (n = 104) with a median follow-up for recurrence of 3.4 years.[53] The surgically confirmed recurrence rate in this study was 12.7% with a significantly lower

recurrence rate for dogs in the multiple-site fenestration group (7.45%) compared to dogs in the single-site fenestration group (17.89%).[53] In addition, only dogs from the single-site fenestration group developed more than one recurrence in this study.[53] The reported rate of recurrent IVD herniation for large-breed dogs is 11% to 12%.[28,29]

Although in some studies dachshunds were more likely to develop recurrent TL IVD herniation compared with other breeds,[45,163] this was not found to be the case in others.[52,53] Disc mineralization at the time of first surgery has been associated with recurrent IVD herniation in dogs.[52,53] Late recurrent IVD herniation occurs at a mean time of 8 to 14 months after the first surgery and typically within 36 months of the first event.[45,52,53,125,163,165] Recurrences occur at a new disc space in 88% to 100% of cases,[45,53,163,165] and more than 70% of recurrences occur in a region that could have been readily fenestrated at the first surgery.[163] Most recurrences occur at a site immediately adjacent to or one disc space away from the first lesion or from a fenestrated disc space, suggesting that disc herniation and fenestration may have a biomechanical effect on adjacent disc spaces.[45,52,53,163] This finding is supported by the fact that the AF has been shown to be an important stabilizing structure and that fenestration significantly contributes to vertebral instability.[142] The incidence of recurrence at L4 to L5 and L5 to L6 in dogs prophylactically fenestrated between T11 to T12 and L3 to L4 is reportedly 45.5% to 57.1%[45,53]; this is considered high because the reported rates of spontaneous disc extrusion at these disc space are between 3.7% and 7%.[5,6,35,45]

Reported complications associated with fenestration include increased anesthetic and surgical times,[112] displacement of disc material into the vertebral canal and/or spinal cord trauma causing worsening of neurologic grade,[166,167] hemorrhage,[45,53] pneumothorax,[45,166] soft-tissue and nerve-root trauma leading to postoperative pain, scoliosis and abdominal wall weakness,[53,65,166] diskospondylitis,[125,168] and difficulty identifying one or more disc spaces for fenestration.[45,53] Most reported complications are minor and have no long-term negative effects.[45,53,65,166]

Laminectomy Membrane Formation

Laminectomy membrane formation is believed to result in an 8% failure rate after vertebral surgery in humans.[169,170] Three of 187 (1.6%) dogs were surgically confirmed as having complications that responded to removal of a laminectomy membrane in one report.[35] Although this condition is suspected in clinical patients displaying signs of spinal cord compression following a laminectomy procedure, an actual rate of occurrence has not been reported in veterinary patients.[129,139] A variety of materials have been implanted in an effort to reduce the occurrence of laminectomy membrane formation but several remain of questionable value. Although free fat grafts have been most popular, these have been reported to lead to significant spinal cord compression, especially in the first few weeks after implantation.[152,171] No advantage has been reported to support the use of a pedicled fat graft rather than a free fat graft.[152] Free fat grafts and cellulose membrane are somewhat effective at reducing laminectomy membrane formation but experimentally the free fat grafts are associated with a high rate of significant neurologic complications that seem to resolve within 3 to 10 days after implantation.[171] Neither the free fat graft nor the cellulose membrane is recommended to cover a modified dorsal laminectomy.[171]

Prognosis for Surgically Managed TL IVD Herniation

Reported recovery rates for nonambulatory chondrodystrophic or small-breed dogs that retain DPP before decompressive surgery vary between 86% and 96%.[45,47,49,111,112,165,172,173] The overall recovery rate for nonchondrodystrophic

large-breed dogs with Hansen type I IVD extrusions is slightly lower at 78% to 85%,[28,29] whereas the overall recovery rate for nonchondrodystrophic large-breed dogs with Hansen type II IVD protrusions is between 22% and 52%.[29]

The presence of DPP has been reported by many as the most important prognostic factor for return to function.[28,37,49,70,111,112] A recent study showed that dogs with preoperative DPP had a 1.7-times-better chance of becoming ambulatory than those without.[49] Although duration of clinical signs and severity of neurologic dysfunction were not associated with outcome in some studies,[85,112,174] peracute (<an hour) loss of motor function in dogs with no DPP has been associated with a poorer prognosis compared with dogs with a slow, progressive loss of ambulatory function.[71] This finding is likely related to the significant spinal cord injury caused by a sudden, high-velocity IVD extrusion compared with a slow, gradual IVD extrusion.[71] Other studies state that speed of onset and duration of clinical signs should not be used to advise owners about prognosis.[85,138]

The overall reported recovery rates for dogs undergoing TL decompressive surgery with questionable or absent DPP range between 0% and 76%.[35,37,45,49,59,62,70,111–113,119,126,138,145,151,165,175,176] In contrast, only 25% of large-breed dogs with Hansen type I TL IVD extrusion having lost DPP are reported to recover after undergoing decompressive surgery.[28] Although recovery has been reported in dogs that lost DPP more than 72 hours preoperatively,[59,71,175] functional recovery is rare in patients that are treated conservatively or that undergo decompressive surgery more than 48 hours after losing DPP.[37,70] Dogs undergoing surgery within 12 hours of losing DPP have a higher recovery rate.[37,70,71,111] One study[111] reported a 55.6% rate of recovery for dogs that underwent surgery within 12 hours of losing DPP, whereas only 25% of dogs treated 12 to 36 hours after losing DPP recovered. Similarly, Duval and colleagues[70] reported a 53% recovery rate if surgery occurred less than 12 hours after losing DPP and 38% and 43% recovery rates between 12 and 24 hours and 24 and 48 hours, respectively. The prognosis for recovering function is poor if DPP does not return within 2 to 4 weeks.[71,138,176]

Time to ambulation after decompressive surgery is important to owners wishing to pursue surgical treatment. The mean time required to recover ambulatory status in dogs that lose purposeful movement but retain DPP reportedly varies between 6.7 and 12.9 days.[47,172,173] However, a more recent study noted that many patients return to ambulatory function only 2 to 4 weeks postoperatively.[49] Olby and colleagues[138] reported a mean time to ambulation of 7.5 weeks for 87 dogs with severe spinal cord injury, with 62% of dogs walking within 4 weeks of surgery. In contrast, large-breed dogs that were ambulatory before surgery took on average 5.6 weeks to recover and those that were nonambulatory but retained DPP before surgery took 7 weeks to recover.[28] Residual deficits are reported in 20% to 25% of chondrodystrophic dogs presenting with severe neurologic deficits.[112,141] The fecal and urinary incontinence rates for dogs presenting without DPP and undergoing surgery were 41% and 32%, respectively.[138] A 40% rate of residual neurologic and gait deficits was reported in larger-breed dogs and should be discussed with owners.[28]

Administration of dexamethasone or methylprednisolone sodium succinate did not reveal an improved outcome in dogs with surgically treated TL IVD but was associated with a higher rate of gastrointestinal and urinary tract complications as well as longer hospital stay and increased cost to the owners.[177,178] In contrast, postoperative physical therapy seems to have a positive effect on return to ambulatory status.[49]

Lower motor neuron lesions have historically been associated with a poorer prognosis compared with UMN lesions. Although LMN lesions may be associated with a slower return to function compared with UMN lesions,[179] lesion localization does

not seem to affect the rate of recovery.[138,179] A more recent study looking at outcome and prognostic factors in 308 cases of TL IVD herniation supported this finding by showing that the affected IVD space did not have an effect on the ability to ambulate or the time to ambulation.[49] This study showed that patients presenting with LMN lesions were 2 times more likely to regain strong ambulatory status sooner than patients presenting with UMN lesions.[49]

Functional recovery after repeat surgery for recurrent TL IVD extrusion is generally identical to that of first-time extrusion.[45,49,53,179]

SUMMARY

Despite the large body of knowledge gained in the last 60 years, canine IVD disease remains a common and challenging condition. MRI has improved our ability to diagnose IVD herniation more accurately and a variety of medical and surgical options allow clinicians to customize the treatment plan specifically to each patient. Although it is difficult to predict, the prognosis for many patients affected by IVD herniation is positive. The significance of recurrent IVD herniation and the role of fenestration are still questionable.

ACKNOWLEDGMENTS

REFERENCES

1. King AS, Smith RN. A comparison of the anatomy of the intervertebral disc in dog and man: with reference to herniation of the nucleus pulposus. Br Vet J 1955;3:135–49.
2. Evans HE. Miller's anatomy of the dog. 3rd edition. Philadelphia: WB Saunders; 1993.
3. Hansen HJ. A pathologic-anatomical study on disc degeneration in dog, with special reference to the so-called enchondrosis intervertebralis. Acta Orthop Scand Suppl 1952;11:1–117.
4. Dallman MJ, Moon ML, Giovannitti-Jensen A. Comparison of the width of the intervertebral disc space and radiographic changes before and after interverte-bral fenestration in dogs. Am J Vet Res 1991;52:140–5.
5. Hansen HJ. A pathologic-anatomical interpretation of disc degeneration in dogs. Acta Orthop Scand 1951;20:280–93.
6. Gage ED. Incidence of clinical disc disease in the dog. J Am Anim Hosp Assoc 1975;11:135–8.
7. Wilkens BE, Selcer R, Adams WH, et al. T9-T10 intervertebral disc herniation in three dogs. Vet Comp Orthop Traumatol 1996;9:177–8.
8. Braund KG, Ghosh P, Taylor TK, et al. Morphological studies of the canine inter-vertebral disc. The assignment of the beagle to the achondroplastic classifica-tion. Res Vet Sci 1975;19:167–72.
9. Ghosh P, Taylor TK, Braund KG. The variation of the glycosaminoglycans of the canine intervertebral disc with ageing. I. chondrodystrophoid breed. Geron-tology 1977;23:87–98.
10. Forsythe WB, Ghoshal NG. Innervation of the canine thoracolumbar vertebral column. Anat Rec 1984;208:57–63.

11. Maroudas A, Stockwell RA, Nachemson A, et al. Factors involved in the nutrition of the human lumbar intervertebral disc. Cellularity and diffusion of glucose in vitro. J Anat 1975;120:113–30.
12. Nachemson A, Lewin T, Maroudas A, et al. In vitro diffusion of dye through the end-plates and the annulus fibrosus of human lumbar intervertebral disks. Acta Orthop Scand 1970;41:589–607.
13. Modic MT, Masaryk TJ, Ross JS, et al. Imaging of degenerative disk disease. Radiology 1988;168:177–86.
14. Hansen HJ. Comparative views of the pathology of disk degeneration in animals. Lab Invest 1959;8:1242–65.
15. Gosh P, Taylor TK, Braund KG, et al. A comparative chemical and histological study of the chondrodystrophoid and nonchondrodystrophoid canine intervertebral disc. Vet Pathol 1976;13:414–27.
16. Ghosh P, Taylor TK, Braund KG, et al. The collagenous and non-collagenous protein of the canine intervertebral disc and their variation with age, spinal level and breed. Gerontology 1976;22:124–34.
17. Ghosh P, Taylor TK, Braund KG. Variation of the glycosaminoglycans of the intervertebral disc with ageing. II. Non-chondrodystrophoid breed. Gerontology 1977;23:99–109.
18. Jensen VF. Asymptomatic radiographic disappearance of calcified intervertebral disc material in the dachshund. Vet Radiol Ultrasound 2001;42:141–8.
19. Jensen VF, Arnbjerg J. Development of intervertebral disk calcification in the dachshund: a prospective longitudinal radiographic study. J Am Anim Hosp Assoc 2001;37:274–82.
20. Stigen O. Calcification of intervertebral discs in the dachshund. A radiographic study of 327 young dogs. Acta Vet Scand 1991;32:197–203.
21. Jensen VF, Beck S, Christensen KA, et al. Quantification of the association between intervertebral disk calcification and disk herniation in dachshunds. J Am Vet Med Assoc 2008;233:1090–5.
22. Funkquist B. Thoraco-lumbar disk protrusion with severe cord compression in the dog I. Clinical and patho-anatomic observations with special reference to the rate of development of the symptoms of motor loss. Acta Vet Scand 1962;3:256–74.
23. Besalti O, Ozak A, Pekcan Z, et al. The role of extruded disk material in thoracolumbar intervertebral disk disease: a retrospective study in 40 dogs. Can Vet J 2005;46:814–20.
24. Besalti O, Pekcan Z, Sirin YS, et al. Magnetic resonance imaging findings in dogs with thoracolumbar intervertebral disk disease: 69 cases (1997–2005). J Am Vet Med Assoc 2006;228:902–8.
25. Vaughan LC. Studies on intervertebral disc protrusion in the dog. 3. Pathological features. Br Vet J 1958;114:350–5.
26. Hoerlein BF. Intervertebral disc protrusions in the dog. Incidence and pathological lesions. Am J Vet Res 1953;14:260–9.
27. Royal AB, Chigerwe M, Coates JR, et al. Cytologic and histopathologic evaluation of extruded canine degenerate disks. Vet Surg 2009;38:798–802.
28. Cudia SP, Duval JM. Thoracolumbar intervertebral disk disease in large, nonchondrodystrophic dogs: a retrospective study. J Am Anim Hosp Assoc 1997;33:456–60.
29. Macias C, McKee WM, May C, et al. Thoracolumbar disc disease in large dogs: a study of 99 cases. J Small Anim Pract 2002;43:439–46.

30. Levine JM, Levine GJ, Kerwin SC, et al. Association between various physical factors and acute thoracolumbar intervertebral disk extrusion or protrusion in dachshunds. J Am Vet Med Assoc 2006;229:370–5.

31. Bray JP, Burbidge HM. The canine intervertebral disk: part one: structure and function. J Am Anim Hosp Assoc 1998;34:55–63.

32. Ball MU, McGuire JA, Swaim SF, et al. Patterns of occurrence of disk disease among registered dachshunds. J Am Vet Med Assoc 1982;180:519–22.

33. Priester WA. Canine intervertebral disc disease - occurrence by age, breed, and sex among 8,117 cases. Theriogenology 1976;6:293–303.

34. Goggin JE, Li AS, Franti CE. Canine intervertebral disk disease: characterization by age, sex, breed, and anatomic site of involvement. Am J Vet Res 1970;31:1687–92.

35. Brown NO, Helphrey ML, Prata RG. Thoracolumbar disk disease in the dog: a retrospective analysis of 187 cases. J Am Anim Hosp Assoc 1977;13:665–72.

36. Olby NJ, Harris T, Burr J, et al. Recovery of pelvic limb function in dogs following acute intervertebral disc herniations. J Neurotrauma 2004;21:49–59.

37. Knecht CD. Results of surgical treatment for thoracolumbar disc protrusion. J Small Anim Pract 1972;13:449–53.

38. Levine JM, Fosgate AV, Rushing CR, et al. Magnetic resonance imaging in dogs with neurological impairment due to acute thoracic and lumbar intervertebral disc herniation. J Vet Intern Med 2009;23:1220–6.

39. Russell SW, Griffiths RC. Recurrence of cervical disc syndrome in surgically and conservatively treated dogs. J Am Vet Med Assoc 1968;153:1412–7.

40. Denny HR. The surgical management of cervical disc protrusions in the dog: a review of 40 cases. J Small Anim Pract 1978;19:251–7.

41. Fry JR, Johnson AL, Hungerford L, et al. Surgical treatment of cervical disc herniations in ambulatory dogs. Ventral decompression vs fenestration, 111 cases (1980–1988). Prog Vet Neurol 1991;2:165–73.

42. Cherrone KL, Dewey CW, Coates JR, et al. A retrospective comparison of cervical intervertebral disk disease in nonchondrodystrophic large dogs vs small dogs. J Am Anim Hosp Assoc 2004;40:316–20.

43. Levine JM, Levine GJ, Johnson SI, et al. Evaluation of success of medical management for presumptive cervical intervertebral disk herniation in dogs. Vet Surg 2007;36:492–9.

44. Hillman RB, Kengeri SS, Waters DJ. Reevaluation of predictive factors for complete recovery in dogs with nonambulatory tetraparesis secondary to cervical disk herniation. J Am Anim Hosp Assoc 2009;45:155–63.

45. Brisson BA, Moffatt SL, Swayne SL, et al. Recurrence of thoracolumbar intervertebral disk extrusion in chondrodystrophic dogs after surgical decompression with or without prophylactic fenestration: 265 cases (1995–1999). J Am Vet Med Assoc 2004;224:1808–14.

46. Bos AS, Brisson BA, Holmberg DL, et al. Use of the ventrodorsal myelographic view to predict lateralization of extruded disk material in small-breed dogs with thoracolumbar intervertebral disk extrusion: 104 cases (2004–2005). J Am Vet Med Assoc 2007;230:1860–5.

47. Ferreira AJ, Correia JH, Jaggy A. Thoracolumbar disc disease in 71 paraplegic dogs: influence of rate of onset and duration of clinical signs on treatment results. J Small Anim Pract 2002;43:158–63.

48. Cimino Brown D, Conzemius MG, Shofer FS. Body weight as a predisposing factor for humeral condylar fractures, cranial cruciate rupture and intervertebral disc disease in cocker spaniels. Vet Comp Orthop Traumatol 1996;9:75–8.

49. Ruddle TL, Allen DA, Schertel ER, et al. Outcome and prognostic factors in non-ambulatory Hansen type I intervertebral disc extrusions: 308 cases. Vet Comp Orthop Traumatol 2006;19:29–34.
50. Burk RL. Problems in the radiographic interpretation of intervertebral disc disease in the dog. Probl Vet Med 1989;1:381–401.
51. Bos AS. Clinical usefulness of MRI and myelography in the diagnosis of intervertebral disc extrusion in dogs [DVSc thesis]. University of Guelph. Guelph, Canada; 2008. p. 113–49.
52. Mayhew PD, McLear RC, Ziemer LS, et al. Risk factors for recurrence of clinical signs associated with thoracolumbar intervertebral disk herniation in dogs: 229 cases (1994–2000). J Am Vet Med Assoc 2004;225:1231–6.
53. Brisson BA, Holmberg DL, Parent J, et al. Comparison of the effect of single-site and multiple-site disc fenestration on the rate of recurrence of thoracolumbar intervertebral disc extrusion in dogs: a prospective, randomized, controlled study. J Am Vet Med Assoc, submitted for publication.
54. Lamb CR, Nichols A, Targett M, et al. Accuracy of survey radiographic diagnosis of intervertebral disc protrusion in dogs. Vet Radiol Ultrasound 2002;3:222–8.
55. Tanaka H, Nakayama M, Takase K. Usefulness of myelography with multiple views in diagnosis of circumferential location of disc material in dogs with thoracolumbar intervertebral disc herniation. J Vet Med Sci 2004;66:827–33.
56. McKee WM. A comparison of hemilaminectomy (with concomitant disk fenestration) and dorsal laminectomy for the treatment of thoracolumbar disk protrusion in dogs. Vet Rec 1992;130:296–300.
57. Kirberger RM, Roos CJ, Lubbe AM. The radiological diagnosis of thoracolumbar disc disease in the dachshund. Vet Radiol Ultrasound 1992;33:255–61.
58. Olby NJ, Houlton JE. Correlation of plain radiographic and lumbar myelographic findings with surgical findings in thoracolumbar disc disease. J Small Anim Pract 1994;35:345–50.
59. Yovich JC, Read R, Eger C. Modified lateral spinal decompression in 61 dogs with thoracolumbar disc protrusion. J Small Anim Pract 1994;35:351–6.
60. Schulz KS, Walker M, Moon M, et al. Correlation of clinical, radiographic, and surgical localization of intervertebral disc extrusion in small-breed dogs: a prospective study of 50 cases. Vet Surg 1998;27:105–11.
61. Hecht S, Thomas WB, Marioni-Henry K, et al. Myelography vs. computed tomography in the evaluation of acute thoracolumbar intervertebral disk extrusion in chondrodystrophic dogs. Vet Radiol Ultrasound 2009;50:353–9.
62. Levine GJ, Levine JM, Walker MA, et al. Evaluation of the association between spondylosis deformans and clinical signs of intervertebral disk disease in dogs: 172 cases (1999–2000). J Am Vet Med Assoc 2006;228:96–100.
63. Olby NJ, Muñana KR, Sharp NJ, et al. A comparison of computed tomography and myelography in the diagnosis of acute intervertebral disc protrusions in dogs. Proc ACVIM 1999;17:705.
64. McCartney WT. Lumbar myelography in 79 dogs, using different puncture sites. Vet Rec 1997;141:417–9.
65. Black AP. Lateral spinal decompression in the dog: a review of 39 cases. J Small Anim Pract 1988;29:581–8.
66. Lubbe AM, Kirberger RM, Verstraete FJM. Pediculectomy for thoracolumbar spinal decompression in the dachshund. J Am Anim Hosp Assoc 1994;30:233–8.
67. De Risio L, Sharp NJ, Olby NJ, et al. Predictors of outcome after dorsal decompressive laminectomy for degenerative lumbosacral stenosis in dogs: 69 cases (1987–1997). J Am Vet Med Assoc 2001;219:624–8.

68. Israel SK, Levine JM, Kerwin SC, et al. The relative sensitivity of computed tomography and myelography for identification of thoracolumbar intervertebral disk herniations in dogs. Vet Radiol Ultrasound 2009;50:247–52.
69. Gibbons SE, Macias C, De Stefani A, et al. The value of oblique versus ventro-dorsal myelographic views for lesion lateralization in canine thoracolumbar disc disease. J Small Anim Pract 2006;47:658–62.
70. Duval J, Dewey C, Roberts R, et al. Spinal cord swelling as a myelographic indicator of prognosis: a retrospective study in dogs with intervertebral disc disease and loss of deep pain perception. Vet Surg 1996;25:6–12.
71. Scott HW, McKee WM. Laminectomy for 34 dogs with thoracolumbar intervertebral disc disease and loss of deep pain perception. J Small Anim Pract 1999;40:417–22.
72. Allan GS, Wood AK. Iohexol myelography in the dog. Vet Radiol 1988;29:78–82.
73. Barone G, Ziemer LS, Shofer FS, et al. Risk factors associated with development of seizures after use of iohexol for myelography in dogs: 182 cases (1998). J Am Vet Med Assoc 2002;220:1499–502.
74. Lewis DD, Hosgood G. Complications associated with the use of iohexol for myelography of the cervical vertebral column in dogs: 66 cases (1988–1990). J Am Vet Med Assoc 1992;200:1381–4.
75. Wheeler SJ, Davies JV. Iohexol myelography in the dog and cat: a series of one hundred cases, and a comparison with metrizamide and iopamidol. J Small Anim Pract 1985;26:247–56.
76. da Costa RC, Dobson H, Lusk A, et al. Risk factors for post-myelographic seizures in dogs–503 cases. J Vet Intern Med 2009;23:707–8.
77. Thomson CE, Kornegay JN, Stevens JB. Analysis of cerebrospinal fluid from the cerebellomedullary and lumbar cisterns of dogs with focal neurologic disease: 145 cases (1985–1987). J Am Vet Med Assoc 1990;196:1841–4.
78. Windsor RC, Vernau KM, Sturges BK, et al. Lumbar cerebrospinal fluid in dogs with type I intervertebral disc herniation. J Vet Intern Med 2008;22:954–60.
79. Olby NJ, Muñana KR, Sharp NJ, et al. The computed tomographic appearance of acute thoracolumbar intervertebral disc herniations in dogs. Vet Radiol Ultrasound 2000;41:396–402.
80. King JB, Jones JC, Rossmeisl JH Jr, et al. Effect of multi-planar CT image reformatting on surgeon diagnostic performance for localizing thoracolumbar disc extrusions in dogs. J Vet Sci 2009;10:225–32.
81. Shimizu J, Yamada K, Mochida K, et al. Comparison of the diagnosis of intervertebral disc herniation in dogs by CT before and after contrast enhancement of the subarachnoid space. Vet Rec 2009;165:200–2.
82. Sether LA, Yu S, Haughton VM, et al. Intervertebral disk: normal age-related changes in MR signal intensity. Radiology 1990;177:385–8.
83. Levitski RE, Lipsitz D, Chauvet AE. Magnetic resonance imaging of the cervical spine in 27 dogs. Vet Radiol Ultrasound 1999;40:332–41.
84. Naude SH, Lambrechts NE, Wagner WM, et al. Association of preoperative magnetic resonance imaging findings with surgical features in dachshunds with thoracolumbar intervertebral disk extrusion. J Am Vet Med Assoc 2008;232:702–8.
85. Ito D, Matsunaga S, Jeffery ND, et al. Prognostic value of magnetic resonance imaging in dogs with paraplegia caused by thoracolumbar intervertebral disk extrusion: 77 cases (2000–2003). J Am Vet Med Assoc 2005;227:1454–60.
86. Sukhiani HR, Parent JM, Atilola MA, et al. Intervertebral disk disease in dogs with signs of back pain alone: 25 cases (1986–1993). J Am Vet Med Assoc 1996;209:1275–9.

87. Penning V, Platt SR, Dennis R, et al. Association of spinal cord compression seen on magnetic resonance imaging with clinical outcome in 67 dogs with thoracolumbar intervertebral disc extrusion. J Small Anim Pract 2006;47:644–50.

88. Ryan TM, Platt SR, Llabres-Diaz FJ, et al. Detection of spinal cord compression in dogs with cervical intervertebral disc disease by magnetic resonance imaging. Vet Rec 2008;163:11–5.

89. Hashimoto K, Akahori O, Kitano K, et al. Magnetic resonance imaging of lumbar disc herniation: comparison with myelography. Spine 1990;15:1166–9.

90. Tidwell AS, Specht A, Blaeser L, et al. Magnetic resonance imaging features of extradural hematomas associated with intervertebral disc herniation in a dog. Vet Radiol Ultrasound 2002;43:319–24.

91. Tartarelli CL, Baroni M, Borghi M. Thoracolumbar disc extrusion associated with extensive epidural haemorrhage: a retrospective study of 23 dogs. J Small Anim Pract 2005;46:485–90.

92. Seim HB 3rd, Prata RG. Ventral decompression for the treatment of cervical disk disease in the dog: a review of 54 cases. J Am Anim Hosp Assoc 1982;18: 233–40.

93. Morgan PW, Parent J, Holmberg DL. Cervical pain secondary to intervertebral disc disease in dogs; radiographic findings and surgical implications. Prog Vet Neurol 1993;4:76–80.

94. Gill PJ, Lippincott CL, Anderson SM. Dorsal laminectomy in the treatment of cervical intervertebral disk disease in small dogs: a retrospective study of 30 cases. J Am Anim Hosp Assoc 1996;32:77–80.

95. Forterre F, Konar M, Tomek A, et al. Accuracy of the withdrawal reflex for localization of the site of cervical disk herniation in dogs: 35 cases (2004–2007). J Am Vet Med Assoc 2008;232:559–63.

96. Waters DJ. Nonambulatory tetraparesis secondary to cervical disk disease in the dog. J Am Anim Hosp Assoc 1989;25:647–53.

97. Felts JF, Prata RG. Cervical disk disease in the dog: intraforaminal and lateral extrusions. J Am Anim Hosp Assoc 1983;19:755–60.

98. Somerville ME, Anderson SM, Gill PJ, et al. Accuracy of localization of cervical intervertebral disk extrusion or protrusion using survey radiography in dogs. J Am Anim Hosp Assoc 2001;37:563–72.

99. Chambers JN, Selcer BA, Sullivan SA, et al. Diagnosis of lateralized lumbosacral disc herniation with magnetic resonance imaging. J Am Anim Hosp Assoc 1997;33:296–9.

100. Coates JR. Intervertebral disk disease. Vet Clin North Am Small Anim Pract 2000;30:77–110.

101. Janssens LA. The treatment of canine cervical disc disease by acupuncture: a review of thirty-two cases. J Small Anim Pract 1985;26:203–12.

102. Tanaka H, Nakayama M, Takase K. Usefulness of hemilaminectomy for cervical intervertebral disk disease in small dogs. J Vet Med Sci 2005;67:679–83.

103. McCartney W. Comparison of recovery times and complication rates between a modified slanted slot and the standard ventral slot for the treatment of cervical disc disease in 20 dogs. J Small Anim Pract 2007;48:498–501.

104. Lipsitz D, Bailey CS. Lateral approach for cervical spinal cord decompression. Prog Vet Neurol 1992;3:39–44.

105. Rossmeisl JH, Lanz OI, Inzana KD, et al. A modified lateral approach to the canine cervical spine: procedural description and clinical application in 16 dogs with lateralized compressive myelopathy or radiculopathy. Vet Surg 2005;34:436–44.

106. Sharp NJ, Wheeler SJ. Small animal spinal disorders: diagnosis and surgery. 2nd edition. Philadelphia: Elsevier Mosby; 2005.
107. Lemarié RJ, Kerwim SC, Partington BP, et al. Vertebral subluxation following ventral cervical decompression in the dog. J Am Anim Hosp Assoc 2000;36:348–58.
108. Prata RG, Stroll SG. Ventral decompression and fusion for the treatment of cervical disc disease in the dog. J Am Anim Hosp Assoc 1973;9:462–72.
109. Bush MA, Owen MR. Modification of the ventral approach to the caudal cervical spine by resection of the manubrium in a dog. Vet Comp Orthop Traumatol 2009;22:514–6.
110. Clark DM. An analysis of intraoperative and early postoperative mortality associated with cervical spinal decompressive surgery in the dog. J Am Anim Hosp Assoc 1986;22:739–44.
111. Gambardella PC. Dorsal decompressive laminectomy for treatment of thoracolumbar disc disease in dogs: a retrospective study of 98 cases. Vet Surg 1980;9:24–6.
112. Scott HW. Hemilaminectomy for the treatment of thoracolumbar disc disease in the dog: a follow-up study of 40 cases. J Small Anim Pract 1997;38:488–94.
113. Knecht CD. The effect of delayed hemilaminectomy in the treatment of intervertebral disc protrusion in dogs. J Am Anim Hosp Assoc 1970;13:71–7.
114. Gaitero L, Añor S. Cranial thoracic disc protrusions in three German Shepherd dogs. Vet J 2009;182:349–51.
115. Smith JD, Newell SM, Budsberg SC, et al. Incidence of contralateral versus ipsilateral neurological signs associated with lateralised Hansen type I disc extrusion. J Small Anim Pract 1997;38:495–7.
116. Wilcox KR. Conservative treatment of thoracolumbar intervertebral disc disease in the dog. J Am Vet Med Assoc 1965;147:1458–60.
117. Levine JM, Levine GJ, Johnson SI, et al. Evaluation of the success of medical management for presumptive thoracolumbar intervertebral disk herniation in dogs. Vet Surg 2007;36:482–91.
118. Mann FA, Wagner-Mann CC, Dunphy ED, et al. Recurrence rate of presumed thoracolumbar intervertebral disc disease in ambulatory dogs with spinal hyperpathia treated with anti-inflammatory drugs: 78 cases (1997–2000). J Vet Emerg Crit Care 2007;17:53–60.
119. Davies JV, Sharp NJ. A comparison of conservative treatment and fenestration for thoracolumbar intervertebral disc disease in the dog. J Small Anim Pract 1983;24:721–9.
120. Hayashi AM, Matera JM, Fonseca Pinto AC. Evaluation of electroacupuncture treatment for thoracolumbar intervertebral disk disease in dogs. J Am Vet Med Assoc 2007;231:913–8.
121. Olsson SE. Observations concerning disc fenestration in dogs. Acta Orthop Scand 1951;20:349–56.
122. Olsson SE. Surgical treatment with special reference to the value of disc fenestration. Acta Orthop Scand Suppl 1951;8:51–70.
123. Flo GL, Brinker WO. Lateral fenestration of thoracolumbar discs. J Am Anim Hosp Assoc 1975;11:619–26.
124. Hoerlein BF. The status of the various intervertebral disc surgeries for the dog in 1978. J Am Anim Hosp Assoc 1978;14:563–70.
125. Funkquist B. Investigations of the therapeutic and prophylactic effects of disc evacuation in cases of thoraco-lumbar herniated discs in dogs. Acta Vet Scand 1978;19:441–57.

126. Butterworth SJ, Denny HR. Follow-up study of 100 cases with thoracolumbar disc protrusions treated by lateral fenestration. J Small Anim Pract 1991;32: 443–7.
127. Kinzel S, Wolff M, Buecker A, et al. Partial percutaneous discectomy for treatment of thoracolumbar disc protrusion: retrospective study of 331 dogs. J Small Anim Pract 2005;46:479–84.
128. Knapp DW, Pope ER, Hewett JE, et al. A retrospective study of thoracolumbar fenestration in dogs using a ventral approach: 160 cases (1976 to 1986). J Am Anim Hosp Assoc 1990;26:543–9.
129. Funkquist B, Schantz B. Influence of extensive laminectomy on the shape of the spinal canal. Acta Orthop Scand Suppl 1962;56:7–50.
130. Funkquist B. Thoracolumbar disk protrusion with severe cord compression in the dog; III. Treatment by decompressive laminectomy. Acta Vet Scand 1962; 3:344–66.
131. Funkquist B. Decompressive laminectomy in thoraco-lumbar disc protrusion with paraplegia in the dog. J Small Anim Pract 1970;11:445–51.
132. Gage ED. Modifications in dorsolateral hemilaminectomy and disc fenestration in the dog. J Am Anim Hosp Assoc 1975;11:407–11.
133. Braund KG, Taylor TK, Ghosh P, et al. Lateral spinal decompression in the dog. J Small Anim Pract 1976;17:583–92.
134. Prata RG. Neurosurgical treatment of thoracolumbar disks: the rationale and value of laminectomy with concomitant disk removal. J Am Anim Hosp Assoc 1981;17:17–26.
135. Bitetto WV, Thacher C. A modified lateral decompression technique for treatment of canine intervertebral disk disease. J Am Anim Hosp Assoc 1986;23: 409–13.
136. Bitetto WV, Kapatkin AS. Intraoperative problems associated with intervertebral disc disease. Probl Vet Med 1989;1:434–44.
137. Doppman JL, Girtow M. Angiographic study of the effect of laminectomy in the presence of acute anterior epidural masses. J Neurosurg 1976;45:195–202.
138. Olby NJ, Levine J, Harris T, et al. Long-term functional outcome of dogs with severe injuries of the thoracolumbar spinal cord: 87 cases (1996–2001). J Am Vet Med Assoc 2003;222:762–9.
139. Trotter EJ, Brashmer TH, deLahunta A. Modified deep dorsal laminectomy in the dog. Cornell Vet 1975;65:402–27.
140. Jeffery ND. Treatment of acute and chronic thoracolumbar disc disease by 'mini hemilaminectomy'. J Small Anim Pract 1988;29:611–6.
141. McCartney W. Partial pediculectomy for the treatment of thoracolumbar disc disease. Vet Comp Orthop Traumatol 1997;10:117–21.
142. Hill TP, Lubbe AM, Guthrie AJ. Lumbar spine stability following hemilaminectomy, pediculectomy, and fenestration. Vet Comp Orthop Traumatol 2000;13: 165–71.
143. Moissonnier P, Meheust P, Carozzo C. Thoracolumbar lateral corpectomy for treatment of chronic disk herniation: technique description and use in 15 dogs. Vet Surg 2004;33:620–8.
144. Gage ED, Hoerlein BF. Hemilaminectomy and dorsal laminectomy for relieving compressions of the spinal cord in the dog. J Am Vet Med Assoc 1968;152: 351–9.
145. Muir P, Johnson KA, Manley PA, et al. Comparison of hemilaminectomy and dorsal laminectomy for thoracolumbar intervertebral disc extrusion in dachshunds. J Small Anim Pract 1995;36:360–7.

146. Smith GK, Walter MC. Spinal decompressive procedures and dorsal compartment injuries: comparative biomechanical study in canine cadavers. Am J Vet Res 1988;49:266–73.
147. Swaim SF, Vandevelde M. Clinical and histologic evaluation of bilateral hemilaminectomy and deep dorsal laminectomy for extensive spinal cord decompression in the dog. J Am Vet Med Assoc 1977;170:407–13.
148. Forterre F, Gorgas D, Dickomeit M, et al. Incidence of spinal compressive lesions in chondrodystrophic dogs with abnormal recovery after hemilaminectomy for treatment of thoracolumbar disc disease: a prospective magnetic resonance imaging study. Vet Surg 2010;39:165–72.
149. Arthurs G. Spinal instability resulting from bilateral mini-hemilaminectomy and pediculectomy. Vet Comp Orthop Traumatol 2009;22:422–6.
150. Parker AJ. Durotomy and saline perfusion in spinal cord trauma. J Am Anim Hosp Assoc 1975;11:412–3.
151. Loughin CA, Dewey CW, Ringwood PB, et al. Effect of durotomy on functional outcome of dogs with type I thoracolumbar disc extrusion and absent deep pain perception. Vet Comp Orthop Traumatol 2005;18:141–6.
152. Trevor PB, Martin RA, Saunders GK, et al. Healing characteristics of free and pedicle fat grafts after dorsal laminectomy and durotomy in dogs. Vet Surg 1991;30:282–90.
153. Lu D, Lamb CR, Targett MP. Results of myelography in seven dogs with myelomalacia. Vet Radiol Ultrasound 2002;43:326–30.
154. Griffiths IR. Some aspects of the pathology and pathogenesis of the myelopathy caused by disc protrusions in the dog. J Neurol Neurosurg Psychiatry 1972;35:403–13.
155. Griffiths IR. The extensive myelopathy of intervertebral disc protrusions in dogs ('the ascending syndrome'). J Small Anim Pract 1972;13:425–38.
156. Griffiths IR. Some aspects of the pathogenesis and diagnosis of lumbar disc protrusion in the dog. J Small Anim Pract 1972;13:439–47.
157. Holmberg DL, Palmer NC, Van Pelt D, et al. A comparison of manual and power-assisted thoracolumbar disc fenestration in dogs. Vet Surg 1990;19:323–7.
158. Shores A, Cechner PE, Cantwell HD, et al. Structural changes in thoracolumbar disks following lateral fenestration. A study of radiographic, histologic and histochemical changes in the chondrodystrophic dog. Vet Surg 1985;14:117–23.
159. Morelius M, Bergadano D, Schawalder P, et al. Influence of surgical approach on the efficacy of the intervertebral disk fenestration: a cadaveric study. J Small Anim Pract 2007;48:87–92.
160. Dickey DT, Bartels KE, Henry GA, et al. Use of the holmium yttrium aluminum garnet laser for percutaneous thoracolumbar intervertebral disc ablation in dogs. J Am Vet Med Assoc 1996;208:1263–7.
161. Miyabayashi T, Lord PF, Bubielzig RR, et al. Chemonucleolysis with collagenase. A radiographic and pathologic study in dogs. Vet Surg 1992;21:189–94.
162. Forterre F, Konar M, Spreng D, et al. Influence of intervertebral disc fenestration at the herniation site in association with hemilaminectomy on recurrence in chondrodystrophic dogs with thoracolumbar disc disease: a prospective MRI study. Vet Surg 2008;37:399–405.
163. Dhupa S, Glickman N, Waters DJ. Reoperative neurosurgery in dogs with thoracolumbar disc disease. Vet Surg 1999;28:421–8.
164. Levine SH, Caywood DD. Recurrence of neurological deficits in dogs treated for thoracolumbar disk disease. J Am Anim Hosp Assoc 1984;20:889–94.

165. Necas A. Clinical aspects of surgical treatment of thoracolumbar disc disease in dogs. A retrospective study of 300 cases. Acta Vet Brno 1999;68:121–30.
166. Bartels KE, Creed JE, Yturraspe DJ. Complications associated with the dorso-lateral muscle-separating approach for thoracolumbar disk fenestration in the dog. J Am Vet Med Assoc 1983;183:1081–3.
167. Tomlinson J. Tetraparesis following cervical disc fenestration in two dogs. J Am Vet Med Assoc 1985;14:240–6.
168. Hoerlein BF. The treatment of intervertebral disc protrusion in the dog. Proceedings of the American Veterinary Medical Association 1952;89:206–12.
169. Burton CV, Kirkaldy-Willis WH, Yong-Hing K, et al. Causes of failure of surgery on the lumbar spine. Clin Orthop Relat Res 1981;157:191–9.
170. Burton CV. Causes of failure of surgery on the lumbar spine: ten-year follow-up. Mt Sinai J Med 1991;58:183–7.
171. da Costa RC, Pippi NL, Graça DL, et al. The effects of free fat graft or cellulose membrane implants on laminectomy membrane formation in dogs. Vet J 2006; 171:491–9.
172. Davis GJ, Brown DC. Prognostic indicators for time to ambulation after surgical decompression in non-ambulatory dogs with acute thoracolumbar disc extrusions: 112 cases. Vet Surg 2002;31:513–8.
173. Bush WW, Tiches DM, Kamprad C, et al. Functional outcome following hemilaminectomy without methylprednisolone sodium succinate for acute thoracolumbar disk disease in 51 non-ambulatory dogs. J Vet Emerg Crit Care 2007;17:72–6.
174. Kazakos G, Polixopoulou SZ, Patsikas MN, et al. Duration and severity of clinical signs as prognostic indicators in 30 dogs with thoracolumbar disk disease after surgical decompression. J Vet Med A Physiol Pathol Clin Med 2005;52:147–52.
175. Anderson SM, Lippincott CL, Gill PJ. Hemilaminectomy in dogs without deep pain perception. A retrospective study of 32 cases. Calif Vet 1991;45:24–8.
176. Laitinen OM, Puerto DA. Surgical decompression in dogs with thoracolumbar intervertebral disc disease and loss of deep pain perception: a retrospective study of 46 cases. Acta Vet Scand 2005;46:79–85.
177. Boag AK, Otto CM, Drobatz KJ. Complications of methylprednisolone sodium succinate in dachshunds with surgically treated intervertebral disc disease. J Vet Emerg Crit Care 2001;11:105–10.
178. Levine JM, Levine GJ, Boozer L, et al. Adverse effects and outcome associated with dexamethasone administration in dogs with acute thoracolumbar intervertebral disk herniation: 161 cases (2000–2006). J Am Vet Med Assoc 2008;232:411–7.
179. Dhupa S, Glickman N, Waters DJ. Functional outcome in dogs after surgical treatment of caudal lumbar intervertebral disk herniation. J Am Anim Hosp Assoc 1999;35:323–31.