

MEMBRO SUPERIOR

OSSOS E ARTICULAÇÕES

Profa. Elen H. Miyabara
elenm@usp.br

DIVISÃO DO ESQUELETO HUMANO

ESQUELETO AXIAL

80 ossos

- CRÂNIO
- COLUNA VERTEBRAL
- ESTERNO
- COSTELAS

ESQUELETO APENDICULAR

126 ossos

- CINTURA ESCAPULAR
- CINTURA PÉLVICA
- MEMBROS SUPERIORES
- MEMBROS INFERIORES

TOTAL 206 OSSOS

OSSOS DO MEMBRO SUPERIOR

• ESCÁPULA }
• CLAVÍCULA } Ossos do cingulo do membro superior

• OSSO DO BRAÇO - ÚMERO
• OSSOS DO ANTEBRAÇO - RÁDIO E ULNA

• MÃO {
CARPO
METACARPO
FALANGES

**CÍNGULO
ESCAPULAR**

**PARTE LIVRE
DO
MEMBRO
SUPERIOR**



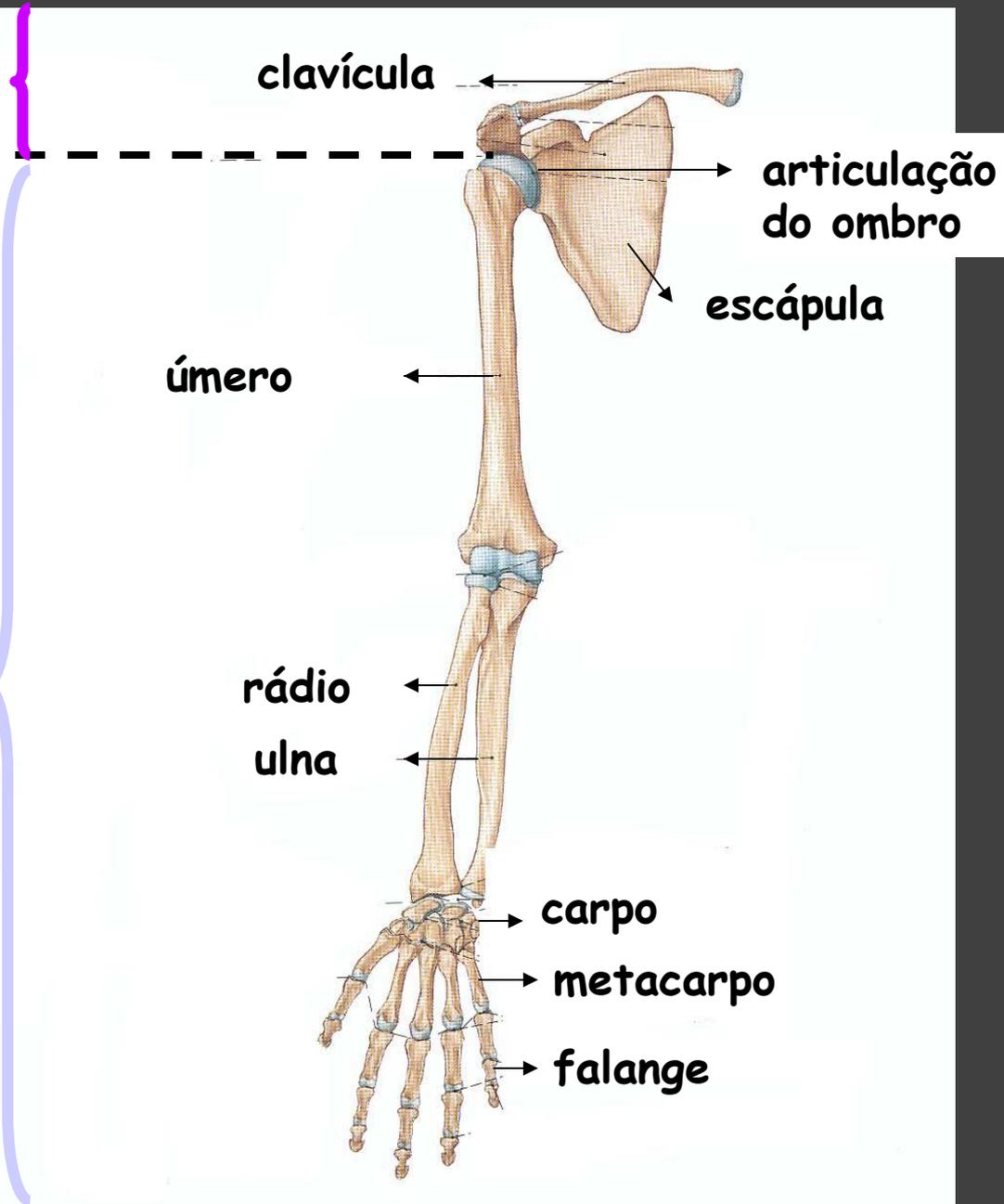

ESCÁPULA

vista anterior:

-face costal

ou

-fossa subescapular

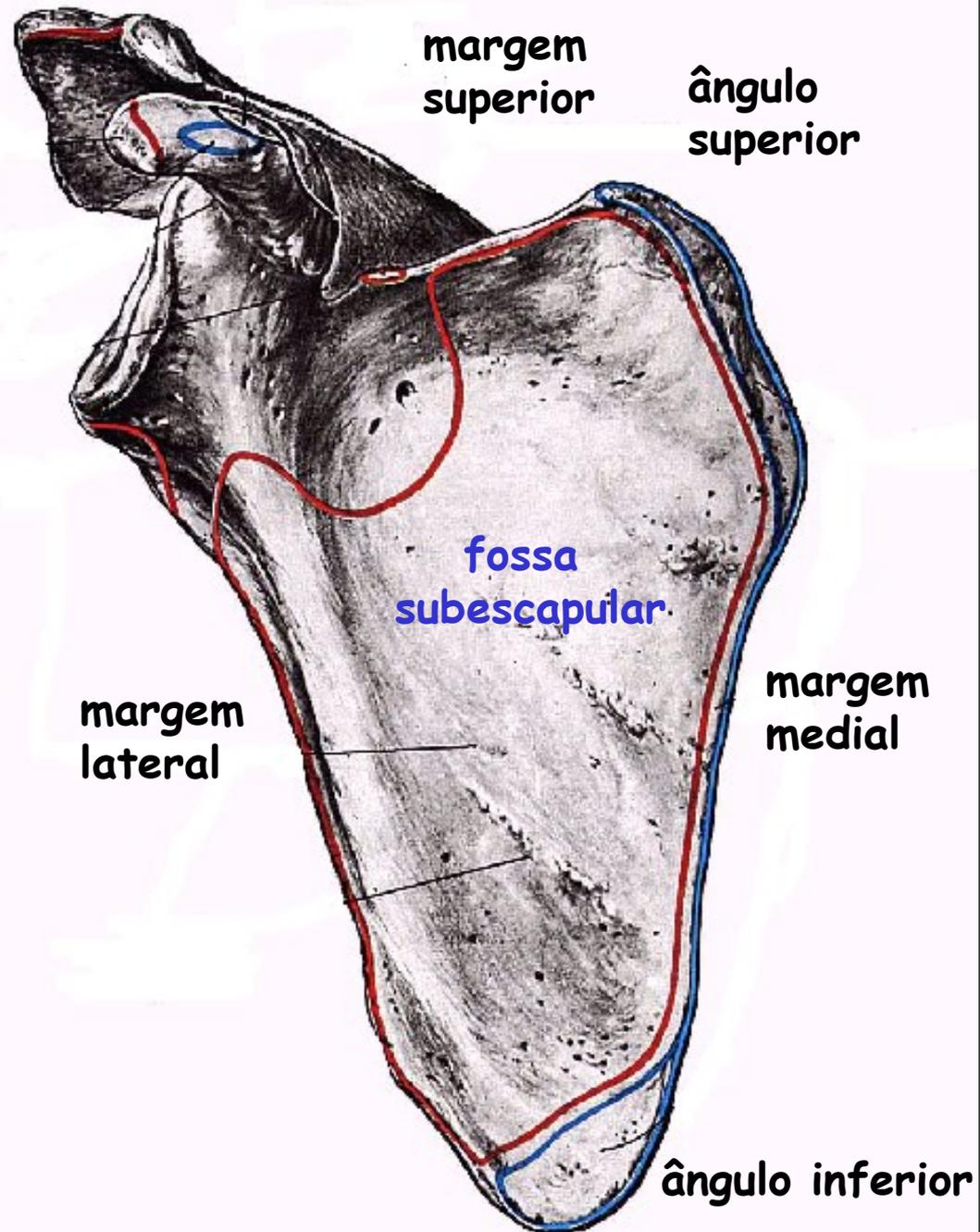

ESCÁPULA

Vista anterior
ou costal



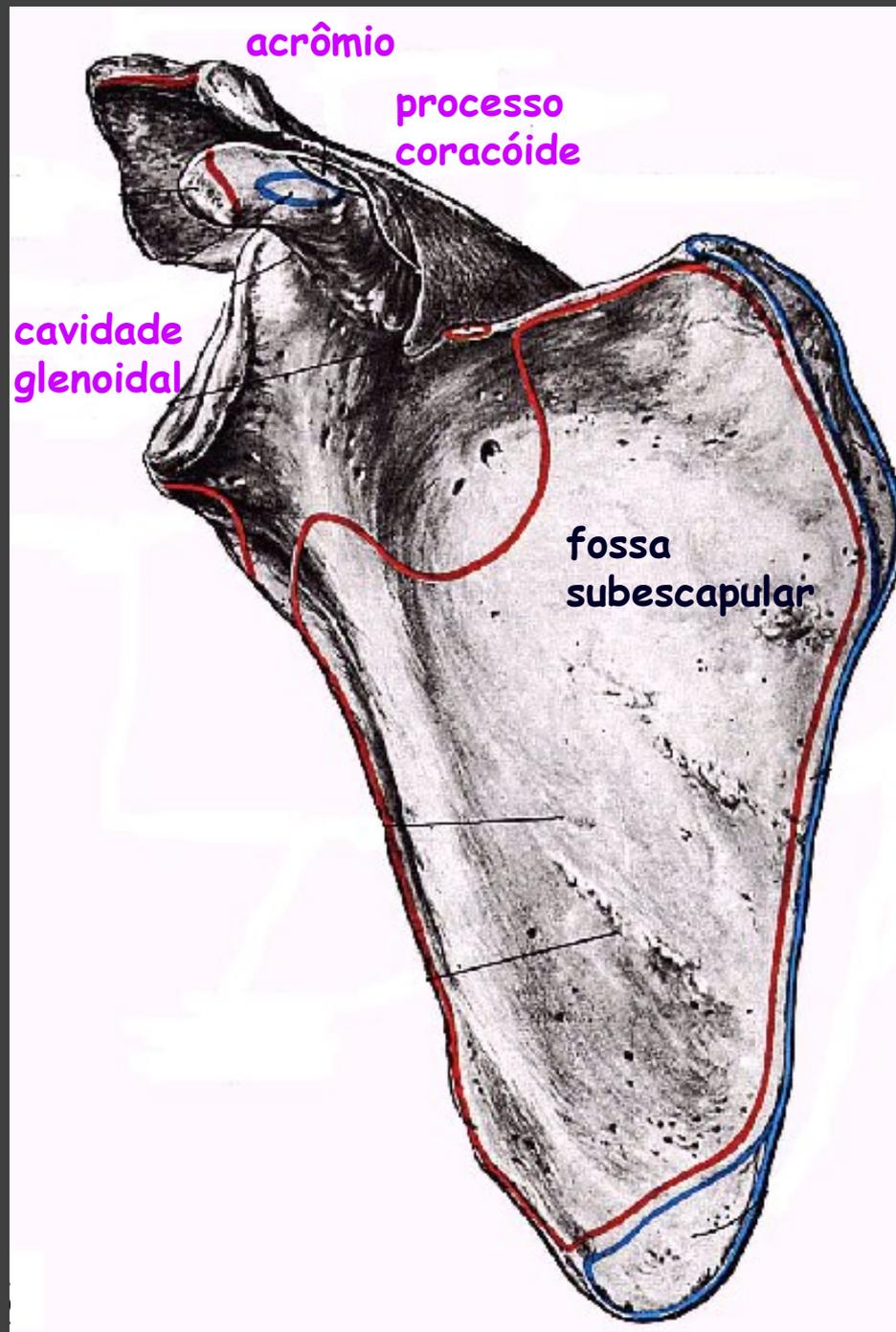

ESCÁPULA

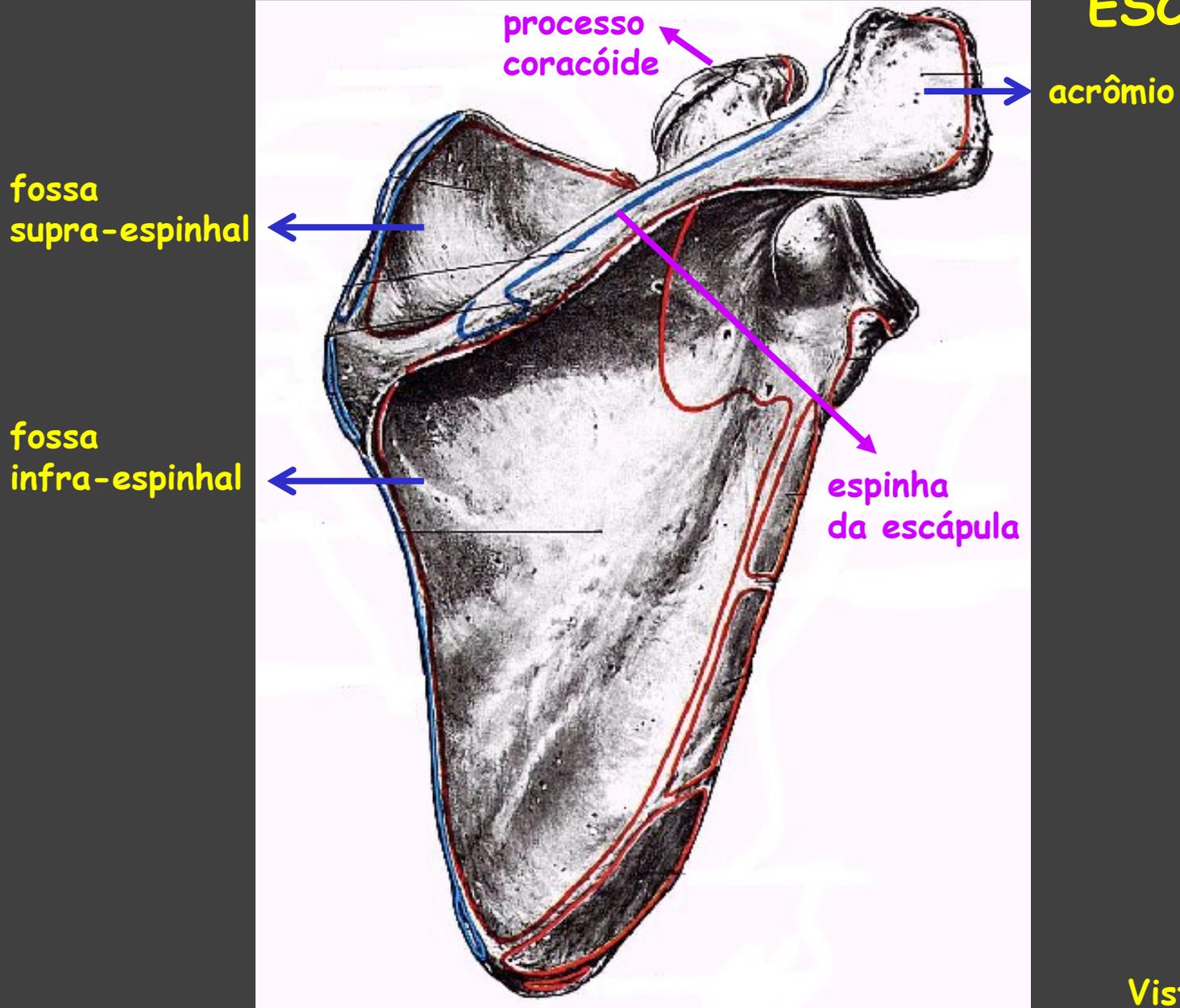

Vista posterior

**ESCÁPULA
VISTA LATERAL**

**processo
coracóide**

acrômio

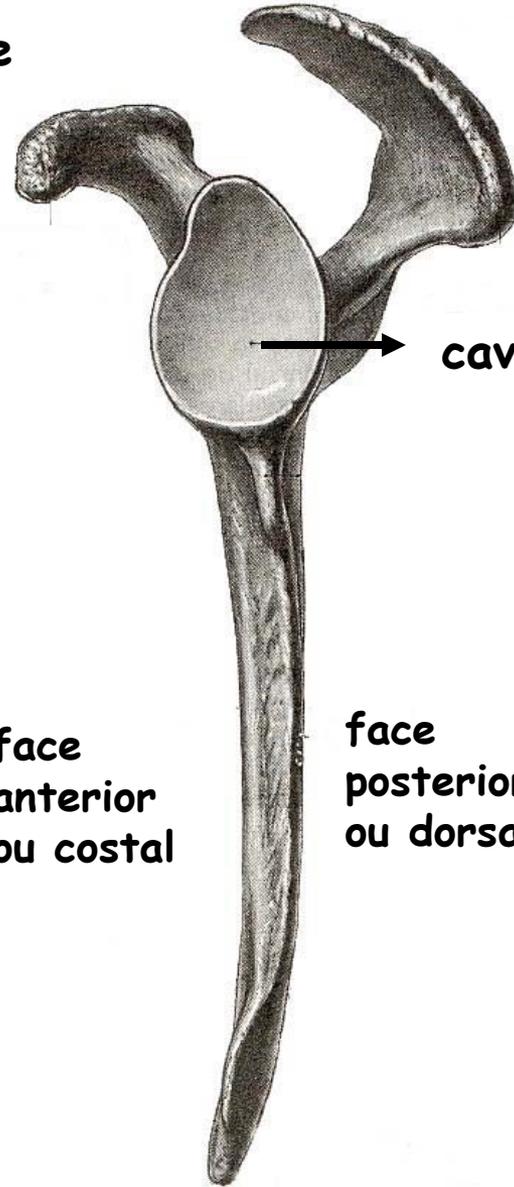

cavidade glenoidal

**face
anterior
ou costal**

**face
posterior
ou dorsal**

CLAVÍCULA



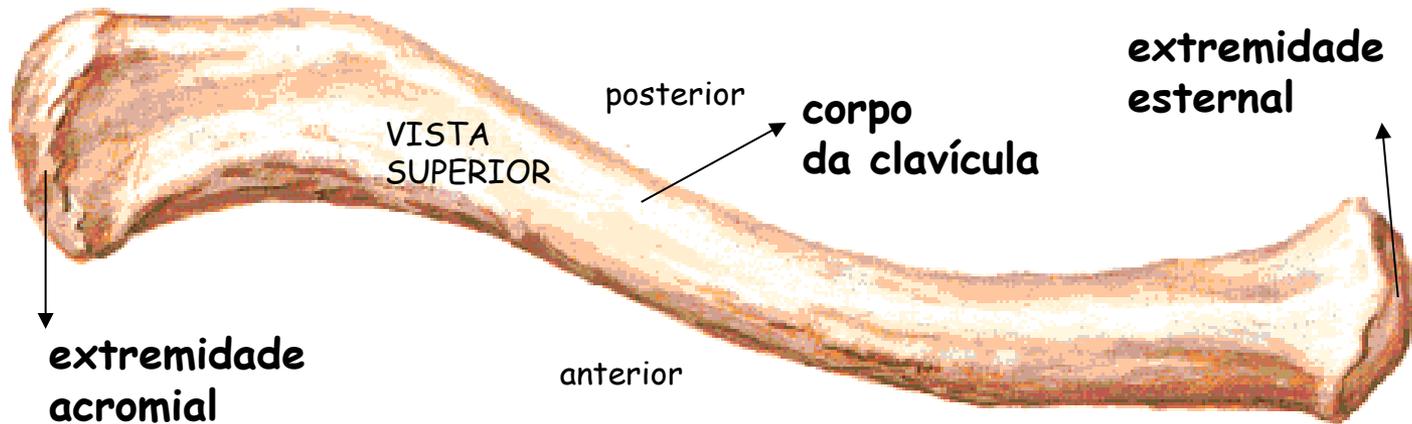

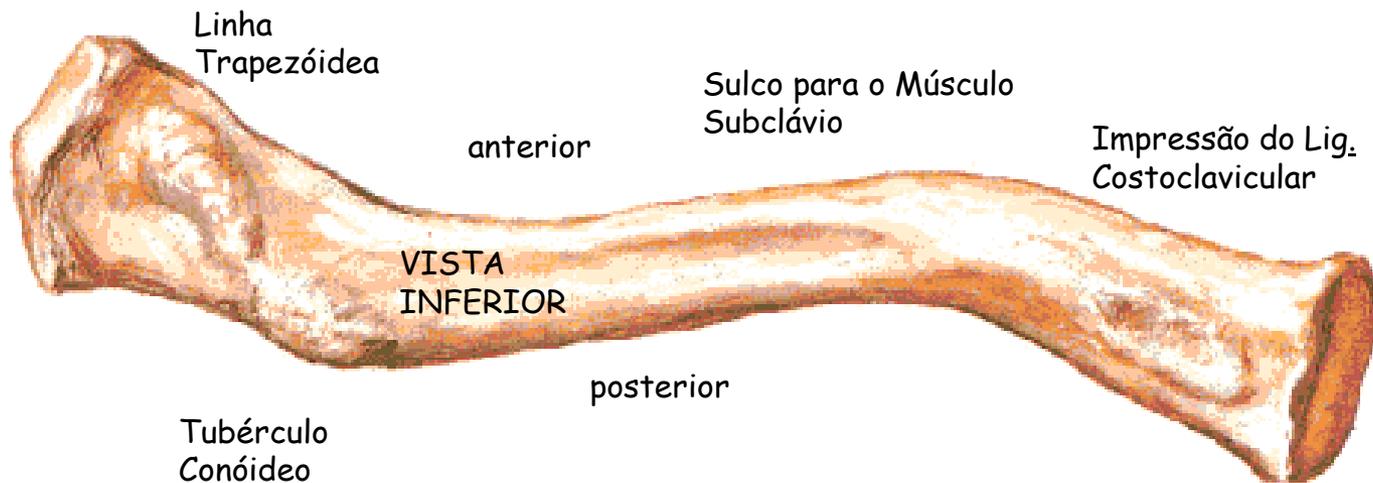

ESCÁPULA
(acrômio)

ESTERNO

OMBRO

1-articulação acromioclavicular

2-articulação esternoclavicular

3-articulação escápulo-umeral



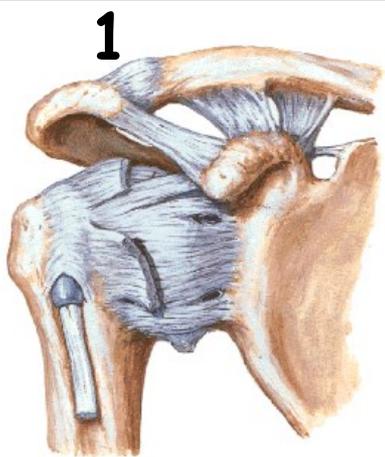

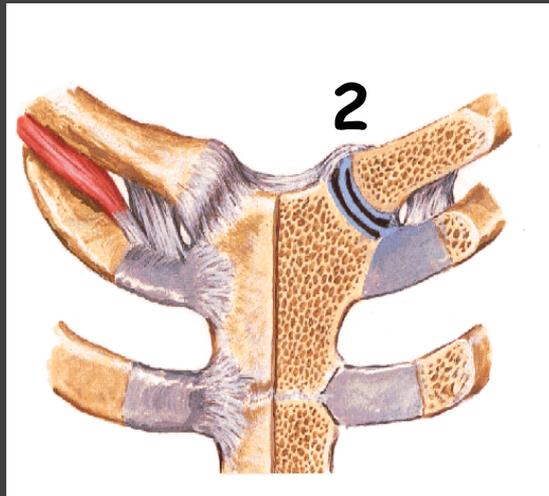

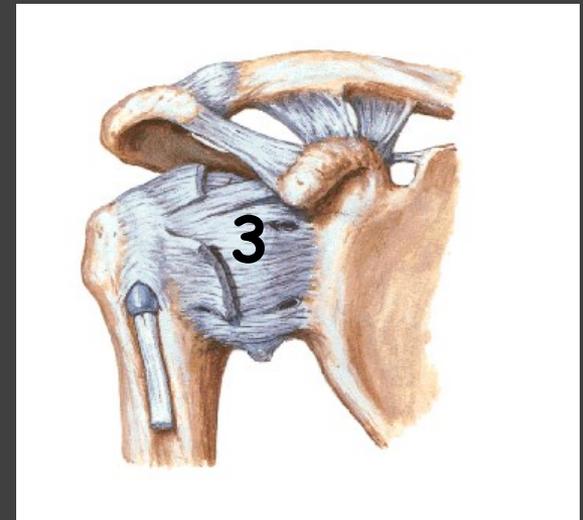

1-articulação acromioclavicular (sinovial plana)

ligamento
acromioclavicular

Lig. coracoclavicular:

ligamento trapezóide

ligamento conóide

ligamento
coracoacromial

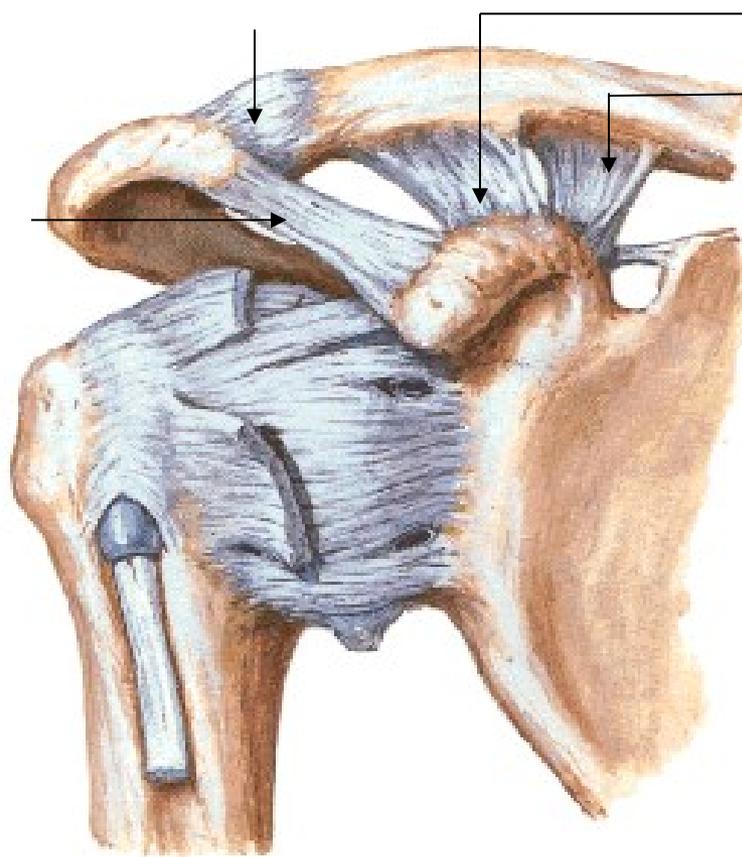

2-articulação esternoclavicular



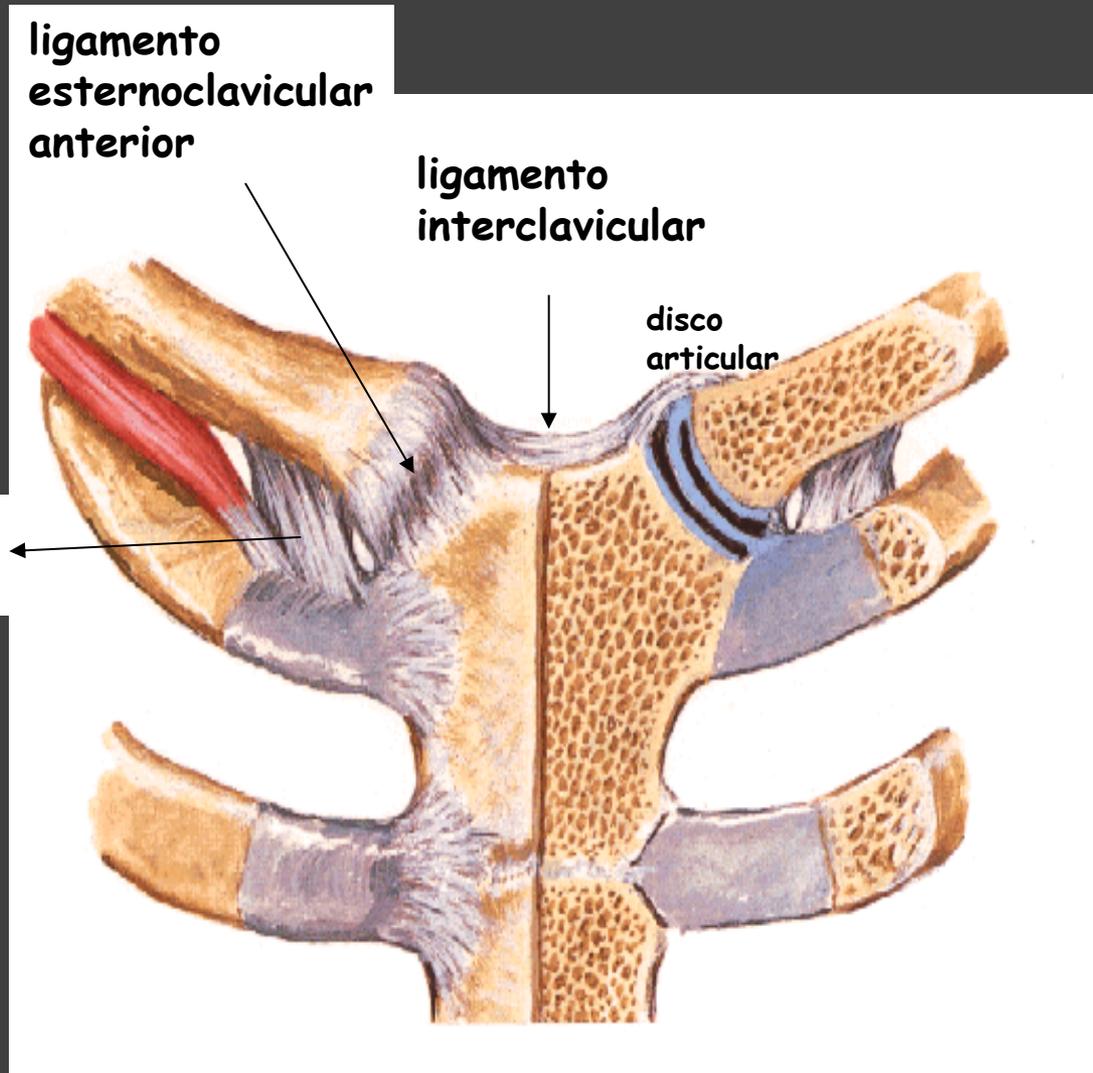

vista anterior

ESCÁPULA + ÚMERO



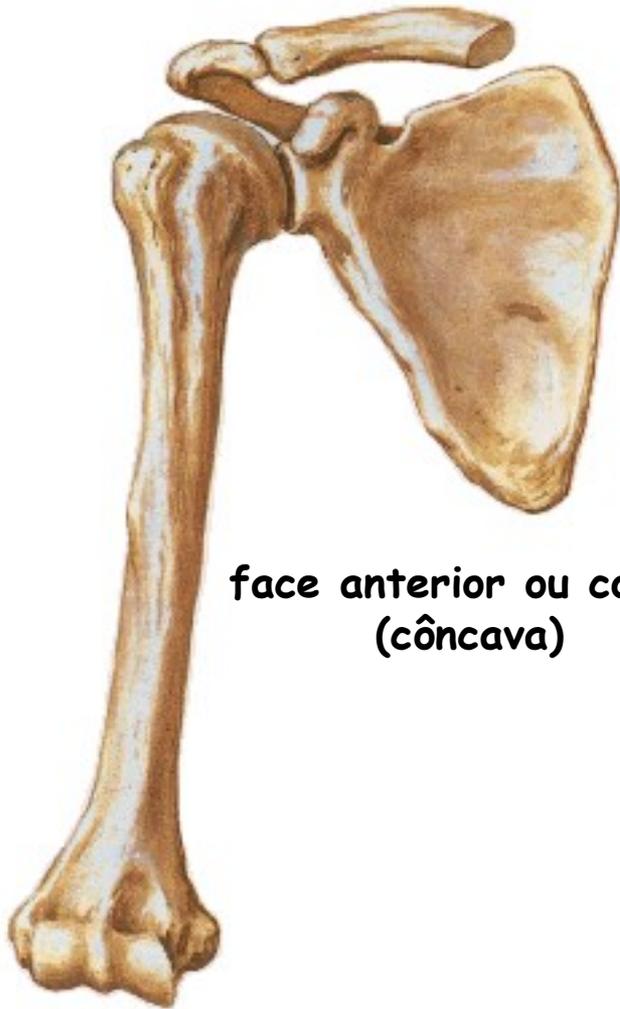

face anterior ou costal
(côncava)

vista anterior

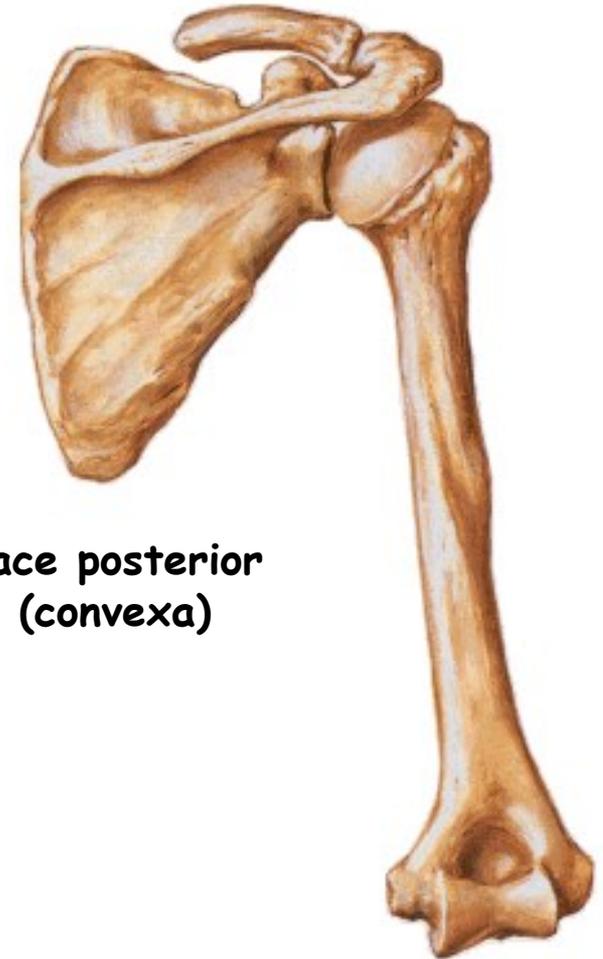

face posterior
(convexa)

vista posterior

ÚMERO

Medialmente
-cabeça
do úmero
-colo
anatômico



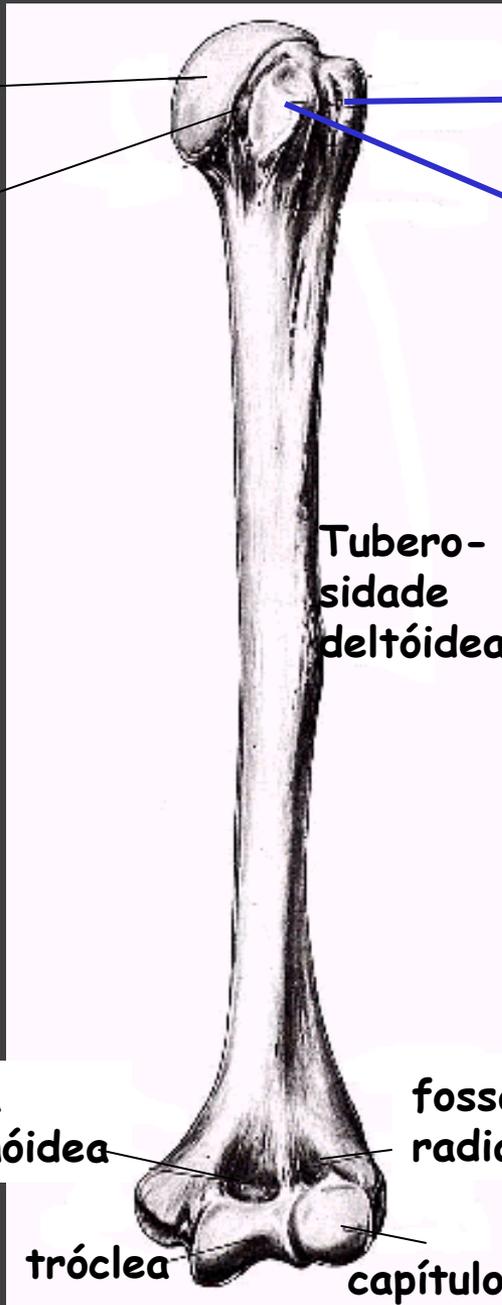

Lateralmente
-tubérculo
maior
-tubérculo
menor
-sulco inter-
tubercular



cabeça
do úmero

vista
anterior

vista
posterior

3-articulação escápulo-umeral (esferóide)

ligamento
córaco-umeral

tendão
do bíceps

úmero



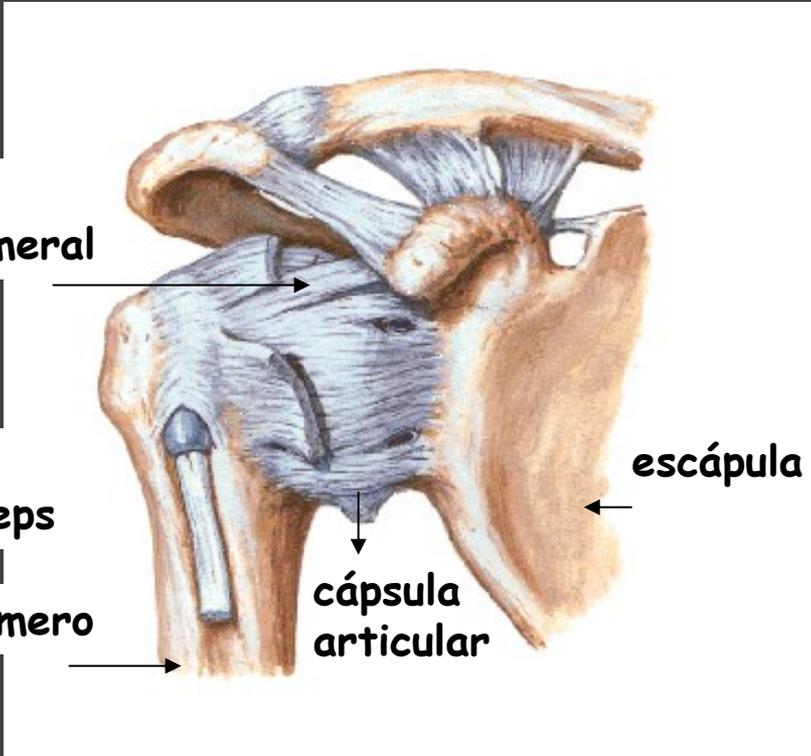

membrana
sinovial

cavidade
glenóide ou
glenoidal

lábio
glenoidal

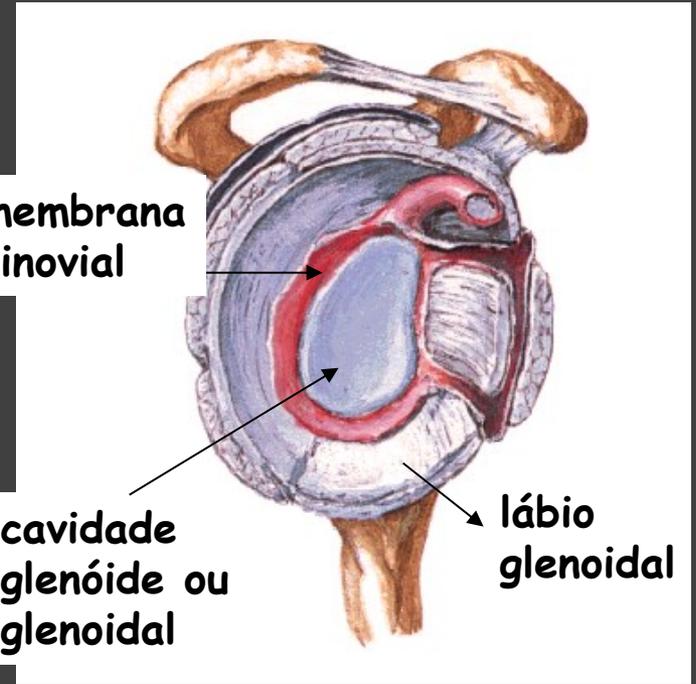

RÁDIO E ULNA

Vista anterior

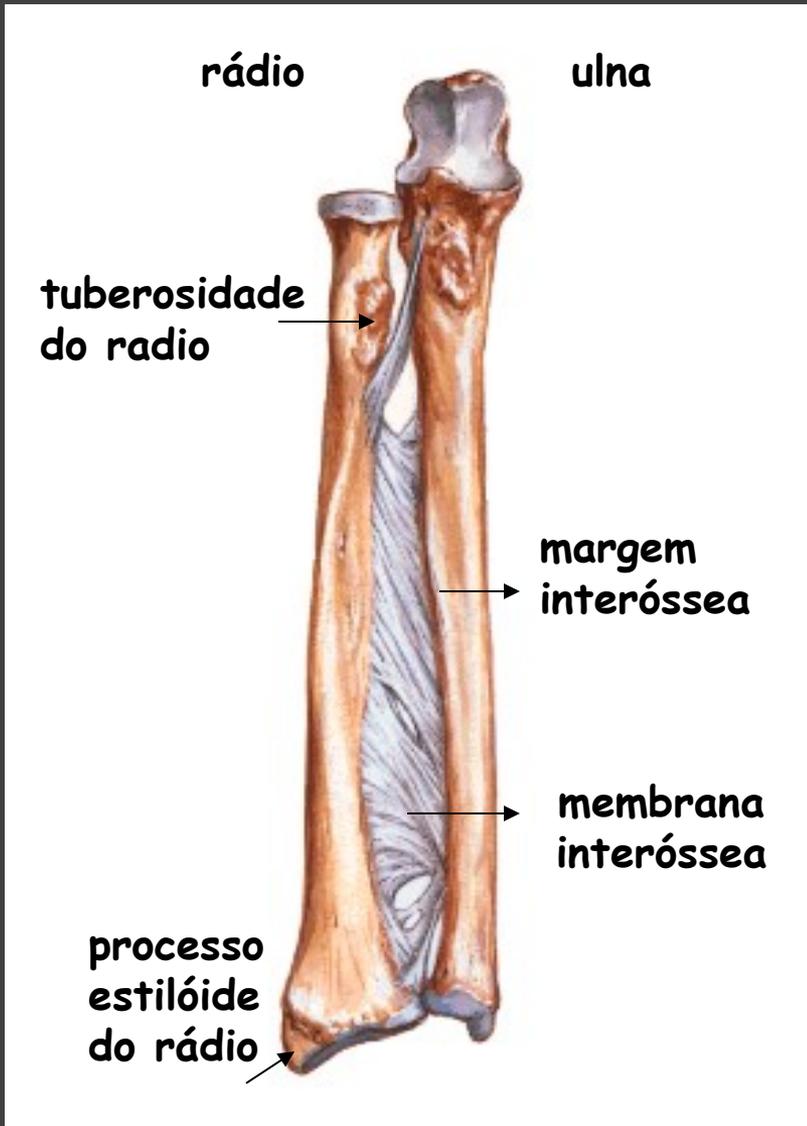

EM SUPINAÇÃO

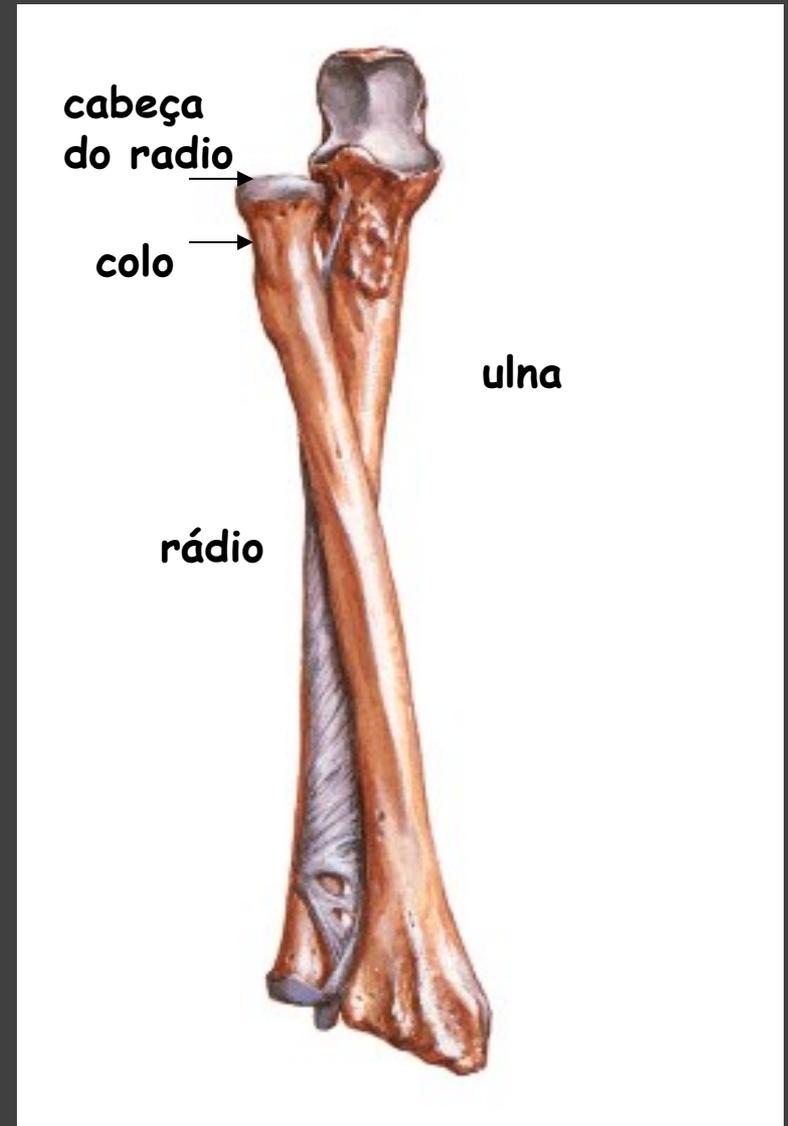

EM PRONAÇÃO

RÁDIO E ULNA

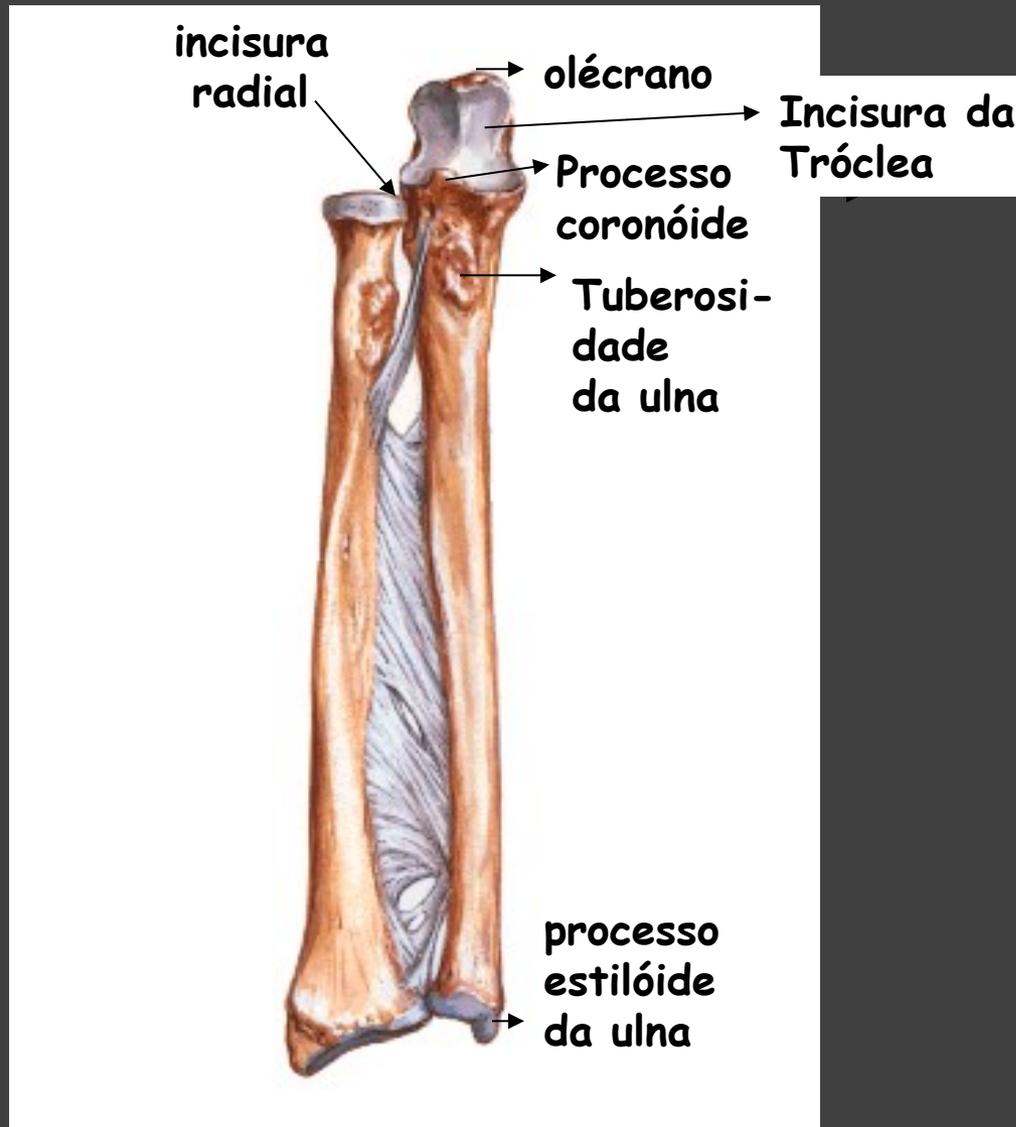

EM SUPINAÇÃO



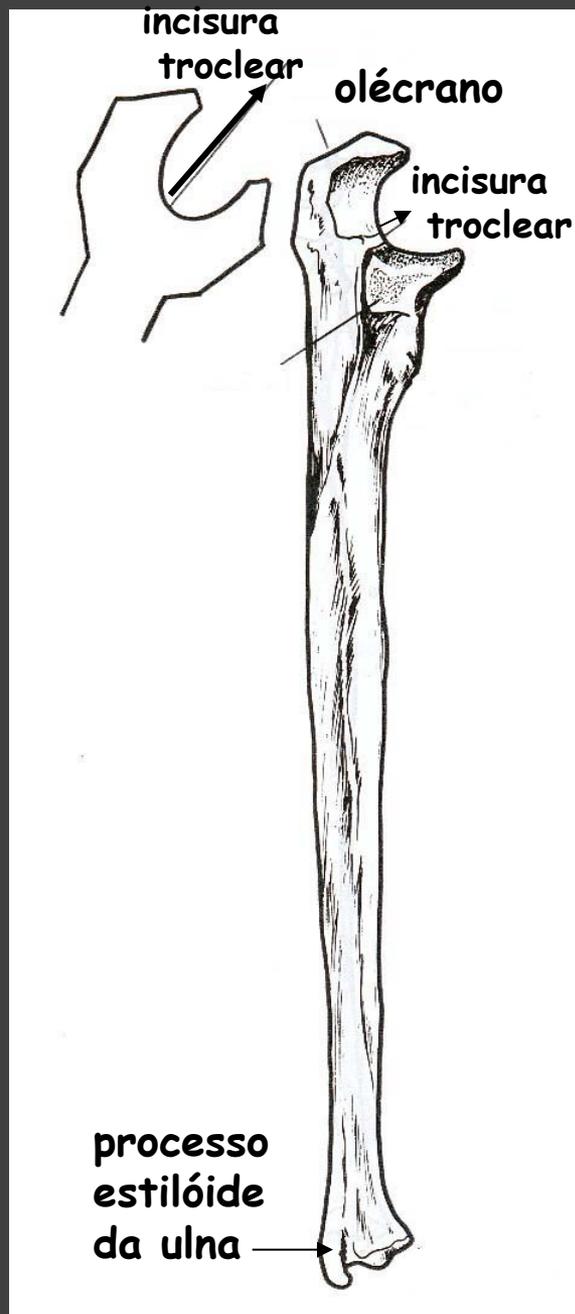

ULNA
VISTA LATERAL

RELAÇÃO ENTRE ÚMERO ULNA E RÁDIO



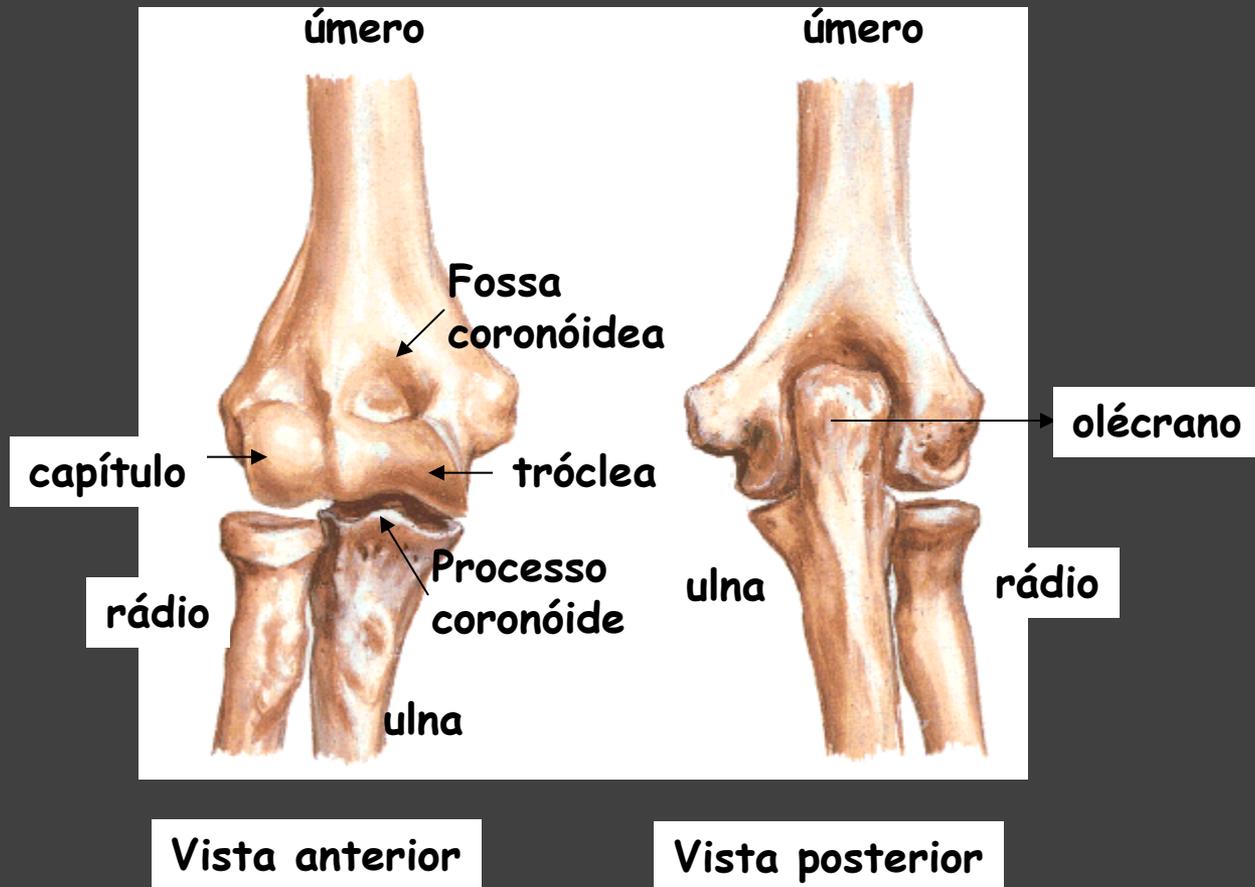

Articulações ou juntas

Articulação do cotovelo

1-articulação úmero-ulnar (dobradiça)

2-articulação úmero-radial (dobradiça)

3-articulação rádio-ulnar proximal (trocóide)



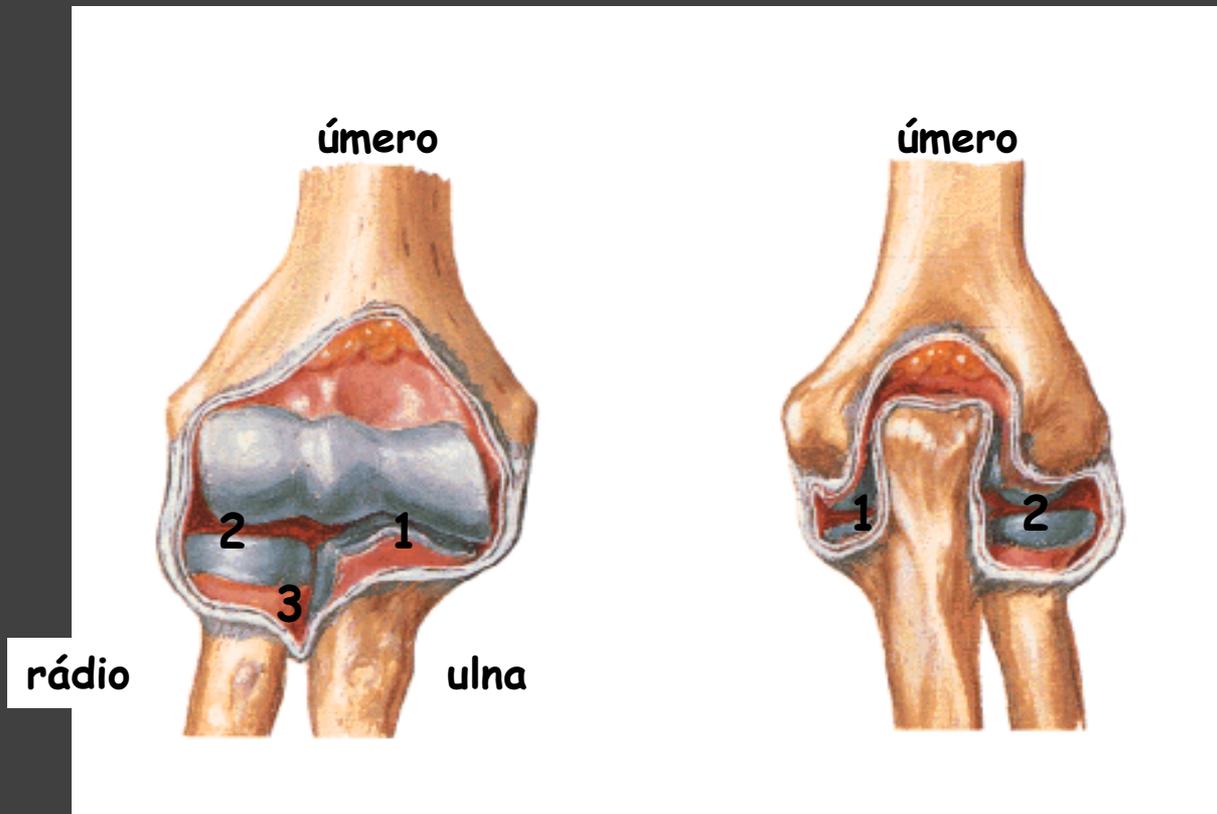

rádio

ulna

Vista anterior

Vista posterior

Articulação do cotovelo

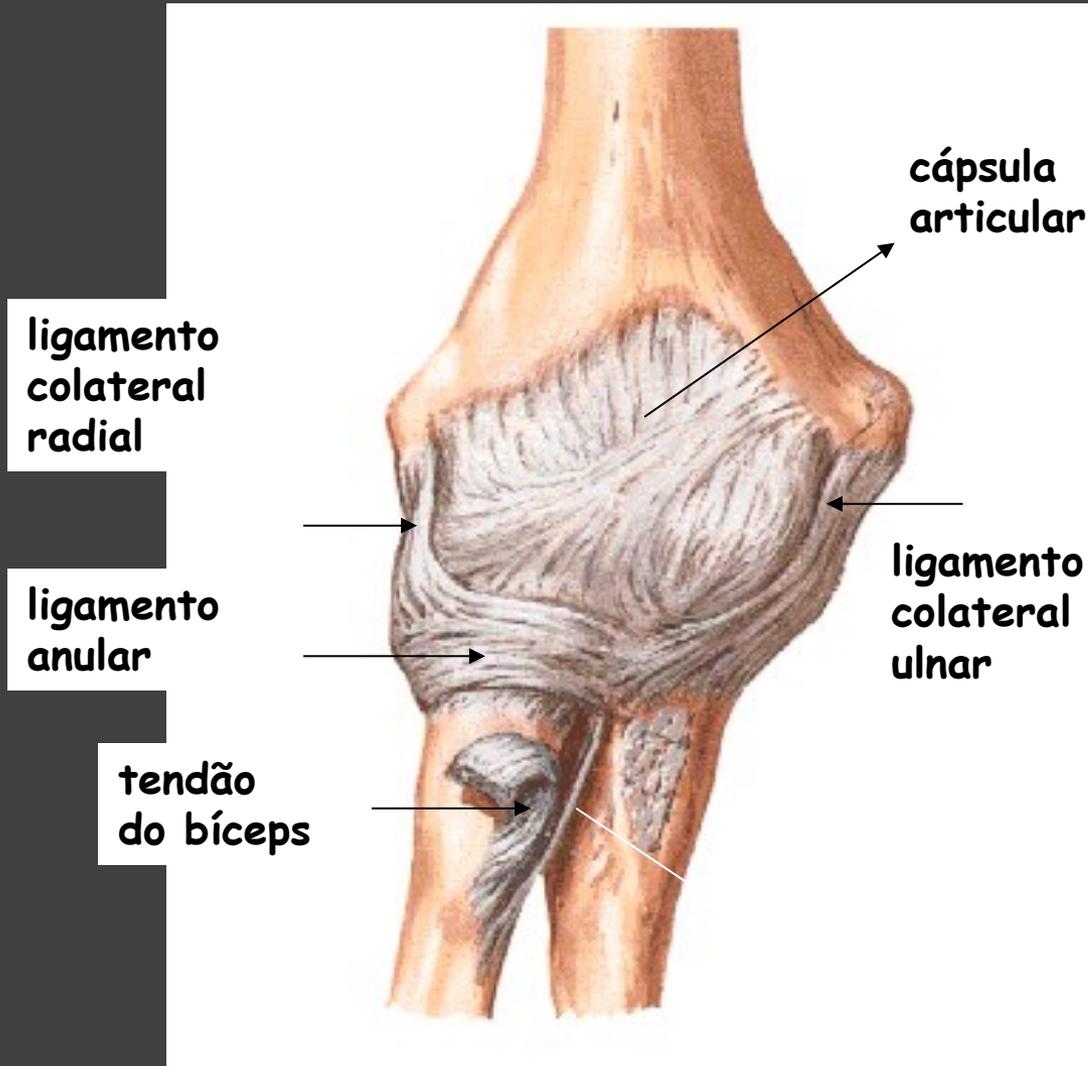

Vista anterior

MÃO CARPO METACARPO FALANGES



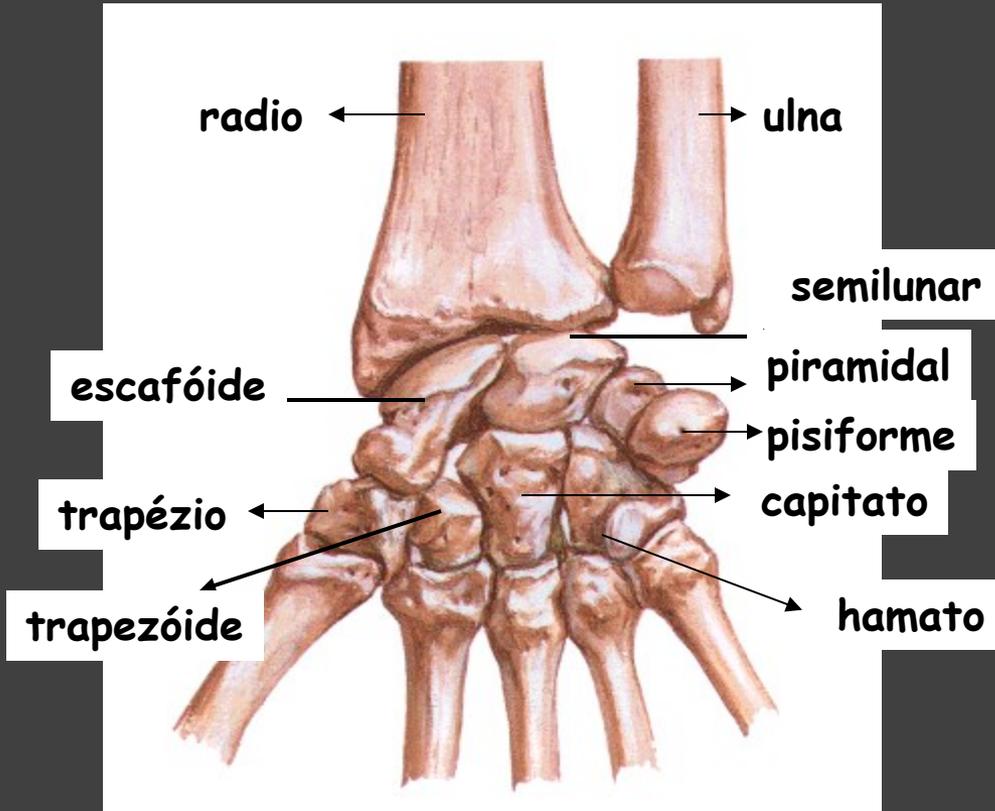

VISTA ANTERIOR
PALMAR



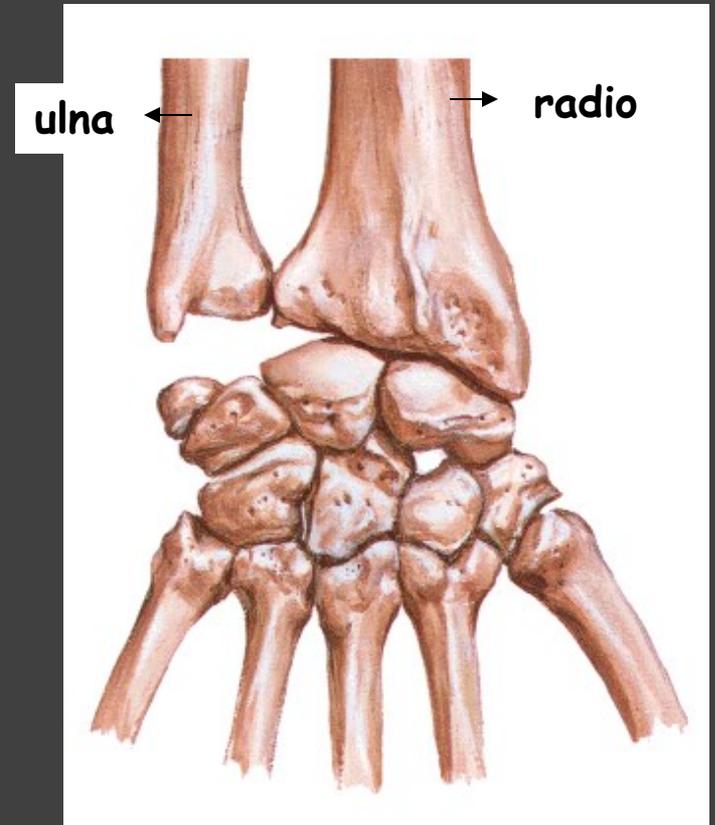

VISTA POSTERIOR
DORSAL



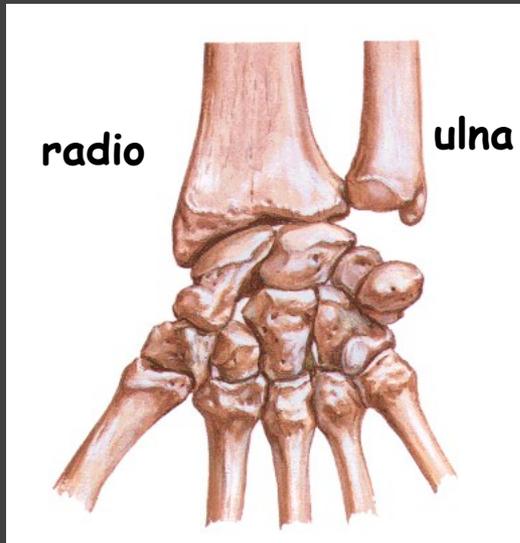

radio

ulna

VISTA PALMAR



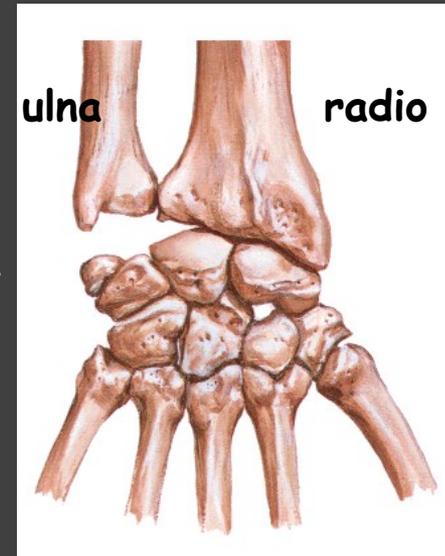

ulna

radio

VISTA DORSAL

OSSOS DO CARPO

escafóide

semilunar

piramidal

pisiforme

trapézio

trapezóide

capitato

hamato

Articulações ou juntas

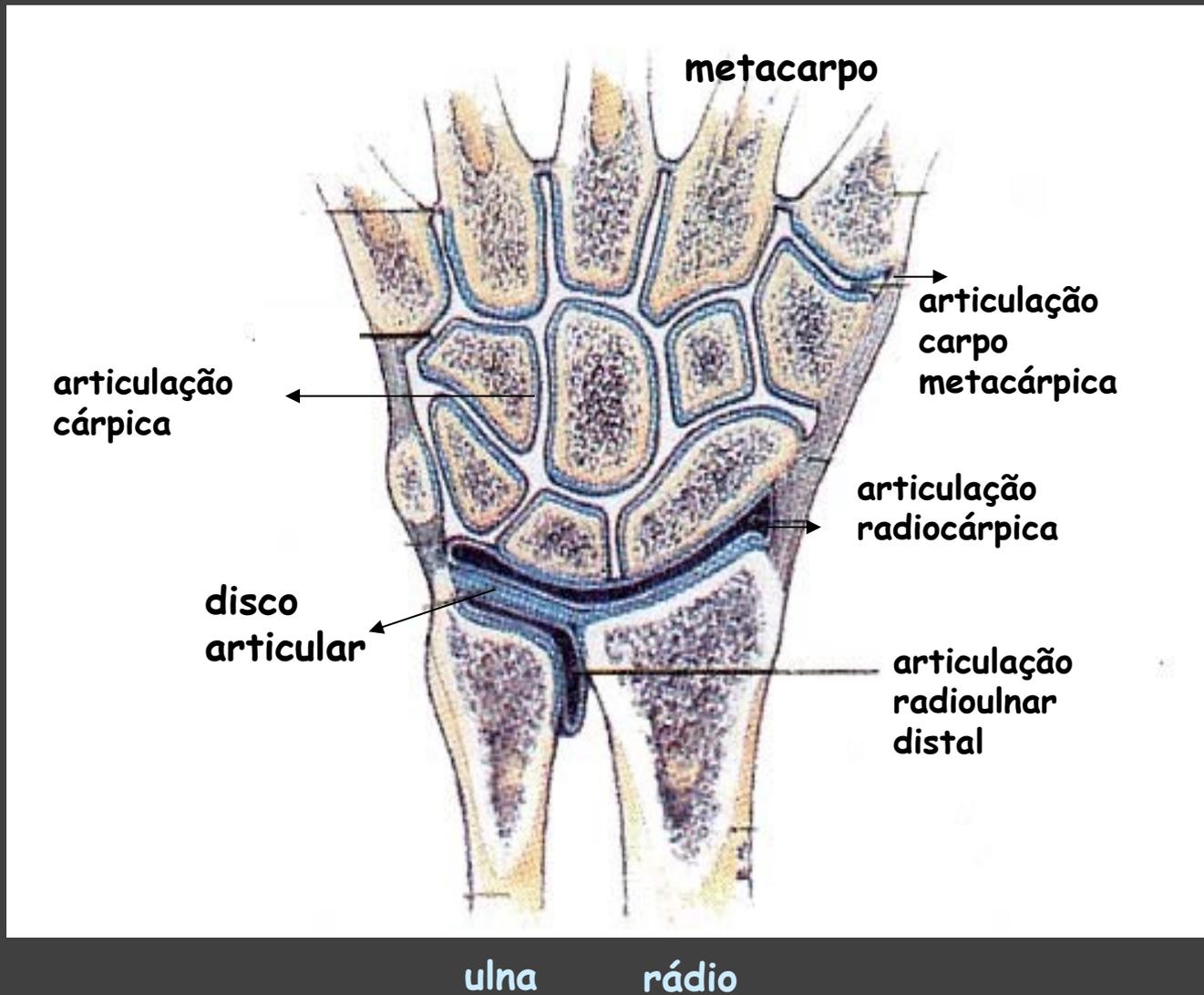

Articulação do punho

lig. radioulnar distal,
ligg. radiocárpicos,
ligg. cárpicos,
ligg. carpometacárpicos



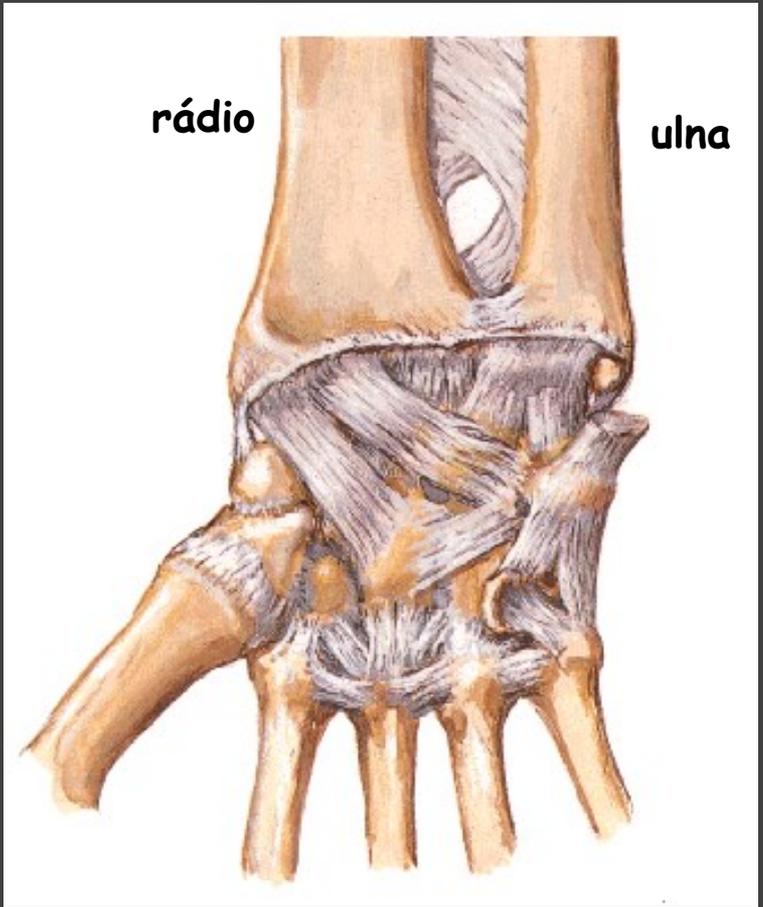

vista palmar



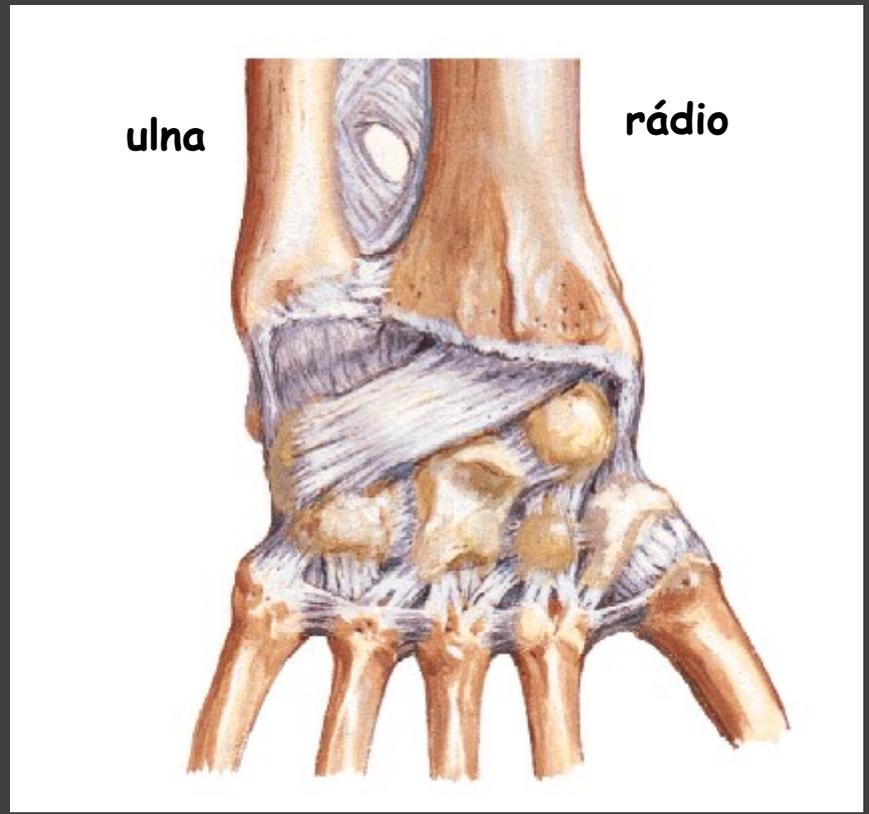

vista dorsal

METACARPO

VISTA ANTERIOR ou PALMAR



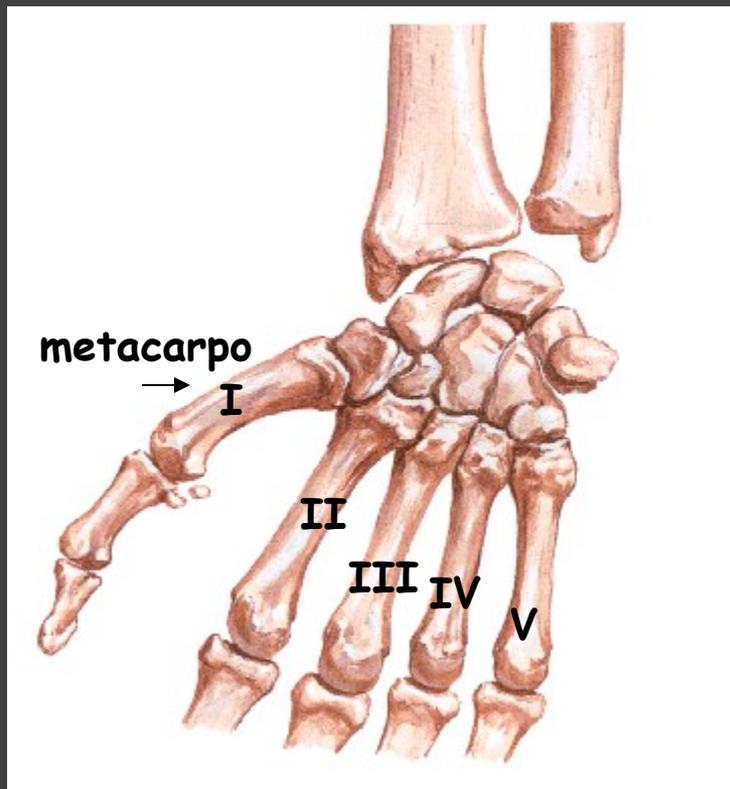

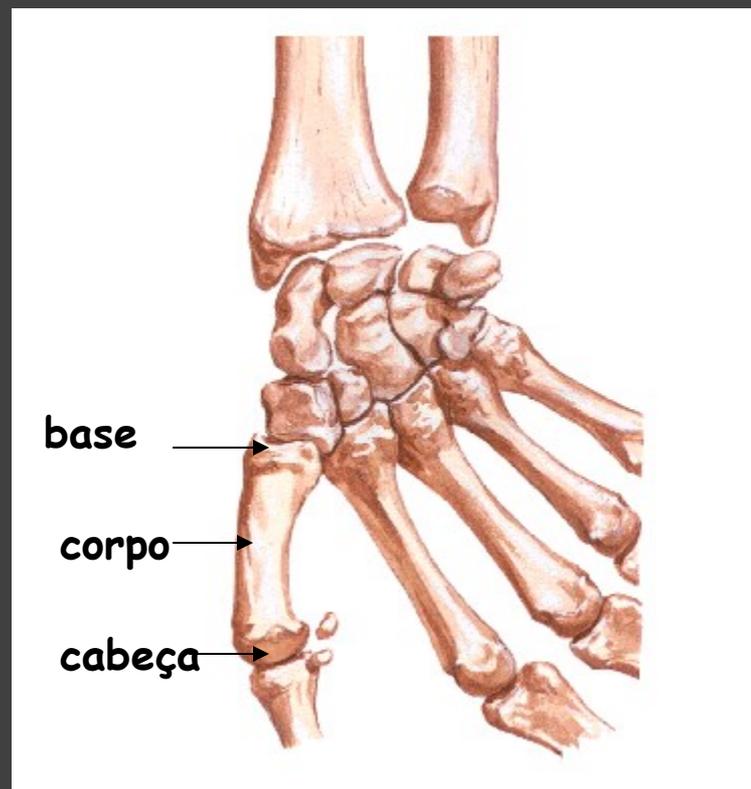

FALANGES



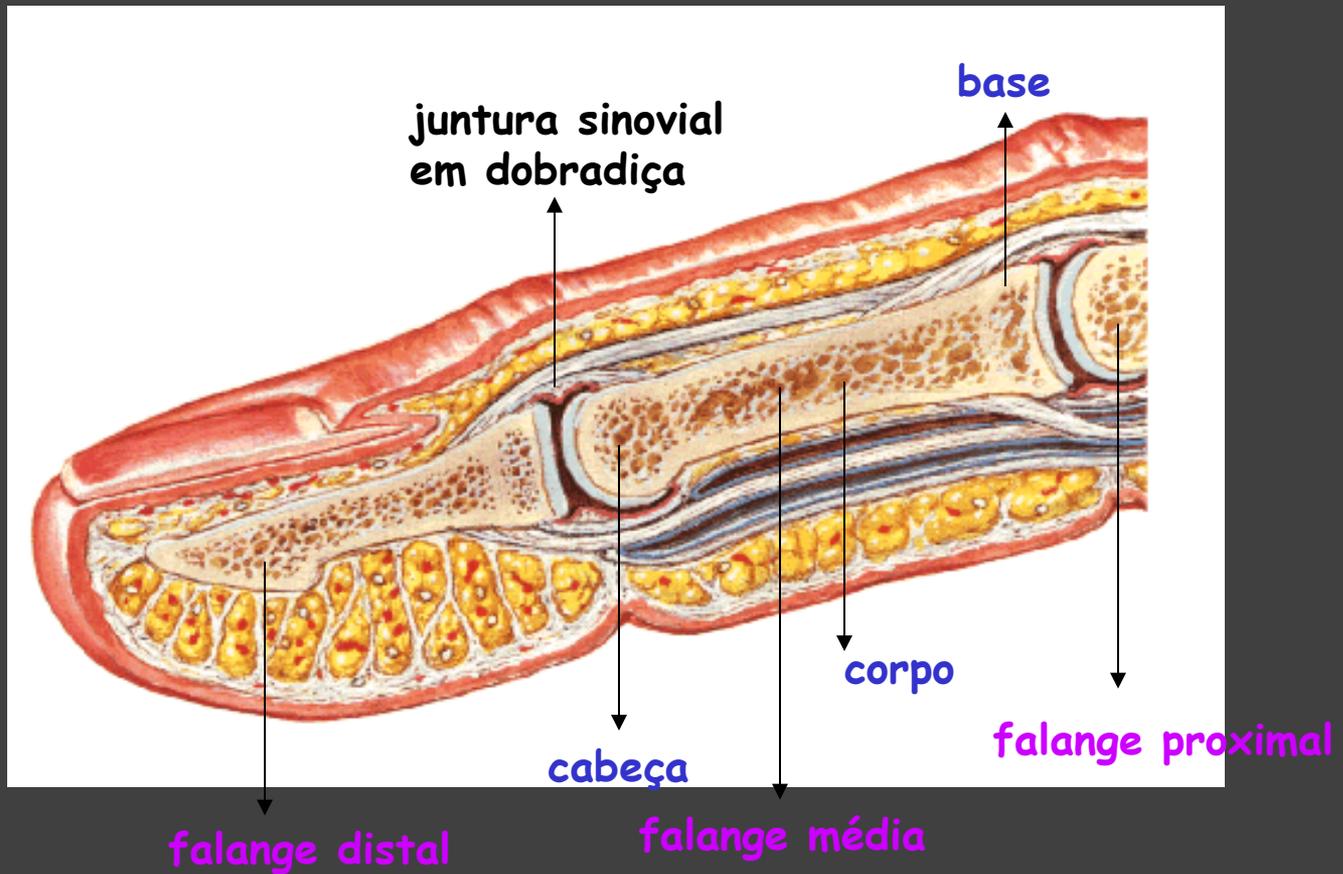

FALANGES

articulações metacarpofalângicas
articulações interfalângicas proximal
distal

articulação
interfalângica
proximal

articulação
interfalângica
distal

articulação
metacarpo-
falângica

metacarpo

vista lateral



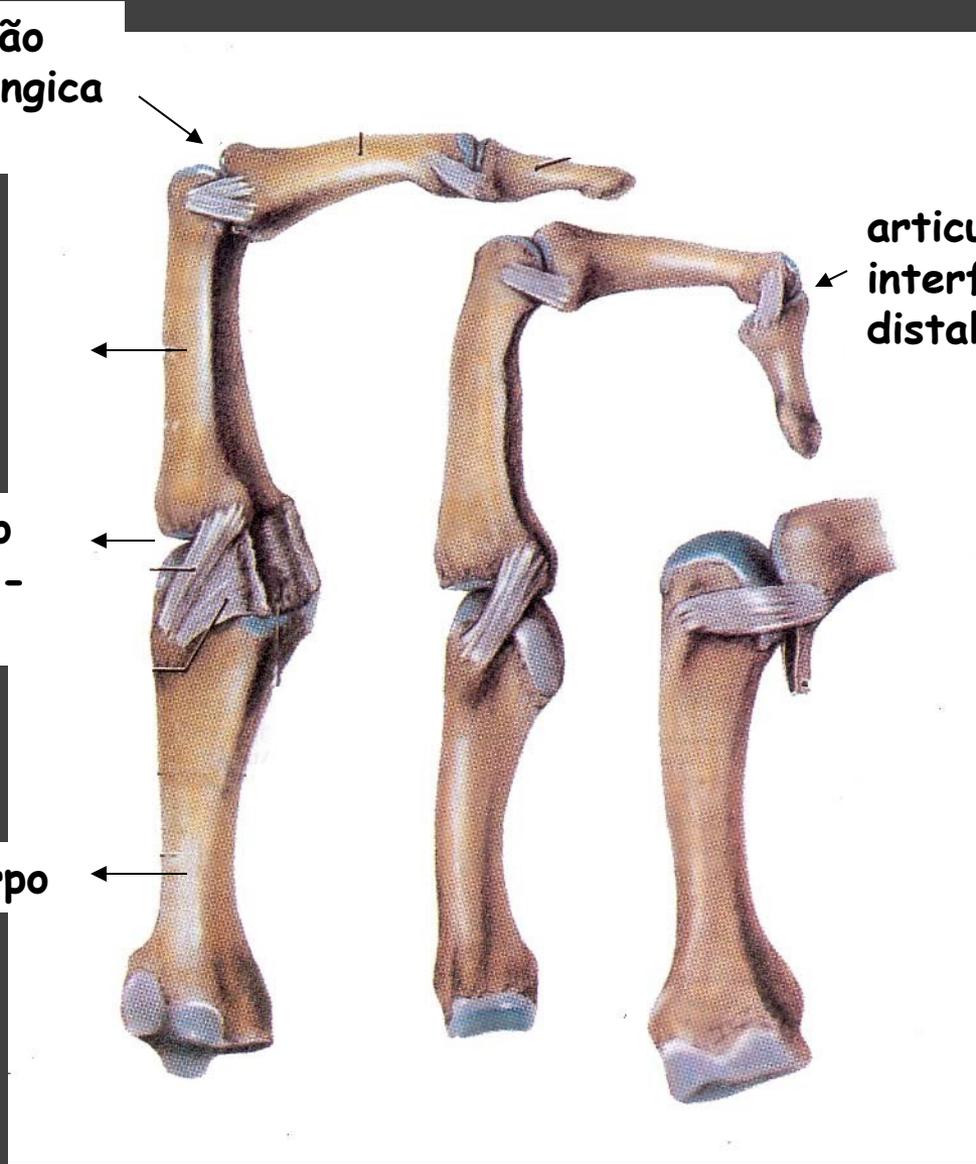

LIGAMENTOS DAS ARTICULAÇÕES METACARPOFALÂNGICAS E INTERFALÂNGICAS



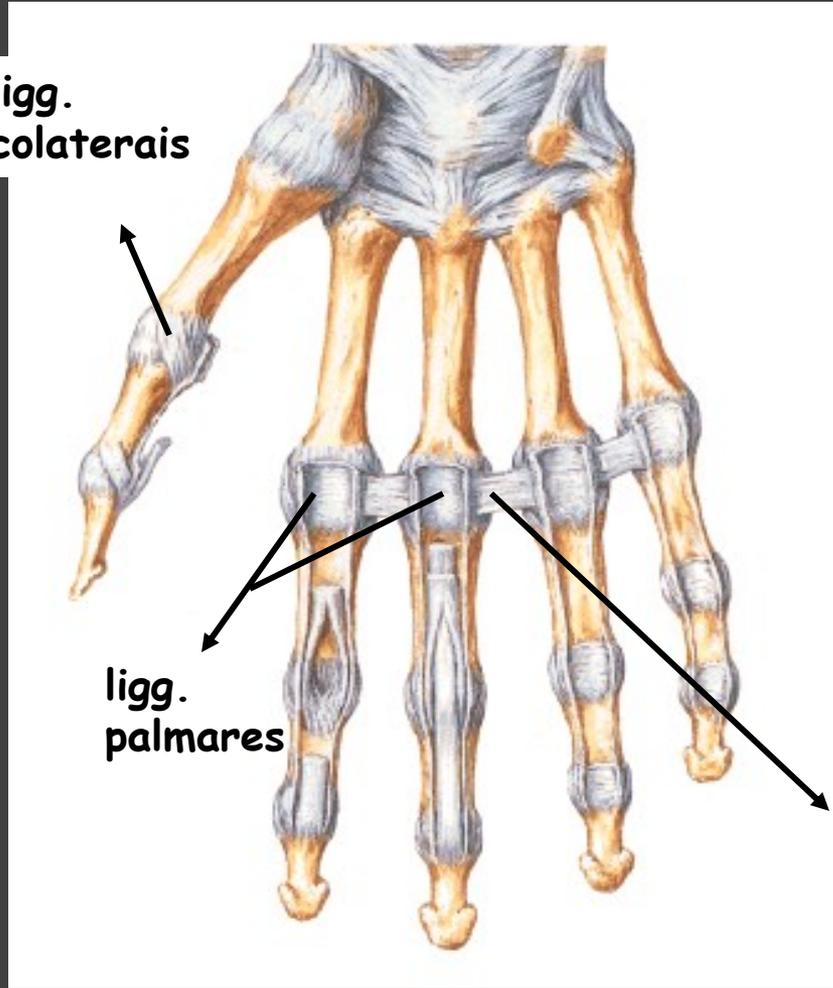

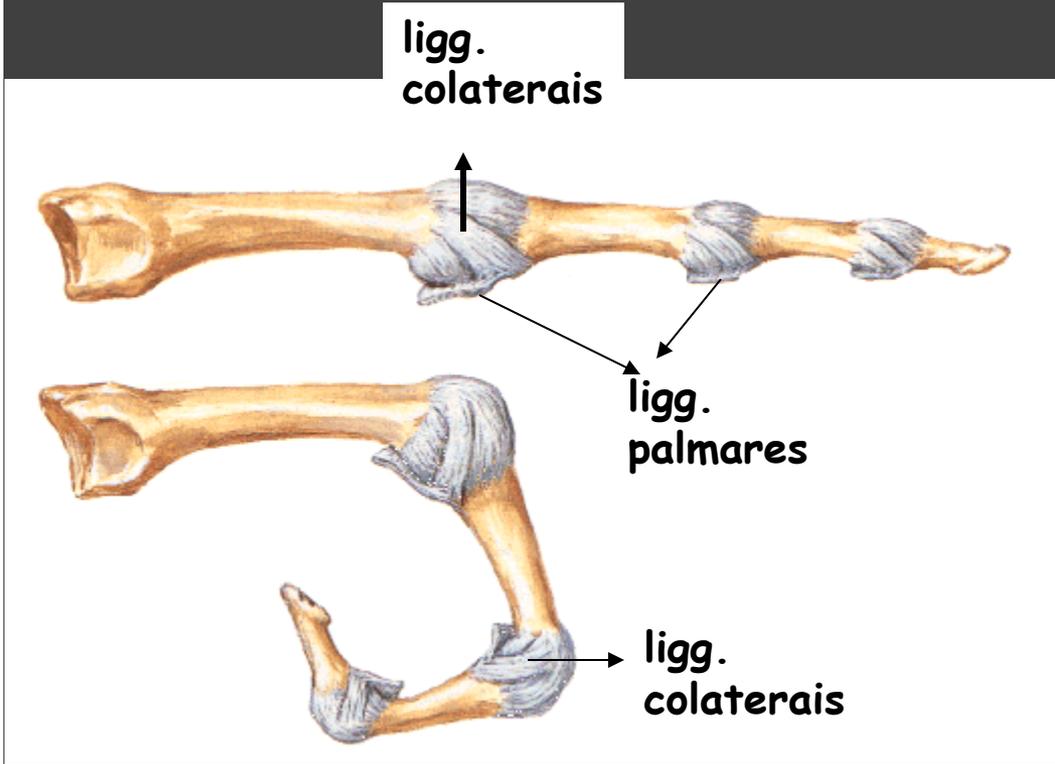

ligg. metacarpais transversos profundos