

Afecções cirúrgicas com potencial para tratamento a campo

Luis Claudio L C Silva

VCI 4201



Feridas em geral

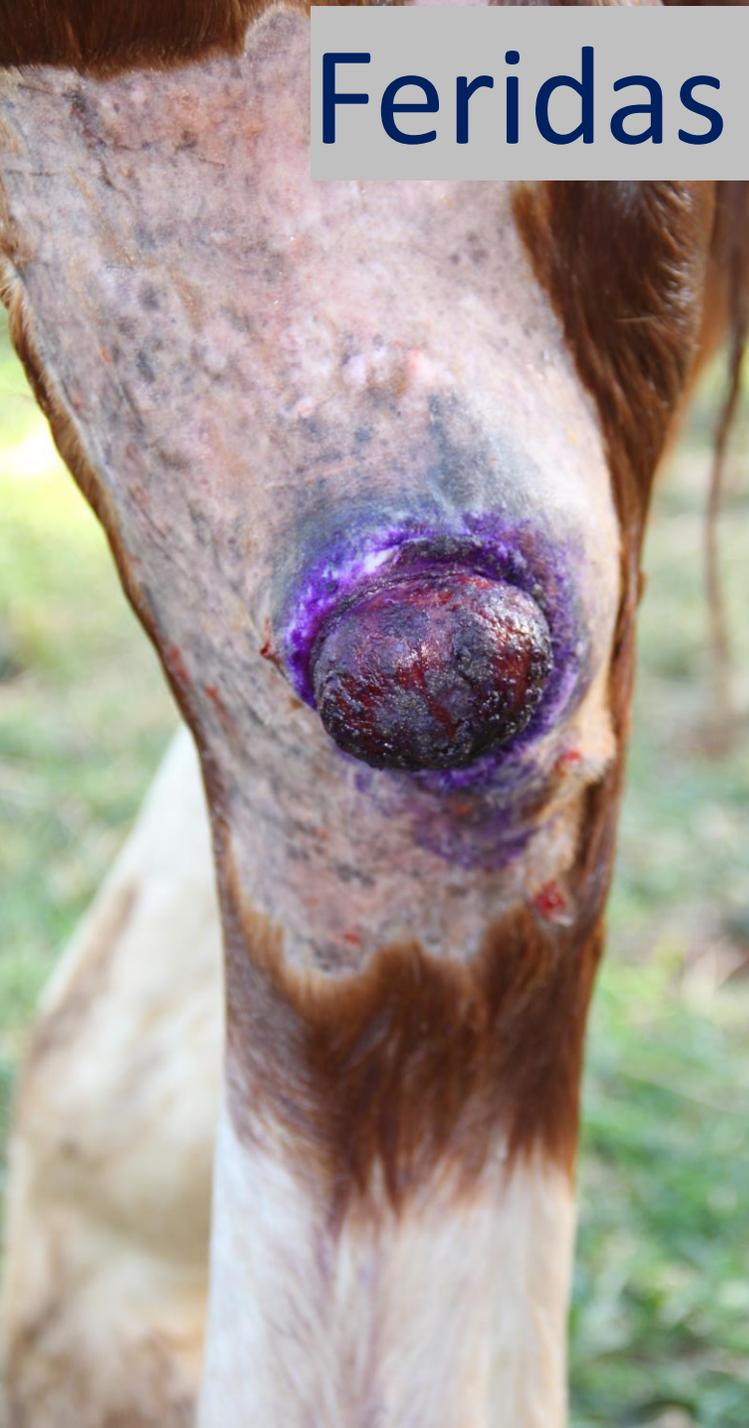

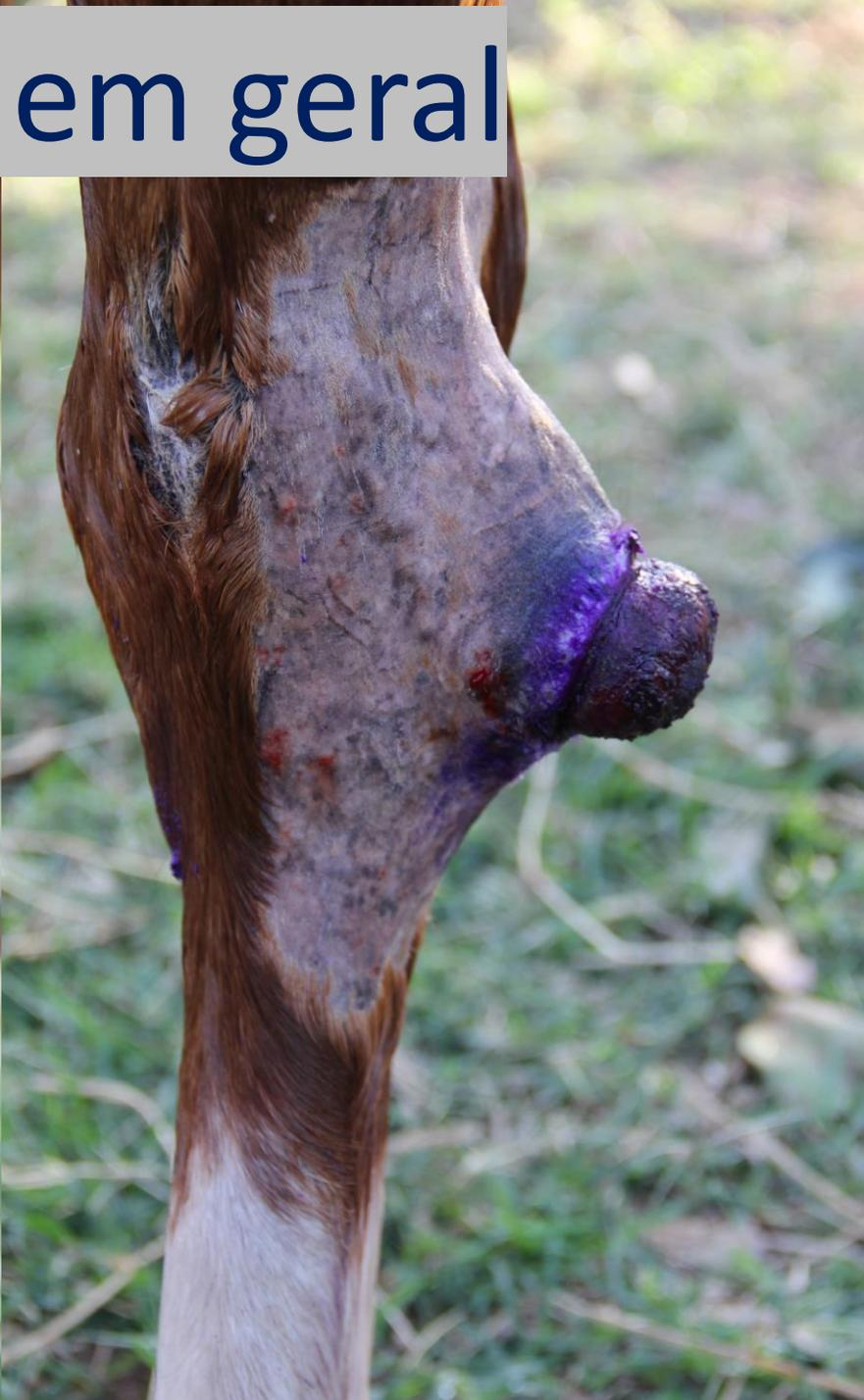

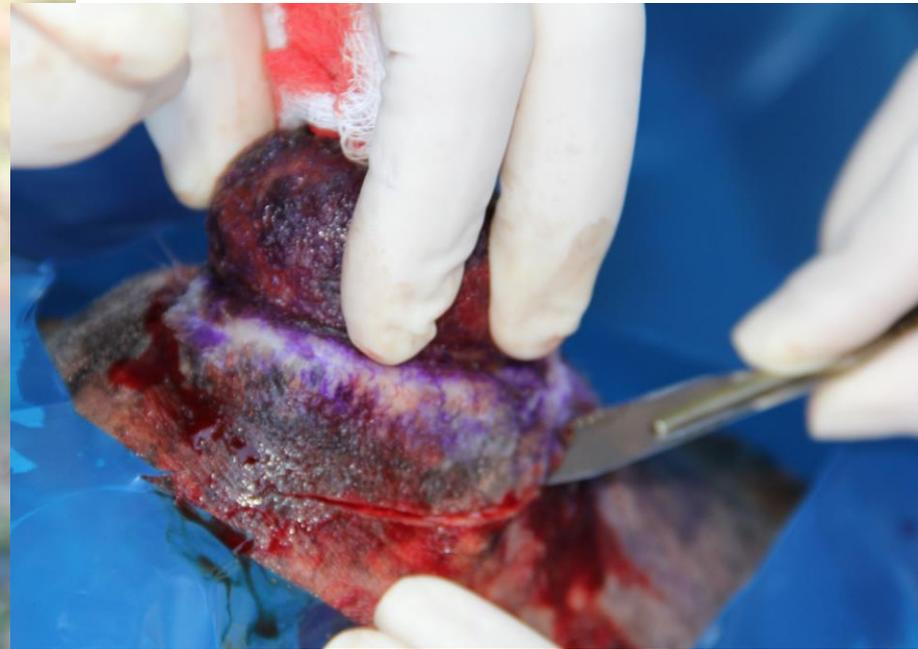

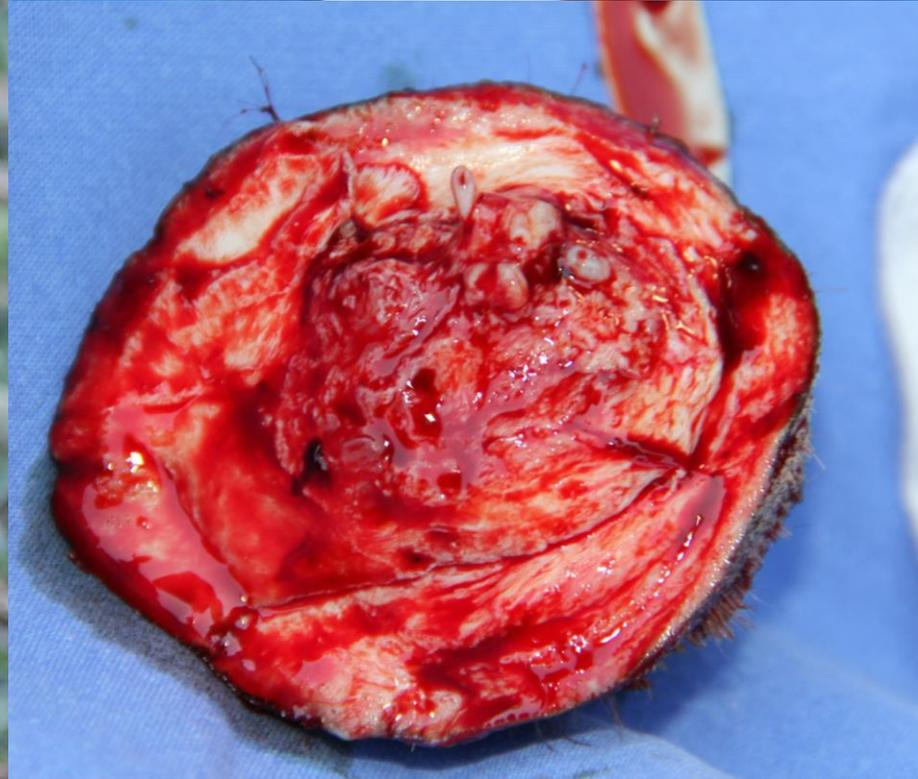

Curativos e pensos





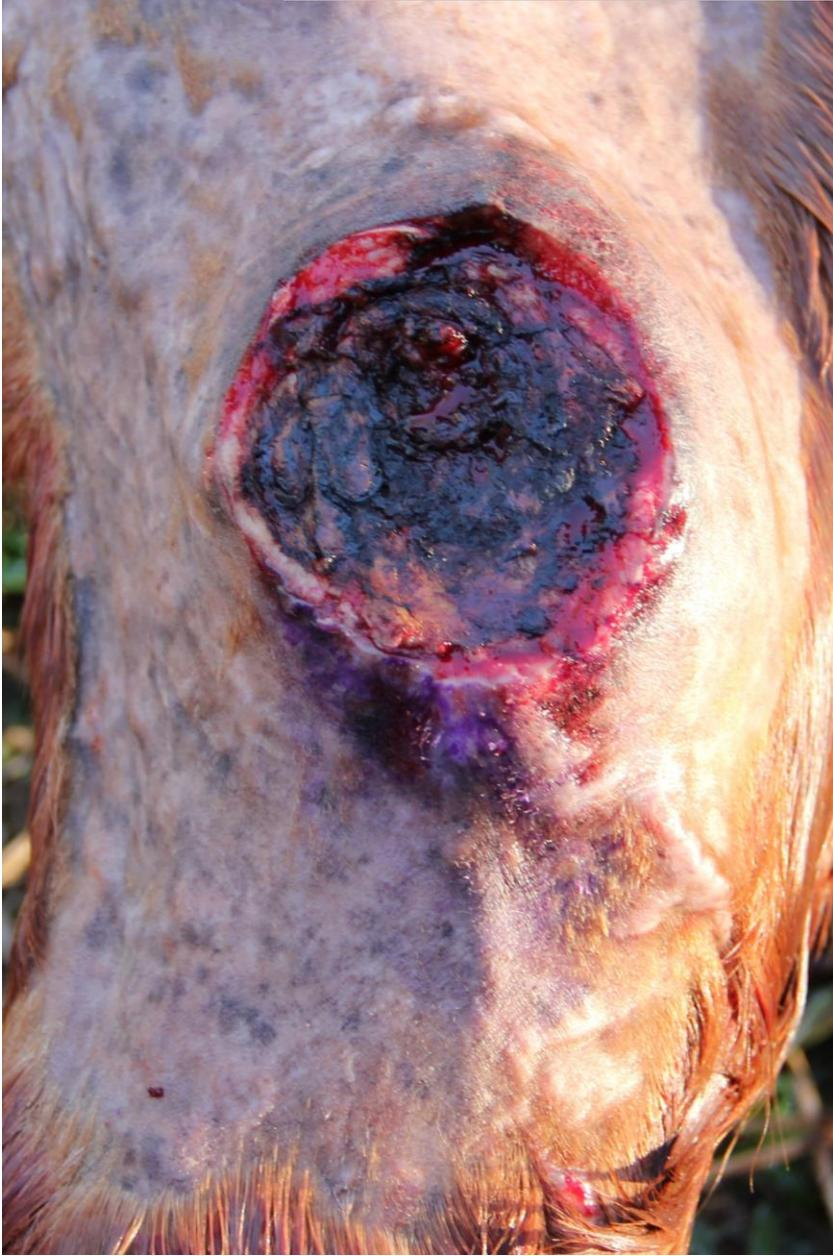

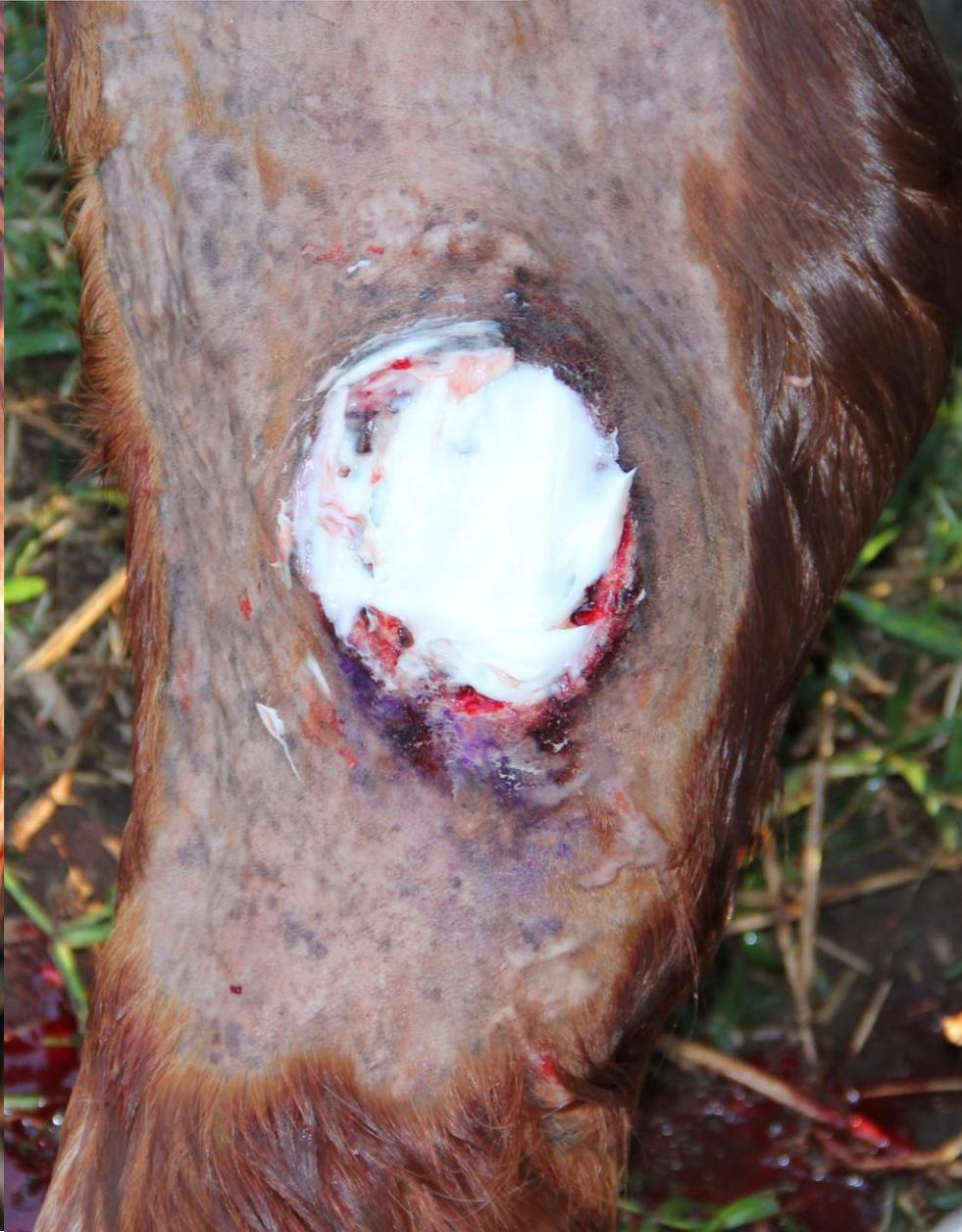

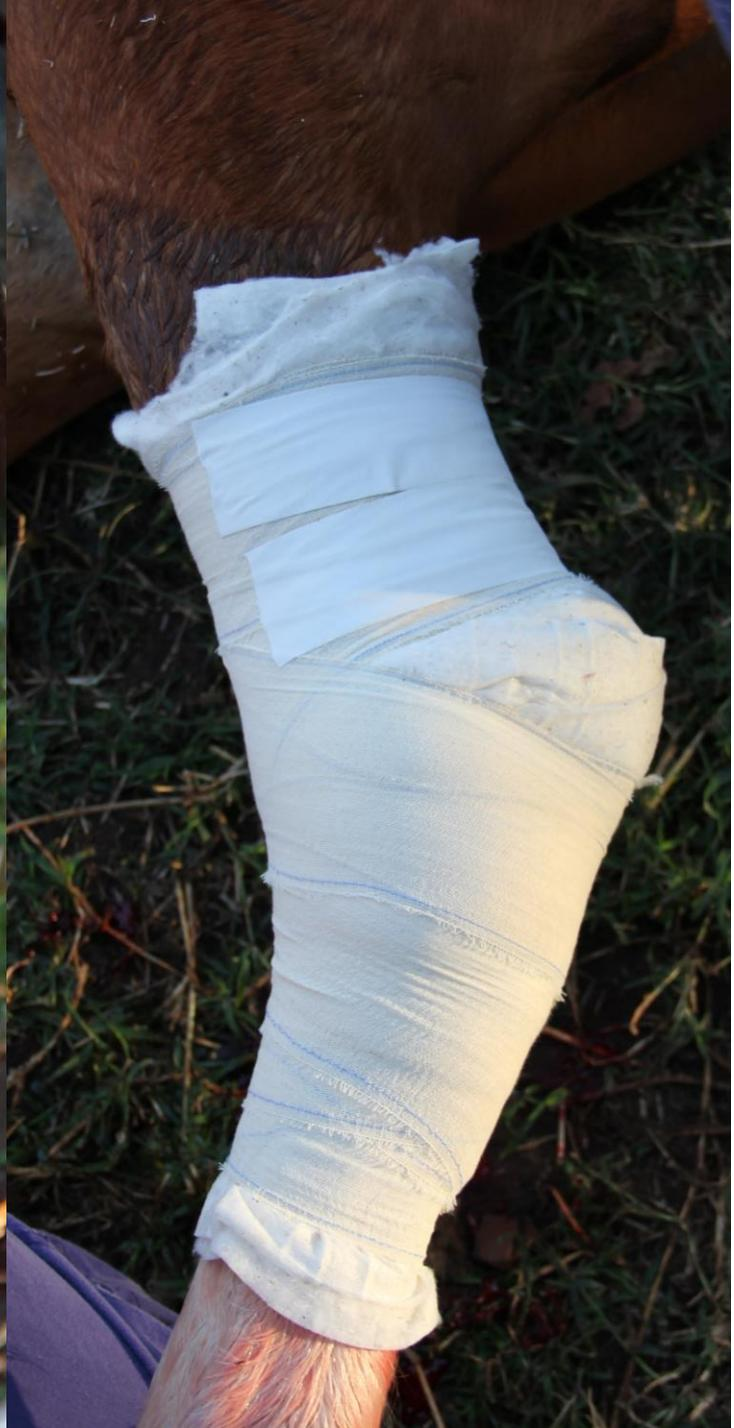

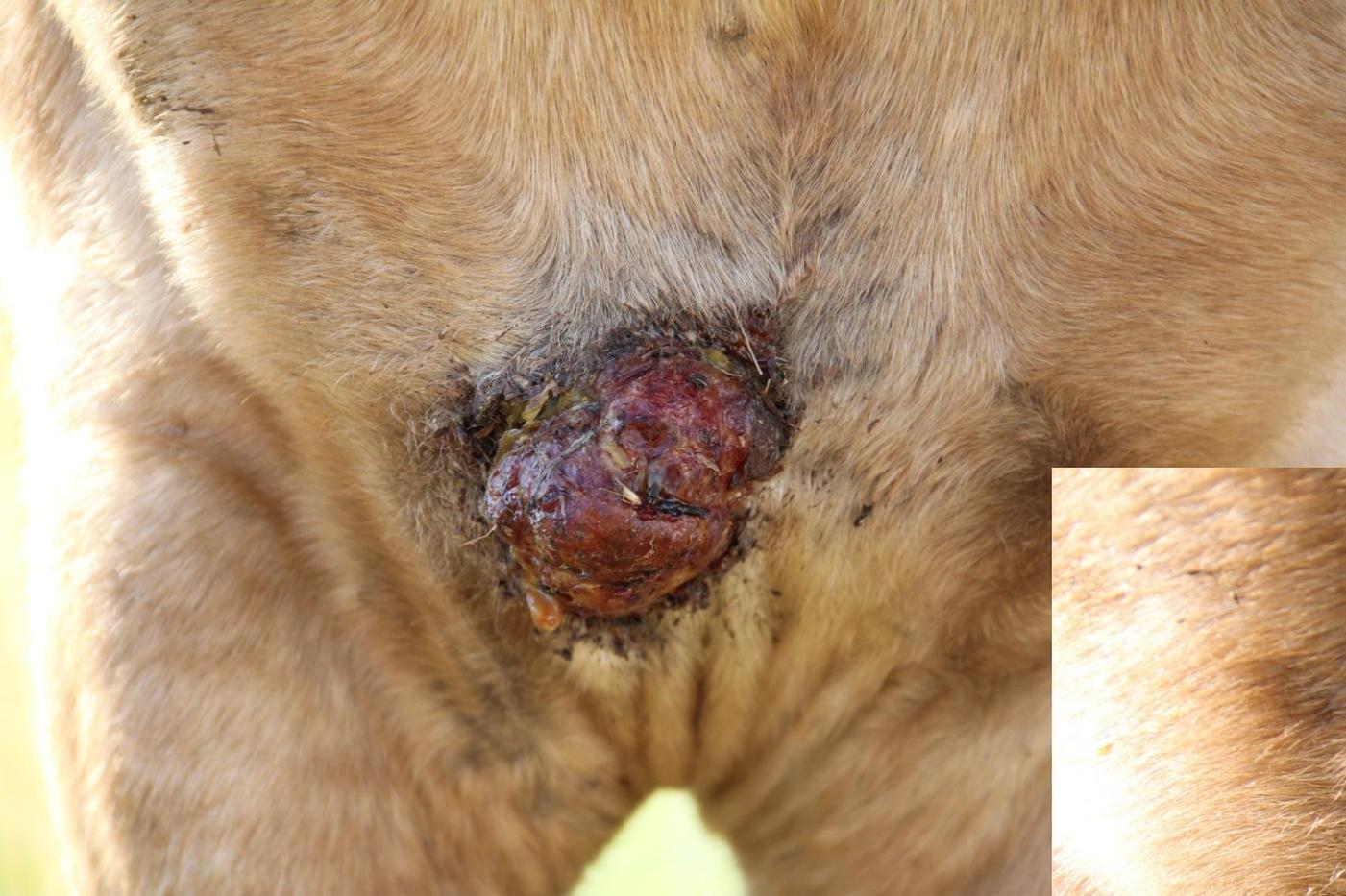

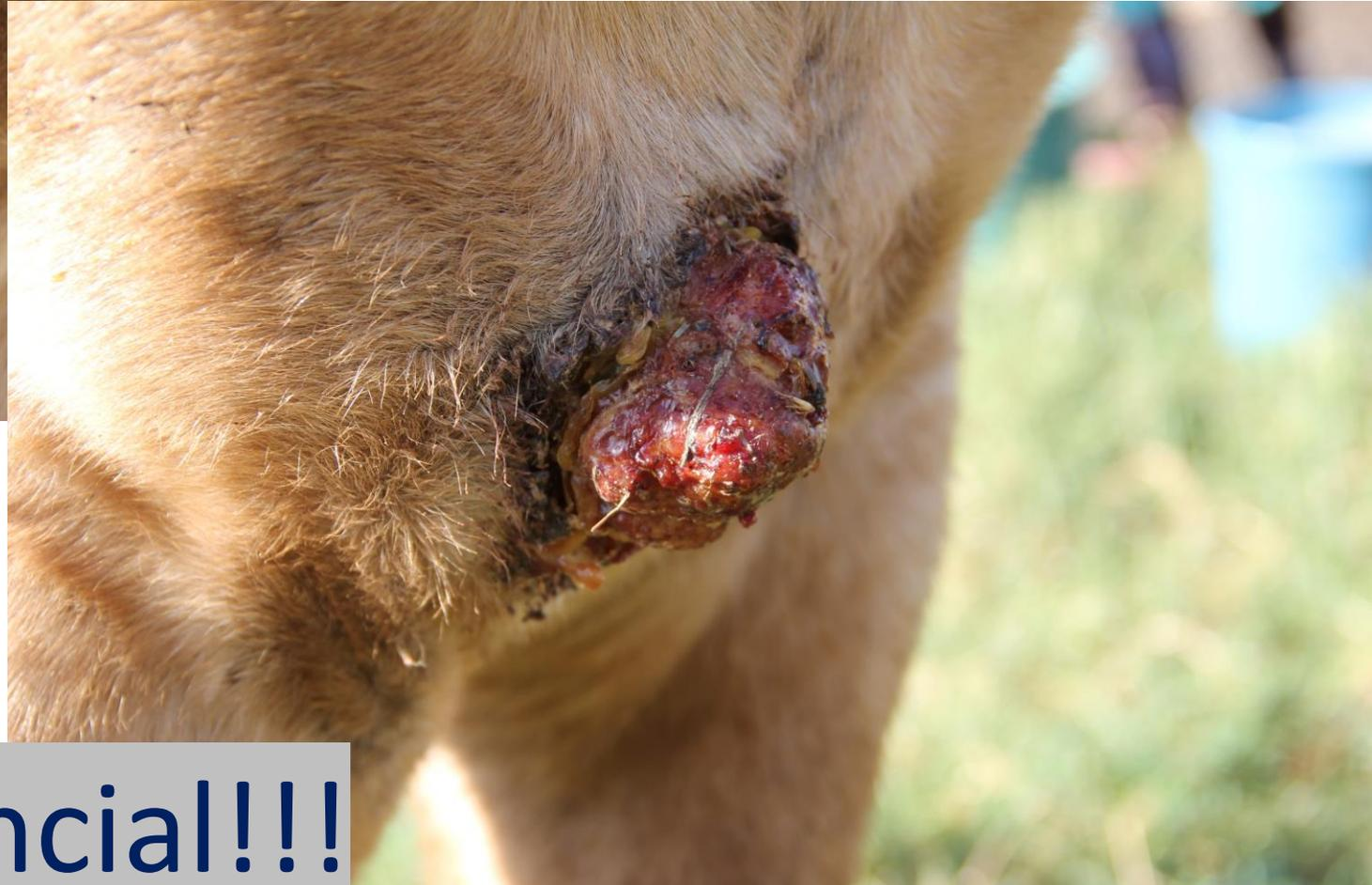

Diagnóstico diferencial!!!



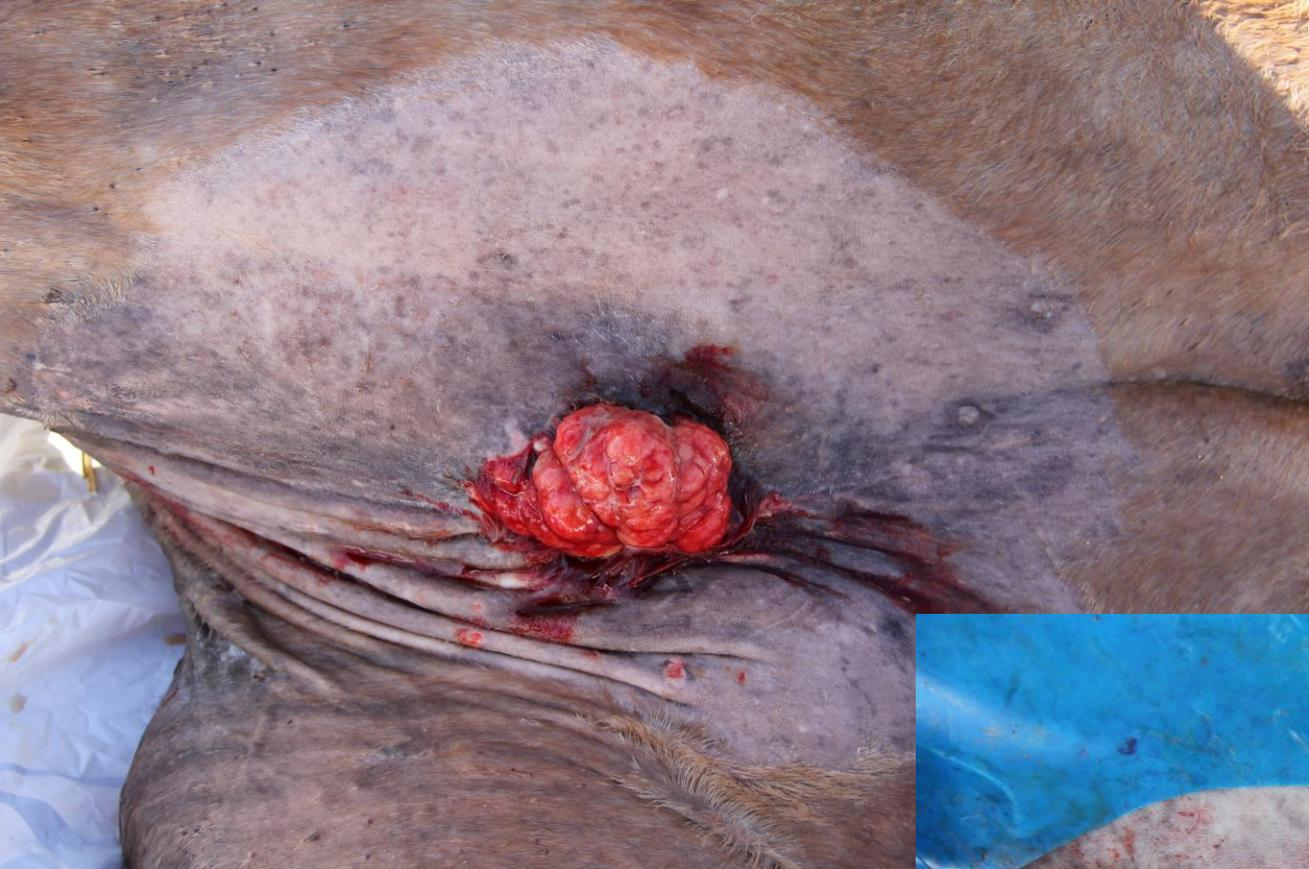

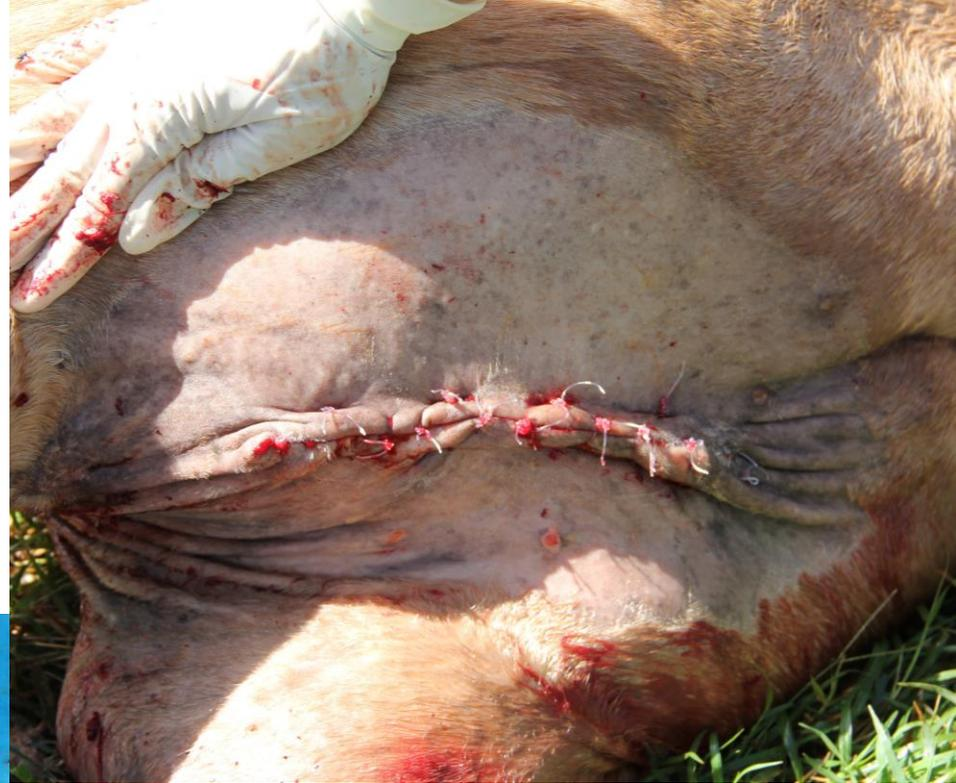

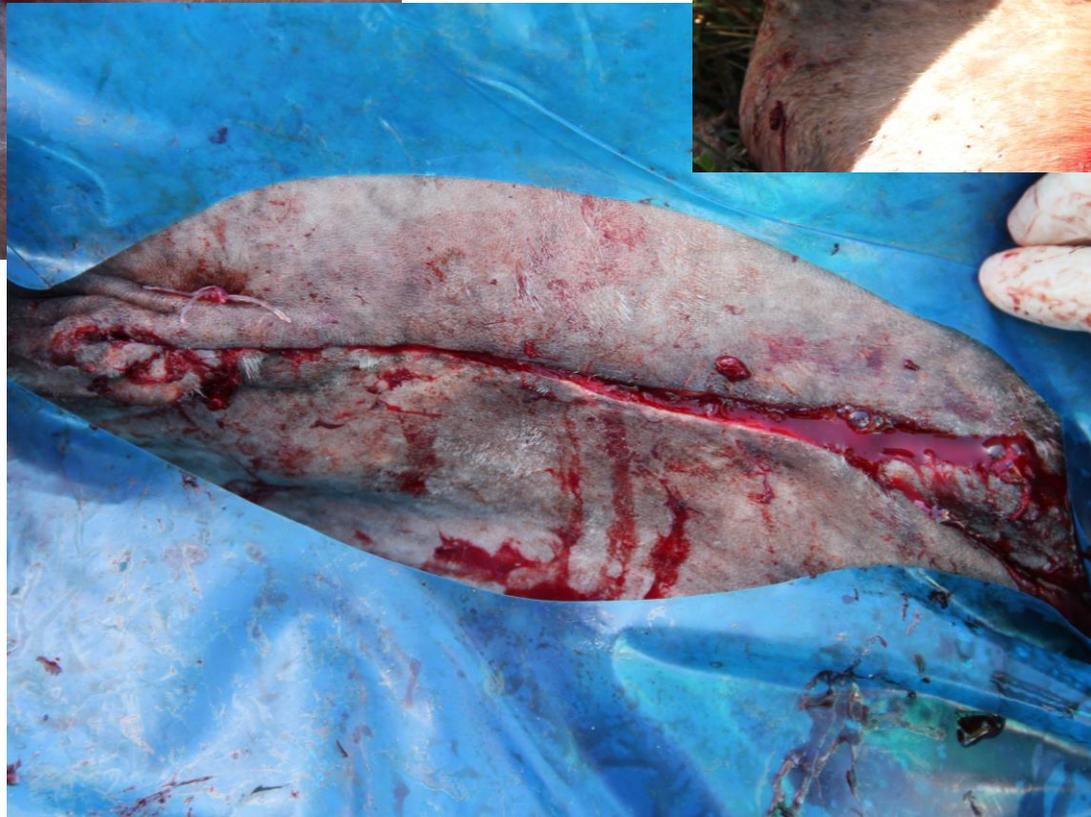

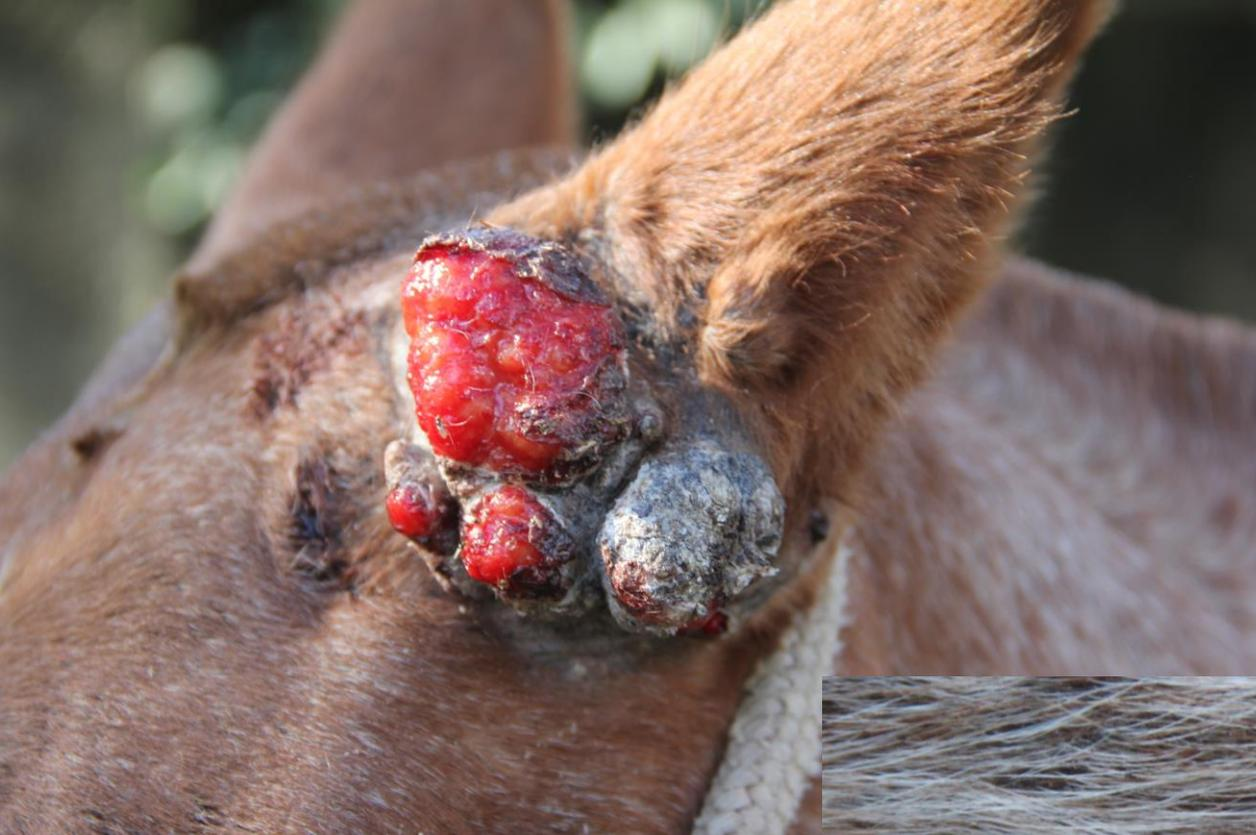

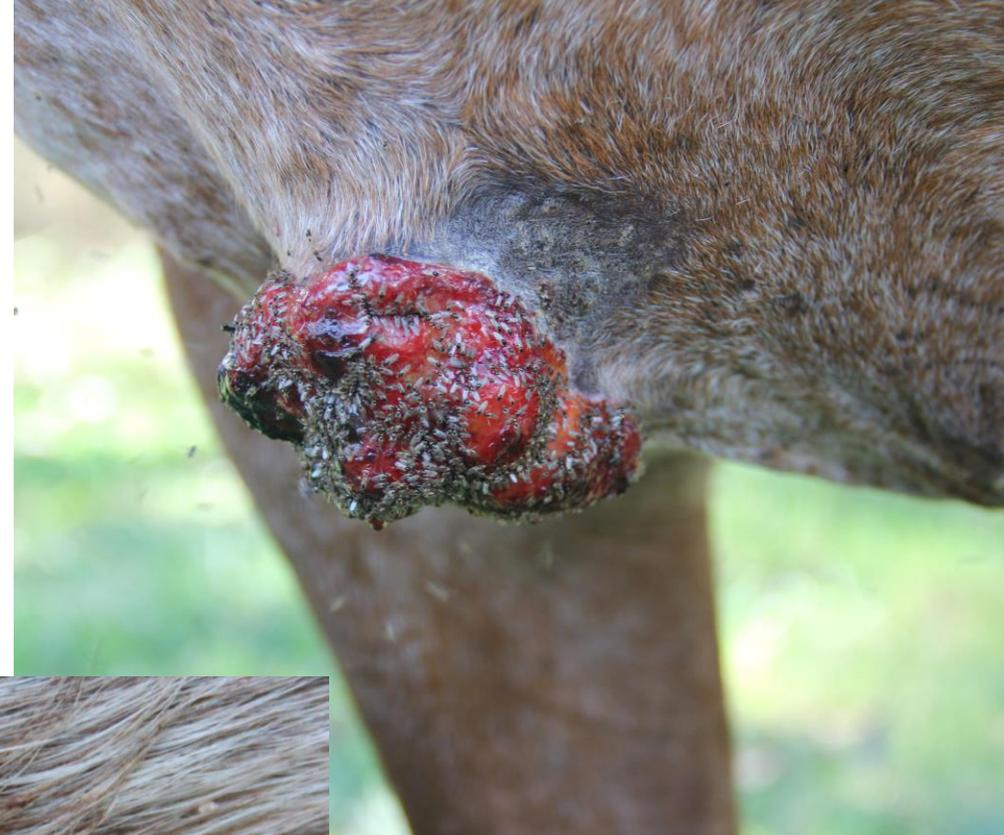

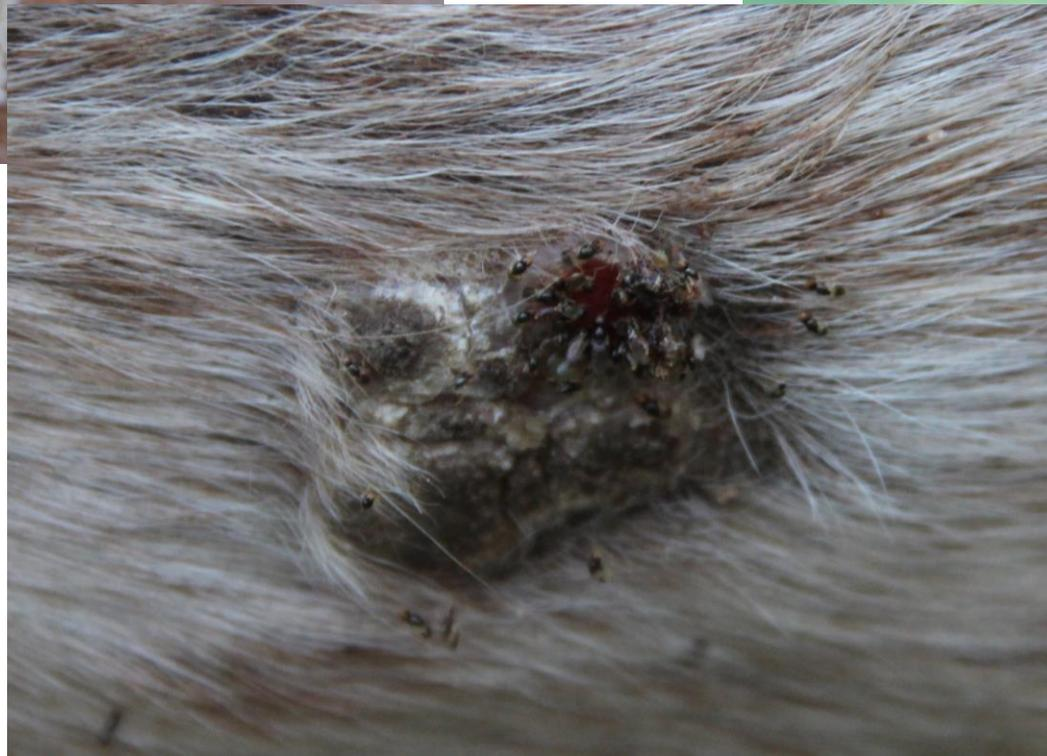

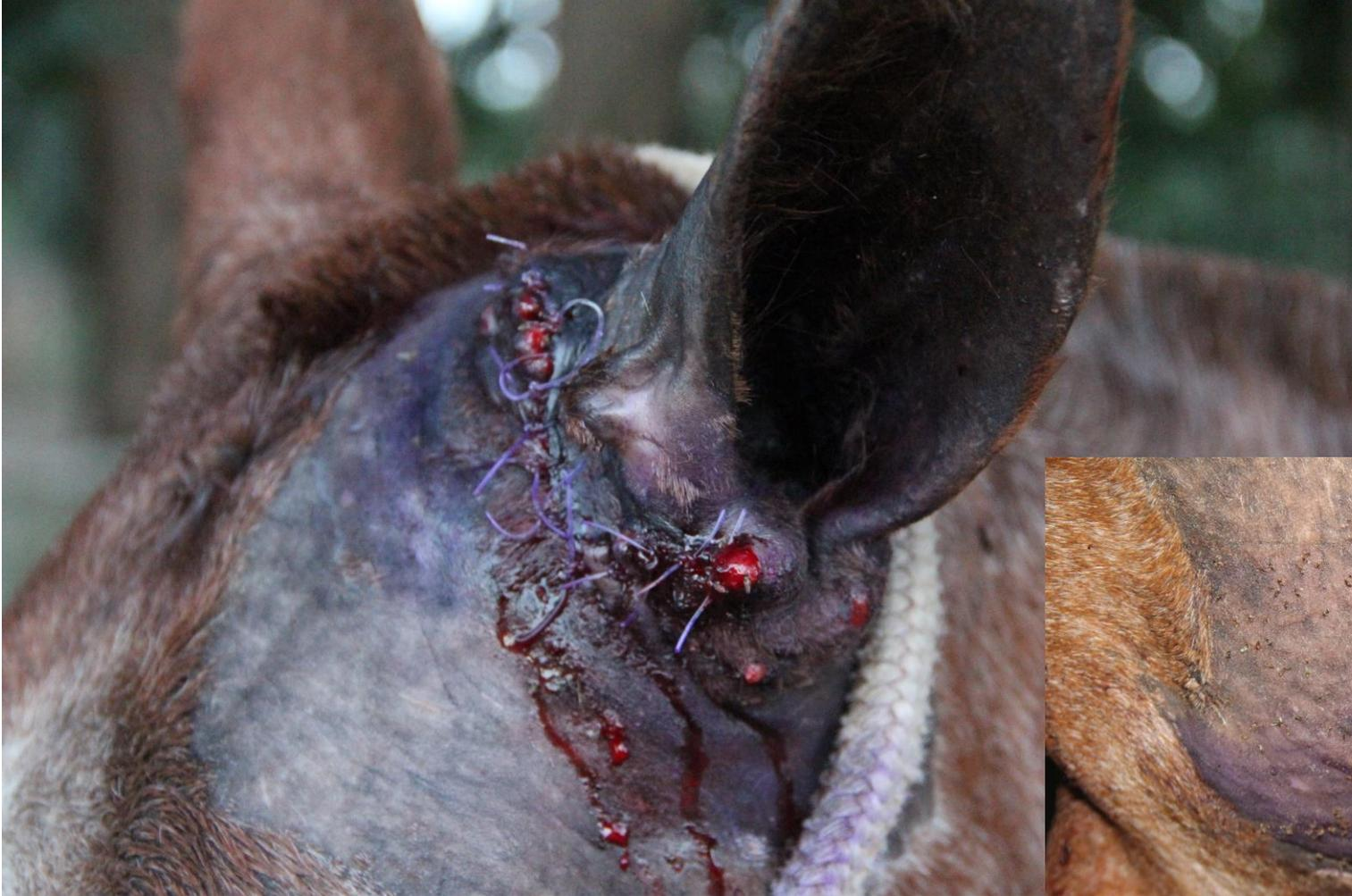

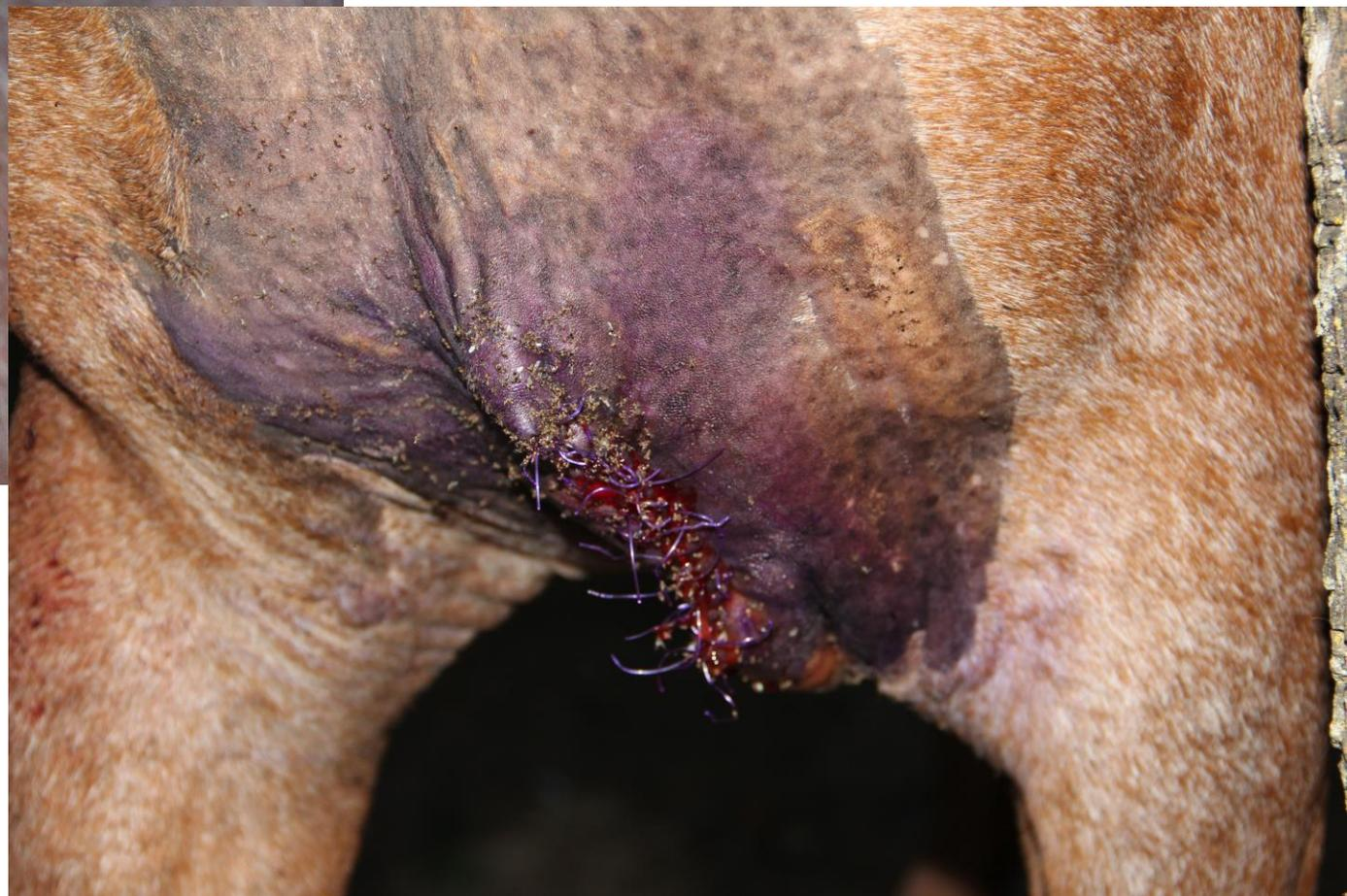

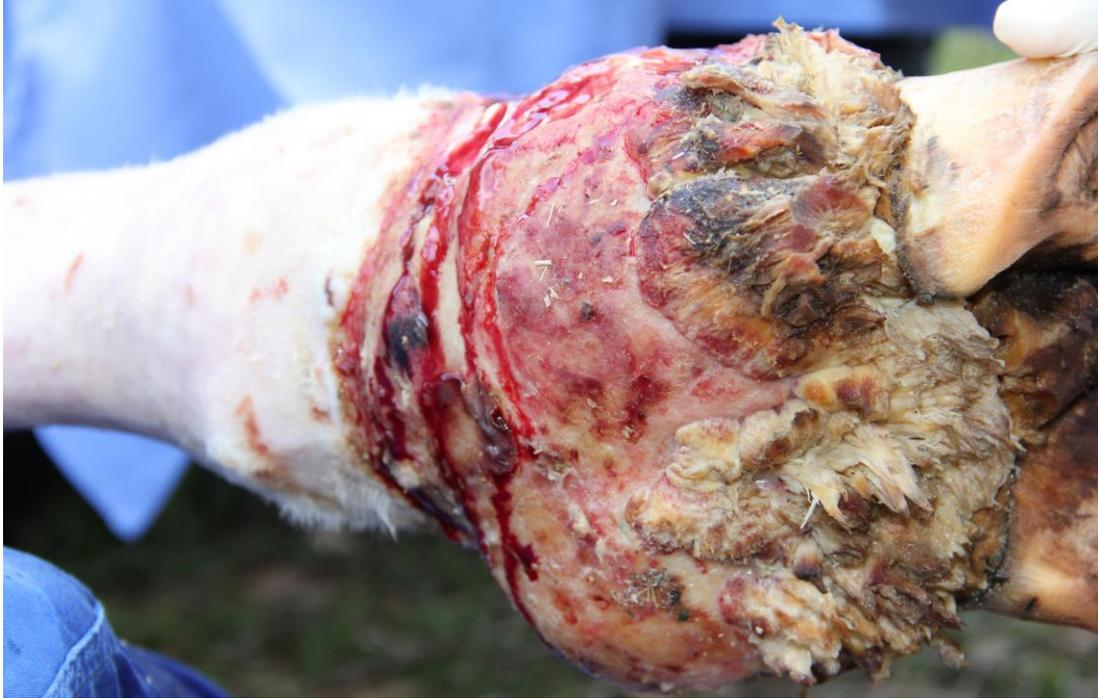

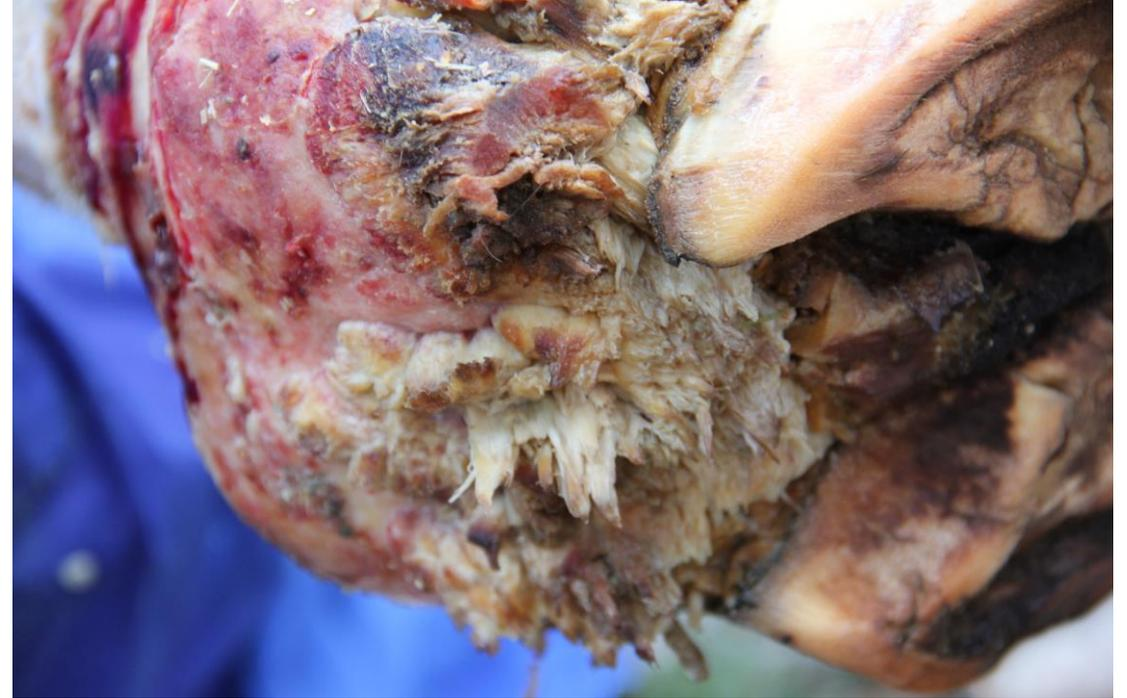

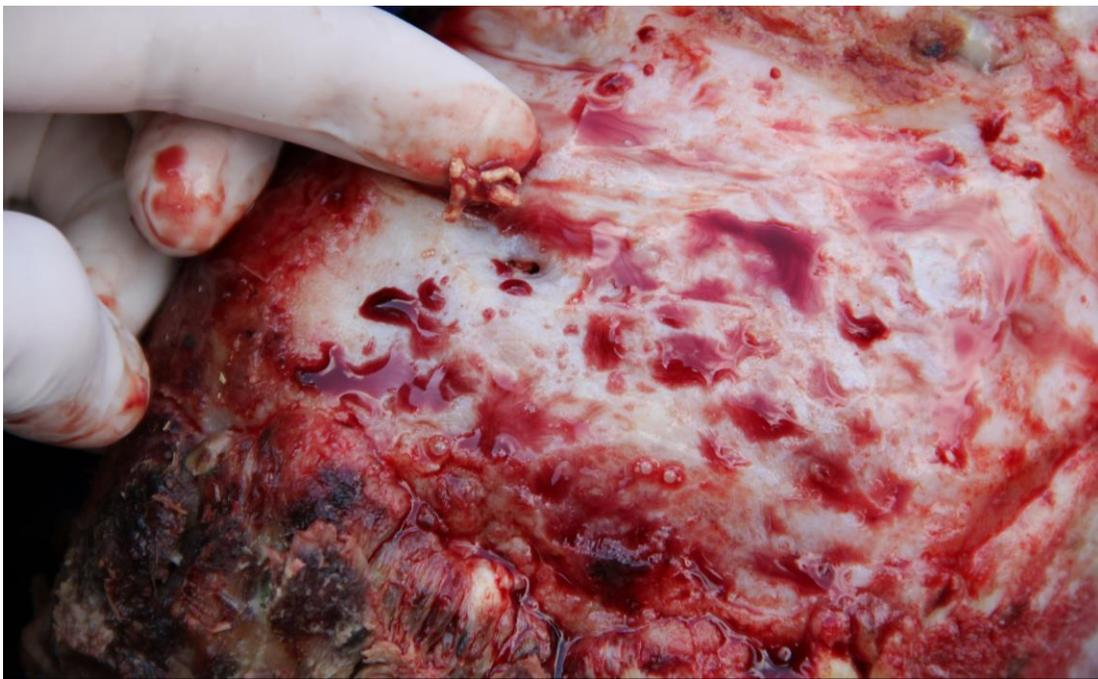

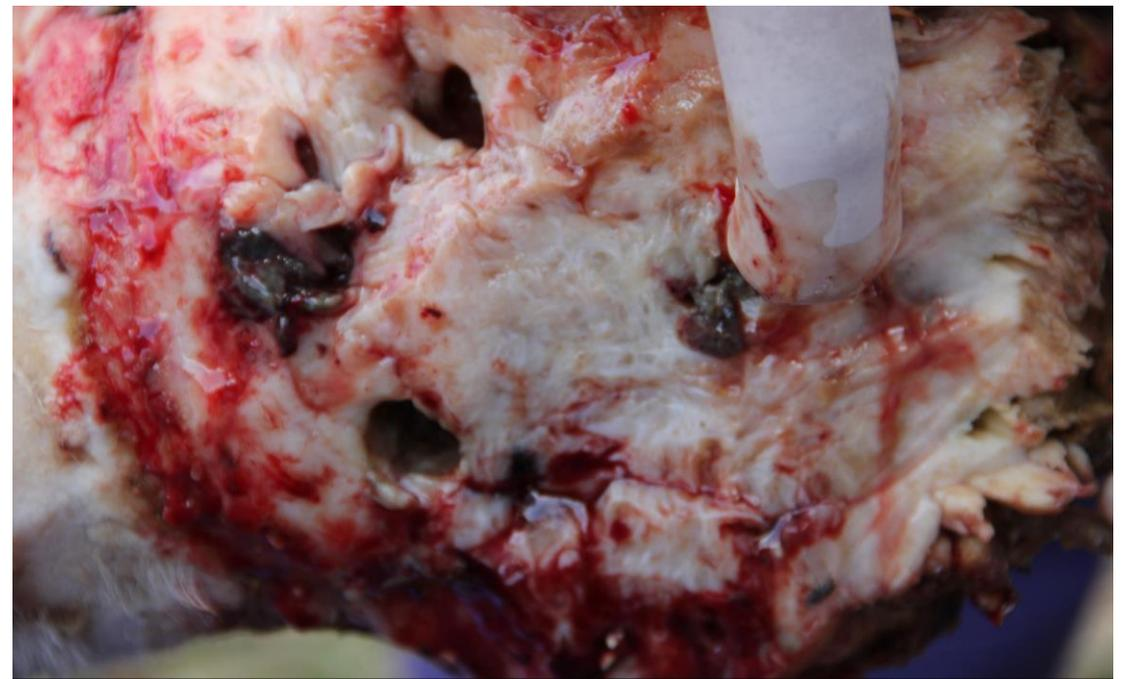

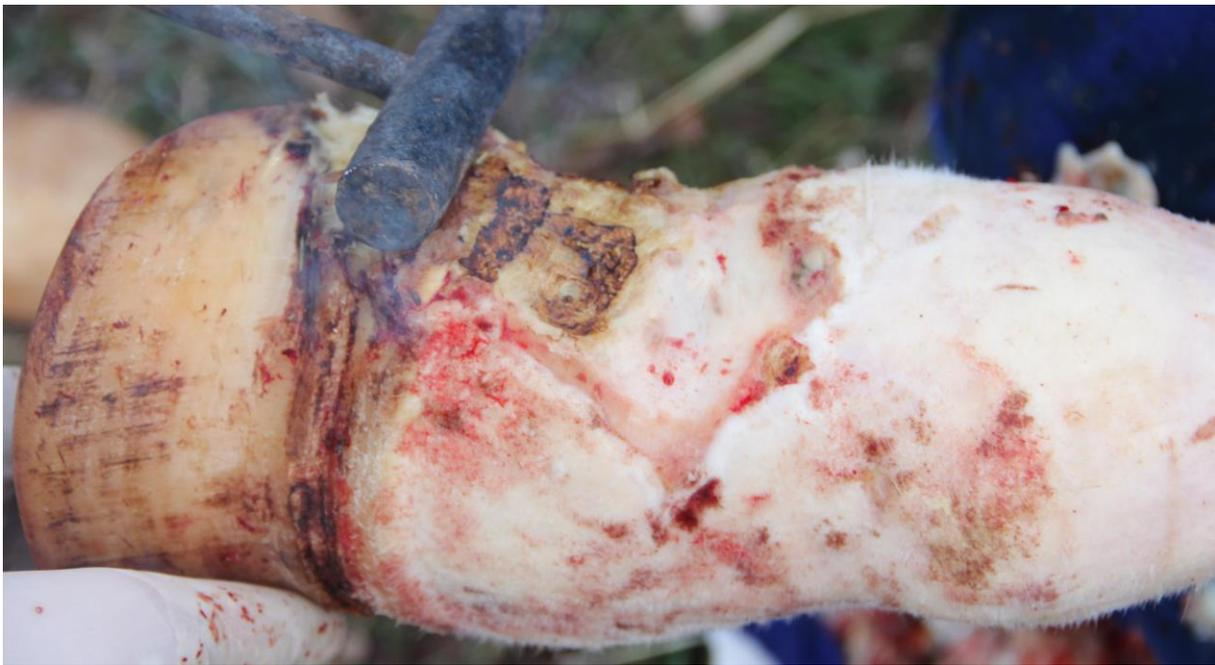

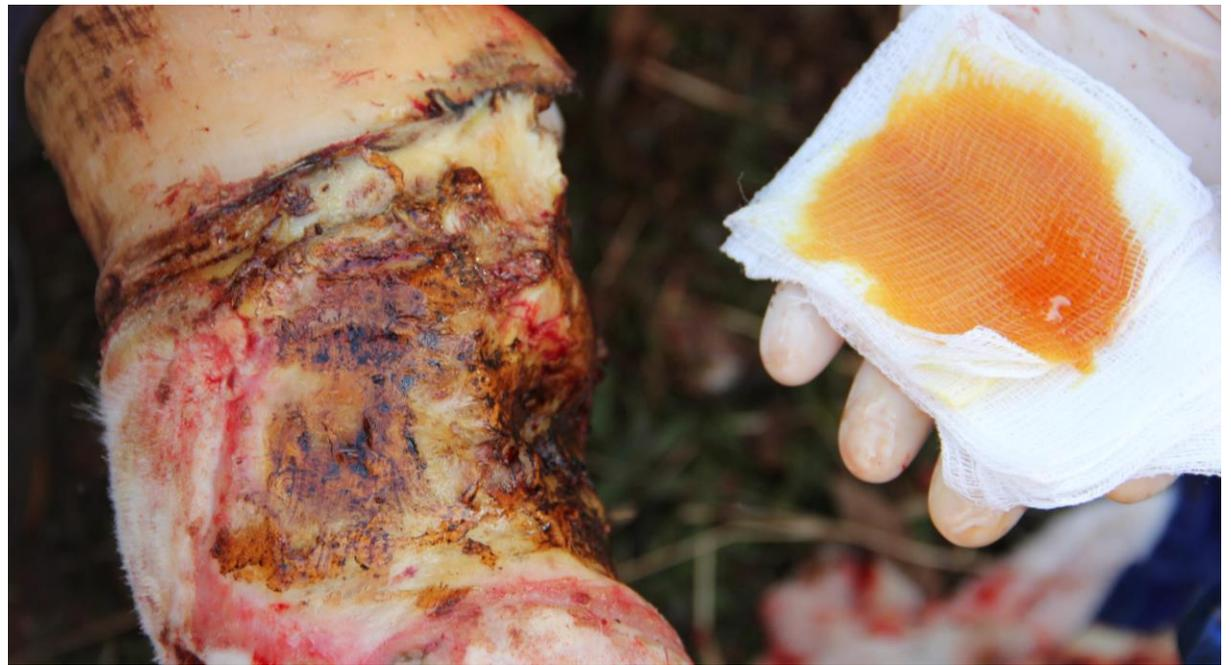

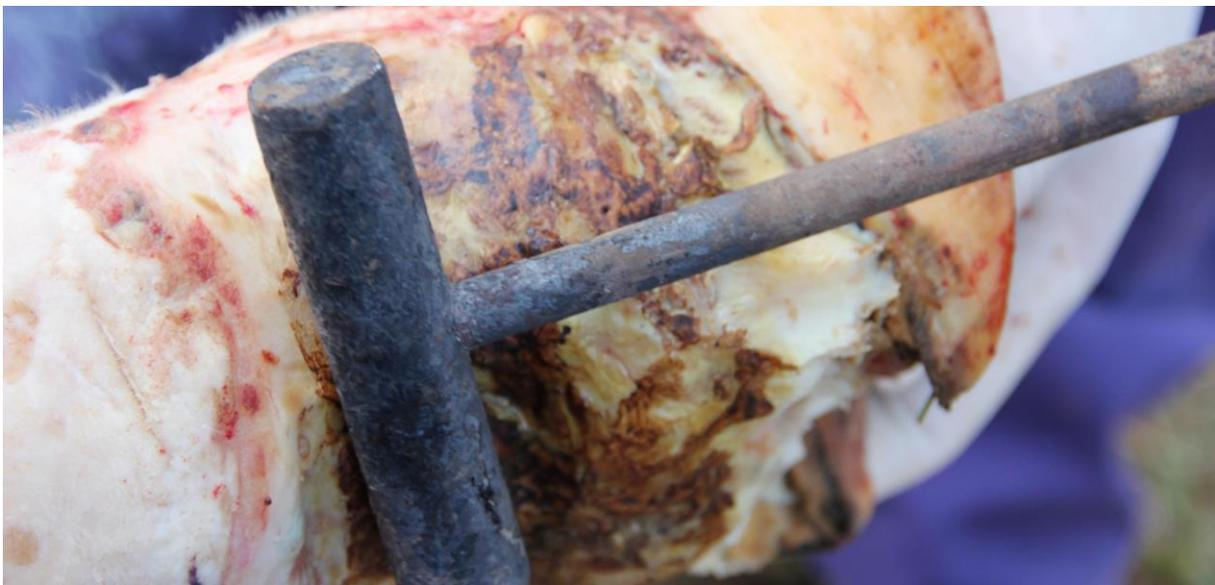

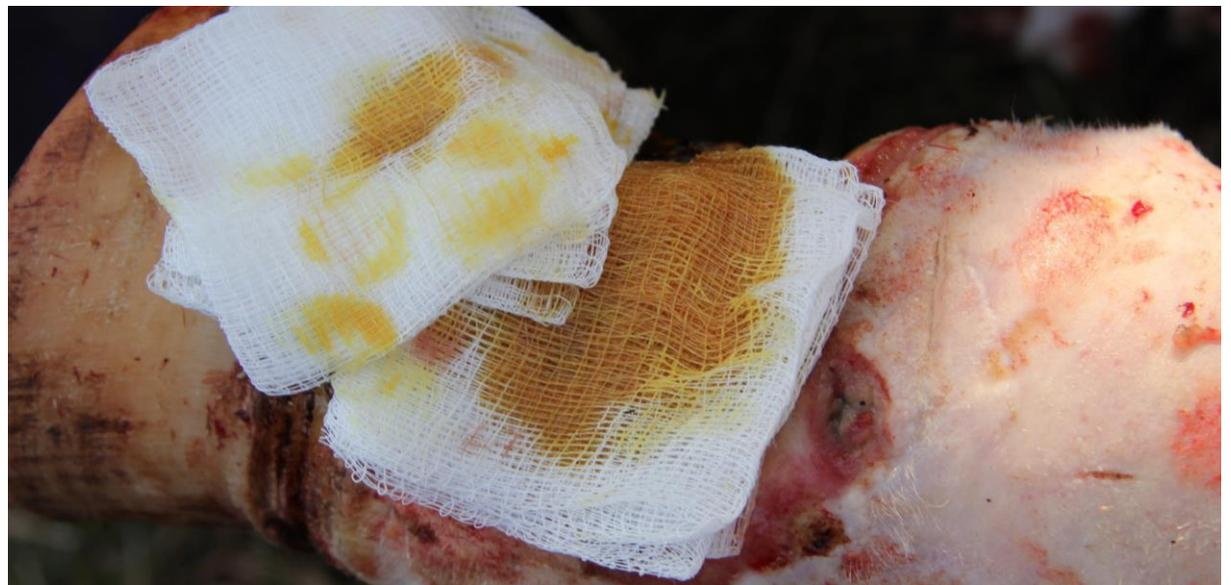

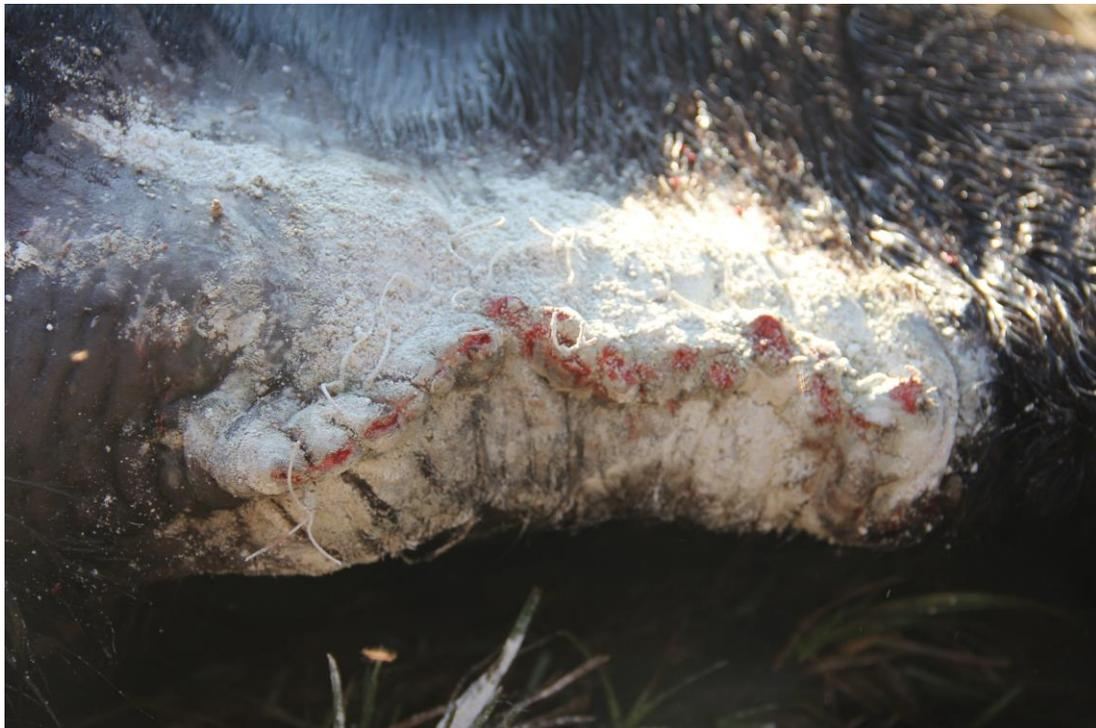

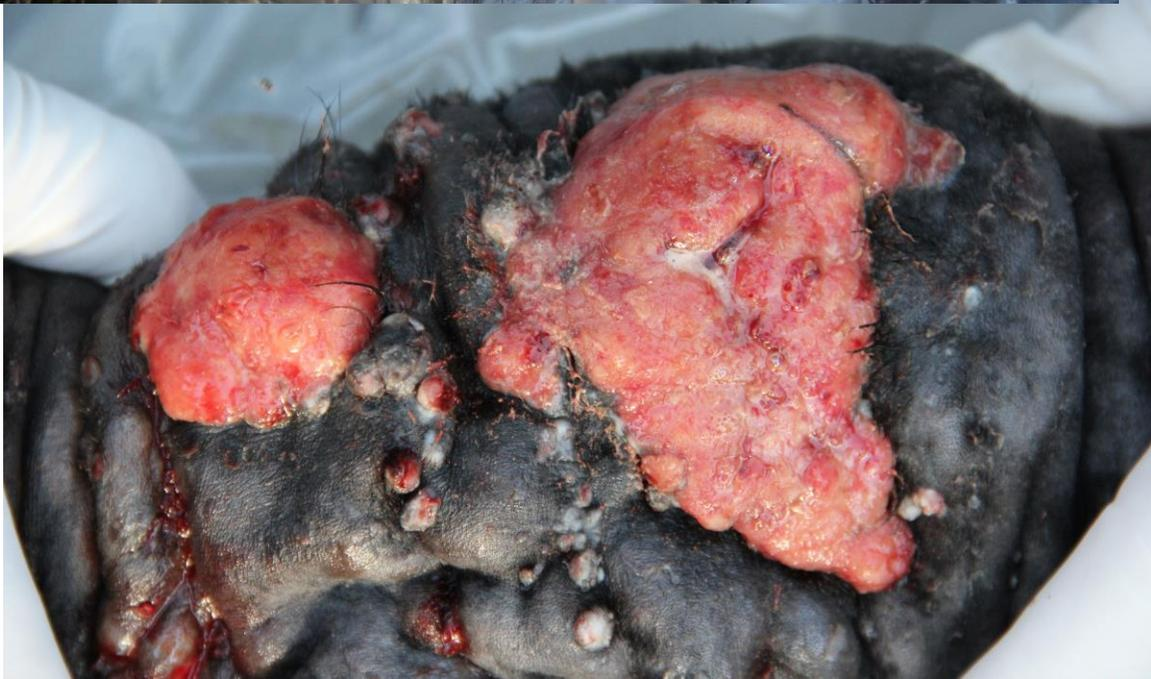

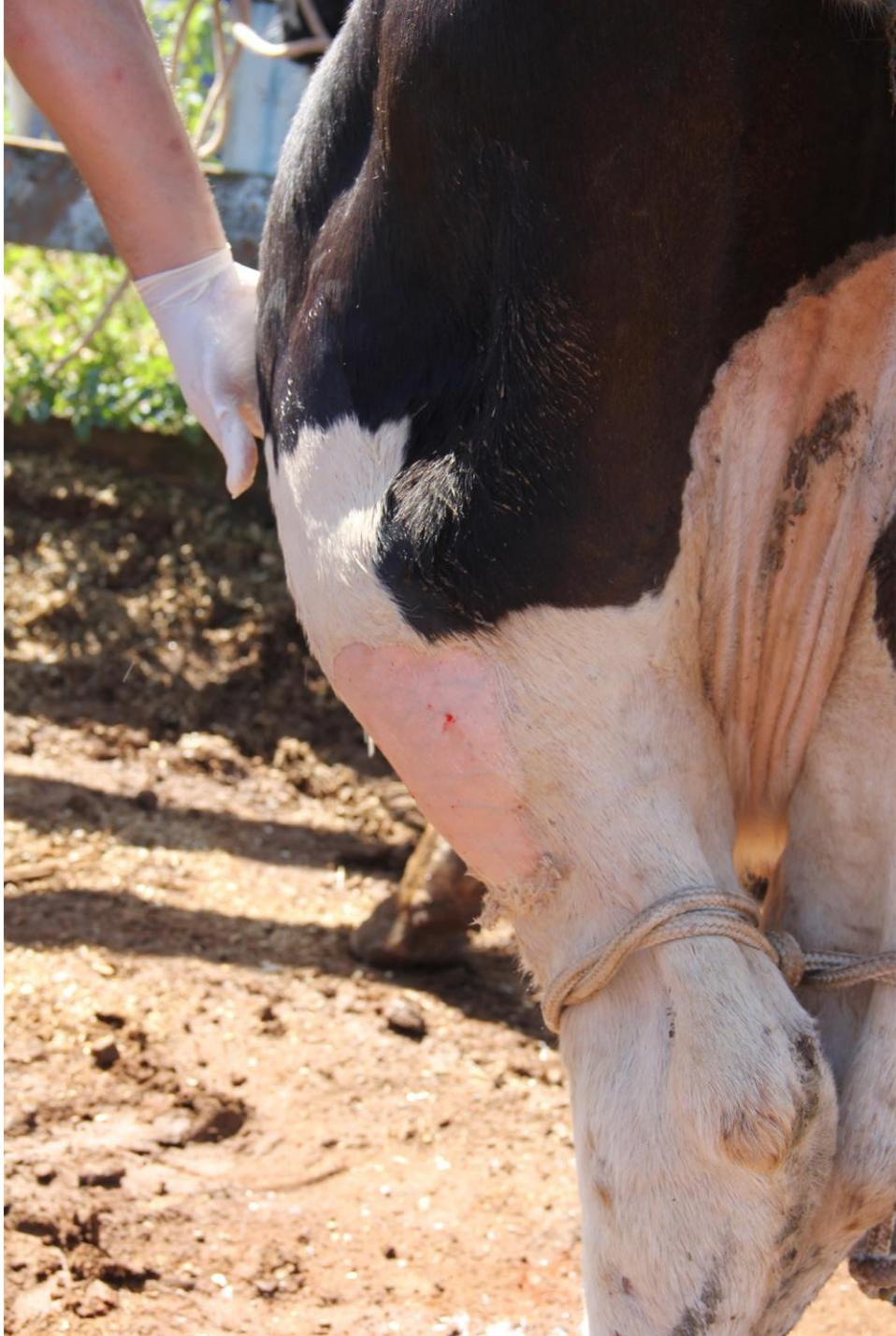

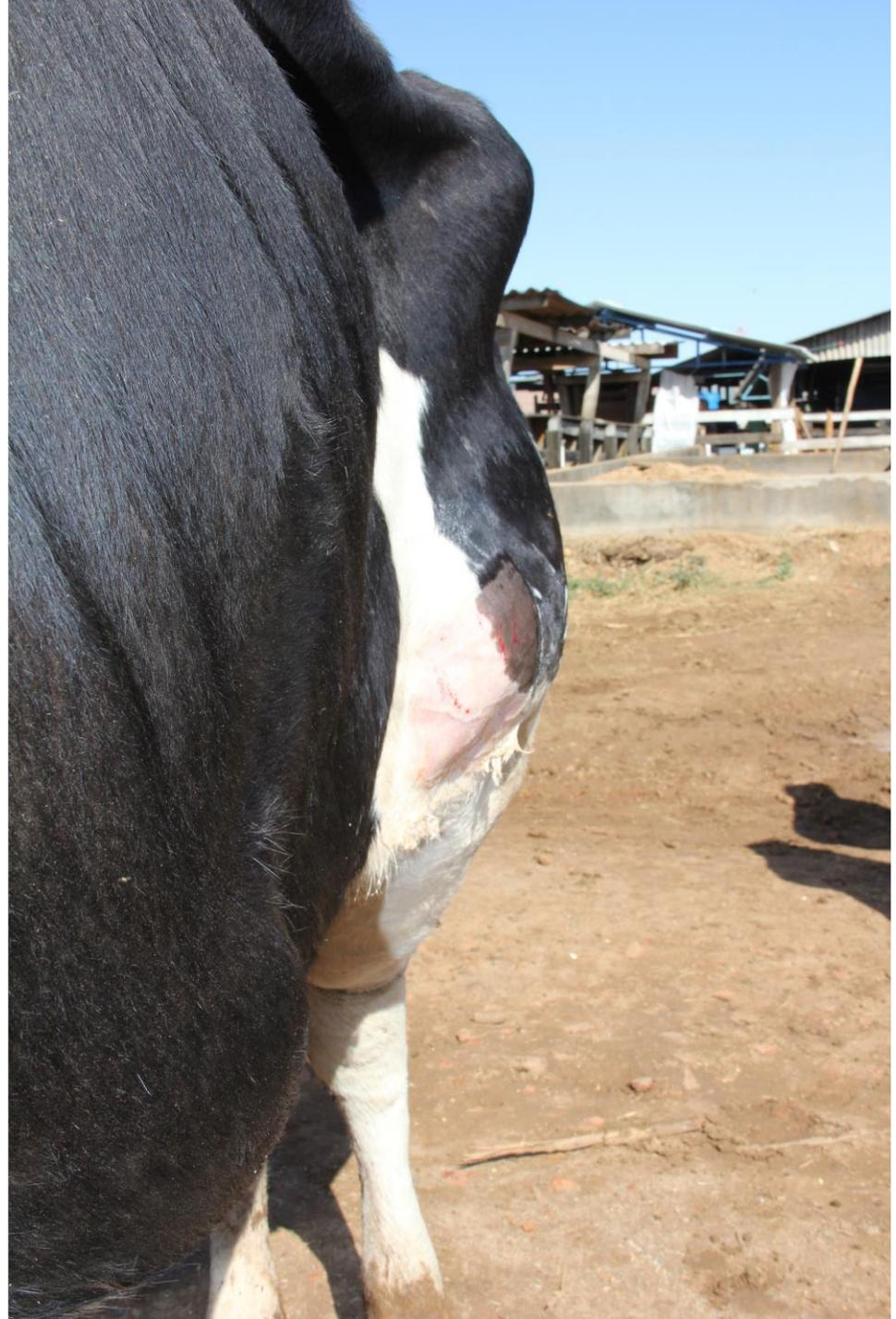

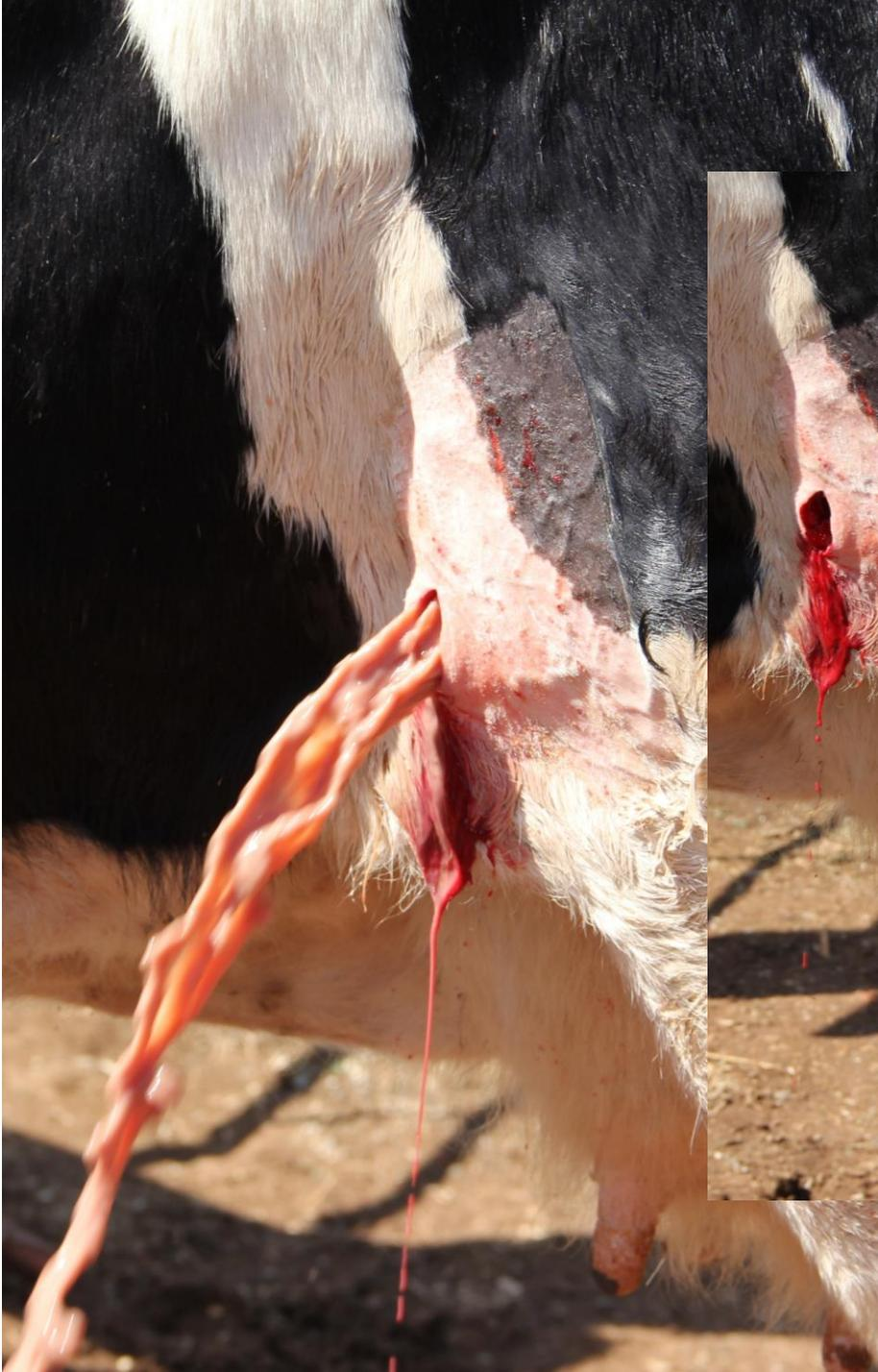

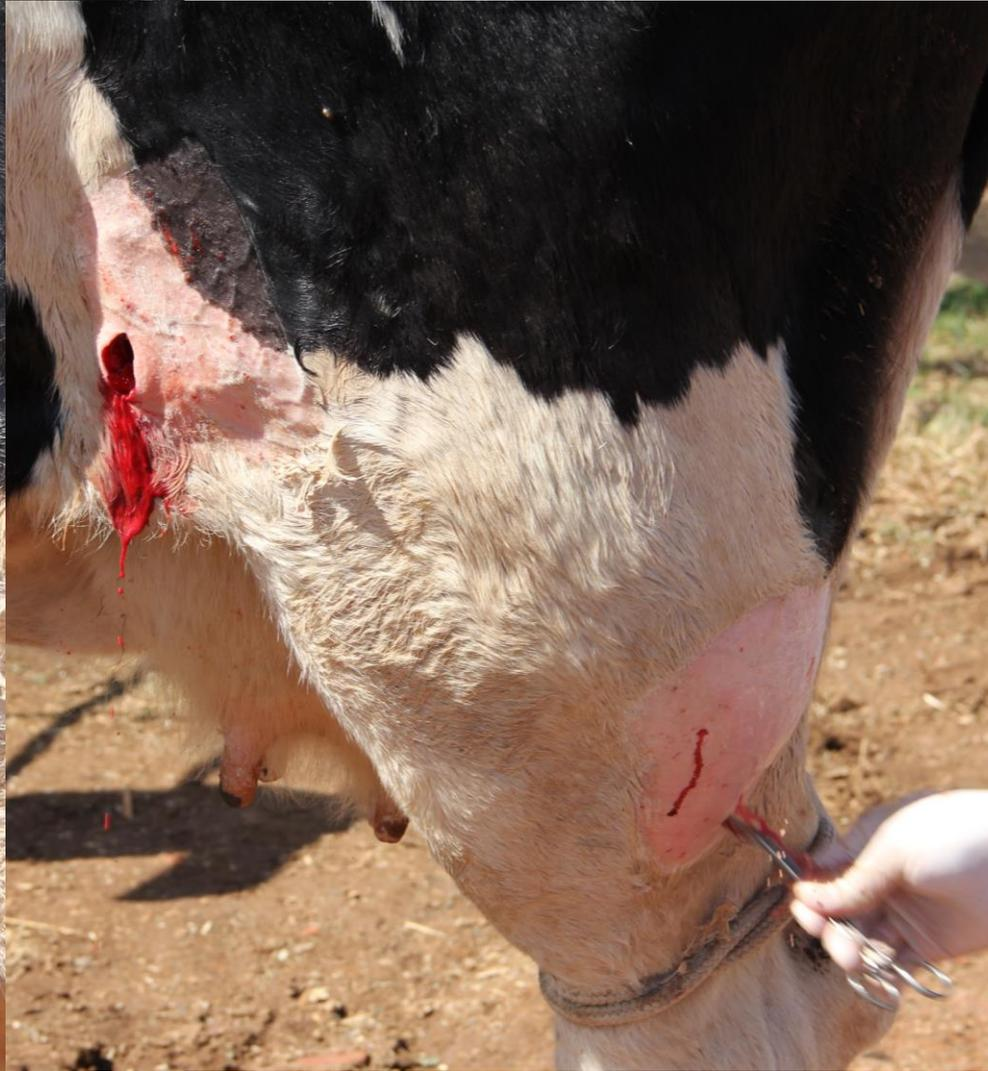

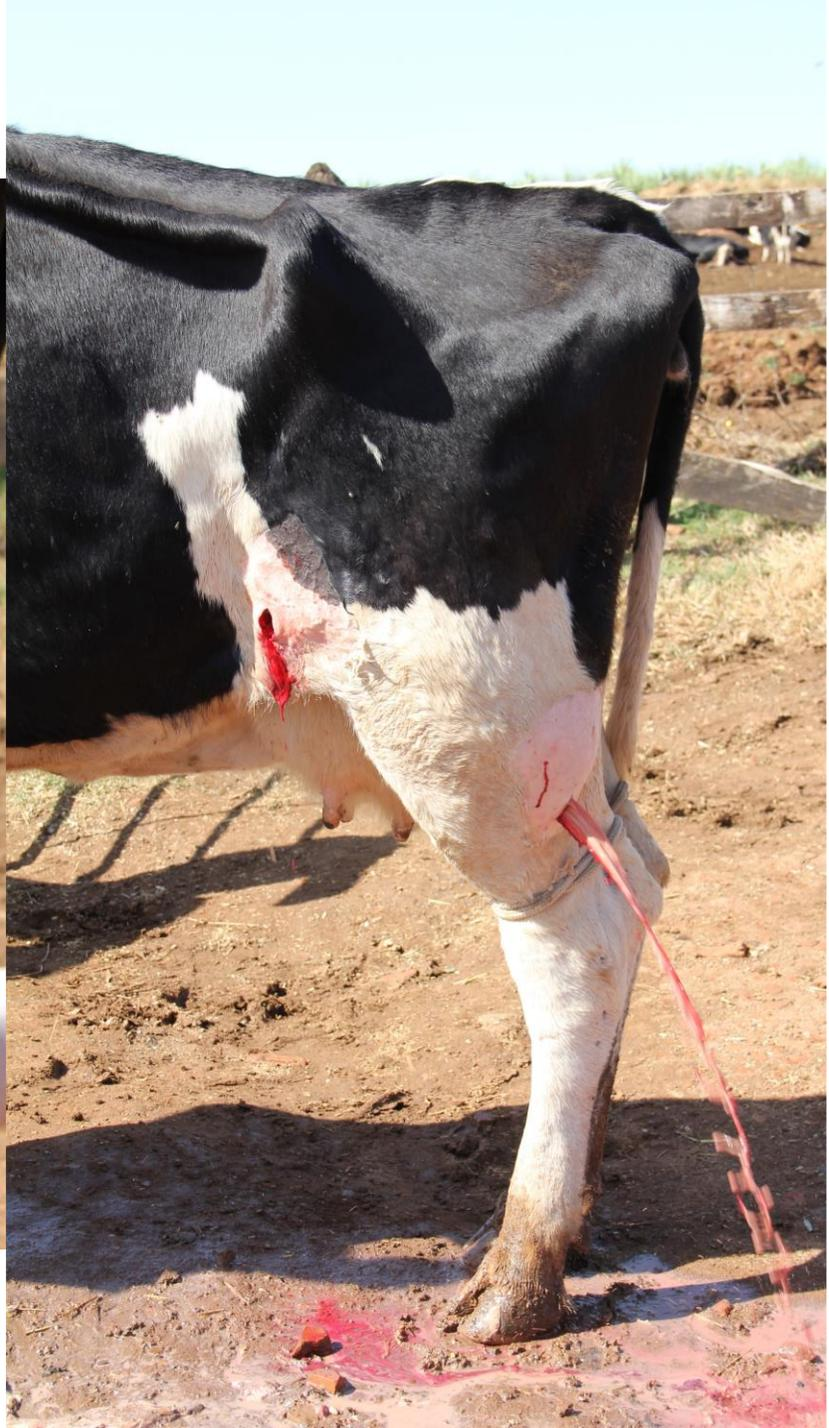

Neofomações em pálpebras e globo ocular







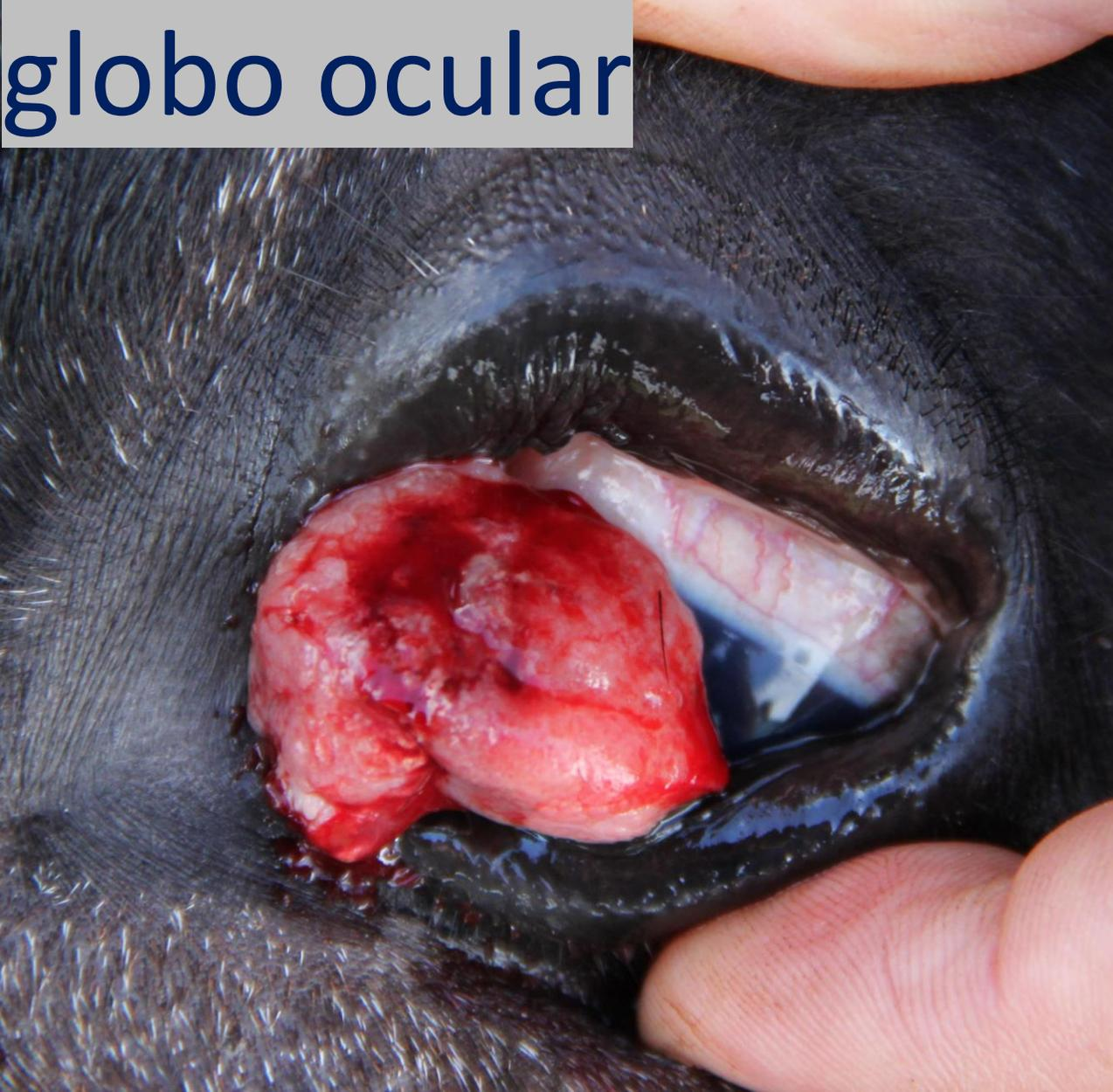

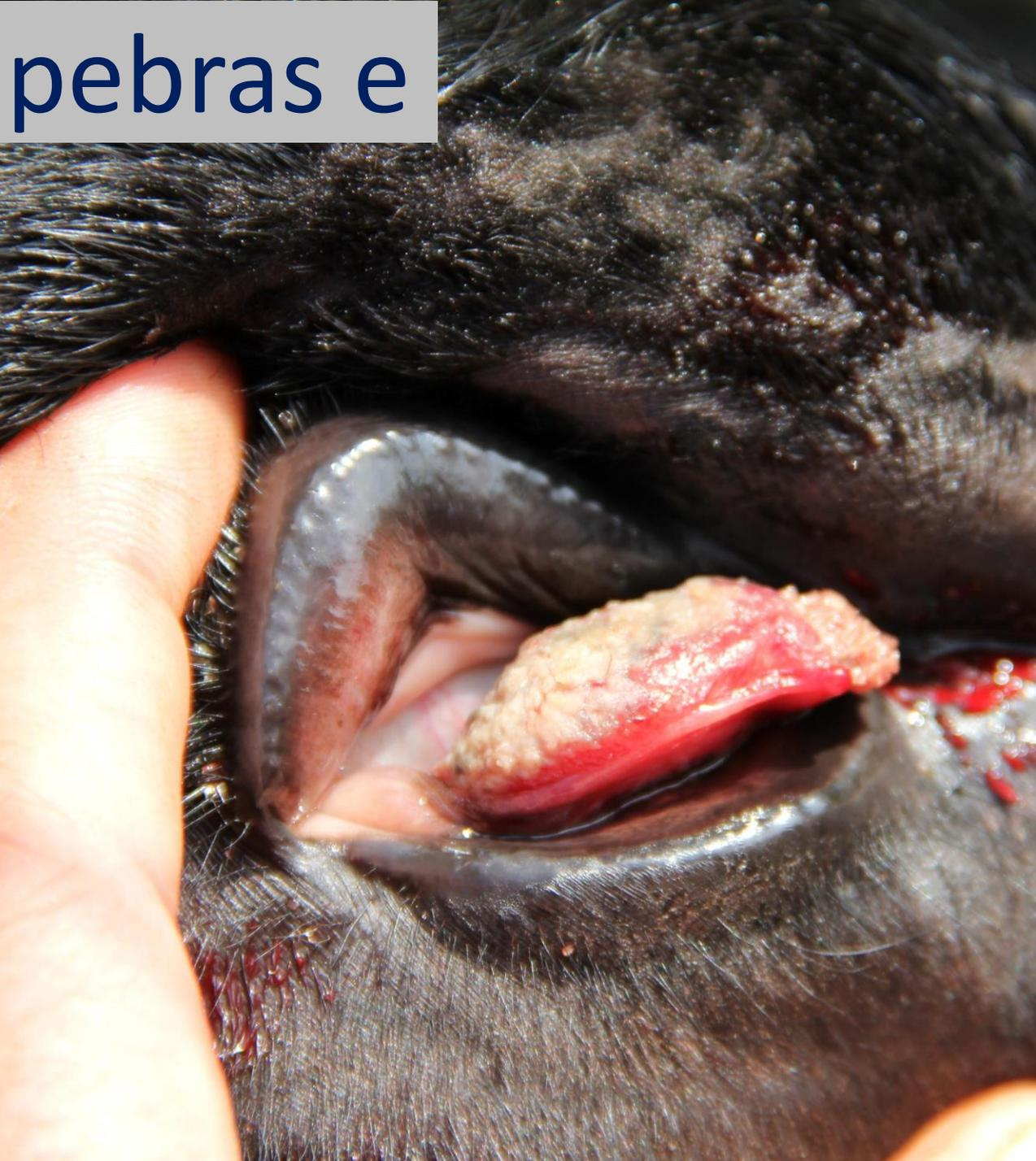

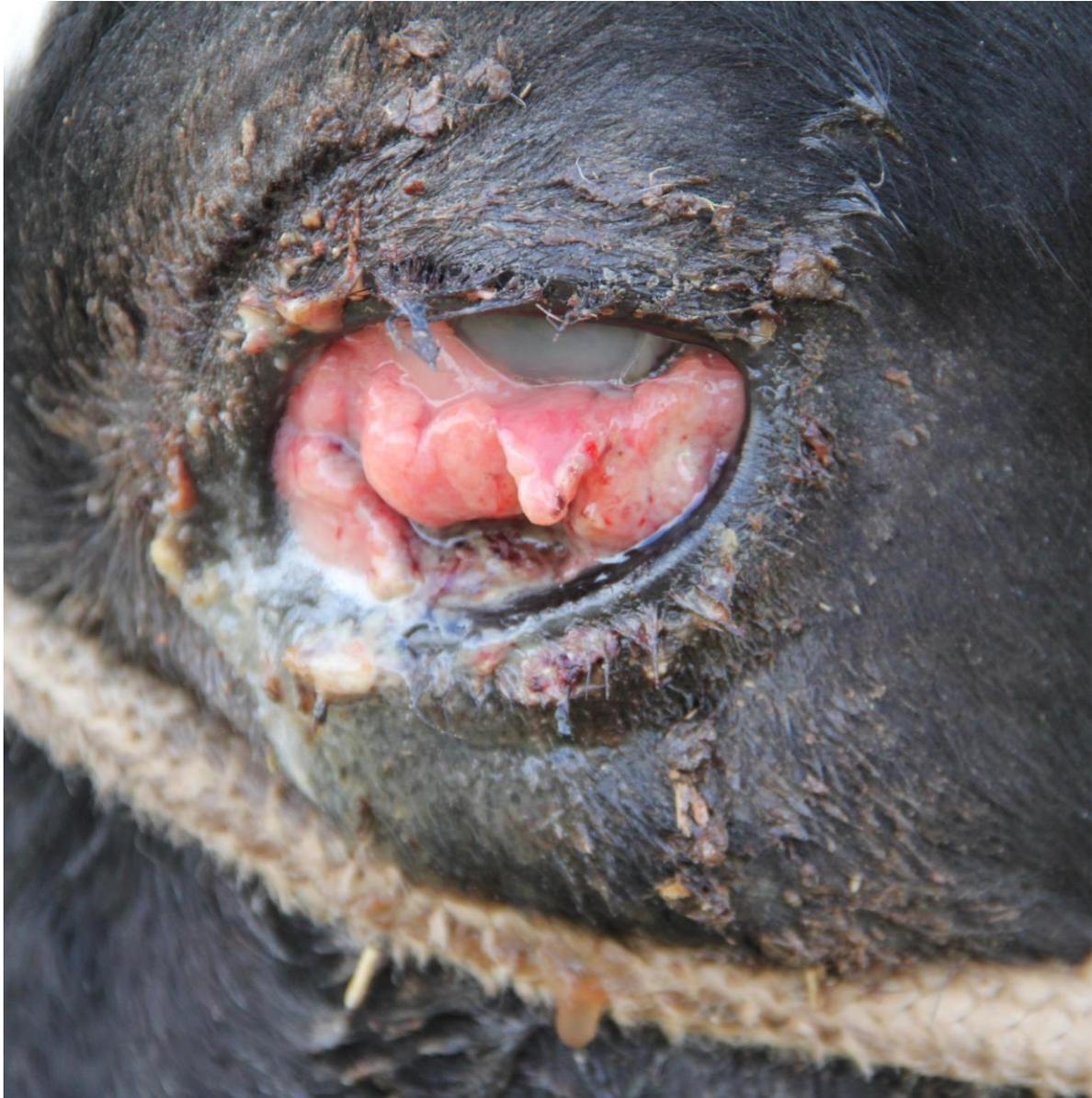

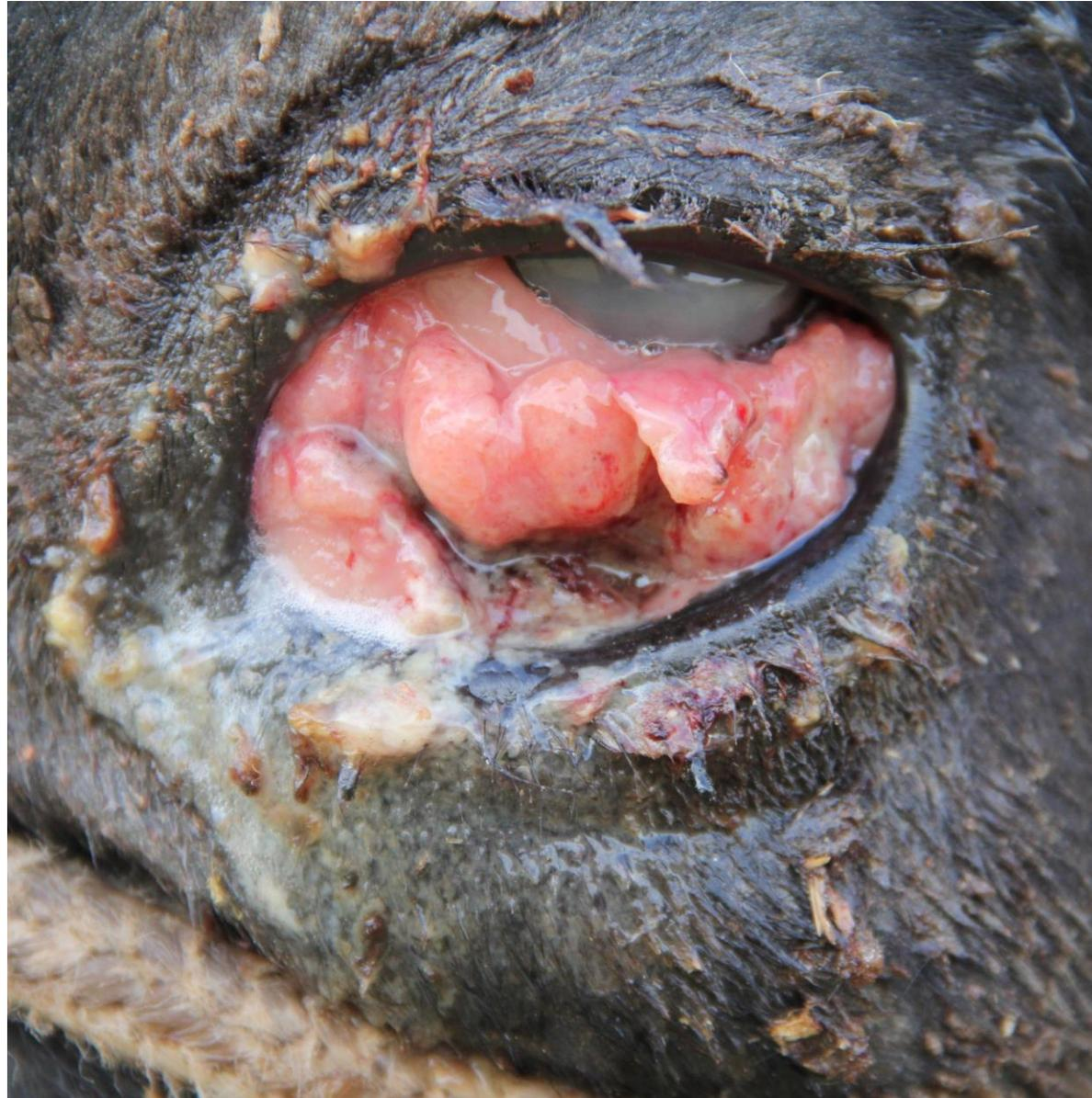

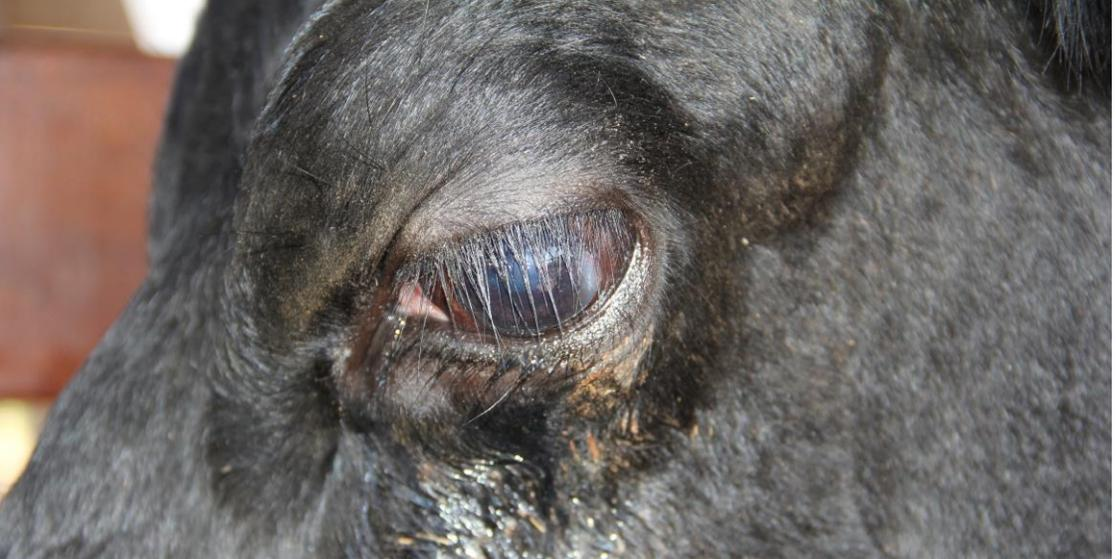

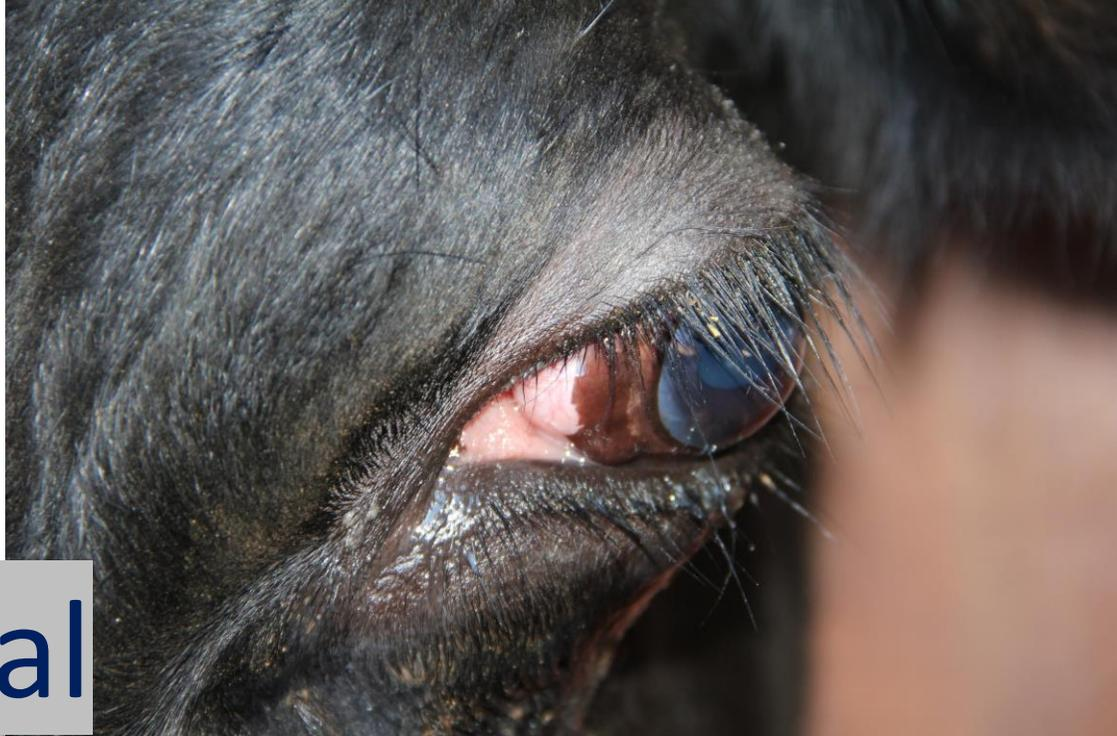

Diagnóstico diferencial







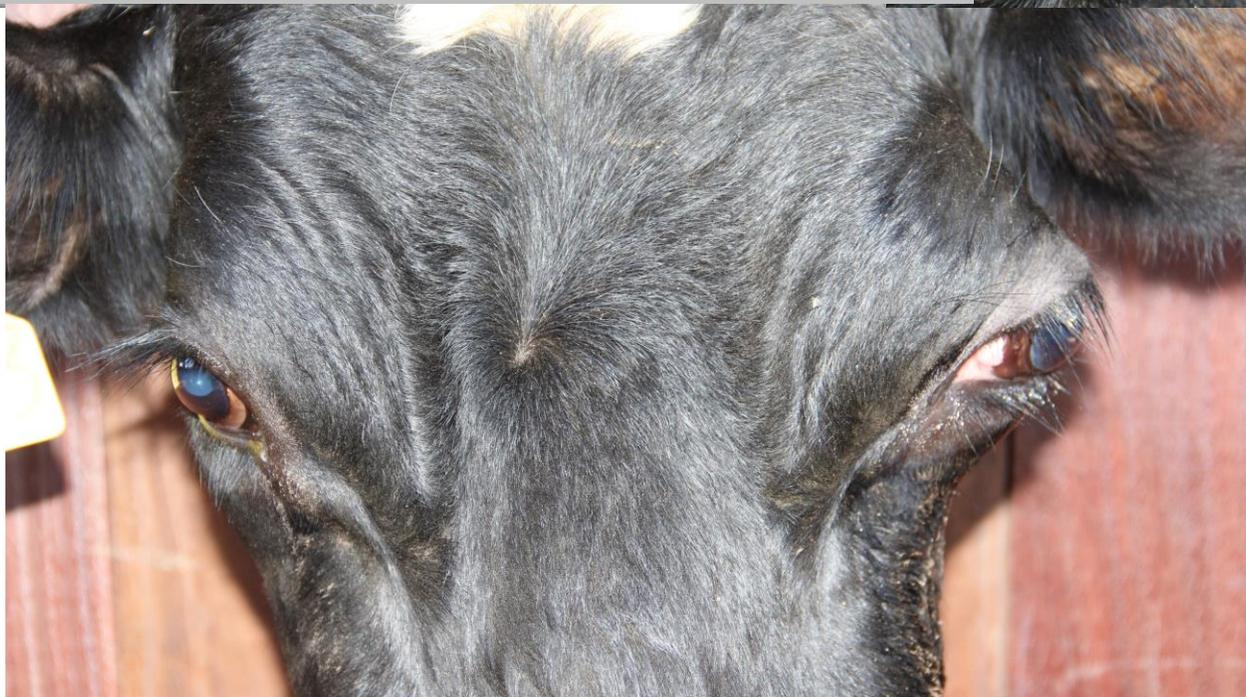

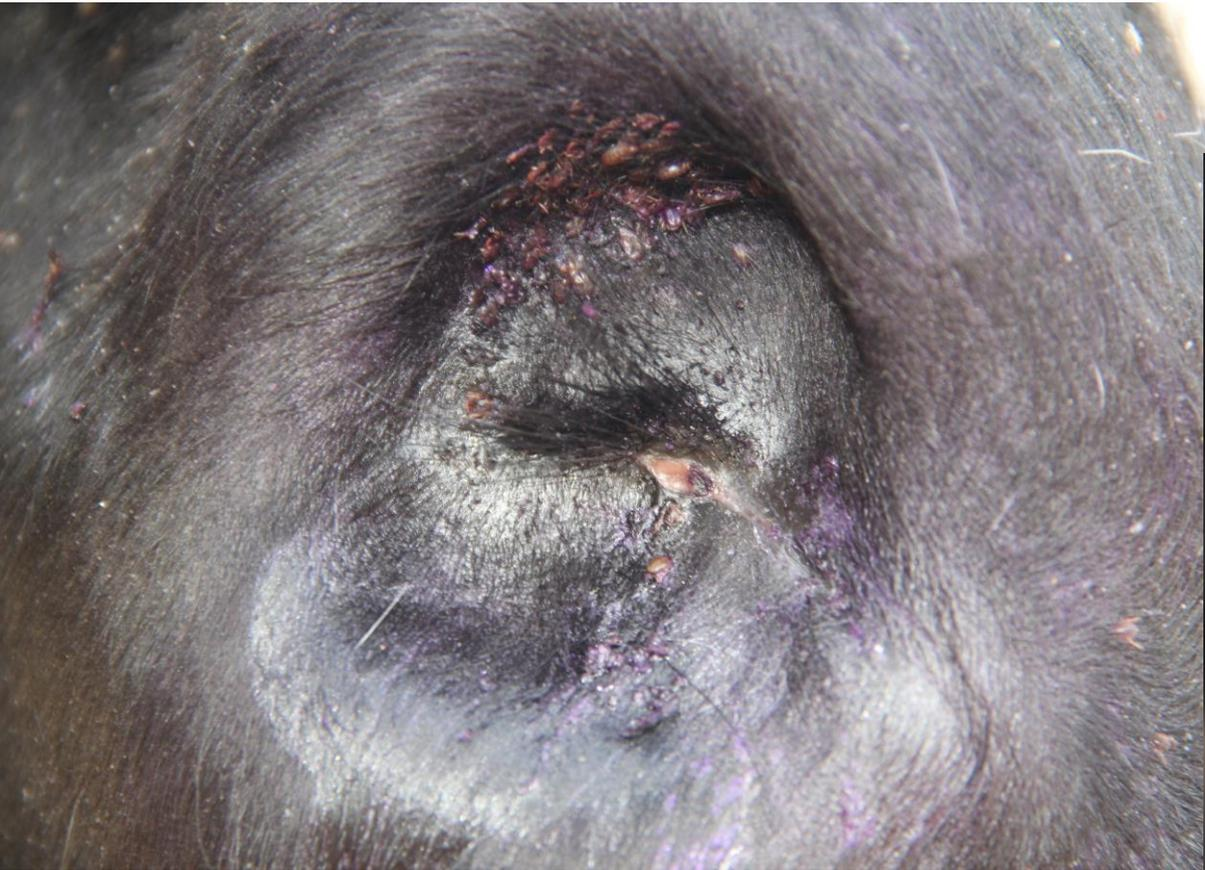

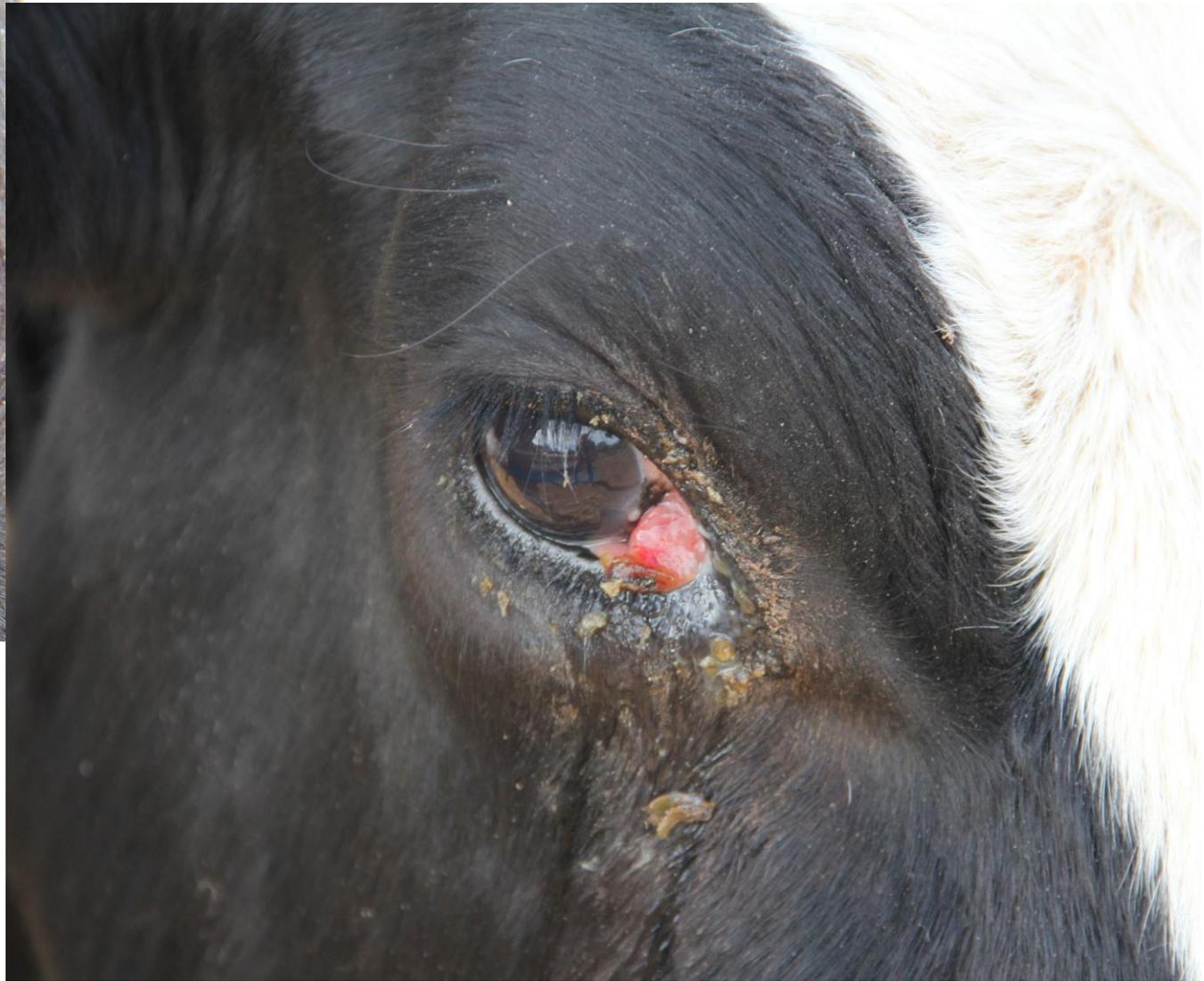

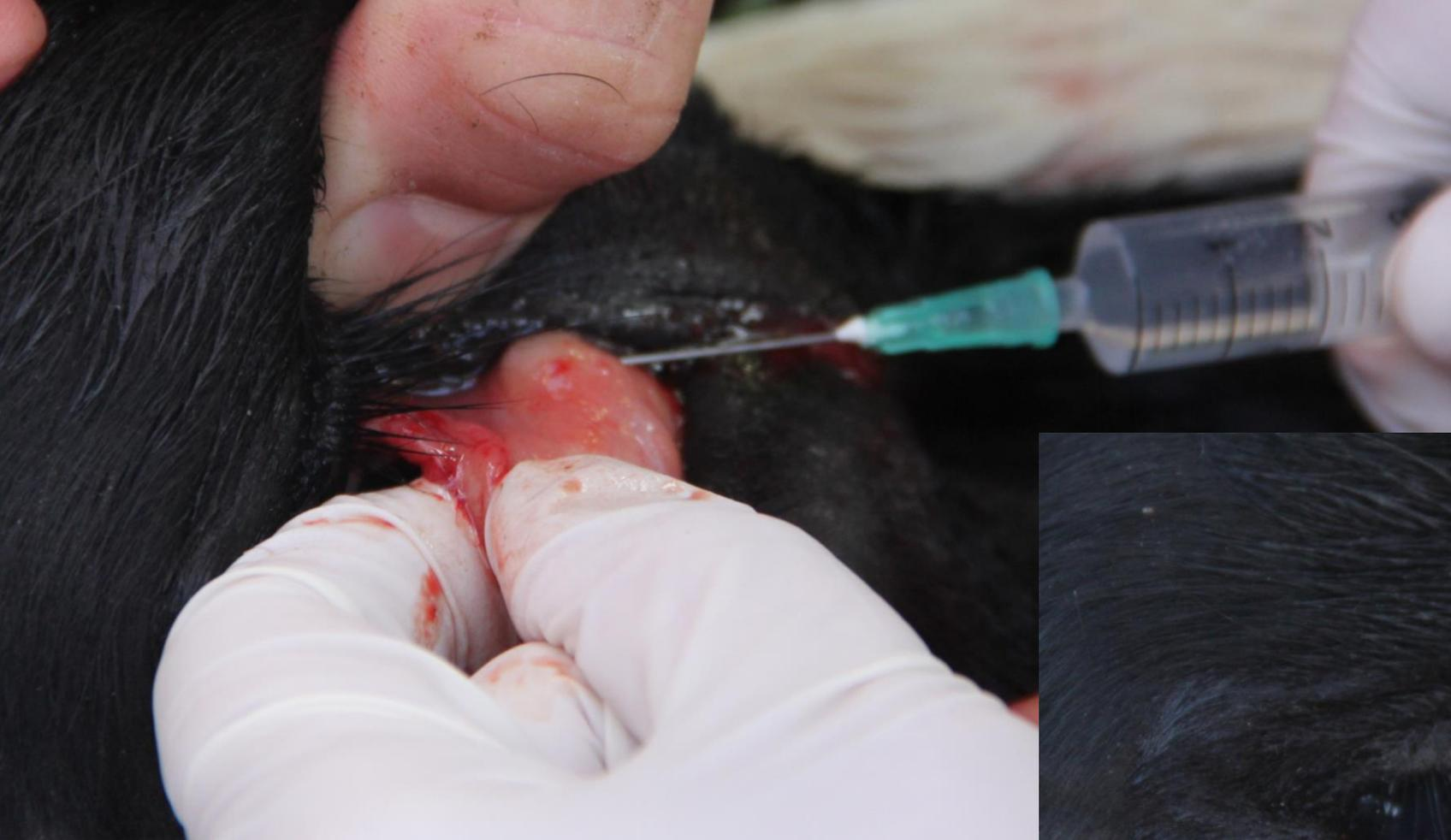

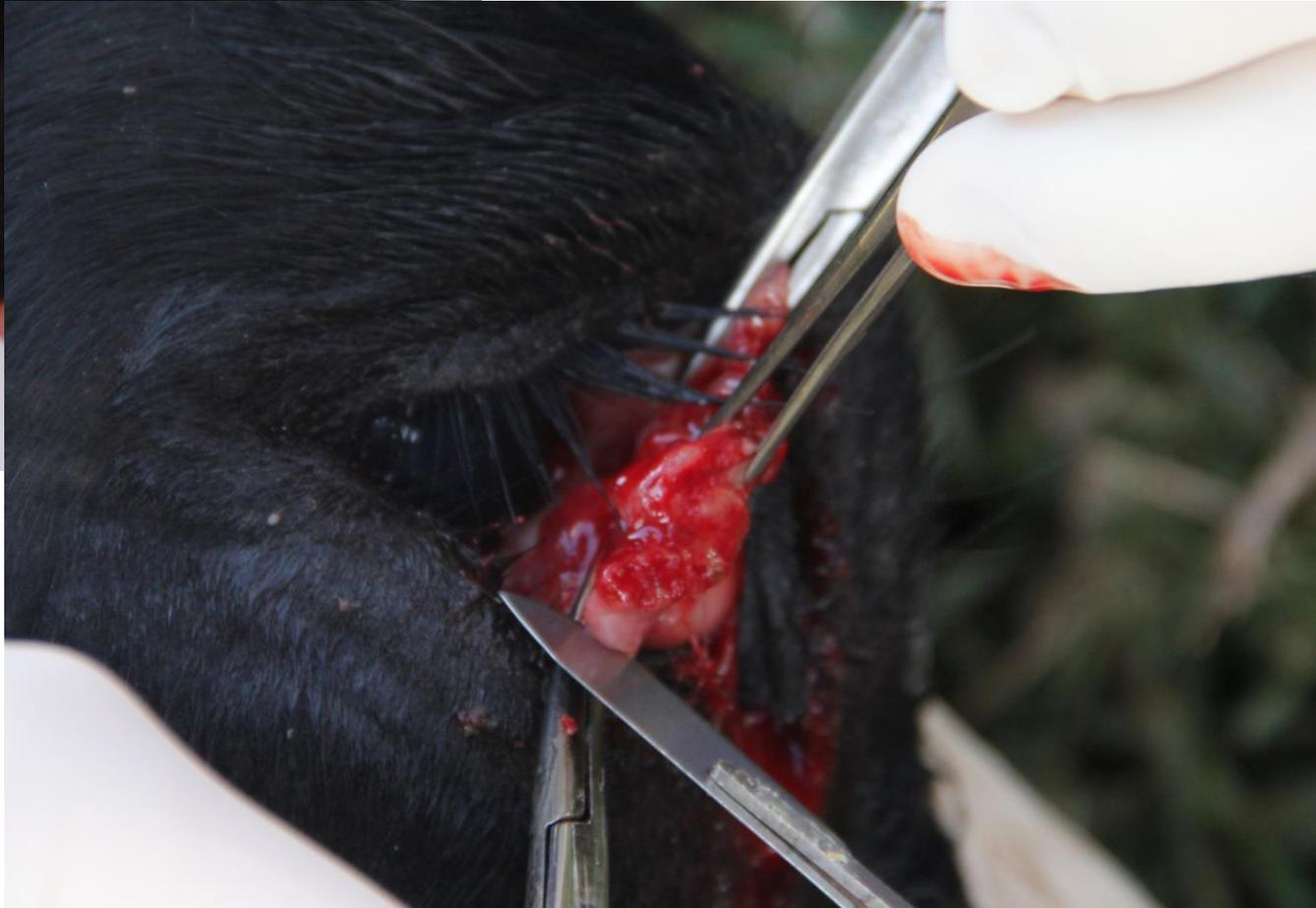

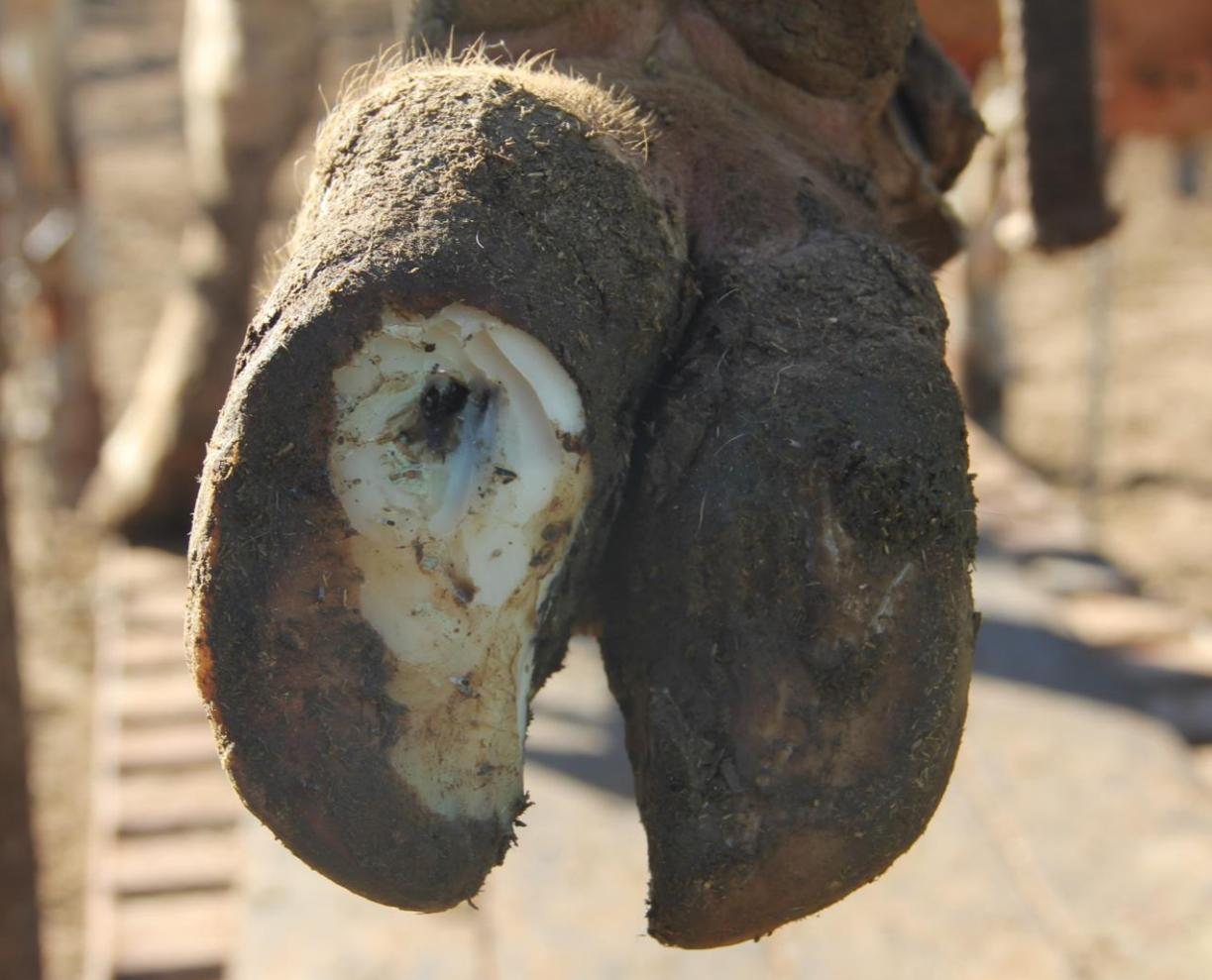

Afecções em dígitos

































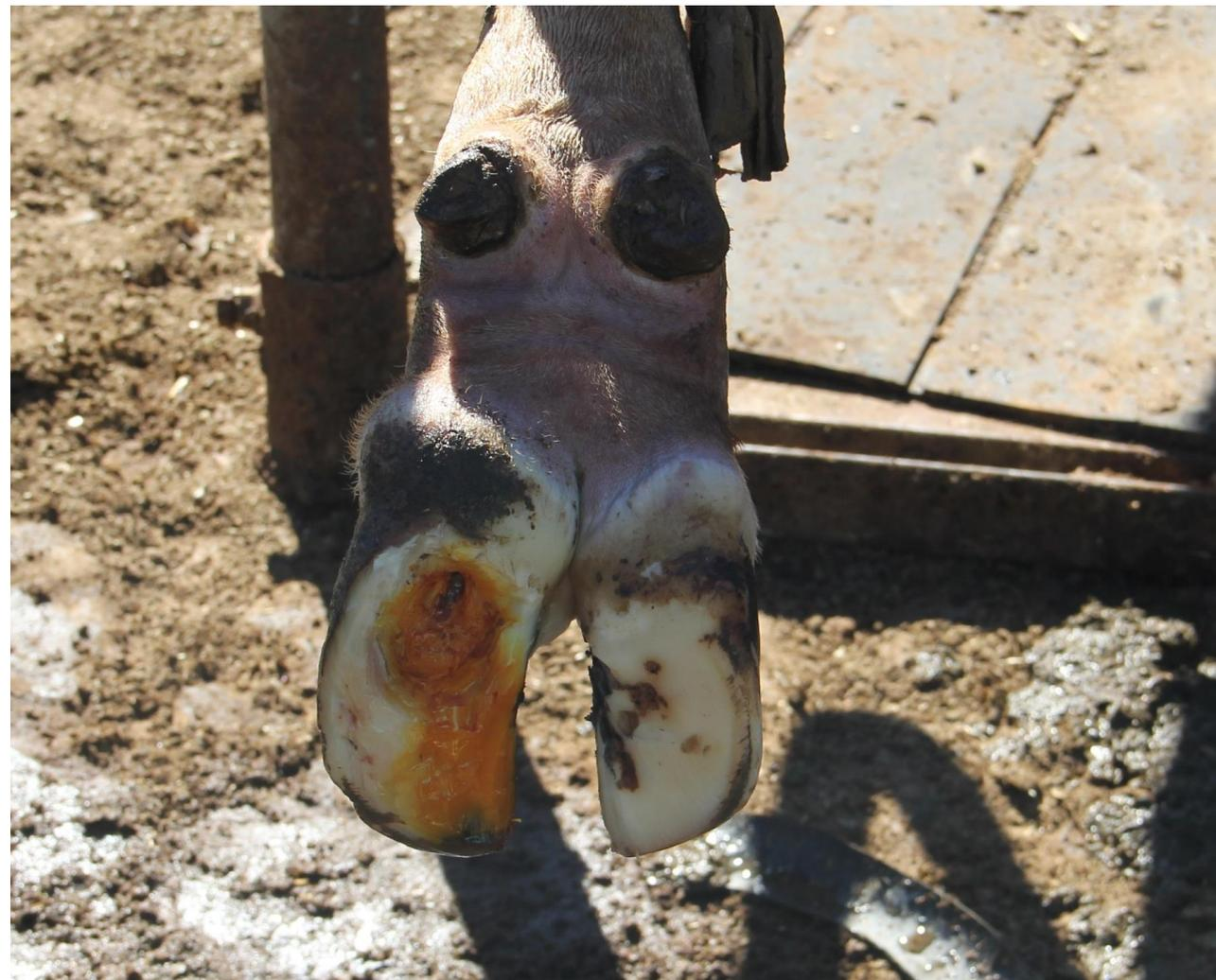

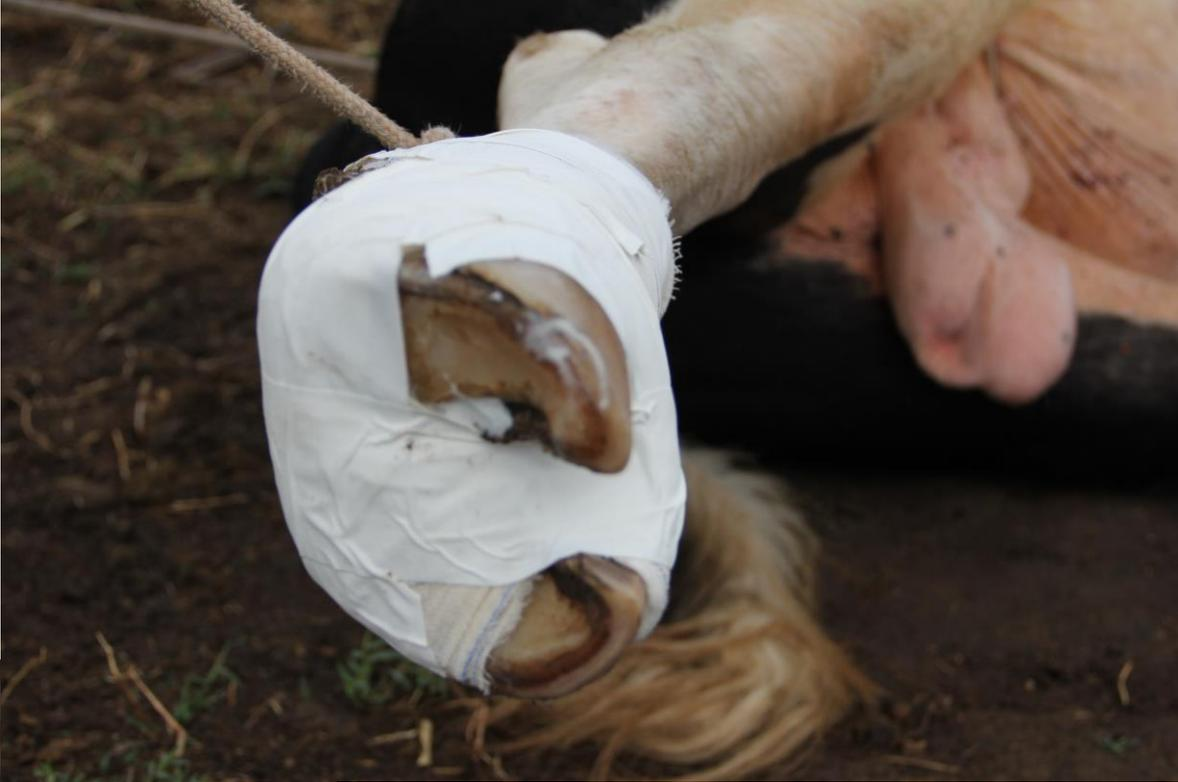

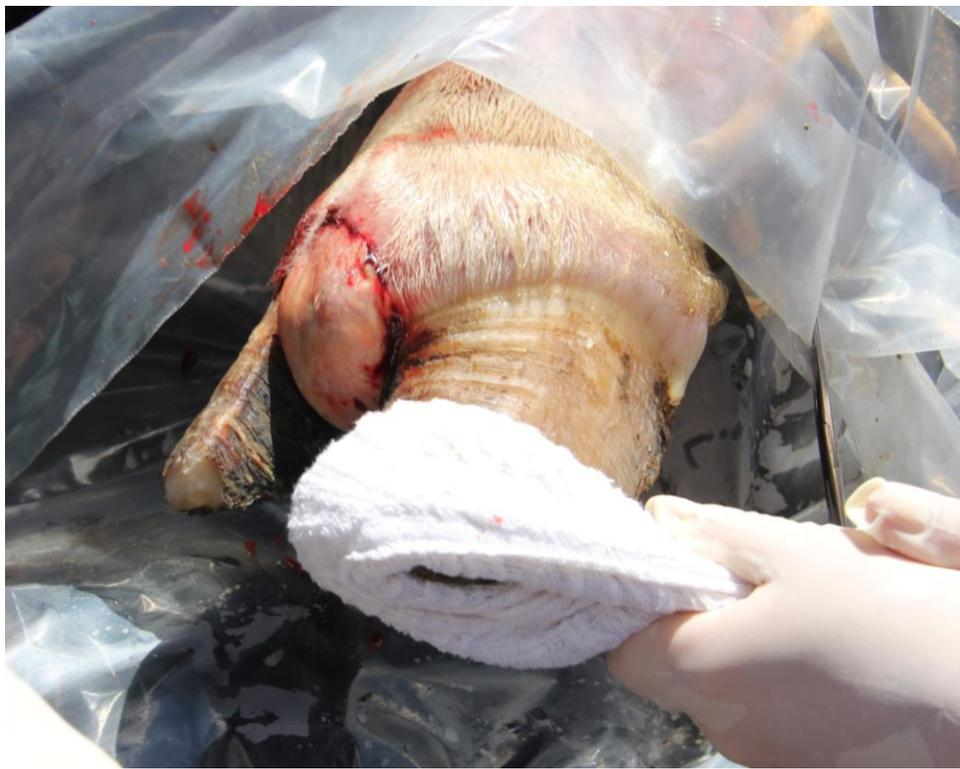

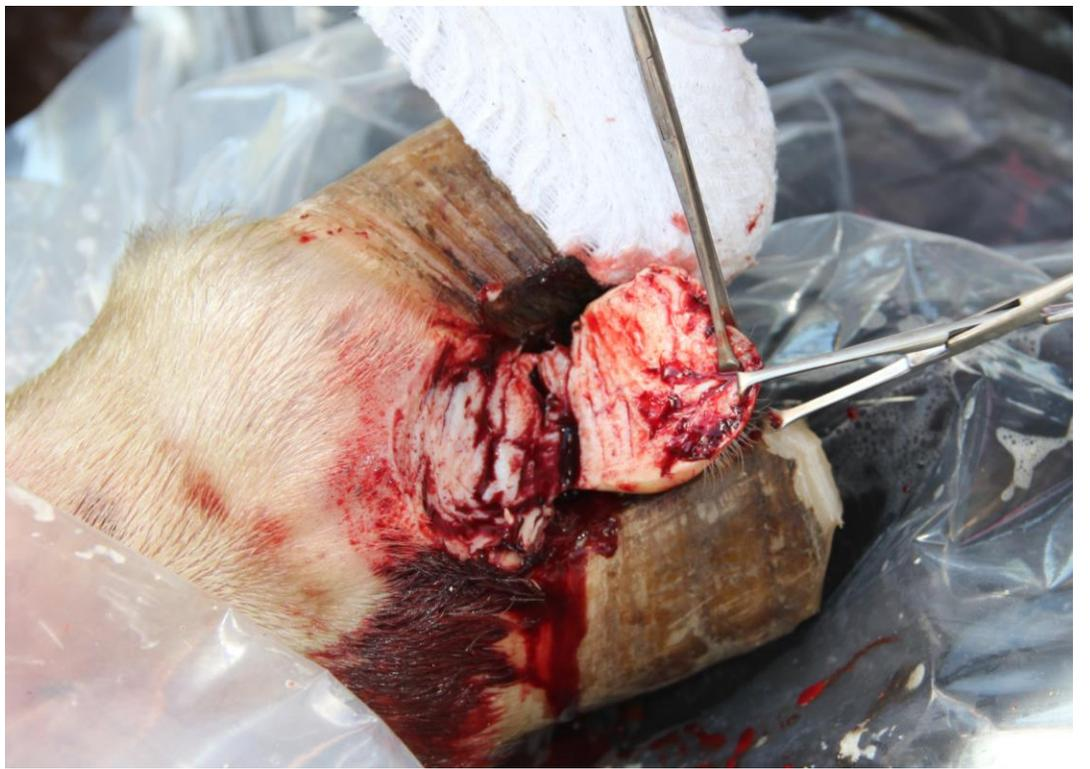

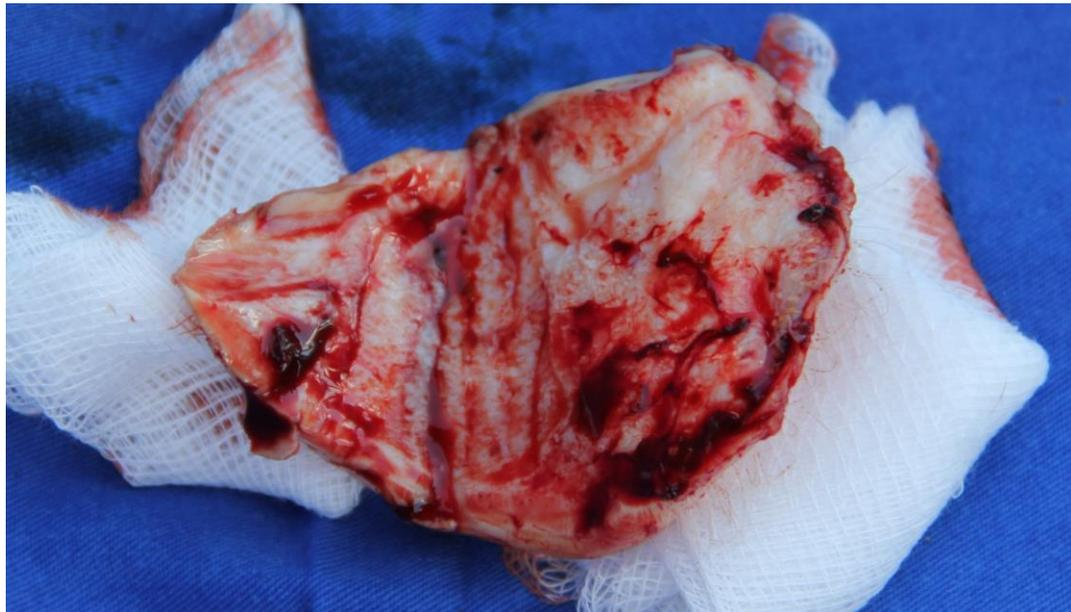

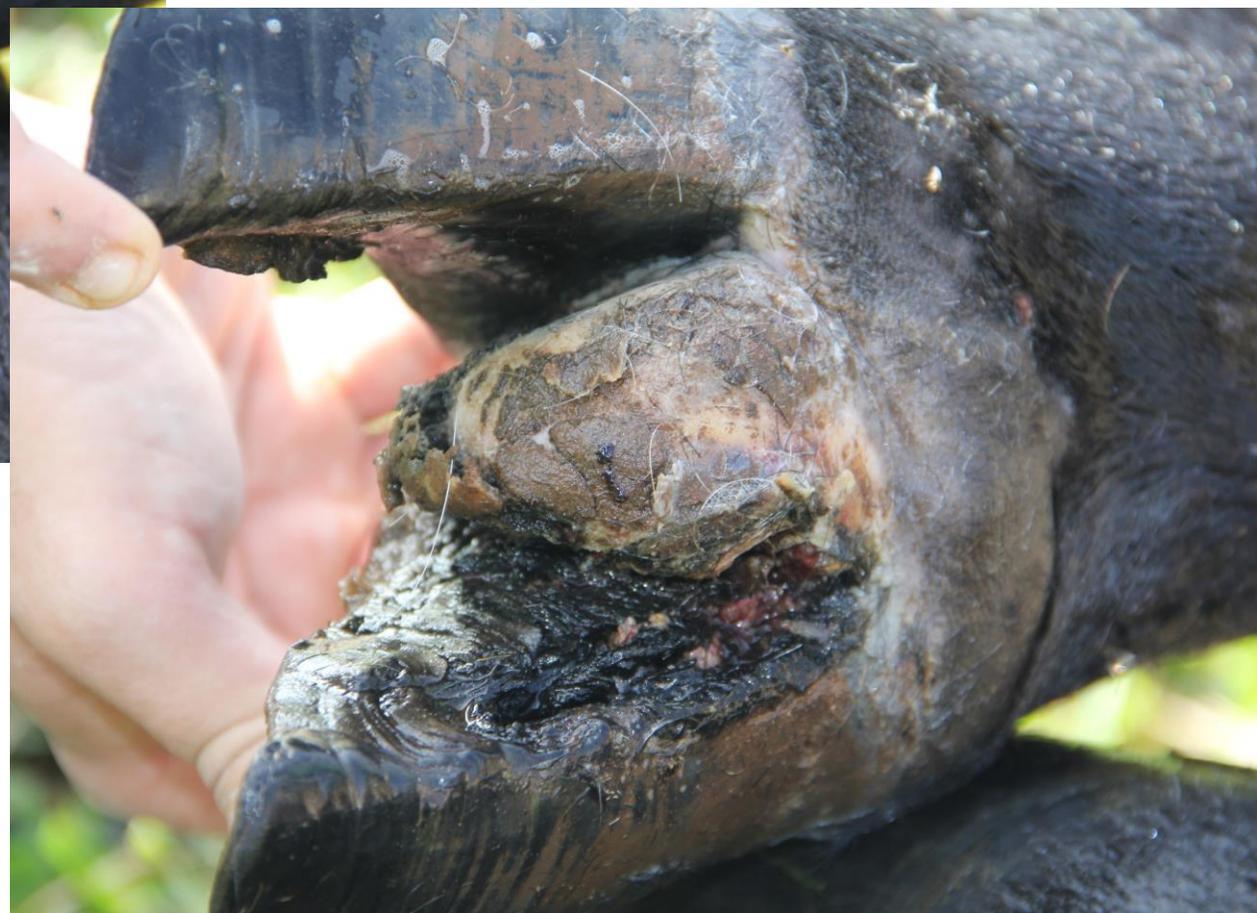

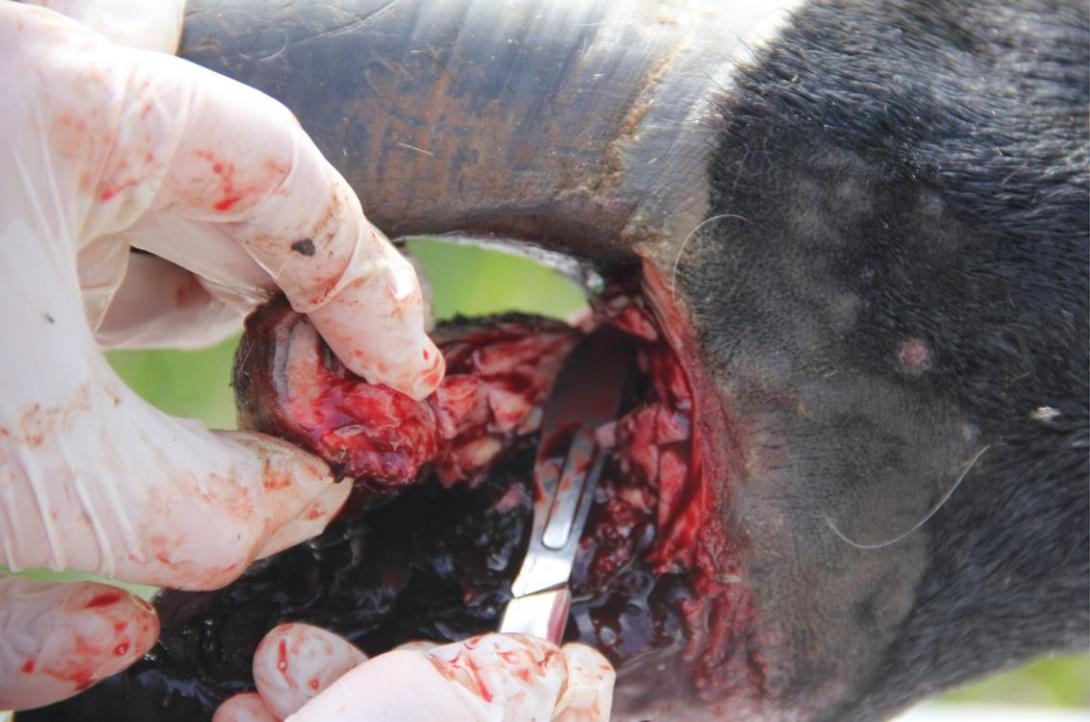

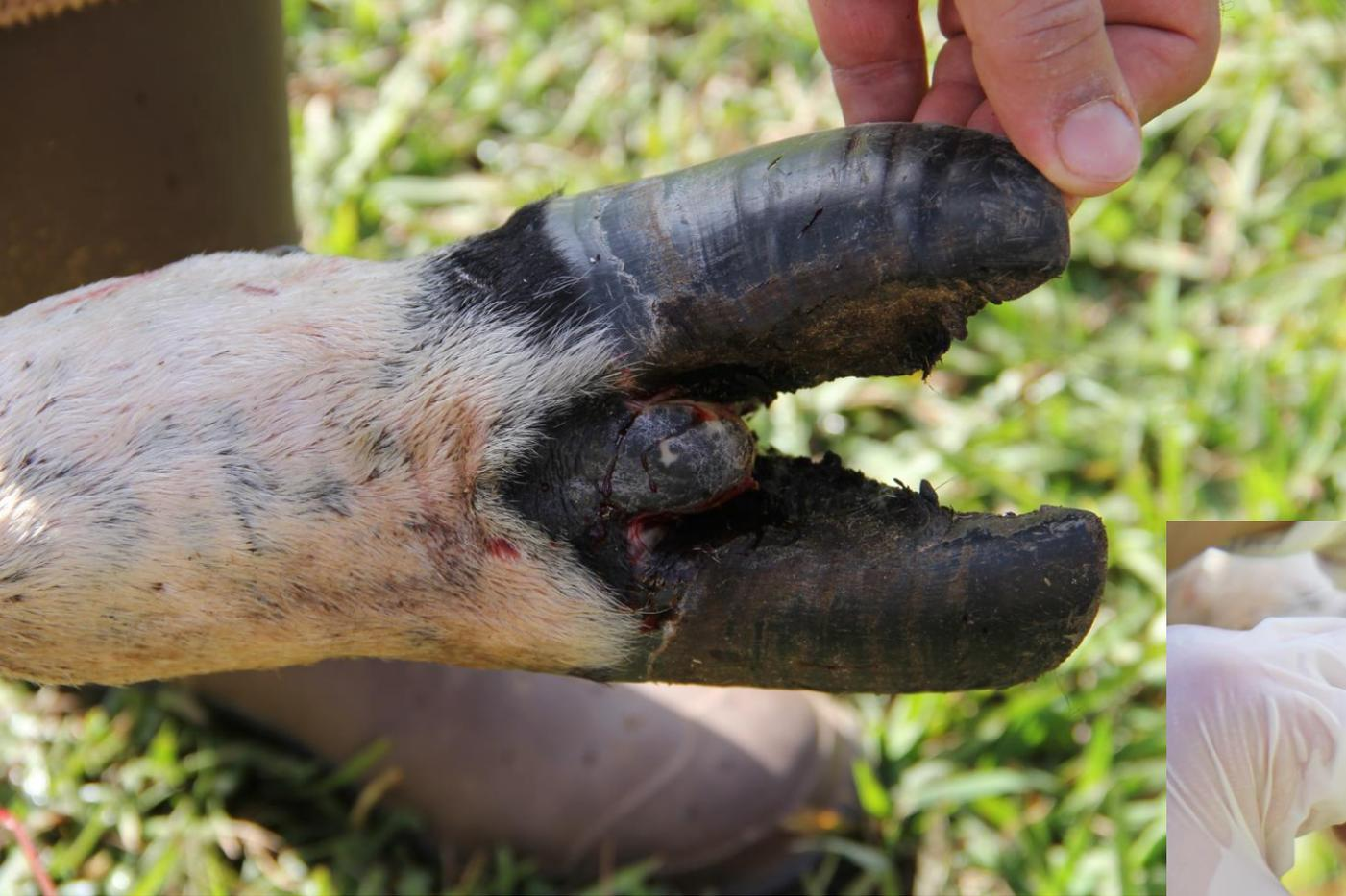

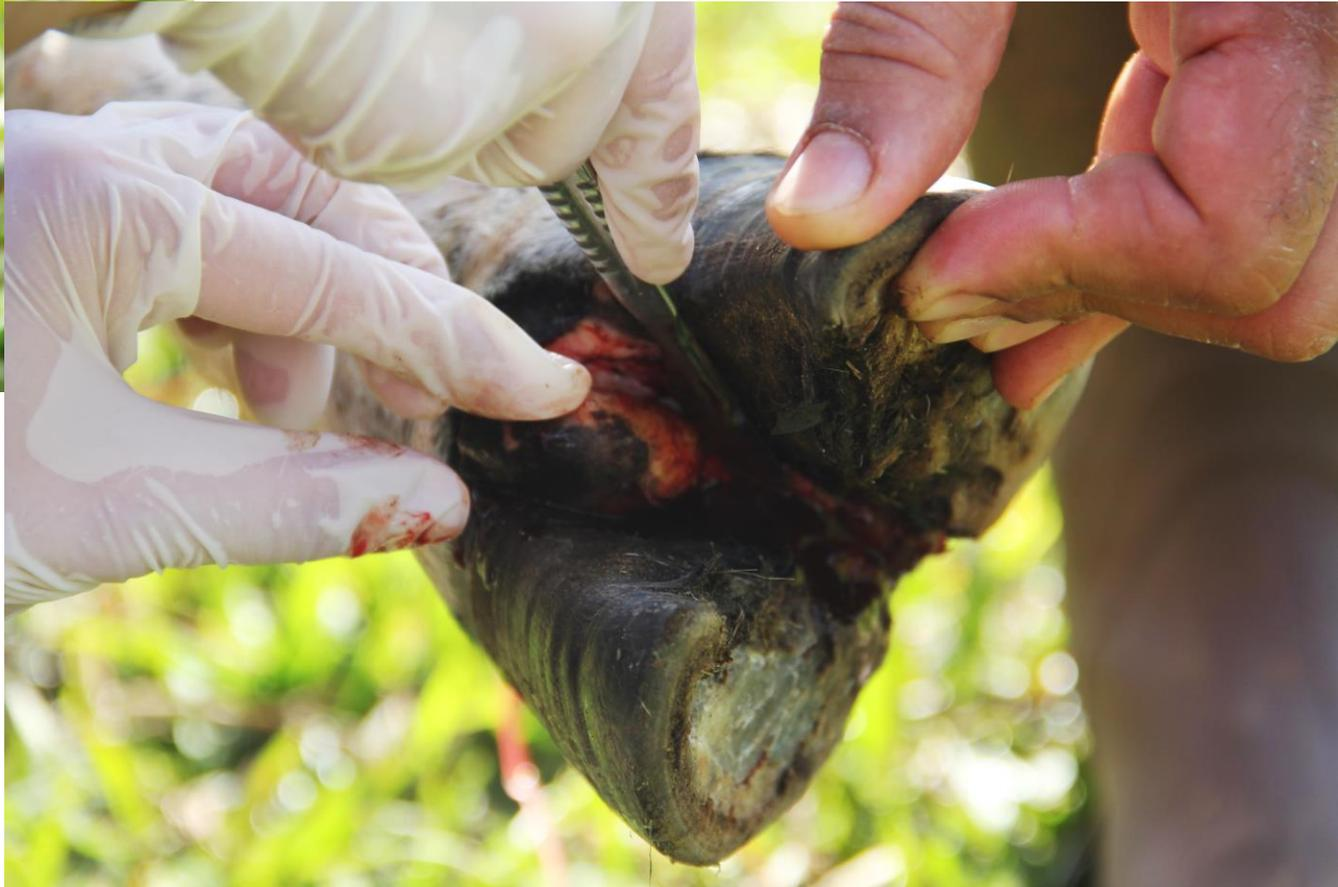

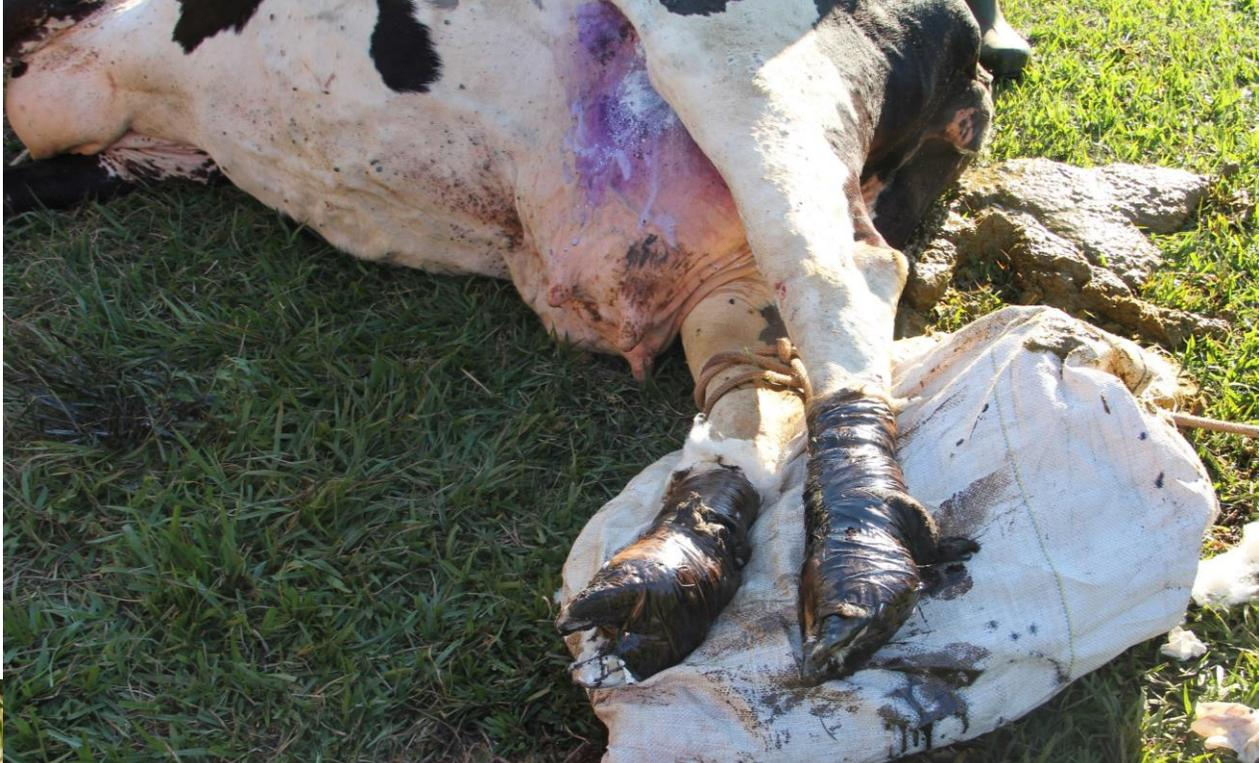

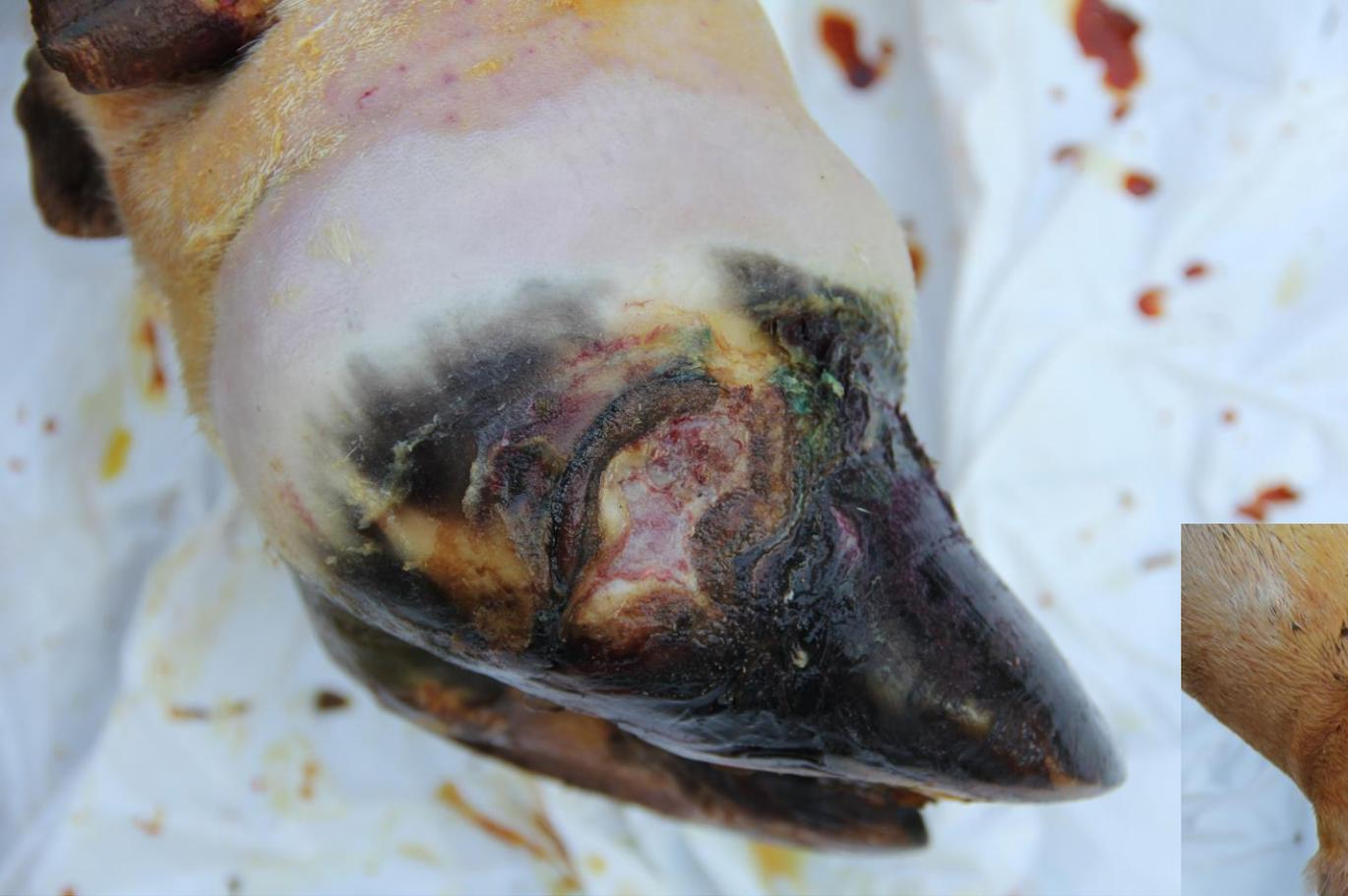

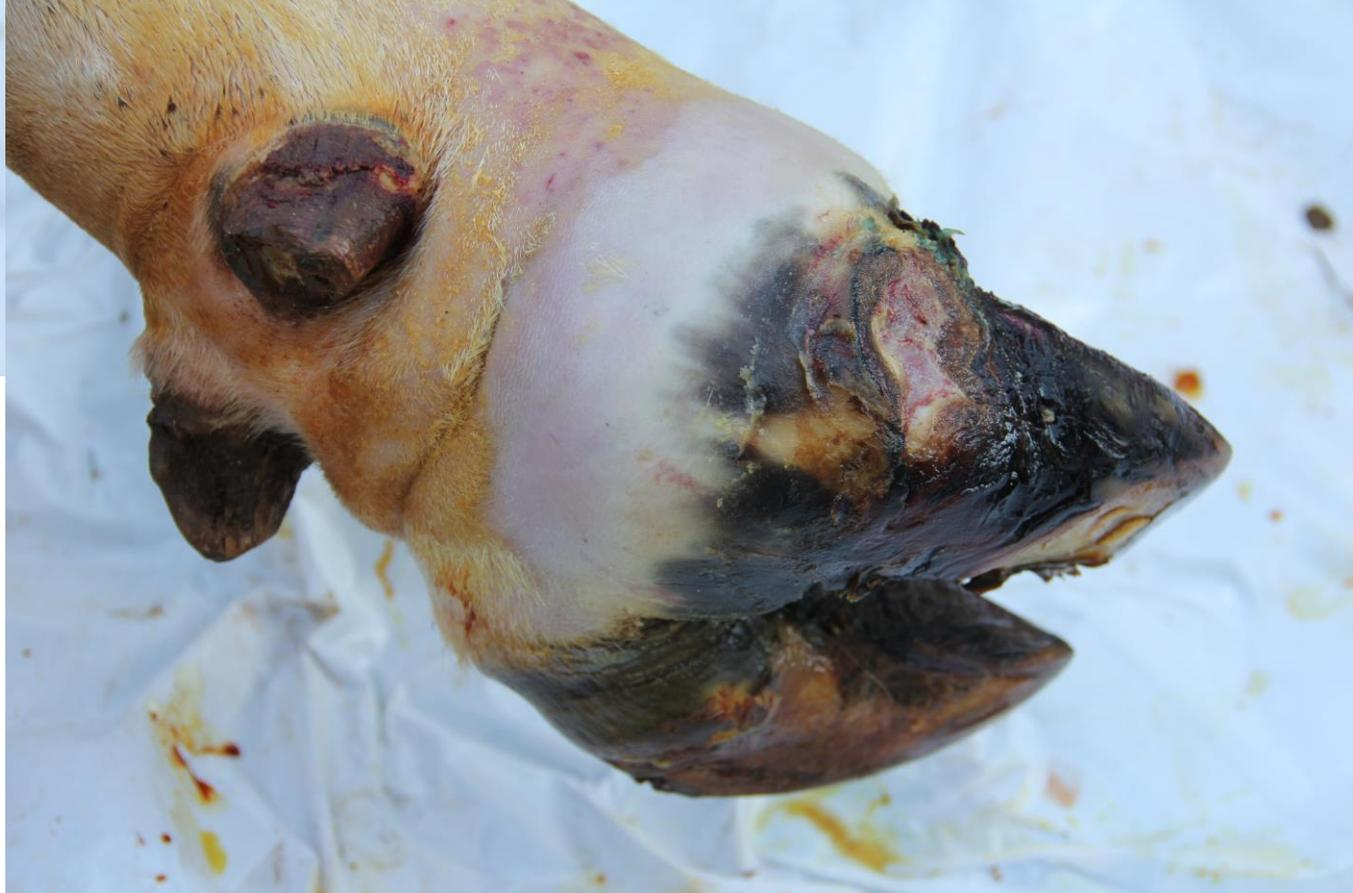

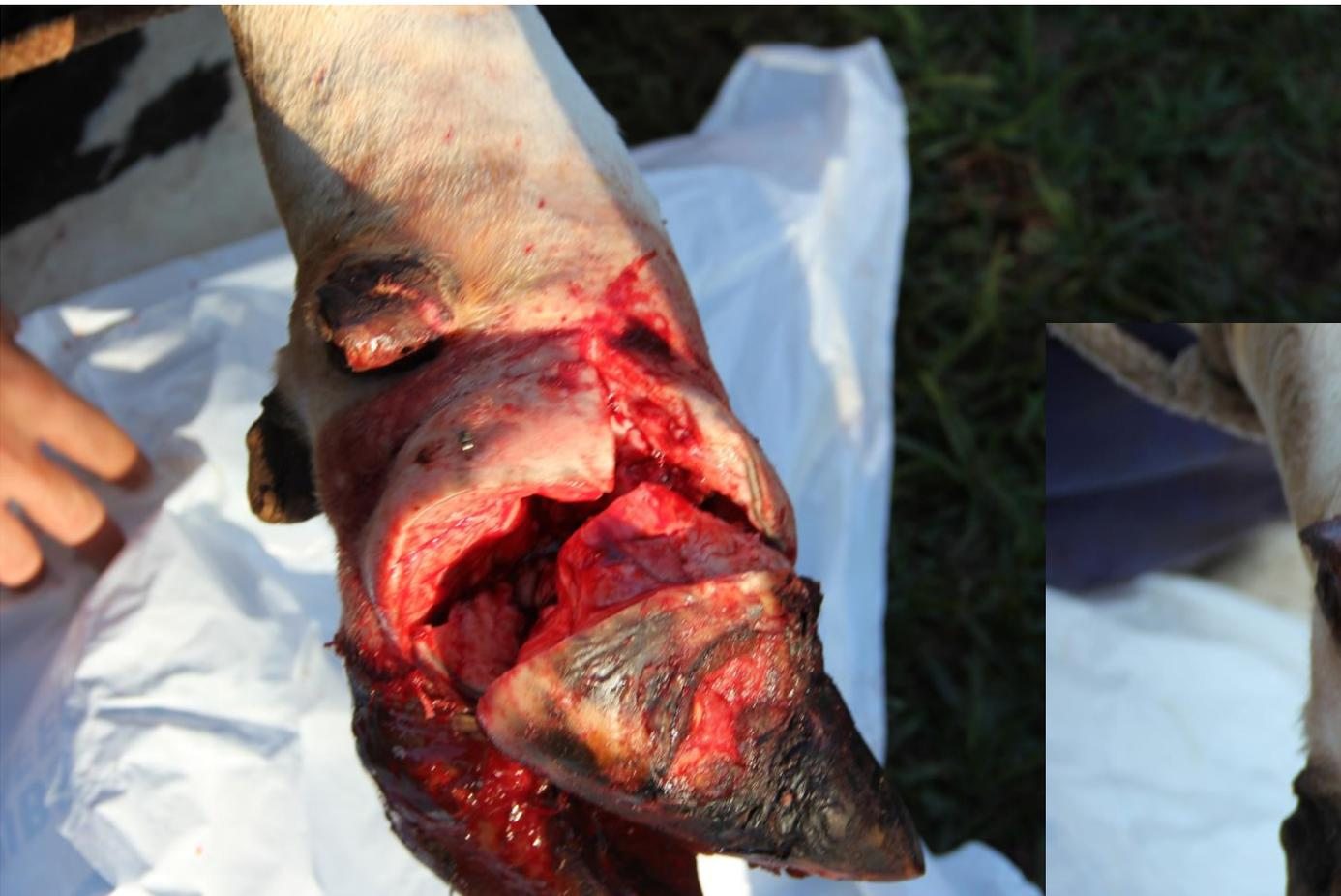

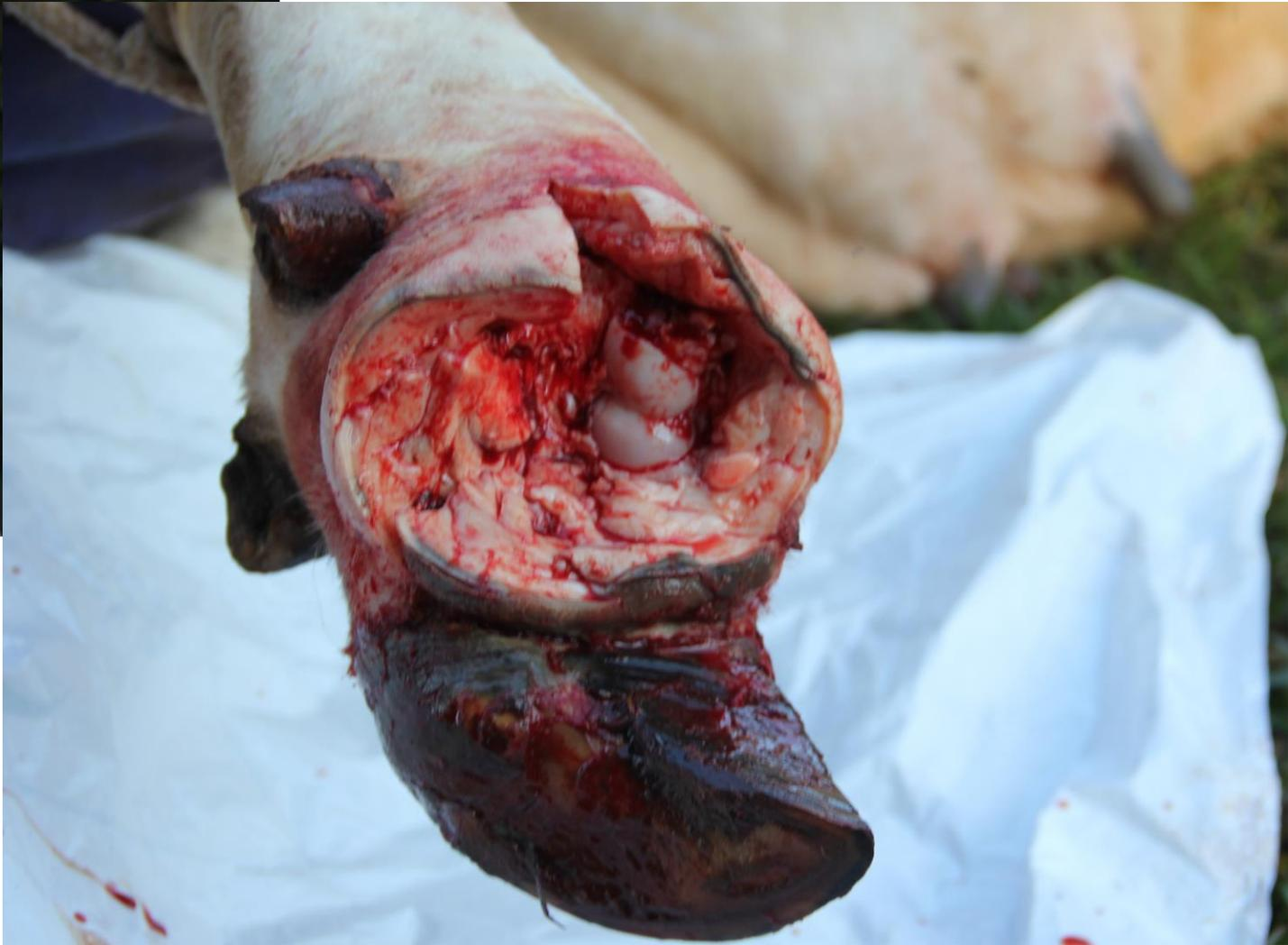

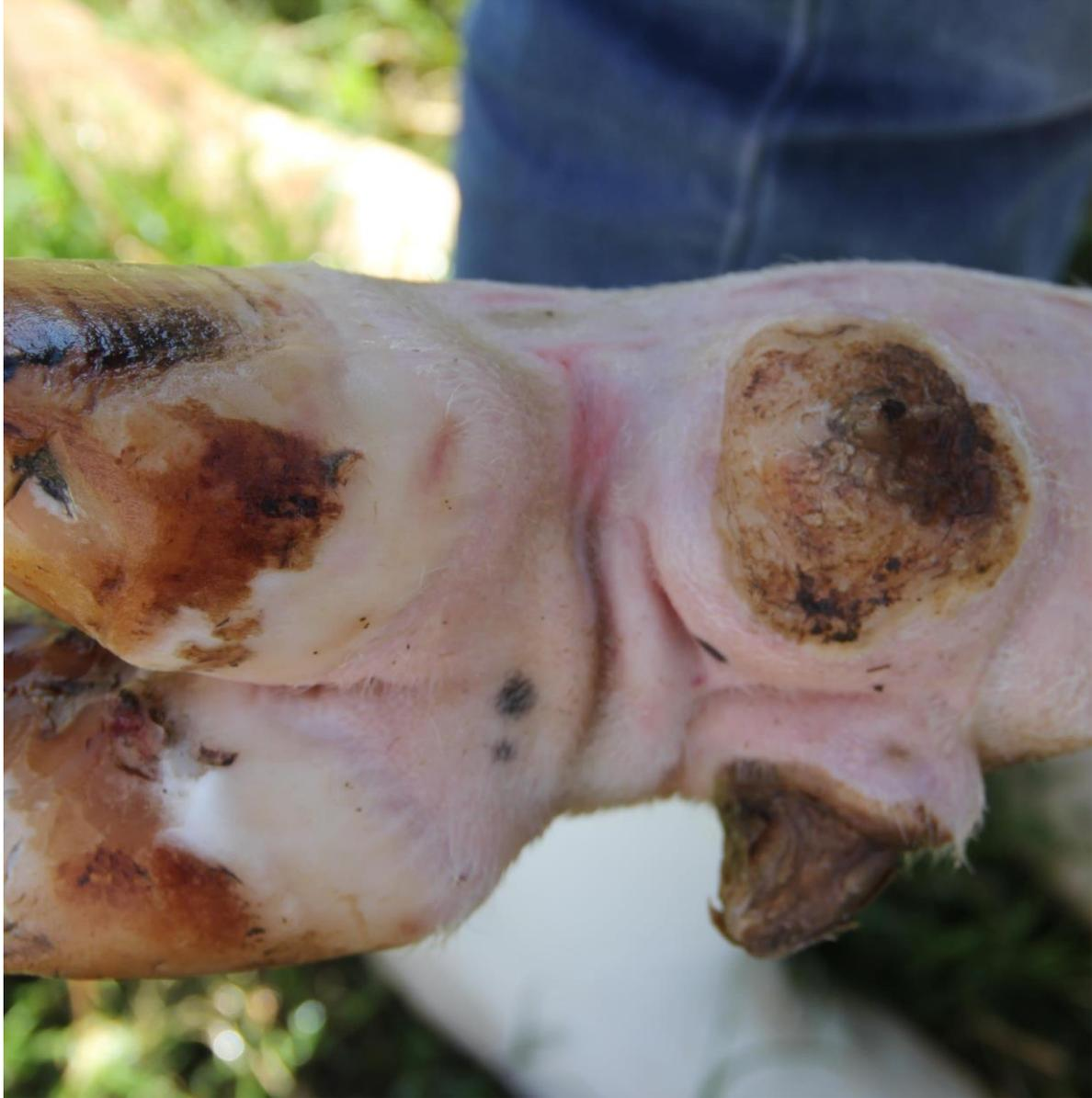

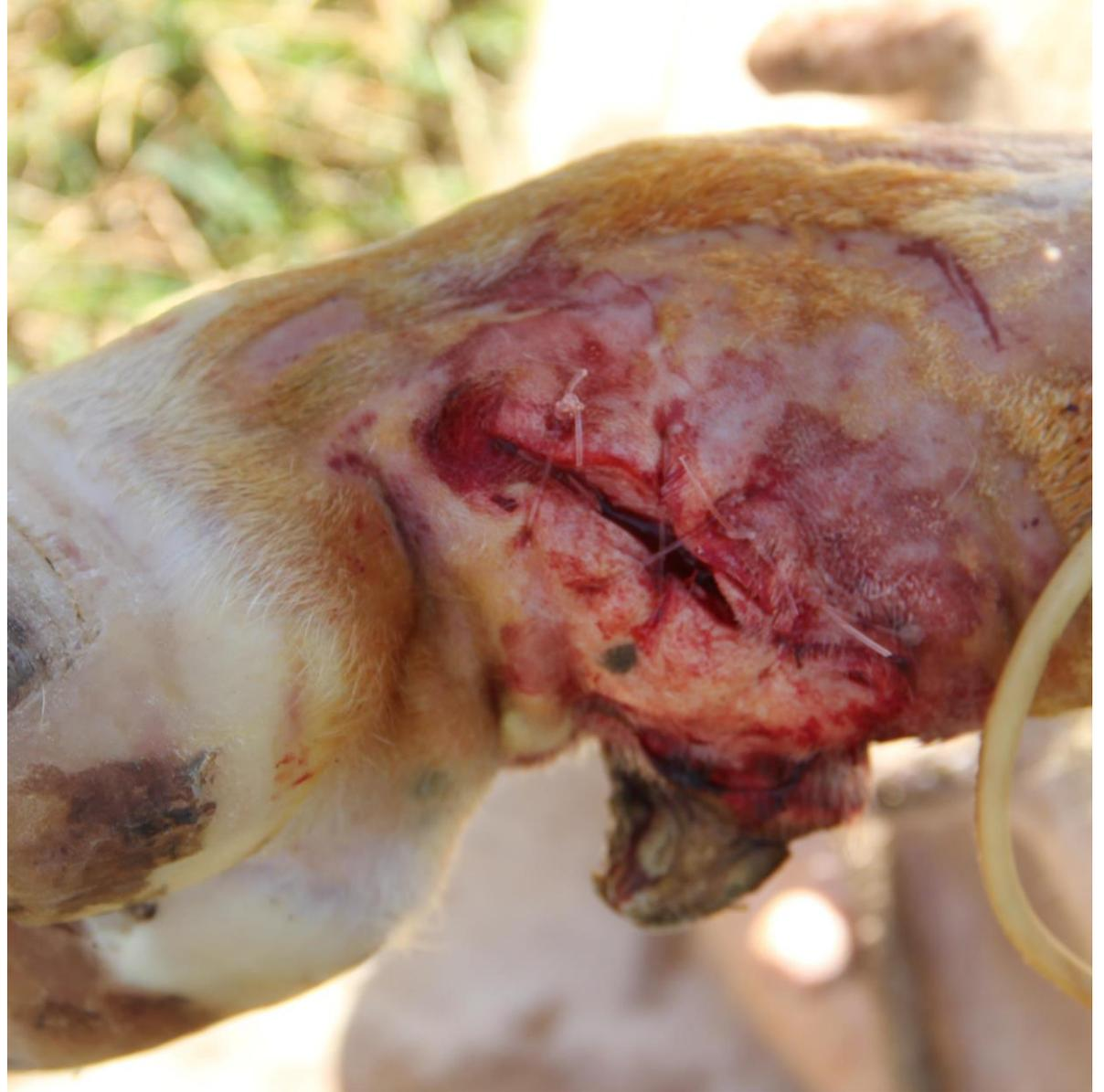

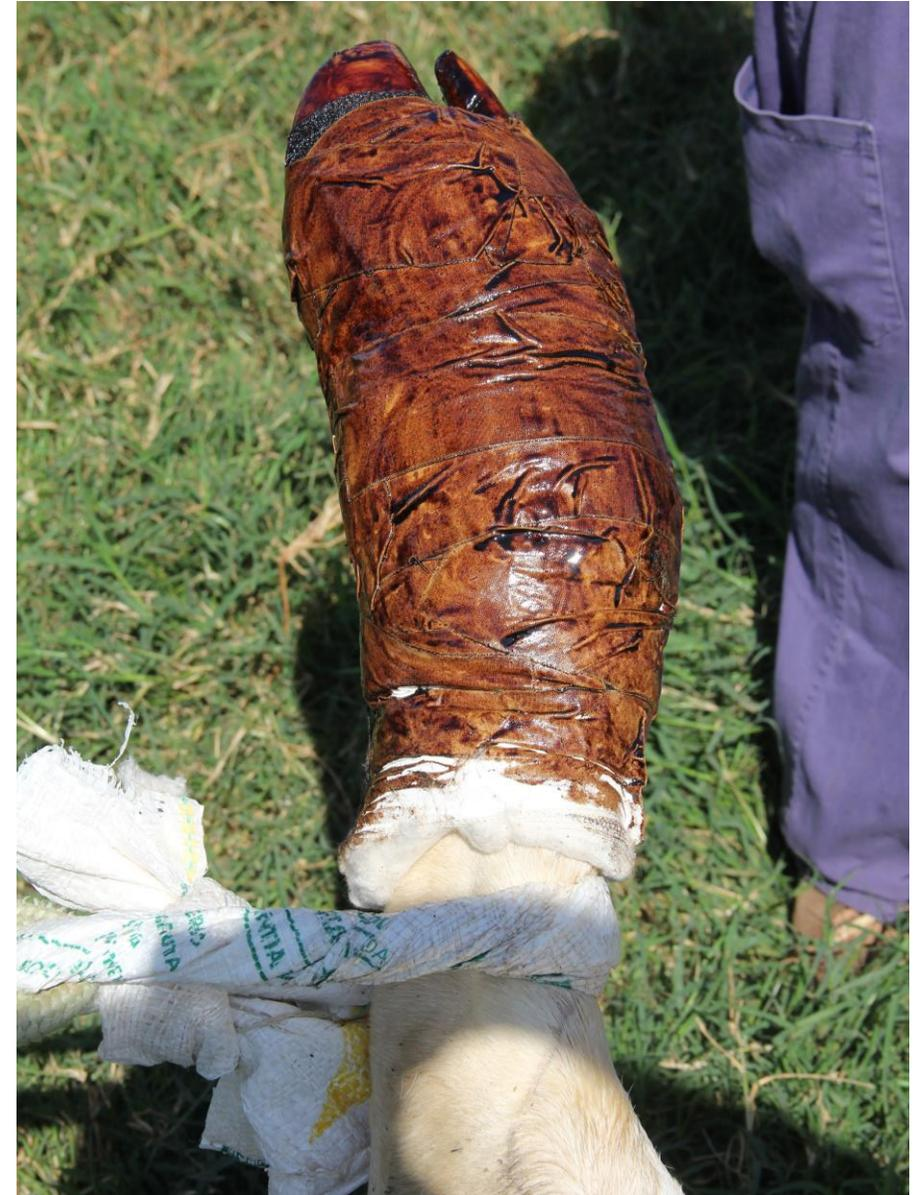

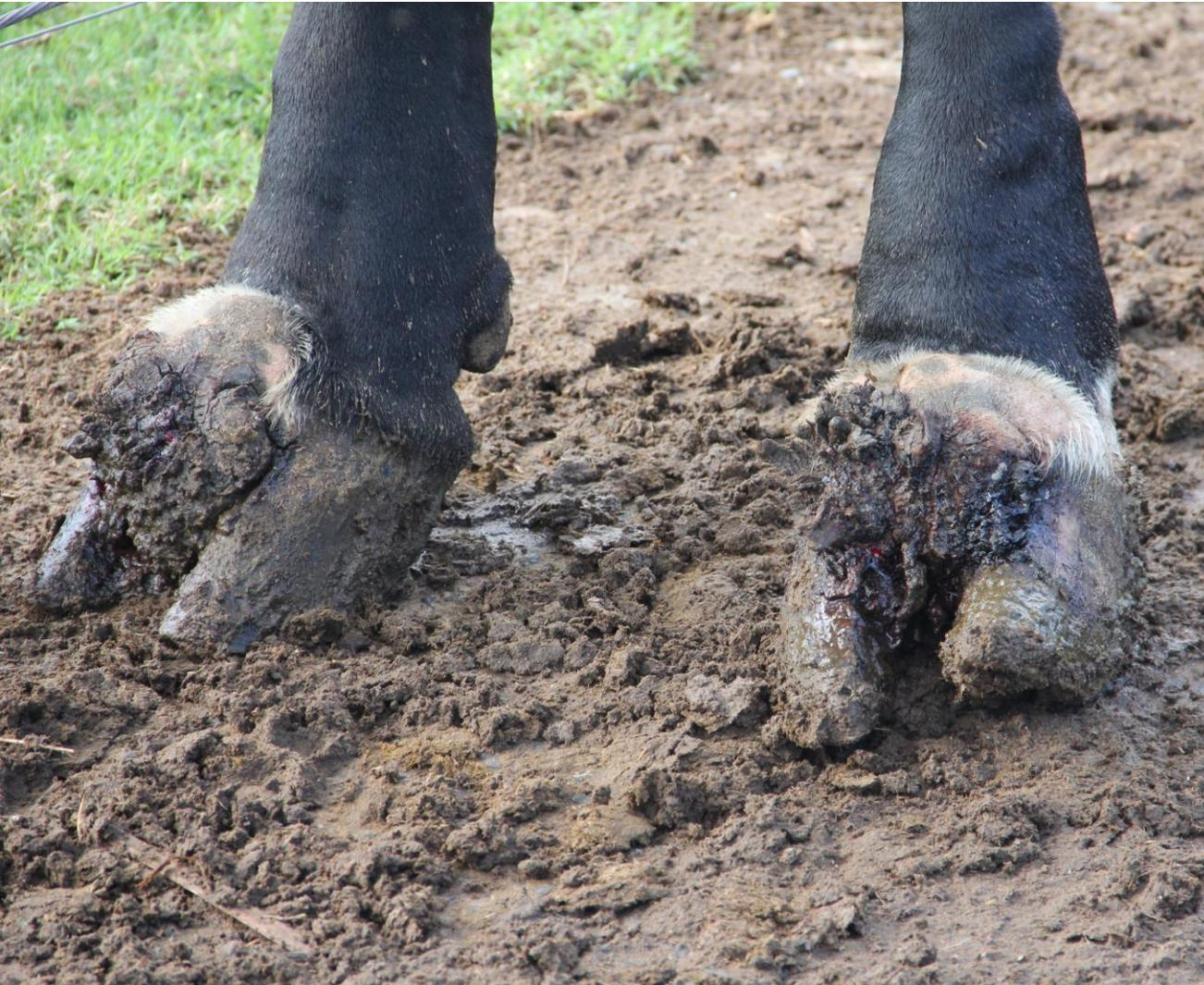

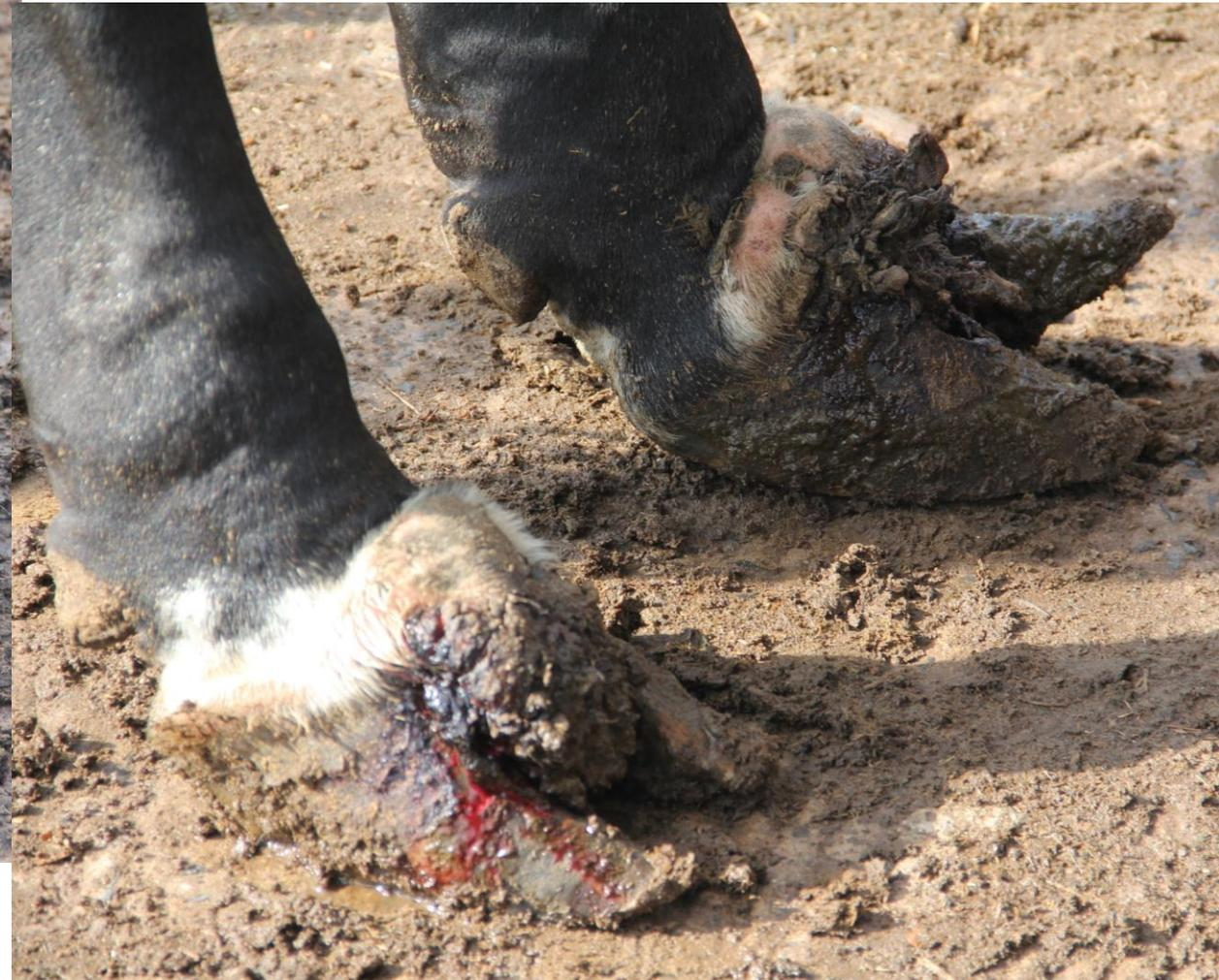

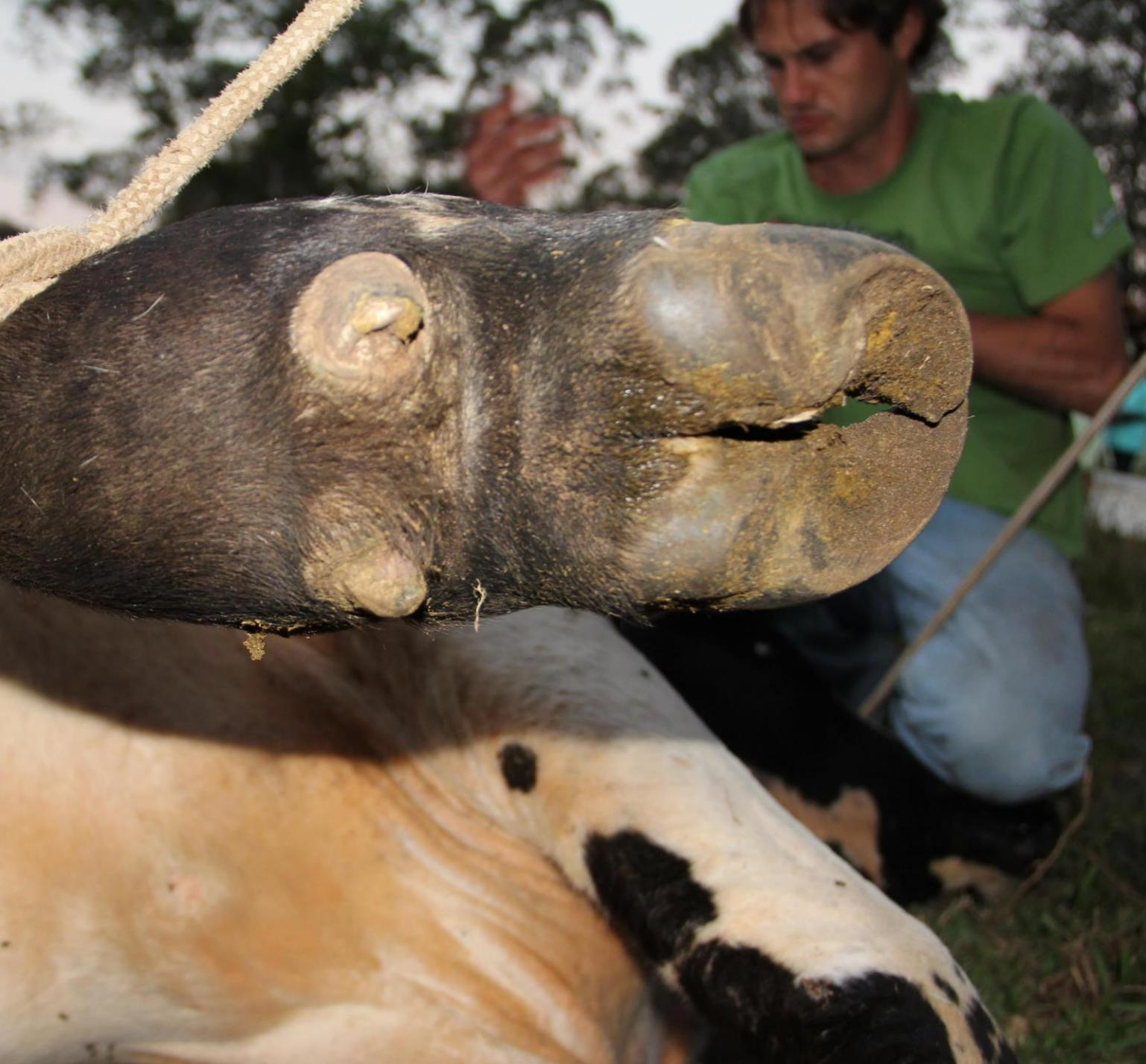

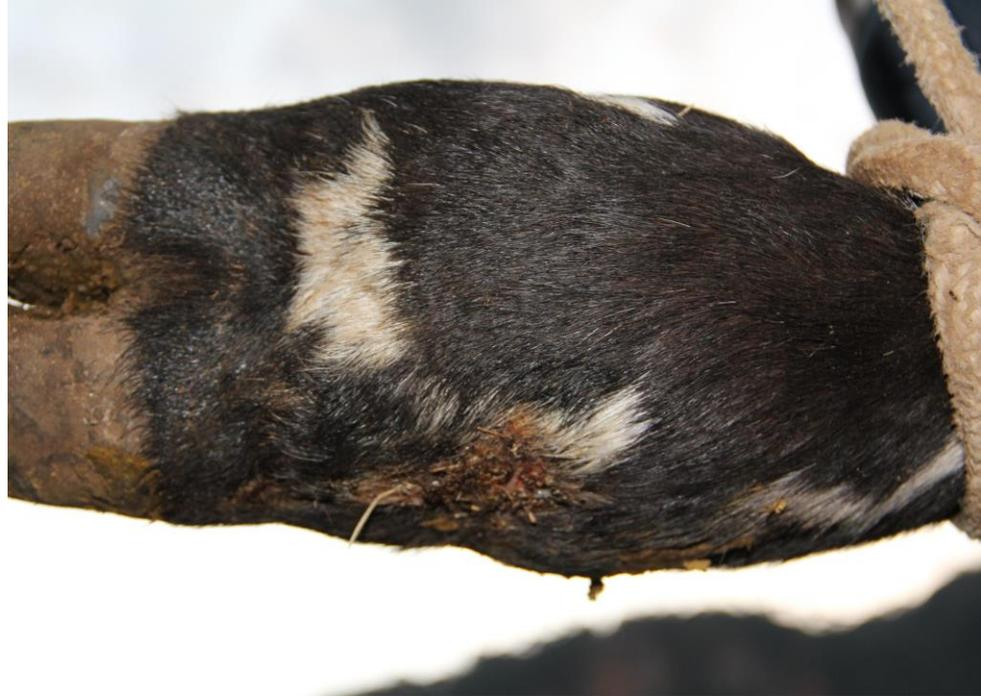

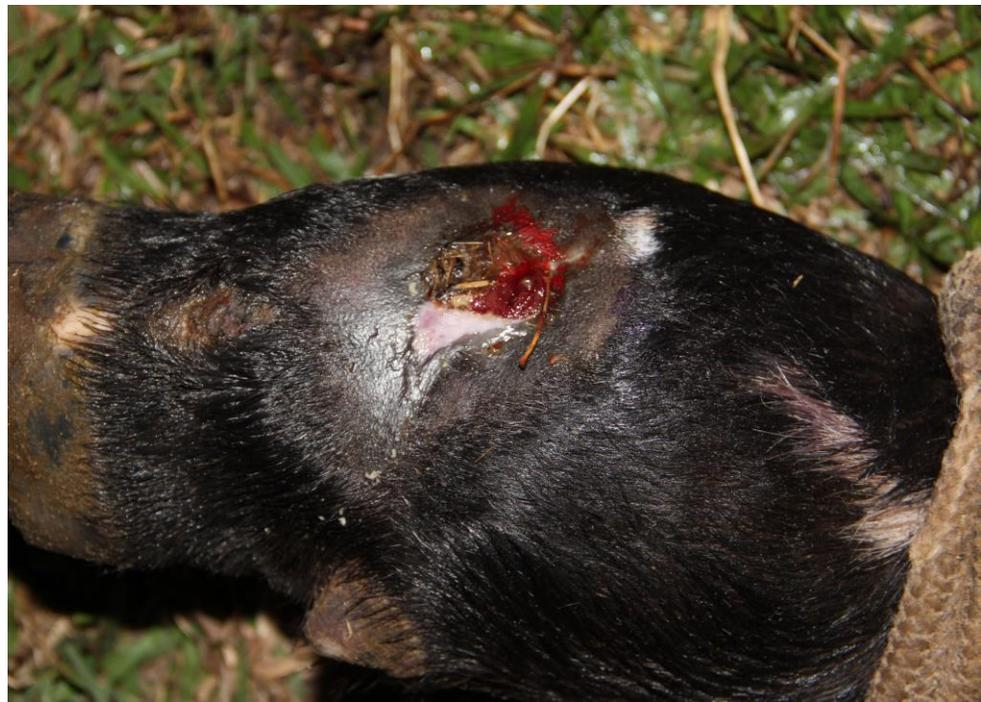

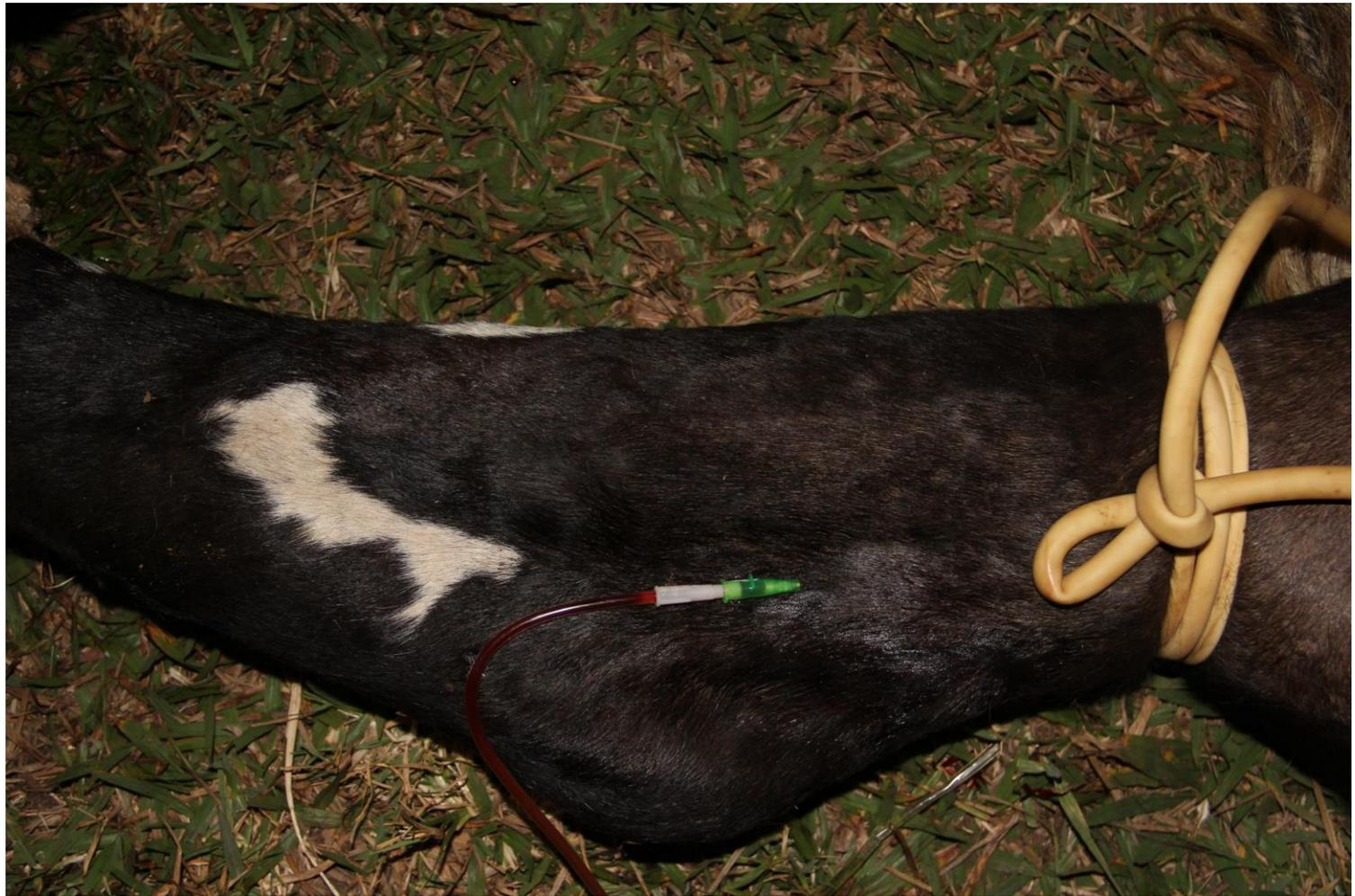

Fixação proximal de patela



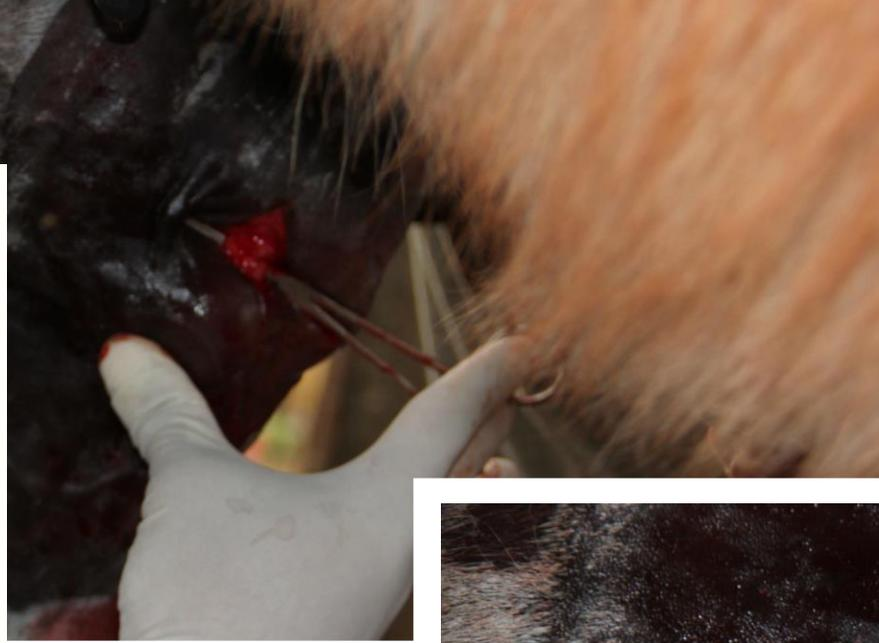

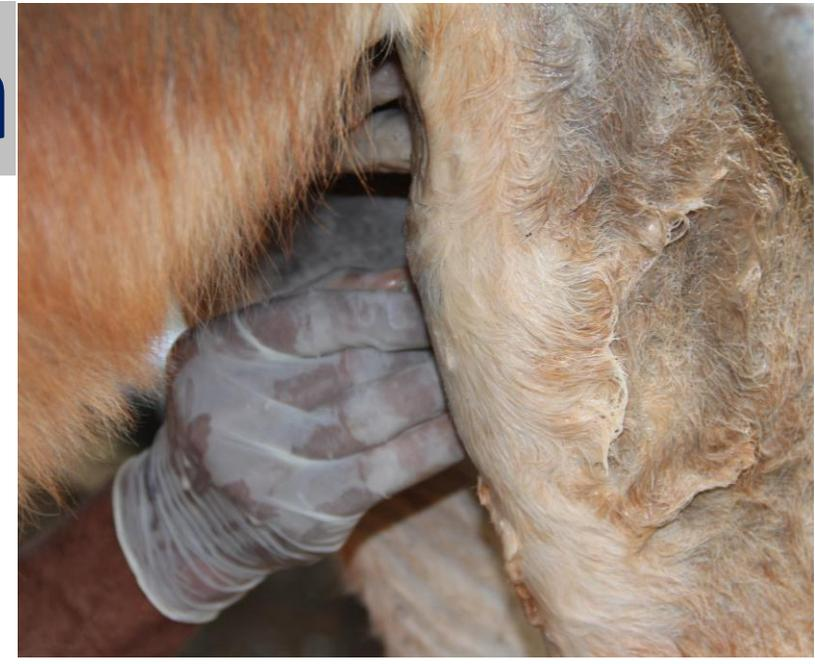

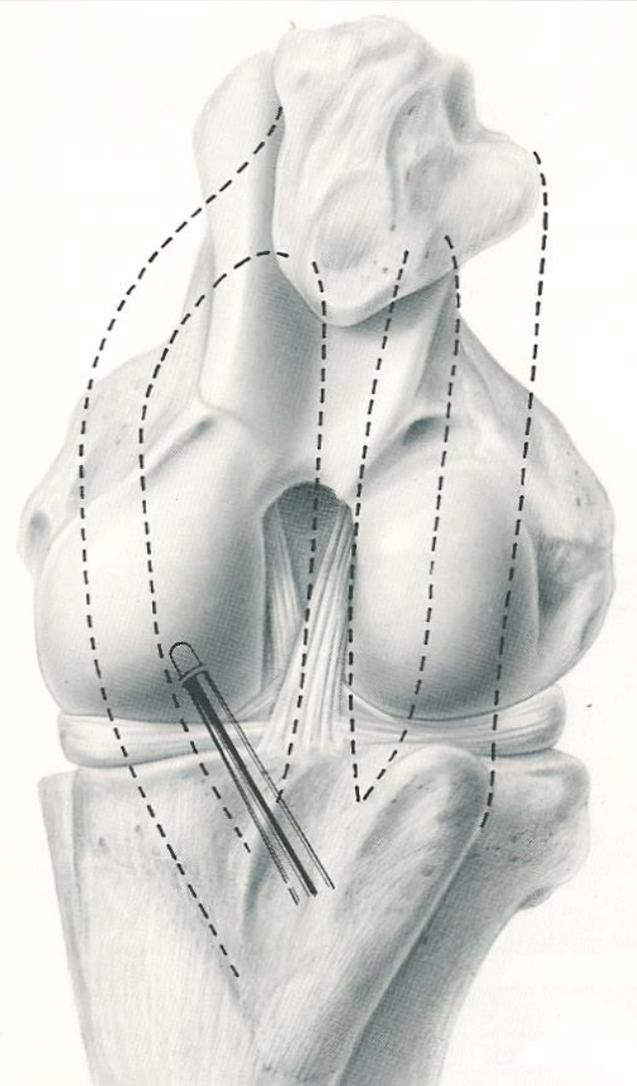

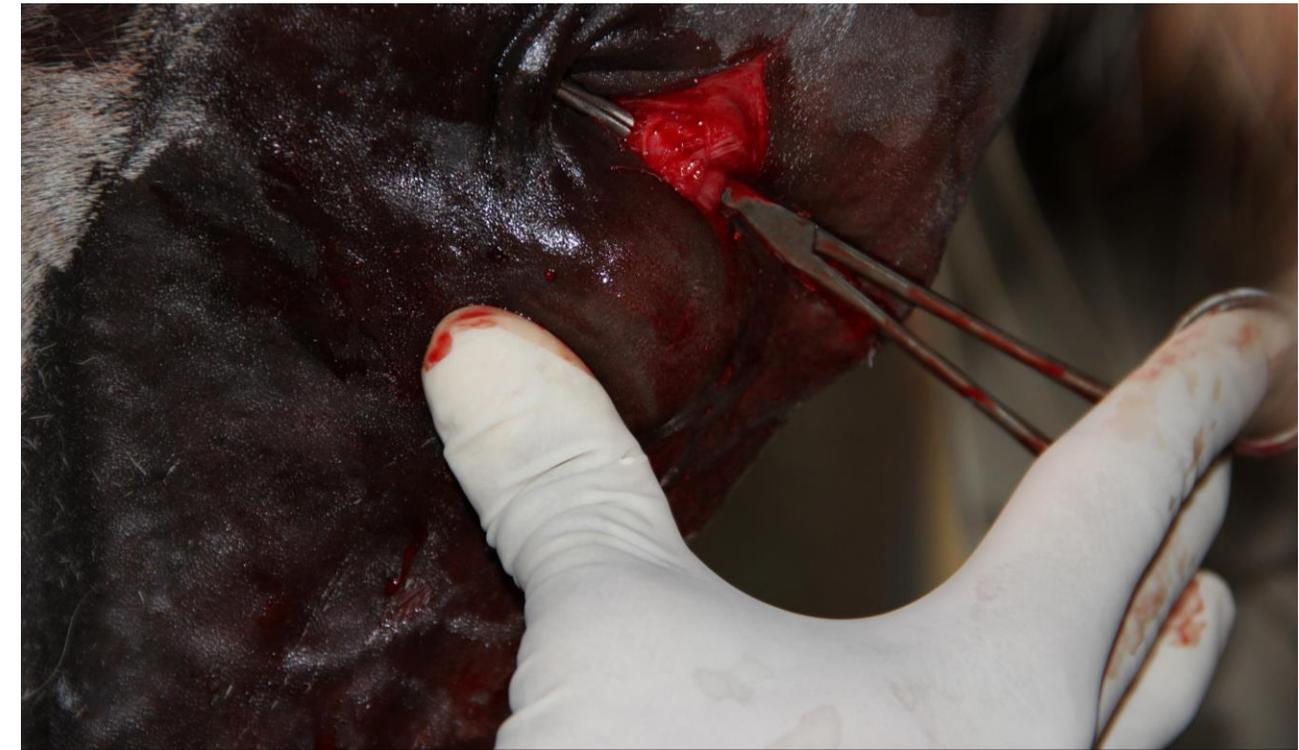

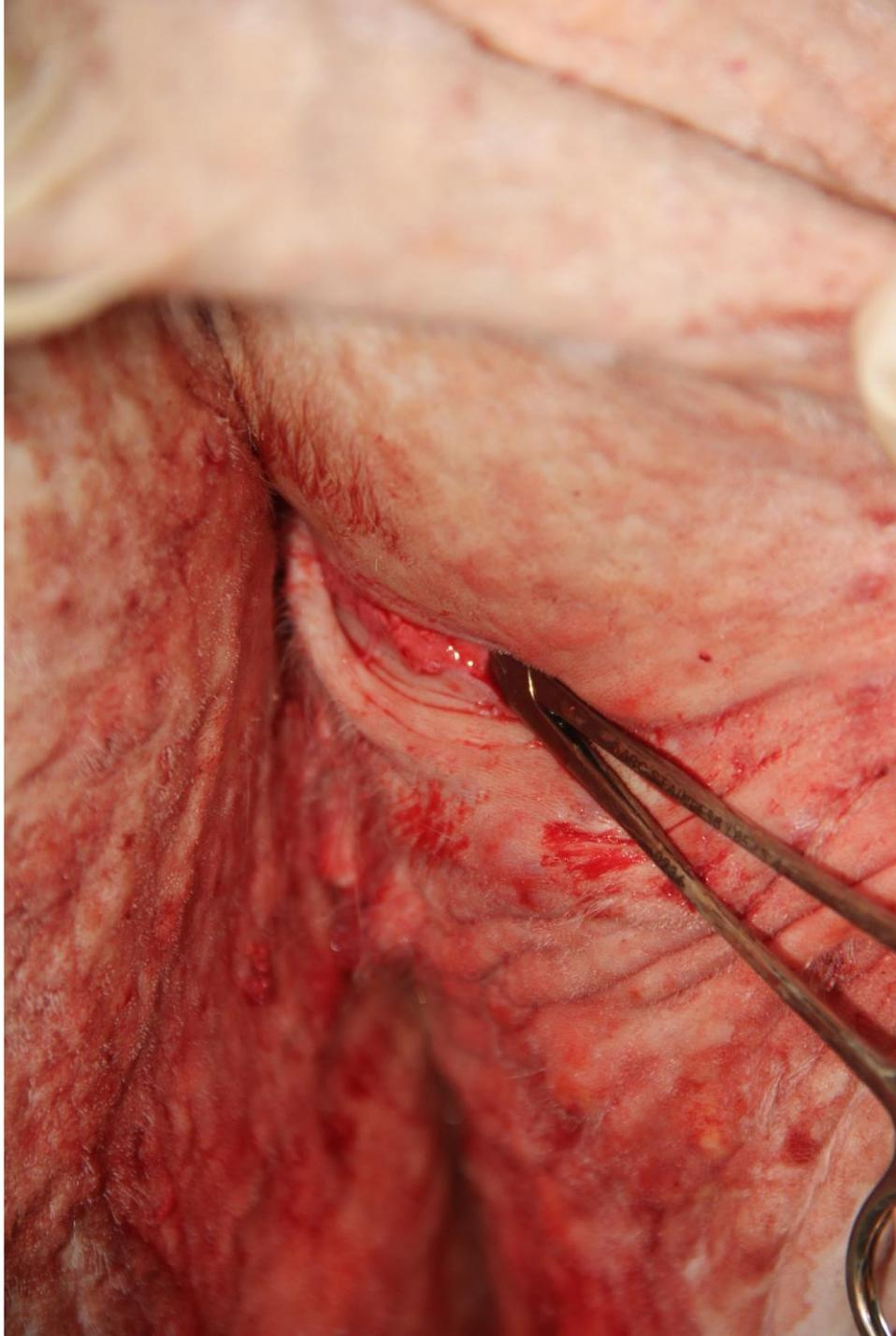

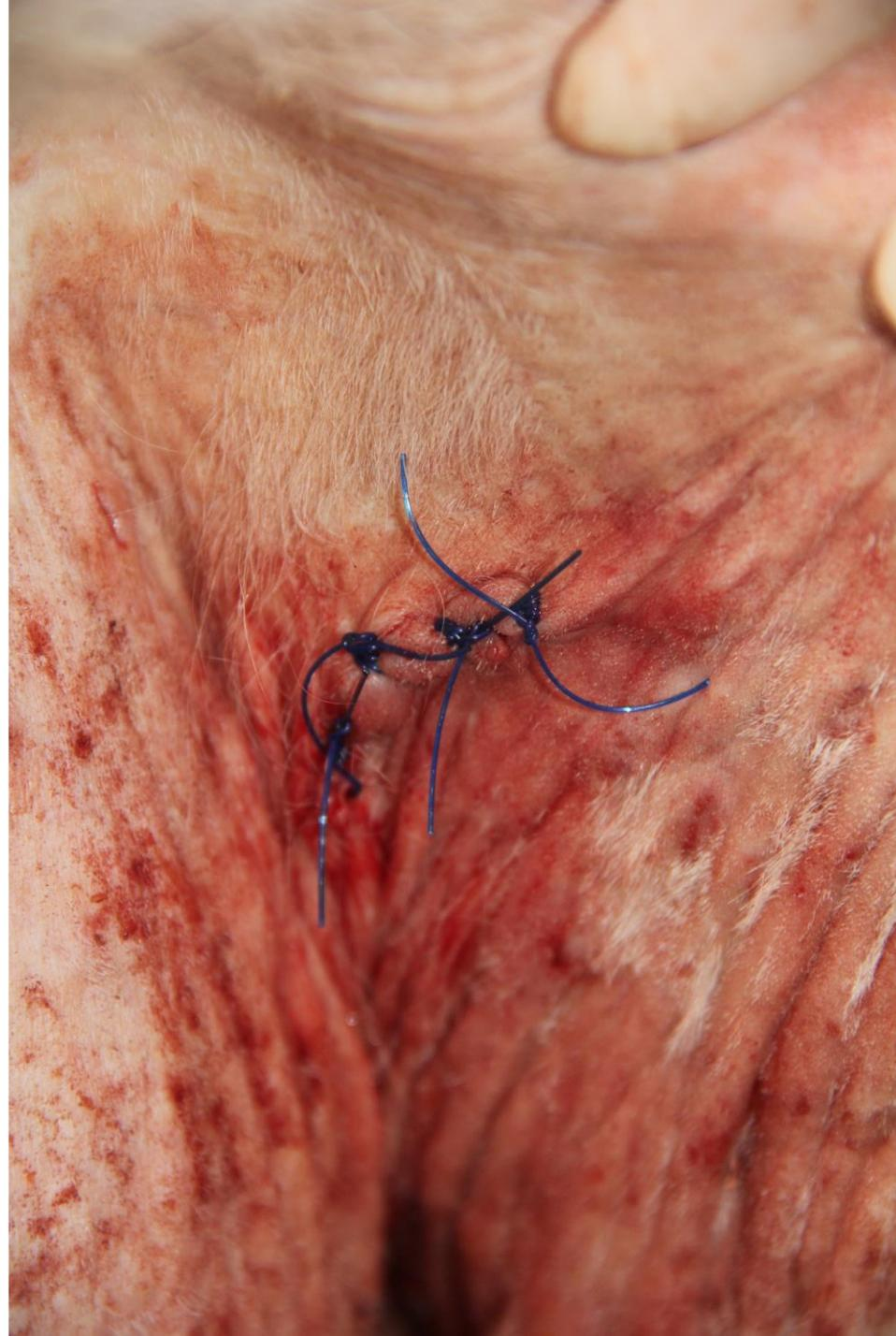

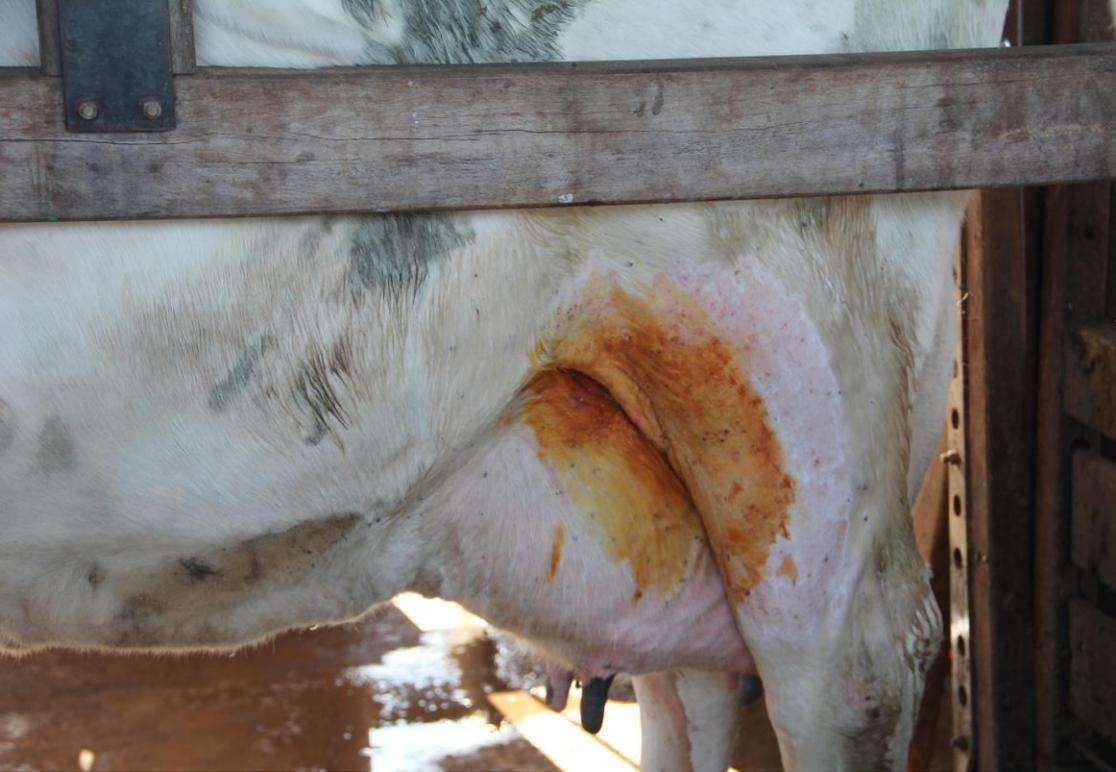

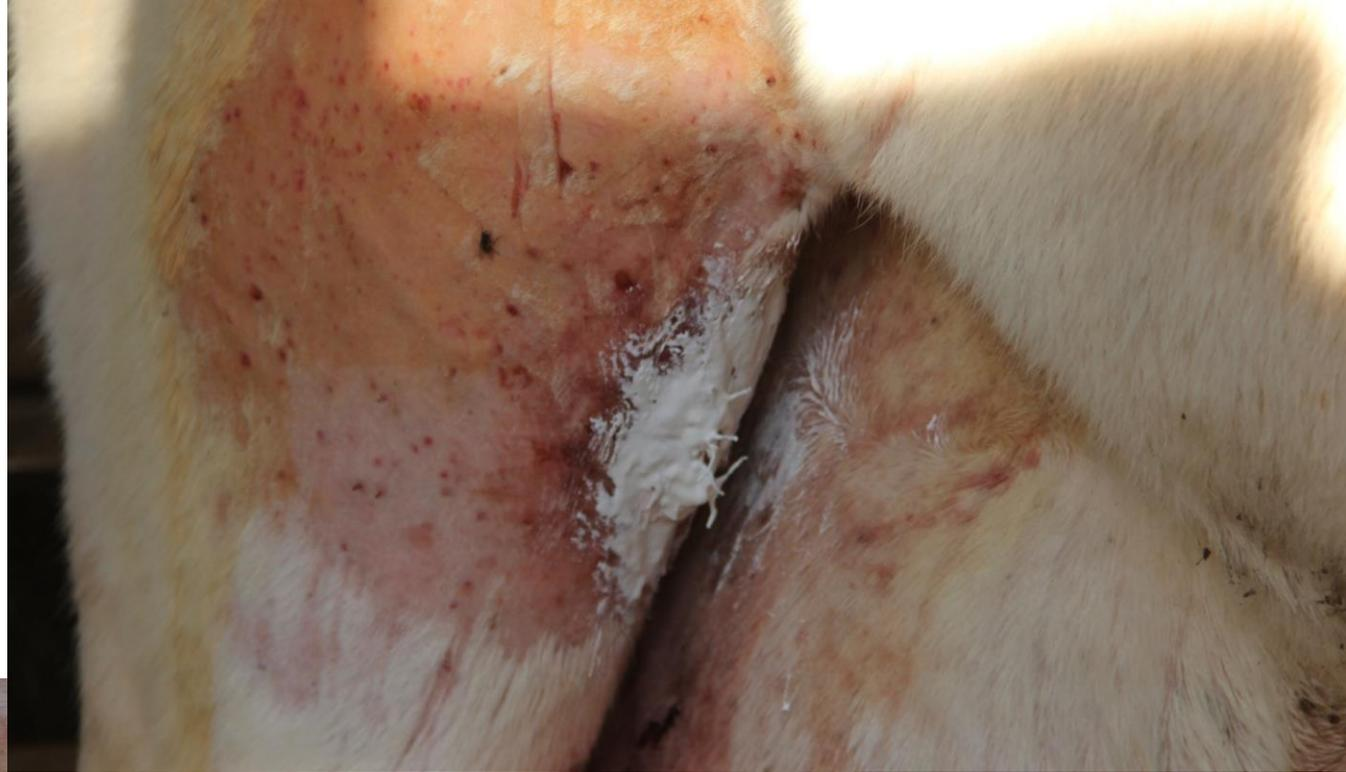

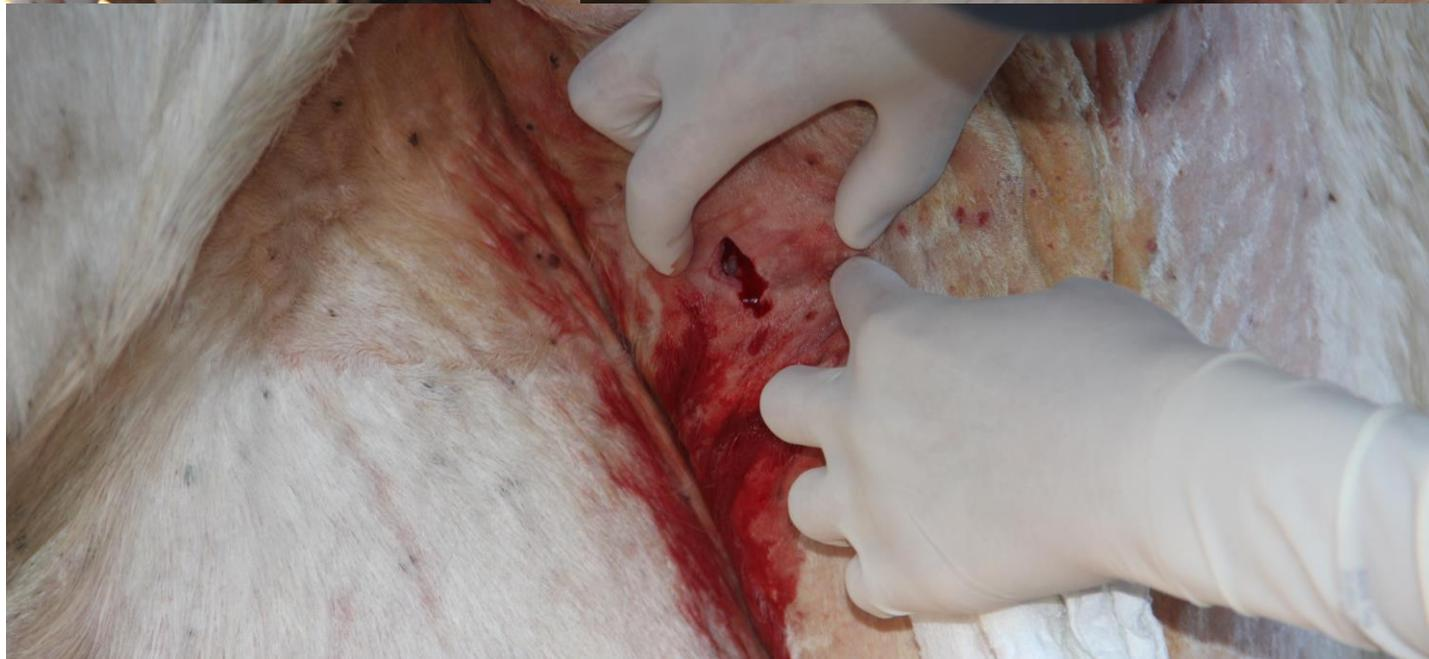

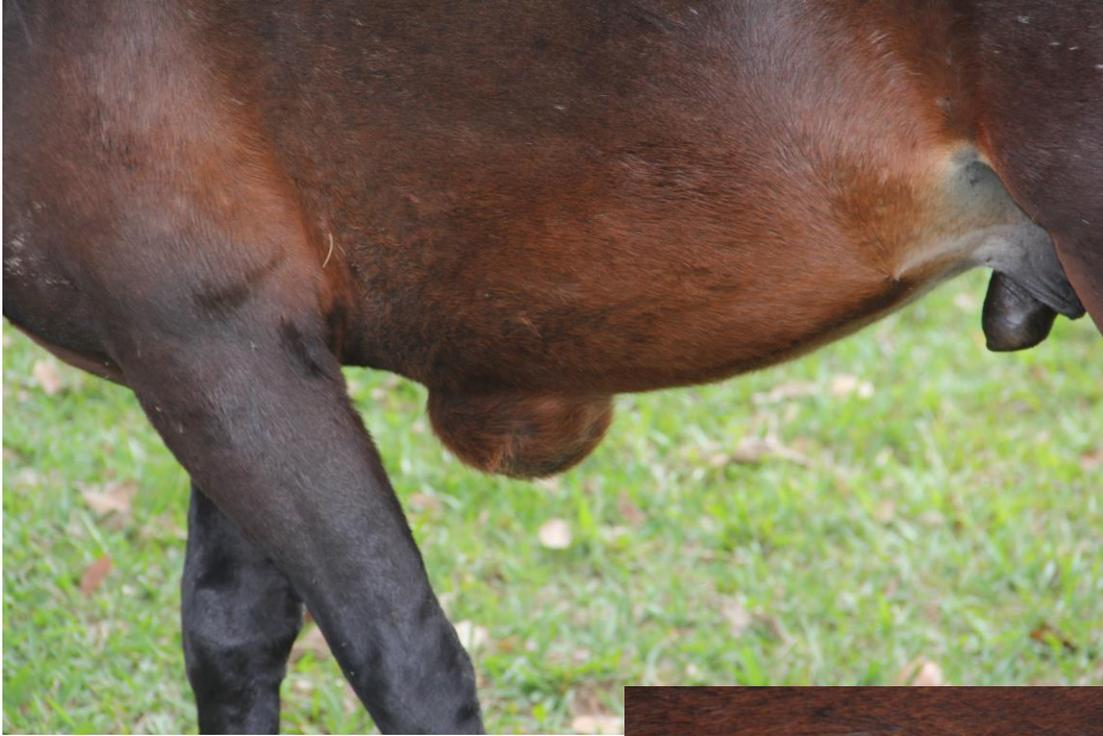

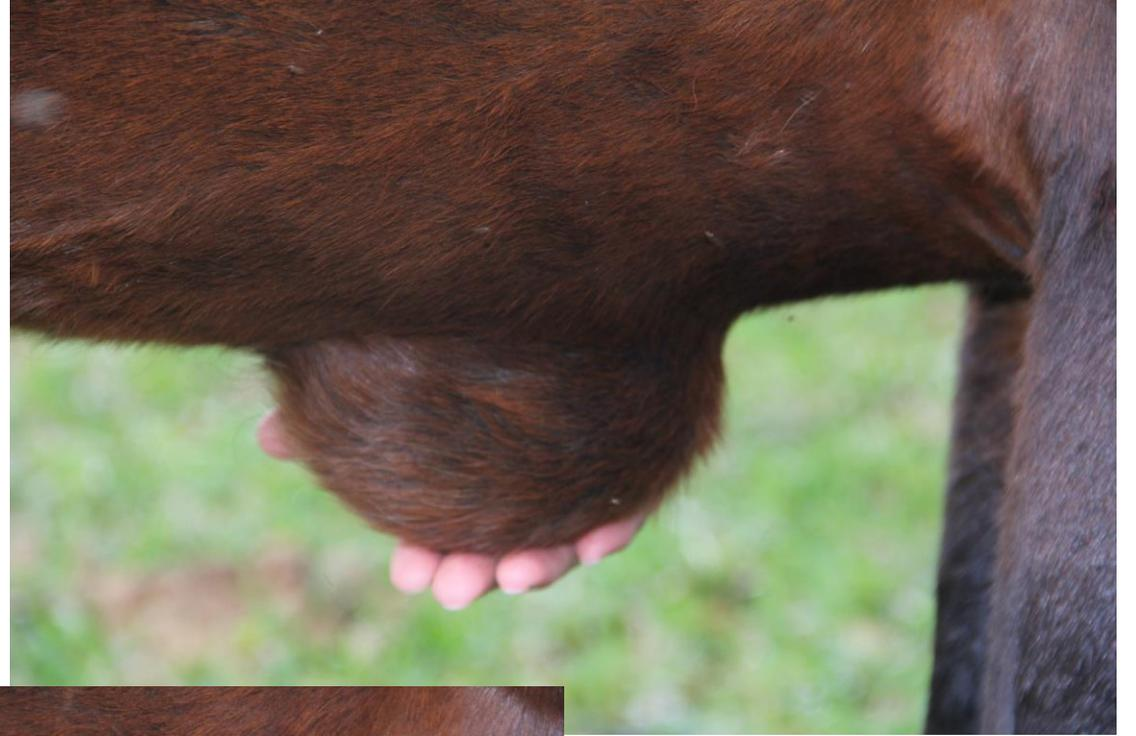

Paratopias em geral











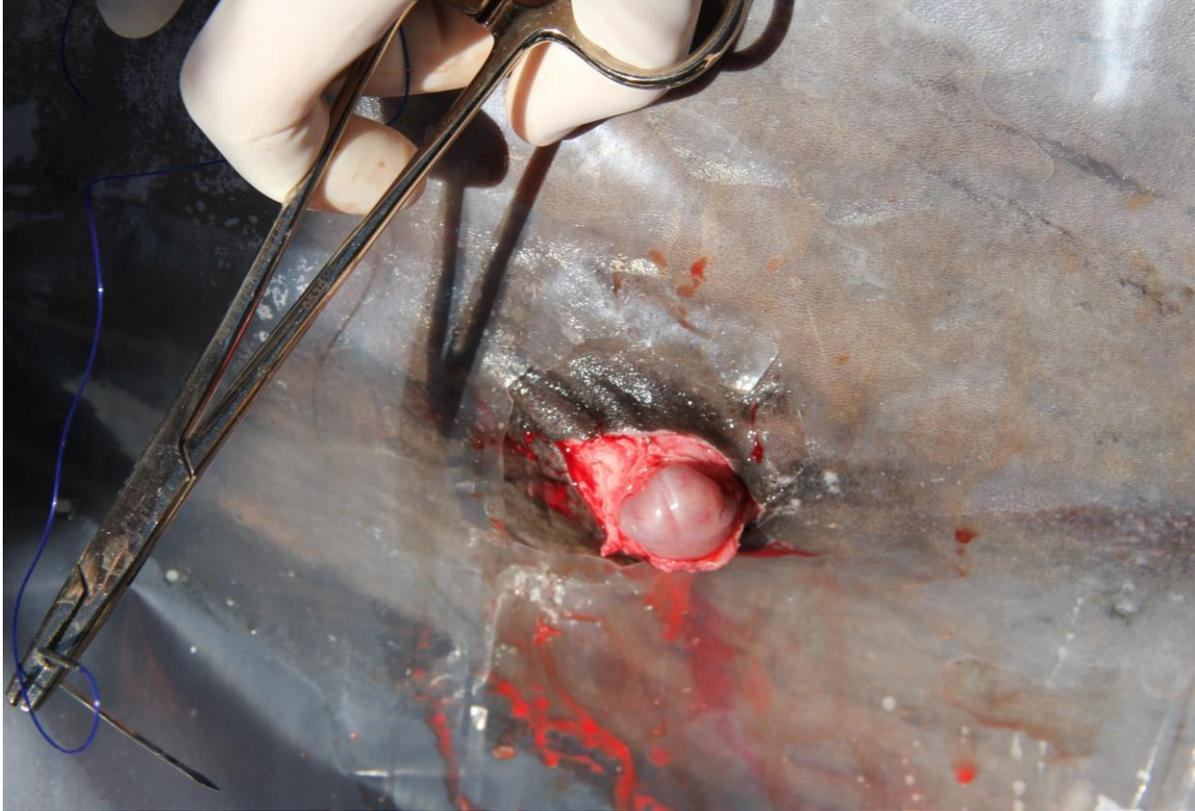

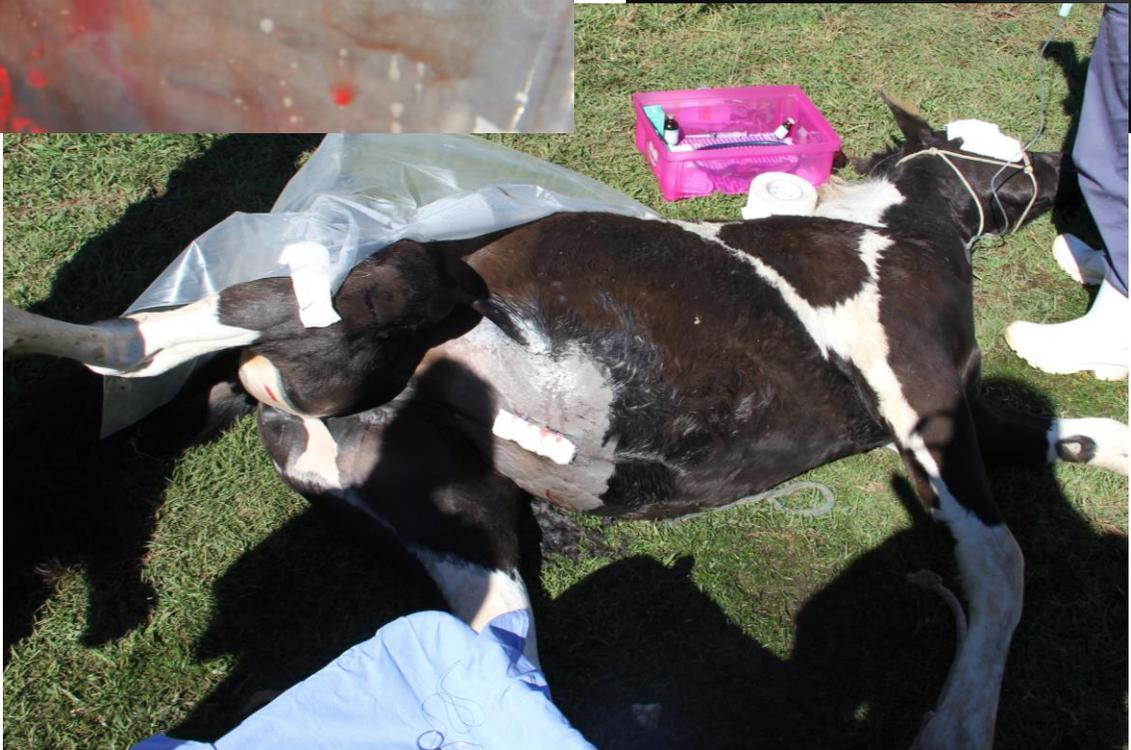

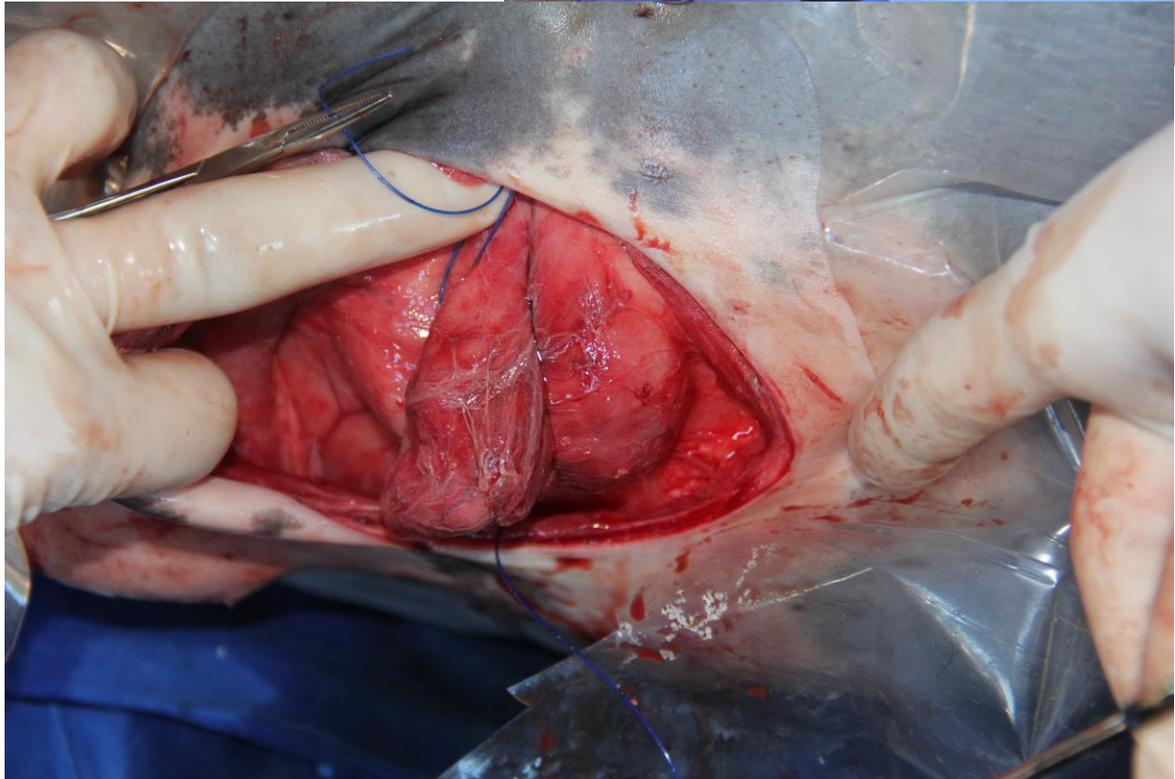

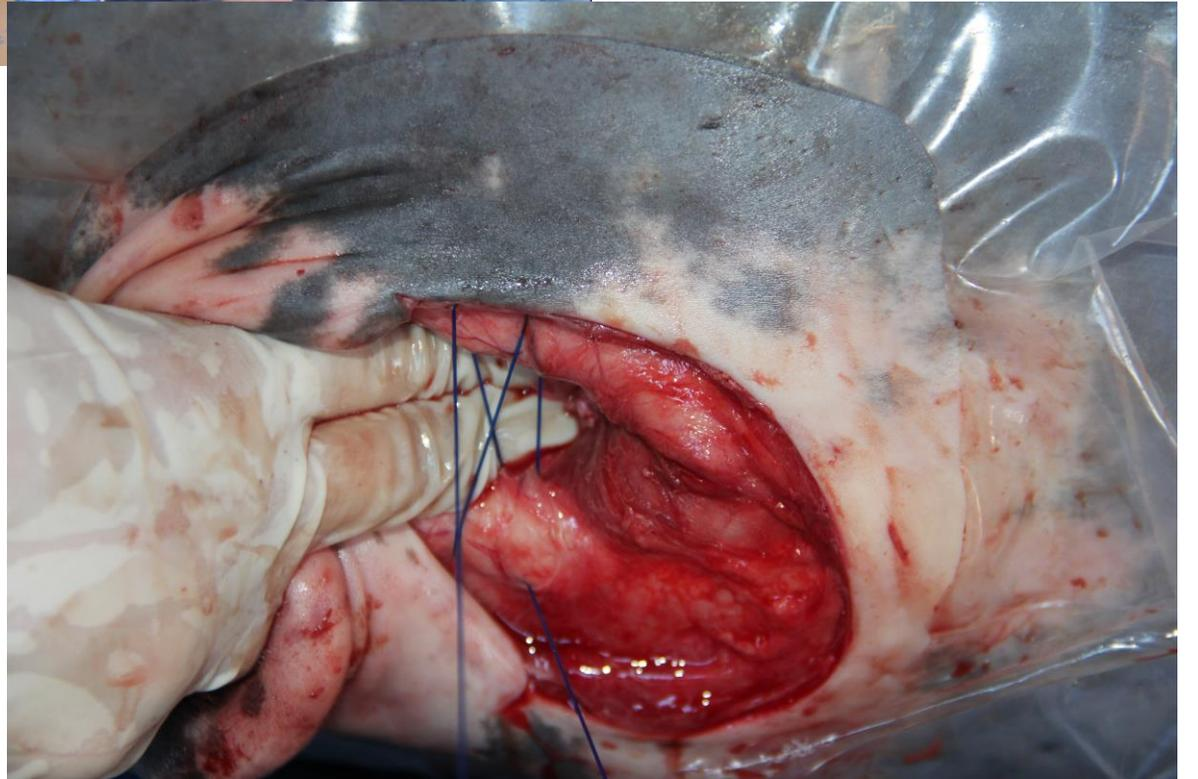

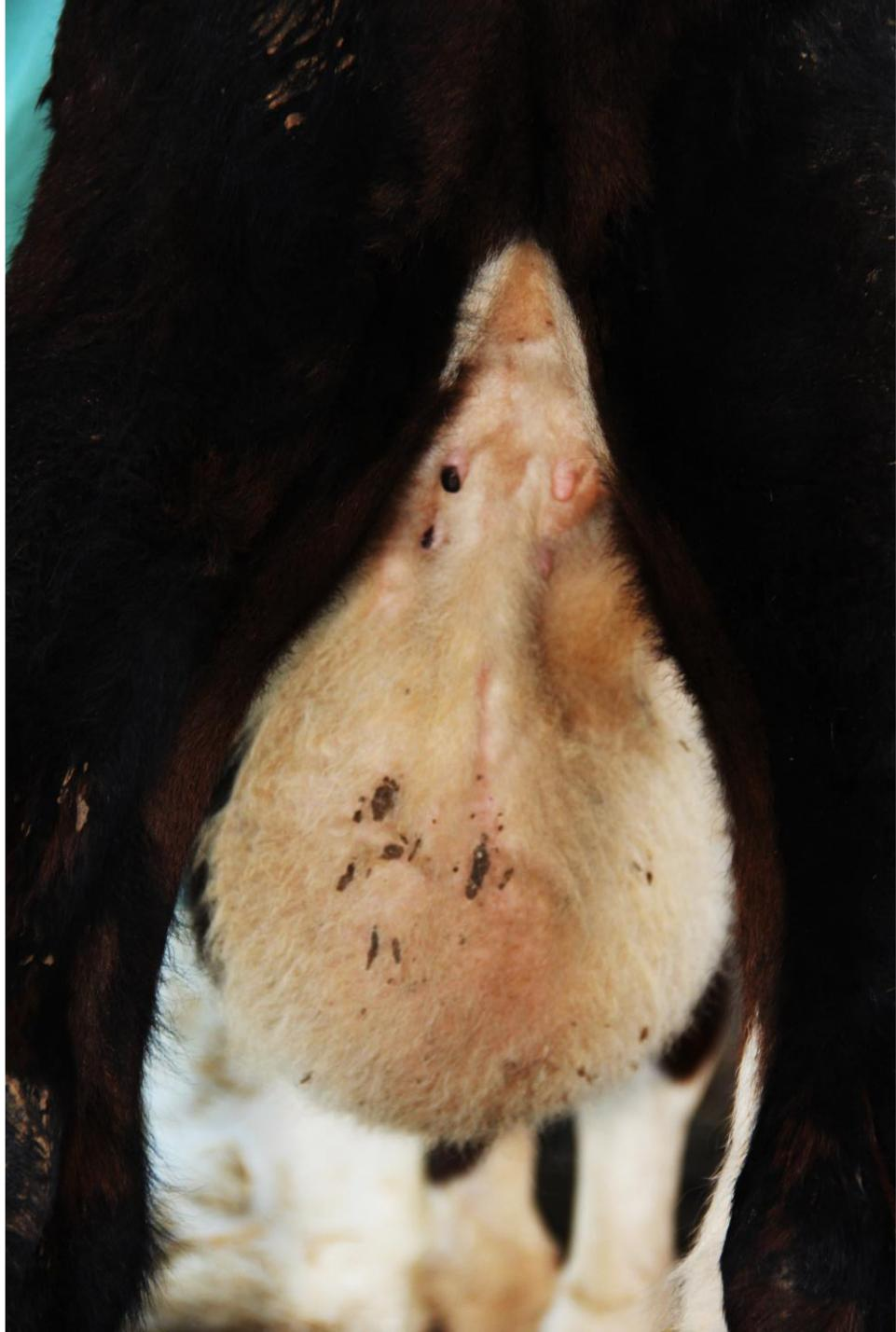

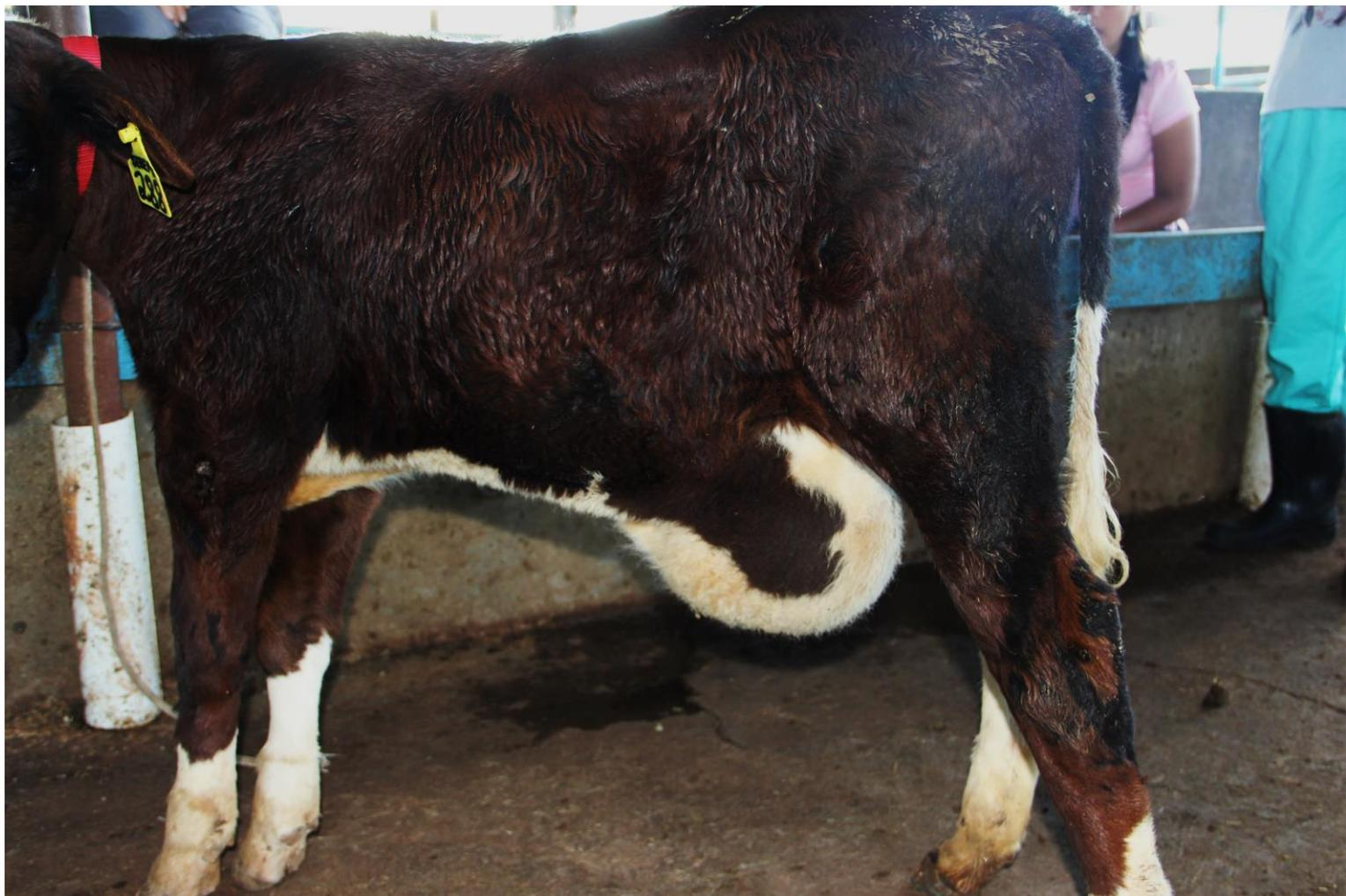

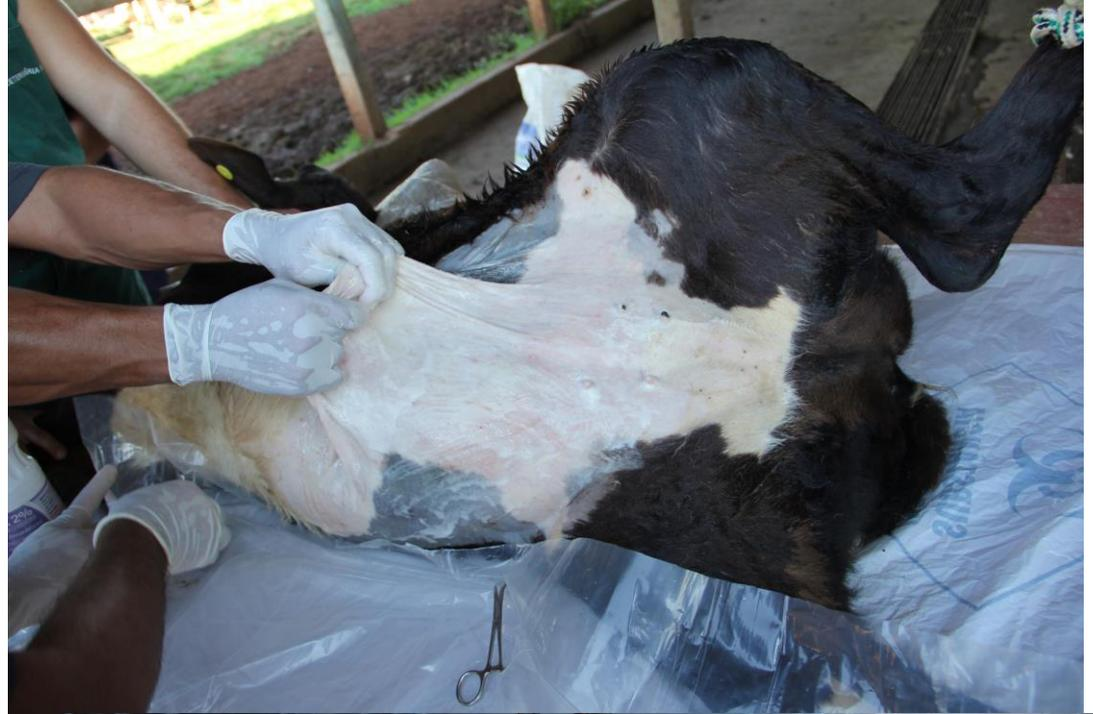

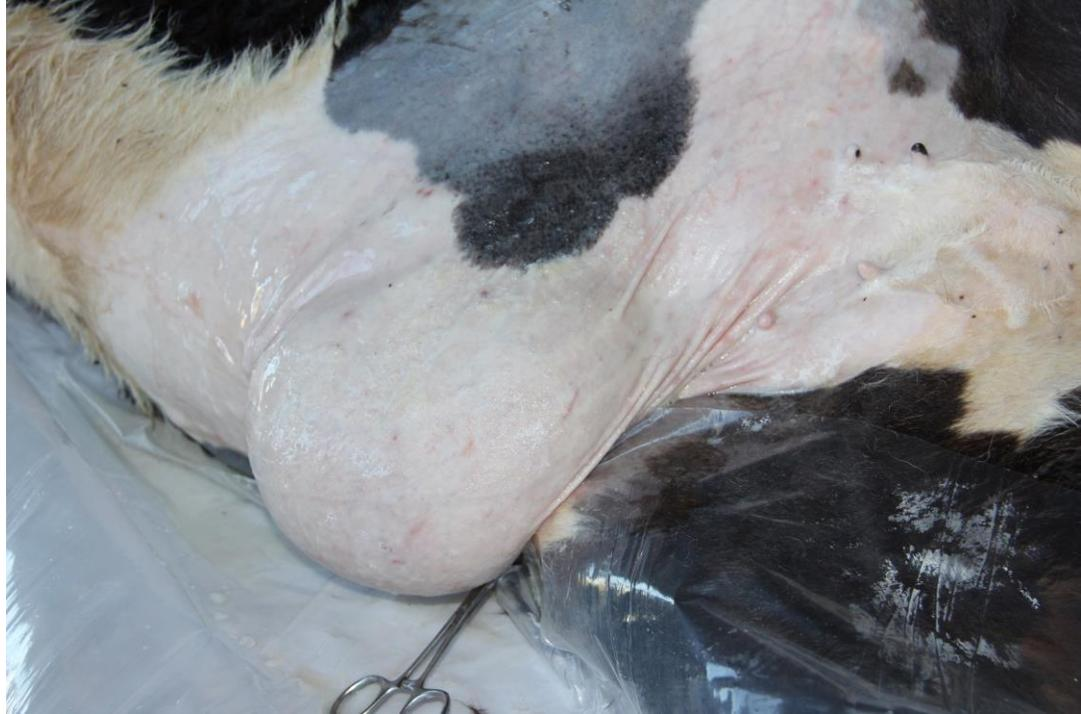

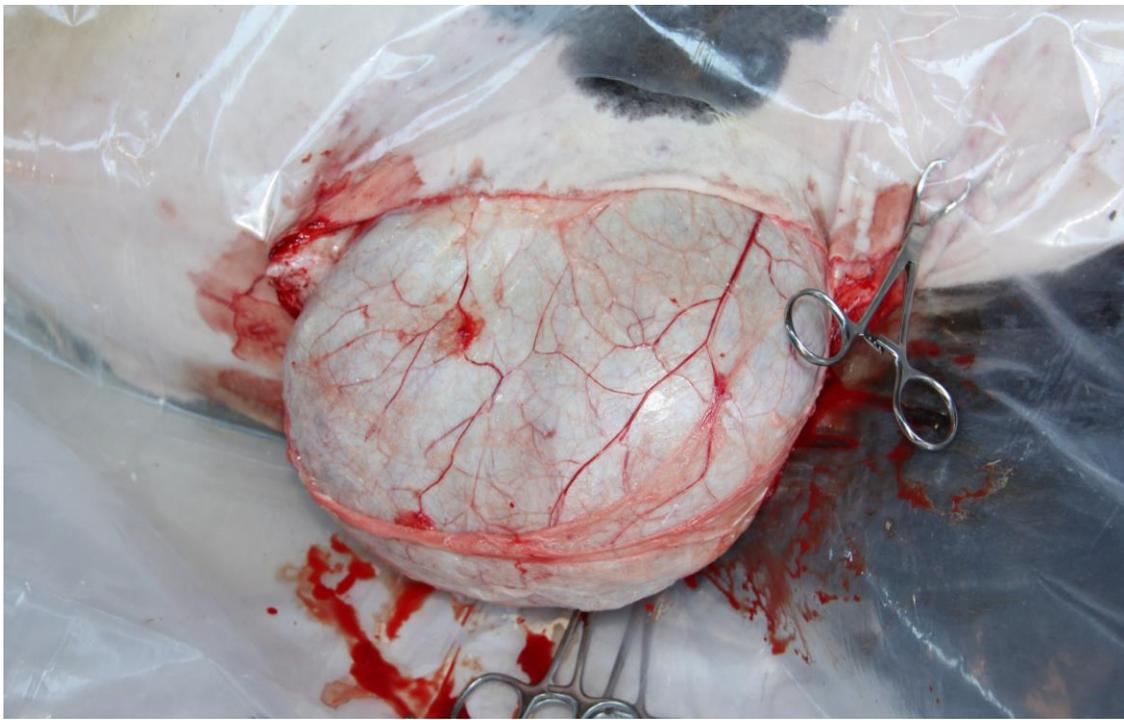

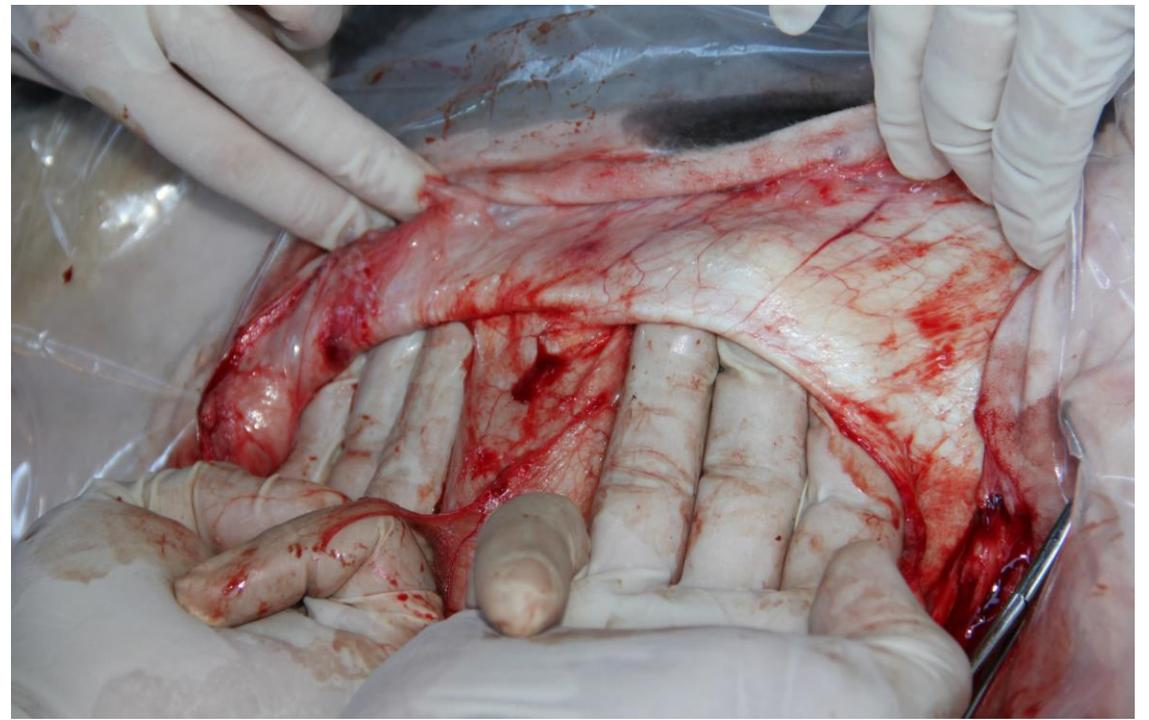

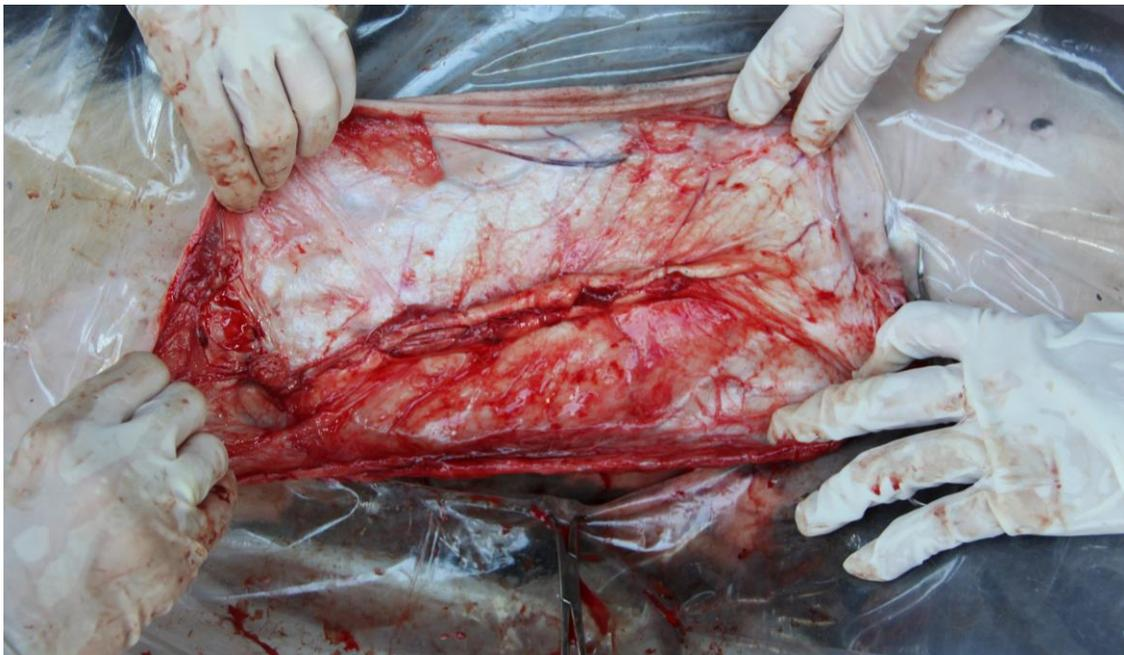

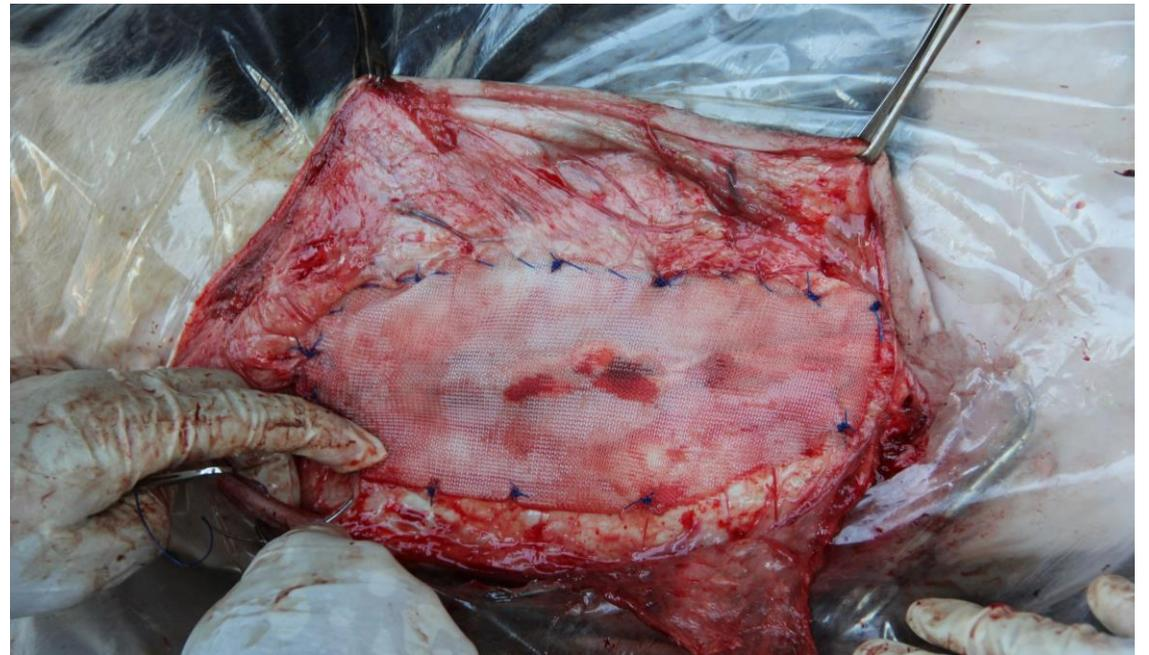

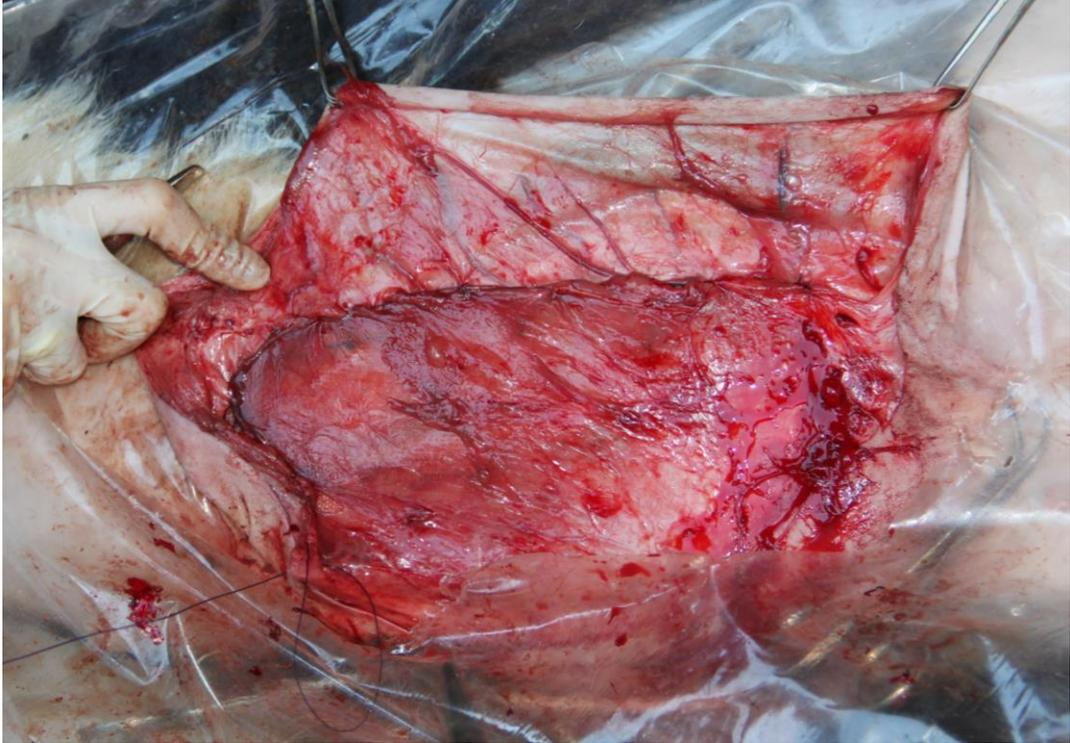

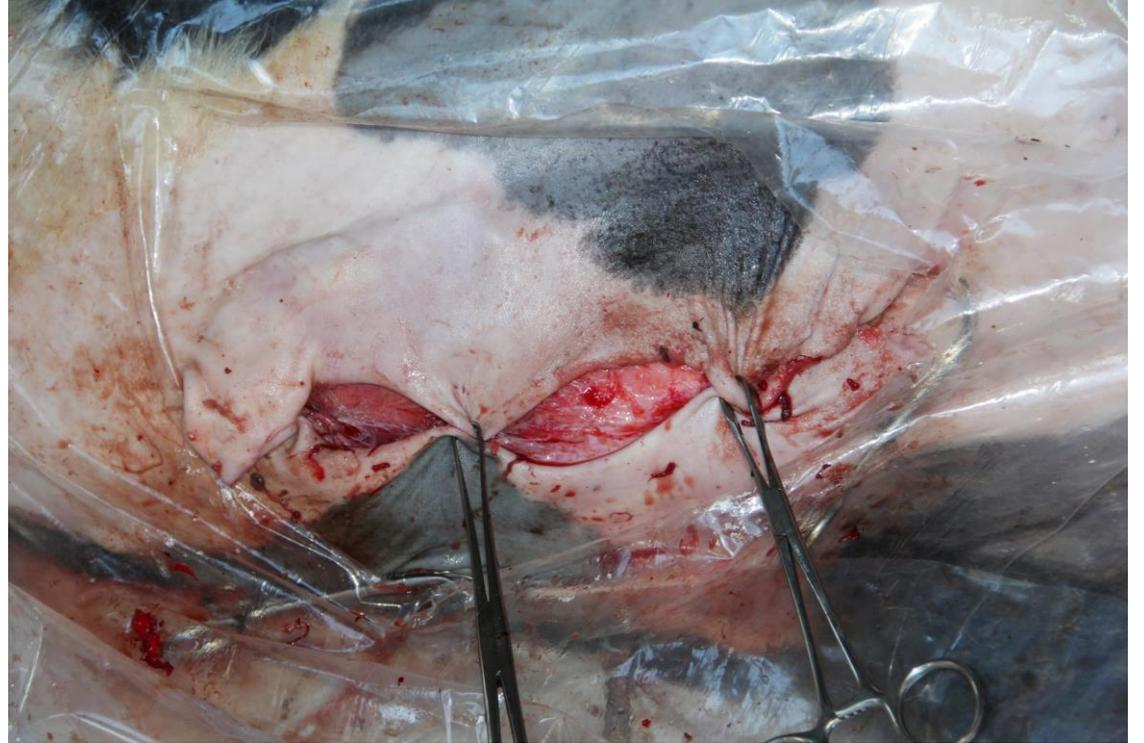

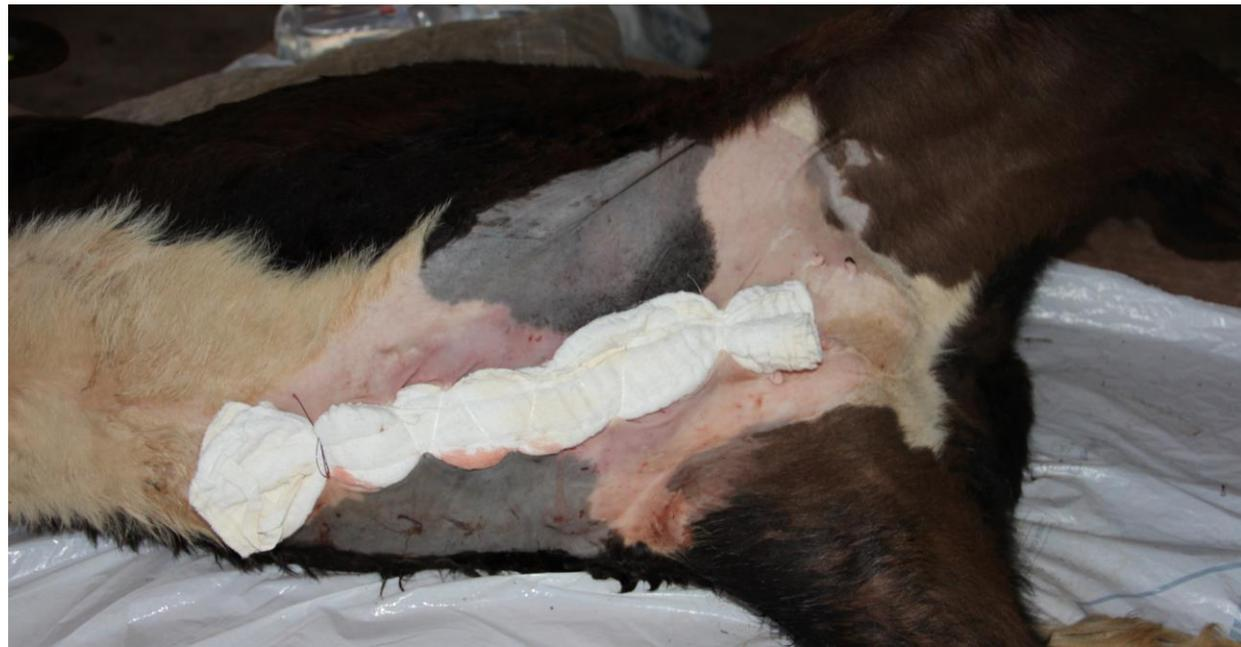

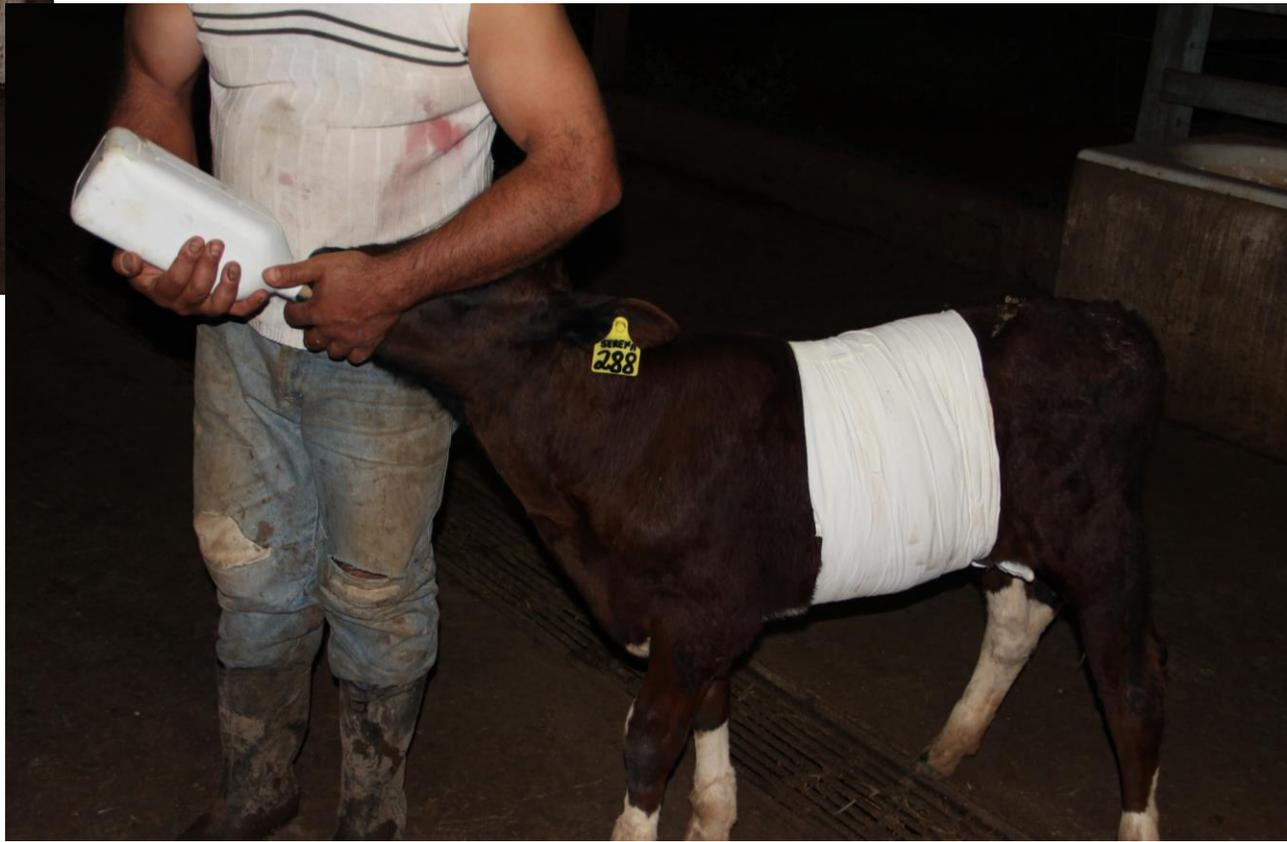

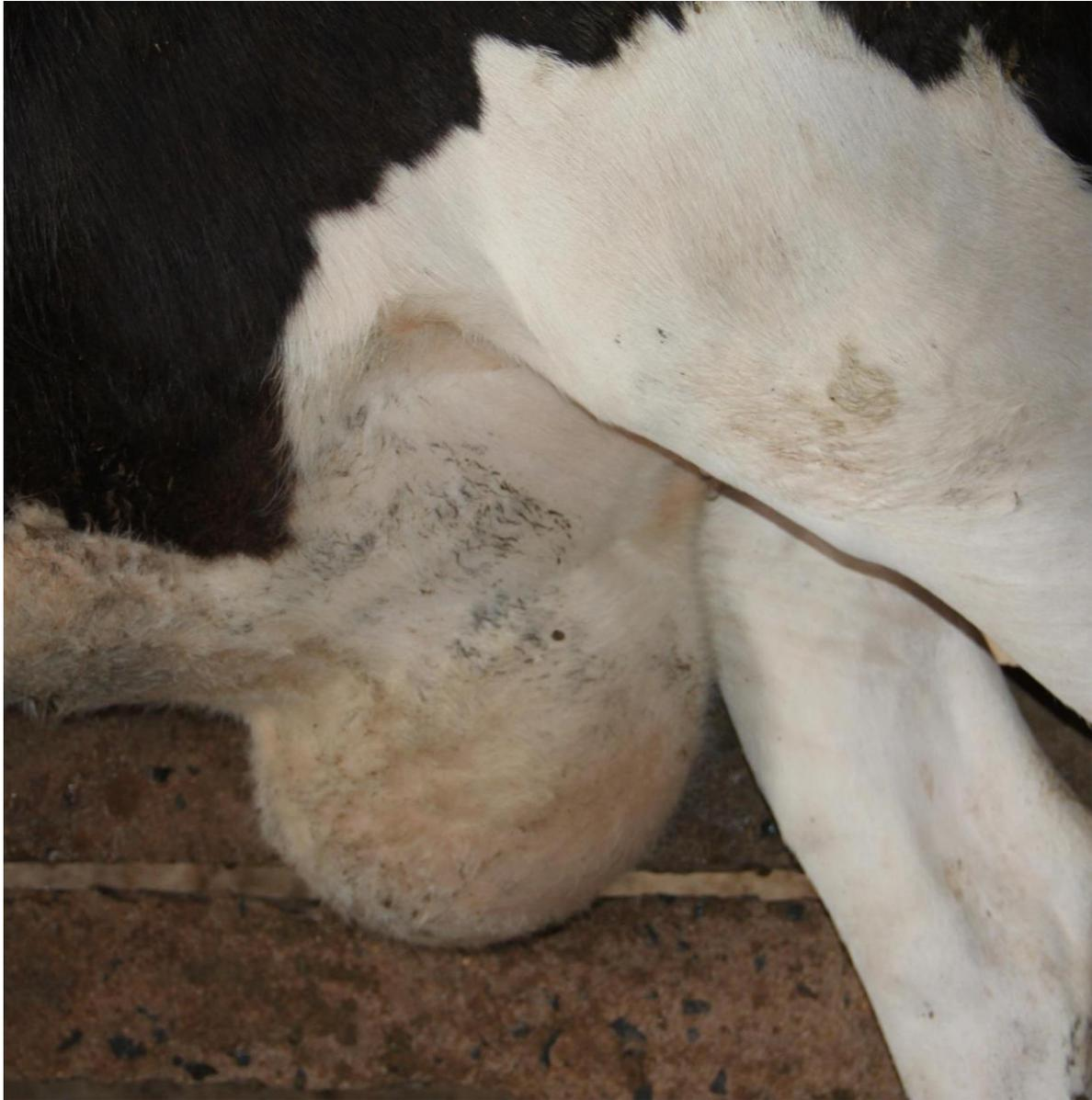

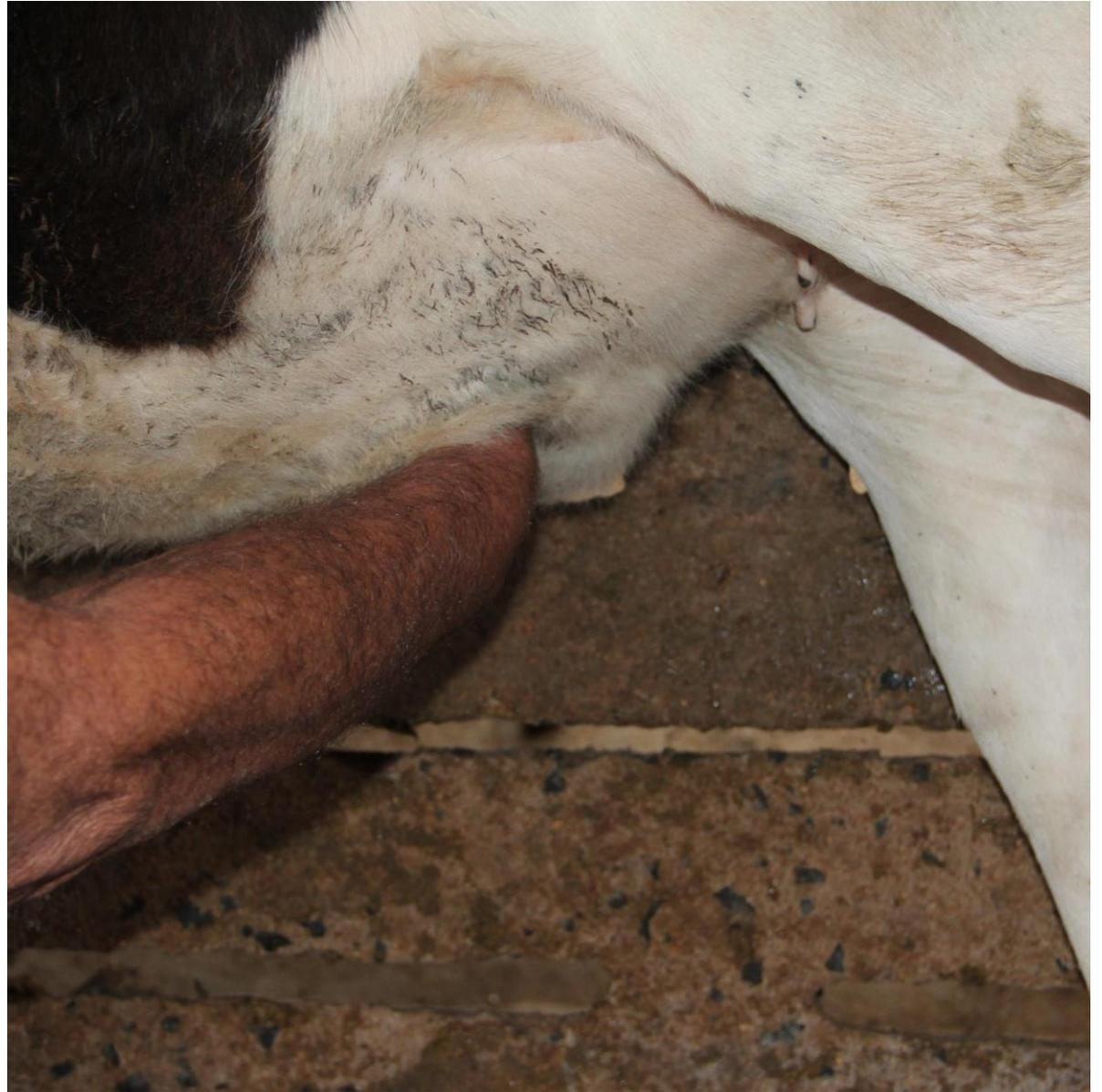

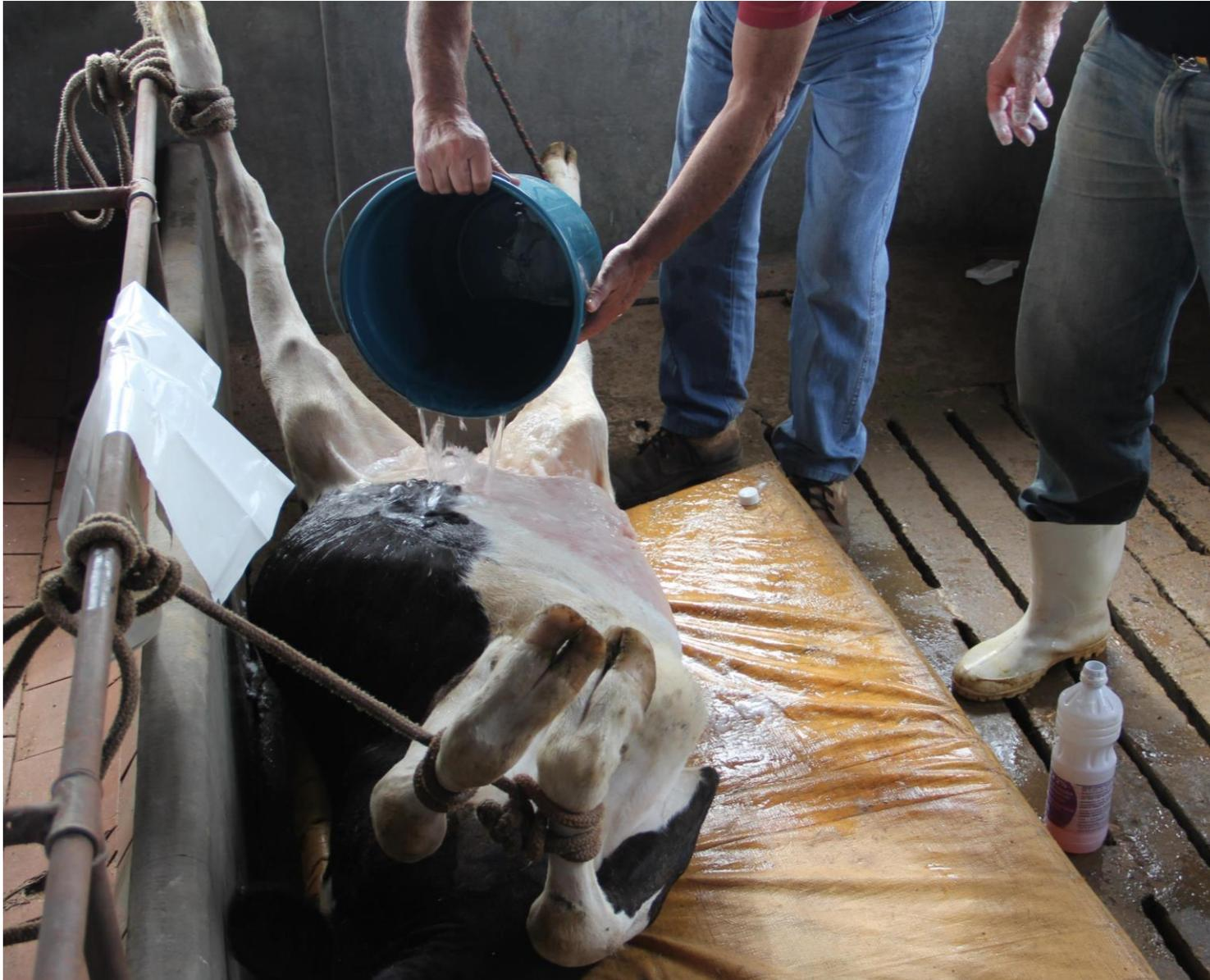

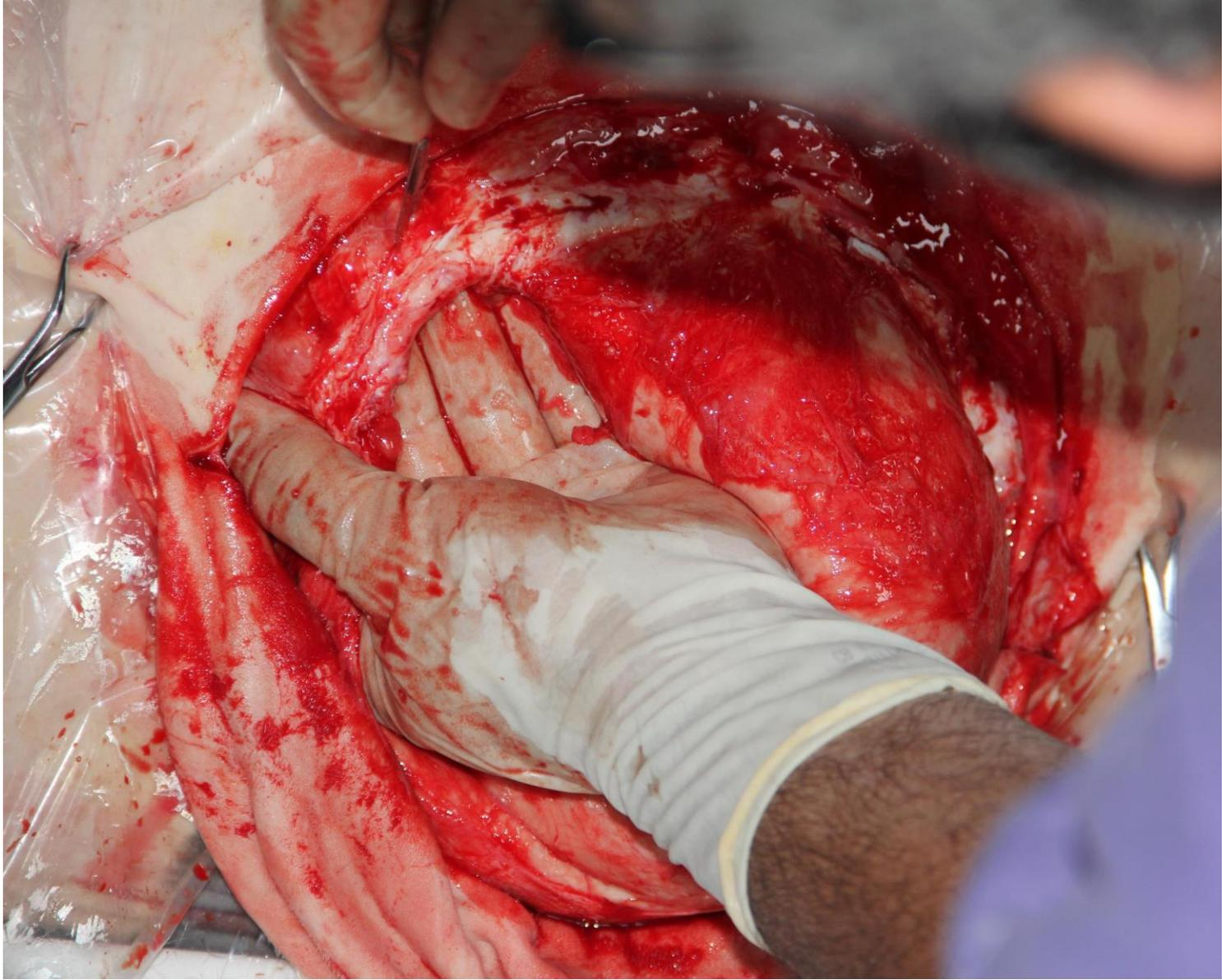

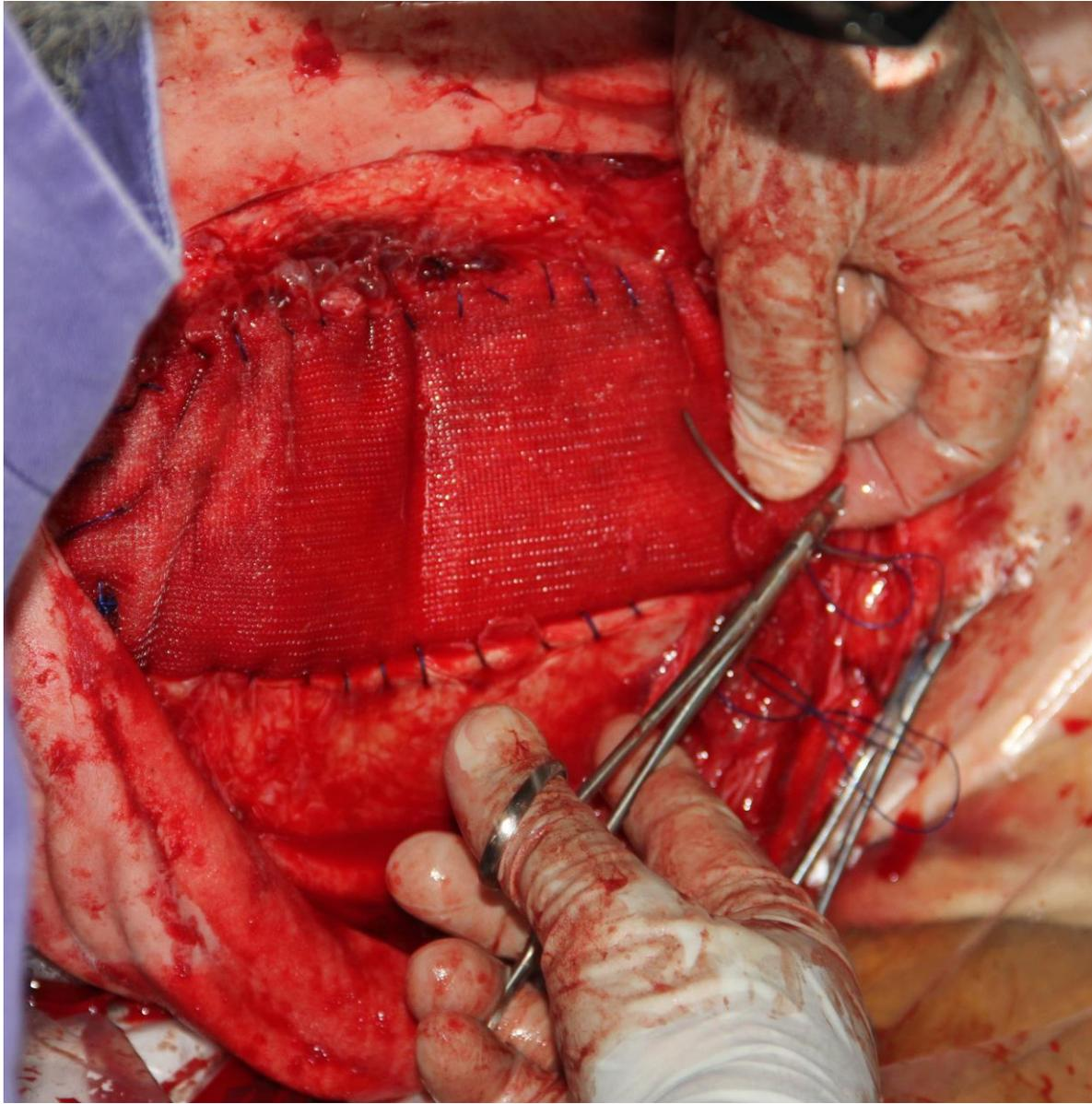

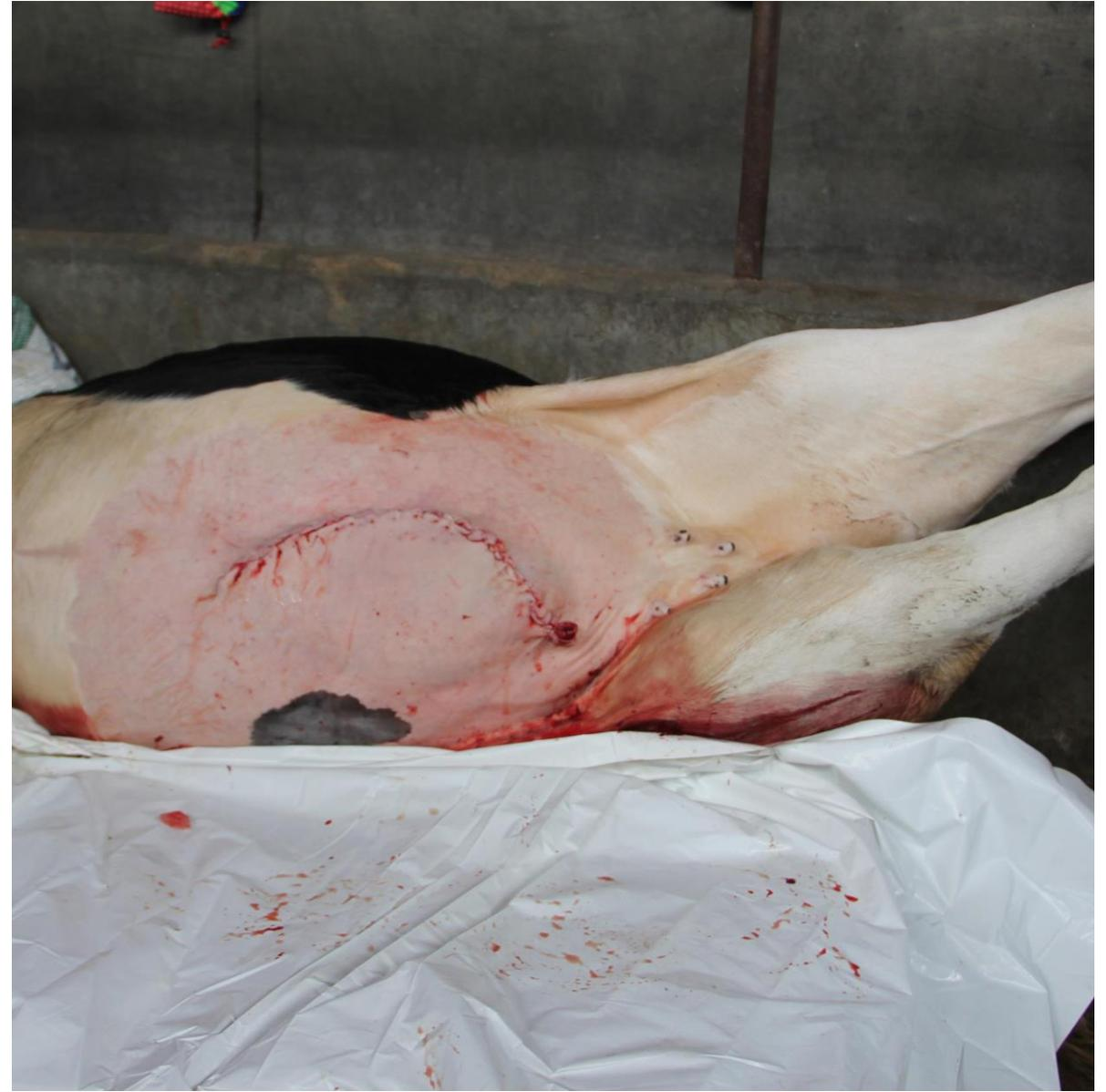

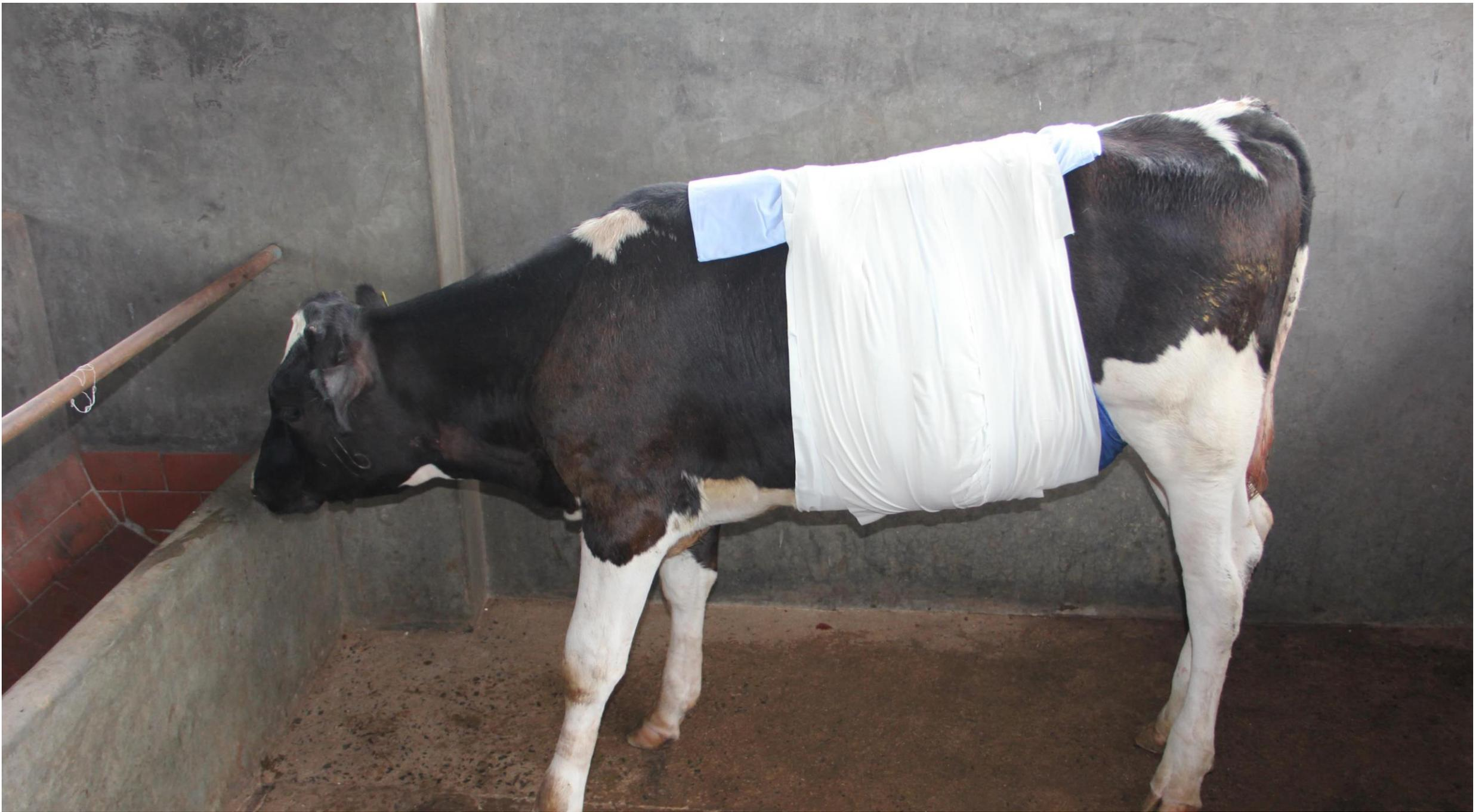

Vulvoplastia – pneumovagina e neoplasias











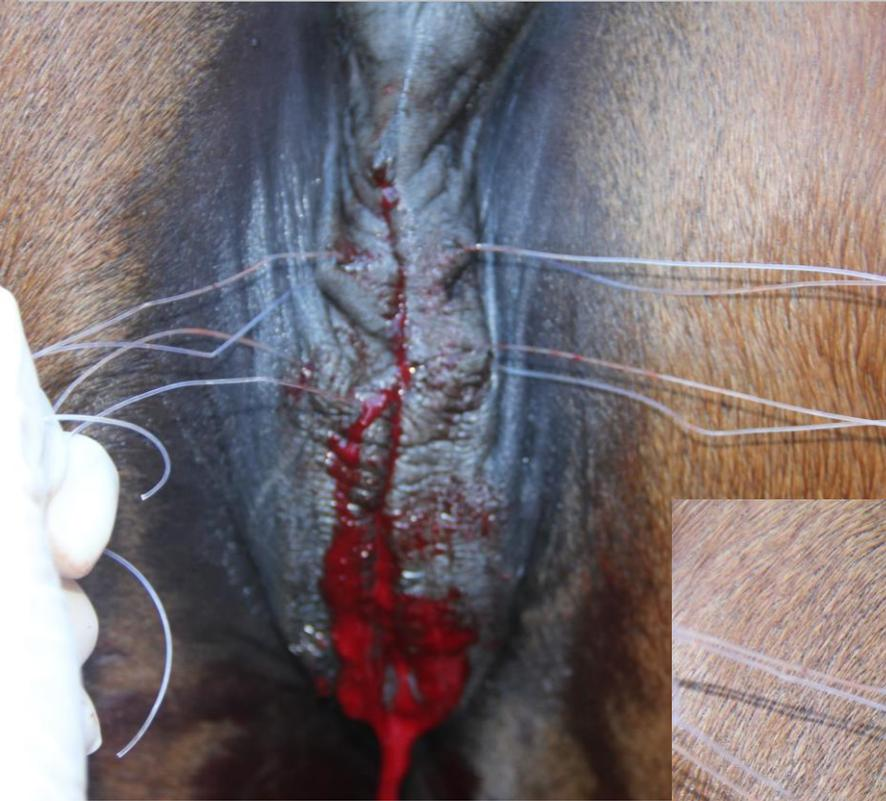

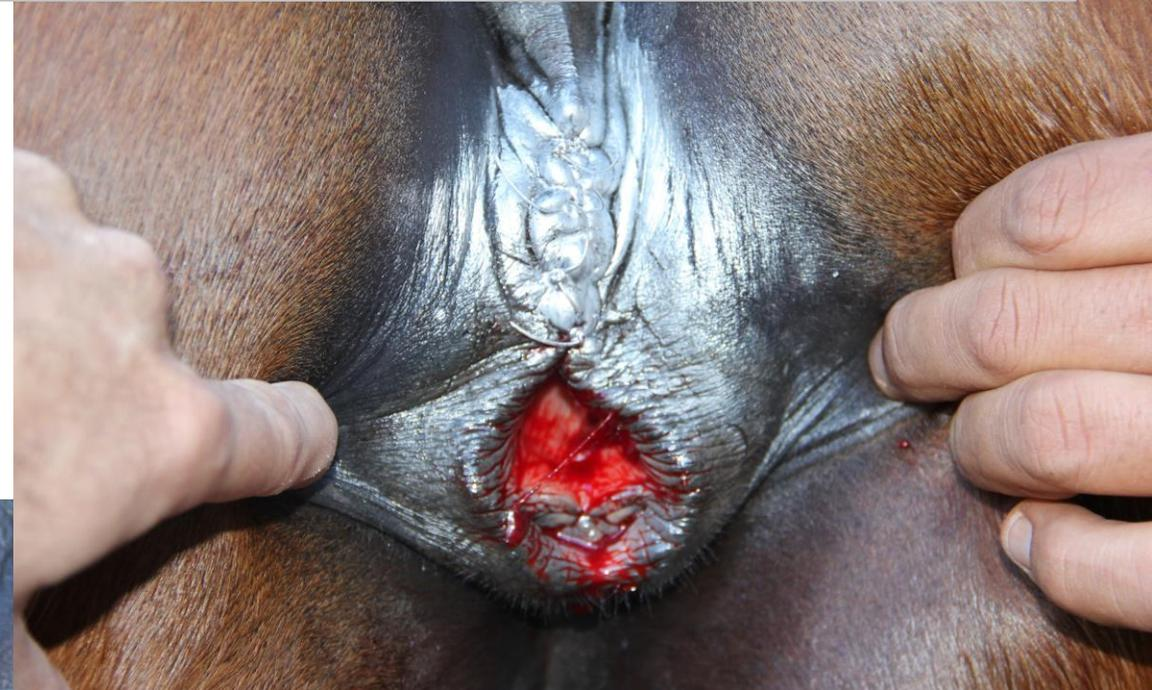

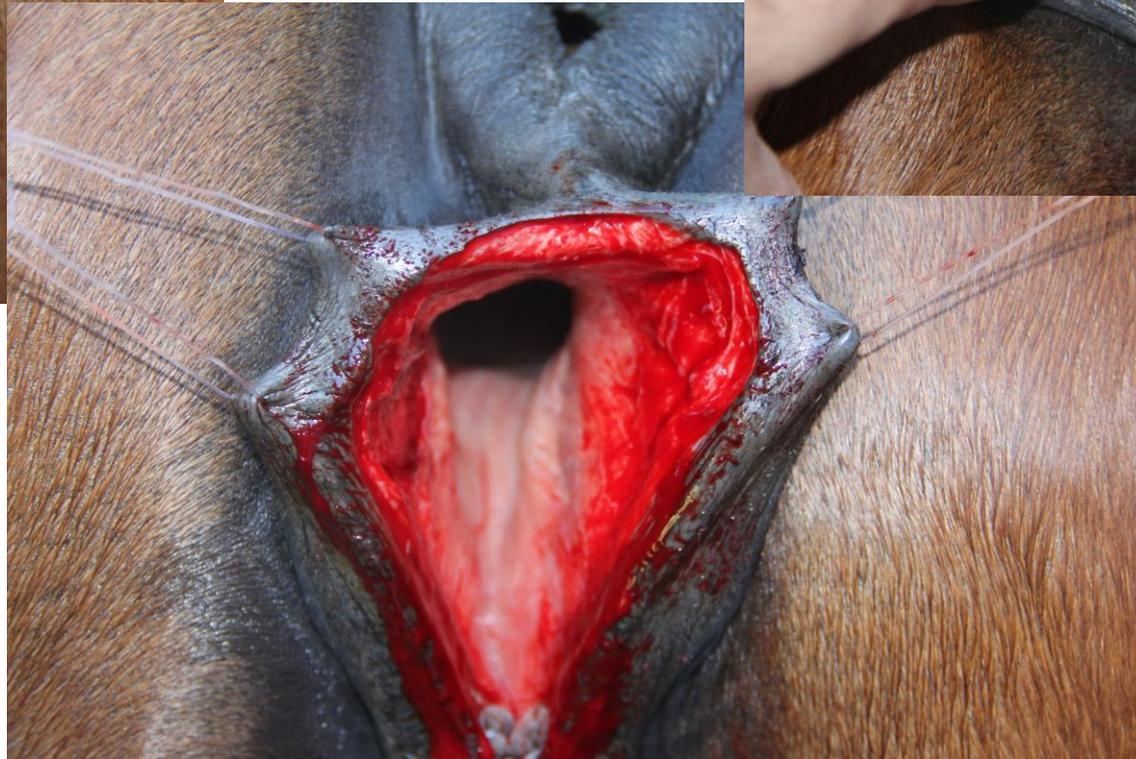

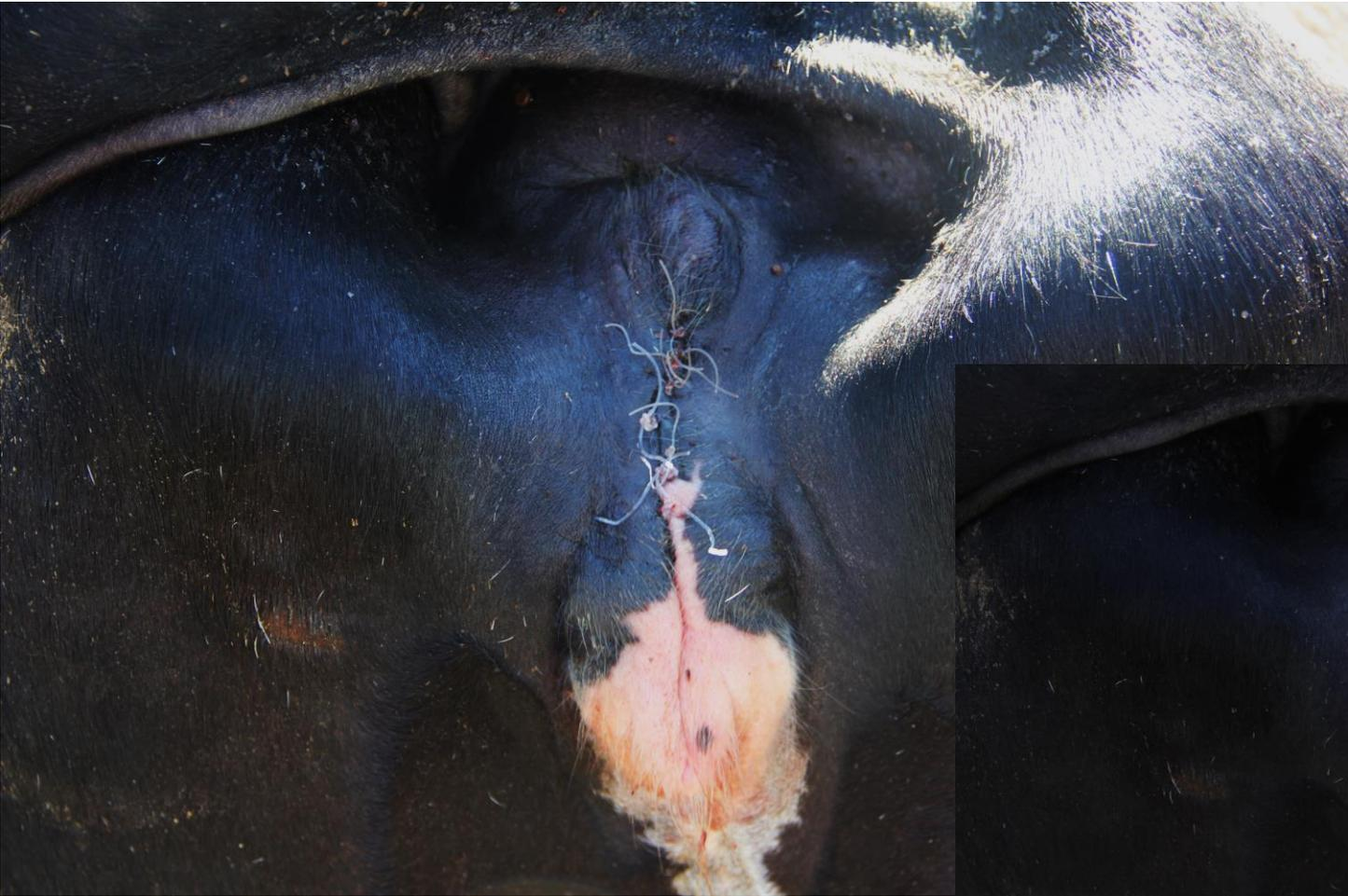

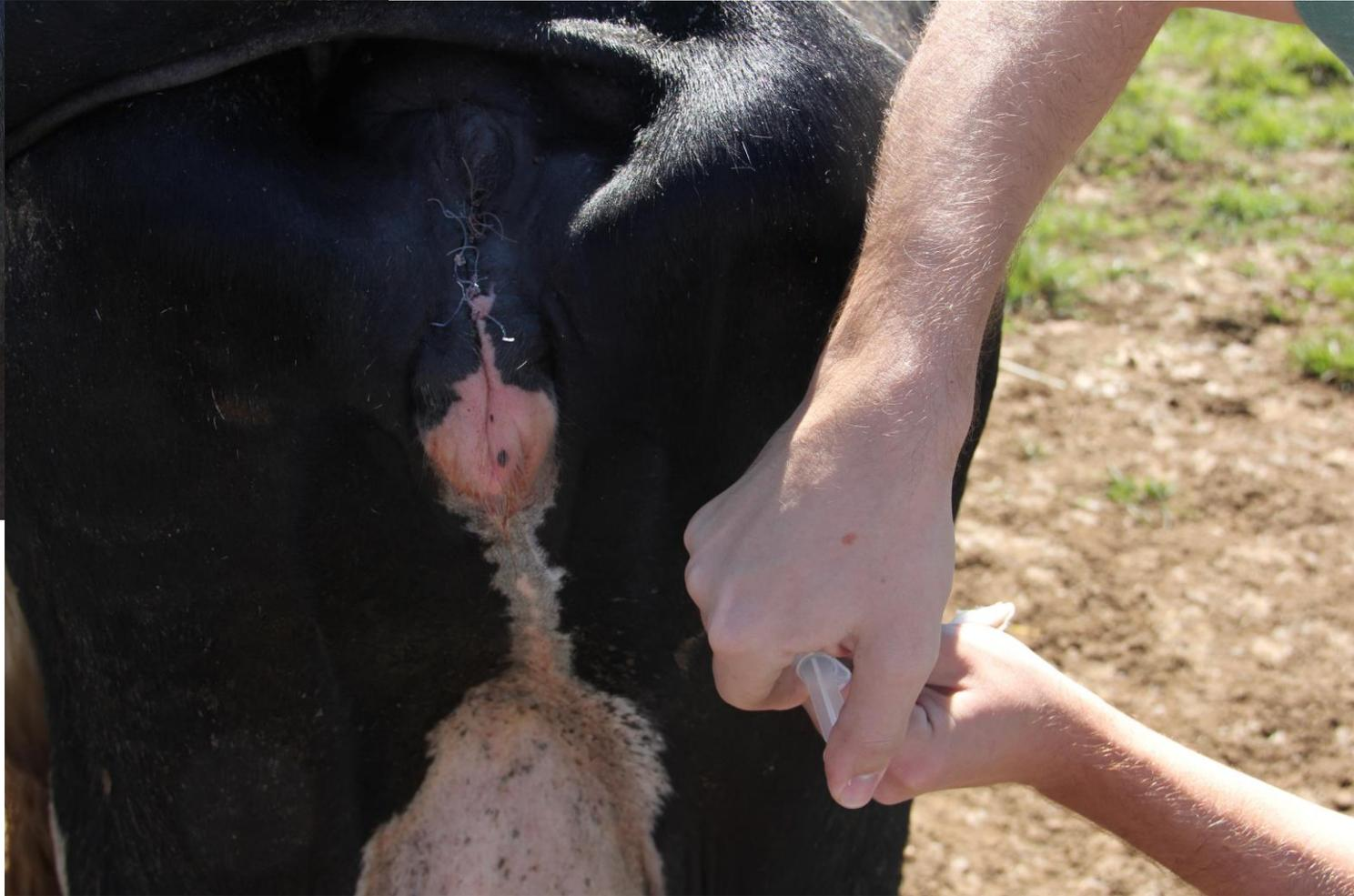

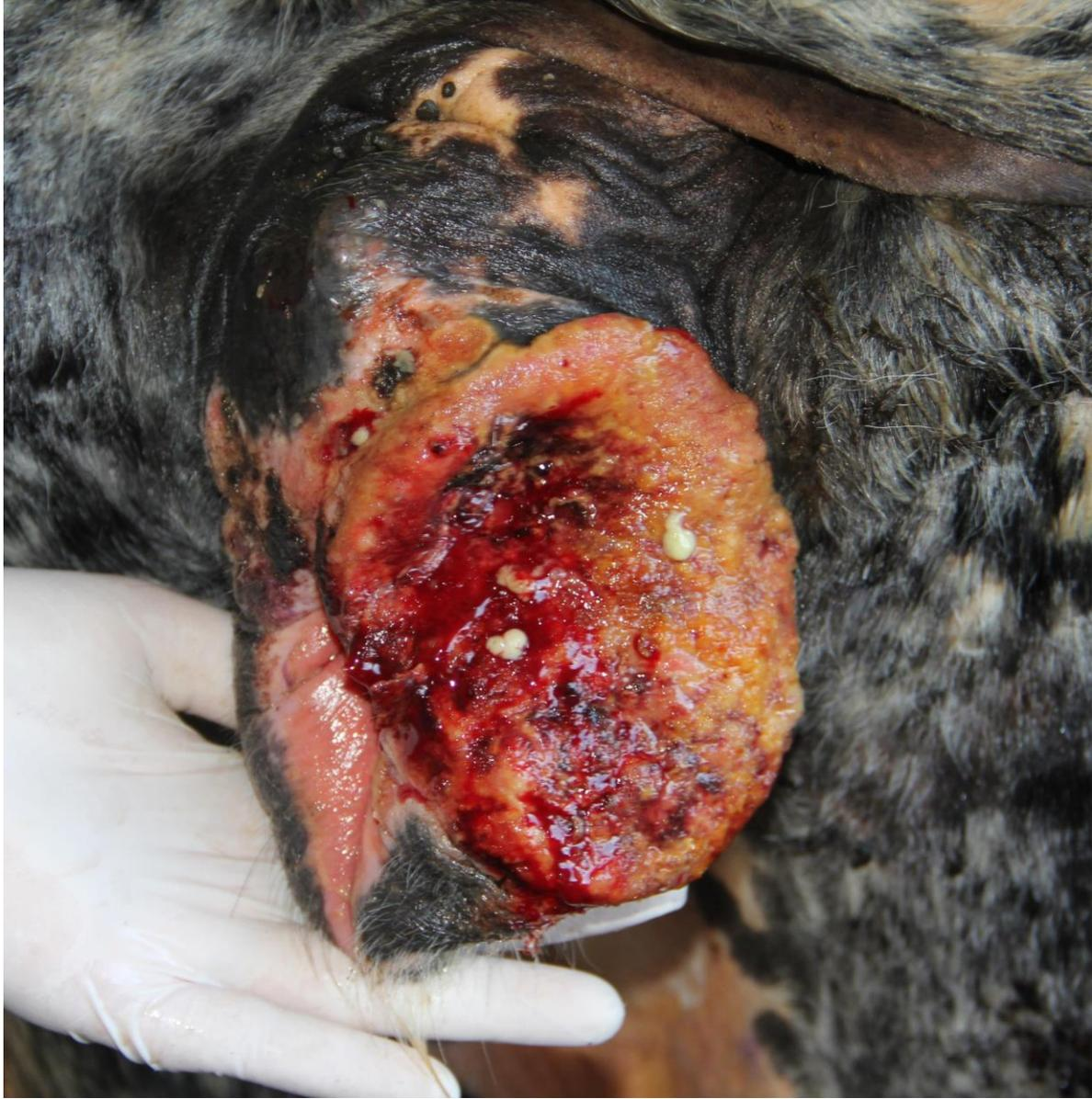

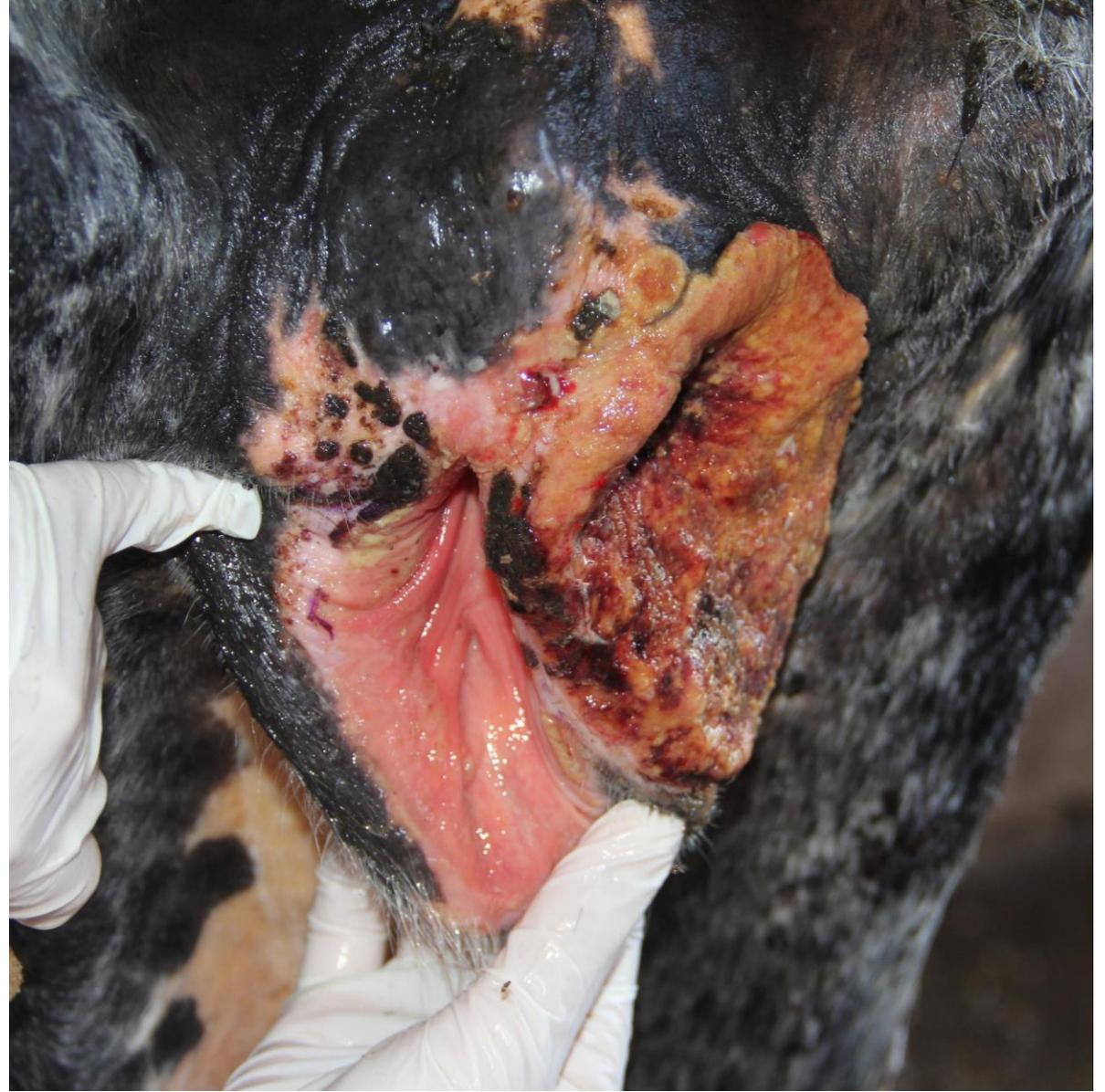

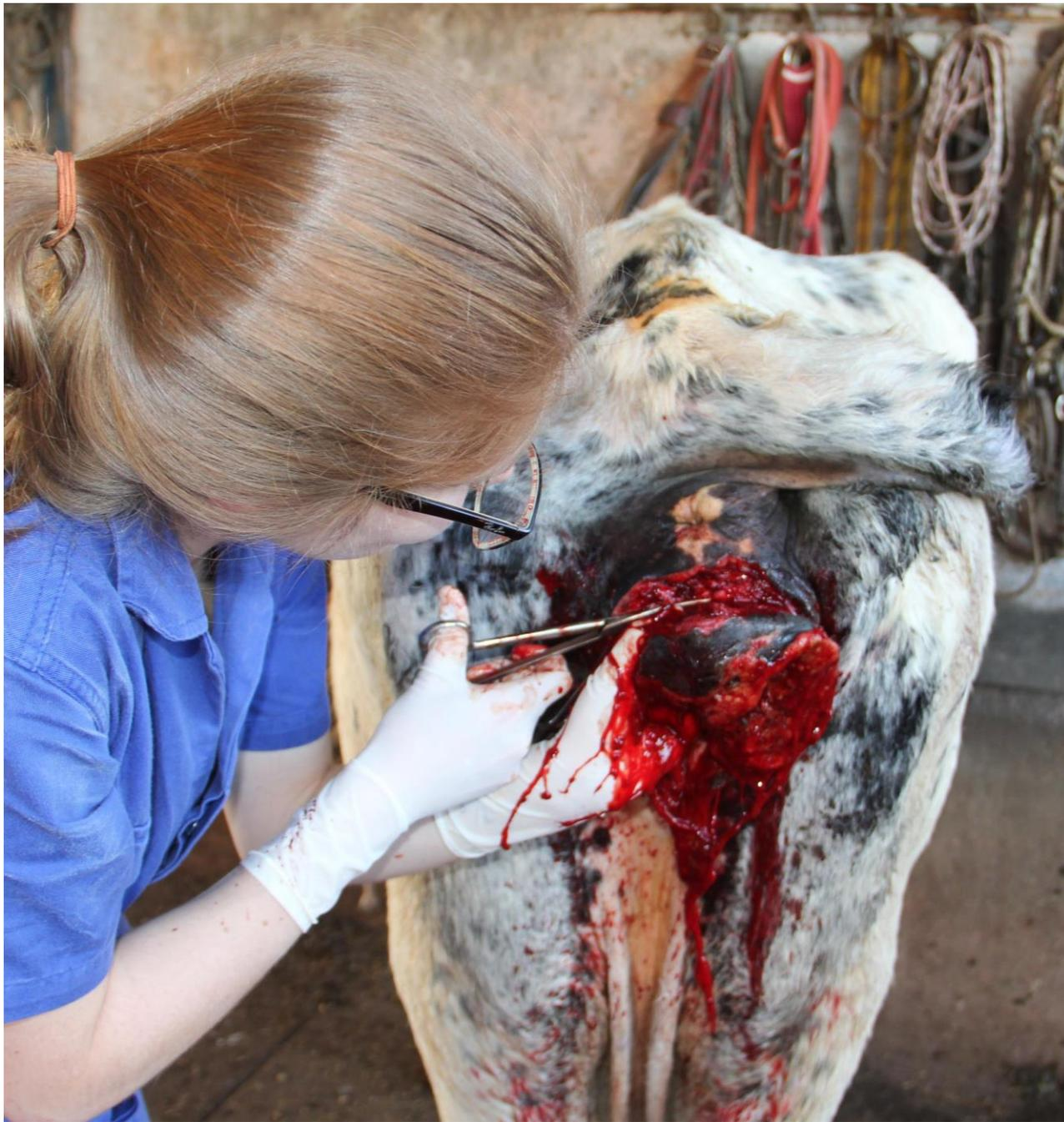

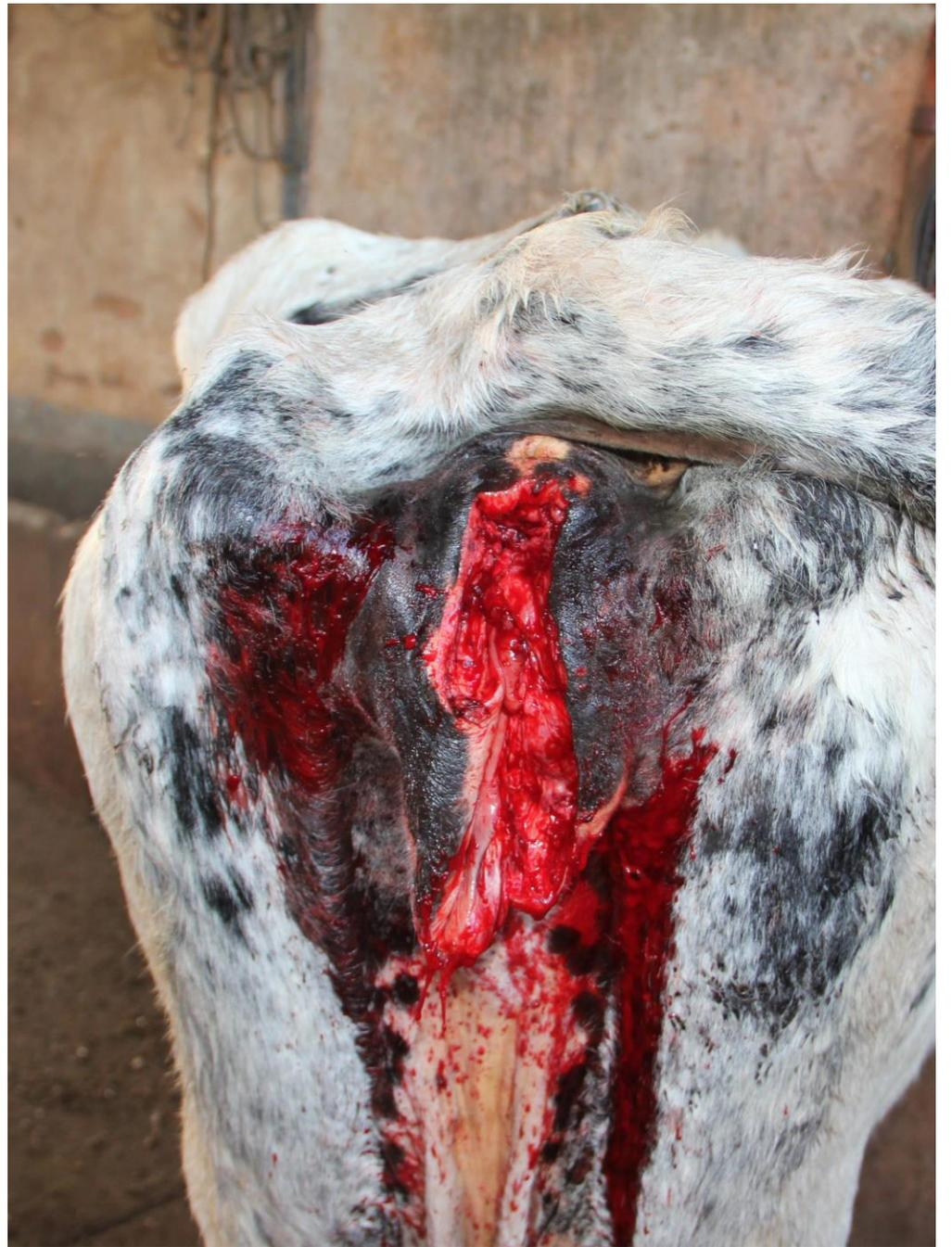

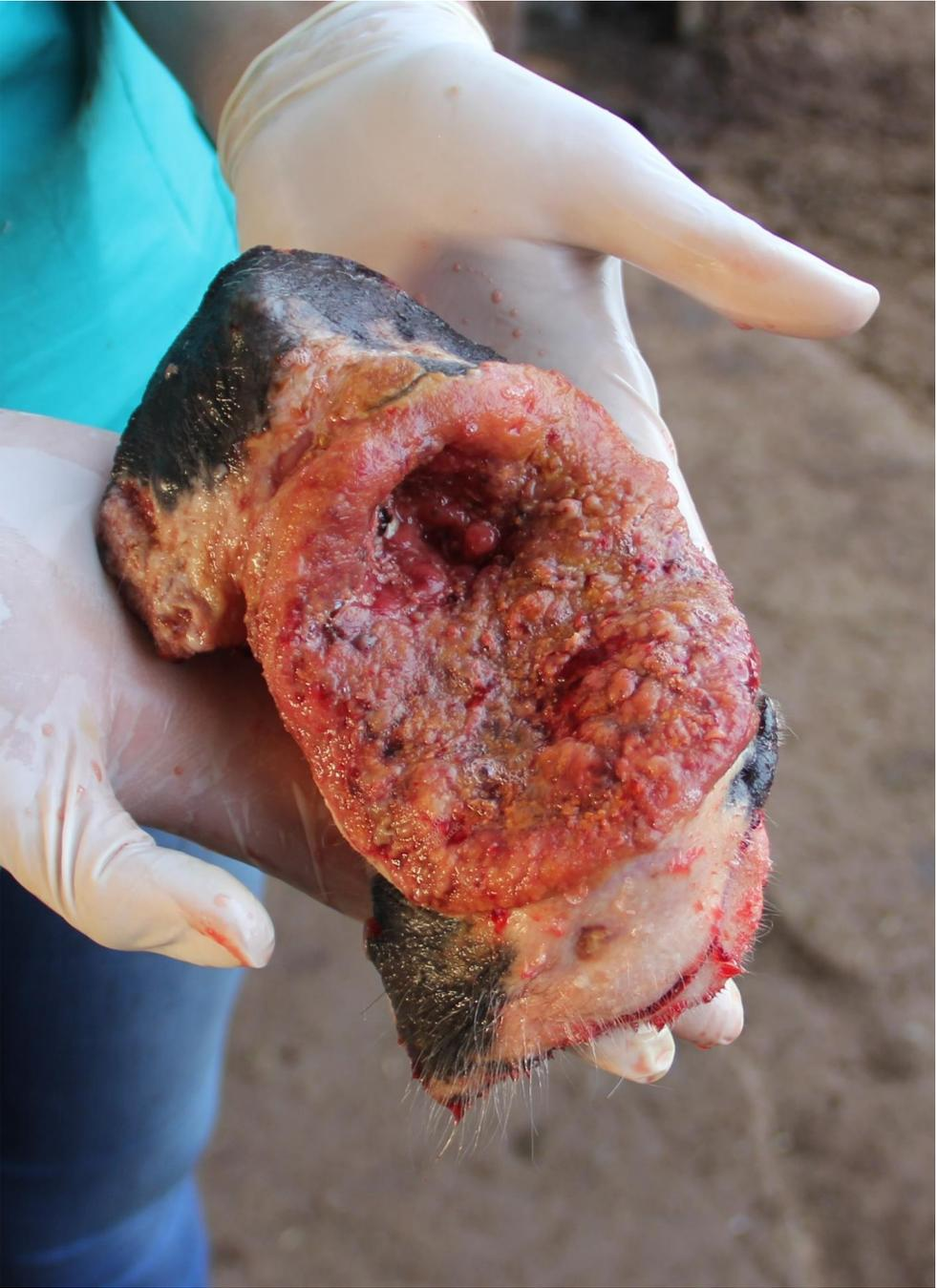

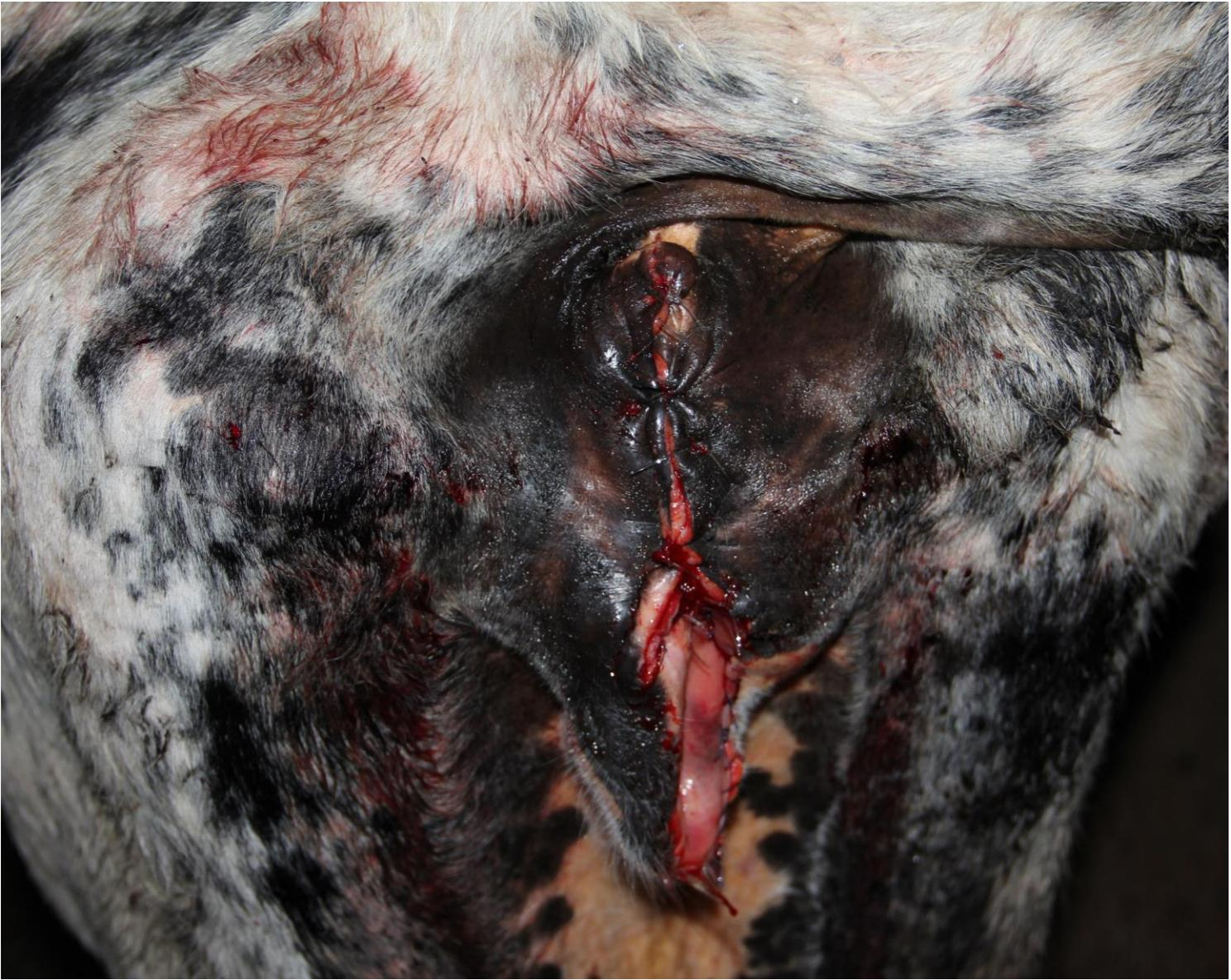

Feridas em pênis e prepúcio





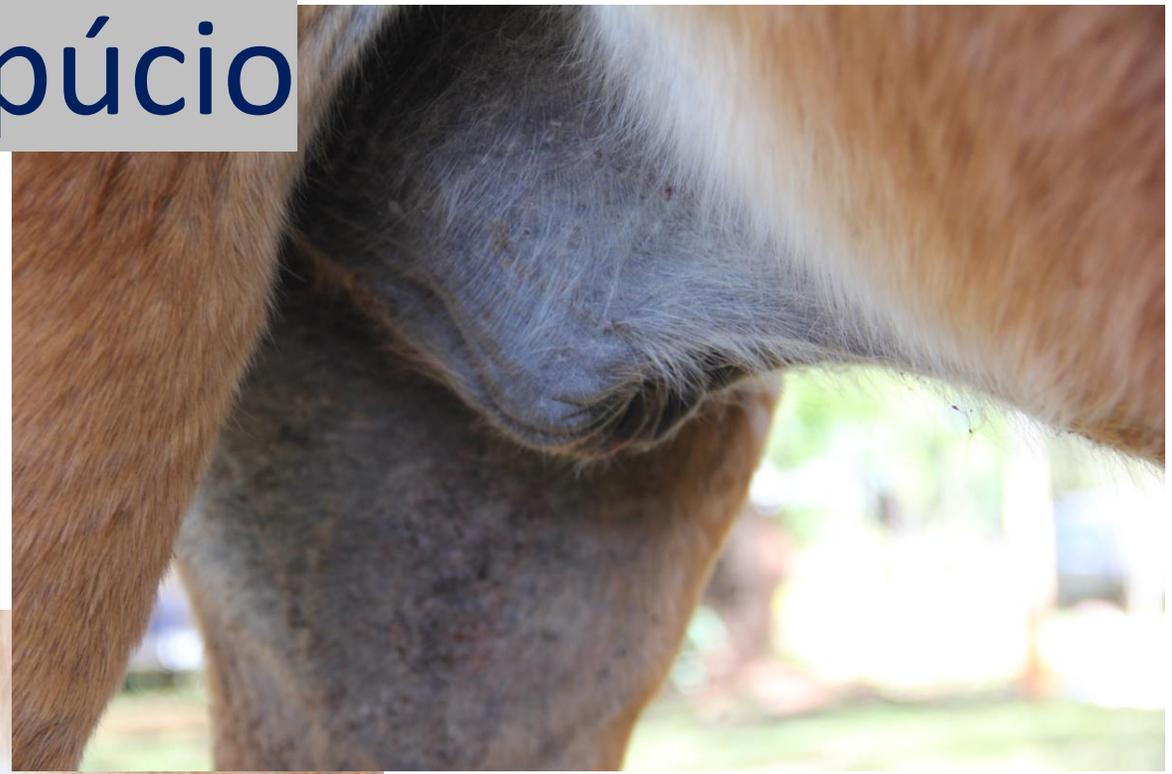

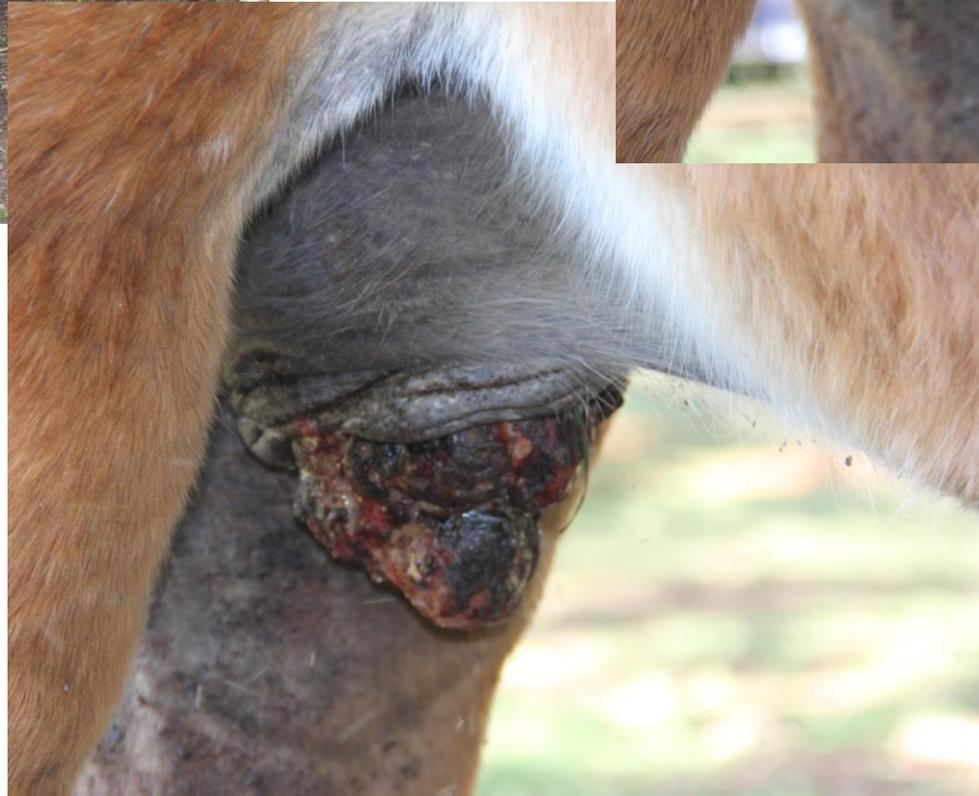

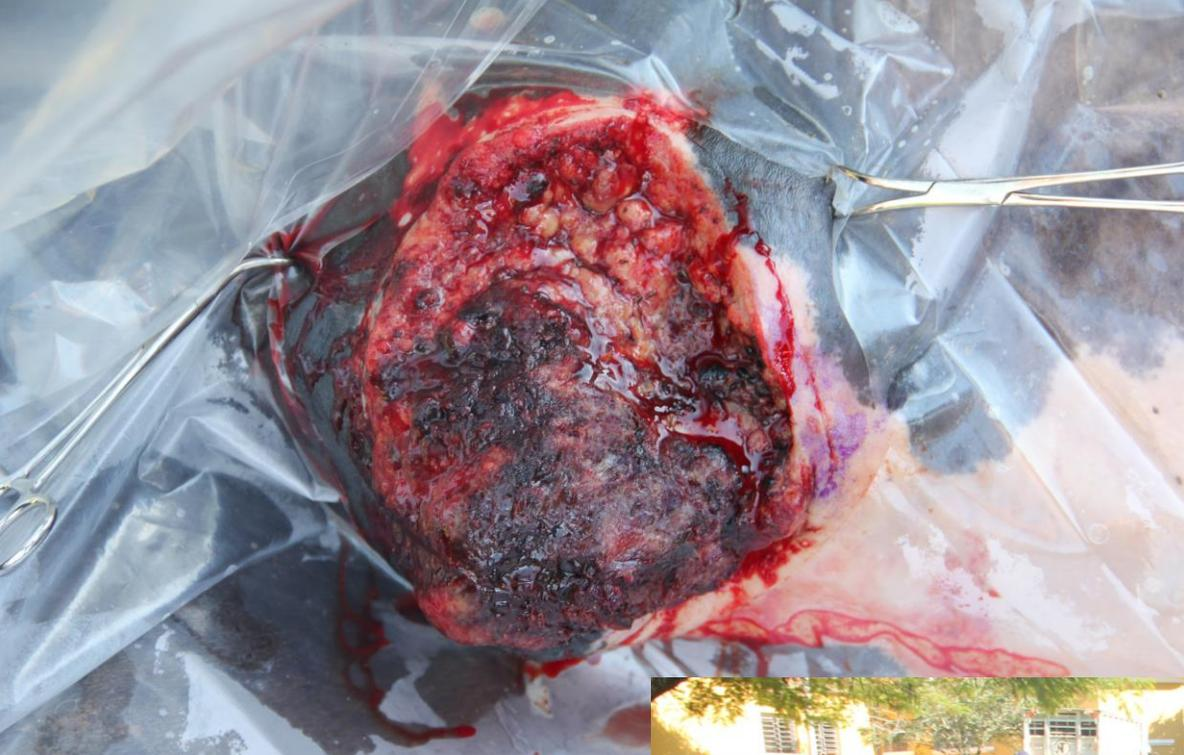

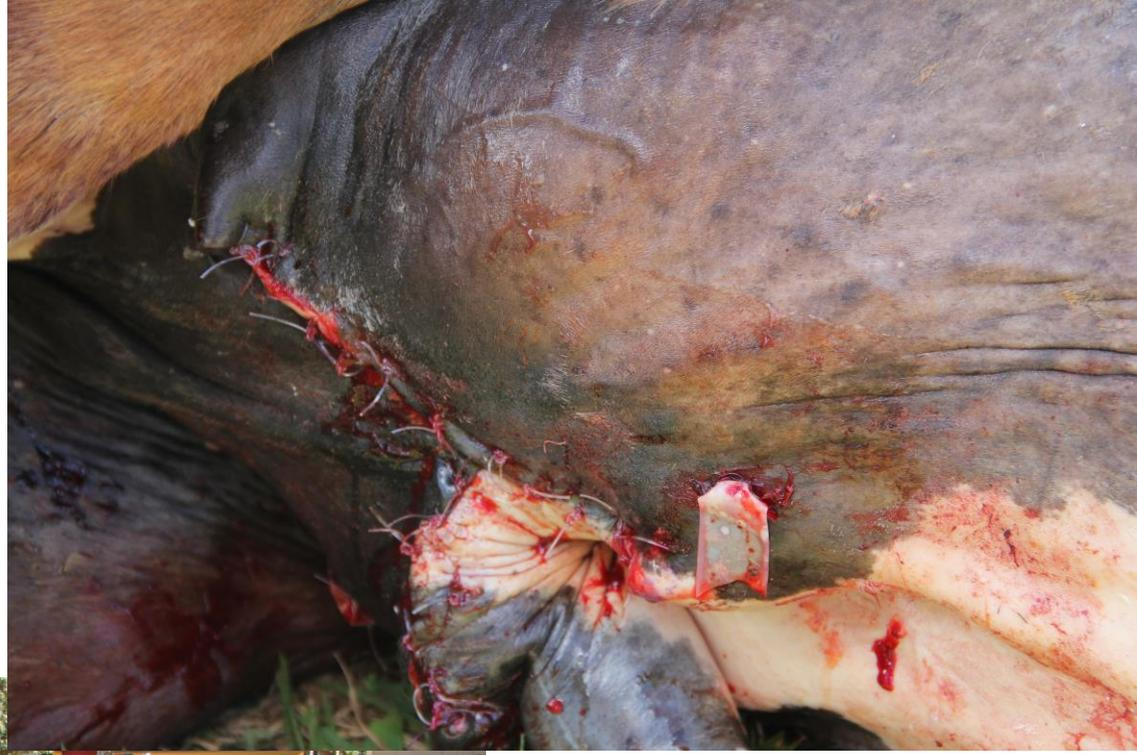

Diagnóstico diferencial

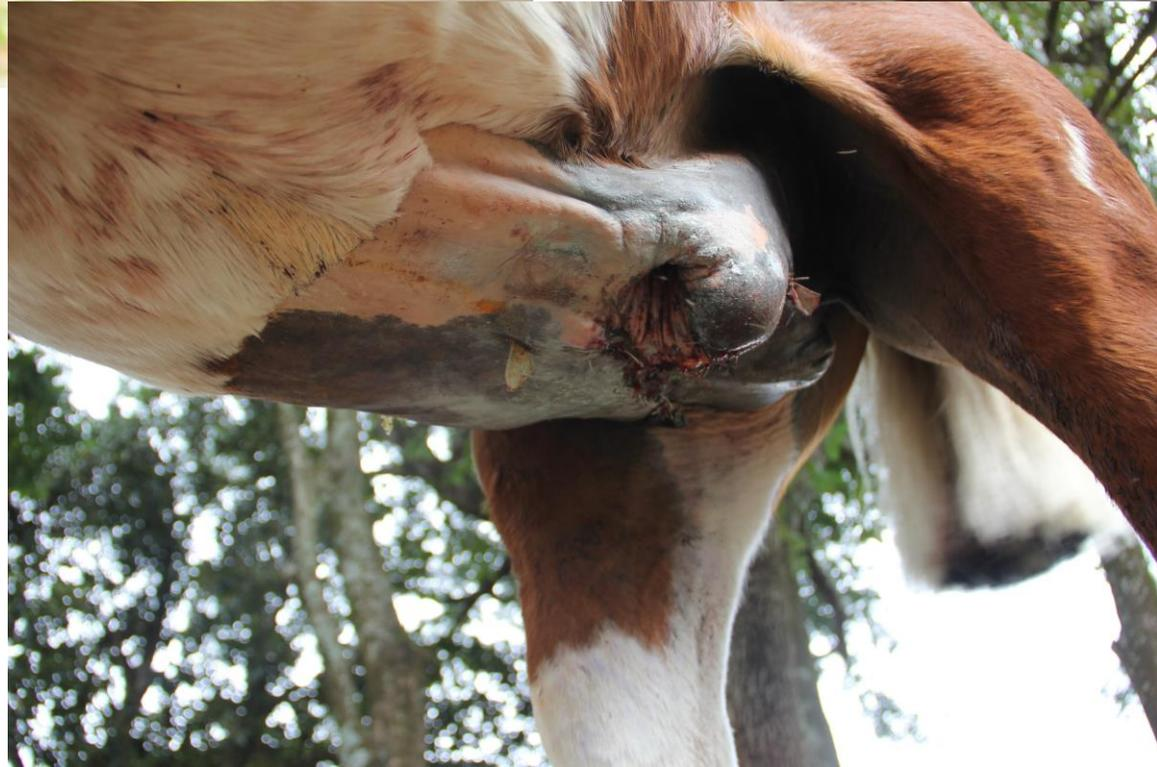

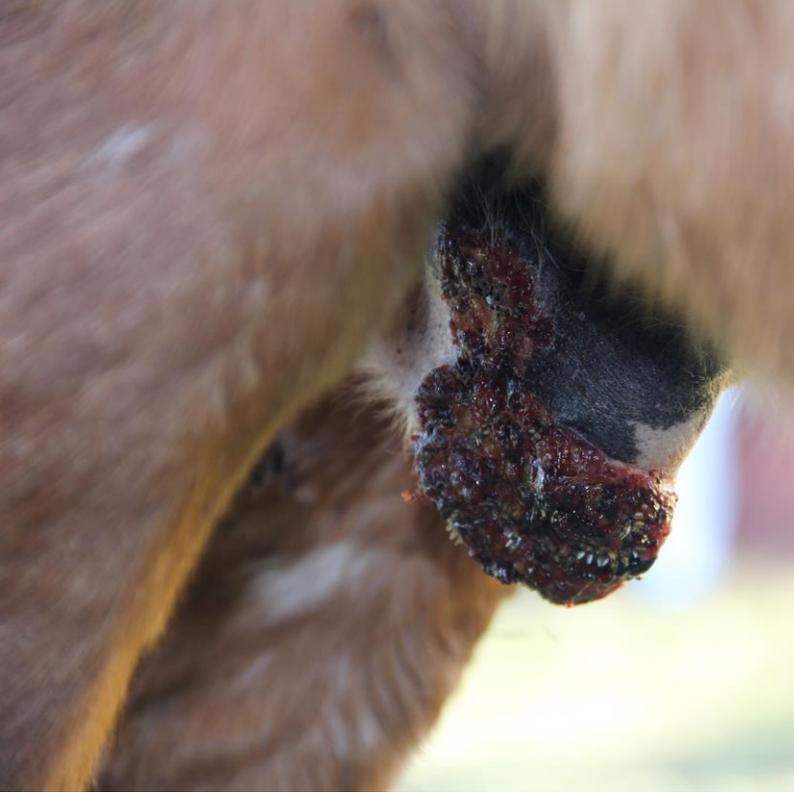

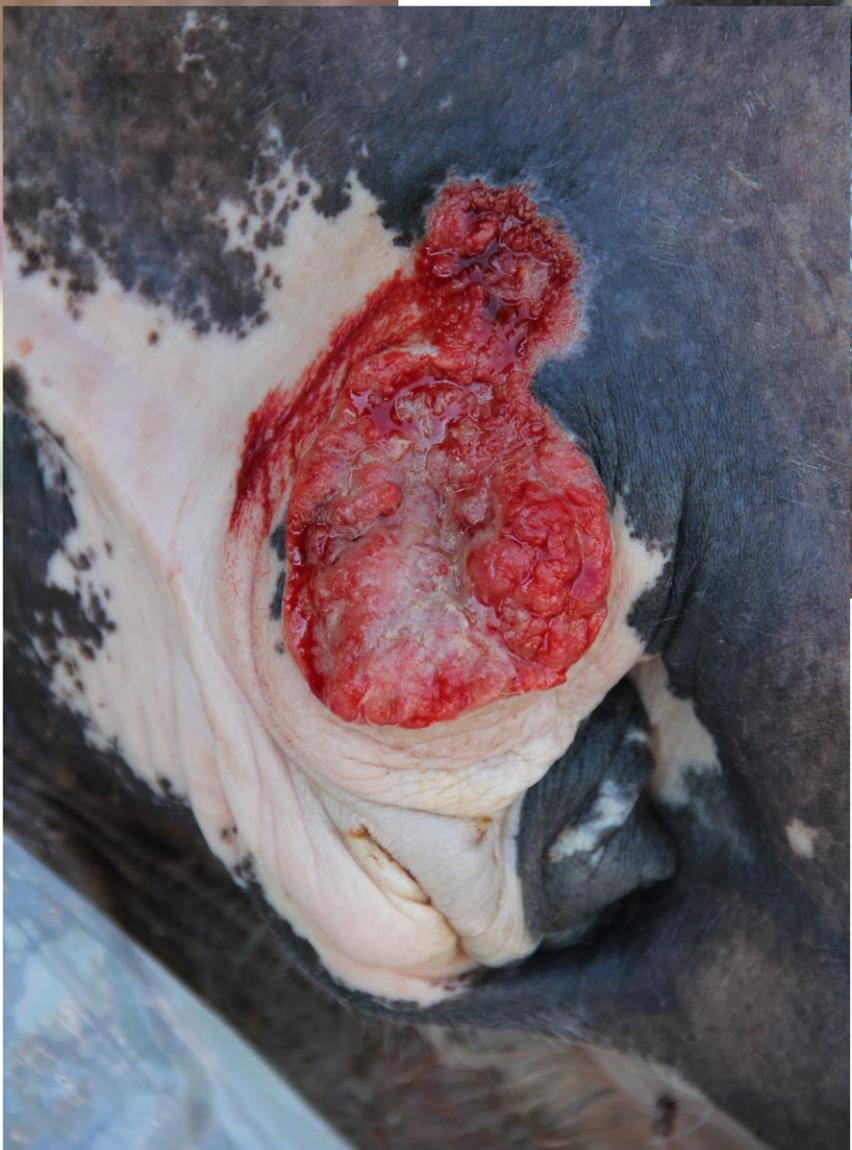

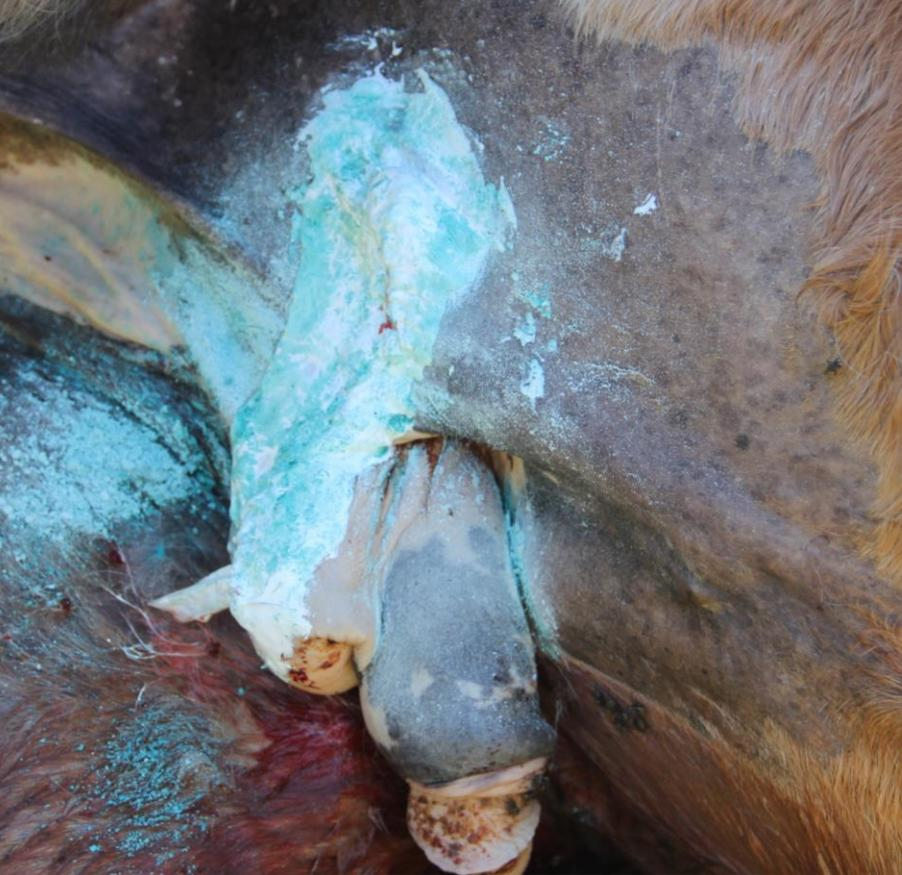

Acrobustite



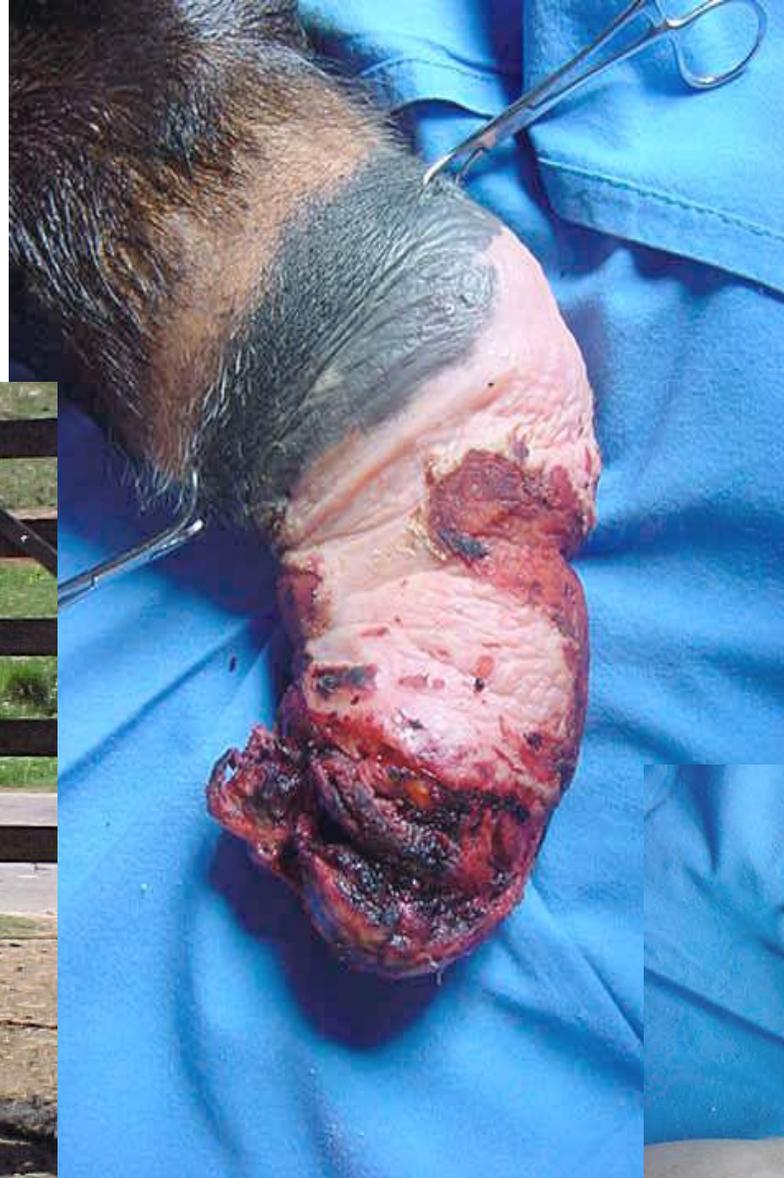

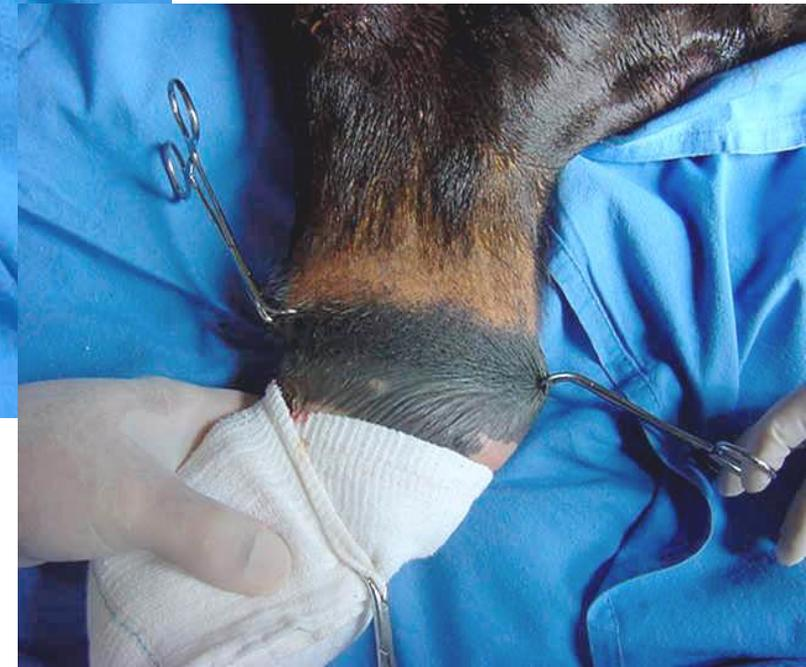

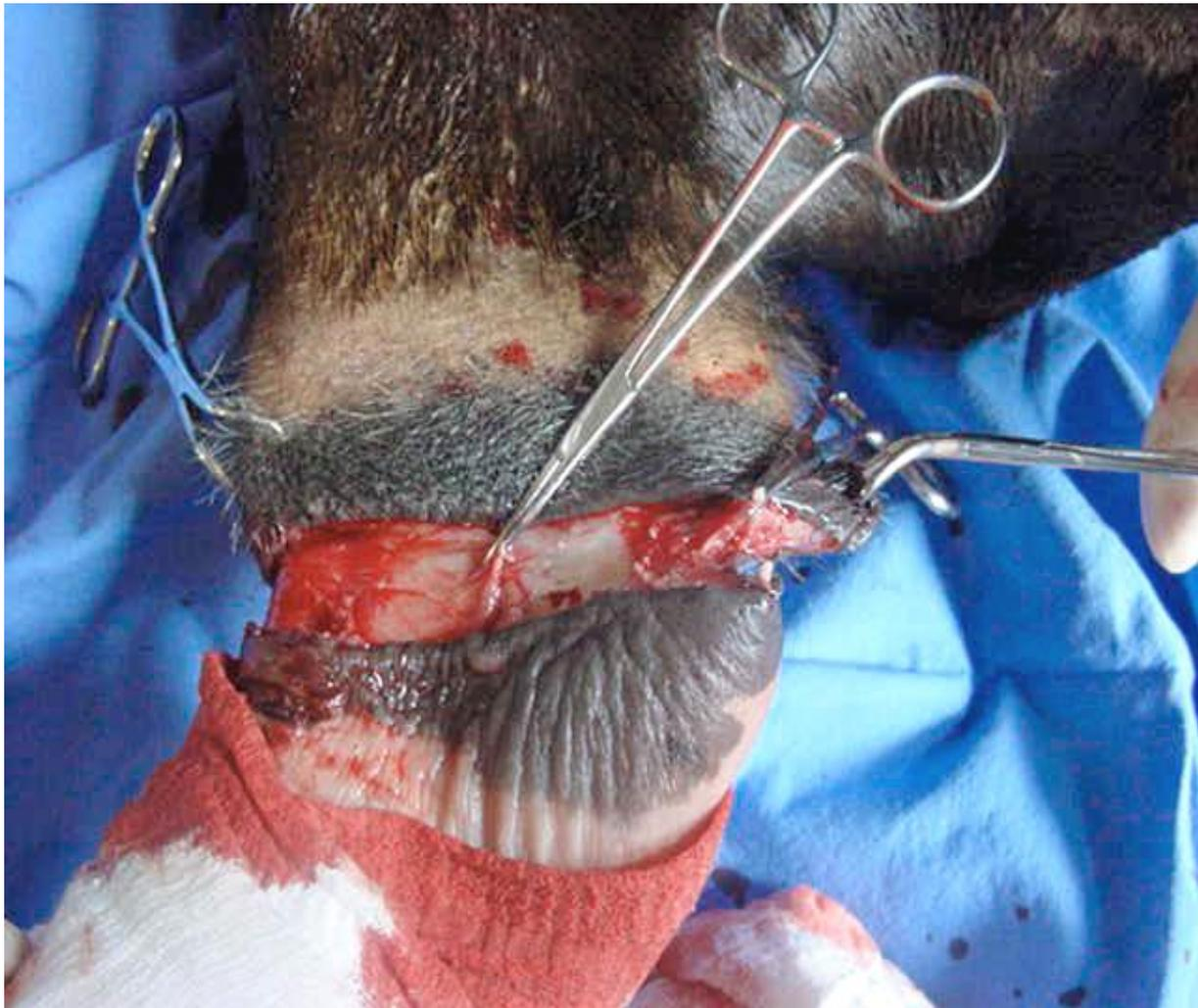

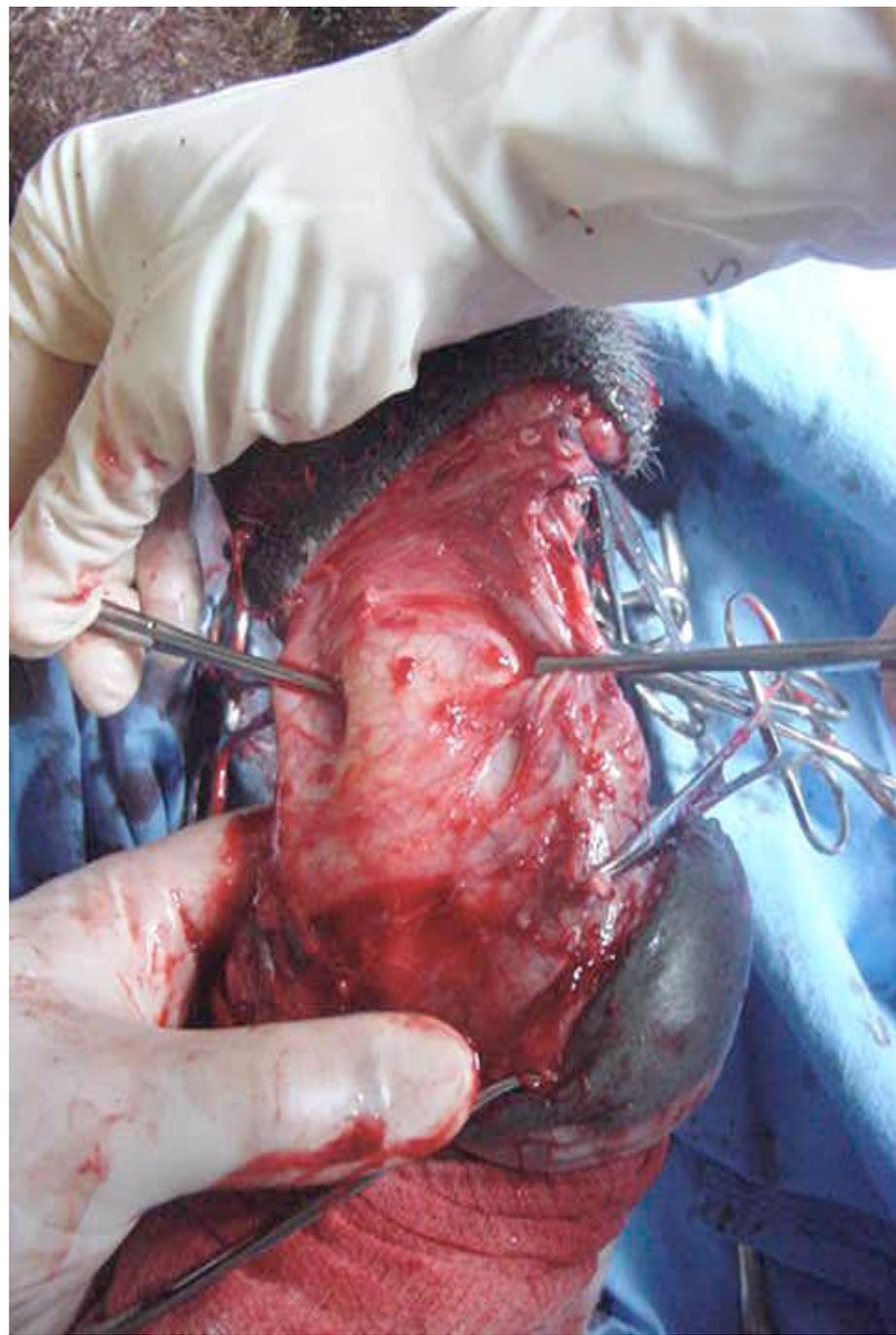

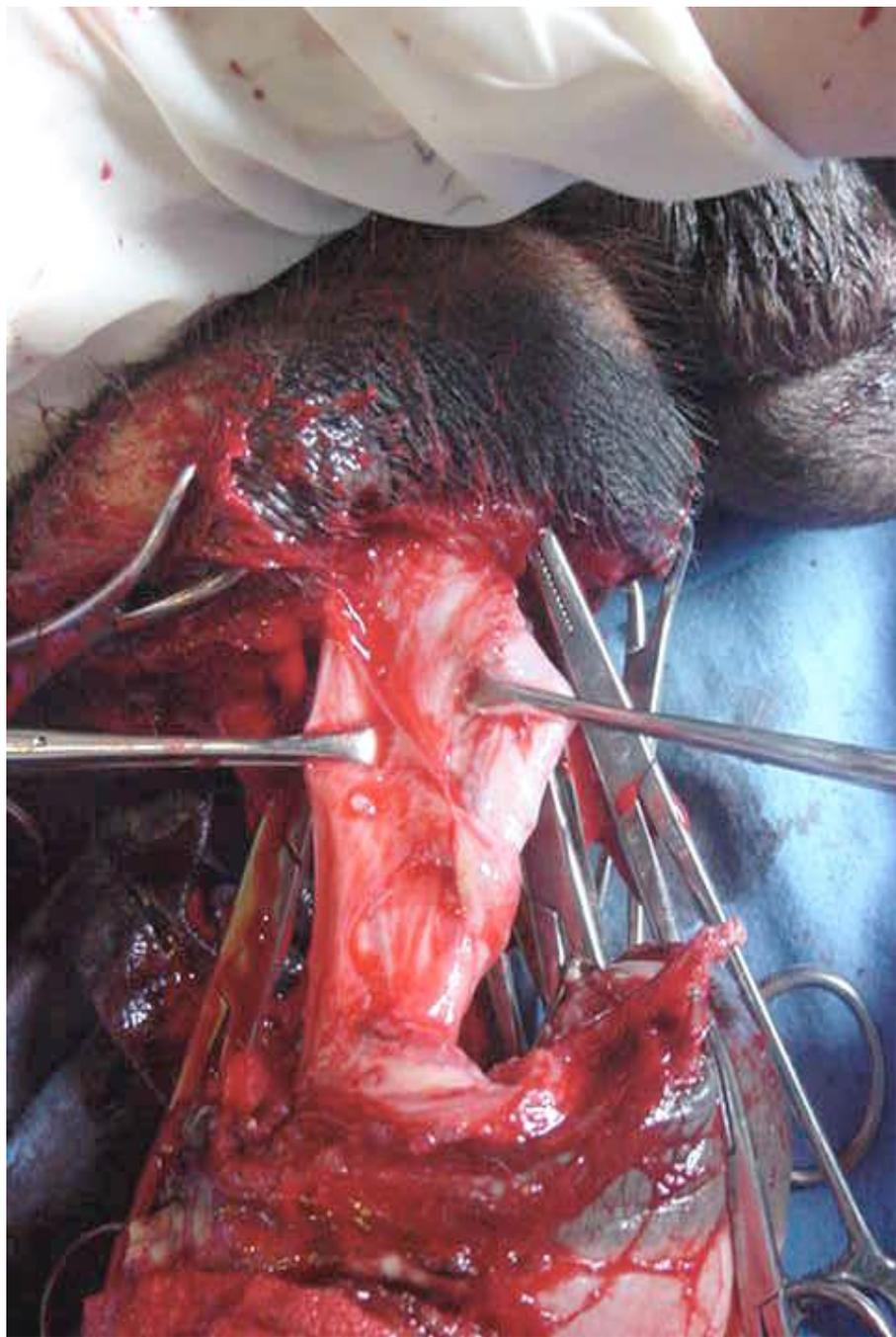

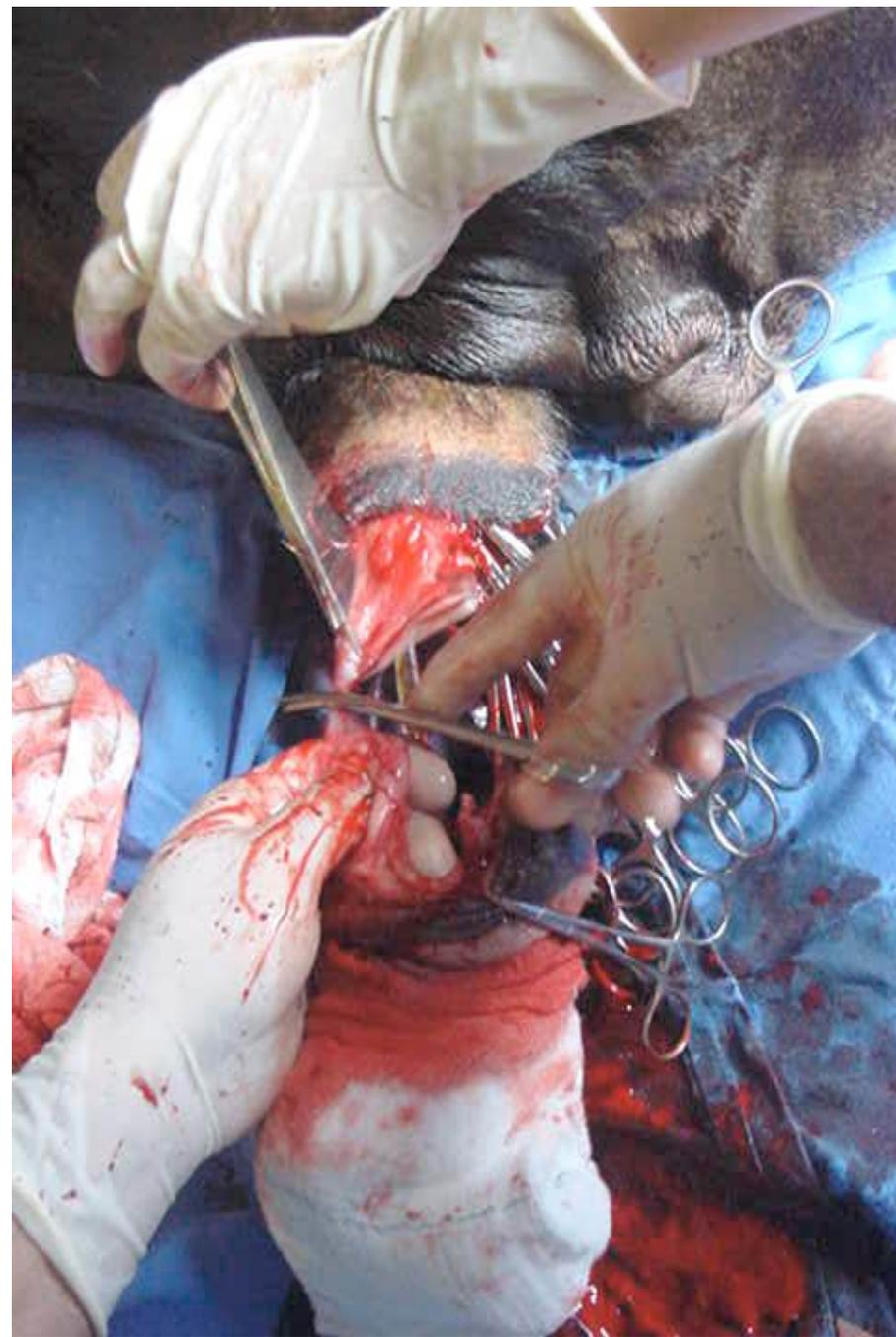

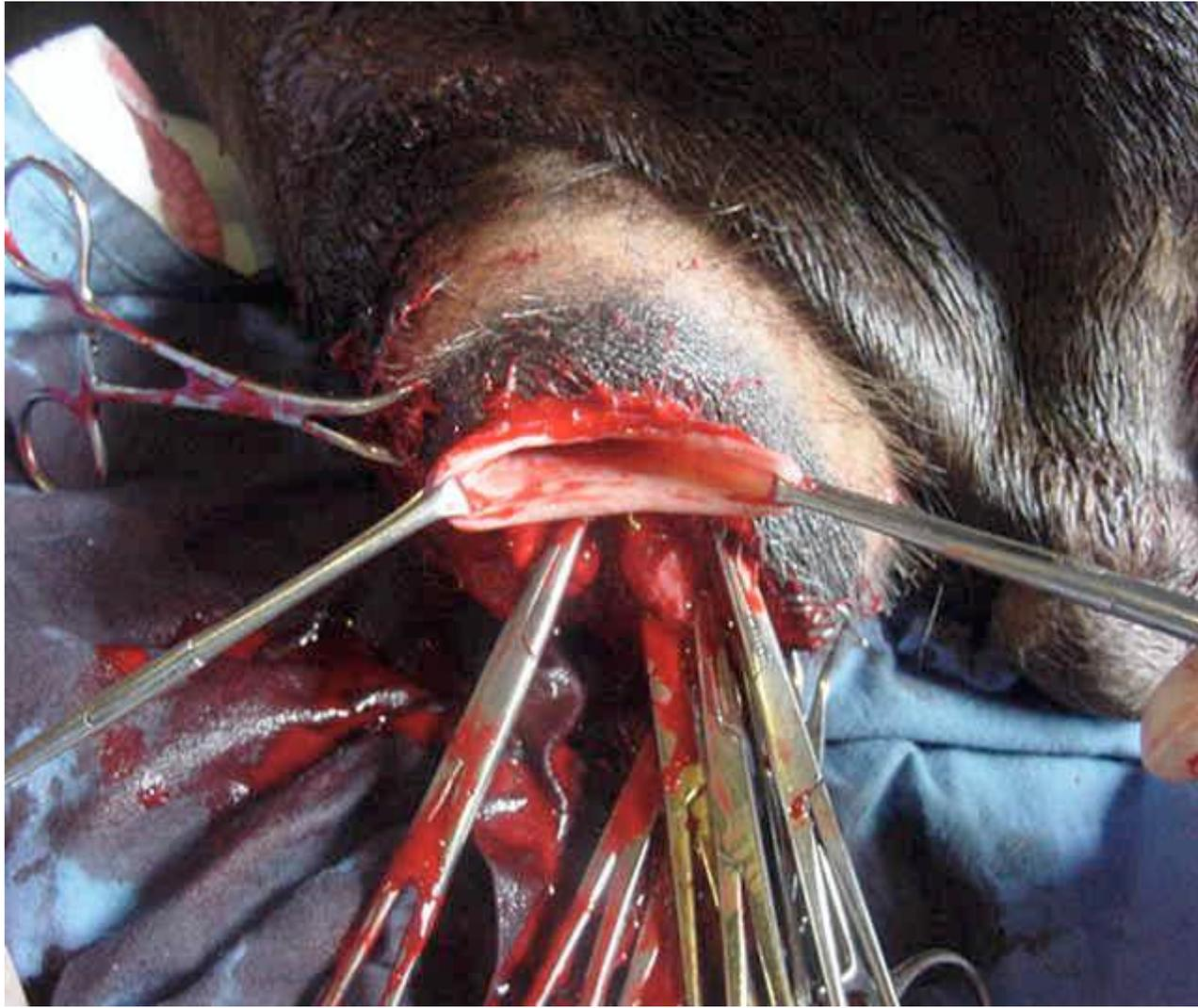

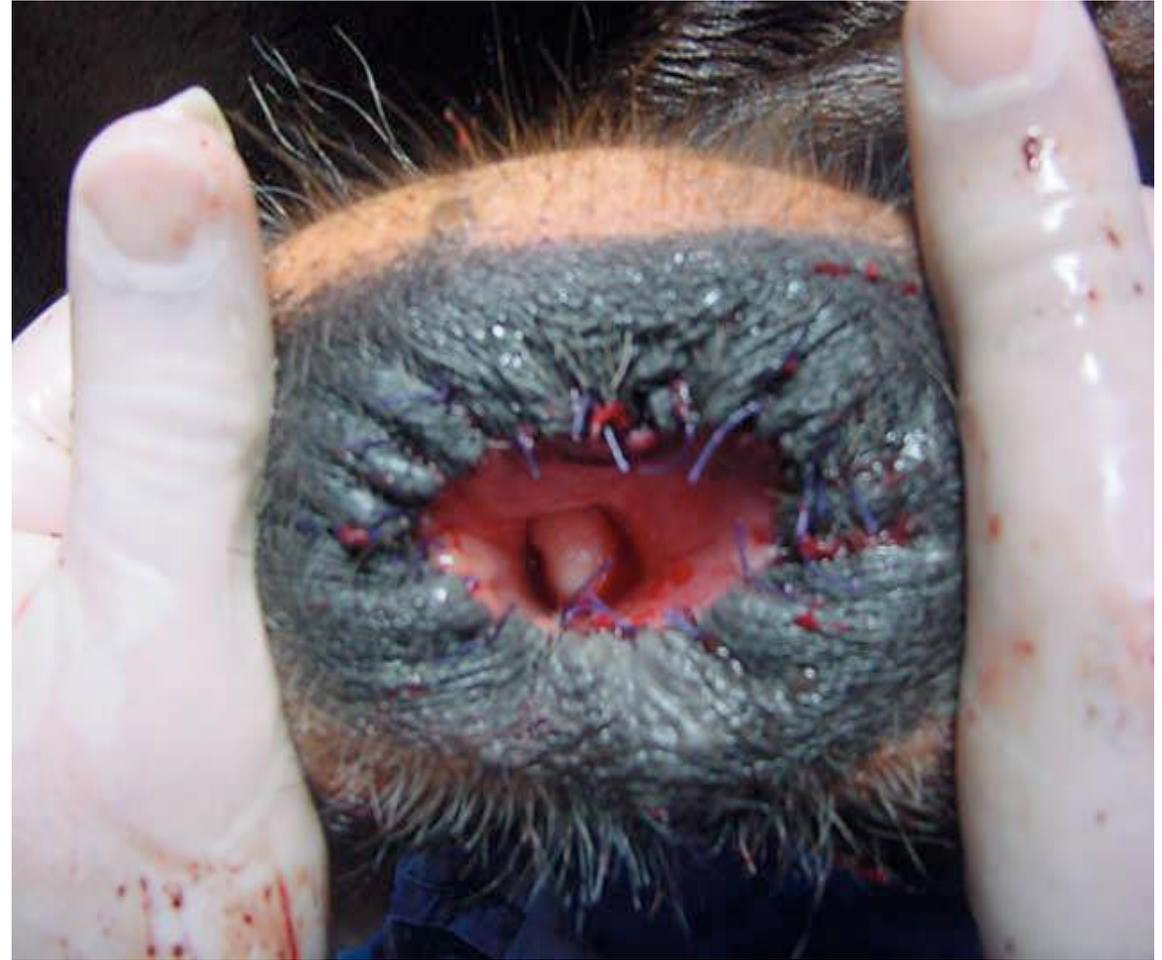

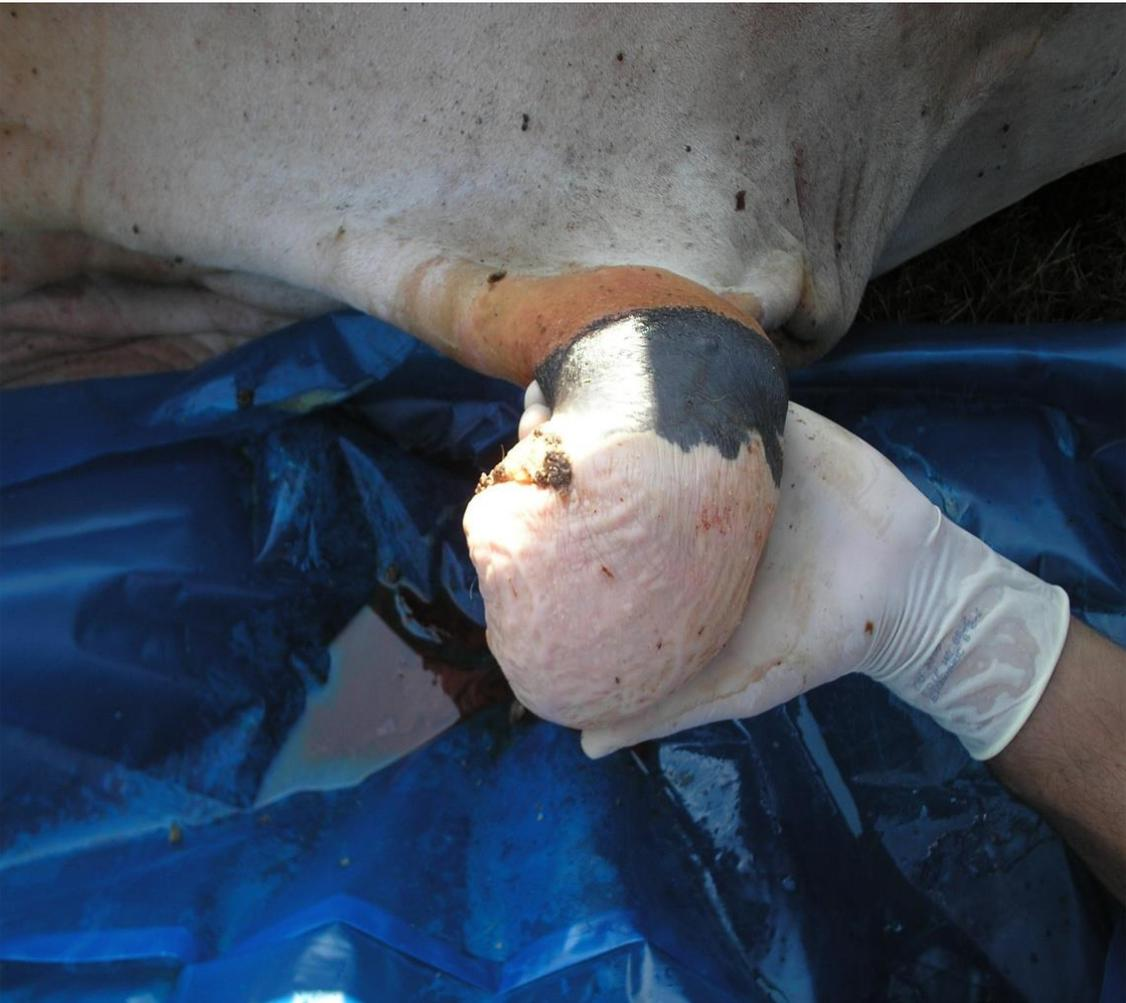

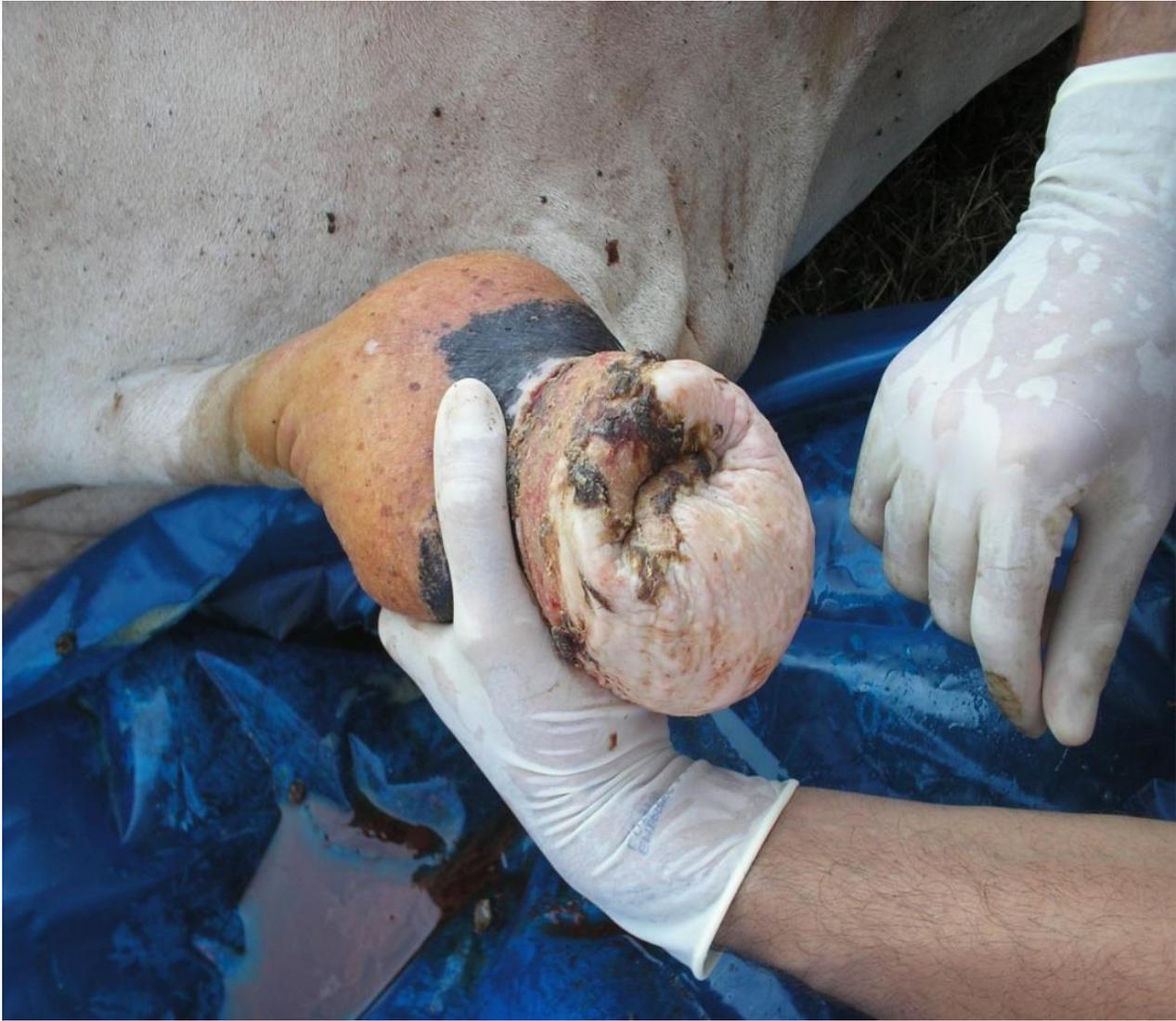

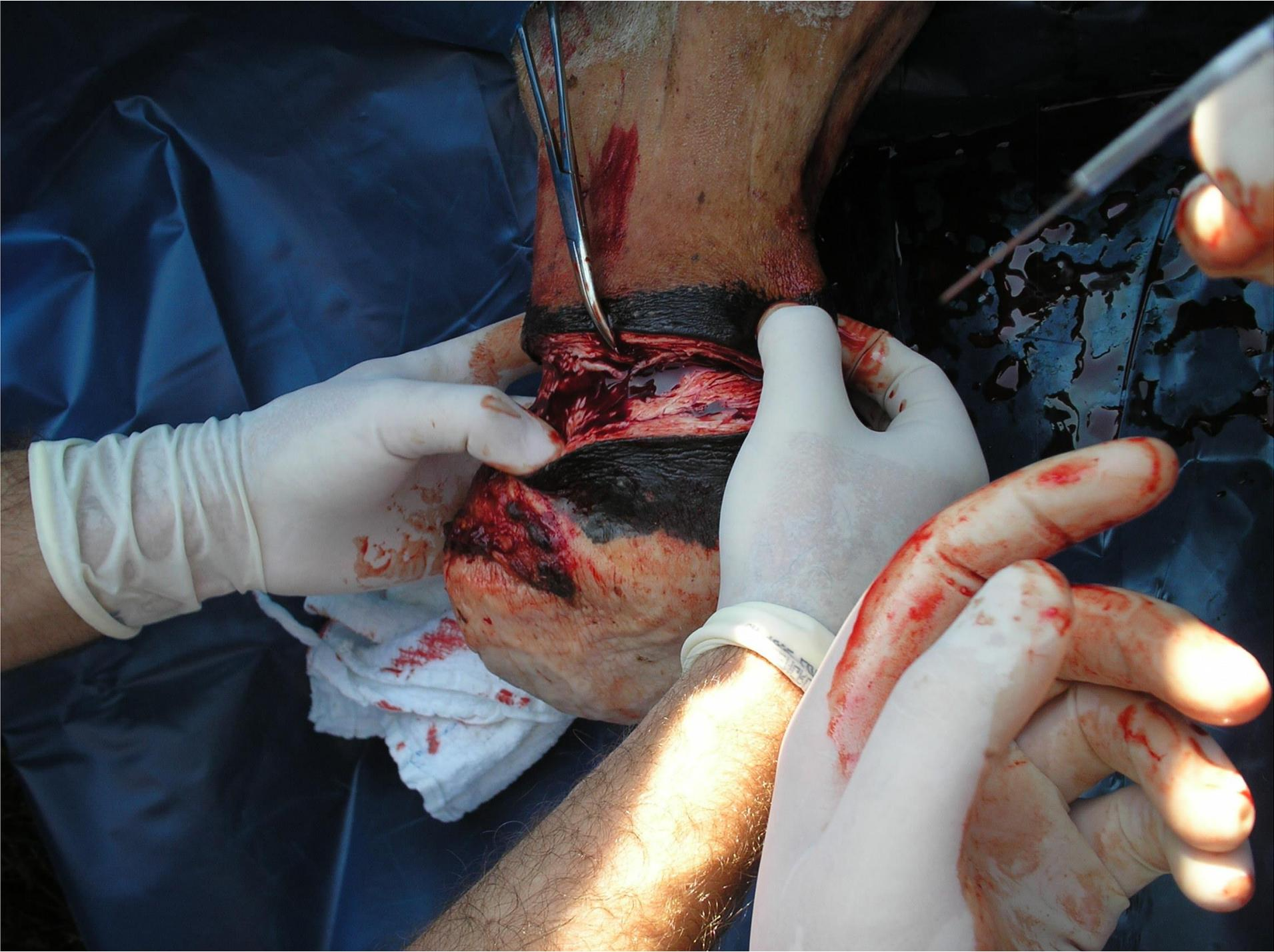

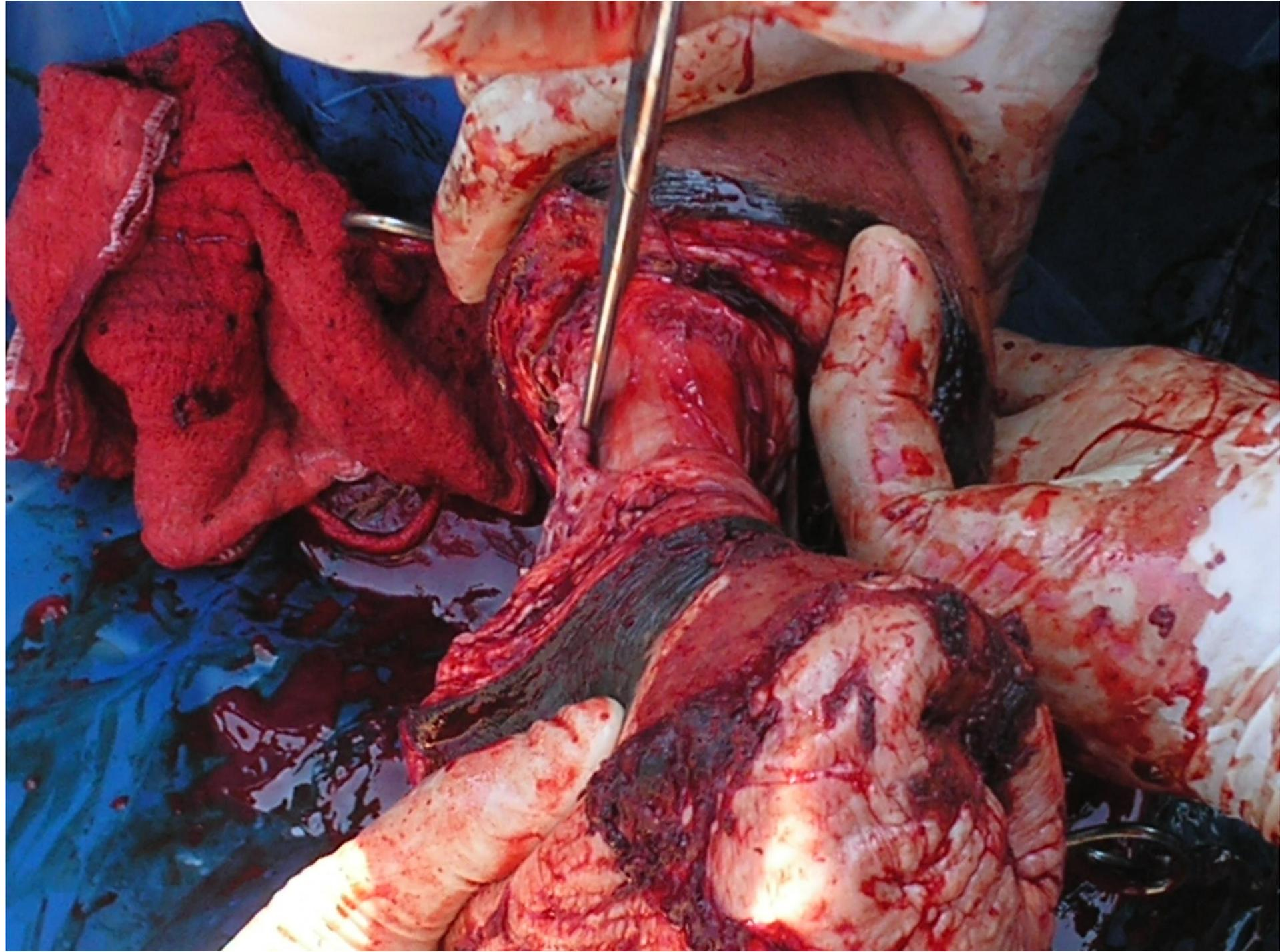

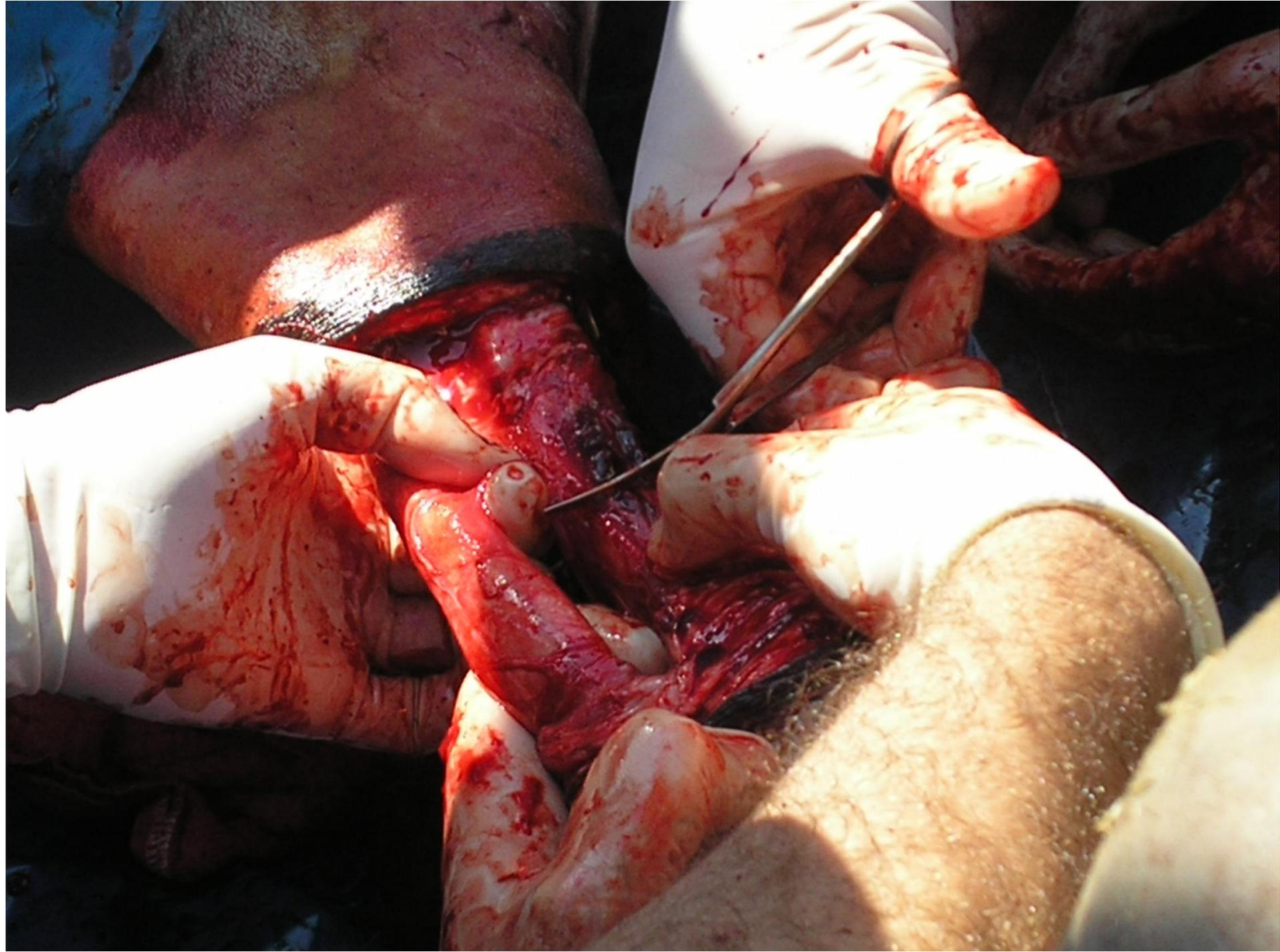

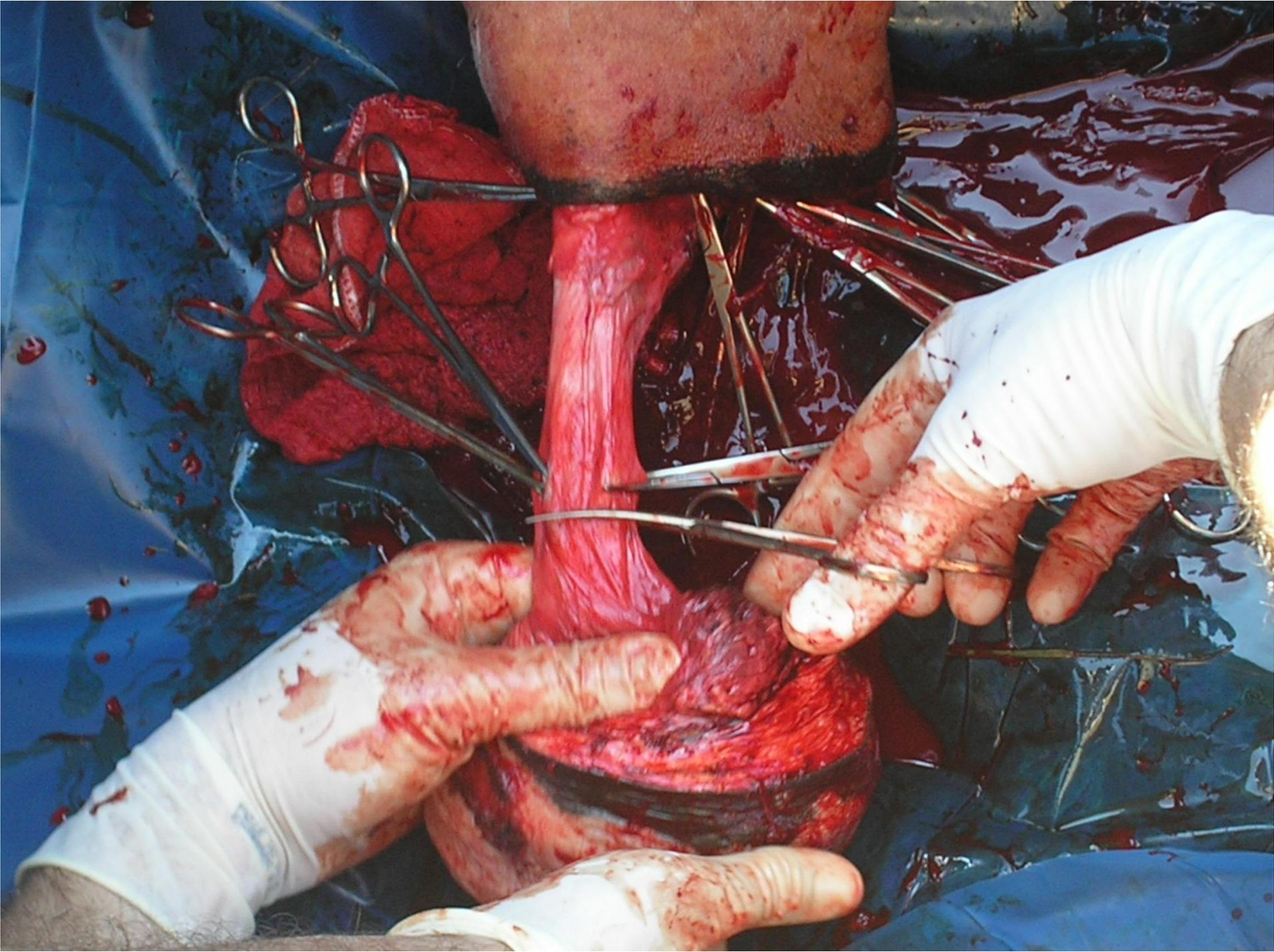

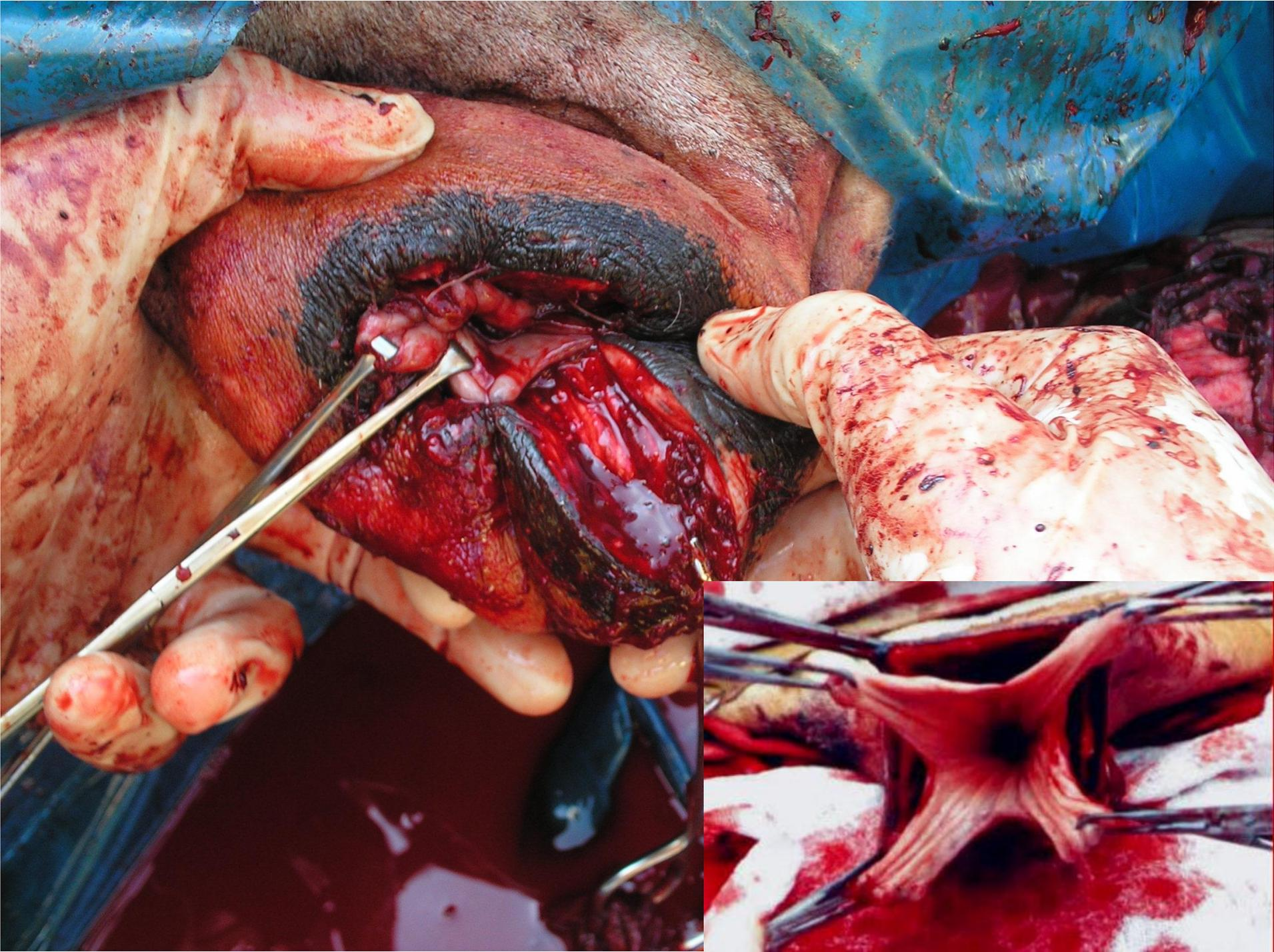

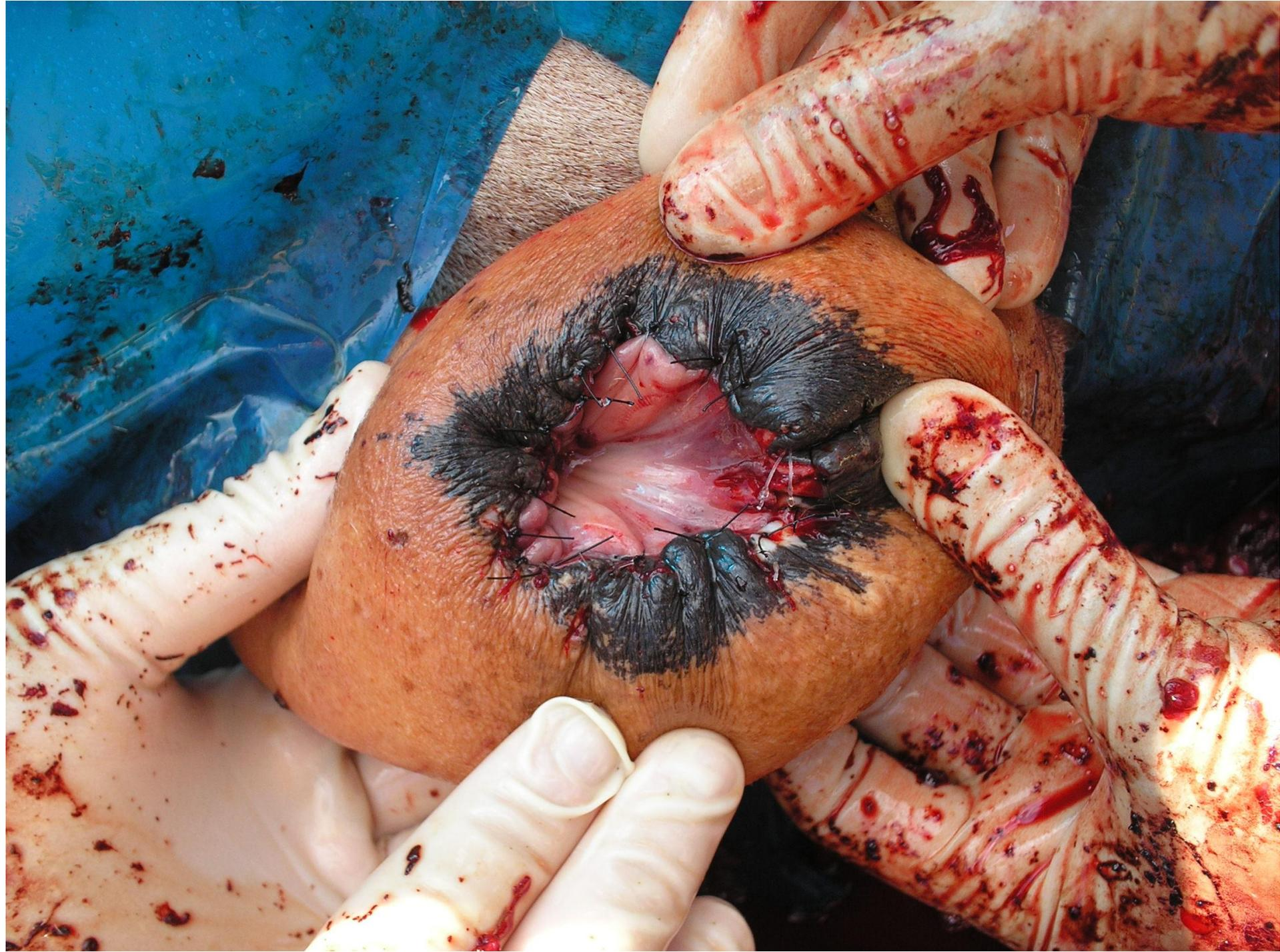

Criptorquidismo



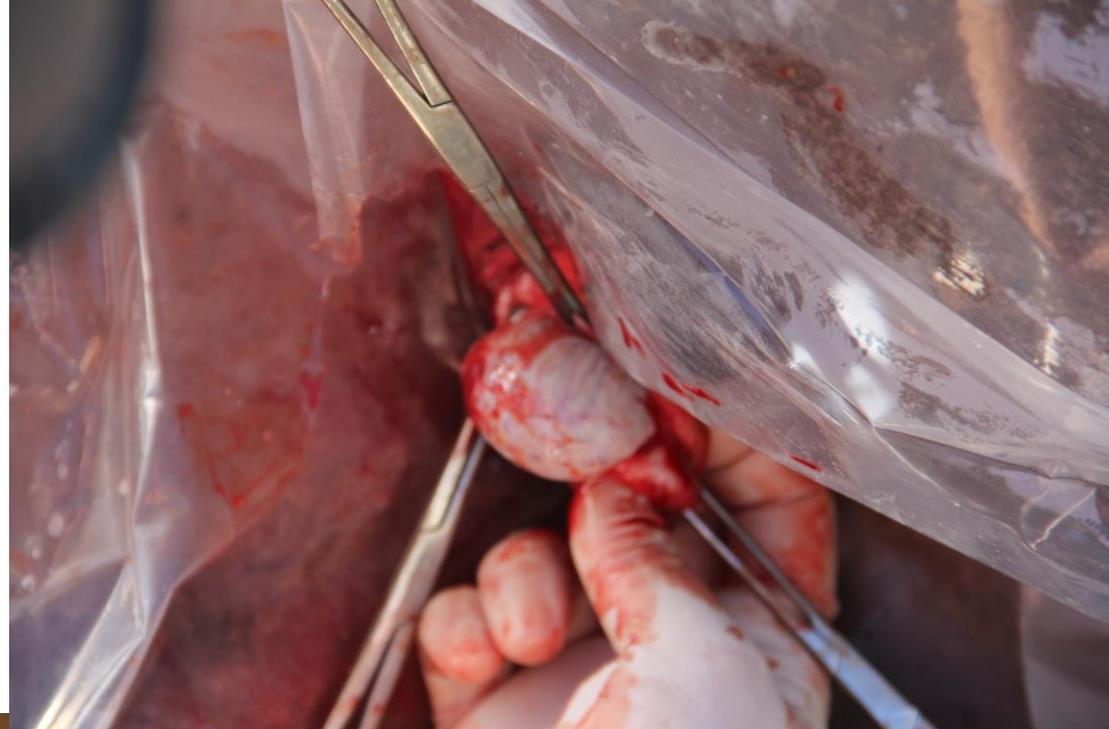

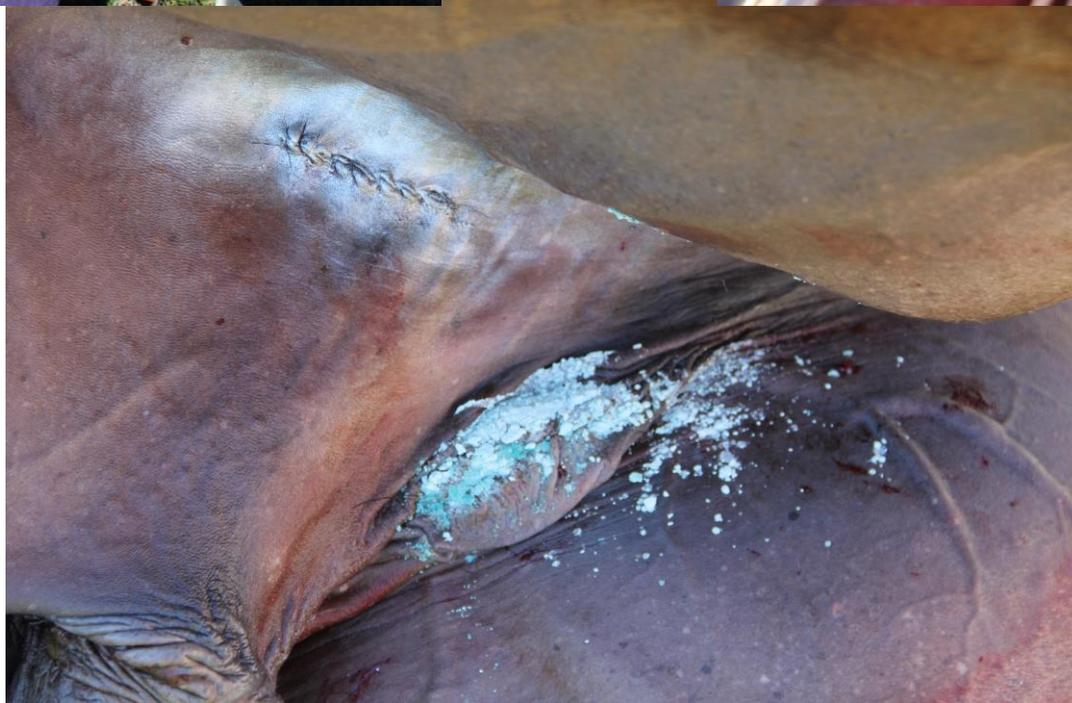

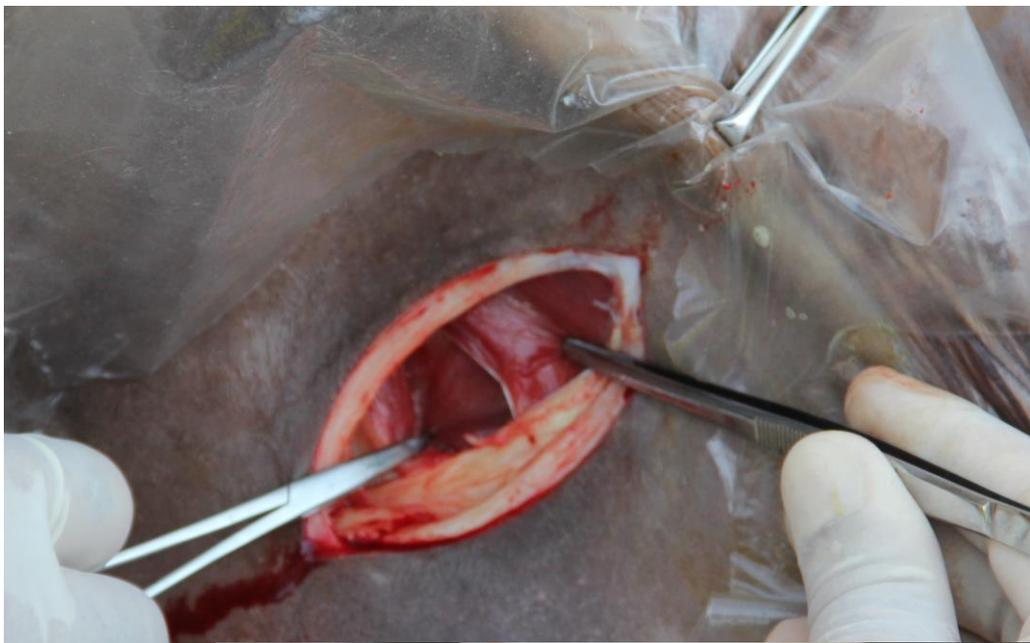

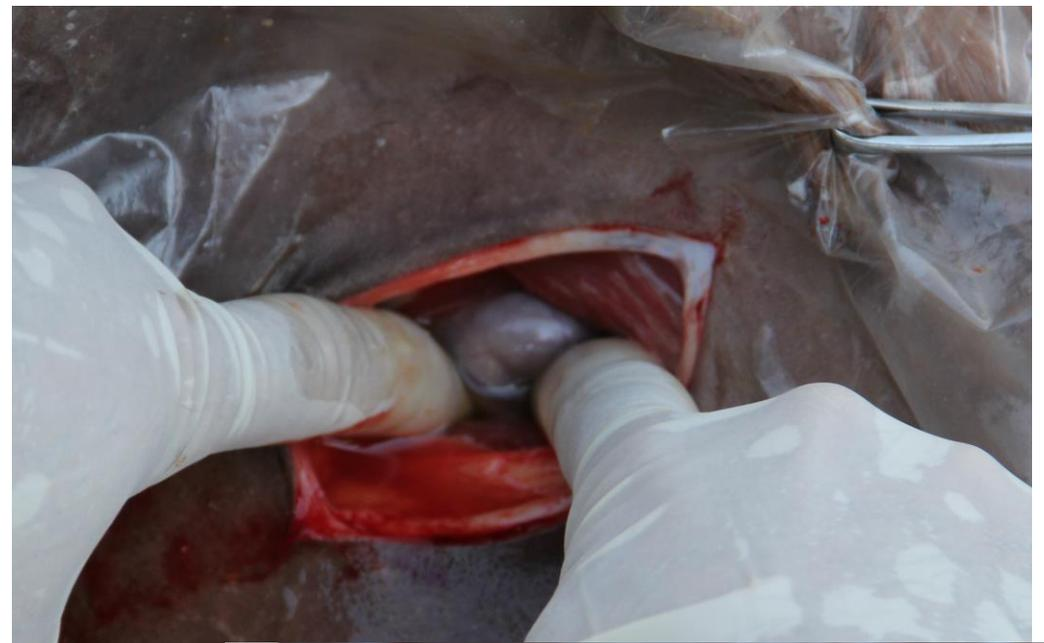

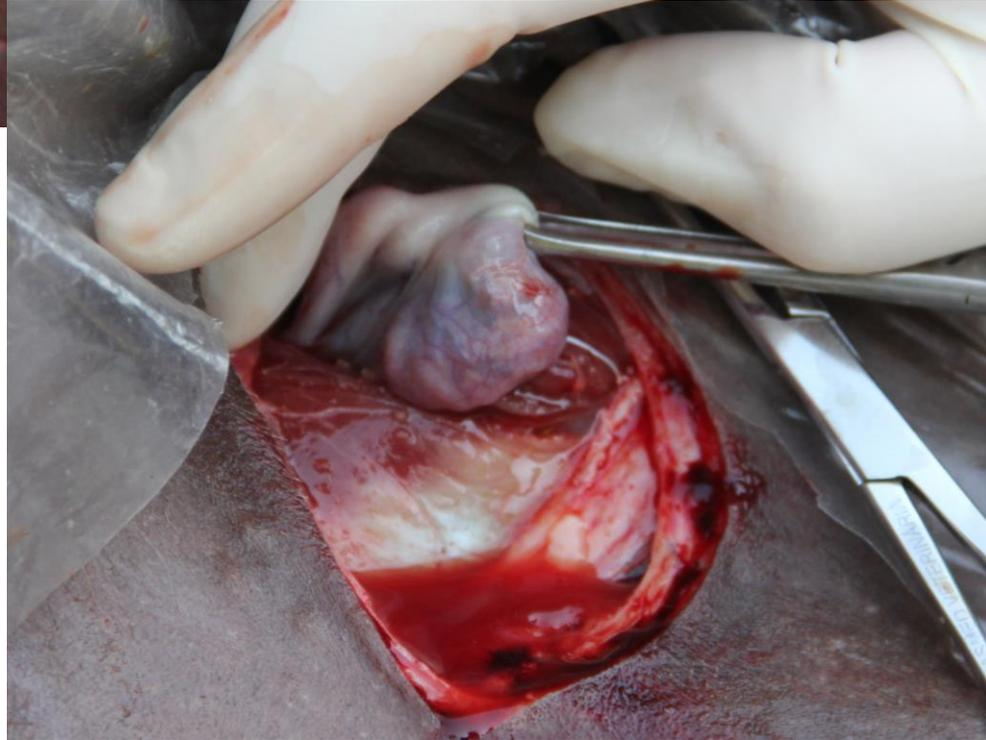

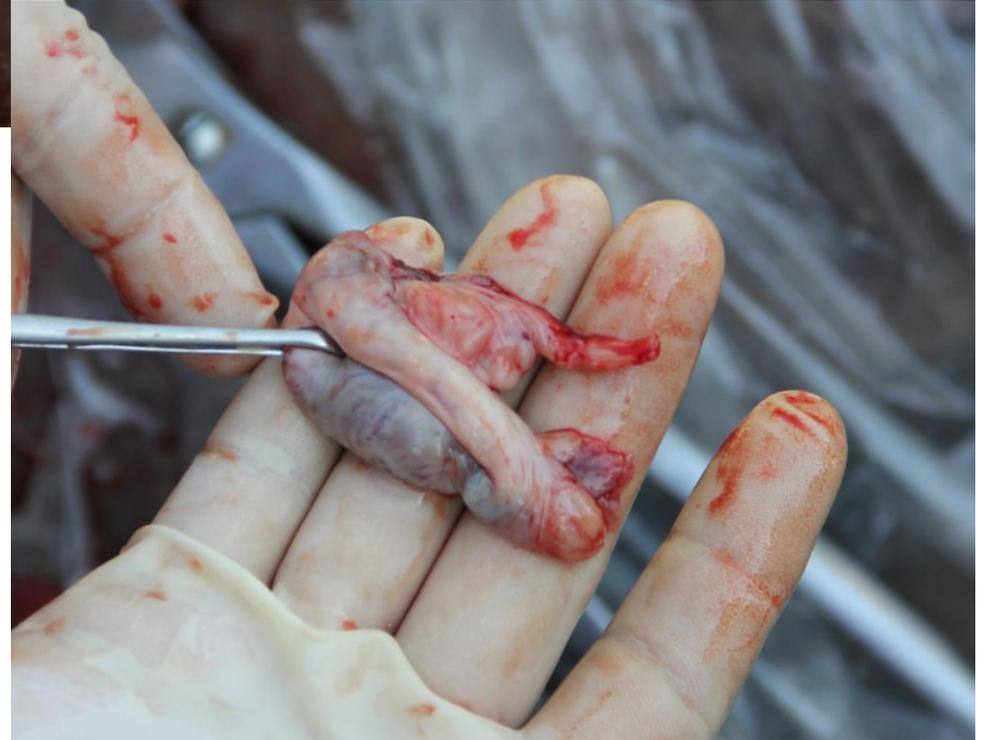

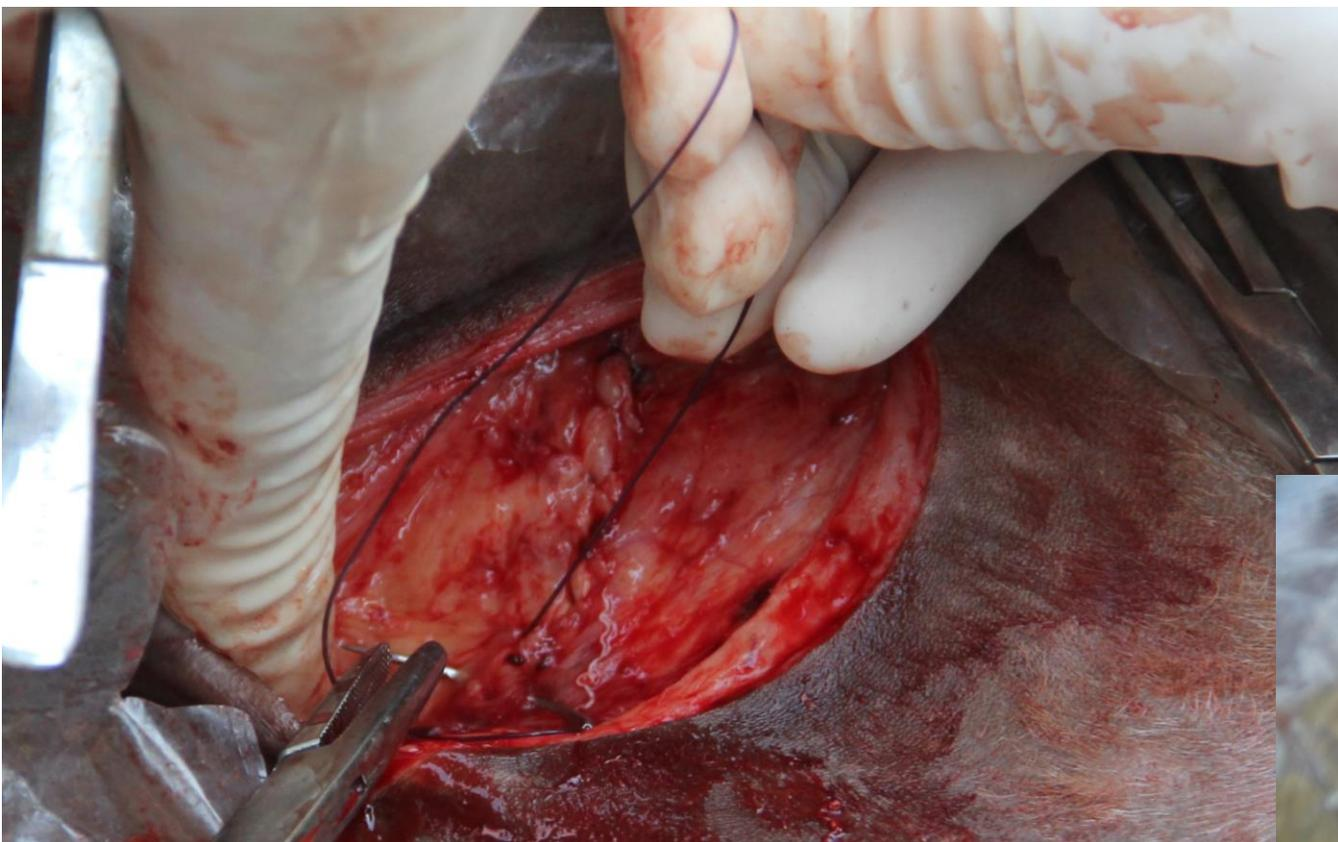

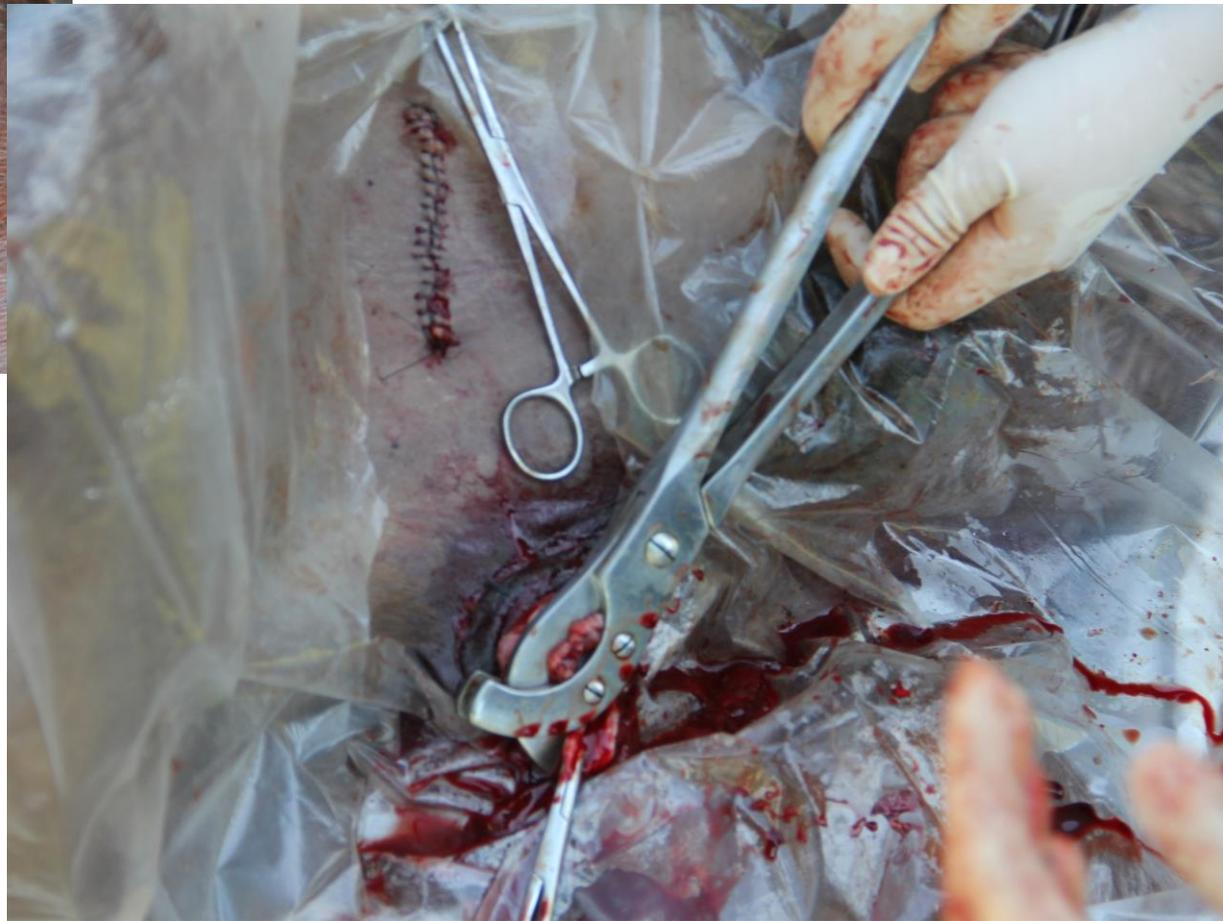

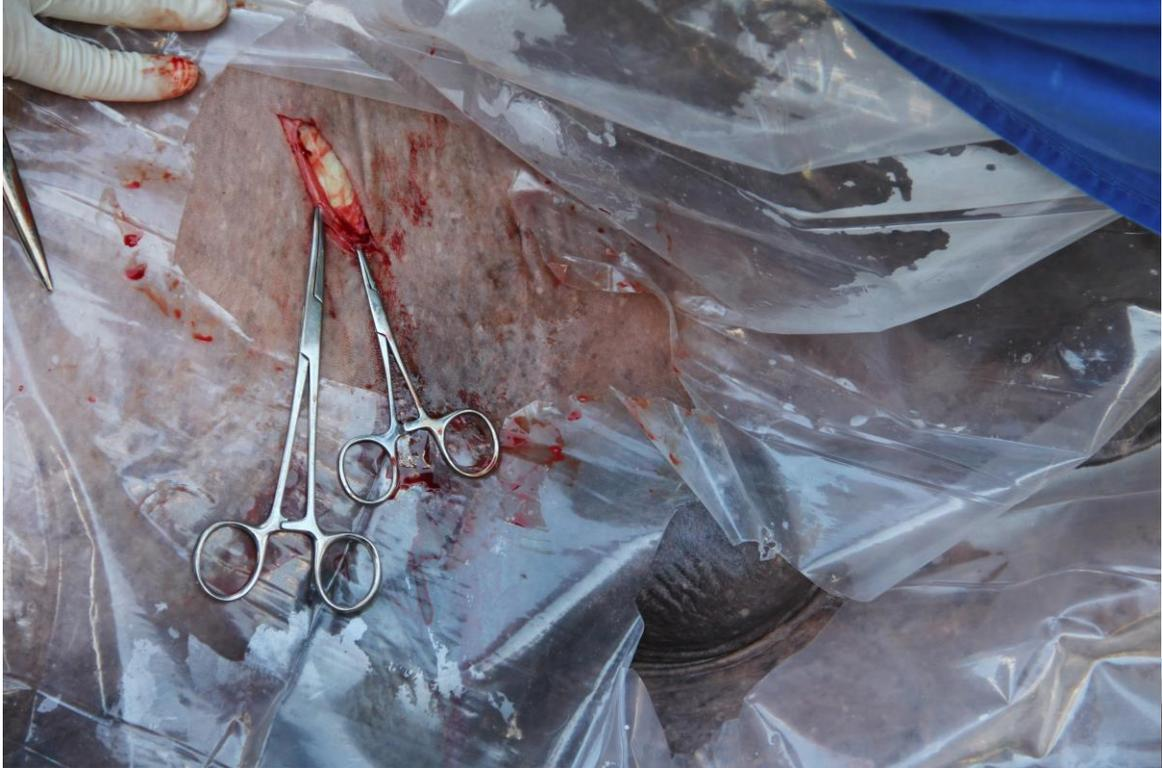

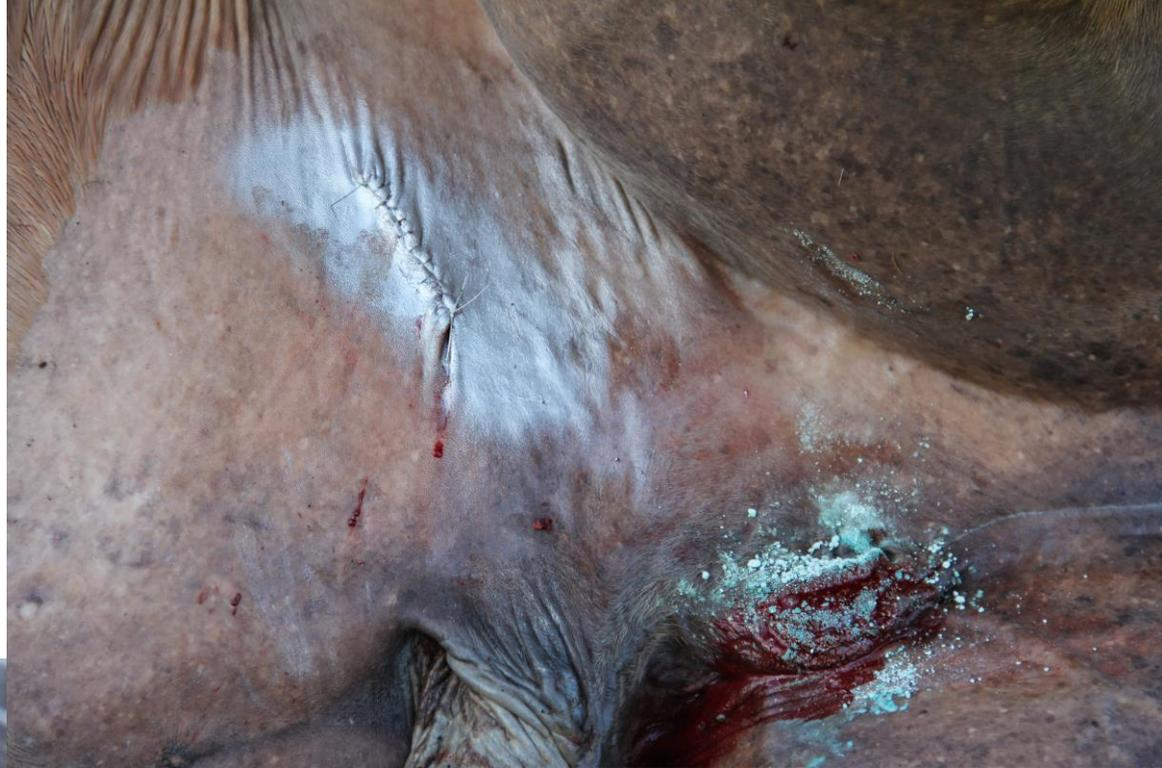

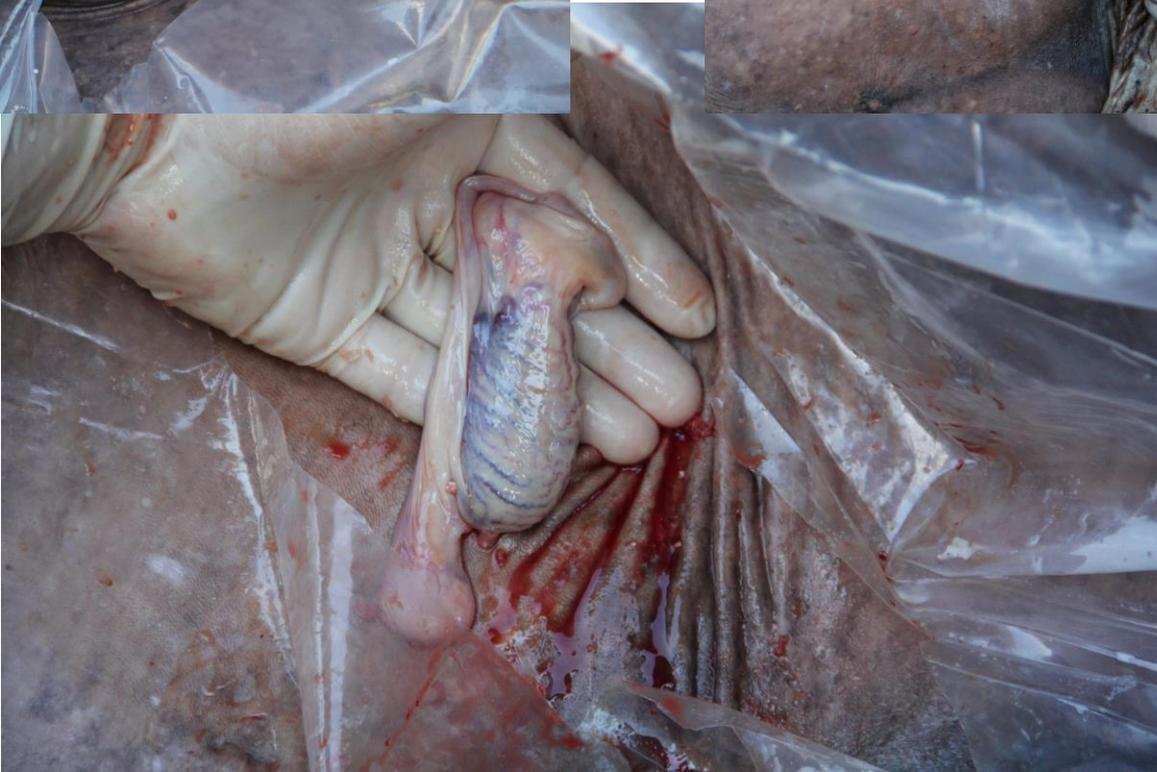

Orquiectomia











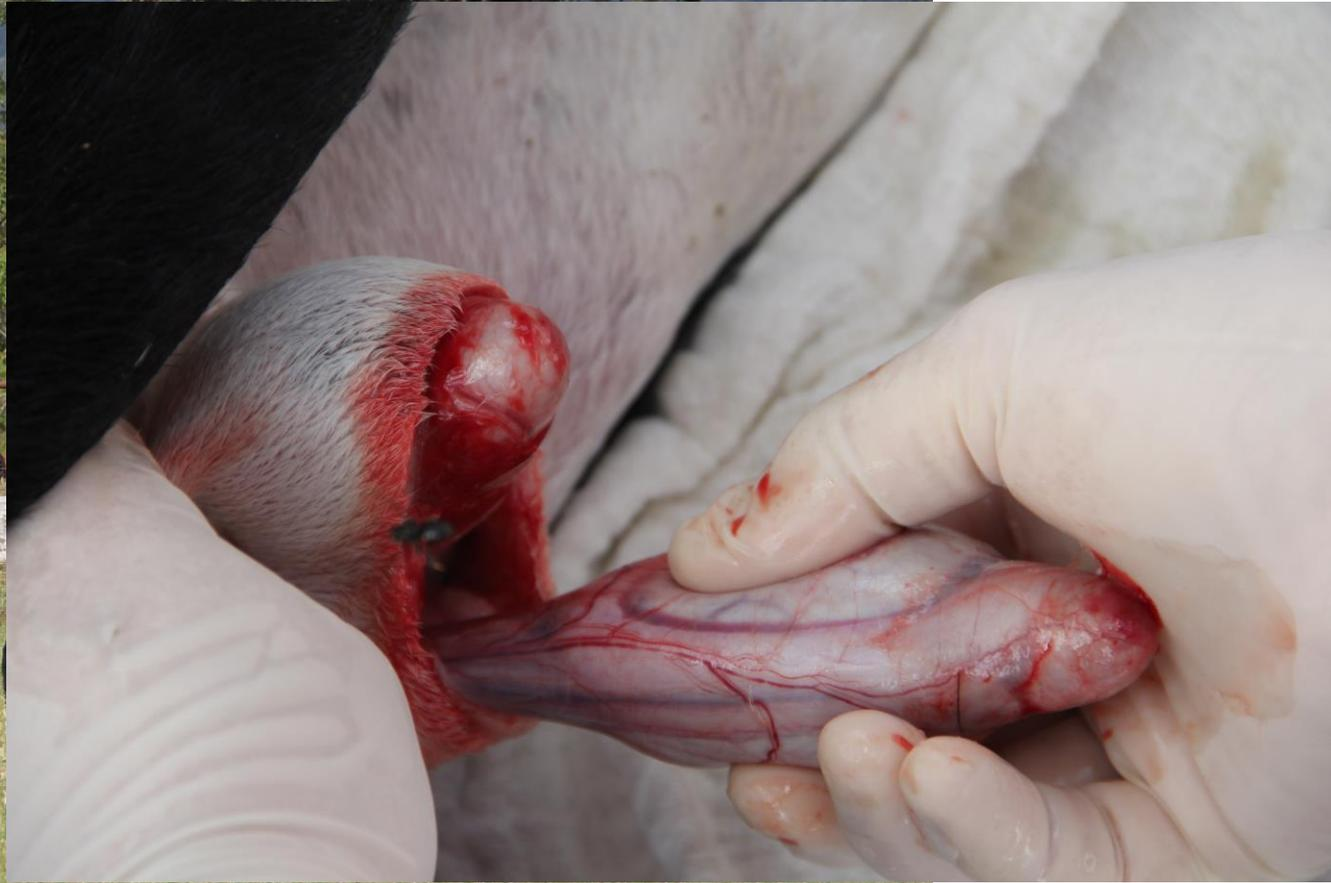

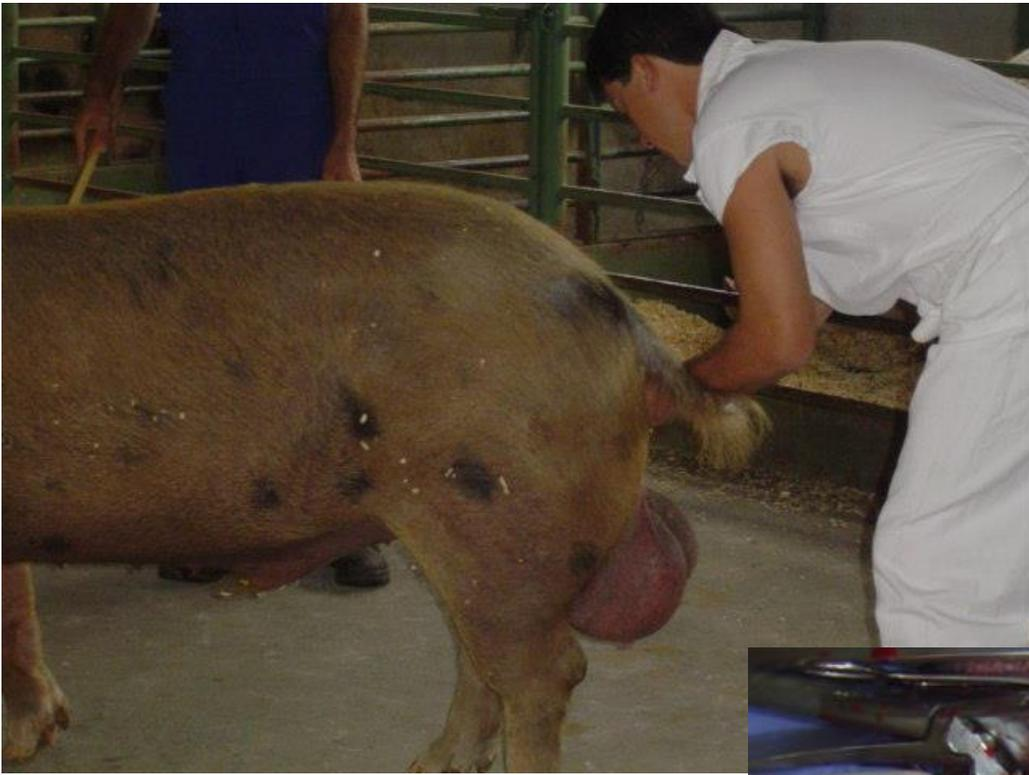

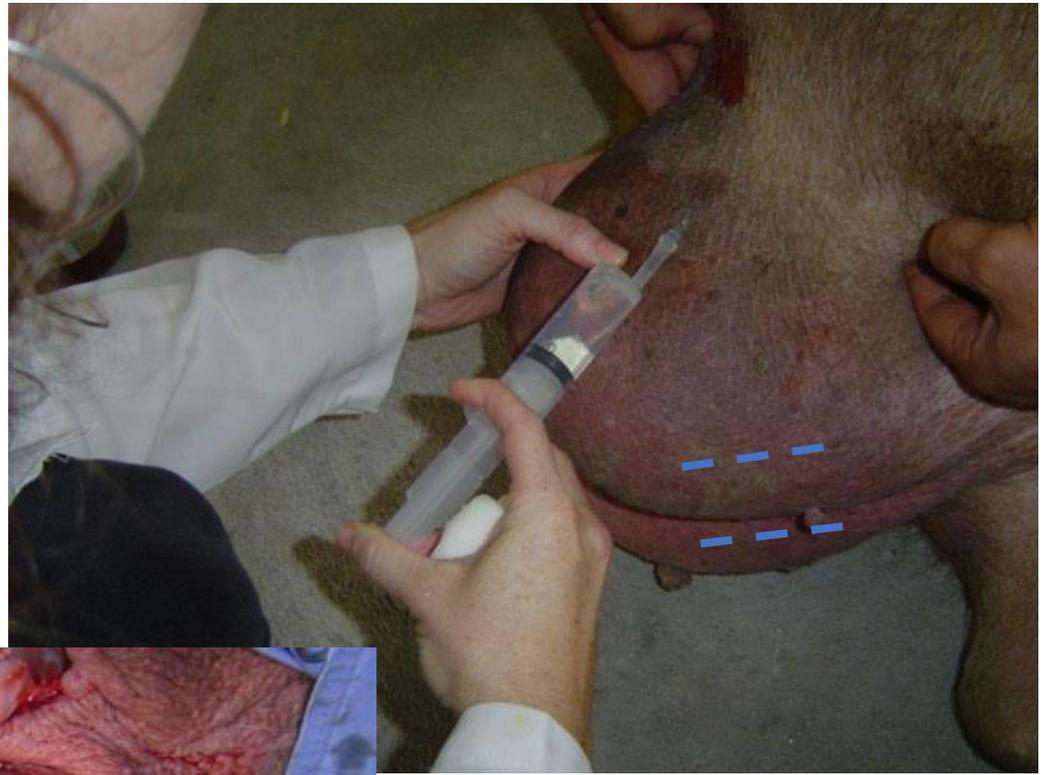

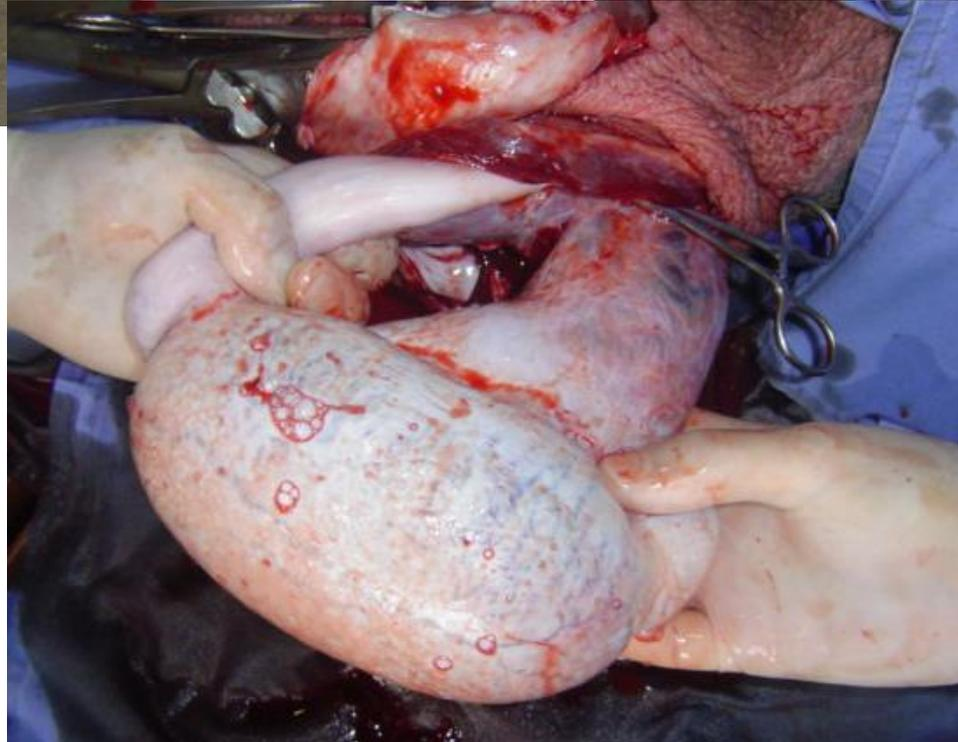

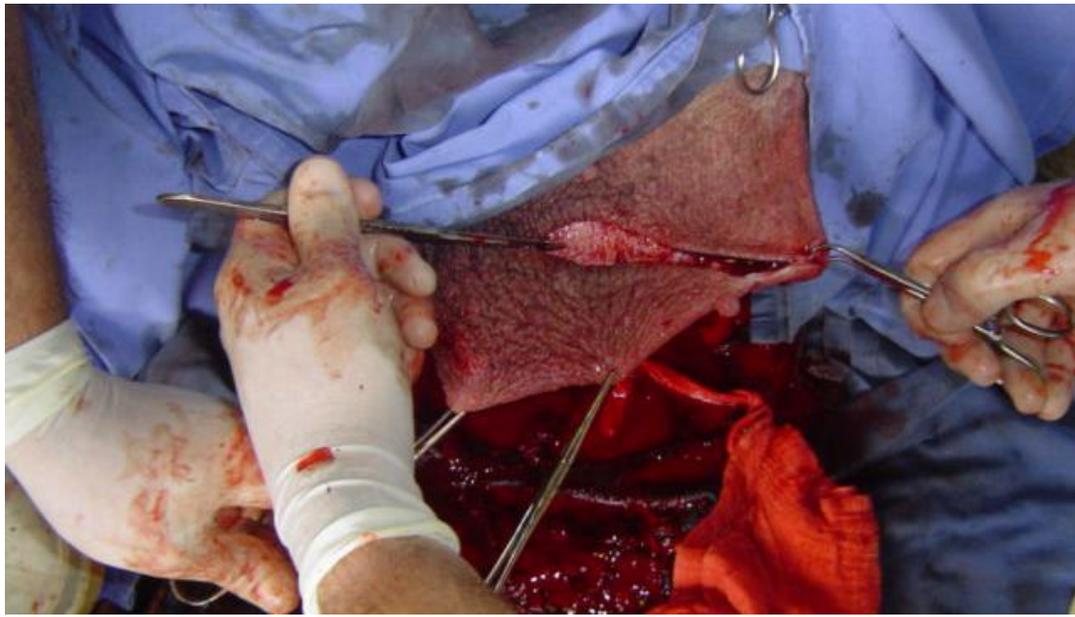

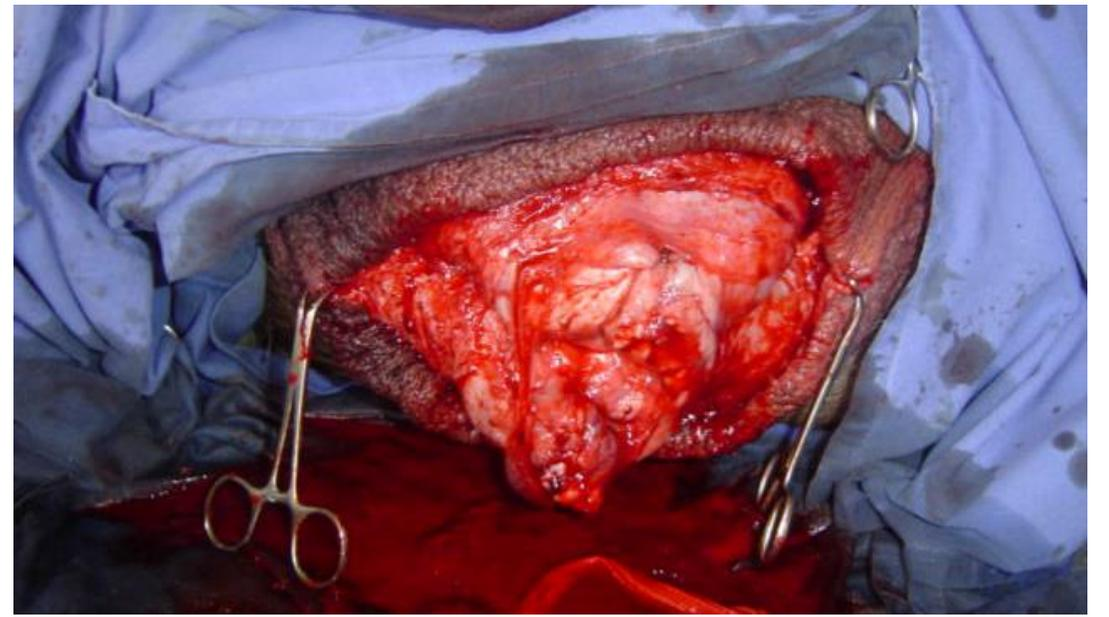

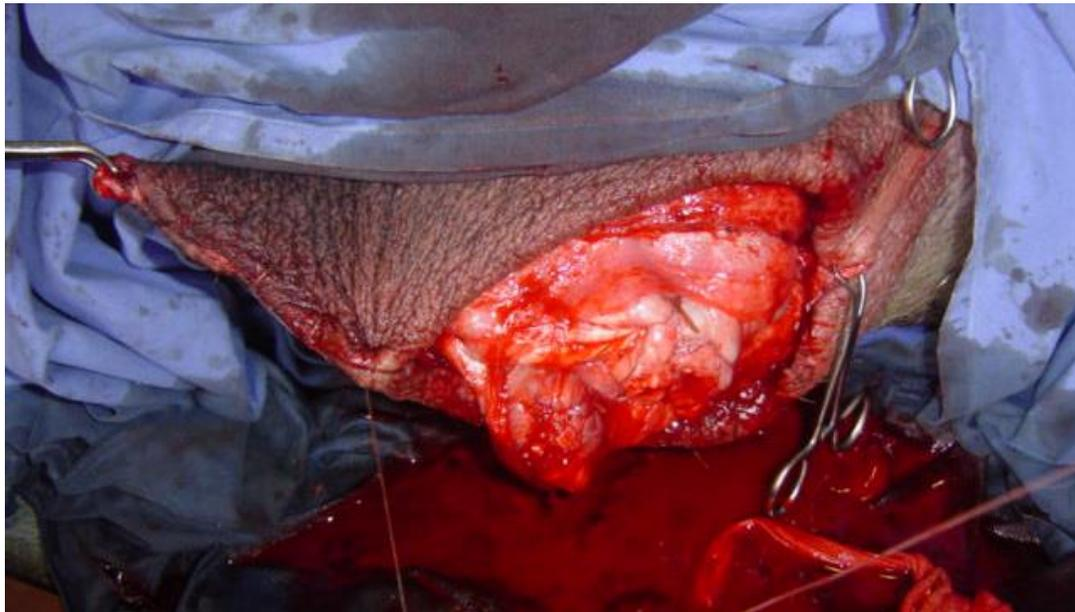

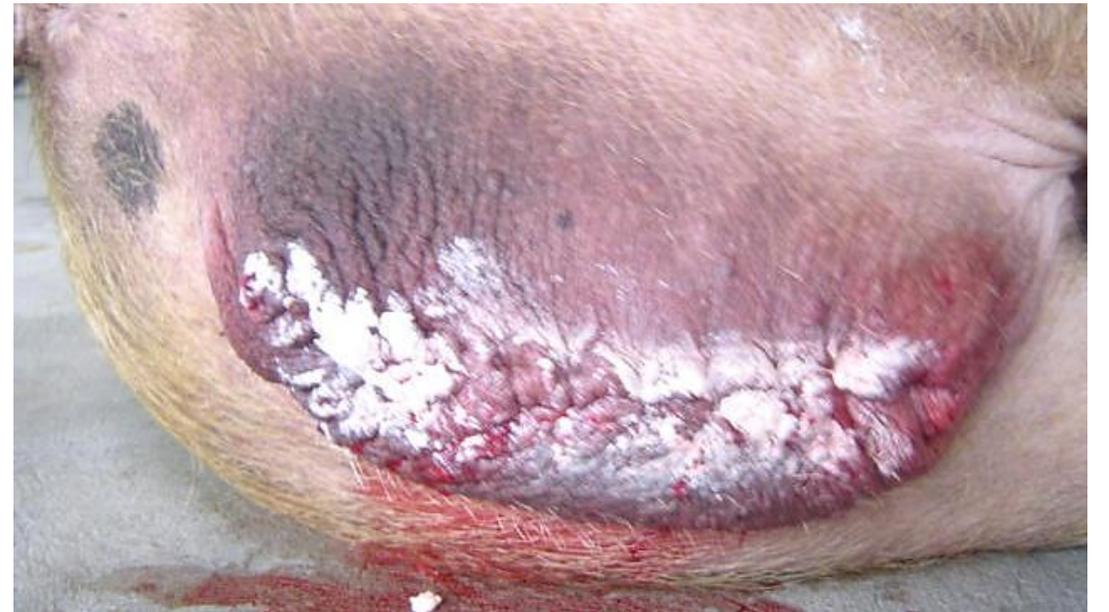

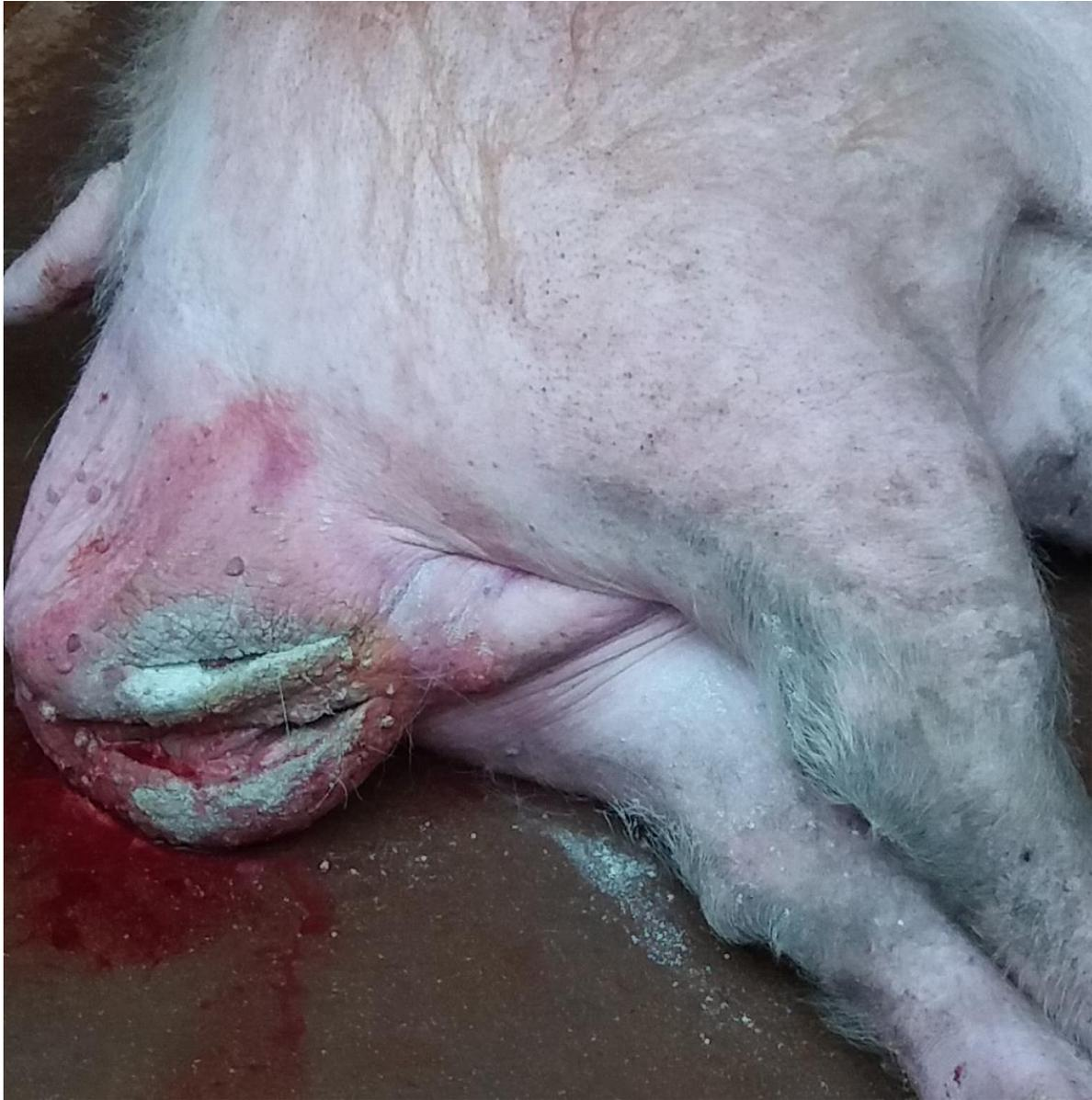

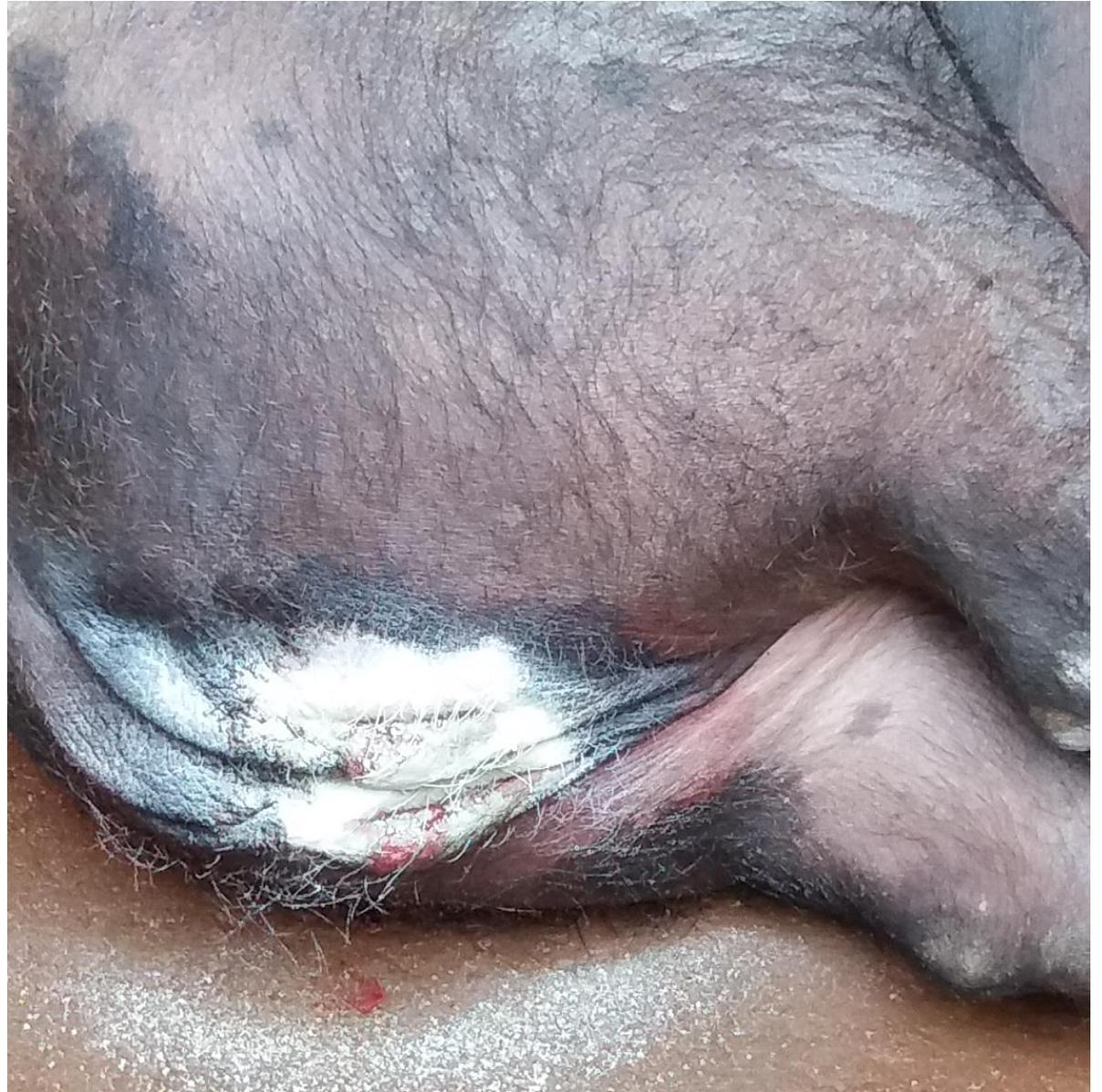

Preparo de rufião





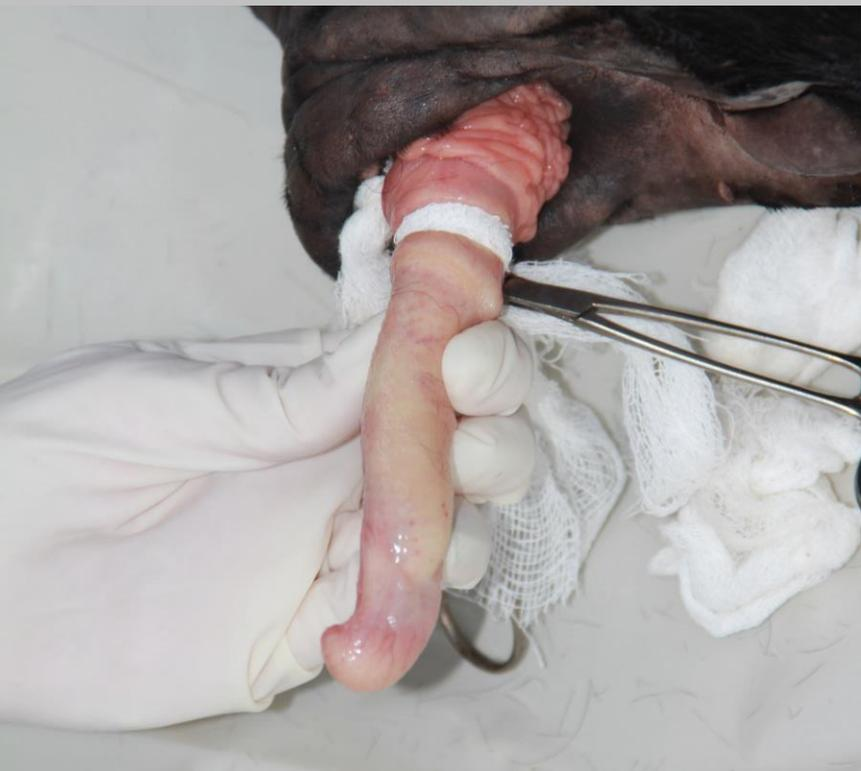

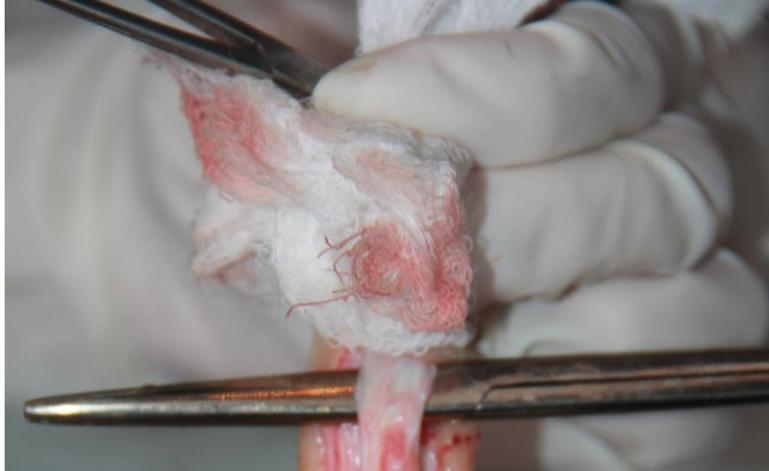

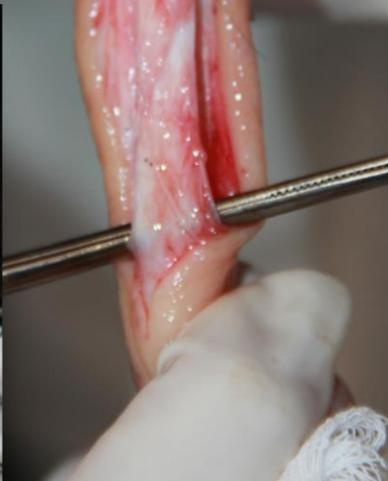

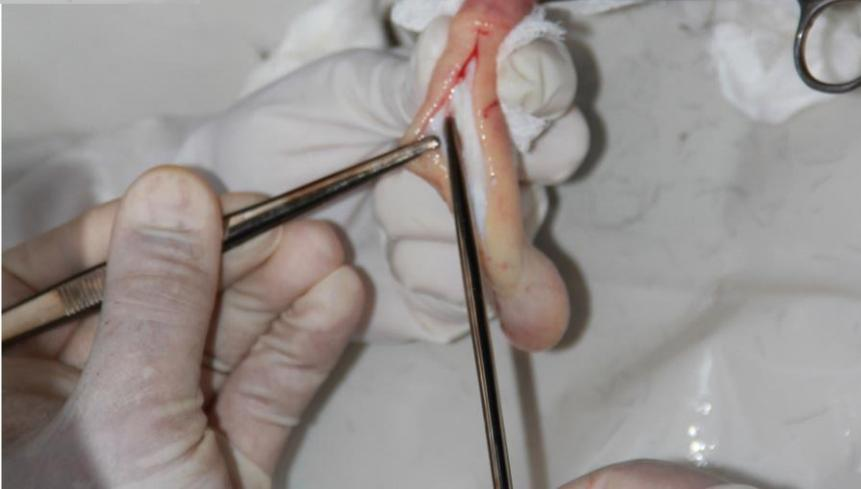

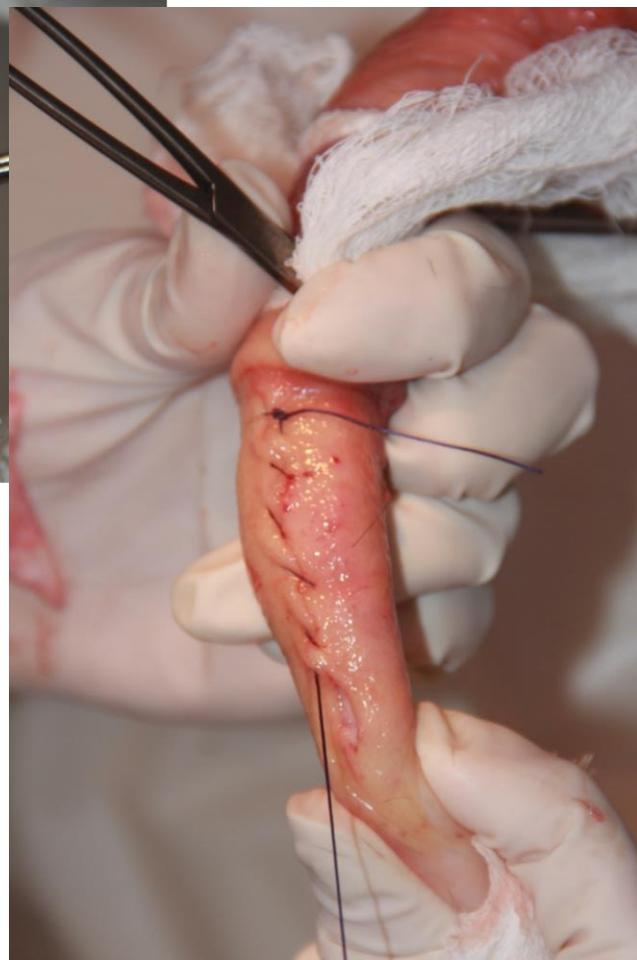

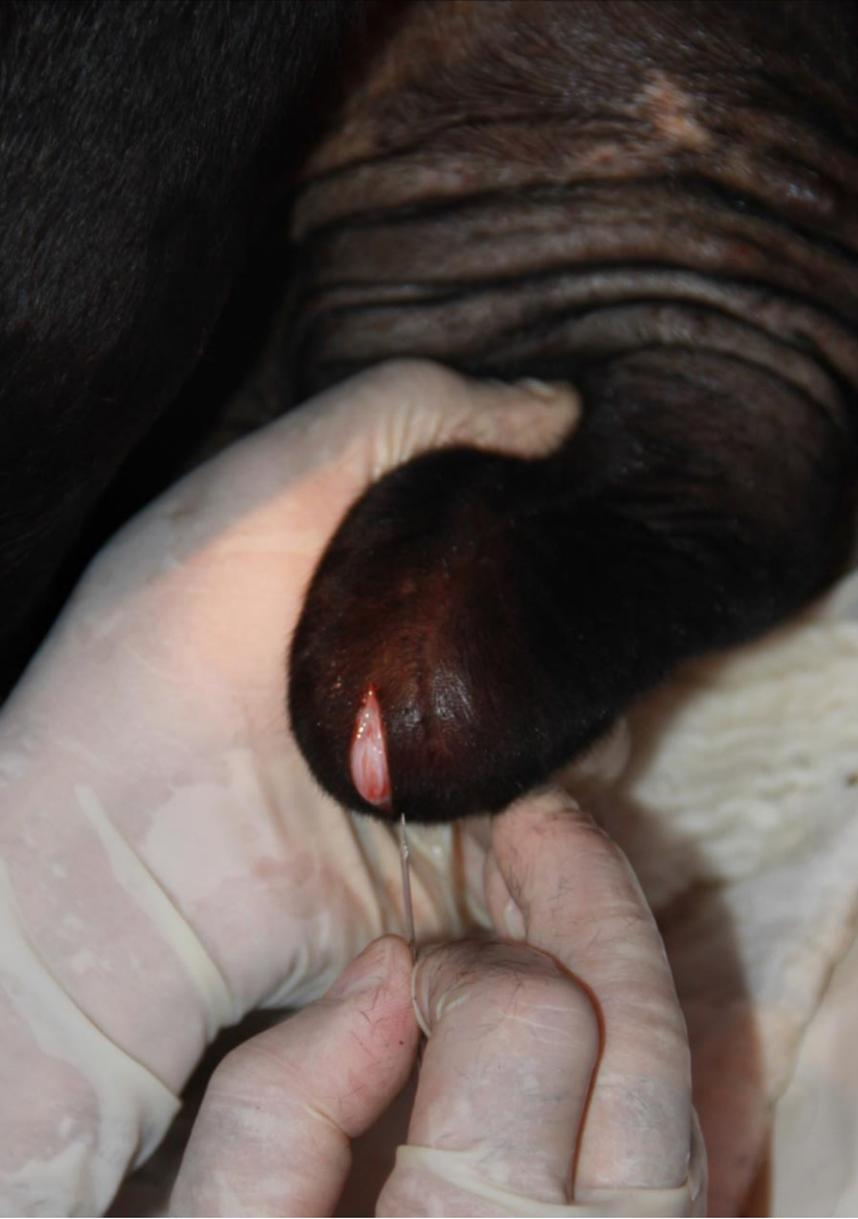

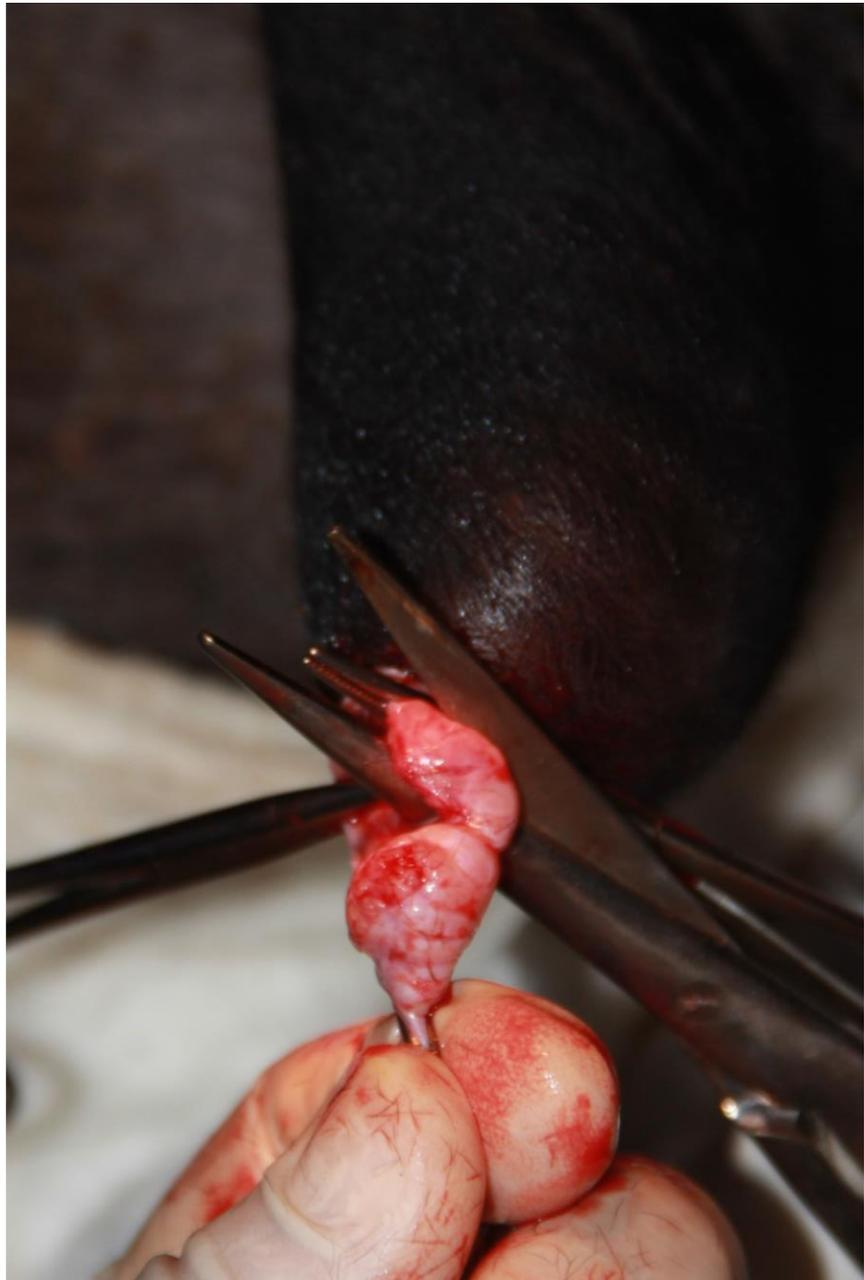

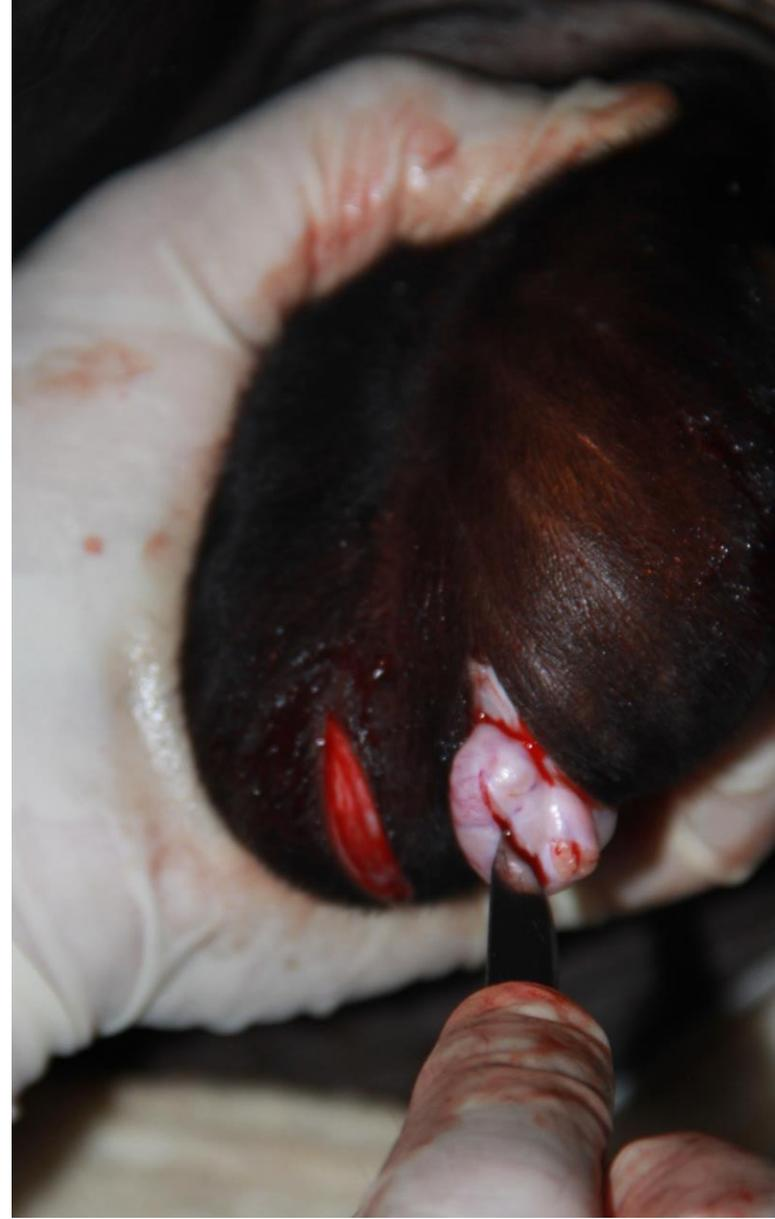

Descorna





