Roteiro de Aula Prática – Rúmen e estômago

Proventrículos dos ruminantes (pequeno ruminante)



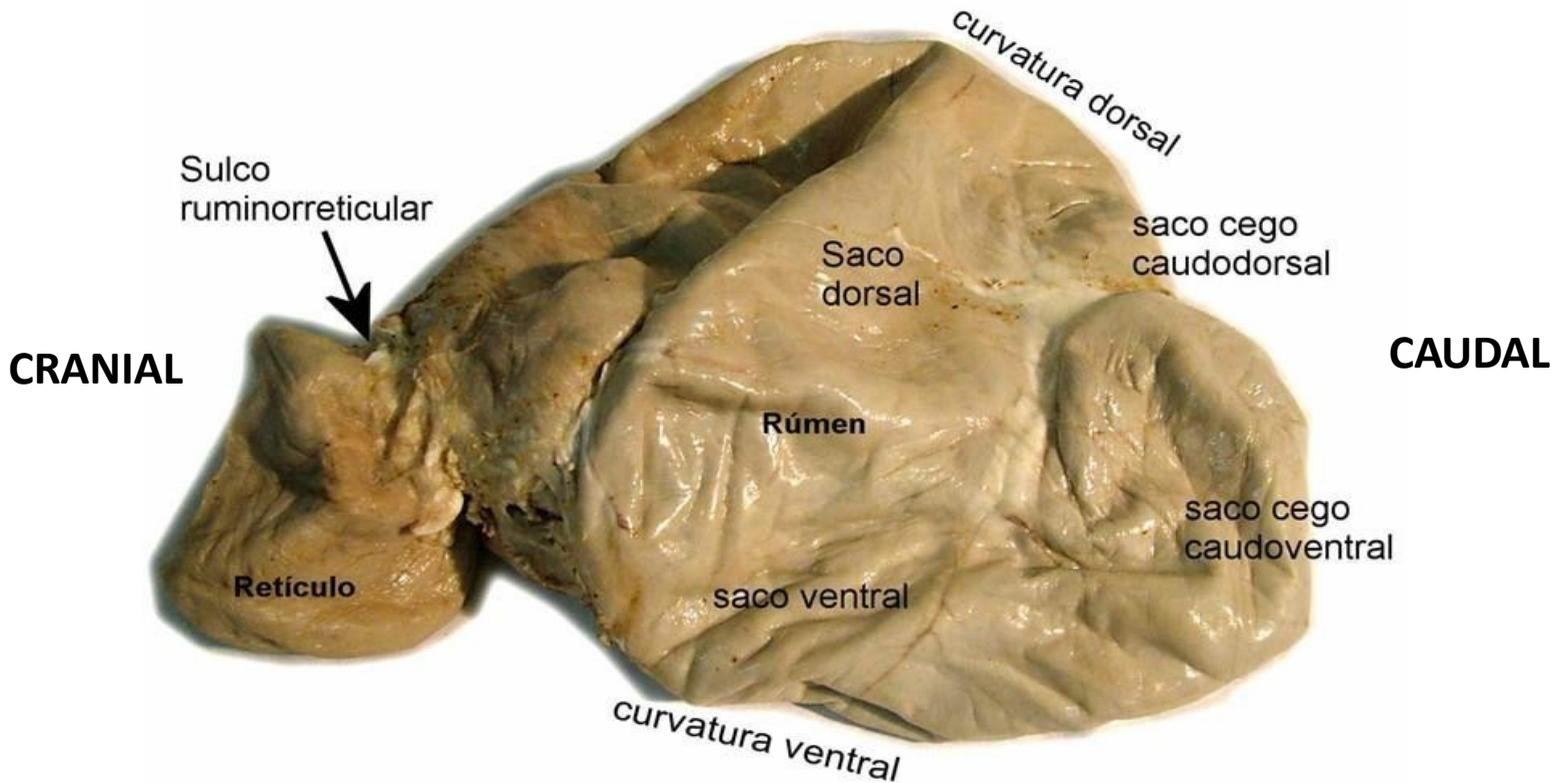

Visão da face parietal (esquerda)

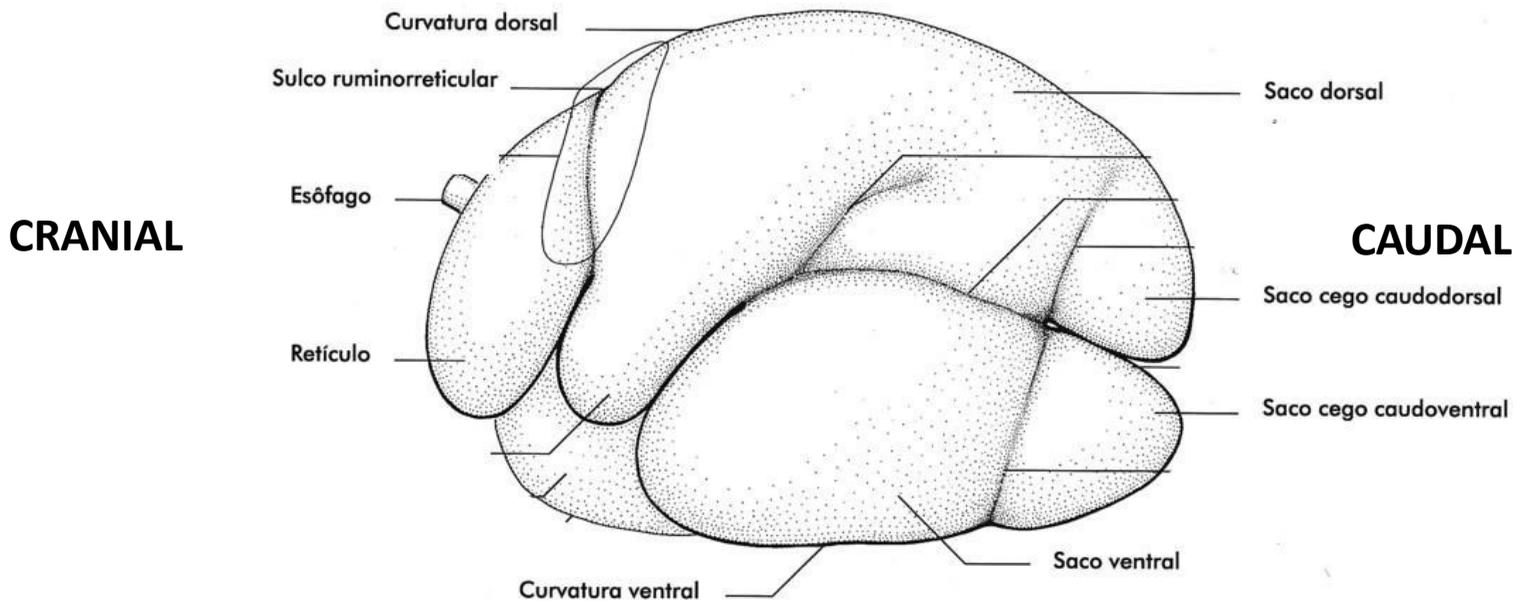

Proventrículo dos ruminantes

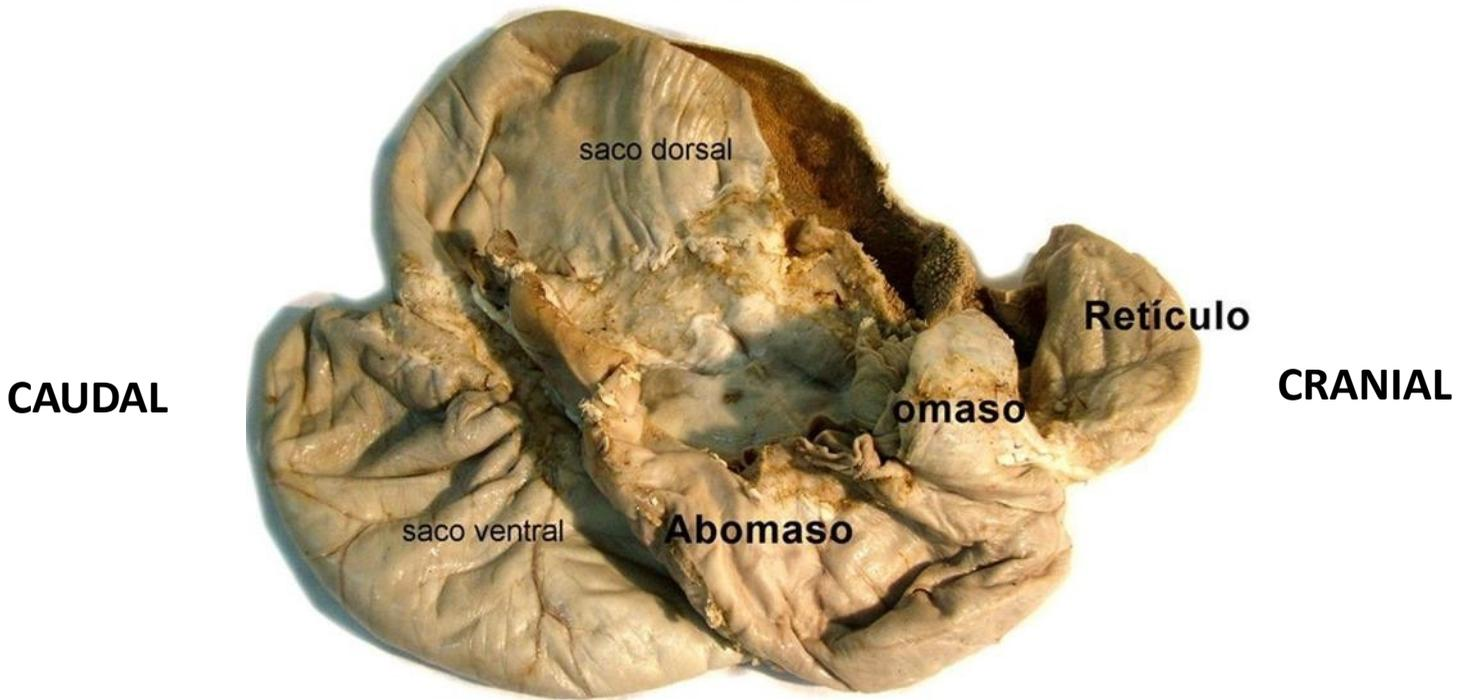

Visão da face visceral (direita)

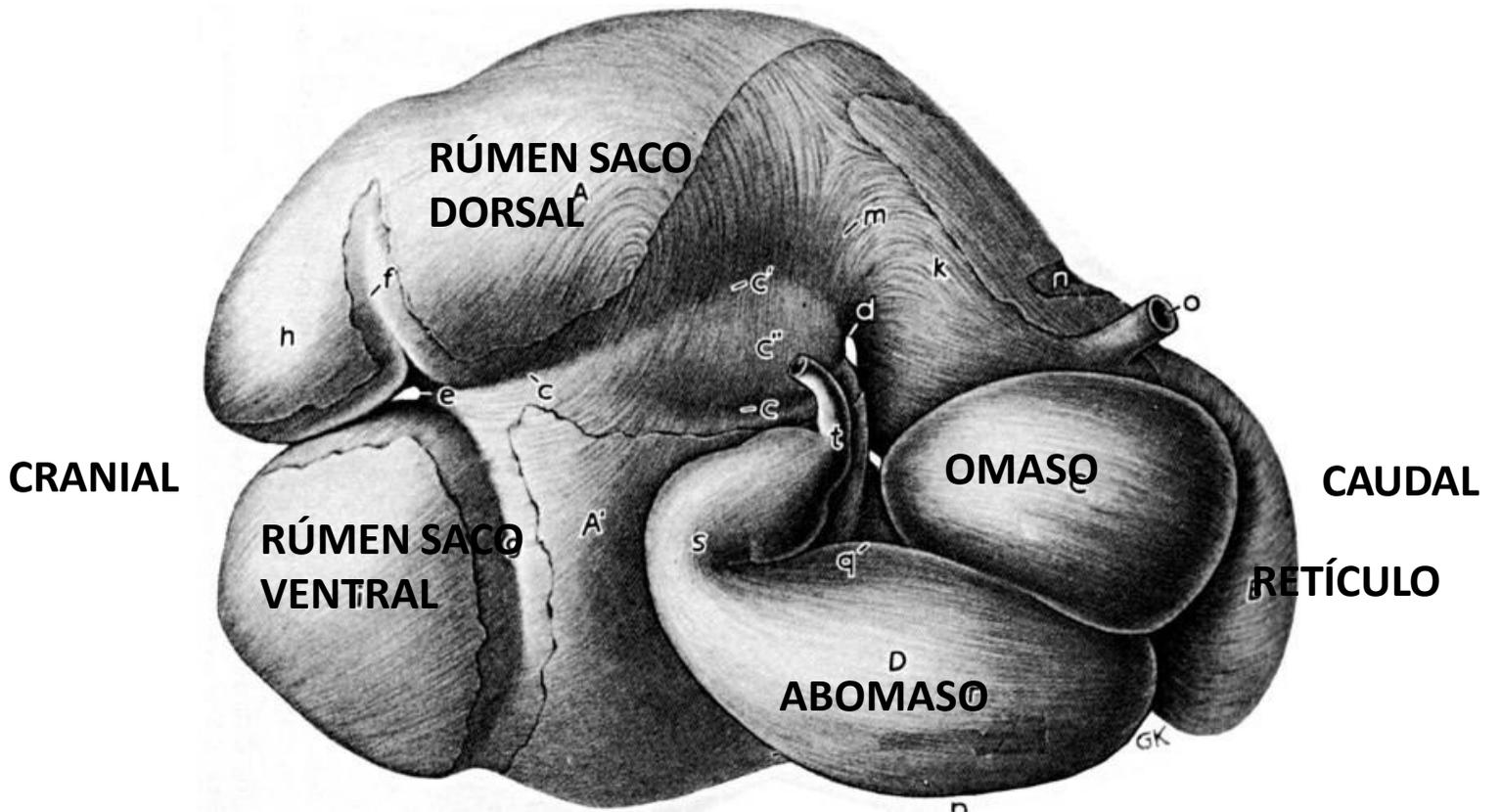

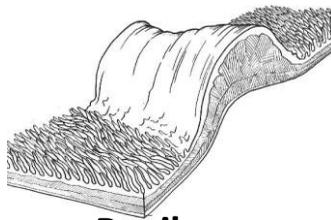

Papilas
ruminais



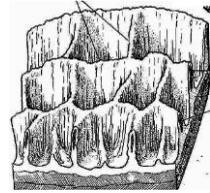

Cristas da mucosa



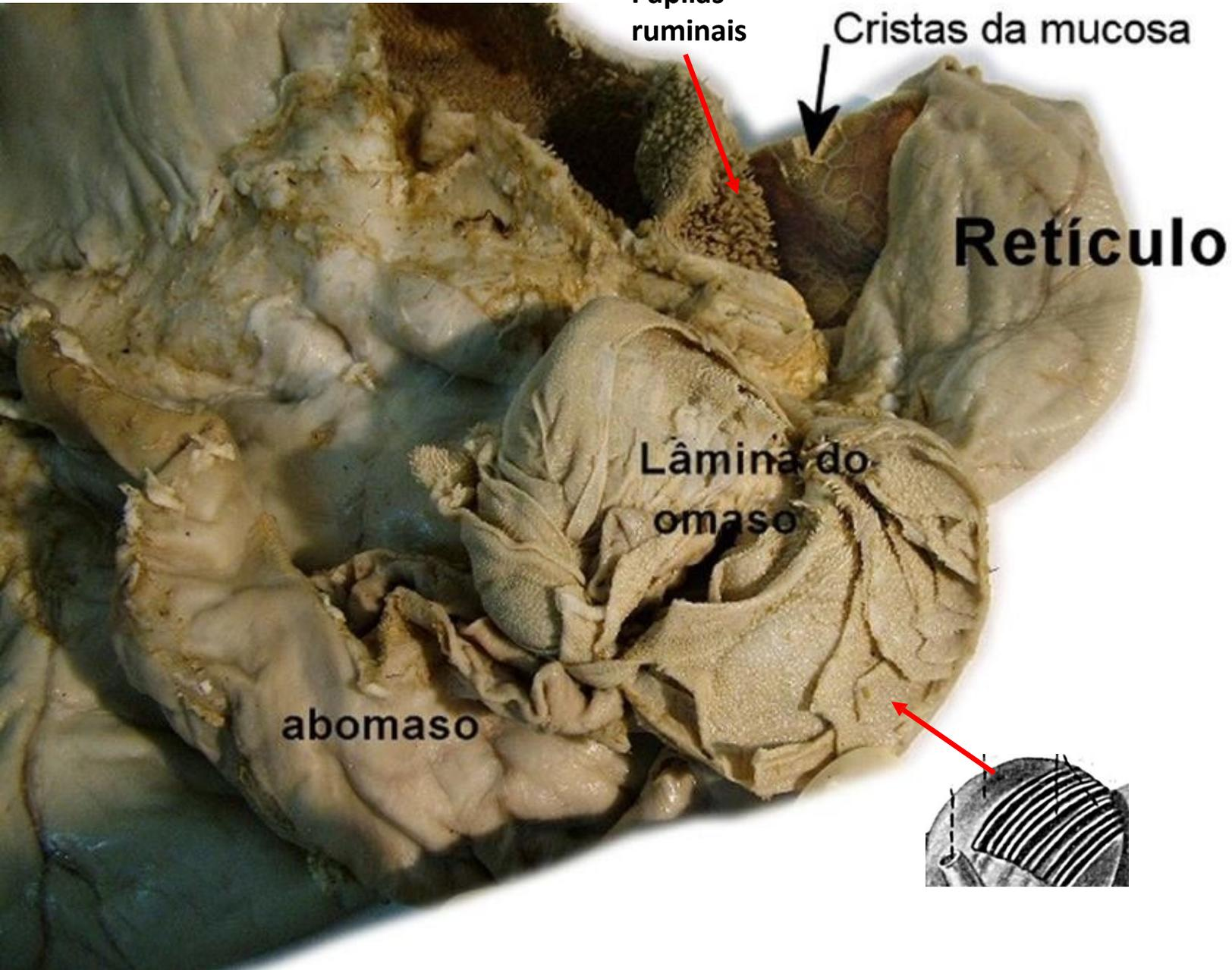

Retículo

Lâmina do
omaso

abomaso



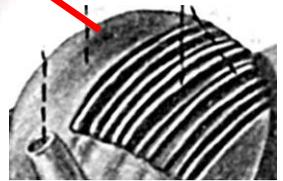

Assunto- Aparelho Digestório I – Estômago

Vista dorsal

