- 27 Mauricio de Mendonca, S.M. *et al.* (2000) Characterization of a Rab11 homologue in *Trypanosoma cruzi. Gene* 243, 179–185
- 28 Burleigh, B.A. *et al.* (1993) An integral membrane glycoprotein associated with an endocytic compartment of *Trypanosoma vivax*: identification and partial characterization. *J. Cell Biol.* 120, 339–352
- 29 Coppens, I. *et al.* (1988) Receptors for the host low density lipoproteins on the hemoflagellate *Trypanosoma brucei*: purification and involvement in the growth of the parasite. *Proc. Natl. Acad. Sci. U. S. A.* 85, 6753–6757
- 30 Vassella, E. *et al.* (2001) Multiple procyclin isoforms are expressed differentially during the development of insect forms of *Trypanosoma brucei. J. Mol. Biol.* 312, 597–607
- Ullrich, O. *et al.* (1996) Rab11 regulates recycling through the pericentriolar recycling endosome. *J. Cell Biol.* 135, 913–924
- 32 Sonnichsen, B. *et al.* (2000) Distinct membrane domains on endosomes in the recycling pathway

visualized by multicolor imaging of Rab4, Rab5, and Rab11. *J. Cell Biol.* 149, 901–914

- 33 Caffrey, C.R. et al. (2001) Active site mapping, biochemical properties and subcellular localization of rhodesain, the major cysteine protease of *Trypanosoma brucei rhodesiense*. *Mol. Biochem. Parasitol.* 118, 61–73
- 34 Kelley, R.J. *et al.* (1995) Processing and transport of a lysosomal membrane glycoprotein is developmentally regulated in African trypanosomes. *Mol. Biochem. Parasitol.* 74, 167–178
- 35 Nolan, D.P. et al. (1999) N-linked glycans containing linear poly-N-acetyllactosamine as sorting signals in endocytosis in *Trypanosoma brucei. Curr. Biol.* 9, 1169–1172
- 36 Brickman, M.J. and Balber, A.E. (1993) *Trypanosoma brucei rhodesiense*: membrane glycoproteins localized primarily in endosomes and lysosomes of bloodstream forms. *Exp. Parasitol.* 76, 329–344
- 37 Kelley, R.J. *et al.* (1999) Molecular cloning of p67, a lysosomal membrane glycoprotein from

*Trypanosoma brucei. Mol. Biochem. Parasitol.* 98, 17–28

- 38 Winchester, B.G. (2001) Lysosomal membrane proteins. *Eur. J. Paediatr. Neurol.* 5, 11–19
- 39 Brickman, M.J. and Balber, A.E. (1994) Transport of a lysosomal membrane glycoprotein from the Golgi to endosomes and lysosomes via the cell surface in African trypanosomes. *J. Cell Sci.* 107, 3191–3200
- 40 Owen, D.J. *et al.* (2000) The structure and function of the beta2-adaptin appendage domain. *EMBO J.* 19, 4216–4227
- 41 Schledzewski, K. *et al.* (1999) Phylogenetic analysis of components of the eukaryotic vesicle transport system reveals a common origin of adaptor protein complexes 1, 2, and 3 and the F subcomplex of the coatomer COPI. *J. Mol. Evol.* 48, 770–778
- 42 Denny, P.W. *et al.* (2002) *Leishmania* RAB7: characterisation of terminal endocytic stages in an intracellular parasite. *Mol. Biochem. Parasitol.* 123, 105

# The comparative pathogenesis of neosporosis

### David Buxton, Milton M. McAllister and J.P. Dubey

Since its first description in dogs in 1984, the protozoan parasite *Neospora caninum* has been found to infect a wide range of animals, worldwide. In cattle, *N. caninum* has particular significance as a cause of abortion in which persistence of infection in the mother, recrudescence of the parasite during pregnancy, and the vulnerability of the placenta and foetus to invasion are important features. This article discusses how *Neospora* invades cells, how it infects and causes disease in several animal species, and particularly how it has evolved a special niche in cattle and dogs that ensures its survival.

Neosporosis is the name given to a disease caused by the apicomplexan parasites Neospora caninum and Neospora hughesi [1], which are obligate intracellular protozoa closely related to Toxoplasma gondii. This review is almost solely concerned with N. caninum, which was first described in dogs in 1984 [2], then in calves with myeloencephalitis, and was subsequently isolated and named in 1988 [3,4]. The parasite infects a wide range of animals and can cause illness in several species, most significantly in cattle and dogs, although it does not appear to cause significant infection or disease in humans [5]. The current incidence of neosporosis in dogs is not known, and seroprevalence rates range from 0% in Kenya to 29% in Italy [6], but it is noteworthy that higher levels of seropositivity in farm dogs correlate with the presence of infection in cattle on the same premises [7]. Neosporosis is a serious

cause of abortion in cattle, although subclinical infection is very much more common [5].

#### Life cycle and cell invasion

Neospora undergoes a life cycle involving three principle stages. First, oocysts are produced in the faeces of dogs, the definitive host, following ingestion of bradyzoites [8]. Second, bradyzoites, which multiply slowly, are found in tissue cysts in the central nervous system (CNS), both in the canine definitive host and in a wide range of intermediate hosts. They represent a persistent, quiescent infection, held in check by host immunity [9]. Third, tachyzoites, the rapidly multiplying stage, trigger lesion development by multiplying in and rupturing cells. In the absence of a host immune response, tachyzoites would continue to multiply, causing progressively more cell death until the host dies. However, by extrapolation from *T. gondii*, it is assumed that, with the onset of the host immune response and the presence of other physiological factors, tachyzoites differentiate into bradyzoites and a persistent tissue cyst infection is established [10]. The occurrence of cell destruction, and therefore disease, depends upon a balance between tachyzoites being able to penetrate and multiply in host cells and the ability of the host to inhibit parasite multiplication.

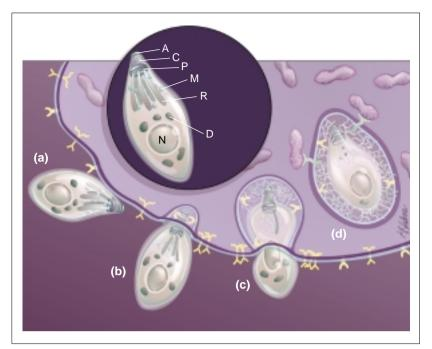

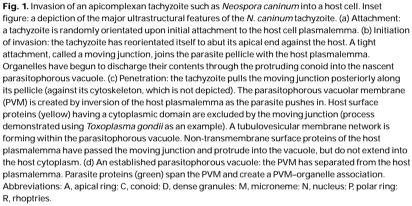

#### David Buxton

Moredun Research Institute, Pentlands Science Park, Bush Loan, Edinburgh, UK EH26 0PZ. e-mail: buxtd@mri.sari.ac.uk

#### Milton M. McAllister

Dept of Veterinary Pathology, University of Illinois, 2522 Veterinary Medicine Basic Sciences Building, 2001 S. Lincoln Avenue, Urbana, IL 61802, USA.

#### J.P. Dubey

United States Dept of Agriculture, Agricultural Research Service, Animal and Natural Resources Institute, Parasite Biology and Epidemiology Laboratory, BARC-East, Bldg 1001, Beltsville, MD 20705-2350, USA.

In the pathogenesis of neosporosis, cell invasion is a key element and the complex processes involved appear to be similar among apicomplexan species. These include surface receptors and a series of proteins that are released from micronemes, rhoptries and dense granules (Fig. 1). The initial attachment of the parasite to the host cell occurs without any consistent orientation [11] and involves immunodominant surface antigens such as N. caninum SAG-related sequence 2 (NcSRS2) [12]. After initial attachment, the parasite reorientates itself so that the anterior end abuts the host plasmalemma, the conoid is extruded, the host membrane becomes indented and various proteins are secreted into the nascent parasitophorous vacuole (PV) [13].

The outer membrane of the parasite forms a tight attachment zone with the host plasmalemma [11]; this is mediated by adhesin proteins secreted from micronemes [13]. This attachment zone forms a moving junction (MJ) that slides towards the posterior end of the parasite ('rearward capping') and pulls the parasite into the cell until it is entirely encased within the PV. The MJ is driven by the parasite cytoskeleton [14], without using energy from the host cell [11]. The host plasma membrane is used to form the parasitophorous vacuolar membrane (PVM), although host transmembrane proteins are excluded, which results in a vacuole that will not fuse with lysosomes [15].

In *T. gondii*, rhoptry proteins are discharged into the nascent PV and span the PVM to form a PVM–organelle association [16]. The PV of *N. caninum* also associates with host organelles, and a homologous rhoptry protein has been discovered [17], although its function has not been investigated. Mitochondria and endoplasmic reticulum of the host cell are thereby positioned adjacent to the PV. Dense granule proteins modify the PVM and contribute to the formation of an intravacuolar tubulo-vesicular membrane network.

Over a dozen secretory proteins and two major surface antigens have been identified from *N. caninum* as being associated with invasion and establishment of the PV. The functions of a few of these proteins have been investigated directly within *N. caninum*, but for many they have been inferred by analogy with homologous proteins that were previously described in *T. gondii* or other species. Research to test these assumptions is required.

A standardized system of naming proteins of *N. caninum* aids greatly in making interspecies comparisons [18]. Proteins located in micronemes are designated MIC or MAP (MIC-associated protein; e.g. M2AP); dense granules contain GRA proteins; rhoptries contain ROP proteins; and surface antigens are designated SAG or SRS. Microneme proteins of *T. gondii* are numbered TgMIC1, TgMIC2 and so on, and homologous proteins discovered in *N. caninum* are given an Nc prefix. Understanding the fine detail of cell invasion will explain why some cell types are more likely to be targeted than others, and why some species, such as rodents, appear to be more resistant to infection than other species, such as dogs and cattle.

#### Infection in cattle

Bovine infection can be established following ingestion of sporulated oocysts [19]. When this occurs during pregnancy, the parasite invades cells in the gravid uterus, providing an explanation for some outbreaks of abortion [20]. It is reasonable to assume that all foetal infections follow a maternal parasitaemia, but the majority also occurs in cattle that were already harbouring a persistent infection before pregnancy was established. Up to 95% of calves can be born clinically normal, yet seropositive, to cows that are themselves seropositive [21]. Thus, only in a minority does the foetus succumb to infection, to be expelled. In the UK, this represents 12.5% of diagnosed abortions [22], and while this figure could be somewhat higher or lower in different countries, losses are still of economic significance [23].

Why does a normally benign infection sometimes cause death? In part, the explanation lies in the stage

Review

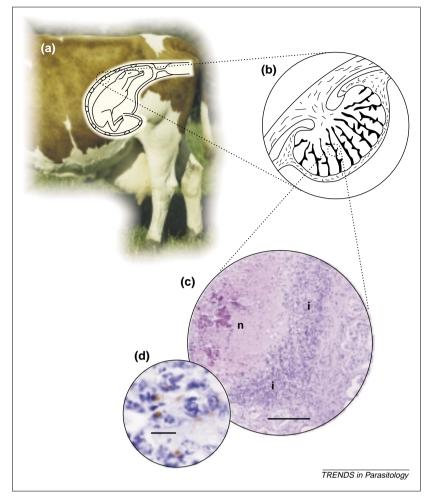

**Fig. 2.** (a) Pregnancy in cattle lasts ~280 days. In the gravid uterus, the maternofoetal interface can contain up to 100 placentomes. (b) A single placentome, consisting of a honeycomb of maternal caruncular septa, which interdigitate with a vast number of foetal placental villi. Here, the maternal immunomodulation that allows the foetus to develop without rejection by the dam does little to hinder the invasion of *Neospora* circulating in the maternal bloodstream. The intracellular multiplication of *Neospora* causes cell destruction (necrosis) and allows the parasite to spread to the foetal placental villi. Many foci of necrosis and inflammation, involving both maternal and foetal tissues, develop. (c) A focus of necrosis (n) and associated inflammation (i). (d) *Neospora* tachyzoites, coloured dark-brown, are characteristically infrequent. Scale bars: (c) = 200 μm; (d) = 10 μm.

of pregnancy at which the dam transmits infection to the foetus [24], which in most cases is dictated by the timing of recrudescence of a persistent maternal infection [25]. At the same time, the outcome will depend upon the age of the foetus and possibly also the magnitude of the parasitaemia and the characteristics of the particular strain of *N. caninum* [9].

In cattle, pregnancy lasts ~280 days, and the foetal immune system develops progressively throughout; hence, the calf is immunologically competent at birth. The foetus is particularly vulnerable during the first third of gestation, when the thymus, spleen and peripheral lymph nodes are first forming. During the middle third of pregnancy, these tissues start to recognize and respond to microorganisms [26].

Thus, before 100 days gestation (dg), the foetus is unable to recognize a pathogen such as bovine virus diarrhoea virus (BVDV) as being foreign [27] and those calves that do survive infection at this stage are born immunotolerant to the virus, being both persistently infected with BVDV and seronegative for the virus. At ~100-150 dg, the foetus starts to be able to mount an immune response [26,27]; after 150 dg, it becomes progressively more competent at recognizing and responding in full to various pathogens [26]. Thus, in the first trimester, the foetus is exceptionally vulnerable to N. caninum infection, and is unlikely to survive. In the middle third of pregnancy, the foetus is able to launch a rudimentary immune response, which still might not be sufficient to save it because this is when the majority of abortions occur [24] and, in the third trimester, it is capable of an increasingly competent defence against the pathogen, leading to survival. As the majority of intrauterine transmissions result in the birth of clinically normal, infected calves, it is tempting to draw a correlation with human toxoplasmosis, where maternal to foetal transmission occurs more readily as pregnancy progresses, and this trend is inversely proportional to the foetal damage that ensues [28]. This suggestion is supported by the fact that the cell-mediated immune responses of pregnant cows to N. caninum are more effective in early pregnancy than mid-pregnancy [9]. With maternal parasitaemia and infection of the conceptus more likely to occur later in pregnancy, eliciting the factor(s) governing this timing is crucial to understanding why infection is sometimes triggered earlier in pregnancy to cause abortion.

In mammals, complex immunological mechanisms have evolved to allow the dam to nurture a foetus and not reject it as foreign [29]. While the immunology of pregnancy is subject to continuing debate, in ruminants (e.g. cattle, sheep, goats, deer) it is mediated through a maternofoetal interface consisting of up to 100 points of contact (placentomes). Each placentome comprises a foetal placental cotyledon intimately interdigitating with a maternal caruncle projecting from the inner surface of the uterus. Transfer of nutrients and oxygen from mother to foetus takes place within this structure, across the interface, between the maternal caruncular septa and the foetal placental villi (Fig. 2).

As a part of the very precise immunological balance that pertains in the placenta, beneficial maternal cytokines such as interleukin (IL)-10 and transforming growth factor (TGF)-β predominate, whereas potentially destructive cytokines such as IL-2, IL-12, interferon (IFN)- $\gamma$  and tumour necrosis factor (TNF)- $\alpha$ are restricted [29]. Thus, the immunological balance that has evolved within this unique tissue to allow the mother to nurture an allograft might also favour certain microorganisms, including N. caninum. Any inflammatory response elicited by tachyzoite invasion and multiplication in maternal and foetal placental cells might then stimulate an inappropriate immune reaction [29] that could play a part in a subsequent abortion. This hypothesis remains to be proven, but it might be relevant that, in sheep, foetal production of TNF- $\alpha$ , a cytokine not normally present in the ovine placenta, is produced in the placenta in response to

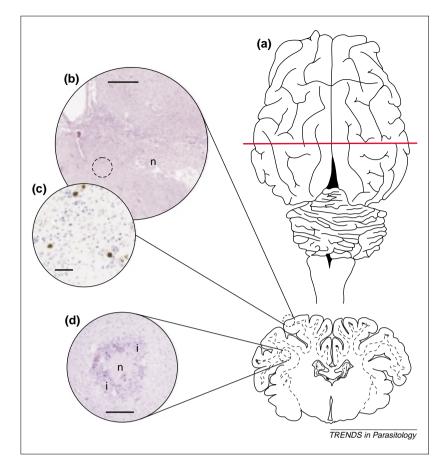

**Fig. 3.** (a) A foetal bovine brain viewed from above, with an outline of the cross-section made through the cerebrum at the level of the thalamus (red line). (b) Acute, fatal degeneration (liquifactive necrosis; n) in the cerebrum of a young bovine foetus naturally infected with *Neospora caninum*. (c) A magnified view of the broken circle in (b). This area of the cerebrum was immunohistochemically labelled to show individual tachyzoites and larger groups of parasites (probably bradyzoites in tissue cysts; coloured brown), indicating an active lesion. (d) A more-established lesion in an older foetus infected with *N. caninum*, showing a central focus of necrosis (n) encompassed by a thick band of foetal inflammatory cells (i). This lesion has been controlled by the foetus and is not life threatening. Scale bars: (b) = 500 µm; (c) = 20 µm; (d) = 200 µm.

infection with *Chlamydophila abortus*. It has been suggested that TNF- $\alpha$  could play a significant role in the subsequent collapse of pregnancy [30].

When *N. caninum* invades cells in the bovine uterus, it multiplies and causes focal destruction of both maternal and foetal tissue at the maternofoetal interface, as well as initiating an inflammatory response\* (Fig. 2). From here, the damage extends out into the chorioallantois (the foetal placental membranes) between the cotyledons, both in naturally occurring disease [31] and in experimentally induced lesions [32]. How much of this damage is the direct result of parasite multiplication and how much is due to maternal (and foetal) immune responses to the parasite is not known.

At the same time as potentially lethal placental damage and associated maternal and foetal inflammation, the parasite enters the foetal bloodstream and invades further tissues, with a predilection for the CNS. Here, the parasite initially

\*Maley, S.W. *et al.* (2001) Investigations into the early pathogenesis of neosporosis in experimentally infected pregnant cattle, p. 27, Proceedings of *Neospora* 2001, held 13–15 September 2001, in Edinburgh, UK. locates in and around blood vessels [25] and, in the younger foetus, its uncontrolled multiplication can cause lethal, widespread destruction of the neuropil, with relatively little inflammation (Fig. 3) [33]. In older foetuses, which are better able to respond to the parasite, multiplication is more restricted, and necrosis is confined to small foci of damage surrounded by a relatively intense foetal inflammatory response involving microglia, reactive astrocytes and cells of the monocyte and lymphoid series (Fig. 3) [31,32]. Associated mild meningitis might also be present. Destruction of foetal cells and associated lymphoid inflammation can also occur in the heart, skeletal muscle, lung and liver.

#### Other ruminants and pigs

Natural infection and disease in sheep and goats is uncommon [34,35], but their experimental inoculation with *N. caninum* during pregnancy causes pathology very similar to that observed in cattle [25]. Although persistent infection appears to establish in sheep [36], recrudescence of maternal infection is reported as being infrequent in experiments [37]. If this reflects better immunological control than that in cattle then this allows an interesting comparison with T. gondii because cattle are better able to control this parasite and so prevent significant disease [38], whereas, in sheep and goats, toxoplasmosis is an important cause of abortion and stillbirth in many countries [39]. However, ovine and caprine toxoplasmosis only follows a primary infection during pregnancy, subsequent immunity is protective and no significant incidence of recrudescence is recorded.

In pigs, transplacental neosporosis has been induced by the inoculation of tachyzoites during pregnancy [40], but natural disease has not been recorded. Foetal infection has also been recorded in Eld's deer (*Cervus eldi siamensis*) [41] and captive antelopes (*Tragelaphus imberbis*) [42], and fatal neosporosis has been described in a nonpregnant adult black-tailed deer (*Odocoileus hemionus*) [67]. While these appear to be rare occurrences of clinical disease, infection in white-tailed deer (*Odocoileus virginianus*) might be relatively common, suggesting that *Neospora* has a sylvatic cycle, at least in North America [43].

#### Dogs

Neosporosis was first reported in dogs in Norway [2], and it is now clear that canine infection occurs worldwide [6,7], although the proportion of dogs that develop clinical versus subclinical infection is very low. A subclinically infected bitch can transmit the parasite to her foetuses, and her successive litters can be born infected. Whether there is breed predisposition and differential sex susceptibility to neosporosis in dogs is not known, but most described cases have been in labrador and golden retrievers, boxers, greyhounds and basset hounds.

Dogs of any age can develop clinical disease, which can be either generalized, with virtually all organs involved (including the skin), or localized [44]. The most severe cases of localized disease occur in young, congenitally infected pups, which show an initial hind limb paresis that progresses to paralysis. Neurological signs are dependent on the site parasitized in the CNS and the hind limbs, which are usually more severely affected than the front limbs, are often in a rigid hyperextention. Dogs with hind limb paralysis can be alert and survive for months. Other dysfunctions that occur include difficulty in swallowing, paralysis of the jaw, muscle flaccidity, muscle atrophy and even heart failure.

Non-neurological clinical signs are also related to the cells parasitized, which include the vascular endothelium, myocytes and dermal cells [3]. It is perhaps significant that reported cases of canine cutaneous neosporosis have involved immunosuppressed or older animals [3,45] and the abundance of tachyzoites associated with the lesions also points to a lack of host immune control of parasite multiplication.

Congenital and postnatal neosporosis has been induced experimentally in dogs [46], but typical signs of congenital neosporosis, as observed in natural cases, have not been reproduced. Clinical disease has been produced in a blue fox (*Alopex lagopus*) inoculated with brain homogenate from a dog naturally infected with *N. caninum* [2], and inflammatory lesions and *N. caninum*-like tachyzoites were seen in the brain when it was examined ten weeks later. Currently, while there are no reports of clinical neosporosis in naturally infected canids other than dogs, antibodies to the parasite have been found in red foxes (*Vulpes vulpes*), grey foxes (*Urocyon cinereoargenteus*), American coyotes (*Canis latrans*) and Australian dingos (*Canis dingo*) [5].

#### Horses

Review

Seroprevalence to Neospora in horses can exceed 10% [47], but only a few cases of clinical neosporosis have been reported and it is uncertain in these instances whether N. caninum, N. hughesi, or both were responsible. To date, clinical reports of neosporosis include two foetuses [47,48], a onemonth-old foal, and five horses aged ten or more years and suffering with other concurrent diseases [47,49]. Except for the case of infection in an aborted foetus in France [48], all other reports were from horses infected in the USA, although in these countries antibodies to Neospora were recorded in 21% and 23% of clinically normal horses in France and USA, respectively [50,51]. Thus, whereas virtually nothing is known of the epidemiology of neosporosis in horses, it appears that they do encounter Neospora under natural conditions, but perhaps only succumb to disease when their immune system is compromised. It is of interest that the rhinoceros family is also in the order Perissodactyla (which includes horses), and neosporosis has been identified as the cause of death in a young white rhinoceros (Ceratotherium simum) calf in a game-breeding centre [52].

Experimental infections in other animals Experimentally, *N. caninum* can infect other animals, including cats, rodents and birds. In cats, naturally occurring illness has not been reported, although clinical disease has been produced in pregnant animals following parenteral inoculation, with the dose of parasite, as well as the stage of pregnancy, influencing the outcome [53].

Although there are no reports of naturally occurring neosporosis in mice or other rodents, laboratory mice have been used in many studies of experimental neosporosis. It is difficult to induce clinical illness in outbred mice without the use of the immunosuppressor methylprednisolone because they are naturally resistant to the parasite [54], whereas inbred mice could be more susceptible [55]. Nude mice are especially sensitive to *N. caninum* and have been used for parasite isolation from cattle before transfer into cell culture [56]. Knockout mice that are IFN- $\gamma$ -deficient or B-cell-deficient readily succumb to *N. caninum* [55].

When acute experimental neosporosis is induced in mice, lymphohistiocytic pneumonia is the predominant lesion [57] while, in mice developing subacute and chronic disease, the most significant lesions usually occur in the brain and spinal cord [54,57]. The lesions consist of lymphocytic meningitis, perivascular cuffing, multifocal gliosis and multifocal necrotizing encephalitis. Inflammatory lesions can also occur in other tissues such as the heart, skeletal muscles and liver. Tissue cysts of N. caninum have been found to develop in the brain of experimentally infected, immunosuppressed mice [58]. However, dogs produce fewer oocysts after consuming infected murine tissues, compared with dogs that consume infected bovine tissues [59], which suggests that mice are inefficient intermediate hosts.

Mouse models developed to study transplacental transmission of infection to foetal pups indicate that there is a higher rate of foetal infection and pathology if mothers are inoculated with tachyzoites in the first half of pregnancy compared with the second half of pregnancy [60]. Transplacental transmission can also occur in a second pregnancy, following experimental infection in the previous pregnancy, although the rate of foetal infection is much reduced [60].

Sprague Dawley rats (*Rattus norvegicus*) are naturally resistant to *N. caninum* infection [61], and treatment with 2 mg or 4 mg of methylprednisolone acetate per animal was required to induce clinical neosporosis. In those given 4 mg, fulminating disease was produced with  $10^5$  or more tachyzoites, with lesions in the liver, lungs and brain. However, tissue cysts were very rare.

Gerbils (*Meriones unguiculatus*) might have a role in neosporosis research [62,63] because they have been used successfully to test the infectivity of *Neospora* oocysts [62,64]. When gerbils were fed oocysts either of the NC-Liv or NC-2 isolates, they developed focal ulcerative enteritis in which parasites were readily found, and those that survived the enteric phase went on to develop pneumonia and encephalitis. Their relative susceptibility could make them useful for detecting Neospora oocysts in canid faeces in epidemiological studies [64], although not all isolates of *N. caninum* are lethal for gerbils [64].

Rabbits are readily infected and have frequently been used to obtain polyclonal antibodies to Neospora but, even when inoculated parenterally with millions of tachyzoites, they remain clinically normal and parasites are not detected in their tissues [65].

Currently, there are no reports of natural Neospora infection in birds. Pigeons (Columbia livia) inoculated with 10<sup>5</sup> or more *N. caninum* tachyzoites developed patent infections, but zebra finches (Peophila guttata) inoculated with similar doses of tachyzoites were refractory [66], and antibodies and parasites were not found in four budgerigars (Melopsittacus undulatus) fed 10 000 sporulated oocysts of N. caninum (J.P. Dubey, unpublished).

#### Conclusions

Neospora caninum exists naturally throughout the world and can infect a wide range of animals, but consistently causes disease only in cattle and dogs. In both, N. caninum most commonly occurs as a symptomless persistent infection that might undergo recrudescence in the female host during pregnancy, resulting in a maternal parasitaemia and infection of the gravid uterus. Infection passes readily to the placenta and foetus, where the age, and hence the immunological maturity, of the foetus can significantly influence the outcome, at least in cattle.

Acknowledgements

We thank Kerry Helms for Fig. 1 and Matthew Gilmour for Figs 2 and 3. D B is funded by the Scottish Executive Environment and Rural Affairs Department. The authors regret that, due to the journal's space constraints, it was not possible to cite original work in all cases.

#### References

- 1 Dubey, J.P. et al. (2002) Redescription of Neospora caninum and its differentiation from related coccidia. Int. J. Parasitol. 32, 929-946
- 2 Bjerkås, I. et al. (1984) Unidentified cyst-formingsporozoon causing encephalomyelitis and myositis in dogs. Z. Parasitenkd. 70, 271-274
- 3 Dubey, J.P. et al. (1988) Newly recognized fatal protozoon disease of dogs. J. Am. Vet. Med. Assoc. 192.1269-1285
- 4 Dubey, J.P. et al. (1988) Neonatal Neospora caninum infection in dogs: isolation of the causative agent and experimental transmission. J. Am. Vet. Med. Assoc. 193, 1259-1263
- 5 Dubey, J.P. and Lindsay, D.S. (1996) A review of Neospora caninum and neosporosis. Vet. Parasitol, 67, 1-59
- 6 Lindsay, D.S. and Dubey, J.P. (2000) Canine neosporosis. J. Vet. Parasitol. 14, 1-11
- 7 Wouda, W. et al. (1999) Serological evidence for a relationship between Neospora caninum infections in dogs and cattle. Int. J. Parasitol. 29 1677-1688
- 8 McAllister, M.M. et al. (1998) Dogs are definitive hosts of Neospora caninum. Int. J. Parasitol. 28, 1473-1478
- 9 Innes, E.A. et al. (2002) Immune responses to Neospora caninum and prospects for vaccination. Trends Parasitol, 18, 497-504
- 10 Lyons, R.E. et al. (2002) Toxoplasma gondii tachyzoite-bradyzoite interconversion. Trends Parasitol. 18, 198-201
- Hemphill, A. et al. (1996) Adhesion and invasion of bovine endothelial cells by Neospora caninum. Parasitology 112, 183-187

- 12 Hemphill, A. (1996) Subcellular localization and functional characterization of Nc-p43, a major Neospora caninum tachyzoite surface protein. Infect. Immun. 64, 4279-4287
- 13 Carruthers, V.B. and Sibley, L.D. (1997) Sequential protein secretion from three distinct organelles of Toxoplasma gondii accompanies invasion of human fibroblasts. Eur. J. Cell Biol. 73, 114-123
- 14 Dobrowolski, J.M. and Sibley, L.D. (1996) Toxoplasma invasion of mammalian cells is powered by the actin cytoskeleton of the parasite. Cell 84, 933-939
- 15 Mordue, D.G. et al. (1999) Invasion by Toxoplasma gondii establishes a moving junction that selectively excludes host cell plasma membrane proteins on the basis of their membrane anchoring. J. Exp. Med. 190, 1783-1792
- 16 Sinai, A.P. and Joiner, K.A. (2001) The Toxoplasma gondii protein ROP2 mediates host organelle association with the parasitophorous vacuole membrane. J. Cell Biol. 154, 95-108
- 17 Ellis, J.T. et al. (2000) Molecular Characterization. In A European Perspective on Neospora caninum (Hemphill, A. and Gottstein, B., eds), Int. J. Parasitol, 30, 909-919
- 18 Howe, D.K. and Sibley, L.D. (1999) Comparison of the major antigens of Neospora caninum and Toxoplasma gondii. Int. J. Parasitol. 29, 1489 - 1496
- 19 De Marez, T. et al. (1999) Oral infection of calves with Neospora caninum oocysts from dogs: humoral and cellular immune responses. Int. J. Parasitol. 29, 1647-1657
- 20 McAllister, M.M. et al. (1996) Evidence suggesting a point source exposure in an outbreak of bovine

In other pregnant ruminants, such as sheep, goats, deer and antelope, fatal foetal infections have been recorded. However, infection might be relatively uncommon under natural conditions, although experimental disease is readily achieved. Therefore, it would seem that maternal immunity is better at preventing recrudescence of the parasite in these animals when compared with cattle and dogs. Whether these other ruminants encounter N. caninum less frequently under natural conditions (possibly with some exceptions [43]) compared with cattle, and/or whether initial infection is less readily established in them as a result of innate resistance, is not clear.

Neospora caninum has evolved a strategy for survival and perpetuation by living in especially close harmony with its animal host. In cattle, it has reached a particularly fine balance whereby it is able to exploit the niche that the altered immune status of pregnancy provides in order to transmit itself to the next generation. If this equilibrium is altered, such as when foetal infection occurs earlier in pregnancy or when the immune system of other normally resistant animals is compromised, N. caninum is able to multiply unchecked to kill its host, to the obvious detriment of the host as well as the parasite in many cases. Why cattle are apparently more susceptible than other animals, particularly ruminants, such as sheep and goats, is only one of the many questions that neosporosis presents.

> abortion due to neosporosis. J. Vet. Diagn. Invest. 8.355-357

- 21 Davison, H.C. et al. (1999) Estimation of vertical and horizontal transmission parameters of Neospora caninum infections in dairy cattle. Int. J. Parasitol. 29, 1683-1689
- 22 Davison, H.C. et al. (1999). Significance of Neospora caninum in British dairy cattle determined by estimation of seroprevalence in normally calving and aborting cattle. Int. J. Parasitol. 29, 1189-1194
- 23 Trees, A.J. et al. (1999) Towards evaluating the economic impact of bovine neosporosis. Int. J. Parasitol. 29, 1195-1200
- 24 González, L. et al. (1999) Bovine abortion associated with Neospora caninum in northern Spain. Vet. Rec. 144, 145-150
- 25 Buxton, D. et al. (1998) The pathogenesis of experimental neosporosis in pregnant sheep. J. Comp. Pathol. 118, 267-279
- 26 Osburn, B.I. (1986) Ontogenv of immune responses in cattle. In The Ruminant Immune System in Health and Disease (Morrison, W.I., ed.), pp. 252-260, Cambridge University Press
- 27 Nettleton, P.F. and Entrican, G. (1995) Ruminant pestiviruses. Br. Vet. J. 151, 615-642
- 28 Couvreur, J. (2001) Infections in neonates and infants. In Toxoplasmosis, a Comprehensive Clinical Guide (Joynson, D.H.M. and Wreghitt, T.G., eds), pp. 254-276, Cambridge University Press
- 29 Entrican, G. (2002) Immune regulation during pregnancy and host-pathogen interactions in infectious abortion. J. Comp. Pathol. 126.79-94
- 30 Buxton, D. et al. (2002) Ovine chlamydial abortion: characterization of the inflammatory

immune response in placental tissues. *J. Comp. Pathol.* 127, 133–141

Review

- 31 Otter, A. *et al.* (1995) A survey of the incidence of *Neospora caninum* infection in aborted and stillborn bovine fetuses in England and Wales. *Vet. Rec.* 136, 602–606
- 32 Barr, B.C. *et al.* (1994) Experimental reproduction of bovine fetal *Neospora* infection and death with a bovine *Neospora* isolate. *J. Vet. Diagn. Invest.* 6, 207–215
- 33 Ogino, H. *et al.* (1992) Neosporosis in the aborted fetus and newborn calf. *J. Comp. Pathol.* 107, 231–237
- 34 Kobayashi, Y. *et al.* (2001) Naturally-occurring *Neospora caninum* infection in an adult sheep and her twin fetuses. *J. Parasitol.* 87, 434–436
- 35Dubey, J.P. *et al.* (1996) Neosporosis-associated abortion in a dairy goat. *J. Am. Vet. Med. Assoc.* 208, 263–266
- 36 Schares, G. *et al.* (2002) In contrast to dogs, red foxes (*Vulpes vulpes*) did not shed *Neospora caninum* upon feeding of intermediate host tissues. *Parasitol. Res.* 88, 44–52
- 37 Buxton, D. *et al.* (2001) Immunity to experimental neosporosis in pregnant sheep. *Parasite Immunol.* 23, 85–91
- 38 Esteban-Redondo, I. *et al.* (1999) Detection of *T. gondii* in tissues of sheep and cattle following oral infection. *Vet. Parasitol.* 86, 155–171
- 39 Buxton, D. (1998) Protozoan infections (*Toxoplasma gondii*, *Neospora caninum* and *Sarcocystis* spp.) in sheep and goats: recent advances. *Vet. Res.* 29, 289–310
- 40 Jensen, L. *et al.* (1998) Experimental porcine neosporosis. *Acta Pathol. Microbiol. Immunol. Scand.* 106, 475–482
- 41 Dubey, J.P. et al. (1996) Fatal transplacental neosporosis in a deer (*Cervus eldi siamensis*). *J. Parasitol.* 82, 338–339
- 42 Peters, M. *et al.* (2001) *Neospora caninum* infection associated with stillbirths in captive antelopes (*Tragelaphus imberbis*). *Vet. Parasitol.* 97, 153–157

- 43 Dubey, J.P. *et al.* (1999) High prevalence of antibodies to *Neospora caninum* in white-tailed deer. *Int. J. Parasitol.* 29, 1709–1711
- 44 Barber, J.S. and Trees, A.J. (1996) Clinical aspects of 27 cases of neosporosis in dogs. *Vet. Rec.* 139, 439–443
- 45 Perle, K.M.D. *et al.* (2001) Cutaneous neosporosis in two adult dogs on chronic immunosuppressive therapy. *J. Vet. Diagn. Invest.* 13, 252–255
- 46 Cole, R.A. et al. (1995) Vertical transmission of Neospora caninum in dogs. J. Parasitol. 81, 208–211
- 47 Cheadle, M.A. *et al.* (1999) Prevalence of antibodies to *Neospora caninum* in horses from Alabama and characterisation of an isolate recovered from a naturally infected horse. *Int. J. Parasitol.* 29, 1537–1543
- 48 Pronost, S. et al. (1999) Neospora caninum: premiére mise en évidence in France sur un avorton équin, analyse et perspectives. Prat. Vét. Equine 31, 31–34
- 49 Hamir, A.N. *et al.* (1998) *Neospora caninum*associated equine protozoal myeloencephalitis. *Vet. Parasitol.* 79, 269–274
- 50 Pitel, P.H. *et al.* (2001) Prevalence of antibodies to *Neospora caninum* in horses in France. *Equine Vet. J.* 33, 205–207
- 51 Dubey, J.P. *et al.* (1999) Prevalance of antibodies to *Neospora caninum* in horses in North America. *J. Parasitol.* 85, 968–969
- 52 Williams, J.H. *et al.* (2002) Neosporosis in a white rhinoceros (*Ceratotherium simum*) calf. *J. S. Afr. Vet. Assoc.* 73, 38–43
- 53 Dubey, J.P. *et al.* (1990) Neosporosis in cats. *Vet. Pathol.* 27, 335–339
- 54 Lindsay, D.S. *et al.* (1995) Mouse model for central nervous system *Neospora caninum* infections. *J. Parasitol.* 81, 313–315
- 55 Eperon, S. et al. (1999) Susceptibility of B-cell deficient C57BL/6 (microMT) mice to Neospora caninum infection. Parasite Immunol. 21, 225–236
- 56 Yamane, I. *et al.* (1998) An improved isolation technique for bovine *Neospora* species. *J. Vet. Diagn. Invest.* 10, 364–368

- 57 Lindsay, D.S. and Dubey, J.P. (1990) Infections in mice with tachyzoites and bradyzoites of *Neospora caninum* (Protozoa: Apicomplexa). *J. Parasitol.* 76, 410–413
- 58 McGuire, A.M. *et al.* (1997) A protocol for the production of *Neospora caninum* tissue cysts in mice. *J. Parasitol.* 83, 647–651
- 59 Gondim, L.F.P. *et al.* Improved production of *Neospora caninum* oocysts, cyclical oral transmission between dogs and cattle, and *in vitro* isolation from oocysts. *J. Parasitol.* (in press)
- 60 Cole, R.A. *et al.* (1995) Vertical transmission of *Neospora caninum* in mice. *J. Parasitol.* 81, 730–732
- 61 Lindsay, D.S. and Dubey, J.P. (1990) *Neospora caninum* (Protozoa: Apicomplexa) infections in rats. *Can. J. Zool.* 68, 1595–1599
- 62 Dubey, J.P. and Lindsay, D.S. (2000) Gerbils (*Meriones unguiculatus*) are highly susceptible to oral infection with *Neospora caninum* oocysts. *Parasitol. Res.* 86, 165–168
- 63 Gondim, L.F.P. *et al.* (2001) Isolation of *Neospora caninum* from the brain of a naturally infected dog and production of encysted bradyzoites in gerbils. *Vet. Parasitol.* 101, 1–7
- 64 Basso, W. *et al.* (2001) First isolation of *Neospora caninum* from the feces of a naturally infected dog. *J. Parasitol.* 87, 612–618
- 65 Lindsay, D.S. and Dubey, J.P. (1989) Immunohistochemical diagnosis of *Neospora caninum* in tissue sections. *Am. J. Vet. Res.* 50, 1981–1983
- 66 McGuire, A.M. *et al.* (1999) Experimental inoculation of domestic pigeons (*Columbia livia*) and zebra finches (*Poephila guttata*) with *Neospora caninum* tachyzoites. *Int. J. Parasitol.* 29, 1525–1529
- 67 Woods, L.W. *et al.* (1994) Systemic neosporosis in a California black-tailed deer (*Odocoileus hemionus columbianus*). *J. Vet. Diagn. Invest.* 6, 508–510



#### Coming soon

A history of DNA

A special issue of

## Endeavour

the quarterly magazine for the history and philosophy of science.

Make the most of your subscription to *BioMedNet:* Locate *Endeavour* in the extensive *BioMedNet Reviews* collection. Log on to http://reviews.bmn.com, hit the 'Browse Journals' tab and scroll down to *Endeavour* 

BOOKMARK TODAY!