

Redação de trabalhos científicos



João M. Furtado
FMRP-USP



Tópicos da apresentação

- Introdução
- Como realizar a escrita de artigos para publicação
- Escrita estruturada em Introdução, Objetivos, Métodos, resultados, discussão e conclusão
- Referências bibliográficas



Tópicos da apresentação

- A importância do título adequado
- Como montar o resumo do artigo científico
- Diferenças entre artigos, TCC, dissertação de mestrado e tese de doutorado



Redação do Trabalho Científico



Escrita de artigos

- Etapa final do projeto de pesquisa
- Idioma (idealmente em inglês)
- Linguagem adequada ao publico alvo, no formato da revista escolhida
- Escolha da revista e processo de submissão do artigo



Importância de escrever/publicar

- Avanço do conhecimento científico em um determinado tema
- Valorização da ciência perante o público leigo
- Visibilidade
 - Maior chance de conseguir novos projetos, empregos, estágios, valorização por parte da sociedade, etc



Escrita estruturada em Introdução, Objetivos, MM, resultados, discussão e conclusão



Estrutura de um artigo científico

- Título
- Autores (e como ordená-los) e filiação
- Fontes de financiamento
- Resumo
- Introdução
- Materiais e métodos
- Resultados (tabelas, figuras, gráficos)
- Discussão
- Referências



Estrutura de um artigo científico- exemplo

Título

Ocular Involvement Following Postnatally Acquired *Toxoplasma gondii* Infection in Southern Brazil: A 28-Year Experience

Autores

TIAGO E.F. ARANTES, CLAUDIO SILVEIRA, GARY N. HOLLAND, CRISTINA MUCCIOLI, FEI YU, JEFFREY L. JONES, RAQUEL GOLDHARDT, KEVAN G. LEWIS, AND RUBENS BELFORT, JR

Resumo estruturado

• **PURPOSE:** To determine the incidence of, and risk factors for, ocular involvement among people known to have postnatally acquired *Toxoplasma gondii* infection in a region of southern Brazil where there is a high prevalence of endemic disease.

• **DESIGN:** Retrospective longitudinal cohort study.

• **METHODS:** Records of 302 patients with serologic evidence of recent *T. gondii* infection (a positive anti-*T. gondii* IgM antibody test) from Erechim, Rio Grande do Sul state, Brazil (1974–2002) were analyzed. The incidence of ocular involvement was calculated in terms of person-years (PY) of follow-up. Risk factors for ocular involvement were analyzed using log-rank and Fisher exact tests.

• **RESULTS:** At initial ocular examination (baseline), 30 patients (9.9%) had intraocular inflammation only (anterior chamber cells and flare, vitreous inflammatory reactions, retinal whitening), without clinically apparent necrotizing retinochoroiditis. At baseline, men were more likely to have ocular involvement ($P = .043$) and antiparasitic treatment was associated with less ocular involvement ($P = .015$). Follow-up examinations were performed on 255 patients (median follow-up, 13.7 months [range 0.4–261.9 months]). Among those without ocular involvement at baseline, the incidence of necrotizing retinochoroiditis was 6.4/100 PY. Patients > 40 years of age at first IgM test had a greater risk of incident necrotizing retinochoroiditis (hazard ratio = 4.47, 95% CI = 1.67–11.93, $P = .003$) than younger patients. The incidence of recurrent necrotizing retinochoroiditis was 10.5/100 PY.

• **CONCLUSION:** Isolated intraocular inflammatory reactions can be an initial manifestation of *T. gondii* infection,

with necrotizing retinochoroiditis occurring months or years later. Male sex and older age are risk factors for toxoplasmic retinochoroiditis. Antitoxoplasmic treatment may protect against early ocular involvement. (JAMA Ophthalmol. 2015;93(6):1000–1006.)

Introdução

Postnatally acquired *Toxoplasma gondii* infection is responsible for the majority of ocular toxoplasmosis cases.^{1–3} Sources of infection include ingestion of tissue cysts in raw or undercooked meat and ingestion of oocysts in soil, water, or food contaminated with feces of infected cats.^{4–6} The incidence and characteristics of ocular lesions related to recent postnatally acquired toxoplasmosis have been described during outbreaks,^{7–12} but information about early ocular involvement, course of disease, and risk factors associated with ocular toxoplasmosis from sporadic, postnatally acquired *T. gondii* infection is limited because of low prevalence in most regions and the fact that the time of initial *T. gondii* infection typically is not known. Nonocular *T. gondii* infection is often asymptomatic, and clinically apparent retinal lesions may first develop years after systemic infection; these factors preclude the determination of when most people with endemic ocular toxoplasmosis first became infected.^{1–4}

In Erechim, a city located in an agricultural region of Rio Grande do Sul, the southernmost state of Brazil, up to 85% of the population is infected with *T. gondii* and 17.7% of infected individuals have ophthalmic findings consistent with ocular toxoplasmosis.³ In this study, we took advantage of the high prevalence of *T. gondii* infection and associated ocular toxoplasmosis in Erechim to study the ophthalmic features of postnatally acquired *T. gondii* infection.

Filiação

Supplemental Material available at [AJOP.com](http://ajph.org).
See Accompanying Editorial on page 999.
Accepted for publication Feb 24, 2015.

From the Ocular Inflammatory Disease Center, Stein Eye Institute, and the Department of Ophthalmology, David Geffen School of Medicine at UCLA, Los Angeles, California (T.E.F.A., G.N.H., F.Y., R.G., K.G.L.); Clínica Silveira, Erechim, Rio Grande do Sul, Brazil (C.S.); Department of Ophthalmology, Universidade Federal de São Paulo, São Paulo, Brazil (T.E.F.A., C.S., C.M., R.B.); and Division of Parasitic Diseases and Malaria, Center for Global Health, United States Centers for Disease Control and Prevention, Atlanta, Georgia (J.L.J.).

Inquiries to Gary N. Holland, Stein Eye Institute, 100 Stein Plaza, UCLA, Los Angeles, CA 90095-7000; e-mail: uvetis@jei.ucla.edu

Métodos

IN THIS RETROSPECTIVE LONGITUDINAL COHORT STUDY, we used a dataset created by 1 author (C.S.) in 2002 that includes all patients older than 1 year of age, with a positive test for anti-*T. gondii* IgM antibodies, who were examined between 1974 and 2002 by 1 ophthalmologist

Métodos

(author C.S.) at Clínica Silveira in Erechim, Rio Grande do Sul, Brazil. Patients either had been referred to Clínica Silveira because of a positive IgM antibody test ordered by a non-ophthalmologist for reasons other than eye disease, or had undergone IgM antibody testing as evaluation of presumed toxoplasmic retinochoroiditis without evidence of prior infection that was identified at Clínica Silveira. The specific reason that IgM testing was ordered for those patients referred to Clínica Silveira with positive tests was not recorded. A known reason for such testing is screening of women during pregnancy, especially for those who have lymphadenopathy and other constitutional signs and symptoms, because of high prevalence of *T gondii* infection in the general population. Individuals with positive anti-*T gondii* IgM tests are routinely referred by internists or obstetricians for ocular examination, whether or not they have visual symptoms, because of the high prevalence of ocular involvement among people with *T gondii* infection in that area. Not included in the dataset were individuals with acquired immunodeficiency syndrome (AIDS) or other immune system diseases and those receiving immunosuppressive drugs (other than corticosteroids for ocular toxoplasmosis). This study was approved by the Institutional Review Board (IRB) of the Universidade Federal de São Paulo (Comitê de Ética em Pesquisa da Universidade Federal de São Paulo—UNIFESP/EPM) prior to retrospective data collection, and analysis of previously collected, de-identified data was approved by the IRBs at the University of California, Los Angeles and the United States Centers for Disease Control and Prevention.

Anti-*T gondii* IgM antibody tests were performed at the Laboratório Fleury (São Paulo, Brazil), using either an indirect immunofluorescence assay or a microparticle enzyme immunoassay (Abbot AxSYM; Abbott Laboratories, Abbott Park, Illinois, USA). For the immunofluorescence assay, a titer $\geq 1:16$ was considered positive. For the immunoenzymatic assay, values ≤ 0.499 were considered negative; values between 0.500 and 0.599 were considered indeterminate; and values ≥ 0.600 were considered positive. For the immunoenzymatic assay, the reported test sensitivity is 96.3% and specificity is 99.8% (package insert for Abbot AxSYM anti-*T gondii* IgM antibody assay), although sensitivity and specificity of the test has not been determined specifically for the population studied. The aforementioned values pertain to published test standards at the time of data collection. Although test kits may have changed with different cut-off values during the 28-year period of data collection, recording of positive results was always in reference to contemporary cut-off values.

• DATA COLLECTION: The following demographic and medical data were collected: age at time of first anti-*T gondii* IgM antibody test; age at first identification of ocular involvement related to *T gondii* infection (intraocular inflammatory reactions, necrotizing retinochoroiditis, retino-

choroidal scars); age at diagnosis of recurrent toxoplasmic retinochoroiditis; sex; presence of signs or symptoms of nonocular toxoplasmosis at time of IgM testing; and use of systemic anti-*T gondii* treatment at or before baseline. The following information was collected for each involved eye at each examination: presence or absence of intraocular inflammatory reactions (anterior chamber cells and flare, vitreous inflammatory reactions, retinal vascular sheathing, or focal retinal whitening without clinical evidence of retinal necrosis); presence or absence of necrotizing retinochoroiditis; and presence or absence of retinochoroidal scars. In a previous publication, the phenomenon of isolated focal retinal whitening in people with serologic evidence of recent *T gondii* infection has been shown to resolve without clinically apparent scar formation.¹³ We have hypothesized that lesions represent foci of retinal infiltration where *T gondii* tissue cysts have colonized the retina.¹³ In contrast to a study of epidemic disease,¹² retinal whitening was not categorized separately from other intraocular inflammatory reactions. For eyes with necrotizing retinochoroiditis, the size of the largest lesion (<1 optic disc area [da] vs ≥ 1 da) and the presence or absence of macular and foveal involvement were determined. Data on intraocular pressure and visual acuity were not analyzed, as these were not relevant to the purpose of this study.

• CONVENTIONS AND DEFINITIONS: Baseline was defined as the date of the first eye examination that was performed either within 3 months before or at any time after the first positive anti-*T gondii* IgM antibody test. Ocular involvement that occurred within the window of 3 months before or 3 months after the first positive anti-*T gondii* IgM antibody test was considered to be “immediate” for purposes of the study. We used the same definitions of terms and study conventions that were used in our study of epidemic *T gondii* infection.¹² On the basis of these definitions, we categorized ophthalmic findings further using 1 or more of the following terms: necrotizing retinochoroiditis (denoting active disease); retinochoroidal scars consistent with healed *T gondii* retinal infection; isolated intraocular inflammatory reactions; initial necrotizing retinochoroiditis; recurrent necrotizing retinochoroiditis; primary lesions; satellite lesions; and first incident ocular disease.

• DATA ANALYSIS AND STATISTICAL TECHNIQUES: Incidence of ocular involvement was calculated in terms of events per 100 person-years (PY) of follow-up. For comparison of outcomes between those with and those without intraocular inflammatory reactions at baseline, Time 0 was defined as the baseline date. For other longitudinal analyses, Time 0 was defined as the date of first positive anti-*T gondii* IgM antibody test. Primary necrotizing retinochoroiditis lesions that occurred 6 months or longer after first positive anti-*T gondii* IgM antibody test were considered incident lesions, whether or not a prior eye examination had been performed. If primary necrotizing

TABLE 1. Demographic and Medical Data for 302 Individuals With Serologic Evidence of Postnatally Acquired Toxoplasma gondii Infection in Erechim, Brazil

Characteristics	Value
Sex, n (%)	
Male	129 (42.7%)
Female	173 (57.3%)
Age at baseline (y)	
Mean $\pm$ SD	21.9 $\pm$ 14.4
Median (range)	21 (1–63)
Clinically apparent nonocular toxoplasmosis at baseline, n (%)	183 (60.3%) (total n = 268) ^a
Ophthalmic findings at baseline, n (%)	
Active disease	134 (44.4%)
Isolated intraocular inflammation ^c	30 (9.9%)
Initial, primary necrotizing retinochoroiditis	104 (34.4%)
Retinochoroidal scar only	5 (1.7%)
Antitoxoplasmic treatment at or before baseline, n (%)	159 (52.7%) (total n = 292) ^b
Follow-up data available after infection (n = 297, ^d n (%))	255 (85.9%)
Duration of follow-up after infection (mo)	
Mean $\pm$ SD	33.7 $\pm$ 49.8
Median (range)	13.7 (0.4–261.9)

SD = standard deviation.
^aArthralgia, fatigue, fever, malaise, lymphadenopathy, sore throat, or a combination of these disorders at the time of positive anti-*T gondii* IgM antibody testing.
^bNumber of individuals for whom values were known, if different than 302.
^cAnterior chamber cells, retinal vitreous humor cells or haze, retinal vascular sheathing, retinal infiltrates without retinal necrosis, or a combination of these findings in the absence of necrotizing retinochoroiditis.
^dExcluding those with scars at baseline (n = 5).

retinochoroiditis lesions were identified on a baseline examination that was performed between 3 and 6 months after the first positive anti-*T gondii* IgM antibody test, we felt that they could not be categorized reliably as being immediate or incident, and they were excluded from some analyses. For individuals with new retinochoroidal scars during follow-up, ocular disease was assumed to have occurred when the scar was identified, for purposes of calculating intervals.

Because only women were screened routinely for anti-*T gondii* IgM antibodies during pregnancy, there was the possibility of ascertainment bias, in which more women without disease were examined than men without disease. To address this issue and to investigate whether it was likely to influence relationships between sex or age and ocular disease, we compared men and women for the following factors: age at baseline; percent with ocular involvement at baseline; percent with systemic disease,

but no ocular involvement at baseline; and treatment at baseline. Because of the possibility that age at presentation could vary by indication for examination, we also compared the percent on treatment at baseline between younger (≤ 40 years of age) and older (> 40 years of age) patients.

Statistical analysis was performed using SAS software version 9.3 (SAS, Inc, Cary, North Carolina, USA). Cumulative risk of ocular involvement was estimated using the Kaplan-Meier method and compared using the log-rank test. Relative risks were expressed as hazard ratios (HR), estimated from Cox proportional hazards regression models. The Fisher exact test was performed to evaluate relationships between categorical variables, and the student *t* test was used in the analysis of continuous variables. A *P* value of $< .05$ was considered to be statistically significant.

Resultados

A TOTAL OF 302 PATIENTS MET INCLUSION CRITERIA AT baseline. 5 patients had inactive retinochoroidal scars, suggesting remote healed disease; these patients were excluded from analysis. The majority of patients (n = 239, 79.1%) had been referred for ocular evaluation because of a positive anti-*T gondii* IgM antibody test; for the other 63 patients (20.9%), the IgM test had been ordered by the examining ophthalmologist during investigation of initial primary necrotizing retinochoroiditis lesions. Ocular examination was performed within 3 months of, or at the same time as, the first positive anti-*T gondii* IgM antibody test in 258 patients (85.4%). Follow-up examinations after first positive anti-*T gondii* IgM antibody test were performed on 255 patients (median follow-up: 13.7 months [range 0.4–261.9 months]). During follow-up, persistence of anti-*T gondii* IgM antibodies for 1 year or longer on repeat testing was known to have occurred in 25 patients; they did not differ in demographic or clinical characteristics from the rest of the study population (data not shown).

Table 1 lists demographic, medical, and ophthalmic characteristics for the studied population. Isolated intraocular inflammation was present in 30 patients (9.9%) at baseline; inflammation was unilateral in 27 patients. In all but 2 patients, intraocular inflammation was observed within 3 months of the first positive IgM test (5 months in 1 case; 8 months in another). Women were more likely than men not to have clinically apparent systemic disease or ocular involvement at baseline (25.7% [38 of 148 patients] vs 5.0% [6 of 120 patients], respectively, *P* $< .001$), as might be expected because of serologic screening during pregnancy. There were no significant differences, however, between men and women for the following factors at baseline: percent with ocular involvement; percent with systemic disease, but no ocular involvement; and treatment (Supplemental Table, available at www.ajco.org).



Estrutura de um artigo científico- exemplo

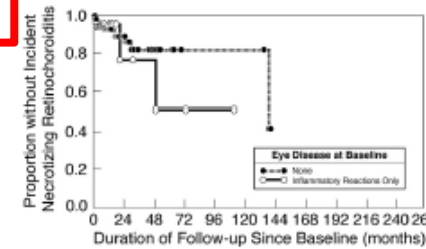

FIGURE 2. Kaplan-Meier plots showing the proportion of individuals with serologic evidence of postnatally acquired *T gondii* infection (anti-*T gondii* IgM antibodies) who remained free of necrotizing retinochoroiditis. No statistically significant difference was identified in risk of necrotizing retinochoroiditis between individuals with intraocular inflammation at initial eye examination (solid line) and those without (dotted line) intraocular inflammation at initial eye examination (hazard ratio = 1.63, 95% confidence interval = 0.44-6.05, $P = 0.46$). Time 0 corresponds to the initial eye examination (baseline).

of selected host factors and retinal lesion characteristics. Older patients (>40 years) had larger retinal lesions ($P = .044$), but no other associations were identified. In 3-way comparisons (ages 1–20 years; 21–40 years; >40 years), statistical differences were not identified when considering either risk for development of retinal lesions or the size of lesions; findings were similar for the 2 youngest age groups in each assessment (data not shown).

Discussão

DISCUSSION

STUDIES OF TOXOPLASMOSIS IN ERECHIM HAVE PROVIDED valuable information regarding the epidemiology, course, and characteristics of disease.^{3,5,13–17} Approximately 85% of the population in this area has serologic evidence of *T gondii* infection, and the majority is thought to have been infected postnatally.³ In support of this belief is the observation that <2% of cord blood specimens collected from hospitals in Erechim during 1990 contained anti-*T gondii* IgM antibodies, and more recent neonatal screening revealed the prevalence of *T gondii* infection to be only 1 per 3000 live births.¹⁸ A population-based household survey in Erechim revealed that 17.7% of *T gondii*-infected individuals have retinochoroidal lesions consistent with ocular toxoplasmosis,³ confirming a high prevalence of eye disease among individuals with postnatally acquired toxoplasmosis. The even higher cumulative risk of necrotizing retinochoroiditis in our study population (41.2% after 48 months) may be attributable to referral and ascertainment bias (with those having eye disease more likely to present for evaluation) or to differential loss to

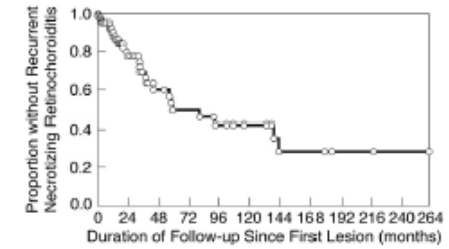

FIGURE 3. Kaplan-Meier plot showing the proportion of individuals with serologic evidence of postnatally acquired *T gondii* infection (anti-*T gondii* IgM antibodies) and necrotizing retinochoroiditis lesions who remained free of recurrences. Time 0 corresponds to the first identification of necrotizing retinochoroiditis.

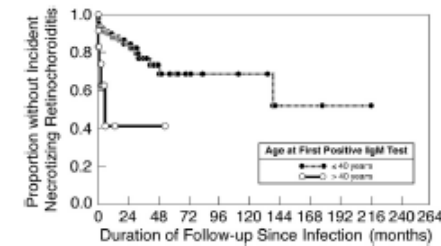

FIGURE 4. Kaplan-Meier plots showing the proportion of individuals with serologic evidence of postnatally acquired *T gondii* infection (anti-*T gondii* IgM antibodies) who remained free of necrotizing retinochoroiditis, grouped by age at first positive anti-*T gondii* IgM antibody test. There was a significantly increased risk of necrotizing retinochoroiditis among individuals older than 40 years (solid line; hazard ratio = 4.47, 95% confidence interval = 1.67–11.93, $P = .003$) vs those 40 years of age or younger (dotted line). Time 0 corresponds to the first positive anti-*T gondii* IgM antibody test.

follow-up (with those having eye disease more likely to return for re-examination) or a combination of these factors. An artifactually high prevalence estimate will not necessarily influence the relationships between risk factors and timing or severity of disease, however.

The prevalence of *T gondii* infection and risk of ocular disease is substantially different in southern Brazil than in the United States, where only 14% of the general population is infected with *T gondii* by age 40 years,¹⁹ and the prevalence of ocular toxoplasmosis among infected individuals has been estimated to be only 2%.² It has been hypothesized that these discrepancies are related to a difference in endemic parasite genotypes; there is a greater diversity of genotypes in southern Brazil than in North



Estrutura de um artigo científico- exemplo

Referências

REFERENCES

- Stanford MR. Is ocular toxoplasmosis caused by primary or postnatal infection? *Br J Ophthalmol* 2000;84(2): 224-226.
2. Holland GN. Ocular toxoplasmosis: a global reassessment. Part I: epidemiology and course of disease. *Am J Ophthalmol* 2003;136(6):973-988.
3. Glasner PD, Silveira C, Kruszon-Moran D, et al. An unusually high prevalence of ocular toxoplasmosis in southern Brazil. *Am J Ophthalmol* 1992;114(2):136-144.
4. Montoya JG, Liesenfeld O. Toxoplasmosis. *Lancet* 2004; 363(9425):1965-1976.
5. Jones JL, Muccioli C, Belfort R Jr, Holland GN, Roberts JM, Silveira C. Recently acquired *Toxoplasma gondii* infection. *Braz J Emerg Infect Dis* 2006;12(4):582-587.
6. Jones JL, Dargatzis V, Roberts J, Press C, Remington JS, Montoya JG. Risk factors for *Toxoplasma gondii* infection in the United States. *Clin Infect Dis* 2009;49(6):878-884.
7. Bowie WR, King AS, Werker DH, et al. Outbreak of toxoplasmosis associated with municipal drinking water. The BC Toxoplasma Investigation Team. *Lancet* 1997; 350(9072):173-177.
8. Burnett AJ, Shortt SG, Isaac-Renton J, King A, Werker D, Bowie WR. Multiple cases of acquired toxoplasmosis retinitis presenting in an outbreak. *Ophthalmology* 1998;105(6): 1032-1037.
9. Balasundaram MB, Andavar R, Palaniswamy M, Venkatesh N. Outbreak of acquired ocular toxoplasmosis involving 248 patients. *Arch Ophthalmol* 2010;128(1):28-32.
10. Holland GN. An epidemic of toxoplasmosis: lessons from Coimbatore, India. *Arch Ophthalmol* 2010;128(1):126-128.
11. de Moura L, Bahia-Oliveira LM, Wada MY, et al. Waterborne toxoplasmosis, Brazil, from field to gene. *Emerg Infect Dis* 2006;12(2):326-329.
12. Silveira C, Muccioli C, Holland GN, et al. Ocular involvement following an epidemic of *Toxoplasma gondii* infection in Santa Isabel do Ivaí, Brazil. *Am J Ophthalmol* 2015; 159(6):1013-1021.
13. Holland GN, Muccioli C, Silveira C, Weiss JM, Belfort R Jr, O'Connor GR. Intraocular inflammatory reactions without focal necrotizing retinochoroiditis in patients with acquired systemic toxoplasmosis. *Am J Ophthalmol* 1999;128(4): 413-420.
14. Silveira C, Belfort R Jr, Burnier M Jr, Nussenblatt R. Acquired toxoplasmic infection as the cause of toxoplasmic retinochoroiditis in families. *Am J Ophthalmol* 1988;106(3): 362-364.
15. Silveira C, Belfort R Jr, Muccioli C, et al. A follow-up study of *Toxoplasma gondii* infection in southern Brazil. *Am J Ophthalmol* 2001;131(3):351-354.
16. Silveira C, Belfort R Jr, Muccioli C, et al. The effect of long-term intermittent trimethoprim/sulfamethoxazole treatment on recurrences of toxoplasmic retinochoroiditis. *Am J Ophthalmol* 2002;134(1):41-46.
17. Silveira C, Vallochi AL, Rodrigues da Silva U, et al. *Toxoplasma gondii* in the peripheral blood of patients with acute and chronic toxoplasmosis. *Br J Ophthalmol* 2011;95(3):396-400.
18. Silveira C. Determinação da Forma de Toxoplasmose Ocular: Congênita ou Adquirida. In: Silveira C, ed. *Toxoplasmose: Dúvidas e Controvérsias*. 1st ed. Erechim: EdiFAPES; 2002:53-55.
19. Jones JL, Kruszon-Moran D, Sanders-Lewis K, Wilson M. *Toxoplasma gondii* infection in the United States, 1999-2004, decline from the prior decade. *Am J Trop Med Hyg* 2007;77(3):405-410.
20. Dubey JP, Navarro IT, Sreelamar C, et al. *Toxoplasma gondii* infections in cats from Paraná, Brazil: seroprevalence, tissue distribution, and biologic and genetic characterization of isolates. *J Parasitol* 2004;90(4):721-726.
21. Khan A, Jordan C, Muccioli C, et al. Genetic divergence of *Toxoplasma gondii* strains associated with ocular toxoplasmosis, Brazil. *Emerg Infect Dis* 2006;12(6):942-949.
22. Shwab EK, Zhu XQ, Majumdar D, et al. Geographical patterns of *Toxoplasma gondii* genetic diversity revealed by multilocus PCR-RFLP genotyping. *Parasitology* 2014;141(4):453-461.
23. Grigg ME, Ganatra J, Boothroyd JC, Margolis TP. Unusual abundance of atypical strains associated with human ocular toxoplasmosis. *J Infect Dis* 2001;184(5):633-639.
24. Shohab L, Pleyer U, Johnsen J, et al. *Toxoplasma* serotype is associated with development of ocular toxoplasmosis. *J Infect Dis* 2013;208(9):1520-1528.
25. McLeod R, Boyer KM, Lee D, et al. Prematurity and severity are associated with *Toxoplasma gondii* alleles (NCCCTS, 1981-2009). *Clin Infect Dis* 2012;54(11):1595-1605.
26. Neves ES, Bicudo LN, Curi AL, et al. Acute acquired toxoplasmosis: clinical-laboratorial aspects and ophthalmologic evaluation in a cohort of immunocompetent patients. *Mem Inst Oswaldo Cruz* 2009;104(2):393-396.
27. Silva CS, Neves Ede S, Benchimol EI, Moraes DR. Postnatal acquired toxoplasmosis patients in an infectious diseases reference center. *Braz J Infect Dis* 2008;12(5):438-441.
28. Holland GN, Crespi CM, ten Dam-van Loon N, et al. Analysis of recurrence patterns associated with toxoplasmic retinochoroiditis. *Am J Ophthalmol* 2008;145(6):1007-1013.
29. Jabi DA. Improving the reporting of clinical case series. *Am J Ophthalmol* 2005;139(5):900-905.
30. Holland GN. Ocular toxoplasmosis: the influence of patient age. *Mem Inst Oswaldo Cruz* 2009;104(2):351-357.
31. Johnson MW, Greven GM, Jaffe GJ, Sudhakar H, Vine AK. Atypical, severe toxoplasmic retinochoroiditis in elderly patients. *Ophthalmology* 1997;104(1):48-57.
32. LaHalette P, Delhaes L, Margaron F, Fortier B, Rouland JF. Ocular toxoplasmosis after the fifth decade. *Am J Ophthalmol* 2002;133(4):506-515.
33. Dodds EM, Holland GN, Stanford MR, et al. Intraocular inflammation associated with ocular toxoplasmosis: relationships at initial examination. *Am J Ophthalmol* 2008;146(6): 856-865.e852.
34. Phan L, Kaza K, Jalbnikowski J, et al. Longitudinal study of new eye lesions in treated congenital toxoplasmosis. *Ophthalmology* 2008;115(3):553-559.e558.
35. Jones JL, Bonetti V, Holland GN, et al. Ocular toxoplasmosis in the United States: recent and remote infections. *Clin Infect Dis* 2015;60(2):271-273.
36. Bosch-Driessen LE, Berendschot TT, Ongkosuwo JV, Rothova A. Ocular toxoplasmosis: clinical features and prognosis of 154 patients. *Ophthalmology* 2002;109(5):869-878.
37. Vaudaux JD, Muccioli C, James ER, et al. Identification of an atypical strain of *Toxoplasma gondii* as the cause of



Introdução

- Idealmente 4-6 parágrafos em um artigo, mais longa em teses
- Deve contextualizar o leitor no assunto, o que é sabido e as lacunas no conhecimento
- “Fechar” a introdução caminhando para a descrição dos objetivos do estudo



Objetivos

- Devem ser claros, escritos de maneira sucinta
- Devem ser mensuráveis
- Um ou poucos objetivos por estudo



Materiais e métodos

- “Receita de bolo”: descrição detalhada da metodologia utilizada, e dos materiais/equipamentos usados
- Devem ser desenhados de maneira que consigamos responder as hipóteses levantadas
- Idealmente escritos de uma maneira que outros pesquisadores possam ler, entender e replicar o estudo



Resultados

- Podem ser descritos em texto, tabelas ou figuras
- Artigo: normalmente 4-5 figuras/tabelas
- Somente o mais importante deve constar nas tabelas; o menos importante pode estar descrito no texto
- Devem estar alinhados com os objetivos propostos



Discussão/conclusão

- Deve resumidamente descrever os achados mais importantes
- Comparação com estudos feitos anteriormente
- Descrição de limitações do estudo
- Conclusão com sugestão de novos estudos que completem o projeto em questão



Plágio

- Com ou sem intenção

BOAS PRÁTICAS



Universidades brasileiras contra o plágio

Campanhas, softwares e treinamento são utilizados por grandes instituições de ensino superior no país para coibir a cópia de trabalhos acadêmicos

Algumas das maiores universidades brasileiras se mobilizam para coibir o plágio em trabalhos acadêmicos de estudantes e professores. Em março, a Pontifícia Universidade Católica do Rio de Janeiro (PUC-Rio) lançou uma campanha com peças publicitárias que exibem frases como “troquei seis por meia dúzia”, “aproveitei só um pedacinho do texto” e “só usei uma vez essa imagem”. “São expressões frequentemente utilizadas pelos alunos para justificar a prática. Adotamos uma linguagem simples e direta para mostrar aos estudantes que plágio é crime”, diz José Ricardo Bergmann, vice-reitor da PUC-Rio. Ele explica que o esforço da instituição não se

a integridade científica, mas diz que é preciso se preparar para agir diante de problemas concretos. Ele ainda faz um alerta: “O plágio pode ser fruto de má-fé, mas muitas vezes ocorre por falta de preparo do aluno, que não sabe como fazer citações e referências nem compreende bem o conceito de autoria.”

Na Universidade de São Paulo (USP), por exemplo, um estudante de mestrado da área de biologia também teve a dissertação cancelada, pois havia utilizado dados levantados por um colega de laboratório sem dar os créditos. “O aluno justificou que não sabia que estava cometendo plágio”, relata Carlos Gilberto Carlotti Junior, pró-reitor da USP.



Como citar um artigo (não plagiá-lo)

- Citar- dar crédito a um grupo que estudou/descreveu algo
- Plágio
- Implicações relacionadas ao plágio
- Mecanismos de detecção de **similaridades** em textos (Turnitin, Grammarly)



Turnitin



Educação Superior

Educação Básica

Recursos

Agende uma consulta

Educação com Integridade



Turnitin



TUTORIAL PARA USO DO SISTEMA “*ORIGINALITY CHECK*” (TURNITIN)

http://www.prpg.usp.br/attachments/article/3565/turnitin2017_tutorial_final20170214.pdf



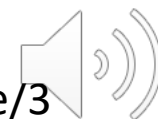

Turnitin

Semiologia e exame físico oftalmológico

Introdução

A oftalmologia é a ciência que se dedica ao estudo da visão. Trata-se de uma área da medicina bastante ampla. O oftalmologista deverá, como qualquer ramo da medicina, estabelecer relação médico-paciente adequada, visando colaboração mútua, o que será de grande valia para a obtenção de uma boa história clínica pelo profissional, quanto na adesão do paciente ao tratamento. Um bom relacionamento entre ambos inicia-se com médico chamando o paciente pelo nome e cumprimentando-o com um aperto de mãos. O contato físico é de extrema importância, pois muitas vezes, o profissional da saúde estará lidando com pessoas que possuem baixa acuidade visual.

Anamnese

A anamnese é uma importante parte da consulta oftalmológica para a investigação sobre a queixa e duração dos sintomas que fizeram com que o paciente procurasse o médico, da história pregressa desse problema, antecedentes pessoais, oculares e sistêmicos e os antecedentes familiares.

É importante caracterizar com clareza os sintomas, no sentido de investigar a forma de aparecimento do problema, se foi insidioso ou agudo, se houve perdas visuais, escurecimento, embaçamento e alteração de campo visual. Outros fatores relevantes que se fazem necessários em uma boa anamnese é questionar o paciente acerca de surgimento de dor e hiperemia oculares, associação da dor ao piscar, entre outras.

De forma mais detalhada em relação aos antecedentes pessoais e familiares, é de extrema importância investigar antecedentes com possível repercussão direta com o quadro clínico atual do paciente, uso de óculos ou lentes de contato, cirurgias prévias, traumas e doenças oculares, diagnóstico de Diabetes Mellitus, hipertensão arterial, doenças essas que podem cursar com repercussões oftalmológicas que se não tratadas, podem levar à

Anatomia do olho humano

Para a realização de um exame físico adequado, é necessário que o examinador domine o conhecimento anatômico funcional das estruturas normais da visão, para não diagnosticar como alterado o que está dentro dos padrões da normalidade e vice-versa.

O olho é o órgão sensorial da visão, por meio dele o ser humano recebe cerca de 80 % de seu aporte sensorial, suas partes principais são: Cristalino - é a lente dos olhos, se localiza entre a íris e o vítreo; Pupila - localiza-se no centro da íris, é a porta de entrada; é ela quem regula o fluxo de luz para a retina;

Íris - é a parte mais visível (e colorida) do olho;

Córnea - camada externa do olho é a parte anterior transparente e protetora do olho;

Retina - é a parte do olho responsável pela formação de imagens, ou seja, pelo sentido da visão;

Mácula - é uma região da retina onde se encontra a maior densidade de células fotorreceptoras do tipo Cones do olho, responsáveis pela visão de cores.

A musculatura ocular extrínseca é composta por quatro músculos retos (superior, inferior, lateral e medial) e dois oblíquos (superior e inferior). O nervo abducente é responsável pela inervação do músculo reto lateral, o nervo troclear inerva o oblíquo superior e os demais são inervados pelo oculomotor.



Turnitin

Neste item, o examinador avaliará a movimentação ocular através do funcionamento dos seis músculos extra-oculares, já citados no subitem de anatomia do olho humano, de cada olho (duções) e dos dois olhos funcionando em conjunto (versões). Pede-se para o paciente fixar um ponto luminoso, assim, é testada a função de cada músculo extrínseco. A fusão binocular, pela qual os eixos são automática e simultaneamente ajustados ao ponto de fixação nas diversas distâncias, é um dos principais mecanismos de controle motor do sistema visual do sistema nervoso central. O teste da cobertura ("cover test") é utilizado para a verificação de estrabismos ou de heteroforias, através desvio do eixo visual pela oclusão de um dos olhos, que deve, também, ser feita de maneira alternada. Por exemplo, se uma pessoa for ortofórica e tiver um de seus olhos cobertos, o outro olho continua fixando a mira (localizada a aproximadamente 30 centímetros, se o teste for para perto, ou 5m se for para longe) e não aparecerão movimentos oculares, mesmo no teste alternante. Se o paciente tiver uma heteroforia (endoforia ou exoforia), quando os olhos forem ocluídos alternadamente, o olho que está descoberto vai realizar um pequeno movimento para fixar a mira, fato que pode ocorrer, também, quando o olho dominante for ocluído. Já nos estrabismos, a oclusão de um dos olhos será seguida de um movimento do outro, para fora ou para dentro, a menos que haja supressão ou que o olho não tenha visão. O teste de Hirschberg é útil para a medida dos desvios oculares, durante a fixação para

RELATÓRIO DE ORIGINALIDADE

14%

ÍNDICE DE SEMELHANÇA

14%

FONTES DA INTERNET

8%

PUBLICAÇÕES

0%

DOCUMENTOS DOS ALUNOS

FONTES PRIMÁRIAS

1

docplayer.com.br

Fonte da Internet

8%

2

www.centrodeoftalmologia.com.br

Fonte da Internet

5%

3

ranieralph.weebly.com

Fonte da Internet

<1%

4

Pinheiro Júnior, Manuel Neuzimar(Santos, Regina Cândido do Carmo). "Uso oral do óleo de linhaça (linum usitatissimum) no tratamento do olho seco de pacientes portadores da Síndrome de Sjögren", RIUnB, 2007.

Publicação

<1%



No exemplo acima:

- É plágio? Por que?
- No caso de plágio, o que fazer para evita-lo?



Referências bibliográficas



Referências

- Antes de iniciar a escrita, checar quais são as normas de referencias requisitadas pela revista científica, comissão de graduação ou pós graduação
- Exemplo: estilo Vancouver
- Exemplo: Medrano MJ, Cerrato E, Boix R, Delgado-Rodríguez M. Factores de risco cardiovascular na população espanhola: metaanálises de estudos transversais. Med Clin (Barc). 2005; 124(16): 606-12.
- Exemplo: Sosa Henríquez M, Filgueira Loiro J, López-Harce Cid JA, Díaz Curiel M, Lozano Tonkin C, do Castillo Roda A et al. Que opinam os internistas espanhóis da osteoporosis?. Rev Clin Esp. 2005; 205(8): 379-82.



Referências

- Na maioria dos estilos, são citadas em ordem crescente numérica conforme aparecem no texto
- Programas que auxiliam na organização de referências



Programas de organização de referências

- Programas de organização de referências



A importância do título adequado



O que chama a atenção em um artigo?

• Título

-
-
- Resumo
-
-
- ...
- ..
- ..
- .
- .
- Artigo em si



Título

- Tentar captar a atenção do leitor
- Escrito de maneira sucinta, que resuma a ideia do estudo
- Se o leitor se interessar, ele vai abrir e ler o resumo



Exemplo

Humans
Other Animals

[Clear all](#)
[Show additional filters](#)

Search results

Items: 1 to 20 of 461

<< First < Prev Page 1 of 24 Next > Last >>

☐ 1. [Mismatch Negativity Occurrence with Verbal and Nonverbal Stimuli in Normal-Hearing Adults.](#)
Brückmann M, Garcia MV.
Int Arch Otorhinolaryngol. 2020 Apr;24(2):e182-e190. doi: 10.1055/s-0039-1697990. Epub 2020 Jan 28.
PMID: 32256839 **Free PMC Article**
[Similar articles](#)

☐ 2. [Mismatch Negativity Elicited by Verbal and Nonverbal Stimuli: Comparison with Potential N1.](#)
Brückmann M, Garcia MV.
Int Arch Otorhinolaryngol. 2020 Apr;24(2):e154-e159. doi: 10.1055/s-0039-1696701. Epub 2019 Nov 4.
PMID: 32256835 **Free PMC Article**
[Similar articles](#)

☐ 3. [Validity of hearing screening using hearTest smartphone-based audiometry: performance evaluation of different response modes.](#)
Corona AP, Ferrite S, Bright T, Polack S.
Int J Audiol. 2020 Mar 5;1-8. doi: 10.1080/14992027.2020.1731767. [Epub ahead of print]
PMID: 32134341
[Similar articles](#)

☐ 4. [Brainstem auditory pathway of children with acute lymphoid leukemia on chemotherapy with methotrexate.](#)
Leite RA, Vosgrau JS, Cortez Neto L, Santos NP, Matas SLA, Odone Filho V, Matas CG.
Arq Neuropsiquiatr. 2020 Feb;78(2):63-69. doi: 10.1590/0004-282X20190139.
PMID: 32022120 **Free Article**
[Similar articles](#)

☐ 5. [Pure-Tone Hearing Thresholds and Brainstem Auditory Evoked Potentials in Sporadic Ataxia.](#)
Zeigelboim BS, Scheidt AWV, Kronbauer KF, Liberalesso PBN, José MR, Fonseca VR, Teive HAG.
Int Arch Otorhinolaryngol. 2020 Jan;24(1):e86-e92. doi: 10.1055/s-0039-1693676. Epub 2019 Nov 4.
PMID: 31892963 **Free PMC Article**
[Similar articles](#)

☐ 6. [Diagnostic assessment of patients with Meniere's disease through caloric testing and the video-head-impulse test.](#)
Oliveira LNR, Oliveira CLA, Lopes KC, Ganança FF.
Braz J Otorhinolaryngol. 2019 Nov 22. pii: S1808-8694(19)30141-7. doi: 10.1016/j.bjorl.2019.10.008. [Epub ahead of print]
PMID: 31870737 **Free Article**
[Similar articles](#)

Titles with your search terms

[Phonetic analysis of the Portuguese language as spoken in **Brazil** and its [Rev Bras Med. 1952]

[See more...](#)

Find related data

Database:

[Find items](#)

Search details

("audiometry"[MeSH Terms] OR "audiometry"[All Fields]) AND ("brazil"[MeSH Terms] OR "brazil"[All Fields])

[Search](#) [See more...](#)

Recent Activity

[Turn Off](#) [Clear](#)

- [audiometry and brazil \(461\)](#) PubMed
- [Global eye health and the sustainable development goals: protocol for a scot](#) PubMed
- [furtado j \(211\)](#) PubMed
- [furtado jm \(68\)](#) PubMed
- [Bacillus Calmette-Guérin Infection and Cytotoxicity in the Retinal Pigment Epi](#) PubMed

[See more...](#)

Como montar o resumo do artigo científico



Resumo

- Checar normas da revista em questão
 - Número de palavras, estruturação, etc
- Deve contar somente dados descritos no texto principal
- Somente o que é mais importante deve constar no resumo
- Idealmente escrevê-lo após a finalização do texto principal, pois mudanças no texto podem impactar também no resumo



Exemplo

Format: Abstract ▾

Send to ▾



Int Arch Otorhinolaryngol. 2020 Apr;24(2):e182-e190. doi: 10.1055/s-0039-1697990. Epub 2020 Jan 28.

Mismatch Negativity Occurrence with Verbal and Nonverbal Stimuli in Normal-Hearing Adults.

Brückmann M¹, Garcia MV².

Author information

Abstract

Introduction The mismatch negativity (MMN) is a long-latency auditory evoked potential related to a passive elicited auditory event. **Objective** To verify the occurrence of MMN with different stimuli, to describe reference values in normal-hearing adults with verbal and nonverbal stimuli and to compare them with each other, besides analyzing the latency, area, and amplitude regarding gender and between the ears. **Method** Normal-hearing individuals, aged between 18 and 59 years old, participated in the study. As inclusion criterion in the study, all of them underwent tone threshold **audiometry**, logaudiometry, tympanometry, and the Dichotic Sentence Identification (DSI) test, and later the MMN with 4 different stimuli, being 2 verbal (da/ta and ba/di) and 2 nonverbal stimuli (750/1,000Hz and 750/4,000Hz), which are considered stimuli with low and high contrast. **Results** A total of 90 individuals composed the sample, being 39 males and 51 females, with an average age of 26.9 years old. In the analysis of the latency, amplitude, and area of the four stimuli between the ears, they were not considered statistically different. There was a significant difference between all of the stimuli in terms of latency, amplitude and area, with the highest latency found in da/ta, and the greatest amplitude and area in ba/di. Regarding gender, there was only difference in the latency of the da/ta stimulus. **Conclusion** The da/ta and 750/1,000Hz stimuli elicited the most MMN in the population of normal-hearing adults. Among the genders, there was difference only regarding the latency of the verbal stimulus da/ta, and there was no difference between the ears.

KEYWORDS: adult; auditory cortex; auditory evoked potentials; electrophysiology; hearing

PMID: 32256839 PMCID: [PMC6986952](#) DOI: [10.1055/s-0039-1697990](#)

[Free PMC Article](#)

Full text links



Diferenças entre artigos, TCC, dissertação de
mestrado e tese de doutorado



Diferenças

- TCC, teses e dissertações: mais espaço para escrita, lista de abreviaturas, escrita em português, dedicatória, capa
- Artigos: maior limitação em relação ao limite de palavras, normalmente em um idioma só



Dicas de como escrever (e publicar) bem

OPEN ACCESS Freely available online

PLOS COMPUTATIONAL BIOLOGY

Editorial

Ten Simple Rules for Getting Published

Philip E. Bourne

The student council (<http://www.iscbsc.org/>) of the International Society for Computational Biology asked me to present my thoughts on getting published in the field of computational biology at the Intelligent Systems in Molecular Biology conference held in Detroit in late June of 2005. Close to 200 bright young souls (and a few not so young) crammed into a small room for what proved to be a wonderful interchange among a group of whom approximately one-half had yet to publish their first paper. The advice I gave that day I have modified and present as ten rules for getting published.

Rule 1: Read many papers, and learn from both the good and the bad

journal in which you plan to publish. Outstanding editors demand and get outstanding reviews. Put your energy into improving the quality of the manuscript *before submission*. Ideally, the reviews will improve your paper. But they will not get to imparting that advice if there are fundamental flaws.

Rule 4: If you do not write well in the English language, take lessons early; it will be invaluable later.

This is not just about grammar, but more importantly comprehension. The best papers are those in which complex ideas are expressed in a way that those who are less than immersed in the field can understand. Have you noticed that the most renowned scientists often give the most logical and simply stated yet stimulating lectures? This extends to

Rule 6: The ingredients of good science are obvious—novelty of research topic, comprehensive coverage of the relevant literature, good data, good analysis including strong statistical support, and a thought-provoking discussion. The ingredients of good science reporting are obvious—good organization, the appropriate use of tables and figures, the right length, writing to the intended audience—do not ignore the obvious.

Be objective about these ingredients when you review the first draft, and do not rely on your mentor. Get a candid opinion by having the paper read by colleagues without a vested interest in the work, including those not directly involved in the topic area.



Dicas

- 1) Leia constantemente
 - Aprenda com os exemplos bons e ruins
- 2) Seja objetivo
- 3) Bons revisores serão objetivos em relação ao seu trabalho
- 4) Faça aulas de inglês



Dicas

- 5) Acostume-se a ter artigos recusados por revistas científicas
- 6) Faça o óbvio: boa organização do artigo, uso apropriado de figuras e tabelas, tamanho adequado, escrever para a audiência adequada
- 7) Escreva constantemente
- 8) Qualidade é tudo



Passos (sugestão)



Ordem da escrita

- *Outline*
- Métodos
- Resultados (e tabelas, figuras)
- Discussão/Introdução
- Título
- Abstract



Quando e quanto escrever?

- Sempre
- Um pouco por dia se possível
- Tempo “protegido” para escrita
- Pensar em horário de maior rendimento

DON'T BREAK THE CHAIN											The Writers Store		
4	5	6	7	8	9	10	11	12	13	14	15	16	17
18	19	20	21	22	23	24	25	26	27	28	29	30	31
32	33	34	35	36	37	38	39	40	41	42	43	44	45
46	47	48	49	50	51	52	53	54	55	56	57	58	59
60	61	62	63	64	65	66	67	68	69	70	71	72	73



1) Definir revista-alvo e seguir seu formato

- Número de palavras, referências, tabelas, figuras, autores
- Revista paga ou não
- Idioma → Inglês sempre
- Fator de impacto
- Público-alvo



Descrevendo inflamação intraocular: revista de saúde geral

Eight days after the onset of systemic symptoms, ophthalmic evaluation showed a visual acuity of 20/20 in the patient's right eye and 20/40 in his left eye (the latter acuity was attributed to amblyopia that had been detected in the patient at a young age). The examination also showed conjunctival hyperemia bilaterally (Fig. 1A and 1B), bilateral nongranulomatous keratic precipitates, and grade 0.5+ leukocytes (on a scale of 0 to 4+, with higher grades indicating more cells per field)⁵ in the anterior chamber of the right eye and grade 2+ flare (on a scale of 0 to 4+, with higher grades indicating more intense flare)⁵ in the left eye.



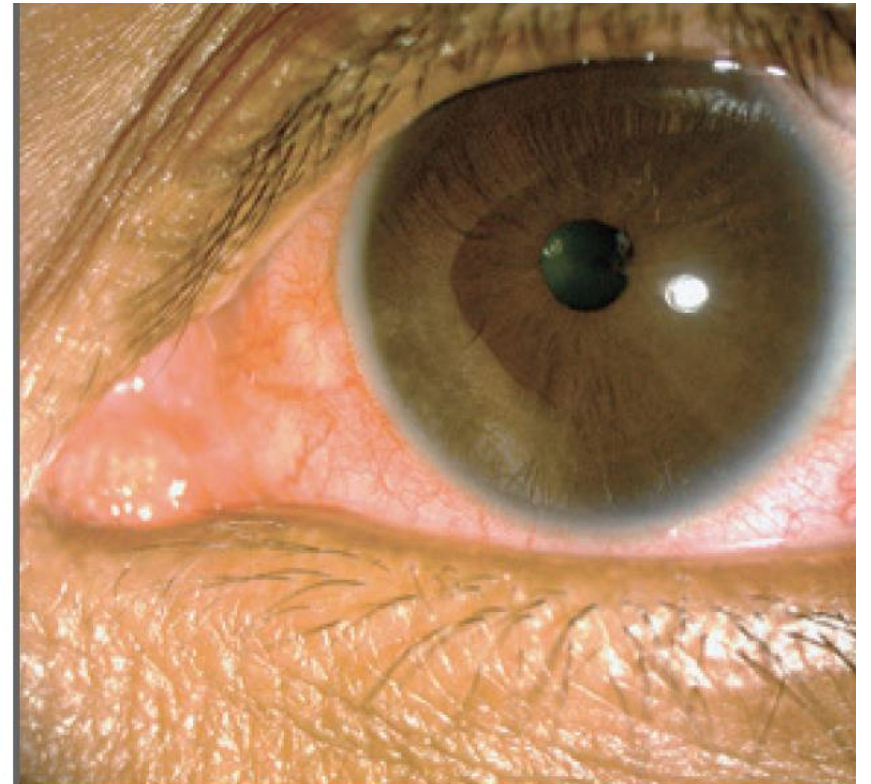

C



Descrivendo inflamação intraocular: Revista de inflamação ocular

INTRODUCTION

Roth spots, white-centered retinal hemorrhages, were first described in patients presenting with bacterial endocarditis, and over the years were also associated with other medical conditions such as diabetic retinopathy,¹ multiple myeloma,² anemia,³ and others. We report an unusual case of ocular toxoplasmosis (OT) associated with Roth spots and describe optical coherence tomography (OCT) findings.

CASE REPORT

A 20-year-old Caucasian man presented to the local eye clinic with a sudden decrease of visual acuity (VA) in his right eye, associated with conjunctival

hyperemia, pain and floaters. He denied local trauma, and besides a presumed OT retinochoroidal scar in his left eye diagnosed by an ophthalmologist in his hometown during a check-up, his ocular and general medical history was unremarkable, and so was his family history of ocular diseases. His best corrected VA was 20/32 OD and 20/20 OS. On slit-lamp examination, his right eye (OD) presented a mild diffuse conjunctival hyperemia, 2+ cells in the anterior chamber with fine keratic precipitates; his intraocular (IOP) pressure was 37 mmHg OD and 10 mmHg OS. In his OD, indirect ophthalmoscopy revealed an active retinochoroidal lesion on the upper nasal border of the optic disc associated with local hemorrhage and vitreous haze. The posterior pole presented flame-shaped retinal hemorrhages, and some of them were white-centered (Figure 1). In his left eye, only a



Outras sugestões

- Salvando rascunhos

	Nome	Data de modificaç...	Tipo	Tamanho
★ Favoritos				
Área de Trabalho				
Downloads				
Dropbox				
Locais				
OneDrive				
Bibliotecas				
Documentos				
Imagens				
Músicas				
Vídeos				
Computador				
Disco Local (C:)				
Rede				
	Hypertensive uveitis ZIKV 11102016	11/10/2016 11:37	Documento do Mi...	22 KB
	Cover letter hypertension uveitis JAMA 07102016	07/10/2016 16:42	Documento do Mi...	90 KB
	Hypertensive uveitis ZIKV 07102016	07/10/2016 16:38	Documento do Mi...	22 KB
	Hypertensive uveitis ZIKV 16092016	16/09/2016 17:03	Documento do Mi...	1.391 KB
	Hypertensive uveitis ZIKV 09092016	09/09/2016 15:40	Documento do Mi...	1.393 KB
	Cover letter hypertension uveitis JAMA 09092016	09/09/2016 11:01	Documento do Mi...	92 KB
	Cover letter hypertension uveitis JAMA 30-08-16 MS	30/08/2016 20:39	Documento do Mi...	93 KB
	Hypertensive uveitis ZIKV 30-08-16 MS	30/08/2016 20:38	Documento do Mi...	1.408 KB
	Hypertensive uveitis ZIKV 29082016 JF	29/08/2016 10:03	Documento do Mi...	22 KB
	Hypertensive uveitis ZIKV 23082016 JF	23/08/2016 16:53	Documento do Mi...	21 KB
	Hypertensive uveitis ZIKV 22082016 JF	22/08/2016 16:55	Documento do Mi...	17 KB
	Hypertensive iridocyclitis associated with Zika Virus infection 2208...	22/08/2016 16:40	Documento do Mi...	19 KB
	Submitted 11102016	11/10/2016 12:21	Pasta de arquivos	
	Arquivos Danillo	07/10/2016 16:43	Pasta de arquivos	
	Images	07/10/2016 16:17	Pasta de arquivos	



Outras sugestões

- Pesquisa Pubmed
- <https://pt.slideshare.net/bibliotecaee/tutorial-pubmed-mdulo-bsico>



Outras sugestões

- Pesquisa Pubmed



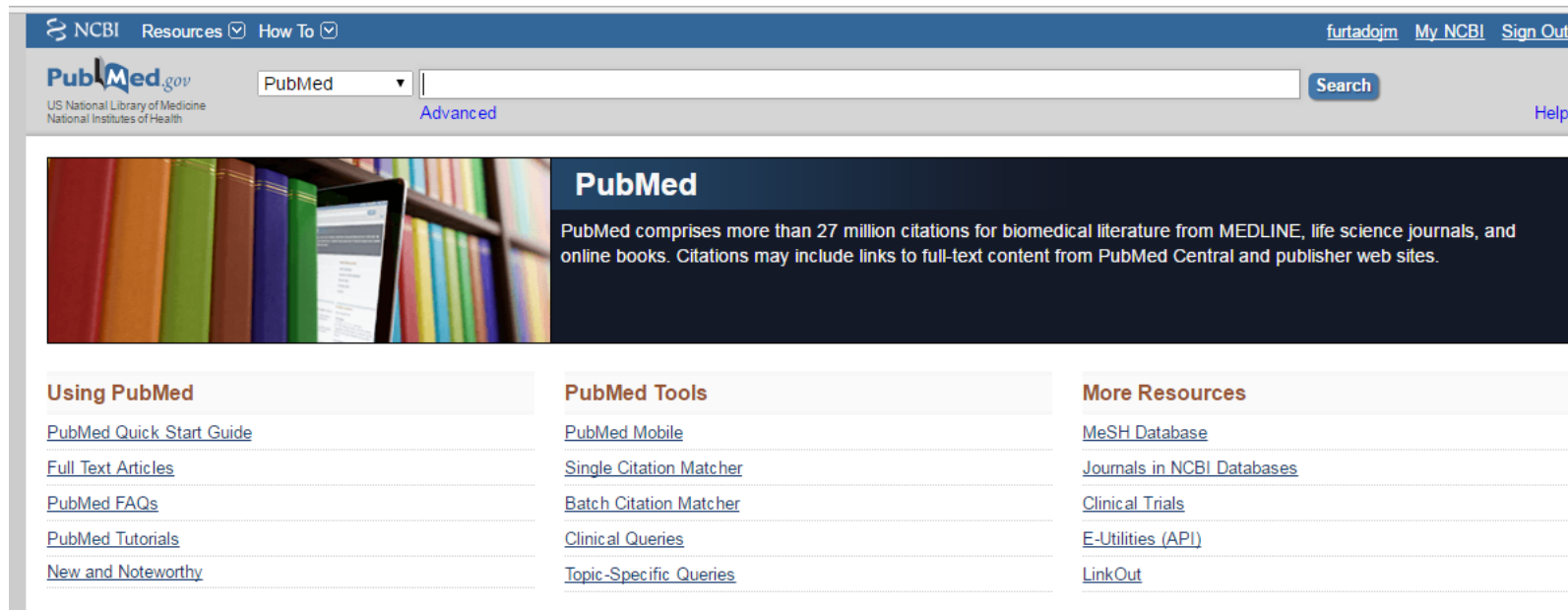

The screenshot displays the PubMed website. At the top, there is a navigation bar with links for 'NCBI', 'Resources', and 'How To'. On the right side of this bar are links for 'furladojm', 'My NCBI', and 'Sign Out'. Below the navigation bar is the PubMed logo, which includes the text 'PubMed.gov', 'US National Library of Medicine', and 'National Institutes of Health'. To the right of the logo is a search bar with a dropdown menu set to 'PubMed' and a 'Search' button. Below the search bar is a link to 'Advanced' search. The main content area features a large banner with a background image of a bookshelf and a tablet. The banner text reads: 'PubMed comprises more than 27 million citations for biomedical literature from MEDLINE, life science journals, and online books. Citations may include links to full-text content from PubMed Central and publisher web sites.' Below the banner, there are three columns of links. The first column, titled 'Using PubMed', includes links for 'PubMed Quick Start Guide', 'Full Text Articles', 'PubMed FAQs', 'PubMed Tutorials', and 'New and Noteworthy'. The second column, titled 'PubMed Tools', includes links for 'PubMed Mobile', 'Single Citation Matcher', 'Batch Citation Matcher', 'Clinical Queries', and 'Topic-Specific Queries'. The third column, titled 'More Resources', includes links for 'MeSH Database', 'Journals in NCBI Databases', 'Clinical Trials', 'E-Utilities (API)', and 'LinkOut'.

NCBI Resources How To furladojm My NCBI Sign Out

PubMed.gov
US National Library of Medicine
National Institutes of Health

PubMed

Advanced

Search

Help

PubMed

PubMed comprises more than 27 million citations for biomedical literature from MEDLINE, life science journals, and online books. Citations may include links to full-text content from PubMed Central and publisher web sites.

Using PubMed

- [PubMed Quick Start Guide](#)
- [Full Text Articles](#)
- [PubMed FAQs](#)
- [PubMed Tutorials](#)
- [New and Noteworthy](#)

PubMed Tools

- [PubMed Mobile](#)
- [Single Citation Matcher](#)
- [Batch Citation Matcher](#)
- [Clinical Queries](#)
- [Topic-Specific Queries](#)

More Resources

- [MeSH Database](#)
- [Journals in NCBI Databases](#)
- [Clinical Trials](#)
- [E-Utilities \(API\)](#)
- [LinkOut](#)



Outras sugestões

- Pesquisa Pubmed

NCBI Resources How To furtadojm My NCBI Sign Out

My NCBI » Saved Searches [Saved Searches help](#)

✓ Successfully deleted.

Select: [All](#), [None](#) 0 items selected [Delete selected item\(s\)](#) [What's new](#)

☐	Name	Database	Last Searched	Schedule
☐	syphilitic uveitis	PubMed	today	daily
☐	zika virus	PubMed	today	daily
☐	ocular syphilis	PubMed	today	daily
☐	ocular toxoplasmosis	PubMed	today	weekly
☐	uveitis	PubMed	yesterday	weekly

Outras sugestões

- Maneira de organizar referências

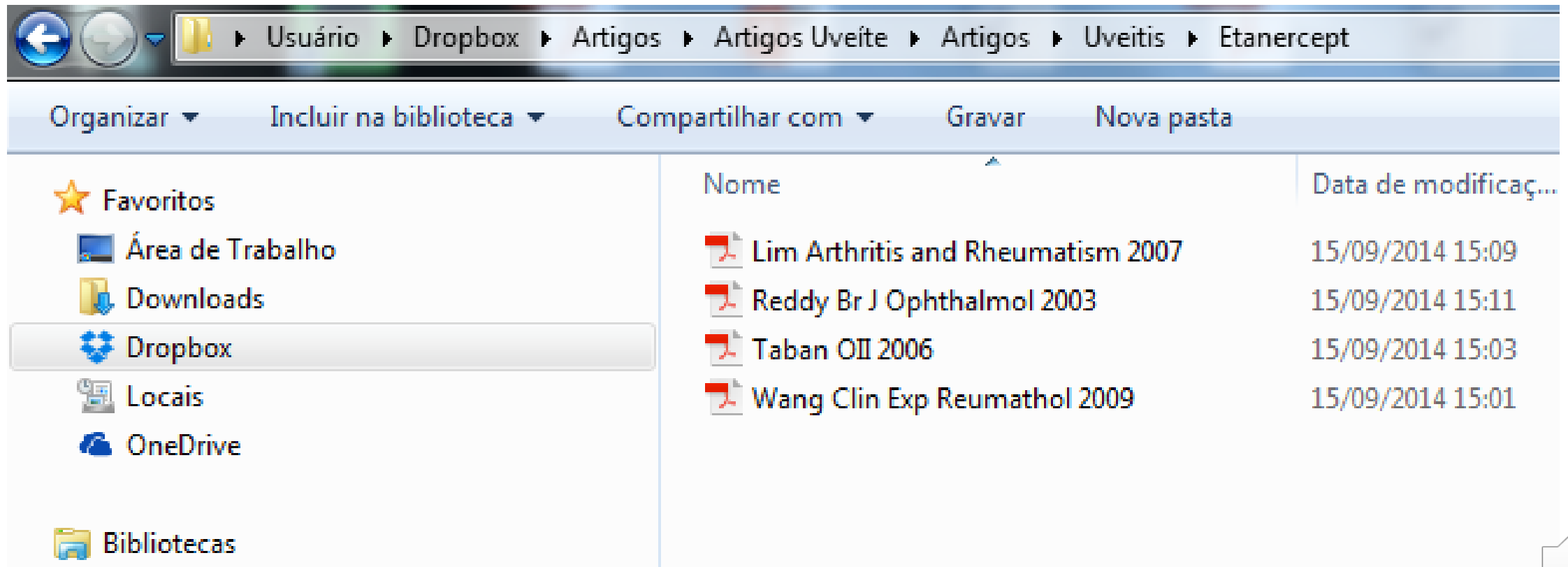

Organização de referências



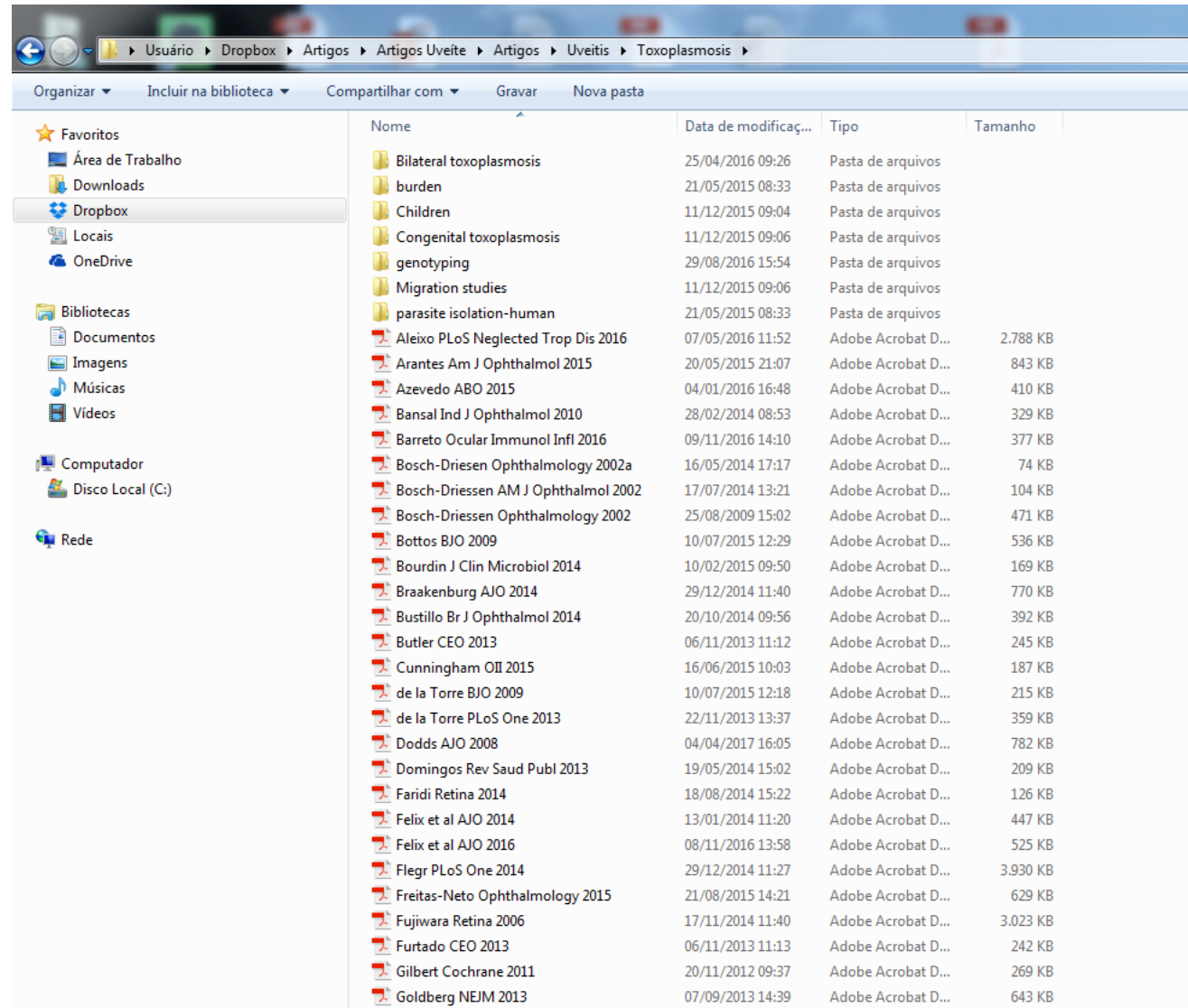

Nome	Data de modificaç...	Tipo	Tamanho
Bilateral toxoplasmosis	25/04/2016 09:26	Pasta de arquivos	
burden	21/05/2015 08:33	Pasta de arquivos	
Children	11/12/2015 09:04	Pasta de arquivos	
Congenital toxoplasmosis	11/12/2015 09:06	Pasta de arquivos	
genotyping	29/08/2016 15:54	Pasta de arquivos	
Migration studies	11/12/2015 09:06	Pasta de arquivos	
parasite isolation-human	21/05/2015 08:33	Pasta de arquivos	
Aleixo PLoS Neglected Trop Dis 2016	07/05/2016 11:52	Adobe Acrobat D...	2.788 KB
Arantes Am J Ophthalmol 2015	20/05/2015 21:07	Adobe Acrobat D...	843 KB
Azevedo ABO 2015	04/01/2016 16:48	Adobe Acrobat D...	410 KB
Bansal Ind J Ophthalmol 2010	28/02/2014 08:53	Adobe Acrobat D...	329 KB
Barreto Ocular Immunol Infl 2016	09/11/2016 14:10	Adobe Acrobat D...	377 KB
Bosch-Driessen Ophthalmology 2002a	16/05/2014 17:17	Adobe Acrobat D...	74 KB
Bosch-Driessen AM J Ophthalmol 2002	17/07/2014 13:21	Adobe Acrobat D...	104 KB
Bosch-Driessen Ophthalmology 2002	25/08/2009 15:02	Adobe Acrobat D...	471 KB
Bottos BJO 2009	10/07/2015 12:29	Adobe Acrobat D...	536 KB
Bourdin J Clin Microbiol 2014	10/02/2015 09:50	Adobe Acrobat D...	169 KB
Braakenburg AJO 2014	29/12/2014 11:40	Adobe Acrobat D...	770 KB
Bustillo Br J Ophthalmol 2014	20/10/2014 09:56	Adobe Acrobat D...	392 KB
Butler CEO 2013	06/11/2013 11:12	Adobe Acrobat D...	245 KB
Cunningham OII 2015	16/06/2015 10:03	Adobe Acrobat D...	187 KB
de la Torre BJO 2009	10/07/2015 12:18	Adobe Acrobat D...	215 KB
de la Torre PLoS One 2013	22/11/2013 13:37	Adobe Acrobat D...	359 KB
Dodds AJO 2008	04/04/2017 16:05	Adobe Acrobat D...	782 KB
Domingos Rev Saud Publ 2013	19/05/2014 15:02	Adobe Acrobat D...	209 KB
Faridi Retina 2014	18/08/2014 15:22	Adobe Acrobat D...	126 KB
Felix et al AJO 2014	13/01/2014 11:20	Adobe Acrobat D...	447 KB
Felix et al AJO 2016	08/11/2016 13:58	Adobe Acrobat D...	525 KB
Flegr PLoS One 2014	29/12/2014 11:27	Adobe Acrobat D...	3.930 KB
Freitas-Neto Ophthalmology 2015	21/08/2015 14:21	Adobe Acrobat D...	629 KB
Fujiwara Retina 2006	17/11/2014 11:40	Adobe Acrobat D...	3.023 KB
Furtado CEO 2013	06/11/2013 11:13	Adobe Acrobat D...	242 KB
Gilbert Cochrane 2011	20/11/2012 09:37	Adobe Acrobat D...	269 KB
Goldberg NEJM 2013	07/09/2013 14:39	Adobe Acrobat D...	643 KB





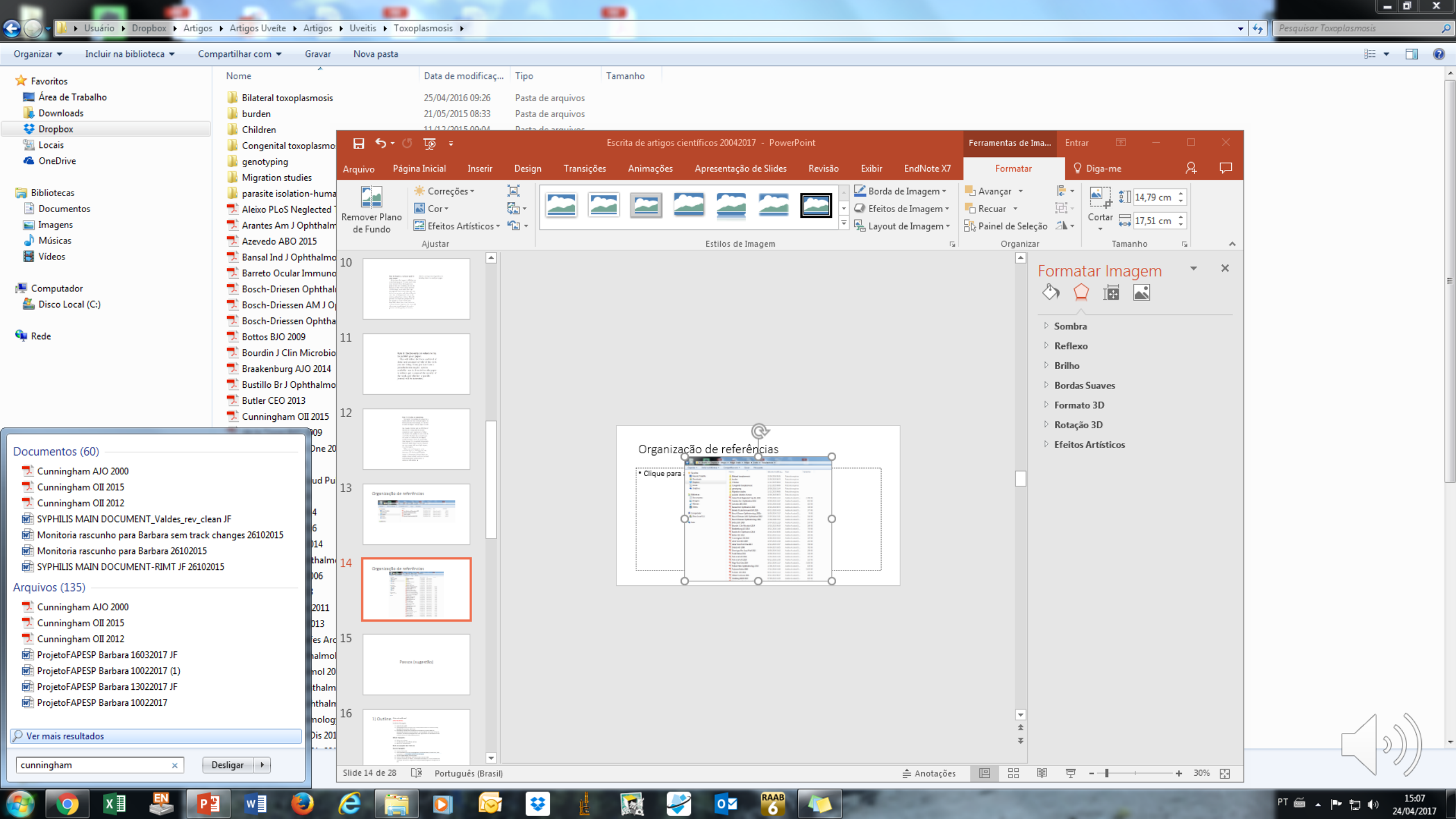

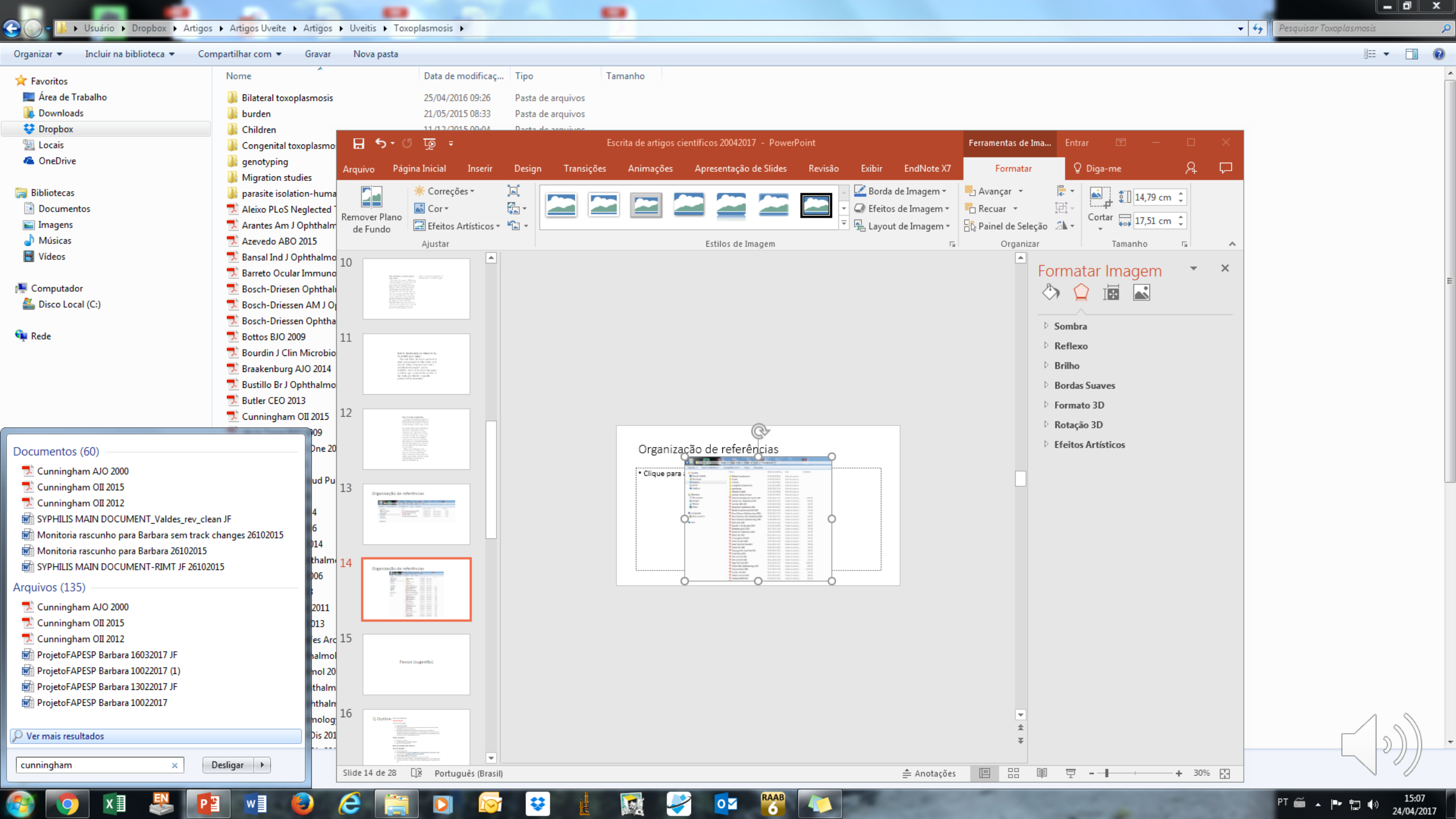

Conclusões

- Importância da escrita de artigos
- Dificuldades e dicas
- Estruturação



Sugestão de leitura

OPEN ACCESS Freely available online

PLOS COMPUTATIONAL BIOLOGY

Editorial

Ten Simple Rules for Getting Published

Philip E. Bourne

The student council (<http://www.iscbsc.org/>) of the International Society for Computational Biology asked me to present my thoughts on getting published in the field of computational biology at the Intelligent Systems in Molecular Biology conference held in Detroit in late June of 2005. Close to 200 bright young souls (and a few not so young) crammed into a small room for what proved to be a wonderful interchange among a group of whom approximately one-half had yet to publish their first paper. The advice I gave that day I have modified and present as ten rules for getting published.

Rule 1: Read many papers, and learn from both the good and the bad

journal in which you plan to publish. Outstanding editors demand and get outstanding reviews. Put your energy into improving the quality of the manuscript *before submission*. Ideally, the reviews will improve your paper. But they will not get to imparting that advice if there are fundamental flaws.

Rule 4: If you do not write well in the English language, take lessons early; it will be invaluable later.

This is not just about grammar, but more importantly comprehension. The best papers are those in which complex ideas are expressed in a way that those who are less than immersed in the field can understand. Have you noticed that the most renowned scientists often give the most logical and simply stated yet stimulating lectures? This extends to

Rule 6: The ingredients of good science are obvious—novelty of research topic, comprehensive coverage of the relevant literature, good data, good analysis including strong statistical support, and a thought-provoking discussion. The ingredients of good science reporting are obvious—good organization, the appropriate use of tables and figures, the right length, writing to the intended audience—do not ignore the obvious.

Be objective about these ingredients when you review the first draft, and do not rely on your mentor. Get a candid opinion by having the paper read by colleagues without a vested interest in the work, including those not directly involved in the topic area.



Muito obrigado!

- furtadojm@gmail.com

