Diagnóstico por Imagem em Otorrinolaringologia

Divisão anatômica do ouvido

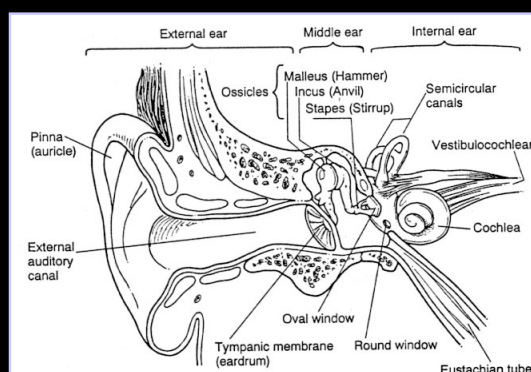

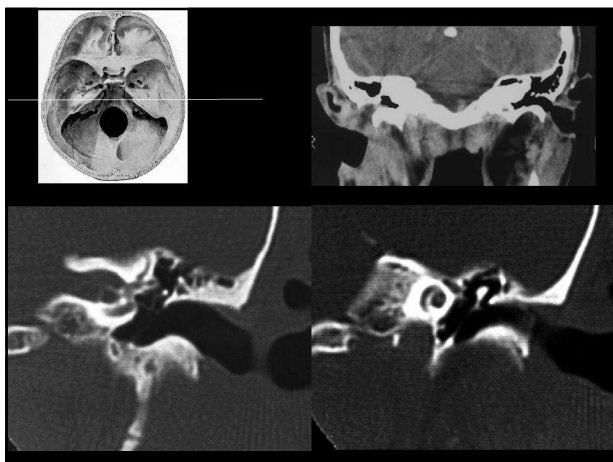

Posicionamento para cortes

axiais

coronais



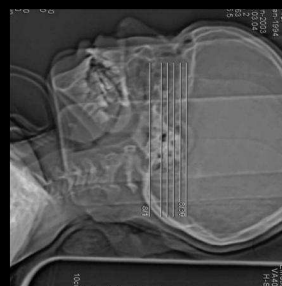

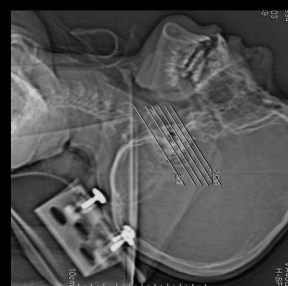

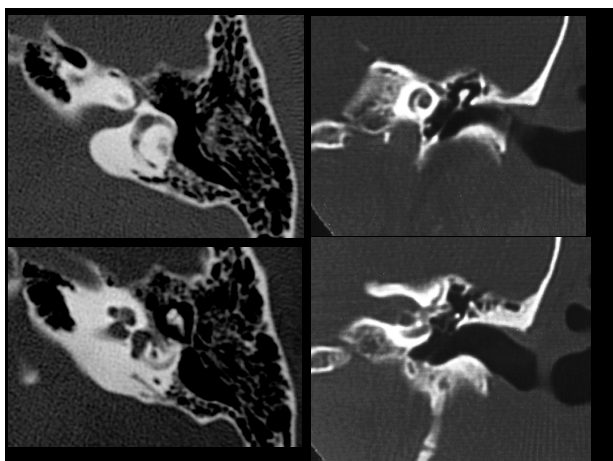

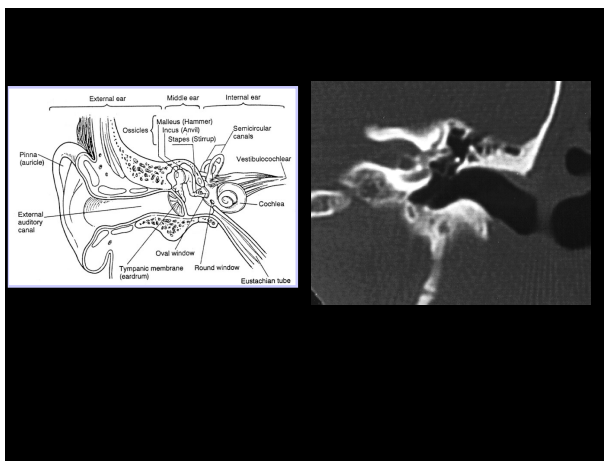

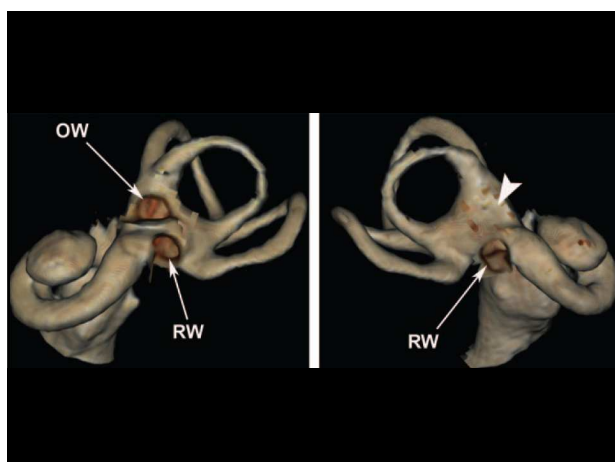

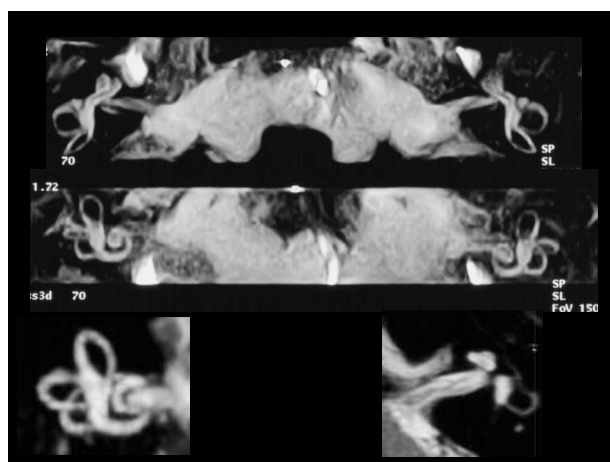

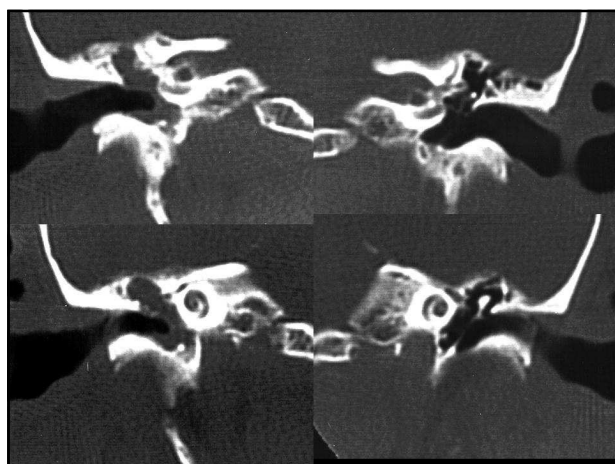

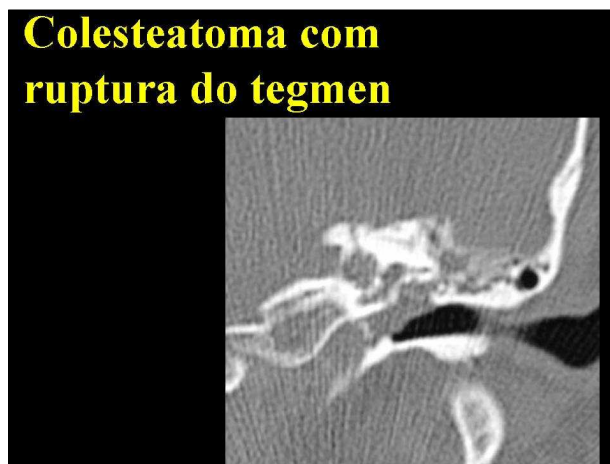

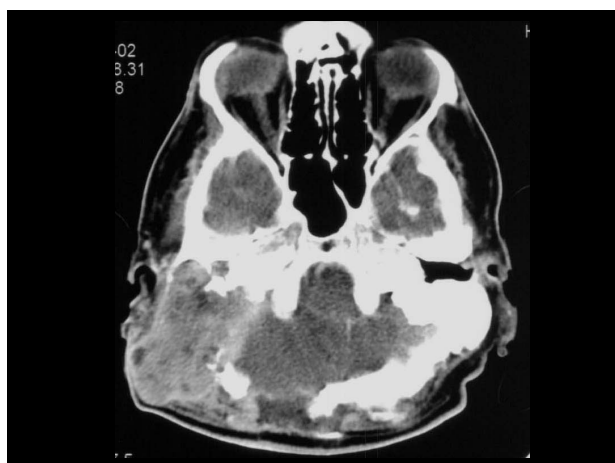

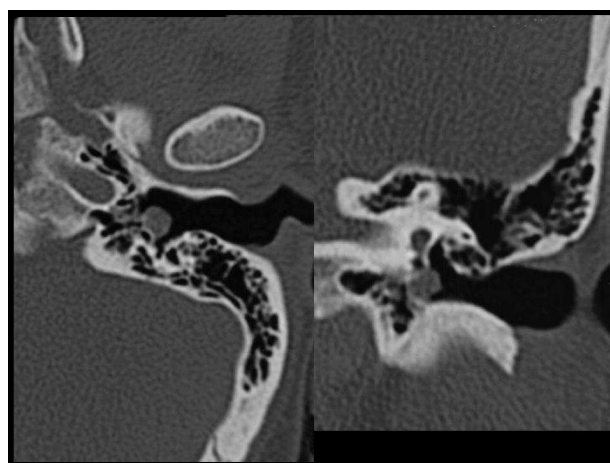

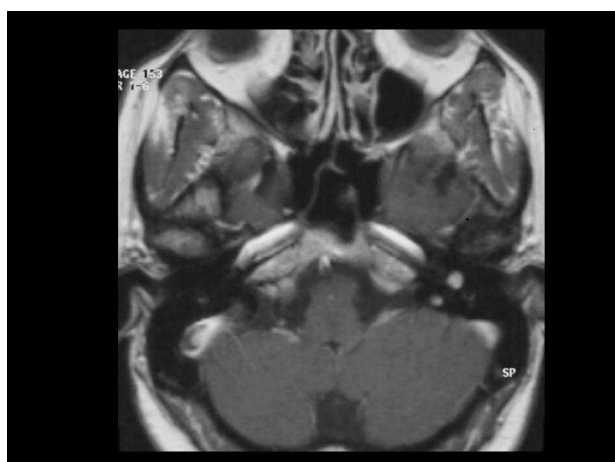

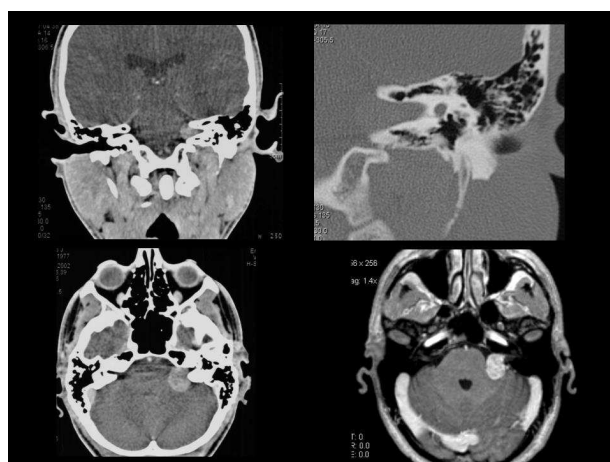

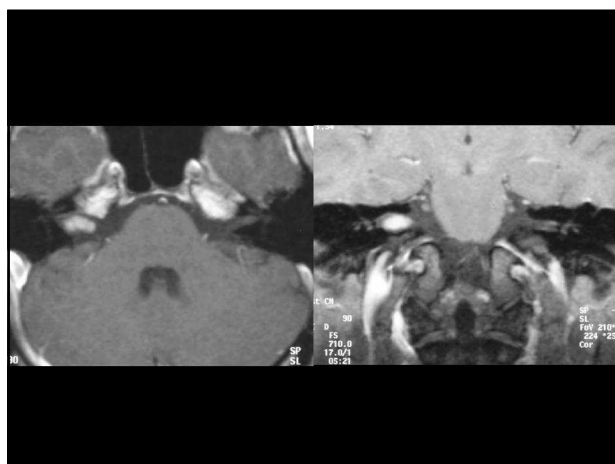

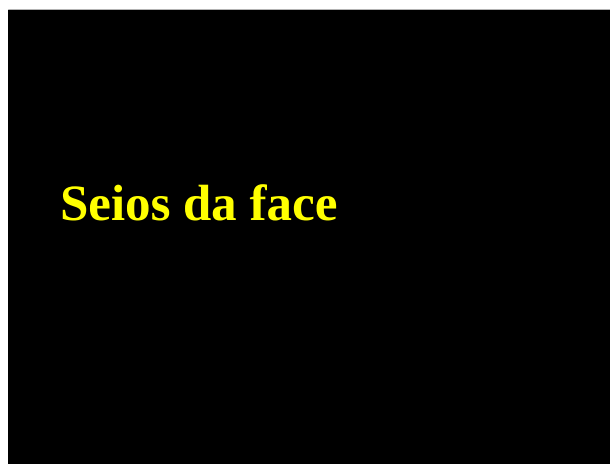

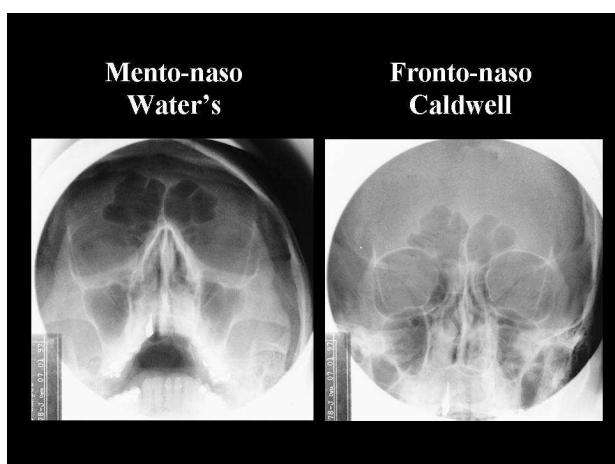

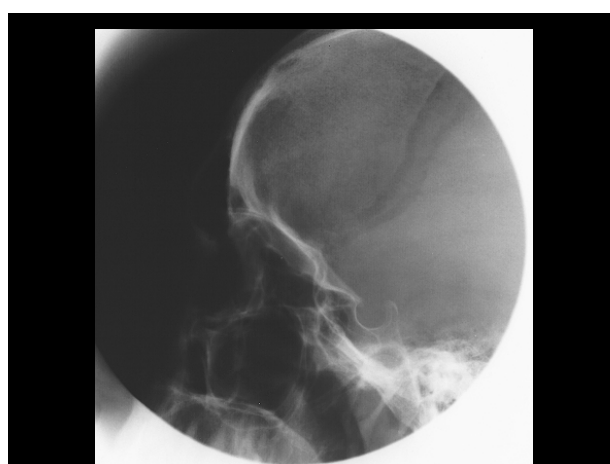

Sinusite aguda



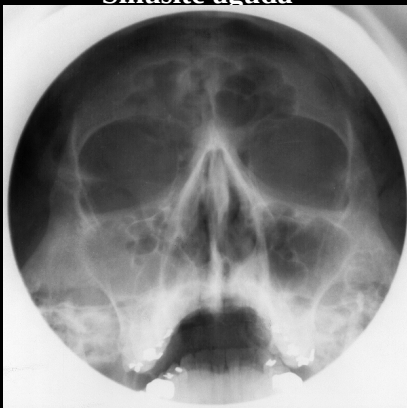

Sinusite esfenoidal



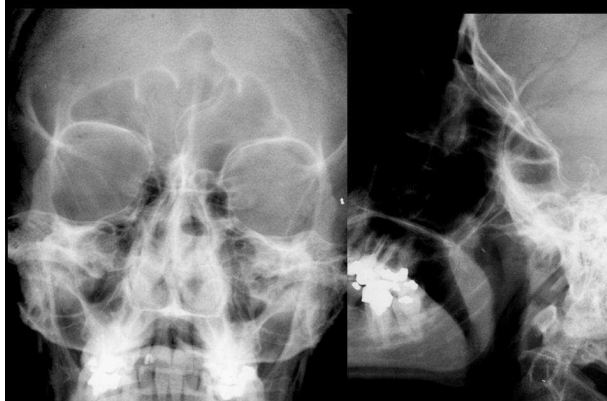

Sinusite crônica

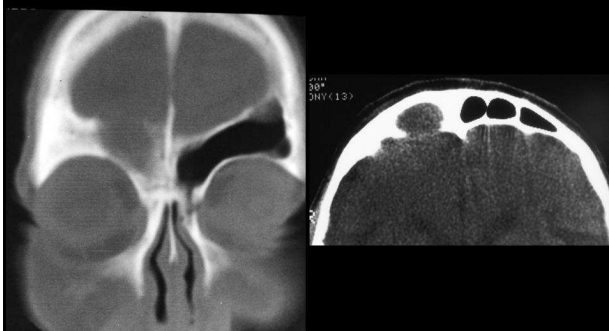

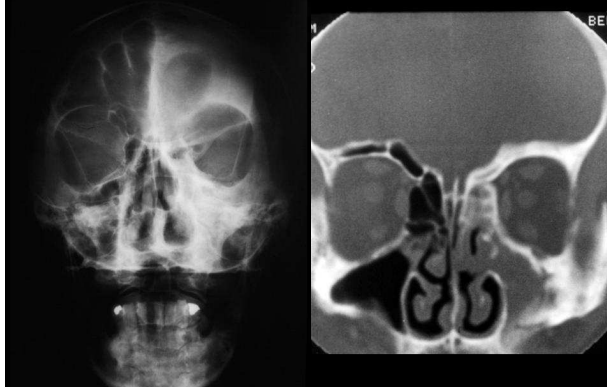

Posicionamento

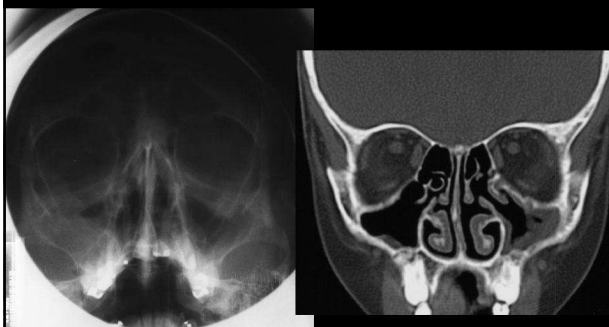

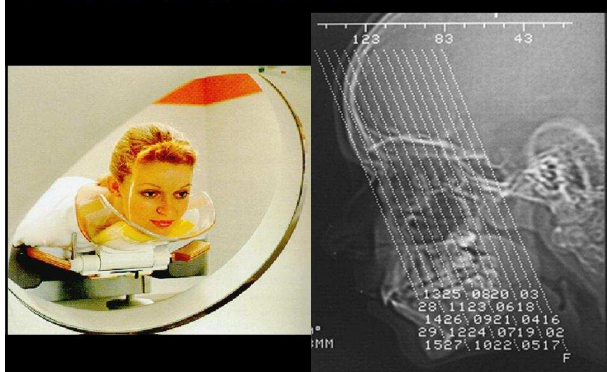

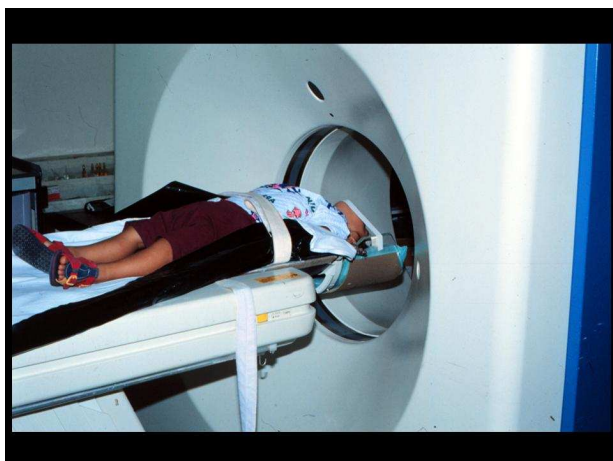

TC multislice



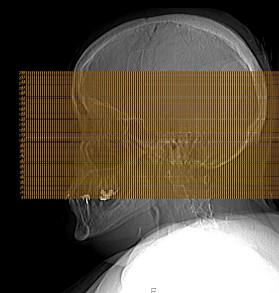

normal



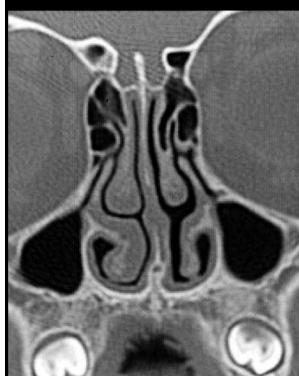

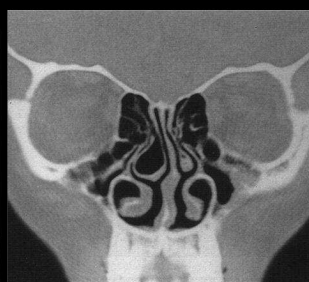

Variações anatômicas

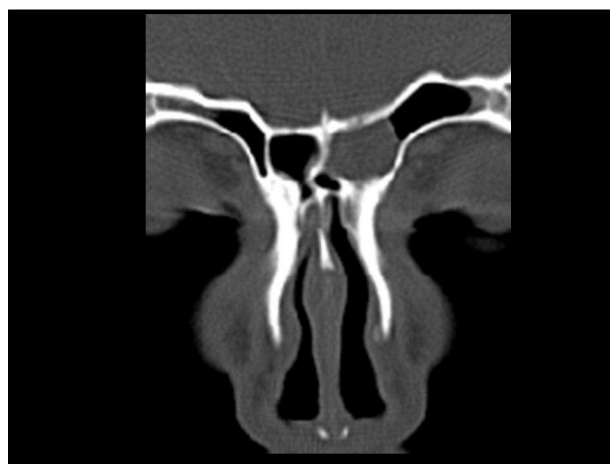

Polipo antrocoanal



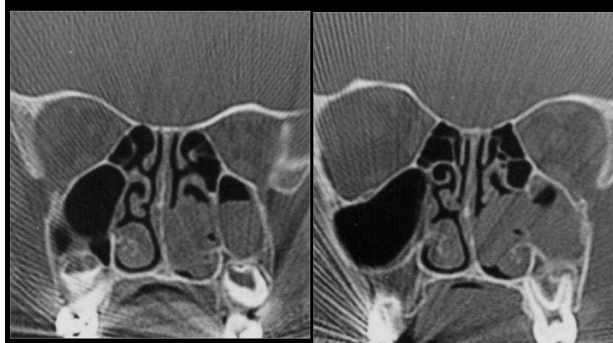

Polipose







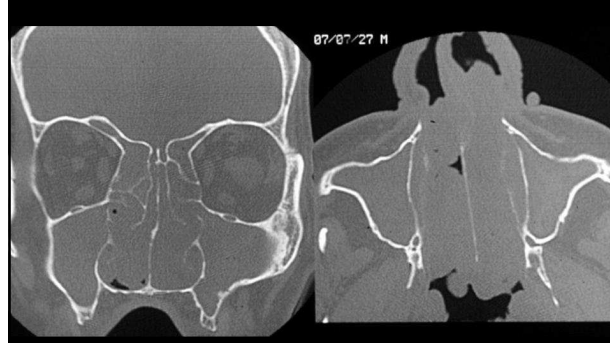

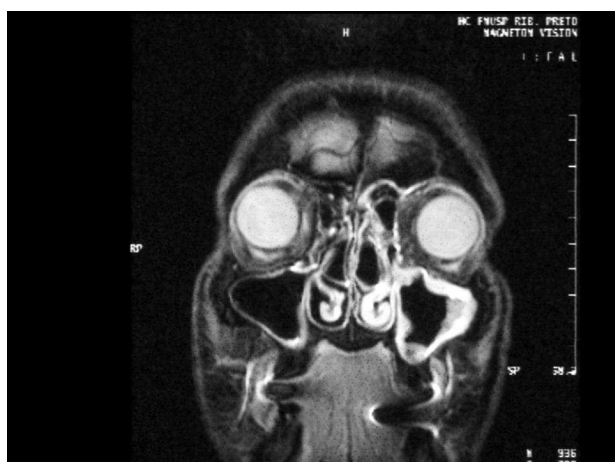

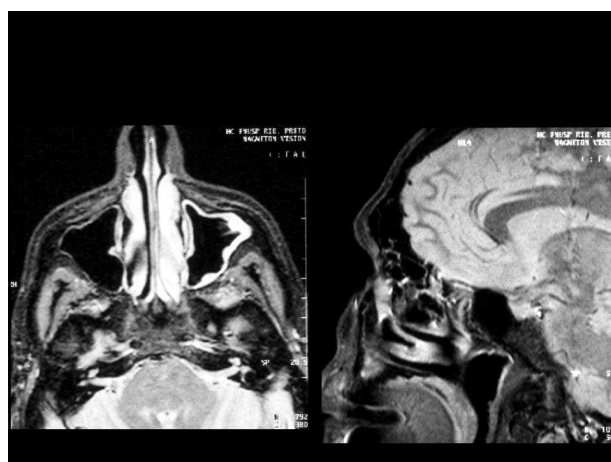

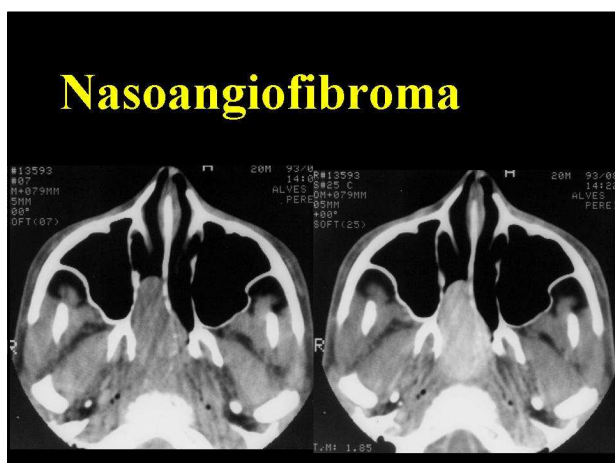

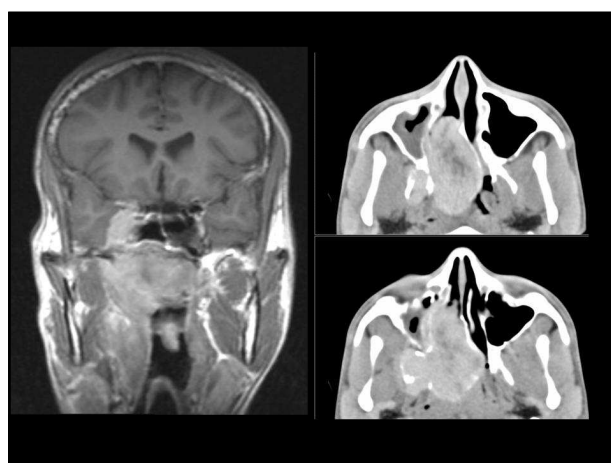

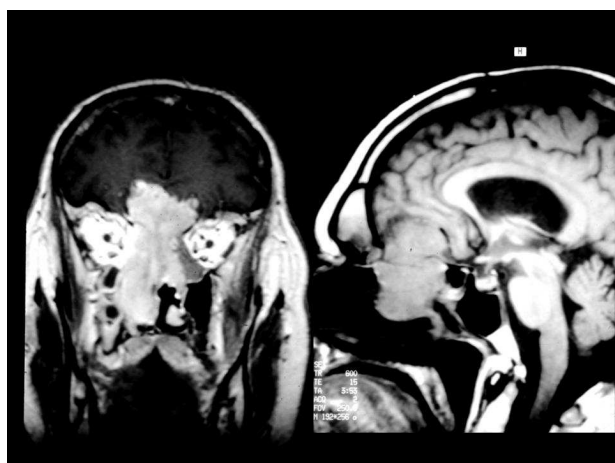

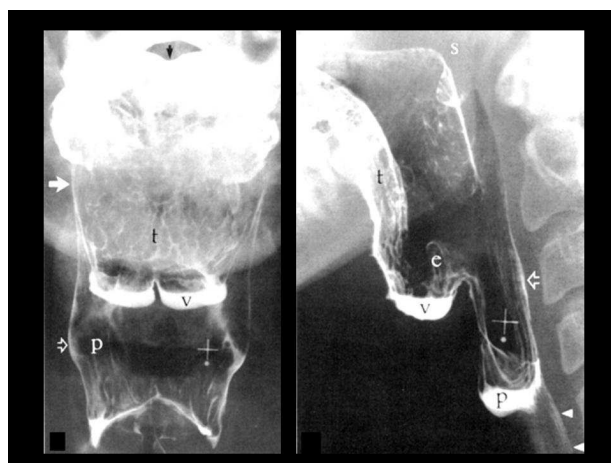

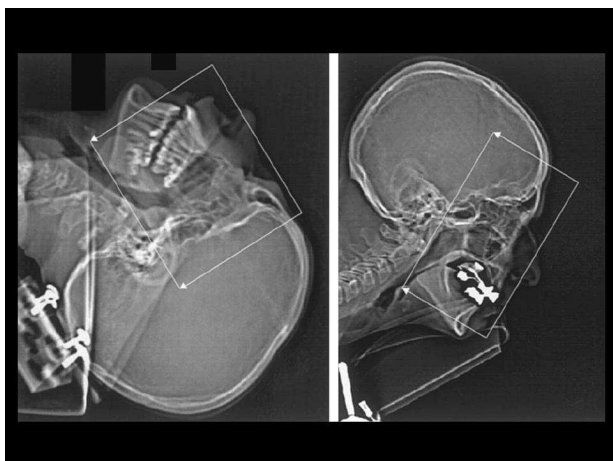

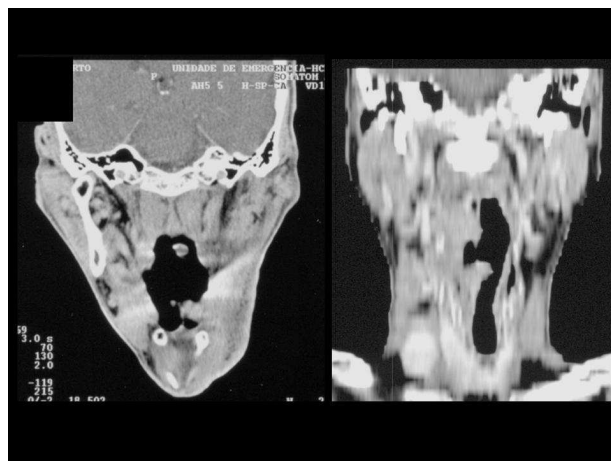

pescoço



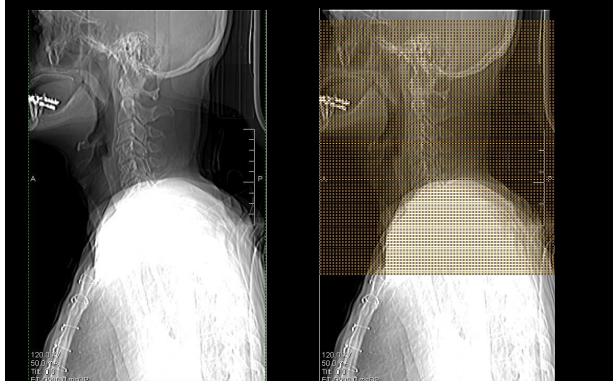

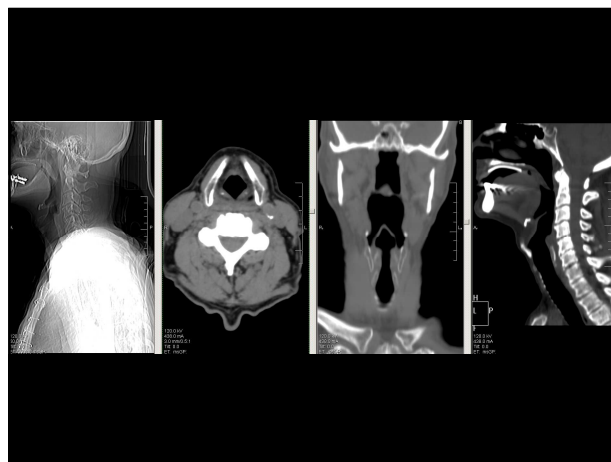

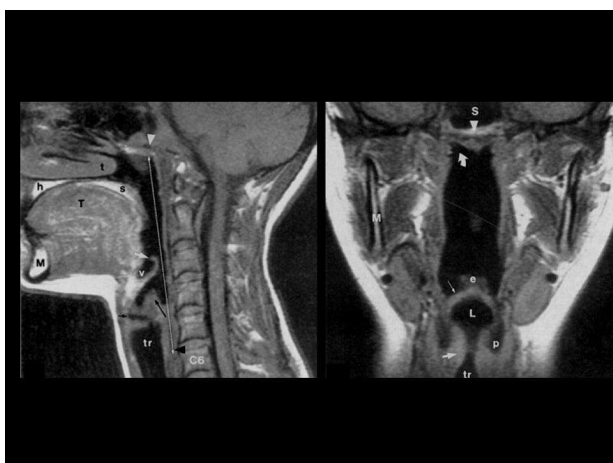

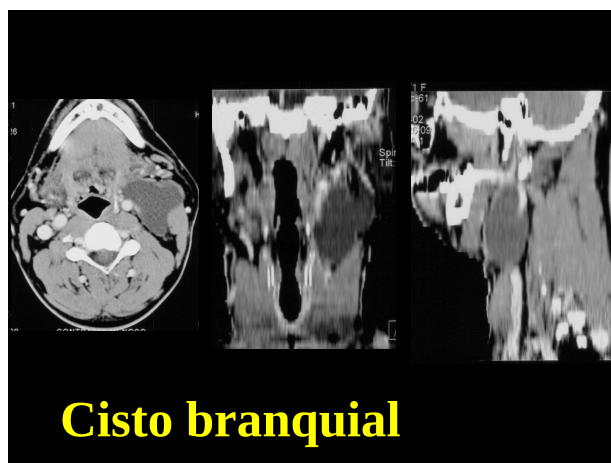

Cisto branquial

