



UNIVERSIDADE DE SÃO PAULO
Faculdade de Medicina Veterinária e Zootecnia
Curso de Medicina Veterinária

ANATOMIA VETERINÁRIA APLICADA

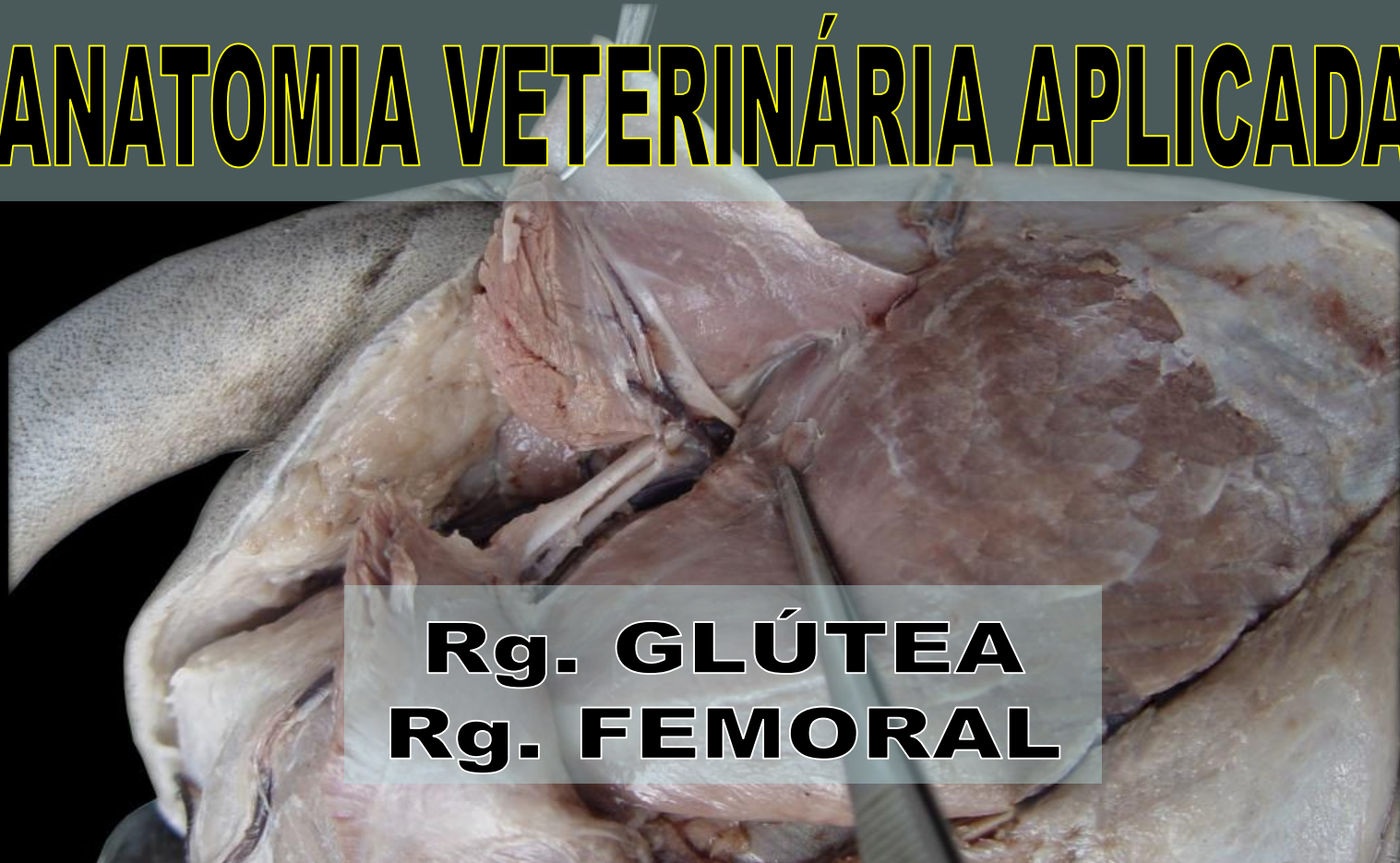

Rg. GLÚTEA
Rg. FEMORAL

(Espécie Canina)



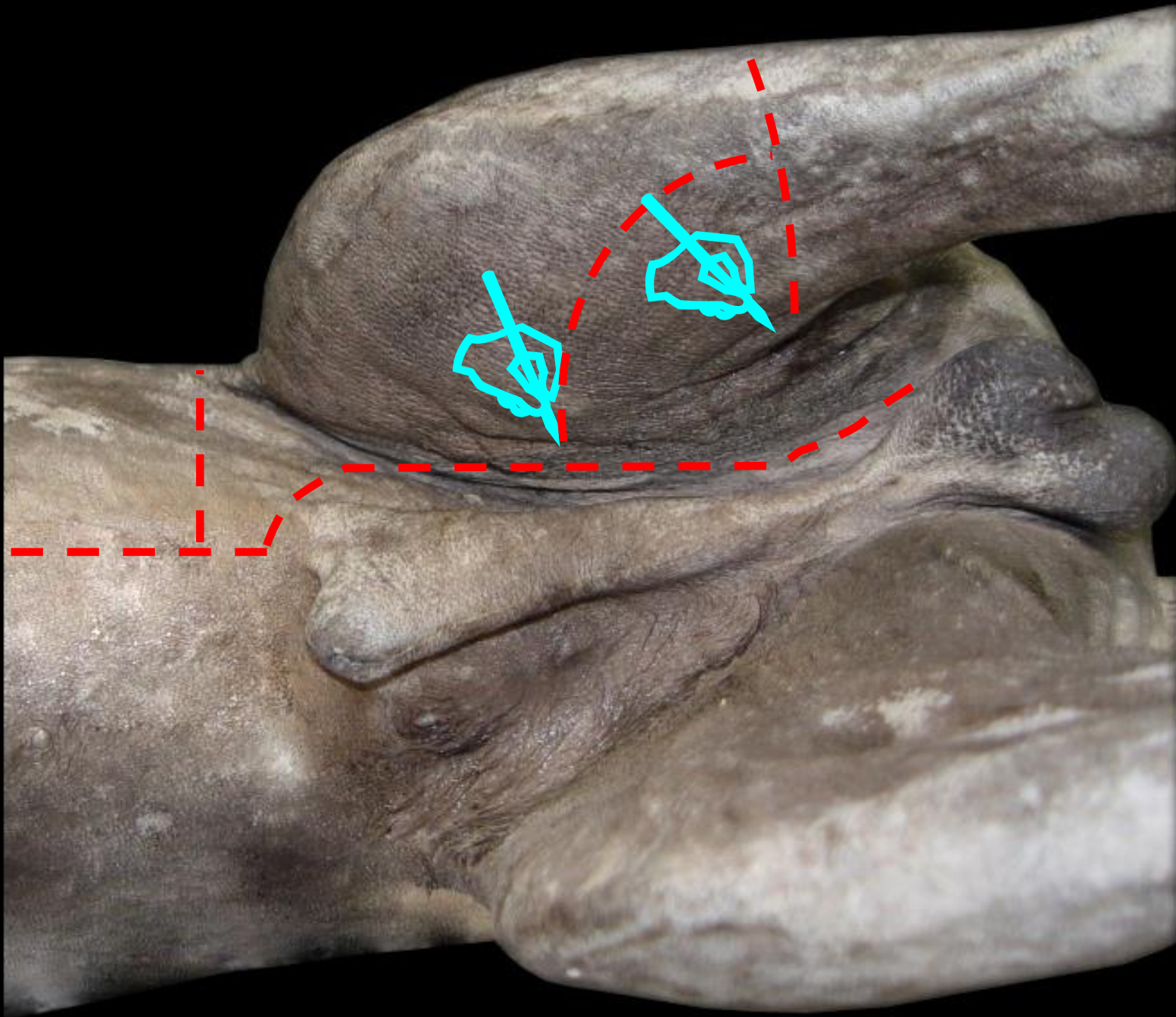

Rg. GLÚTEA - Plano Superficial

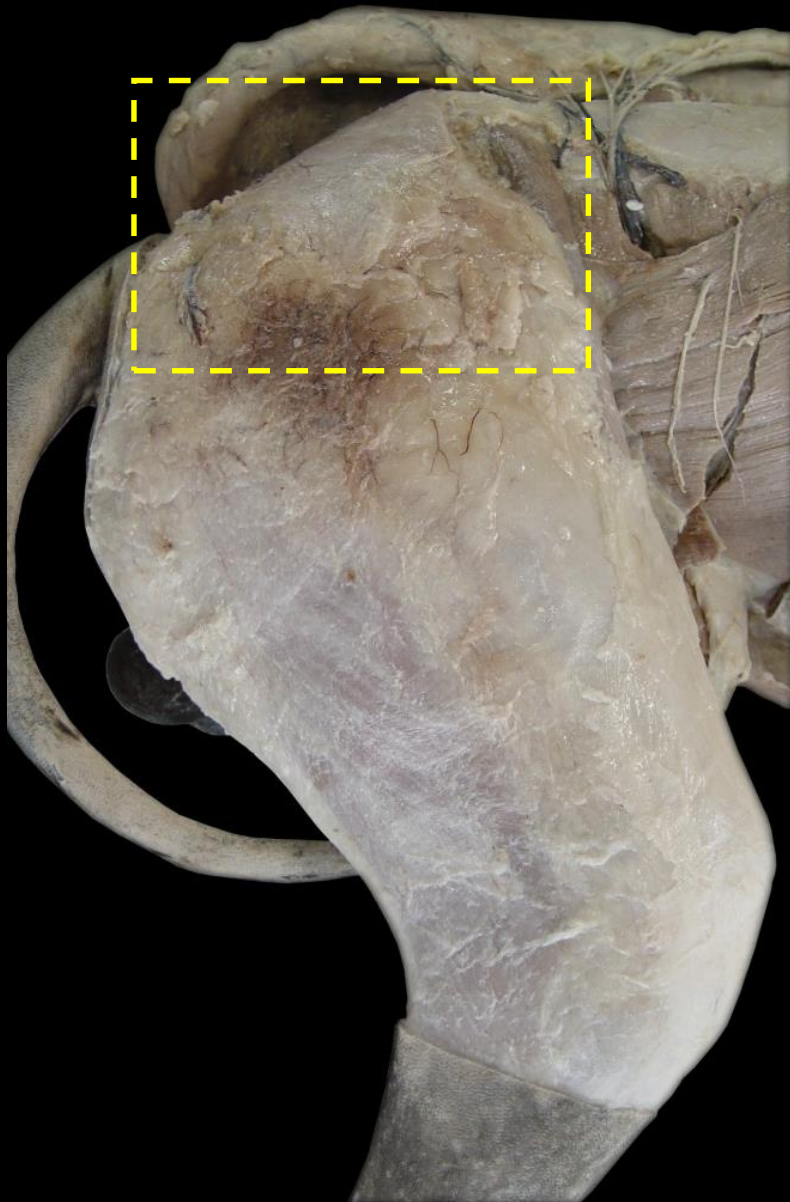

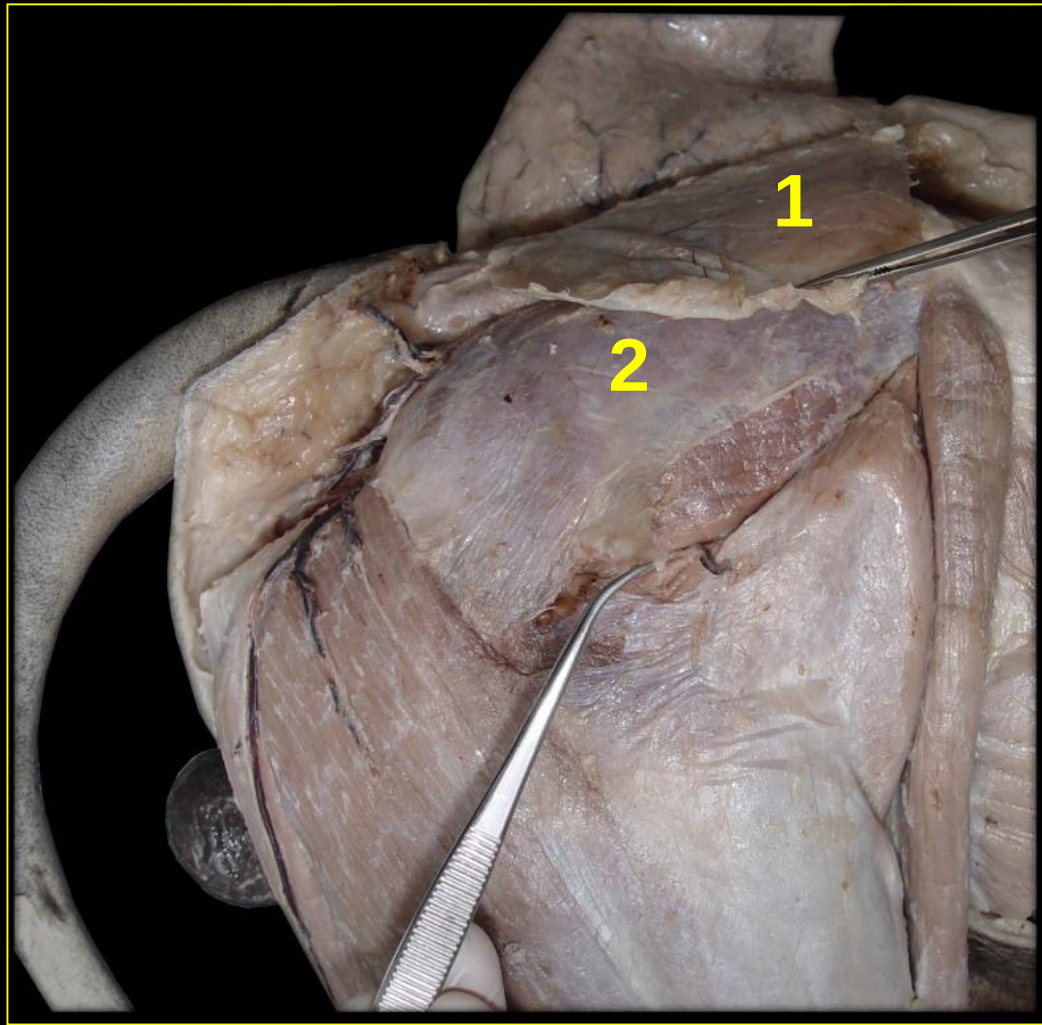

- 1 - M. Cutâneo do Tronco
- 2 - Fáscia Glútea

M. Glúteo Superficial

M. Glúteo Médio





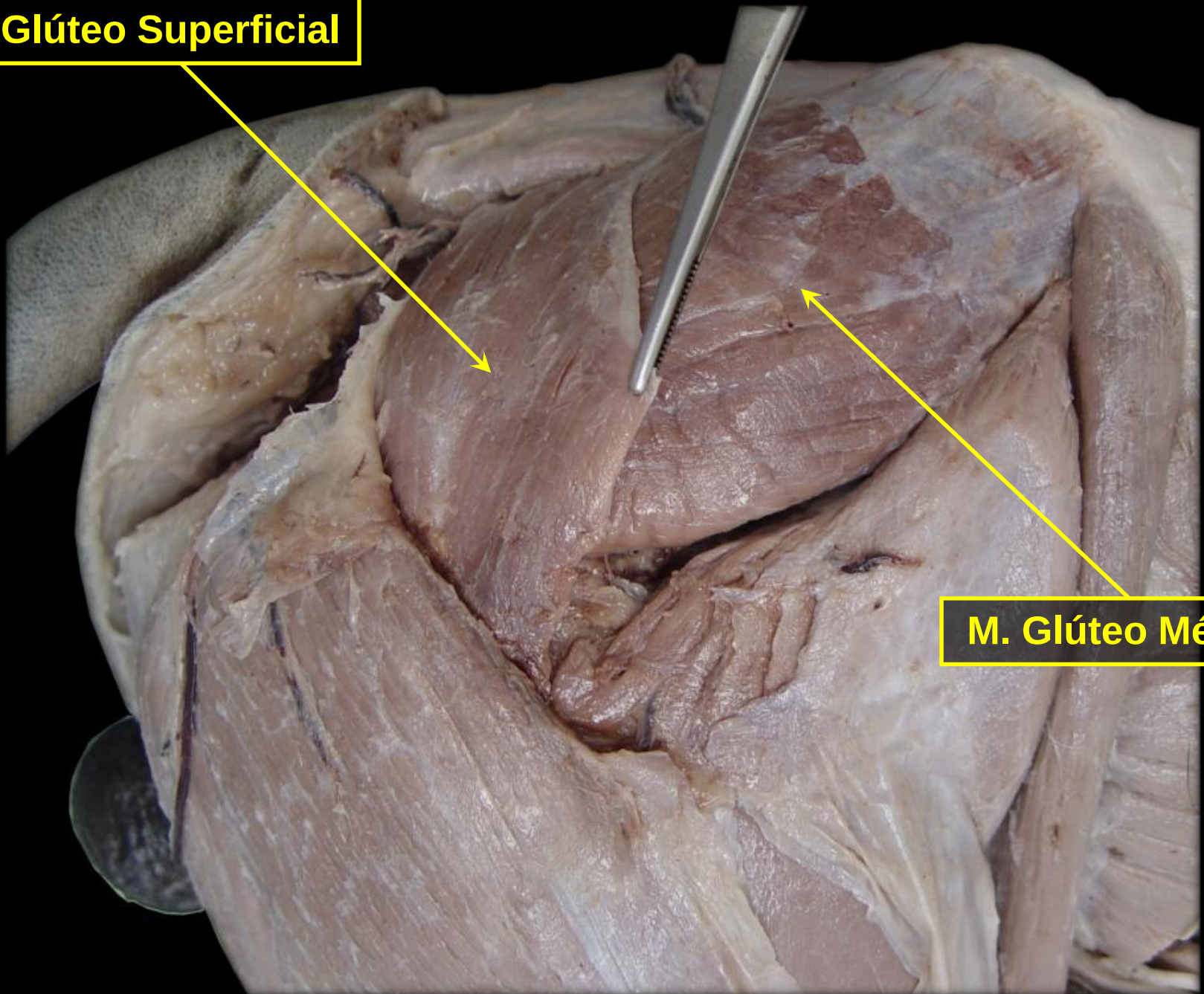

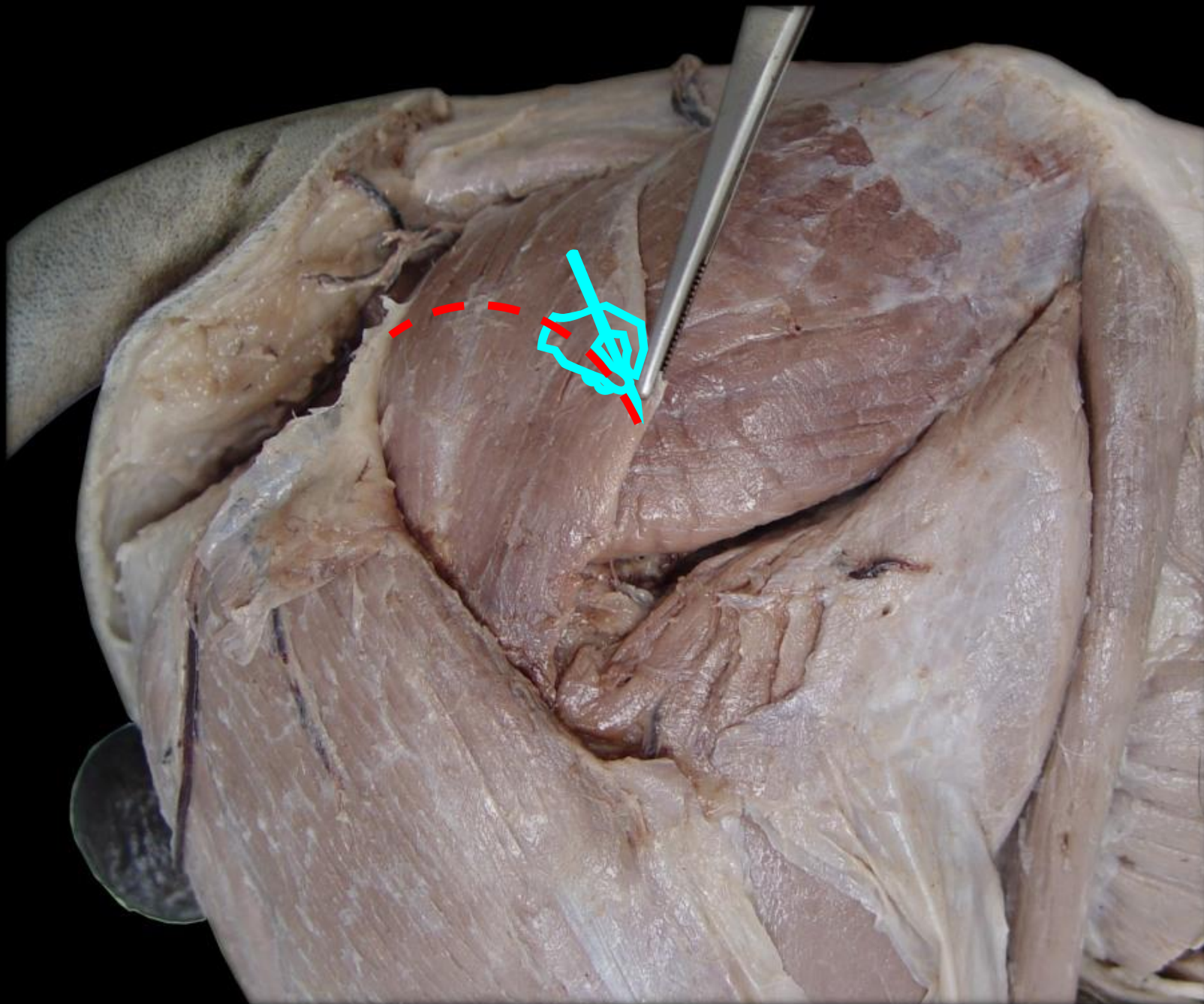

Rg. GLÚTEA - Plano Profundo

Lig. Sacrotuberal

N. Glúteo Caudal

A. Glútea Caudal

M. Glúteo
Médio



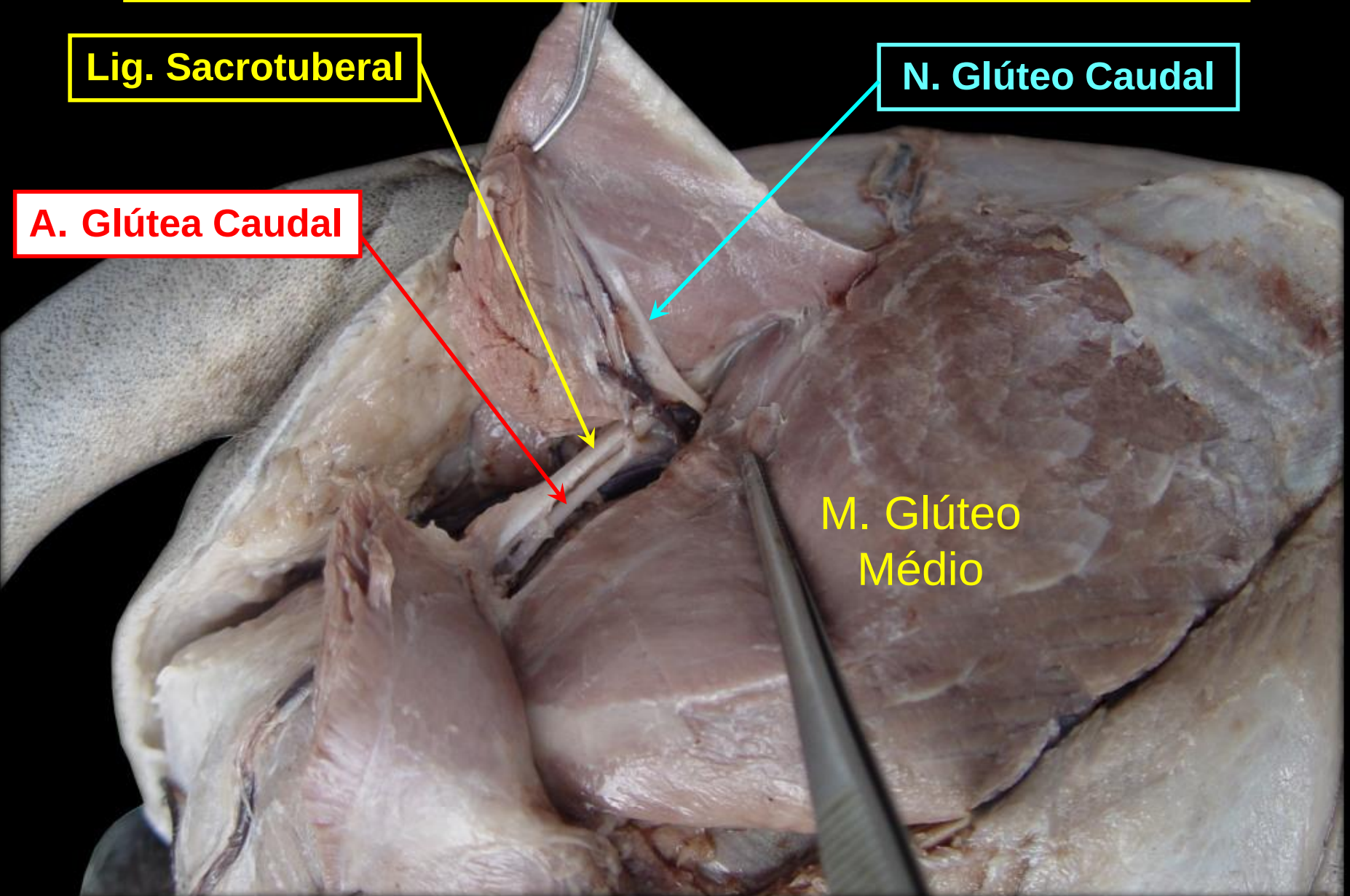

Rg. GLÚTEA - Plano Profundo

M. Glúteo
Médio



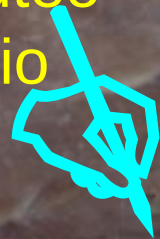

Rr. do N. Glúteo Cranial

M. Glúteo Médio

M. Glúteo Profundo



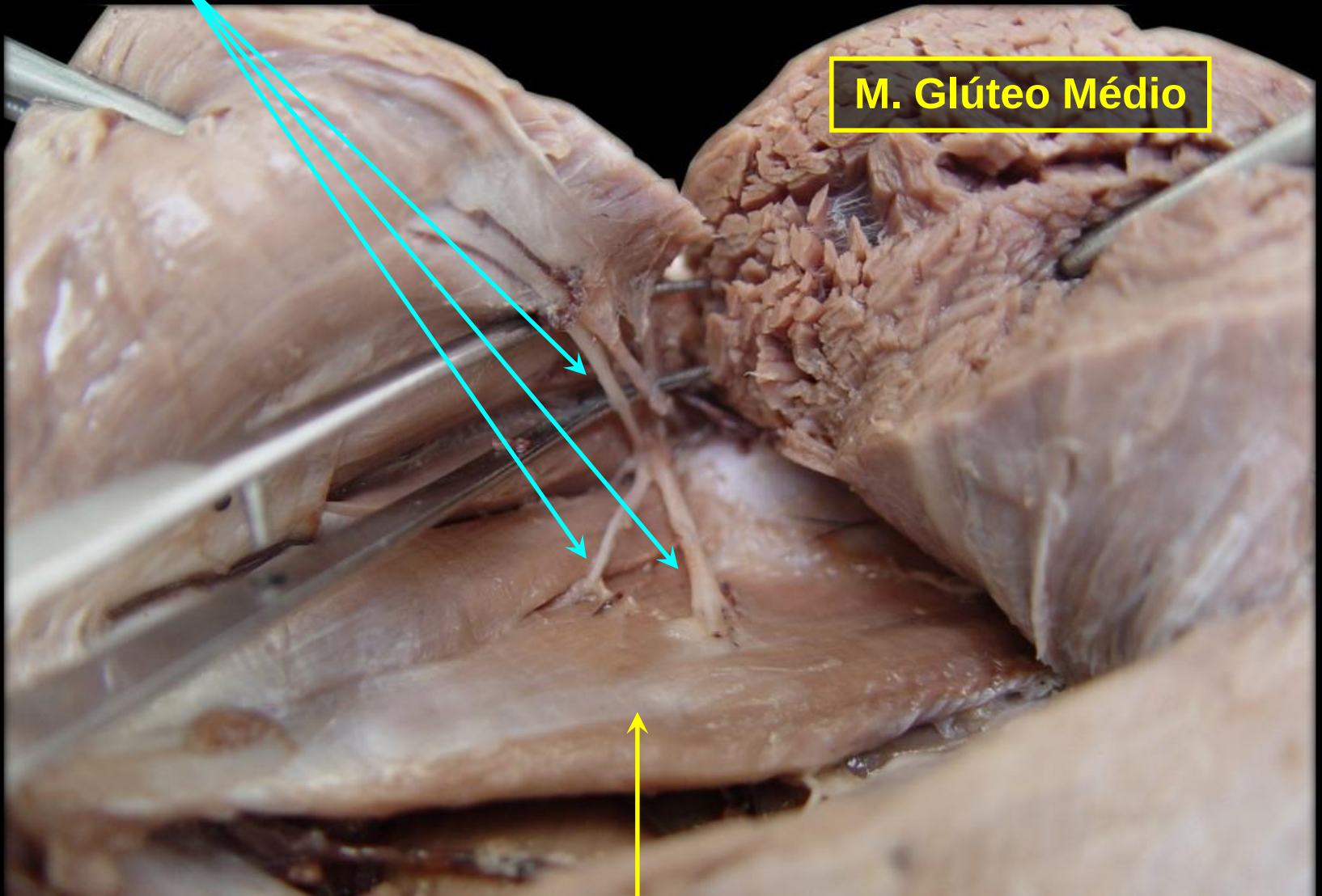

Rg. FEMORAL – Face Lateral

M. Tensor da Fáscia Lata

**M. Sartório
(Parte Cranial)**



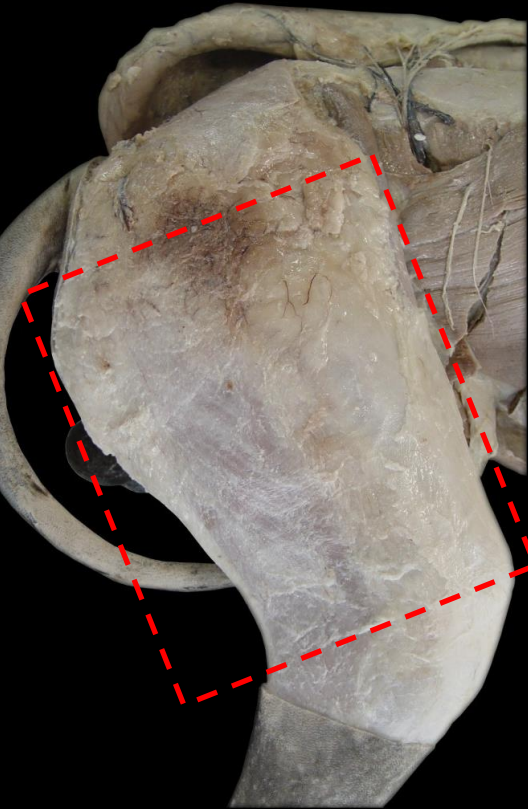

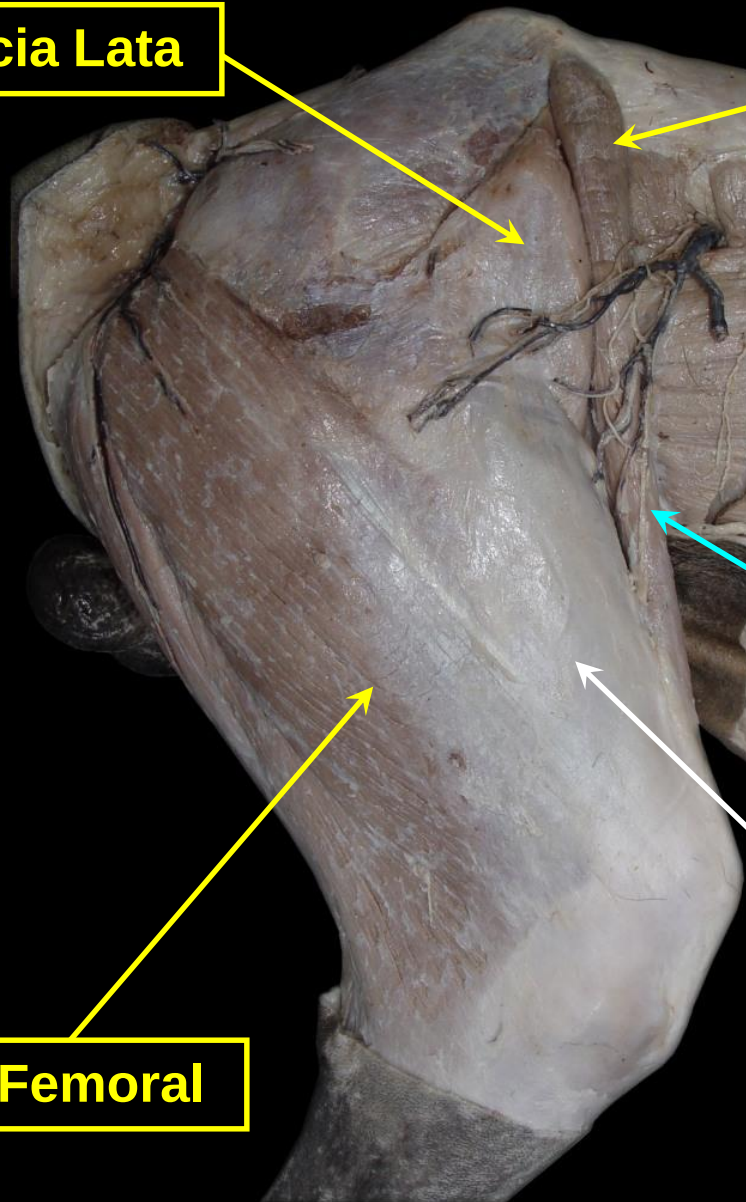

**N. Cutâneo
Femoral
Lateral**

M. Bíceps Femoral

Fáscia Lata

M. Reto Femoral

**M. Tensor
da
Fáscia Lata**

**M. Vasto
Lateral**

**M. Bíceps
Femoral**



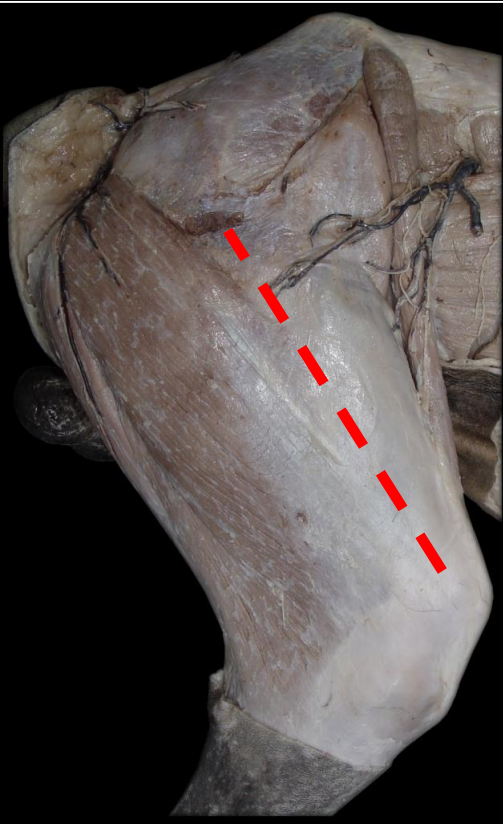

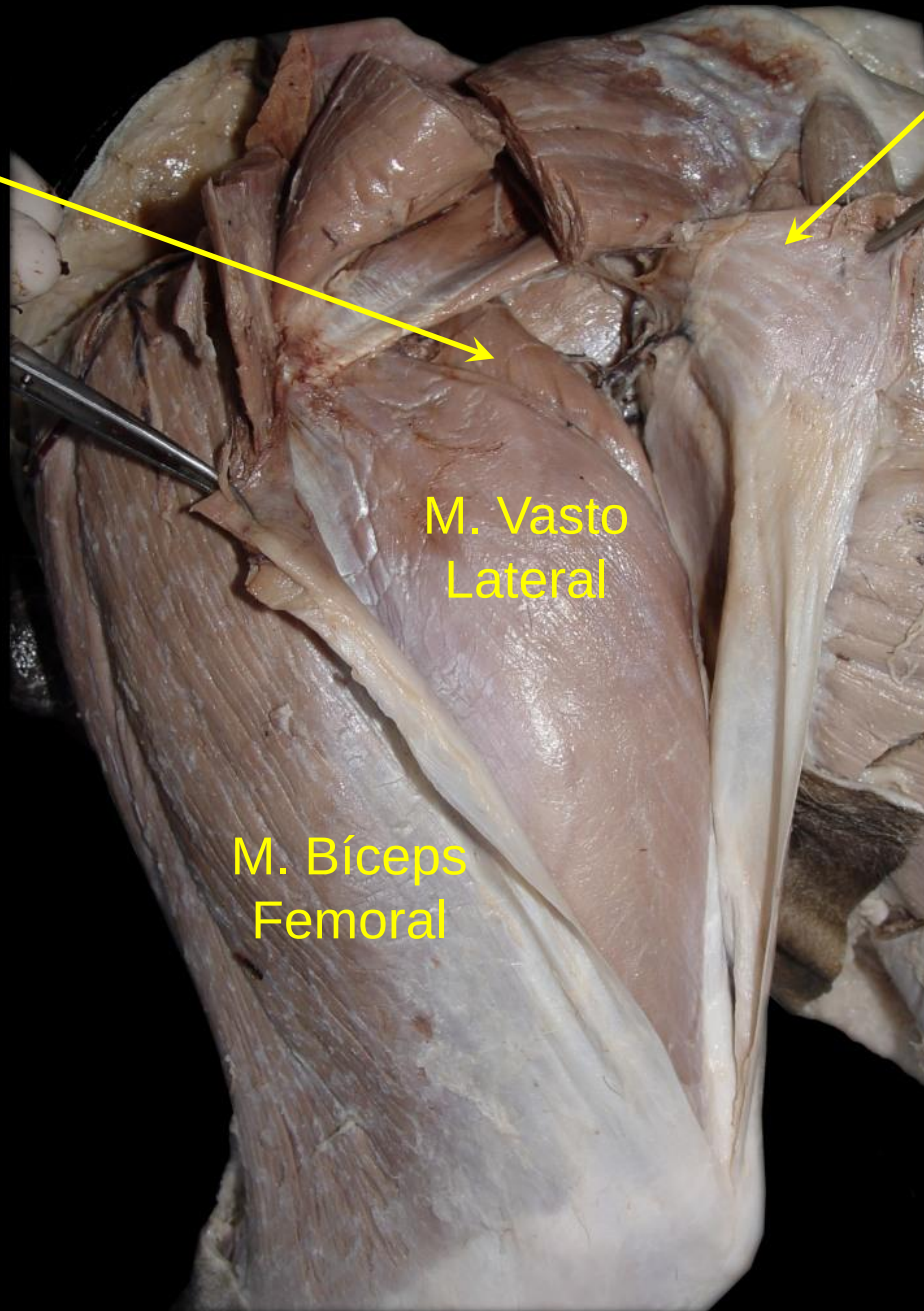

M. QUADRÍCEPS FEMORAL

M. Vasto
Intermédio

M. Vasto Lateral

M. Vasto Medial

M. Reto
Femoral



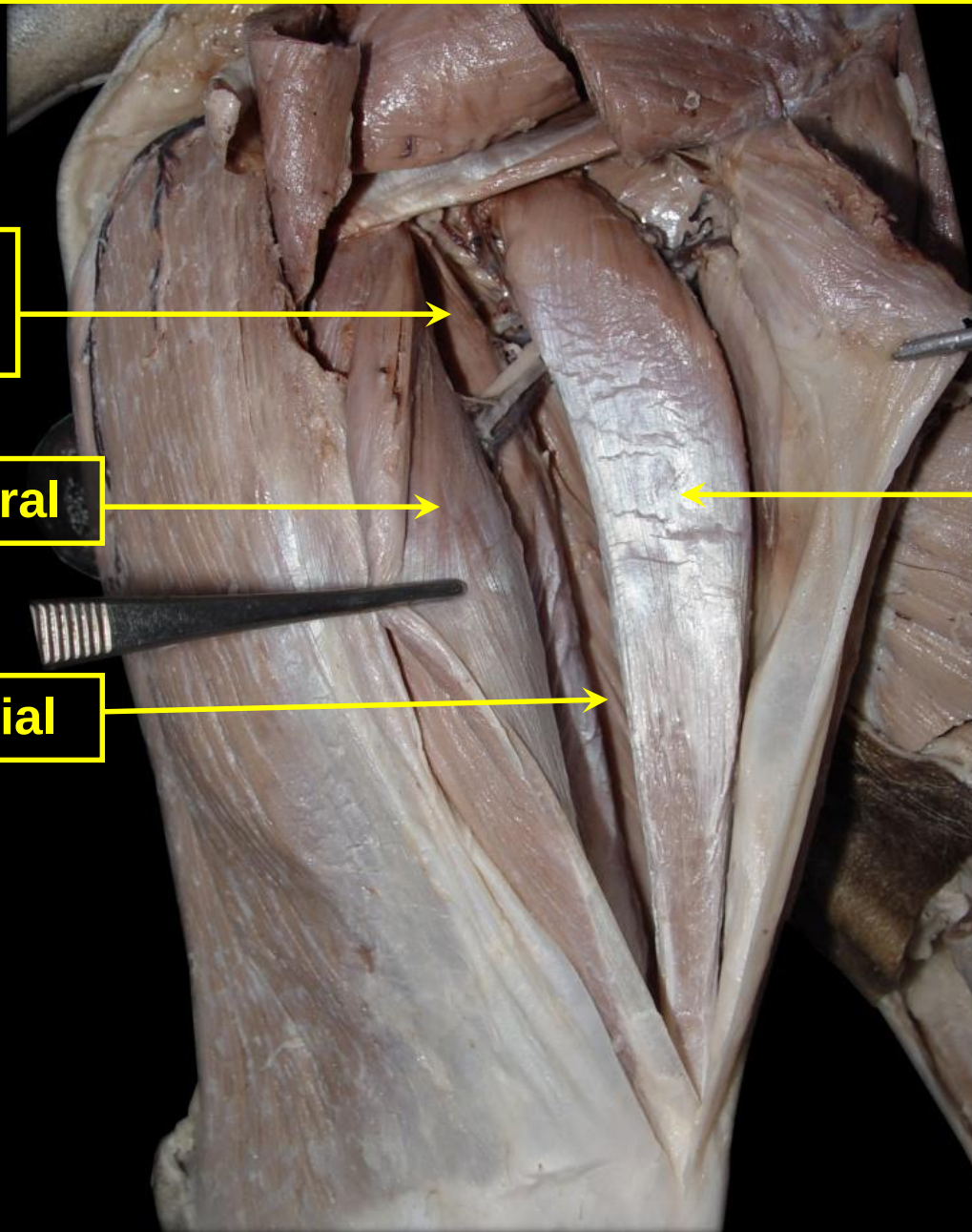

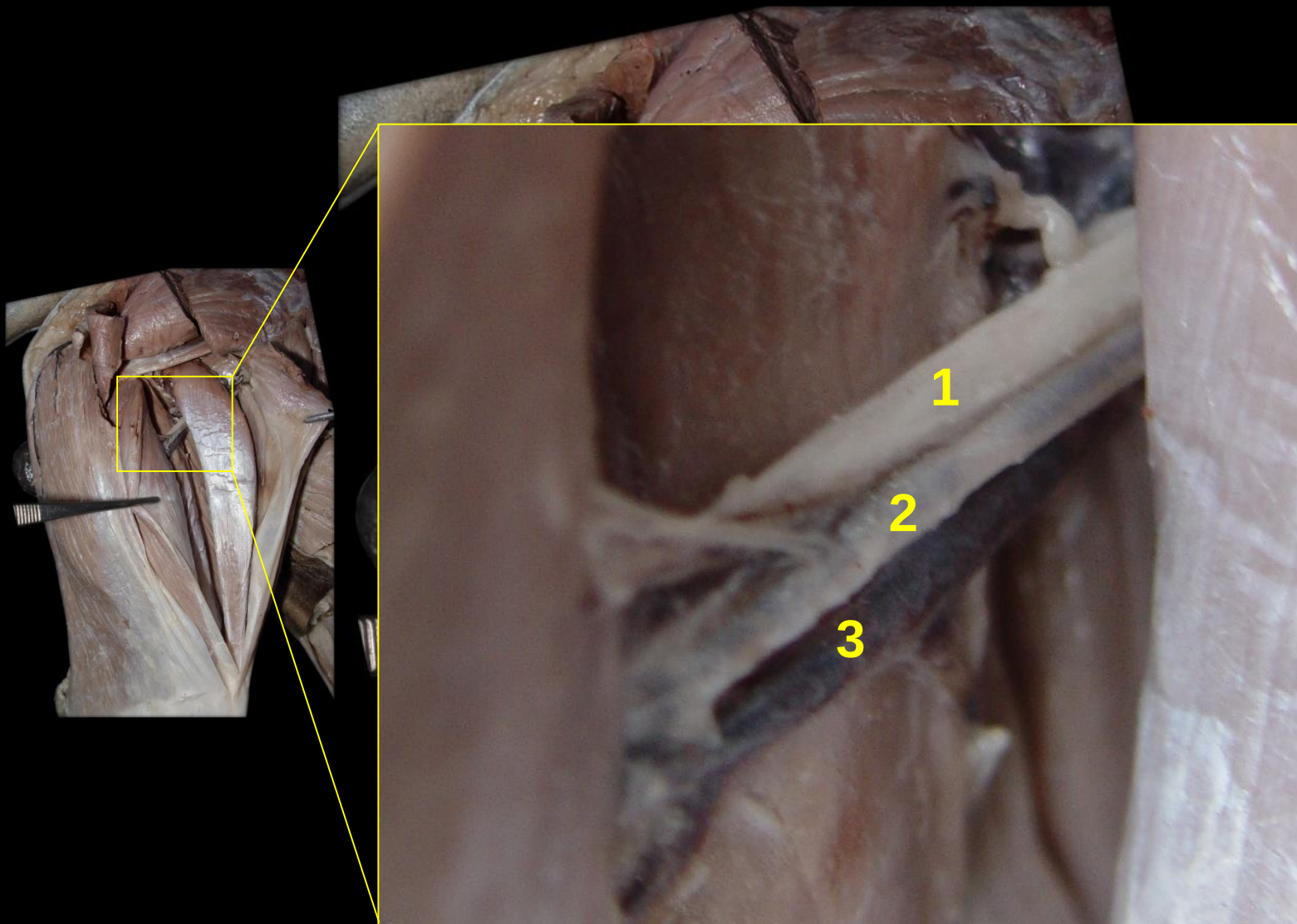

1 – N. Femoral

2 – A. Circunflexa Femoral Lateral

3 – V. Circunflexa Femoral Lateral

Rg. FEMORAL – Face Medial



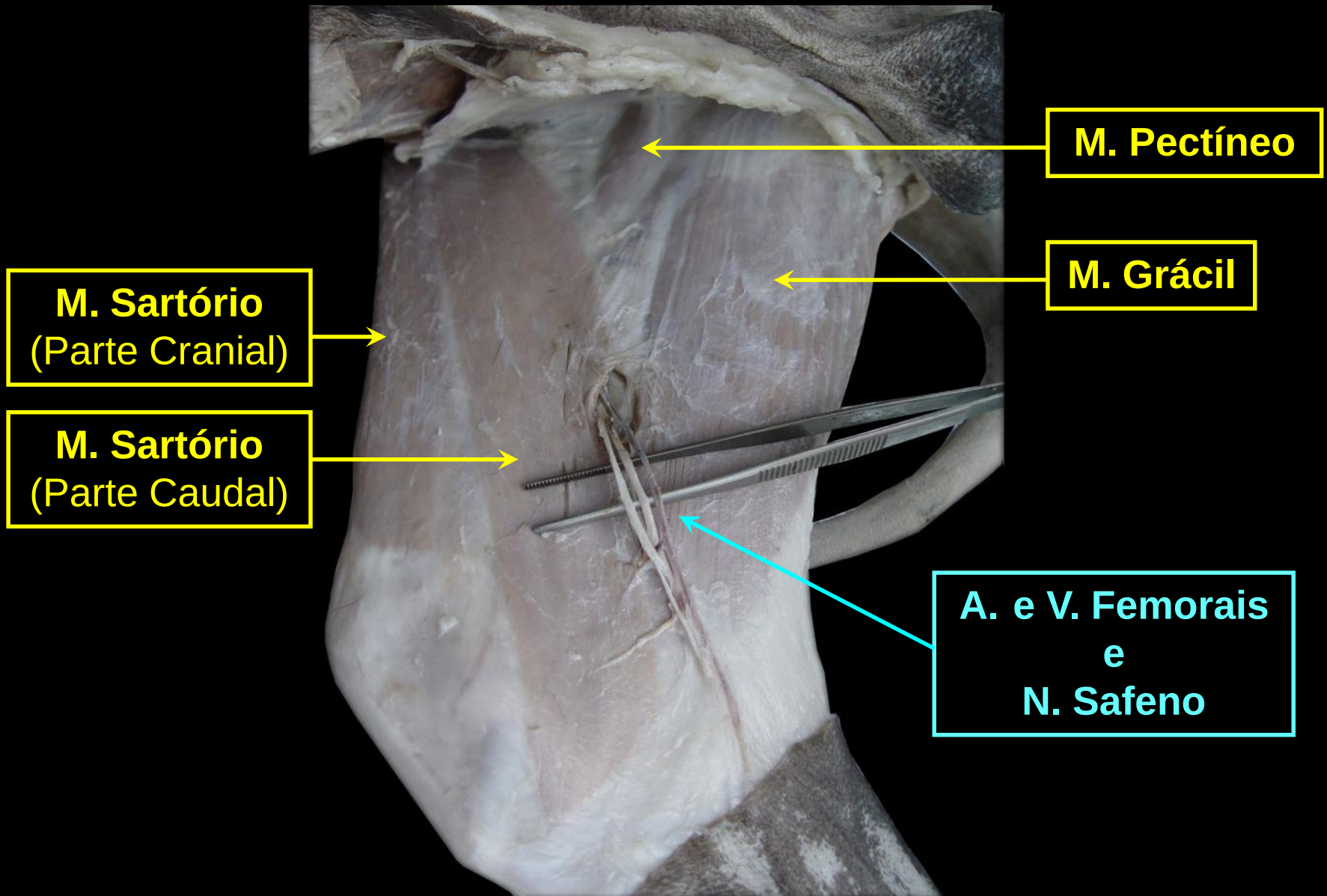

TRÍGONO FEMORAL



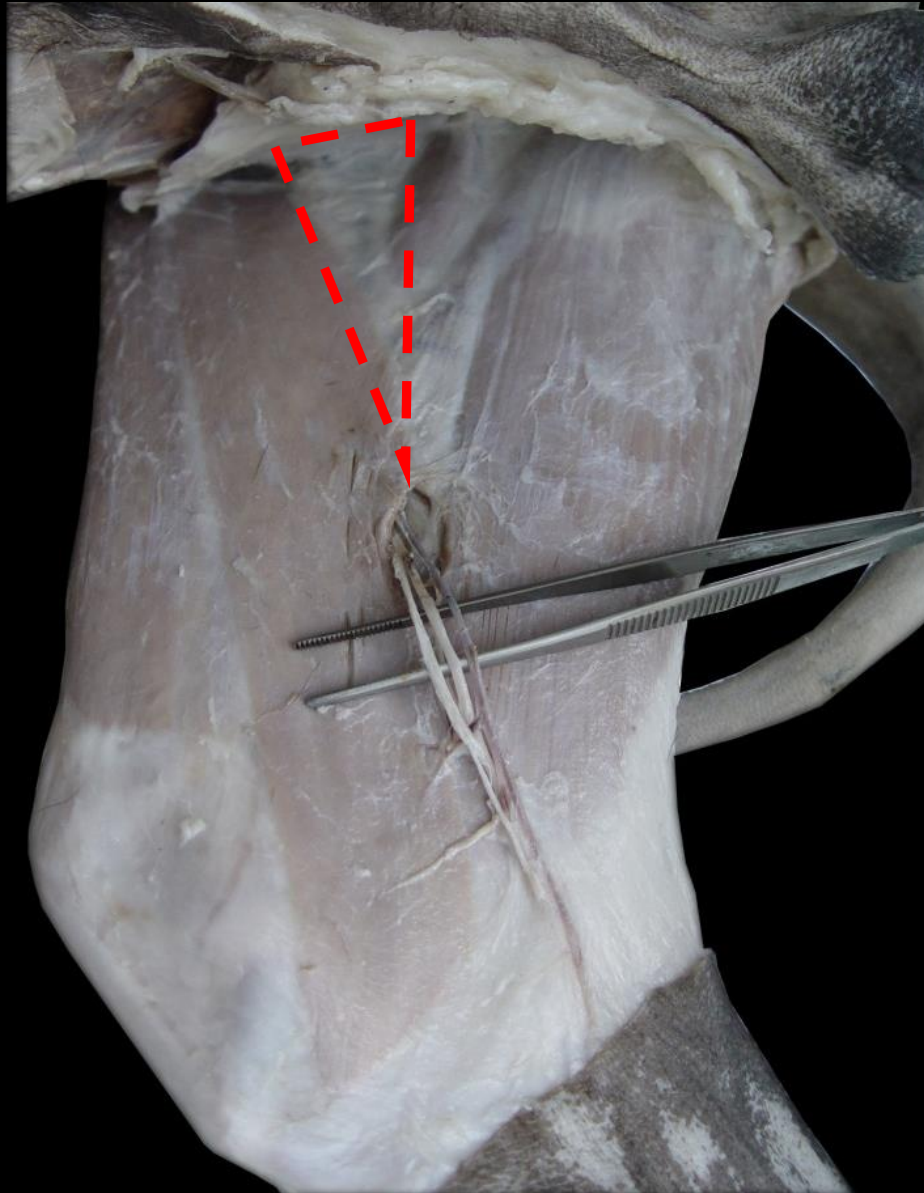

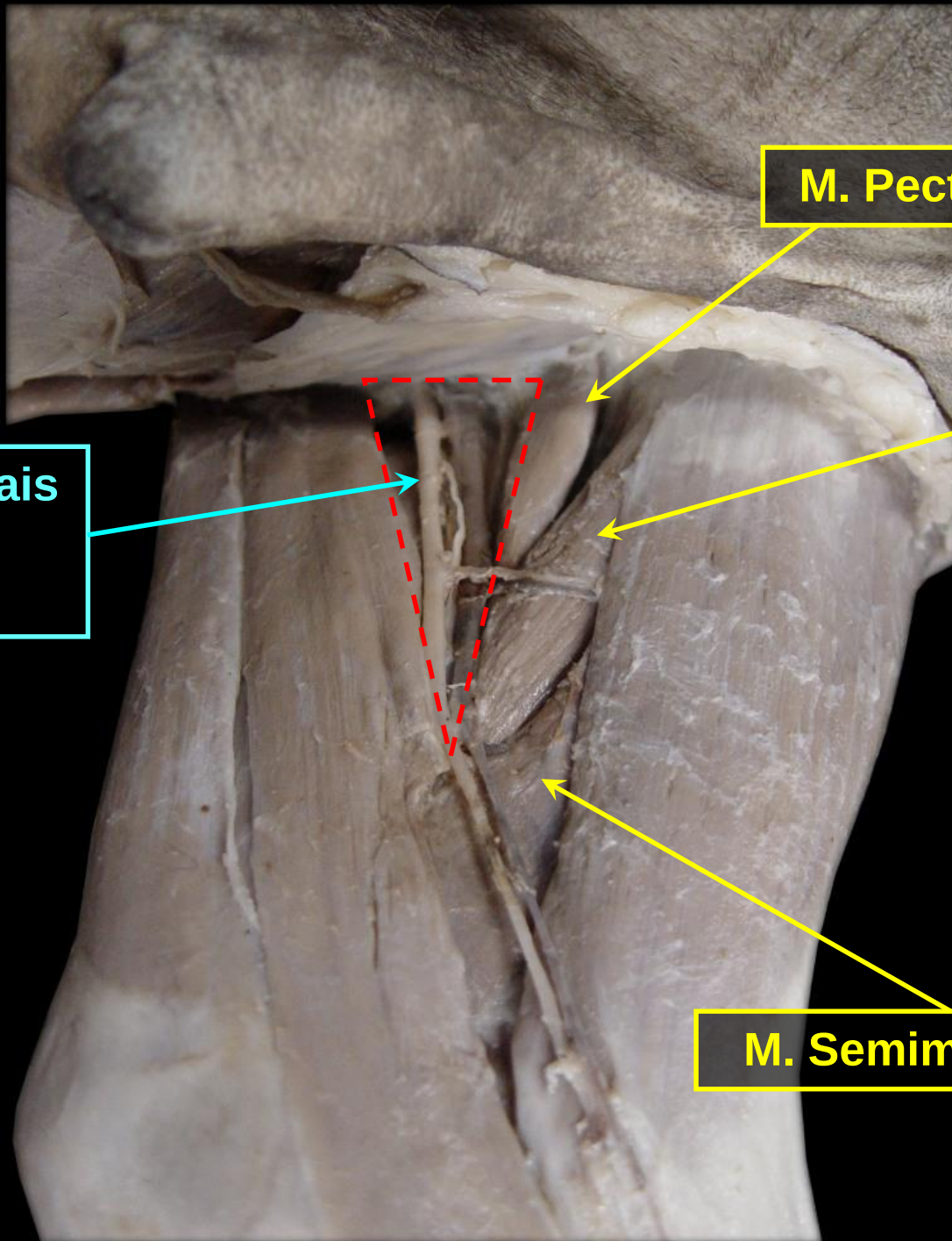

M. Pectíneo

M. Adutor

**A. e V. Femorais
e
N. Safeno**

M. Semimembranoso



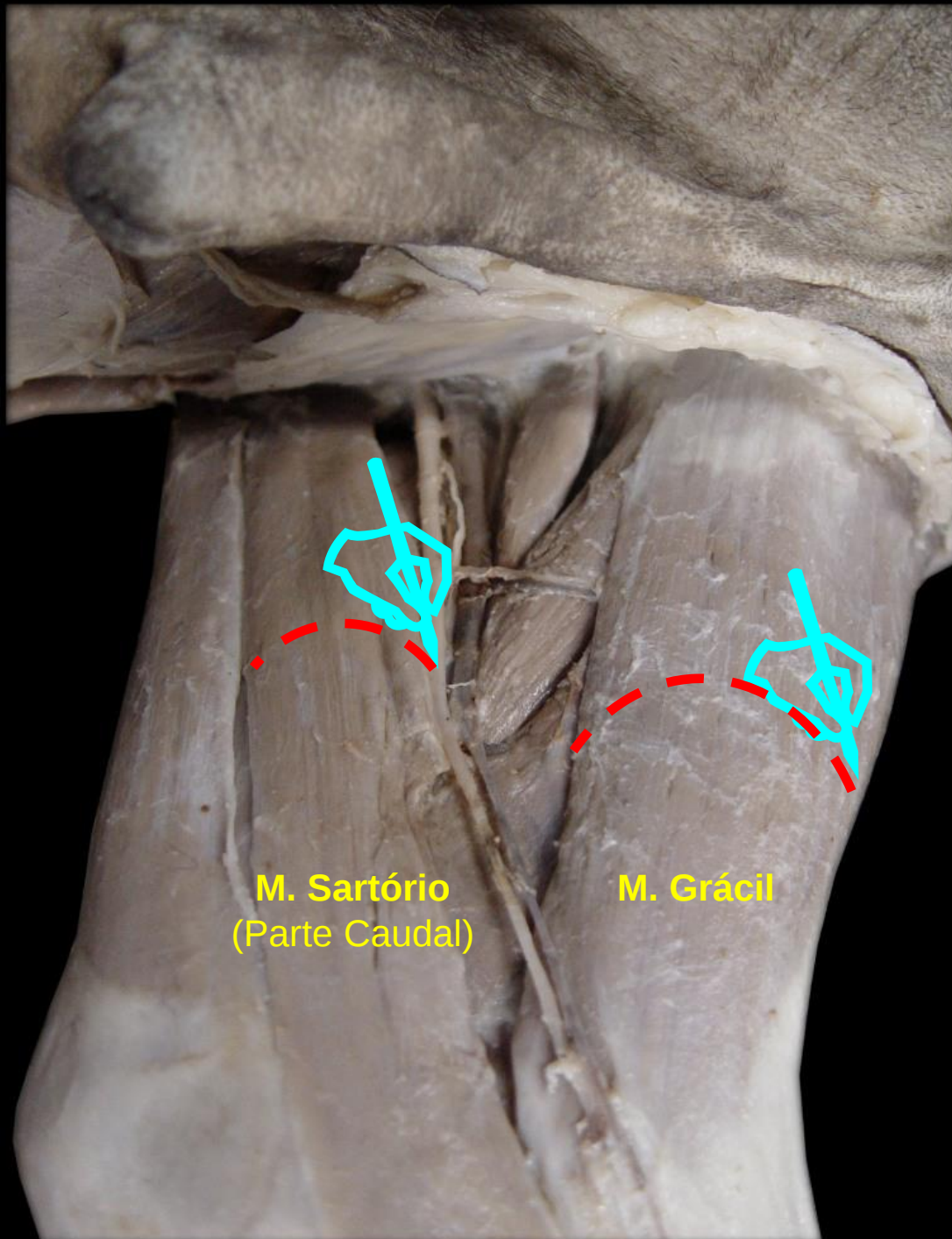

M. Sartório
(Parte Caudal)

M. Grácil



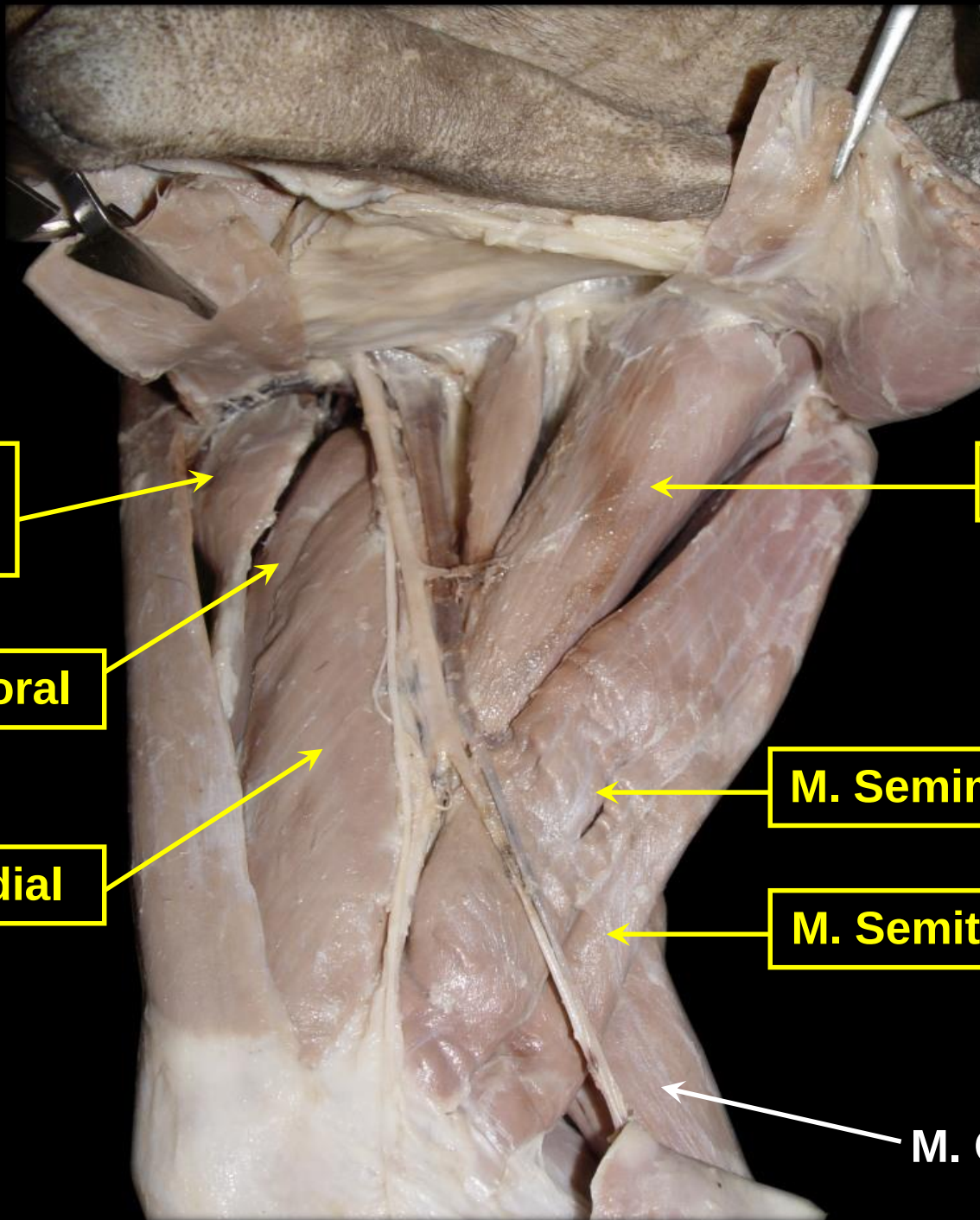

**M. Tensor da
Fáscia Lata**

M. Reto Femoral

M. Vasto Medial

M. Adutor

M. Semimembranoso

M. Semitendinoso

M. Gastrocnêmio

Rg. FEMORAL – Face Caudal







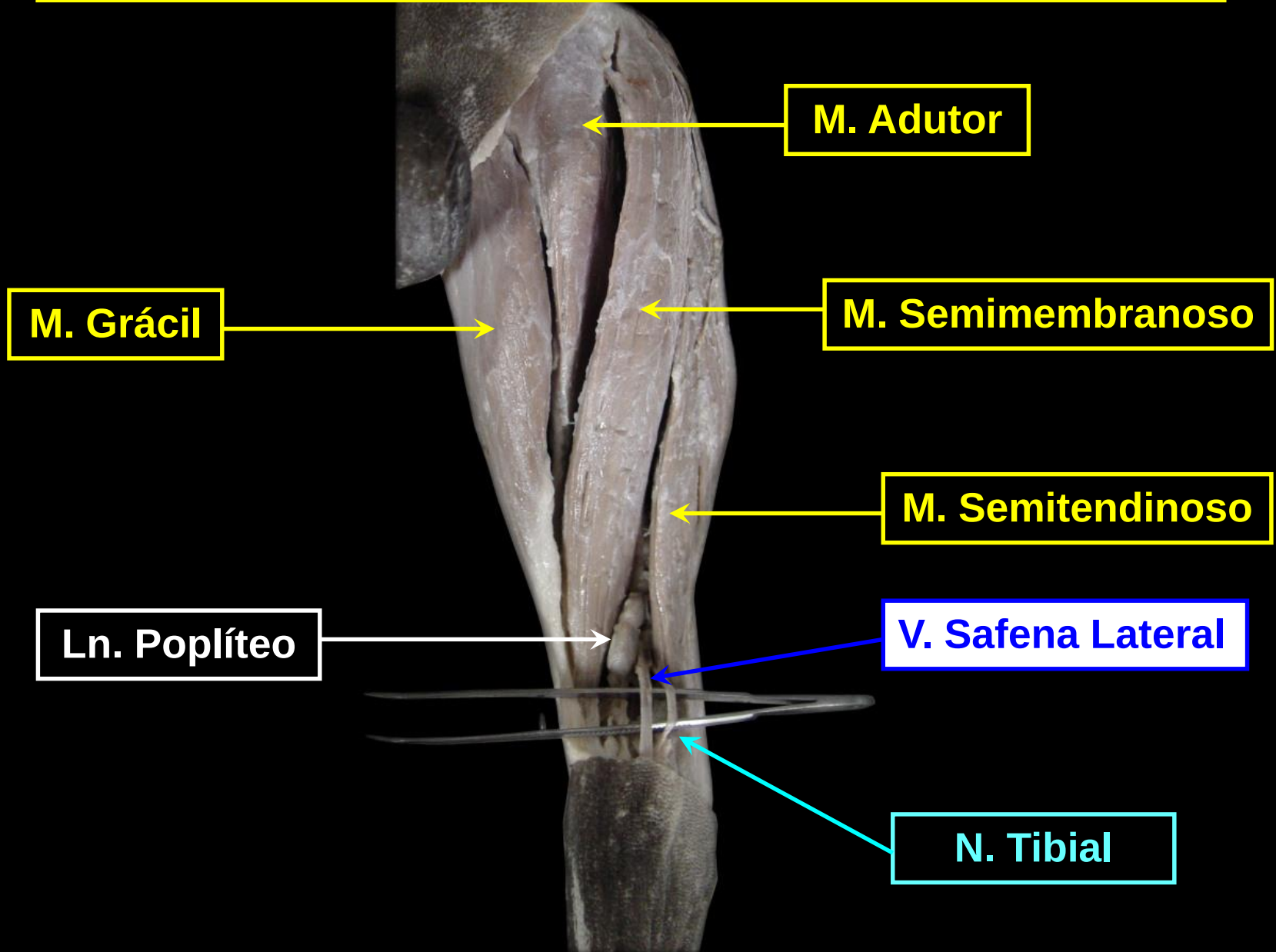

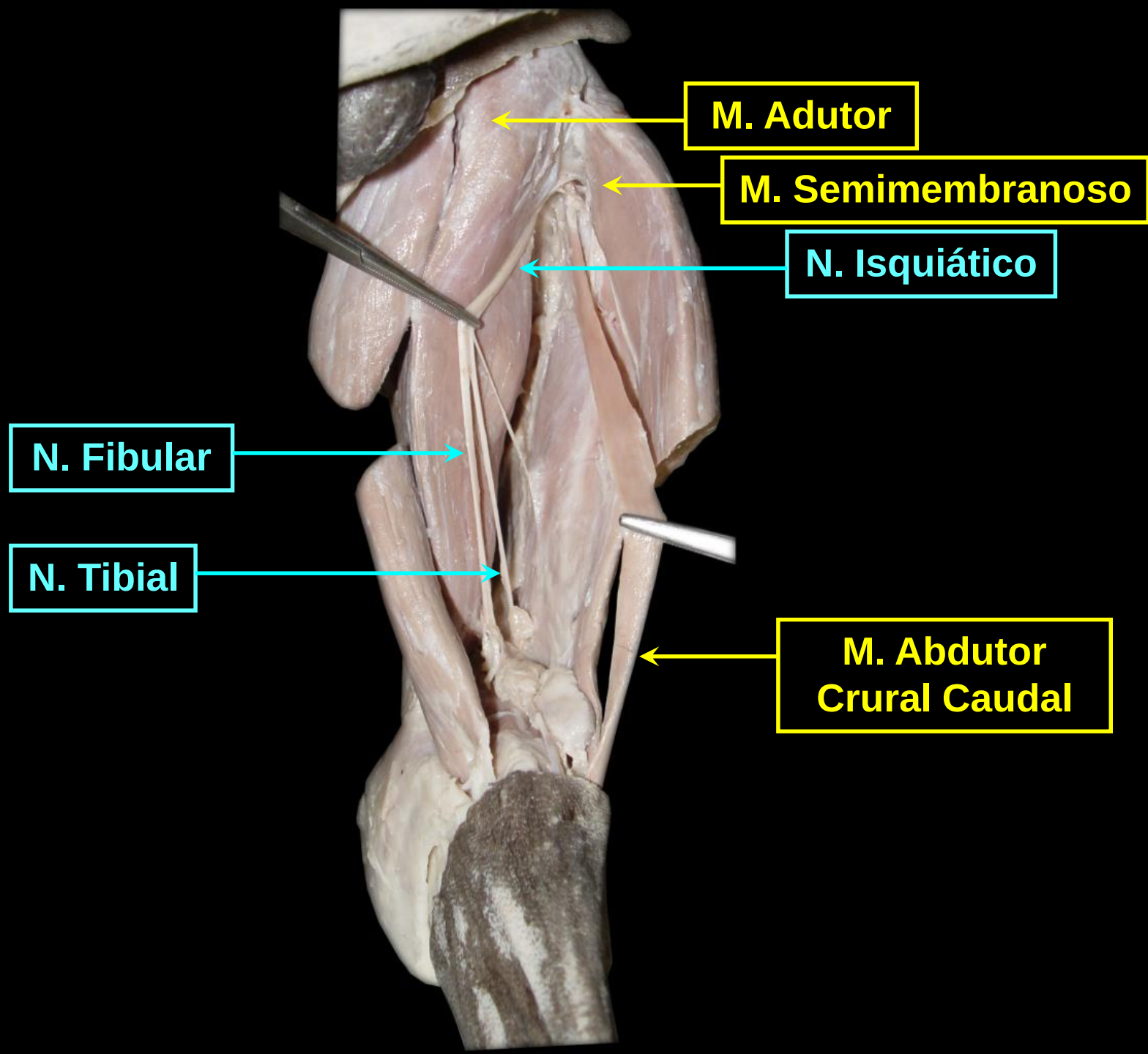

OBRIGADA!