



UNIVERSIDADE DE SÃO PAULO
Faculdade de Medicina Veterinária e Zootecnia
Curso de Medicina Veterinária



ANATOMIA VETERINÁRIA APLICADA

1. Rg. ESCAPULAR
2. Rg. do BRAÇO

3. Rg. AXILAR
4. Rg. TRICIPITAL

(Espécie Canina)

Rg. Escapular

Rg. Tricipital

Rg. do Braço

Rg. Axilar



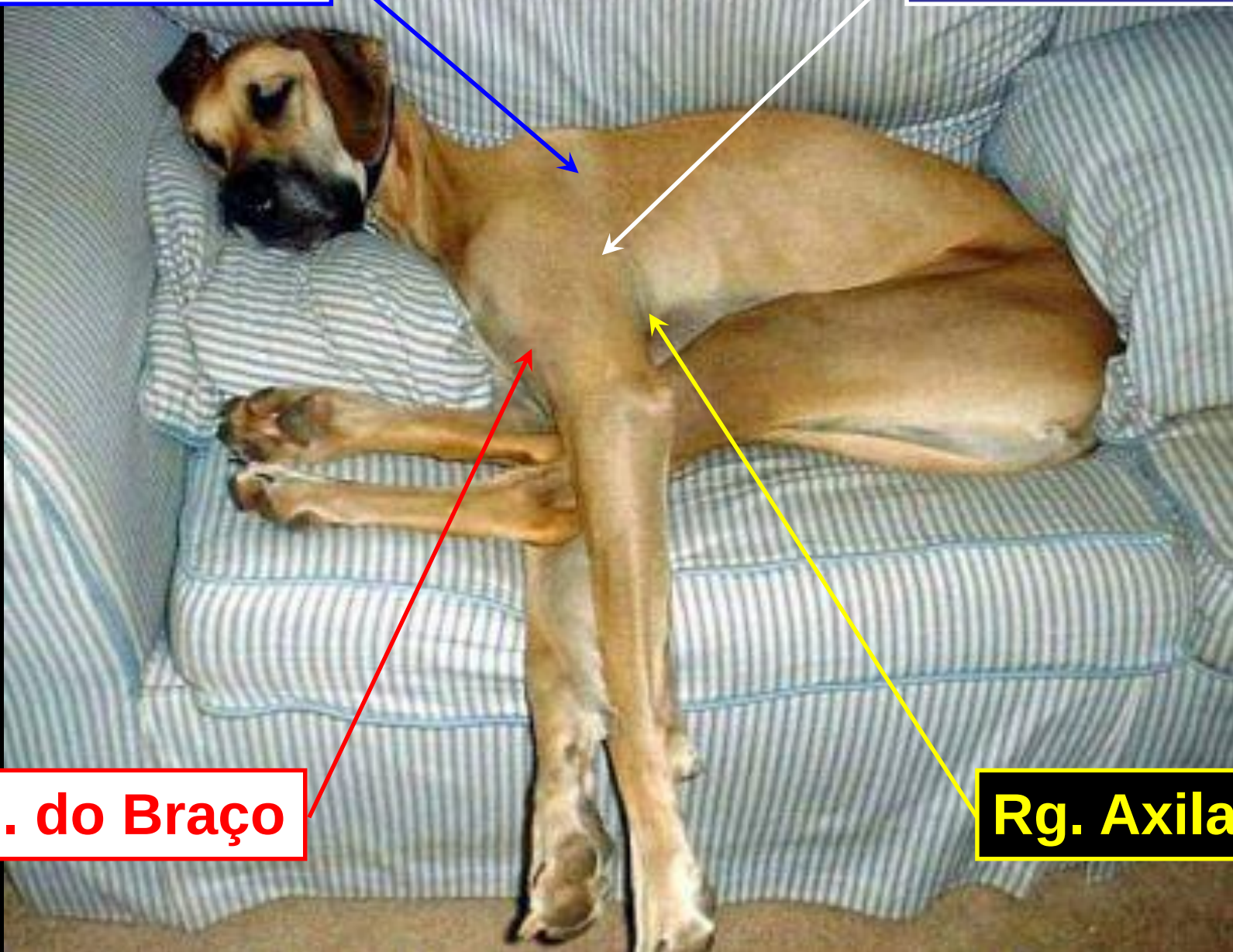

INCISÕES PARA O REBATIMENTO DA PELE



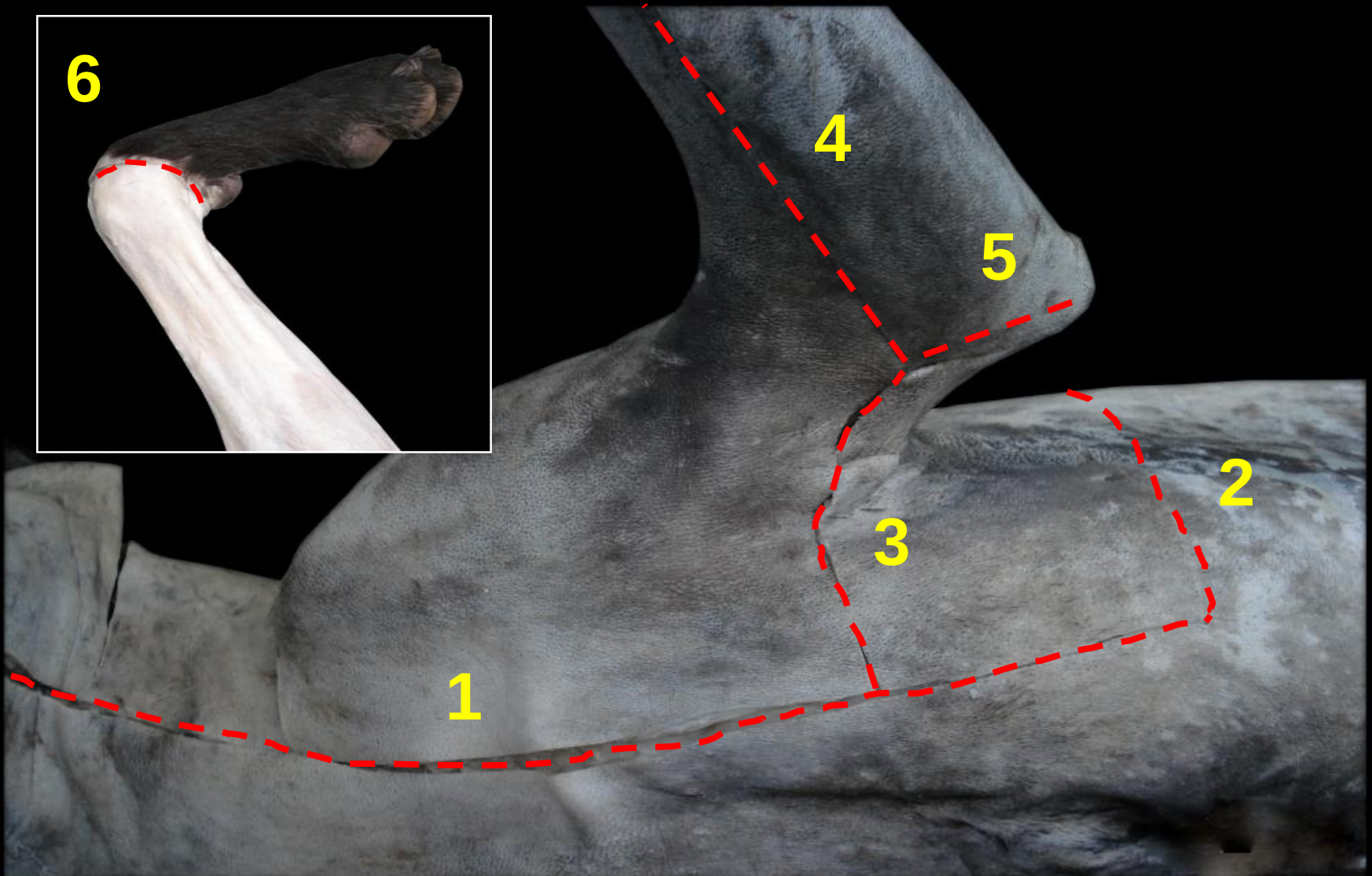

Rg. ESCAPULAR – Vista Lateral Superficial



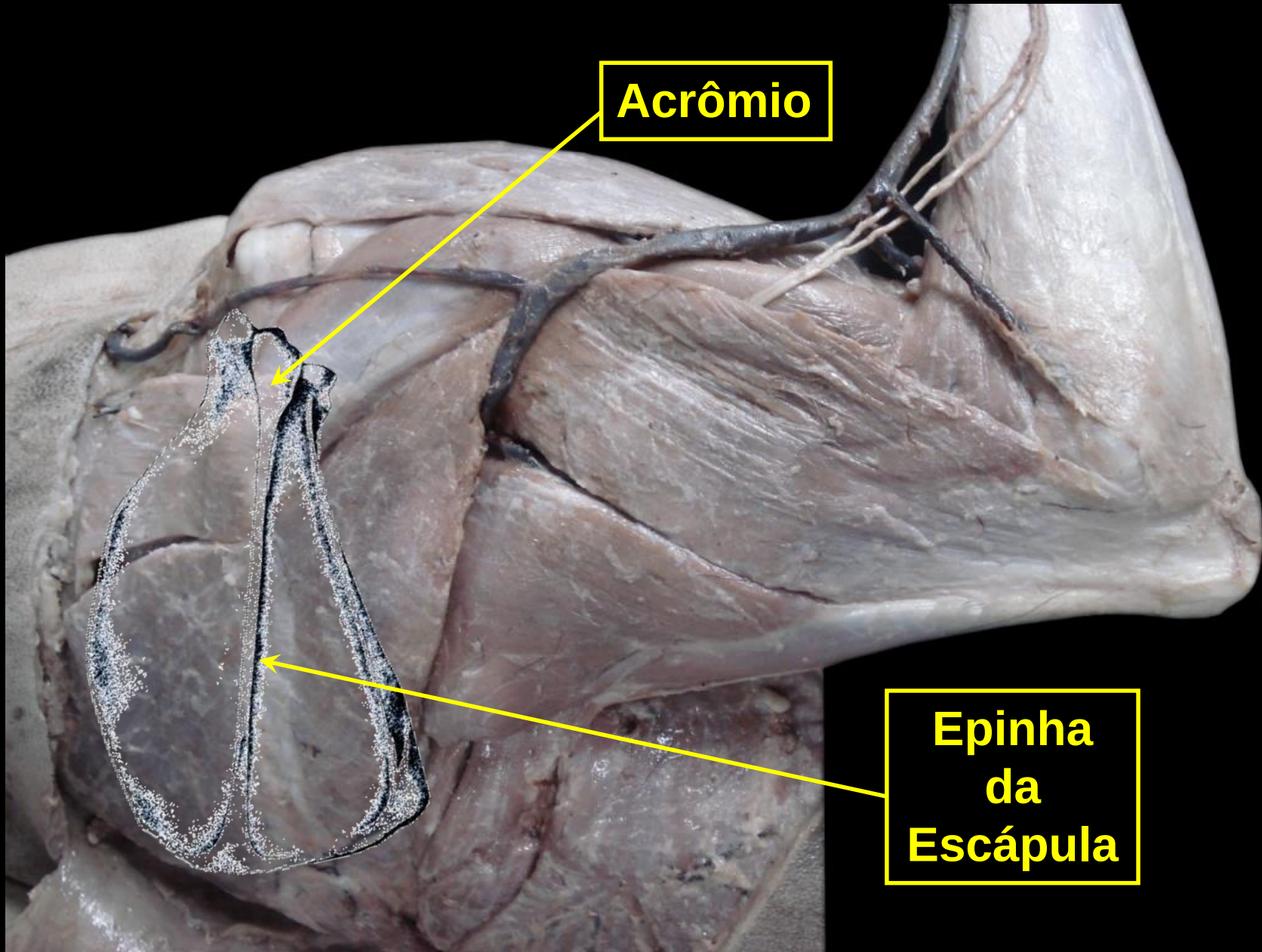

Acrômio

**Epinha
da
Escápula**

Decúbito Dorsal



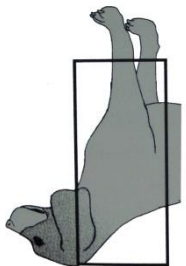

V. Omobraquial

M. Deltóide
Parte Acromial

V. Cefálica

M. Omotransversário

V. Axilobraquial

M. Deltóide
Parte Escapular

M. Trapézio
Parte Cervical

Decúbito Dorsal



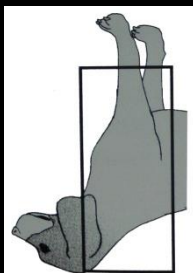

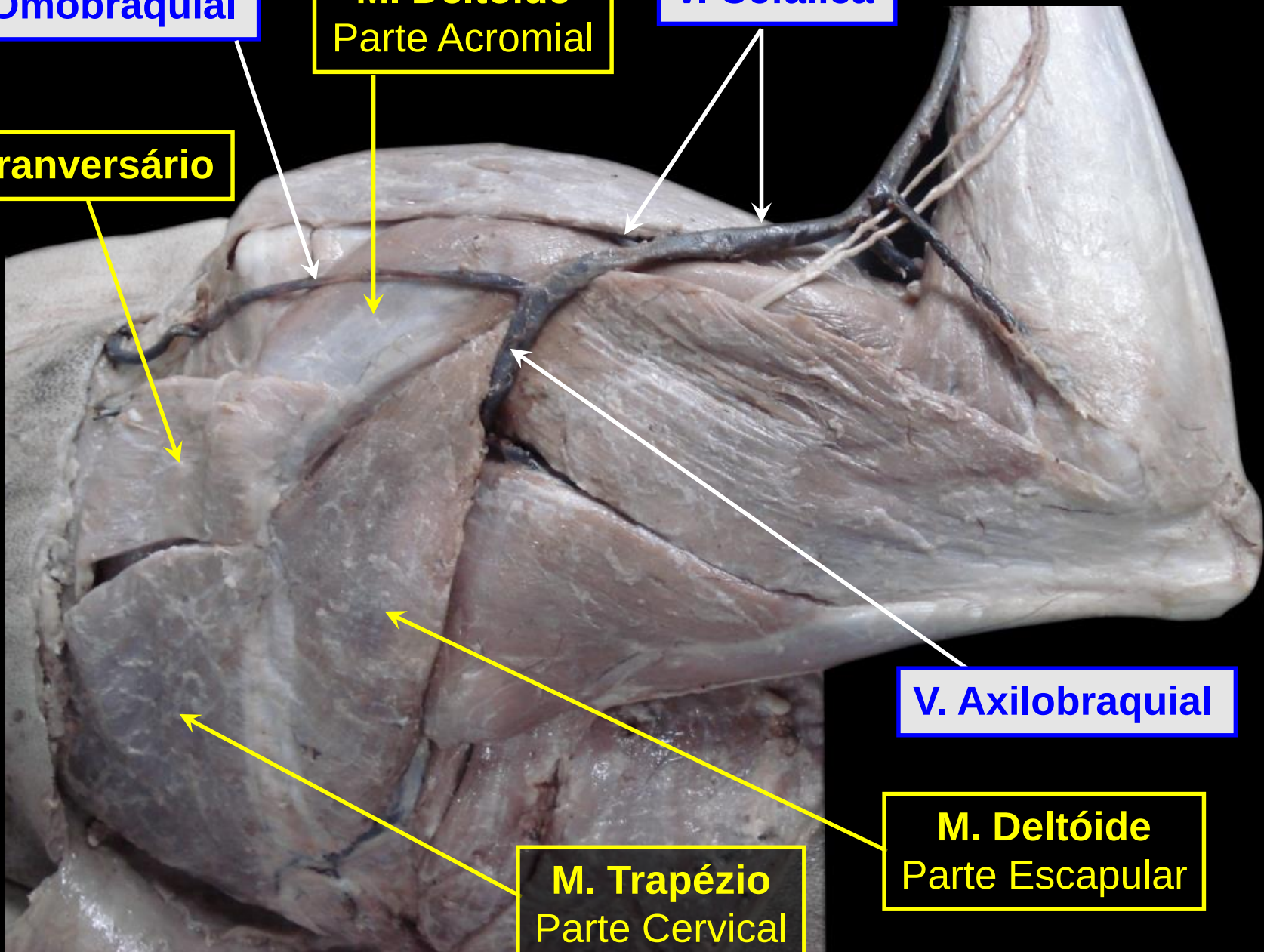

Rg. ESCAPULAR – Vista Lateral Profunda

*Nn. para o
M. Deltóide

*Nn. para o
M. Redondo
Menor e
Cápsula
Articular

*Rr. N. Axilar

M. Deltóide
Parte Escapular *

V. Axilobraquial

**M. Redondo
Menor**

M. Tríceps
Cabeça Longa

M. Infra-espinhoso

V. Subescapular

Decúbito Dorsal



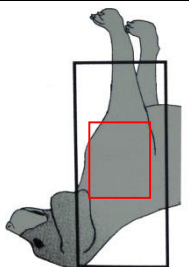

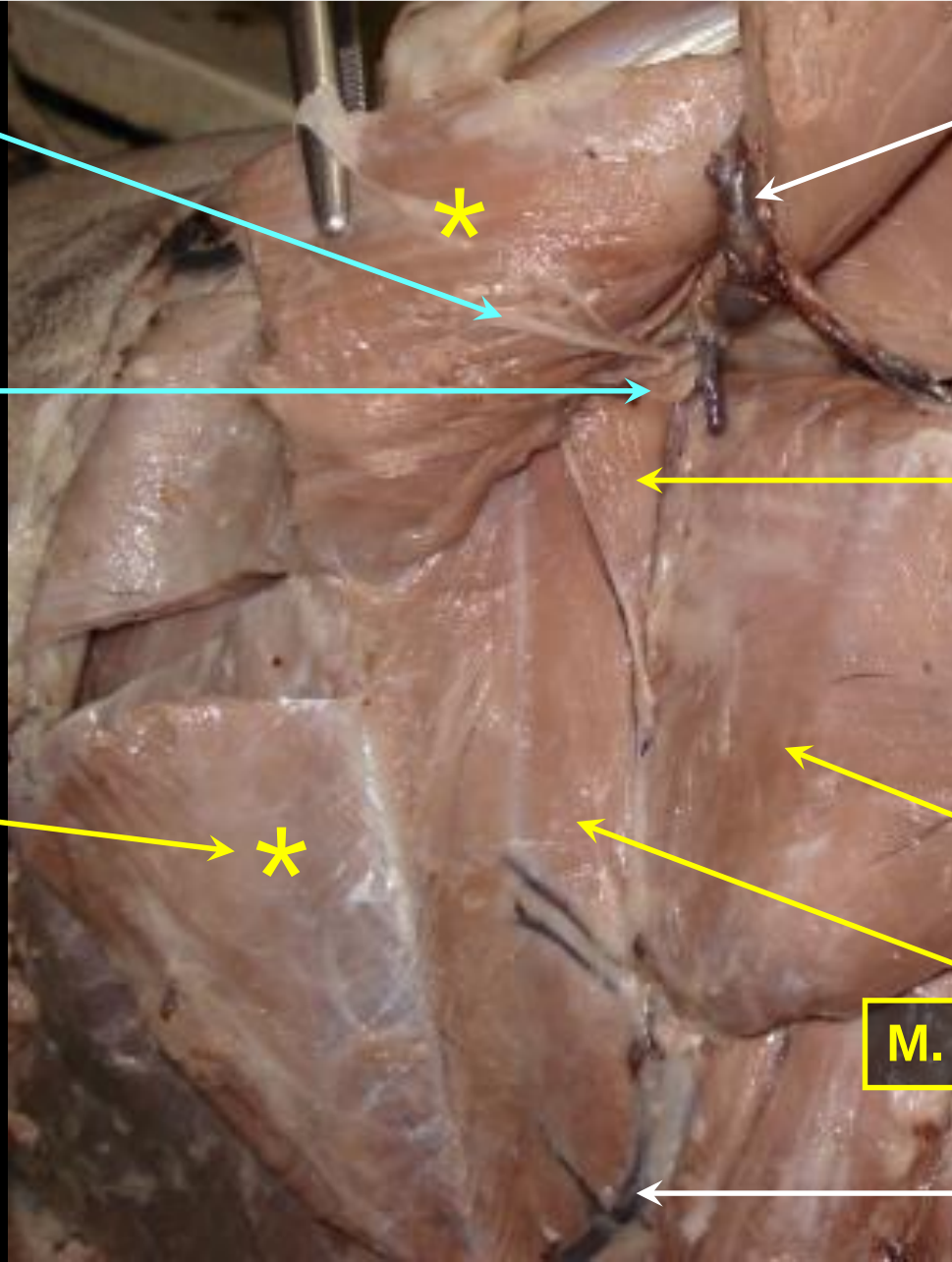

Rg. do BRAÇO – Vista Lateral Superficial

M. Braquiocefálico

V. Cefálica

V. Axiolobraquial

M. Braquial

M. Tríceps
Cabeça Lateral

M. Tríceps
Cabeça Longa

M. Extensor Radial
do Carpo

Rr. Superficiais
(Medial e Lateral)
do N. Radial



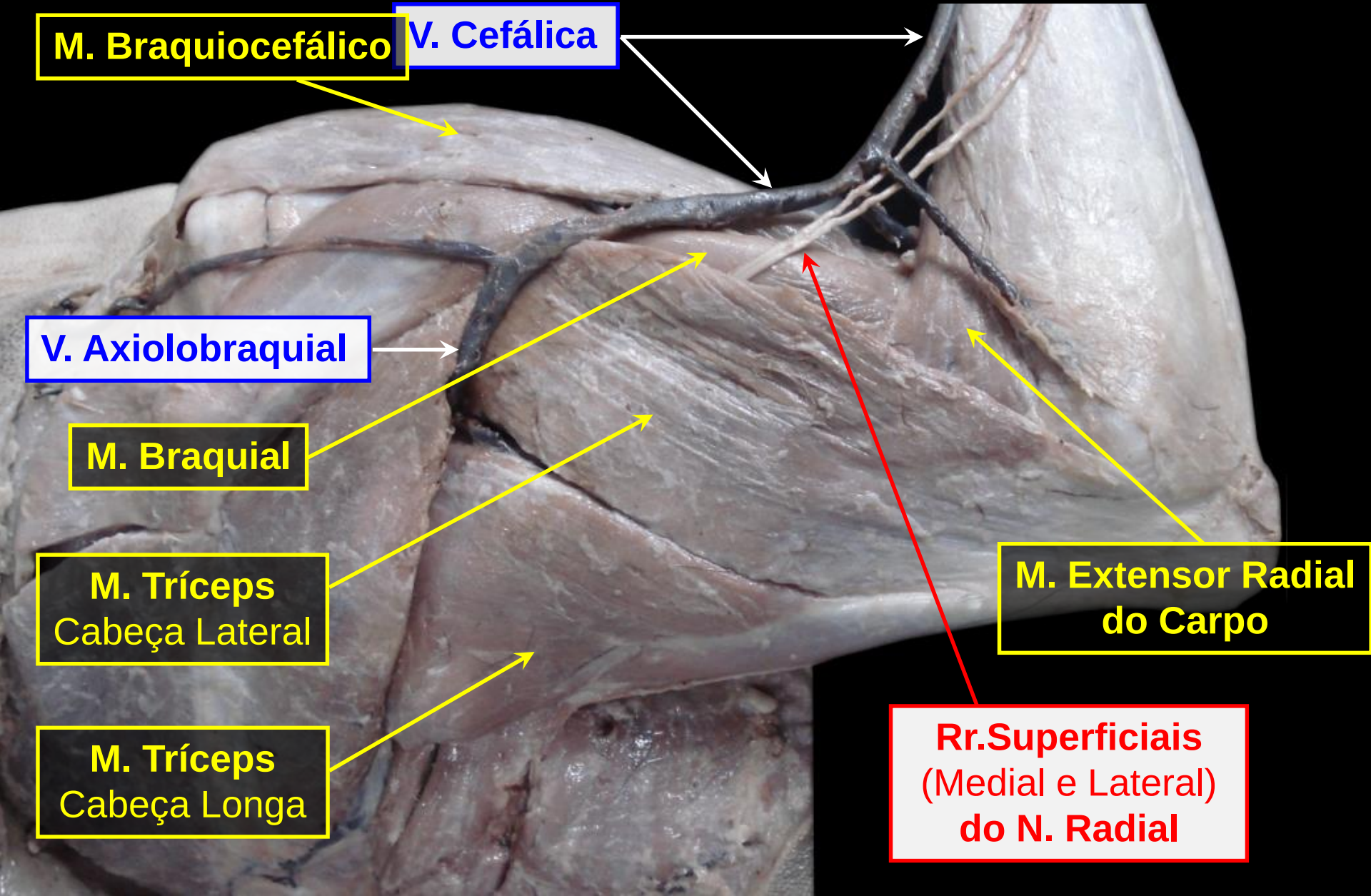

Rg. do BRAÇO – Vista Lateral Profunda



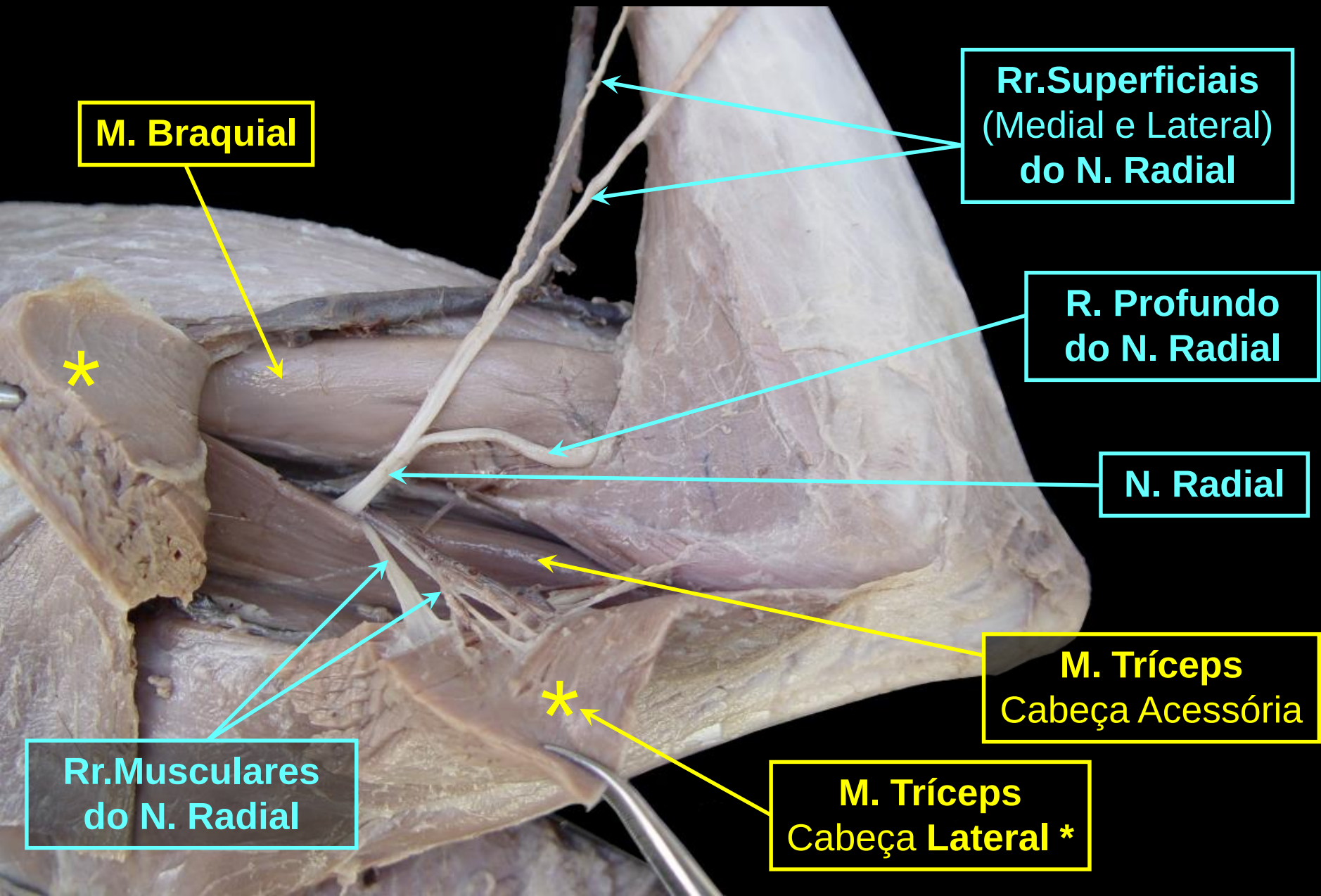

**M. Tríceps
Cabeça Acessória**

N. Radial

A. Colateral Radial

V. Colateral Radial

**Rr. Musculares
do N. Radial**



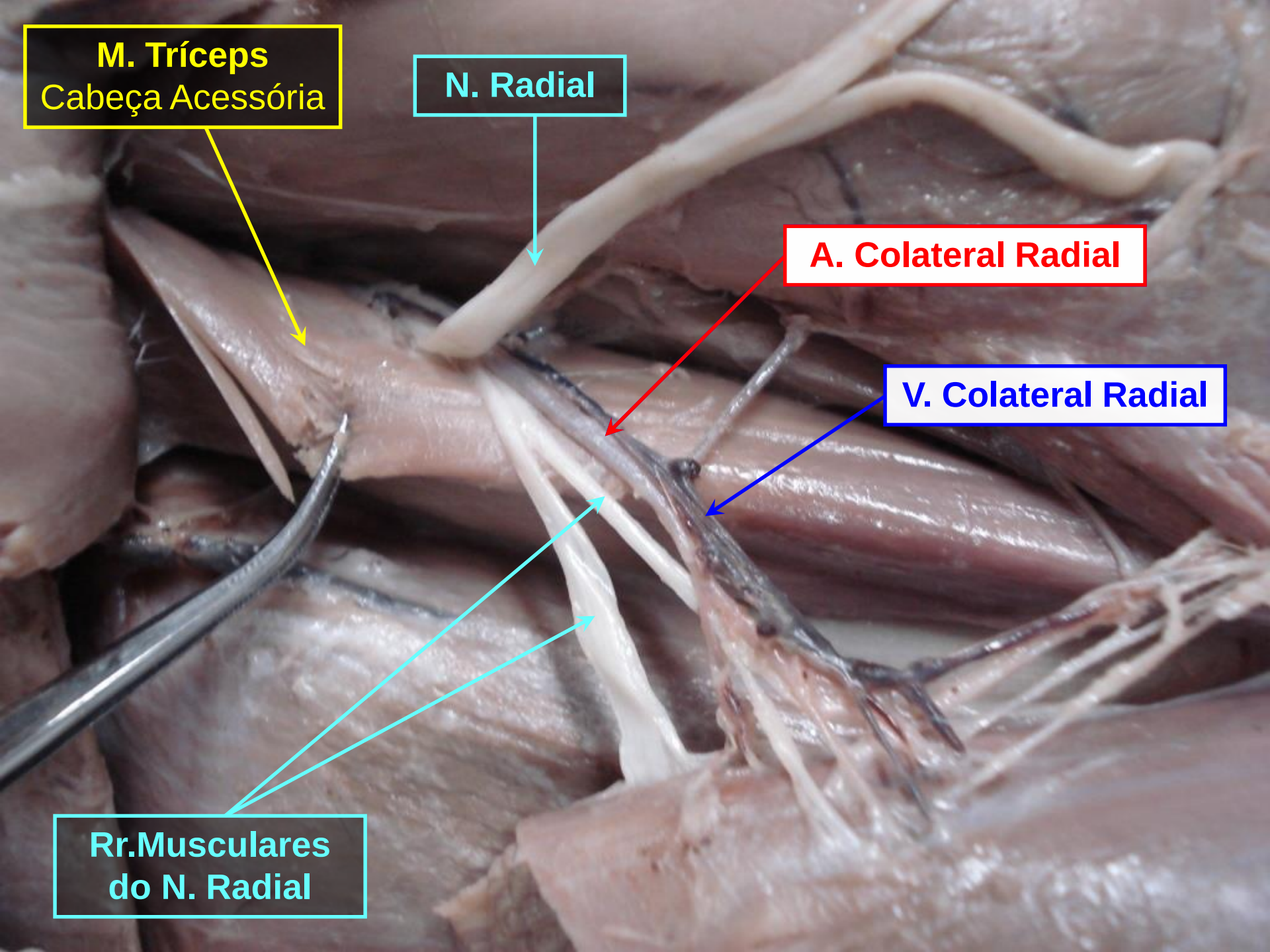

**Rg. do
ANTEBRAÇO –
Vista Lateral**



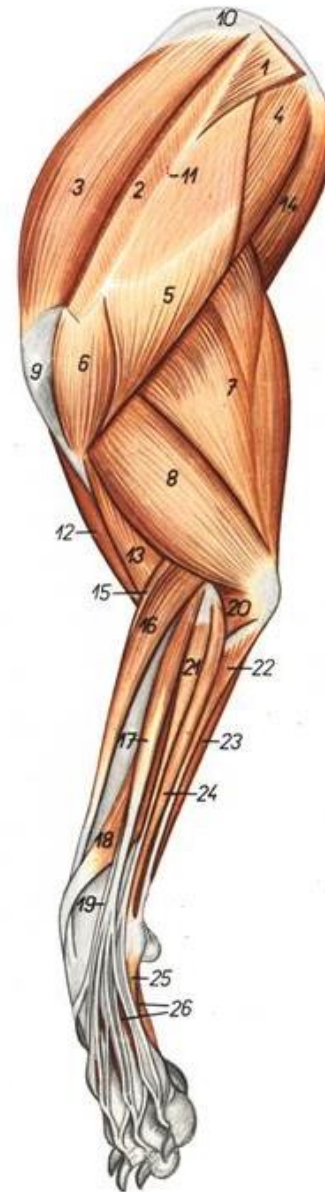

Rg. do BRAÇO – Vista Medial Superficial



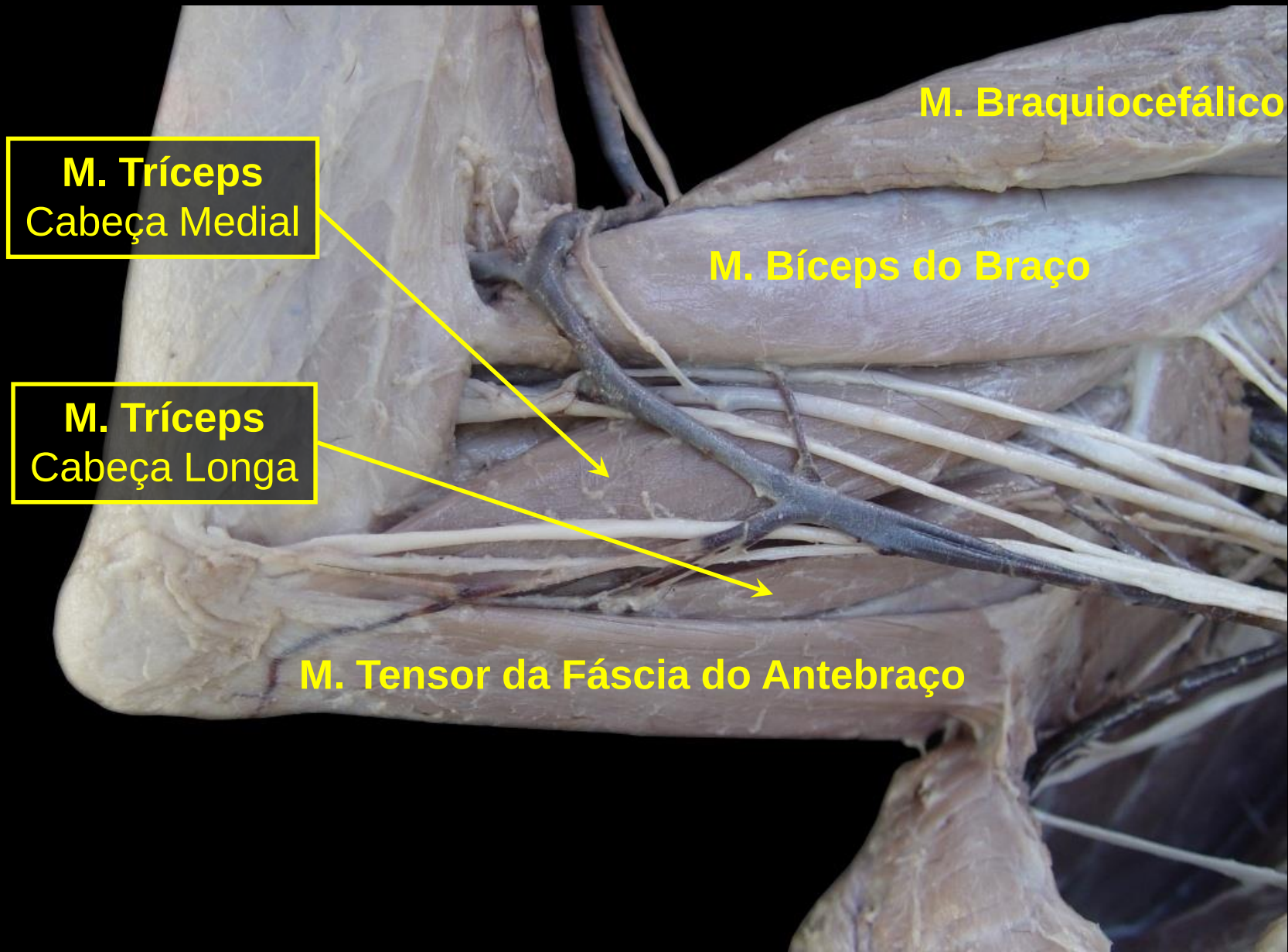

Rg. do BRAÇO – Vista Medial Superficial

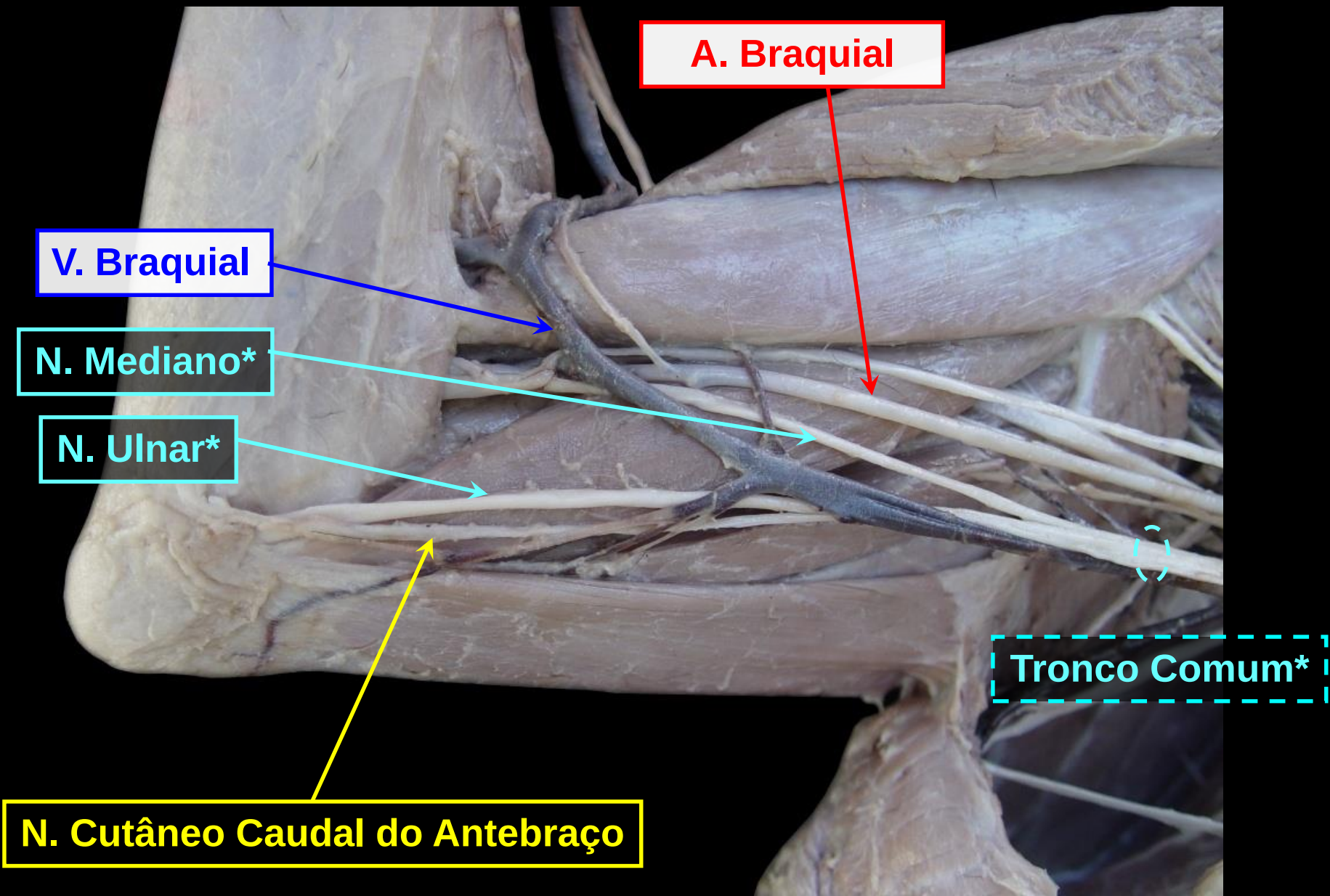

Rg. do BRAÇO – Vista Medial Superficial



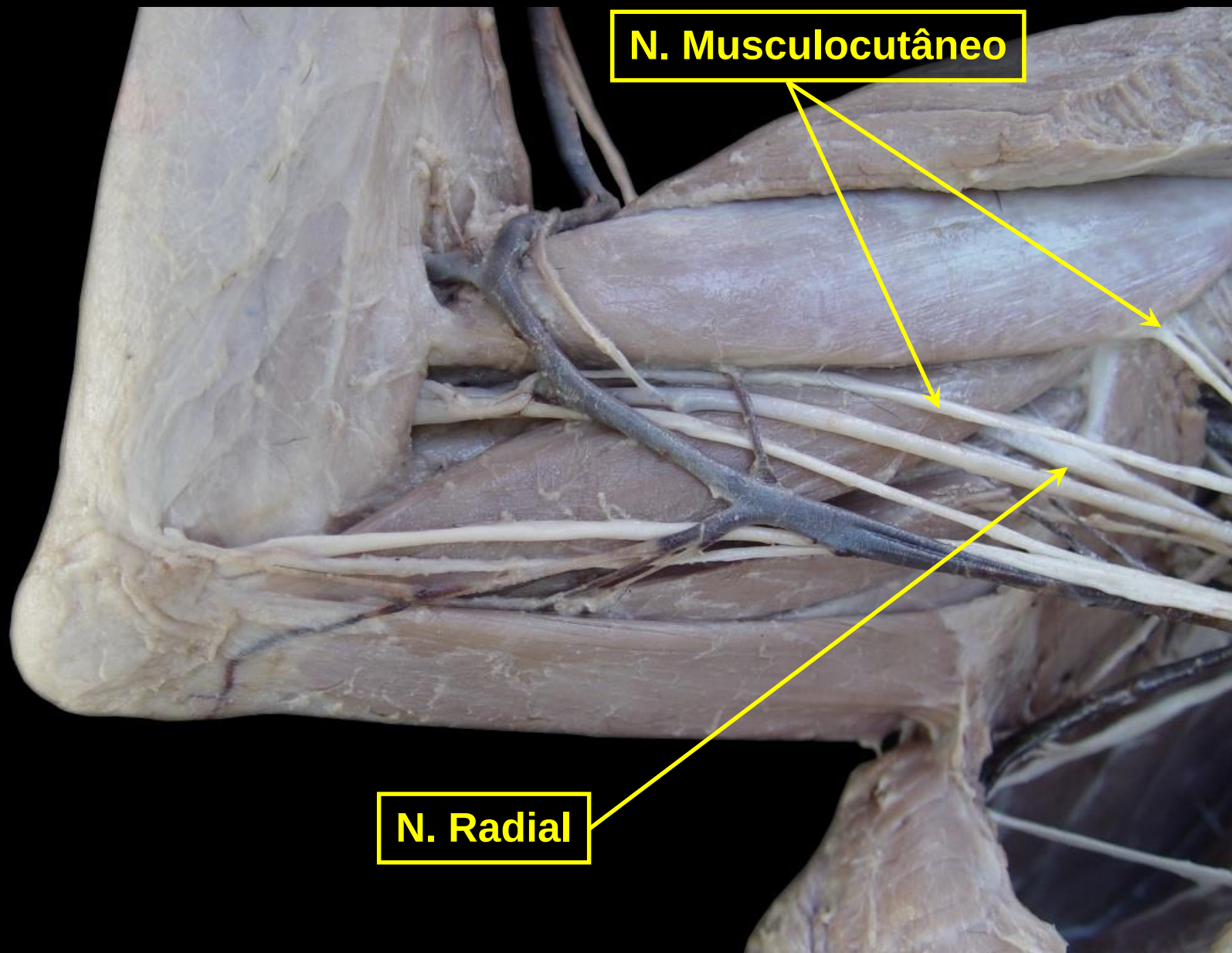

Rg. AXILAR





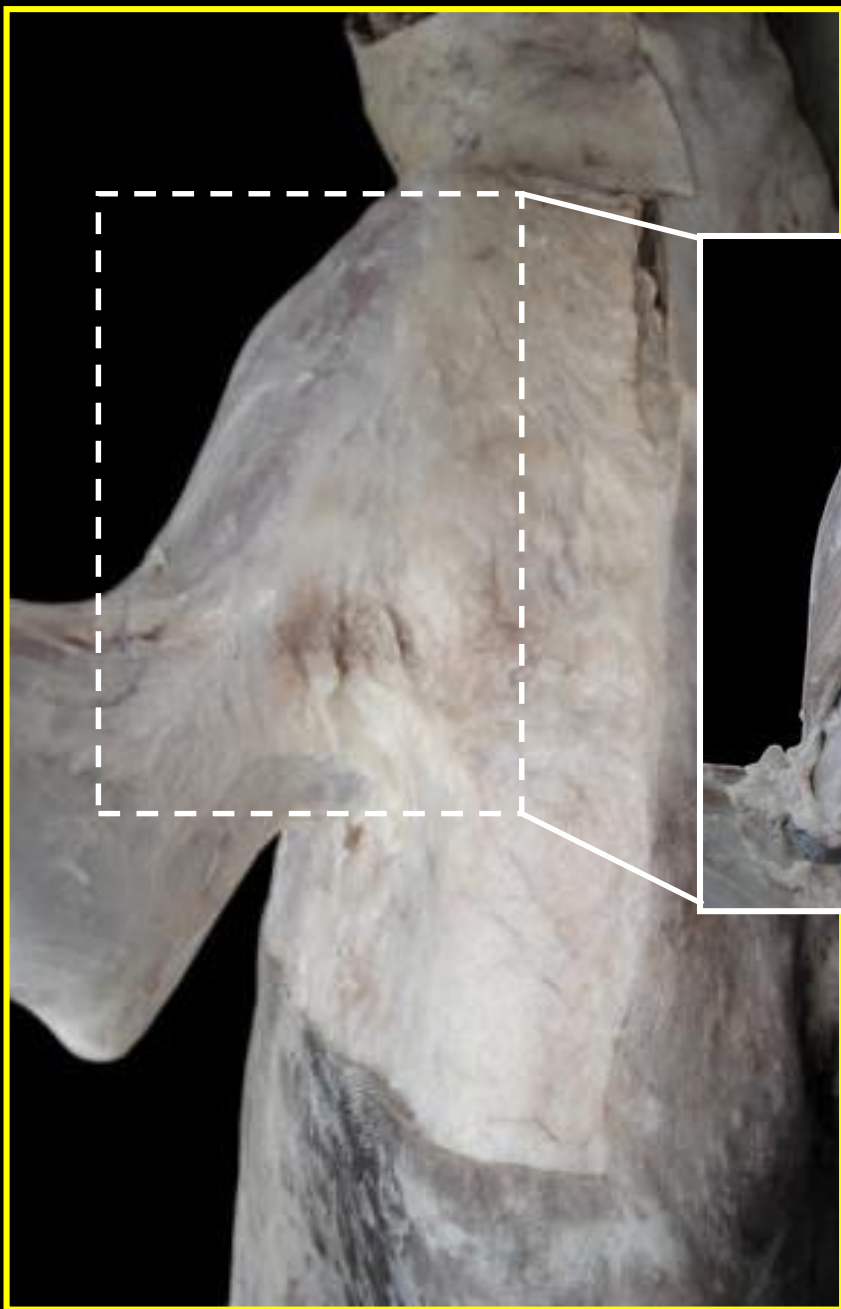

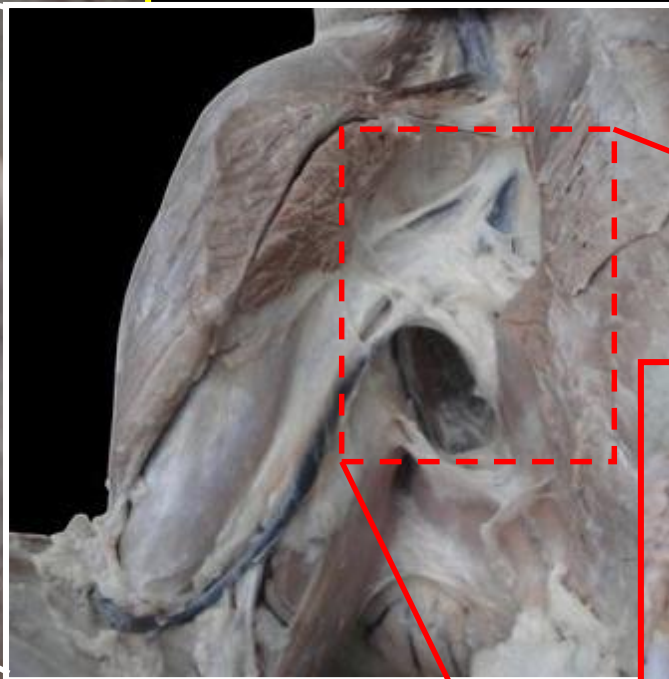

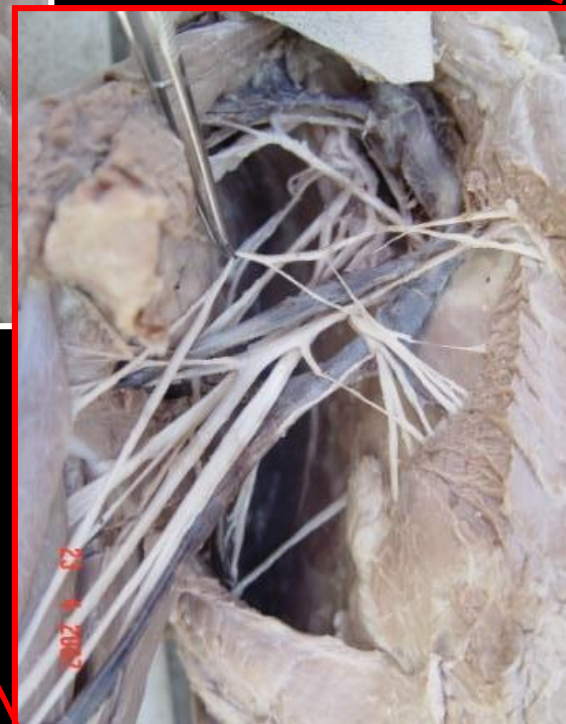

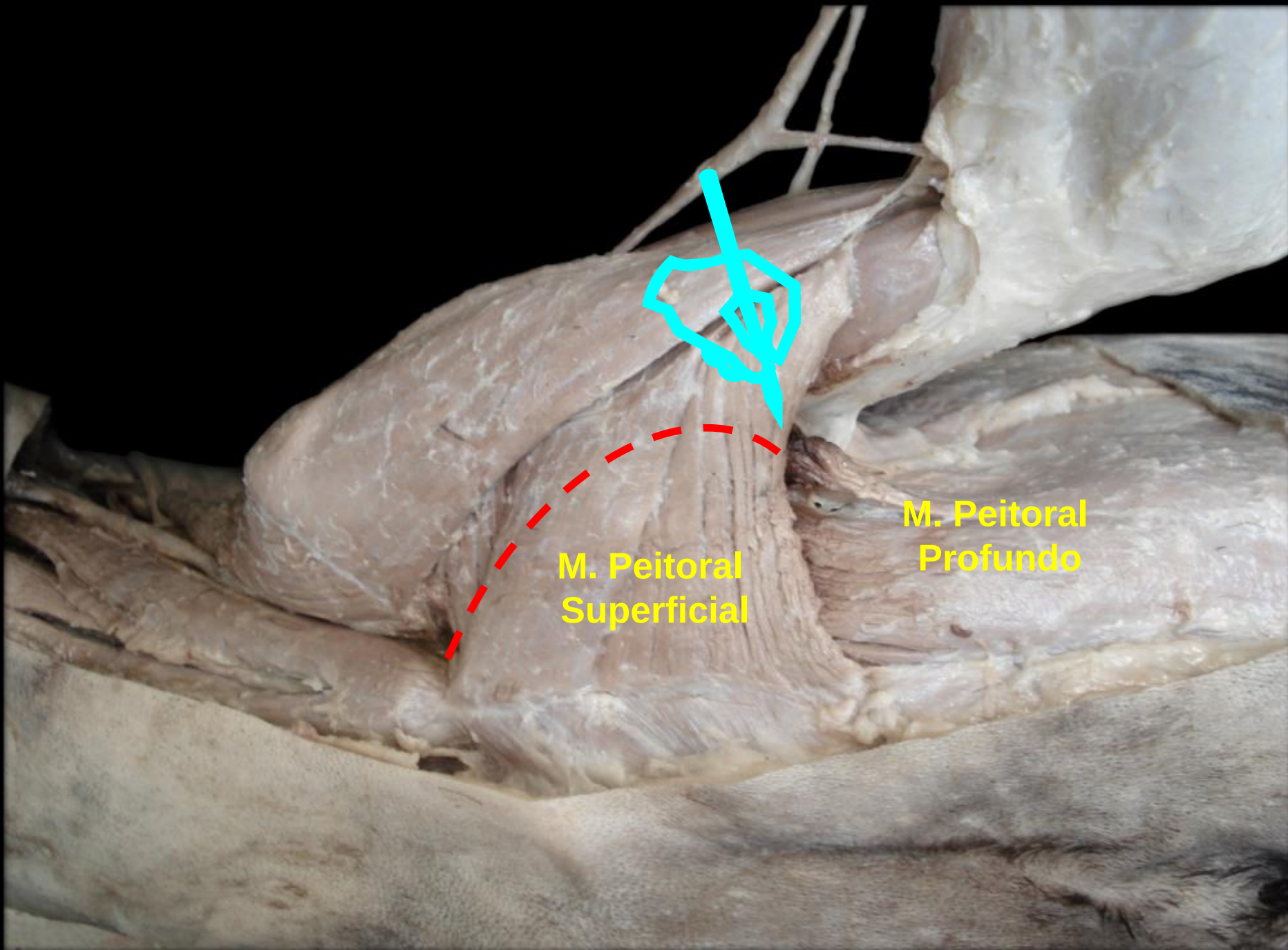

M. Pectoralis
Superficial

M. Pectoralis
Profundus

**M. Peitoral
Superficial**



**M. Peitoral
Profundo**

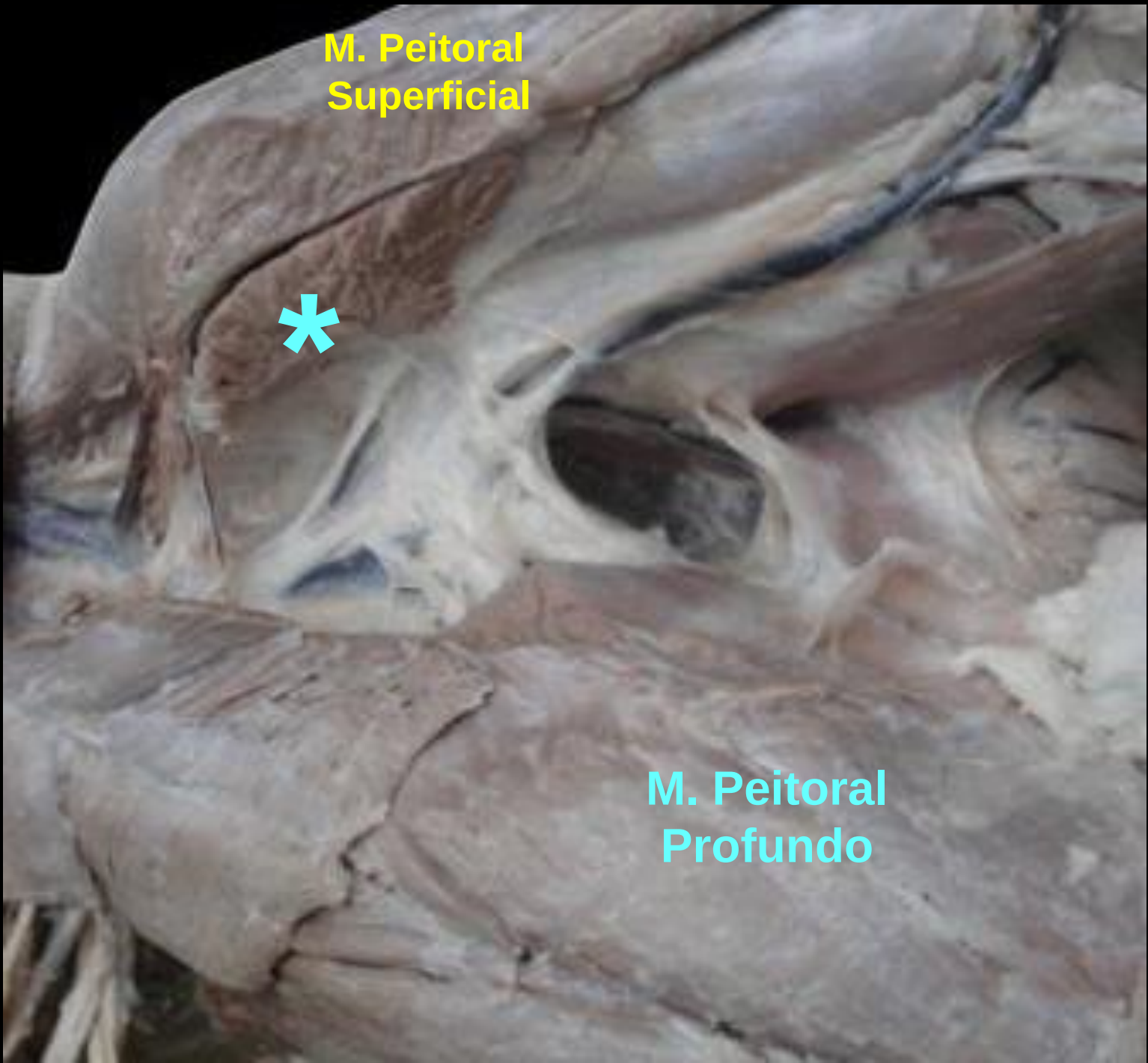

Nn. ESPINHAIS

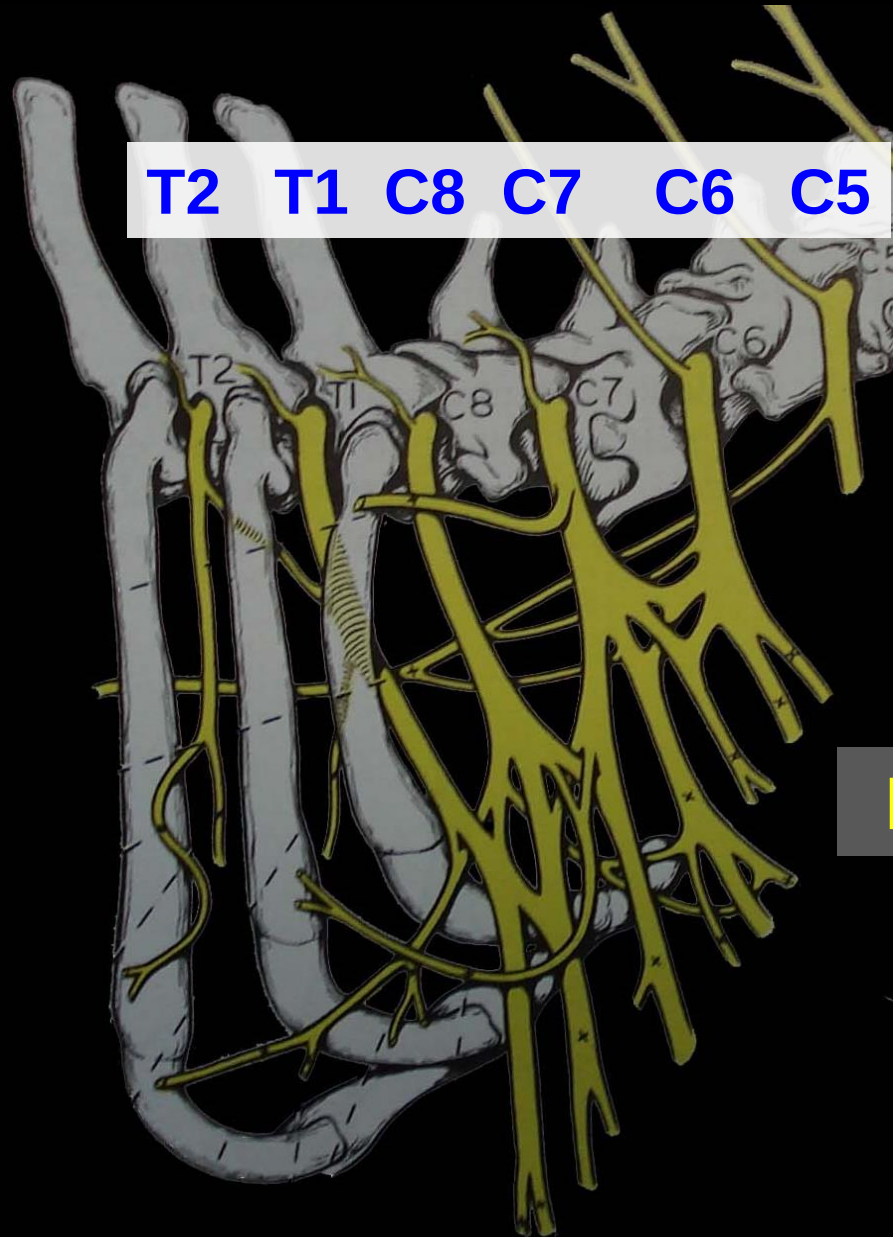

Plexo Braquial

PLEXO BRAQUIAL



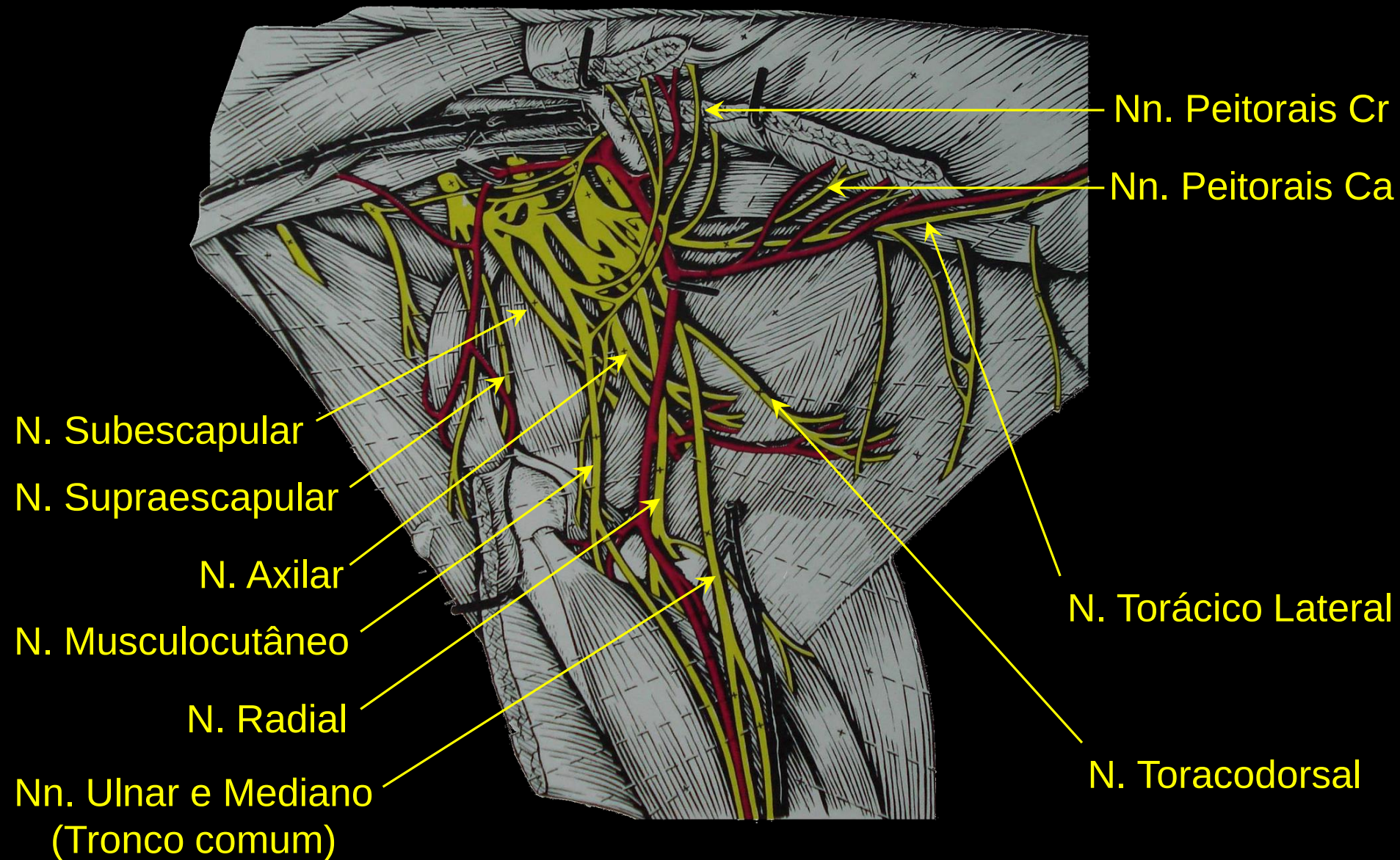

Raízes dos Nn. Espinhais



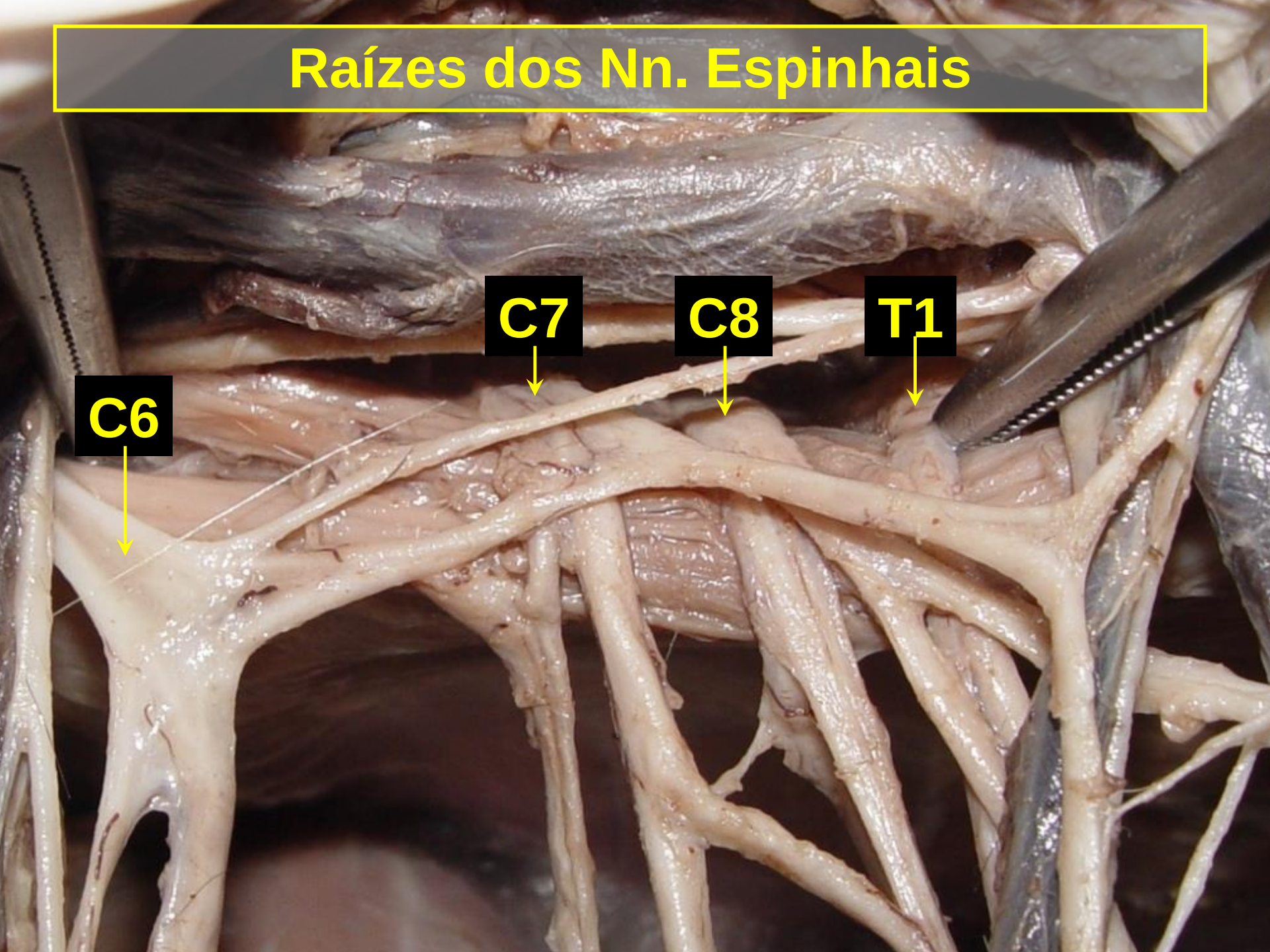

Rg. AXILAR Profunda



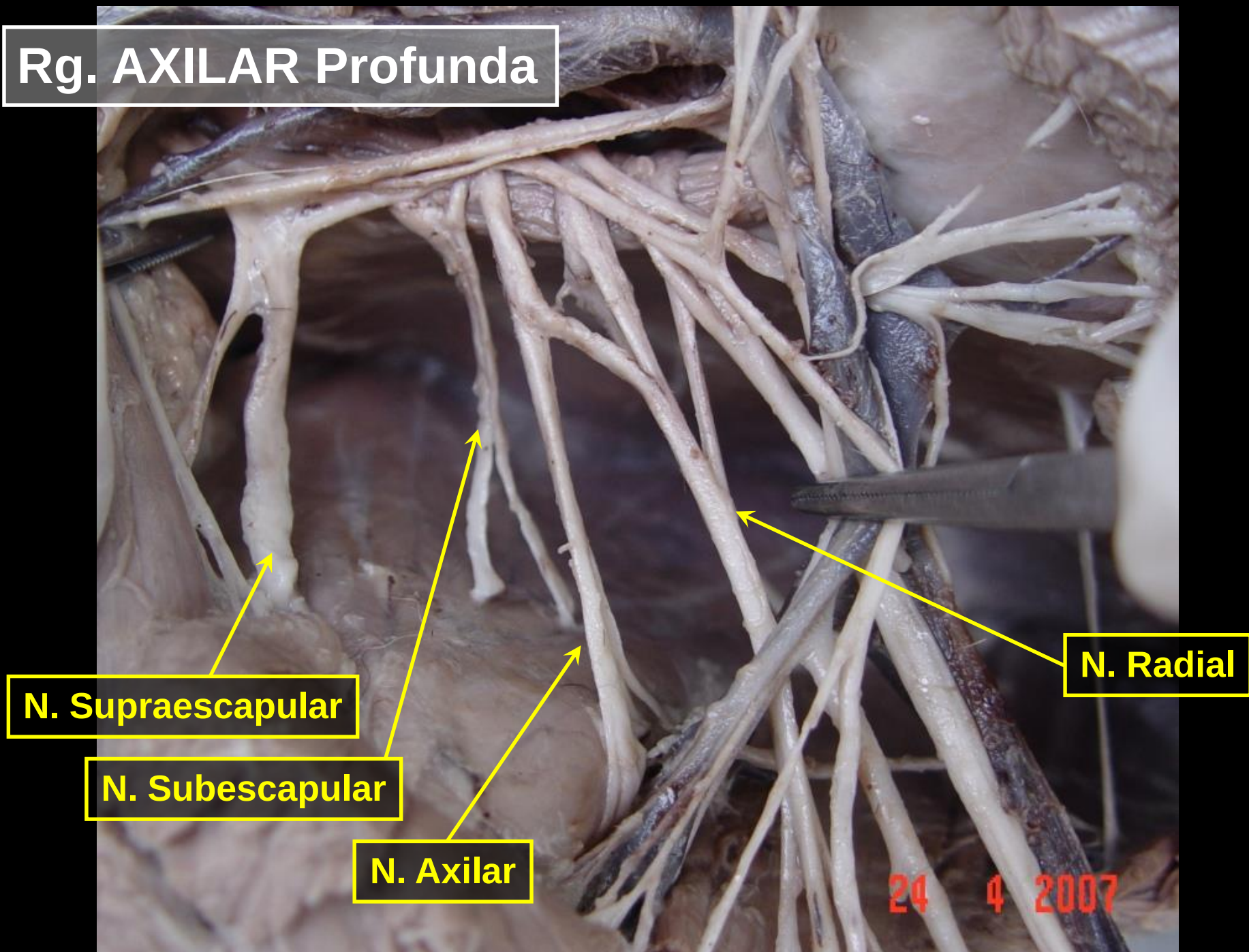

24 4 2007



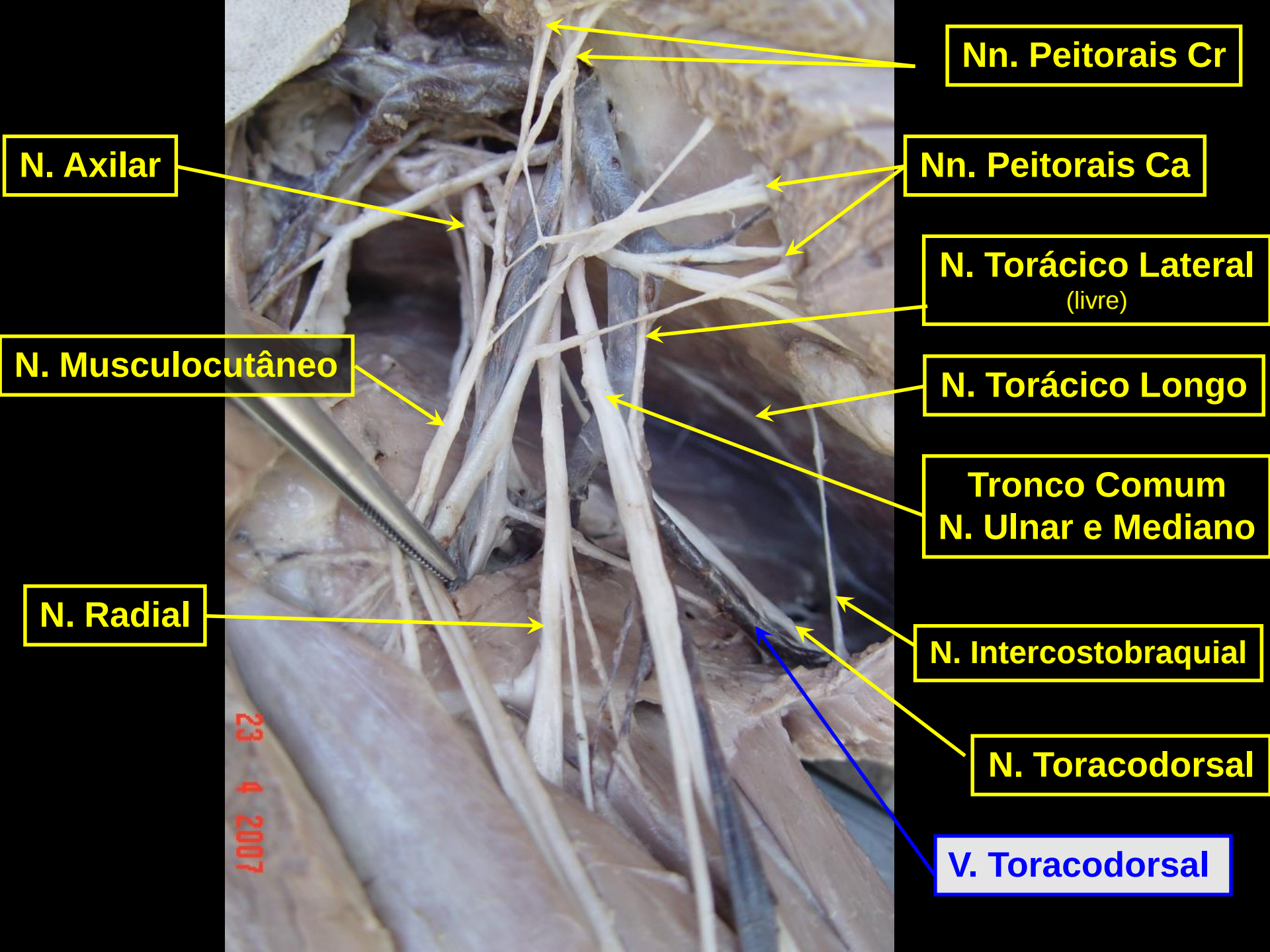

Nn. Peitorais Cr

Nn. Peitorais Ca

N. Torácico Lateral
(livre)

N. Torácico Longo

Tronco Comum
N. Ulnar e Mediano

N. Intercostobraquial

N. Toracodorsal

V. Toracodorsal

N. Axilar

N. Musculocutâneo

N. Radial

23 4 2007



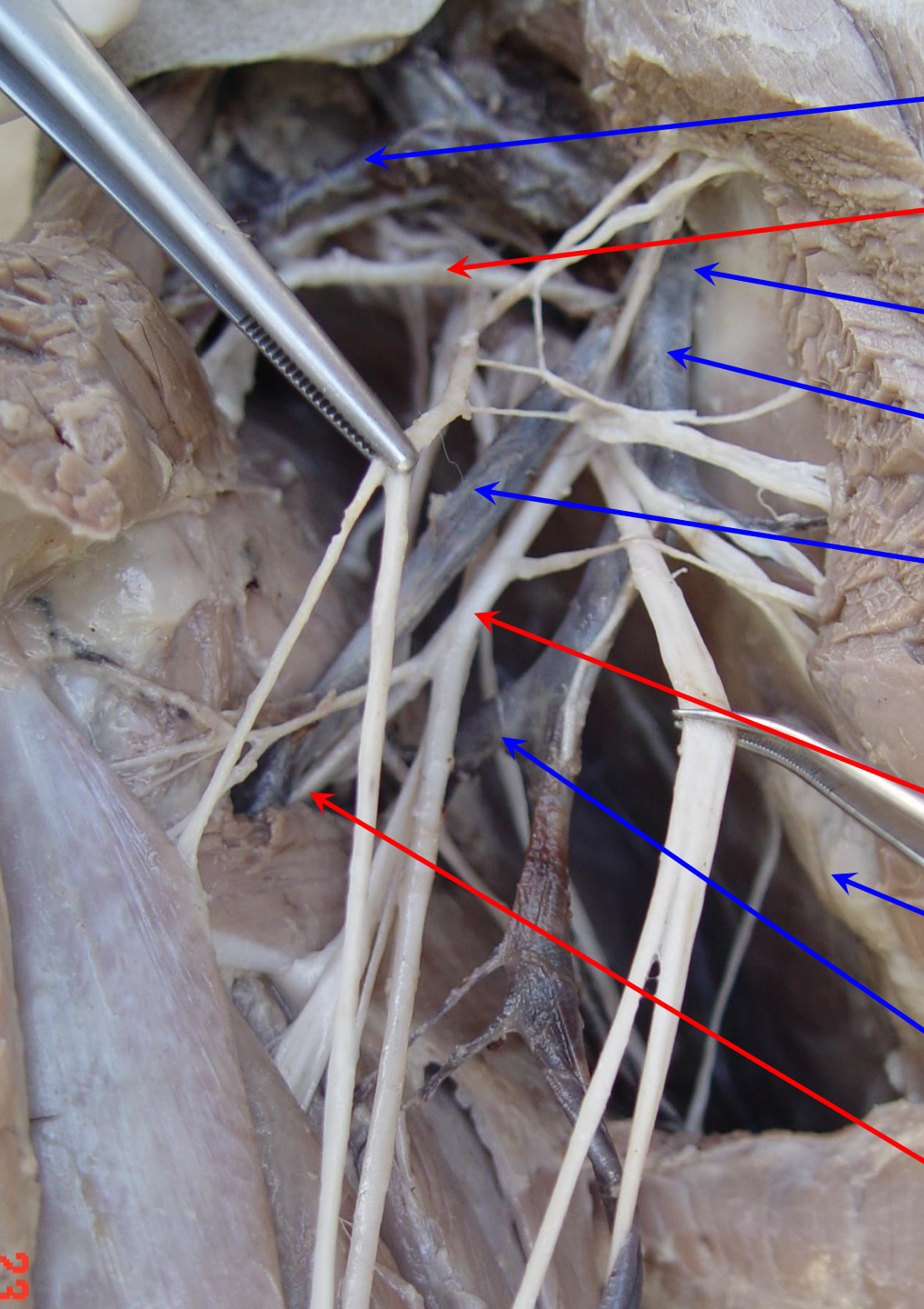

V. Cervical Superficial

A. Cervical Superficial

V. Subclávia

V. Braquial

V. Axilar

A. Axilar

Ln. Axilar

V. Subescapular

A. Subescapular

Rg. do ANTEBRAÇO – Vista Medial

Dog. Dissection of forearm. Medial view.

Figure 172

