TÓRAX







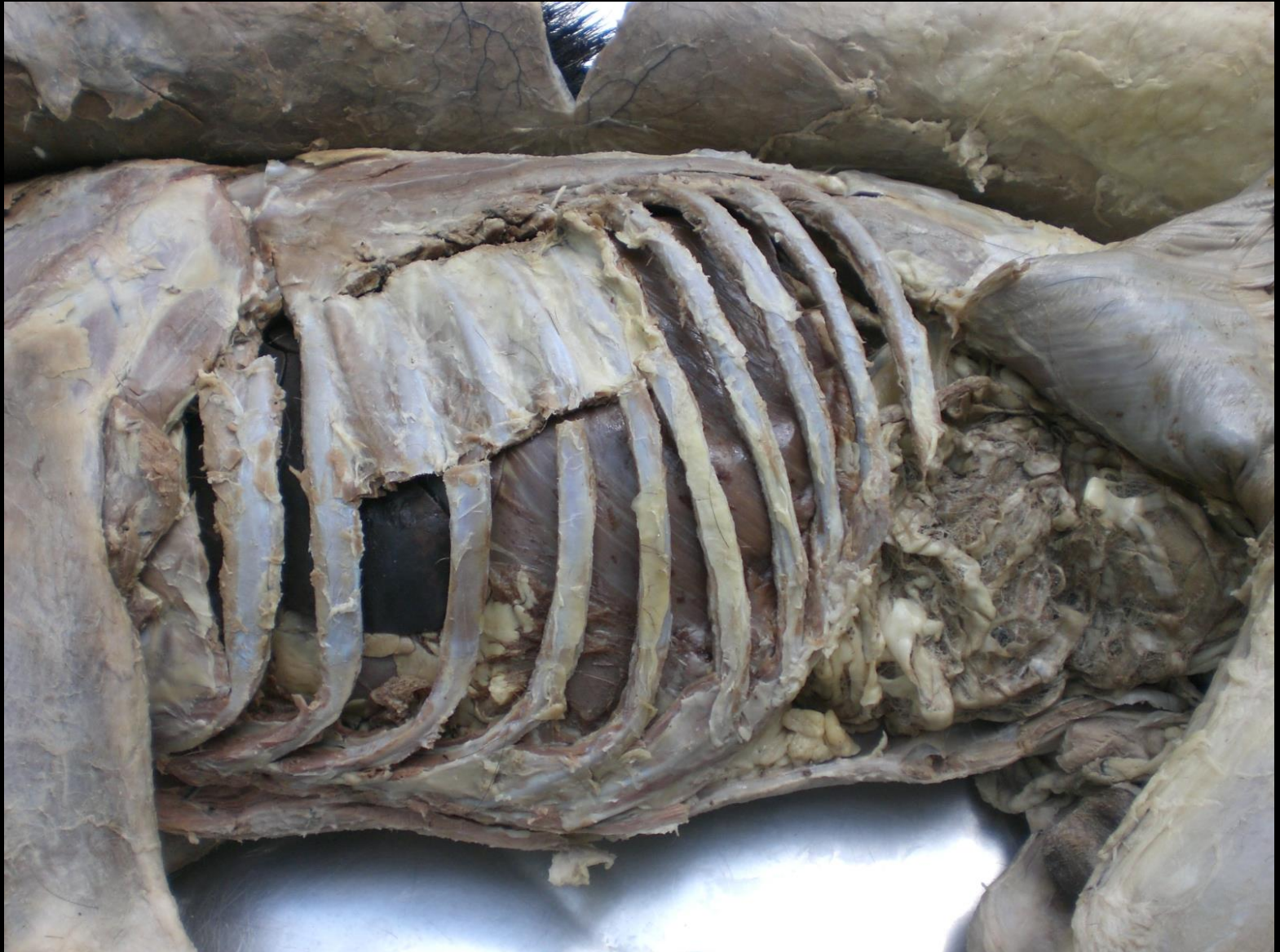

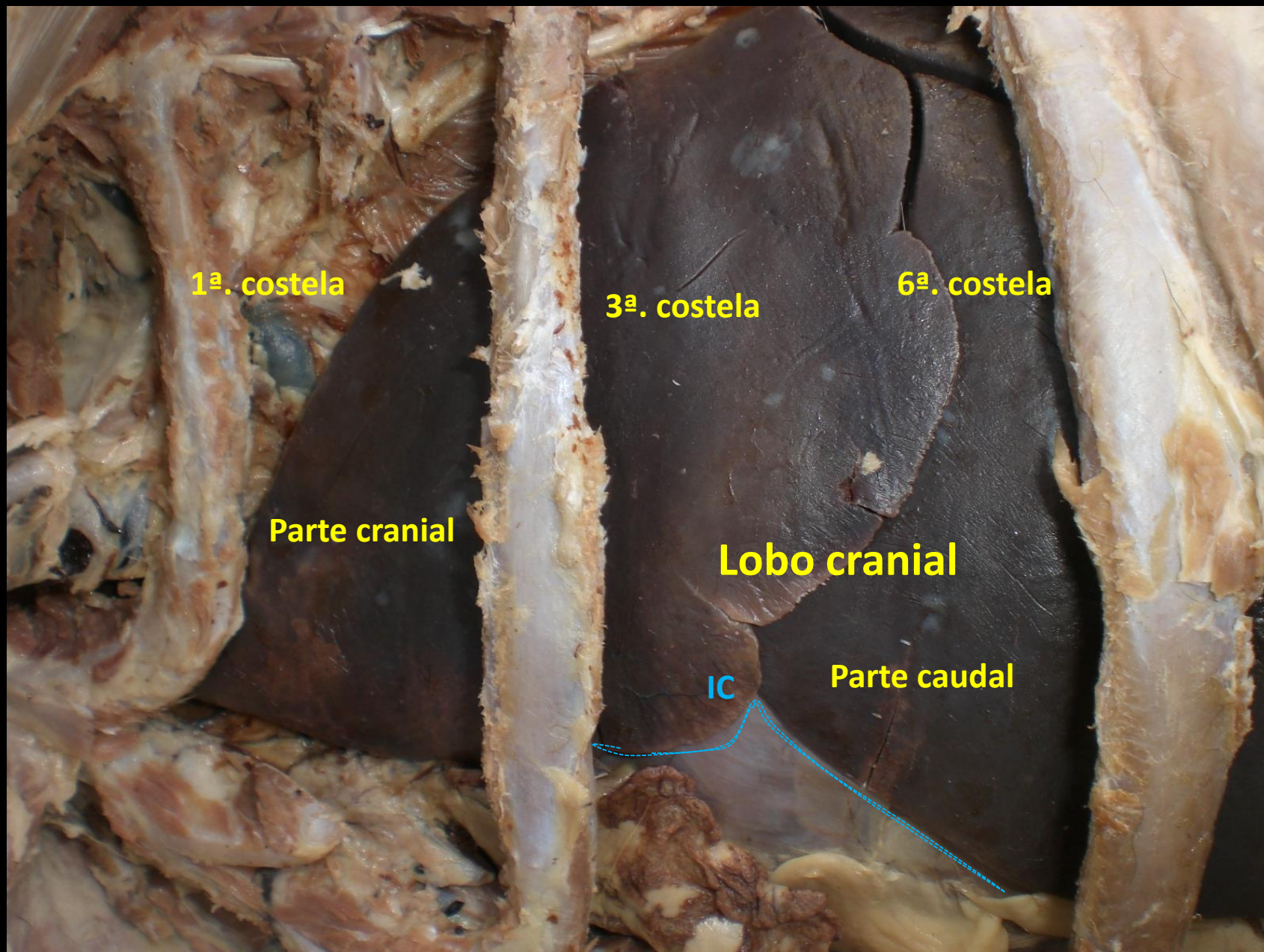

1ª. costela

3ª. costela

6ª. costela

Parte cranial

Lobo cranial

IC

Parte caudal



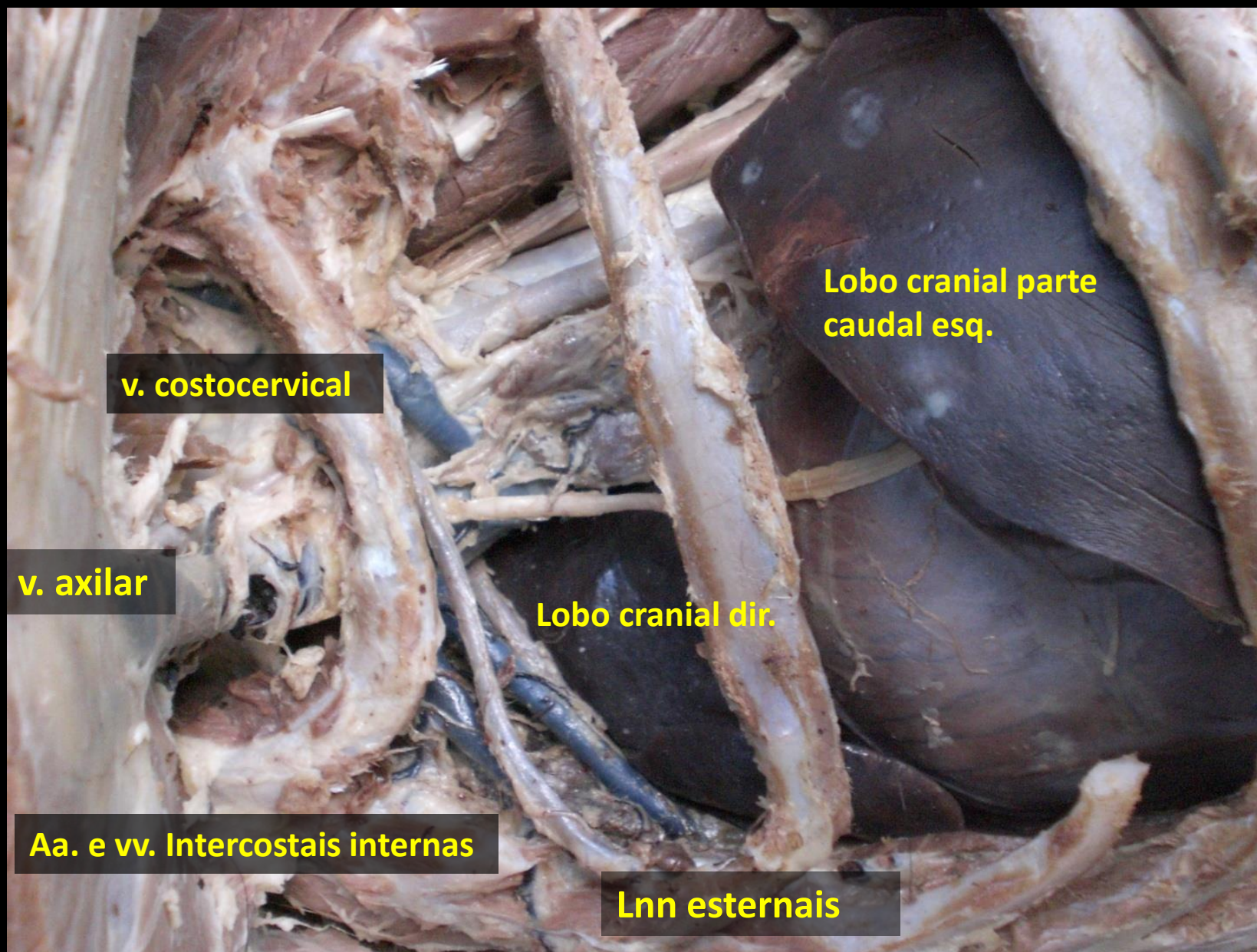

v. costocervical

**Lobo cranial parte
caudal esq.**

v. axilar

Lobo cranial dir.

Aa. e vv. Intercostais internas

Lnn esternais

Lnn mediastínicos cr.

esôfago

**Arco
aórtico**

traquéia

a. subclávia esq.

N. frênico





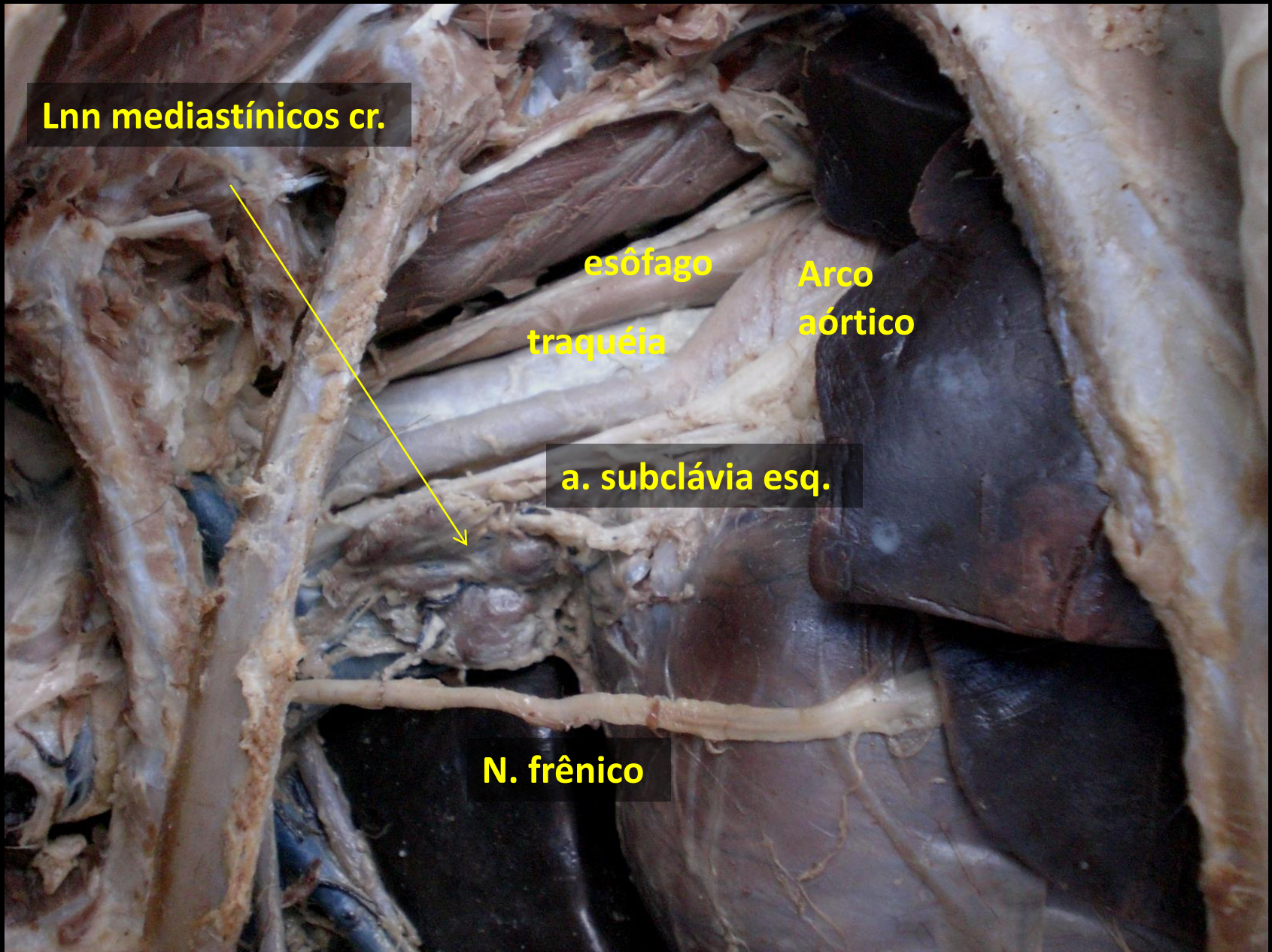

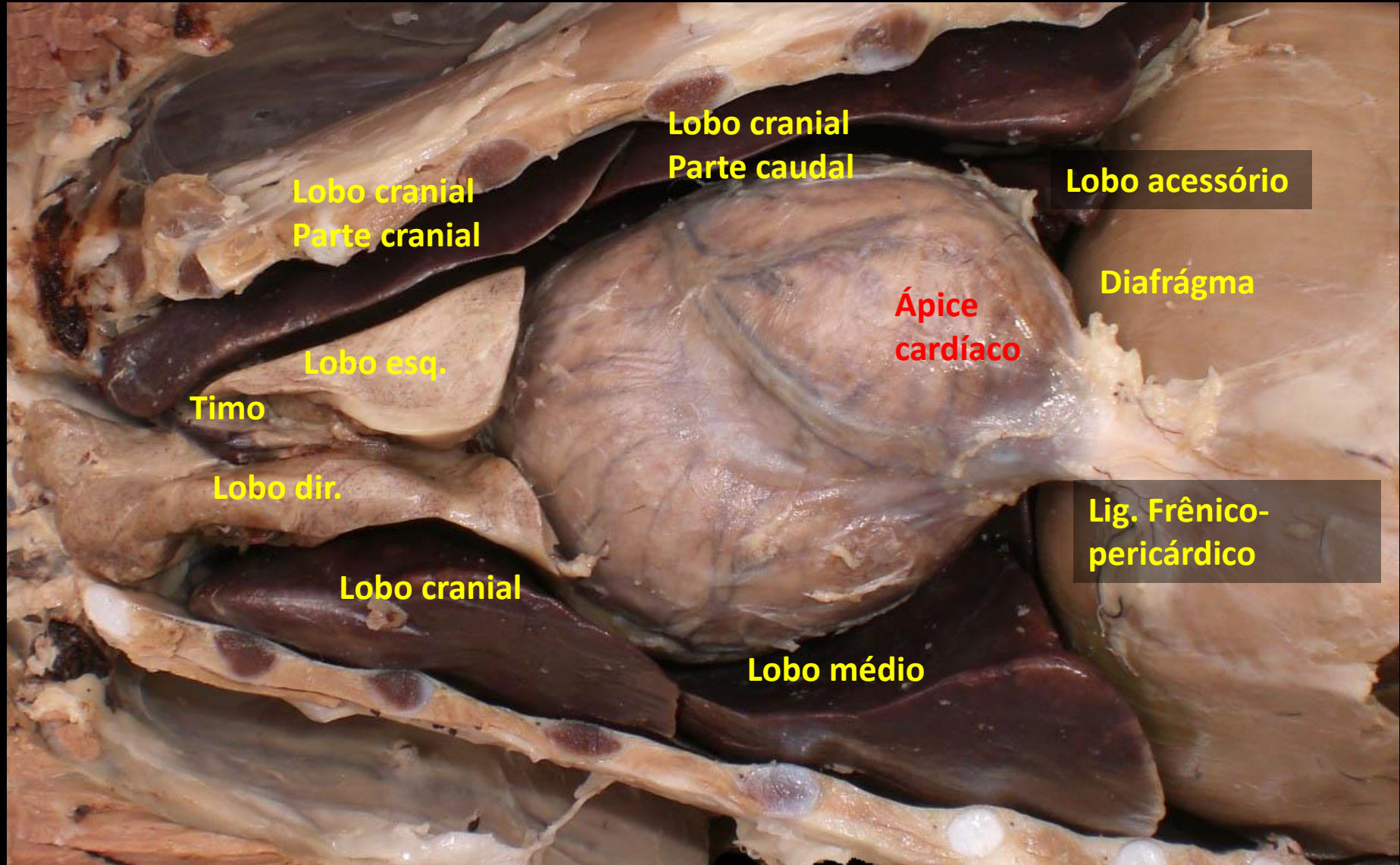

Lobo cranial
Parte caudal

Lobo acessório

Lobo cranial
Parte cranial

Diafragma

Ápice
cardíaco

Lobo esq.

Timo

Lobo dir.

Lig. Frênico-
pericárdico

Lobo cranial

Lobo médio