



UNIVERSIDADE DE SÃO PAULO
Faculdade de Medicina Veterinária e Zootecnia
Curso de Medicina Veterinária



ANATOMIA VETERINÁRIA APLICADA

Rg. TORÁCICA

(Espécie Canina)



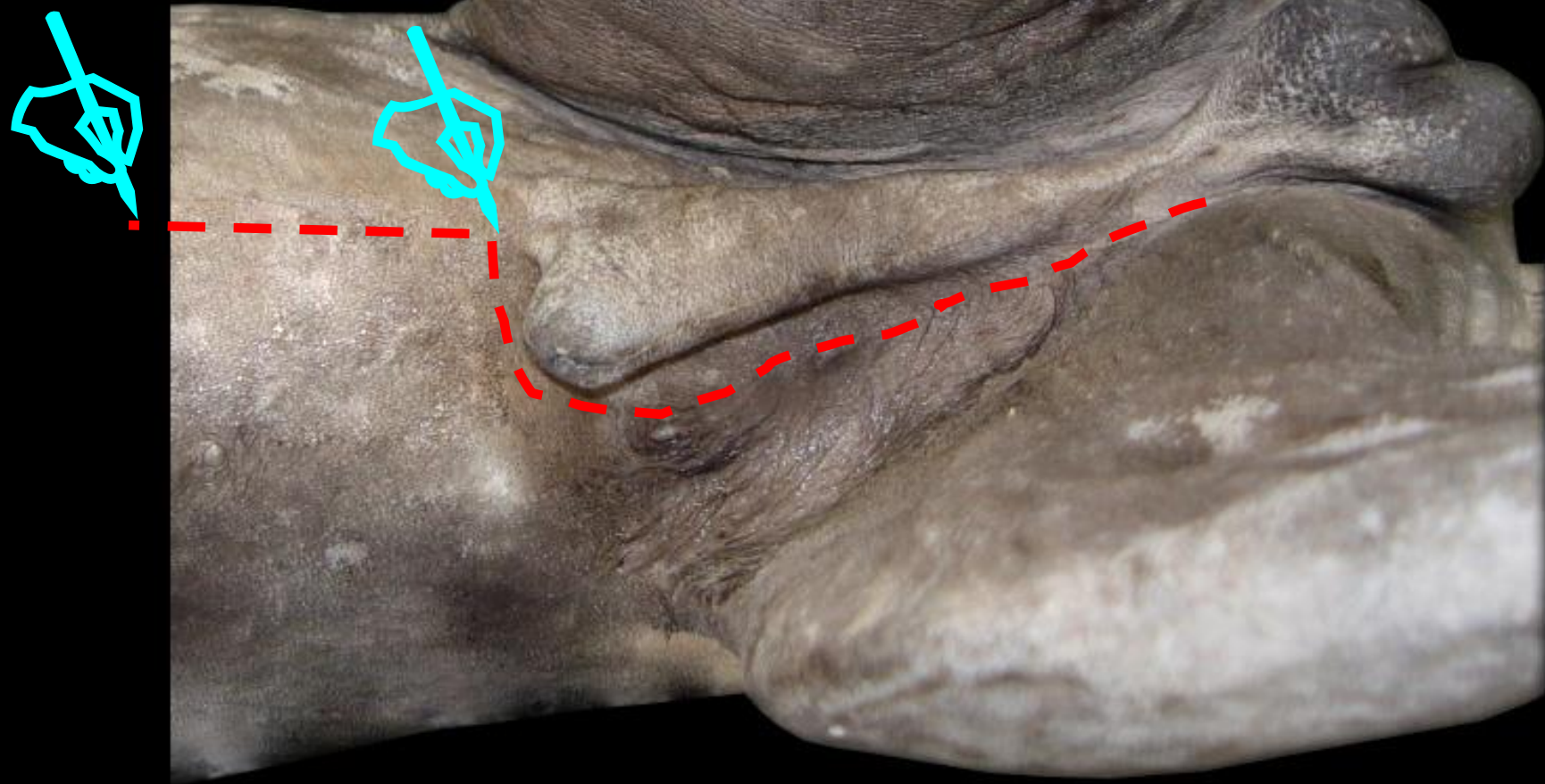

M. Cutâneo do Tronco

**V. Epigástrica
Superficial Cranial**



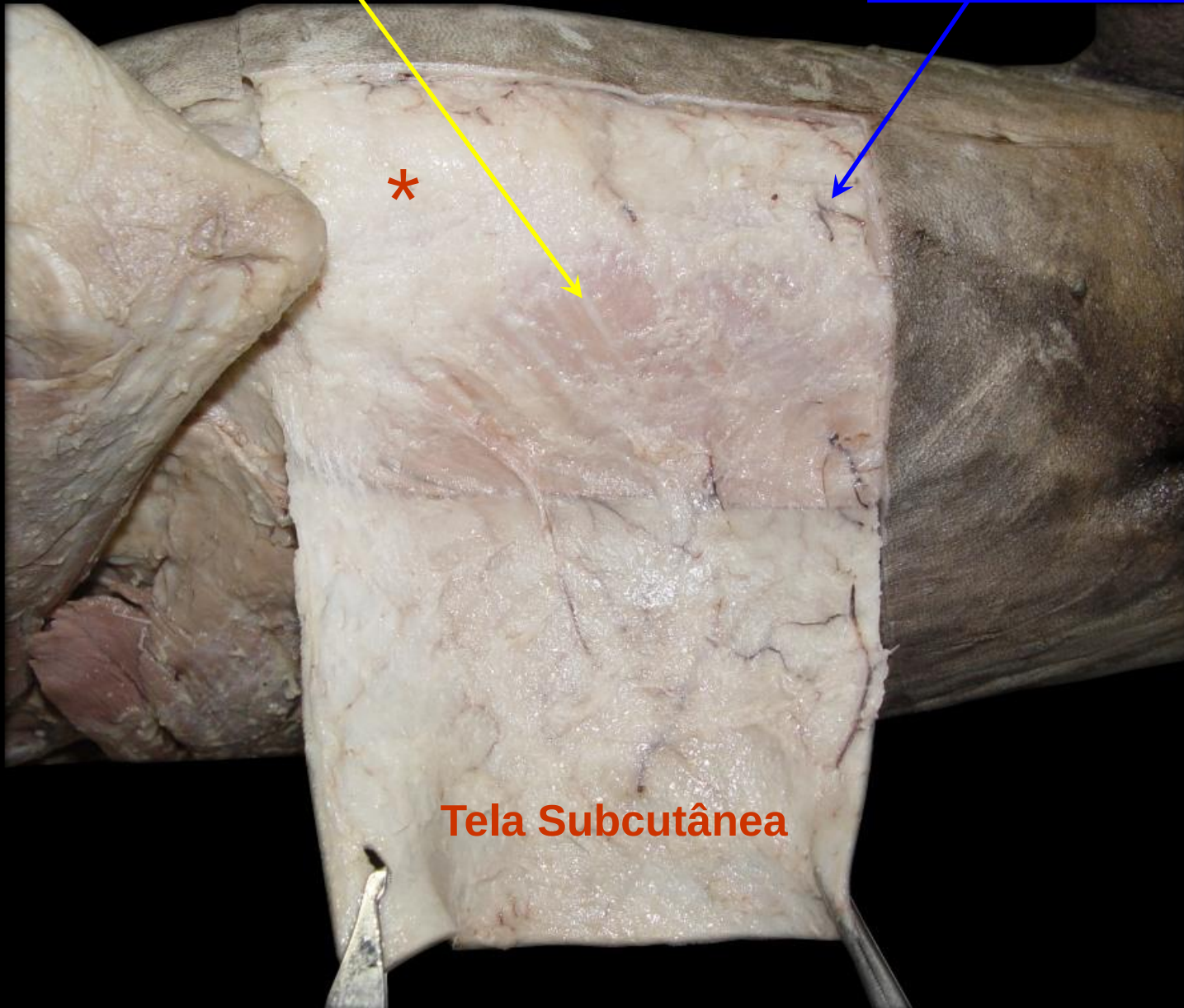

Tela Subcutânea

M. Grande Dorsal

M. Trapézio
Parte Torácica

M. Cutâneo do Tronco

M. Peitoral Profundo

GII. Mamárias Torácicas
(Pares Cranial e Caudal)



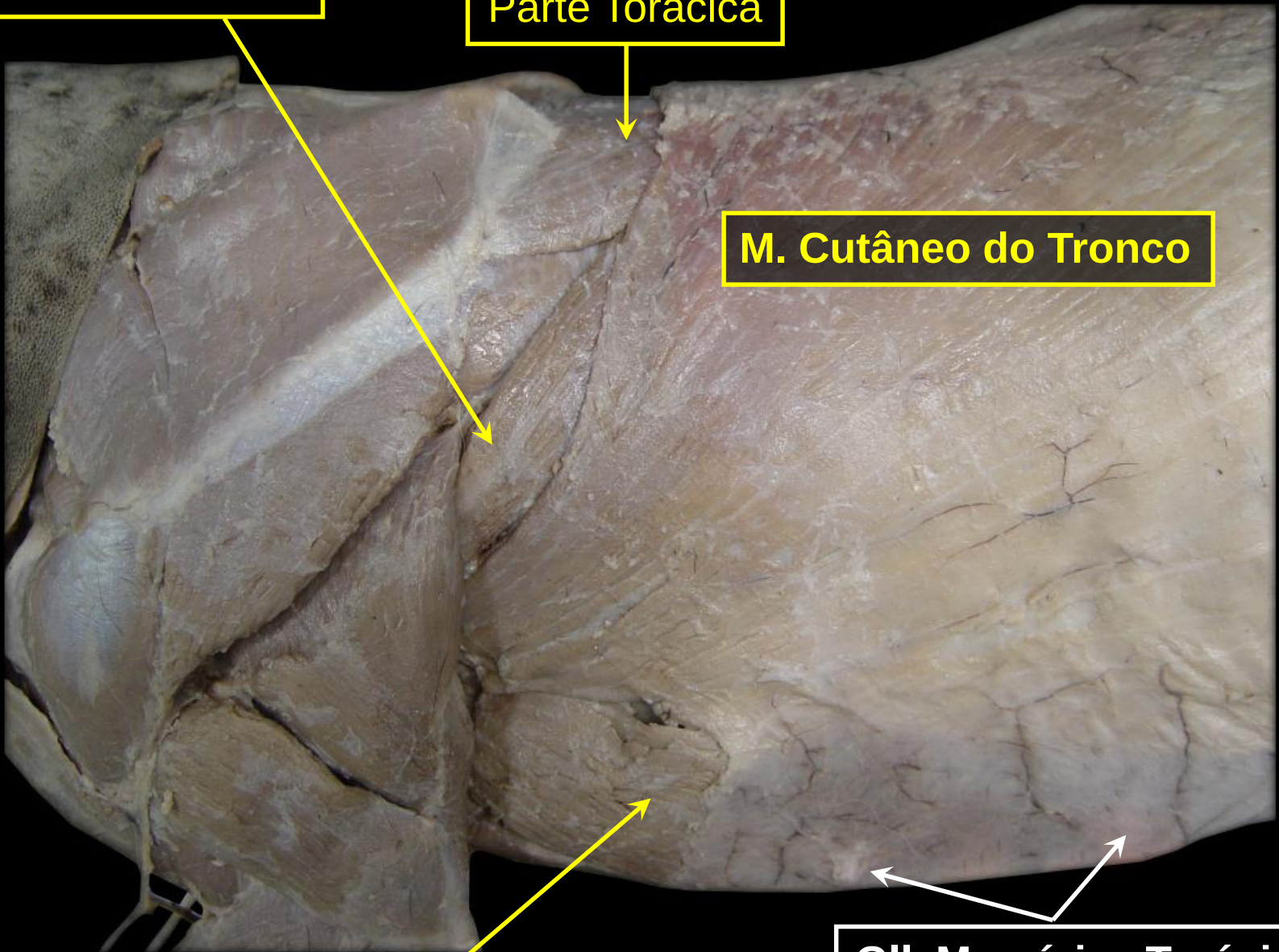

M. Cutâneo do Tronco





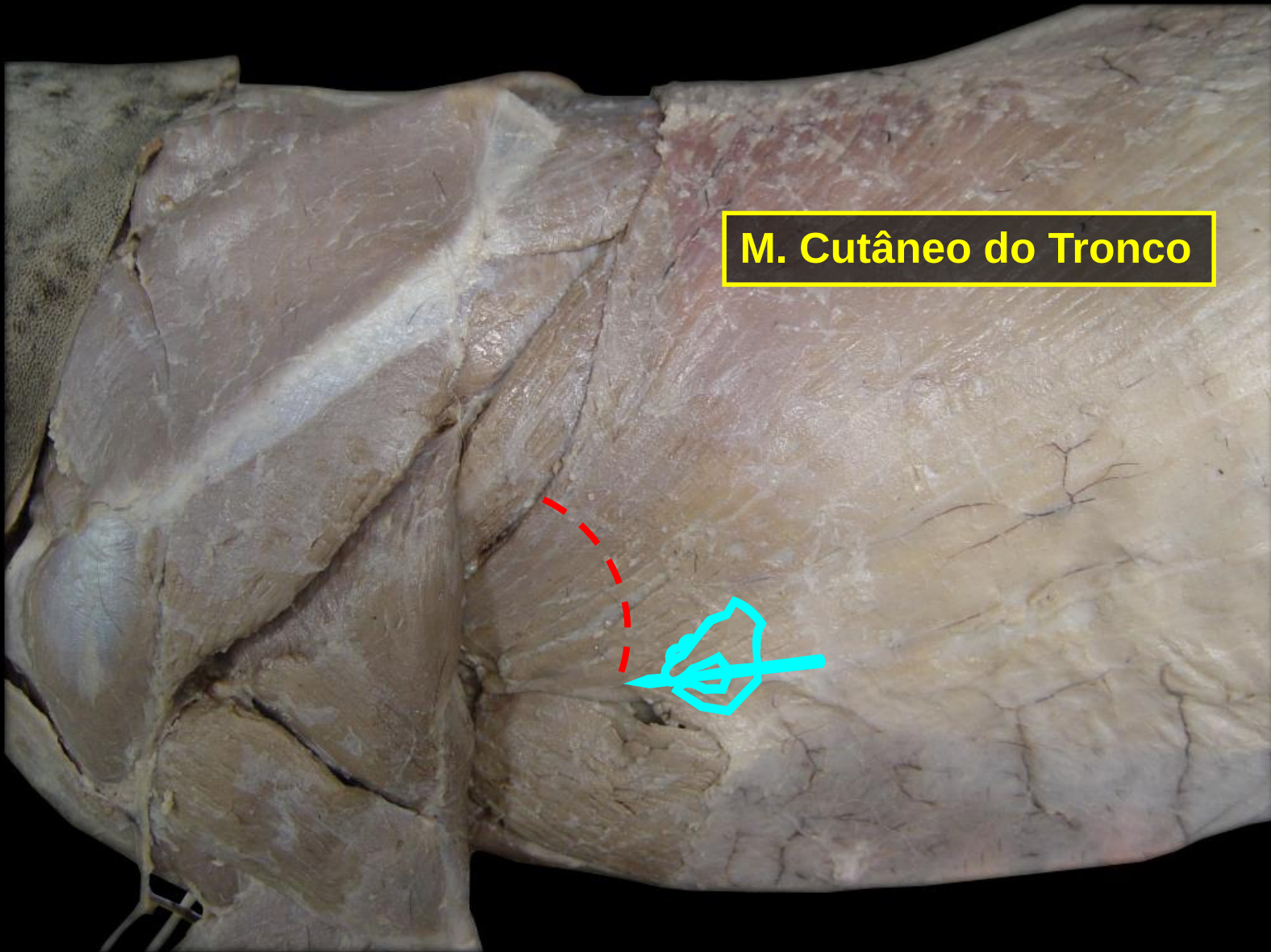

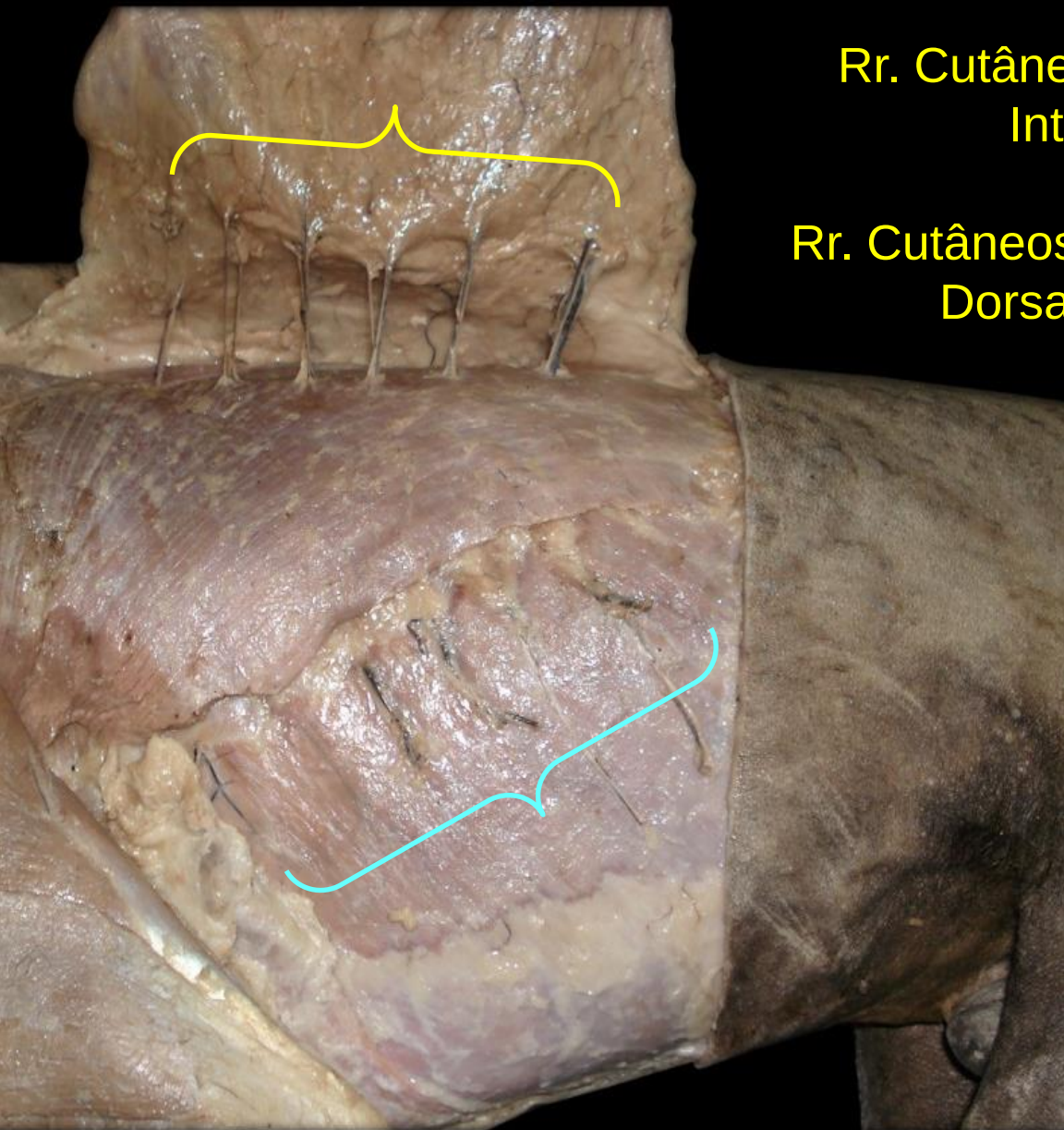

Rr. Cutâneos Laterais das Aa. e Vv.
Intercostais Dorsais

e

Rr. Cutâneos Laterais e Mediais dos Rr.
Dorsais dos Nn. Torácicos

Rr. Cutâneos Laterais das Aa.
e Vv. Intercostais Dorsais

e

Rr. Cutâneos Laterais
[peitorais e abdominais]
dos Rr. Ventrals
[Nn. Intercostais] dos
Nn. Torácicos

N. Espinhal Torácico

**Rr. Cutâneos
Lateral e Medial**

R. Dorsal

**R. Ventral
[N. Intercostal]**

**Rr. Cutâneos
Laterais**



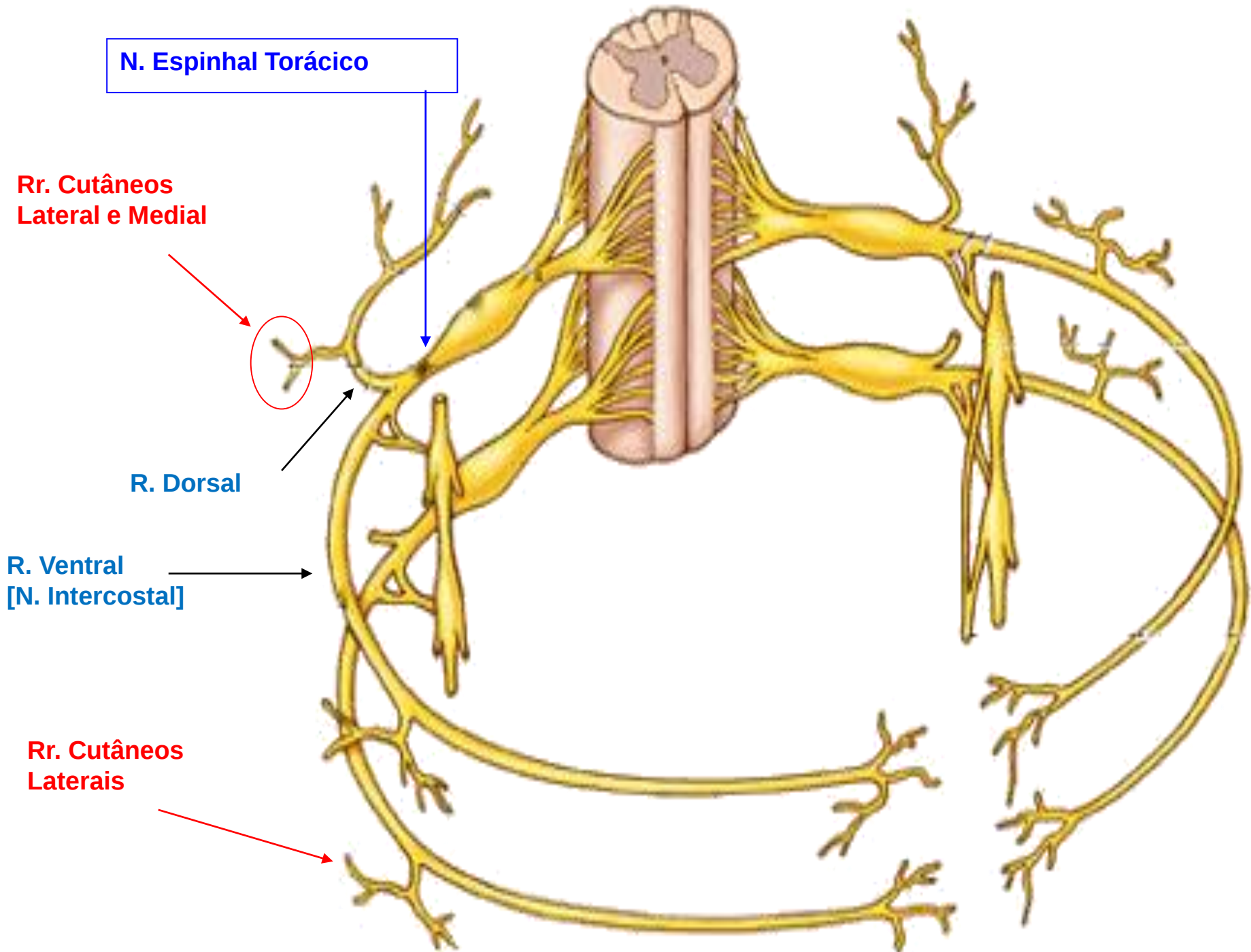

M. Trapézio
Parte Torácica

M. Grande Dorsal

M. Cutâneo do Tronco

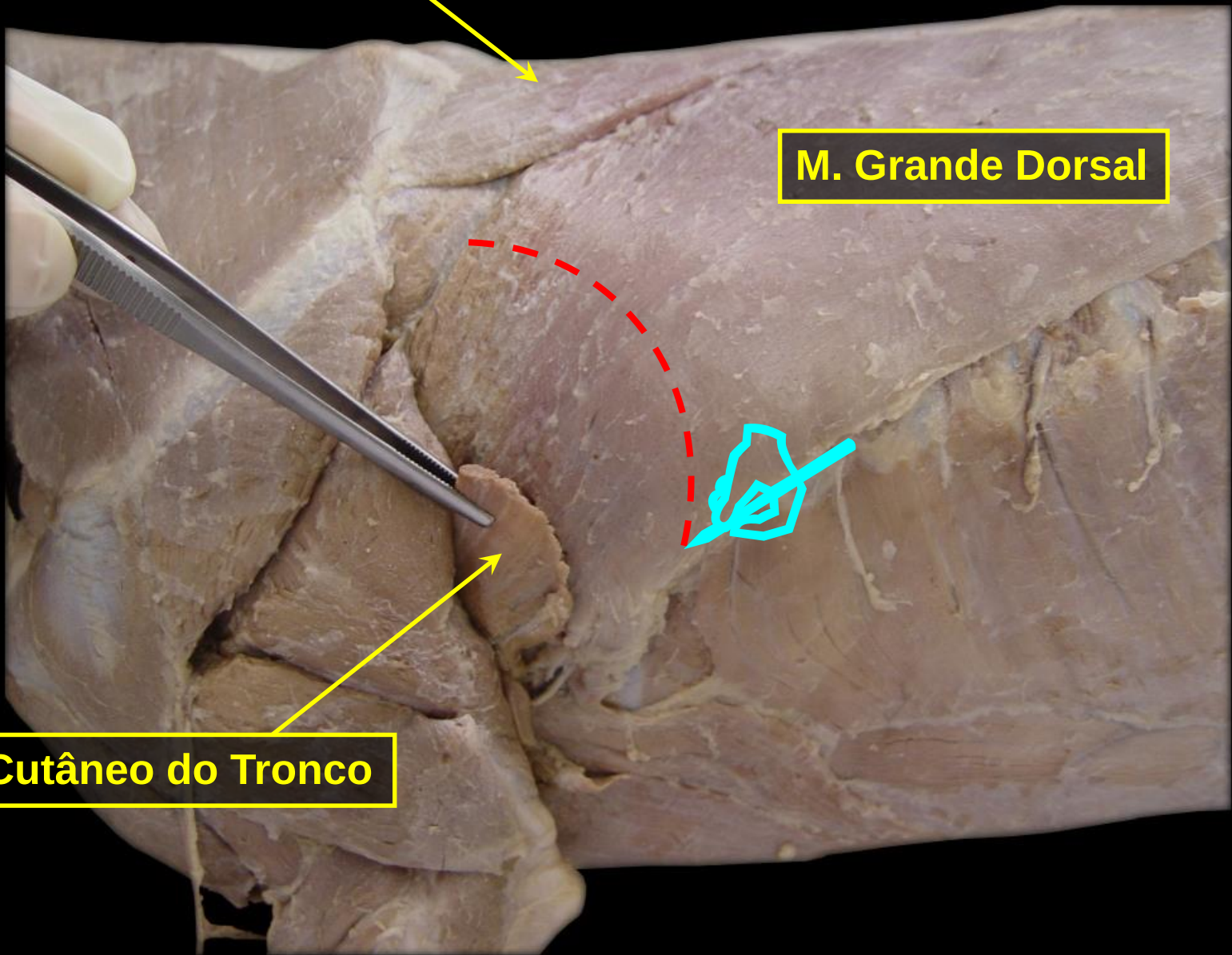

M. Cutâneo do Tronco

M. Grande Dorsal

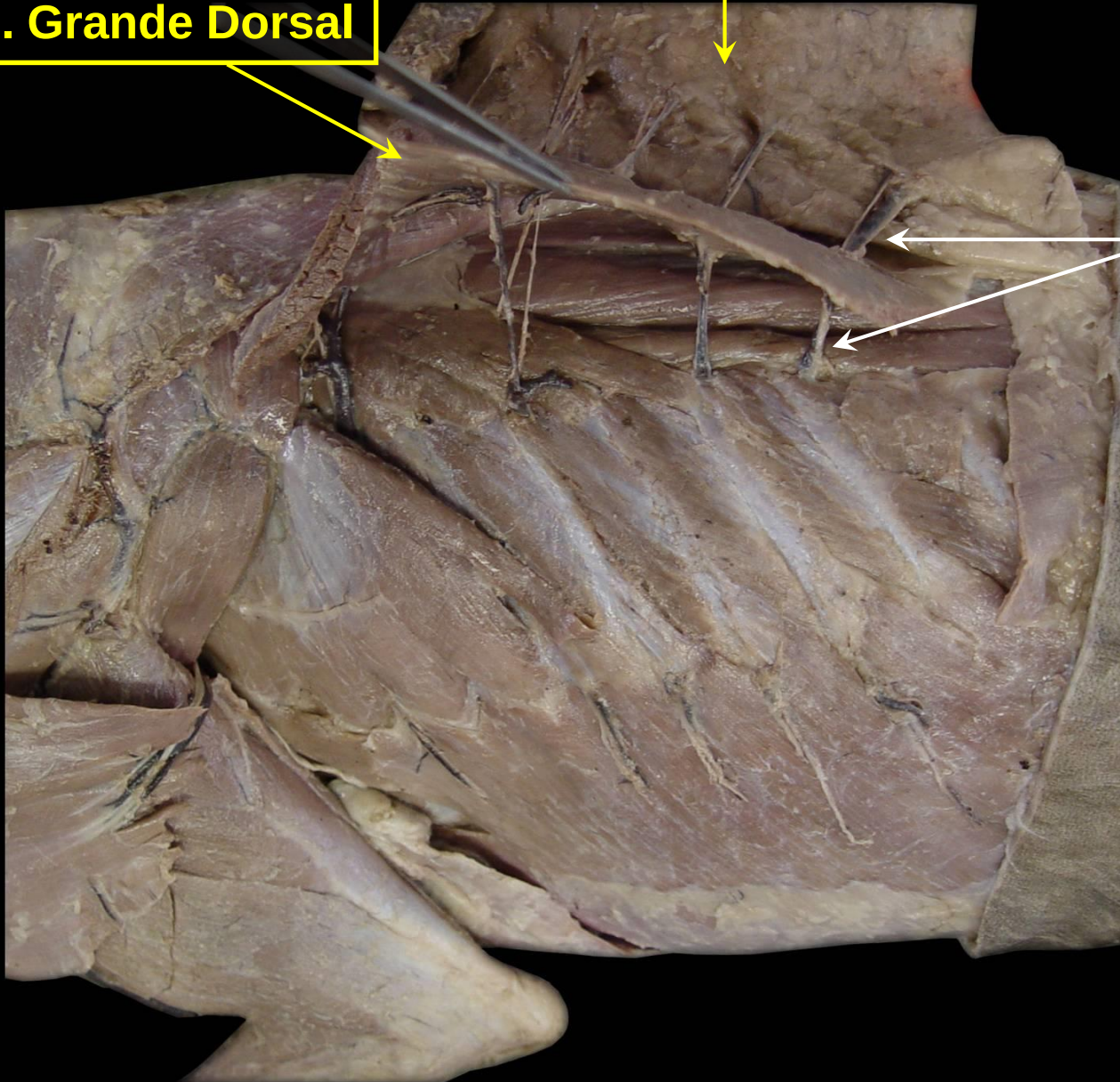

Rr. Cutâneos Laterais
das Aa. e Vv.
Intercostais Dorsais
e
Rr. Cutâneos Laterais
e Mediais dos
Rr. Dorsais dos Nn.
Torácicos





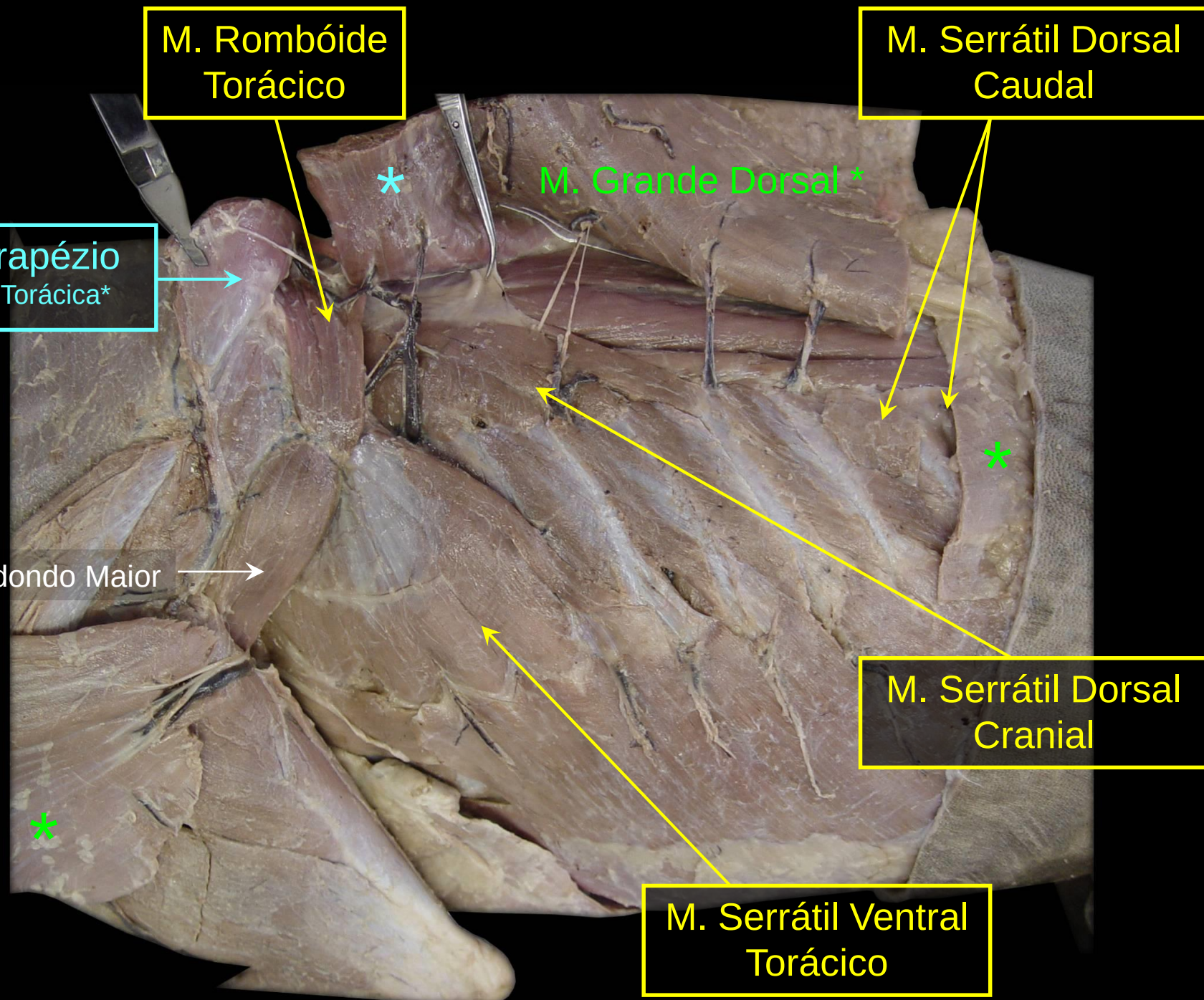

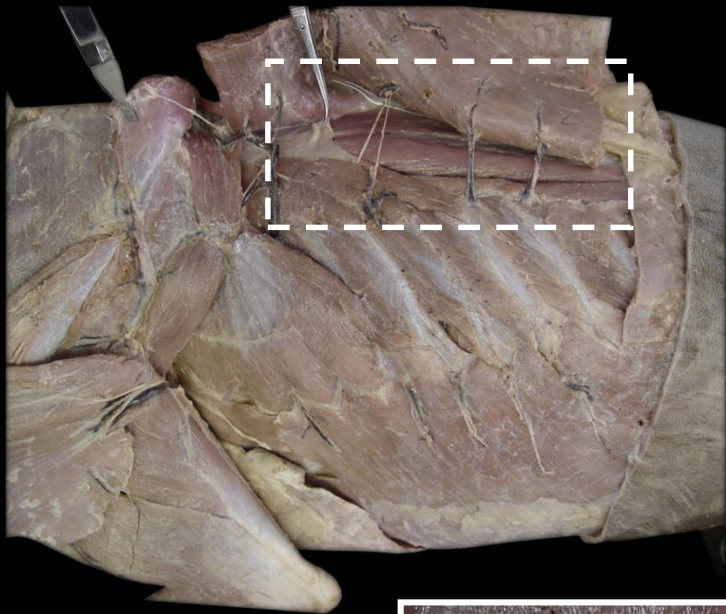

1. **M. Semi-espinhal Torácico**
2. **M. Longuíssimo Torácico**
3. **Iliocostal Torácico**
4. **Fáschia Toracolombar**
5. **Aponeurose do M. Grande Dorsal**
(Lâmina Superficial de 4)





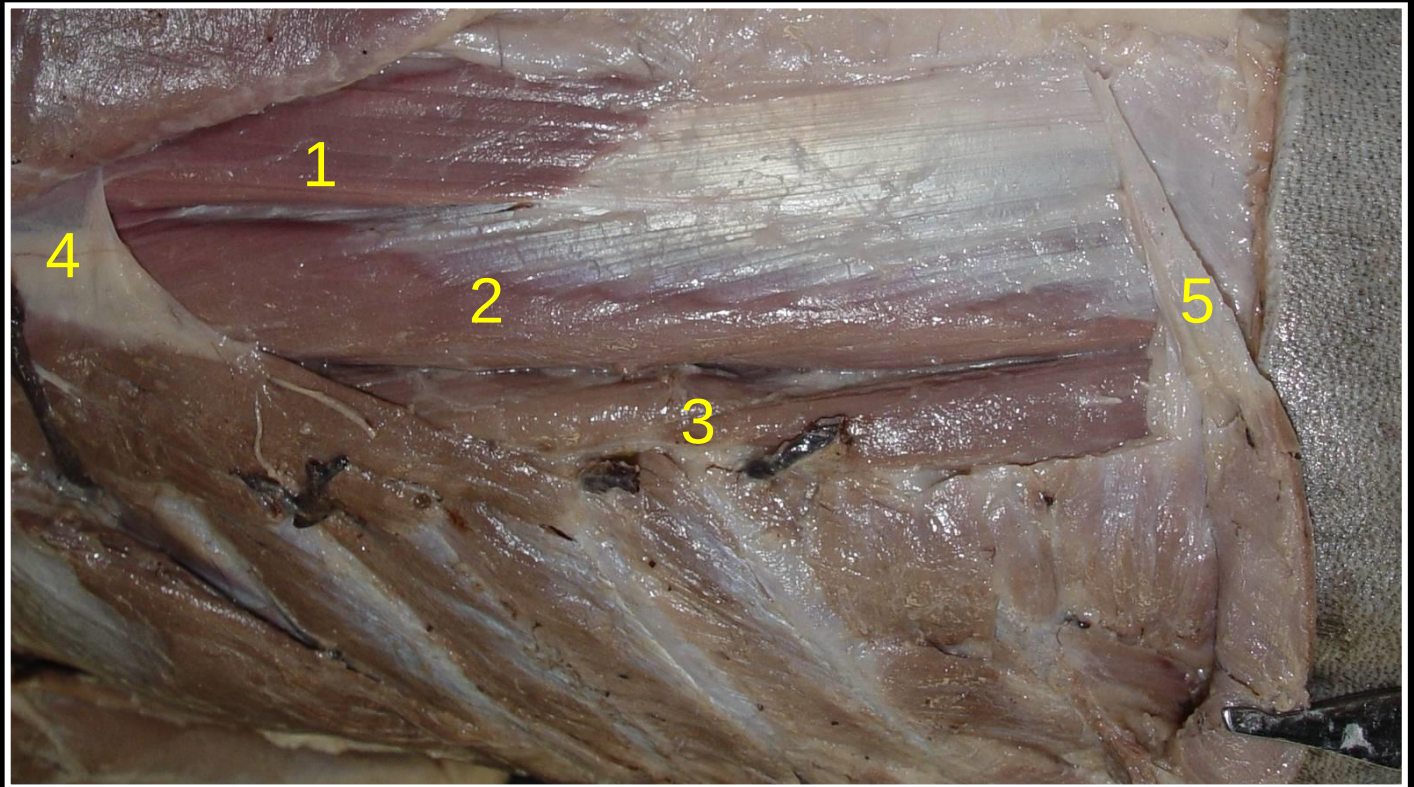

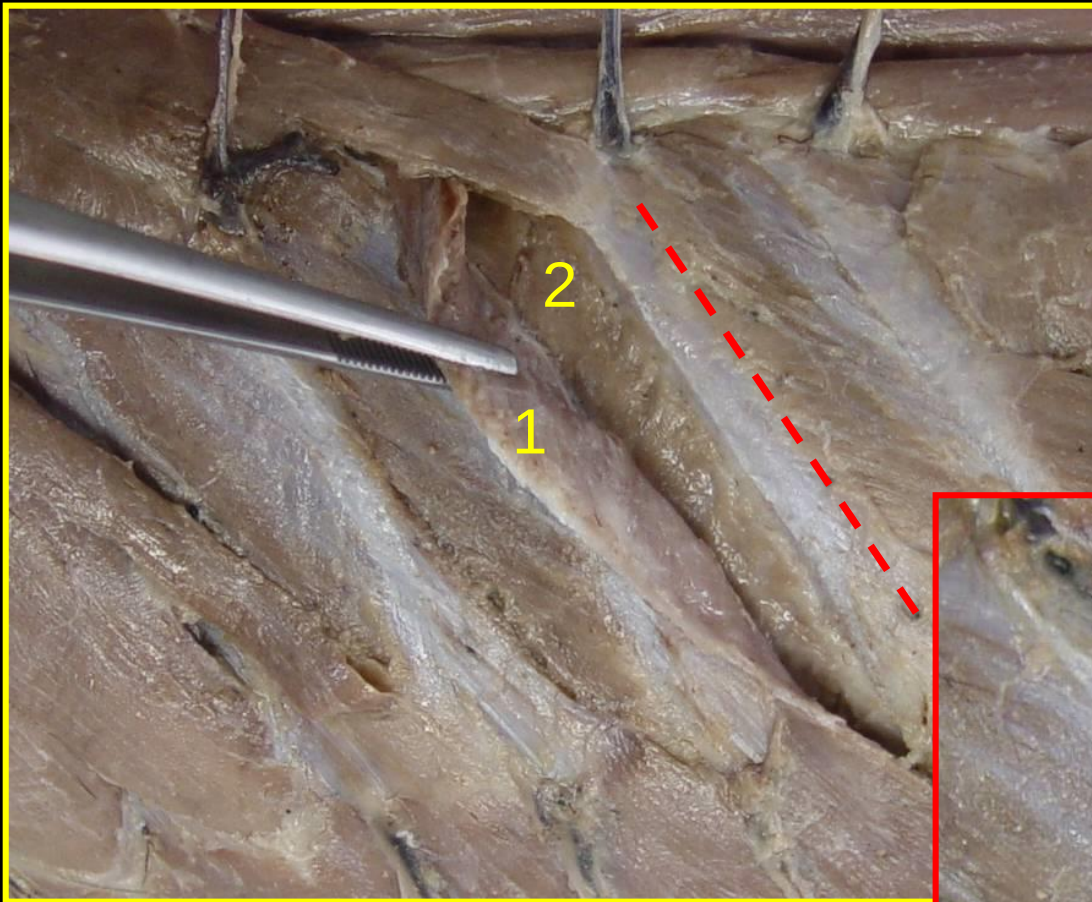

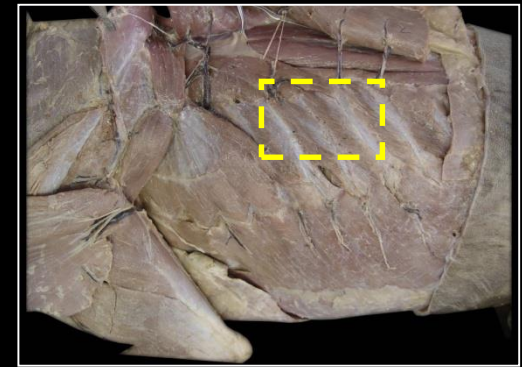

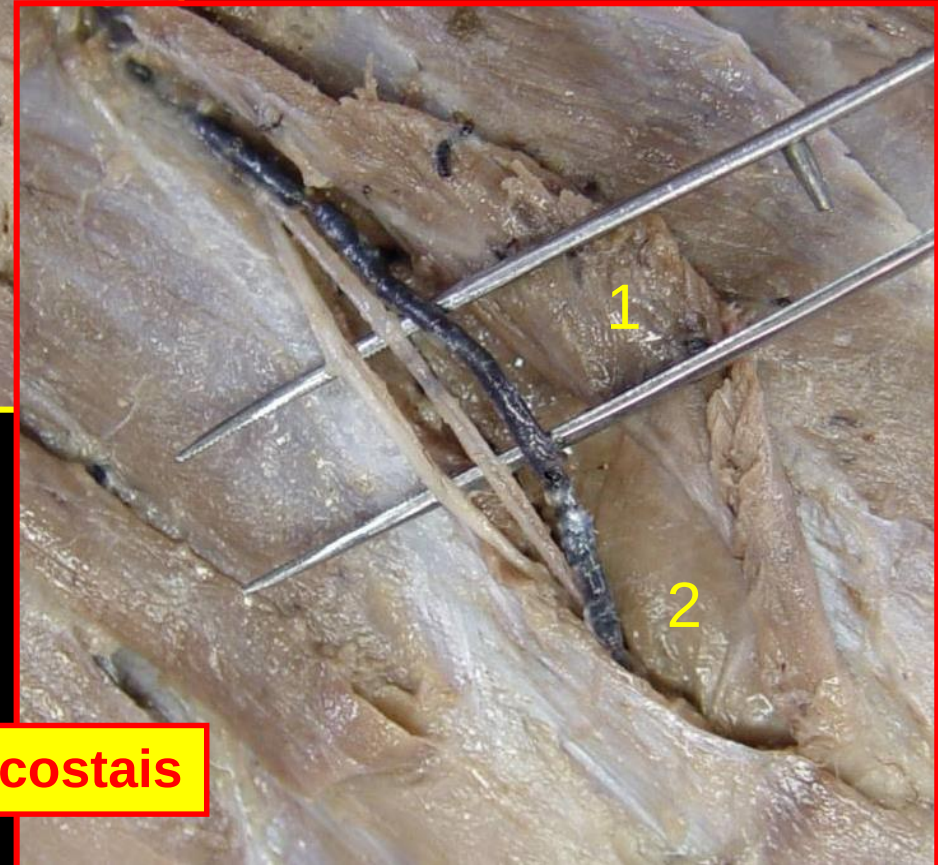

1. M. Intercostal Externo
2. M. Intercostal Interno

V., A. e N. Intercostais



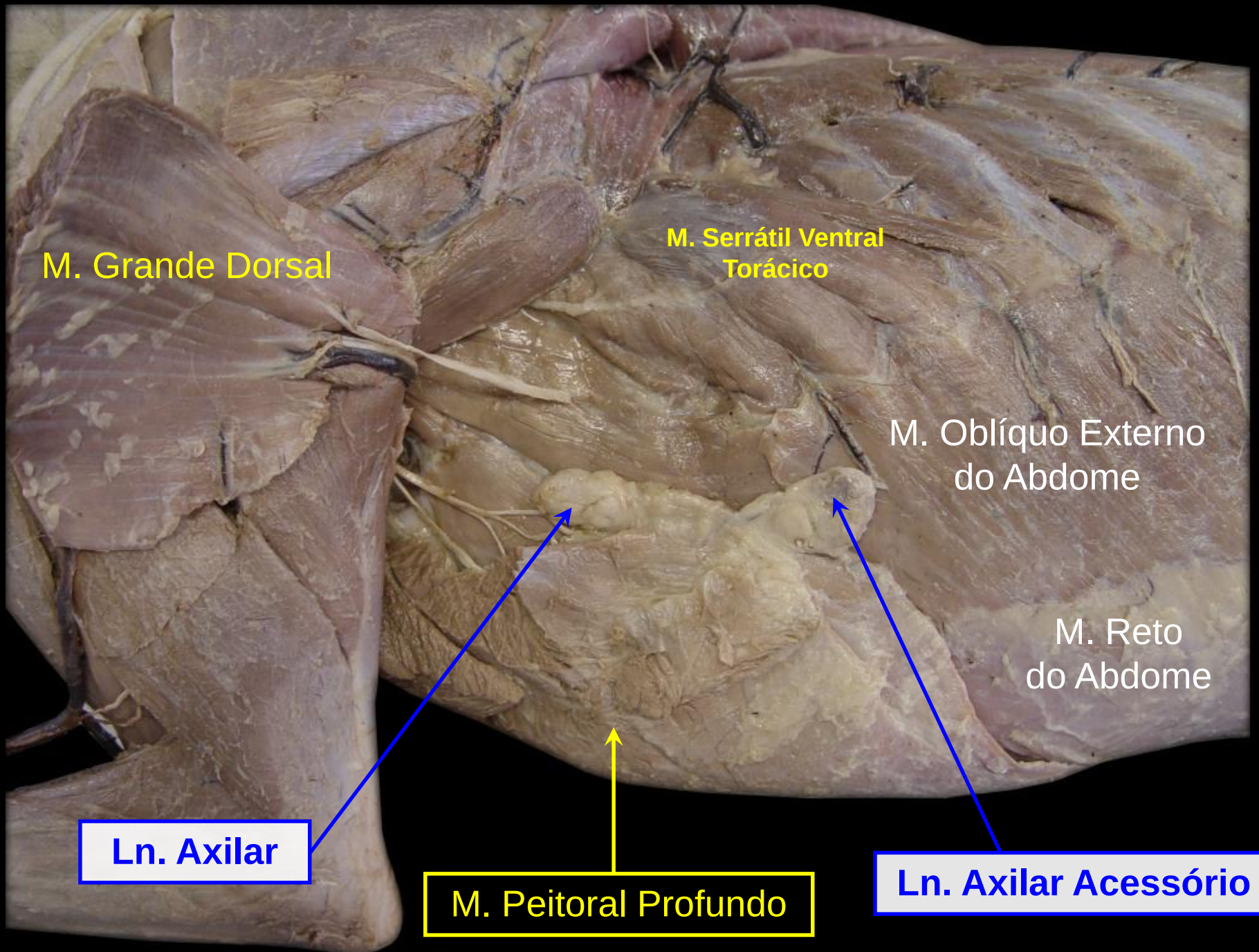

M. Grande Dorsal

M. Serrátil Ventral
Torácico

M. Oblíquo Externo
do Abdome

M. Reto
do Abdome

Ln. Axilar

M. Peitoral Profundo

Ln. Axilar Acessório

M. Rombóide Torácico

N. Torácico Longo

N. Intercostobraquial

M. Escaleno

M. Reto do Tórax

M. Oblíquo Externo do Abdome

M. Peitoral Profundo

M. Reto do Abdome

Ln. Axilar

